R. D. SINELNIKOV

ATLAS OF HUMAN ANATOMY

III

R.D. SINELNIKOV

ATLAS OF HUMAN ANATOMY

II

ATLAS OF HUMAN ANATOMY

Р. Д. СИНЕЛЬНИКОВ

АТЛАС АНАТОМИИ ЧЕЛОВЕКА

В ТРЕХ ТОМАХ

ТОМ II

УЧЕНИЕ О ВНУТРЕННОСТЯХ И СОСУДАХ

МОСКВА
«МЕДИЦИНА»

R.D. SINELNIKOV

ATLAS OF HUMAN ANATOMY

IN THREE VOLUMES

Volume II

The Science of the Viscera and Vessels

Translated from the Russian
by
Ludmila Aksenova, M.D.

MIR PUBLISHERS
MOSCOW

First published 1989
Revised from the 1979 Russian edition

Printed in the German Democratic Republic

На английском языке

ISBN 5-03-000324-X
5-03-000322-3

©Издательство «Медицина», 1979
©English translation, Mir Publishers, 1989

CONTENTS

THE SCIENCE OF THE VISCERA (SPLANCHNOLOGY) 9

The Digestive System (The Digestive Apparatus) . . . 12
The Cavity of the Mouth 12
The Lips 12
The Cheeks 14
The Palate 15
The Muscles of the Palate and Fauces 18
The Tongue 19
The Muscles of the Tongue 21
The Skeletal (Extrinsic) Muscles of the Tongue . 21
The Intrinsic Muscles of the Tongue 23
The Mucous Membrane of the Tongue 25
The Salivary Glands of the Cavity of the Mouth . . . 25
The Parotid Gland 27
The Submandibular Gland 27
The Sublingual Gland 27
The Teeth 27
The Deciduous Teeth 29
The Permanent Teeth 32
The Bite 38
The Pharynx 38
The Muscles of the Pharynx 41
The Mucous Coat of the Pharynx 45
The Oesophagus 48
The Abdominal and Pelvic Parts of the System of Digestive Organs (Ya.R.Sinelnikov) 51
The Stomach 51
The Small Intestine 59
The Duodenum 59
The Mesenterial Intestine 64
The Large Intestine 66
The Caecum 68
The Colon 68
The Rectum 72
The Liver 79
The Gall Bladder 89
The Biliary Ducts 91
The Pancreas 92
The Peritoneum 95
Development and Age Features of the Digestive Apparatus (Ya.R.Sinelnikov) 109

The Respiratory System (The Respiratory Apparatus) . . 114
The Cavity of the Nose 114
The Larynx 121
The Cartilages of the Larynx 126
The Muscles of the Larynx 134
The Mucous Coat of the Larynx 140
The Cavity of the Larynx 144
The Trachea and the Bronchi 144
The Lungs 146
The Bronchopulmonary Segments 158
The Boundaries of the Lungs 158
The Pleura 160
Development and Age Features of the Respiratory System (Ya.R.Sinelnikov) 163

The Urogenital System (The Urogenital Apparatus) (Ya.R.Sinelnikov) 164
The Urinary Organs 164
The Kidneys 164
The Ureters 176
The Urinary Bladder 178
The Genital Organs 179
The Male Genital Organs 179
The Internal Male Genital Organs 179
The Testis 179
The Vasa Deferentia 183
The Spermatic Cords 184
The Seminal Vesicles 185
The Prostate 187
The Bulbo-urethral Glands 189
The External Male Genital Organs 189
The Penis 189
The Male Urethra 192
The Scrotum 194
The Peritoneum of the Cavity of the Male True Pelvis 195
The Female Genital Organs 196
The Internal Female Genital Organs 196
The Ovaries 196
The Uterine Tubes 199
The Epoöphoron 200
The Uterus 201
The Vagina 204

The External Female Genital Organs and Parts . . 205
The Labia Majora 205
The Labia Minora 205
The Vestibule of the Vagina 206
The Greater Vestibular Glands 207
The Clitoris 207
The Bulb of the Vestibule 208
The Female Urethra 208
The Peritoneum of the Cavity of the Female True Pelvis 208
Development and Age Features of the Organs of the Urogenital System (Ya. R. Sinelnikov) 210
The Perineum 212
The Pelvic Diaphragm 212
The Muscles of the Pelvic Diaphragm 214
The Fascia of the Muscles of the True Pelvis . . . 217
The Urogenital Diaphragm 217
The Muscles of the Urogenital Diaphragm 218
The Muscles of the External Genital Organs . . . 218
The Mammary Gland 219

THE SCIENCE OF THE VESSELS (ANGIOLOGY) . 223

The Blood Vascular System 229
General Circulation 229
The Heart 229
The Cavity of the Heart 234
The Right Atrium 234
The Right Ventricle 237
The Left Atrium 238
The Left Ventricle 240
The Structure of the Heart 242
The Vessels of the Heart 248
The Arteries of the Heart 248
The Veins of the Heart 248
The Pericardium 253
The Vessels of the Lesser Circulation 263
The Pulmonary Trunk 263
The Pulmonary Veins 263
The Arteries of the Greater Circulation 271
The Aorta 271
The Ascending Aorta 271
The Arch of the Aorta 271
The Descending Aorta 273
The Arteries of the Head and Neck 274
The Common Carotid Artery 274
The External Carotid Artery 274
The Internal Carotid Artery 284
The Subclavian Artery 287
The Arteries of the Upper Limb (Ya. R. Sinelnikov) . . . 291
The Axillary Artery 291
The Brachial Artery 294
The Arteries of the Forearm and Hand 297
The Radial Artery 297
The Ulnar Artery 300
The Superficial Palmar Arch 304
The Deep Palmar Arch 304
The Arteries of the Trunk 307
The Descending Thoracic Aorta 307
The Visceral Branches 307
The Parietal Branches 307
The Abdominal Aorta 308
The Parietal Branches 308
The Visceral Branches 310
The Arteries of the Pelvis 321
The Common Iliac Artery 321
The External Iliac Artery 321
The Internal Iliac Artery 325
The Visceral Branches 325
The Parietal Branches 327
The Arteries of the Lower Limb (Ya. R. Sinelnikov) . . . 328
The Femoral Artery 328
The Popliteal Artery 333
The Posterior Tibial Artery 338
The Anterior Tibial Artery 342
The Arterial Networks 346
The Veins of the Greater Circulation 347
The System of the Superior Vena Cava 347
The Veins of the Trunk 347
The Superior Vena Cava 347
The Vena Azygos and the Inferior Vena Hemiazygos 347
The Innominate Veins 353
The Veins of the Head and Neck 355
The External Jugular Vein 355
The Internal Jugular Vein 358
The Intracranial Branches 358
The Extracranial Branches 364
The Veins of the Upper Limb 367
The Superficial Veins 367
The Deep Veins 369
The System of the Inferior Vena Cava 375
The Veins of the Trunk 375
The Inferior Vena Cava 375
The Parietal Veins 375
The Visceral Veins 376
The System of the Portal Vein 376
The Veins of the Pelvis 382
The Parietal Veins 382
The Visceral Veins 384
The Veins of the Lower Limb 386
The Superficial Veins 386
The Deep Veins 387
Anastomoses Between Large Venous Vessels 396
Communications Between the Superior and Inferior Venae Cavae 396
Communications of the System of the Portal Vein with the Inferior and Superior Venae Cavae . . . 396
The Foetal Circulation 397
The Lymphatic System 399
The Thoracic Duct 402

The Right Lymphatic Duct 402
The System of the Thoracic Duct 404
The Abdominal Part of the Thoracic Duct 404
The Lymph Vessels and Glands of the Lower Limb . 404
The Superficial Lymph Vessels 404
The Deep Lymph Vessels 406
The Lymph Vessels and Glands of the Pelvis . . . 406
The Lymph Vessels and Glands of the Cavity of the Abdomen 410
The Lymph Vessels of the Kidneys and Suprarenal Glands 410
The Intestinal Trunk 410
The Lymph Vessels and Glands of the Cavity of the Thorax 415
The Lymph Vessels of the Diaphragm 415
The Lymph Vessels of the Thoracic Walls 417
The Lymph Vessels of the Lungs 417
The Lymph Vessels of the Oesophagus 419
The Lymph Vessels of the Heart 419
The Lymph Vessels and Glands of the Head and Neck . 419
The Lymph Vessels of the Head 421
The Lymph Vessels of the Neck 423
The Lymph Vessels and Glands of the Upper Limb . . 423
The Superficial Lymph Vessels 424
The Deep Lymph Vessels 424
The Lymph Vessels of the Mammary Gland 426
The Spleen 427
Development and Age Features of the Blood Vascular System (Ya. R. Sinelnikov) 428
Subject Index 431

ABBREVIATIONS AND SYMBOLS

A., a., Aa., aa.—arteria, arteriae.
V., v., VV., vv.—vena, venae.
M., m., Mm., mm.—musculus, musculi.
Lig., lig., Ligg., ligg.—ligamentum, ligamenta.
Gl., gl., Gll., gll.—glandula, glandulae.
N., n., Nn., nn.—nervus, nervi.
R., r., Rr., rr.—ramus, rami.
S., seu, sive—or.
C_1, C_2, C_3—first, second, third cervical nerve ...
Th_1, Th_2, Th_3—first, second, third thoracic nerve ...
L_1, L_2, L_3—first, second, third lumbar nerve ...
S_1, S_2, S_3—first, second, third sacral nerve ...
Constantly present nerve segments are put in round brackets, e.g. (C_1, C_2), (Th_1, Th_2).
Inconstantly present nerve segments are put in round brackets which are enclosed within square brackets, e.g. [$C_1(C_2)$-$C_7(C_8)$].
(1/1), (1/2), etc. in the captions show the proportion of the size of the drawings to the natural size.

THE SCIENCE OF THE VISCERA
SPLANCHNOLOGY

Splanchnologia

Splanchnology *(splanchnologia)*[1] is the scientific study of the internal organs, or **viscera** (*viscera* s. *splanchna*). The term viscera is applied to organs contained in the cavities of the body (the mouth, the neck, chest, abdomen, and pelvis). The viscera are united into systems, or apparatus, according to functional, topographo-anatomical, and genetic properties. Each organ of a given system has its own specific structure and function but takes part in accomplishing the general function of the system together with its other organs.

The **digestive system** (*apparatus digestorius* s. *systema digestorium*), the **respiratory system** (*apparatus respiratorius* s. *systema respiratorium*), the **urogenital system** (*apparatus urogenitalis* s. *systema urogenitale*), and the **endocrine**, or **ductless glands** *(glandulae sine ductibus)* are related to the viscera.

Some of the internal organs are related to various systems. For instance, the **pharynx** is an organ of both the digestive and the respiratory apparatus, whereas the **male urethra** *(urethra masculina)* is a part of the urinary system and is related at the same time to the system of the genital organs.

All the systems of the viscera have a feature in common. They are hollow (cavitary) organs, tubular or of some other shape, which are lined with a **mucous coat**, or **membrane** *(tunica mucosa)* which is covered by epithelium and consists of a **lamina propria mucosae** and **lamina muscularis mucosae**. Within the mucous coat lie many differently shaped **glands** *(glandulae)* secreting mucus into the cavity of the organs. Directly over the mucous coat is the **submucous coat** *(tela submucosa)* and next comes the **muscular coat** *(tunica muscularis)* of smooth muscle fibres. The hollow organs may be covered on the outside by a **serous coat** *(tunica serosa)* or **adventitious coat** (*tunica adventitia* s. *fibrosa*). Between the muscular and serous coats lies the **subserous coat** *(tela subserosa)*.

The listed coats have individual morphological features in each organ, which is determined by the functional trend of the given system of the viscera.

Besides the hollow organs the system of internal organs also contains organs of glandular structure, **glands** *(glandulae)*. These are the salivary glands, the liver, the sexual glands, the ductless glands. They are formed of **parenchyma** *(parenchyma)* which is a specific tissue accomplishing secretory and hormonal function, and of **stroma** *(stroma)*. The stroma is a supporting tissue of the gland and separates it into **lobules** *(lobuli)*. Ductless (endocrine) glands and glands with ducts (exocrine glands) are distinguished. According to structure, the latter are divided into alveolar (acinous), tubular, and mixed alveolar-tubular glands.

It should be pointed out that the activity of all viscera is closely interrelated and their study according to the separate systems (apparatus) is extremely conditional.

---

[1] English equivalents to the Latin terms are given according to the Birmingham Revision (BR) of the Paris Anatomical Nomenclature (NA) (Butterworths Medical Dictionary, 1978, second edition, Editor-in-Chief MacDonald Critchley).

THE DIGESTIVE SYSTEM (THE DIGESTIVE APPARATUS)

Systema digestorium
(Apparatus digestorius)

The first part of the digestive system is the **cavity of the mouth** *(cavum oris)* opening on the face by means of the **oral fissure** *(rima oris)*. Next come the **oropharyngeal isthmus** *(isthmus faucium)*, the **pharynx**, the **oesophagus**, the **stomach** (*ventriculus* s. *gaster*), the **small intestine** *(intestinum tenue)*, and the **large intestine** *(intestinum crassum)* terminating by the anus. The **salivary glands**, the **liver** *(hepar)*, the **gall bladder**, and the **pancreas** (Fig. 402) also belong to the digestive system.

THE CAVITY OF THE MOUTH

The **cavity of the mouth** *(cavum oris)* (Figs 402, 403, 429) is the beginning of the digestive system. It is bounded anteriorly by the lips, superiorly by the palate, laterally by the cheeks, and inferiorly by the tongue and muscles forming the floor of the cavity. The cavity of the mouth communicates posteriorly with the pharynx by means of the **oropharyngeal isthmus** *(isthmus faucium)*.

The alveolar process of the maxilla and the alveolar part of the mandible with the teeth divide the cavity of the mouth into two parts: an anterolateral part, the **vestibule of the mouth** *(vestibulum oris)* and a posteromedial part, the **cavity proper of the mouth** *(cavum oris proprium)*. When the teeth are in occlusion both parts communicate by means of small spaces between the crowns of the teeth and large spaces between the last maxillary and mandibular molars.

THE LIPS

The **lips** *(labia oris)* (Figs 403, 429) are two, for the most part muscular, folds called the **upper lip** *(labium superius)* and the **lower lip** *(labium inferius)*. When the lips are brought together, they close the mouth and form the **oral fissure** *(rima oris)* whose ends are called the **angles of the mouth** *(anguli oris)*. The visible part of the lips is covered with skin which is continuous with the mucous membrane covering their posterior surface. The lips are mainly formed by the orbicularis oris muscle, loose connective tissue, skin, and mucous membrane.

On the skin surface of the upper lip an unpaired median groove descends between two skin ridges. It is called the **philtrum** and terminates at the **tubercle of the upper lip** *(tuberculum labii superioris)*.

The upper lip is separated from the cheeks by the **nasolabial groove** *(sulcus nasolabialis)*. The lower lip is separated from the chin by a horizontal **mentolabial groove** *(sulcus mentolabialis)*. The upper and lower lips are joined at both angles of the mouth by the **labial commissures** *(commissurae labiorum)*.

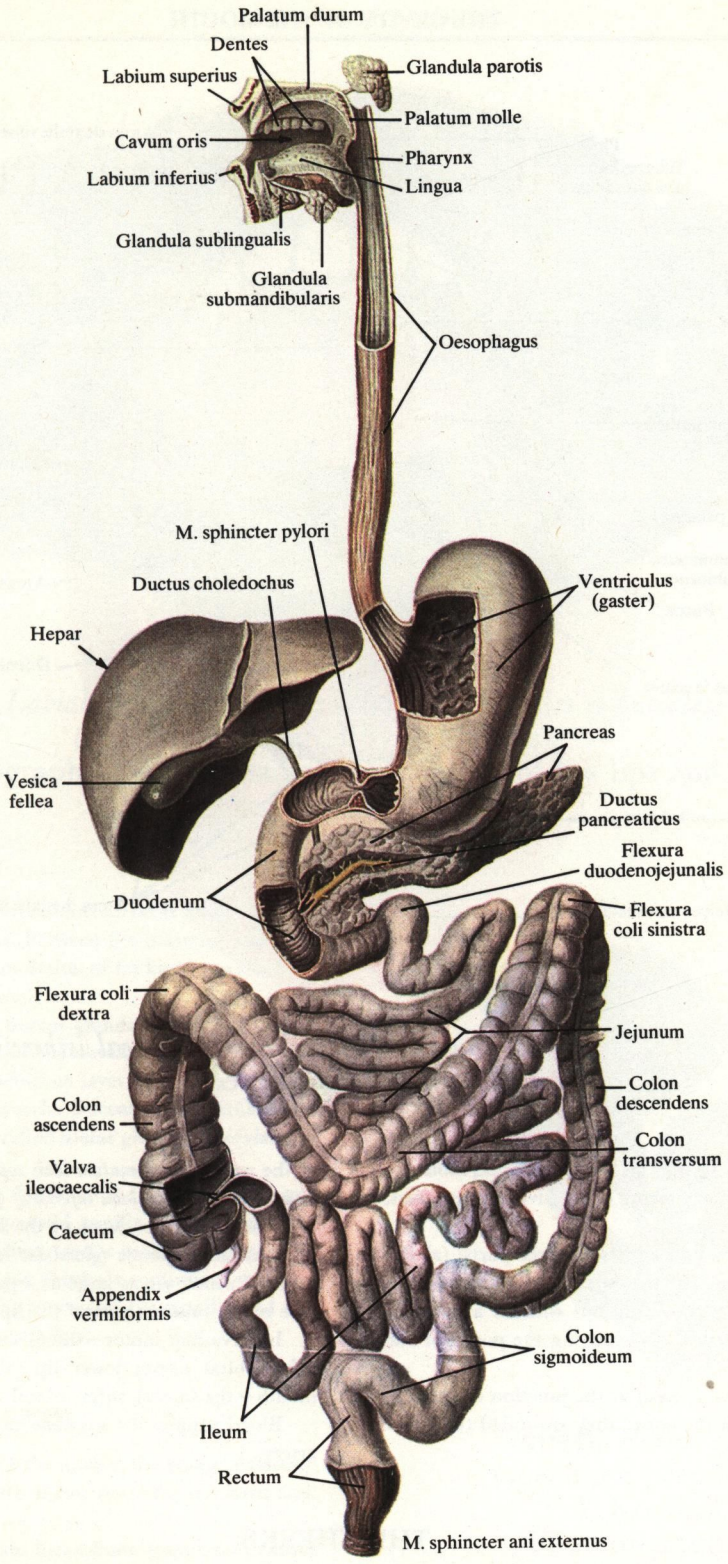

402. *Digestive system, or digestive apparatus (systema digestorium s. apparatus digestorius).*
Schematical representation.

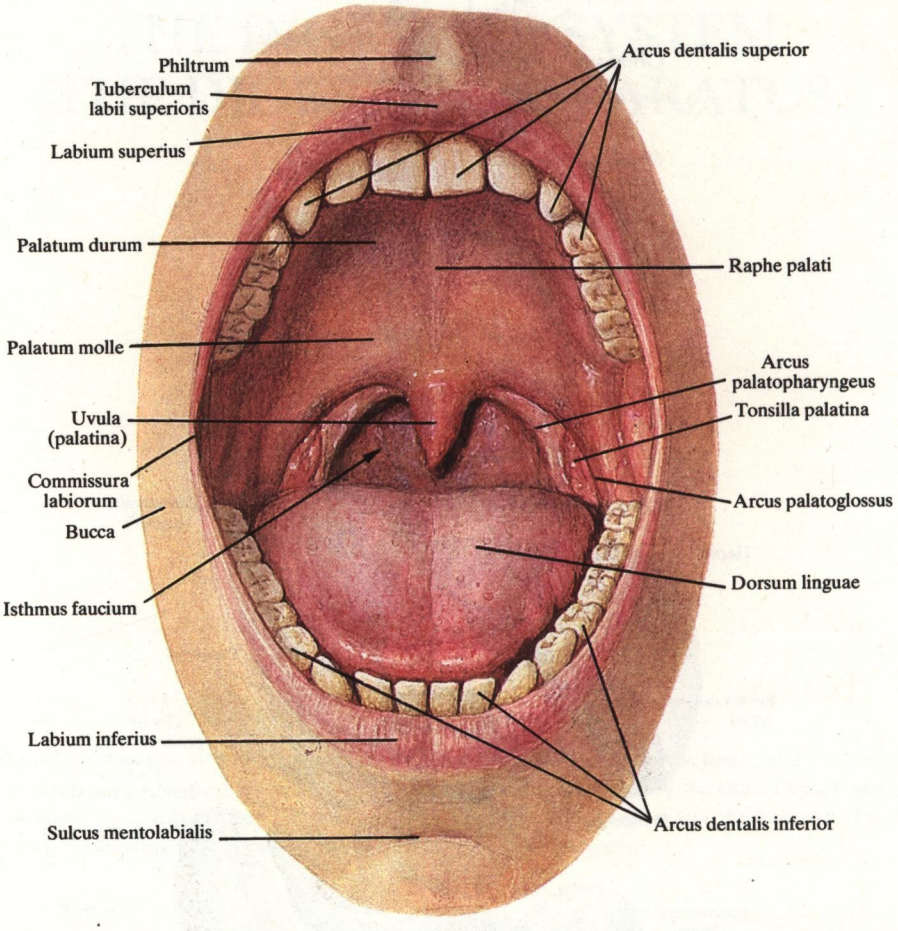

403. *Cavity of mouth (cavum oris) and oropharyngeal isthmus (isthmus faucium);* anterior aspect ($^1/_1$).

The surface of the lips facing the teeth is smooth, moist, and is continuous with the mucous covering of the alveolar processes, the **gums** *(gingivae)*.

The structure of either lip consists of three parts: (a) the **cutaneous part** *(pars cutanea)*; (b) the **middle part** *(pars intermedia)* which also has a cutaneous covering but without a horny layer; (c) the **mucous part** *(pars mucosa)* occupying the posterior surface of the lip.

Two sagittal median folds form at the junction of the mucous membrane of the lips with the gums; they are called the **frenulum of the upper lip** *(frenulum labii superioris)* and the **frenulum of the lower lip** *(frenulum labii inferioris)* (Fig. 408).

The submucous layer of the lips contains a great number of mucous **labial glands** *(glandulae labiales)* (Figs 404 A, 404 B, 412) some of which are as large as a pea. Their ducts open on the surface of the mucous part of the lips.

Innervation: motor—the facial nerve; sensory: upper lip—the infra-orbital nerve; lower lip—the mental nerve; angle of the mouth—the buccal, infra-orbital and mental nerves.

Blood supply: the superior and inferior labial arteries, mental artery.

THE CHEEKS

The **cheeks** *(buccae)* are covered with skin outside and the **mucous membrane of the mouth** *(tunica mucosa oris)* inside, between which lies the **buccinator muscle** *(musculus buccinator)* (Figs 405, 406, 430).

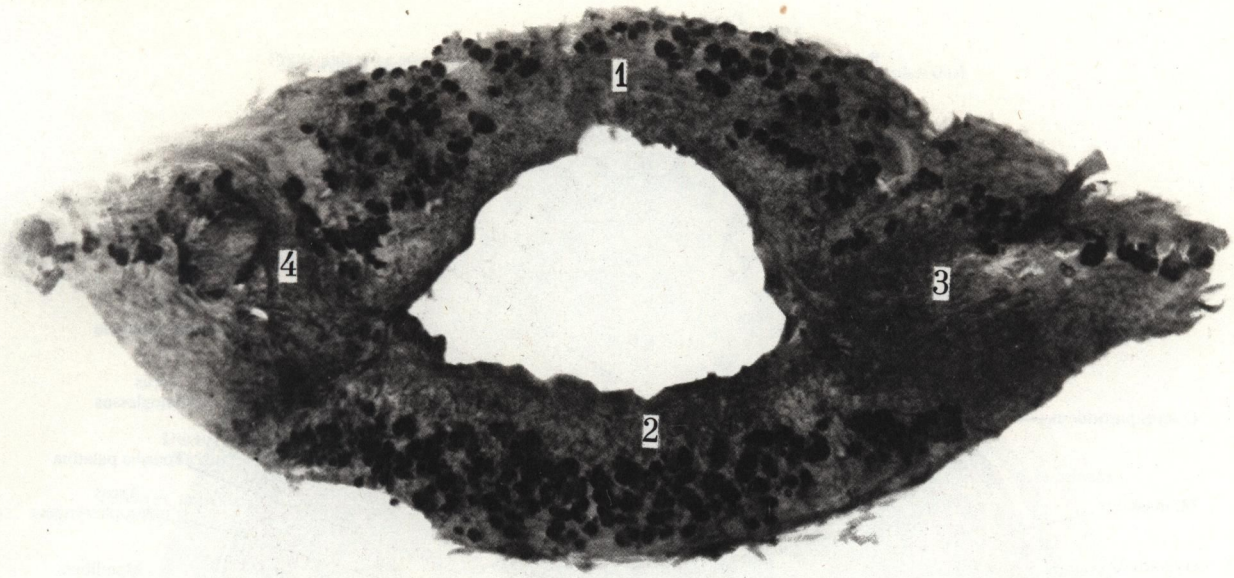

404A. *Labial and buccal glands (glandulae labiales et buccales)* (specimen prepared by E. Kovbas). (Photograph of totally stained preparation of the lips and cheeks.)

1—upper lip; 2—lower lip; 3—left cheek; 4—right cheek.

The more or less developed subcutaneous fat is always thicker in the central parts of the cheeks. Between the masseter and buccinator muscles is a limited accumulation of fat known as the **buccal pad of fat** *(corpus adiposum buccae)*.

A few ducts of the mucous **buccal glands** *(glandulae buccales)* open on the mucous membrane of the cheeks; the bodies of the glands are embedded in the submucous layer and partly between the bundles of the buccinator muscle. Buccal glands situated in the vicinity of the last molar are called **molar glands** *(glandulae molares)*.

On the level with the upper second molar the mucous membrane of both cheeks bears the **parotid papilla** *(papilla parotidea)* with the opening of the **parotid duct** *(ductus parotideus)* (Figs 405, 406). The mucous membrane of the cheeks is continuous with the mucous membrane of the alveolar process of the maxilla and the alveolar part of the body of the mandible.

404B. *Buccal gland* (specimen prepared by E. Kovbas). Photomicrograph.

(Isolated gland from a totally stained preparation.)

THE PALATE

The upper wall of the cavity of the mouth, the **palate** *(palatum)* (Figs 403, 405, 406, 409), consists of two portions: the hard and soft palate.

The anterior part of the palate has a bone foundation called the **bony palate** *(palatum osseum)*. This is the **hard palate** *(palatum durum)*. Its bony foundation is formed by the palatine processes of

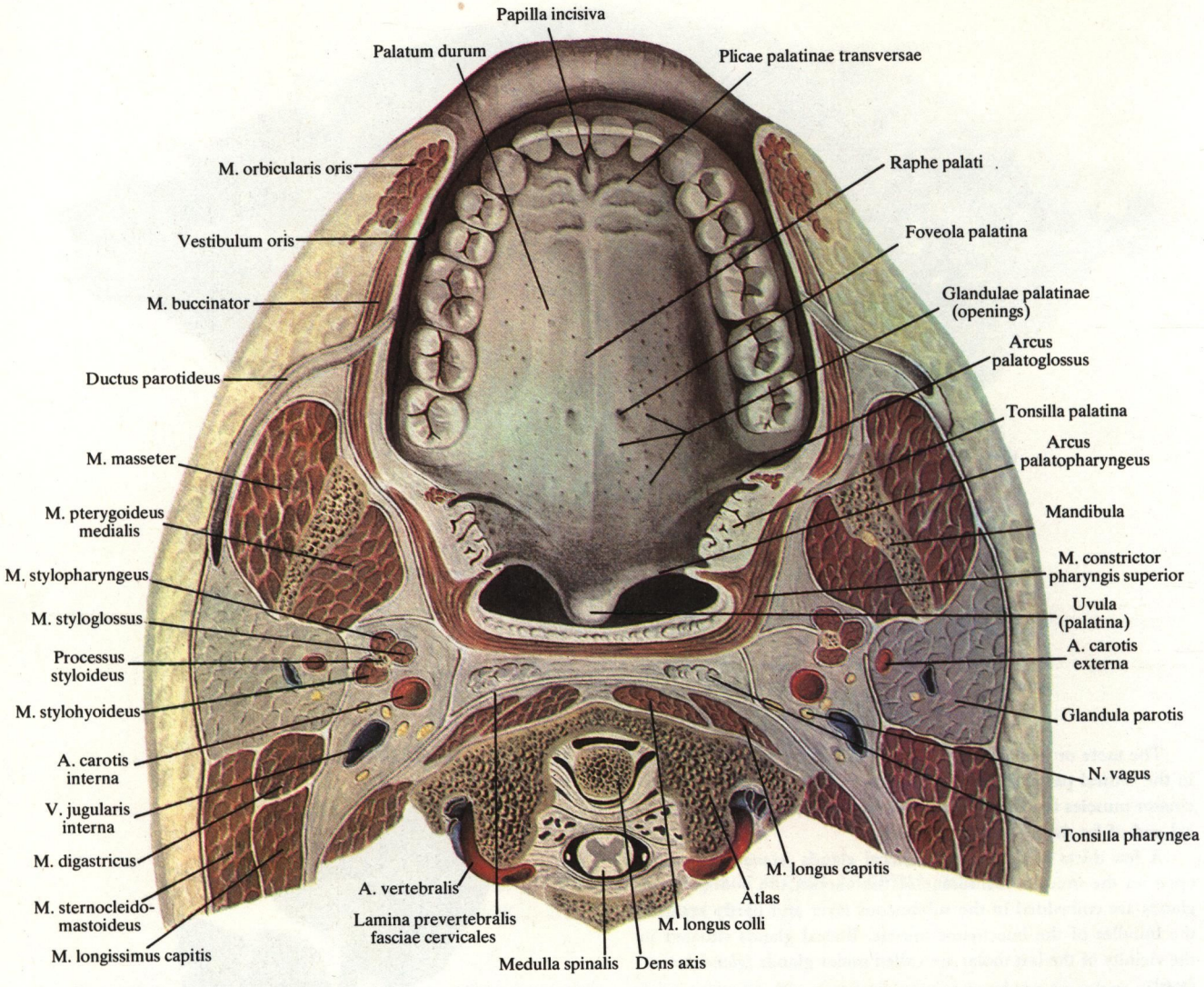

405. *Cavity of mouth: hard and soft palate (palatum durum et palatum molle);* inferior aspect ($^5/_6$).

(Horizontal section of the head and neck through the level of the first cervical vertebra.)

the maxilla and the horizontal plates of the palatine bones. The posterior part of the palate, the **soft palate** *(palatum molle)* is mainly formed by muscles, aponeurosis, and glands.

The mucous membrane fitting closely to the hard palate is smooth and passes over to the gums anteriorly and laterally and to the soft palate, its uvula, and the palatoglossal and palatopharyngeal arches posteriorly. On the midline it bears a narrow whitish streak called the **palatine raphe** *(raphe palati)*. At the anterior end of the raphe close to the medial incisors is the **incisive papilla** *(papilla incisiva)* which corresponds to the **incisive canal** *(canalis incisivus)*.

One or several more or less pronounced **transverse palatine folds** *(plicae palatinae transversae)* arise from the raphe. The mucous membrane is thinner in the region of the raphe than on the periphery. A thin layer of mucous **palatine glands** *(glandulae palatinae)* lies between the mucous membrane and the periosteum (Fig. 406). They form two elongated clusters to fill the depression between the hard palate and the alveolar process of the maxilla.

The layer of glands is thinner in front but thickens to the back where it is continuous with the layer of glands of the soft palate.

The **soft palate** *(palatum molle)* is mostly formed by muscles. An anterior horizontal part, which is a continuation of the hard palate,

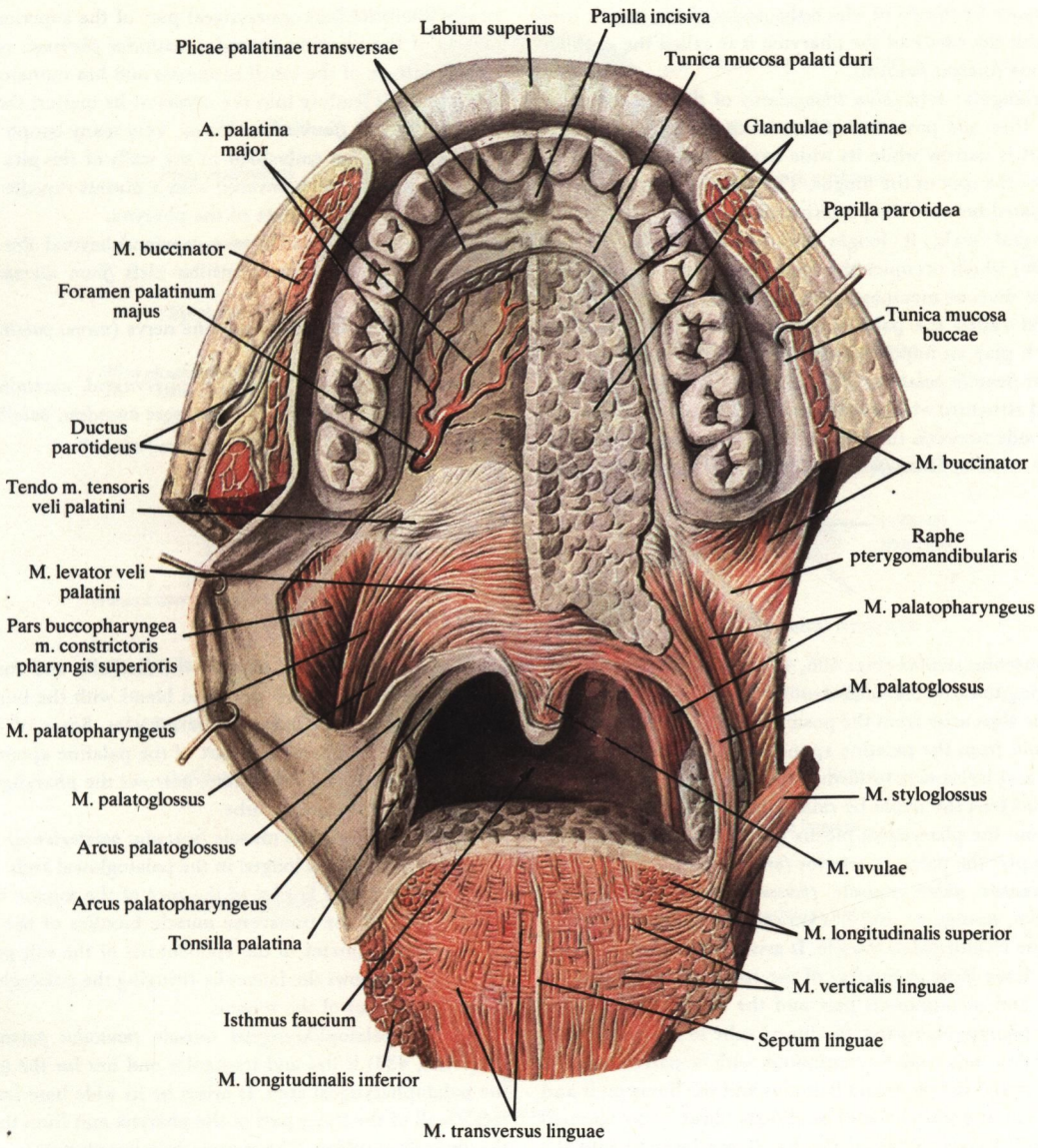

406. *Cavity of mouth: the palatine glands (glandulae palatinae) and muscles of the palate and fauces (musculi palatini et faucium)* ($^1/_1$).

(Large part of the palatine mucous membrane and the glands are removed on the right.)

and a posterior part, which stretches obliquely to the back and downwards, are distinguished. The posterior part is called the **velum palatinum** and together with the root of the tongue forms the boundary of the **oropharyngeal isthmus** *(isthmus faucium)*. The velum palatinum projects on the midline to form a small conic **uvula** on whose anterior surface the continuation of the palatine raphe is visible.

On each side the velum palatinum is continuous with two arches. One of them stretches to the root of the tongue and is called the **palatoglossal arch** *(arcus palatoglossus)* (Fig. 403), the other is continuous with the mucous membrane of the lateral wall of the pharynx and is known as the **palatopharyngeal arch** *(arcus palatopharyngeus)*.

Between the palatine arches and the soft palate and root of the

tongue is a space by means of which the cavity of the mouth communicates with the cavity of the pharynx; it is called the **oropharyngeal isthmus** *(isthmus faucium)*.

A thin **triangular fold** *(plica triangularis)* of the mucous membrane arises from the posterior surface of the palatoglossal arch. Its upper part is narrow while its wide base is attached to the lateral border of the root of the tongue. The **tonsillar fossa** *(fossa tonsillaris)* is situated between the posterior margin of the fold and the palatopharyngeal arch; it lodges the **tonsil** *(tonsilla palatina)* (Figs 403, 406) which occupies the fossa completely in adults.

Under the mucous membrane the soft palate contains an aponeurotic sheet called the palatine aponeurosis, as well as some muscles which play an important role in the act of swallowing.

The **tonsil** *(tonsilla palatina)* (Figs 403, 406, 407) is a paired almond-shaped structure which varies in size. The tonsils are situated on either side between the palatoglossal and palatopharyngeal arches, in the tonsillar fossa *(fossa tonsillaris)*. The tonsil borders laterally upon the buccopharyngeal part of the superior constrictor muscle of the pharynx *(musculus constrictor pharyngis superior)*. The medial surface of the tonsil is uneven and has numerous round or oval openings leading into the crypts of its matter; they are called the **tonsillar pits** *(fossulae tonsillares)*. Very many lymph nodules *(noduli lymphatici)* are embedded in the walls of the pits. The lateral surface of the tonsil is covered with a fibrous capsule which is attached to the fibrous plate of the pharynx.

Normally, the tonsil does not extend beyond the fossa and a free space called the **intratonsillar cleft** *(fossa supratonsillaris)* remains over it.

Innervation: the lesser palatine nerve (*nervus palatinus medius* s. *minoris*).

Blood supply: the ascending pharyngeal, ascending palatine, and tonsillar arteries *(arteriae pharyngea ascendens, palatina ascendens, ramus tonsillaris arteriae facialis)*.

THE MUSCLES OF THE PALATE AND FAUCES

1. The **musculus uvulae** (Figs 406, 433) consists of two muscle slips converging towards the midline of the uvula lending it a conical shape. The slips arise from the posterior nasal spine *(spina nasalis posterior)* and from the palatine aponeurosis, run to the midline of the uvula and intertwine to form the raphe.

Action: shortens the uvula by raising it.

Innervation: the pharyngeal plexus *(plexus pharyngeus)*.

Blood supply: the palatine arteries *(arteriae palatinae)*.

2. The **tensor palati muscle** *(musculus tensor veli palatini)* (Fig. 406) is flat, triangular, and lies between the medial pterygoid muscle and the levator palati muscle. It arises by a wide base from the scaphoid fossa *(fossa scaphoidea)* of the sphenoid bone, and the cartilaginous and membranous part and the margin of the bony groove of the pharyngotympanic (auditory) tube to the spine of the sphenoid. It descends and is continuous with a narrow tendon which curves round the pterygoid hamulus and the bursa on it and then spreads out as a wide band of tendinous fibres in the aponeurosis of the soft palate. Some of the bands are inserted into the posterior border of the horizontal part of the palatine bone where they blend partly with the bands of the contralateral muscle.

Action: stretches the anterior part of the soft palate and the pharyngeal part of the pharyngotympanic tube.

Innervation: the nerve to the tensor palati muscle *(nervus tensoris veli palatini)*.

Blood supply: the palatine arteries *(arteriae palatinae)*.

3. The **levator palati muscle** *(musculus levator veli palatini)* (Figs 406, 433) is flat and lies to the back of the tensor palati muscle. It arises from the inferior surface of the petrous part of the temporal bone to the front of the external opening of the carotid canal and from the inferomedial surface of the cartilaginous part of the pharyngotympanic tube.

The bundles stretch downwards, medially and forwards and, expanding, enter the soft palate to blend with the bundles of the contralateral muscle and of other muscles. Some of the bundles are inserted into the middle part of the palatine aponeurosis.

Action: raises the soft palate, narrows the pharyngeal opening of the pharyngotympanic tube.

4. The **palatoglossus muscle** *(musculus palatoglossus)* (Fig. 406) is narrow and flat and is lodged in the palatoglossal arch. It takes origin from the lateral border of the root of the tongue to be as if a continuation of the transverse muscle bundles of the tongue, ascends, and terminates in the aponeurosis of the soft palate.

Action: narrows the fauces by bringing the palatoglossal arches closer to the root of the tongue.

5. The **palatopharyngeus muscle** *(musculus palatopharyngeus)* (Figs 406, 433) is flat and triangular and lies for the most part in the palatopharyngeal arch. It arises by its wide base from the posterior wall of the lower part of the pharynx and from the lamina of the thyroid cartilage. The muscle bundles stretch to the midline and upwards and enter the sides of the soft palate and blend with its aponeurosis. Some of the bundles are inserted into the pterygoid hamulus, others are inserted into the inferior border of the medial plate of the cartilaginous part of the pharyngotympanic tube to form the **salpingopharyngeus muscle** *(musculus salpingopharyngeus)*.

Action: brings the palatopharyngeal arches close to one another and pulls the lower part of the pharynx and the larynx upwards.

Innervation: all three (3, 4, 5) muscles are innervated by the pharyngeal plexus *(plexus pharyngeus)*

Blood supply: all three muscles are supplied by the palatine arteries *(arteriae palatinae)*.

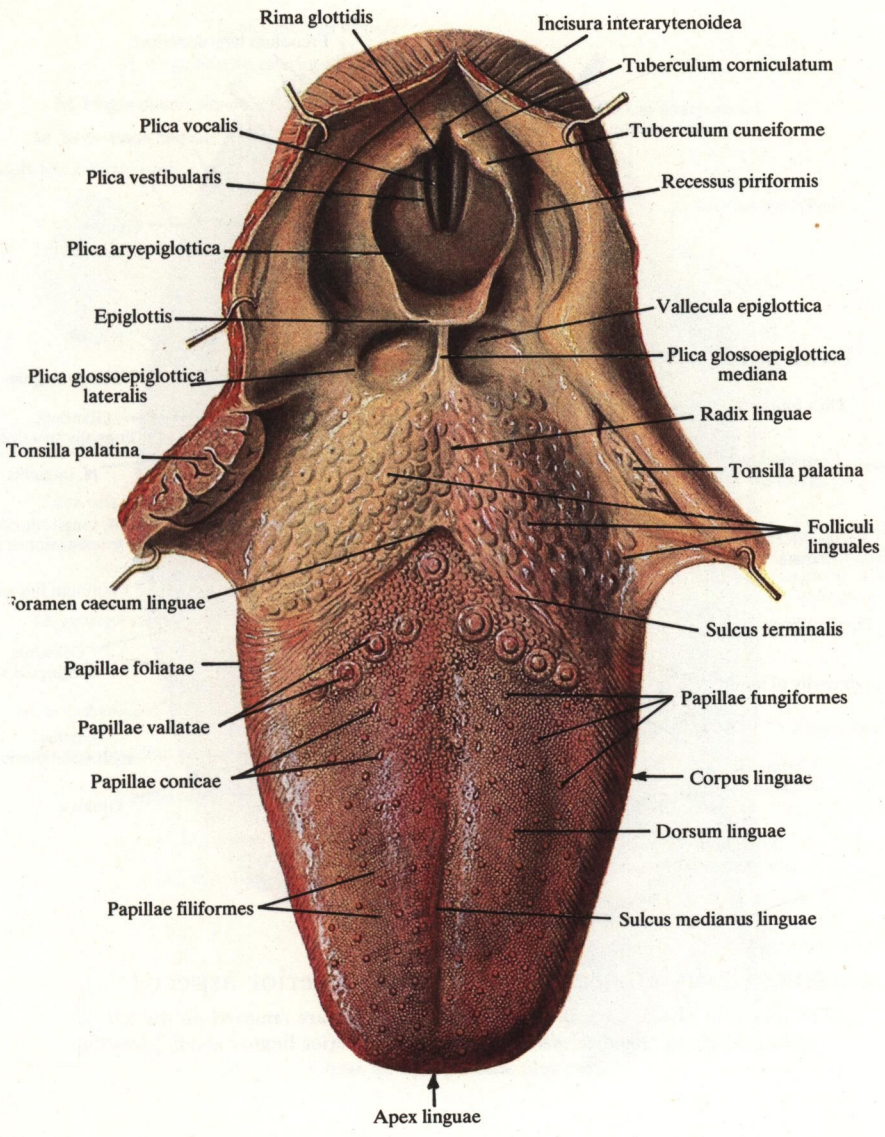

407. *Tongue (lingua);* superior aspect ($^1/_1$).

[Mucous membrane of dorsum of tongue *(tunica mucosa dorsi linguae).*]

THE TONGUE

The **tongue** (*lingua* s. *glossa*) (Figs 403, 406–413) is a muscular organ covered with mucous membrane on the superior surface, sides, and partly on the inferior surface.

Two parts are distinguished in the tongue: an anterior, free part, or the body of the tongue *(corpus linguae)*, and a posterior part, or the root of the tongue *(radix linguae)*.

The **body of the tongue** *(corpus linguae)* terminates in front by a flat rounded **tip of the tongue** *(apex linguae)*; posteriorly the body is separated from the root by the **sulcus terminalis.**

The sulcus terminalis consists of two parts which meet on the midline of the tongue at an obtuse angle opened to the front. At the apex of this angle is the **foramen caecum of the tongue** *(for-*

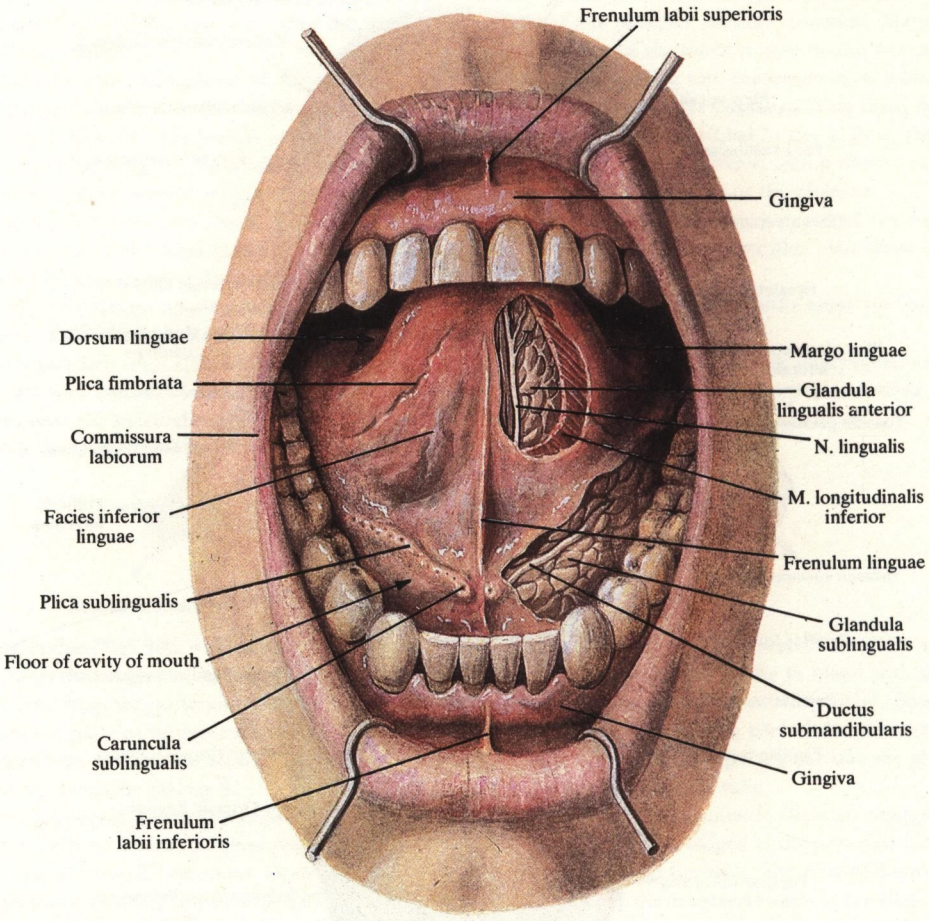

408. *Cavity of mouth (cavum oris);* anterior aspect ($^1/_1$).

[The tongue is raised; areas of the mucous membrane are removed on the left; the sublingual gland *(glandula sublingualis)* and the anterior lingual gland *(glandula lingualis anterior)* can be seen.]

amen cecum linguae) marking the closed thyroglossal duct *(ductus thyroglossus)*.

The superior, dorsal surface is called the **dorsum of the tongue** *(dorsum linguae)* and is convex longitudinally and transversely. A longitudinal **median sulcus of the tongue** *(sulcus medianus linguae)* divides the body of the tongue into a right and a left part. Corresponding to this sulcus there is a connective-tissue plate, the **septum of the tongue** *(septum linguae)*, within the tongue. The body of the tongue is bounded on each side by the **margin of the tongue** *(margo linguae)*.

The **inferior surface of the tongue** *(facies inferior linguae)* is free only in the anterior part. Its mucous membrane is smooth and has two **fimbriated folds** *(plicae fimbriatae)* which converge anteriorly. A fold of the mucous membrane passes sagittally from the inferior surface of the tongue to the gums; this is the **frenulum of the tongue** *(frenulum linguae)* (Fig. 408). On either side of it, on the floor of the cavity of the mouth, is a small round elevation called the **sublingual papilla** *(caruncula sublingualis)* (Fig. 408) in which the ducts of the salivary submandibular and sublingual glands open: the submandibular duct *(ductus submandibularis)* and the principal sublingual duct *(ductus sublingualis major)*.

Posteriorly and laterally of the sublingual papilla the mucous membrane covers the sublingual gland and forms a longitudinal **sublingual fold** *(plica sublingualis)* (Fig. 408); the smaller sublingual ducts *(ductus sublinguales minores)* open on this fold.

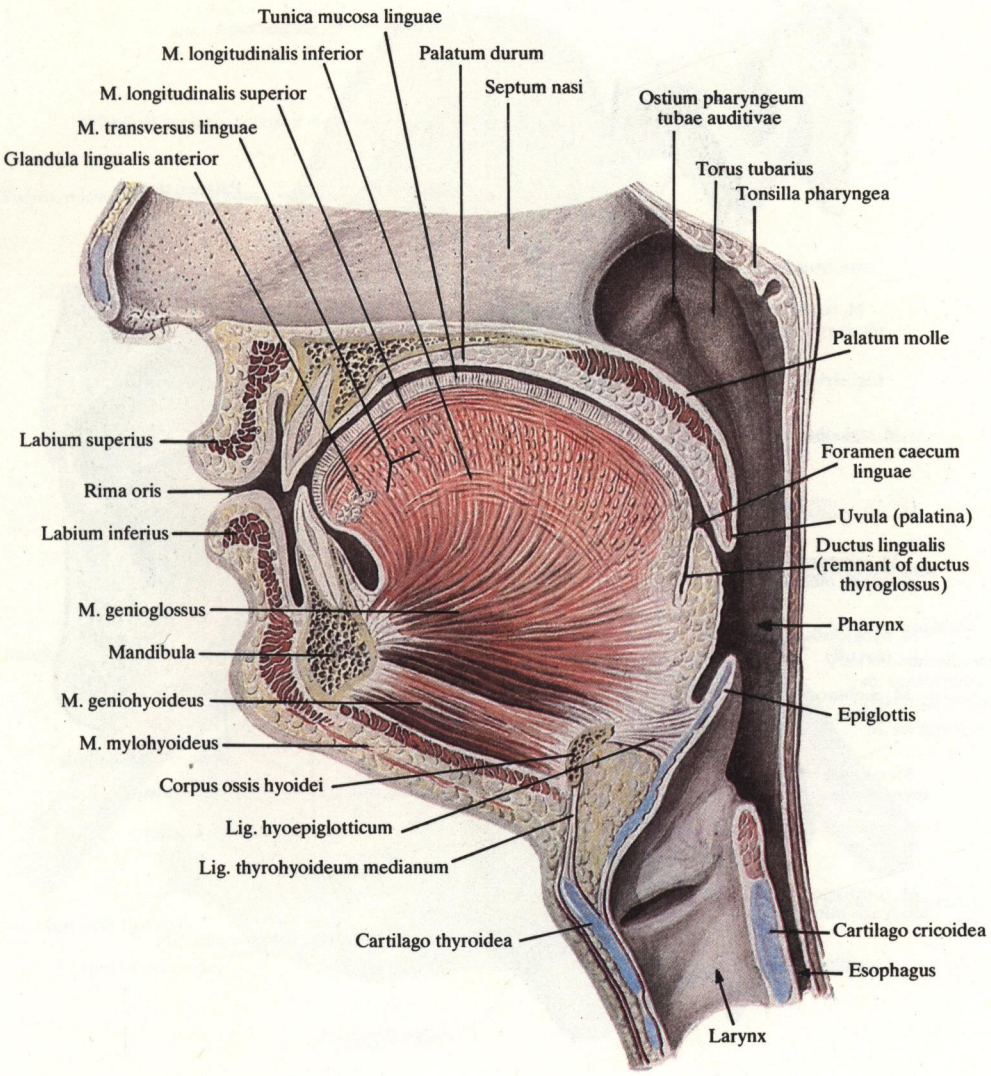

409. ***Vestibule of mouth (vestibulum oris) and cavity of mouth (cavum oris)*** ($^3/_4$).

(Sagittal section to the left of the septum of the nose.)

THE MUSCLES OF THE TONGUE

The **muscles of the tongue** *(musculi linguae)* comprise two groups: the muscles that arise from the bones and then interlace in the body of the tongue (skeletal, extrinsic muscles), and the muscles proper of the tongue (intrinsic muscles).

THE SKELETAL (EXTRINSIC) MUSCLES OF THE TONGUE

1. The **styloglossus muscle** *(musculus styloglossus)* (Figs 410, 411, 431) arises from the styloid process and the stylohyoid ligament, passes obliquely downwards, anteriorly, and medially between the stylohyoid muscle and the pharynx, and adjoins the lateral surface of the root of the tongue and the lateral surface of the hyoglossus muscle. Its thicker upper bundle runs along the lateral

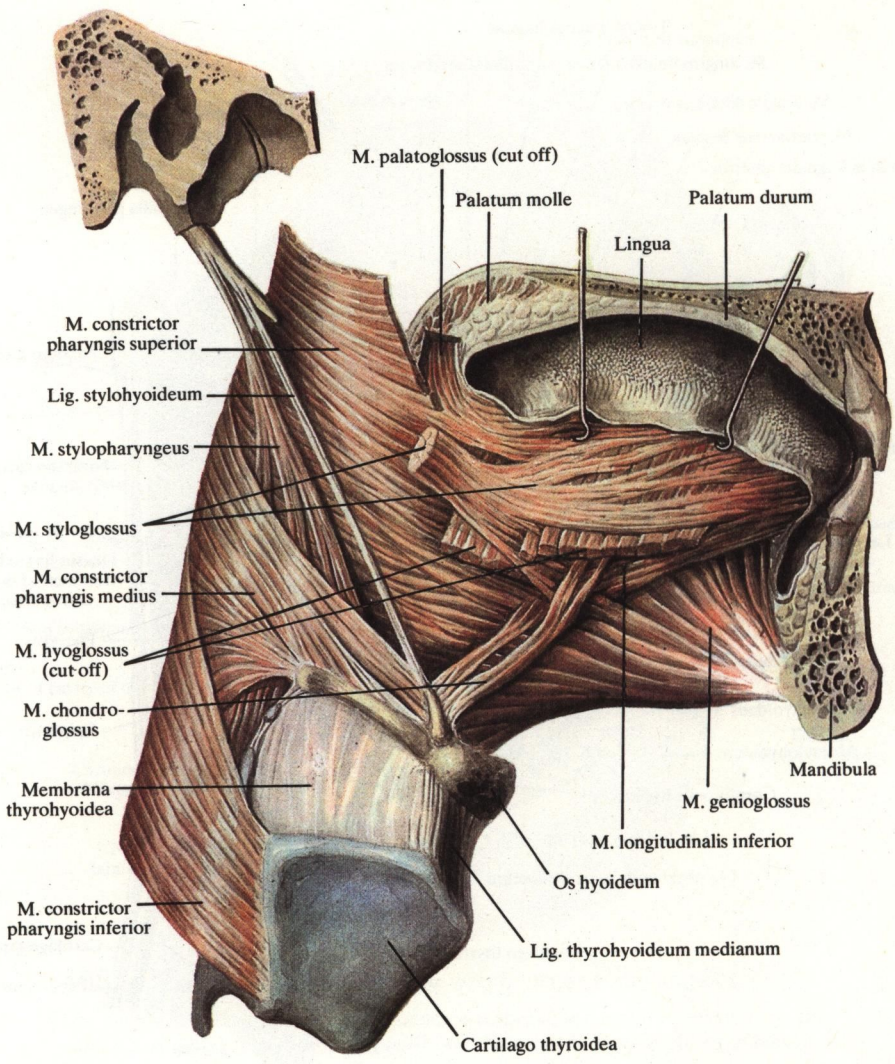

410. *Muscles of tongue (musculi linguae), right side;* lateral aspect ($^1/_1$).

margin of the tongue to its tip; the thinner lower bundle penetrates the hyoglossus muscle and passes downwards at the posterior part of the tongue to interlace with the tendinous bands of the contralateral muscle.

Action: pulls the tongue, its root in particular, upwards and backwards.

2. The **hyoglossus muscle** *(musculus hyoglossus)* (Figs 411, 431) is flat and quadrangular and is situated laterally of the genioglossus muscle. It arises from the superior border of the body and the greater horn of the hyoid bone. Its fibres pass upwards and anteriorly towards the lateral margins of the root and body of the tongue where they run between the styloglossus and inferior longitudinal muscles and reach the tip of the tongue.

Action: pulls the tongue backwards and downwards.

3. The **genioglossus muscle** *(musculus genioglossus)* (Figs 409–411) lies to both sides of the septum of the tongue. On arising from the spina mentalis (genial tubercle) of the mandible its fibres radiate towards the mucous membrane of the tongue. The lower fibres passing above the geniohyoid muscle are inserted into the body of the hyoid bone and the epiglottis.

Action: pulls the tongue forwards and downwards.

4. The **chondroglossus muscle** *(musculus chondroglossus)* arises by a small muscular slip from the lesser horn of the hyoid bone and is interlaced into the dorsum of the tongue.

Action: pulls the tongue backwards and downwards.

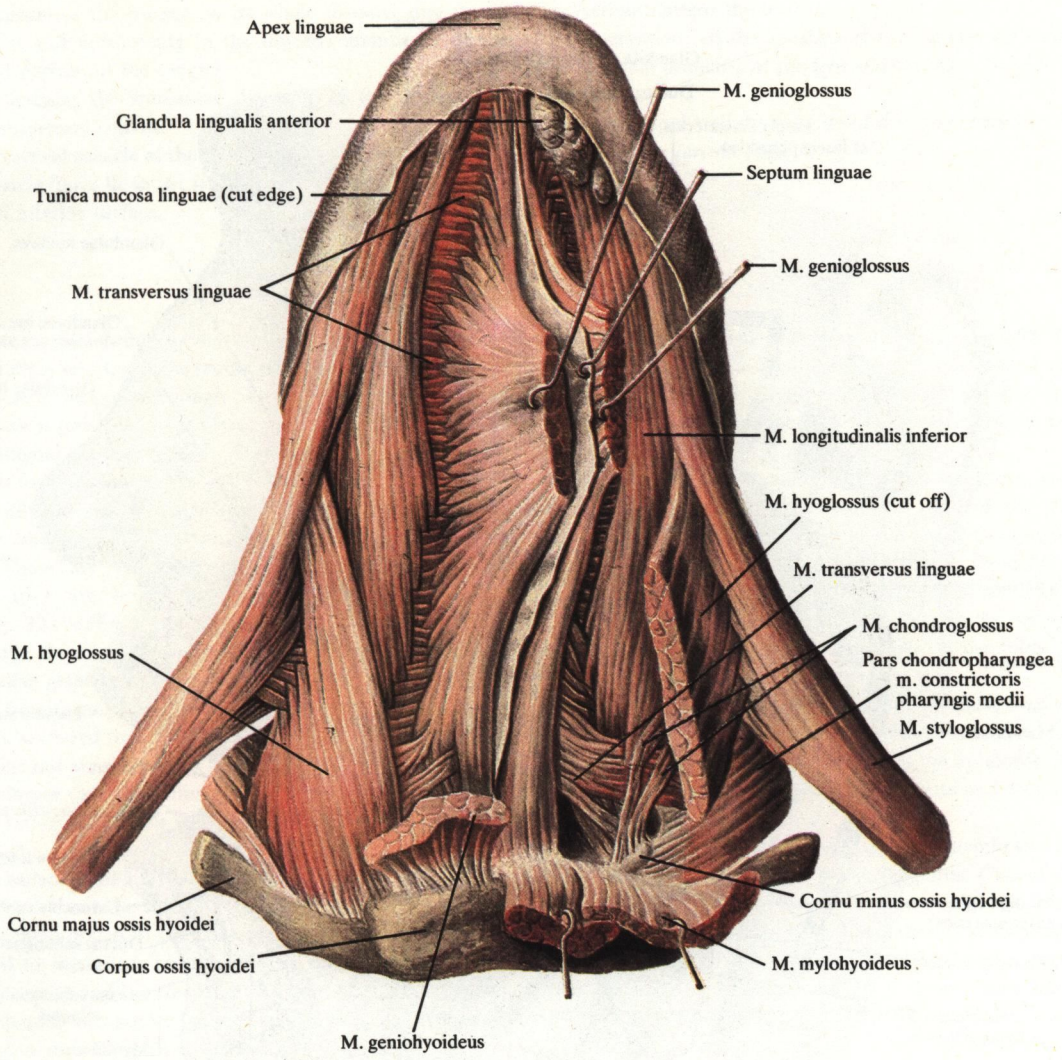

411. *Muscles of tongue;* inferior aspect ($^1/_1$).

THE INTRINSIC MUSCLES OF THE TONGUE

1. The **inferior longitudinal muscle of the tongue** *(musculus longitudinalis inferior)* (Figs 409, 411) is long and narrow and lies in the tongue lateral of the genioglossus muscle. It arises from the mucous membrane of the root of the tongue and passes directly to the front to the tip of the tongue on whose inferior surface it terminates. It lies first between the hyoglossus and genioglossus muscles and then between the styloglossus and genioglossus muscles.

Action: shortens the tongue.

2. The **superior longitudinal muscle of the tongue** *(musculus longitudinalis superior)* (Fig. 409) arises by three slips: the medial slip takes origin from the anterior surface of the epiglottis and the glosso-epiglottic fold *(plica glossoepiglottica mediana)*; the two lateral slips arise from the lesser horns of the hyoid bone. The three slips converge and pass immediately under the mucous membrane along the whole dorsum of the tongue to its tip, interlacing with one another.

Action: bends the tongue, shortening it and raising its tip.

3. The **transverse muscle of the tongue** *(musculus transversus linguae)* (Figs 406, 411) lies along the whole length of the tongue. It consists of separate transversely directed muscle fibres arising

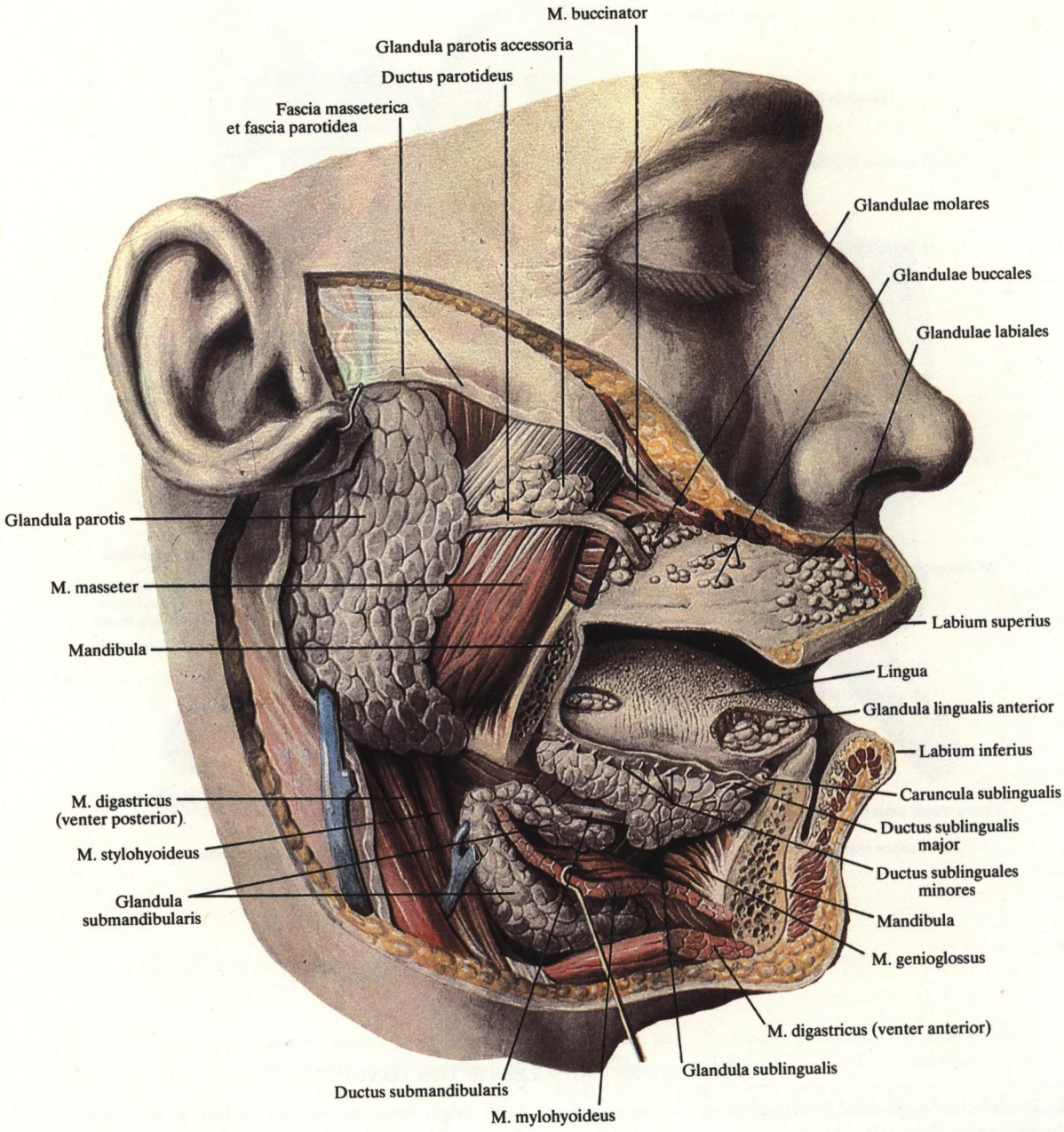

412. *Glands of vestibule and cavity of mouth; right side;* lateral aspect ($^3/_4$).

from the septum of the tongue on its whole distance and partly penetrating it and terminating in the mucous membrane of the margins and dorsum of the tongue.

Action: reduces the transverse diameter of the tongue and makes it transversely convex.

4. The **vertical muscle of the tongue** *(musculus verticalis linguae)*. Its short muscle fibres lie in the free part of the tongue between its dorsum and inferior surface.

Action: flattens the tongue.

Innervation: all the muscles of the tongue are innervated by the terminal branches of the hypoglossal nerve *(rami linguales nervi hypoglossi)*.

Blood supply: all the muscles of the tongue are supplied by the lingual artery *(arteria lingualis)*.

THE MUCOUS MEMBRANE OF THE TONGUE

The **mucous membrane of the tongue** *(tunica mucosa linguae)* (Figs 407, 408) is smooth in the region of the root, inferior surface of the body and the tip, and rough on the dorsum of the tongue. The roughness is produced by the large number of small elevations called the lingual papillae *(papillae linguales)* (Fig. 407) which are divided into four groups.

1. The **filiform papillae** *(papillae filiformes)* occur on the whole body of the tongue and lend its mucous membrane a velvety appearance. These are structures composed of a conical body on whose apex are brush-shaped appendages of epithelium (Fig. 413 A). The filiform papillae are most pronounced in the middle of the dorsum of the tongue and in the vicinity of the vallate papillae *(papillae vallatae)*.

2. The **fungiform papillae** *(papillae fungiformes)*, 150 to 200 in number, are scattered mainly on the dorsum of the tongue nearer to its margins but are rarer in its median parts. They are cone-like projections larger than the filiform papillae and are therefore well detectable among them. On the margins of the tongue they are very flattened.

3. The **vallate papillae** *(papillae vallatae)* are the largest but are hardly elevated above the surface. There are from 7 to 11 of them arranged at the junction of the body with the root, to the front of and parallel to the sulcus terminalis. The central papilla is surrounded by a ridge and is immediately in front of the foramen caecum. Each papilla is composed of a small cylindrical elevation surrounded by a circular groove around which is a ridge of the mucous membrane.

4. The **folia linguae** *(papillae foliatae)* are arranged on the lateral parts (margins) of the tongue. They consist of 5 to 8 folds which are separated by grooves; the folds run almost vertically in front of the palatoglossal arch. The folia linguae differ in size and are pronounced best in the posterior parts of the tongue.

Very many lymphatic **lingual follicles** *(folliculi linguales)* of various size are arranged under the epithelium in the region of the root of the tongue to the epiglottis. The aggregation of these follicles is called the **lingual tonsil** *(tonsilla lingualis)* (Fig. 407).

The **lingual glands** *(glandulae linguales)* (Figs 409, 412, 413 A, 413 B) are grouped into mucous, serous, and mixed glands. The serous glands are in the region of the vallate papillae and the folia linguae. The following glands are distinguished in the mucous and mixed groups.

(a) The **anterior lingual gland** *(glandula lingualis anterior)* is an elongated structure situated on either side of the genioglossus muscle near to and to the back of the tip of the tongue. Its duct opens on the inferior surface of the tongue along the fimbriated fold. Besides, these glands may be arranged in small groups in the posterior part of the margin of the tongue in the styloglossus and palatoglossus muscles. Their ducts open in the folds of the folia linguae.

(b) The **glands of the lingual tonsil** *(glandulae tonsillae lingualis)* form a 4–8-mm thick layer under the mucous membrane. They occupy the region of the lingual tonsil to the epiglottis. Their ducts open in the grooves surrounding the follicles and even in the pit in the middle of the follicle.

Three folds form where the mucous membrane passes over from the root of the tongue to the epiglottis. One of them is unpaired and lies centrally; this is the **glosso-epiglottic fold** *(plica glossoepiglottica mediana)* (Fig. 407). The paired fold stretches to the lateral border of the epiglottis and is called the **pharyngo-epiglottic fold** *(plica glossoepiglottica lateralis)*. Between these folds on each side is a depression called the **vallecula epiglottica**.

In the submucosa of the tongue are embedded a large amount of loose connective tissue and tendinous bands of the intrinsic muscles of the tongue, which form the **aponeurosis of the tongue** *(aponeurosis linguae)* in the aggregate.

Vessels and nerves pass through the tongue.

Innervation: the anterior two-thirds are innervated by the lingual nerve *(nervus lingualis)* and chorda tympani; the posterior one-third of the tongue is innervated by the glossopharyngeal nerve *(nervus glossopharyngeus)* and the superior laryngeal nerve *(nervus laryngeus superior)*.

Blood supply: the lingual artery *(arteria lingualis)*.

THE SALIVARY GLANDS OF THE CAVITY OF THE MOUTH

The **salivary glands** *(glandulae oris)* secrete saliva, hence their name *(glandulae salivales)*. Three of them are quite large paired organs: (1) the parotid gland *(glandula parotis)*; (2) the submandibular gland *(glandula submandibularis)*; (3) the sublingual gland *(glandula sublingualis)*.

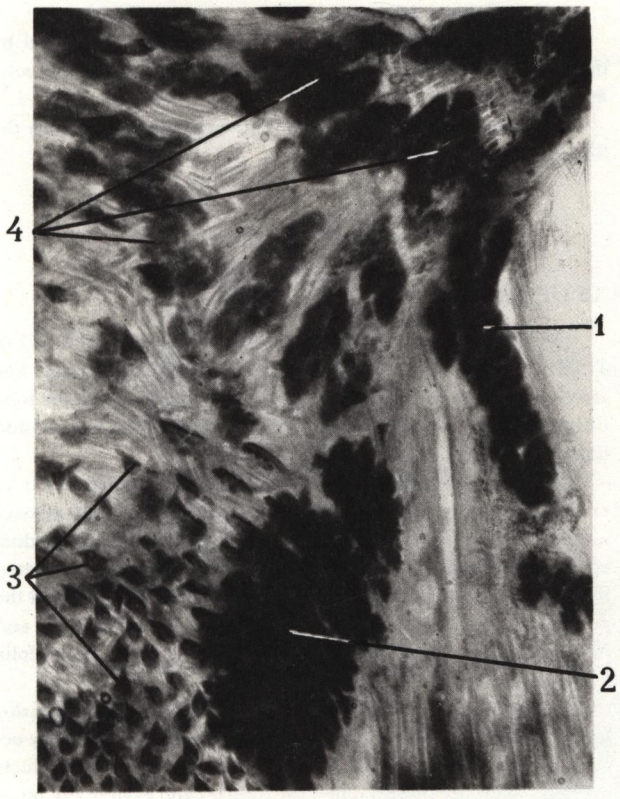

413A. *Glands of tongue* (specimens prepared by Ya. Sinelnikov.) (Photomicrograph.)

(Area of totally stained mucous membrane of the root of the tongue.)

1—glands in the region of the folia linguae
2—glands in the region of the vallate papillae
3—filiform papillae
4—glands in the region of the root of the tongue

413B. *Glands of tongue.* (Photomicrograph.)

(Isolated glands of the region of the root from a totally stained mucous membrane of the tongue.)

THE PAROTID GLAND

The **parotid gland** *(glandula parotis)* (Figs 405, 412) has the shape of an irregular triangle and is situated on the lateral surface of the ramus of the mandible and the posterior border of the masseter muscle *(musculus masseter)*. Inferiorly it may come in contact with the submandibular gland. Its deeply situated part is in relation with the styloid process, the stylohyoid and styloglossus muscles as well as with the internal carotid artery and the internal jugular vein. The gland is enclosed in the **parotid fascia** *(fascia parotidea)* which gives off processes penetrating between the lobules of the gland.

The **parotid duct** *(ductus parotideus)* emerges from the upper part of the anterior border of the gland and runs almost horizontally, parallel to the zygomatic arch, on the lateral surface of the masseter muscle; on reaching the anterior border of the muscle the duct passes through the buccal pad of fat *(corpus adiposum buccae)*, pierces the buccinator muscle, and opens in the vestibule of the mouth at the level of the upper second molar tooth in the parotid papilla *(papilla parotidea)* on the mucous membrane of the cheek. An **accessory parotid gland** *(glandula parotis accessoria)* varying in shape is situated along the length of the parotid duct (Fig. 412). The parotid gland is penetrated by the branches of the external carotid artery, the posterior facial vein, and small branches of the facial nerve.

Innervation: parotid branches of the auriculotemporal nerve *(rami parotidei nervi auriculotemporalis) (ganglion oticum)*; nerves attendant to the superficial temporal artery.

Blood supply: parotid branches of the superficial temporal and maxillary arteries (*rami parotidei arteriae temporalis superficialis* et *maxillaris*).

THE SUBMANDIBULAR GLAND

The **submandibular gland** *(glandula submandibularis)* (Figs 412, 414) is situated in the submaxillary triangle *(trigonum submandibulare)* in a fascial sheath formed by the superficial layer of the deep cervical fascia.

The superior surface of the gland comes into relation with the mylohyoid muscle, then the gland curves round the posterior border of the muscle to lie on its anterior surface and touches the posterolateral border of the sublingual gland. Posteriorly the gland reaches the parotid gland and the medial pterygoid muscle. The **submandibular duct** *(ductus submandibularis)* passes on the medial surface of the sublingual gland forward and upward to open on the sublingual papilla *(caruncula sublingualis)* (Fig. 408).

Innervation: the chorda tympani, submandibular ganglion *(ganglion submandibulare)*, and nerves attendant to the facial artery *(arteria facialis)*.

Blood supply: the facial and lingual arteries (*arteriae facialis* et *lingualis*).

THE SUBLINGUAL GLAND

The **sublingual gland** *(glandula sublingualis)* (Figs 408, 412, 414) is situated immediately below the mucous membrane of the floor of the cavity of the mouth on the mylohyoid muscle *(musculus mylohyoideus)* lateral to the geniohyoid muscle *(musculus geniohyoideus)*, the genioglossus muscle *(musculus genioglossus)*, and the hyoglossus muscle *(musculus hyoglossus)*. The anterior end of the gland is in relation with the medial surface of the body of the mandible, the posterior end—with the submandibular gland. Numerous short **smaller sublingual ducts** *(ductus sublinguales minores)* open along the sublingual fold *(plica sublingualis)*. Besides these small ducts, there is sometimes a **principal sublingual duct** *(ductus sublingualis major)*; it stretches on the medial surface of the gland and opens on the sublingual papilla either independently or alongside the submandibular duct.

Innervation: the chorda tympani, submandibular ganglion *(ganglion submandibulare)*, and nerves attendant to the facial artery *(arteria facialis)*.

Blood supply: the sublingual and submental arteries (*arteriae sublingualis* et *submentalis*).

THE TEETH

The **teeth** *(dentes)* (Fig. 415) are securely set in the sockets *(alveoli dentales)* of the maxilla and mandible. The type of articulation between the tooth and the socket is called a **peg-and-socket suture** *(gomphosis)* which is related to fibrous joints *(junctura fibrosa)*.

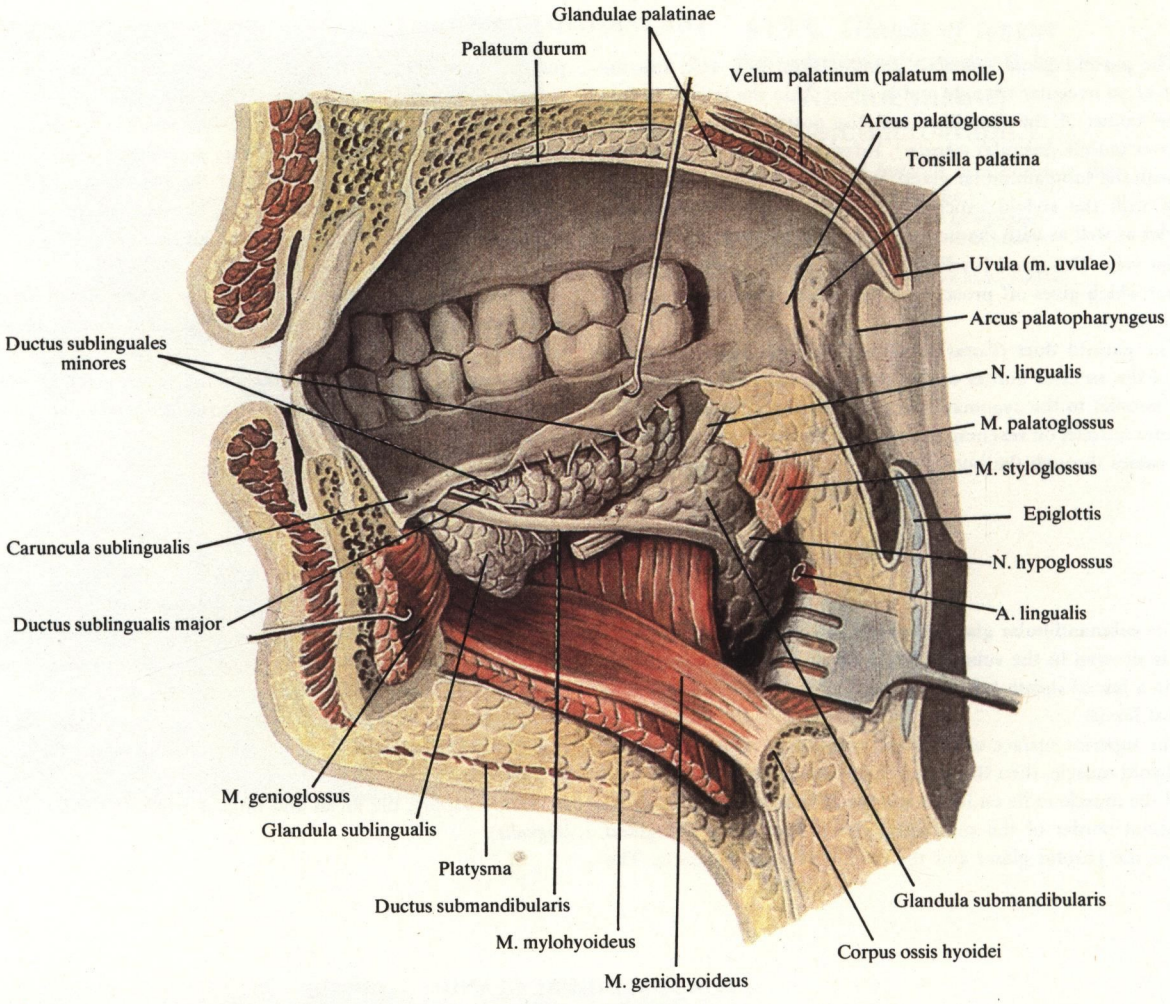

414. *Glands of cavity of mouth, right side;* medial aspect ($^4/_5$).

The teeth of a human erupt in two periods. The deciduous, or milk, teeth *(dentes decidui)* erupt in the first period, the permanent teeth *(dentes permanentes)*, in the second period.

Each tooth has a part projecting from the gum, which is called the **crown of the tooth** *(corona dentis)* (Figs 416, 417), a part embraced by the gum, which is called the **neck of the tooth** (*collum* s. *cervix dentis*), and a part set in the socket of the jaw, which is known as the **root of the tooth** *(radix dentis)*. Some teeth have only one root, others have more.

The bulk of the tooth is composed of **dentine** *(dentinum)*. The dentine of the crown is coated with **enamel** *(enamelum)*, that of the neck and root, with **cement** *(cementum)*.

The root of the tooth is surrounded by the **alveolar periosteum** *(periodontium)* holding the root securely in the socket. Besides, the **gums** *(gingivae)* (the mucous membrane of the cavity of the mouth which covers the alveolar process of the maxilla and the alveolar part of the body of the mandible and is tightly fused with their periosteum as well as with the alveolar periosteum) contribute greatly to the fixation of the teeth.

The crown of the tooth contains the **cavity of the tooth** *(cavum dentis)* which is continuous with a narrow **root canal of the tooth** *(canalis radicis dentis)*. On the **root apex** *(apex radicis dentis)* there is a small **root foramen** *(foramen apicis radicis dentis)* transmitting vessels and nerves into the cavity of the tooth which contains the **pulp of the tooth** *(pulpa dentis)*. The **pulp of the crown** *(pulpa coronale)* and the **pulp of the root** *(pulpa radicularis)* are distinguished.

According to the shape of the crown, the teeth are grouped into **incisor teeth** *(dentes incisivi)*, **canine teeth** *(dentes canini)*, **premo-**

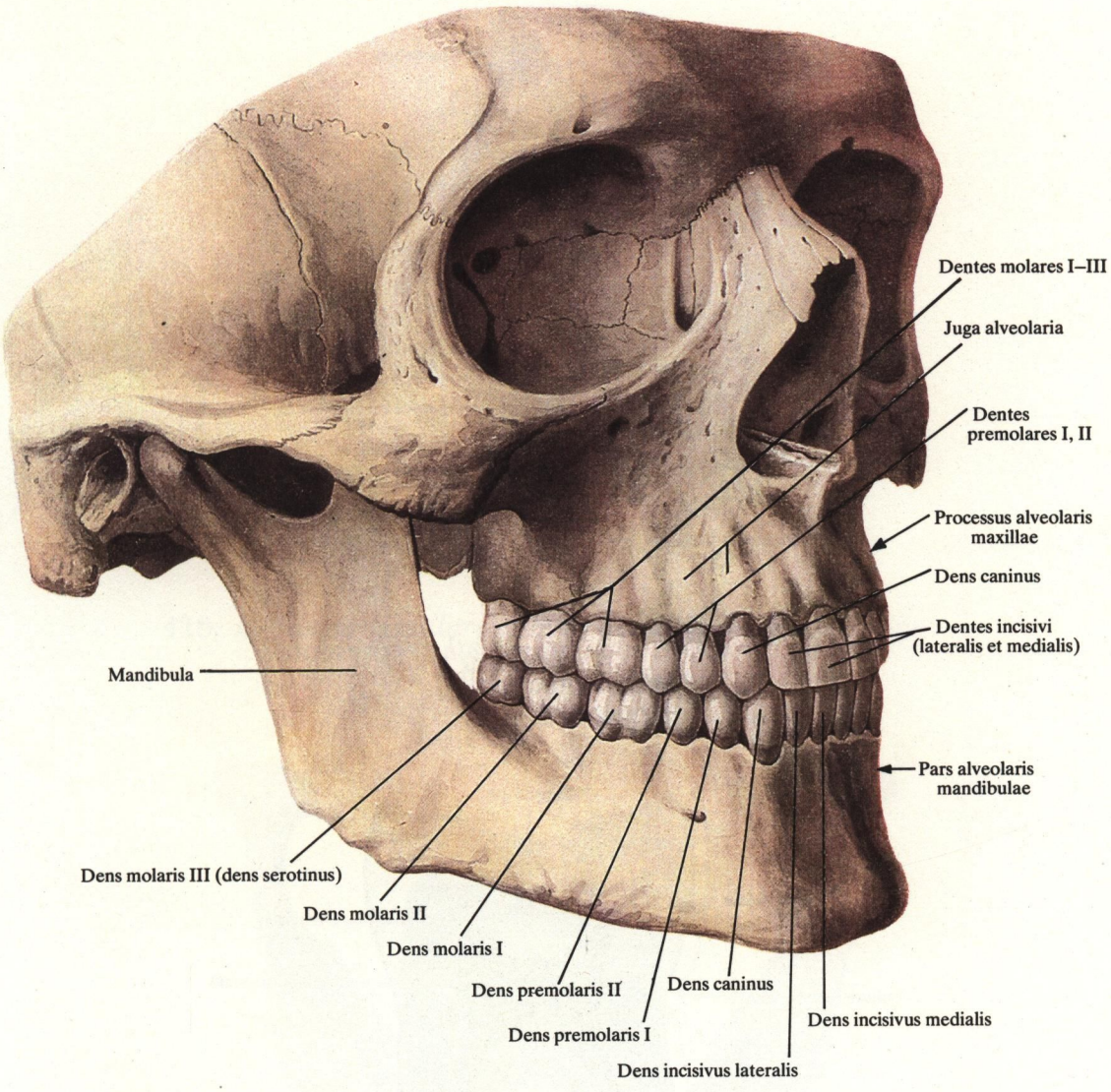

415. *Maxillary and mandibular teeth, permanent (dentes permanentes)* ($^1/_1$).

lar teeth *(dentes premolares)* and **molar teeth** *(dentes molares)*.

The following surfaces are distinguished in the crown of the tooth: a **lingual surface** *(facies lingualis)* facing the tongue; a **vestibular (facial) surface** (*facies vestibularis* s. *facialis)* facing the vestibule of the mouth; an **occlusal surface** *(facies occlusalis)* facing a similar surface of the tooth on the opposite jaw; and two **contiguous surfaces** *(facies contactus)* which are in contact with the adjacent teeth in the same dental arch, and are known as the **mesial surface** *(facies mesialis)* and the **distal surface** *(facies distalis)*.

THE DECIDUOUS TEETH

The **deciduous (milk) teeth** *(dentes decidui)* (Figs 418–420), 20 in number (ten on each jaw), erupt between the ages of 6 months and 2 years. They are smaller than the respective permanent teeth; their crowns are relatively wider and shorter while the roots are

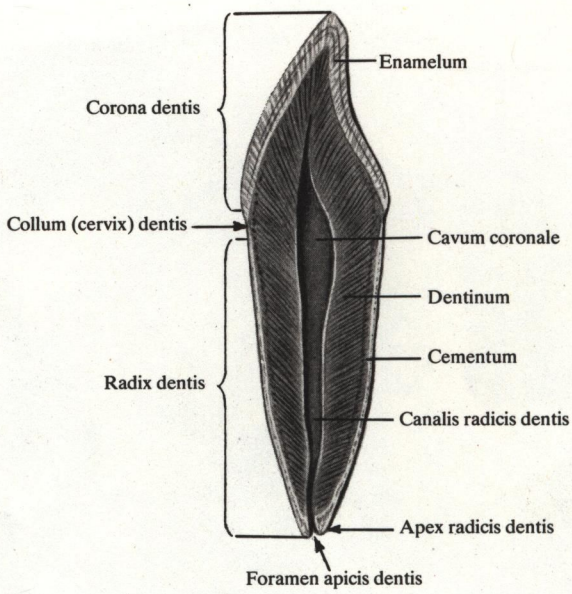

416. *Permanent single-root tooth* (represented semischematically).
(Vertical section.)

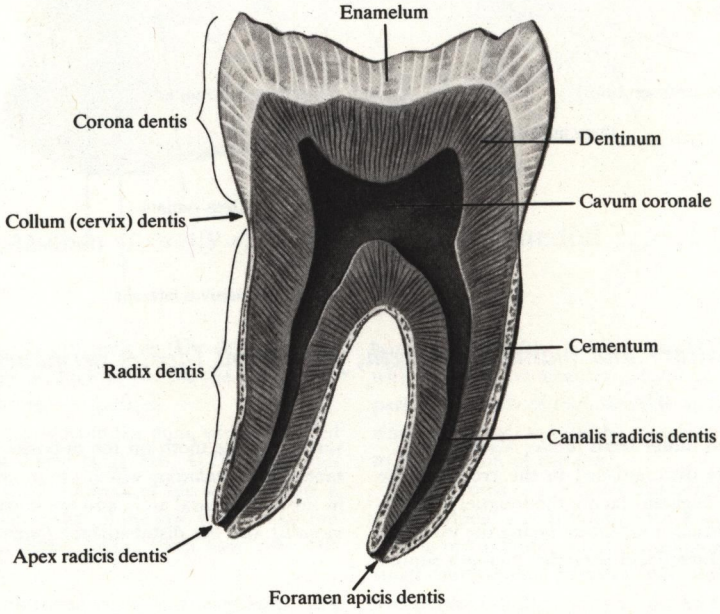

417. *Permanent double-root tooth* (represented semischematically).
(Vertical section.)

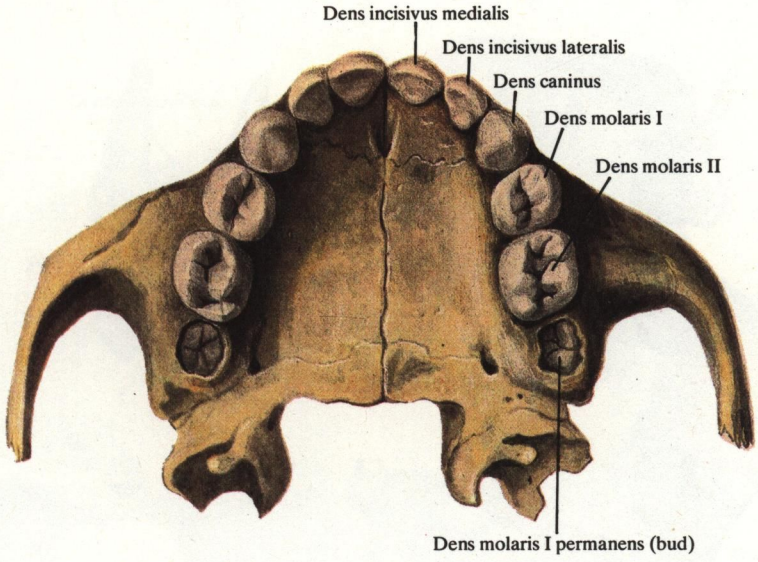

418. *Deciduous maxillary teeth of 4-year-old child;* inferior aspect ($^4/_3$).

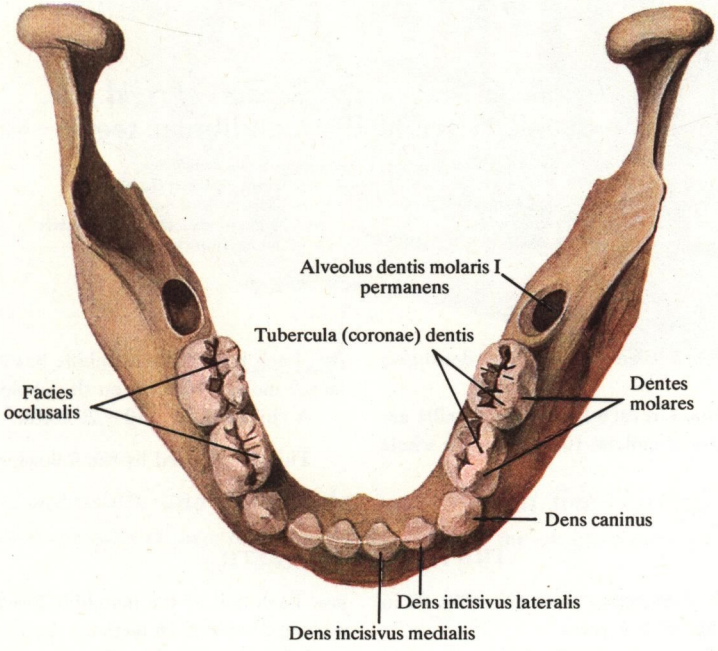

419. *Deciduous mandibular teeth of 4-year-old child;* superior aspect ($^1/_1$).

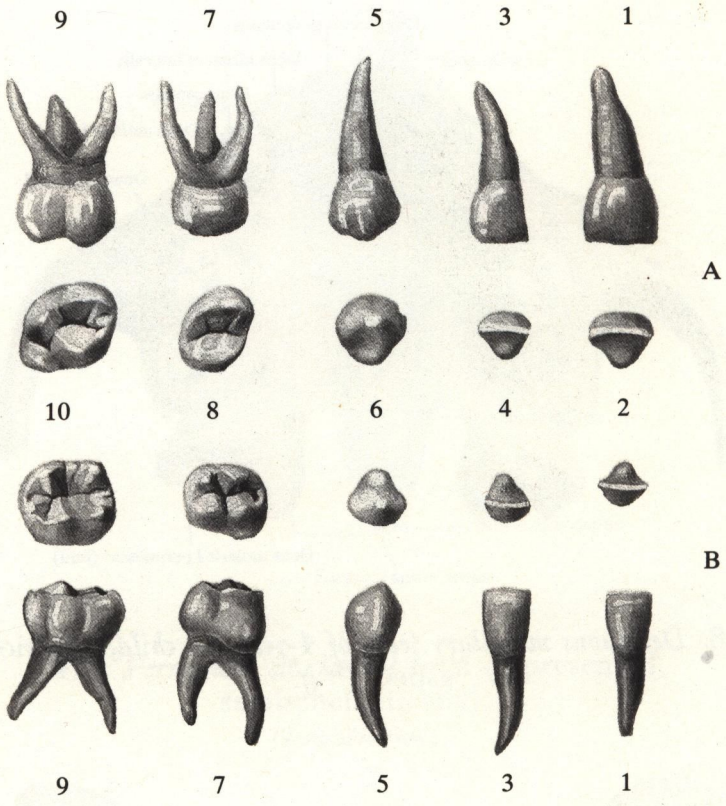

420. *Deciduous teeth (dentes decidui) of right side.* A—maxillary teeth; B—mandibular teeth

1—medial incisor, vestibular (facial) surface
2—medial incisor, cutting edge
3—lateral incisor, vestibular (facial) surface
4—lateral incisor, cutting edge
5—canine tooth, vestibular (facial) surface
6—canine tooth, cutting edge
7—first molar, vestibular (facial) surface
8—first molar, occlusal surface
9—second molar, vestibular (facial) surface
10—second molar, occlusal surface

rather short. There are no premolars among the deciduous teeth.

The deciduous teeth formula. On each half of the maxilla are 2 incisors, 1 canine, 0 premolars, 2 molars; 10 teeth on the whole jaw. Each half of the mandible has 2 incisors, 1 canine, 0 premolars, 2 molars; 10 teeth on the whole jaw.

A child has 10 + 10 = 20 teeth.

This is indicated by the following formula: $\frac{2012|2102}{2012|2102}$.

THE PERMANENT TEETH

The **permanent teeth** *(dentes permanentes)* (Figs 421-428), 32 in number, start erupting at the age of 6-7 years.

Some of them erupt in addition to the 20 deciduous teeth, others replace the lost deciduous teeth.

The permanent teeth formula. Each half of the maxilla has 2 incisors, 1 canine, 2 premolars, 3 molars; 16 teeth on the whole jaw. Each half of the mandible bears 2 incisors, 1 canine, 2 premolars, 3 molars; 16 teeth on the whole jaw.

A human adult has 16 + 16 = 32 teeth.

This is indicated by the formula: $\frac{3212|2123}{3212|2123}$.

The **incisor teeth** *(dentes incisivi)* (Figs 421-428), 8 in number,

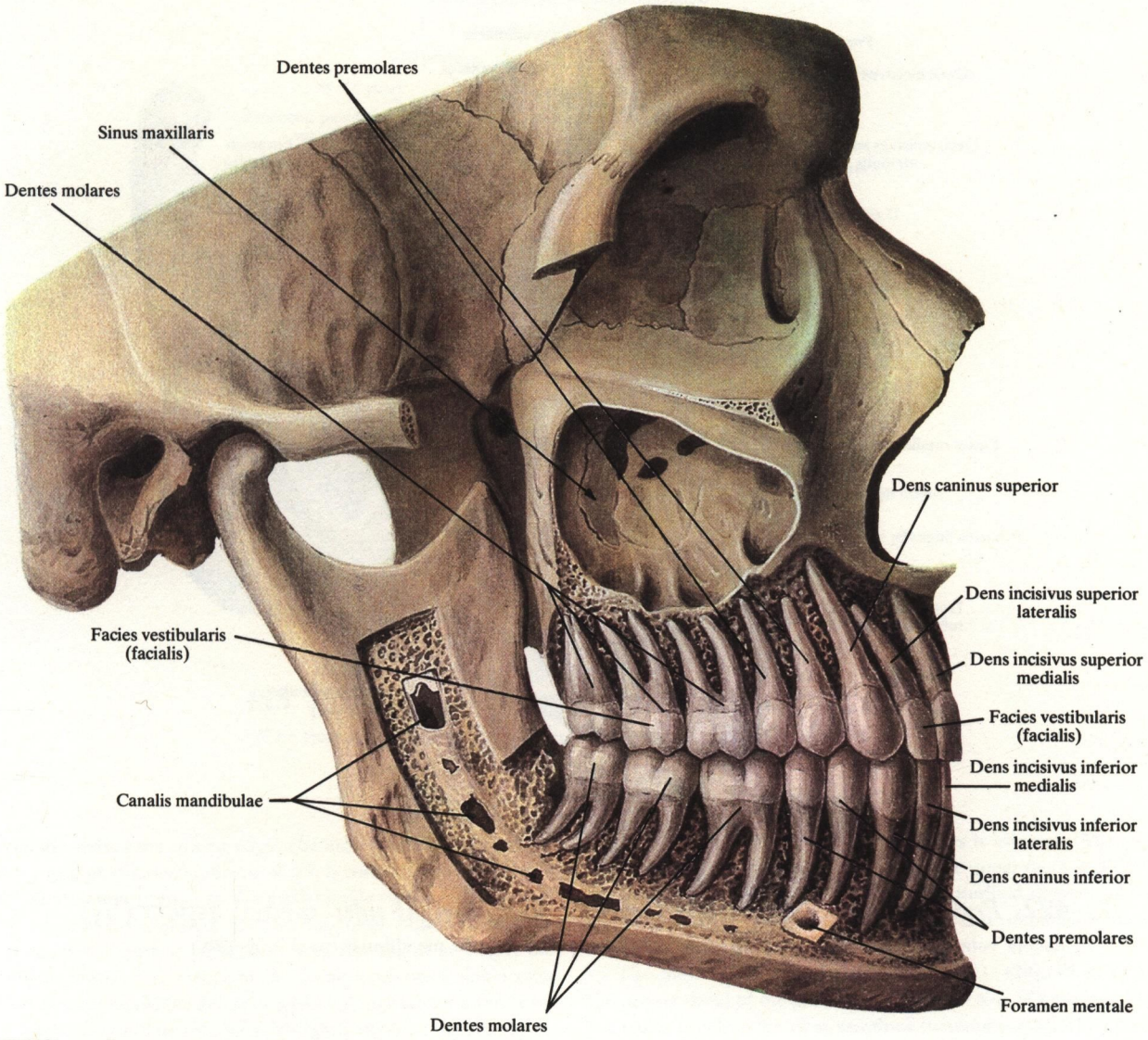

421. *Permanent maxillary and mandibular teeth of right side;* lateral aspect (1/1).

(The outer table of the bony substance of the alveolar processes is removed; the maxillary sinus and partly the mandibular canal are opened.)

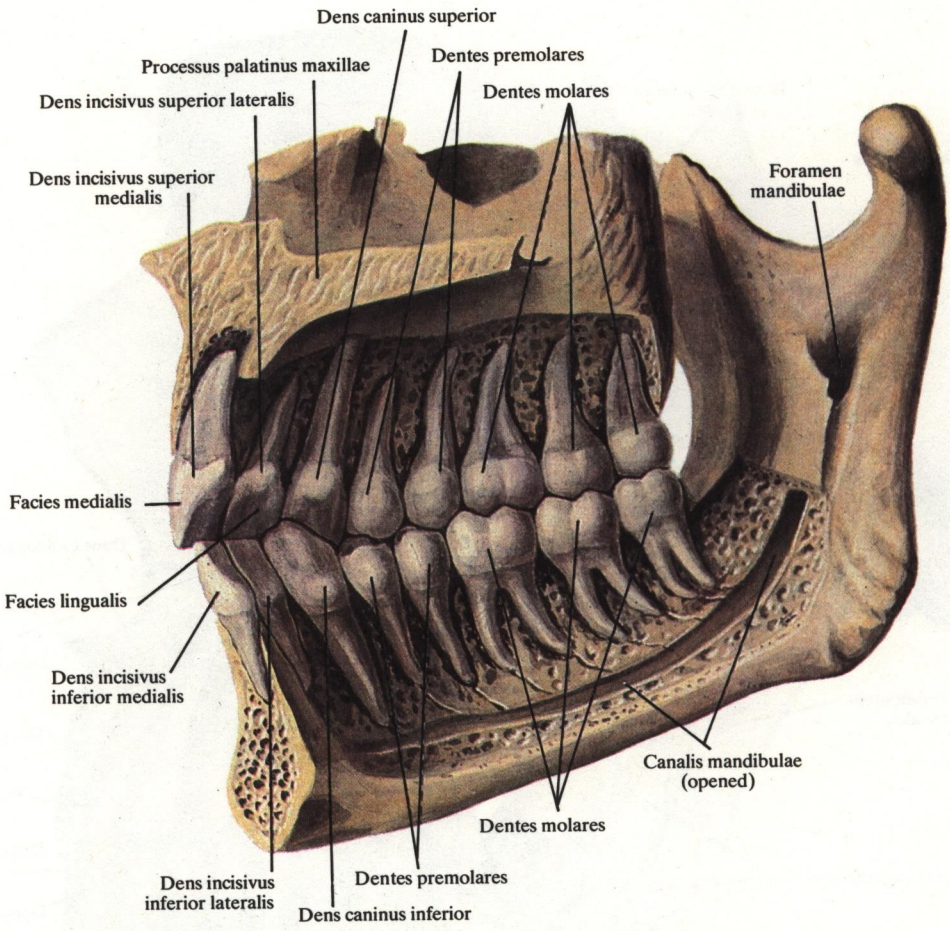

422. ***Permanent maxillary and mandibular teeth of right side;*** medial aspect ($^1/_1$).

(The inner table of the alveolar processes is removed; the mandibular canal is opened.)

are arranged 4 on each jaw; 2 are medial and the other 2, lateral. The crowns of the teeth are shaped like a chisel with a sharp cutting edge. The vestibular surface of the crown is slightly convex. On the lingual surface, at the neck, is the **tubercle of the tooth** *(tuberculum coronae dentis)*. The contiguous surface is triangular because the crown is narrow at the cutting edge but becomes thicker towards the neck. The upper (maxillary) incisors are larger than the lower (mandibular) ones. The upper medial incisors are the largest. The root is conical and compressed from the sides. Its sides bear poorly pronounced longitudinal grooves.

The following three signs are used to distinguish the teeth of the right side from those of the left side: the root sign, the crown angle sign, and the enamel (crown) curvature sign.

In the incisors these signs are manifested as follows: the root sign—the root is inclined to the side corresponding to its position; the crown angle sign—the distal angle formed by the lateral and cutting edges is rounded; the enamel curvature sign—the vestibular (facial) surface is convex at the mesial edge but becomes flat gradually in the direction of the distal edge. The root sign is clearly pronounced in the upper incisors but is inconstant in the lower ones.

The **canine teeth** *(dentes canini)* (Figs 421-428), 4 in number, are arranged one on each side immediately distal of the incisors on each jaw. They are distinguished by a long root and a conical crown. Like in the incisors, the crown has four surfaces. The vestibular (facial) surface is convex, pentagonal, and is widest be-

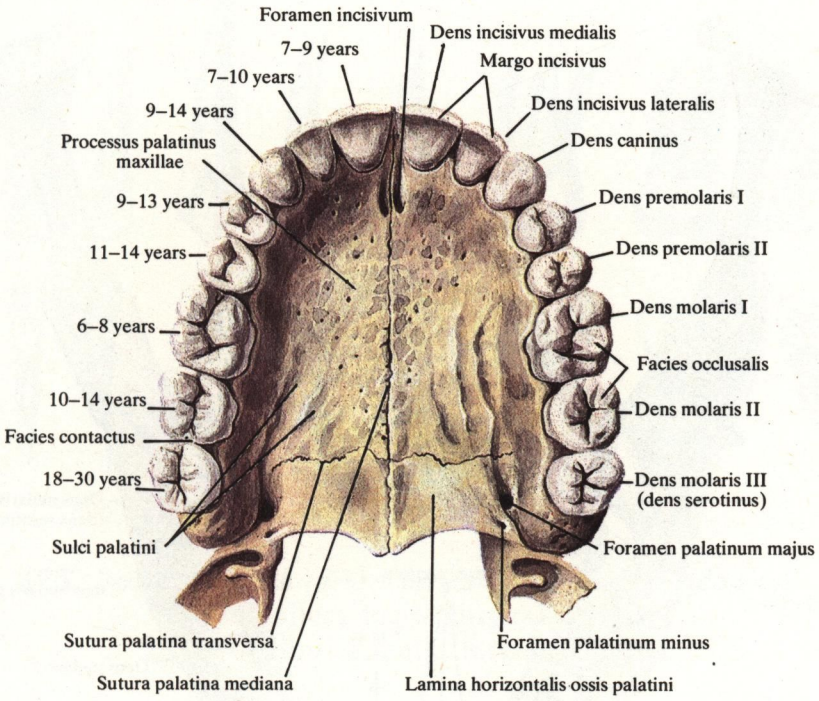

423. *Permanent maxillary teeth;* inferior aspect ($^1/_1$).

(The time of tooth eruption is indicated on the left side of the drawing.)

tween the ends of the cutting edge. The lingual surface bears at the neck a well pronounced tubercle which is continuous with a longitudinal elevation passing to the mesial angle of the cutting edge. The tubercle is not pronounced on the lower canine tooth. The cutting edge is formed of two segments meeting at an angle; the contiguous surface is triangular. A canine tooth has a single root, which is compressed on the sides and has longitudinal grooves on the distal surface. The root apex is slightly inclined distally (laterally).

The upper canine teeth are distinguished from the lower canines by a larger size, a wider crown, and a longer root.

The deciduous canine teeth greatly resemble the permanent canines; their roots are curved and directed towards the first molar.

The **premolar teeth** *(dentes premolares)* (Figs 421-428), 8 in number, are set 2 on each side distally to the canine tooth on each jaw. The occlusal surface is almost quadrangular in shape and is divided by a groove into two eminences, or cusps. The buccal cusp is developed stronger than the lingual cusp. These masticating cusps are more massive on the upper teeth and are separated one from the other more distinctly. The premolars usually have a single root, that of the upper first premolars is bifurcate. The root of the lower teeth is conical, the root of the upper teeth is slightly compressed anteroposteriorly and has longitudinal grooves on the anterior and posterior surfaces. The upper first premolar contains two canals in its root, one buccal and the other lingual.

The **molar teeth** *(dentes molares)* (Figs 421-428), 12 in number, are set distal of the premolars, 3 on each side of each jaw. The last molar is called the **dens serotinus** (wisdom tooth). The crown is cubic.

The occlusal surface of the upper molars is divided into four cusps by grooves which form the letter H—two buccal and two lingual cusps. Each upper molar tooth has three roots: one lingual with the apex facing the hard palate, and the other two buccal whose apices are directed to the back. The size of the upper molars diminishes from the first to the third tooth.

The third molar tooth, dens serotinus, is the smallest and varies both in the shape of the crown and the number of roots, which may be more, or less, than three. The cavity of the tooth is large and continues into each cusp. Each root has a separate canal.

The lower molars are larger than the upper molars and two grooves divide their occlusal surface into four cusps. Two cusps

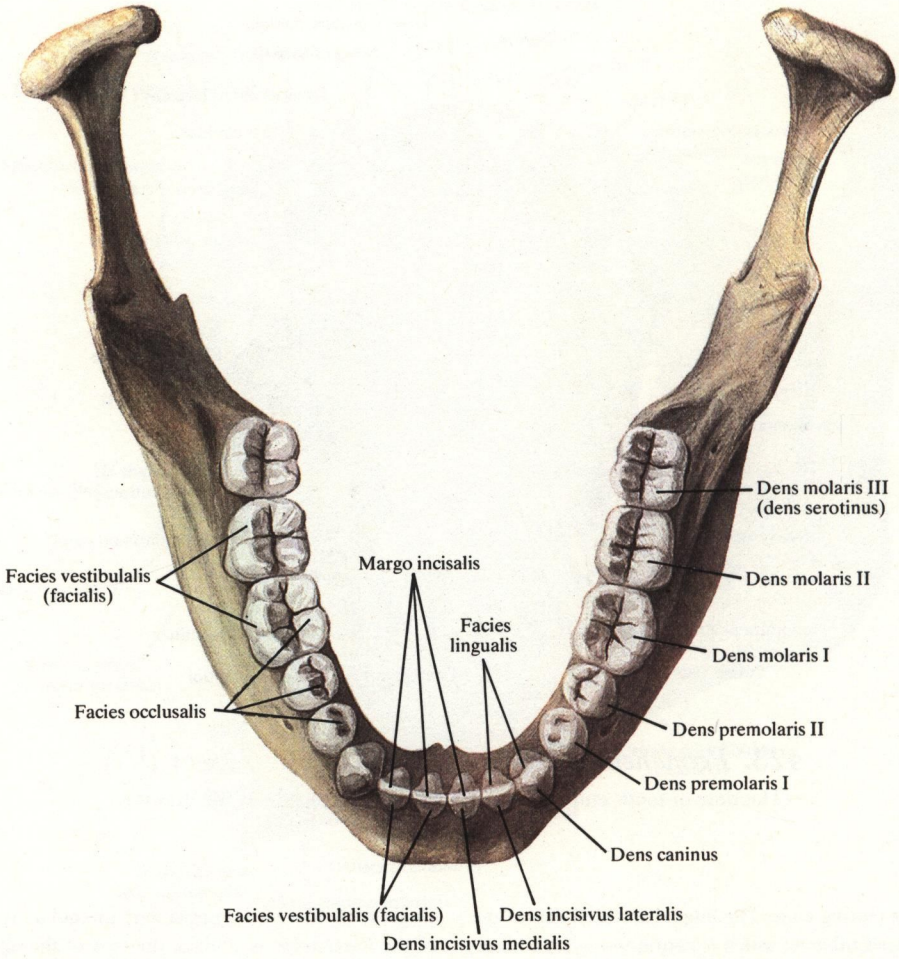

424. ***Permanent mandibular teeth;*** superior aspect ($^1/_1$).

are at the buccal edge and two, at the lingual edge. Only the first molar has five cusps, three of which are at the buccal edge. The lower third molar, just like the upper third molar, is extremely variable.

Each lower molar has two roots, anterior and posterior, which are compressed anteroposteriorly. The anterior root is almost vertical while the posterior root is directed to the back. The cavity of the tooth follows the outlines of the crown and continues into each cusp. Two canals are present in the anterior root and one canal in the posterior root.

The size of the lower molars, like that of the upper molars, reduces from the first to the third tooth.

The deciduous molars, 8 in number, are shaped like the permanent molars.

Innervation: the maxillary teeth are innervated by the superior dental nerves *(nervi alveolares superiores)*, anterior, middle, and posterior superior dental nerves (*rami alveolares superiores anteriores, medius* et *posteriores*) from the superior dental plexus; the mandibular teeth are innervated by the inferior dental nerves *(rami dentales inferiores nervus alveolaris inferior)*.

Blood supply: the maxillary teeth are supplied by the dental branches of the anterior and posterior superior dental arteries (*rami dentales arteriae alveolaris superioris anterioris* et *posterioris*); the mandibular teeth are supplied by the dental branches of the inferior dental artery *(rami dentales arteriae alveolaris inferioris)*.

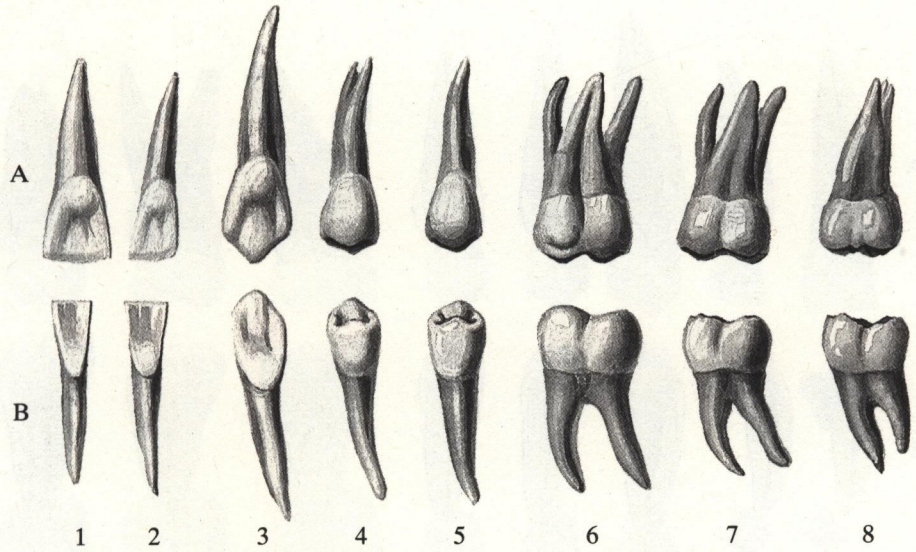

425. *Permanent teeth (dentes permanentes) of right side* ($^1/_1$).
A—maxillary teeth, lingual surface
B—mandibular teeth, lingual surface.

1—medial incisor
2—lateral incisor
3—canine
4—first premolar
5—second premolar
6—first molar
7—second molar
8—third molar

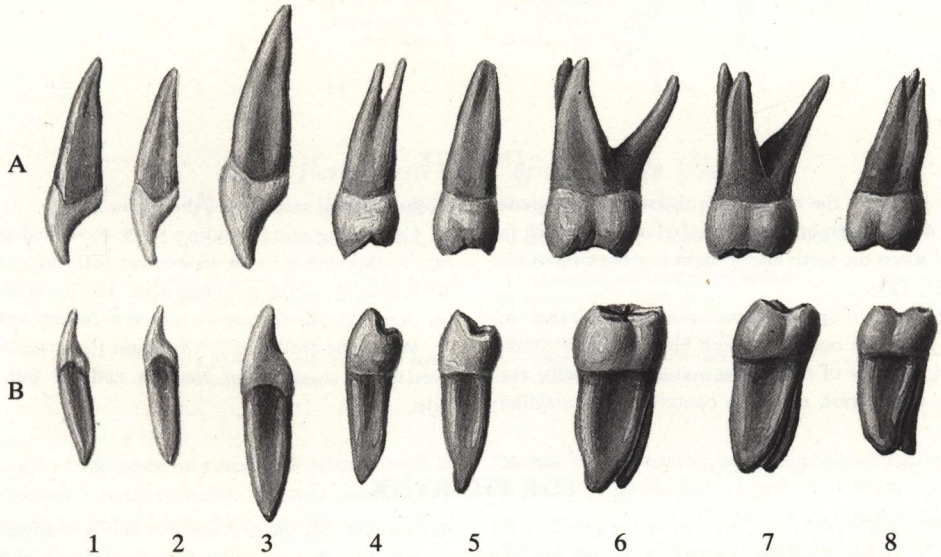

426. *Permanent teeth of right side* ($^1/_1$).
A—maxillary teeth; B—mandibular teeth

1—medial incisor, mesial surface
2—lateral incisor, mesial surface
3—canine, mesial surface
4—first premolar, mesial surface
5—second premolar, mesial surface
6—first molar, mesial surface
7—second molar, mesial surface
8—third molar, mesial surface

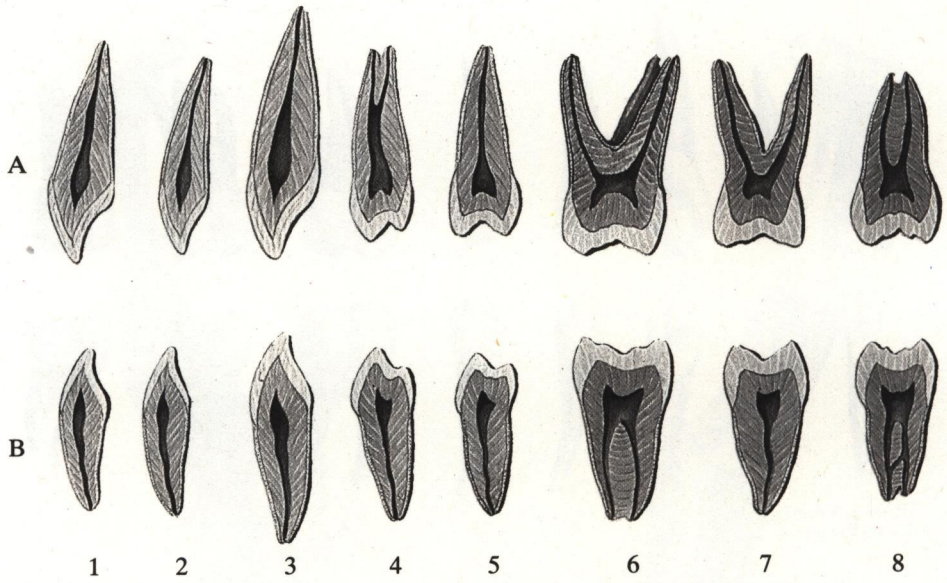

427. *Permanent teeth of right side* ($^1/_1$).
A—maxillary teeth; B—mandibular teeth

(Section of each tooth is made in the direction from the vestibule of the mouth to the tongue.)

1—medial incisor
2—lateral incisor
3—canine
4—first premolar
5—second premolar
6—first molar
7—second molar
8—third molar

THE BITE

The term bite indicates the relationship between the **superior dental arch** *(arcus dentalis superior)* and the **inferior dental arch** *(arcus dentalis inferior)* when the teeth are brought together into occlusion (Figs 415, 421, 422).

In occlusion the teeth of one jaw come in contact with their fellows of the other jaw; each maxillary tooth also comes in contact with the tooth set laterally of the fellow mandibular tooth; each mandibular tooth, in contrast, comes in contact with a maxillary tooth standing medially of the fellow tooth.

Contacting corresponding teeth are called principal antagonists, teeth coming partly in contact with noncorresponding teeth are known as accessory antagonists. The lower medial incisors and the maxillary third molars have no accessory antagonists.

When the teeth are in occlusion the maxillary incisors partly overlap the mandibular incisors and jut out over them as a rule.

THE PHARYNX

The **pharynx** (Figs 429–435) is a part of the digestive tube along which the bolus moves from the cavity of the mouth into the oesophagus. At the same time the pharynx is the pathway for air from the cavity of the mouth into the larynx and in the opposite direction.

The pharynx is situated in front of the cervical segment of the vertebral column, its posterior wall adjoining the prevertebral fascia, and stretches from the base of the skull to the level of the sixth cervical vertebra where it narrows and is continuous with the oesophagus. The pharynx communicates widely with the cavities of the nose, mouth, and larynx which are in front of it. The pharynx is 12–15 cm long. Its upper wall, called the **pharyngeal fornix** *(fornix pharyngis)*, is attached to the external surface of the base of the skull from the pharyngeal tubercle and then, lateral of it for the distance to the carotid canals, and then anteriorly to the base of the medial pterygoid plate.

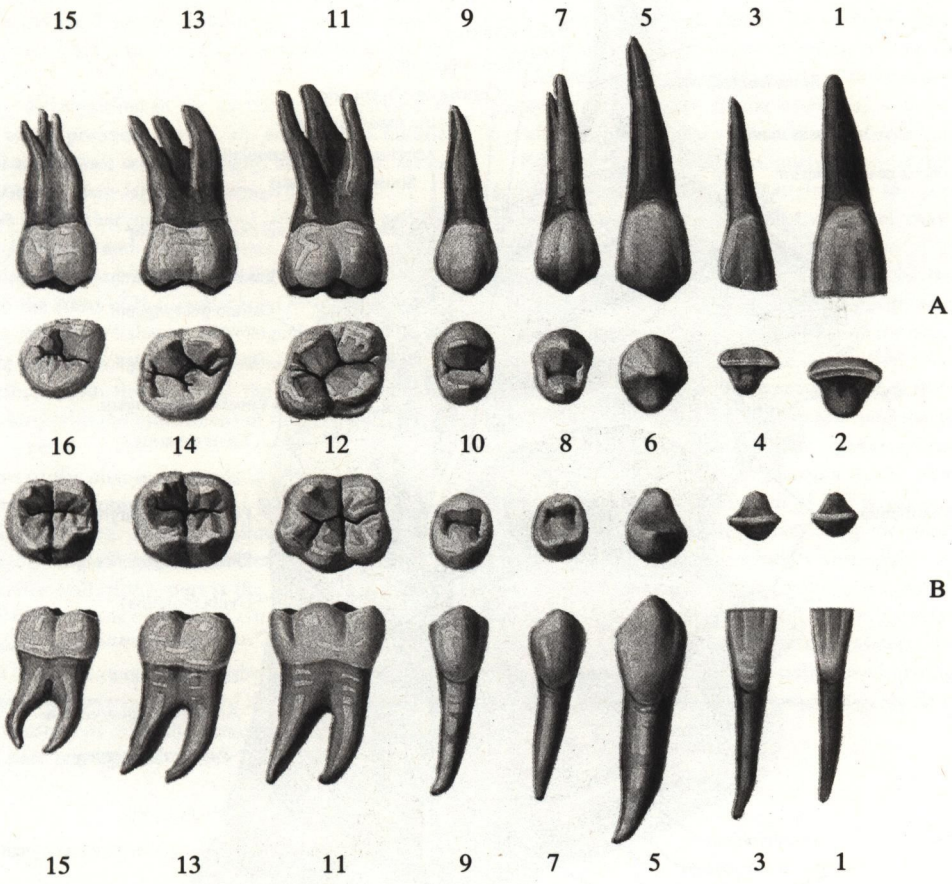

428. *Permanent teeth of right side* ($^1/_1$).
A—maxillary teeth; B—mandibular teeth

1—medial incisor, vestibular (facial) surface
2—medial incisor, cutting edge
3—lateral incisor, vestibular (facial) surface
4—lateral incisor, cutting edge
5—canine, vestibular (facial) surface
6—canine, cutting edge
7—first premolar, vestibular (facial) surface
8—first premolar, occlusal surface
9—second premolar, vestibular (facial) surface
10—second premolar, occlusal surface
11—first molar, vestibular (facial) surface
12—first molar, occlusal surface
13—second molar, vestibular (facial) surface
14—second molar, occlusal surface
15—third molar, vestibular (facial) surface
16—third molar, occlusal surface

The lateral walls of the pharynx come into relation with the common and internal carotid arteries, internal jugular vein, nerves, the greater horns of the hyoid bone, and the lamina of the thyroid cartilage.

The upper part of the pharynx is poorly mobile because it is fused with some of the bony structures of the skull; the lower part is very mobile due to the well developed loose areolar tissue surrounding it and filling the **peripharyngeal space** *(spatium pharyngeum)*. This space is bounded medially by the levator veli palatini and tensor veli palatini muscles, the superior constrictor muscle of the pharynx, and the pharyngobasilar fascia; laterally it is bounded by the medial surface of the medial pterygoid muscle and the deep part of the parotid gland; posteriorly are the stylohyoid and stylopharyngeus muscles; anteriorly the medial and lateral walls come into close contact to join along the pterygomandibular ligament *(raphe pterygomandibularis)* below the pterygoid process.

The peripharyngeal space is limited by the base of the skull superiorly and by the fascial sheath of the salivary submandibular gland inferiorly.

The peripharyngeal space is divided in turn into the retrophar-

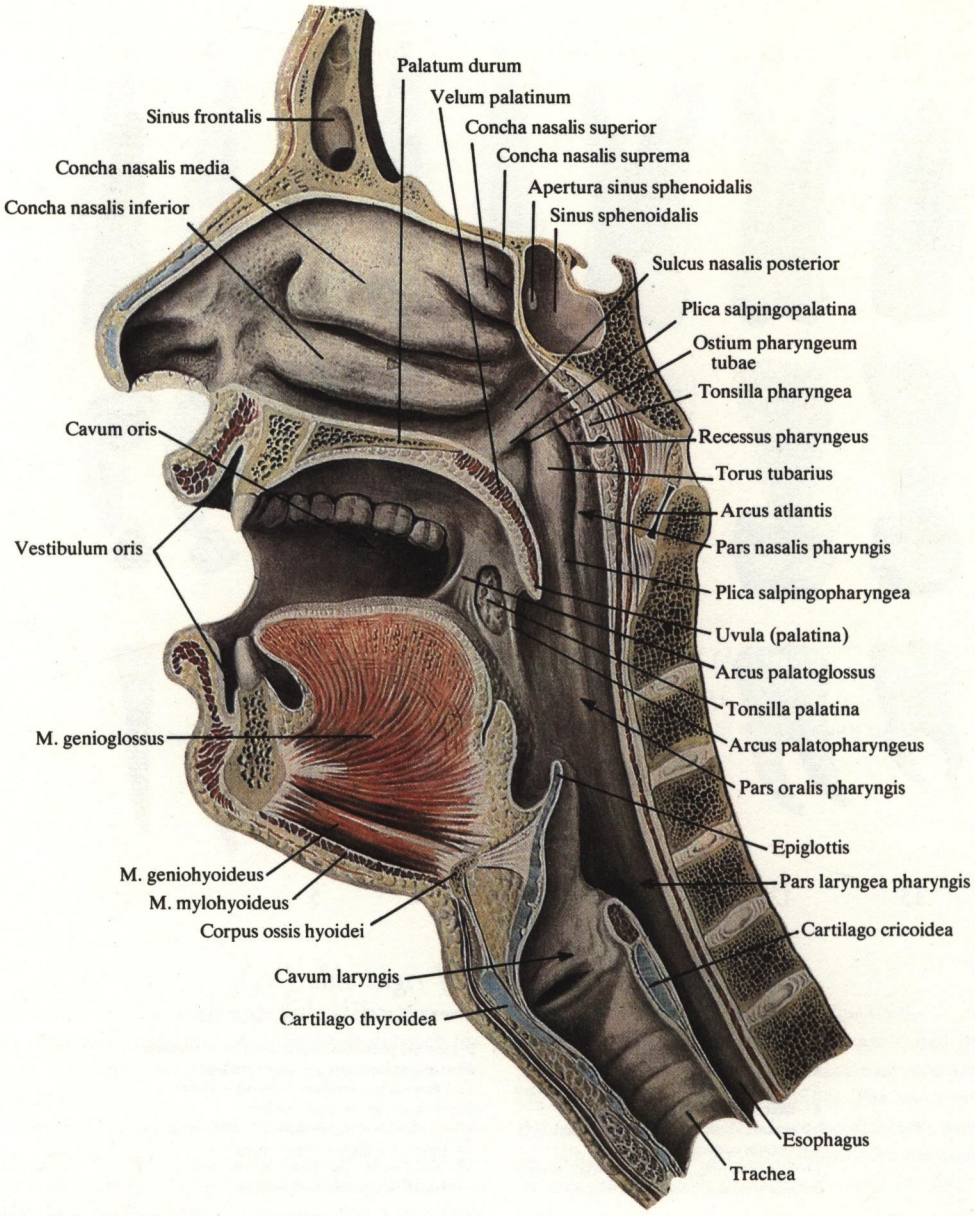

429. *Cavity of pharynx (cavum pharyngis), right side;* medial aspect ($^2/_3$).
(Sagittal section to the right of the septum of the nose.)

yngeal space and two lateral peripharyngeal spaces (see Fig. 405).

The **retropharyngeal space** *(spatium retropharyngeum)* is a slit situated posteriorly of the pharynx and filled with areolar tissue. It is limited anteriorly by the **buccopharyngeal fascia** *(fascia buccopharyngea)* covering the pharynx and posteriorly by the **prevertebral fascia** *(lamina prevertebralis fasciae cervicalis)*.

The **lateral peripharyngeal space** *(spatium lateropharyngeum)* is found on each side; it is filled with areolar tissue. It is situated laterally and a little to the back of the lateral wall of the pharynx, which is covered by the buccopharyngeal fascia, and medially of the ramus of the mandible, the medial pterygoid muscle, the proximal parts of muscles arising from the styloid process, and the pa-

rotid gland; posteriorly it is bounded by the prevertebral fascia. Each lateral peripharyngeal space contains the internal jugular vein and the internal carotid artery which are embedded in areolar tissue.

Three parts are distinguished in the cavity of the pharynx: an upper, **nasal part of the pharynx** *(pars nasalis pharyngis)*, a middle, **oral part of the pharynx** *(pars oralis pharyngis)*, and a lower, **laryngeal part of the pharynx** *(pars laryngea pharyngis)*.

The upper part of the pharynx is situated between the pharyngeal fornix *(fornix pharyngis)* and the soft palate. The two posterior apertures of the nose *(choanae)* communicating with the cavity of the nose open into the front of the nasal part. On the lateral wall of each nasal part is a funnel-shaped **pharyngeal opening of the pharyngotympanic tube** *(ostium pharyngeum tubae auditivae)* through which it communicates with the cavity of the middle ear. These openings are on a level with the attachment of the posterior end of the inferior nasal concha.

The middle part of the pharynx extends from the soft palate to the inlet of the larynx. The posterior wall of this part corresponds to the third cervical vertebra. During swallowing it is separated from the upper part by the soft palate which takes a horizontal position. On the anterior wall of this part is the **oropharyngeal isthmus** *(isthmus faucium)* by means of which it communicates with the cavity of the mouth.

The lower part of the pharynx stretches behind the larynx from the level of its inlet to the inferior border of the cricoid cartilage at whose level it is continuous with the oesophagus. The posterior wall of the lower part corresponds to the fourth, fifth, and sixth cervical vertebrae. On the anterior wall is the **inlet of the larynx** *(aditus laryngis)* through which the laryngeal part of the pharynx communicates with the cavity of the larynx *(cavum laryngis)*.

The wall of the pharynx consists of three coats: an adventitious (connective-tissue) coat *(tunica adventitia)*, a muscular coat *(tunica muscularis)*, and a mucous coat, or membrane *(tunica mucosa)*.

Between the muscular and mucous coats is the submucous coat *(tela submucosa)* which is characterized by the presence of fibrous tissue. The **adventitious** (connective-tissue) **coat of the pharynx** *(tunica adventitia pharyngis)* is a continuation of the buccopharyngeal fascia *(fascia buccopharyngea)* covering the buccinator muscle and is in turn continuous with the adventitious coat of the oesophagus. Between the adventitious coat of the pharynx and the adjoining organs is a layer of loose connective tissue which is especially developed between the posterior wall of the pharynx and the prevertebral fascia. It is called here the retropharyngeal areolar tissue and fills the retrovisceral space *(spatium retroviscerale)*.

The **muscular coat of the pharynx** *(tunica muscularis pharyngis)*, or the muscular layer, is formed of five layers of striated muscles. Three of them are muscles constricting the pharynx *(musculi constrictores pharyngis)* and stretching transversally, and two are muscles raising the pharynx and passing longitudinally. The three pairs of constrictors of the pharynx meet posteriorly on the midline and partly pass over to the contralateral side and interlace with a longitudinal connective-tissue band arising from the pharyngeal tubercle *(tuberculum pharyngeum)* and called the **raphe of the pharynx** *(raphe pharyngis)*.

THE MUSCLES OF THE PHARYNX

1. The **superior constrictor muscle of the pharynx** *(musculus constrictor pharyngis superior)* (Figs 430–433) is a quadrangular sheet. It arises from several areas according to which the following four parts (or muscles) are distinguished in it:

(a) the **pterygopharyngeal part of the superior constrictor muscle of the pharynx** *(pars pterygopharyngea musculi constrictoris pharyngis superioris)* arising from the pterygoid hamulus and medial pterygoid plate;

(b) the **buccopharyngeal part of the superior constrictor muscle of the pharynx** *(pars buccopharyngea musculi constrictoris pharyngis superioris)* arising from the pterygomandibular ligament *(raphe pterygomandibularis)*;

(c) the **mylopharyngeal part of the superior constrictor muscle of the pharynx** *(pars mylopharyngea musculi constrictoris pharyngis superioris)* arising from the posterior end of the mylohyoid line of the mandible *(linea mylohyoidea mandibulae)*;

(d) the **glossopharyngeal part of the superior constrictor muscle of the pharynx** *(pars glossopharyngea musculi constrictoris pharyngis superioris)* arising from the root of the tongue.

The muscle fibres pass horizontally on the lateral wall of the pharynx to the posterior wall to meet with the fibres of the contralateral muscle in the raphe of the pharynx. The upper border of the muscle does not reach the base of the skull and the area of the pharyngeal wall devoid of the muscular coat consists of a thickened submucous framework of the pharynx called the **pharyngobasilar fascia** *(fascia pharyngobasilaris)*.

2. The **middle constrictor muscle of the pharynx** *(musculus constrictor pharyngis medius)* (Figs 430–432) consists of the following two parts (or muscles):

(a) the **chondropharyngeal part of the middle constrictor muscle of the pharynx** *(pars chondropharyngea musculi constrictoris pharyngis medii)* arises from the lesser horn of the hyoid bone;

(b) the **ceratopharyngeal part of the middle constrictor muscle of the pharynx** *(pars ceratopharyngea musculi constrictoris pharyngis medii)* arises from the greater horn of the hyoid bone.

The muscle is a triangular sheet whose base is on the raphe of the pharynx while the apex faces the hyoid bone. Its upper fibres partly cover the superior constrictor muscle of the pharynx.

3. The **inferior constrictor muscle of the pharynx** *(musculus constrictor pharyngis inferior)* (Figs 430–432) is flat and covers partly the middle constrictor muscle of the pharynx. It consists of two parts (or muscles):

(a) the **thyropharyngeal part of the inferior constrictor muscle of the pharynx** *(pars thyropharyngea musculi constrictoris pharyngis infe-*

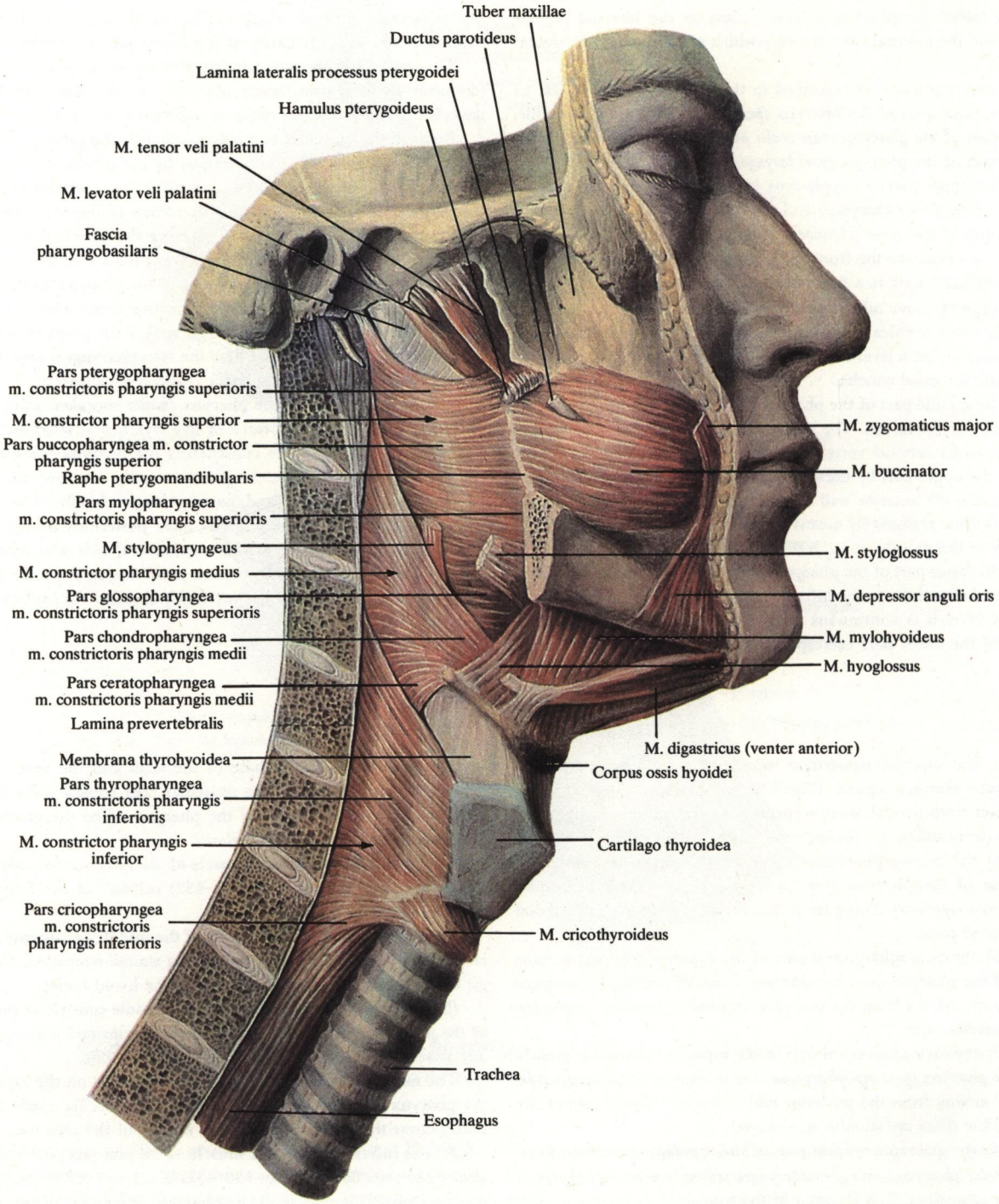

430. *Muscles of pharynx (musculi pharyngis);* from right side ($^4/_5$).

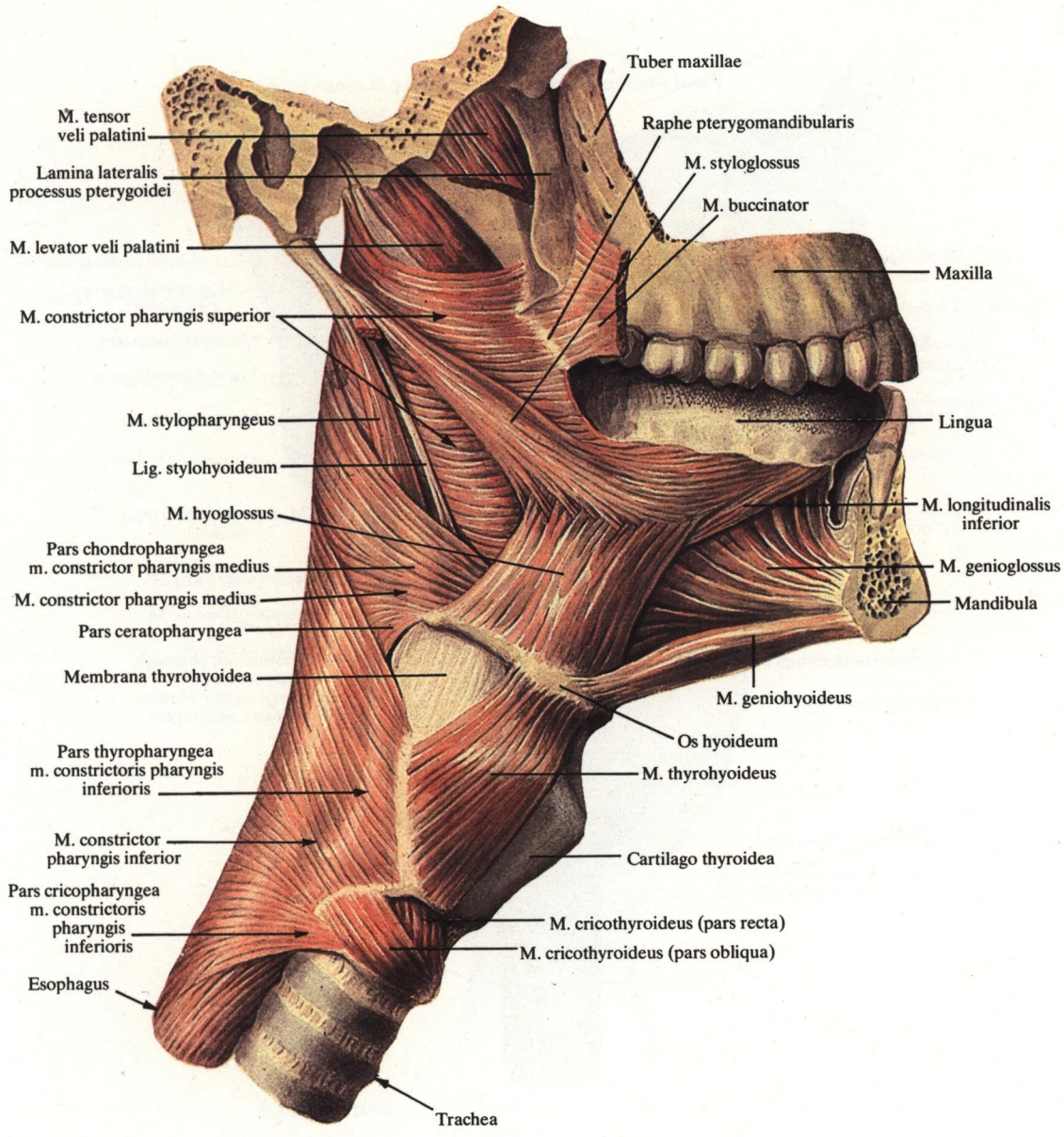

431. *Muscles of pharynx and tongue;* from right side ($^1/_1$).

rioris) arises from the outer surface of the lamina of the thyroid cartilage of the larynx;

(b) the **cricopharyngeal part of the inferior constrictor muscle of the pharynx** *(pars cricopharyngea musculi constrictoris pharyngis inferioris)* arises from the lateral surface of the cricoid cartilage of the larynx.

The muscle fibres spread out fan-like to meet the fibres of the contralateral muscle on the raphe of the pharynx.

The action of the muscles described consists in constriction of the pharynx.

Innervation: the pharyngeal plexus *(plexus pharyngeus)*.

Blood supply: the ascending pharyngeal and the ascending pal-

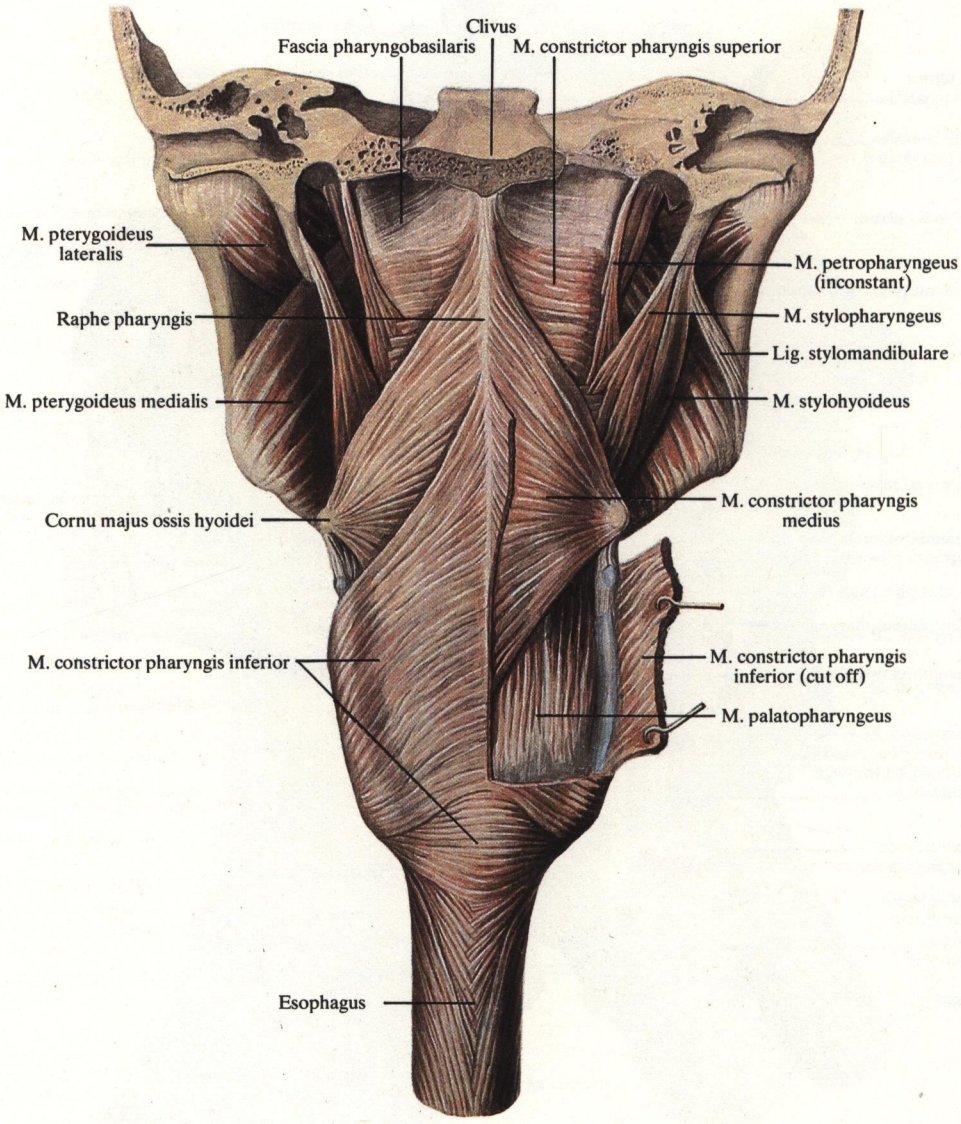

432. *Muscles of pharynx;* posterior aspect ($^3/_4$).

atine arteries (*arteriae pharyngea ascendens* et *palatina ascendens*).

4. The **stylopharyngeus muscle** *(musculus stylopharyngeus)* (Figs 431–433) is narrow and long and arises from the styloid process, runs downwards on the wall of the pharynx, penetrates it between the superior and the middle constrictor muscles of the pharynx, and separates into fibres some of which blend with the wall of the pharynx and the others reach the cartilages of the larynx.

Action: raises the pharynx and the larynx.

Innervation: the glossopharyngeal nerve *(nervus glossopharyngeus)*.

Blood supply: the ascending pharyngeal and the ascending palatine arteries (*arteriae pharyngea ascendens* et *palatina ascendens*).

5. The **palatopharyngeus muscle** *(musculus palatopharyngeus)* (Fig. 433) (see *The Muscles of the Palate and Fauces*).

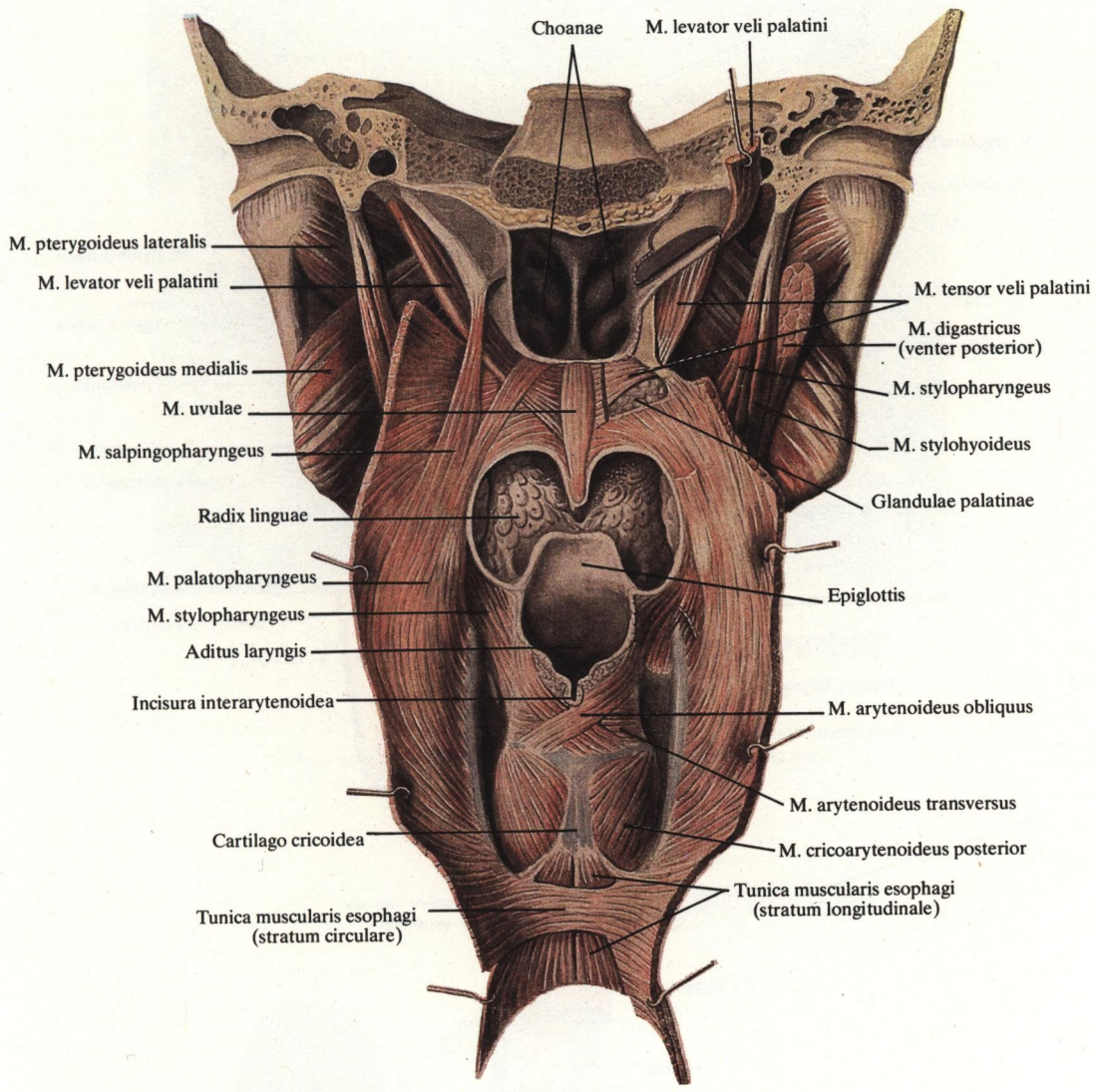

433. *Muscles of pharynx;* medial aspect ($^3/_4$).

(The posterior pharyngeal wall is opened by midsagittal incision, the mucous membrane is removed.)

THE MUCOUS COAT OF THE PHARYNX

The **submucous coat of the pharynx** *(tela submucosa pharyngis)* is a well formed sheet of fibrous tissue. Its upper, thickest part is called the **pharyngobasilar fascia** *(fascia pharyngobasilaris)* and is attached to the external surface of the base of the skull.

Lymph glands embedded under the mucous coat form accumulations of lymphoid tissue on the posterior wall of the upper pharynx and at the openings of the pharyngotympanic tubes—the **nasopharyngeal tonsil** *(tonsilla pharyngea)* (Fig. 429) and two **tube tonsils** *(tonsillae tubariae)*.

The lingual, palatine, tube, and nasopharyngeal tonsils form a lympho-epithelial ring (Waldeyer's tonsillar ring).

The **mucous coat (membrane) of the pharynx** *(tunica mucosa*

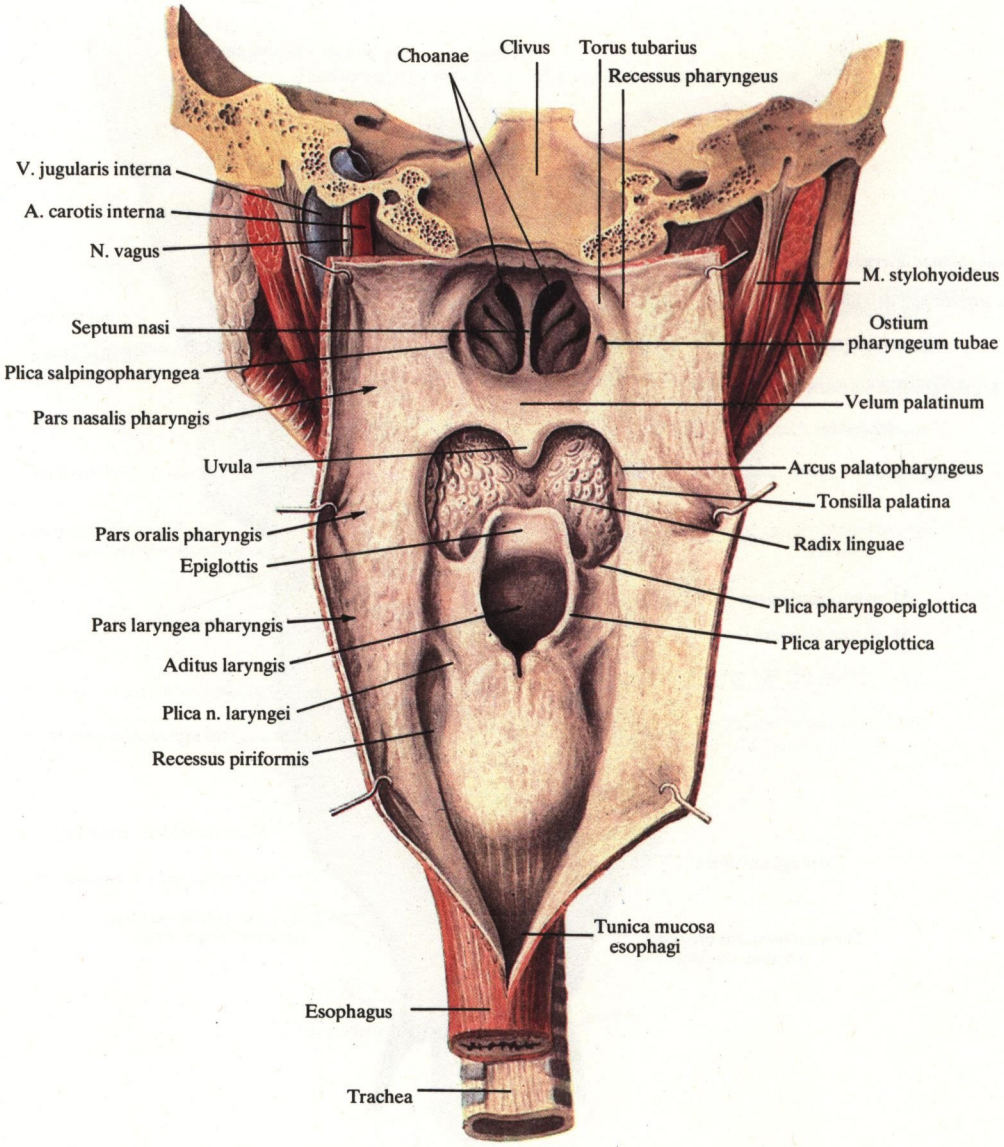

434. *Cavity of pharynx;* inner aspect ($^3/_4$).
(Posterior pharyngeal wall is opened by midsagittal incision.)

pharyngis) (Fig. 434) is a continuation of the mucous membrane of the cavities of the nose and mouth and is continuous downwards with the mucous coat of the larynx and oesophagus.

The mucous coat is covered by stratified ciliated epithelium in the upper part of the pharynx and with stratified squamous epithelium in the other parts. It is closely fused with the mucous coat.

In the upper part of the pharynx, in the region of the **pharyngeal opening of the pharyngotympanic tube** *(ostium pharyngeum tubae auditivae)* (Figs 429, 434) the mucous membrane forms two folds which meet at the opening. The cartilage of the pharyngotympanic tube, which forms the **tubal elevation** *(torus tubarius)*, is embedded in one of them. This fold is continuous downwards with a gradually thinned out mucous **salpingopharyngeal fold** *(plica sal-*

435A. *Pharyngeal glands* (specimen prepared by V. Malishevskaya).
(Photomicrograph.)
(Group of glands from totally stained wall of whole pharynx.)

435B. *Pharyngeal gland* (specimen prepared by V. Malishevskaya).
(Photomicrograph.)

pingopharyngea). A short **salpingopalatine fold** *(plica salpingopalatina)* stretches from the second fold to the soft palate.

Posteriorly of the tubal elevation is a small cavity called the **recess of the pharynx** *(recessus pharyngeus)*.

In the lower part of the pharynx is a fossa situated between the medial surface of the thyroid cartilage of the larynx and the aryepiglottic fold *(plica aryepiglottica)*; it is called the **piriform fossa** *(recessus piriformis)*. In the region of this fossa, above the superior laryngeal nerve *(nervus laryngeus superior)* passing here, the mucous membrane forms the **fold of the laryngeal nerve** *(plica nervi laryngei)*.

The mucous **pharyngeal glands** *(glandulae pharyngeae)* (Figs 435 A, 435 B) of various size and shape which are embedded in the submucous coat open on the surface of the mucous coat.

THE OESOPHAGUS

The **oesophagus** *(esophagus)* (Figs 436, 437) has the appearance of a tube connecting the pharynx with the stomach. In an adult the junction between the pharynx and the oesophagus corresponds to the level of the sixth cervical vertebra or the inferior border of the cricoid cartilage. The junction with the stomach is projected on a level with the eleventh thoracic vertebra. In the newborn the beginning of the oesophagus is on a level with the fourth or fifth cervical vertebra while the end is on a level with the eleventh thoracic vertebra. These boundaries may alter in a living human when he flings back his head or takes a deep breath, and in a person with gastroptosis.

The oesophagus is 10 to 16 cm in length in the newborn, 20 cm by the age of 2 years, and up to 25 cm in an adult.

A small part of the oesophagus is situated in the region of the neck, after which it descends through the inlet of the thorax *(apertura thoracis superior)* into the thoracic cavity, passes in it, and then leaves it through the oesophageal opening of the diaphragm *(hiatus esophageus diaphragmatis)* to enter the cavity of the abdomen and to be continuous with the cardiac portion of the stomach. In view of this, the following three parts are distinguished: the **cervical part of the oesophagus** *(pars cervicalis esophagi)*, the **thoracic part of the oesophagus** *(pars thoracica esophagi)*, and the **abdominal part of the oesophagus** *(pars abdominalis esophagi)*.

The cervical part of the oesophagus stretches from the level of the sixth cervical vertebra to that of the first or second thoracic vertebra. Its length ranges from 5 to 8 cm.

The thoracic part is the longest, measuring 15 to 18 cm, and ends on a level with the tenth or eleventh vertebra, i. e. where the oesophagus enters the oesophageal opening of the diaphragm.

The abdominal part of the oesophagus is the shortest and its length varies from 1 to 3 cm. At the junction with the stomach the oesophagus is slightly dilated.

The oesophagus stretches in front of the vertebral column and forms four curves: two in the sagittal and two in the frontal planes.

The beginning of the oesophagus is almost strictly on the midline but at the level of the second thoracic vertebra it deviates to

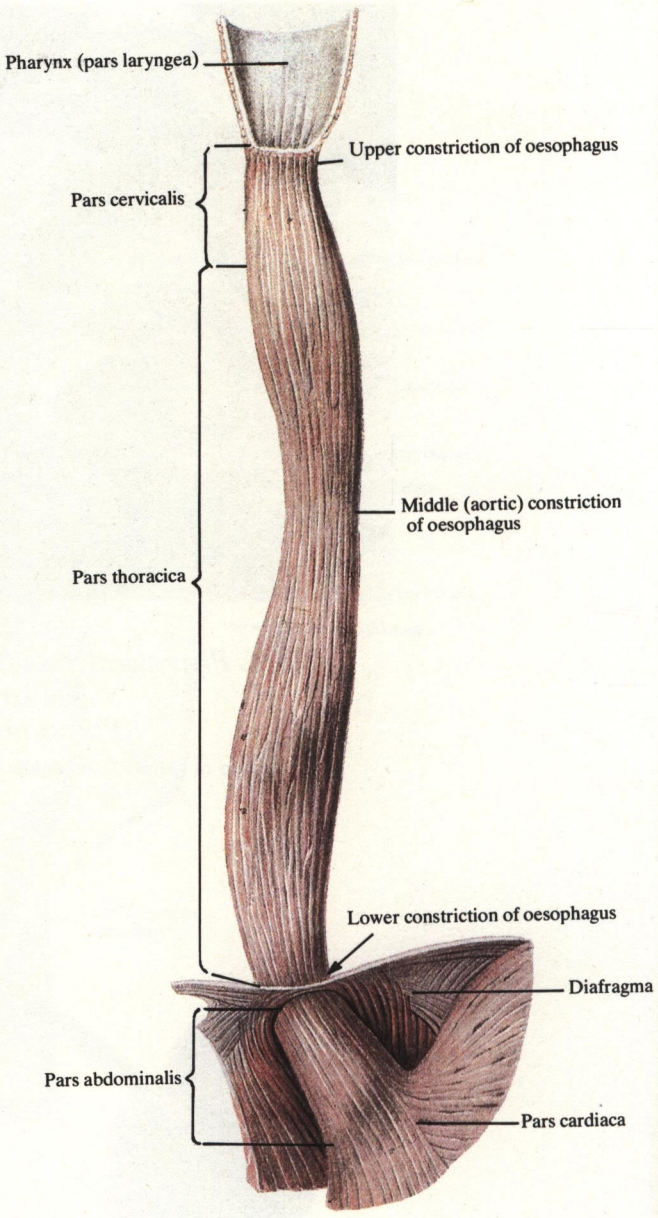

436. *Oesophagus (esophagus);* anterior aspect ($^1/_2$).

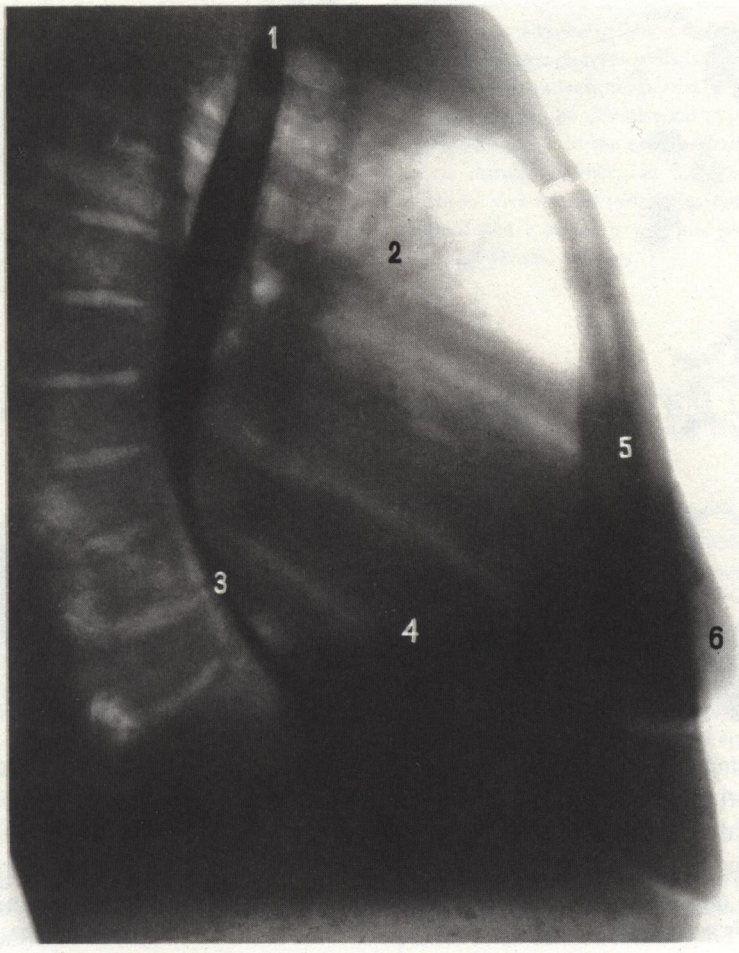

437. *Oesophagus;* right side (radiograph).

1—upper constriction
2—anterior mediastinum
3—lower constriction
4—dome of diaphragm
5—sternum
6—mammary gland

the left and in the region of the third and fourth vertebrae occupies an extreme left position. At the level of the fifth vertebra it again stretches on the midline but distally deviates to the right, being pushed aside by the aorta. The curve to the right extends to the level of the eighth thoracic vertebra. Running downwards the oesophagus again deviates to the left at the level of the eighth to ninth vertebrae, where it passes through the diaphragm.

The lumen of the oesophagus varies along its length and three constrictions and two dilations are distinguished in it. The first constriction is where the pharynx is continuous with the oesophagus, the second is where the oesophagus is related to the aorta, and the third constriction is at the site of its passage through the oesophageal opening of the diaphragm. Between these constrictions are two dilations.

The oesophagus comes into relation with a series of organs.

The posterior surface of the cervical part of the oesophagus lies on the prevertebral fascia to which it is joined by areolar tissue; the anterior surface is related to the membranous wall of the trachea. On both sides the oesophagus is approached by the common carotid arteries and the reccurrent laryngeal nerves.

The posterior surface of the thoracic part of the oesophagus also stretches along the vertebral column while the upper third of the anterior surface is related to the membranous wall of the trachea. On the level of the fourth-fifth vertebra the oesophagus crosses the arch of the aorta below which it is related to the posterior surface of the left bronchus to which it is connected by a poorly developed **broncho-oesophageal muscle** *(musculus bronchoesophageus)*.

438A. *Oesophageal glands* (specimen prepared by F. Zinovyeva). (Photomicrograph.)

(Group of glands from totally stained wall of whole oesophagus.)

438B. *Oesophageal gland* (specimen prepared by F. Zinovyeva). (Photomicrograph.)

(Gland isolated from totally stained wall of whole oesophagus.)

The lower third of the oesophagus comes in contact with an area of the pericardium corresponding to the left atrium and left ventricle, then runs downwards, curving spirally about the aorta, and continues as the abdominal part which is covered in front by an area of the left lobe of the liver.

The wall of the oesophagus consists of three coats: mucous, muscular, and adventitious; the abdominal part is covered, in addition, with a serous coat.

The **mucous coat of the oesophagus** *(tunica mucosa esophagi)* is covered by stratified squamous epithelium. It is formed of areolar tissue and a well developed lamina muscularis mucosae of smooth fibres whose role consists in contracting the mucous coat during constriction of the oesophagus.

On a transverse section the oesophageal lumen is seen as a stellate slit due to the compressed walls and the well-pronounced longitudinal folds. The size of the folds is linked with the strongly developed areolar tissue forming the **submucous coat of the oesophagus** *(tela submucosa esophagi)* situated between the mucous and muscular coats. The submucous coat contains many vessels and the mucous **oesophageal glands** *(glandulae esophageae)* (Figs 438 A, 438 B), whose ducts open on the surface of the mucous coat, and occasional lymph follicles.

The **muscular coat of the oesophagus** *(tunica muscularis esophagi)* consists of two layers: an inner, circular and an outer, longitudinal layer. Vascular and nerve networks are lodged in the loose connective tissue between the layers.

The muscular layers are represented in the upper third of the oesophagus by striated musculature, in the middle third by striated and smooth musculature, and finally, in the lower third by smooth musculature alone.

The layers of muscles are developed irregularly. The longitudinal muscles for instance, are composed of longitudinal fibres forming two bands in the upper part of the oesophagus which are inserted into the cricoid cartilage of the larynx. An area devoid of the longitudinal layer remains therefore in the initial part of the oesophagus. The circular layer of the oesophageal wall is connected with the muscles of the pharynx in the upper parts and is continuous with the circular and oblique fibres of the muscular

coat of the stomach. A poorly-developed longitudinal layer lying innerly of the circular layer can be seen at places along the length of the oesophagus.

The muscular coat of the oesophagus gives off processes which as slips connect it to the adjoining organs. Where the oesophagus passes through the diaphragm its muscle fibres are closely joined to those of the diaphragm as a result of which a circular muscle resembling a sphincter forms around the oesophagus.

The **adventitious coat of the oesophagus** *(tunica adventitia esophagi)* is formed of loose connective tissue containing a few elastic fibres. By means of this coat the oesophagus is attached to the other organs situated around it in the posterior mediastinum. The main vessels supplying blood to the oesophagus, lymph vessels draining the oesophageal walls, as well as nerves forming plexuses pass within the adventitious coat.

Innervation: the oesophageal plexus *(plexus esophagei)*.

Blood supply: in the cervical part—the inferior thyroid artery *(arteria thyroidea inferior)*; in the thoracic part—the oesophageal and bronchial arteries (*arteriae esophageae* et *bronchiales*); in the abdominal part—the left gastric and phrenic arteries *(arteriae gastrica sinistra* et *phrenica inferior)*.

THE ABDOMINAL AND PELVIC PARTS OF THE SYSTEM OF DIGESTIVE ORGANS

THE STOMACH

The **stomach** (*ventriculus* s. *gaster*) (Figs 439–443) is situated in the upper left (⅚) and right (⅙) parts of the abdominal cavity. Its long axis passes downwards from left to right and from back to front, almost in the frontal plane. The shape and size of the stomach are quite variable and are determined by the degree of its filling, the functional condition of the musculature of its walls (contraction, relaxation), distention of the large and small intestine, and other factors.

The shape of the stomach also changes with age. It is usually compared to a retort placed upside down with the wide left part situated under the diaphragm and the narrow part, under the liver. The length of the stomach along its long axis measures 21–25 cm on the average. Its capacity reaches 3 litres.

The stomach has several parts: the cardiac portion, the fundus, the body, and the pyloric portion.

The **cardiac portion of the stomach**, or **cardia** *(pars cardiaca ventriculi)* begins by an opening through which the oesophagus communicates with the stomach; this is the **cardiac orifice** *(ostium cardiacum)*. The part of the stomach in close vicinity to the orifice is the cardiac portion.

Immediately to the left of the cardiac portion is a convex part called the **fundus of the stomach** (*fundus* s. *fornix ventriculi*). The largest and widest part is the **body of the stomach** *(corpus ventriculi)* which is continuous upwards with the fundus without any apparent boundaries; as it stretches to the right it gradually becomes narrower to be continuous with the pyloric portion.

The **pyloric portion of the stomach** *(pars pylorica ventriculi)* is the distal part of the stomach immediately adjacent to the **pyloric orifice** *(ostium pyloricum)* by means of which the stomach communicates with the duodenum.

The pyloric portion consists of the **pyloric antrum** *(antrum pyloricum)*, which is the widest and contiguous with the body part, and a narrow part called the **pyloric canal** *(canalis pyloricus)* whose diameter is the same as that of the adjacent part of the small intestine (the duodenum).

The cardiac portion, fundus, and body make up that part of the stomach which stretches downwards and to the right; the pyloric portion is the part which is directed upwards and to the right at an angle to the body of the stomach. At the junction with the pyloric antrum the body forms the lowest part of the cavity of the stomach.

The described shape of the stomach is encountered more frequently during X-ray examination and is compared to the shape of a fish-hook; another shape that can be seen on X-ray examination is that of a horn, in which case the body of the stomach lies almost transversely while the pyloric part is its continuation without angulation.

The surface of the stomach facing the front is the **anterior wall of the stomach** *(paries anterior ventriculi)*, that facing the back is the **posterior wall of the stomach** *(paries posterior ventriculi)*. The upper border of the stomach at the junction of the anterior and posterior walls is concave, shorter, and forms the **lesser curvature of the stomach** *(curvatura ventriculi minor)*. The lower border forming the lower junction of the walls of the stomach is convex and longer and is the **greater curvature of the stomach** *(curvatura ventriculi major)*.

At the junction of the body of the stomach with the pyloric portion the lesser curvature forms the **angular notch** *(incisura angularis)* while the greater curvature bears no noticeable marking here. Only during the digestion of food the body is separated from the pyloric portion (antrum) by a deep fold, which can be seen on X-ray. This constriction is usually seen on a cadaver also. The greater curvature bears the **cardiac notch** *(incisura cardiaca)* separating the cardiac portion from the fundus.

The wall of the stomach consists of three coats: outer—the peritoneum (serous coat), middle—muscular, and inner—mucous.

The **serous coat of the stomach** *(tunica serosa ventriculi)* (Fig. 440) is the visceral peritoneum enclosing the stomach, whose position, consequently, is intraperitoneal. Only narrow bands on the lesser and greater curvatures remain uncovered where the

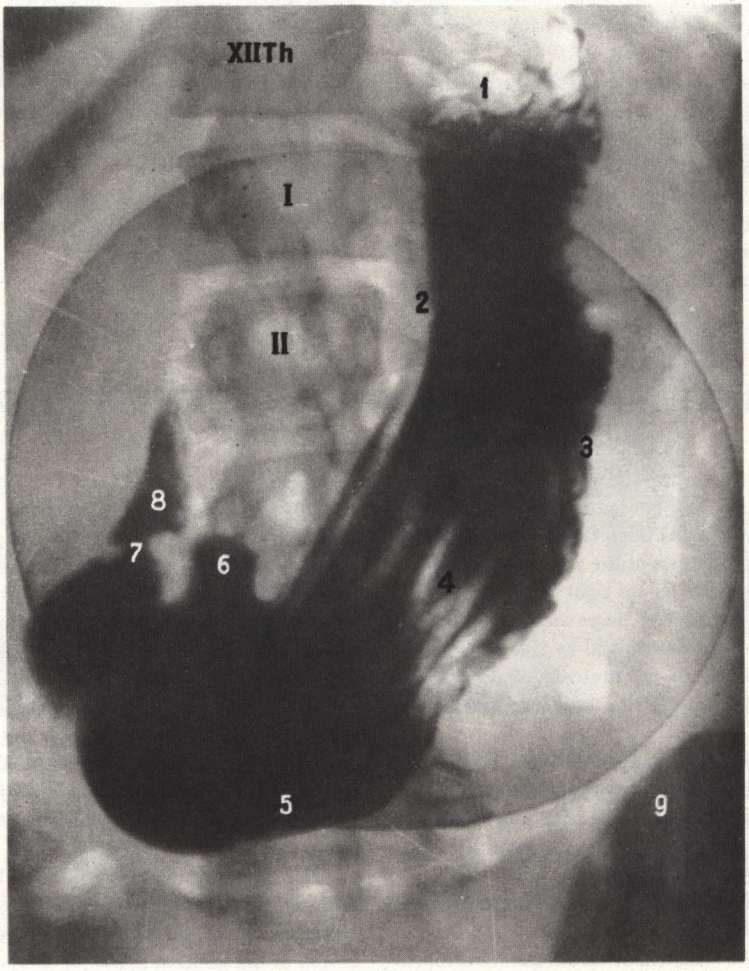

439. *Stomach* (radiograph).

1—fundus of stomach
2—lesser curvature of stomach
3—greater curvature of stomach
4—body of stomach (contrast medium between folds of mucous coat of stomach)
5—upper extremity of stomach
6—peristalsis wave
7—pylorus
8—duodenal bulb
9—iliac crest
XIITh—twelfth thoracic vertebra
IL—first lumbar vertebra
IIL—second lumbar vertebra

sheets of peritoneum covering the anterior and posterior walls meet to form the peritoneal ligaments of the stomach. Along the curvatures between the sheets of peritoneum pass blood and lymph vessels, the nerves of the stomach, and regional lymph nodes are invested.

A small area of the posterior wall of the stomach to the left of the cardiac portion, where the wall is in contact with the diaphragm, is not covered by the peritoneum. A peritoneal fold arising from the extreme left part of the lesser curvature passes to the diaphragm; this is the gastrophrenic ligament *(ligamentum gastrophrenicum)*. Its right segment runs to the inferior surface of the liver and forms the hepatogastric ligament *(ligamentum hepatogastricum)* which is continuous further to the right with a ligament connecting the first part of the duodenum with the porta hepatis and is called the hepatoduodenal ligament *(ligamentum hepatoduodenale)*.

These three ligaments make up the lesser omentum *(omentum minus)*.

The peritoneal fold arising from the greater curvature on the left side connects the fundus of the stomach with the spleen and is known as the gastrosplenic ligament *(ligamentum gastrolienale)* (see Fig. 476); the splenic vessels and nerves pass in it. From the greater curvature of the body of the stomach and the pyloric portion

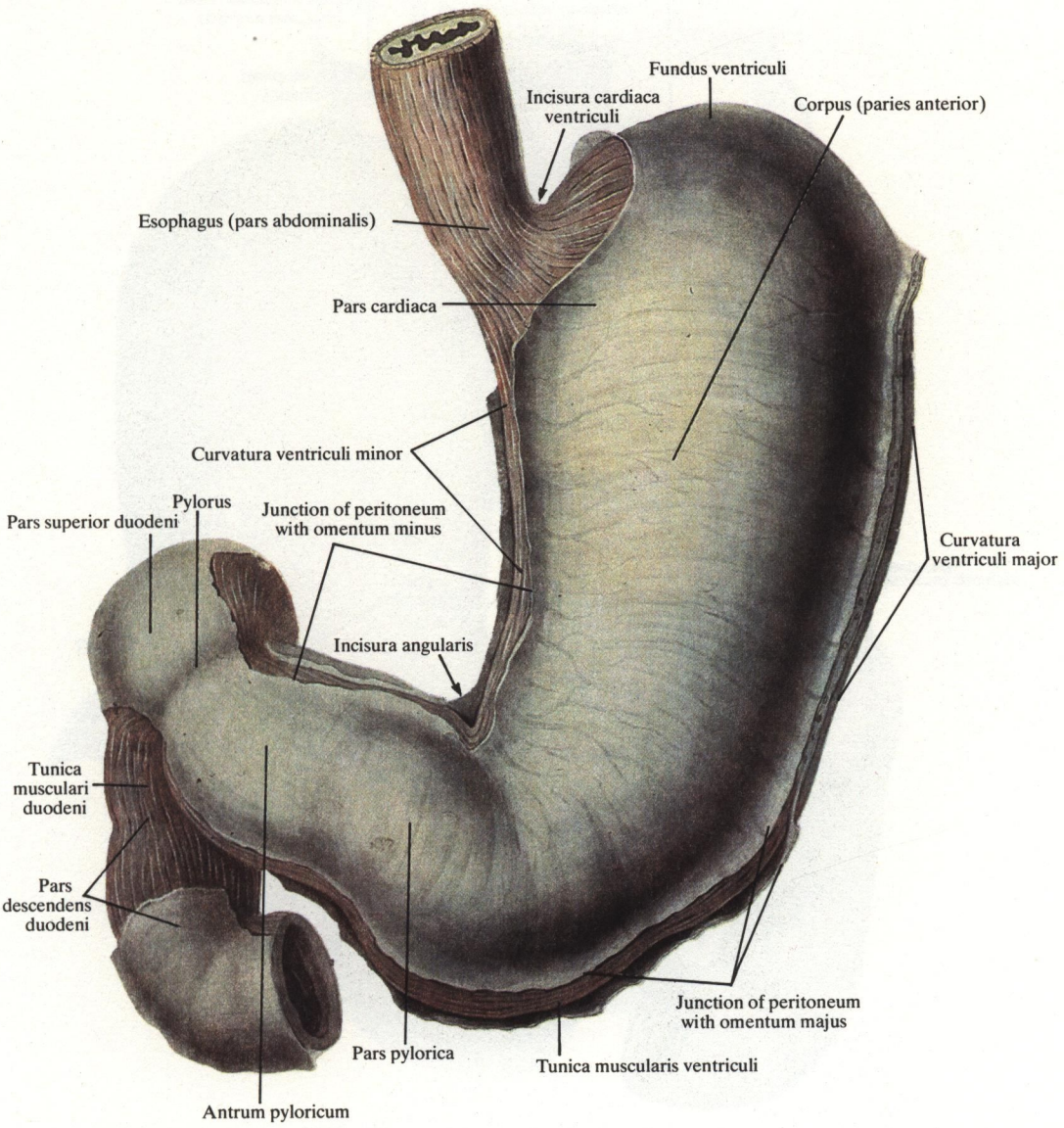

440. *Stomach (ventriculus) and duodenum* ($^1/_2$).

(Anterior wall of stomach.)

stretches the gastrocolic ligament *(ligamentum gastrocolicum)* to the transverse colon. Below the level of the transverse colon this ligament descends in front of the intestinal loops to the true pelvis and thus forms the anterior two layers of the greater omentum *(omentum majus)* (see Fig. 474).

The **muscular coat of the stomach** *(tunica muscularis ventriculi)* consists of three layers: outer (longitudinal), middle (circular), and deep (oblique).

The outer, **longitudinal layer** *(stratum longitudinale)* is a continuation of the longitudinal layer of the oesophagus and is thickest

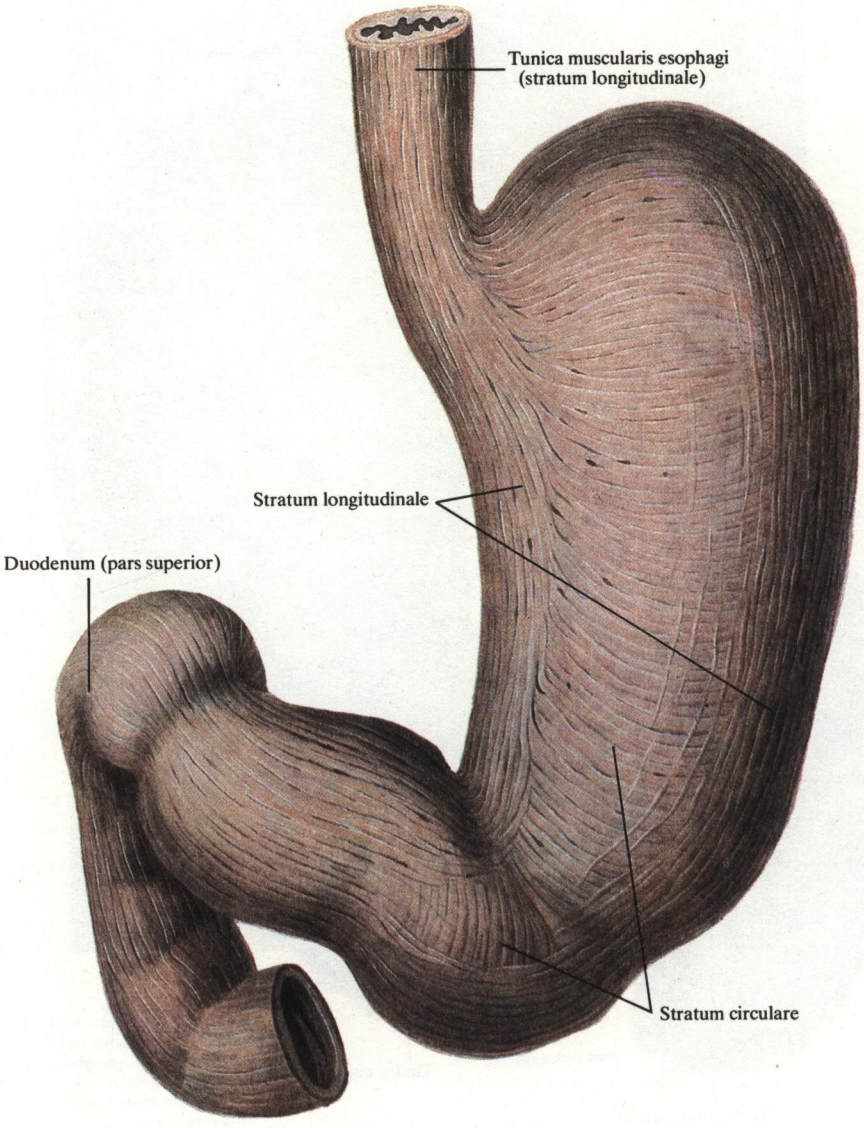

441. *Muscular coat of stomach and duodenum (tunica muscularis ventriculi et duodeni)* ($^1/_2$).
(Serous coat is removed.)

in the region of the lesser curvature. Where the body of the stomach is continuous with the pyloric portion the fibres of the longitudinal layer spread out fanwise on the anterior and posterior walls of the stomach and interlace with the fibres of the next, circular layer. In the region of the greater curvature and fundus the longitudinal muscle fibres form a thinner layer but over a larger area.

The middle, **circular layer** *(stratum circulare)* is a continuation of the circular layer of the oesophagus. It is an uninterrupted layer enclosing the stomach completely and is less developed in the re-

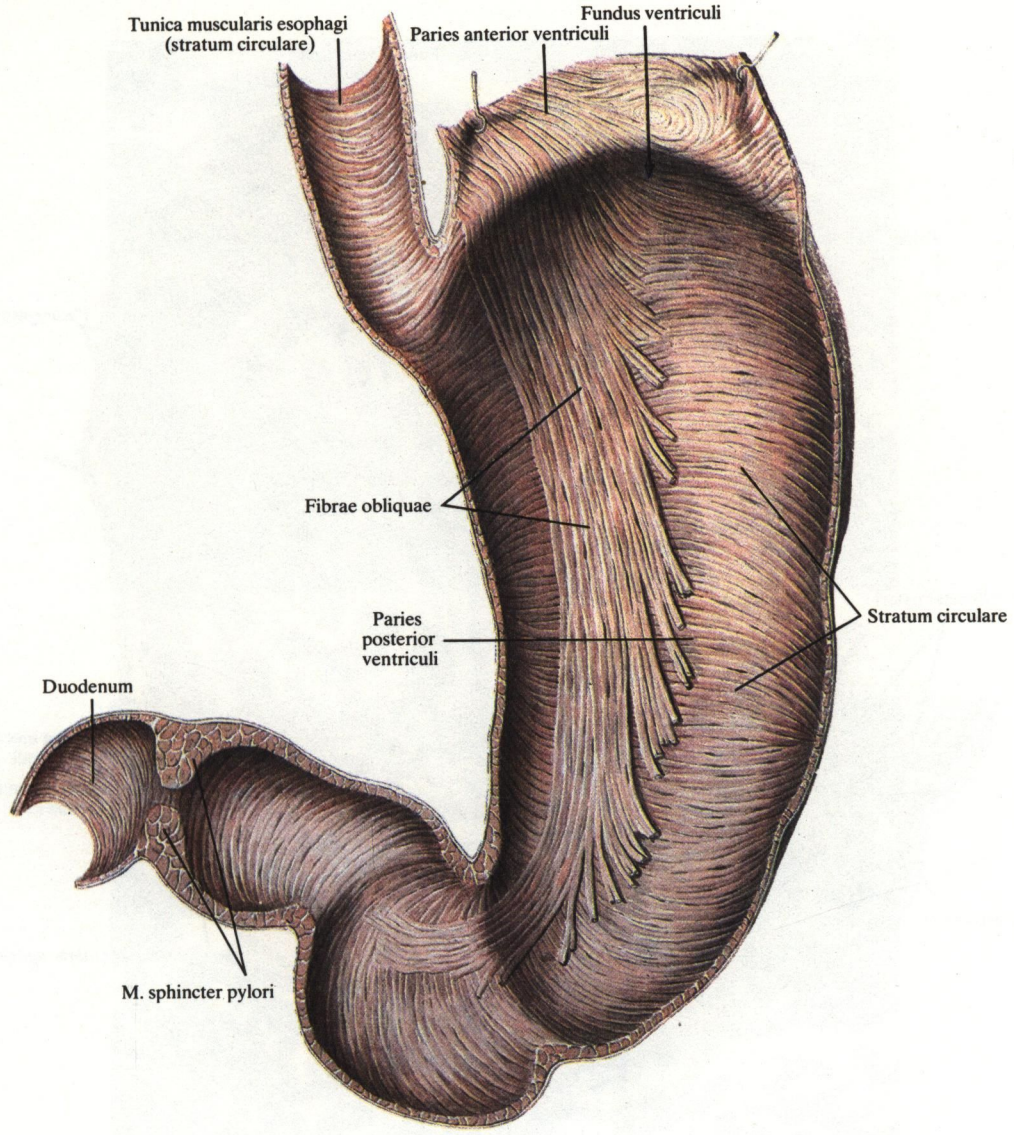

442. *Muscular coat of stomach;* inner surface of posterior wall ($^1/_2$).
(Mucous and submucous coats are removed.)

gion of the fundus but forms a pronounced thickenings called the **pyloric sphincter** *(musculus sphincter pylori)* in the region of the pylorus (Fig. 443).

The inner layer is formed of **oblique fibres** *(fibrae obliquae)* (Fig. 442) occurring not as continuous layer but in separate groups. The muscular bundles embrace the cardiac portion of the stomach like a loop and pass over to the anterior and posterior walls of the body. Contraction of this muscular loop is just what is responsible for the presence of the cardiac notch *(incisura cardiaca)*. In the vicinity of the lesser curvature the oblique fibres change to longitudinal.

The **mucous coat**, or **membrane, of the stomach** *(tunica mucosa ventriculi)* is a continuation of the mucous coat of the oesophagus. An easily detectable serrated line is the boundary between the epi-

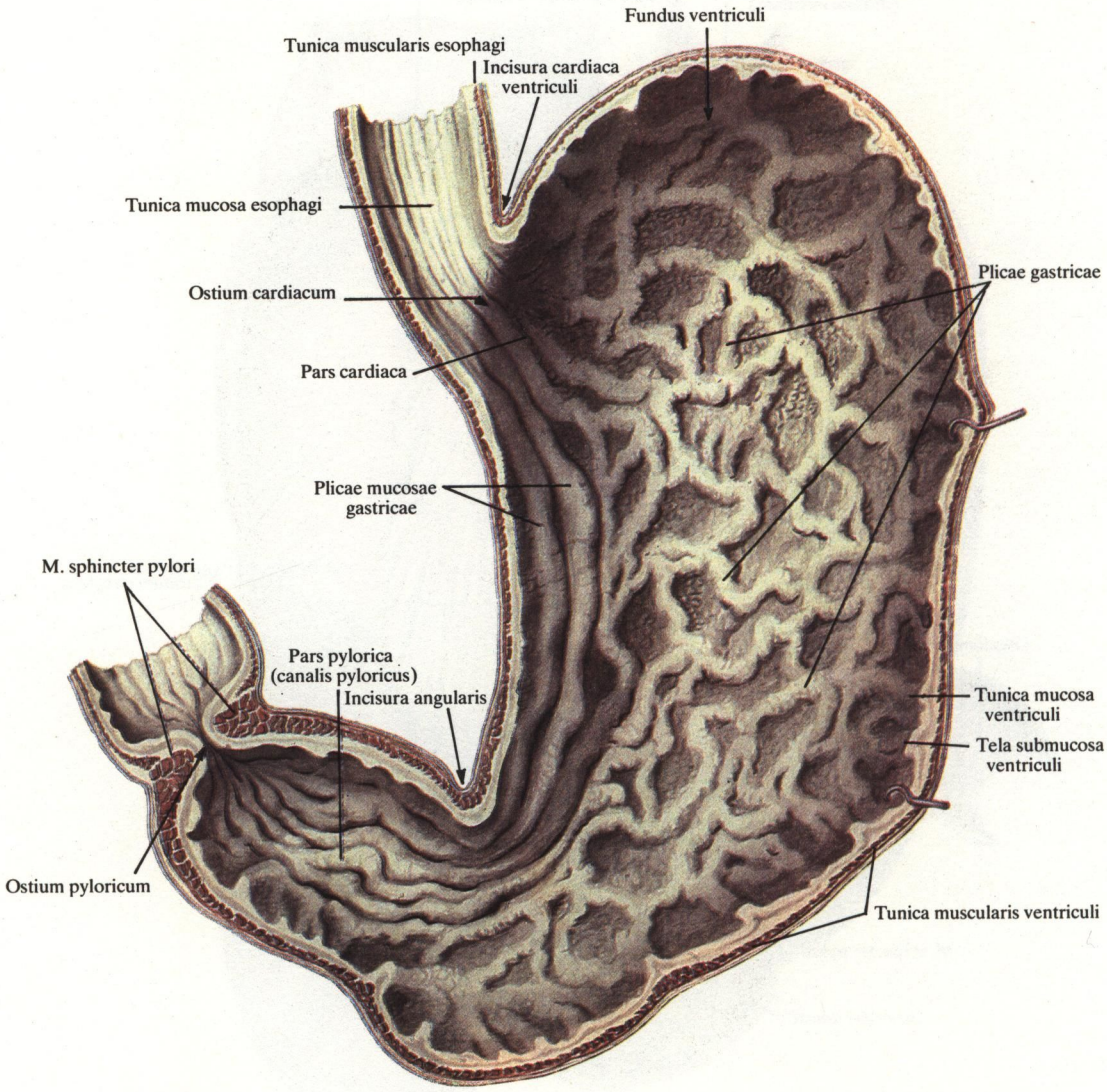

443. *Mucous coat (membrane) of stomach (tunica mucosa ventriculi);* inner surface of posterior wall ($^1/_2$).

thelium of the mucous membrane of the oesophagus and that of the stomach. A fold of mucous membrane is always present at the level of the pylorus corresponding to the position of the sphincter. The mucous coat of the stomach is 1.5 to 2 mm thick. It forms very many **gastric folds** *(plicae gastricae)*, mainly on the posterior wall.

The folds differ in length and direction: close to the lesser curvature there are long longitudinal folds which limit a smooth area of the mucous membrane known as the gastric gutter. The folds on the other areas of the wall vary greatly in direction, and longer folds connected to one another by shorter folds are distinguished. The direction and number of longitudinal folds are more or less constant and in a living person are easily detected on X-ray examination with contrast media. When the stomach is distended the folds are smoothed out.

A

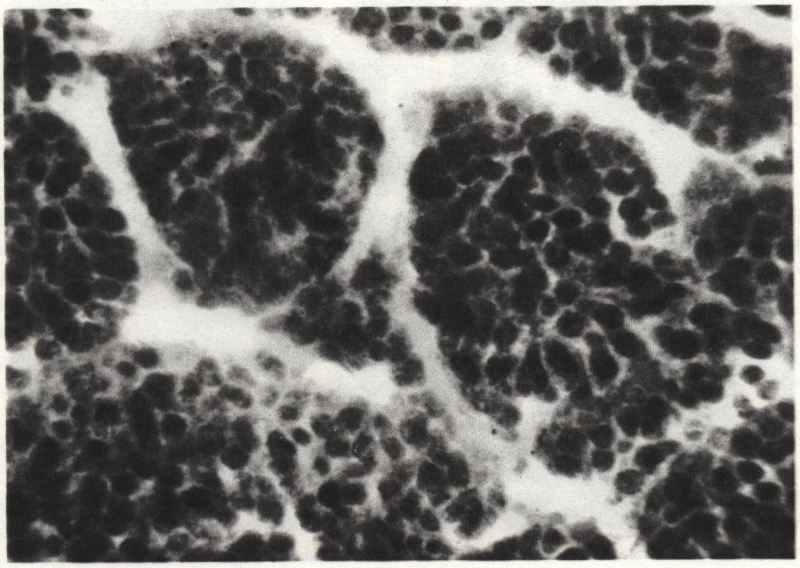

B

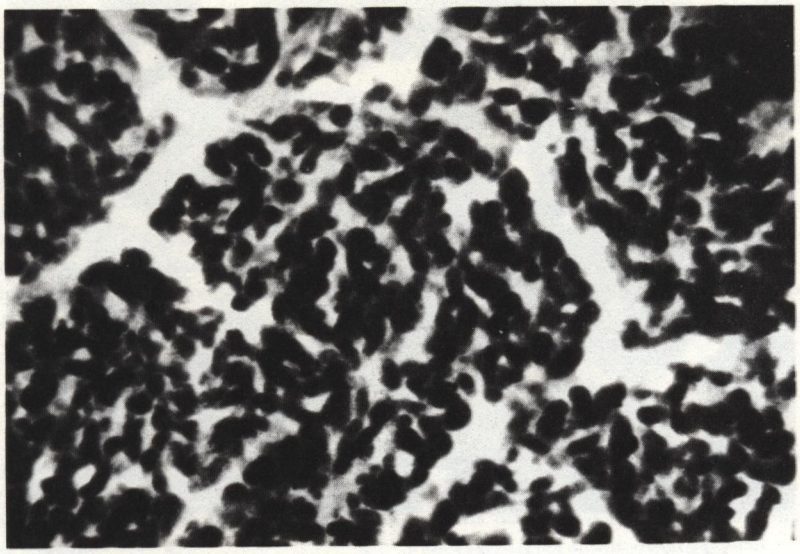

444. *Glands of mucous coat of stomach* (specimens prepared by V. Popova). (Photograph, × 12.)

(Area of totally stained mucous coat of stomach.)

A—region of lesser curvature, middle parts (12-year-old boy).
B—region of lesser curvature, nearer to pylorus (15-year-old boy).

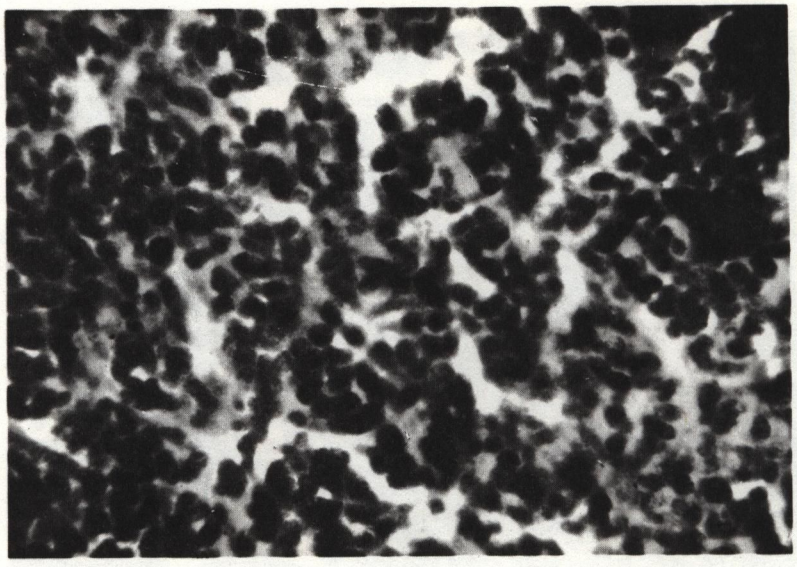

C

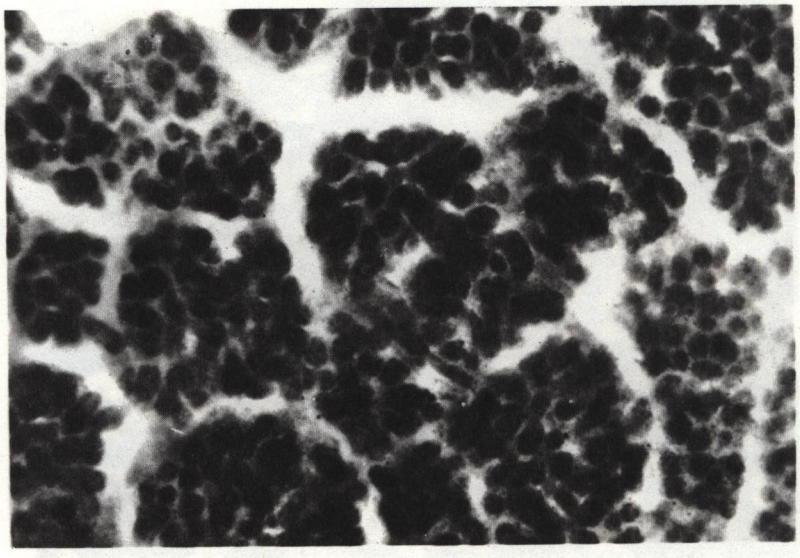

D

444 (continued). *Glands of mucous coat of stomach* (specimens prepared by V. Popova). (Photograph, × 12.)

(Area of totally stained mucous coat of stomach.)

C—region of fundus (15-year-old boy),
D—region of body (12-year-old boy).

The mucous coat of the stomach has its own **lamina muscularis mucosae** and is separated from the muscular coat by a well developed loose **submucous coat** *(tela submucosa)*; these two coats are responsible for the formation of the folds.

The mucous coat of the stomach is divided into small, 1 to 6 mm in diameter, **gastric areas** *(areae gastricae)* (Fig. 444) on which are small 0.2 mm wide pits called **gastric foveolae** *(foveolae gastricae)*. The foveolae are surrounded by **villous folds** *(plicae villosae)* which are most pronouced in the region of the pylorus. One or two ducts of the gastric glands open in each foveola. **Gastric glands proper** *(glandulae gastricae propriae)* occurring in the region of the fundus and body and consisting of chief and parietal cells, and **pyloric glands** *(glandulae pyloricae)*, consisting of chief cells alone, are distinguished. **Gastric lymphatic nodules** *(folliculi lymphatici gastrici)* are embedded in the mucous coat (predominantly in the pyloric portion).

Topography of the stomach. The greater part of the stomach is situated to the left of the midplane of the body, occupying the left hypochondric and epigastric regions.

Skeletopically, the entry into the stomach is to the left of the vertebral column on a level with the tenth or eleventh thoracic vertebra; the exit is to the right of the vertebral column on a level with the twelfth thoracic or first lumbar vertebra.

The upper (vertical in a horn-shaped stomach) part of the lesser curvature stretches along the left border of the vertebral column, the lower part crosses the vertebral column from left to right.

The posterior wall of the stomach in the region of the fundus is in relation with the spleen; the other parts of the posterior wall adjoin organs situated at the back of the abdomen: the left suprarenal gland, the upper end of the left kidney, the pancreas, the aorta and the vessels arising from it.

The stomach is displaced during respiration and when the adjacent hollow organs (the transverse colon) are filled. The cardiac and pyloric portions of the stomach are less mobile, the other portions are distinguished by considerable ability to displace. The lowest point (lower pole) of the greater curvature in a hook-like shape and vertical position of the stomach descends to the level of a line drawn between the iliac spines *(linea biiliaca)* and sometimes lies below it.

The fundus of the stomach is below the dome of the left half of the diaphragm. The lesser curvature and upper portion of the anterior wall are in relation with the inferior surface of the left lobe of the liver. The anteroinferior surface of the body and pyloric portion adjoin the costal part of the diaphragm and the anterior abdominal wall corresponding to the epigastrium. The left part of the greater curvature is related to the visceral surface of the spleen; the other parts, stretching to the right, are in relation with the transverse colon.

If the stomach is horn-shaped and its position is more horizontal, the greater curvature lies on a level with a line connecting the ends of the tenth ribs or on a level with the umbilicus.

The **age features** of the shape and position of the stomach are as follows: the convexity of the fundus and greater curvature of the stomach of a newborn are less pronounced, while the shape of the stomach is almost cylindrical; the position is almost vertical, the capacity reaches 150 cm^3 but increases very rapidly in the first days of life. The stomach of infants is pear-shaped and situated at a higher level because it is usually displaced by the inflated intestinal loops. Later the stomach gradually takes a more horizontal position. The stomach of infants is almost completely covered by the liver.

Innervation: the left gastric (coeliac) plexus *(plexus gastrici*, s. *coeliacus)*.

Blood supply: the right and left gastric arteries (*arteriae gastricae dextra* et *sinistra*) pass to the lesser curvature; the right and left gastro-epiploic arteries (*arteriae gastroepiploicae dextra* et *sinistra*) approach the greater curvature; the fundus is supplied by the short gastric arteries *(arteriae gastricae breves)* from the splenic artery *(arteria lienalis)*.

The lymph is drained from the walls of the stomach into the regional lymph nodes situated on the lesser and greater curvatures.

THE SMALL INTESTINE

The **small intestine** *(intestinum tenue)* (Figs 445–449, 475) is that part of the digestive tract which commences at the pylorus of the stomach and ends by the ileocolic orifice at the junction between the small and large intestine.

The small intestine is made up of three parts: the duodenum, the jejunum, and the ileum. The two last-named constitute its mesenteric part (mesenterial intestine).

The small intestine is the longest (up to 5 m) portion of the digestive tract; its mesenteric part occupies almost the whole lower storey of the abdominal cavity and partly the cavity of the true pelvis. Its diameter is irregular, measuring 4–6 cm in the proximal and 2.5–3.0 cm in the distal segment.

The duodenum is characteristically almost entirely retroperitoneal while the mesenterial intestine is intraperitoneal and has a mesentery *(mesenterium)*.

THE DUODENUM

The **duodenum** (Figs 446, 471–473, 476) begins under the liver at the level of the body of the twelfth thoracic or first lumbar vertebra, to the right of the vertebral column. It stretches from the pylorus of the stomach from left to right and to the back, then curves downwards and descends in front of the right kidney to the level of the second or upper part of the third lumbar vertebra; here

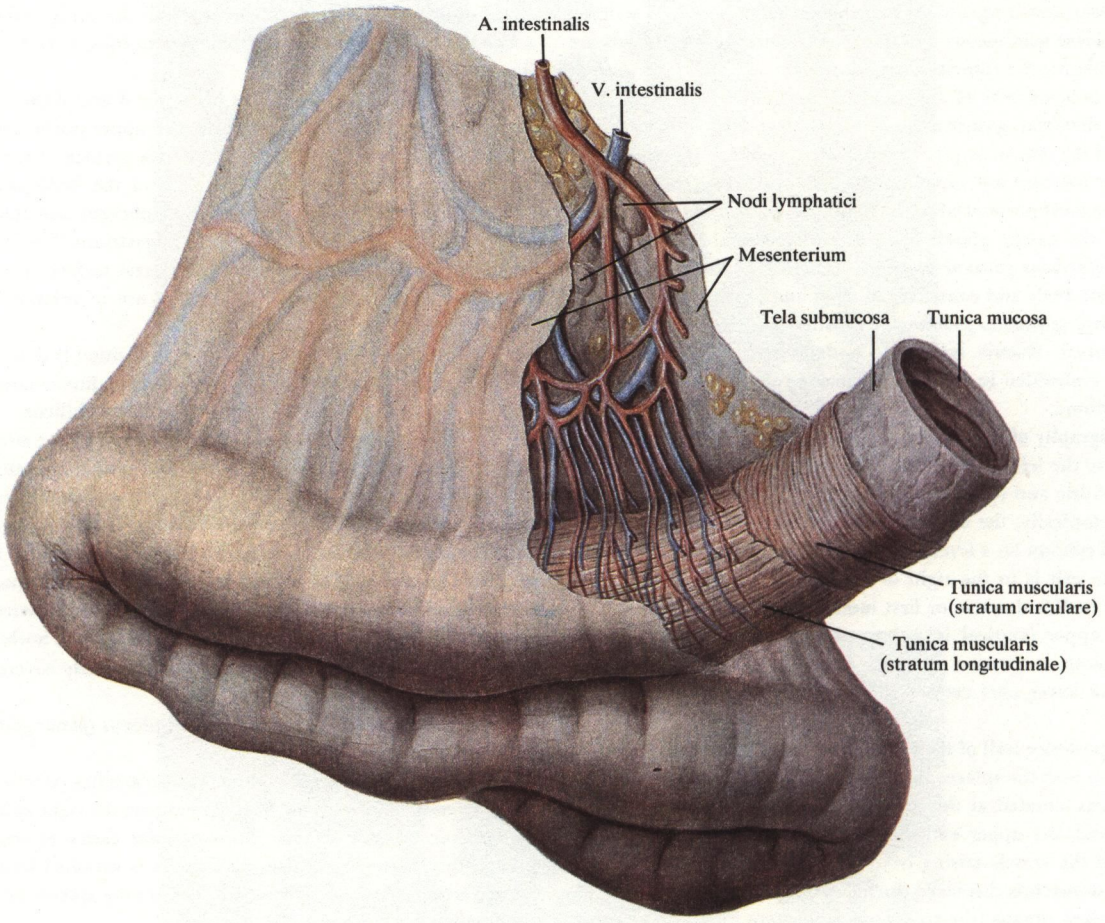

445. ***Small intestine (intestinum tenue)*** ($^1/_2$).
(Loop of mesenteric part of small intestine.)

it turns to the left and at first passes almost horizontally crossing the inferior vena cava in front, then ascends obliquely in front of the abdominal aorta and, finally, it is continuous with the jejunum at the level and to the left of the first or second lumbar vertebra. Thus, the duodenum forms as if a horseshoe or an incomplete ring embracing the head and partly the body of the pancreas superiorly, on the right side, and inferiorly.

Its beginning is called the **first part of the duodenum** *(pars superior duodeni)*, next come the **second part of the duodenum** *(pars descendens duodeni)*, and the **third part of the duodenum** *(pars horizontalis* [*inferior*] *duodeni)* continuous with the **fourth part of the duodenum** *(pars ascendens duodeni)*. The **superior flexure of the duodenum** *(flexura duodeni superior)* forms at the junction of the first and second parts; the **inferior flexure of the duodenum** *(flexura duodeni inferior)* forms where the second part is continuous with the third part; a sharper **duodenojejunal flexure** *(flexura duodenojejunalis)* forms at the junction between the duodenum and the jejunum.

The duodenum is 27–30 cm long. Its diameter is biggest in the second part where it measures 4.7 cm. The first part adjoining the pylorus is dilated and because of the shape of its X-ray image is known as the duodenal bulb. The duodenum is slightly constricted in the middle of the second part, where the right colic artery crosses it, and at the junction of the third and fourth parts, where it is crossed by the descending superior mesenteric vessels.

The wall of the duodenum consists of three coats: serous, muscular, and mucous. Only the initial portion of the first part (for a length of 2.5–5.0 cm) is covered by the peritoneum on three sides and is, therefore, mesoperitoneal; the walls of the second and third

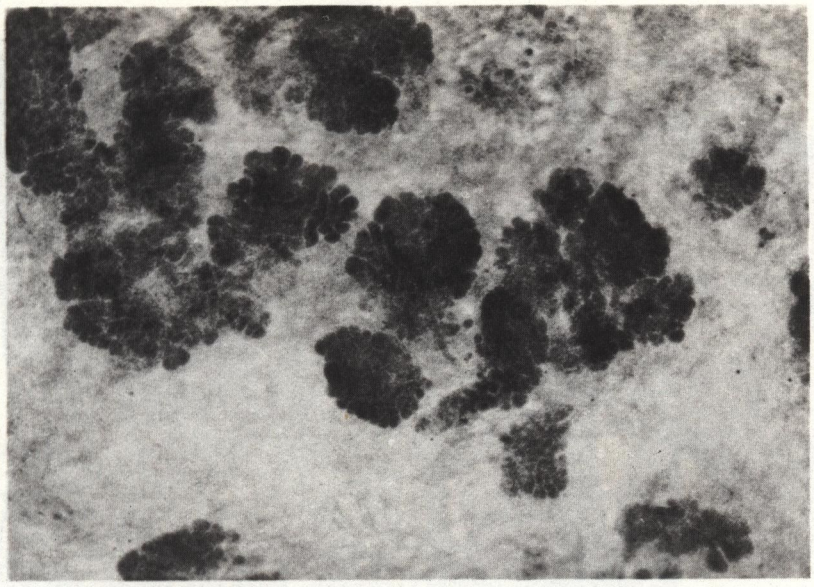

446A. *Duodenal glands* (specimen prepared by L. Lomakina).
(Photomicrograph.)
(Group of glands from totally stained duodenal wall.)

446B. *Duodenal gland.*
(Photomicrograph.)
(Gland isolated from totally stained duodenal wall.)

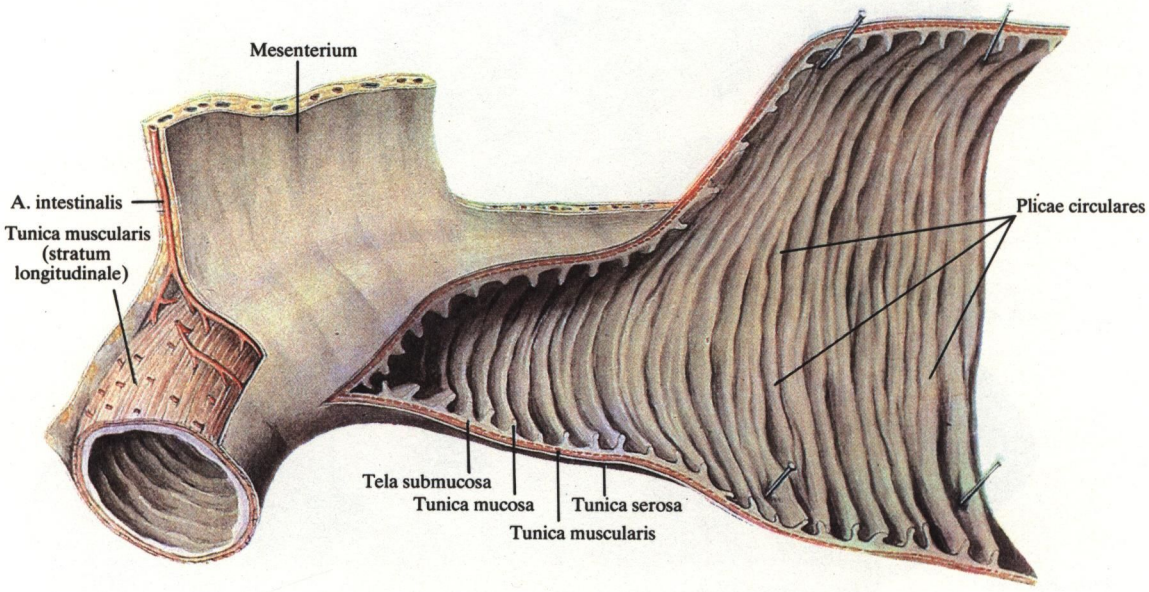

447. *Mucous coat of small intestine* ($^1/_1$).

(Segment of the jejunum, opened for a greater part of its length; the serous coat is partly removed; the longitudinal layer of the muscular coat can be seen.)

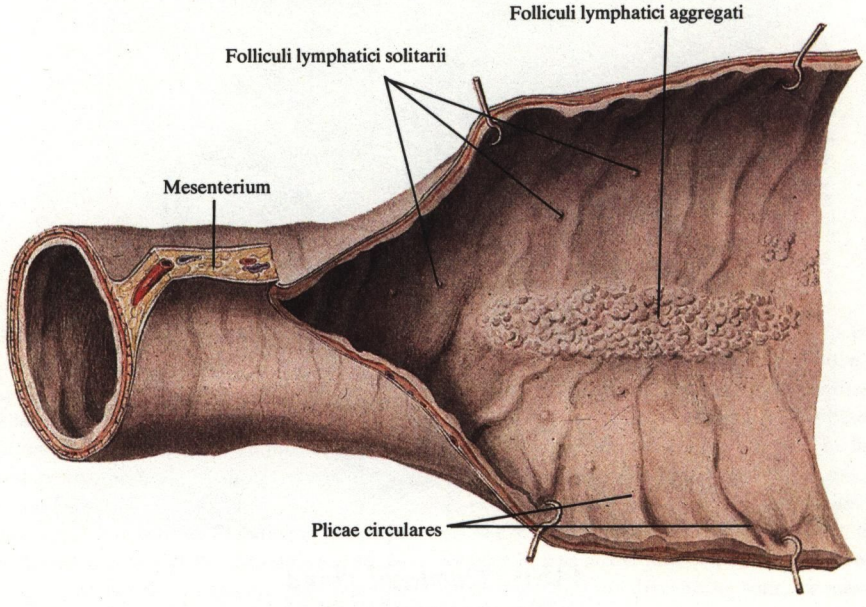

448. *Mucous coat of small intestine* ($^1/_1$).

(Segment of the ileum partly opened along the mesenteric border.)

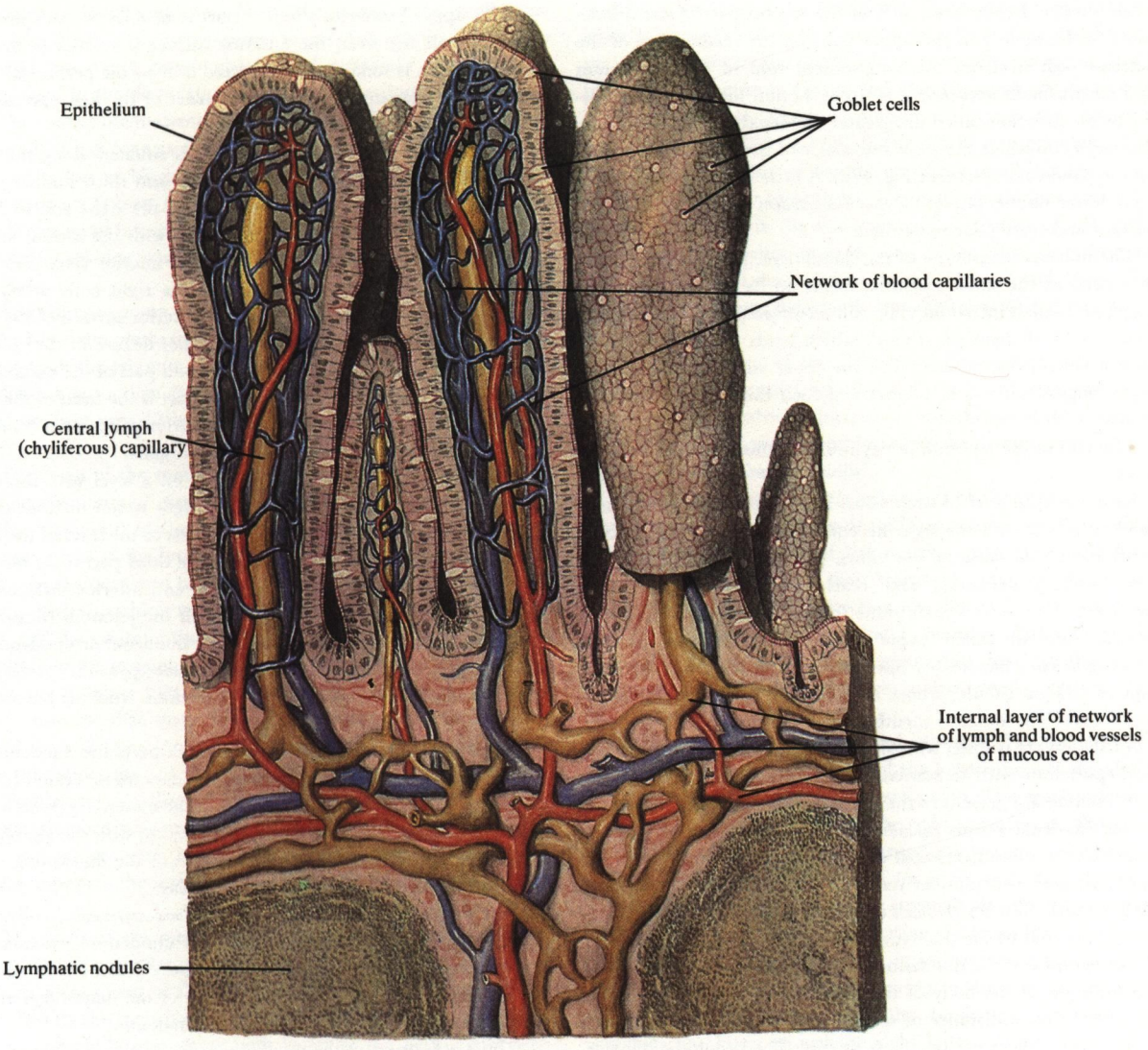

449. ***Villi of ileum*** (represented schematically).

(Arterial vessels are coloured red, venous—blue; lymph vessels are yellow.)

parts, which are situated retroperitoneally, have three coats only in the areas which are covered by the peritoneum, whereas in the other regions they are composed of two coats, mucous and muscular, which are covered by the adventitia.

The **muscular coat of the duodenum** *(tunica muscularis duodeni)* is 0.3–0.5 mm thick and is thicker than that in the other part of the small intestine. It is made up of two layers of smooth muscles: an outer longitudinal and an inner circular layer.

The **mucous coat, or membrane, of the duodenum** *(tunica mucosa duodeni)* is composed of an epithelial layer with an underlying connective-tissue lamina muscularis mucosae and a layer of submucous areolar tissue separating the mucous coat from the muscular. The mucous membrane forms **longitudinal folds** *(plicae longitudinales)* in the first part of the duodenum and **circular folds** *(plicae circulares)* in the second and third parts. The circular folds are always present and occupy one half or two thirds of the duodenal

circumference. In the lower half of the second part of the duodenum (less frequently in the upper half) on the medial area of the posterior wall stretches the **longitudinal fold of the duodenum** *(plica longitudinalis duodeni)*; it is up to 11 mm long and ends distally by an elevation called the **greater duodenal papilla** *(papilla duodeni major)* on whose apex are the orifice of the common bile duct and the pancreatic duct (see Fig. 472). A little above it on the apex of the **lesser duodenal papilla** *(papilla duodeni minor)* opens an inconstant accessory pancreatic duct.

The mucous membrane of the duodenum, just like that of the other parts of the small intestine, forms on its surface finger-like projections called **intestinal villi** *(villi intestinales)* (Fig. 449). There are up to 40 of them per 1 mm^2, which lends the mucous membrane a velvety appearance. The duodenal villi are foliate, their height ranges from 0.5 to 1.5 mm and their thickness, from 0.2 to 0.5 mm.

The villi in the jejunum are cylindrical; those in the ileum are club-like.

In the central part of each villus is a lymphatic lacteal vessel. Blood vessels stretch through the entire thickness of the mucous membrane to the base of the villus, penetrate it, branch out to form capillary networks, and reach the apex of the villus (Fig. 449). The mucous membrane forms pits around the base of the villi; these are called crypts and the orifices of the **intestinal glands** *(glandulae intestinales)* open on them. The glands have the shape of straight tubules whose floor reaches the lamina muscularis mucosae. The mucous membrane of the duodenum, the villi, and of the crypts is lined with simple prismatic or cylindrical bordered epithelium with an admixture of goblet cells; cells of glandular epithelium are present in the deepest part of a crypt. Branching tubular **duodenal glands** *(glandulae duodenales)* (Fig. 446) are embedded in the submucous coat of the duodenum, most are in the upper part and their number reduces towards the lower part. Solitary lymphatic follicles *(folliculi lymphatici solitarii)* are found along the mucous coat of the duodenum.

Topography of the duodenum. The first part of the duodenum is to the right of the body of the first lumbar or twelfth thoracic vertebra and for a distance of several centimetres it lies intraperitoneally and is therefore relatively mobile. The hepatoduodenal ligament *(ligamentum hepatoduodenale)* passes from its upper border. The upper border of the first part is in relation with the quadrate lobe of the liver, the anterior surface is related to the gall bladder which is sometimes connected to it by the peritoneal cysticoduodenal ligament. The inferior border of the first part adjoins the head of the pancreas.

The second part of the duodenum is situated along the right border of the bodies of the first, second, and third lumbar vertebrae. It is covered by the peritoneum on the right and in front. Posteriorly, the second part is in relation with the medial area of the right kidney and, to the left, with the inferior vena cava. The root of the transverse mesocolon with the right colic artery embedded in it crosses the middle of the anterior surface of the duodenum. Above this site, the right (hepatic) flexure of the colon is related to the anterior surface of the second part of the duodenum.

At the medial border of the second part is the head of the pancreas along whose border passes the superior pancreaticoduodenal artery which gives off branches to both organs.

The third part of the duodenum is on a level with the third lumbar vertebra which it crosses from right to left in front of the inferior vena cava. The fourth part ascends to the level of the body of the first (second) lumbar vertebra. The third part is retroperitoneal; the peritoneum covers its anterior and inferior surfaces and only the junction of the duodenum with the jejunum (flexure) is intraperitoneal. The peritoneal **superior duodenal** or **duodenojejunal fold** (*plica duodenalis superior* s. *plica duodenojejunalis*) passes here to the antimesenteric border of the duodenum from the base of the transverse mesocolon (see Fig. 476).

At the junction of the third and fourth parts the duodenum is crossed almost vertically by the superior mesenteric vessels (artery and vein), and on the left, by the root of the mesentery *(radix mesenterii)*. Posteriorly, the fourth part is in relation with the abdominal aorta. The upper border of the third part of the duodenum is related to the head and body of the pancreas.

The duodenojejunal flexure *(flexura duodenojejunalis)* is fixed in position by the **suspensory muscle of the duodenum** *(musculus suspensorius duodeni)* and a ligament. The muscle consists of smooth muscle fibres; it arises from the left crus of the diaphragm and is inserted into the muscular coat of the duodenum.

The age features of the duodenum: in children it is situated on a higher level and its shape is more ring-like.

THE MESENTERIAL INTESTINE

The mesenteric part of the small intestine, called the mesenterial intestine (Figs 445, 475) is in the lower storey of the abdominal cavity, i.e. below the level of the transverse line connecting the ends of the tenth ribs, under the transverse mesocolon. It commences at the duodenojejunal flexure to the left of the first (second) lumbar vertebra and ends in the iliac fossa on a level with the body of the fourth lumbar vertebra, at the ileocaecal junction. The mesenterial intestine reaches 5 m in length and its diameter measures 4.8 cm in the initial portion and 2.7 cm in the distal portion. It is intraperitoneal, i.e. completely covered by the visceral peritoneum, except for a narrow strip at the attachment of the mesentery. The mesentery arises on the posterior wall of the abdominal cavity and is a fold (duplicature) of the peritoneum. Its free border surrounds the small intestine as if suspending it, while on the posterior wall it is continuous with the parietal peritoneum. The site of origin of the mesentery from the posterior abdominal wall is an oblique line stretching downwards from left to right, from the root of the transverse mesocolon to the ileocaecal junction. This line is the root of the mesentery *(radix mesenterii)* running from the second lumbar vertebra on the left to the sacro-iliac joint on the right.

The blood and lymph vessels and the nerves of the small intestine enter the root of the mesentery to pass between its layers. The regional mesenteric lymph glands *(nodi lymphatici mesenterici)* are also lodged in the duplicature between the peritoneal layers.

The root of the mesentery is 15–20 cm long, while the free border is about 5 m long as a result of which the small intestine forms very many (up to 16) coils, or loops (see Fig. 475). The width of the mesentery is least at the beginning and end of the mesenteric part of the small intestine and greatest in its central portions. This determines the degree of mobility and displacement of the intestinal loops.

According to some signs (see below), two portions are distinguished in the mesenterial intestine: the proximal two thirds of its length form the jejunum, the distal one third, the ileum. There is no distinct borderline between them. The extreme distal part of the ileum is in turn distinguished as the terminal ileum *(ileum terminale)*.

The loops of the small intestine are marked by a more or less definite position and direction: six or seven loops of the proximal portion (jejunum) of the intestine lie horizontally occupying the left upper part of the lower storey of the abdominal cavity and the umbilical region; seven or eight loops of the distal portion (ileum) have a vertical position and are in the hypogastrium, right iliac region, and the cavity of the true pelvis. The last loops of the ileum, proximal to the terminal part, lie in the true pelvis as the result of which the terminal part is directed upwards and to the right (ascends) into the iliac fossa. Besides, the intestinal loops lie in two layers: some of them (one third) are close to the surface, the others (two thirds) occupy a deeper position.

Two borders are distinguished in the mesenterial intestine: the mesenteric border by means of which it is attached to the mesentery and an opposite, free (antimesenteric) border. Vessels and nerves approach the intestinal wall in the region of the mesenteric border.

The walls of the mesenterial intestine are composed of three coats: serous, muscular, and mucous.

The **serous coat of the small intestine** *(tunica serosa intestini tenuis)* invests the intestine on all sides except for a narrow strip on the mesenteric border where both layers of the peritoneum separate on approaching the intestinal wall.

The serous coat is connected to the underlying tissue of the muscular coat by an areolar **subserous coat** *(tela subserosa)*.

The **muscular coat of the small intestine** *(tunica muscularis intestini tenuis)* consists of two layers of smooth muscle fibres; an outer **longitudinal layer** *(stratum longitudinale)* and an inner **circular layer** *(stratum circulare)*.

The **mucous coat,** or **membrane, of the small intestine** *(tunica mucosa intestini tenuis)* is formed of an epithelial covering with underlying lamina muscularis mucosae and a submucous coat (tela submucosa). The mucous membrane forms **circular folds** *(plicae circulares)* (Fig. 447), bears **intestinal villi** *(villi intestinales)*, and has crypts with openings of the **intestinal glands** *(glandulae intestinales)*, and **lymphatic follicles** *(folliculi lymphatici)*, i.e. it has all the elements which (except for the duodenal glands) are described above in the mucous coat of the duodenum. The mucous coat of the mesenterial intestine differs in structure from that of the duodenum in that it has less circular folds, which gradually reduce in number from the jejunum to the ileum and almost completely disappear in the terminal ileum. The total number of folds in the small intestine ranges from 500 to 1200. Their height also gradually diminishes from the beginning to the end of the small intestine.

The villi in the mesenterial intestine are thinner and a little shorter than those in the duodenum. The number of villi also reduces from the beginning to the end of the small intestine: there are 30 to 40 per 1 mm^2 of them in the jejunum and 18 to 30 per 1 mm^2 in the ileum; the length and thickness of the villi also diminish.

At the junction of the ileum and the caecum the **ileocolic orifice** *(ostium ileocaecale)*, by means of which they communicate, is surrounded by a valve of the mucous membrane of the ileum. The valve is funnel-shaped and projects into the caecum; it is called the **ileocolic valve** *(valva ileocaecalis)*.

The **submucous coat** *(tela submucosa)* of the mesenterial intestine contains **solitary lymphatic nodules** *(folliculi lymphatici solitarii)* which reach the surface of the mucous coat; these follicles are the size of a millet and their number comes to 200. Besides, in this part of the small intestine, on the antimesenteric border, are found **aggregated lymphatic nodules** *(folliculi lymphatici aggregati)* (Fig. 448). The aggregates are 2–10 cm long, 1–3 cm wide, and their number in the small intestine ranges from 30 to 40.

Topography of the mesenterial intestine. The mesenterial intestine occupies the central part of the lower storey of the abdominal cavity below the transverse mesocolon. The small intestine is bounded by the ascending (on the right), transverse (above), and descending (on the left) colon. Anteriorly the intestinal loops are covered by the greater omentum (as if by an apron) descending from the greater curvature of the stomach and the inferior border of the transverse colon and separating the loops from the anterior abdominal wall. Posteriorly, the intestinal loops are in relation with the parietal peritoneum covering to the right of the root of the mesentery the third part of the duodenum, the head of the pancreas, the lower end of the right kidney, the right ureter, the right psoas major muscle; to the left of the root the parietal peritoneum covers the lower end of the left kidney, the left ureter, the left psoas major muscle, the abdominal aorta, the inferior vena cava, and the common iliac vessels. On the left and inferiorly the intestinal loops are related to the pelvic colon and its mesentery.

In the cavity of the true pelvis the intestinal loops are in relation with the urinary bladder anteriorly, the rectum posteriorly (with the uterus and its appendages in females).

The terminal ileum crosses the right psoas major muscle and the right common iliac vessels.

The **age features** of the mesenterial intestine: the initial part is located higher in children, sometimes on a level with the first lumbar vertebra; the terminal part (ileocaecal junction) is found high under the liver in the newborn but descends with age and may even be in the cavity of the true pelvis at old age. The relative

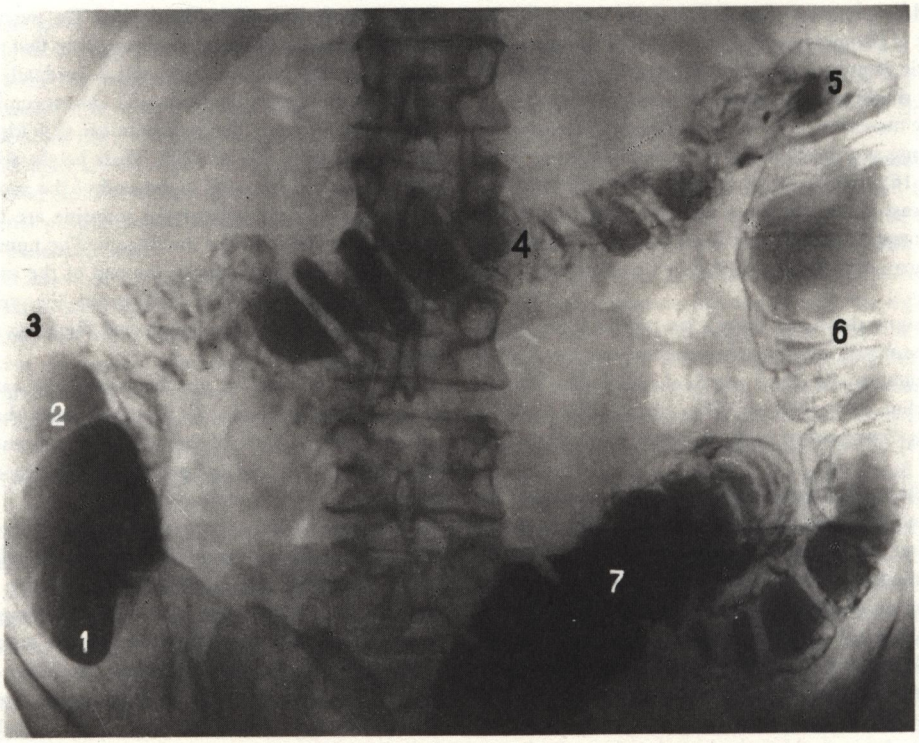

450. ***Large intestine*** **(radiograph).**

(Contrast medium completely fills the caecum and partly other parts of the large intestine.)

1—caecum
2—ascending colon
3—right flexure of colon
4—transverse colon
5—left flexure of colon
6—descending colon
7—pelvic colon

length of the intestine reduces with age: it is seven times the length of the body in the newborn and three-four times the length of the body in an adult.

The omentum covers the intestinal loops only partly in children under 7 years and completely by the age of 7.

Innervation: the duodenum—the coeliac plexus *(plexus celiacus)*, hepatic plexus *(plexus hepaticus)*, superior mesenteric plexus *(plexus mesentericus superior)*; the mesenterial intestine—the coeliac plexus *(plexus celiacus)*, superior mesenteric plexus *(plexus mesentericus superior)*.

Blood supply: the duodenum—the hepatic and superior mesenteric arteries (*arteriae hepatica communis* et *mesenterica superior*); the mesenterial intestine—superior mesenteric artery *(arteria mesenterica superior)*.

THE LARGE INTESTINE

The **large intestine** *(intestinum crassum)* (Figs 450-458, 475, 476) is the distal part of the digestive tract; it begins from the end of the small intestine at the ileocolic valve and terminates as the anus. It consists of three parts: the caecum, the colon, and the rectum. The colon in turn is separated into four parts: the ascending colon, the transverse colon, the descending colon, and the pelvic colon. The total length of the large intestine varies from 100 to 150 cm. Its calibre is 7-8 cm in the initial part (caecum) and 4-5 cm in the terminal part (the distal segment of the descending colon). The large intestine differs from the small intestine in position, shape, and structure.

The principal distinguishing signs of the large intestine are its larger calibre (4-5 cm) and the special arrangement of the muscular layers—the presence of muscular bands (taeniae coli), sacculations, and projections called appendices epiploicae. The longitudinal muscle fibres of the large intestine (except for the vermiform

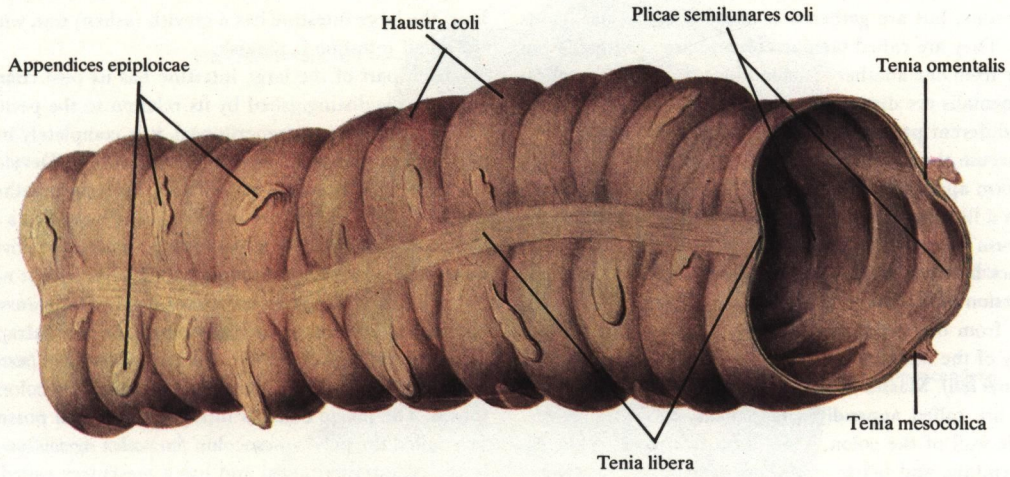

451. *Large intestine (intestinum crassum)* ($^2/_3$).
(Segment of the transverse colon.)

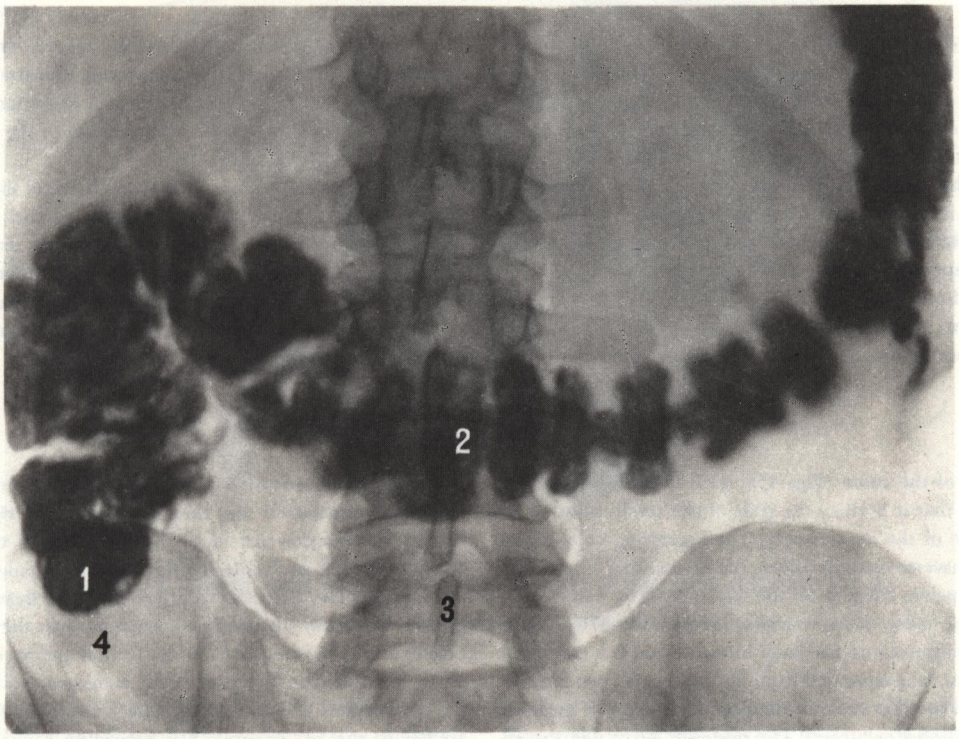

452. *Large intestine* (radiograph).

1—caecum
2—transverse colon
3—fifth lumbar vertebra
4—ileum

appendix and rectum) do not form a continuous layer, like that of the small intestine, but are gathered in three longitudinal bands 3–4 mm wide. They are called **taeniae coli** and are arranged at an equal distance from one another. **Taenia libera, taenia mesocolica,** and **taenia omentalis** are distinguished. Their position on the caecum and the different parts of the colon is described below.

On the caecum the three taeniae converge to meet at the base of the vermiform appendix and surround it as a continuous muscular layer. In a like manner they become wider as they reach the rectum and form a longitudinal muscular layer.

In the space between the taeniae the wall of the large intestine forms a succession of **sacculations of the colon** *(haustrae coli)* which are separated from one another by transverse grooves projecting into the cavity of the intestine as the **semilunar folds of the colon** *(plicae semilunares coli)*. Masses of fat enclosed in folds of the peritoneum, which are called **appendices epiploicae,** project from the grooves on the wall of the colon. They form two rows on the ascending, descending, and pelvic colon, one row on the transverse colon, and are absent on the caecum. In some cases adjacent appendices of one row fuse to form a single fold.

The large intestine differs from the small intestine also in colour: the large intestine has a greyish (ashen) tint, while the wall of the small intestine is pinkish.

Each part of the large intestine has its own characteristic features and is distinguished by its relation to the peritoneum.

The caecum is intraperitoneal, it is completely invested by the peritoneum and is devoid of the mesentery. Developmental variants are often encountered, with the caecum (together with the ascending colon and the terminal ileum) attached to a common ileocaecal mesentery. The ascending colon is covered by the peritoneum on its anterior and lateral surfaces but not on the posterior surface, i.e. it is mesoperitoneal. The transverse colon is completely covered by the peritoneum, i.e. it is intraperitoneal and has a mesentery called the transverse mesocolon *(mesocolon transversum)*. The descending colon, like the ascending colon, is mesoperitoneal. The pelvic colon is intraperitoneal and possesses a mesentery called the pelvic mesocolon *(mesocolon sigmoideum)*. The rectum is at first intraperitoneal and has a mesentery called the mesorectum, more distally it is mesoperitoneal, and its terminal (perineal) part is extraperitoneal.

THE CAECUM

The **caecum** (Figs 452–454, 476, 477) is the beginning of the large intestine. It has the shape of a blind pouch and is situated below the junction of the ileum with the large intestine (by analogy with the fundus of the stomach which is to the left of and above the cardiac portion). Its length varies in different individuals from 3 to 8 cm, its width ranges between 4 and 7 cm and it is the widest part of the large intestine (except for the ampulla of the rectum).

The caecum is usually completely covered by the peritoneum and is thus intraperitoneal, but may be mesoperitoneal in some cases, i.e. covered on three surfaces.

The **vermiform appendix** *(appendix vermiformis)* (Figs 453, 454) arises from the posteromedial wall of the caecum 0.5–5 cm below the ileocaecal junction. It is a narrow tube 3–4 mm in diameter and 2.5–15 cm in length. Its lumen communicates with the lumen of the caecum. The appendix has its own mesentery called the mesoappendix which connects it with the wall of the caecum and the terminal part of the ileum.

The appendix is usually located in the right iliac fossa; its free end is directed downwards and medially, reaches the arcuate line of the pelvis *(linea terminalis)*, and sometimes descends into the true pelvis. This position, however, varies in different individuals: the appendix, for instance, may be behind the caecum to which it is attached by the peritoneum covering it or it may be even extraperitoneal when the caecum is mesoperitoneal.

THE COLON

The position of the **colon** (Figs 475, 476) in the cavity of the abdomen is such that it borders the coils of the small intestine lying in the middle of the lower storey. The ascending colon is on the right, the transverse colon is above, the descending colon is on the left, and the pelvic colon is on the left and partly below.

The **ascending colon** *(colon ascendens)* (Figs 475, 476) begins where the ileum empties into the large intestine and is a continuation of the caecum. It is separated from the caecum by two grooves which correspond to the frenula of the ileocolic valve (see *Structure of the walls of the caecum and colon*). The posterior surface of the ascending colon, which is devoid of peritoneum, lies on the posterior abdominal wall occupying an extreme lateral area on the right. The ascending colon commences slightly below the level of the iliac crest, stretches vertically upwards, first in front of the quadratus lumborum muscle and then in front of the right kidney, and reaches the inferior surface of the right lobe of the liver; here it bends to the left and ventrally (forwards) to be continuous with the transverse colon; the bend is called the **right flexure of the colon** *(flexura coli dextra)*. It usually slopes more than the left flexure (see below) and is directed both in the frontal and sagittal planes, as a result of which the first part of the transverse colon lies closer to the surface than the ascending colon and in front of it (the same applies to the left flexure). The ascending colon is up to 20 cm long, but its position and length are quite variable: when the caecum occupies a high position the length of the ascending colon may be 12 cm and even less. The taenia coli are arranged on the

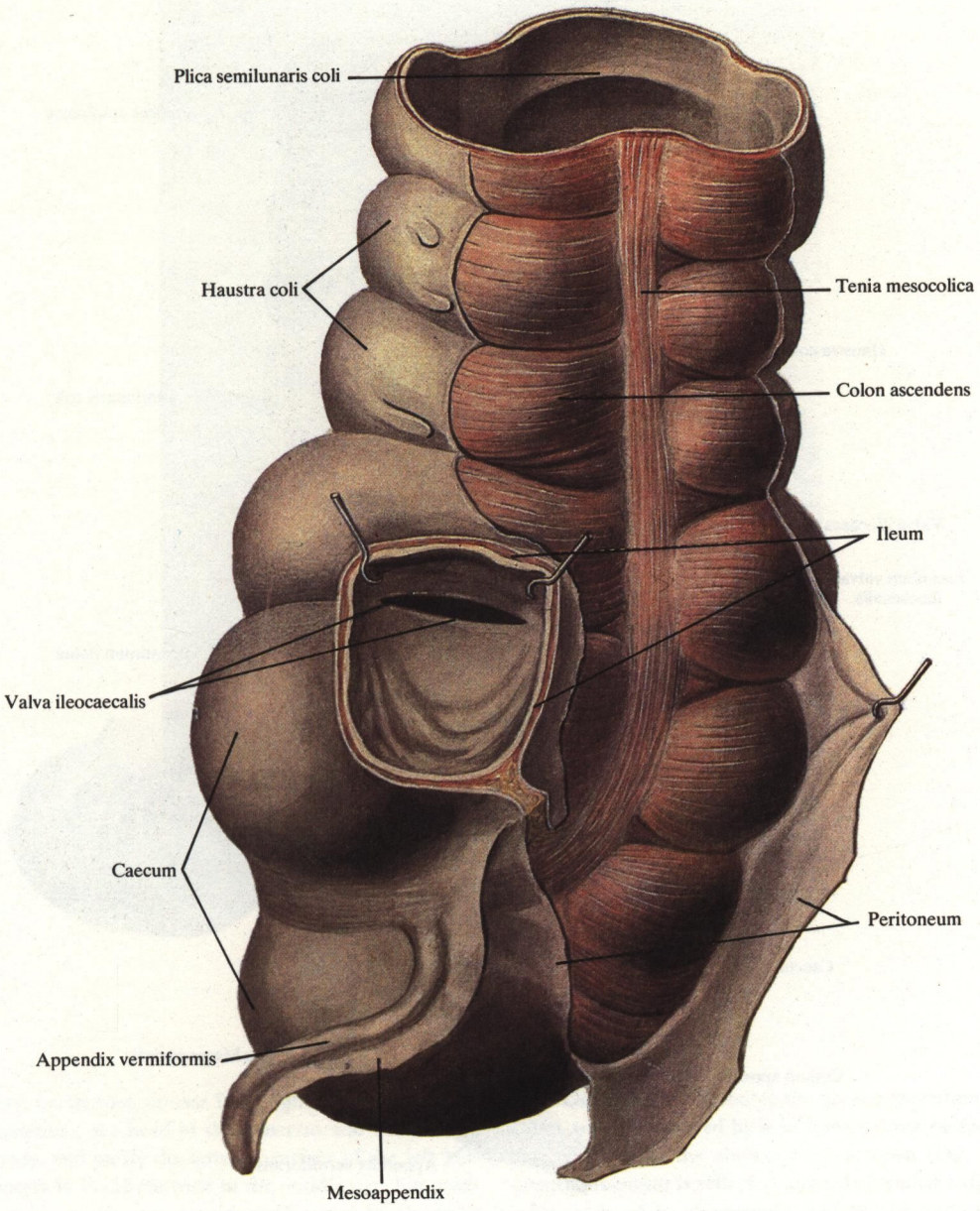

453. ***Caecum and vermiform appendix;*** posterior aspect ($^1/_1$).

(The caecum and a segment of the ascending colon.)

ascending colon as follows: taenia libera is on the anterior surface, taenia omentalis is on the posterolateral surface (extraperitoneal), taenia mesocolica is on the posteromedial surface.

The **transverse colon** *(colon transversum)* (Figs 474–476) begins in the right hypochondric region on the level of the tenth costal cartilage from the right flexure of the colon. It passes obliquely from right to left and upwards into the left hypochondric region, where on the level of the ninth costal cartilage or eighth intercostal space it terminates at the **left flexure of the colon** *(flexura coli sinistra)* to be continuous with the descending colon. Just like on the

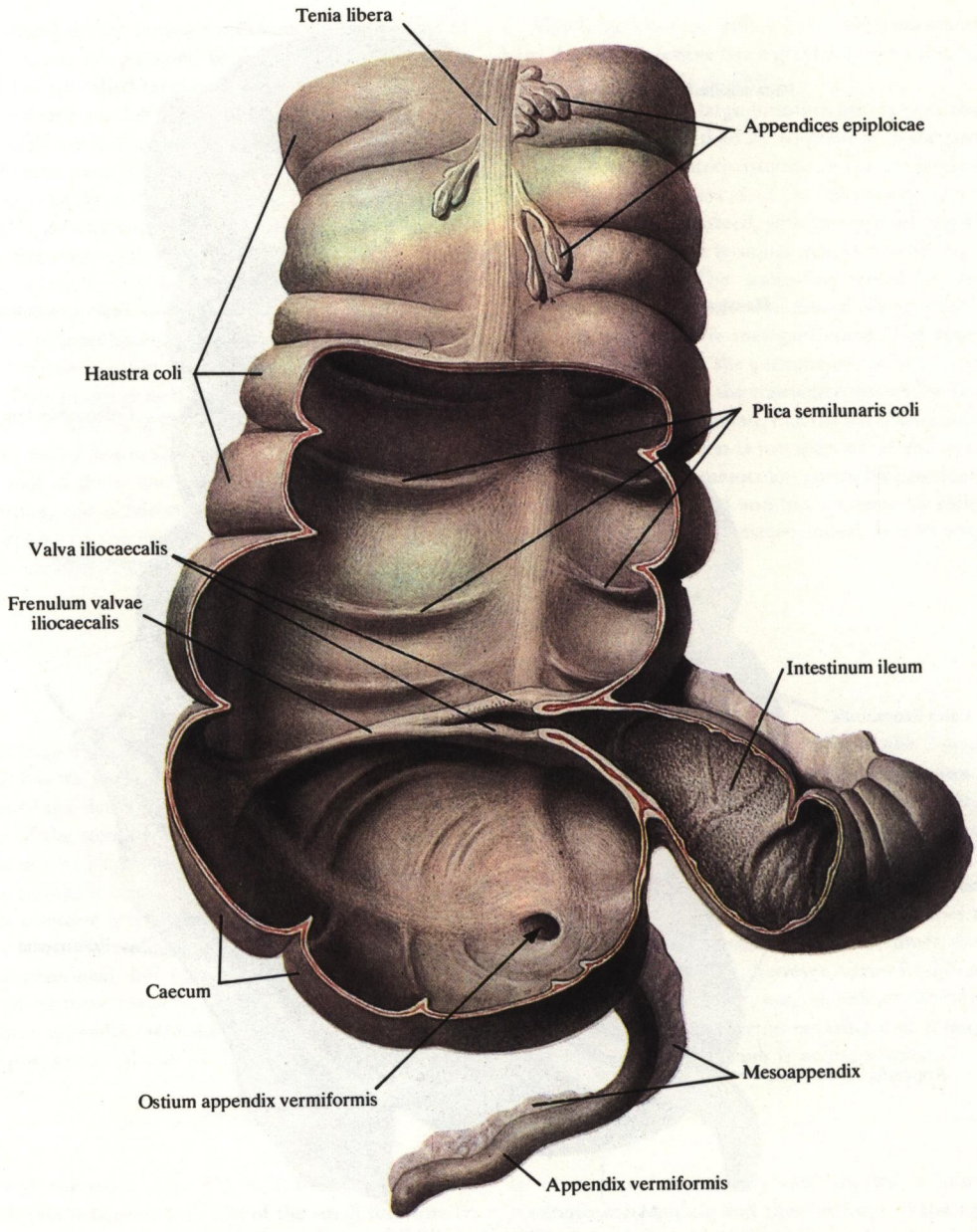

454. ***Caecum, vermiform appendix, and ascending colon;*** anterior aspect ($^1/_1$).

(Part of the wall is removed.)

right, the left segment of the transverse colon lies closer to the surface (more ventrally) than the descending colon; as a result the transverse colon on the whole lies ventral of the ascending and descending parts. The middle portion of the transverse colon sags across the epigastric region so that the ascending and descending colon together with the transverse colon resemble the letter M. The transverse colon is about 50 cm long and is the longest part of the large intestine. It has its own mesentery called the **transverse mesocolon** *(mesocolon transversum)* which arises on the posterior abdominal wall from the parietal peritoneum. The line of attachment

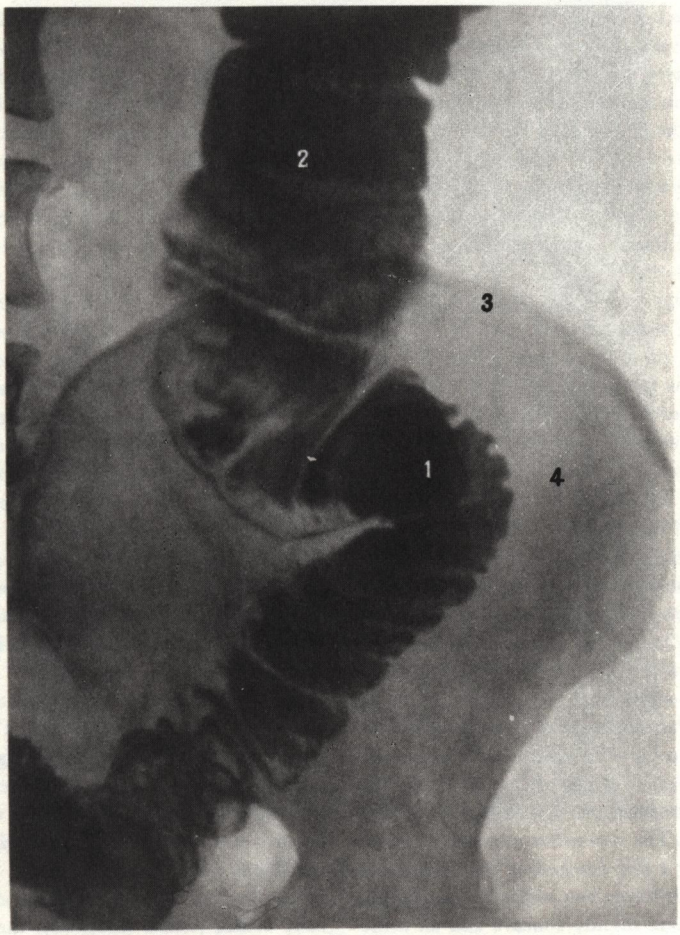

455. ***Pelvic colon*** (radiograph).

1—pelvic colon
2—descending colon
3—iliac crest
4—ala of ileum

of the mesentery, i.e. its root, crosses from right to left the second part of the duodenum, the head of the pancreas and the inferior border of its body, and partly the anterior surface of the left kidney. The mesentery is 10–15 cm wide in the middle part but gradually becomes narrower towards the sides and comes to naught at the flexures. The mesentery is attached on the intestine along the taenia mesocolica which is a continuation of the taenia mesocolica of the ascending colon. The gastrocolic ligament *(ligamentum gastrocolicum)* is attached to the anterior surface of the transverse colon along the continuation of the taenia omentalis. This peritoneal ligament arises from the greater curvature of the stomach and the upper part of the duodenum, and after attachment to the taenia omentalis of the transverse colon it continues downwards as the greater omentum *(omentum majus)* covering all the small intestine (the structure of the ligament and omentum is described below). Due to this position of the greater omentum, the transverse colon, which is covered by it in front, cannot be seen at all or only through it when the abdomen is cut open (Fig. 474); when the greater omentum is reflected upwards together with the transverse colon fastened to its posterior surface, the posterior (dorsal) surface of the transverse colon with the taenia libera and the transverse mesocolon is exposed (see Fig. 475).

The **left flexure of the colon** *(flexura coli sinistra)* lies in the left hypochondrium at a much higher level than the right flexure and dorsal to it (deeper), i.e. immediately under the inferior border of the spleen. The left end of the transverse colon meets the initial part of the descending colon at an acute angle whose apex is held fast by the phrenicocolic ligament *(ligamentum phrenicocolicum)*.

The **descending colon** *(colon descendens)* (see Fig. 476) lies on the posterior abdominal wall on the extreme left at the lateral wall.

It begins superiorly from the left (splenic) flexure and descends along the posterior abdominal wall; its posterior surface, which is devoid of peritoneum, is in front of the lateral area of the left kidney and the quadratus lumborum muscle. At the level of the left iliac crest it is continuous with the next part of the large intestine, the pelvic colon. The descending colon is further from the median plane of the abdomen than the ascending colon. It is also longer and measures up to 22.5 cm. Its calibre is lesser than the calibres of the above described parts of the large intestine and is 4 cm at the junction with the pelvic colon. The number and depth of the sacculations diminish; the arrangement of the taeniae and the appendices epiploicae is the same as on the ascending colon.

The **pelvic (sigmoid) colon** *(colon sigmoideum)* (Figs 455, 476, 477) is the mesenteric part of the large intestine which comes next after the descending colon. It lies in the left iliac fossa and begins superiorly and laterally at the level of the posterior border of the iliac crest. After forming two loops it extends medially and downwards, curves over the arcuate line of the pelvis, and enters the cavity of the true pelvis where it is continuous with the rectum on the level of the third sacral vertebra. The length of the pelvic colon is 54 cm on the average, but is marked by considerable individual variations (from 15 to 67 cm); its calibre is about 4 cm.

The pelvic colon forms two loops; one of them, the proximal one, lies on the iliacus muscle with the convexity directed downwards; the other, distal loop lies on the psoas major muscle and its convexity is directed upwards. Part of the pelvic colon is below the arcuate line in the true pelvis and is continuous with the rectum. The mesentery of the pelvic colon is called the pelvic mesocolon *(mesocolon sigmoideum)*. Its calibre measures 12 cm but is variable along the length of the intestine. The root of the mesentery crosses the floor of the iliac fossa along a line descending obliquely from left to right. The line of the root forms two angles corresponding to the two loops: a proximal angle slightly concave and an acute convex angle; a recess of the pelvic colon *(recessus intersigmoideus)* forms at the apex of the distal angle. The root of the pelvic mesocolon runs across the iliacus and psoas muscles and the left common iliac vessels and left ureter which run along the arcuate line. After bending over the arcuate line the root of the mesentery passes across the region of the left sacro-iliac joint to the anterior surface of the upper sacral vertebrae. At the level of the third sacral vertebra the pelvic mesocolon terminates at the origin of the very short mesentery of the rectum (mesorectum). The length of the root of the mesentery is greatly variable and determines the steepness and size of the loop of the pelvic colon.

Structure of the walls of the caecum and colon. Only the intraperitoneal parts of the large intestine are completely formed of three coats (serous, muscular, and mucous), namely, the caecum (not always), transverse colon, pelvic colon, and the upper part of the rectum. The ascending and descending colon and, in some cases, also the caecum are covered by the peritoneum on three surfaces: lateral, anterior, and medial.

The mesoperitoneal parts of the large intestine, namely the ascending and descending colon, have on their posterior wall an area a few (2–3) centimetres wide which is devoid of the serous coat; the mesenteric parts of the large intestine, i.e. the transverse and pelvic colon, bear on the line of attachment of the mesentery a narrow strip devoid of the peritoneum. The serous coat of the colon continues into the grooves on it.

The **muscular coat** *(tunica muscularis)* forms two layers along the whole length of the large intestine: an outer longitudinal and an inner circular layer. As it is pointed out above, the longitudinal layer is not continuous but for a considerable distance occurs in bands, or taeniae (Figs 451, 453) and is thinner than the circular layer. The vermiform appendix, on which the taeniae converge, has an uninterrupted double-layer muscular coat which, however, is less developed than that in the other parts.

The **mucous coat**, or **membrane** *(tunica mucosa)* is composed of epithelium with an underlying basement membrane, a connective-tissue layer, and lamina muscularis mucosae under which is the submucous coat *(tela submucosa)*.

The epithelium of the mucous membrane consists of columnar cells with very many goblet cells. The mucous coat of the large intestine contains intestinal glands *(glandulae intestinales)* but has no villi. Along its whole distance there are **solitary lymphatic nodules** *(folliculi lymphatici solitarii)*. In line with the transverse grooves, the mucous membrane forms the **semilunar folds of the colon** *(plicae semilunares coli)*.

At the junction of the ileum and the large intestine, at the **ileocolic orifice** *(ostium ileocaecale)*, there are two constantly present folds of the intestinal wall mostly composed of the circular muscular layer. They form the **ileocolic valve** *(valva ileocaecalis)* (Figs 453, 454). The edges of the orifice are fused and continue as the **frenulum of the ileocolic valve** *(frenulum valvae ileocaecalis)* at the junction of the caecum and ascending colon. The circular muscular layer is developed best in the base of the valve where it forms a sort of sphincter.

Where the lumen of the vermiform appendix communicates with the caecum is the **opening of the vermiform appendix** *(ostium appendicis vermiformis)* (Fig. 454). The mucous membrane of the vermiform appendix is rich in lymphoid tissue forming an almost continuous layer of **lymphatic nodules of the vermiform appendix** *(folliculi lymphatici aggregati appendicis vermiformis)*.

THE RECTUM

The **rectum** *(rectum)* (Figs 456–458, 570) is the terminal part of the large intestine and the digestive tract in general. It is in the cavity of the true pelvis and lies on its posterior wall which is formed by the sacrum, coccyx, and the posterior part of the muscles of the pelvic floor. It begins from the end of the pelvic part of the pelvic colon at the level of the third sacral vertebra and terminates by the anus in the region of the perineum (see Figs 482, 483). Its length varies from 14 to 18 cm. Its calibre varies along its

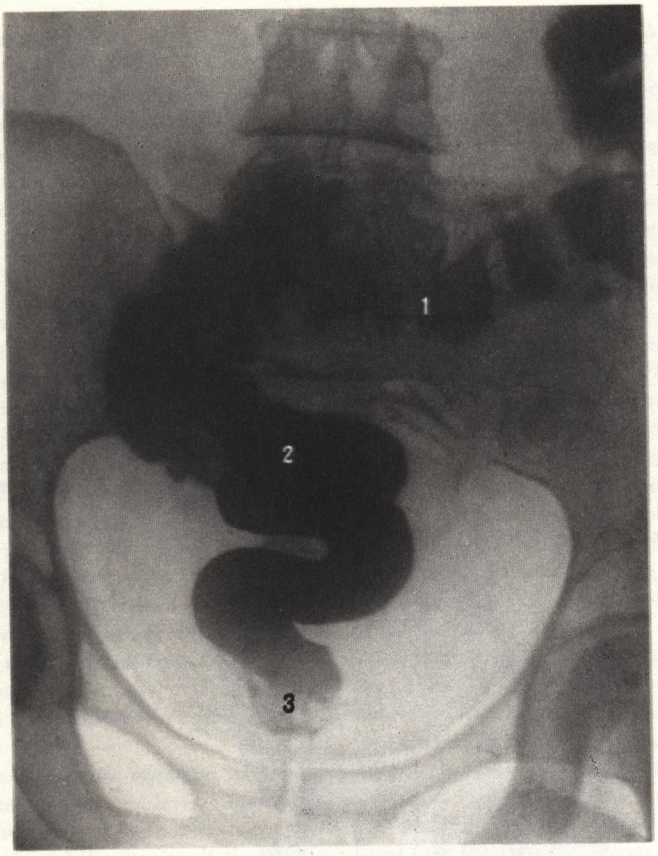

456. *Rectum* (radiograph).

1—pelvic colon
2—dilatation of initial part of rectum
3—dilatation of terminal part of rectum

length from 4 cm (where it begins from the pelvic colon) to 7.5 cm in the middle part (ampulla) and again reduces to the size of a slit at the level of the anus.

The rectum is composed of two parts: pelvic and perineal. The pelvic part is above the floor (diaphragm) of the pelvis, in the cavity of the true pelvis, and is in turn subdivided into a narrower supra-ampullar part and a wide **ampulla of the rectum** *(ampulla recti)*. The second part is under the pelvic diaphragm in the perineal region and is known as the **anal canal** *(canalis analis)*.

The pelvic part of the rectum forms a curve in the sagittal plane with the convexity directed posteriorly, corresponding to the curve of the **sacral flexure** *(flexura sacralis)*; the upper part of the curve passes from front to back and downwards, the lower part passes from back to front and downwards. There are also inconstant curves in the frontal plane, the upper part descending from left to right and the lower part passing in the opposite direction. The second curve of the rectum in the sagittal plane is convex anteriorly and is at the junction of the pelvic and perineal parts. After passing through the pelvic diaphragm the rectum bends sharply (almost at a right angle) to the back to form the **perineal flexure** *(flexura perinealis)*. The rectum as if skirts the apex of the coccyx here. The length of the pelvic part varies from 10 to 14 cm, the perineal part is 4 cm long.

The relation of the rectum to the peritoneum of the true pelvis varies at different levels (see Figs 547, 562). The pelvic part is covered by the peritoneum to a certain extent. The perineal part is devoid of the peritoneal covering. The uppermost part (supra-ampullar), beginning at the level of the third sacral vertebra, is completely enclosed in a serous coat and has a short, narrow, and thick mesentery (see Fig. 570).

Whether this part of the mesentery should be related to the rectum is an arguable question. Many anatomists relate the whole mesenteric part to the pelvic colon.

Already at the level of the inferior border of the third sacral

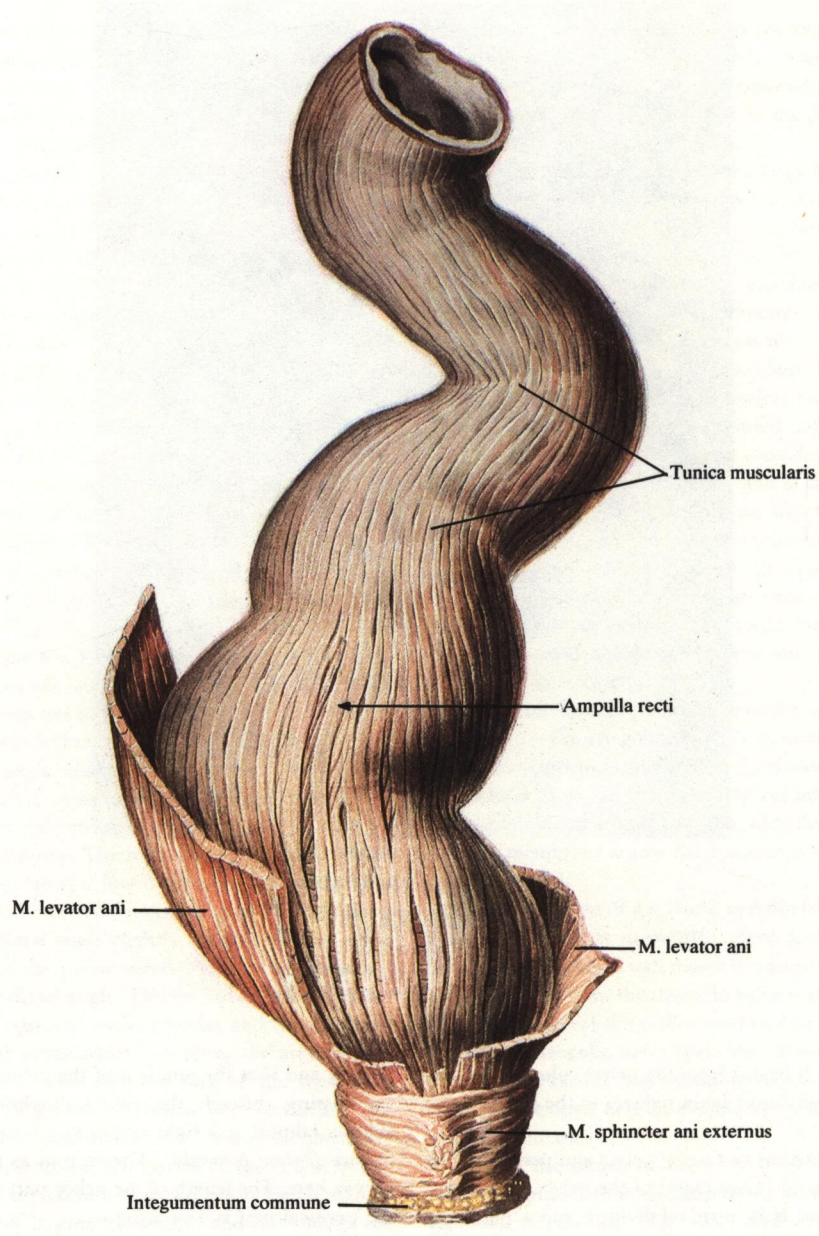

457. *Rectum* ($^2/_3$).

[Muscular coat *(tunica muscularis)*; longitudinal layer *(stratum longitudinale)*.]

vertebra the rectum begins losing its serous covering, at first on the posterior surface, then on the lateral surfaces, and, finally, on the anterior surface. Thus, the upper, supra-ampullar portion of the pelvic part is intraperitoneal, the upper portion of the ampulla is mesoperitoneal, and the lowest part of the ampulla is retroperitoneal because only a small area of its anterior wall is covered by the peritoneum.

The line along which the peritoneum leaves the wall of the intestine descends obliquely from back to front. With the gradual loss of the peritoneal covering by the wall of the pelvic part of the

rectum it is replaced by the visceral layer of the pelvic fascia forming the sheath of the rectum.

The perineal part of the rectum has the appearance of a longitudinal slit and opens in a depression, in the **anal (gluteal) cleft** *(crena ani)*, by the **anus** almost in the middle of the distance between the coccyx and root of the scrotum in males or the posterior commissure of the labium majus in females, at the level of the transverse line connecting both ischial tuberosities. The perineal part is 3–4 cm long.

Structure of the wall of the rectum. The **serous coat (peritoneum)** *(tunica serosa)* is a component of the wall of the rectum only for a small distance, as it is mentioned above. The extraperitoneal portion of the pelvic part of the rectum is enclosed in the visceral layer of the pelvic fascia; the fascia is not in direct contact with the muscular coat of the rectal wall; between them lies a layer of fatty tissue and pass nerves, blood vessels supplying the rectum, and lymph glands *(nodi lymphatici anales)*. The anterior part of the rectal fascia is a sheet separating the rectum from the organs lying anteriorly of it (the urinary bladder, prostate, and others; see below). This sheet is a derivative of the fused serous layers of the deepest portion of the peritoneal pouch of the true pelvis; it stretches from the floor of the recto-uterine, or rectovaginal, pouch in females, and rectovesical pouch in males to the perineal body and is called the rectovaginal septum in females and rectovesical septum in males. Dorsally, the rectal fascia terminates on the midline of the posterior wall of the rectum.

The **muscular coat of the rectum** *(tunica muscularis recti)* consists of two layers: a thinner outer, **longitudinal layer** *(stratum longitudinale)* and a thicker inner **circular layer** *(stratum circulare)*. The longitudinal layer is a continuation of the taeniae of the pelvic colon which become wider here and invest the rectum completely. The longitudinal muscle fibres are stronger on the anterior and posterior walls. Fibres of the rectococcygeal muscle *(musculus rectococcygeus)* stretching from the anterior sacrococcygeal ligament are interlaced posteriorly into the longitudinal muscular layer of the lower portion of the ampulla. Some of the muscle fibres of the longitudinal layer are interlaced into the levator ani muscle *(musculus levator ani)*, others reach the skin.

The circular muscular layer of the rectum extends to the anus where it thickens to form, as it is indicated above, the **sphincter ani internus muscle** *(musculus sphincter ani internus)*. In front of the anus the fibres of its muscles interlace with the sphincter of the membranous part of the urethra in males and with the vaginal muscles in females. The **sphincter ani externus muscle** *(musculus sphincter ani externus)* (Figs 457, 458) is in the subcutaneous fat surrounding the anus. It belongs to the group of perineal striated muscles. Its external part, lying closer to the surface, embraces the medial part of the levator ani muscle; the portion lying deeper adjoins the circular layer of the rectum which forms here the sphincter ani internus muscle. A band of the levator ani muscle penetrates the space between the sphincter internus and externus muscles. The anterior portion of the levator ani muscle, called the pubococcygeus muscle *(musculus pubococcygeus)*, loops the perineal flexure of the rectum posteriorly.

The muscles of the circular layer of the rectum form thickenings at the site of the transverse folds of the mucous membrane (see below). The thickenings are most marked at a distance of 6–7 cm from the anus where the distinct **horizontal folds of the rectum** *(plicae transversales recti)* occur; the middle one is most pronounced and contains many circular muscle fibres.

The **mucous coat (membrane) of the rectum** *(tunica mucosa recti)* is covered with columnar epithelium and contains crypts with **rectal glands** *(glandulae intestinales)* but no villi; solitary lymphatic nodules are embedded in the **submucous coat** *(tela submucosa)*. For the whole distance of the pelvic part of the rectum the mucous membrane forms three, sometimes more, **horizontal folds of the rectum** *(plicae transversales recti)* (Fig. 458) embracing half of the intestinal circumference. The upper fold is 10 cm from the anus. In addition to the horizontal folds very many inconstant, variously directed folds are found. The mucous membrane of the lower portion of the rectum (the anal canal) forms up to 10 longitudinal folds which are called the **anal columns** *(columnae anales)* (Fig. 458) which increase in width and height downwards. Distal to them is a slightly swollen anular area with a smooth surface of the mucous membrane, this is the transitional zone. The prominent transitional zone as if closes inferiorly the pits between the columns and transforms them into pouches which are called the **anal sinuses** *(sinus anales)*. The circumanal (anal) glands are embedded in the floor of the sinuses (Figs 459 A, 459 B). The folds of the intermediate zone, which close the sinuses inferiorly, are called the **anal valves** *(valvulae anales)*. Distal to the transitional zone is the skin of the anus which gathers in radial folds. The submucous coat in the region of the columns and transitional zone is formed of areolar tissue containing the submucous rectal venous plexus. In the transitional zone this plexus forms a complete ring; the submucous layer in the region of the columns contains, besides the venous plexuses, bundles of longitudinal muscle fibres.

The mucous membrane in the region of the columns is lined with nonkeratinized squamous epithelium, the mucous membrane of the sinuses, with columnar epithelium. The crypts of the mucous membrane of the rectum spread only to the zone of the columns. The mucous membrane of the transitional zone is lined with nonkeratinized stratified squamous epithelium which bears papillae.

A line formed by the junction of the mucous membrane and skin of the anus is seen below the level of the sinuses. The skin of the anus is lined with pigmented stratified squamous keratinized epithelium with pronounced papillae. The skin contains sebaceous and glomiform circumanal glands.

Topography of the large intestine. The caecum lies in the right iliac fossa 4–5 cm above the middle of the inguinal ligament. Its position varies: it may lie medially and below this level, directly above the inlet of the pelvis, or, on the contrary, it may be found at a high level, in the right hypochondrium, under the right lobe of the liver. The base of the vermiform appendix is projected on a point between the right and middle third of the transverse line connecting both anterosuperior iliac spines (bi-iliac line). Posteriorly the caecum lies on the parietal peritoneum in the region of the

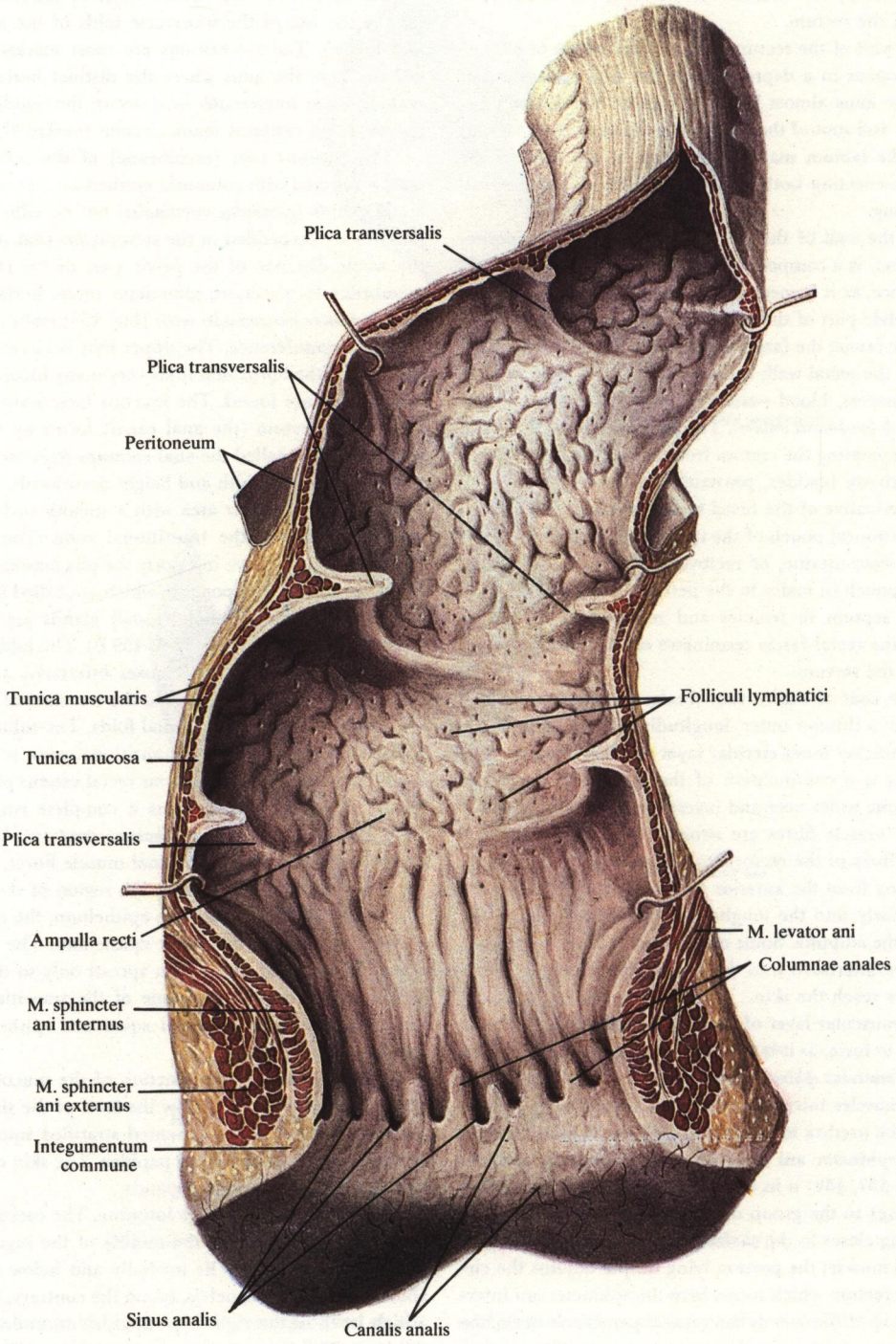

458. *Rectum* ($^3/_4$).

[Mucous coat *(tunica mucosae)*.]

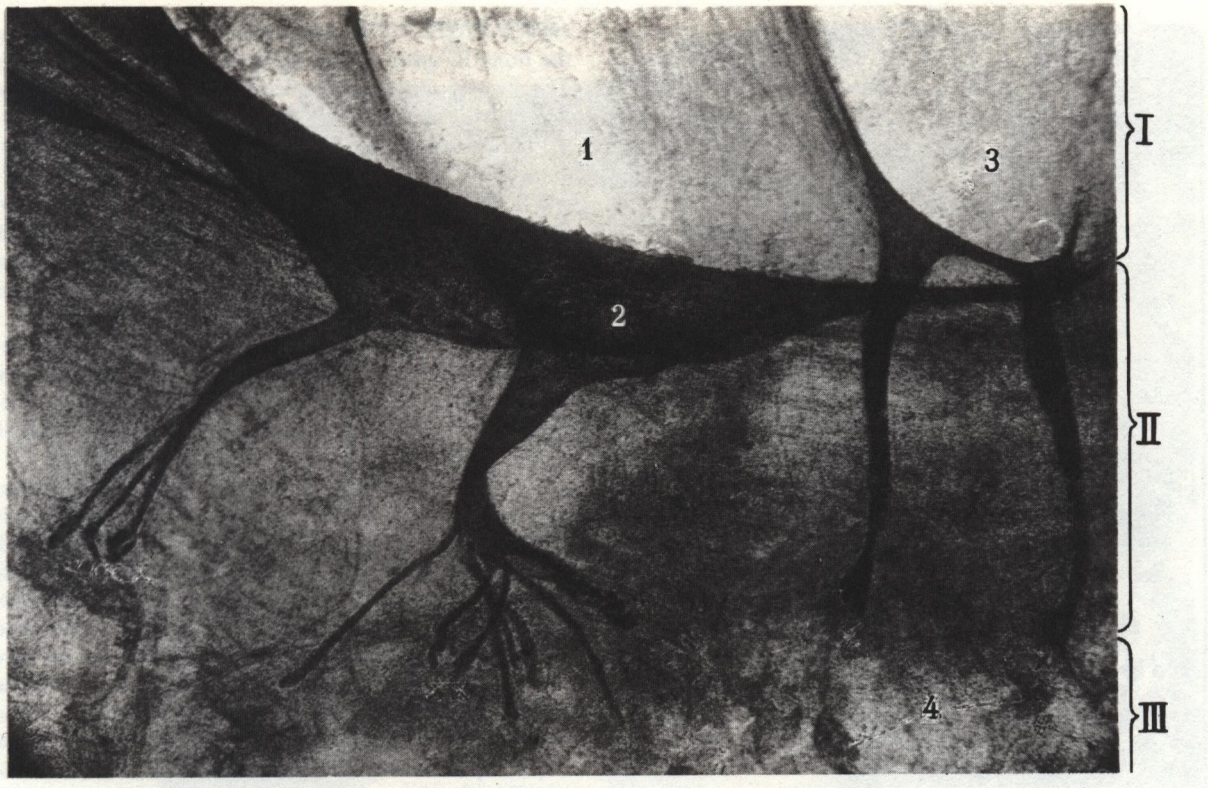

459A. *Circumanal glands* (specimen prepared by A. Kogon).
(Photomicrograph.)

(Isolated glands opening in groups into the main and auxiliary anal sinuses; from a completely stained specimen of rectum.)

Zones of anal canal:
I—columnar (distal part)
II—intermediate (entire)
III—cutaneous (proximal part)
1—main complex anal sinus
2—its auxiliary pouch
3—auxiliary anal sinus
4—circumanal sebaceous gland
XX—branching simple and complex circumanal glands
X—nonbranching circumanal gland

iliac fossa. On the left and inferiorly it is related to the loops of the ileum.

The posterior surface of the ascending colon is separated from the fascia covering the iliacus and the quadratus lumborum muscles and the fascia of the lower portion of the right kidney by areolar retroperitoneal (paracolic) tissue attendant to the colon. On the left and anteriorly the ascending colon is in relation with the loops of the small intestine and the greater omentum.

The right (hepatic) flexure of the colon is on a level with the tenth costal cartilage and is related to the inferior surface of the right lobe of the liver and to the floor of the gall bladder (to the right of it).

The transverse colon lies in the right hypochondrium, the epigastrium, and the left hypochondrium, i.e., on a line connecting the end of the tenth right rib with the end of the ninth left rib. The middle, sagging, part of the intestine may reach the umbilicus or even descend to a lower level.

Anteriorly the transverse colon is separated from the anterior abdominal wall by the greater omentum. Its superior surface is in relation with the inferior surface of the right lobe of the liver, the gall bladder, the greater curvature of the stomach, and the spleen. Inferiorly the transverse colon is related to the loops of the small intestine, posteriorly it adjoins the third part of the duodenum and the pancreas. The transverse colon and its mesentery divide the ab-

459B. *Circumanal glands* (specimen prepared by A. Kogon). (Photomicrograph.)

(Isolated complex circumanal gland from completely stained specimen of rectum.)

1—main parts of gland
2—ducts of main gland
3—common duct
4—opening
5—crypts
6—mucous membrane

dominal cavity topographically into two storeys: an upper storey containing the liver, stomach, and spleen, and a lower storey in which is the entire mass of the loops of the small intestine.

The left (splenic) flexure of the colon is on a level with the ninth costal cartilage or the eighth intercostal space, 4 cm higher than the right (hepatic) flexure. It is in contact with the lower part of the spleen and posteriorly with the left kidney.

The descending colon is related to the anterior surface of the left kidney superiorly. Lower it is separated (just like the ascending colon) from the fascia covering the quadratus lumborum, the transversus abdominis, and the iliacus muscles by the areolar retroperitoneal (paracolic) tissue. The upper part of the descending colon is directed a little obliquely to the right, downwards, and to the front; its other portion descends vertically and to the front. The anterior surface of the descending colon is covered by the loops of the small intestine.

The pelvic colon lies in the left iliac fossa and in the upper part of the cavity of the true pelvis; depending on the width of the mesentery the pelvic colon may pass beyond the midplane of the abdominal cavity into the right half and ascend to the level of the transverse mesocolon. Posteriorly the pelvic colon is separated by the peritoneum from the iliacus and quadratus lumborum muscles as well as the common iliac vessels and the ureter.

As it is indicated above, the pelvic part of the rectum lies in a hollow formed by the sacrum and coccyx. The retrorectal areolar tissue separates the posterior surface of the rectum from the sacrum, and the lateral and inferior surfaces from the muscles of the floor of the pelvis.

The anterior and superior surfaces of the pelvic part of the rectum, which is covered by the peritoneum, are related to the loops of the small intestine and the urinary bladder in males and the body of the uterus and, lower, the uppermost part of the posterior wall of the vagina (the posterior fornix) in females. The peritoneal pararectal folds run on the sides of the pelvic part of the rectum.

The rectovaginal (rectovesical) septum separates the anterior surface of the extraperitoneal part of the rectum from the posterior wall of the urinary bladder (in the middle), the posterior surface of the prostate (lower), and the right and left seminal vesicles and the ampullar portions of the right and left vas deferens (on the sides).

In females the anterior surface of the extraperitoneal part of the rectum is related to the posterior wall of the vagina from which it is separated by the connective-tissue rectovaginal septum.

Age features of the large intestine. The caecum of the newborn is funnel-shaped. The ascending colon is short in the newborn and lies under the liver but gradually descends with age and is found in the iliac fossa by the age of 12–14 years. The transverse colon of a newborn is in the epigastrium because its mesentery is short at this age; by the age of 18 months the transverse colon increases almost threefold in length, descends (to the level of the umbilicus in an adult) and sags.

The pelvic colon in children has a long mesentery as a result of which it reaches the level of the transverse mesocolon superiorly or the level of the ascending colon on the right.

The large intestine of a newborn has many folds and intestinal glands but the taeniae and sacculations (haustrae) are less developed. At old age the taeniae are thin and the sacculations and folds reduce in number and size. The position of the rectum in children is almost vertical because the sacrum is straighter in relation to the vertebral column.

Innervation: the colon—the superior and inferior mesenteric plexus (*plexus mesenterici superior* et *inferior*); the rectum—the haemorrhoidal nerves *(nervi rectales) (plexus rectalis)*.

Blood supply: the colon—the superior and inferior mesenteric arteries (*arteriae mesentericae superior* et *inferior*); the rectum—the inferior mesenteric, internal iliac, and median sacral arteries (*arteriae mesenterica inferior*, *iliaca interna* et *sacralis mediana*).

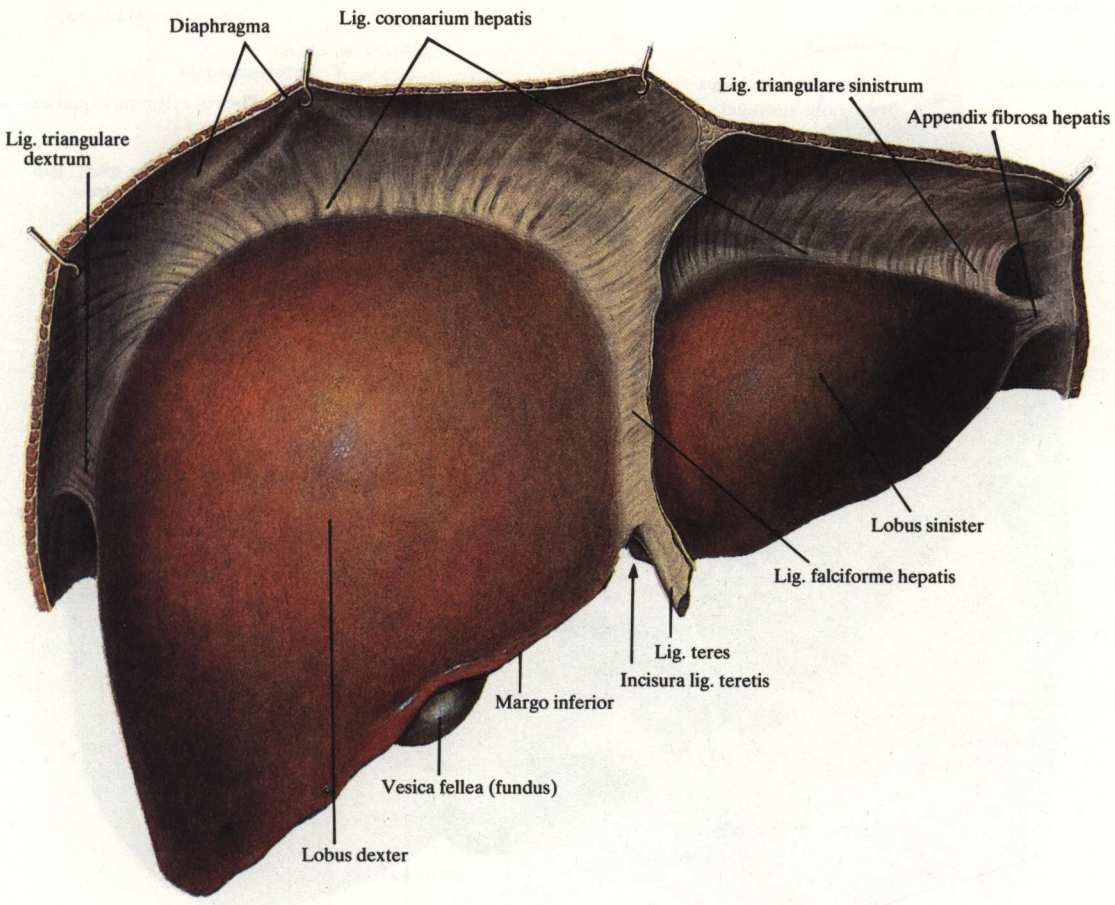

460. *Liver (hepar);* superior aspect ($^2/_3$).
[Upper surface *(facies diaphragmatica)*.]

THE LIVER

The **liver** *(hepar)* (Figs 460–467, 474) is the largest digestive gland. It occupies the upper part of the abdominal cavity under the diaphragm (see Fig. 476), on the right side for the most part. The gland rather resembles the cap of a large mushroom in shape or is wedge-shaped. It has a convex upper and a slightly concave lower surface. The convexity, however, is not symmetric because not the central part of the liver but its right posterior part is most convex and bulky and narrows wedge-like to the front and to the left. The right to left size of the liver varies from 26 to 30 cm; the anteroposterior size of the right lobe is 20–22 cm and that of the left lobe is 15–16 cm; the maximum thickness (right lobe) varies from 6 to 9 cm. The liver weighs 1500 g on the average. It is reddish-brown in colour and pliant in consistency.

The liver has a convex upper surface *(facies diaphragmatica)*, a lower, or visceral surface *(facies visceralis)* which is concave in places, a sharp lower border *(margo inferior)* separating the upper and lower surfaces in front, and a slightly convex posterior part *(pars posterior)* of the upper surface, which is called the posterior surface of the liver.

The lower border of the liver bears a **notch for the ligamentum teres** *(incisura ligamenti teretis)* to the right of which is a fossa for the gall bladder.

The **upper surface** *(facies diaphragmatica)* is convex and corresponds to the shape of the dome of the diaphragm. The convexity is greatest on the right, nearer to the posterior border of the diaphragm, where the liver is the thickest. From the highest point the surface slants to the sharp lower border and to the left border of the liver, and passes steeply to the back, to the posterior and right parts of the upper surface of the liver. From the upper surface of the liver to the diaphragm ascends a sagittal peritoneal **falciform**

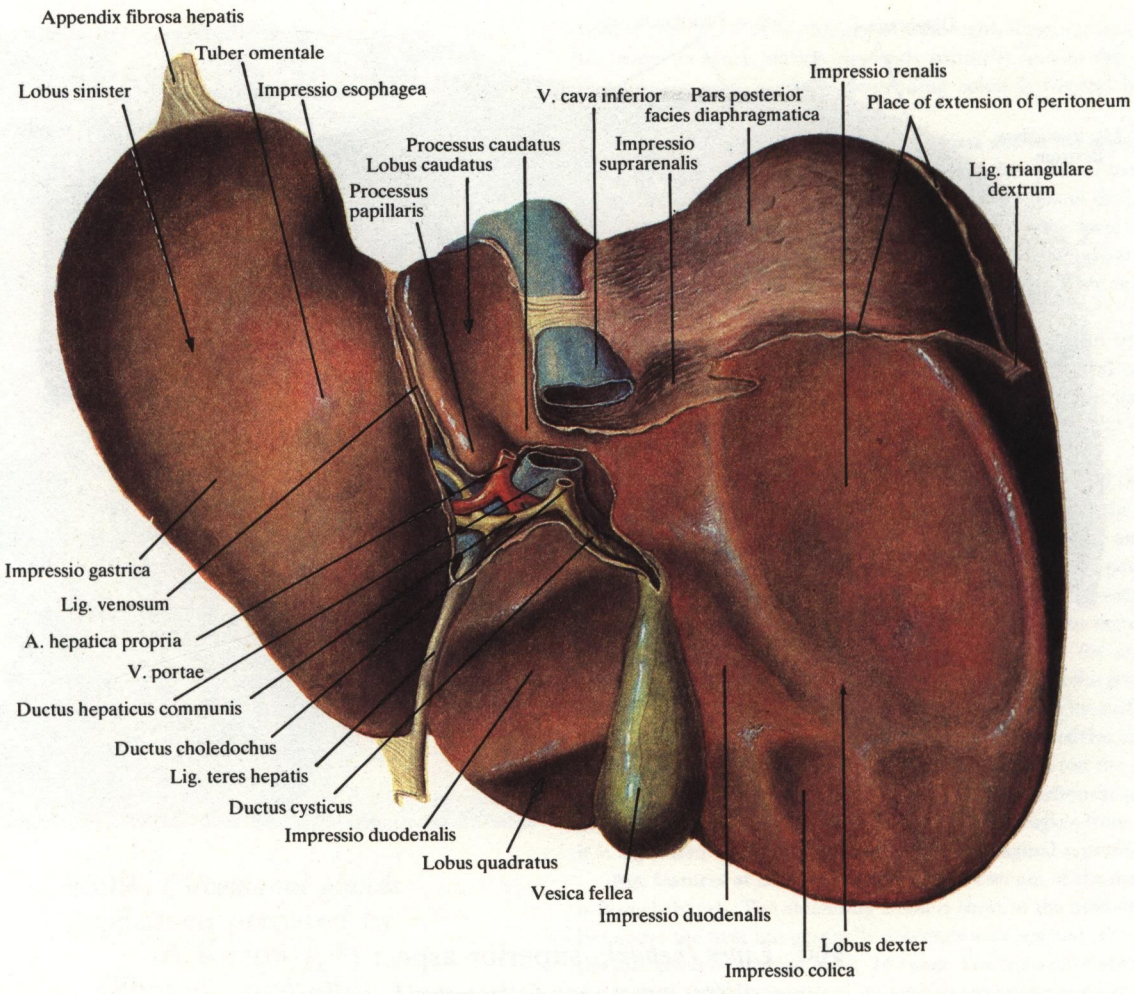

461. *Liver (hepar);* inferior aspect ($^2/_3$).

[Lower surface *(facies visceralis)*.]

ligament of the liver *(ligamentum falciforme hepatis)* which passes from the lower border of the liver to the back for a distance of approximately two-thirds of the width of the liver; posteriorly the layers of the ligament diverge to the right and to the left to be continuous with the **coronary ligament of the liver** *(ligamentum coronarium hepatis)*. The falciform ligament separates the liver on the upper surface into two parts—the **right lobe of the liver** *(lobus hepatis dexter)* which is the largest and the thickest, and the **left lobe of the liver** *(lobus hepatis sinister)* which is smaller. The right lobe is under the right dome of the diaphragm, the left lobe is under the left dome. A small **cardiac impression** *(impressio cardiaca)* is visible on the upper surface of the left lobe, which corresponds to the position of the heart above the diaphragm.

The following parts are distinguished on the upper surface of the liver: the **superior surface** *(pars superior)* facing the central tendon of the diaphragm; the **anterior surface** *(pars anterior)* which is directed to the front, to the costal part of the diaphragm and to the anterior abdominal wall in the epigastrium (left lobe); the **right surface** *(pars dextra)* which is directed to the right to the lateral abdominal wall (corresponding to the axillary line); the **posterior surface** *(pars posterior)* facing the back.

The **lower surface** *(facies visceralis)* of the liver is uneven and slightly concave, conforming to the outlines of the underlying organs. It bears three fissures which divide it into four lobes. Two fissures run sagittally almost parallel to each other from the anterior to the posterior border of the lower surface; approximately in the middle of this distance they are connected as if by a cross bar by a third, transverse fissure.

The left fissure consists of two parts: an anterior part extending to the transverse fissure, and a posterior part stretching from it to

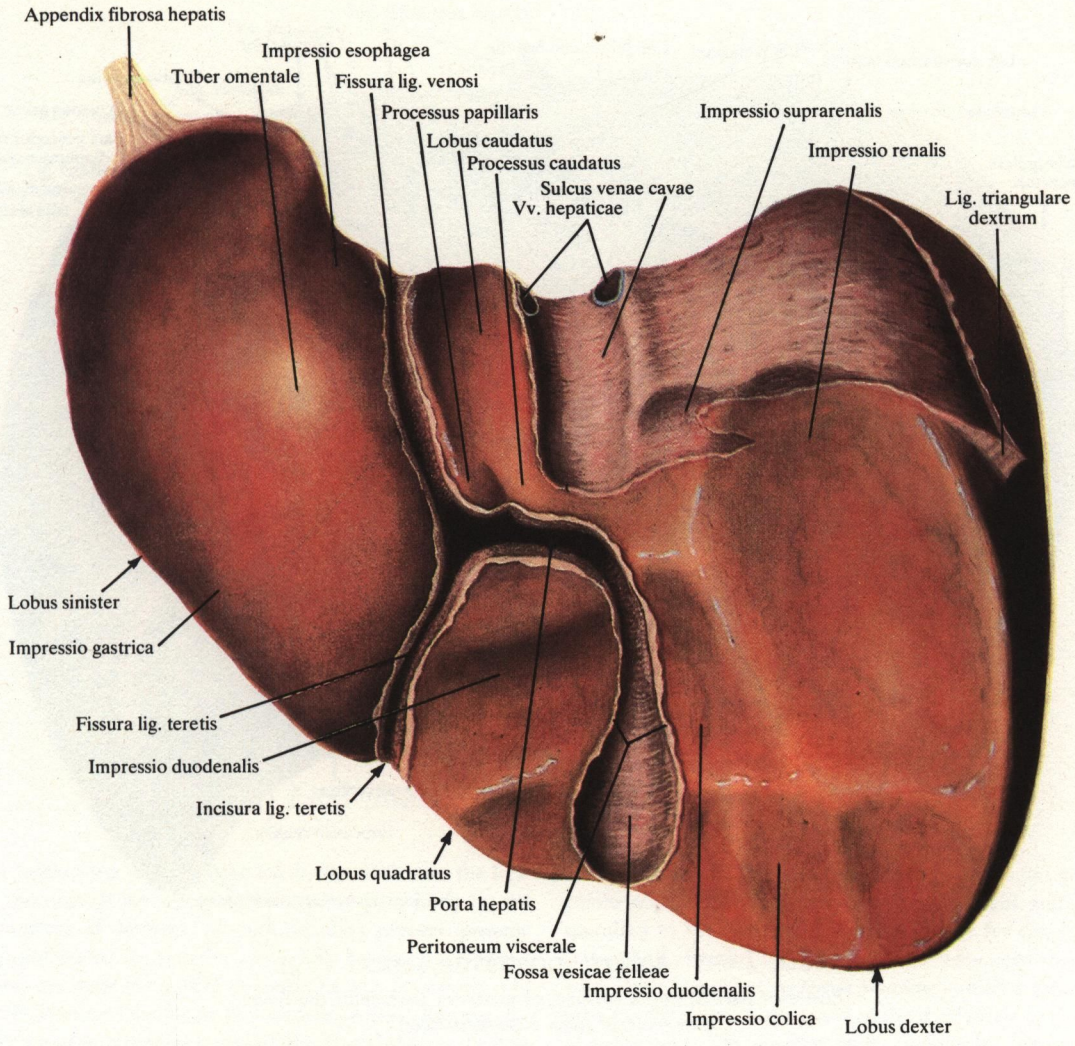

462. *Liver (hepar);* lower surface ($^2/_3$).

(The gall bladder and vessels are removed.)

the back. The anterior one is the deepest and is called the **fissure for the ligamentum teres** *(fissura ligamenti teretis)*; in the embryonal period this is the **groove for the umbilical vein** *(sulcus venae umbilicalis)*; the fissure arises on the lower border of the liver from the **notch for the ligamentum teres** *(incisura ligamenti teretis)* and lodges the **round ligament of the liver** *(ligamentum teres hepatis)* which passes in front and below the umbilicus and contains the obliterated umbilical vein *(vena umbilicalis)*. The posterior part of the left fissure is the **fissure for the ligamentum venosum** *(fissura ligamenti venosi)*; in the embryonal period it is the **fossa ductus venosi**; it runs backwards from the transverse fissure to the left hepatic vein. The position of the left fissure on the lower surface corresponds to the line of attachment of the falciform ligament on the upper surface of the liver. At the same time, the round ligament of the liver is enclosed in the lower border of the falciform ligament on its free anterior area.

The right fissure is a longitudinal depression and is called the **fossa for the gall bladder** *(fossa vesicae felleae)*; the lower border of the liver has a corresponding notch. The fossa is shallower than the fissure for the ligamentum teres but is wider and is an impression of the gall bladder *(vesica fellea)* lodged in it. The fossa stretches backwards to the transverse fissure and is continuous posteriorly from it with the **groove for the vena cava** *(sulcus venae cavae)*.

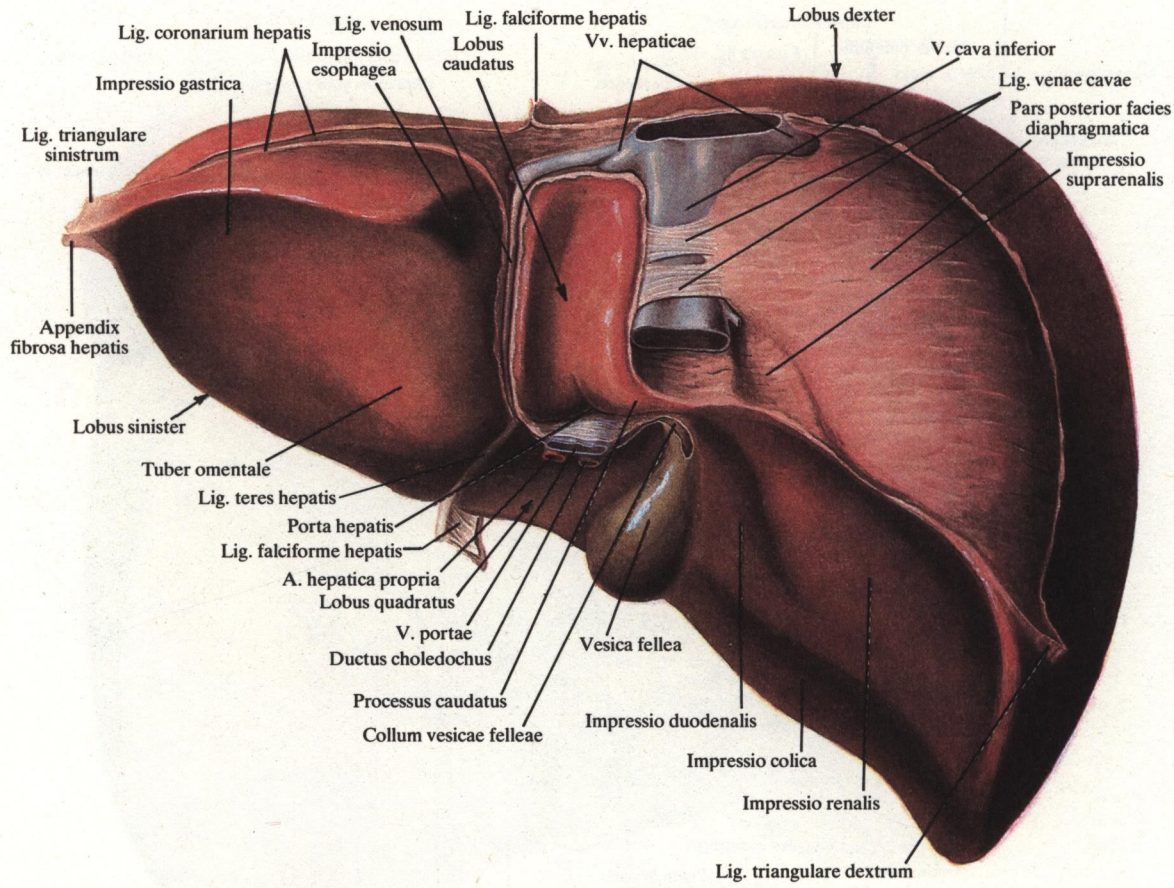

463. ***Liver (hepar);*** posterior aspect ($^2/_3$).

[Posterior part of upper surface, or posterior surface of the liver *(pars posterior faciei diaphragmaticae)*.]

The transverse fissure (Figs 461, 462) is the **porta hepatis** which lodges the **proper hepatic artery** *(arteria hepatica propria)*, the **hepatic duct** *(ductus hepaticus)*, and the **portal vein** *(vena portae)*. Both the artery and the vein separate into the main, right and left, branches in the porta hepatis.

The three fissures divide the lower surface of the liver into four lobes. The left fissure forms the right boundary of the lower surface of the left lobe; the right fissure forms the left boundary of the lower surface of the right lobe of the liver.

Between the right and left fissures on the lower surface of the liver is a middle area which is divided by the transverse fissure into the anterior and posterior areas. The anterior area represents the quadrate lobe *(lobus quadratus)*; the posterior area, the caudate lobe of the liver *(lobus caudatus hepatis)*.

The lower surface of the right lobe of the liver bears nearer to the inferior border the **colic impression** *(impressio colica)*. Posterior to it, on the right is a large depression for the adjoining right kidney, which is called the **renal impression** *(impressio renalis)*; on the left, next to the right fissure is the **duodenal impression** *(impressio duodenalis)*, and still further to the back, to the left of the renal impression, is the **suprarenal impression** *(impressio suprarenalis)* for the right suprarenal gland.

The **quadrate lobe of the liver** *(lobus quadratus hepatis)* is bounded by the fossa of the gall bladder on the right, by the fissure for the ligamentum teres on the left, by the inferior border anteriorly, and by the porta hepatis posteriorly. In the middle of the breadth of the quadrate lobe is a depression shaped like a wide transverse groove, this is the **duodenal impression** *(impressio duodenalis)*; it continues from the right lobe of the liver.

The **caudate lobe of the liver** *(lobus caudatus hepatis)* lies to the back of the porta hepatis and is bounded anteriorly by the transverse fissure of porta hepatis, on the right by the groove for the

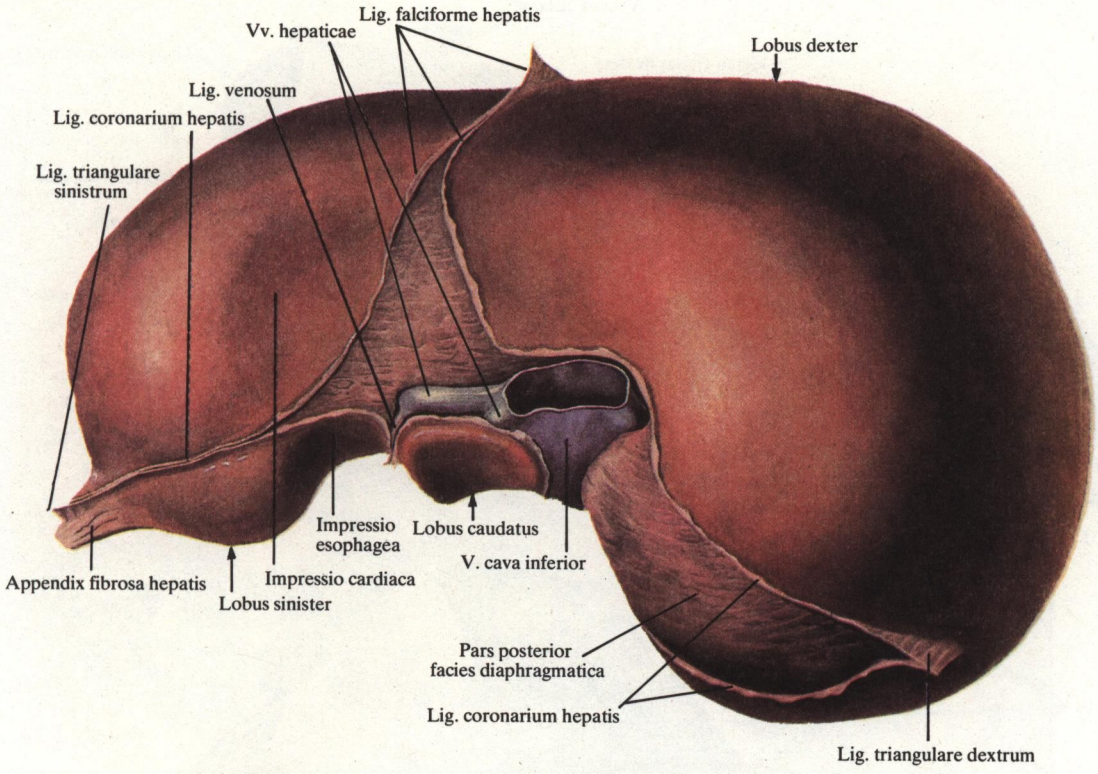

464. *Liver (hepar);* posterosuperior surface ($^2/_3$).

vena cava *(sulcus venae cavae)*, on the left by the fissure for the ligamentum venosum *(fissura ligamenti venosi)*, and posteriorly by the posterior surface of the liver. A small **papillary process** *(processus papillaris)* projects on the anterior area of the caudate lobe on the left; it abuts upon the left part of the porta hepatis posteriorly. On the right the caudate lobe forms the **caudate process** *(processus caudatus)* which passes to the right, bridges the space between the posterior end of the fossa for the gall bladder and the anterior end of the groove for the vena cava, and is continuous with the right lobe of the liver.

The **left lobe of the liver** *(lobus hepatis sinister)* has on its lower surface, nearer to the lower border, a swelling called the **tuber omentale** which faces the lesser omentum *(omentum minus)* (see below). On the posterior border of the left lobe, directly next to the fissure for the ligamentum venosum, is a depression for the adjoining abdominal part of the oesophagus; it is called the **oesophageal impression** *(impressio esophagea)*.

The **gastric impression** *(impressio gastrica)* is to the left of these structures, nearer to the back, on the lower surface of the left lobe.

The posterior part of the upper surface *(pars posterior faciei diaphragmaticae)*, or the posterior surface of the liver (Figs 463, 464) is a rather wide, slightly rounded area of the liver which is not covered by the peritoneum; this is the **bare area** *(area nuda)*. The posterior part forms a concavity corresponding to the adjoining vertebral column. The area is wide in the centre but gradually becomes narrower on the periphery, on the right and left. Corresponding to the right lobe, it has a groove for the inferior vena cava which is called the **groove for the vena cava** *(sulcus venae cavae)*. Three hepatic veins *(venae hepaticae)* draining into the inferior vena cava are seen in the tissue of the liver closer to the upper end of the groove. The margins of the groove for the vena cava are joined by means of a connective-tissue ligament of the inferior vena cava (Figs 461, 463).

The liver is almost completely covered by the peritoneum and can therefore be considered a mesoperitoneal organ (some authors claim it to be intraperitoneal). The peritoneum covers its upper and lower surfaces and the lower border. However, areas of different width, where ligaments approach the liver and where the gall bladder is adjacent to it, remain not covered by the peritoneum. The largest diamond-shaped area that is devoid of the peritoneum is on the posterior surface of the liver, where the liver is in direct contact with the posterior abdominal wall. Another area is that on which the gall bladder lies.

Peritoneal ligaments. The **falciform ligament of the liver** *(ligamentum falciforme hepatis)* suspends the liver from the diaphragm. It is a duplicature of the peritoneum and joins the visceral peritoneum covering the upper surface of the liver with the parietal peritoneum investing the lower surface of the diaphragm. Anteriorly

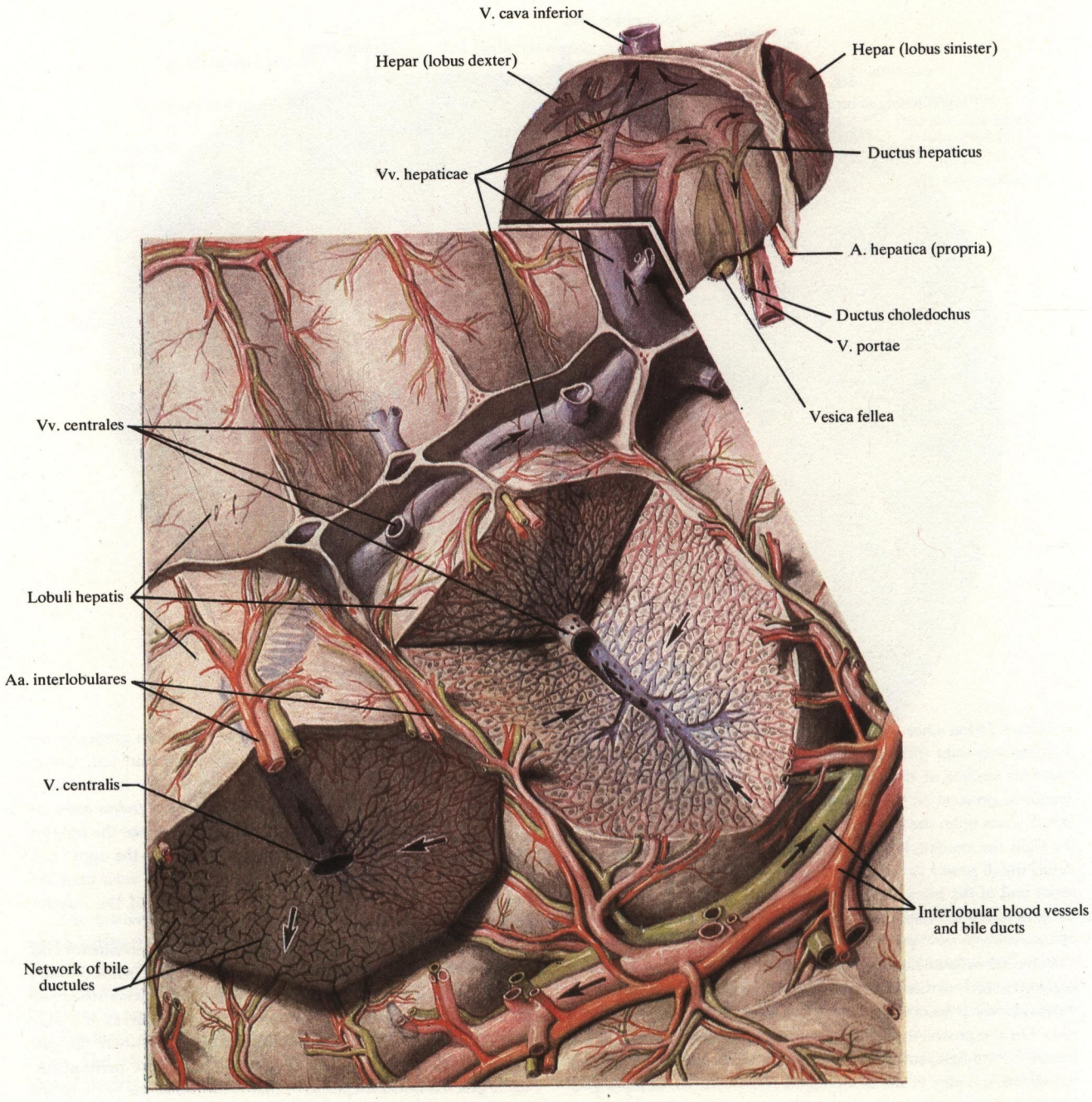

465. *Lobules of liver* (diagram).

the falciform ligament passes over to the anterior abdominal wall as a sagittal septum and, gradually becoming narrower, approaches the umbilicus. As it is pointed out above, the round ligament of the liver *(ligamentum teres hepatis)* is lodged in its free border. Ontogenetically, the falciform ligament is part of the ventral mesentery of the stomach. Both layers of the ligament approach posteriorly at a right angle another peritoneal ligament which is known as the **coronary ligament of the liver** *(ligamentum coronarium hepatis)*. This ligament consists of two layers, one passing from the upper surface of the liver and the other from the lower surface, and at-

466A. *Intrahepatic bile ducts and branches of portal vein* (specimen prepared by N. Lebedints).
(Photograph of a corrosion preparation.)
(Intrahepatic ducts are coloured yellow.)

taches the posterior, extraperitoneal surface of the liver to the posterior abdominal wall.

In the direction of the right and left ends of the posterior surface of the liver both layers of the coronary ligament meet to form a duplicature. The extraperitoneal area of the posterior surface is widest where it corresponds to the posterior surface of the right lobe of the liver, in the region of the thickest part of the organ. The extraperitoneal area of the right lobe is almost triangular, with the apex facing to the right and the base directed to the centre. The inferior vena cava lies here in the widest part. On the posterior surface of the left lobe, the extraperitoneal area between the layers of the coronary ligament is triangular in shape, with the apex facing to the left and the base also at the inferior vena cava, but on the left this area is smaller and narrower. Together these triangular areas make a rhombus shape. The falciform ligament approaches the coronary ligament, and the left layer of its duplicature is continuous with the part of the coronary ligament on the left lobe while the right layer is continuous with the part of the ligament on the right lobe. Posteriorly, the coronary ligament is directly continuous with the layers of the posterior parietal peritoneum. At the right and left ends of the liver the coronary ligament forms small triangular duplicatures passing for a small distance to the right and left and attaching the liver to the diaphragm; these are the right and left triangular ligaments *(ligamenta triangularia dextrum* et *sinistrum)*.

The visceral peritoneum on the lower surface of the liver gives rise to ligaments which connect it to the lesser curvature of the stomach, the **hepatogastric ligament** *(ligamentum hepatogastricum)*, and to the first part of the duodenum, the **hepatoduodenal ligament** *(ligamentum hepatoduodenale)*. These ligaments extend almost frontally and are continuous one with the other. On the surface of the liver they arise on the left from the visceral peritoneum of the posterior part of the fissure for the ligamentum teres (the hepatogastric ligament) and on the right, from the visceral peritoneum in the region of the porta hepatis (the hepatoduodenal ligament).

Structure of the liver. The surface of the liver is enclosed in a **serous coat** *(tunica serosa)* with an underlying **subserous coat** *(tela subserosa)* and a **fibrous coat** *(tunica fibrosa)*. The connective tissue of the fibrous coat together with the vessels penetrates the parenchyma through the porta hepatis and the posterior end of the fissure for the ligamentum teres as the **hepatobiliary capsule** *(capsula fibrosa perivascularis)*. The processes of the capsule contain bile

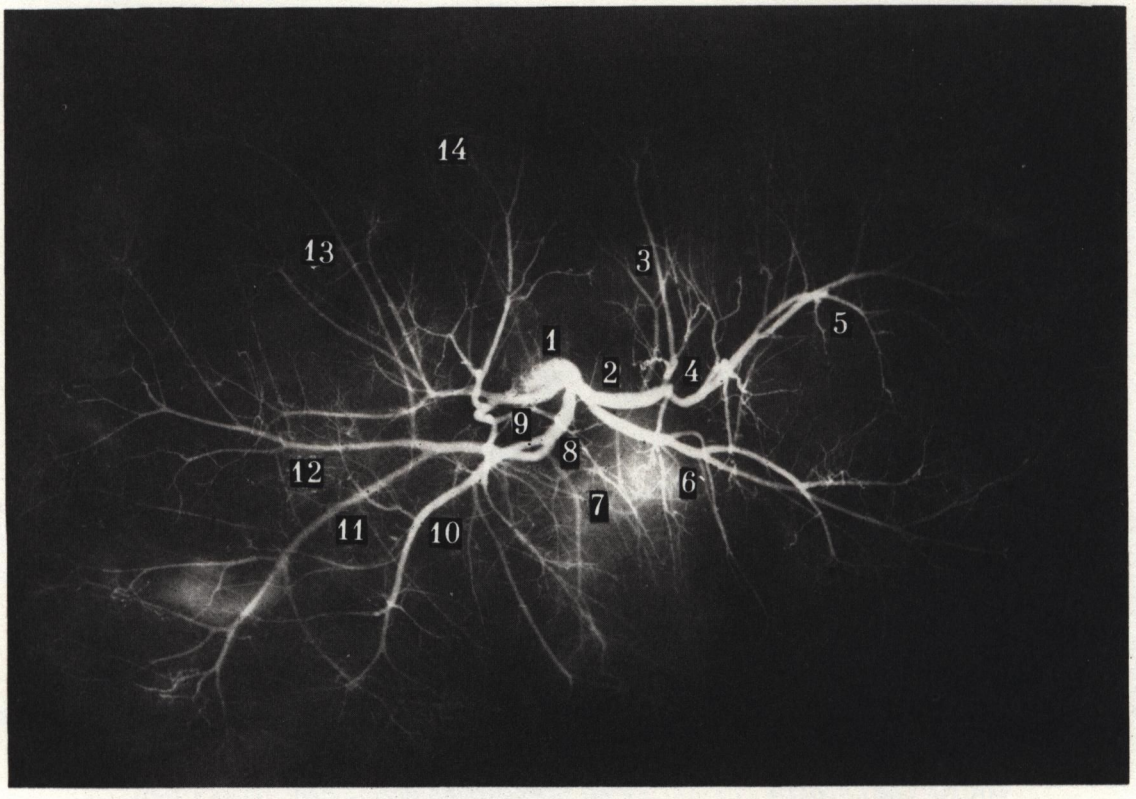

466B. *Intrahepatic bile ducts* (specimen prepared by N. Lebedints). (Photograph of radiograph, ⅔.)

1—common hepatic duct
2—left hepatic duct
3—medial duct of left hepatic duct
4—anterior (main) duct of left lobe
5—lateral duct of left hepatic duct
6—posterior (main) duct of left lobe
7—right duct of caudate lobe
8—posterior duct of right hepatic duct
9—anterior duct of right hepatic duct
10—superoposterior duct of right lobe
11—posteroinferior duct of right lobe
12—inferior main duct of right lobe
13—anteroinferior duct of right lobe
14—paracystic duct (lies subperitoneally in the right cystohepatic angle)

ducts, branches of the portal vein and of the proper hepatic artery. Consequently, the fibrous coat and its intrahepatic processes form a connective-tissue framework whose compartments contain the lobules of the liver.

The **lobule of the liver** *(lobulus hepaticus)* (Fig. 465) is 1–2 mm in size and consists of liver cells called **hepatocytes** *(hepaticocyti)* which form **hepatic plates** *(laminae hepaticae)*. In the centre of the lobule is a **central vein** *(vena centralis)*, and around the lobule lie **interlobular arteries** and **veins** (*arteriae interlobulares* et *venae interlobulares*) which give rise to **interlobular capillaries** *(vasa capillaria interlobularia)*. The interlobular capillaries enter the lobule in which they are continuous with **sinusoids** *(vasa sinusoidea)* lying between the hepatic plates. The sinusoids contain mixed arterial and venous (portal) blood and drain into a central vein. The central veins drain into the **sublobular** (collecting) **veins** *(venae sublobulares)* which in turn drain into the **right, middle,** and **left hepatic veins** (*venae hepaticae dextrae, mediae* et *sinistrae*).

Between the hepatocytes are the **biliary canaliculi** *(canaliculi biliferi)* which drain into the **bile ductules** *(ductuli biliferi)*; the latter unite outside the lobules to form the **interlobular bile ducts** *(ductus interlobulares biliferi)*. The interlobular bile ducts form segmental ducts (Figs 467 A, 467 B).

Based on the results of study of the intrahepatic bile ducts, a modern idea of the lobes and segments of the liver developed (Figs 466, 467). A new boundary between the right and left lobes of the liver (*lobi hepatis dexter* et *sinister*) is now generally recognized. It passes through the fossa for the gall bladder and the groove for the (inferior) vena cava (the previously accepted boundary was on the line of attachment of the falciform ligament). The quadrate lobe *(lobus quadratus)* is now regarded a part of the left lobe; in view of this the left lobe, in the previous sense, is more suitable to be named the left lobe proper. The caudate lobe *(lobus caudatus)* is related neither to the right nor the left lobe, though some authors consider it to be a part of the left lobe.

The **right lobe of the liver** *(lobus hepatis dexter)* has an **anterior** and a **posterior segment** (*segmentum anterius* et *segmentum posterius*).

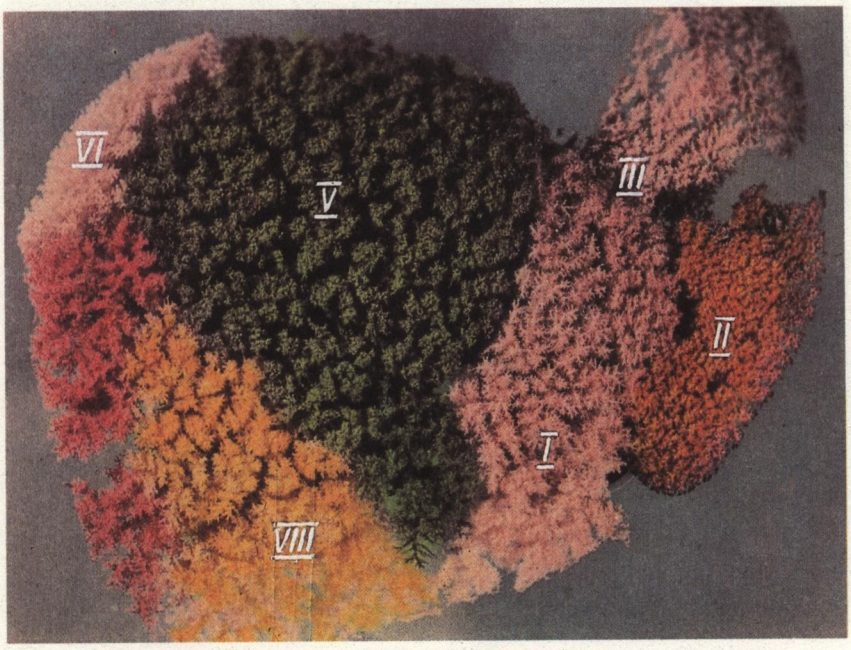

467A. *Segments of liver;* superior aspect (specimen prepared by K. Kudaibergenov). (Photograph of polychromatic corrosion specimen.)

I—anterior segment of left paramedian sector
II—segment of left lateral sector
III—segment of left dorsal sector
IV—posterior segment of left paramedian sector
V—posterior segment of right paramedian sector
VI—posterior segment of right lateral sector
VII—anterior segment of right lateral sector
VIII—anterior segment of right paramedian sector

The anterior segment actually corresponds to the anteromedial area of the right lobe. It consists of the upper and anterior parts of the upper surface of the right lobe and the anteromedial part of the lower surface adjoining the fossa for the gall bladder on the right. The posterior segment corresponds to the posterolateral area of the right lobe. It consists of the right and posterior surfaces of the upper surface of the right lobe and the posterolateral part of its lower surface.

The **left lobe of the liver** *(lobus hepatis sinister)* is formed by the **medial** and **lateral segments** (*segmentum mediale* et *segmentum laterale*) the boundary between which passes on the falciform ligament through the fissures for the ligamentum teres and ligamentum venosum. A **quadrate portion** *(pars quadrata)* corresponding to the **quadrate lobe** *(lobus quadratus)* is distinguished in the medial segment. The lateral segment corresponds to the left lobe proper.

Each segment is divided into posterosuperior and antero-inferior area which are segments of the second order. Most authors acknowledge the scheme of the segmental structure of the liver, according to which the anterior segment of the right lobe is divided into segments V and VIII, the posterior segment of the right lobe—into segments VI and VII, the lateral segment of the left lobe—into segments II and III; the medial segment of the left lobe (segment IV) and the caudate lobe (segment I) are regarded as single-segment areas of the liver.

The boundaries between the segments of the liver are individually variable.

The lobes and segments of the liver have their own bile ducts and branches of the portal vein and proper hepatic artery (Figs 466 A, 466 B; 467 A, 467 B). The right lobe is drained via the **right hepatic duct** *(ductus hepaticus dexter)* which has an **anterior** and **posterior duct** (*ramus anterior* et *ramus posterior*). The left lobe of the liver is drained by the **left hepatic duct** *(ductus hepaticus sinister)* which has a **lateral** and **medial duct** (*ramus medialis* et *ramus lateralis*). The caudate lobe is drained by the **right** and **left ducts of the caudate lobe** (*ductus lobi caudati dexter* et *ductus lobi caudati sinister*).

The anterior duct of the right hepatic duct is formed by union of the ducts of segments V and VIII; the posterior duct—by the ducts of the VI and VII segments; the lateral duct of the left hepatic duct is formed by union of the ducts of segments II and III. The ducts of the quadrate lobe open into the medial duct of the left hepatic duct, into the duct of segment IV. The right and left ducts of the caudate lobe (the ducts of segment I) may open together or separately into the right, left, and common hepatic ducts as well as into the posterior duct of the right and the lateral duct of

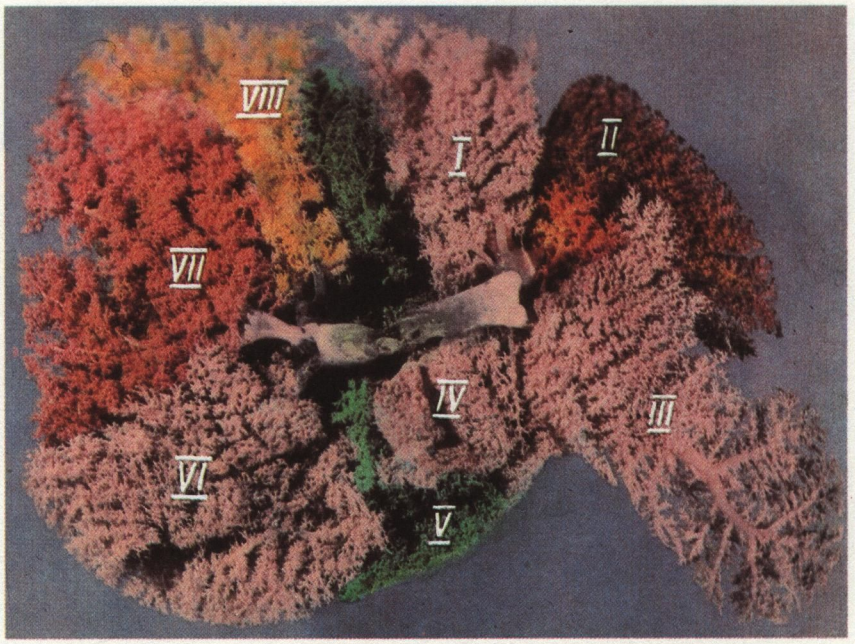

467B. *Segments of liver;* inferior aspect (specimen prepared by K. Kudaibergenov). (Photograph of a polychromatic corrosion specimen.)

(Designations the same as those in Fig. 467A.)

the left hepatic ducts. Other variants of connection of the ducts of segments I-VIII are encountered. The ducts of segments III and IV are often connected to one another.

The right and left hepatic ducts unite to form the **common hepatic duct** *(ductus hepaticus communis)* at the anterior margin of the porta hepatis or in the hepatoduodenal ligament. The right and left hepatic ducts and their segmental ducts are inconstant structures; in their absence the other ducts drain into the common hepatic duct. The length of the common hepatic duct varies from 4 to 5 cm, its calibre is from 4 to 5 mm; the mucous membrane is smooth and forms no folds.

Topography of the liver. The liver occupies the right hypochondriac region, the epigastric region, and part of the left hypochondriac region. Its skeletopy is determined by projection on the thoracic walls. The highest point of the position of the liver (right lobe) is found on the right and in front on the mamillary (mediocla vicular) line on the level of the fourth intercostal space; the highest point to the left of the sternum (left lobe) is on the level of the fifth intercostal space. The lower boundary of the liver on the right axillary line is on the level of the tenth intercostal space, then passes anteriorly along the right costal arch. At the level of the right mamillary line it comes out from under the arch and passes from right to left upwards across the epigastric region. The lower boundary of the liver crosses the linea alba in the middle of the distance between the xyphoid process and the umbilicus. At the level of the left sixth costal cartilage the lower boundary of the left lobe crosses the costal arch to meet the upper boundary to the left of the sternum.

The position of the boundary of the liver at the back on the right scapular line is determined from the level of the seventh intercostal space (or eighth rib) superiorly to the upper border of the eleventh rib inferiorly.

Syntopy of the liver. The upper surface of the liver is in contact with the right and partly with the left dome of the diaphragm; the anterior surface successively adjoins the costal part of the diaphragm and the anterior abdominal wall; posteriorly the liver is in contact with the tenth and eleventh thoracic vertebrae, the crura of the diaphragm, the abdominal part of the oesophagus, the aorta, and the right suprarenal gland. The lower surface of the liver is in relation with the cardiac portion, body, and pylorus of the stomach, the first part of the duodenum, the right kidney, the right flexure of the colon, and the right end of the transverse colon (the fields of contact of the lower surface of the liver with the adjacent organs are described above). The gall bladder also lies on the lower surface of the liver.

Age features of the liver. The liver of a newborn is relatively large and constitutes one-twentieth of the total body weight (one-fiftieth in the adult); it occupies more than half of the abdominal cavity, and causes the thorax and abdominal wall to bulge out; its lower border is on the level of the umbilicus.

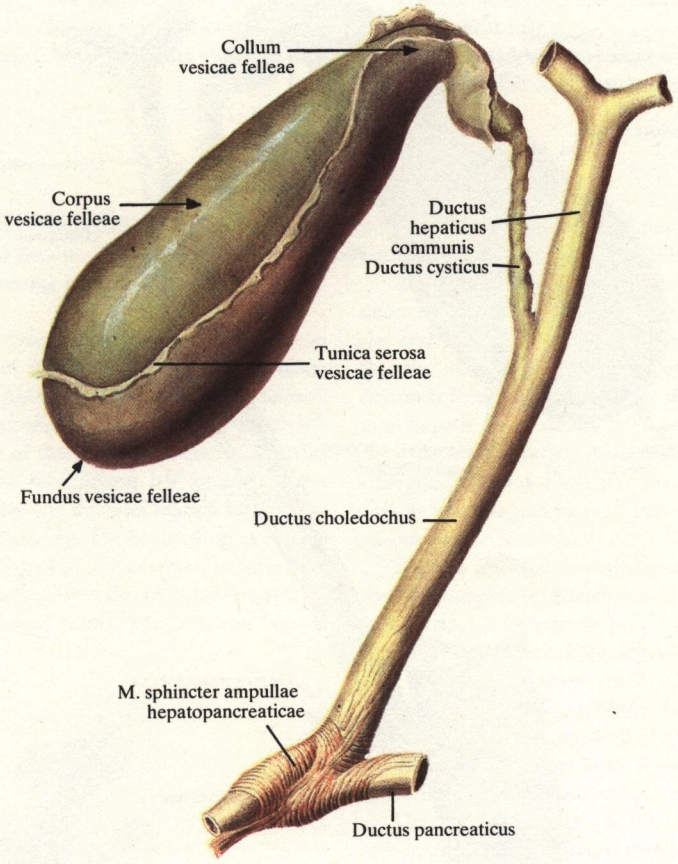

468. *Gall bladder (vesica fellea) and bile ducts (vasa bilifera).*

THE GALL BLADDER

The **gall bladder** *(vesica fellea)* (Figs 468, 469) is a sac-like reservoir for bile produced in the liver; it is elongated and one of its ends is wide while the other is narrow; its width gradually reduces in the direction from the fundus to the neck. The length of the gall bladder varies from 8 to 14 cm, its width—from 3 to 5 cm, and its capacity, from 40 to 70 cm^3. It is dark-green in colour and its wall is relatively thin.

The gall bladder has a **fundus** *(fundus vesicae felleae)* which is its distal and widest part, a **body** *(corpus vesicae felleae)* which is its middle part, and a **neck** *(collum vesicae felleae)* which is its peripheral narrow part. The neck is continuous with the **cystic duct** *(ductus cysticus)* by means of which the gall bladder communicates with the **bile duct** *(ductus choledochus)*.

The gall bladder lies on the lower surface of the liver in the fossa for the gall bladder *(fossa vesicae felleae)* (Fig. 462) separating the anterior surface of the right lobe from the quadrate lobe. The fundus of the gall bladder is directed towards the lower border of the liver on which is a notch of the gall bladder from under which it projects. The neck is directed at the porta hepatis and is enclosed together with the cystic duct in the duplicature of the hepatoduodenal ligament. A flexure forms usually at the junction of the body of the gall bladder with its neck as a result of which the neck is set at an angle to the body.

The gall bladder is mesoperitoneal: lying in the fossa for the gall bladder, its superior surface, which is devoid of the peritoneum, is connected to the fibrous coat of the liver by areolar tissue. Its free surface facing downwards into the abdominal cavity is covered by the visceral peritoneum which passes on to it from the adjacent areas of the liver. In some cases the gall bladder may be intraperitoneal and may even have a mesentery. The fundus of the

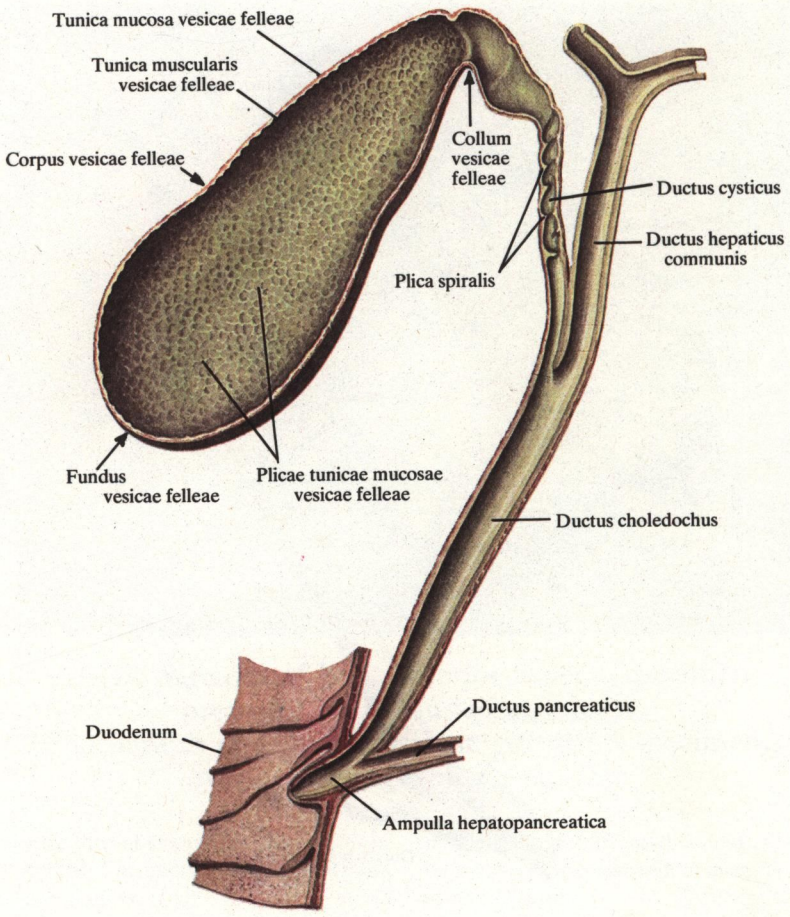

469. ***Gall bladder (vesica fellea) and bile ducts (vasa bilifera)*** **(2/3).**

(Mucous membrane of gall bladder and bile ducts.)

gall bladder projecting from under the notch of the liver is usually completely covered by the peritoneum.

Structure of the gall bladder. The wall of the gall bladder consists of three coats (except for the upper extraperitoneal wall)—serous *(tunica serosa vesicae felleae)*, muscular *(tunica muscularis vesicae felleae)*, and mucous *(tunica mucosa vesicae felleae)*. Under the peritoneum the wall is enclosed in a thin loose layer of connective tissue; this is the subserous coat of the gall bladder *(tela subserosa vesicae felleae)*; it is developed best on the extraperitoneal surface.

The **muscular coat of the gall bladder** *(tunica muscularis vesicae felleae)* is formed by a single circular layer of smooth muscles among which are also bundles of longitudinal and oblique fibres. The muscular coat is less pronounced in the fundus but stronger in the region of the neck where it is directly continuous with the muscular coat of the cystic duct.

The **mucous coat of the gall bladder** *(tunica mucosa vesicae felleae)* is thin and has an underlying **submucous coat of the gall bladder** *(tela submucosa vesicae felleae)* in the body and neck. The mucous coat forms numerous small **folds of the gall bladder** *(plicae tunicae mucosae vesicae felleae)* lending it the appearance of a net. In the region of the neck the mucous membrane has a few spirally arranged folds passing next to one another. These are called the **spiral valves** *(plicae spirales)*; they are also present in the cystic duct. The mucous coat of the gall bladder is lined with single-layer columnar epithelium; glands are embedded in the submucous coat of the neck (Fig. 470).

Topography of the gall bladder. The fundus of the gall bladder is projected onto the anterior abdominal wall in an angle formed by the lateral border of the right rectus abdominis muscle and the margin of the right costal arch, which corresponds to the

end of the ninth costal cartilage. The lower surface of the gall bladder is related to the anterior wall of the first part of the duodenum; on the right the gall bladder is in relation with the right flexure of the colon.

The gall bladder is often connected to the duodenum or colon by a peritoneal fold.

The gall bladder is supplied with blood by the cystic artery *(arteria cystica)* which is a branch of the proper hepatic artery.

THE BILIARY DUCTS

There are three **biliary ducts** (extrahepatic bile channels) *(vasa bilifera)* (Fig. 468): the common hepatic duct *(ductus hepaticus communis)*, the cystic duct *(ductus cysticus)*, and the bile duct *(ductus choledochus)*.

The **common hepatic duct** *(ductus hepaticus communis)* forms in the porta hepatis from union of the **right** and **left hepatic ducts** (*ductus hepaticus dexter* et *ductus hepaticus sinister*). The right hepatic duct forms from union of the anterior and posterior ducts; the left hepatic duct forms from union of the lateral and medial ducts as well as the duct of the caudate lobe *(ductus lobi caudati)*. These three ducts drain the intraorganic bile ductules *(ductuli biliferi)* and interlobular ducts *(ductuli interlobulares)*. On descending as a component of the hepatoduodenal ligament, the common hepatic duct unites with the cystic duct extending from the gall bladder; as a result the bile duct *(ductus choledochus)* forms. The common hepatic duct is 4–5 cm long and 4–5 mm in diameter. Its mucous membrane is smooth and forms no folds.

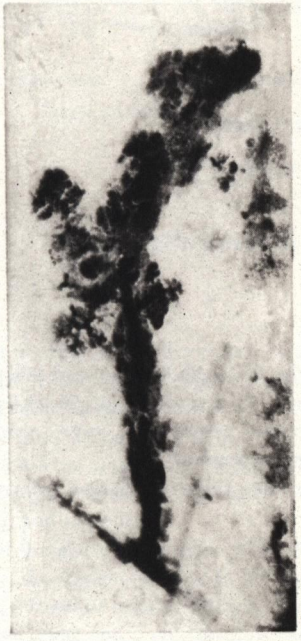

470. *Gland of bile duct* (specimen prepared by Ya. Sinelnikov). (Photomicrograph.)

(Gland isolated from completely stained wall of the bile duct.)

The **cystic duct** *(ductus cysticus)* is 3 cm in length and 3 mm in diameter. The neck of the gall bladder forms two flexures, one with the body and the other with the cystic duct (a bird's beak). After this the duct, as a component of the hepatoduodenal ligament, descends from the right slightly to the left to unite with the common hepatic duct, usually at an acute angle. The muscular coat of the cystic duct is poorly developed though it consists of two layers, a longitudinal and a circular one. For the distance of the cystic duct its mucous coat forms a fold of several spirals, this is the **spiral valve** *(plica spiralis)*.

The **bile duct** *(ductus choledochus)* is embedded in the hepatoduodenal ligament. In direction it is a continuation of the common hepatic duct. On average it is 7–8 cm long, but may sometimes measure up to 12 cm. Four segments are distinguished in the bile duct: (1) a segment above the duodenum; (2) a segment behind the first part of the duodenum; (3) a segment lodged between the head of the pancreas and the wall of the descending colon; (4) a segment which adjoins the head of the pancreas and passes obliquely across it to the duodenal wall.

The last segment of the bile duct unites with the pancreatic duct to drain into a common dilatation which is called the **ampulla of the bile duct** *(ampulla hepatopancreatica)*. This ampulla opens into the second part of the duodenum at the apex of the greater duodenal papilla *(papilla duodeni major)* 15 cm from the pylorus. The ampulla may reach 5 × 12 mm in size.

The manner in which the ducts drain into the duodenum varies: they may open into it separately or one of them may drain into another.

The openings of the ducts in the region of the greater duodenal papilla are surrounded by a muscle called the **sphincter of the ampulla of the bile duct** *(musculus sphincter ampullae hepatopancreaticae)* (Fig. 468). In contrast to the walls of the common hepatic and cystic ducts, the wall of the bile duct has a stronger muscular coat forming two layers. The mucous coat of the bile duct forms no valves, with the exception of the distal segment in which there are a few folds. The submucous coat of the extrahepatic biliary ducts contains **mucous bile glands** *(glandulae mucosae biliosae)*.

Topography of the biliary ducts. The extrahepatic ducts are embedded in the duplicature of the hepatoduodenal ligament together with the hepatic artery and its branches and the portal vein. The bile duct is at the right border of the ligament, to the left of the duct is the hepatic artery, and deeper and between them is the portal vein; besides, lymph vessels, glands, and nerves lie between the layers of the ligament.

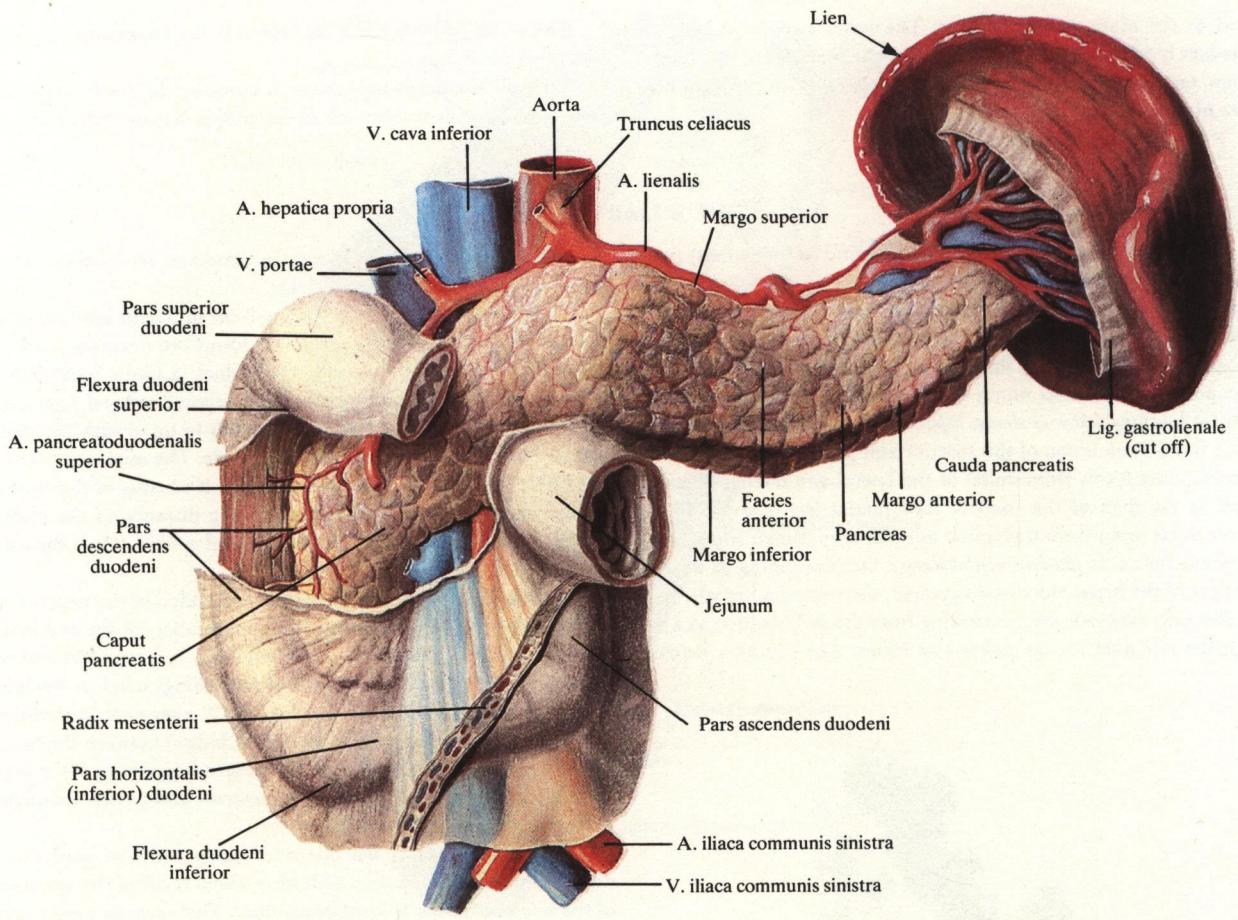

471. ***Pancreas, duodenum, and spleen (lien);*** anterior aspect ($^2/_3$).

The proper hepatic artery separates into the right and left hepatic arteries in the middle of the length of the ligament. The right hepatic artery *(arteria hepatica dextra)* passes upwards and under the common hepatic duct where it gives off the cystic artery *(arteria cystica)* which runs to the right and upwards into the region of the angle (space) formed from union of the cystic duct with the common hepatic duct, and stretches on the wall of the gall bladder.

Innervation: the liver, gall bladder, and biliary ducts are supplied by nerves from the hepatic plexus *(plexus hepaticus)* [the sympathetic trunk *(truncus sympathicus)*, vagus nerve *(nervus vagus)*, phrenic nerve *(nervus phrenicus)*].

Blood supply: the common hepatic artery *(arteria hepatica communis)*.

THE PANCREAS

The **pancreas** (Figs 471–473, 479, 480) is a large digestive gland situated behind the stomach on the posterior abdominal wall on the level of the lower thoracic (eleventh, twelfth) and upper lumbar (first, second) vertebrae. Its long axis lies almost transversely crossing the vertebral column in front; one-third of the gland is to the right and two-thirds to the left of the midplane, i.e. to the right of the vertebral column (in the duodenal curve) in the epigastric and left hypochondriac regions.

The pancreas is projected on the abdominal wall 5–10 cm above the umbilicus.

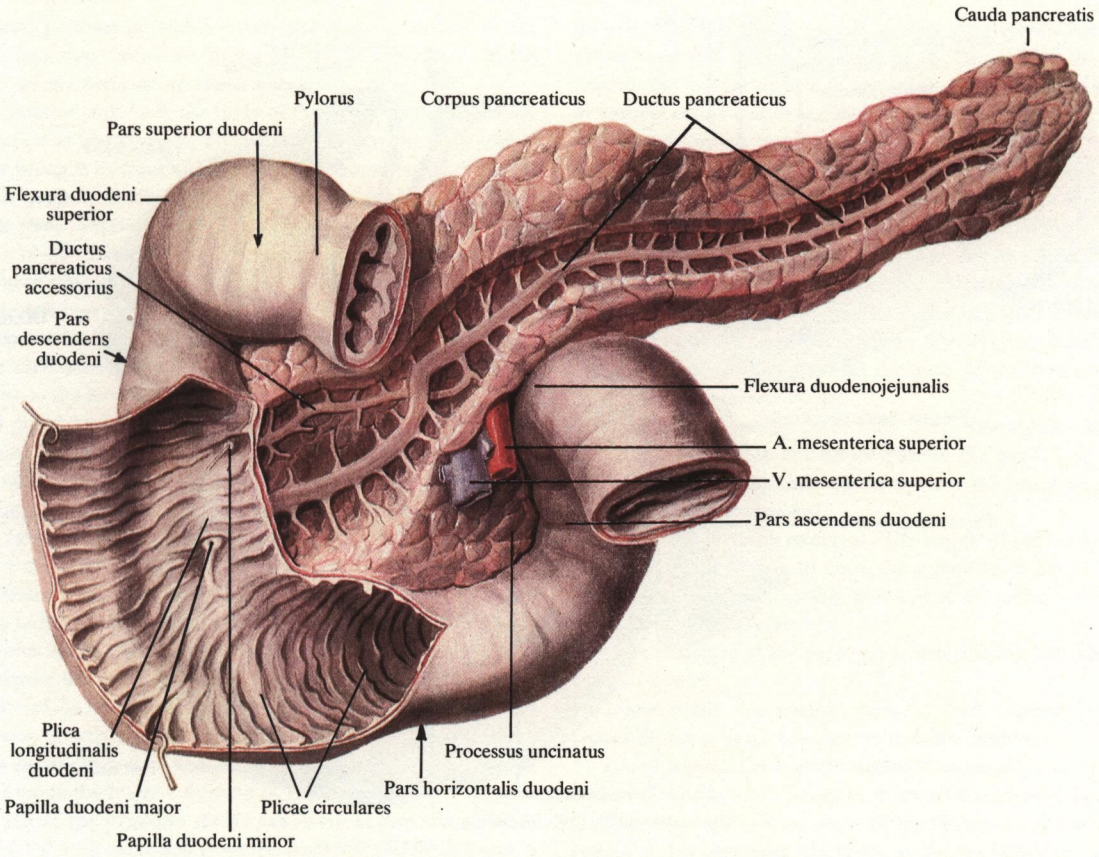

472. ***Pancreas and duodenum;*** anterior aspect ($^2/_3$).

(The pancreatic ducts are separated in the gland; the anterior wall of part of the duodenum is cut open.)

The pancreas is composed of three parts arranged next to one another from right to left: a head *(caput pancreatis)*, a body *(corpus pancreatis)*, and a tail *(cauda pancreatis)*. Between the head and body is a small narrow part, the neck.

The pancreas has an anterior and a posterior surface; in the body are also distinguished an inferior surface and three borders: anterior, superior, and inferior.

The length of the gland varies from 16 to 22 cm, its width—from 3 to 9 cm (in the region of the head), its thickness—from 2 to 3 cm, and weight—from 70 to 80 g. The pancreas has the appearance of a lobulated organ and is greyish-pink resembling the salivary parotid gland in colour. It is shaped like a horizontally placed letter S whose right part (the head) is on a lower level, that of the first and second lumbar vertebrae, while the middle (body) and the left (tail) parts ascend obliquely to the left so that the tail is in the left hypochondriac region, on the level of the eleventh and twelfth ribs.

The **head of the pancreas** *(caput pancreatis)* is situated to the right of the first and second lumbar vertebrae. It is the widest part of the gland; its right end curves downwards to form the **uncinate process** *(processus uncinatus)* (Fig. 473) which is directed to the left. The right half of the body curves slightly upwards and forwards, the left half curves downwards, and finally, the tail is directed upwards (Fig. 471). On the inferior border of the neck is the **pancreatic notch** *(incisura pancreatis)* which sets apart the uncinate process and continues on the posterior surface of the neck as a groove stretching obliquely upwards and to the right; the groove lodges the superior mesenteric artery and the superior mesenteric vein which unites here with the splenic vein to continue upwards as the portal vein.

The head of the pancreas is in contact with the duodenum which embraces it like a horseshoe so that the first part of the duodenum lies superiorly and partly anteriorly to it, the second part embraces the right border, and the third part—the inferior border.

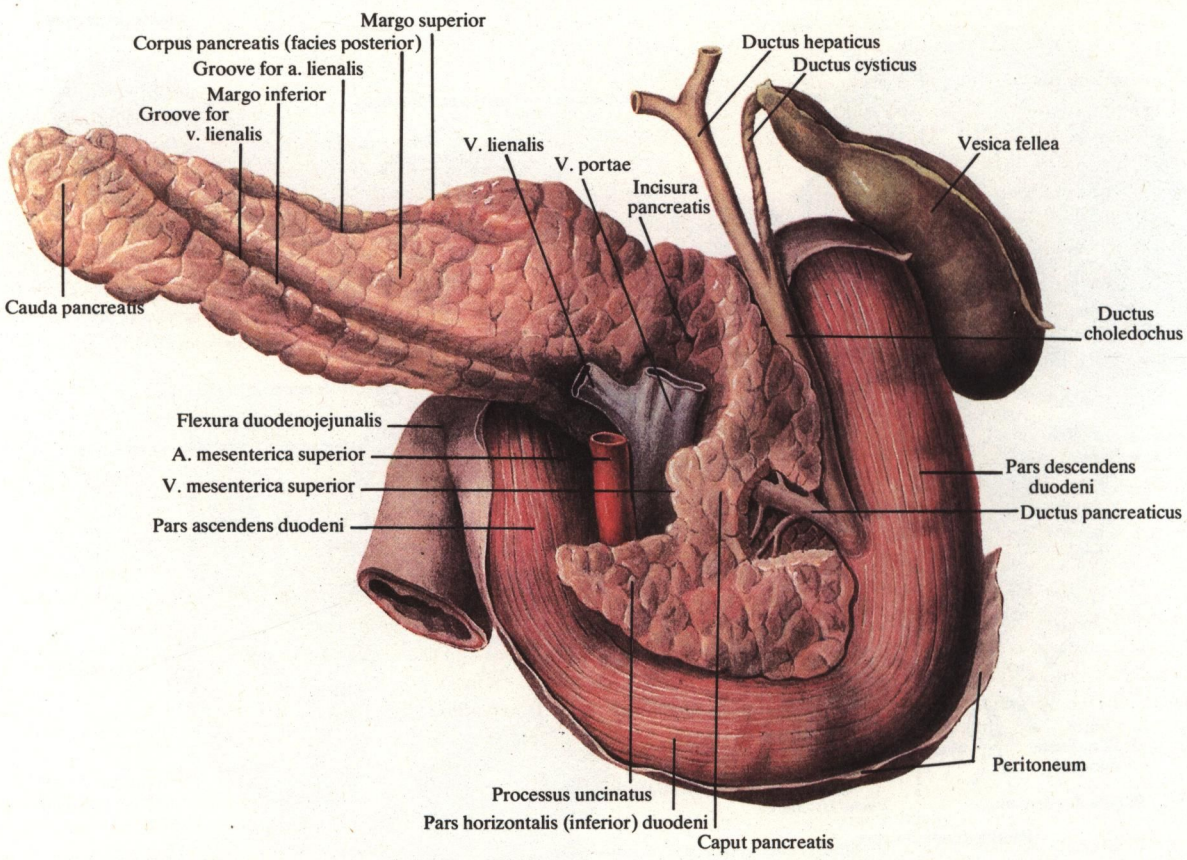

473. ***Pancreas, duodenum, gall bladder (vesica fellea), and bile ducts (vasa bilifera);*** posterior aspect ($^2/_3$).

(Part of the pancreatic duct is exposed in the head of the gland.)

The bile duct *(ductus choledochus)* descends posteriorly in the upper half of the fissure between the head of the pancreas and the second part of the duodenum and lies in contact with the substance of the gland before opening into the duodenum.

Posteriorly the head of the pancreas is in contact with the right renal vein, the renal artery, and the inferior vena cava. The left border of the uncinate process in the region of the neck is in relation with the right crus of the diaphragm and the abdominal aorta.

The anterior surface of the head of the pancreas is covered by the parietal peritoneum; it is crossed in the middle by the root of the transverse mesocolon as a result of which the upper part of the head protrudes into the lesser sac of the peritoneum *(bursa omentalis)*; it is separated by the peritoneum from the posterior surface of the stomach (pyloric portion). The lower part of the head which is covered by the peritoneum, just like the adjoining third part of the duodenum, is below the root of the transverse mesocolon and is directed into the right sinus of the lower storey of the abdominal cavity where the loops of the small intestine lie next to it.

The neck of the pancreas adjoins on the right the duodenojejunal flexure; the superior mesenteric vessels emerge from under its inferior border in the region of the pancreatic notch.

The **body of the pancreas** *(corpus pancreatis)* is on the level of the first lumbar vertebra. It is prismatic in shape and has three surfaces (anterior, posterior, and inferior) and three borders (superior, anterior, and inferior). The **anterior surface** *(facies anterior corporis pancreatis)* faces to the front and slightly upwards; it is bounded inferiorly by the **anterior border** *(margo anterior corporis pancreatis)* and superiorly by the **superior border** *(margo superior corporis pancreatis)*. The **posterior surface** *(facies posterior corporis pancreatis)* faces to the back; it is bounded by the superior and inferior borders. The narrow **inferior surface** *(facies inferior corporis pancreatis)* faces downwards and is bounded by the anterior and inferior borders.

The root of the transverse mesocolon and the layers of the greater omentum *(omentum majus)* which are fused with it are attached to the anterior border of the body of the pancreas. Superiorly, along the anterior border the upper layer is continuous with

the parietal peritoneum which covers the anterior surface of the pancreas and thus forms the lining for the posterior wall of the lesser sac of the peritoneum *(bursa omentalis)*.

The anterior surface of the body of the pancreas faces the posterior surface of the stomach. The right, adjoining the neck part of the body which is in front of the vertebral column (second lumbar vertebra), projects to the front and upwards to form the **tuber omentale** *(tuber omentale pancreatis)*; it is on the level of the lesser curvature of the stomach, faces the lesser omentum, and comes in contact here with the tuber omentalis of the left lobe of the liver *(tuber omentale hepatis)*.

The posterior surface of the body of the gland is in relation with the abdominal aorta, the coeliac plexus, and the left renal vein; more to the left, the body of the gland is related to the left suprarenal gland and the left kidney. The posterior surface of the gland bears grooves lodging the splenic artery and below it, immediately under the superior border close to the middle of the posterior surface—the splenic vein.

The inferior surface of the pancreas is below the root of the transverse mesocolon. In the middle it is in relation with the hepatojejunal flexure. To the left, the inferior surface is in contact with the loops of the small intestine and an area of the transverse colon. The inferior surface is separated from the posterior surface by a blunt inferior border. The anterior surface is separated from the posterior surface by a sharp superior border on which the splenic artery runs. A peritoneal fold containing the left gastric artery stretches in the region of the tuber omentale from the superior border towards the lesser curvature of the stomach.

The **tail of the pancreas** *(cauda pancreatis)* is directed upwards and to the left and, departing from the posterior abdominal wall, it passes between the layers of the gastrosplenic ligament *(ligamentum gastrolienale)*; the splenic vessels by-pass the superior border of the gland here and stretch in front of it. The tail of the pancreas reaches the medial surface of the spleen with which its end comes in contact below and to the back of the hilus. Inferiorly, it is in relation with the left (splenic) flexure of the colon.

The **pancreatic duct** *(ductus pancreaticus)* (see Fig. 472) stretches from the tail to the head in the tissue of the gland in the middle of the distance between the superior and anterior borders, closer to the posterior than to the anterior surface. For its whole length it receives secondary ducts from the surrounding lobes of the gland. On reaching the right border of the head, the duct unites with the bile duct to form the **ampulla of the bile duct** *(ampulla hepatopancreatica)* in which they open on the apex of the greater duodenal papilla *(papilla duodeni major)*.

A second, **accessory pancreatic duct** *(ductus pancreticus accessorius)* is often found in the upper part of the head; it opens separately above the main duct on the apex of the lesser duodenal papilla *(papilla duodeni minor)*.

Age features of the pancreas. The length of the pancreas in the newborns varies from 3 to 6 cm, the weight from 2.5 to 3.0 g. The gland of a newborn is weakly attached to the posterior abdominal wall and is relatively mobile.

(The structure of the pancreas is described in Vol. III, *The Endocrine Glands*)

Innervation: the coeliac, hepatic, and superior mesenteric plexus *(plexus celiacus, hepaticus, mesentericus superior)*.

Blood supply: the hepatic, superior mesenteric, and splenic arteries (*arteriae hepatica communis, mesenterica superior* et *lienalis*).

The spleen *(lien)* is an organ of the circulatory (blood-vascular) system and is therefore described in the respective section of this volume.

THE PERITONEUM

The **peritoneum** (Figs 474–483) is a thin serous membrane of the abdominal cavity which has a smooth, bright homogeneous surface. It covers the walls of the cavity of the abdomen and that of the true pelvis and to a certain extent the free, facing them surfaces of organs invested in it. The surface of the peritoneum measures 20 400 cm^2 on average and is equal to that of the skin. The peritoneum is marked by a complex microscopic structure. Its main elements are a connective-tissue basis formed of many strictly oriented layers of a certain structure and an overlying layer of mesothelial cells.

The peritoneum which lines the walls of the abdomen is called the **parietal peritoneum** *(peritoneum parietale)*, and that covering the organs is known as the **visceral peritoneum** *(peritoneum viscerale)*; the part of the peritoneum between the parietal peritoneum and the serous covering of the organs or between organs is called a **ligament** *(ligamentum)*, **fold** *(plica)*, or **mesentery** *(mesenterium)*.

The visceral peritoneum of any organ is connected with the parietal peritoneum as the result of which all organs are fastened by the peritoneum to the walls of the abdominal cavity to this or that degree. Most organs are connected with the posterior wall of the abdominal cavity.

An organ completely covered by the peritoneum is intraperitoneal; one covered on three surfaces and not on the fourth is mesoperitoneal; an organ covered only on one, outer surface is retroperitoneal (or extraperitoneal). Intraperitoneal organs may have a mesentery connecting them to the parietal peritoneum.

A mesentery is a sheet consisting of peritoneal layers connected to one another, thus forming a duplicature; the free border of the mesentery encloses the organ (intestine) and as if suspends it, while the other border passes to the abdominal wall where the layers separate to run in different directions as the parietal peritoneum. Blood and lymph vessels and nerves pass usually to the organ between the layers of the mesentery (or ligament). The line of attachment (initial part) of the mesentery to the abdominal wall is called the **root of the mesentery** *(radix mesenterii)*; on approaching an organ (e.g. the intestine) the layers of the peritoneum separate to both sides thus leaving a narrow strip at the site of attachment, which is known as the **bare area** *(area nuda)*.

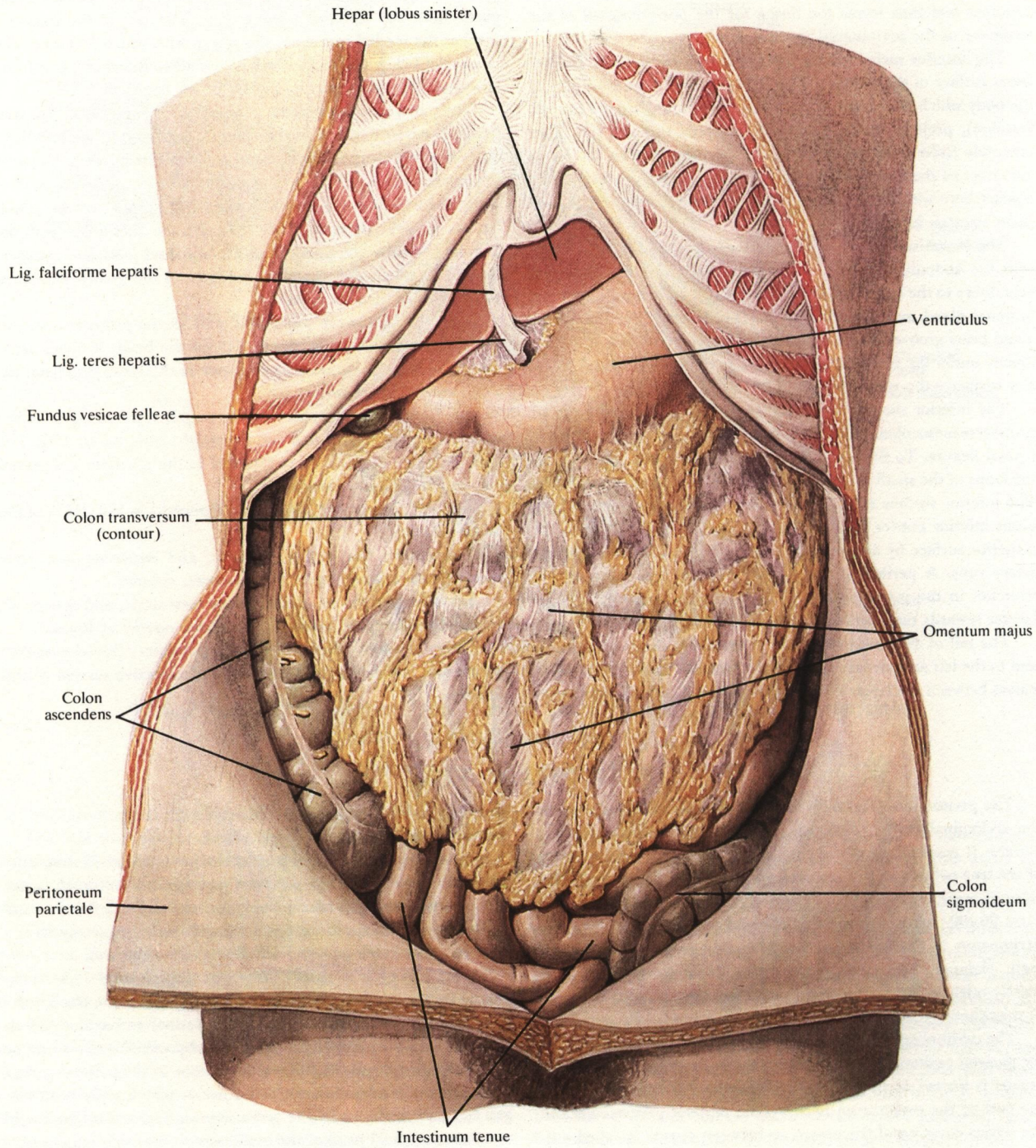

474. ***Organs of cavity of abdomen;*** anterior aspect ($^1/_3$).

(The anterior abdominal wall is opened and removed in the upper parts, and reflected in the lower parts.)

The serous coat *(tunica serosa)* is not in direct contact with an organ or abdominal wall but is separated from them by a layer of connective tissue called extraperitoneal tissue *(tela subserosa)* which varies in the degree of development depending on the place which it occupies. For instance, it is poorly developed under the serous coat of the liver, diaphragm, and upper part of the anterior abdominal wall, but, in contrast, strongly developed under the parietal peritoneum lining the posterior wall of the abdominal cavity (subperitoneal fat), e.g. in the region of the kidneys, etc., where the peritoneum is connected very loosely with the underlying organs or with their parts by means of loose connective tissue.

Among the intraperitoneal organs are the stomach, the small intestine (except for the duodenum), the transverse and pelvic colon, the proximal segment of the rectum, the vermiform appendix, the spleen, the uterus, and the uterine tubes. The liver, the gall bladder, the ascending and descending colon, and the middle (ampullar) part of the rectum are mesoperitoneal organs. The duodenum (except for its first part), the pancreas (except for the tail), the kidneys, the suprarenal glands, and the ureters are retroperitoneal organs.

The space in the abdomen bounded by the peritoneum is called the **cavity of the peritoneum** *(cavum peritonei)*. The parietal peritoneum of the posterior abdominal wall separates the cavity of the peritoneum from the **retroperitoneal space** *(spatium retroperitoneale)*. These two spaces form the **cavity of the abdomen** *(cavum abdominis)*. Since the peritoneum forms a continuous covering both on the walls and on the organs, the cavity of the abdomen in males is closed. In females it communicates with the uterine tubes: one end of the uterine tube opens into the cavity of the peritoneum, and the other leads outside via the cavity of the uterus. The organs of the abdominal cavity are related to one another; the space between them and the walls of the abdominal cavity as well as the space between the organs themselves is slit-like and contains a very small amount of serous fluid *(liquor peritonei)*.

The peritoneum and the peritoneal folds. The parietal peritoneum forms a series of folds on the anterior abdominal wall. Below the umbilicus on the midline is the **median umbilical fold** *(plica umbilicalis mediana)* stretching from the umbilicus to the apex of the bladder; it contains a connective-tissue cord which is the obliterated urachus. From the umbilicus to the lateral walls of the bladder run the **medial umbilical folds** *(plicae umbilicales mediales)* containing the bands of the obliterated anterior segments of the umbilical arteries. Lateral to them are the **lateral umbilical folds** *(plicae umbilicales laterales)* (Fig. 478) stretching from the middle of the inguinal ligament obliquely upwards and medially to the posterior wall of the sheath of the rectus abdominis muscles. These folds contain the inferior epigastric arteries *(arteriae epigastricae inferiores)* which supply the rectus abdominis muscles.

At the base of these folds are fossae. The **supravesical fossae** *(fossae supravesicales)* lie to both sides of the median fold, between it and the medial fold, above the upper border of the bladder. Between the medial and lateral folds are the **middle inguinal fossae** *(fossae inguinales mediales)* and lateral to the lateral folds lie the **lateral inguinal fossae** *(fossae inguinales laterales)*; these fossae are opposite to the deep inguinal rings.

Above the umbilicus on the anterior abdominal wall the parietal peritoneum forms the **falciform ligament of the liver** *(ligamentum falciforme hepatis)*. It is a median sagittal fold of the peritoneum of the anterior abdominal wall at the abdominal surface of the diaphragm; the fold descends from the abdominal wall and diaphragm to the superior surface of the liver on which both layers are continuous with the visceral peritoneum covering it. In the free lower border of the falciform ligament passes the band of the **round ligament of the liver** *(ligamentum teres hepatis)* which is an obliterated umbilical vein. The round ligament passes on the lower surface of the liver in the fissure for the ligamentum teres *(fissura ligamenti teretis)* to the porta hepatis. The layers of the falciform ligament are continuous posteriorly with the **coronary ligament of the liver** *(ligamentum coronarium hepatis)* (Fig. 460). The coronary ligament is a continuation of the visceral peritoneum of the upper surface of the liver with the parietal peritoneum of the posterior abdominal wall. On the right and left borders of the liver the layers of the coronary ligament form the **right** and **left triangular ligaments** (*ligamentum triangulare dextrum* et *ligamentum triangulare sinistrum*).

The visceral peritoneum on the lower surface of the liver covers the gall bladder inferiorly. It gives rise to a peritoneal ligament running to the lesser curvature of the stomach and the first part of the duodenum. This is a duplicature of the peritoneum arising from the margins of the porta (transverse fissure) and the margins of the fissure for the ligamentum venosum. The left part of this ligament (from the fissure for the ligamentum venosum) extends to the lesser curvature of the stomach and is called the **hepatogastric ligament** *(ligamentum hepatogastricum)* (Fig. 476); it is a fine web-like sheet. The right and left gastric arteries and veins (*arteriae* et *venae gastricae dextra* et *sinistra*) and nerves stretch between the layers of the hepatogastric ligament on the lesser curvature; regional lymph glands are also embedded in the ligament. The right part of the ligament is thicker and stretches from the porta hepatis to the upper border of the pylorus and the duodenum; its last segment is called the **hepatoduodenal ligament** *(ligamentum hepatoduodenale)* and contains the bile duct, the hepatic artery and its branches, the portal vein, lymph vessels and glands, and nerves. On the right the hepatoduodenal ligament forms the anterior margin of the **opening into the lesser sac** *(foramen epiploicum)*. On approaching the border of the stomach and duodenum, the layers of the ligament separate to cover the anterior and posterior walls of these organs. The hepatogastric and hepatoduodenal ligaments and also a small ligament stretching from the diaphragm to the lesser curvature of the stomach, which is called the **gastrophrenic ligament** *(ligamentum gastrophrenicum)*, make up the **lesser omentum** *(omentum minus)* (Fig. 476). Ontogenetically, the falciform ligament and the lesser omentum are the anterior (ventral) mesogastrium *(mesogastrium ventrale)*.

The peritoneum forms a fold between the lower border of the right lobe of the liver and the upper end of the right kidney; this is the **hepatorenal ligament** *(ligamentum hepatorenale)*.

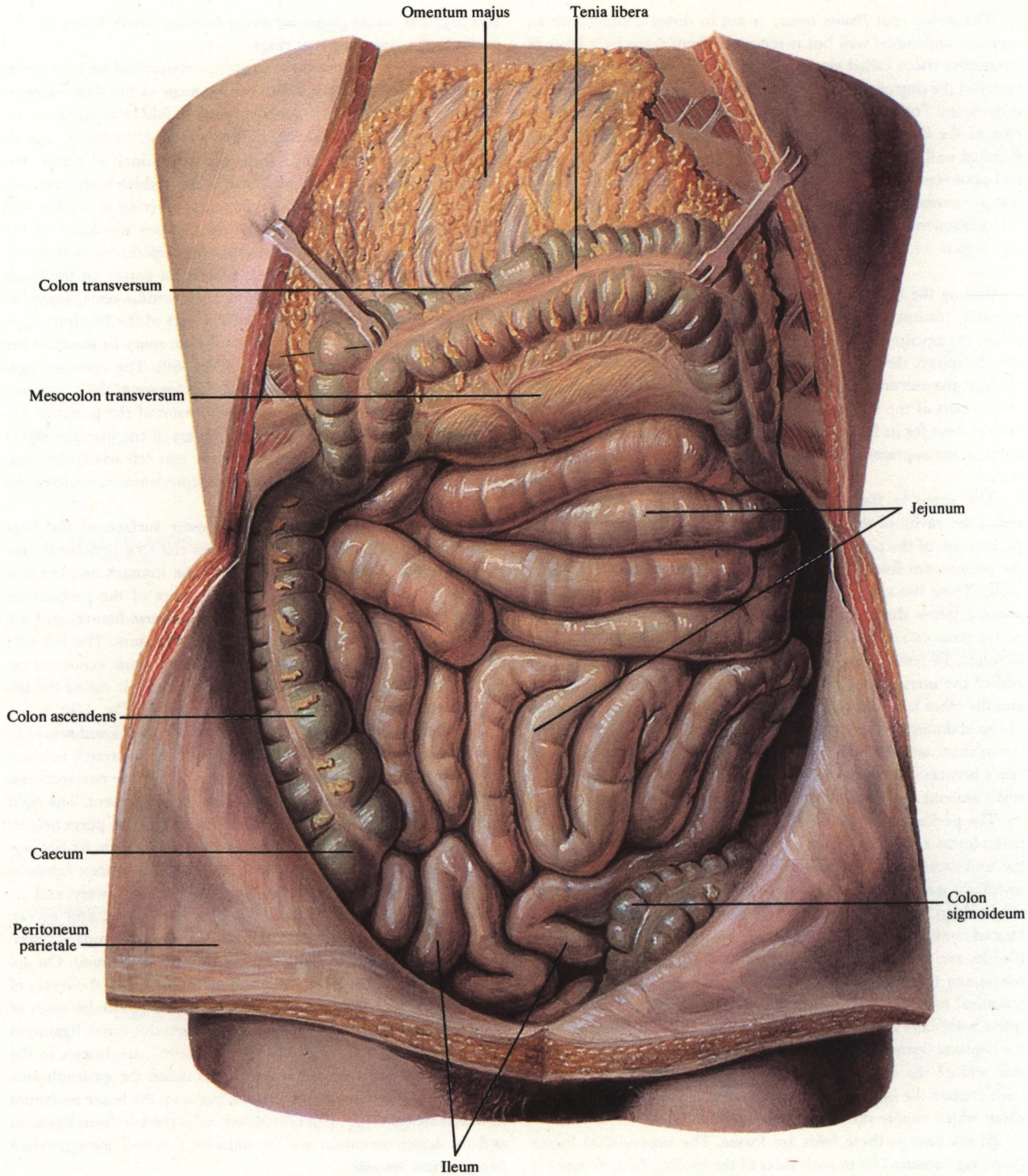

475. *Organs of cavity of abdomen;* anterior aspect ($^1/_3$).

[The greater omentum *(omentum majus)* and the transverse colon are pulled upwards.]

The layers of the visceral peritoneum on the anterior and posterior surfaces of the stomach are continuous with the gastrocolic ligament *(ligamentum gastrocolicum)* along the greater curvature of the stomach and stretch downwards as the **greater omentum** *(omentum majus)*. The greater omentum (Figs 474, 482, 483) hangs as a wide sheet ('apron') down to the level of the inlet of the pelvis. Here the two layers forming it return upwards behind the descending two layers and fuse with them. At the level of the transverse colon the four layers fuse with the taenia omentalis *(tenia omentalis)* stretching on the anterior surface of the intestine. Here the posterior (returning) layers of the omentum separate from the anterior layers to join the **transverse mesocolon** *(mesocolon transversum)* and together with it pass dorsally to the line of attachment of the mesentery on the posterior abdominal wall to the anterior border of the body of the pancreas.

As a result a sac (recess) forms between the anterior and posterior layers of the omentum on the level of the transverse colon (see below). On approaching the anterior border of the body of the pancreas, the posterior two layers of the omentum separate: the superior layer is continuous with the posterior wall of the lesser sac of the peritoneum (on the surface of the pancreas) as the parietal peritoneum, the inferior layer continues as the upper layer of the transverse mesocolon (Figs 482, 483).

The part of the greater omentum between the greater curvature of the stomach and the transverse colon is called the **gastrocolic ligament** *(ligamentum gastrocolicum)*; it attaches the transverse colon to the greater curvature of the stomach. The right and left gastro-epiploic arteries and veins run along the greater curvature of the stomach between the layers of the gastrocolic ligament, and regional lymph glands are situated here. The gastrocolic ligament covers the transverse colon anteriorly; in order to expose the colon when the abdominal cavity is opened the greater omentum must be pulled upwards. The greater omentum covers the small and large intestine in front and is behind the anterior abdominal wall. A narrow slit forms between the omentum and the anterior abdominal wall. The greater omentum is an extended mesentery of the stomach, the mesogastrium. It continues to the left as the gastrosplenic ligament *(ligamentum gastrolienale)* and the **lienorenal ligament** *(ligamentum phrenicolienale)* which are continuous with one another (Figs 476, 479, 480). The anterior peritoneal layer of the gastrosplenic ligament passes over to the spleen, surrounds it completely, returns to the hilum of the organ, and continues as the layer of the lienorenal ligament *(ligamentum phrenicolienale)*.

The posterior layer of the gastrosplenic ligament approaches the hilum of the spleen and turns directly towards the posterior abdominal wall as the second layer of the lienorenal ligament. As a result the spleen is enclosed laterally in a ligament connecting the greater curvature of the stomach with the diaphragm.

The transverse mesocolon begins on the posterior abdominal wall at the level of the second part of the duodenum, the head and body of the pancreas, and the left kidney. On approaching the colon the two layers of the mesocolon separate at the taenia mesocolica and surround the intestine (see *The Colon*). The width of the transverse mesocolon from the root to the attachment to the intestine is a maximum of 15 cm and reduces towards the edges. The transverse mesocolon begins laterally from the flexures of the colon *(flexurae colicae)* situated in the hypochondriac regions and extends for the whole width of the abdominal cavity.

The transverse colon with its mesentery lies horizontally at the level of the ends of the tenth ribs and divides the cavity of the abdomen into two storeys: an upper storey containing the stomach, liver, spleen, pancreas, and the upper parts of the duodenum, and a lower storey occupied by the small intestine with the lower half of the duodenum and the large intestine. The left flexure of the colon is connected to the diaphragm by a horizontal peritoneal fold called the **phrenicocolic ligament** *(ligamentum phrenicocolicum)*. The posterior layer of the transverse mesocolon from the root downwards is continuous with the parietal peritoneum lining the posterior wall of the abdominal mesenteric sinuses.

The peritoneum which lines the posterior abdominal wall in the lower storey is continuous in the middle with the mesentery of the small intestine, commonly referred to as the **mesentery** *(mesenterium)*. The parietal peritoneum of the right and left sinuses passes over to the mesentery to form the right and left layers of its duplicature. The **root of the mesentery** *(radix mesenterii)* (Figs 476, 477, 480, 482) descends from the left of the posterior abdominal wall in the region of the second lumbar vertebra (the terminal part of the duodenojejunal fold) to the region of the right sacro-iliac joint (the ileocaecal junction). The length of the root may measure up to 17 cm, the width of the mesentery is 15 cm but may increase in segments of the small intestine which are most remote from the posterior abdominal wall. Along its course the root of the mesentery crosses the fourth part of the duodenum, then the aorta on the level of the fourth lumbar vertebra, the inferior vena cava, and the right ureter. The superior mesenteric vessels stretch along the root of the mesentery downwards from left to right. Between the layers of the mesentery branches arise from the mesenteric vessels and pass to the walls of the intestine. Lymph vessels, nerves, and regional lymph glands are also situated between the layers of the mesentery. As a result the duplicated sheet of the mesentery is dense and thick.

Thus, the mesentery divides the peritoneum of the posterior wall of the abdominal cavity into two areas called the **right** and **left mesenteric sinuses** (*sinus mesenterici dexter* et *sinister*). The parietal peritoneum of the right sinus is continuous with the visceral peritoneum of the ascending colon to the right, with the right layer of the mesentery to the left and downwards, and with the transverse mesocolon upwards. The parietal peritoneum of the left mesenteric sinus is continuous with the visceral peritoneum of the descending colon to the left, with the transverse mesocolon upwards; downwards it bends over the promontory and is continuous with the pelvic peritoneum; and downwards and to the left, in the iliac fossa, it is continuous with the pelvic mesocolon.

On the right the peritoneum covers the ascending colon on three surfaces, lines to the right of it the posterior and lateral abdominal walls to form the **right lateral canal** *(canalis lateralis dexter)*, passes anteriorly to be continuous with the parietal peritoneum of the anterior abdominal wall; upwards, with the peritoneum of the

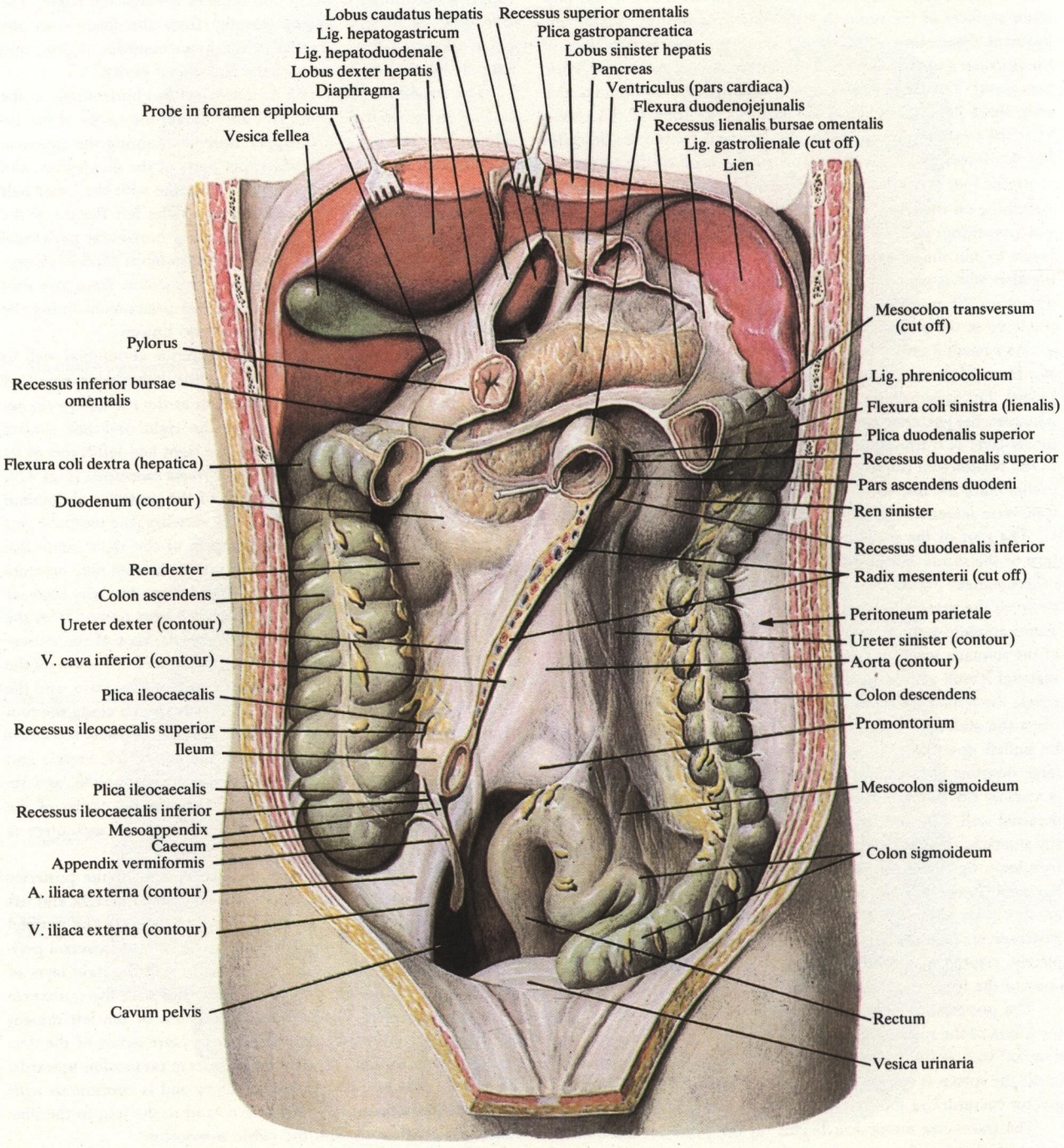

476. ***Organs of cavity of abdomen;*** anterior aspect ($^1/_3$).

(The stomach, mesenterial intestine, and part of the transverse colon are removed; the liver is pulled upwards.)

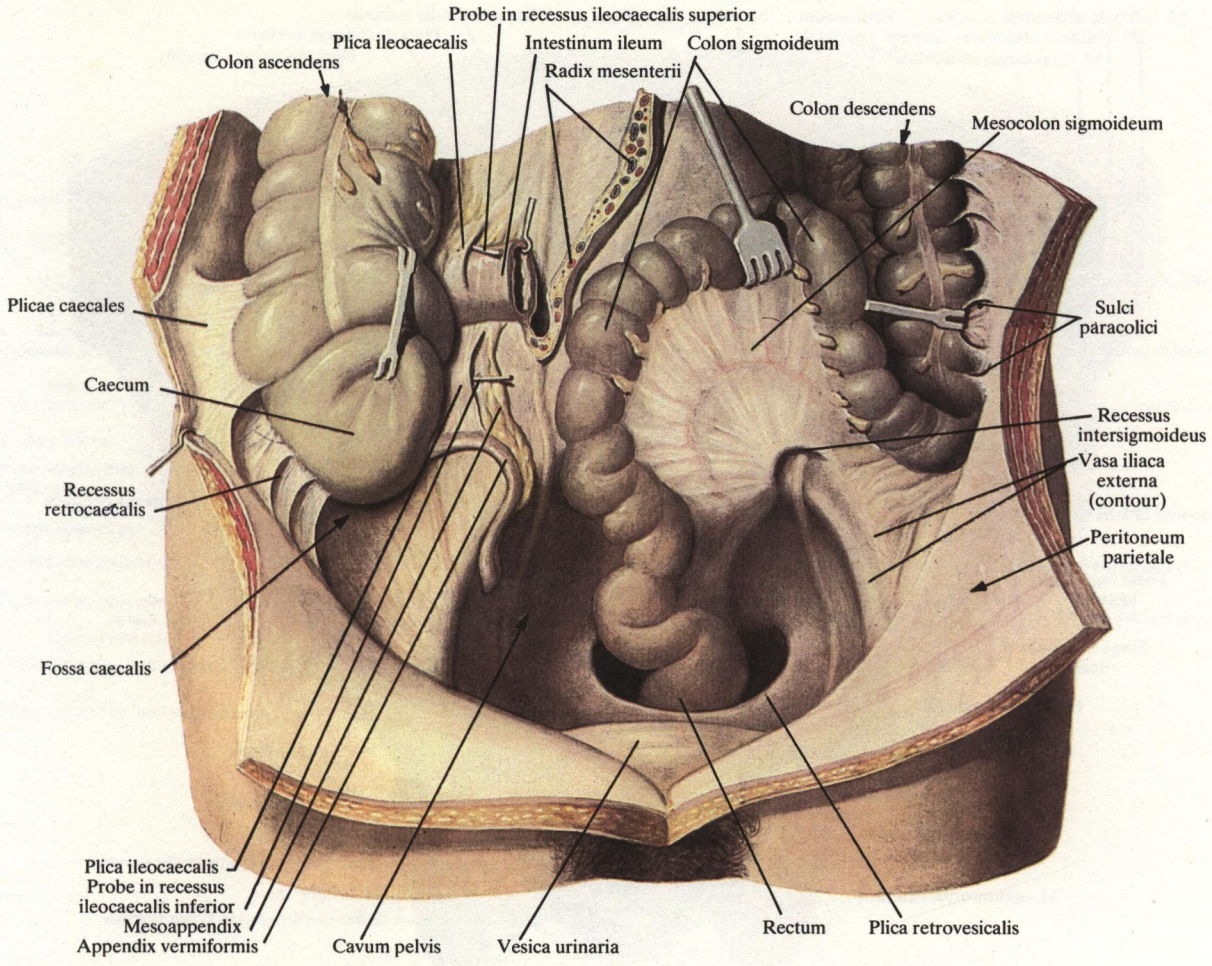

477. *Organs of lower part of abdominal cavity;* anterior aspect ($^2/_5$).

(The caecum and pelvic colon are pulled upwards.)

right part of the diaphragm; downwards it is continuous with the peritoneum of the right iliac fossa and, below the caecum in the region of the inguinal fold, passes onto the anterior abdominal wall; medially it curves over the arcuate line into the true pelvis. To the right of the ascending colon the peritoneum forms transverse folds which connect superiorly the right flexure of the colon *(flexura colica dextra)* with the lateral abdominal wall, and forms also the right phrenicocolic ligament which is usually poorly developed or not at all.

The **ileocaecal fold** *(plica ileocaecalis)* (Figs 476, 477) forms at the junction of the small intestine with the caecum. It streches between the medial wall of the caecum, the anterior wall of the ileum, and the parietal peritoneum and also connects the medial wall of the caecum with the inferior wall of the ileum superiorly, and with the base of the vermiform appendix inferiorly. Between the upper border of the vermiform appendix, the ileum, and the wall of the medial area of the fundus of the caecum is the **mesentery of the vermiform appendix** *(mesoappendix)*. It contains the appendicular artery and vein (*arteria appendicularis* et *vena appendicularis*), regional lymph glands, and nerves. The **caecal folds** *(plicae cecales)* (Fig. 477) stretch between the lateral area of the fundus of the caecum and the parietal peritoneum of the iliac fossa.

The parietal peritoneum of the left mesenteric sinus is continuous to the right with the left layer of the mesentery. In the region of the duodenojejunal flexure *(flexura duodenojejunalis)* the parietal peritoneum forms a fold which loops the beginning of the jejunum superiorly and on the left; this is the **superior duodenal fold**, or **duodenojejunal fold** (*plica duodenalis superior* s. *plica duodenojejuna-*

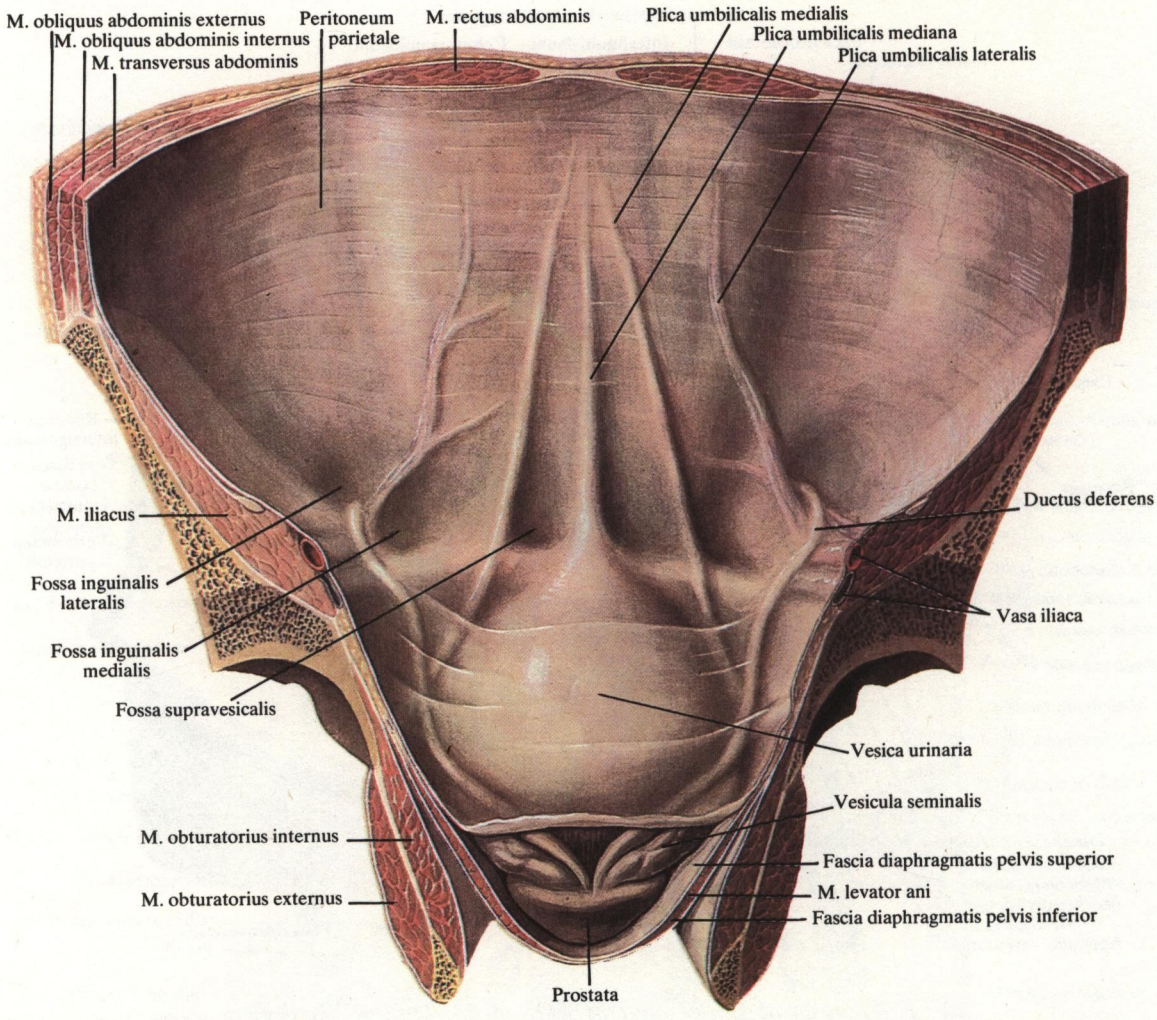

478. *Peritoneum of lower part of anterior wall of abdomen and pelvis;* inner aspect ($^1/_2$).

(Folds and fossae on the inner surface of the anterior abdominal wall.)

lis). To the left of the descending colon is a peritoneal fold connecting the left flexure of the colon with the diaphragm; it is called the **phrenicocolic ligament** *(ligamentum phrenicocolicum)* (Fig. 476) and, in contrast to its fellow on the right side, it is constant and well developed. To the left the parietal peritoneum is continuous with the visceral peritoneum covering the descending colon on three surfaces (except for the posterior surface). To the left of the descending colon the peritoneum lines the posterior and lateral walls of the cavity of the abdomen to form the **left lateral canal** *(canalis lateralis sinister)* and passes on to the anterior abdominal wall; downwards it is continuous with the parietal peritoneum of the iliac fossa and the anterior wall of the abdomen and true pelvis. In the left iliac fossa the peritoneum forms the **pelvic mesocolon** *(mesocolon sigmoideum)*. The root of this mesocolon descends to the right, to the arcuate line reaching the anterior surface of the third sacral vertebra; a short mesentery for the upper part of the rectum forms here. The inferior left colic arteries *(arteriae sigmoideae)* and inferior left colic veins *(venae sigmoideae)* enter the pelvic mesocolon; lymph vessels and nodes and nerves are also enclosed in it.

The peritoneal folds, ligaments, mesenteries, and organs produce fissures, recesses, sinuses, and bursae in the cavity of the peritoneum which are relatively isolated from one another and from the cavity of the peritoneum proper. As it is mentioned above, the cavity of the peritoneum is subdivided into three main territories:

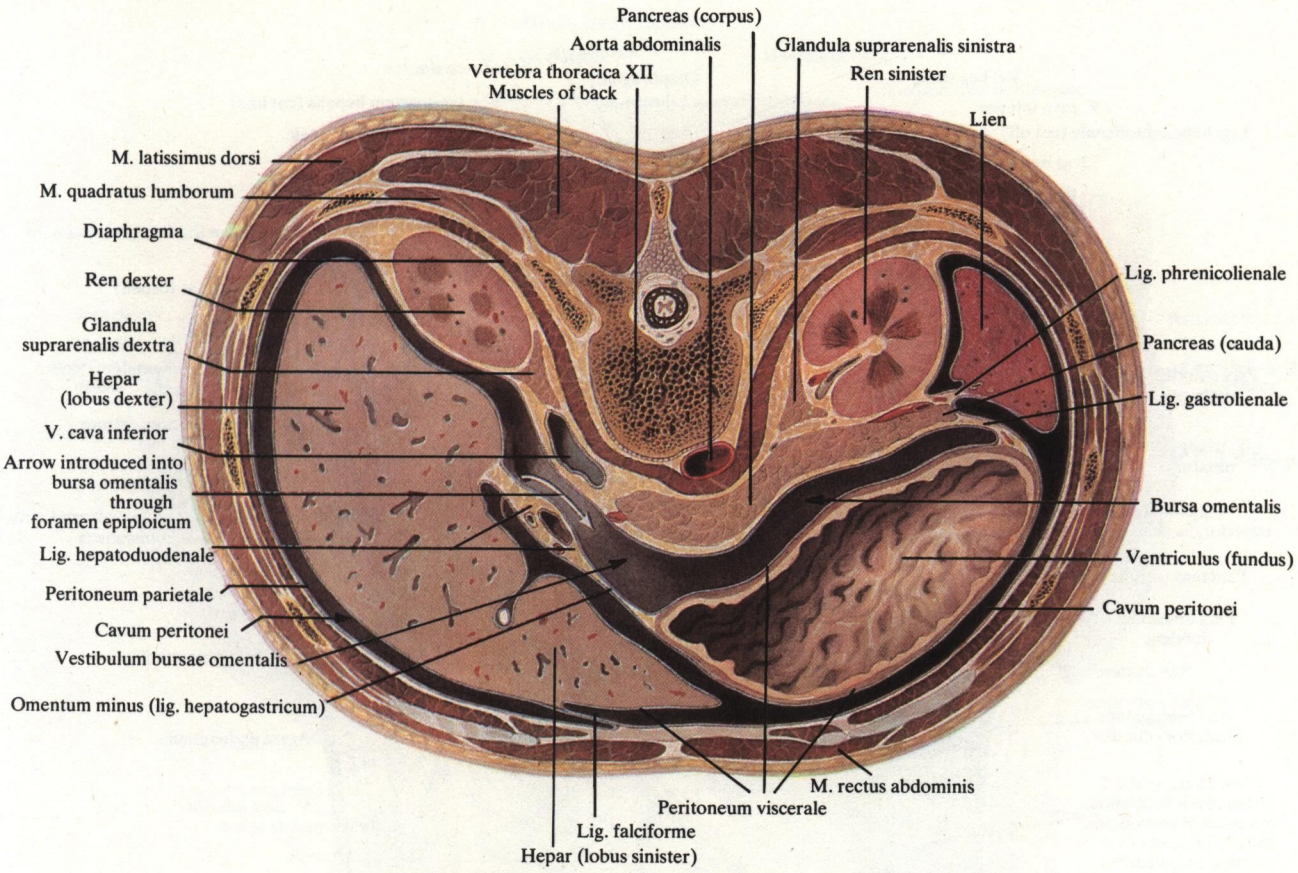

479. *Horizontal section of trunk* ($^2/_5$).

(Section through the level of the twelfth thoracic vertebra. The peritoneum is coloured blue.)

the upper storey, the lower storey, and the cavity of the true pelvis. The upper storey is separated from the lower storey on the level of the second lumbar vertebra by the transverse mesocolon which stretches horizontally. The lower storey is separated from the true pelvis by the arcuate line of the pelvis (the upper border of the pelvic ring). The superior border of the upper storey is the diaphragm, the inferior border is formed by the transverse colon with its mesentery. The peritoneal fold on the floor of the pelvis (the rectovesical fold in males and the recto-uterine fold in females) is the lower border of the cavity of the pelvis.

Three peritoneal bursae are distinguished in the upper storey of the cavity of the abdomen: the hepatic bursa situated for the most part in the right half of the upper storey; the pregastric bursa situated mainly in the left half of the upper storey, and the omental bursa, or lesser sac of the peritoneum, which is pronounced most and is situated behind the stomach.

The **hepatic bursa** *(bursa hepatica)* is a slit-like space embracing the free part of the liver. A suprahepatic and subhepatic recesses are distinguished in it (the terms subphrenic space and subhepatic space are accepted in practical medicine). The suprahepatic recess is separated on the left from the adjoining pregastric bursa by the falciform ligament; posteriorly it is bounded by a layer of the coronary ligament. It communicates with the distally located peritoneal spaces: with the subhepatic recess and pre-omental space (see below) anteriorly along the free lower border of the liver; via the free border of the right lobe of the liver it communicates with the right lateral canal, then with the iliac fossa, and, by means of it, with the true pelvis.

The subhepatic recess is formed superiorly by the lower surface of the liver and posteriorly by the parietal peritoneum and the hepatorenal ligament *(ligamentum hepatorenale)*. The subhepatic recess communicates laterally with the right lateral canal, anteriorly with the preomental space, on the bottom with the lesser sac of the peritoneum via the opening into it, and on the left the subhepatic fissure communicates with the pregastric bursa.

The **pregastric bursa** *(bursa pregastrica)* is situated under the left

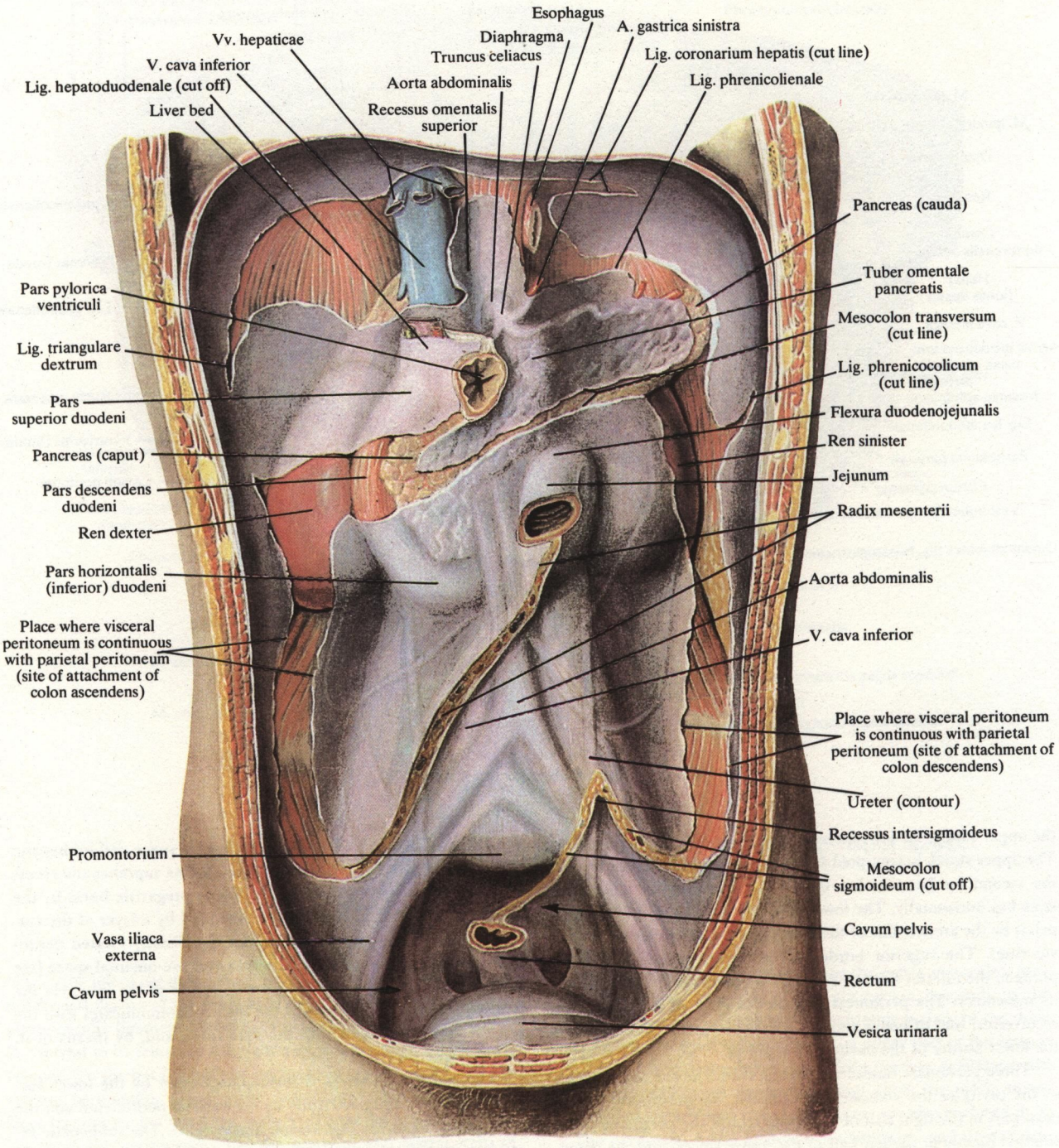

480. *Posterior wall of cavity of abdomen;* inner aspect ($^1/_3$).

(The peritoneum is coloured blue.)

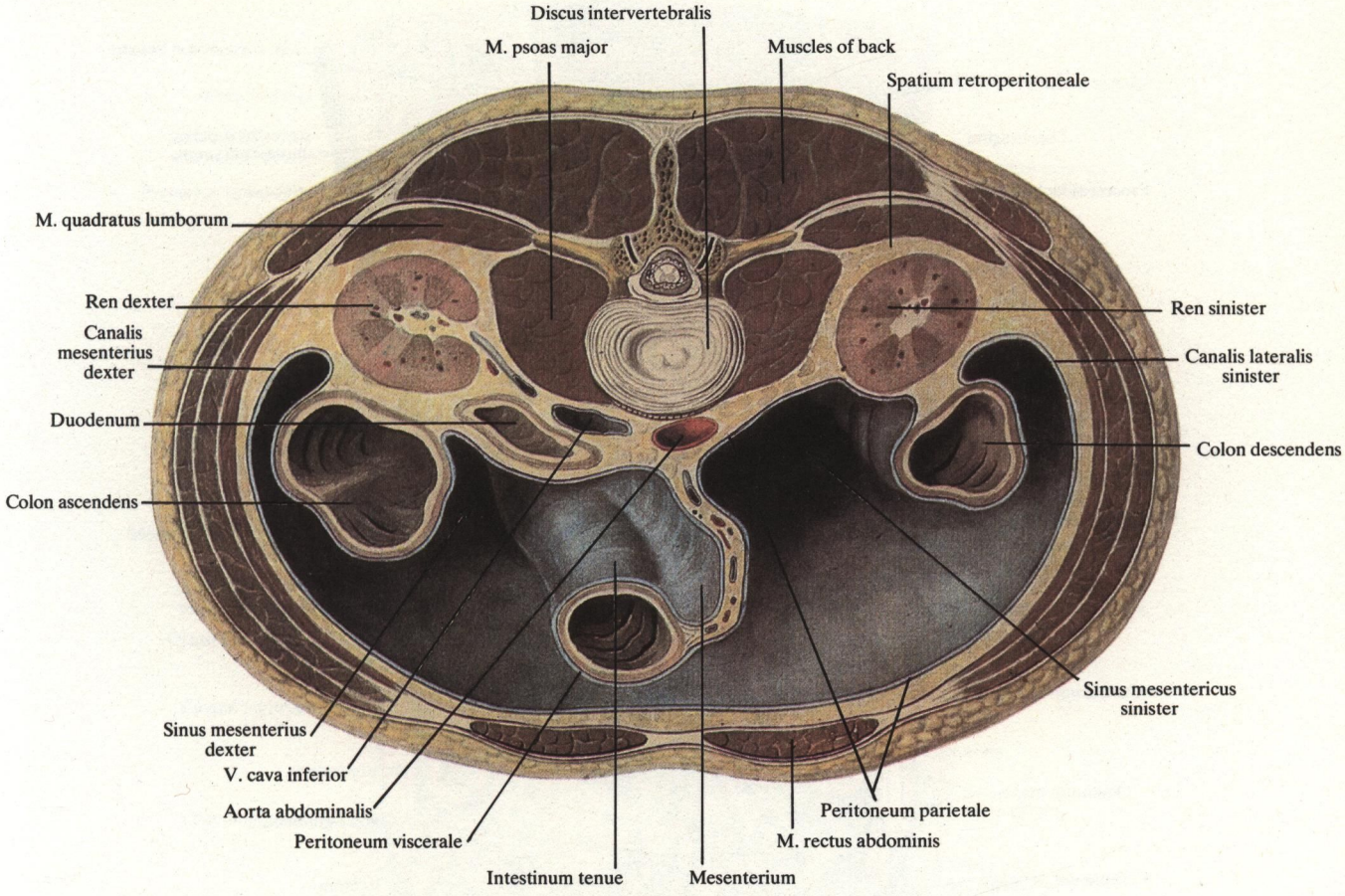

481. *Horizontal section of trunk* ($^2/_5$).

(Section through the level between the bodies of the second and third lumbar vertebrae. The peritoneum is coloured blue.)

dome of the diaphragm and curves round the left lobe of the liver on the right and the spleen on the left. The pregastric bursa is bounded superiorly by the diaphragm, on the right—by the falciform ligament, on the left—by the phrenicocolic ligament, and posteriorly—by the lesser omentum (by all three parts) and the gastrosplenic ligament. It communicates with the preomental space in front, with the subhepatic bursa and lesser sac of the peritoneum on the right, and with the left lateral canal on the left.

The **lesser sac of the peritoneum** *(bursa omentalis)* (Fig. 479) is situated behind the stomach. It extends to the epiploic foramen on the right and to the hilus lienis on the left. The anterior wall of the sac is formed (counting downwards) by the lesser omentum, the posterior wall of the stomach, the gastrocolic ligament, and sometimes by the upper part of the greater omentum if its ascending and descending layers are not fused and there is a slit between them which is considered a downward continuation of the lesser sac.

The posterior wall of the lesser sac of the peritoneum is formed by organs situated on the posterior wall of the cavity of the abdomen and which are covered by the parietal peritoneum, namely, on the right—the inferior vena cava and the abdominal aorta with the coeliac artery arising from it here; on the left—the left suprarenal gland, the upper end of the left kidney, the splenic vessels, and, distally—the body of the pancreas which accounts for the largest part of the posterior wall of the lesser sac.

The caudate lobe of the liver forms the upper wall of the lesser sac of the peritoneum; the transverse colon with its mesentery may be considered the lower wall. Consequently, the lesser sac is a peritoneal cavity which is closed on all sides except for one: an **opening into the lesser sac** *(foramen epiploicum)* in the right part of the sac behind the hepatoduodenal ligament is the exit from it, or rather, the entry into it. One or two fingers can be inserted into the opening. The hepatoduodenal ligament with the vessels and bile duct contained in it is the anterior wall of the opening; its poste-

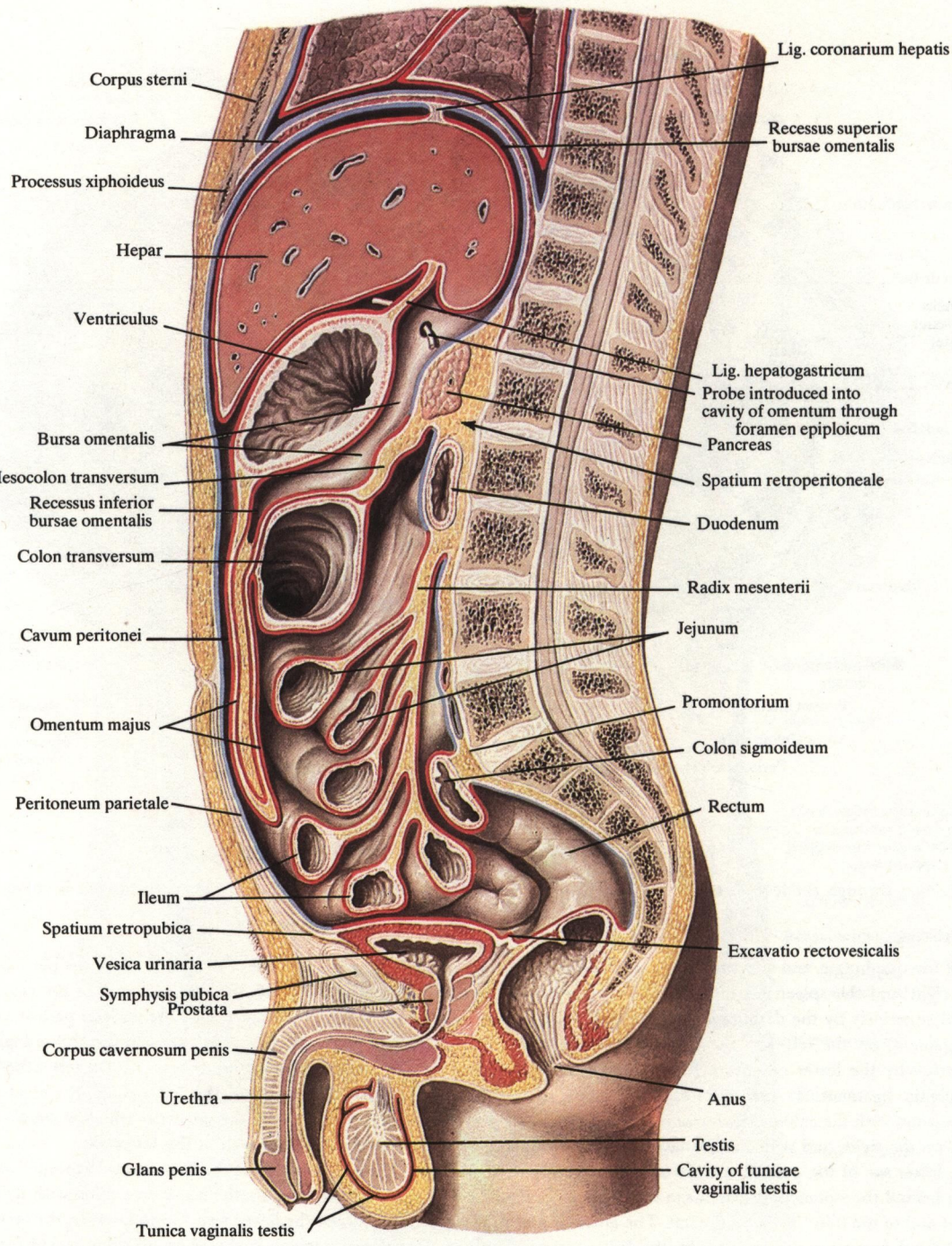

482. *Course of peritoneum* (represented semischematically).
(Midsagittal section through the cavitites of the abdomen and pelvis of male subject.)

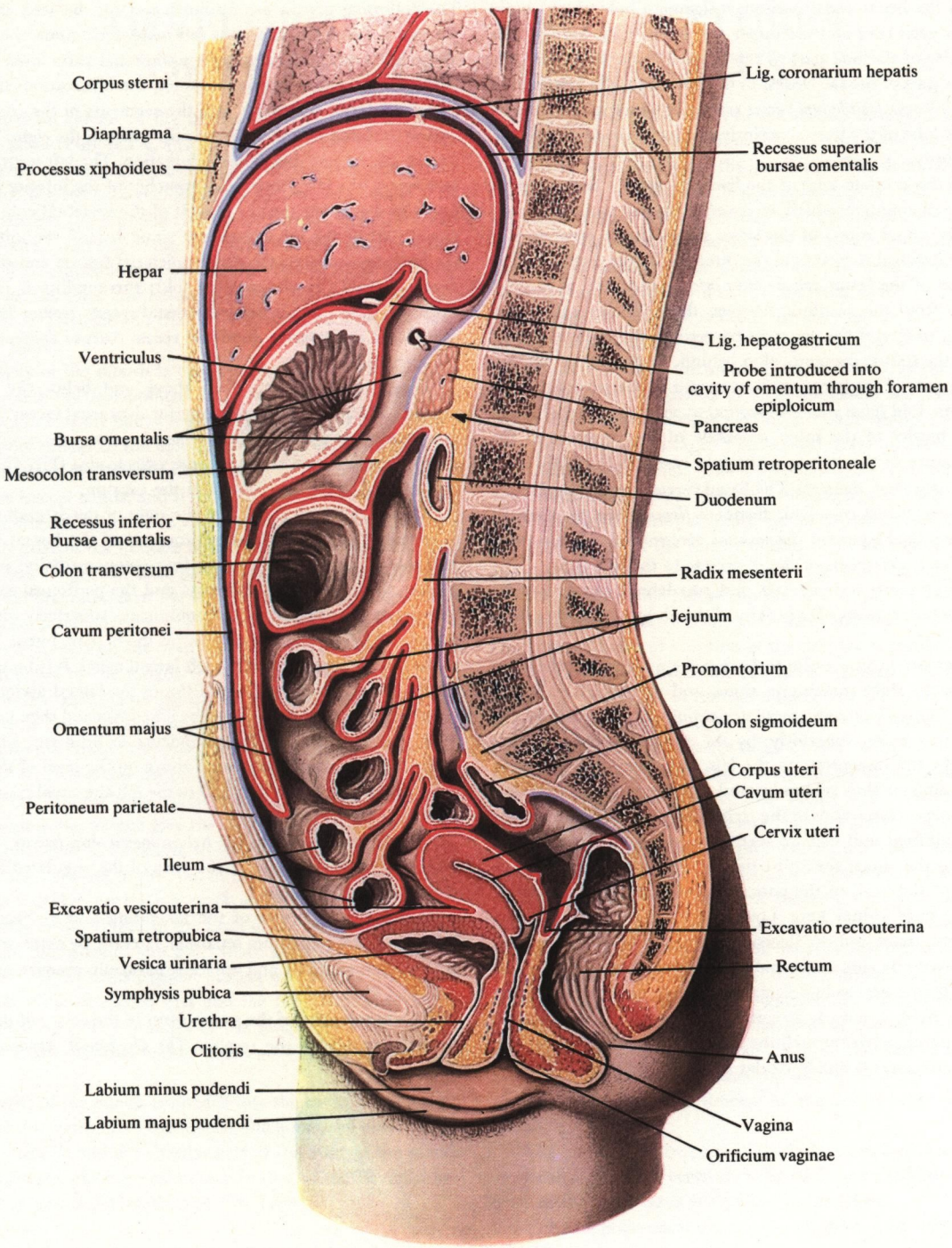

483. *Course of peritoneum* (represented semischematically).
(Midsagittal section through the cavities of the abdomen and pelvis of female subject.)

rior wall is the hepatorenal peritoneal ligament behind which are the inferior vena cava and the upper end of the right kidney. The upper border of the first part of the duodenum is the lower wall. The narrow part of the sac closest to the opening is the **vestibule of the omental bursa** *(vestibulum bursae omentalis)* which is bounded by the caudate lobe of the liver superiorly and by the head of the pancreas inferiorly.

Behind the caudate lobe of the liver, between it and the right crus of the diaphragm which is covered by the parietal peritoneum, is the **upper recess of the lesser sac** *(recessus superior omentalis)* which extends downwards in the direction of the vestibule. The **lower recess of the lesser sac** *(recessus inferior omentalis)* is situated downwards from the vestibule between the posterior wall of the stomach in front, and the pancreas covered by the parietal peritoneum and the transverse mesocolon behind. To the left of the vestibule the cavity of the lesser sac is narrowed by the peritoneal **gastropancreatic fold** *(plica gastropancreatica)* ascending to the left from the upper border of the tuber omentale of the pancreas to the lesser curvature of the stomach (the fold contains the left gastric artery *(arteria gastrica sinistra)*). The **lienal recess** *(recessus lienalis)* situated between the gastrosplenic ligament *(ligamentum gastrolienale)* and the **lienorenal ligament** *(ligamentum phrenicolienale)* is a continuation of the lower recess of the lesser sac to the left.

Two large mesenteric sinuses and two lateral canals are situated in the lower storey of the cavity of the abdomen on the posterior wall.

The mesenteric sinuses lie to both sides of the mesentery: on the right is the right mesenteric sinus, and on the left—the left mesenteric sinus. The right mesenteric sinus is bounded by the transverse mesocolon superiorly, by the ascending colon on the right, and by the mesentery on the left and inferiorly. The right mesenteric sinus is thus triangular and closed on all sides. Above, under the mesocolon (more to the right) the lower end of the right kidney is outlined and can be seen through the parietal peritoneum lining the sinus; the third part of the duodenum and the lower part of the head of the pancreas which it embraces are related to the right kidney here. Lower, in the right sinus the descending right ureter and the ileocolic artery and vein can be seen. The left mesenteric sinus is bounded by the transverse mesocolon superiorly, by the descending colon on the left, and by the mesentery on the right. Inferiorly it communicates with the peritoneal cavity of the true pelvis through the region of the promontory. The left mesenteric sinus is quadrangular in shape and open inferiorly. The following organs are outlined and can be seen through the parietal peritoneum lining the left mesenteric sinus: the lower half of the left kidney superiorly; the abdominal aorta lower and medially in front of the vertebral column; the bifurcations of the aorta and the inferior vena cava with the segments of the common iliac vessels draining into them are visible more to the right. The promontory can be seen below the bifurcation. The left testicular (ovarian) artery, the left ureter, and branches of the inferior mesenteric artery and vein are seen to the left of the vertebral column. In the upper part of the left mesenteric sinus around the initial part of the jejunum, between the duodenojejunal flexure and the superior duodenal fold (duodenojejunal fold) surrounding it is a narrow fissure in which the **superior duodenal recess** *(recessus duodenalis superior)* and the **inferior duodenal recess** *(recessus duodenalis inferior)* are distinguished.

Under the ileocaecal fold above and below the ileum are pouches which are called the **superior ileocaecal recess** *(recessus ileocaecalis superior)* and **inferior ileocaecal recess** *(recessus ileocaecalis inferior)*. A **retrocaecal recess** *(recessus retrocaecalis)* (Fig. 477) is sometimes found under the fundus of the caecum.

The right lateral canal is to the right of the ascending colon; it is bounded by the parietal peritoneum of the lateral abdominal wall laterally and by the ascending colon medially; inferiorly it communicates with the iliac fossa and the peritoneal cavity of the true pelvis. The right canal communicates superiorly with the subhepatic and suprahepatic recesses of the hepatic bursa. To the left of the descending colon is the left lateral canal. It is bounded laterally by the parietal peritoneum lining the lateral abdominal wall. Inferiorly the canal opens into the iliac fossa and then into the cavity of the true pelvis. The phrenicocolic ligament, which is described above, crosses the canal above on the level of the left flexure of the colon. Superiorly and to the left the canal communicates with the pregastric bursa.

A peritoneal **recess of the pelvic mesocolon** *(recessus intersigmoideus)* (Fig. 477) is formed at the apex of the angulated attachment of the pelvic mesocolon.

Along the extension of the ascending and descending colon both canals are sometimes separated laterally by more or less developed peritoneal folds and adjacent **paracolic grooves** *(sulci paracolici)* (Fig. 477).

The topography of the peritoneum in the cavity of the true pelvis is described in the section *The Urogenital Apparatus* of this volume.

DEVELOPMENT AND AGE FEATURES OF THE DIGESTIVE APPARATUS[1]

The digestive system of the newborn differs essentially from that of the adult (Figs 483 A, 483 B).

The cavity of the mouth develops from the oral pit (stomadeum) which is lined with ectoderm; the pit becomes deeper gradually and reaches the cephalic end of the foregut; both germ layers, the ectoderm and entoderm, fuse here. The oral pit is bounded above by the frontal eminence which forms due to active growth of the brain; on the sides and below, the oral pit is bounded by the visceral arches. The face and the cavity of the mouth develop later from these buds.

The cavity of the mouth is very poorly developed in the newborn. Later with the development of the jaws, eruption of the teeth and enlargement of the palate it grows gradually and the vestibule and the cavity proper of the mouth form. The mucous membrane of the vestibule of the mouth forms a series of folds: the frenula of the lips, the buccal bands, and transverse folds on the hard palate. Bands of epithelial tissue lie in the posterior part of the hard palate to both sides of the midline in the newborn and in a child up to 2 or 3 years of age. The hard palate itself in the newborn and in infants in the first months of life is flattened and its vaulted shape is very weakly pronounced in comparison with that in adults. Before the development of the vestibule, the cavity of the mouth is entirely occupied by the tongue which in the newborn and in infants of the first months of life is extremely broad and very flat. The tongue is laid down as several lingual swellings which are buds lying on the floor of the primary cavity of the mouth: one unpaired swelling *(tuberculum impar)* lying on the midline, and two lateral swellings. The swellings which are situated in front of the foramen caecum at the tongue give rise to the body (dorsum and tip) of the tongue, while the swelling which lies to the back of the foramen caecum gives rise to the root of the tongue. All these lingual germs fuse quickly and leave a mark at the junction of the root with the body of the tongue in the form of the **sulcus terminalis** in front of and along which are the vallate papillae. The epithelial layer of the tongue forms papillae among which the vallate papillae and folia linguae appear first and the fungiform and the filiform papillae later. The muscles of the tongue develop from the myotomes of the occipital region which grow into the root of the tongue.

The cavity of the mouth is divided into the cavity proper of the mouth and the vestibule of the mouth, the gums, the alveolar process of the maxilla and the alveolar part of the body of the mandible, and the teeth which are laid down in them (first the deciduous and later the permanent teeth) (see *The Teeth*).

The teeth are laid down in the second month of intrauterine life; the enamel is derived from the ectoblast while the dentine, cement, and pulp form from the mesoblast. The **dental lamina** *(lamina enamelare)*, which is the first to appear, grows into the underlying mesenchyme which gives rise to the gingival swellings. Bulges then form on the dental lamina due to growth of epithelium, and the **enamel organs** of the deciduous teeth form in this manner. Mesenchyme penetrates them on the 10th week, from which the **dental papillae** *(papillae dentales)* are derived. Later they separate partly from the dental lamina and remain joined to it by an epithelial cord. Besides, the mesenchyme surrounding the enamel organ thickens in this period to form the **dental sac** *(saccus dentalis)* which fuses with the dental papilla. All these changes occur in the first developmental stage. The second stage of development is marked by further changes in the tooth germs—they separate from the dental lamina into which the mesenchyme grows and which loses connection with the epithelium of the cavity of the mouth. In the third stage, in the fourth month of embryonal development, the dentine, enamel, and the pulp of the tooth form.

The crown forms before the infant is born, while the roots of the deciduous teeth develop after their eruption. The commonly encountered order of eruption of the deciduous teeth is as follows: medial incisors—between the 6th and 8th month of life; lateral incisors—from the 7th to the 9th month; first molars—between the 12th and 15th month; canine teeth—from the 15th to 20th month; second molars—from the age of 20 to 30 months. The lower teeth erupt a little earlier than the corresponding upper ones.

As to the salivary glands, they hardly differ from those of an adult, but in the newborn the large salivary glands (parotid, sublingual, submandibular) have a pronounced lobulated structure.

The pharynx of the newborn, just like that of the adult, has three parts: an upper, nasal, part; a middle, oral, part; and a lower, laryngeal, part. The nasopharynx in early childhood does not have a high vault but is rather flat; the choanae through which the cavity of the nose communicates with the nasopharynx are very narrow. The opening of the pharyngotympanic tube in the newborn and very young infants is on the level of the hard palate, while in an adult it is on the level of the posterior end of the inferior nasal concha. This is explained by the development of the upper jaw and the consequent descent of the floor of the cavity of the nose.

The junction of the pharynx with the oesophagus is on the level of the fourth-fifth cervical vertebrae in the newborn and on the level of the sixth cervical vertebra in the adult.

The nasopharyngeal tonsil is poorly developed, varies in shape, and often grows in size rapidly.

The oesophagus is laid down at the same time as the respiratory organs from the foregut. The oesophagus of the newborn begins at the level of the fourth-fifth cervical vertebrae and in contrast to that of an adult is funnel-shaped. Its length varies from 10

[1] In view of the fact that students will study the age features after they are acquainted in detail with the anatomy of a human adult, in this section as well as in other similar sections we dwell only on some age peculiarities. For details of development we refer the reader to a textbook of embryology.

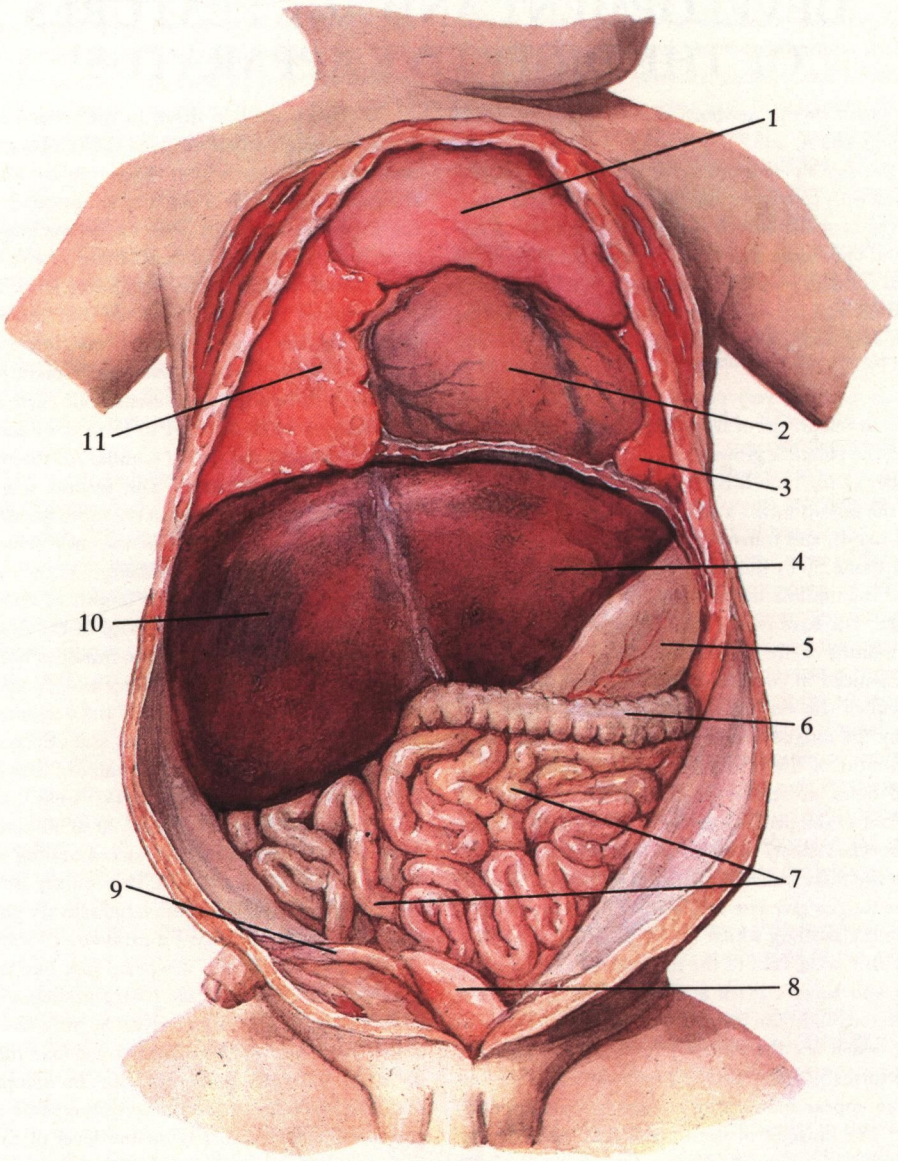

483A. *Organs of cavities of thorax and abdomen of the newborn.*

1—thymus
2—heart
3—left lung
4—liver, left lobe
5—stomach
6—colon
7—small intestine
8—urinary bladder
9—median umbilical fold
10—liver, right lobe
11—right lung

to 16 cm, whereas the oesophagus of an adult measures 26 cm in length.

The cervical part of the oesophagus is situated slightly higher in the newborn than in an adult, but descends with age, particularly intensively to the age of 10–12 years. The rich amount of adventitial tissue in the wall of the oesophagus in the newborn and infants makes it very mobile, though the muscular layers are still poorly developed. The junction of the oesophagus with the stomach in the newborn is projected at the level of the tenth-eleventh thoracic vertebrae.

The stomach forms from the posterior part of the foregut. In the fourth week of embryonal development it has the appearance of a spindle-shaped distention and gradually grows in width. The age-specific shape and position of the stomach are characterized by a less pronounced convexity of the fundus and the greater curvature of the stomach of a newborn (a shape resembling a cylinder) and an almost vertical position. The capacity of the stomach varies from 30–35 cm^3 to 150 cm^3 in the newborn, but increases rapidly in the first year of life and reaches 300 cm^3 by the age of 12 months. The stomach changes its position after birth: it descends gradually. The cardia in the newborn is on the level of the eighth-ninth thoracic vertebrae, the pylorus—on the level of the ninth to twelfth vertebrae. In infants the stomach is almost pear-shaped and lies rather horizontally and at a higher level, being displaced by the distended intestinal loops; but at the same time this position is evidently determined to a greater extent by the degree of its embryonic rotation. However, the shape and position of the stomach may also change under the effect of its filling as well as the filling of the organs adjacent to it. The stomach of infants is almost completely covered by the liver.

The intestine from the pyloric portion of the stomach to the cloaca develops at the end of the first month of intrauterine life from the primary gut. Later, the straight primary gut forms a loop whose anterior limb differentiates into the duodenum, jejunum, and the greater portion of the ileum, while the posterior limb forms the terminal portion of the ileum, the caecum with the vermiform appendix, and the entire colon down to the anus.

The duodenum of the newborn differs in some features from that of an adult. It is usually ring-shaped and has no visible boundaries between its parts. By the age of 2 or 3 years this shape is encountered much less frequently and the shape of the duodenum resembles that of adults more and more. In the newborn the first part of the duodenum and its end (the duodenojejunal flexure) are almost on the same level and the first part is situated higher than in an adult; beginning from the age of 5–6 months of life this part of the duodenum descends to the level of the twelfth thoracic vertebra and continues to descend still lower with age to the level of the body of the first lumbar vertebra.

The intensive growth of the primary gut leads to the formation of numerous intestinal loops whose position in the cavity of the abdomen may be vertical or horizontal depending mainly on the position of the root of the mesentery, whether it is horizontal or vertical. The root of the mesentery of a newborn is situated rather high: its beginning is on the level of the first lumbar vertebra while the end is at the level of the fourth lumbar vertebra. The intestine descends gradually later. It grows most rapidly between the age of 12 months and 3 years and between 10 and 15 years. The relative length of the intestine reduces with age. For instance, it is quite long in the newborn and is six- to sevenfold the length of the body, but in an adult it is 3 to 4.5 times the length of the body.

In the early period after birth the caecum with the vermiform appendix is a small funnel-shaped protrusion which is situated almost under the liver. This high position changes to a lower one, to the level of the iliac crest, in the beginning of the second month. Later the caecum descends still more into the cavity of the pelvis, which usually occurs at the age of 12–14 years. The position of the vermiform appendix is extremely variable. The opening of the appendix in the newborn is devoid of a fold and gapes widely; the fold begins to form at the end of the first year of life. The ascending colon is longer than the descending colon in the intrauterine period but shorter in the newborn and becomes as long as the descending colon only by the age of 4 years; by the age of 7 years it is the same length as the ascending colon in an adult. The ascending colon is situated under the liver in the newborn, descends gradually with age, and is in the region of the iliac fossa in the 13–15-year-olds. A slightly increased number of flexures distinguishes the ascending colon in particular. The transverse colon is in the epigastric region in the newborn because its mesentery is short at this age; by the age of 18 months the mesentery grows in length almost threefold and the transverse colon sinks, and even sags in adults. The pelvic colon in children has a long mesentery as a result of which it reaches the level of the transverse mesocolon superiorly or stretches to the right to the ascending colon. A great number of folds and intestinal glands occur on the whole colon but the taeniae and sacculations are less developed. At old age the taeniae are thin, while the sacculations and folds are smaller and less in number. The folds of the mucous membrane in the rectum of the newborn are hardly pronounced. The other structures of the rectum (columns, sinuses, etc) are just as poorly developed. The position of the rectum in children is almost vertical because the sacrum stands straight in relation to the vertebral column.

The liver and pancreas are laid down almost at the same time at the end of the first or beginning of the second month of intrauterine life due to growth of the entodermal epithelium of the future duodenum. The liver in the newborn almost fills the epigastric region and covers the stomach completely; the left lobe of the liver is especially large, while the lower border lies at the level of the umbilicus. The liver of the newborn accounts for 4–5% of the total body weight and its weight is slightly more in boys than in girls (in an adult it constitutes 3% of the total body weight). It weighs 150 g on the average at birth, double that by the end of the first and beginning of the second year of life, and increases threefold in weight by the age of 3 years. The liver grows particularly intensively at 14–15 years of age in the pubertal period, and its weight increases to 1300 g. Areas devoid of hepatic lobules but containing naked 'stray' bile ducts appear in the liver with age due to growth of intrahepatic connective tissue and the pressure exerted on the liver by the adjacent organs (stomach, gall blad-

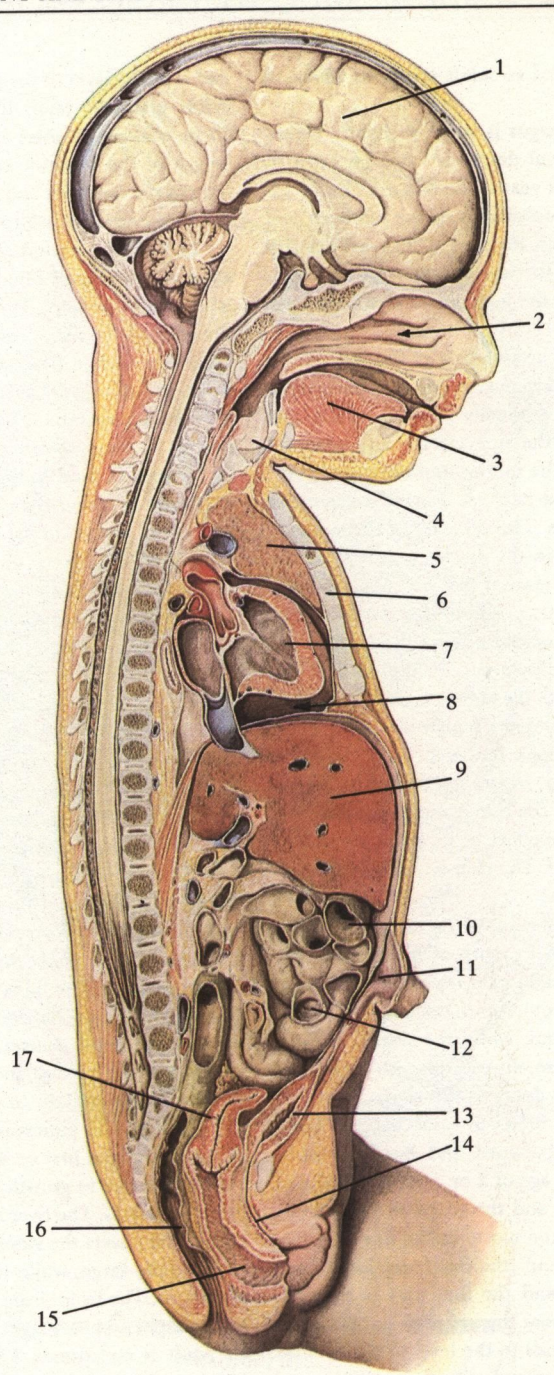

483B. *Midsagittal section through head and cavities of the thorax, abdomen, and pelvis of the newborn.*

1—brain
2—cavity of nose
3—tongue
4—larynx
5—thymus
6—sternum
7—heart, cavity of left ventricle
8—cavity of pericardium
9—liver
10—colon
11—umbilicus
12—large intestine
13—urinary bladder
14—urethra
15—vagina
16—rectum
17—uterus

der, etc) and vessels (inferior vena cava, branches of the proper hepatic artery and portal vein). One of such areas which is next to the left triangular ligament is called the **fibrous appendix of the liver** *(appendix fibrosa hepatis)*. 'Stray' bile ducts are also found in the grooves and peritoneal ligaments of the liver, and in the lower border of the left lobe (Figs 483 A, 483 B). The lower border of the liver of the newborn stands out from under the costal arch on the midline 3.5–4 cm from the xyphoid process; the upper boundary is on the right axillary line between the fifth and sixth ribs. The gall bladder of the newborn is usually spindle-shaped and almost always protrudes from under the border of the liver; its fundus is projected 2 cm to the right of the midline and 4 cm below the costal arch. The pancreas of the newborn is shaped almost like a trihedral prism and acquires the shape characteristic of the gland of an adult only by the age of 5–6 years. It weighs 2.5–3.0 g on the average and measures 3–6 cm in length, 0.9–1.6 cm in breadth, and 0.38–1.0 cm in thickness. By the age of 4 months its weight increases twofold; by the age of 9 years, threefold. The pancreas is loosely attached to the posterior abdominal wall and is relatively mobile.

THE RESPIRATORY SYSTEM (THE RESPIRATORY APPARATUS)

Systema respiratorium (Apparatus respiratorius)

The **respiratory system** *(systema respiratorium)*, or the **respiratory apparatus** *(apparatus respiratorius)* is responsible for the gaseous exchange in the body, which is necessary for sustaining life.

Gases are exchanged between the air inspired from the external environment and the blood. The exchange occurs in the lungs which are specialized in diffusion of gases through the thin wall of their **alveoli** *(alveoli pulmonis)*. The diffusion of gases takes place in two directions: from the alveoli into the capillaries and from the capillaries into the alveoli. During this process the blood receives oxygen of the environmental air via the lungs and gives up carbon dioxide which is produced as the result of tissue metabolism. Thus, the respiratory apparatus acts as a system of provision and as a system of elimination, which is an indispensable condition for maintaining the constancy of the body's internal environment.

The respiratory system consists of the following structures (Fig. 484): the **cavity of the nose** *(cavum nasi)*, the **pharynx** (see *The Digestive System*), the **larynx**, the **trachea**, the **bronchi** and their branchings, and the **lungs** *(pulmones)*.

Still another important function of the respiratory apparatus is the production of the voice, for which the larynx is the main organ.

Sound is produced in the larynx by vibration of the vocal ligaments and is modulated by the resonating chambers (upper respiratory tract, paranasal sinuses, and the cavity of the mouth).

THE CAVITY OF THE NOSE

The **nose** (*nasus* s. *rhinos*) is the first part of the respiratory system and the peripheral part of the olfactory apparatus (see Vol. III, *The Organ of Smell*).

The **cavity of the nose** *(cavum nasi)* (Figs 485–493) is separated by the **septum of the nose** *(septum nasi)* into two almost symmetrical parts.

The septum of the nose has a **membranous part** *(pars membranacea)* and a **bony part** *(pars ossea)* (the latter is described in Vol. I, *The Skull as a Whole*).

The membranous part is mostly formed by the **cartilages of the nose** *(cartilagines nasi)*. The **septal cartilage** *(cartilago septi nasi)* (Fig. 489), a plate of an irregular quadrangular shape, makes up the greater part of the membranous septum. The posterosuperior border of the septal cartilage is wedged in an angle formed by the perpendicular plate of the ethmoid bone and the vomer. The upper parts of this border join the anterior border of the perpendicular plate, while the lower parts join the anterior border of the vomer and the anterior parts of the nasal crest *(crista nasalis)* and the anterior nasal spine *(spina nasalis anterior)*.

The narrowest part of the cartilage is called the **sphenoidal process of the nasal septum** *(processus posterior sphenoidalis)*.

The anteroinferior border stretches to the septal process *(crus mediale)* of the lower nasal cartilage. The anterosuperior border of the septal cartilage runs to the inner surface of the bridge of the nose in the region of the suture between the nasal bones.

The **dorsum (bridge) of the nose** *(dorsum nasi)* is a narrow con-

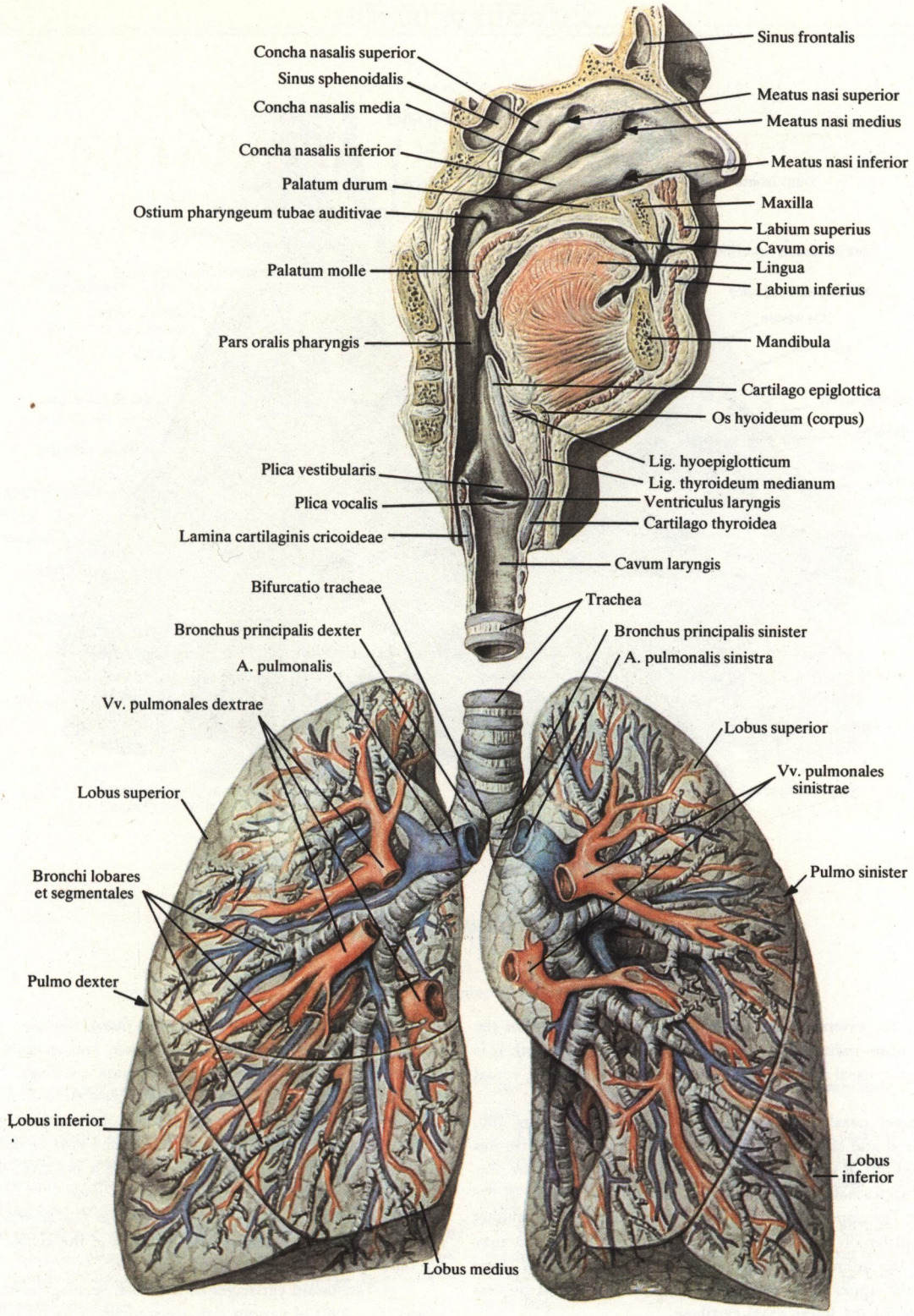

484. ***Respiratory apparatus*** (represented semischematically).

(Sagittal section through the cavities of the nose, mouth and larynx, slightly deviated from the midplane.)

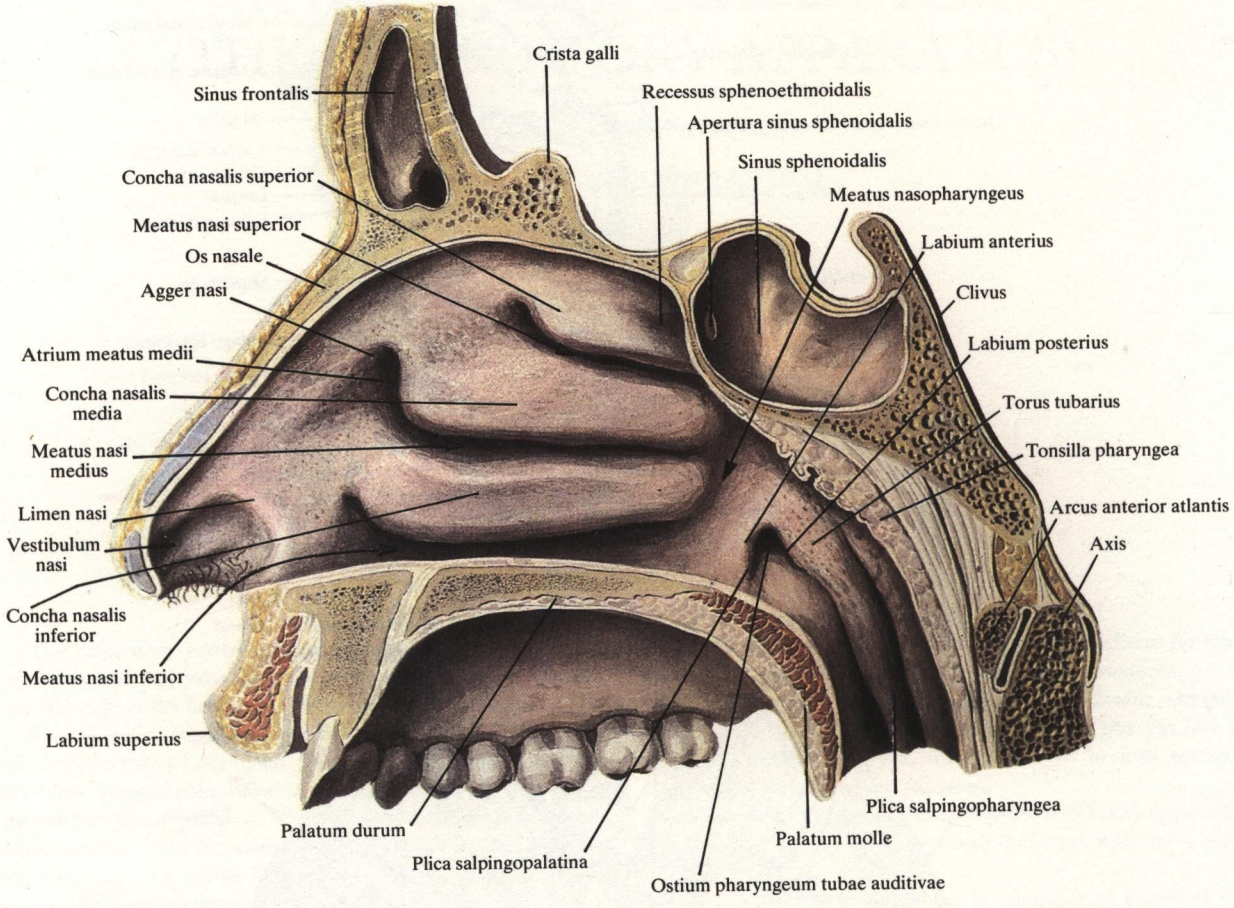

485. *Cavity of nose (cavum nasi);* right side ($^1/_1$).

vex part of the **external nose** *(nasus externus)* extending from the **root of the nose** *(radix nasi)* to the **apex of the nose** *(apex nasi)*. It is formed by the nasal bones, upper nasal cartilages, and the septal cartilage.

The **upper nasal cartilage** *(cartilago nasi lateralis)* (Figs 490, 491) is paired and shaped like an irregular triangle. It contributes to the formation of the lateral wall of the nose. The posterior border of the upper nasal cartilage adjoins the anterior border of the nasal bone; the upper part of the medial border comes in contact with the border of the contralateral cartilage with which it may fuse, while the inferior part adjoins the septal cartilage; the lower border of the upper nasal cartilage extends to the septal process *(crus mediale)* of the lower nasal cartilage.

The **lower nasal cartilage** *(cartilago alaris major)* (Figs 491, 492) is paired and together with the contralateral cartilage binds the external openings of the nose, the **nostrils** *(nares)* laterally, anteriorly, and medially. A **septal process** *(crus mediale)* and an **outer part** *(crus laterale)* are distinguished in the lower nasal cartilage. The septal processes of both lower nasal cartilages separate one nostril from the other, and the anteroinferior border of the septal cartilage is wedged between them. The outer part of the lower nasal cartilage is wider and longer than the septal process; it is convex and forms the cartilaginous skeleton of the ala of the nose.

Two or three **small cartilages of the ala** *(cartilagines alares minores)* situated in the posterosuperior parts of the ala are joined to the outer part of the lower nasal cartilage.

A few **sesamoid cartilages of the nose** *(cartilagines nasales accessoriae)* (Fig. 490) of various size are sometimes found between the outer part and the upper nasal cartilage.

The cartilages of the nose are covered by perichondrium and

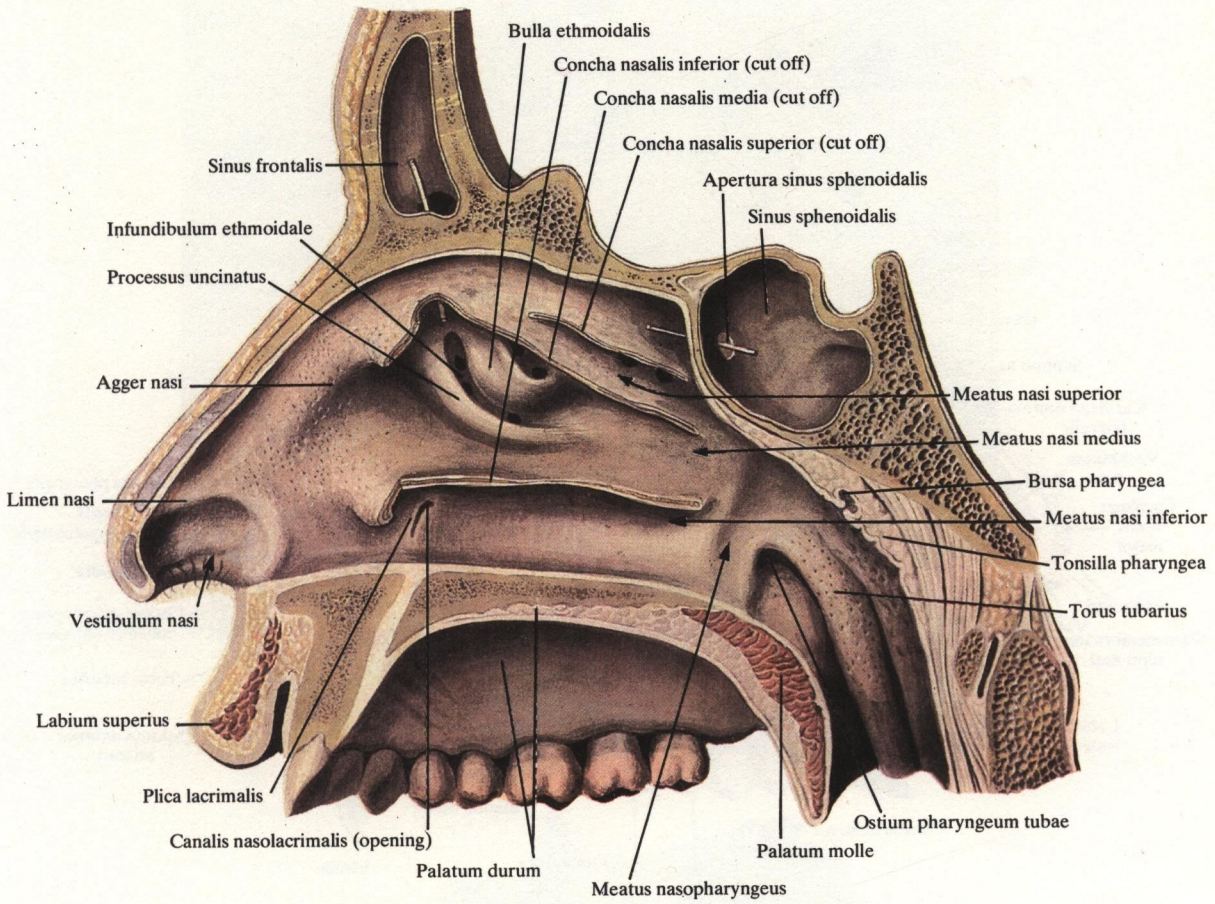

486. *Cavity of nose (cavum nasi);* right side ($^1/_1$).

(Most of the conchae are removed.)

are joined to one another and to the adjacent bones by fibrous tissue.

The cavity of the nose *(cavum nasi)* consists of the vestibule of the nose *(vestibulum nasi)* which is lined with skin continuing into it from the outer surface of the nose through the nostrils, and the cavity of the nose proper which is lined with mucous membrane. The **vestibule of the nose** *(vestibulum nasi)* is separated from the cavity of the nose proper by a small ridge called the **limen nasi** (Fig. 486) which is formed by the upper border of the outer part of the lower nasal cartilage.

In the anterior parts of the cavity of the nose proper is a small ridge-like elevation called the **agger nasi** (Figs 485, 486) which runs from the anterior end of the middle nasal concha to the limen nasi.

To the front of the agger nasi, between it and the inner surface of the bridge of the nose, is an elongated keel-shaped area. The **atrium of the middle meatus** *(atrium meatus medii)* is situated to the back of the agger nasi.

The greater part of the cavity of the nose proper is made up of the meatuses of the nose (Figs 485, 493) whose bony walls, as well as the walls of the cavity itself, are described in Vol. I *(The Skull as a Whole)*.

The mucous membrane is fused closely with the bony walls of the cavity of the nose and extends into the paranasal sinuses

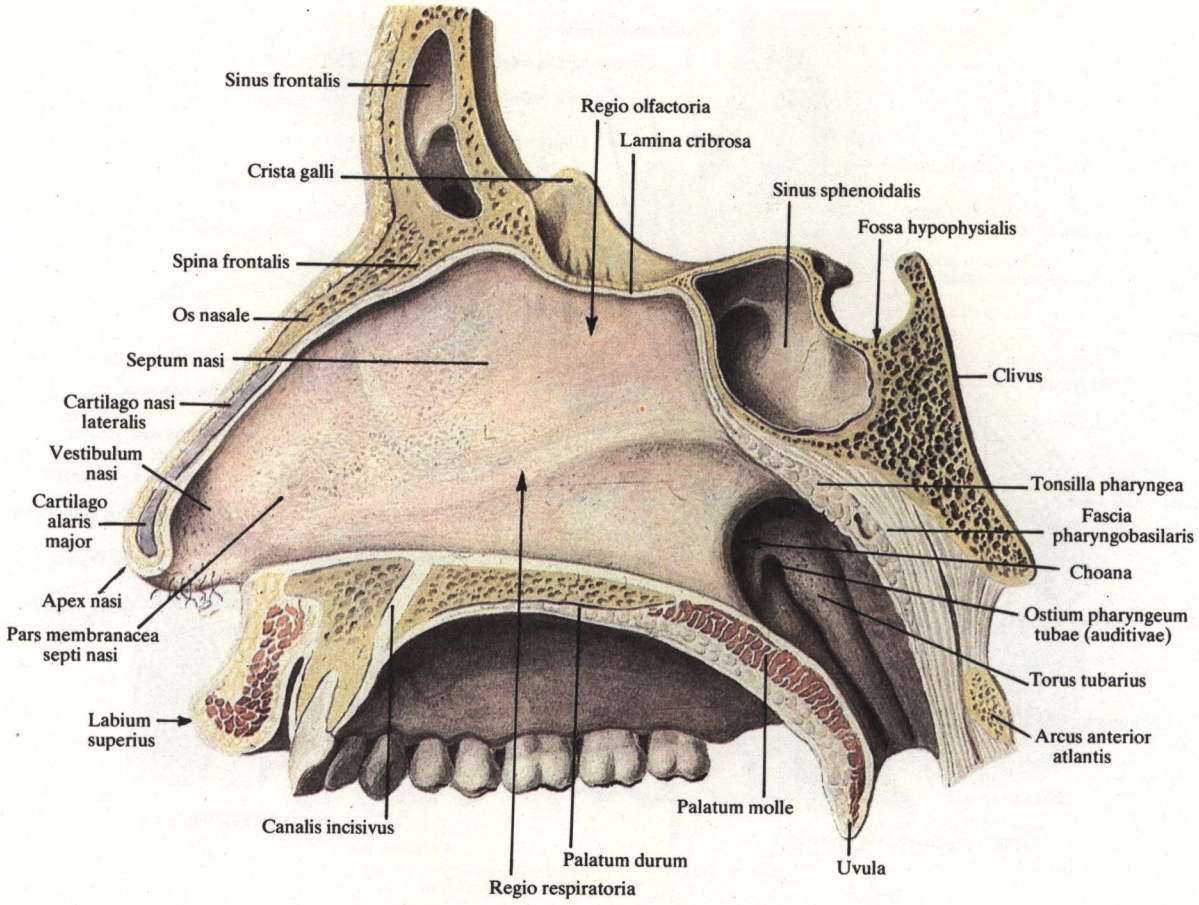

487. *Septum of nose (septum nasi);* from left side ($^1/_1$).

(Mucous membrane.)

through the respective openings. As a result it makes these openings narrower and the meatuses rather smaller than their bony skeleton.

The mucous membrane in the anterior parts of the cavity of the nose proper is a continuation of the skin lining the vestibule of the nose; the mucous membrane of the posterior parts is continuous through the **posterior apertures of the nose** *(choanae)* with the mucous membrane of the pharynx and soft palate.

The mucous membrane of the cavity of the nose and that of the paranasal sinuses contains mucous **nasal glands** *(glandulae nasales)* which vary in size, shape, and number in the different areas (Figs 488 A, 488 B).

Many blood and lymph vessels pass in the submucous coat; a dense network of small vessels form **venous cavernous plexuses of the conchae** *(plexus venosus cavernosi concharum)* in the middle and inferior nasal conchae. The mucous membrane of the anteroinferior part of the cartilaginous septum of the nose bears sometimes a small opening behind and above the opening into the incisive canal, which leads into a blind canal called the **vomeronasal organ** *(organum vomeronasale)*. It is bounded laterally by the **subvomerine cartilage** *(cartilago vomeronasalis)*.

The respiratory and olfactory regions (*regio respiratoria* et *regio olfactoria*) are distinguished in the mucous membrane of the cavity of the nose.

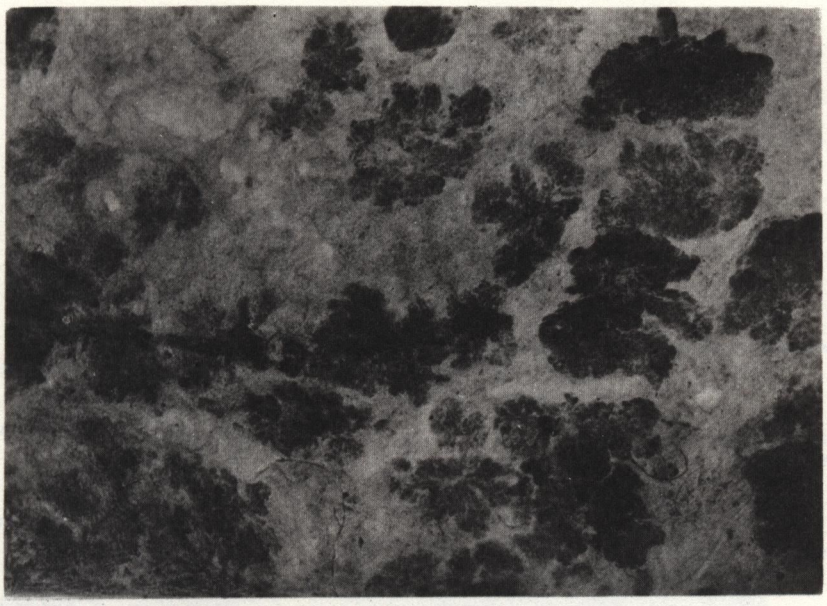

488A. *Glands of mucous membrane of cavity of nose* (specimen prepared by S. Shapiro).
(Photomicrograph.)
(Group of glands from completely stained mucous membrane of inferior meatus of nose.)

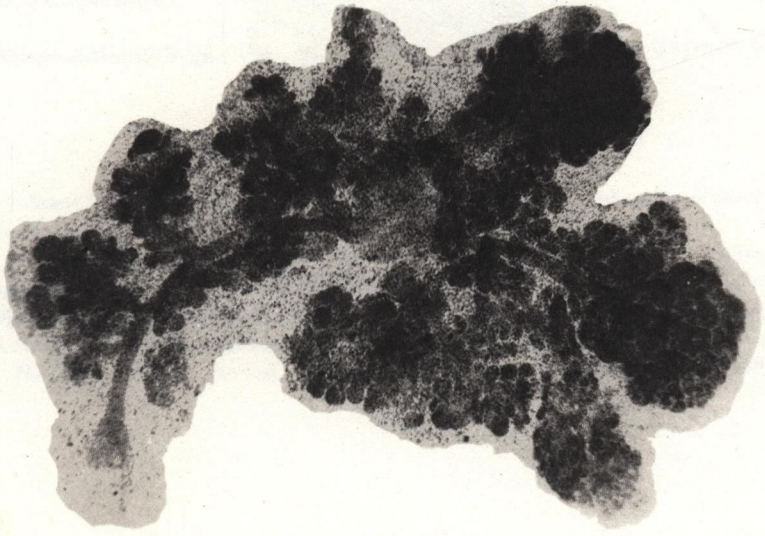

488B. *Gland of mucous membrane of maxillary sinus*
(specimen prepared by S. Shapiro).
(Photomicrograph.)
(Gland isolated from completely stained mucous membrane.)

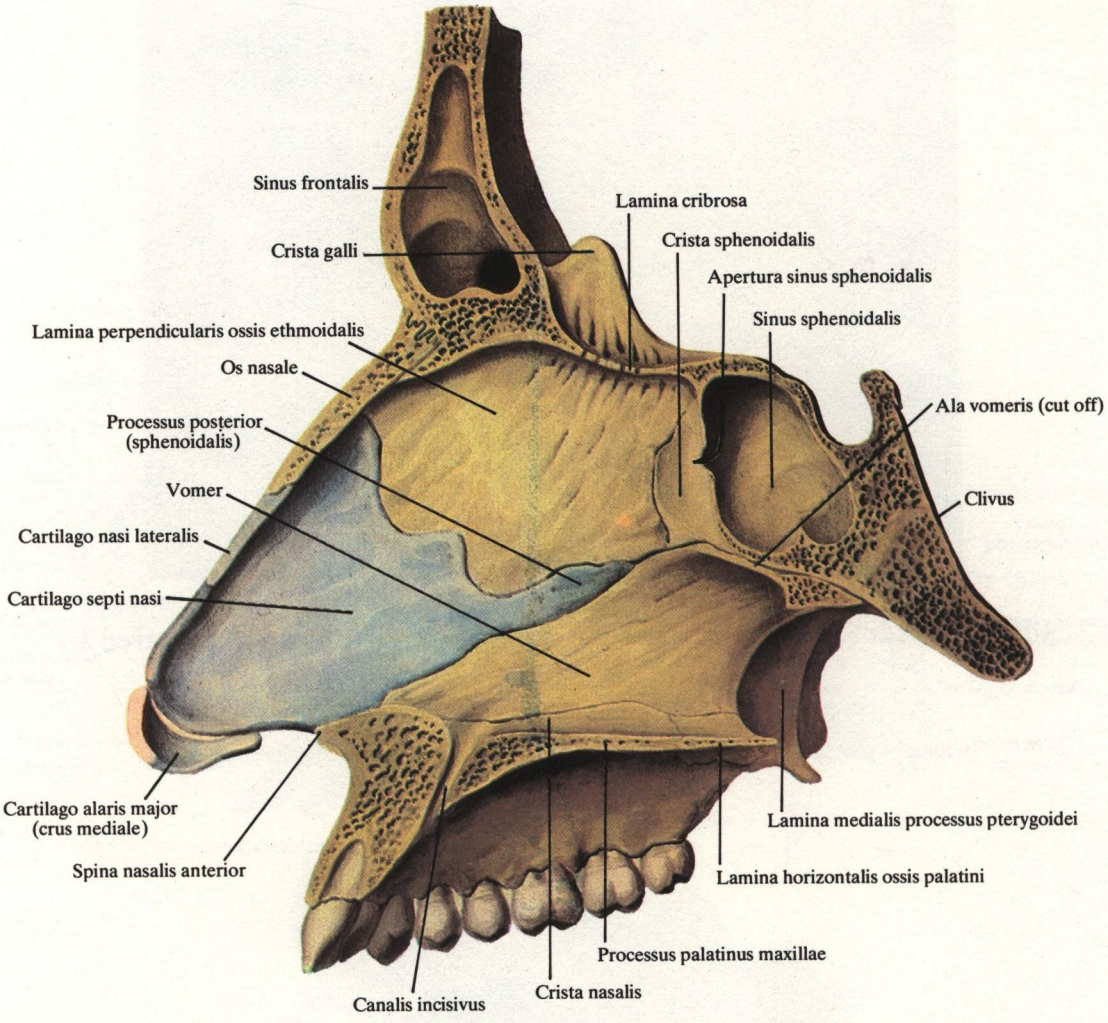

489. ***Septum of nose (septum nasi);*** from left side ($^1/_1$).

(The mucous membrane of the septum is removed; the osseous and cartilaginous skeletons of the septum can be seen. The cartilages of the nose are coloured blue.)

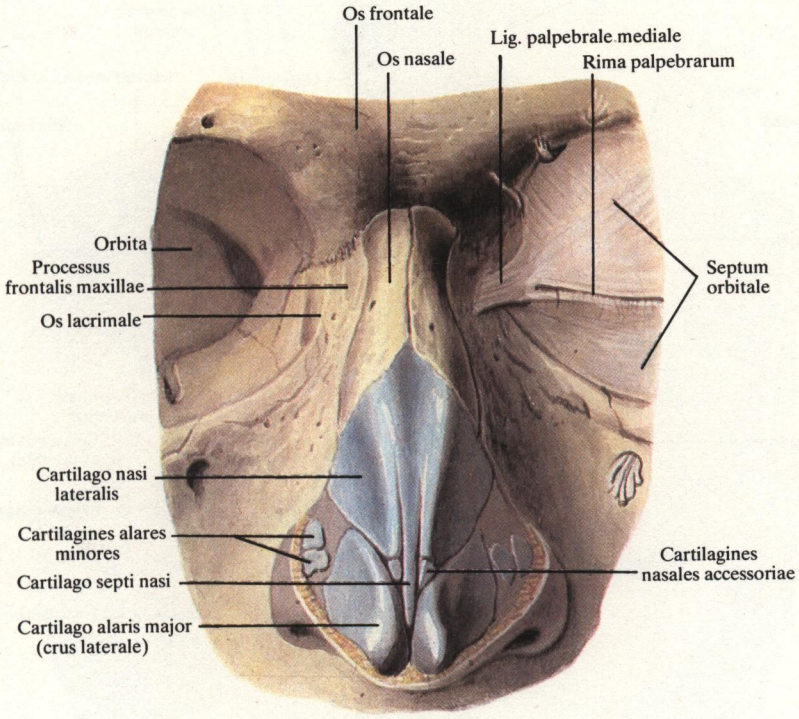

490. *Cartilages of nose (cartilagines nasi);* anterior aspect ($^1/_1$).

Part of the mucous membrane lining the superior conchae, the free surfaces of the middle conchae facing the septum of the nose, and the respective upper part of the septum of the nose is related to the **olfactory region** *(regio olfactoria)*. Olfactory glands *(glandulae olfactoriae)* and the ends of the olfactory nerves *(nervi olfactorii)* are embedded in the mucous membrane here. (For the description of these regions see Vol. III, *The Organ of Smell*.) The rest of the mucous membrane of the cavity of the nose belongs to the **respiratory region** *(regio respiratoria)*.

Innervation: the olfactory region—the olfactory nerves *(nervi olfactorii)*; the respiratory region—the ophthalmic and the maxillary nerves (*nervi ophthalmicus* et *maxillaris*).

Blood supply: branches from the maxillary, ophthalmic, and facial arteries *(arteriae maxillaris, ophthalmica, facialis)*.

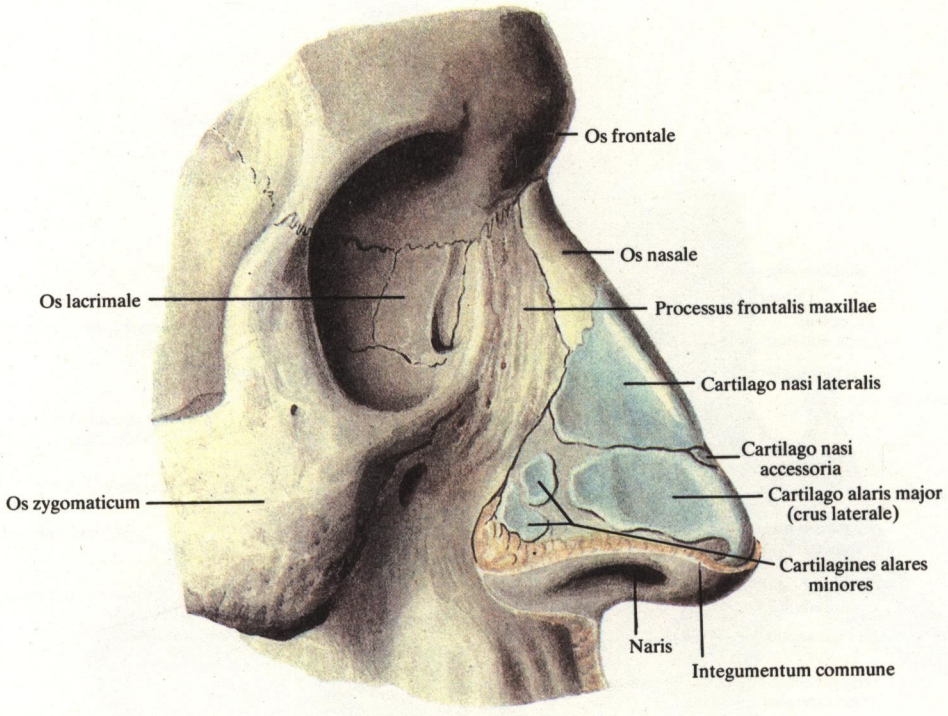

491. *Cartilages of nose (cartilagines nasi);* right side ($^1/_1$).

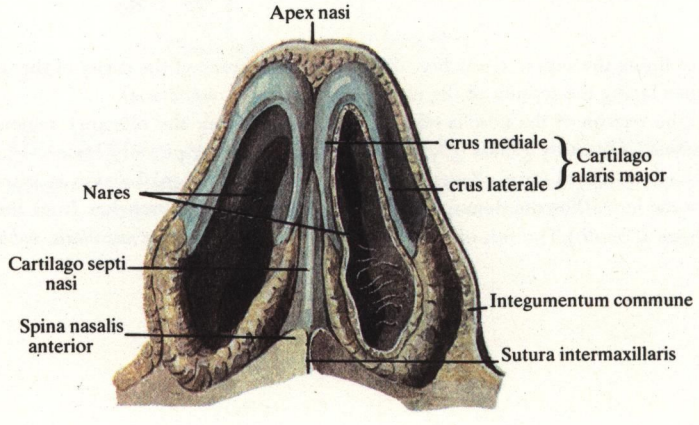

492. *Cartilages of nose (cartilagines nasi);* inferior aspect ($^3/_2$).

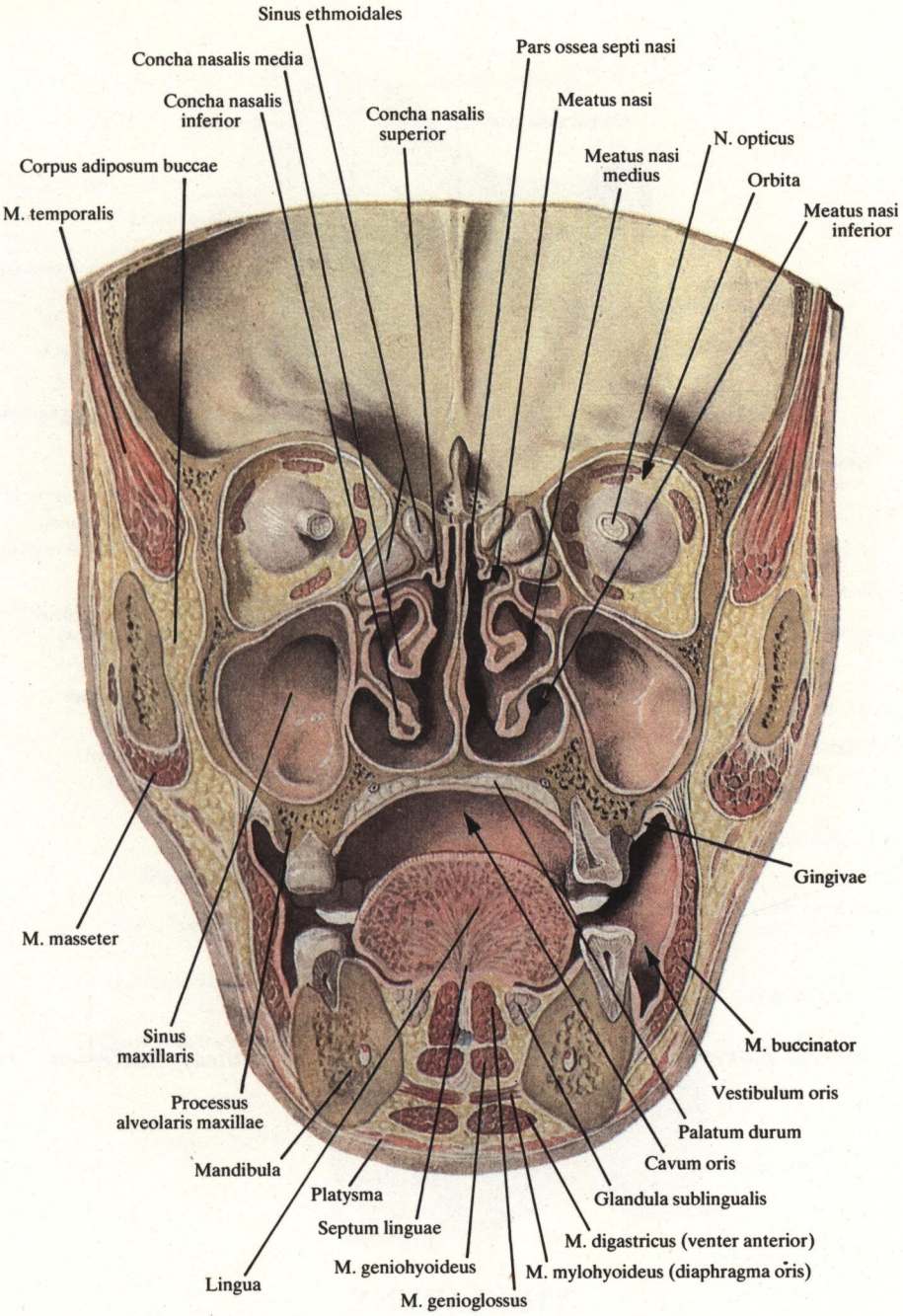

493. Frontal section of head ($^4/_5$).

(Section through second molars; posterior aspect.)

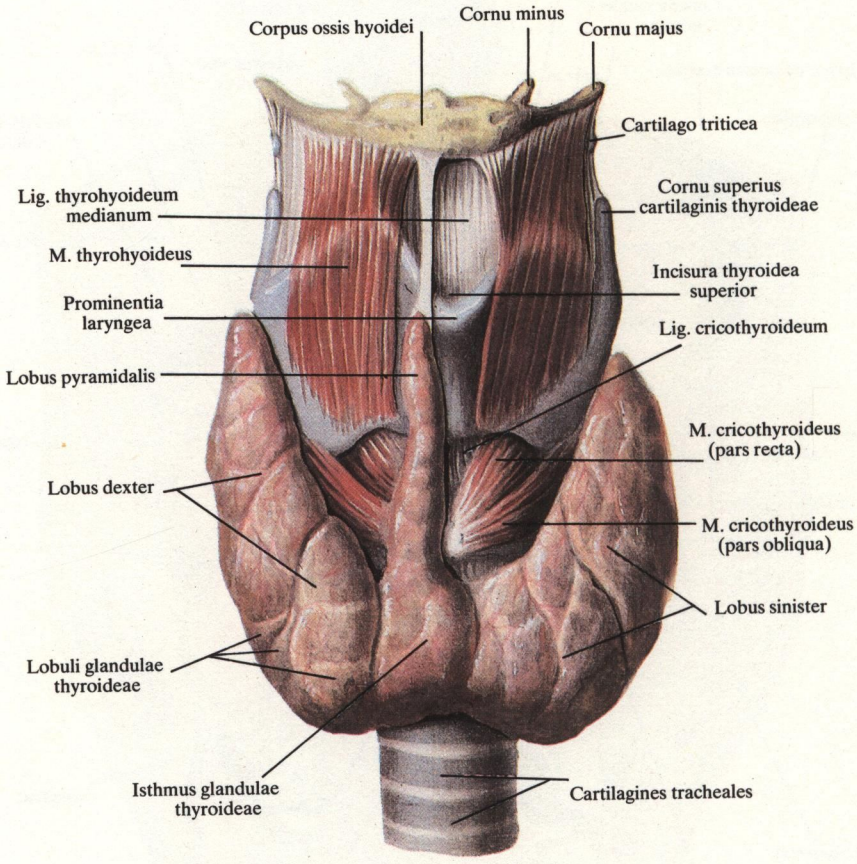

494A. *Larynx and thyroid gland (glandula thyroidea);* anterior aspect ($^5/_4$).

THE LARYNX

The **larynx** *(larynx)* (Figs 494 A, 494 B; 495) is situated in the neck between the levels of the fourth-fifth and sixth-seventh cervical vertebrae and is partly covered in front by the infrahyoid muscles. On each side and partly in front it is in contact with the thyroid gland; posteriorly it is related to the laryngeal part of the pharynx.

The larynx is joined to the hyoid bone by the thyrohyoid membrane *(membrana thyrohyoidea)* (Fig. 503) and changes position when the bone is displaced by contraction of the supra- and infrahyoid muscles (e. g. in swallowing).

The larynx of a male is larger than that of a female, which is evident particularly in the period of puberty and later.

Cartilages form the firm skeleton of the larynx.

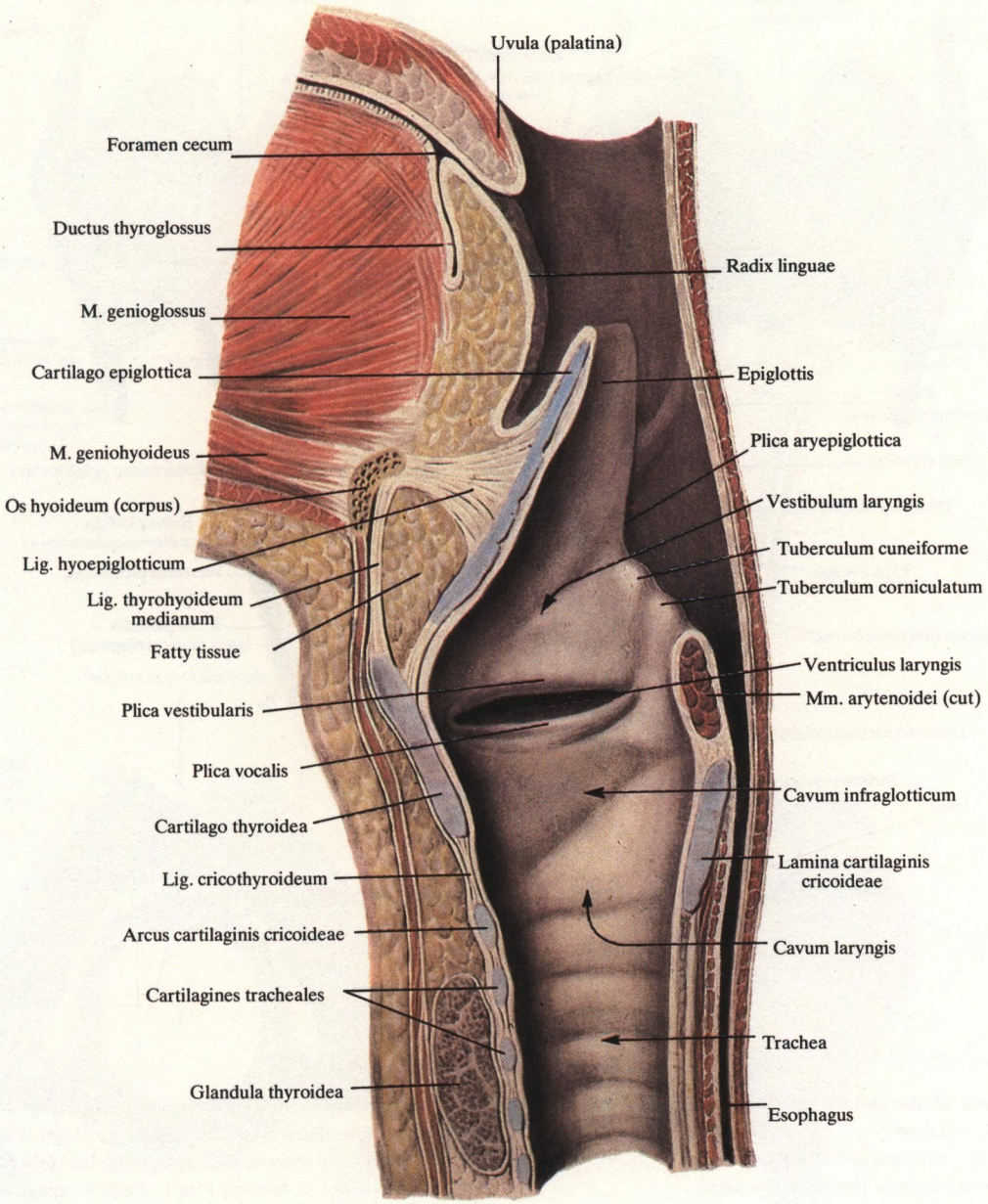

494B. *Cavity of larynx (cavum laryngis);* right side ($^3/_2$).

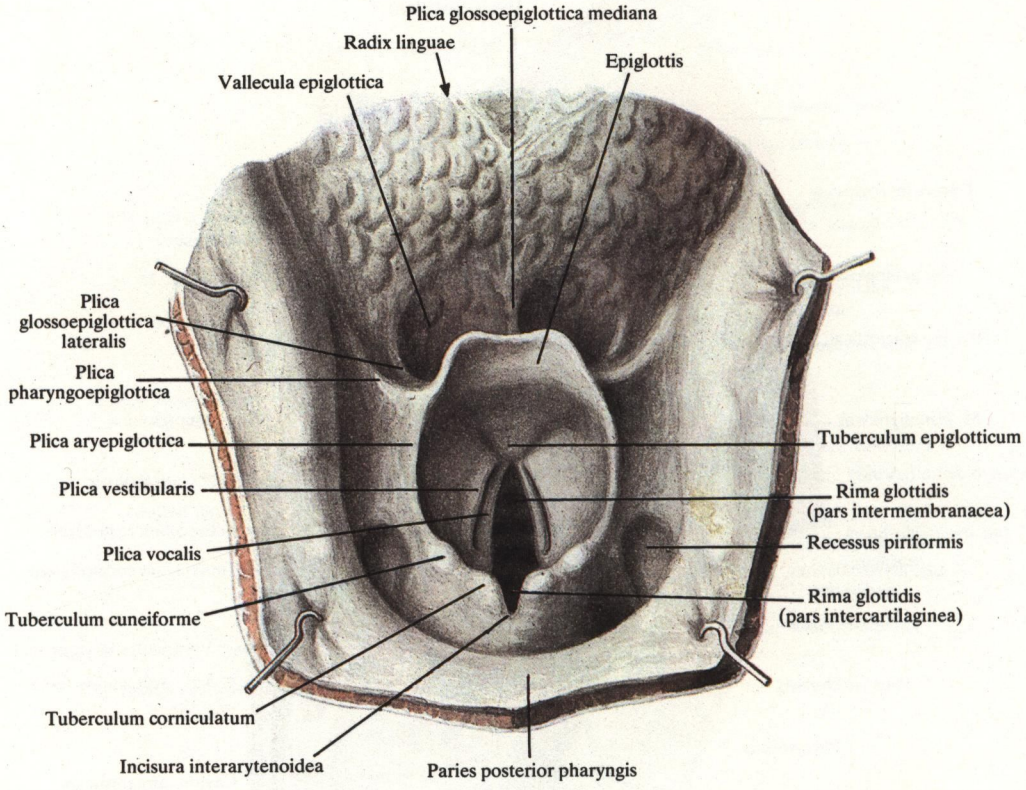

495. *Inlet of larynx (aditus laryngis);* superior aspect ($^3/_2$).

THE CARTILAGES OF THE LARYNX

The **cartilages of the larynx** *(cartilagines laryngis)* are divided into paired and unpaired.

The unpaired cartilages are as follows:

(1) the thyroid cartilage *(cartilago thyroidea)*;

(2) the cricoid cartilage *(cartilago cricoidea)*;

(3) the epiglottic cartilage *(cartilago epiglottica)*.

The following are the paired cartilages:

(1) the arytenoid cartilages *(cartilagines arytenoideae)*;

(2) the corniculate cartilages *(cartilagines corniculatae)*;

(3) the cuneiform cartilages *(cartilagines cuneiformes)*.

Most of the cartilages of the larynx are hyaline; the epiglottic, corniculate, and cuneiform cartilages as well as the vocal process of each arytenoid cartilage are elastic cartilages. The hyaline cartilages of the larynx may ossify by old age.

1. The **thyroid cartilage** *(cartilago thyroidea)* (Figs 496, 497, 499) is situated above the arch of the cricoid cartilage. It is shaped like a shield whose two symmetrical quadrangular **right** and **left laminae** (*laminae dextra* et *sinistra*) fuse to form an angle with the sides diverging to the back.

The upper border of the angle protrudes forwards more than the inferior border and bears the **thyroid notch** *(incisura thyroidea superior)*. This part of the cartilage, which is easily felt through the skin, is called the **laryngeal prominence** *(prominentia laryngea)*. The deeper situated **inferior thyroid notch** *(incisura thyroidea inferior)* is on the lower border of the thyroid cartilage. The posterior free end of each lamina is thick and gives off processes, one directed upwards and the other downwards, which are called, respectively, the **superior** and **inferior horns** (*cornu superius* et *cornu inferius*). The su-

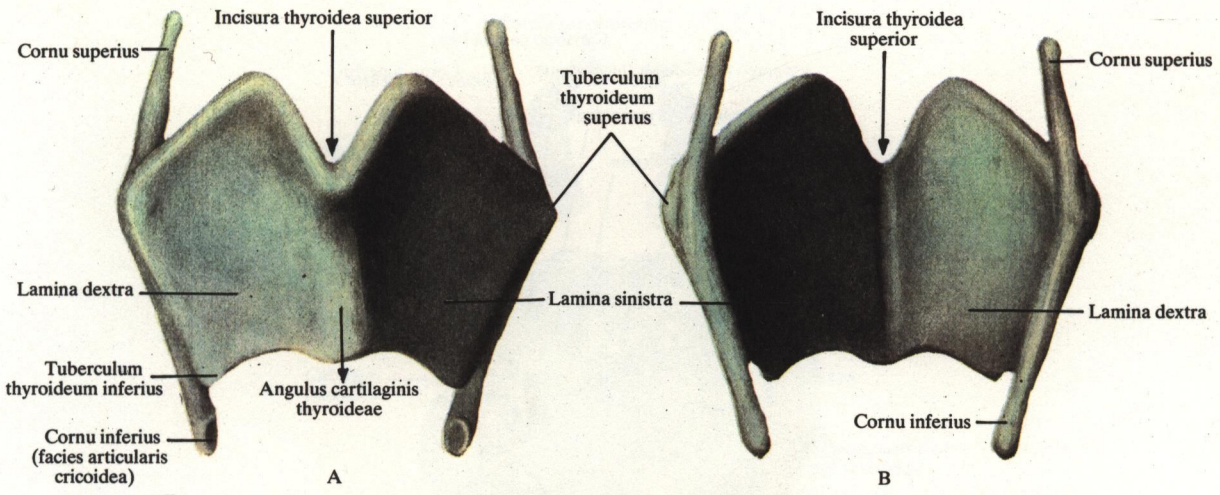

496. *Thyroid cartilage (cartilago thyroidea)* ($^1/_1$).
A—anterior aspect; B—posterior aspect

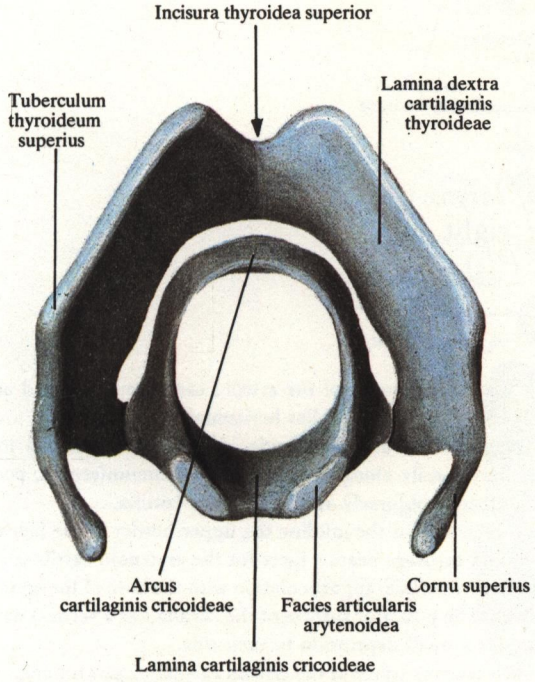

497. *Thyroid cartilage (cartilago thyroidea) and cricoid cartilage (cartilago cricoidea);* superior aspect ($^3/_2$).

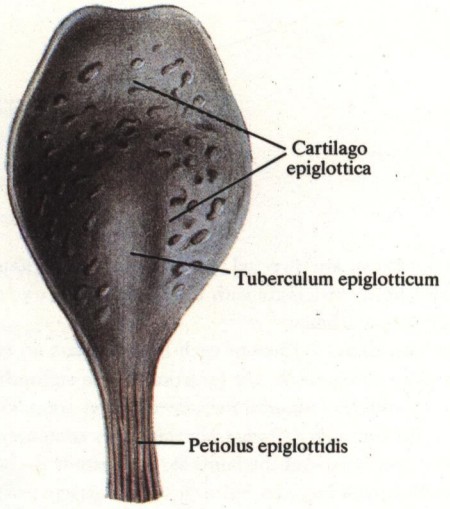

498. *Epiglottic cartilage (cartilago epiglottica);* posterior aspect ($^3/_2$).

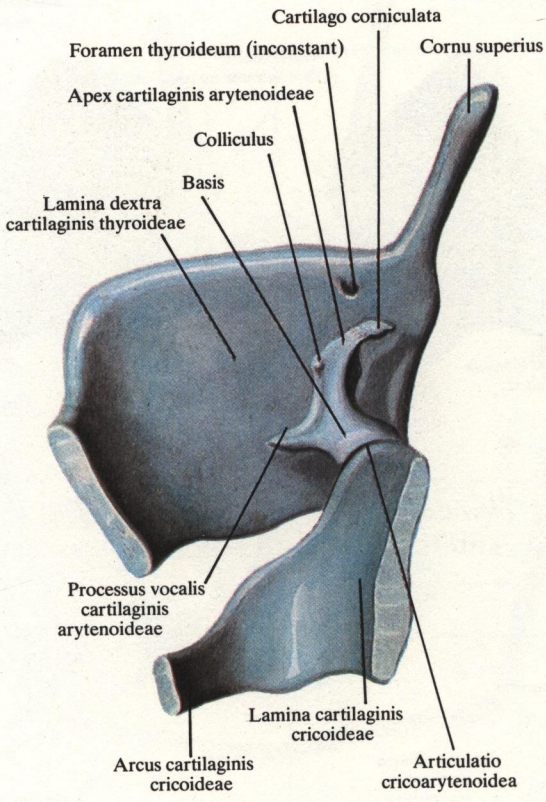

499. *Cartilages of larynx (cartilagines laryngis);* right side, medial aspect ($^3/_2$).

perior horns are directed at the hyoid bone situated above, the inferior horns articulate with the lateral surface of the cricoid cartilage situated below.

The lateral surface of each lamina bears an **oblique line** *(linea obliqua)* which marks the insertion of the sternothyroid and thyrohyoid muscles (*musculus sternothyroideus* et *musculus thyrohyoideus*). A **thyroid foramen** *(foramen thyroideum)* is sometimes found close to the upper border of the laminae; it transmits the superior laryngeal artery *(arteria laryngea superior)* (which usually penetrates the thyrohyoid membrane).

2. The **cricoid cartilage** *(cartilago cricoidea)* (Figs 497, 500–502) is an unpaired cartilage of the larynx which resembles a signet ring in shape (Gk *krikos* ring). Its broader part is directed to the back and is called the **lamina of the cricoid cartilage** *(lamina cartilaginis cricoideae)* while the narrowed part is directed forwards and is known as the **arch of the cricoid cartilage** *(arcus cartilaginis cricoideae).* The lower border of the cricoid cartilage is directed at the first tracheal cartilage and lies horizontally.

The upper border of the cricoid cartilage is parallel to the lower border only along the anterior semicircumference, posteriorly it ascends obliquely and bounds the lamina.

To each side of the midline the upper border of the lamina of the cricoid cartilage bears a **facet for the arytenoid cartilage** *(facies articularis arytenoidea)* for articulation with the base of the arytenoid cartilage. The posterior surface of the lamina has a vertical median crest with a small depression to each side.

Each lateral surface of the cricoid cartilage has a rounded **facet for the thyroid cartilage** *(facies articularis thyroidea)* for articulation with the inferior horn of the thyroid cartilage.

3. The **epiglottic cartilage** *(cartilago epiglottis)* (Figs 498, 504–513, 515) is unpaired, elastic, and protrudes above the superior thyroid notch; it is shaped like the leaf of a tree. Its narrow

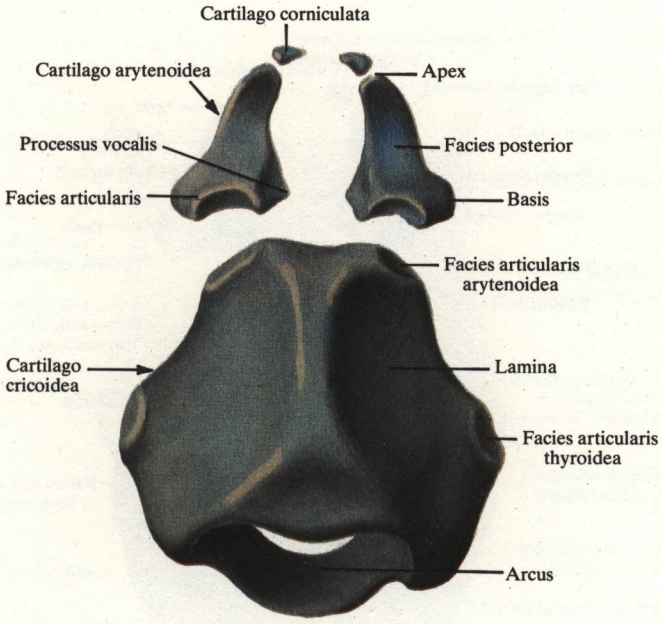

500. *Cartilages of larynx (cartilagines laryngis);* posterior aspect ($^3/_2$).

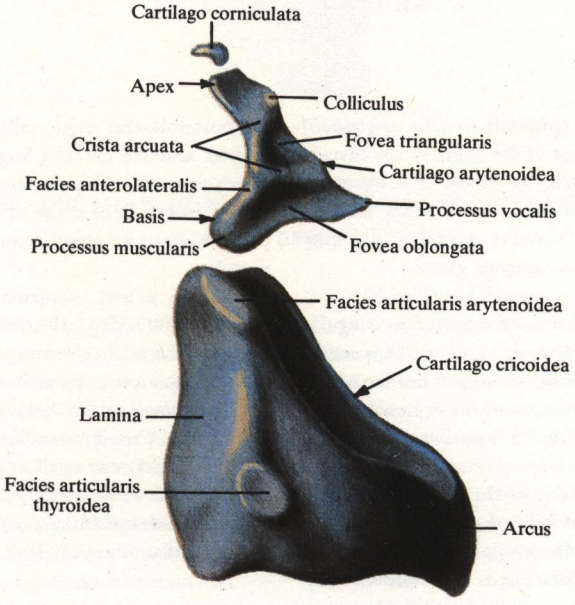

501. *Cartilages of larynx (cartilagines laryngis);* lateral aspect ($^3/_2$).

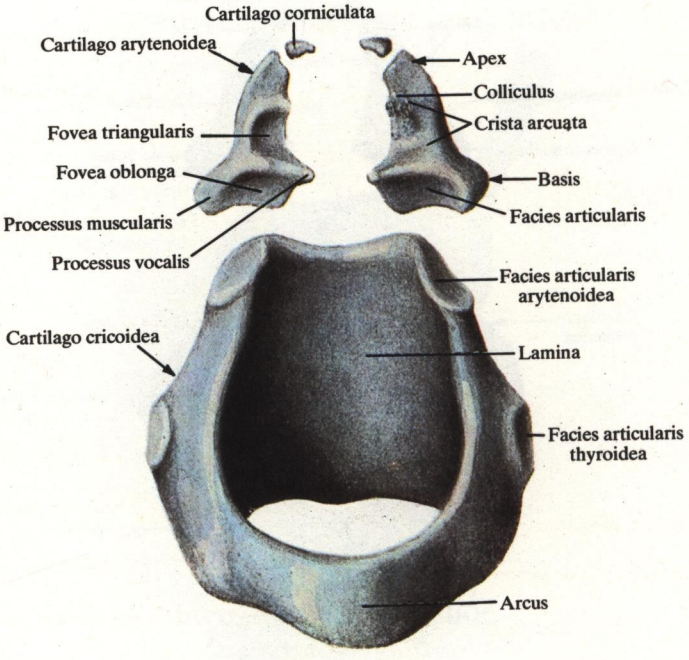

502. *Cartilages of larynx (cartilagines laryngis);* anterior aspect ($^3/_2$).

lower part is called the **stalk of the epiglottis** *(petiolus epiglottidis)* and is attached to the posterior surface of the angle of the thyroid cartilage, slightly inferior to the notch, by means of a ligament. The wide upper part is situated to the back of and below the root of the tongue. The posterior, slightly concave surface of the epiglottic cartilage bears small pits lodging mucous glands.

4. The **arytenoid cartilage** *(cartilago arytenoidea)* (Figs 499–502, 504, 509, 511, 513, 514) is paired and has the shape of an irregular trihedral pyramid. The **base of the arytenoid cartilage** *(basis cartilaginis arytenoideae)* which articulates with the upper border of the lamina of the cricoid cartilage, and the **apex of the arytenoid cartilage** *(apex cartilaginis arytenoideae)* directed upwards, backwards, and medially, are distinguished.

The **posterior surface** *(facies posterior)* of the cartilage is broad and has an anterior concavity (in the vertical plane). The **medial surface** *(facies medialis)* is small and faces the contralateral arytenoid cartilage. The **anterolateral surface** *(facies anterolateralis)* carries in its upper part a small elevation called the **colliculus** from which an **arcuate crest** *(crista arcuata)* runs downwards and medially. The crest bounds inferiorly the **fovea triangularis.** Below the crest is the **fovea oblonga** into which the vocalis muscle is inserted.

Among the three angles of the base of the arytenoid cartilage, the posterolateral angle, called the **muscular process** *(processus muscularis)*, and the anterior angle, which is called the **vocal process** *(processus vocalis)* are pronounced most. The muscular process is the site of insertion of some of the muscles of the larynx; the vocal process serves for attachment of the vocal ligament and the vocalis muscle.

5. The paired **corniculate cartilages** *(cartilagines corniculatae)* (Figs 500–502, 504, 507, 509, 511–514) are small conical structures embedded in the aryepiglottic fold *(plica aryepiglottica)* at the apex of the arytenoid cartilages; each forms the **corniculate tubercle** *(tuberculum corniculatum)* (Fig. 515).

6. The paired **cuneiform cartilages** *(cartilagines cuneiformes)* (Figs 507, 515) are small and wedge-shaped. They are situated in front of and above the corniculate cartilages in the aryepiglottic fold and each forms the **cuneiform tubercle** *(tuberculum cuneiforme)*. These cartilages are often absent.

The **sesamoid cartilages** *(cartilagines sesamoideae)* are small and inconstantly present structures.

Joining of the cartilages of the larynx. The cartilages of the larynx are joined to one another by means of **joints** and **ligaments** (*articulationes* et *ligamenta laryngis*).

The larynx as a whole is connected to the hyoid bone by the

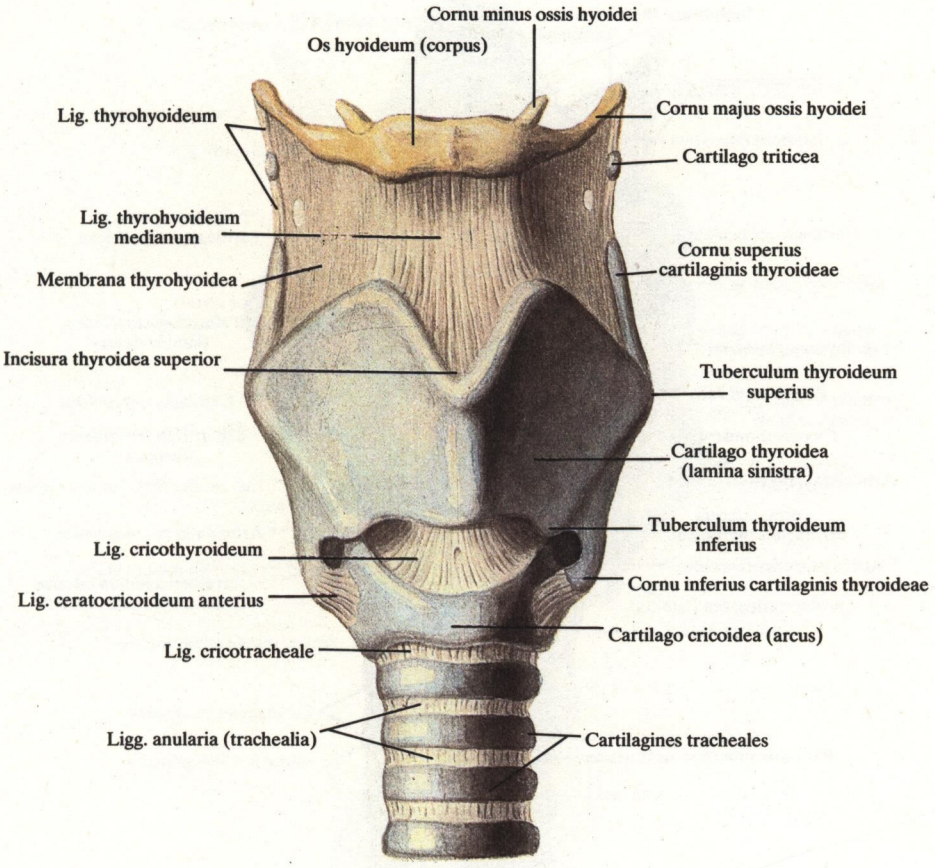

503. *Ligaments and joints of larynx (ligamenta et articulationes laryngis);* anterior aspect ($^1/_1$).

thyrohyoid membrane *(membrana thyrohyoidea)* (Figs 503, 504, 506, 513). This membrane is a broad connective-tissue band stretching between the hyoid bone and the upper border of the thyroid cartilage; it is thickened on the midline to form the **median thyrohyoid ligament** *(ligamentum thyrohyoideum medianum)* (Figs 503, 505). The posterior thickened edge of each side of the membrane which is stretched between the superior horn of the thyroid cartilage and the hyoid bone is called the lateral **thyrohyoid ligament** *(ligamentum thyrohyoideum)* (Figs 503–506). A small sesamoid **cartilago triticea** is often found in the ligament.

The epiglottis is joined to the following structures:

(1) to the body of the hyoid bone by means of the **hyo-epiglottic ligament** *(ligamentum hyoepiglotticum)* (Fig. 505) which runs, gradually narrowing, from the body of the hyoid bone to the anterior surface of the epiglottic cartilage;

(2) to the thyroid cartilage by means of the **thyro-epiglottic ligament** *(ligamentum thyroepiglotticum)* (Figs 504, 511) which is short and stretches from the stalk of the epiglottis to the inner surface of the angle of the thyroid cartilage, slightly inferior to the thyroid notch;

(3) to the superoposterior surface of the root of the tongue by means of three mucosal folds, one median and two lateral. They are called the **glosso-epiglottic fold** *(plica glossoepiglottica mediana)* and **pharyngo-epiglottic folds** *(plicae glossoepiglotticae laterales)* (Fig. 495). Paired depressions called **valleculae epiglotticae** form between the folds.

The cricoid cartilage and the thyroid cartilage are joined as follows:

1. The paired **cricothyroid joint** *(articulatio cricothyroidea)* (Figs 503–505) is formed by the articular facet of the inferior horn

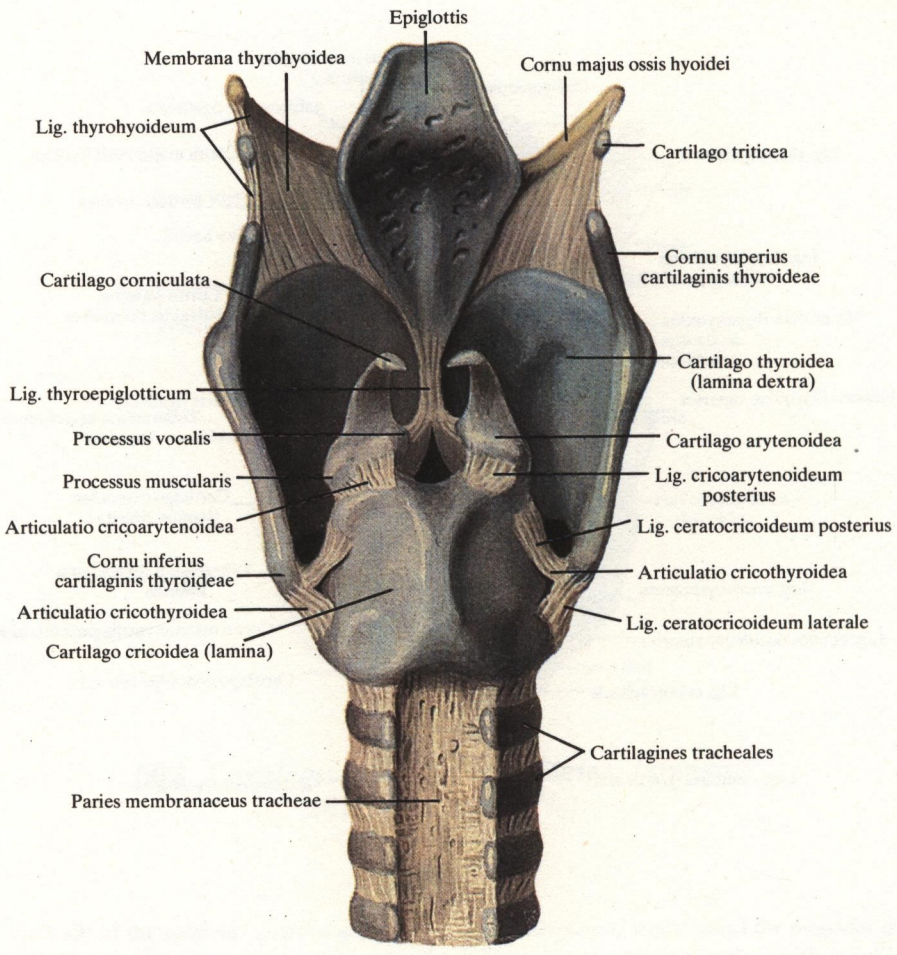

504. ***Ligaments and joints of larynx (ligamenta et articulationes laryngis);*** posterior aspect ($^1/_1$).

of the thyroid cartilage and the facet for the thyroid cartilage of the cricoid cartilage. The **articular capsule** *(capsula articularis cricothyroidea)* is thin and reinforced by the anterior, posterior, and lateral ceratocricoid ligaments. Movements at this joint occur about the transverse axis, i.e. the thyroid cartilage tilts either forwards or backwards and thus alters its relation with the arytenoid cartilage, as a result of which the vocal ligaments stretching between the vocal process of the arytenoid cartilage and the inner surface of the thyroid cartilage become tense.

2. The **cricothyroid ligament** *(ligamentum cricothyroideum)* (Figs 503, 505) closes the space between the lower border of the thyroid cartilage and the upper border of the arch of the cricoid cartilage. Anteriorly on the midline it is thickened by elastic fibres.

To the back of this ligament is the **elastic membrane of the larynx** *(membrana fibroelastica laryngis)* which stretches to both sides upwards and downwards. Its lower part is called the **cricovocal membrane** *(conus elasticus)* (Figs 513, 514) which is attached to the cricoid cartilage inferiorly and extends to the arytenoid cartilages posteriorly; its free upper border forms the paired **vocal ligament** *(ligamentum vocale)* stretched between the thyroid and arytenoid cartilages (Figs 511, 513, 514).

The cricoid cartilage is joined with the arytenoid cartilage by the **crico-arytenoid joint** *(articulatio cricoarytenoidea)* (Fig. 504). This paired joint forms between the articular facet, the base of the arytenoid cartilage, and the articular facet for the arytenoid cartilage on the cricoid cartilage. Movement of the arytenoid cartilages occurs at this joint which results in their vocal processes swinging away or toward one another.

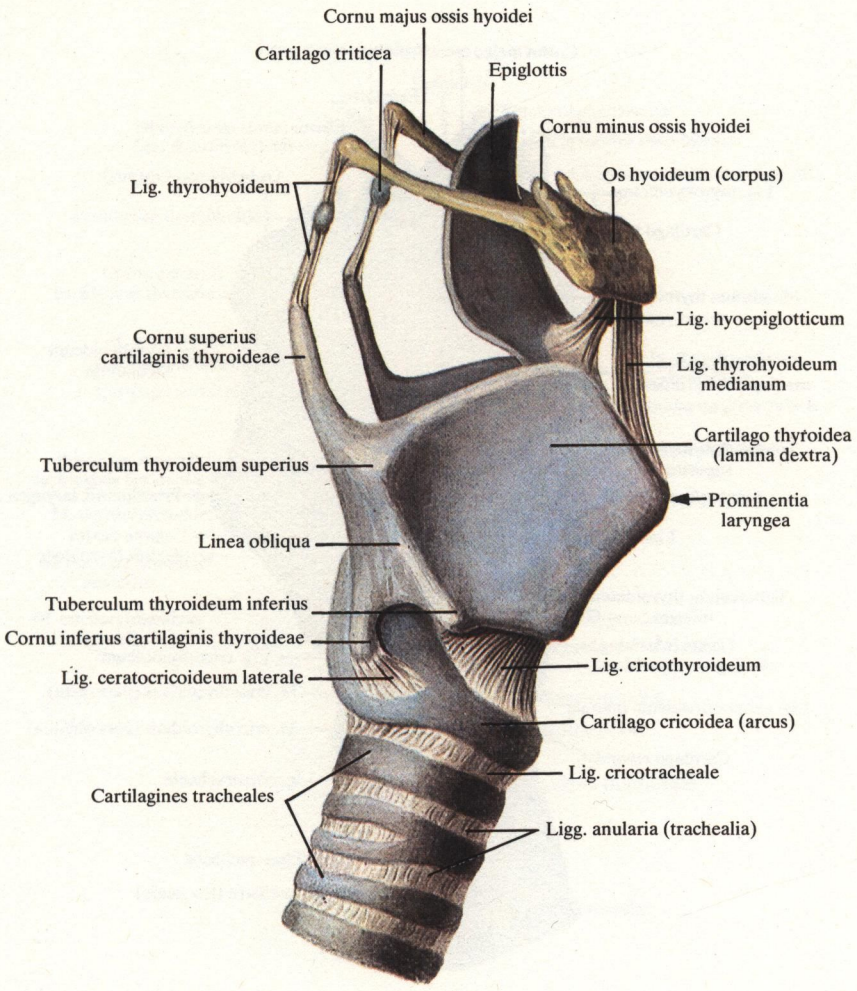

505. *Ligaments and joints of larynx (ligamenta et articulationes laryngis);* right side ($^1/_1$).

Since the posterior end of the vocal ligaments is attached to the vocal processes, this movement changes the distance between the vocal ligaments.

The corniculate cartilages are joined to the following structures:

(1) the apex of the arytenoid cartilages;

(2) the cricoid cartilage;

(3) an area of the pharyngeal mucous membrane covering the posterior surface of the larynx by means of the **cricopharyngeal ligament** *(ligamentum cricopharyngeum)* (Fig. 512).

The **cricotracheal ligament** *(ligamentum cricotracheale)* arises from the lower border of the cricoid cartilage and is attached to the upper ring of the trachea (Fig. 507).

Besides the extrinsic (situated on the outer surface) ligaments the larynx has intrinsic ligaments. These are as follows.

1. The paired **vocal ligaments** *(ligamenta vocalia)* (Figs 511, 514) formed of elastic tissue are stretched between the vocal process of the arytenoid cartilage and the inner surface of the angle of the thyroid cartilage on both sides. The vocal ligaments contribute to the formation of the **rima glottidis.**

2. The paired **vestibular ligaments** *(ligamenta vestibularia)* (Figs 511, 513) are developed much less than the vocal ligaments. They are composed of fibrous tissue with a small admixture of elastic fibres.

They are situated proximal and parallel to the vocal ligaments and are also stretched from the arytenoid cartilages (above the vocal process) to the inner surface of the angle of the thyroid cartilage.

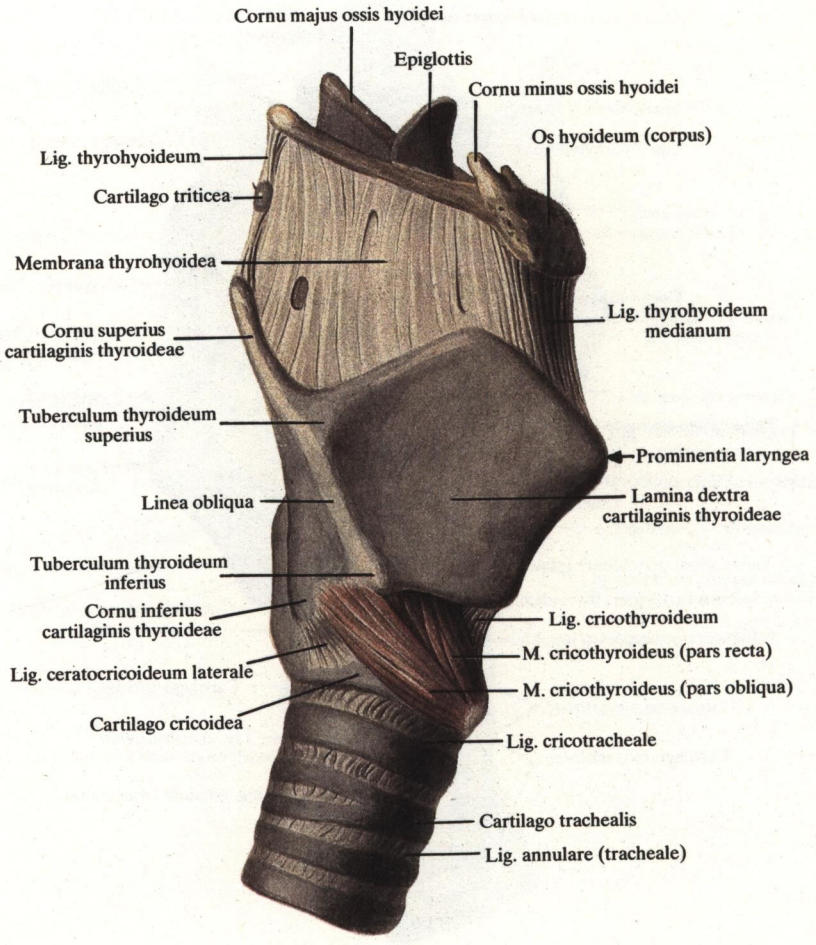

506. *Muscles and ligaments of larynx (musculi et ligamenta laryngis);* right side ($^1/_1$).

THE MUSCLES OF THE LARYNX

The **muscles of the larynx** *(musculi laryngis)* are striated; they can be divided into two groups.

1. Muscles responsible for movement of the larynx as a whole.

2. Muscles of the larynx proper which determine movement of its individual cartilages.

The first group includes muscles situated on the anterior surface of the neck, which can be divided into supra- and infrahyoid according to their relation to the hyoid bone. They change the position of the hyoid bone and, consequently, of the larynx which is connected to it by the thyrohyoid membrane.

The second group of muscles, which are situated between the cartilages of the larynx, determines the two main functions of the cartilages: (a) the function of the valvular apparatus which changes the position of the epiglottis in the acts of swallowing and respiration and (b) the function of the vocal apparatus, which mainly changes the position of the thyroid and arytenoid cartilages, as a result of which the relation of the vocal ligaments stretched between them also changes.

The following muscles change the position of the epiglottis.

1. The **aryepiglottic muscle** *(musculus aryepiglotticus)* (Figs 507,

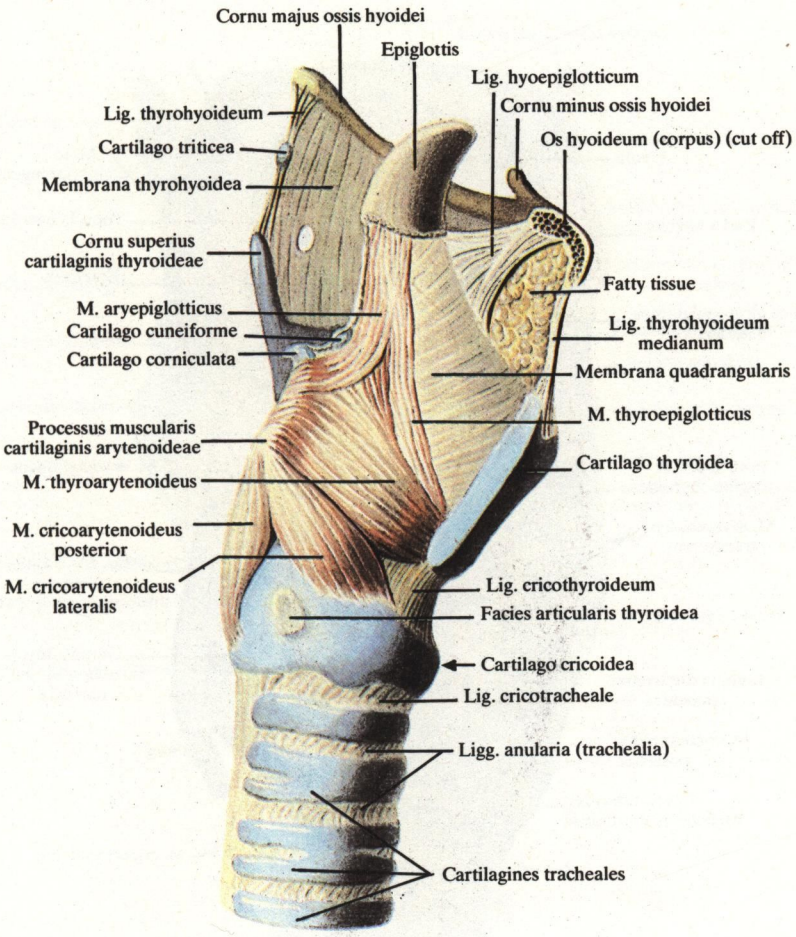

507. *Muscles of larynx (musculi laryngis);* right side ($^1/_1$).

(The right plate of the thyroid cartilage is removed.)

508) is poorly pronounced. It arises from the muscular process of the arytenoid cartilage, extends obliquely, crossing its fellow muscle on the posterior surface of the arytenoid cartilages, and passes to the apex of the contralateral arytenoid cartilage. After that it runs anteriorly and fuses with the lateral borders of the epiglottis.

The muscle is covered by a mucous membrane and forms the **aryepiglottic folds** *(plicae aryepiglotticae)* which bind the inlet of the larynx laterally.

The lower portion of the aryepiglottic muscle between the muscular process and the apex of the contralateral arytenoid cartilage is called the **oblique arytenoid muscle** *(musculus arytenoideus obliquus)*.

On contraction, the aryepiglottic muscle narrows the inlet of the larynx and pulls the epiglottis backwards and downwards and in this way closes the inlet during the act of swallowing.

2. The **thyro-epiglottic muscle** *(musculus thyroepiglotticus)* (Fig. 507) is thin and weak. It arises from the inner surface of the angle of the thyroid cartilage, and runs upwards and to the back to be inserted into the anterior surface of the epiglottis. Its contraction raises the epiglottis and thus opens the inlet of the larynx in breathing and speaking; that is why it is also known as the dilator of the vestibule of the larynx.

A series of muscles performs the function of the vocal apparatus, according to which they can be grouped as follows:

(a) muscles constricting the rima glottidis *(musculi constrictores rimae glottidis)*;

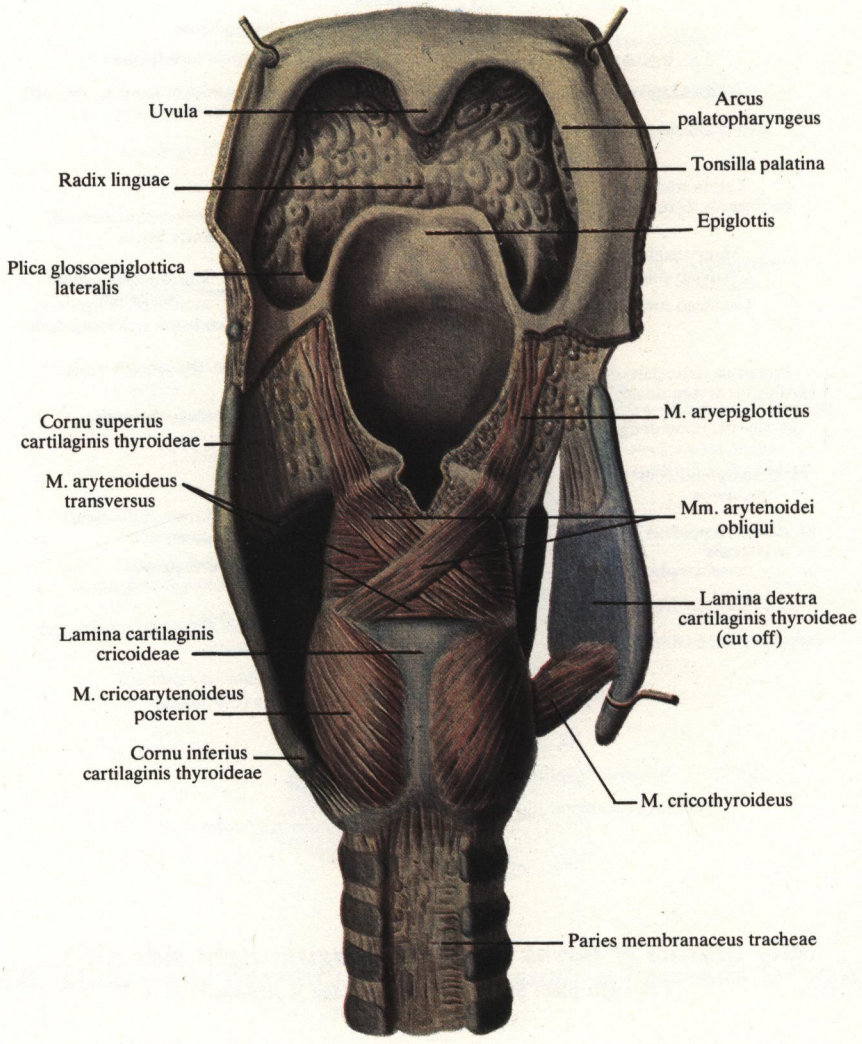

508. *Muscles of larynx (musculi laryngis);* posterior aspect ($^3/_2$).

(The right plate of the thyroid cartilage is cut and reflected.)

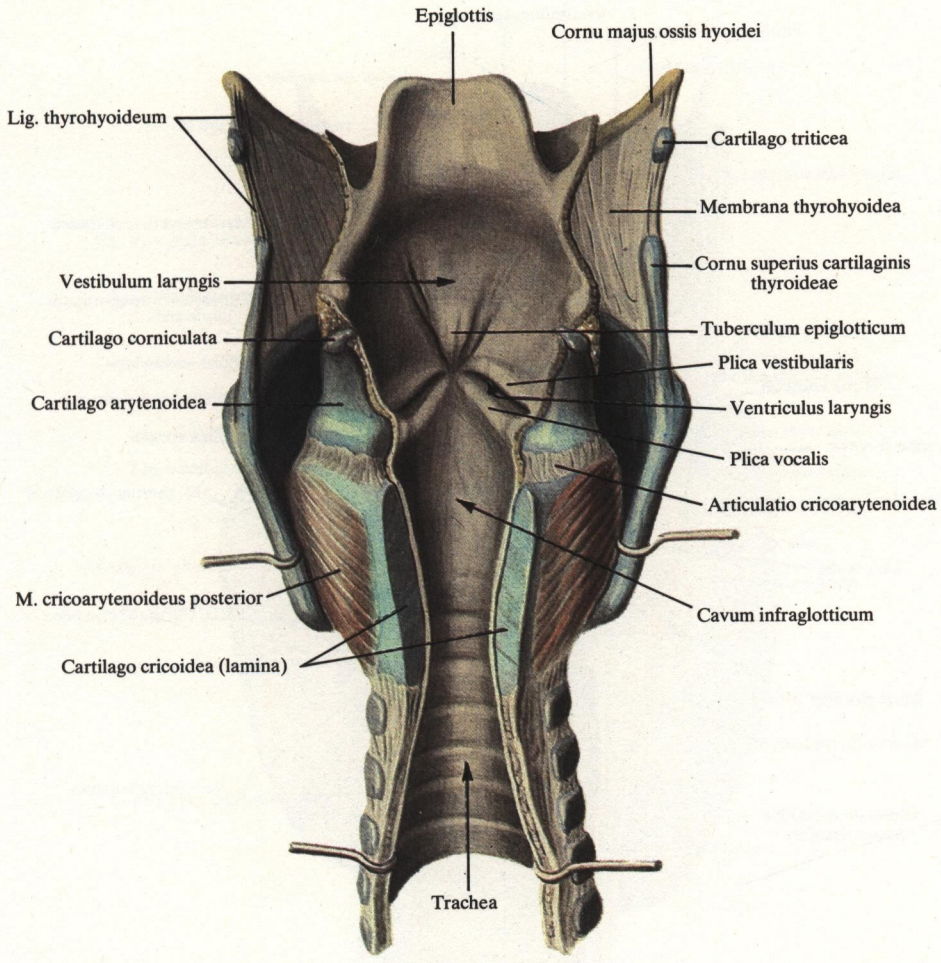

509. *Cavity of larynx (cavum laryngis);* posterior aspect ($^3/_2$).
(The posterior wall of the larynx and trachea is cut.)

(b) muscles dilating the rima glottidis *(musculi dilatatores rimae glottidis)*;

(c) muscles tensing the vocal ligaments;

(d) muscles relaxing the vocal ligaments.

Muscles constricting the rima glottidis. 1. The **lateral cricoarytenoid muscle** *(musculus crico-arytenoideus lateralis)* (Fig. 507) arises from the lateral surface of the cricoid cartilage and runs obliquely upwards and to the back to be inserted into the muscular process of the arytenoid cartilage. The muscle pulls the arytenoid cartilage to the side as the result of which the vocal processes of the arytenoid cartilages, and, consequently also the vocal ligaments attached to them, are brought closer to one another and the rima glottidis becomes narrower.

2. The **transverse arytenoid muscle** *(musculus arytenoideus transversus)* (Fig. 508) is unpaired and weak. It stretches between the posterior surfaces of both arytenoid cartilages. Its contraction brings the arytenoid cartilages closer together and thus narrows the rima glottidis, mainly its posterior part.

3. The **vocalis muscle** *(musculus vocalis)* also contributes to constriction of the rima glottidis (see below).

Muscles dilating the rima glottidis. The paired **posterior cricoarytenoid muscle** *(musculus crico-arytenoideus posterior)* (Figs 507–509) arises from the posterior surface of the cricoid cartilage, runs obliquely upwards and laterally, and is inserted into the muscular process of the arytenoid cartilage. It rotates the arytenoid cartilages in such a way that their vocal processes and, conse-

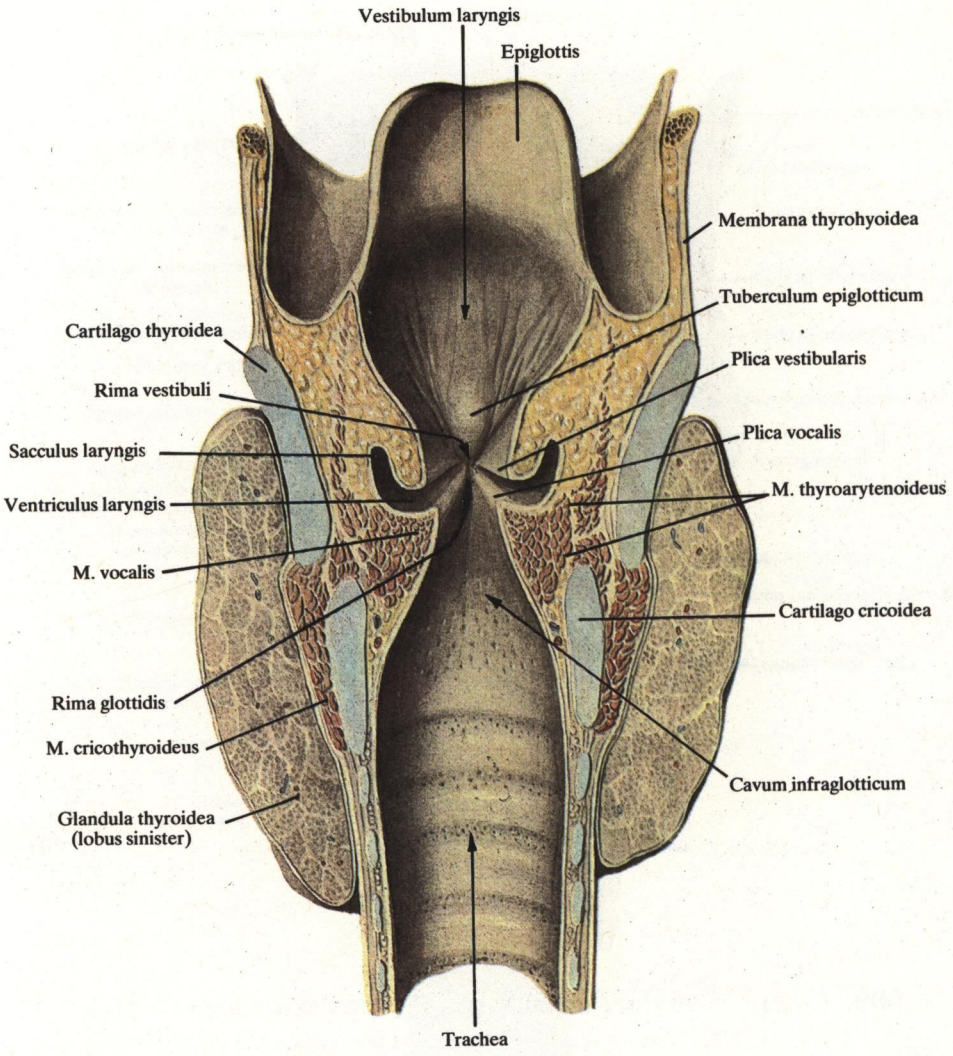

510. *Cavity of larynx (cavum laryngis);* posterior aspect ($^3/_2$).

(Frontal section through middle parts of the vocal ligaments.)

quently the vocal ligaments attached to them, are pulled apart from one another and the rima glottidis becomes wider.

Muscles tensing the vocal ligaments. The paired **crico-thyroid muscle** *(musculus crico-thyroideus)* (Figs 506, 508, 511) lies on the anterolateral surface of the larynx to the sides of the midline. It arises from the arch of the cricoid cartilage, stretches obliquely upwards and laterally, and is inserted into the lower border of the thyroid cartilage for the whole distance to the inferior horn. The muscle has a **straight part** *(pars recta)* which is separated at the inferior thyroid tubercle from the **oblique part** *(pars obliqua)* situated to the back and running almost horizontally. The muscle tilts the thyroid cartilage forwards and thus pulls it further away from the arytenoid cartilage as a result of which the vocal ligaments are tensed.

Muscles relaxing the vocal ligaments. The **thyro-arytenoid muscle** *(musculus thyro-arytenoideus)* lies horizontally in the antero-posterior direction on the inner surface of the thyroid cartilage (Figs 510, 511).

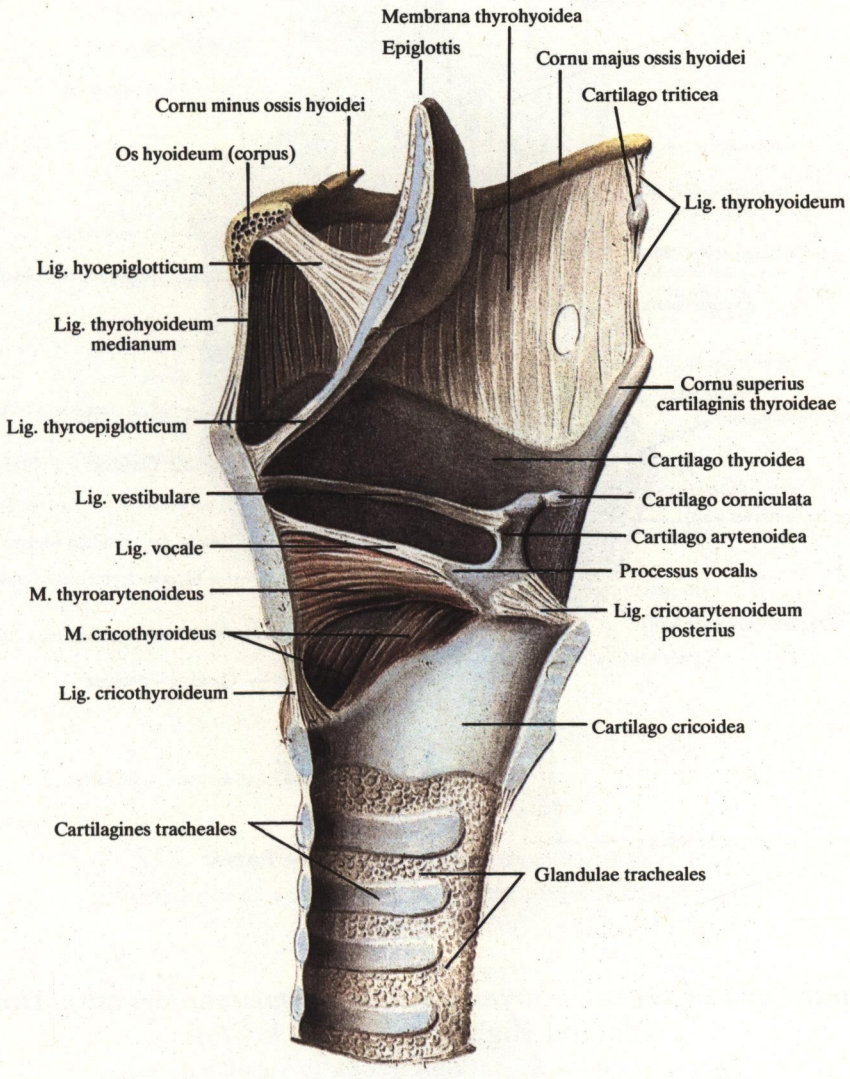

511. *Muscles and ligaments of larynx (musculi et ligamenta laryngis), right side;* inner aspect ($^3/_2$).

(Midsagittal section.)

The lateral part of this muscle arises from the inner surface of the thyroid cartilage to the sides of the midline, extends to the back, and is inserted into the anterolateral surface of the arytenoid cartilage in the region of the crista arcuata and fovea triangularis.

The **vocalis muscle** *(musculus vocalis)* (Fig. 510) lies medially of the thyro-arytenoid muscle. It is a trihedral muscle projecting into the lumen of the larynx and lies within the substance of the vocal fold *(plica vocalis)*. It arises from the inner surface of the thyroid cartilage close to the angle and stretches to the back to be inserted into the vocal process and the fovea oblonga of the arytenoid cartilage.

Contraction of the thyro-arytenoid muscle as a whole relaxes the tensed vocal ligaments and partly narrows the rima glottidis. Within the vestibular fold is a poorly developed muscle stretching from the inner surface of the thyroid cartilage to the arytenoid cartilage. Its contraction alters the tension of the vestibular fold.

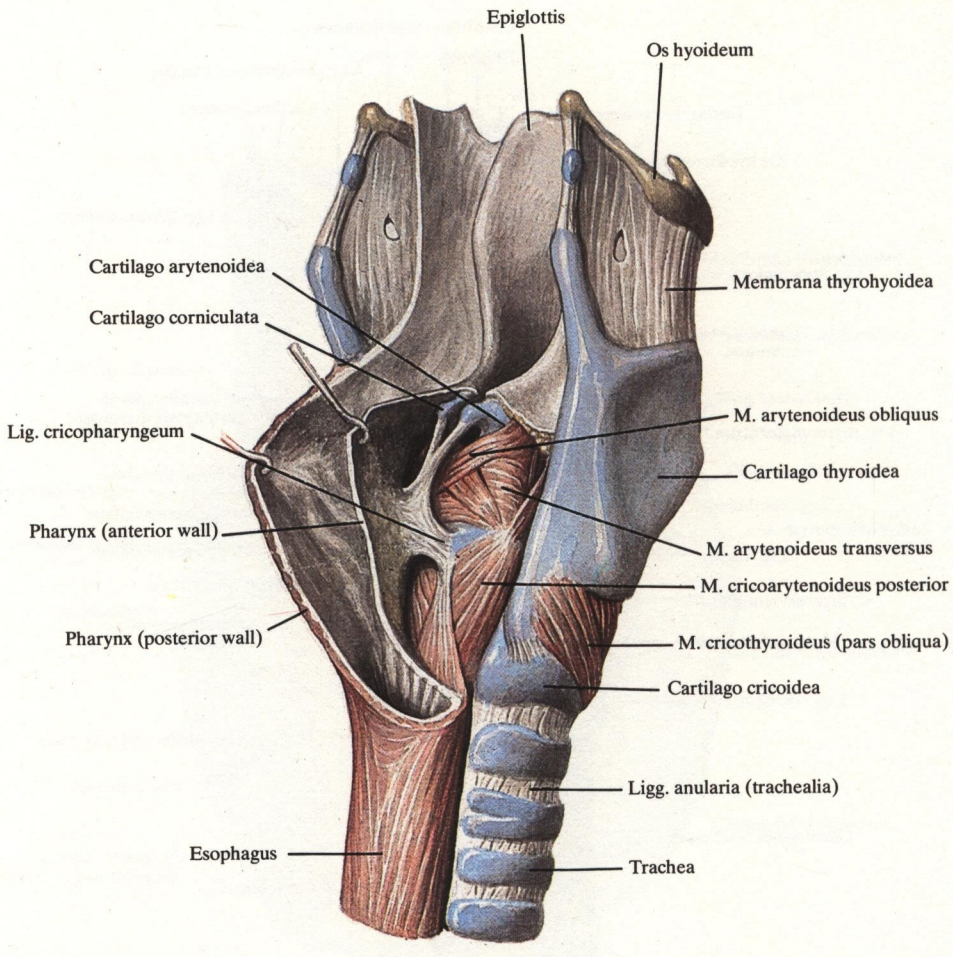

512. *Muscles and ligaments of larynx (musculi et ligamenta laryngis);* from right side and slightly to the back ($^5/_4$).

(The cavity of the larynx is opened, its walls are pulled to the back.)

THE MUCOUS COAT OF THE LARYNX

The **mucous coat (membrane) of the larynx** *(tunica mucosa laryngis)* is joined to the cartilages by means of the **elastic membrane of the larynx** *(membrana fibroelastica laryngis)* (Fig. 513) which is the **submucous coat** *(tela submucosa)* consisting of connective tissue with a rich admixture of elastic fibres. Two parts are distinguished in this elastic membrane: the **quadrangular membrane** *(membrana quadrangularis)* (Fig. 513) lying in the anterosuperior part of the larynx, and the **cricovocal membrane** *(conus elasticus)* (Figs 513, 514) situated in the lower part.

The cricovocal membrane is a continuation of the cricothyroid ligament, and its free upper part takes part in the formation of the **vocal ligament** *(ligamentum vocale)*. The lower border of the quadrangular membrane contributes to the formation of the **vestibular ligament** *(ligamentum vestibulare)*.

The mucous coat of the larynx is at places loosely connected with the cartilages, particularly in the region of the aryepiglottic fold *(plica aryepiglottica)* (Fig. 515) and in the region of the free border of the vocal ligament.

The mucous membrane covering the vestibular ligament forms the upper pair of the **vestibular folds** *(plicae vestibulares)* (Figs 494 B; 495, 509, 510). The mucous membrane covering the free upper border of the conus elasticus, the vocal ligament, and

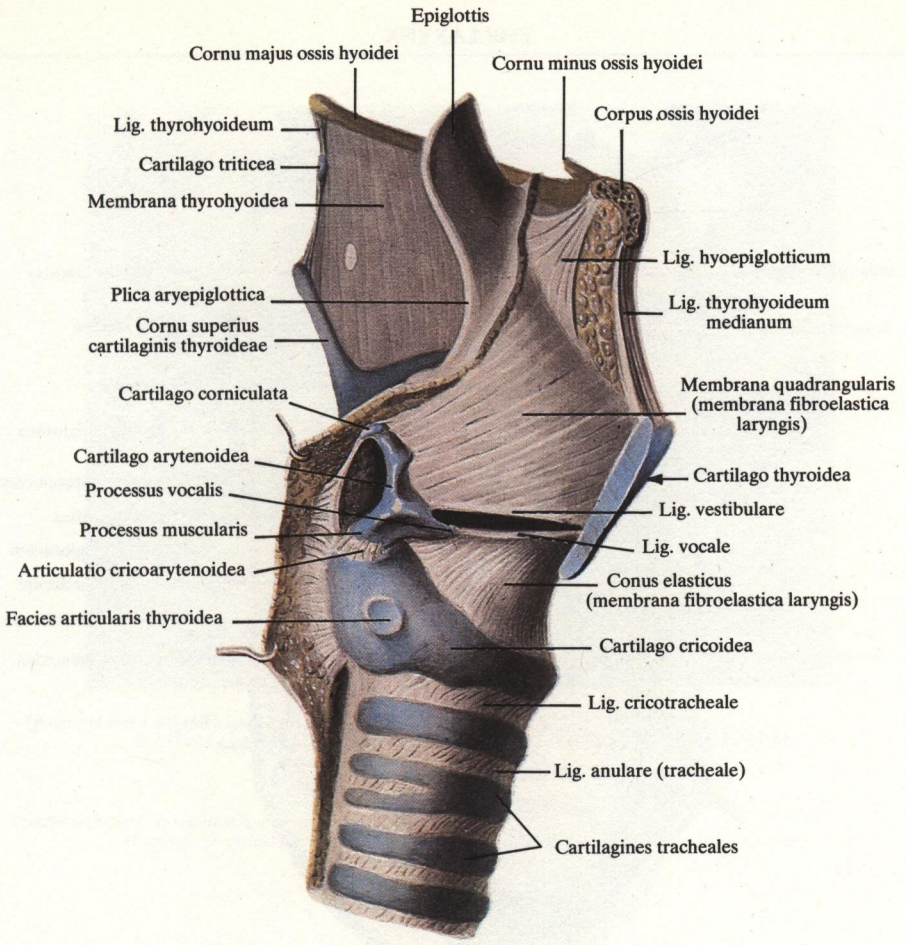

513. *Cricovocal membrane (conus elasticus) and quadrangular membrane (membrana quadrangularis);* from right side ($^5/_4$).

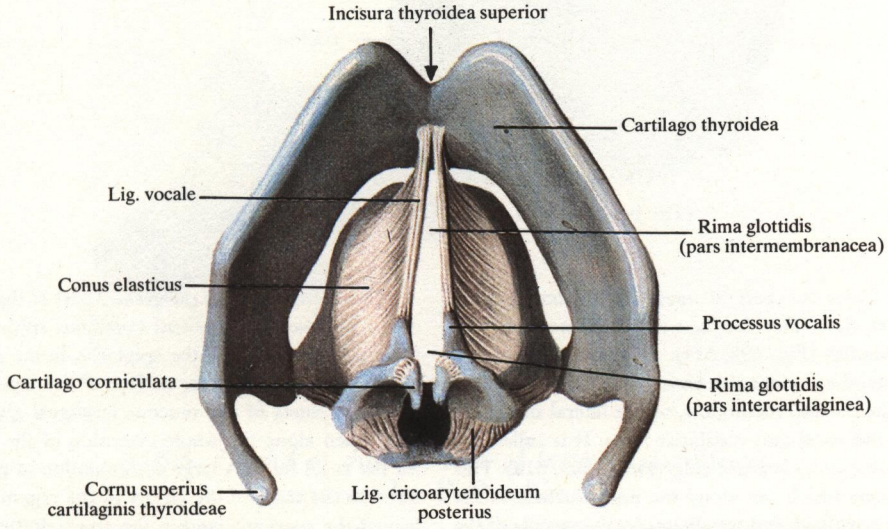

514. *Cricovocal membrane (conus elasticus) and vocal ligaments (ligamenta vocalia);* superior aspect ($^3/_2$).

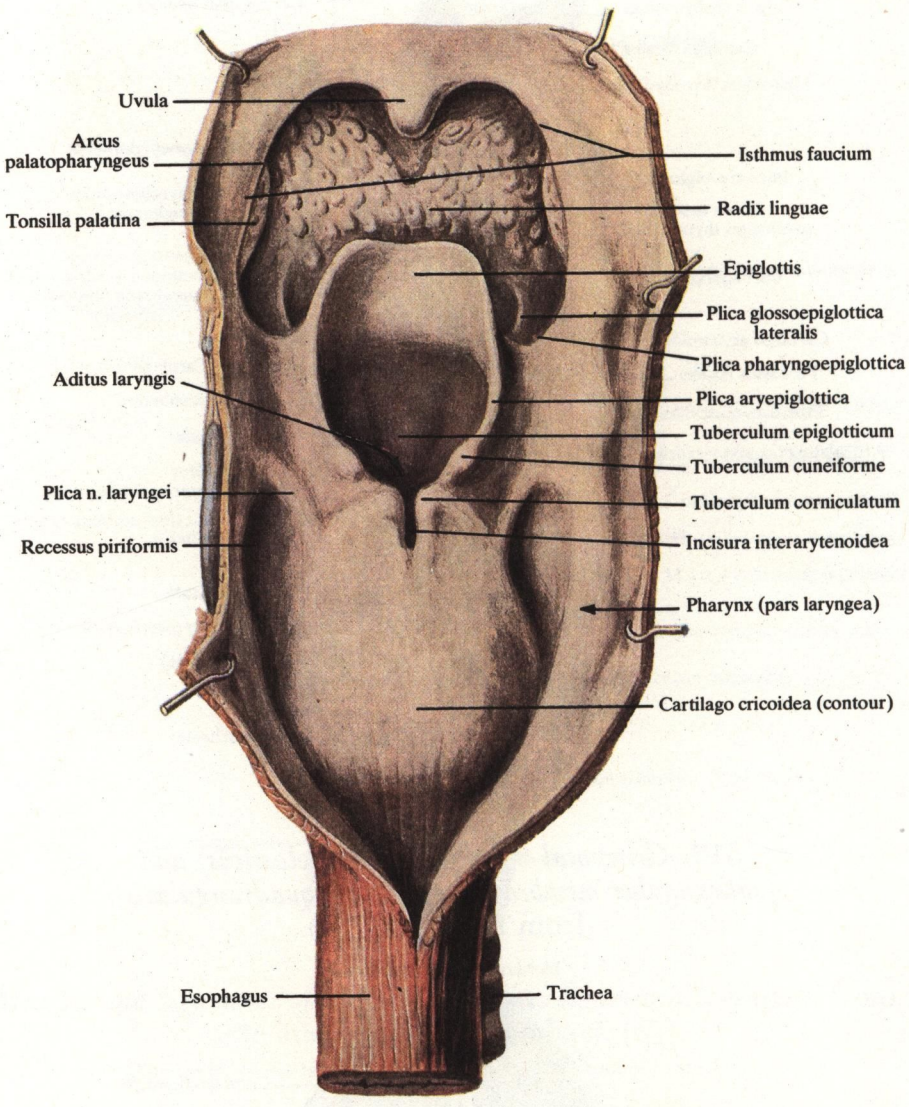

515. ***Larynx***; posterior aspect (1/1).
(The posterior wall of the larynx is cut and reflected.)

the vocalis muscle forms the pair of **vocal folds** *(plicae vocales)* (Figs 494 B; 495, 509, 510). The cleft between the two vocal folds is called the **rima glottidis** (Figs 495, 514).

A depression extending under the base of the vestibular ligament is formed on the mucous membrane, on the lateral surface of the larynx between the vocal and vestibular folds. It is called the **sinus of the larynx** *(ventriculus laryngis)* (Figs 494 A, 509, 510). This is a small paired recess which lies along the inner surface of the lamina of the thyroid cartilage and terminates by the **saccule of the larynx** *(sacculus laryngis)* (Fig. 510).

The mucous coat of the greater part of the larynx is covered by ciliated epithelium; stratified squamous epithelium occurs only on the posterior surface of the epiglottis, in the region of the vocal ligament, and on the inner surface of the arytenoid cartilage.

Many ducts of the mucous **laryngeal glands** *(glandulae laryngeae)* open along the whole extension of the mucous coat, except for the vocal folds. A large accumulation of glands is also encountered in the sinus of the larynx in the region of the posterior surface of the epiglottis, and in the aryepiglottic and vestibular folds (Figs 516 A, 516 B).

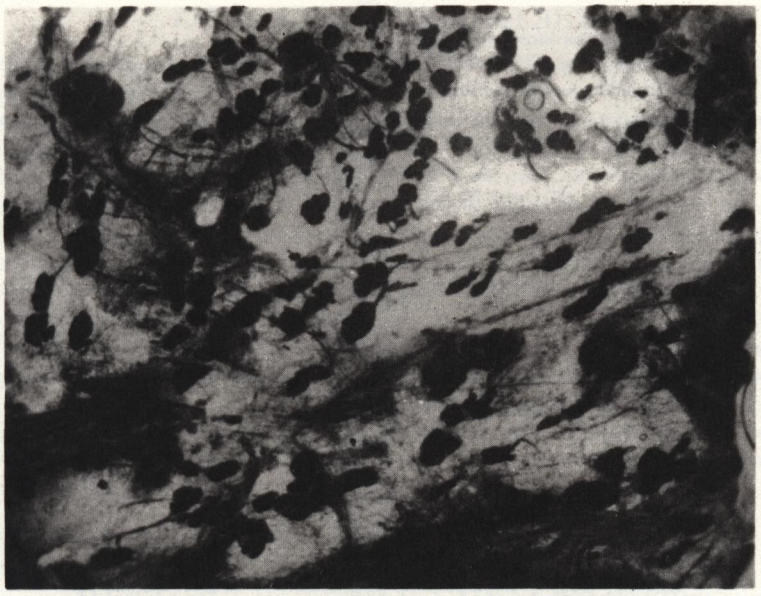

516A. *Glands of mucous coat of larynx* (specimen prepared by P. Ruzhinsky.) (Photomicrograph.)

(Group of glands from a totally stained mucous coat of the sinus of the larynx.)

516B. *Gland of mucous coat of larynx* (specimen prepared by P. Ruzhinsky).

(Gland isolated from a totally stained mucous coat of the infraglottic cavity.)

THE CAVITY OF THE LARYNX

The **cavity of the larynx** *(cavum laryngis)* (Figs 494 B; 509, 510) is shaped like an hourglass. The upper, wider part is the **vestibule of the larynx** *(vestibulum laryngis)* which stretches from the **inlet of the larynx** *(aditus laryngis)* to the level of the vestibular folds *(plicae vestibulares)*. The inlet is bounded in front by the posterior surface of the epiglottis, behind by the apices of the arytenoid cartilages, and laterally by the aryepiglottic folds *(plicae aryepiglotticae)*. A **piriform fossa** *(recessus piriformis)* is situated on both sides between the aryepiglottic folds and the inner surface of the thyroid cartilage (Fig. 515) (see *The Pharynx*).

The middle, narrower part of the larynx is the vocal apparatus proper and is called the **glottis**. It is bounded above by the vestibular folds and below by the vocal folds and has the shape of a sagittal opening bounded laterally by the two pairs of the mentioned folds. The opening between the vestibular folds is called the **rima vestibuli**, that between the vocal folds is the **rima glottidis**. Two parts are distinguished in the rima glottidis: (1) the **intermembranous part** *(pars intermembranacea)* situated between the free borders of the vocal folds and (2) the **intercartilaginous part** *(pars intercartilaginea)*, or respiratory part, which is the wider, posterior segment of the rima glottidis extending into the space between the arytenoid cartilages.

That part of the larynx which is below the vocal folds is called the **infraglottic cavity** *(cavum infraglotticum)*; it widens conically downwards to be continuous with the cavity of the trachea.

Innervation: the superior laryngeal nerve *(nervus laryngeus superior)*, the laryngeal branches of the vagus nerve *(nervus laryngeus inferior)*, rami sympathici.

Blood supply: the superior and inferior laryngeal arteries (*arteriae laryngeae superior* et *inferior*).

THE TRACHEA AND THE BRONCHI

On the level of the sixth-seventh servical vertrebrae the larynx is continuous with the **trachea** (Figs 517–520, 523); this level is lower in males and higher in females. The trachea begins in the lower part of the neck where it is called the cervical part and then passes through the inlet of the thorax *(apertura thoracis superior)* into the cavity of the thorax and is now called the thoracic part. Descending, it occupies a median position being in front of the oesophagus and behind the large vessels in the cavity of the thorax. Its length varies from 9 to 15 cm and its breadth from 1.5 to 2.7 cm.

At the level of the fourth thoracic vertebra the trachea divides into the **right** and **left bronchi** (*bronchi principales dexter* et *sinister*). The place of the division is called the **bifurcation of the trachea** *(bifurcatio tracheae)*. Inside it has a keel-like projection into the trachea which is known as the **carina of the trachea** *(carina tracheae)* (Fig. 519).

The bronchi diverge asymmetrically: the right bronchus is shorter (3 cm) but wider, and arises from the trachea at an obtuse angle (the azygos vein curves over it); the left bronchus is longer (4–5 cm), narrower, and forms an almost right angle with the trachea (the aorta passes over it).

The framework of the trachea and right and left bronchi is formed by incomplete rings of cartilages *(cartilagines tracheales)*; their ends are united by means of a connective-tissue membrane forming the posterior wall of the trachea and right and left bronchi and called the **membranous wall** *(paries membranaceus)*. The trachea is formed of 16–20 cartilages, the right bronchus–of 6—8, and the left bronchus of 9–12 cartilages. The cartilages are joined to one another by means of **annular ligaments** *(ligamenta anularia)* which are continuous posteriorly with the membranous wall of the trachea and bronchi. The membranous wall also contains smooth muscle fibres which run longitudinally and transversely to form the **tracheales muscles** *(musculi tracheales)*.

The inner surface of the trachea and bronchi is lined with the **mucous coat (membrane)** *(tunica mucosa)* which is connected to the cartilages rather loosely by the **submucous coat** *(tela submucosa)*.

The mucous coat of the trachea is devoid of folds and is covered, just like that of the larynx, by stratified ciliated epithelium containing many **tracheal glands** *(glandulae tracheales)* (Fig. 520); the mucous membrane of the bronchi contains **bronchial glands** *(glandulae bronchiales)* (Fig. 527). Most of the tracheal and bronchial glands are embedded in the submucous coat in the region of the intercartilaginous spaces and the membranous wall, while a lesser number is situated behind the cartilages.

Each bronchus enters the corresponding lung in which it gives off branches to form the bronchial tree.

The right bronchus gives off three branches, one of which passes above and the other two below the artery. The left bronchus gives rise to two branches which are situated below the artery.

Each branch supplies air to the lobes of the lungs. In each lung the bronchi divide further on, their branches reduce in diameter and are continuous with small bronchi containing neither cartilages nor glands. Small branchings about 1 mm in diameter are called **lobular bronchi** *(bronchi lobulares)*, which give off 12 to 18 end bronchioles.

The end bronchioles divide into **respiratory**, or **terminal bronchioles** *(bronchioli respiratorii)*. These terminal bronchioles transmit air to tiny areas of the lung which are called acini (L *grape*) (Fig. 526).

In the acini the terminal bronchioles branch out, become wider and give rise to 2–9 **alveolar ducts** *(ductuli alveolares)* whose wall bulges out to form the **alveoli of the lungs** *(alveoli pulmonis)*.

The total number of alveoli in each lung comes to hundreds millions; the total area of their respiratory surface measures tens of square metres.

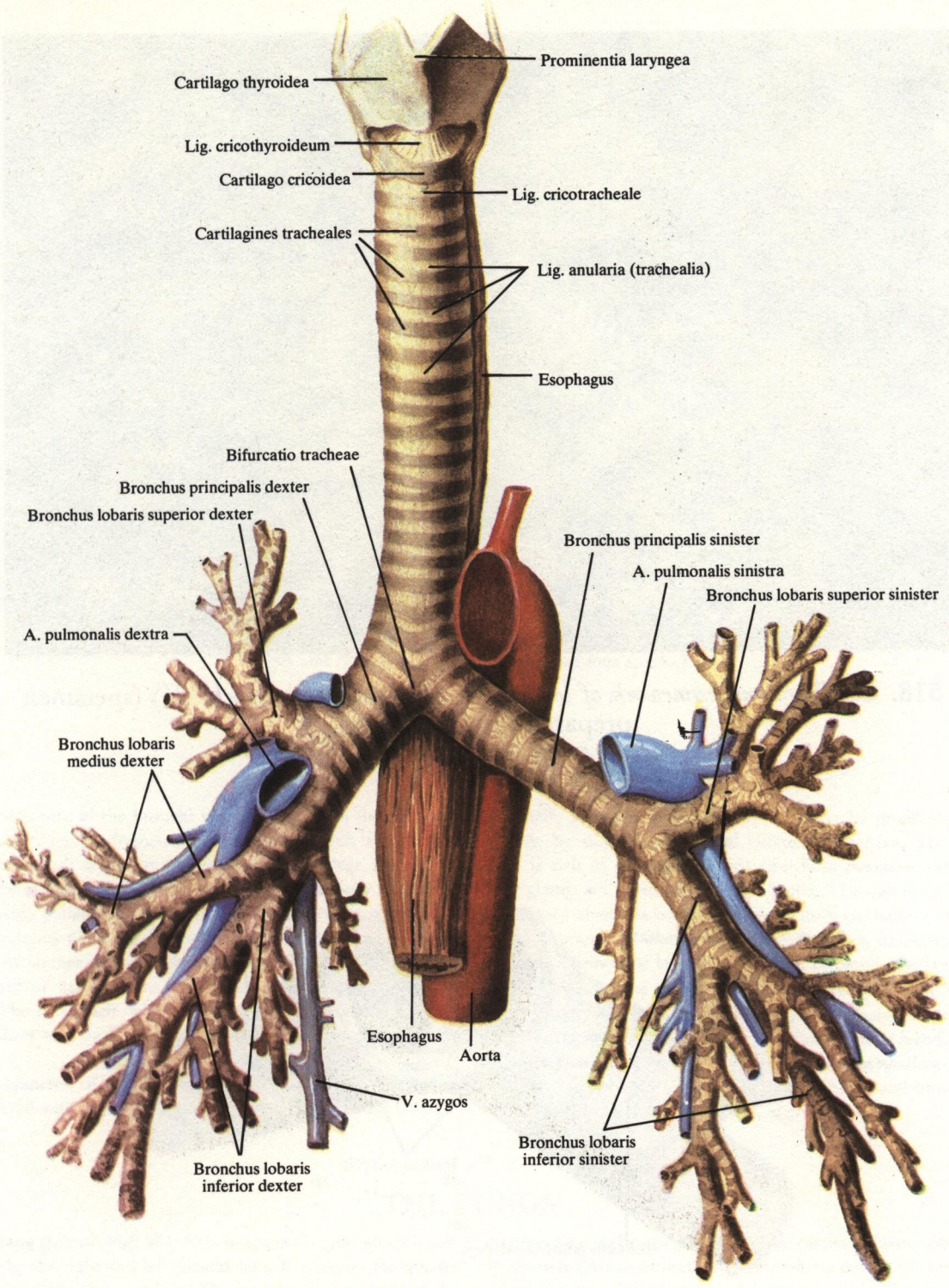

517. *Trachea and bronchi*; anterior aspect (¾).

518. *Cartilaginous framework of lower parts of trachea and bronchi* (1/1) (specimen prepared by K. Filatova).

(Totally stained specimen.)

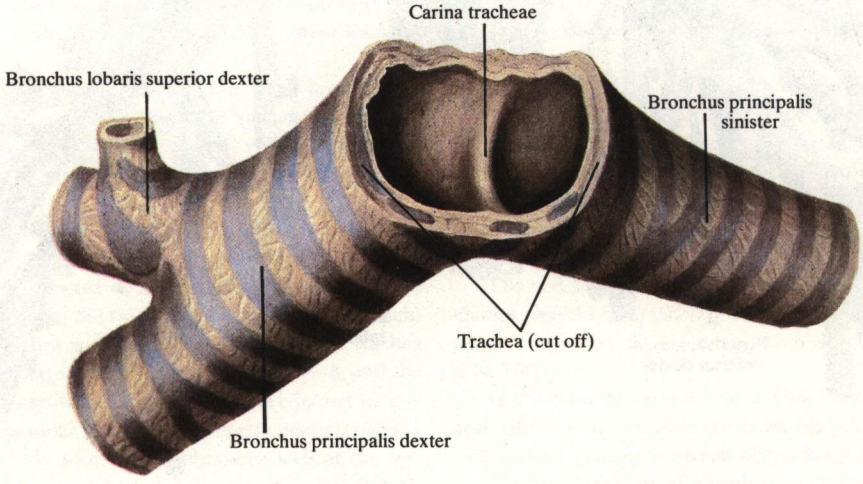

519. *Bifurcation of trachea (bifurcatio tracheae);* superior aspect (3/2).

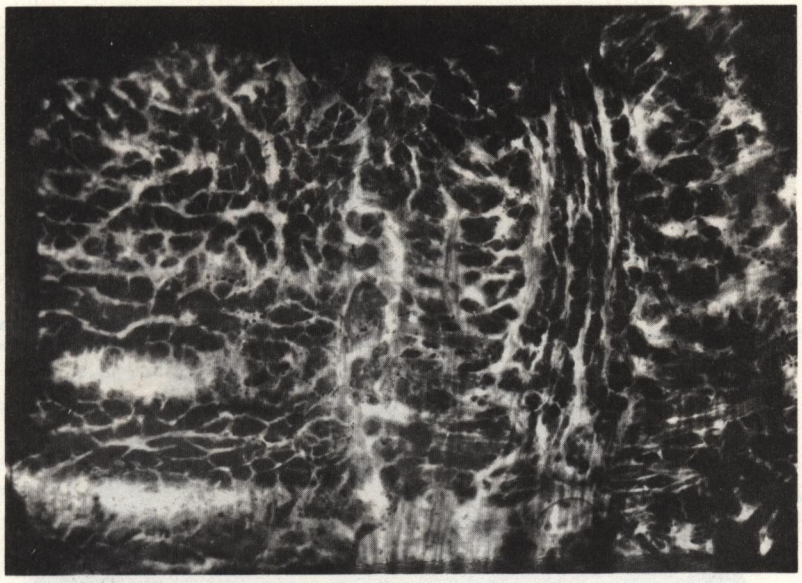

520. *Glands of trachea* (specimen prepared by Ya. Sinelnikov). (Photomicrograph.)

(Group of glands from a totally stained wall of an intact trachea; region of membranous wall and cartilaginous and intercartilaginous spaces.)

The structure of the bronchi walls changes with their branching. The cartilaginous framework of the right and left bronchi constitutes two-thirds of the circumference on the average, the walls of smaller bronchial branches, in contrast, contain only very small cartilaginous patches of various shape. With the gradual decrease of cartilaginous tissue in the wall of the bronchial branches, the amount of connective tissue in them increases. The bronchioles are devoid of cartilaginous tissue but contain smooth circular muscle fibres in their wall. The wall of an alveolus contains elastic fibres and has a rich network of blood capillaries on its surface.

The branches of the bronchial tree are lined with a mucous coat covered with stratified ciliated columnar epithelium which is gradually replaced in the smaller branches by double-layer and, finally, by single-layer cubical ciliated epithelium. The mucous coat is rich in **bronchial glands** *(glandulae bronchiales)* (Fig. 527). The glands are absent in the bronchioles. The wall of the alveolar ducts and alveoli is covered by respiratory epithelium which has the appearance of fine anucleate or, at places, nuclei-containing laminae surrounded by a thick network of blood capillaries.

Innervation: the recurrent laryngeal nerve (laryngeal branches of the vagus nerve) *(nervus laryngeus recurrens, nervus laryngeus inferior)*, pulmonary branches of the vagus nerve (*rami bronchiales anteriores* et *posteriores*), sympathetic trunk *(truncus sympathicus)*.

Blood supply: tracheal, mediastinal branches and bronchial arteries *(rami tracheales, mediastinales, et bronchiales)*.

THE LUNGS

The **lung** *(pulmo)* (Figs 521–525) is a paired organ which is surrounded by the right and left pleural sacs. It occupies the greater part of the cavity of the thorax. The regions of the cavity of the thorax containing the right and left lungs and surrounded by the cavities of the pleura are known as the **pleuropulmonary regions** *(regiones pleuropulmonales)*. The parietal pleura is fused with the **endothoracic fascia** *(fascia endothoracica)* whose part at the level of the costal pleura is the **suprapleural membrane** *(membrana suprapleuralis)*, while the part at the level of the diaphragmatic pleura is called the **phrenicopleural fascia** *(fascia phrenicopleuralis)*.

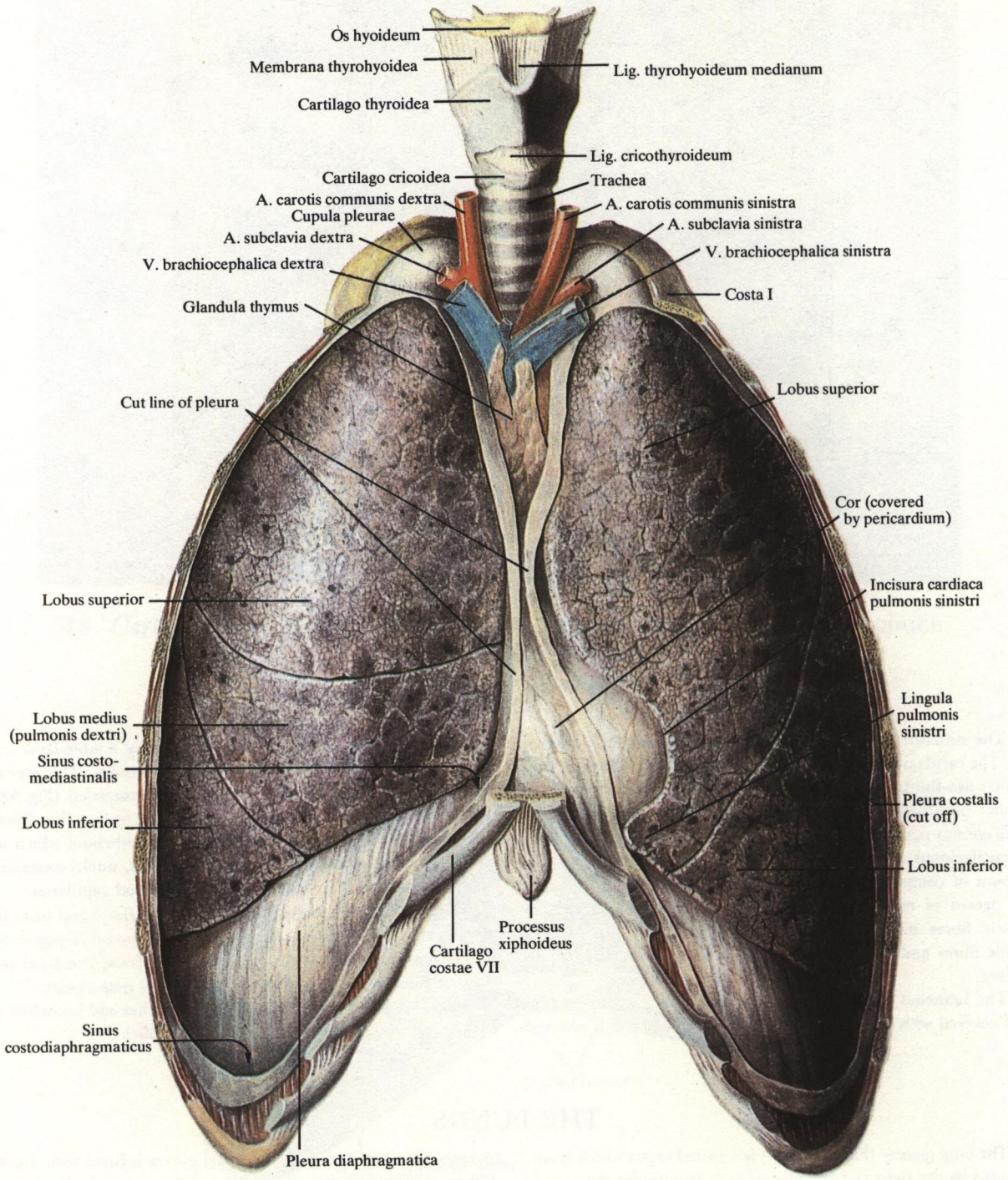

521. *Lungs (pulmones);* anterior aspect (2/5).

(The anterolateral parts of the thoracic wall are removed.)

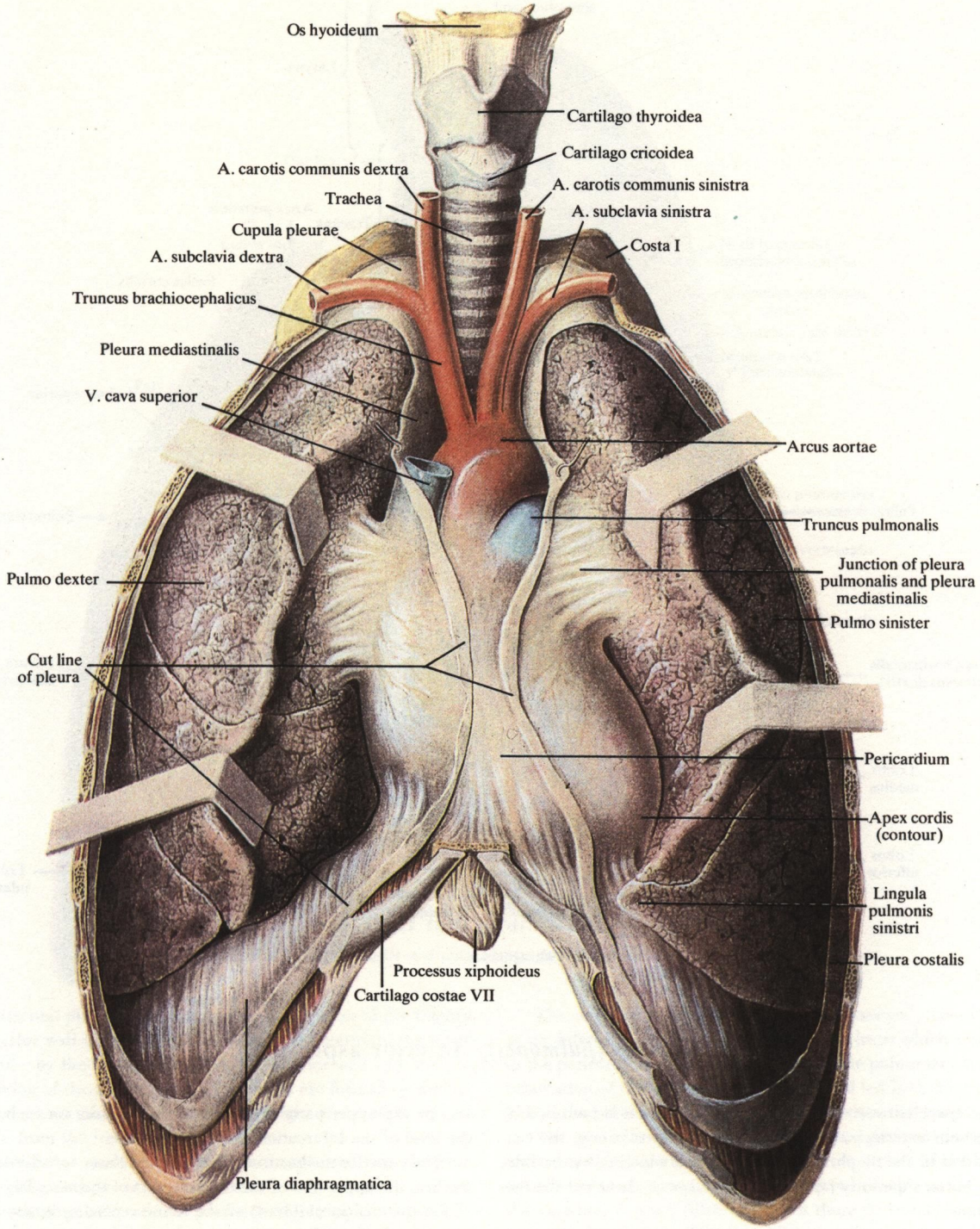

522. *Lungs (pulmones);* anterior aspect (⅖).

(The anterior borders of the lungs are pulled aside; the medial surface is visible.)

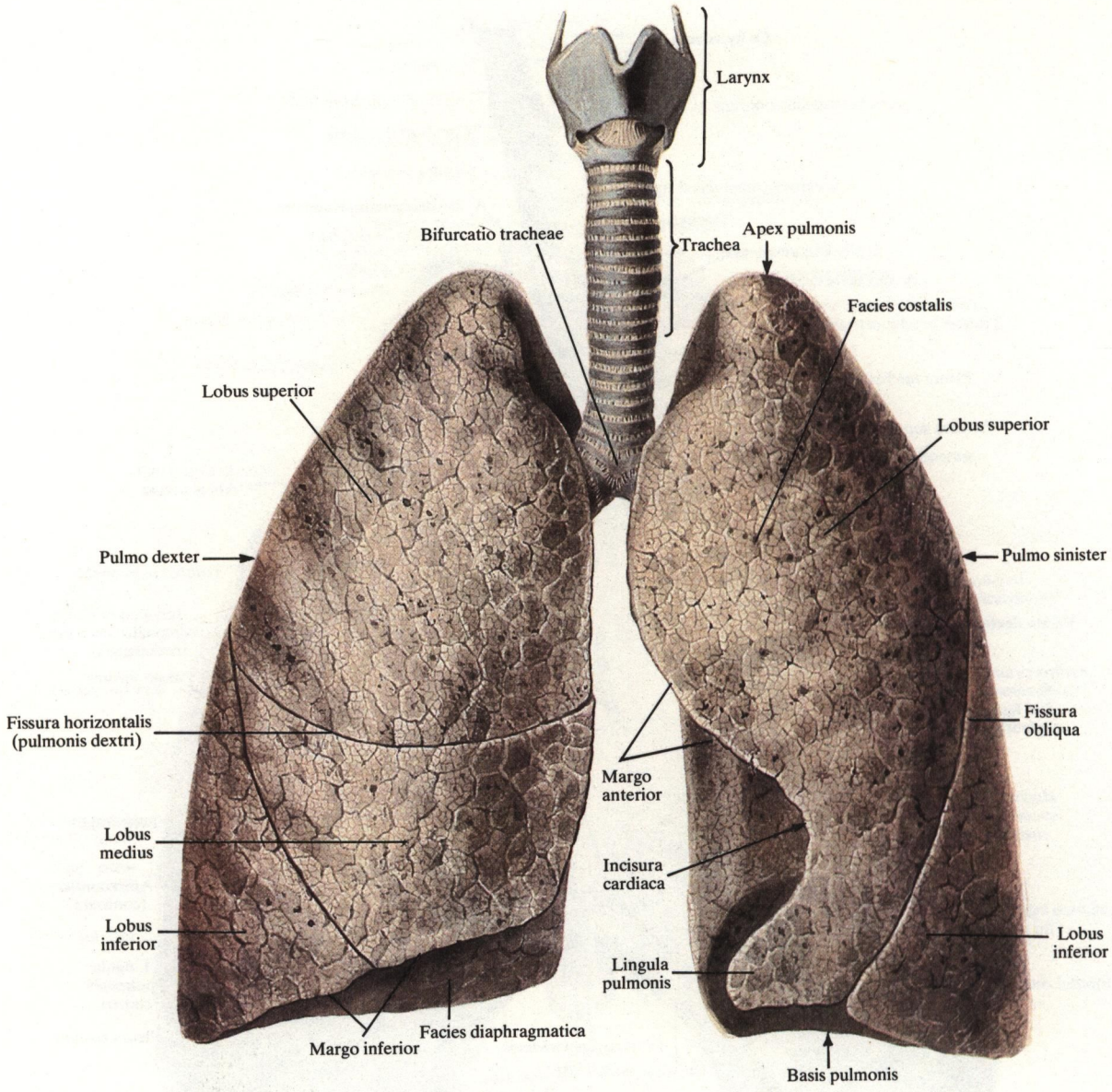

523. *Lungs (pulmones);* anterior aspect (2/5).

The space between the two pleural sacs which is bounded by the sternum anteriorly, the vertebral column posteriorly, the central tendon of the diaphragm inferiorly, and which faces the inlet of the thorax superiorly *(apertura thoracis superior)* is called the **mediastinum.**

The mediastinum is conventionally classified into the superior and inferior mediastina.

The **superior mediastinum** *(mediastinum superius)* is bounded by the manubrium sterni anteriorly, the vertebral column posteriorly and by the upper parts of the mediastinal pleura on each side to the level of the bifurcation of the trachea.

The superior mediastinum contains the lower two-thirds of the trachea, the upper half of the thoracic part of the oesophagus, part of the thymus (in children) or the tissue replacing it, the arch of the aorta, both brachiocephalic trunks and the greater part of the superior vena cava, the upper part of the thoracic lymphatic duct, lymph glands, and part of the vagus and phrenic nerves.

The **inferior mediastinum** *(mediastinum inferius)* begins below

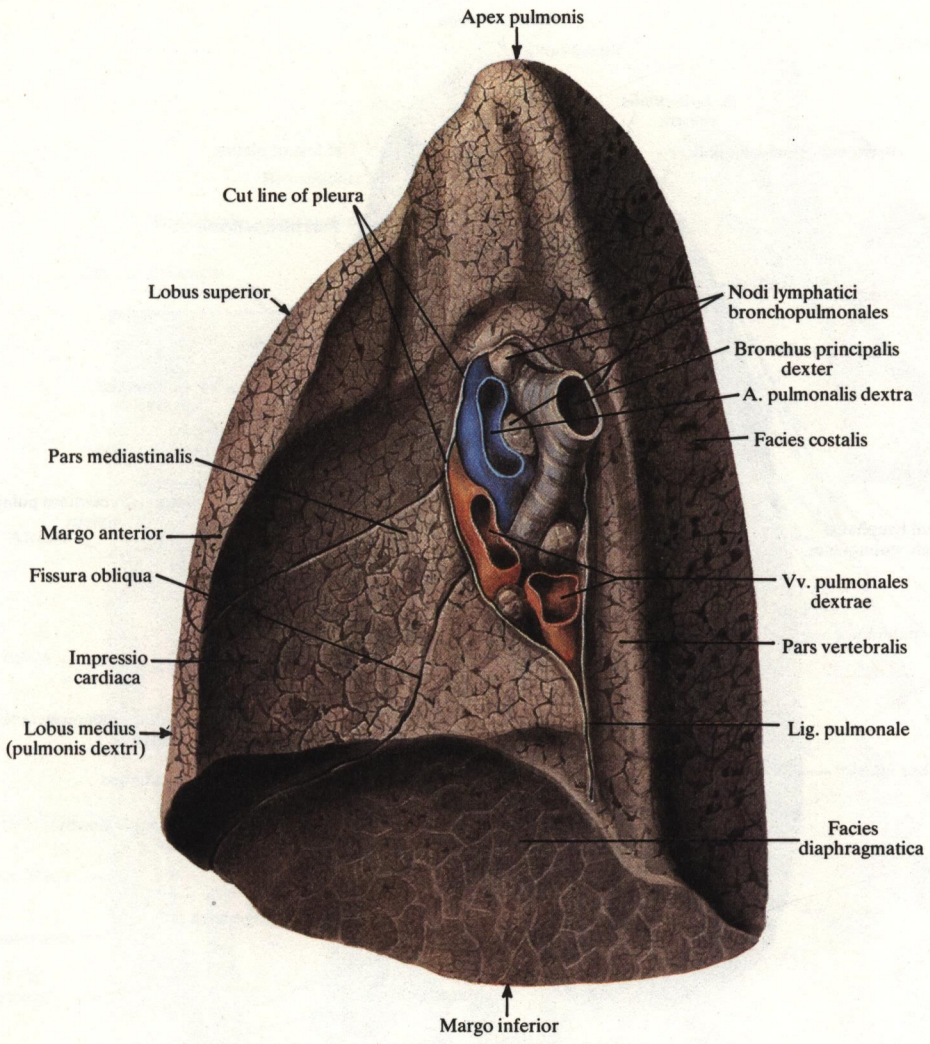

524. *Right lung (pulmo dexter)* (½).

[Medial surface *(facies medialis)*. Hilum of the lung *(hilus pulmonis)*.]

the horizontal plane drawn through the bifurcation of the trachea. Its anterior wall is formed by the body of the sternum, the posterior wall—by the vertebral column, the inferior wall—by the central tendon of the diaphragm, and the sides are formed by the mediastinal pleura of the lungs below the origin of the right and left bronchi from the trachea.

The inferior mediastinum is in turn separated into the anterior, middle, and posterior mediastina.

The **anterior mediastinum** *(mediastinum anterius)* is situated between the sternum and the anterior surface of the pericardium. It is a narrow fissure whose shape resembles an isosceles triangle with its base directed downwards. It contains solitary prepericardial lymph glands and branches of the internal mammary arteries.

The **middle mediastinum** *(mediastinum medium)* occupies most of the inferior mediastinum. It contains the heart which is invested in the pericardium, the pulmonary trunk, the pulmonary veins, the bifurcation of the trachea with the right and left bronchi, the lower half of the phrenic nerve, and the lateral pericardial lymph glands.

The **posterior mediastinum** *(mediastinum posterius)* is bounded anteriorly by the pericardium and posterior surface of the bifurcation of the trachea and the right and left bronchi, posteriorly by the vertebral column (fifth to twelfth thoracic vertebrae), and on both sides by the vertebral part of the mediastinal pleura.

The posterior mediastinum contains the lower half of the thoracic part of the oesophagus, the thoracic aorta, the inferior vena cava, the vena azygos and the inferior vena hemiazygos, the lower

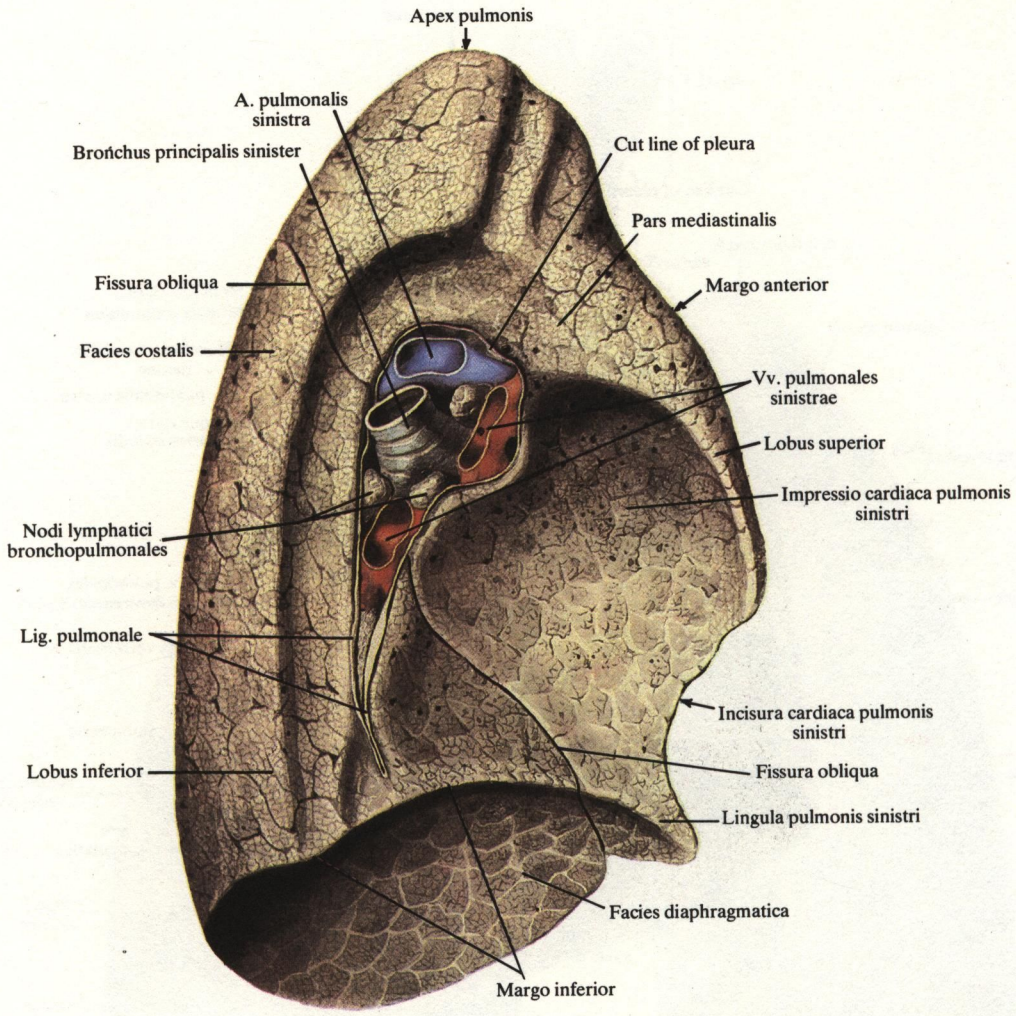

525. ***Left lung (pulmo sinister)*** **(½).**

[Medial surface *(facies medialis)*. Hilum of the lung *(hilus pulmonis)*.]

part of the thoracic duct, the vagus nerves, and lymph glands (intercostal, posterior mediastinal, superior phrenic, prevertebral, inferior tracheobronchial, etc.).

The right and left lungs have the shape of a truncated cone; the **apex of the lung** *(apex pulmonis)* is directed upwards into the supraclavicular fossa; the **base of the lung** *(basis pulmonis)* rests on the diaphragm. The right lung is wider but slightly shorter than the left lung. The left lung bears in the lower part of its anterior border a **cardiac notch of the left lung** *(incisura cardiaca pulmonis sinistri)* (Figs 523, 525) into which the heart is fitted.

The lung consists of **lobes** *(lobi)*; the right lung has three and the left has two lobes. In accordance with this, the left lung has a single deep **oblique fissure** *(fissura obliqua)* which divides it into the **upper** and **lower lobes** (*lobus superior* et *lobus inferior*). The right lung has two interlobar fissures; the upper one is called the **horizontal fissure of the right lung** *(fissura horizontalis pulmonis dextri)*. These fissures divide the lung into three lobes, **upper, middle,** and **lower** (*lobus superior, lobus medius* et *lobus inferior*). The fissure between the lobes of the left lung is projected onto the thoracic cage as a line connecting the spinous process of the third thoracic vertebra with the anterior end of the bony part of the sixth rib (Figs 530, 532, 533). The fissures of the right lung are projected on the thoracic cage as follows: the horizontal fissure, which is the boundary between the upper and middle lobes, corresponds to the position of the fourth rib from the axillary line *(linea axillaris)* to the sternum. The lower fissure marks the boundary between the

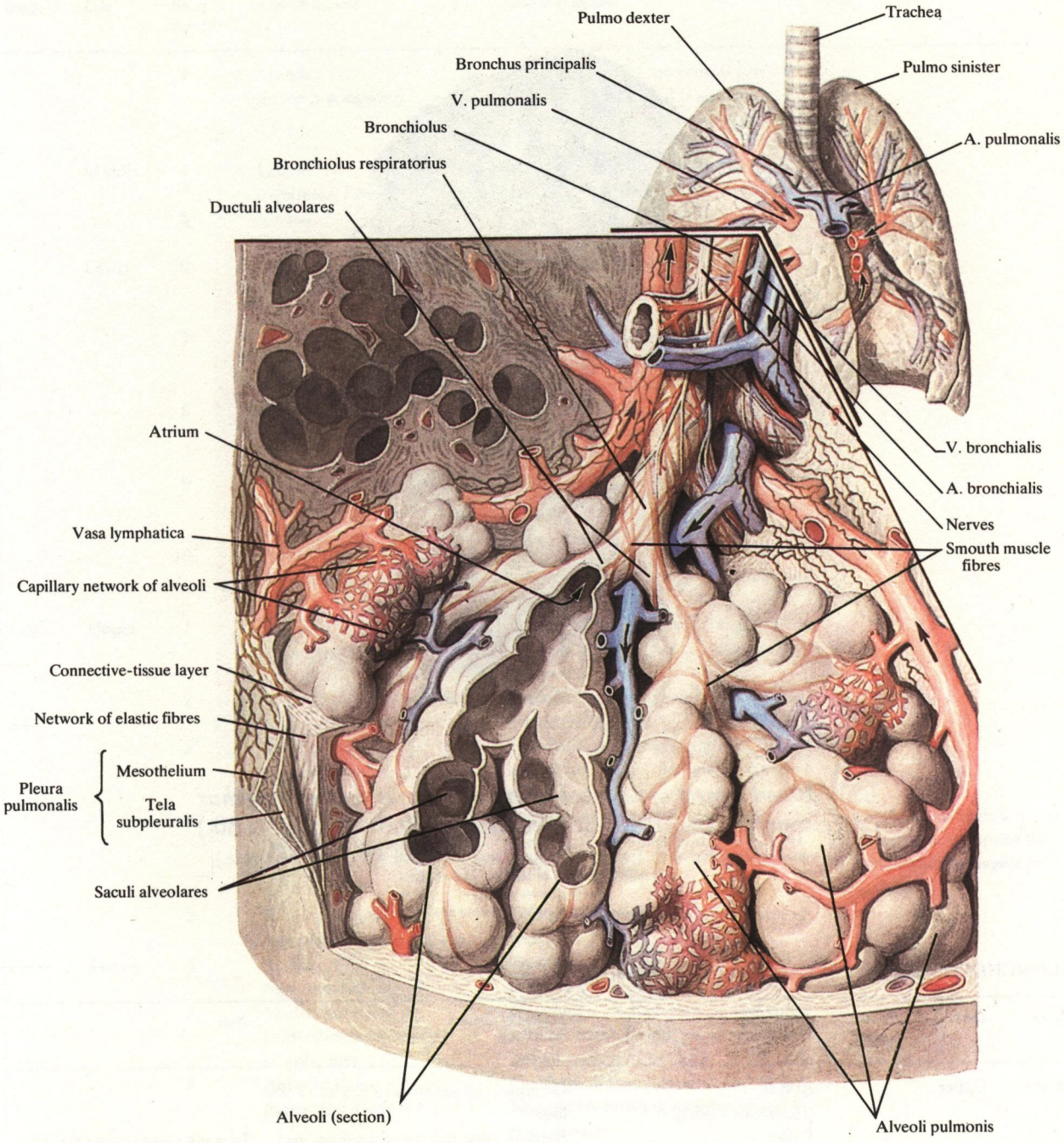

526. *Acinus of lung* (represented schematically).

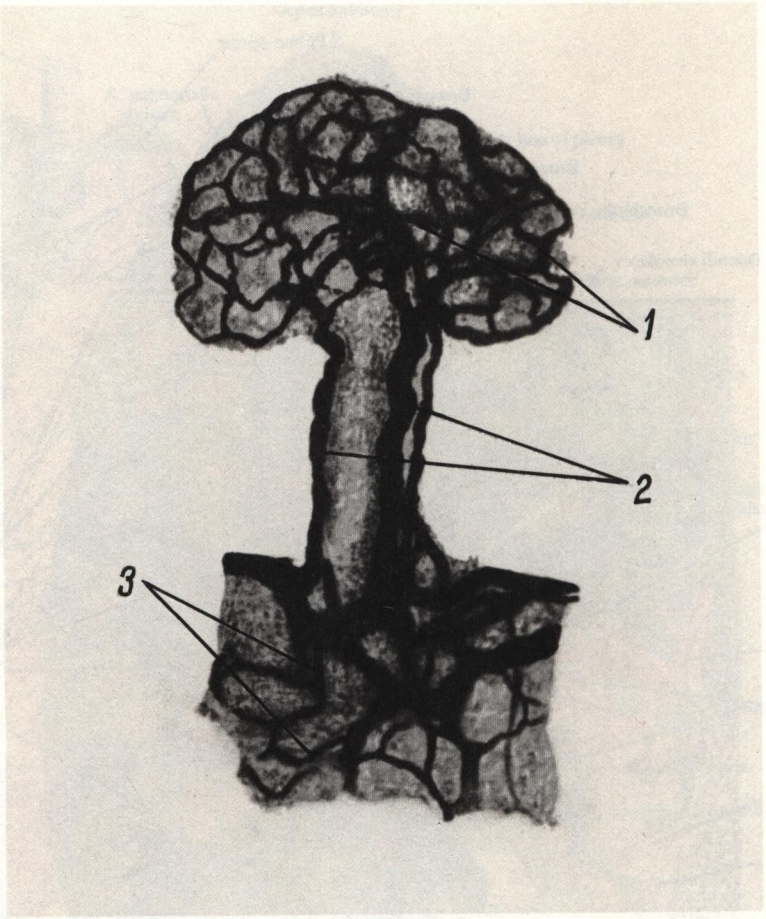

527. *Blood vessels of isolated gland of mucous coat of bronchus* (specimen prepared by S. Stebelsky). (Photograph, × 80.)

(The vessels are filled with Indian ink; the gland is stained with methylene blue.)

1—capillary network of terminal part of gland
2—capillaries of duct
3—capillary network of mucous coat.

BRONCHOPULMONARY SEGMENTS *(Segmenta bronchopulmonalia)*

Lung	*Lobe*	*No. of segment*	*Name of segment*	*Position of segment*	*Note*
Right	Upper	1	Apical *(segmentum apicale)*	Occupies the superomedial area of the lobe	
		2	Posterior *(segmentum posterius)*	Borders upon the apical segment and is inferior and lateral to it	In some cases part of the posterior or anterior segment forms an independent axillary segment *(segmentum axillare)* corresponding to the axillary fossa

Lung	*Lobe*	*No. of segment*	*Name of segment*	*Position of segment*	*Note*
		3	Anterior *(segmentum anterius)*	Comprises part of the ventral surface of the upper lobe, and is situated in front and downwards of the apex of the lobe	
	Middle	4	Lateral *(segmentum laterale)*	Comprises the dorsolateral and medial-inferolateral parts of the lobe	
		5	Medial *(segmentum mediale)*	Comprises the anteromedial and superolateral parts of the lobe	
	Lower	6	Apical *(segmentum apicale)*	Situated in the paravertebral region of the lobe, occupying its wedge-shaped apex	
		7	Medial basal (*segmentum basale mediale* s. *cardiacum*)	Situated in the inferomedial part of the lobe and forms part of its dorsal and medial surfaces	
		8	Anterior basal *(segmentum basale anterius)*	Makes up the anterolateral part of the lobe, forming part of its inferior and lateral surfaces	
		9	Lateral basal *(segmentum basale laterale)*	Comprises the mediolateral part of the lobe, partly contributing to the formation of its inferior and lateral surfaces	
		10	Posterior basal *(segmentum basale posterius)*	Comprises the posteromedial part of the lobe, forming its posterior and medial surfaces	
Left	Upper	1	Apical *(segmentum apicale)*	Comprises the superomedial part of the lobe, forming part of its posterior and anterior surfaces	
		2	Posterior *(segmentum posterius)*	Situated downwards and to the back of the apical segment	
		3	Anterior *(segmentum anterius)*	Occupies part of the costal and mediastinal surfaces of the lobe on the level of the first to fourth ribs	
		4	Superior lingular *(segmentum lingulare superius)*	Constitutes the middle part of the upper lobe, contributes to the formation of all its surfaces	The superior and inferior lingular segments comprise the lingula pulmonis *(lingula pulmonis sinistri)*
		5	Inferior lingular *(segmentum lingulare inferius)*	Comprises the lower part of the upper lobe	
	Lower	6	Apical *(segmentum apicale)*	Occupies the wedge-shaped apex of the lobe in the paravertebral region	
		7	Medial basal (*segmentum basale mediale* s. *cardiacum*)	Occupies a median position and contributes to the formation of the mediastinal surface of the lobe	
		8	Anterior basal *(segmentum basale anterius)*	Occupies the anterolateral part of the lobe, partly forming its inferior and lateral surfaces	
		9	Lateral basal *(segmentum basale laterale)*	Occupies the mediolateral part of the lobe and contributes to the formation of its inferior and lateral surfaces	
		10	Posterior basal *(segmentum basale posterius)*	Occupies the posteromedial part of the lobe and forms its posterior and medial surfaces	

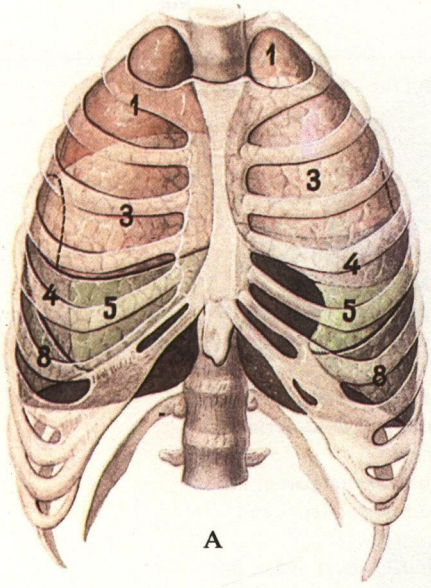

A

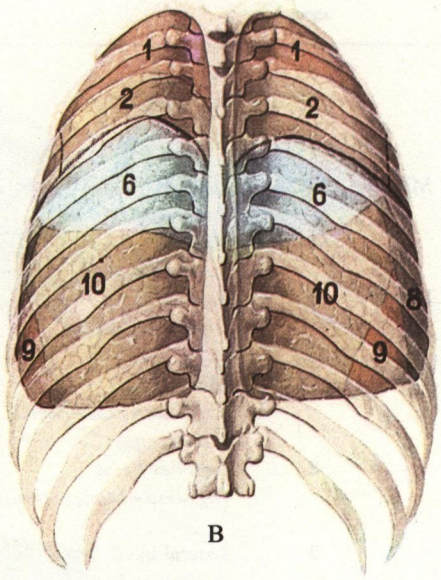

B

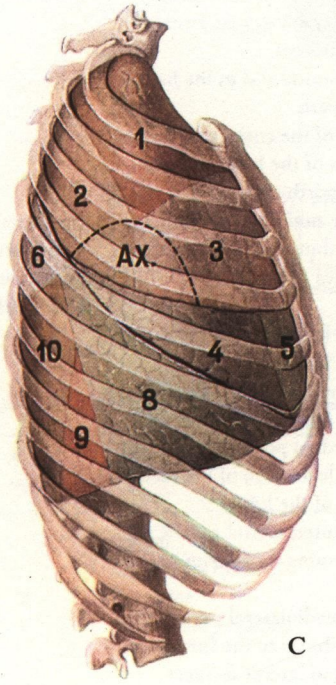

C

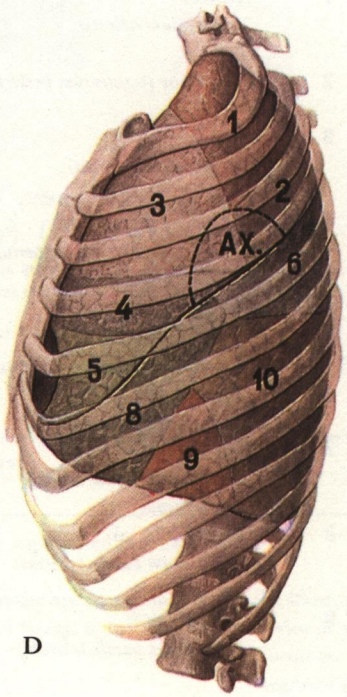

D

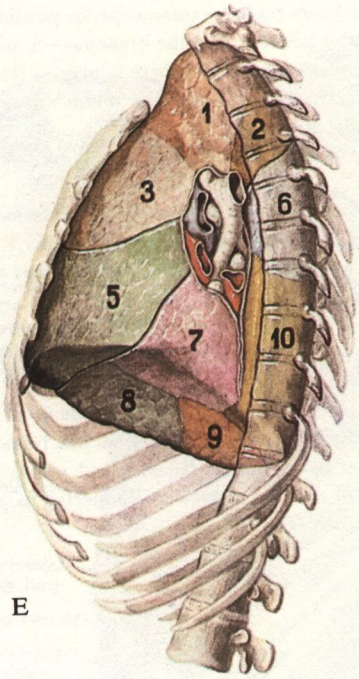

E

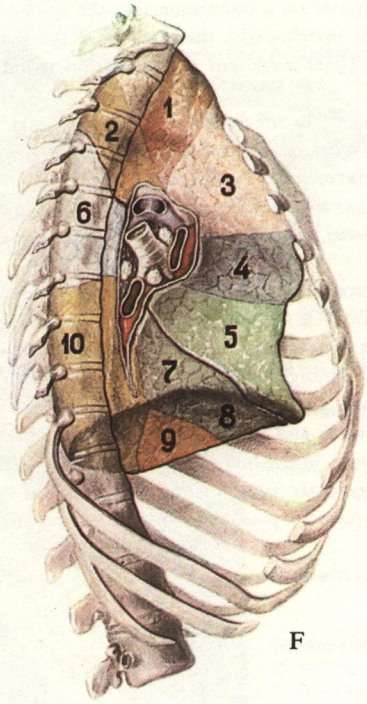

F

528, 529. *Bronchopulmonary segments (segmenta bronchopulmonalia)* (represented schematically).

A—anterior aspect; B—posterior aspect; C—lateral aspect, right side; D—lateral aspect, left side; E—medial aspect, right side; F—medial aspect, left side; G—inferior aspect.

Right lung, upper lobe:
1—apical segment *(segmentum apicale)*
2—posterior segment *(segmentum posterius)*
3—anterior segment *(segmentum anterius)*
middle lobe:
4—lateral segment *(segmentum laterale)*
5—medial segment *(segmentum mediale)*
lower lobe:
6—apical segment *(segmentum apicale)*
7—medial basal segment *(segmentum basale mediale* s. *cardiacum)*
8—anterior basal segment *(segmentum basale anterius)*
9—lateral basal segment *(segmentum basale laterale)*
10—posterior basal segment *(segmentum basale posterius)*
Left lung, upper lobe:
1—apical segment *(segmentum apicale)*
2—posterior segment *(segmentum posterius)*
3—anterior segment *(segmentum anterius)*
4—superior lingular segment *(segmentum lingulare superius)*
5—inferior lingular segment *(segmentum lingulare inferius)*
lower lobe:
6—apical segment *(ssegmentum apicale)*
7—medial basal segment *(segmentum basale mediale* s. *cardiacum)*
8—anterior basal segment *(segmentum basale anterius)*
9—lateral basal segment *(segmentum basale laterale)*
10—posterior basal segment *(segmentum basale posterius)*

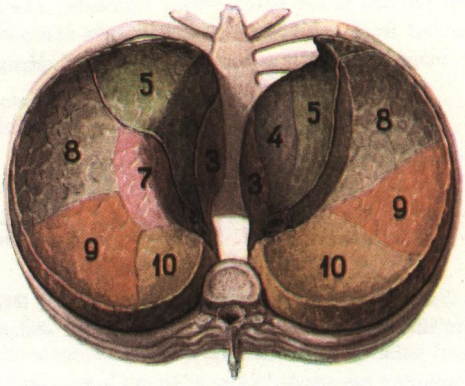

G

middle and lower lobes in front and between the upper and lower lobes behind and passes on a line connecting the spinous process of the third thoracic vertebra with the cartilage of the sixth rib on the mamillary line (*linea mamillaris* s. *medioclavicularis*) (Figs 531, 532).

The following surfaces are distinguished in the lungs: the **costal surface** *(facies costalis)*, **diaphragmatic surface** *(facies diaphragmatica)*, **interlobar surfaces** *(facies interlobares)*, and **medial surface** *(facies medialis)* which has a vertebral part *(pars vertebralis)*, **mediastinal part** *(pars mediastinalis)*, and a **cardiac impression** *(impressio cardiaca)*.

The costal surface of the lungs is convex and often bears impressions of the ribs (Fig. 523). The concave mediastinal surface has a bay-like depression called the **hilum of the lung** *(hilus pulmonis)* (Figs 524, 525) through which the pulmonary and bronchial arteries, the bronchus, and nerves enter the lung and the pulmonary and bronchial veins and lymph vessels leave it. The relationship of these structures in the hilum of the right lung differs from that in the left lung. In the hilum of the right lung the bronchus occupies an anterosuperior position, the veins—a posteroinferior position, and the artery is between them. In the hilum of the left lung the artery takes an anterosuperior position, the veins—a posteroinferior position, and the bronchus—a middle position.

The whole complex of these structures (vessels, lymph glands, nerves, and bronchi) filling the hilum comprises the **root of the lung** *(radix pulmonis)* (Figs 524, 525).

The junctions of the surfaces of the lungs are called borders.

The lung has two borders: (1) the **inferior border** *(margo inferior)* and the **anterior border** *(margo anterior)*.

The anterior border of the left lung bears a **cardiac notch** *(incisura cardiaca)* in its lower part.

The lung is pale pink in a child but acquires the colour of slate and bands and spots with age. Normally the tissue of the lung is elastic and microporous on section.

The parenchyma of the lung is made up of a system of branching airways (the bronchi, their branches, bronchioles, alveoli) and branching blood vessels (arteries and veins), lymph vessels, and nerves. All these structures are connected to one another by connective tissue (Fig. 526).

THE BRONCHOPULMONARY SEGMENTS

The lung is subdivided into **bronchopulmonary segments** *(segmenta bronchopulmonalia)* (Figs 528, 529).

A bronchopulmonary segment is an area of a lobe of the lung which is ventilated by a tertiary bronchus and supplied with blood by one artery (the veins pass in the intersegmental spaces and are, as a rule, common to two neighbouring segments). The segments are separated from one another by connective-tissue septa and have the shape of irregular cones and pyramids whose apex is directed to the hilum and the base—to the surface of the lung. According to the International Nomenclature, the right and left lungs are divided into ten segments. A bronchopulmonary segment is not simply a morphological but a functional unit of the lung because many pathological processes in the lungs arise within the boundaries of one segment.

The tables and figures presented above show the position of each segment (pp. 154–155, Figs 528, 529).

THE BOUNDARIES OF THE LUNGS

The apex of the lung protrudes 2–3 cm above the level of the clavicle in the supraclavicular fossa, medial to the scalenus muscles.

The anterior boundaries of both lungs behind the sternum form the figure of an hourglass. Their edges come closer together in the region of the second to fourth ribs. A narrow vertical space forms here between the lungs, usually slightly to the left of the midline.

Above the second rib the boundaries of the right and left lungs diverge to form a wider space which is occupied by the thymus in children and by its remnants in adults. Below the fourth rib the boundaries also diverge, mainly due to the anterior border of the left lung (incisura cardiaca). An area of the anterior surface of the heart comes in contact with the thoracic wall here.

Posteriorly the borders of the right and left lung are separated for a distance equal to the width of the vertebral bodies. The

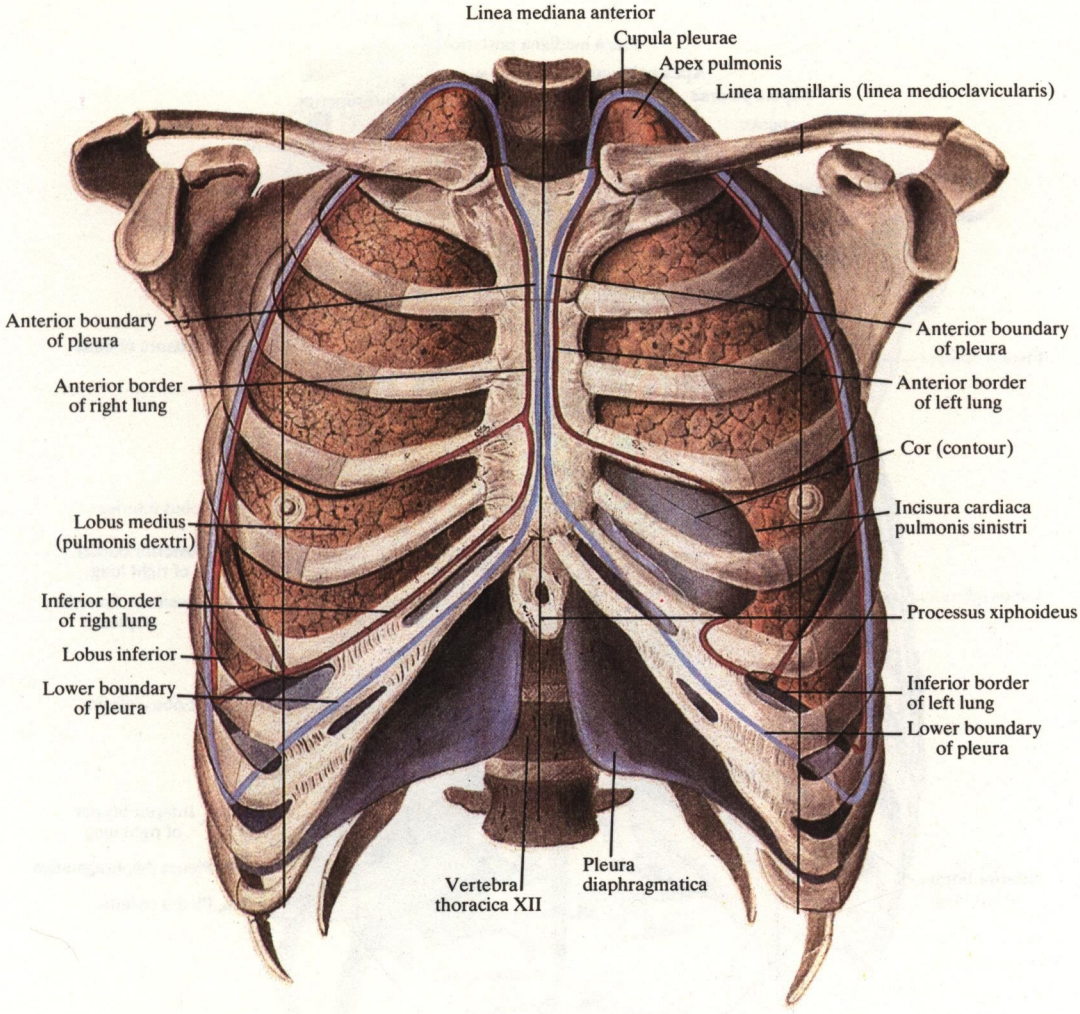

530. ***Boundaries of lobes of lungs and pleura;*** anterior aspect (represented semischematically) (⅓).

(Projection of boundaries on the skeleton of the thorax. The pleura is coloured blue. The red line outlines the boundaries of the lobes of the lungs, the blue line—the boundaries of the pleura.)

boundaries of the apices and anterior borders of the lungs coincide with the boundaries of the pleura in these parts (see *The Pleura*).

The lower boundary of the right lung (Figs 530-532) is determined:

on the mamillary line (*linea mamillaris* s. *medioclavicularis*)	–	on the sixth rib (inferior border);
on the axillary line *(linea axillaris)*	–	on the eighth rib;
on the scapular line *(linea scapularis)*	–	on the tenth rib;
on the posterior median line *(linea mediana posterior)*	–	on the level of the spinous process of the eleventh thoracic vertebra.

The lower boundary of the left lung (Figs 530, 531, 533) passes in front on the level of the fourth rib horizontally and then descends on the mamillary line to the sixth rib; beginning from this level the boundaries of the right and left lungs are projected in an almost similar manner.

Innervation: the anterior and posterior pulmonary plexus (*plexus pulmonales anterior* et *posterior*).

Blood supply: the bronchial arteries *(arteriae bronchiales)*.

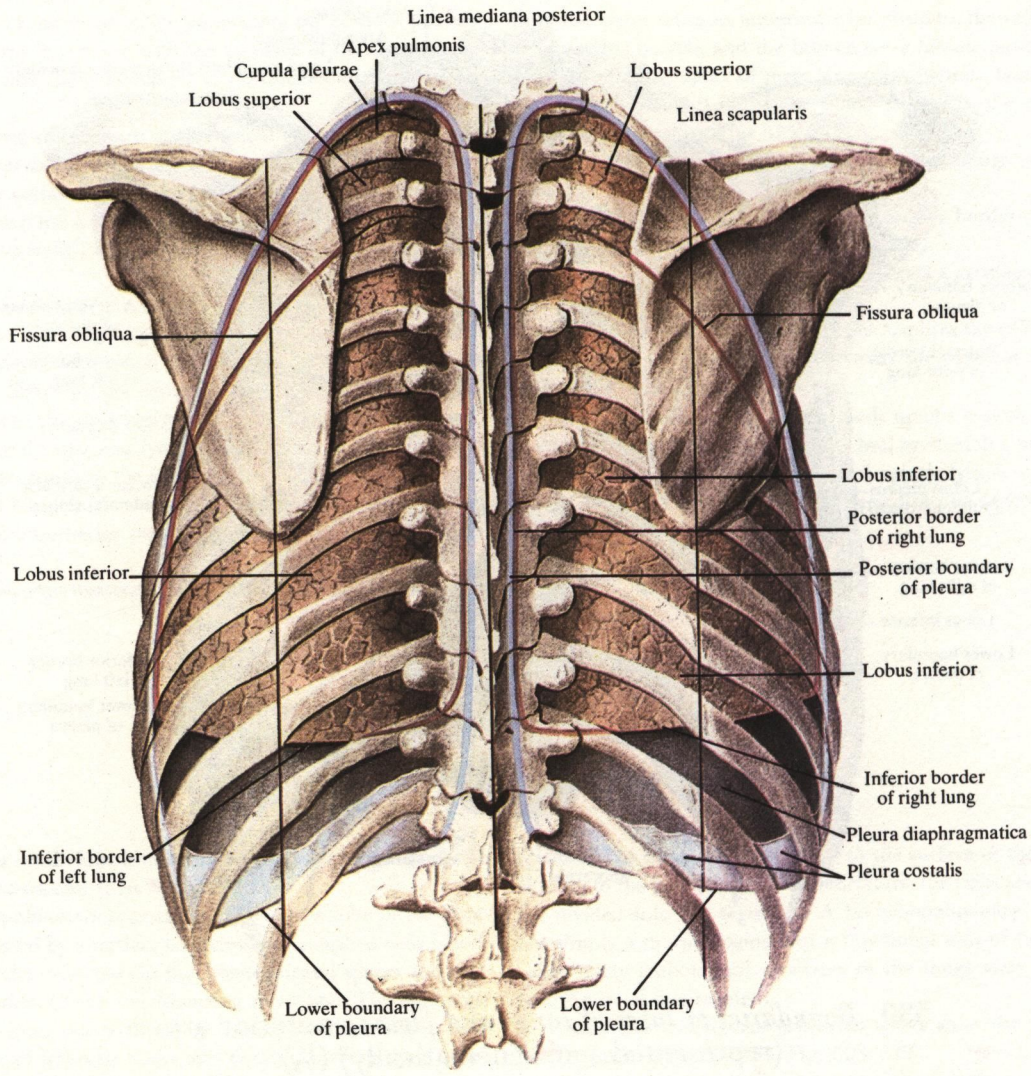

531. *Boundaries of lobes of lungs and pleura;* posterior aspect (represented semischematically) (⅓).

THE PLEURA

The lungs are covered by the **pleura** (see Figs 521, 522) which, like the peritoneum, is a smooth glistening **serous membrane** *(tunica serosa)*. The **parietal pleura** *(pleura parietalis)* and **visceral,** or **pulmonary pleura** (*pleura visceralis* s. *pulmonalis*) are distinguished. Between them is the **cavity of the pleura** *(cavum pleurae)* filled with a small amount of **pleural fluid** *(liquor pleurale)*.

The pulmonary pleura covers the parenchyma of the lung directly and, being closely fused with it, penetrates deeply into the interlobular fissures.

The parietal pleura is fused with the walls of the cavity of the thorax and forms the **costal pleura** *(pleura costalis)* and the **diaphragmatic pleura** *(pleura diaphragmatica)* as well as the **mediasti-**

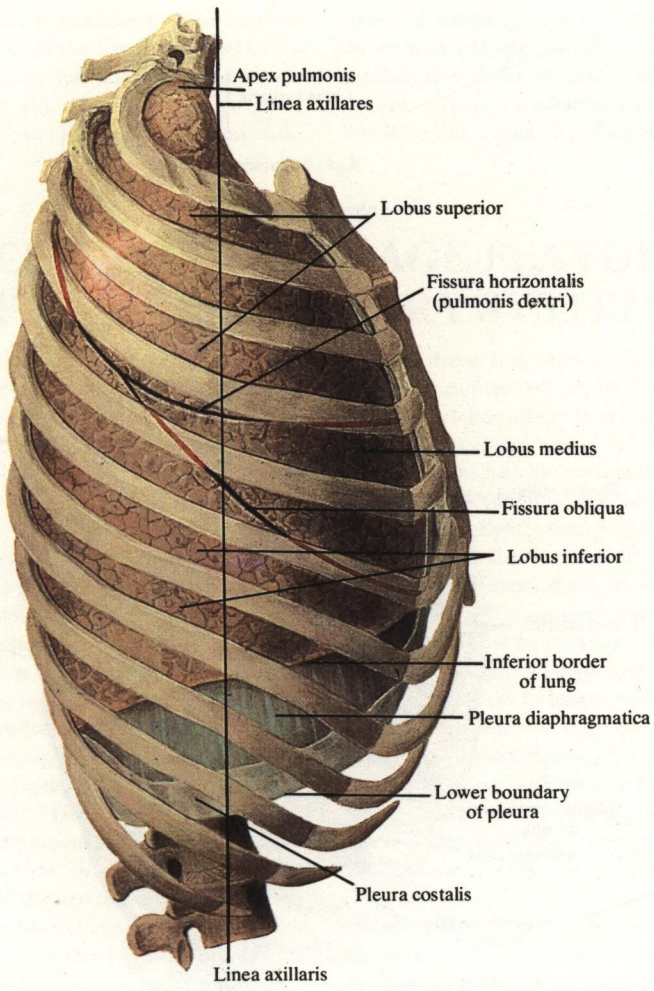

532. *Boundaries of lobes of right lung and pleura;* lateral aspect (represented semischematically) (⅓).

nal pleura *(pleura mediastinalis)* by which the mediastinum is bounded on either side (Figs 521, 522). In the region of the hilum of the lungs the parietal pleura is continuous with the pulmonary pleura and its reflection covers the root of the lung in front and behind.

Below the root of the lung the fold of the pleura forms a duplicature which is called the **pulmonary ligament** *(ligamentum pulmonale)*.

In the region of the apex of the lung the parietal pleura forms the **cervical pleura** *(cupula pleurae)* whose upper parts adjoin the head of the first rib dorsally, while the anterolateral surface is related to the scalenus muscles.

The wedge-shaped parts of the cavity of the pleura between the two parietal pleurae are called the **recesses of the pleura** (*sinus* s. *recessus pleurales*) (Fig. 521).

The following recesses are distinguished:

1. The **costodiaphragmatic recess** (*sinus* s. *recessus costodiaphragmaticus*) is at the junction of the costal pleura with the diaphragmatic pleura.

2. The **costomediastinal recesses** (*sinus* s. *recessus costomediastinales*) form where the costal pleura is continuous with the mediastinal pleura; the anterior recess is behind the sternum; the posterior recess, which is less distinctly pronounced, is in front of the vertebral column.

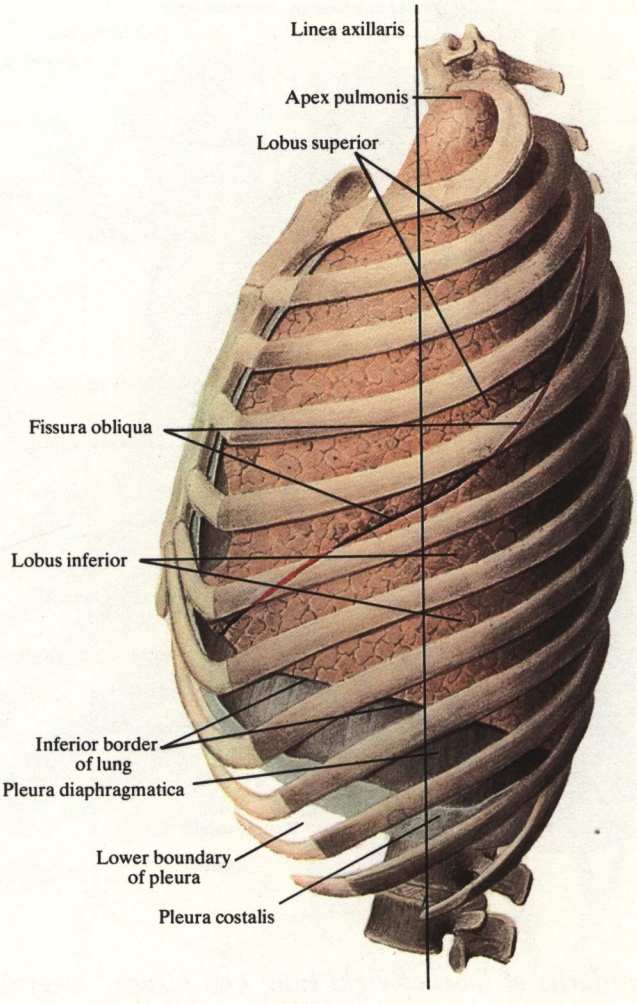

533. *Boundaries of lobes of right lung and pleura;* lateral aspect (represented semischematically) (⅓).

The lower boundaries of the lungs do not coincide with the boundaries of the parietal pleura (Figs 530–533).

The lower boundary of the parietal pleura is outlined as follows:

on the anterior median line *(linea mediana anterior)* – on the sixth or seventh rib;
on the mamillary line *(linea medioclavicularis)* – on the seventh rib (inferior border);
on the axillary line *(linea axillaris)* – on the tenth rib;
on the scapular line *(linea scapularis)* – on the eleventh or twelfth rib;
on the posterior median line *(linea mediana posterior)* – on the twelfth rib.

The depth of the costodiaphragmatic recess is therefore greatest on the axillary line.

The anterior boundary of the parietal pleura of the right and left lungs passes downwards from the sternoclavicular joints behind the manubrium and body of the sternum to the inferior border of the sternal ends of the fourth ribs. From this point the anterior margin of the pleura of the right lung continues downwards to

the intersection of the sixth rib with the anterior median line; that of the pleura of the left lung turns to the left at the level of the fourth rib, describes the arch of the cardiac notch, and descends to the intersection of the seventh rib with the mamillary line.

On their way the anterior margins of the parietal pleura of the right and left lungs diverge in the upper and lower parts to form the thymus triangle behind the manubrium sterni and the pericardium triangle in the lower part.

The thyroid, parathyroid and thymus glands are described in Vol. III in the section *The Endocrine Glands*.

DEVELOPMENT AND AGE FEATURES OF THE RESPIRATORY SYSTEM

The respiratory organs developing in the third week of intrauterine life are represented by a small protrusion of the ventral wall of the foregut, which then (the fourth week) divides into two caudally growing pouches called the bronchopulmonary buds. The last-named develop into the bronchi and lungs within two months, while the unpaired primary protrusion gives rise to the larynx and trachea.

The cavity of the nose, the vestibule, and the olfactory region, develop from the olfactory, nasal pits; the remaining part of the cavity arises from the primitive oral cavity after the palatine processes divide it into the cavity proper of the mouth and the cavity of the nose. The cavity of the nose of the newborn (Figs 483 A, 483 B) is very narrow and its floor is slightly below the line drawn through the right and left infra-orbital foramina. The inferior meatus of the nose is undeveloped, the superior meatus is poorly developed, the middle meatus is the largest; all the meatuses develop completely by the age of 14–15 years. The paranasal sinuses are in a germinal state. The air cells of the ethmoid bone form by the age of 2 years; the frontal and sphenoidal sinuses are absent in the newborn, and appear at the end of the first or the beginning of the second year; the maxillary sinus exists but is poorly developed and only by the age of 9 years it develops so that its floor is on the level with the floor of the cavity of the nose.

The larynx of the newborn is funnel-shaped, measures up to 1.53 cm in length, and its sagittal dimension is less than the frontal one. It is situated cranially to that of an adult for a distance of almost three vertebrae, descends gradually with age, and takes the same position as that in an adult by the age of 13–14 years.

The trachea of the newborn is up to 50 mm long and is almost conic in shape. It is situated slightly to the right of the midplane; its cranial end reaches the level of the lower border of the fourth cervical vertebra, while its caudal end terminates by the bifurcation at the level of the third or fourth thoracic vertebra; by the age of 13 years the bifurcation is at the level of the lower border of the sixth thoracic vertebra. The lumen of the trachea varies: in the newborn it is slightly flattened, then takes an elongated form with age, and is rounded in the adult. In the newborn, in whom the cartilages are still incompletely developed, the posterior wall is devoid of cartilages and constitutes a much greater part of the trachea as compared to that of an adult. The right bronchus in a newborn measures 1.17 cm in length and 1.4 cm in circumference; the left bronchus—1.6 cm in length and 1.2 cm in circumference. By the age of 15–16 years the right bronchus is 3.28 cm long and its circumference measures 3.6 cm, while the respective figures for the left bronchus are 3.05 cm and 3.16 cm.

The lungs of a newborn who has made the first breaths are much larger than the lungs of a newborn baby who has not breathed yet. They are more elongated and fill (together with the heart and thymus) the cavity of the thorax completely. Their lower boundary passes on the level with the tenth and eleventh ribs at the back and on the level with the eighth rib on the axillary line; the apices of the lungs are on the level of the first rib but later, with age, they descend gradually like all the other organs of the cavity of the thorax. The proportions of the lobes and lungs as a whole become the same as in adults only at the beginning of the second year of life. Growth of the bronchial and alveolar tree (branching of new generations of bronchi and bronchioles) continues to the age of 7 years.

THE UROGENITAL SYSTEM (THE UROGENITAL APPARATUS)

Systema urogenitale
(Apparatus urogenitalis)

The **urogenital system,** or **apparatus** (*systema urogenitale* s. *apparatus urogenitalis*) (Figs 534, 535) includes two systems of organs: the urinary organs which are responsible for the production of urine and its excretion from the body, and the genital organs which are concerned with the function of reproduction.

The organs of these systems have a common origin, they are in close topographic relationship but differ in function.

THE URINARY ORGANS

The **urinary organs** *(organa uropoëtica)* (Figs 536–546) are part of the general system of excretion and contribute to the maintenance of the constancy of the body's internal environment.

The group of urinary organs includes the **kidneys** *(renes)*, the **ureters** *(ureteres)*, the **urinary bladder** *(vesica urinaria)*, and the **urethra.**

The most important organ of the urinary system, the kidney, is a compound tubular gland which specializes in the removal of excess amount of water and products of tissue metabolism from the blood. The kidneys excrete **urine** *(urina)* which contains urea, uric acid, salts, and other substances whose excessive accumulation in the body disturbs its vital activity.

The urine flows from the kidneys along the system of the urinary tract. Since micturition occurs periodically, the tract includes a reservoir in which the urine is collected, namely the urinary bladder.

THE KIDNEYS

The **kidney** *(ren)* is a paired bean-shaped organ (Figs 534–546). The kidneys are situated in the cavity of the abdomen in the lumbar region on either side of the vertebral column. Each kidney measures 10–12 cm in length, 5–6 cm in width, and 4 cm in thickness. One kidney weighs 120 to 200 g. The left kidney is slightly longer than the right kidney and sometimes weighs more. The kidneys are usually dark-brown in colour.

Each kidney has an anterior and posterior surfaces, a lateral and medial margins, and an upper and lower ends. The **anterior surface** *(facies anterior)* (Figs 538, 540) is convex and faces slightly laterally. The upper two-thirds of the right kidney are in relation with the liver, while the upper third of the left kidney is related to the stomach. The **posterior surface** *(facies posterior)* (Figs 539, 541) is flat. The lateral portion of each kidney is in contact with the quadratus lumborum muscle. The **lateral margin** *(margo lateralis)* is convex and faces slightly the posterior wall of the abdomen; the

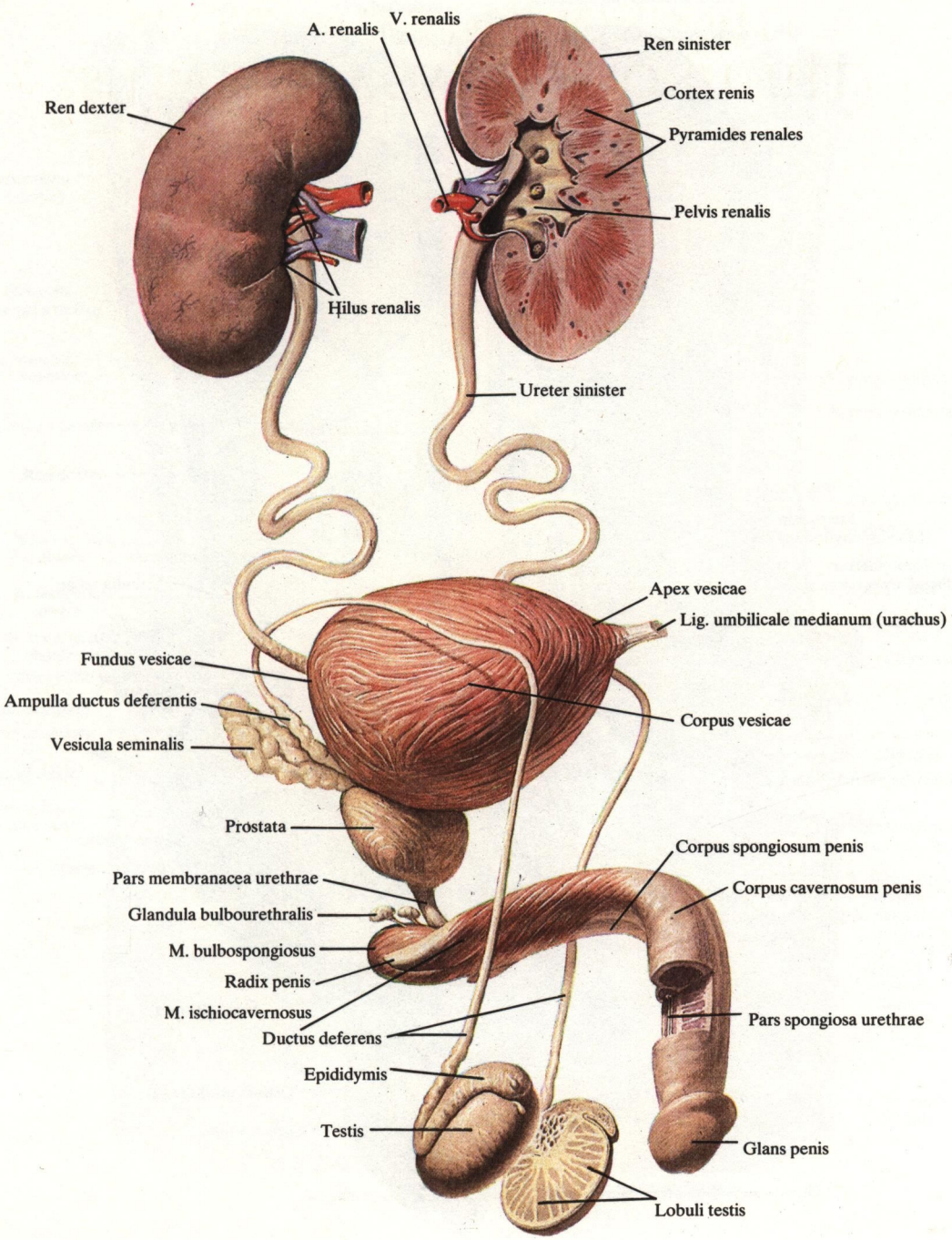

534. *Male urogenital apparatus* (represented semischematically).
(Section of left kidney, testis, and part of penis.)

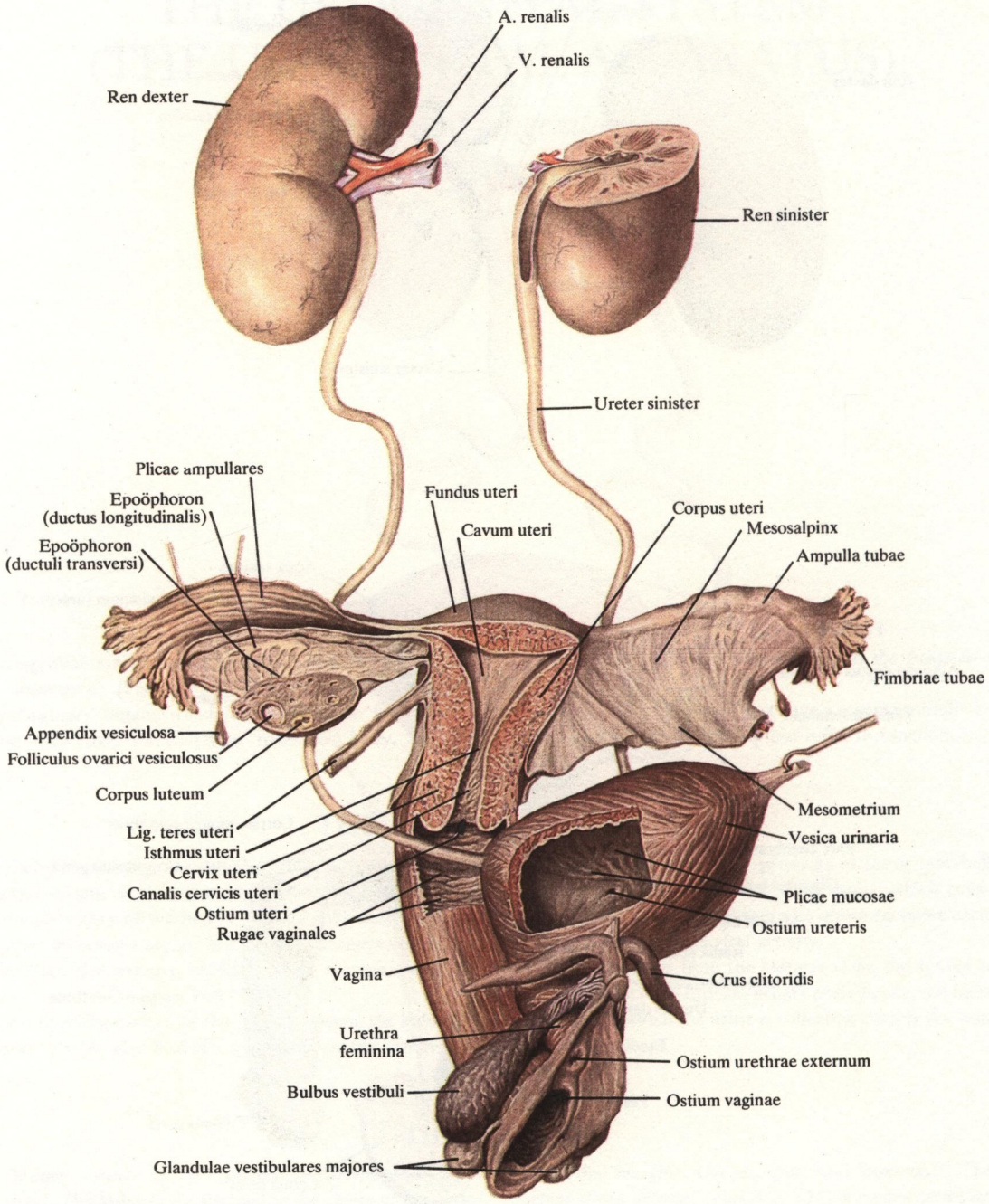

535. ***Female urogenital apparatus*** (represented semischematically).

(Section of left kidney, uterus, right ovary, part of vagina, right uterine tube, and urinary bladder; the anterior layer of broad ligament of uterus is removed.)

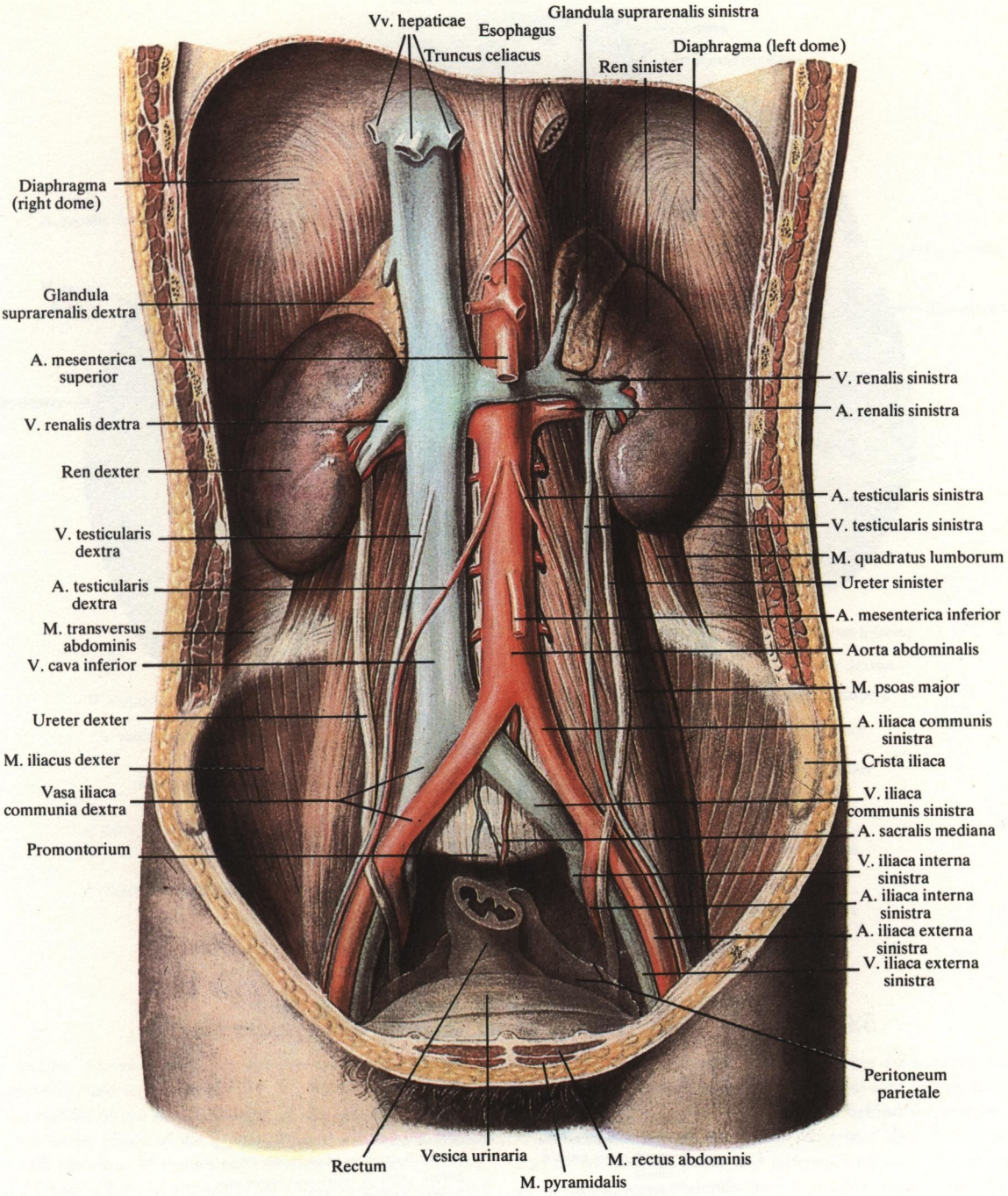

536. *Urinary organs (organa urinaria);* anterior aspect (⅓).

(The parietal peritoneum is removed.)

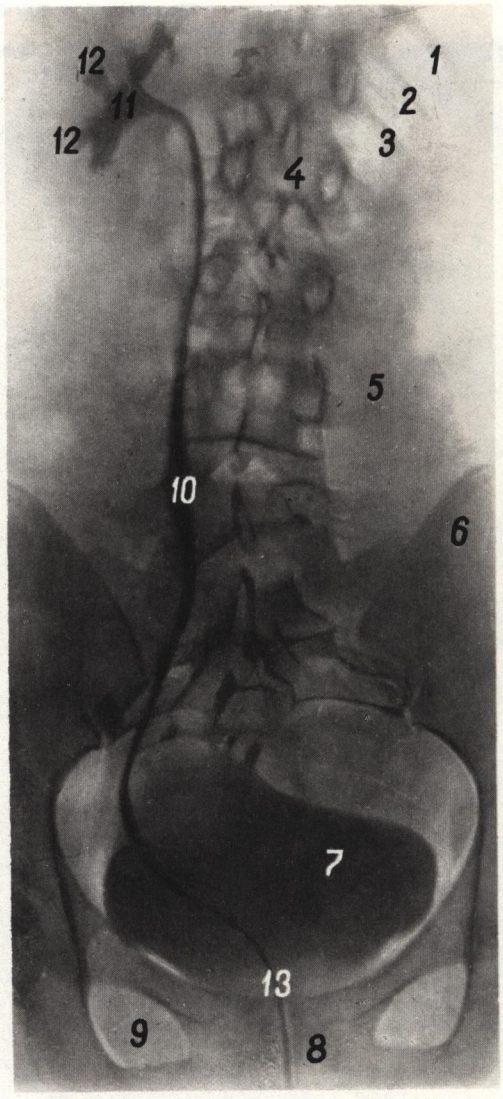

537. ***Pelvis of ureter*** (right), ***ureter*** (right), ***and urinary bladder.*** (Radiograph.)

1—tenth rib
2—eleventh rib
3—twelfth rib
4—first lumbar vertebra
5—psoas major muscle
6—ilium
7—urinary bladder
8—pubis
9—obturator foramen
10—ureter
11—pelvis of ureter
12—renal calyces
13—catheter introduced through urethra and bladder into orifice of ureter for filling renal calyces, pelvis of ureter, and ureter with contrast medium

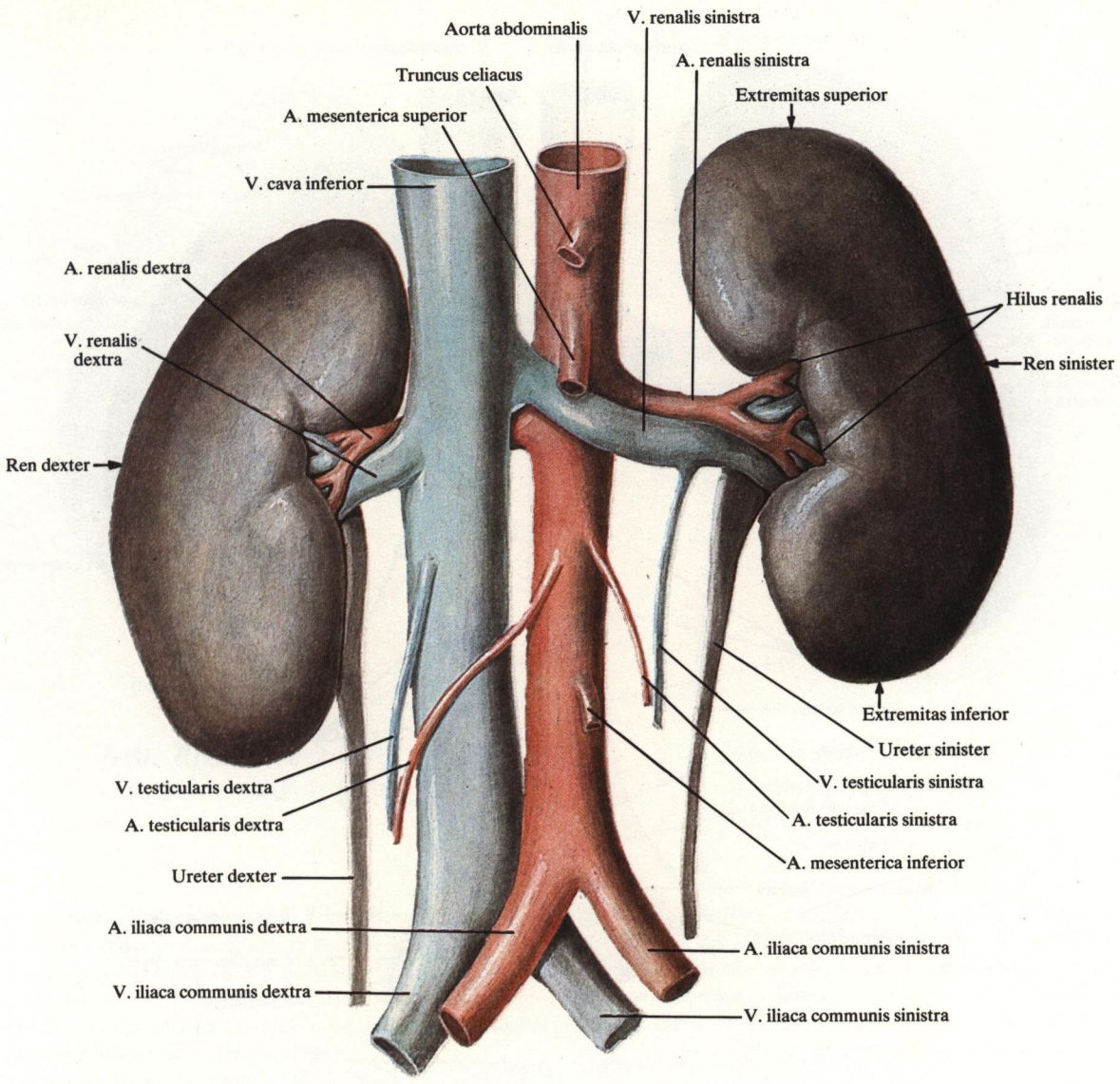

538. *Kidneys (renes);* anterior aspect (¾).

medial margin *(margo medialis)* is concave and directed downwards, medially, and to the front.

In the middle of the medial margin of the kidney is a depression known as the **hilum of the kidney** *(hilus renalis)* which is continuous with the **sinus of the kidney** *(sinus renalis)* (Figs 541, 542, 544). The hilum is formed anteriorly by a narrow anterior lip and posteriorly by a wider posterior lip as a result of which the posterior surface of the kidney is wider than the anterior surface and the sinus of the kidney faces more to the front.

The sinus of the kidney contains the **renal pelvis,** or **the pelvis of the ureter** *(pelvis renalis)*, the **calyces** *(calyces renales)*, branches of the renal vessels and nerves, lymph glands, and fatty tissue. The interrelationship of these structures entering the hilum is such that the veins are situated in front, the arteries and nerves are behind the veins, and the pelvis and ureter are behind the arteries.

The **upper end of the kidney** *(extremitas superior renis)* is wider and flatter then the **lower end** *(extremitas inferior)*. The upper ends carry the suprarenal glands *(glandulae suprarenales)*. These ends are closer to the midplane of the body than the lower ends which are further from the vertebral column.

The following **segments** *(segmenta renales)* are distinguished in each kidney (Figs 546 A, 546 B): the **apical segment** *(segmentum superius)* which corresponds to the medial margin and part of the anterior surface of the upper end of the kidney; the **upper anterior**

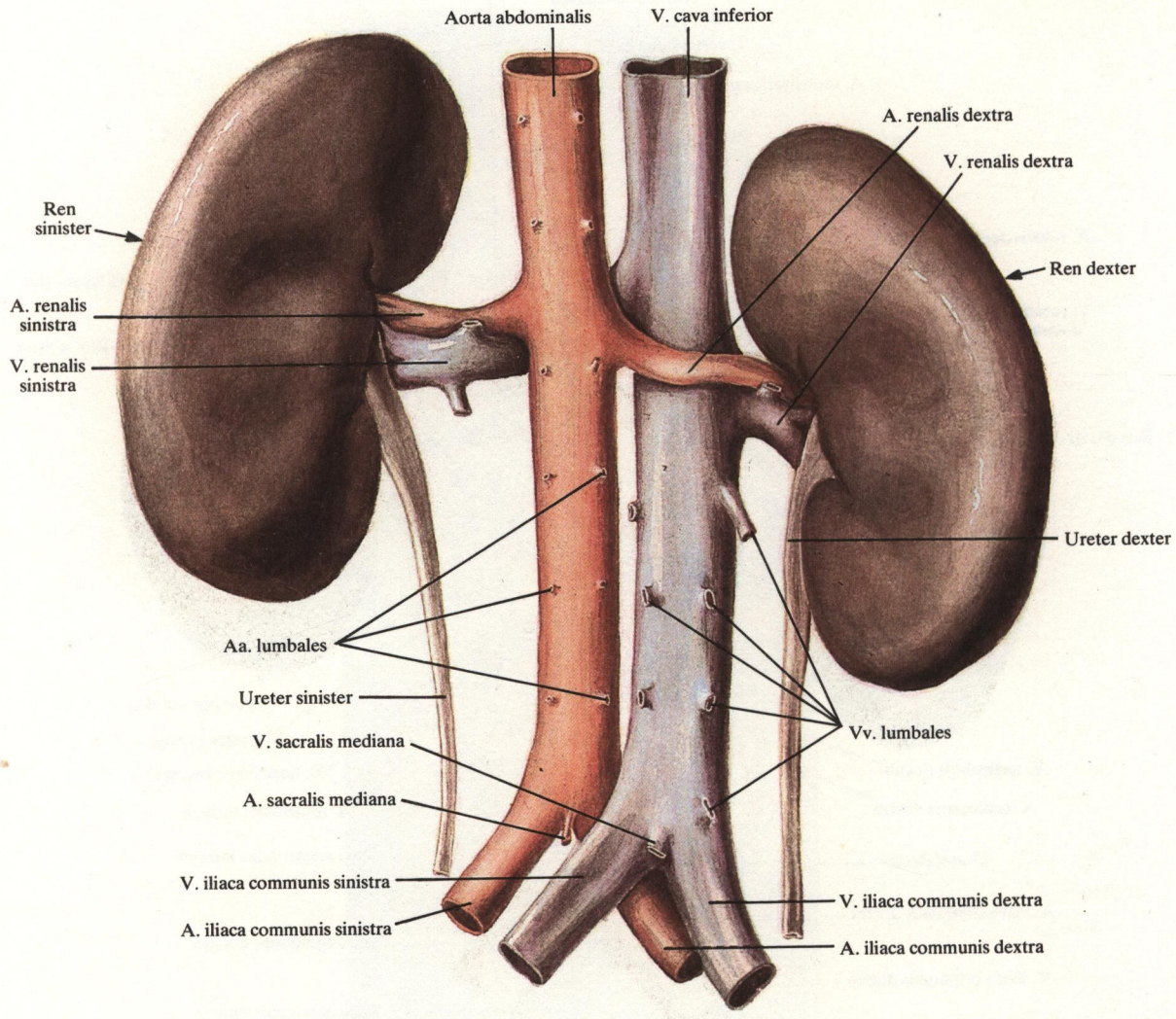

539. *Kidneys (renes);* posterior aspect (¾).

segment *(segmentum anterius superius)*, which is situated in front of the renal pelvis and includes the anterior surface of the upper end and of the upper portion of the middle part of the kidney, the lateral margin, and part of the posterior surface; the **lower anterior segment** *(segmentum anterius inferius)* which is also situated in front of the renal pelvis and extends to the anterior surface of the kidney in the lower part of its middle portion and partly to the posterior surface; the **lower segment** *(segmentum inferius)* which occupies the lower end of the kidney; the **posterior segment** *(segmentum posterius)* which lies behind the renal pelvis and corresponds to the posterior surface of the kidney and is bounded by the apical segment superiorly, the lower segment inferiorly, and the upper and lower anterior segments laterally.

Each kidney is enclosed in renal fat and renal fascia. The **renal fat** *(capsula adiposa)* invests the kidney directly and forms a thicker layer on the posterior surface; it enters the sinus of the kidney via the **hilum.**

The **renal fascia** *(fascia renalis)* is part of the retroperitoneal fascia *(fascia retroperitonealis)*; at the hilum of the kidney it separates to form two laminae: an anterior, or prerenal lamina *(lamina prerenalis)* and a posterior, or retrorenal lamina *(lamina retrorenalis)*. The laminae invest the kidney with the renal fat as well as the suprarenal gland situated on the upper end of the kidney, and the renal vessels and nerves. Medial to the kidney the posterior lamina of the fascia extends on the surface of the vertebral bodies; the anterior lamina is continuous with the contralateral anterior lamina in

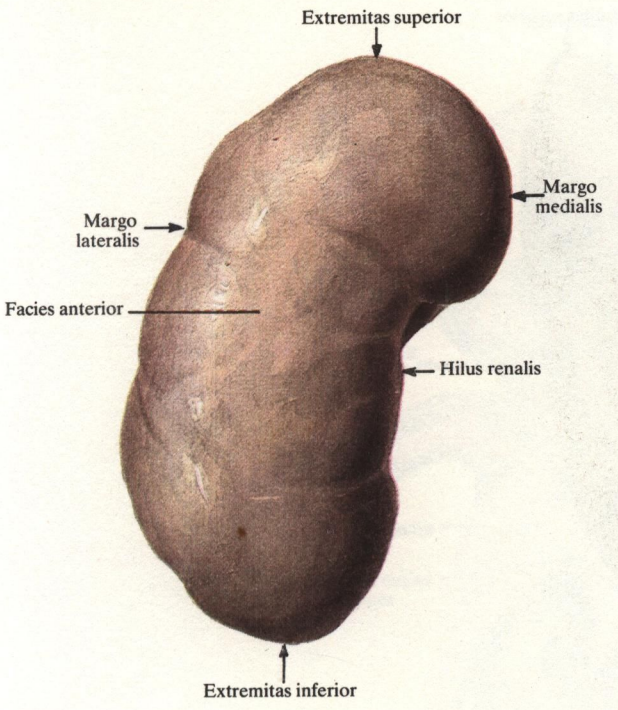

540. *Right kidney (ren);* anterior aspect; (¾).

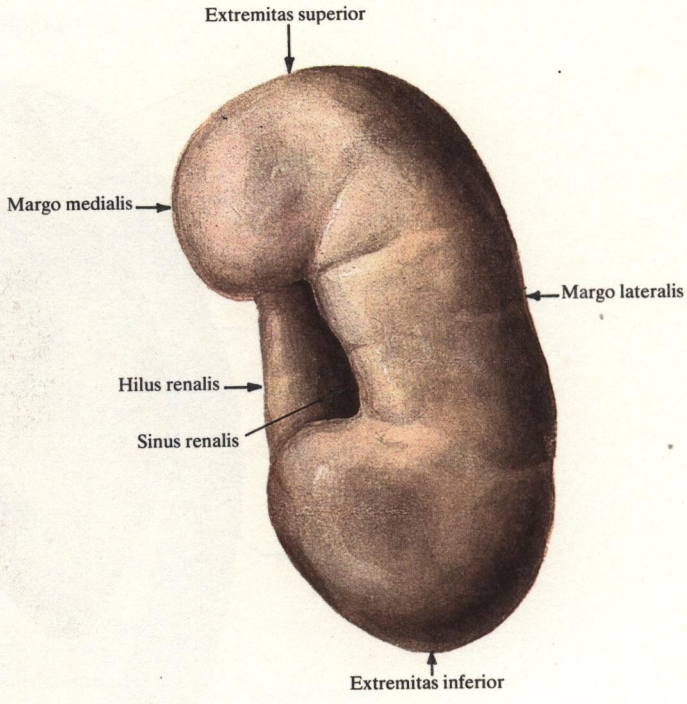

541. *Right kidney (ren);* posterior aspect (¾).
[Entry into sinus of kidney *(sinus renalis)*.]

front of the large vessels of the cavity of the abdomen (the inferior vena cava and abdominal aorta). Both laminae fuse in the direction of the upper end of the kidney; inferiorly they do not fuse but are continuous with the subperitoneal fat of the iliac fossa. Connective-tissue bands passing from the renal fascia to the fibrous capsule of the kidney pierce the renal fat.

The kidneys are covered with a dense **fibrous capsule** *(capsula fibrosa)* which is made up of an outer connective-tissue layer and an inner layer of smooth muscles; the fibres of the smooth muscles penetrate the tissue of the kidney. The fibrous capsule is fused loosely with the substance of a healthy kidney and can be removed easily if a cut is made in it.

On section of the kidney (Figs 543, 544) it can be seen that it is composed of medullary and cortical substance differing in density and colour; the medullary substance is denser than the cortical substance and its colour is bluish-red, while the cortical substance is yellowish-red. The difference in colour is due to different blood filling. The medulla occupies the central part of the organ, the cortex—the periphery.

The **medulla of the kidney** *(medulla renis)* (Fig. 544) is not uniform but composed of cone-shaped **renal pyramids** *(pyramides renales)*, 10 to 15 in number. The **base** of each **pyramid** *(basis pyramidis)* faces the surface of the kidney, the apex is directed towards the sinus of the kidney. Small processes of the medullary substance found in the cortex are called the **medullary** (pyramidal) **processes** *(processus medullares)*.

The **cortex of the kidney** *(cortex renis)* is 5 to 7 cm thick and covers the convex base of the pyramids sending processes between them, which are directed at the centre of the kidney. These processes are called the **renal columns** *(columnae renales)* (Fig. 544). In the embryonic period and early childhood pyramids surrounded by cortical substance and called **renal lobes** *(lobi renales)* can be distinctly seen in the kidney. The kidney appears lobulated in these periods. With age, however, the boundaries between the lobes gradually become indistinct but the cortex retains signs of a lobulated structure displayed by **cortical lobules** *(lobuli corticales)*. The apices of two or three (sometimes six) pyramids fuse to form a **renal papilla** *(papilla renalis)* which projects into the sinus of the kidney. There are seven to eight papillae on the average. On the apex of a papilla are 10 to 55 **papillary foramina** *(foramina papillaria)* which form its **cribriform area** *(area cribrosa)*. Each papilla is enclosed by a funnel-shaped **lesser renal calyx** *(calix renalis minor)*; sometimes one lesser calyx embraces two or even three papillae. Several lesser calyces merge to form a **greater renal calyx** *(calix ren-*

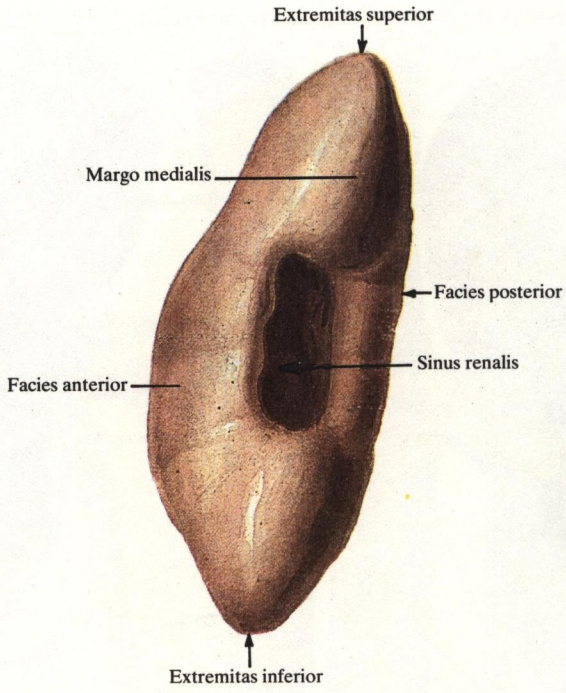

542. ***Right kidney (ren);*** **medial margin (¾).**
[Sinus of kidney *(sinus renalis)*.]

alis major). There are two or three greater calyces, which fuse to form the pelvis of the ureter *(pelvis renalis)*.

The **pelvis of the ureter,** or **renal pelvis** *(pelvis renalis)* (Figs 543, 544) has the shape of a funnel narrowed in the anteroposterior direction. Its wider part is in the sinus while the narrow part emerges from the hilum of the kidney and is continuous with the ureter. The cavities of the lesser and greater calyces are lined with mucous membrane which is directly continuous with the mucous membrane of the pelvis which in turn is continuous with that of the ureter.

The most important functional part of the renal tissue are epithelial tubes which are called the urinary **renal tubules** *(tubuli renales)*. Each arises in the cortex as a blind sac which encloses like a capsule a tuft of vessels; the tuft together with the capsule is known as the **corpuscle of the kidney** *(corpusculum renis)* (Fig. 545).

In the cortex the urinary tubules bend and twist differently forming the **convoluted renal tubules** *(tubuli renales contorti)*. On leaving the cortex they become relatively straight and are called the **straight renal tubules** *(tubuli renales recti)*. The last-named join into groups in the medulla and drain into the papillary ducts, or **collecting tubules** *(ductus papillares)* which open on the apices of the papillae *(papillae renales)*.

The blood vessels are intimately related with the system of the renal tubules. The branches of the renal artery *(arteria renalis)* passing through the sinus of the kidney *(sinus renalis)* penetrate the renal substance in which they radiate between the pyramids as the **interlobar arteries of the kidneys** *(arteriae interlobares renis)*. On coming closer to the junction between the cortex and medulla, each interlobar artery divides into two **arciform arteries** *(arteriae arcuatae)* which enter the adjacent lobes in which they stretch above the base of the pyramid. They give off **arteriolae rectae** into the medulla and **interlobular arteries** *(arteriae interlobulares)* into the cortex. The interlobular arteries give rise to branches called **vasa afferentia** which break up to form a tuft of capillaries called the **glomerulus.** The tuft is surrounded by the **capsule of the glomerulus** *(capsula glomeruli)* which is the beginning of the renal tubules. The capsule and the glomerulus enclosed in it form the corpuscle of the kidney *(corpusculum renis)*. The capillary network of the glomerulus is purely arterial (of the rete mirabile type). The arteriole which emerges from the glomerulus and stretches outside the capsule is called the **vas efferens.** It also divides to form a network of capillaries which entwines the renal tubules and gives rise to the venous system.

On the whole the veins repeat the course of the arteries in the

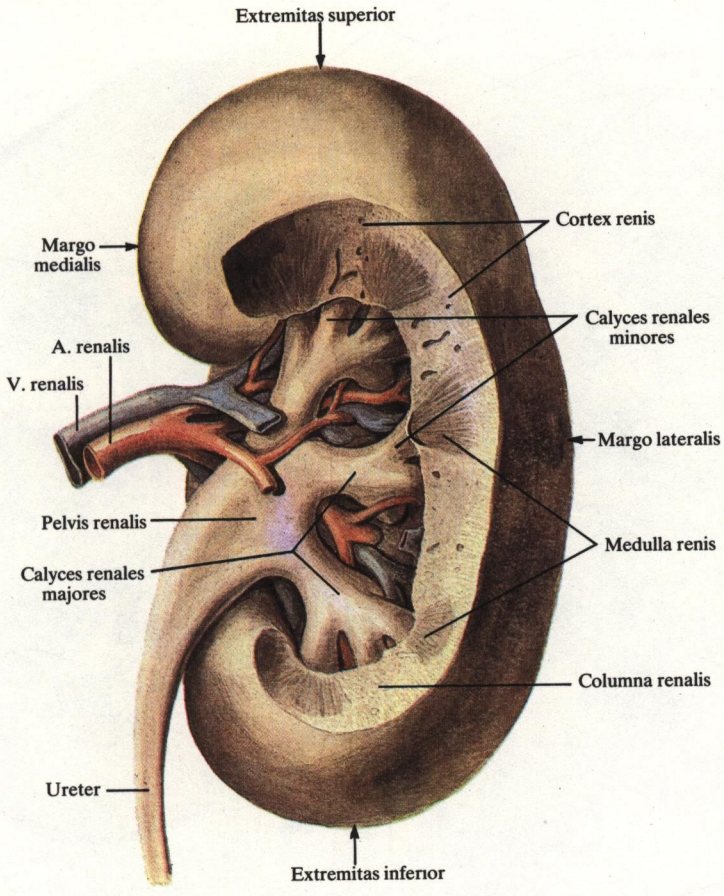

543. ***Right kidney (ren);*** posterior aspect (¾).
(Position of calyces, pelvis of ureter, and vessels in sinus of kidney; renal tissue is partly removed.)

parenchyma of the kidney. Blood from the medulla is collected by the **venulae rectae** draining into the **arcuate veins** *(venae arcuatae)*. The cortex contains the **interlobular veins** *(venae interlobulares)* which follow the course of the interlobular arteries. The interlobular veins form from small vessels of the surface cortical layer which are called the **stellate veins** *(venulae stellatae)* and further receive veins from the secondary capillary network entwining the renal tubules. The interlobular veins drain into the arcuate veins. The arcuate veins of two adjacent lobes fuse to form the **interlobar veins** *(venae interlobares)* stretching through the renal columns together with the interlobar arteries. Around the papillae the interlobar veins emerge from the parenchyma of the kidney into the sinus where they fuse to form the **renal vein** *(vena renalis)* which drains into the inferior vena cava *(vena cava inferior)*.

The right and left kidneys differ in syntopy and skeletopy. The right kidney stretches from the twelfth thoracic to the upper border of the fourth lumbar vertebra, the left kidney—from the eleventh thoracic to the upper border of the third lumbar vertebra. The kidney of a female lies one half vertebra distal to that of a male. In breadth the kidney lies between the lateral border of the psoas major muscle and the posterior border of the transversus abdominis muscle. The upper end of the kidney is closer to the midline than the lower end, i. e. the kidneys are tilted towards each other. The upper end of the posterior surface of the kidney is related to the diaphragm; the posterior surface adjoins the psoas muscle medially and the quadratus lumborum and the transversus abdominis muscles laterally. Both kidneys are situated in front of the twelfth rib which passes obliquely upwards and laterally in relation to their axis. The right kidney is crossed by the twelfth rib at the junction of its upper and middle thirds and only its superolateral part reaches the eleventh rib. The left kidney is crossed by the twelfth rib almost in the middle of its length and its supero-

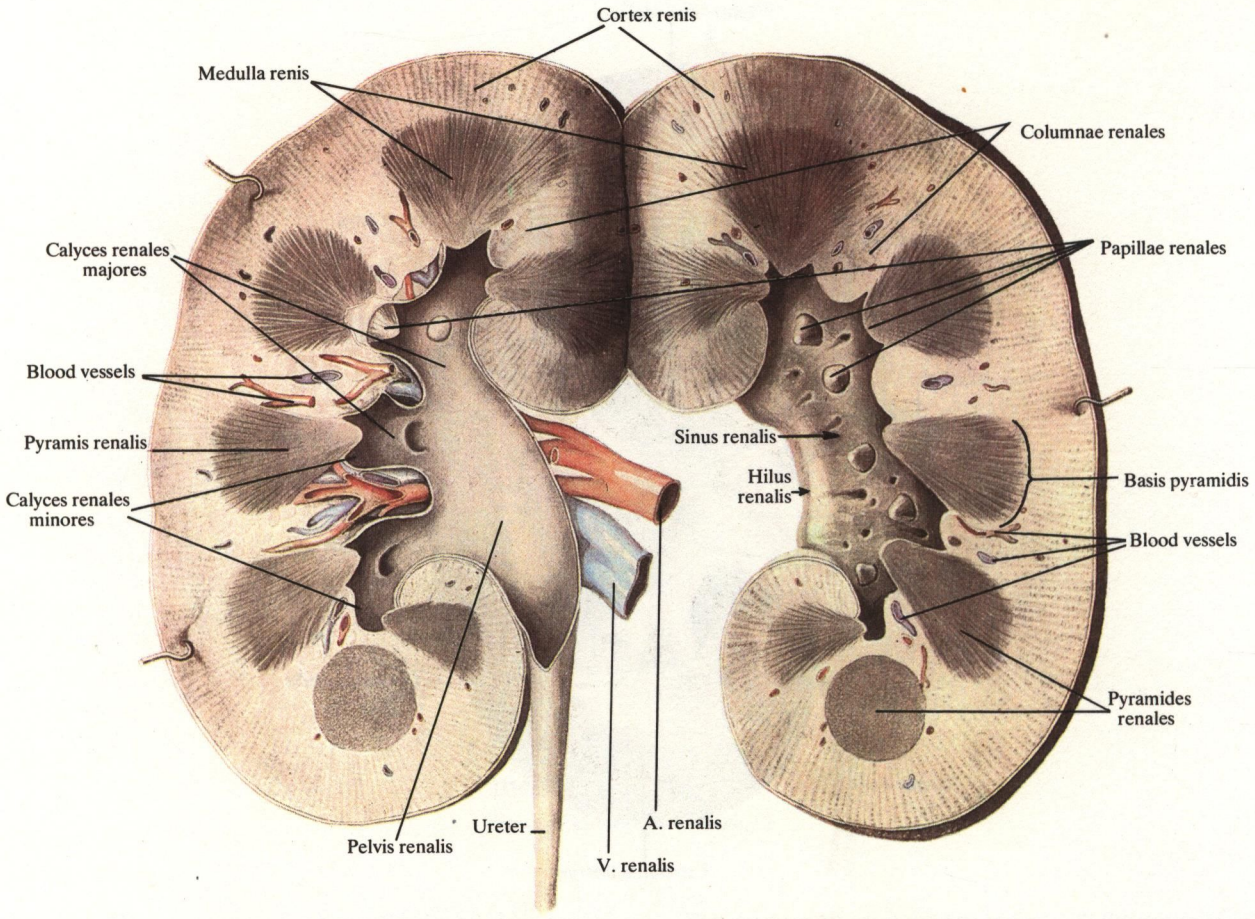

544. ***Right kidney (ren);*** section (represened semischematically) (4/5).

[Longitudinal (frontal) section. Renal calyces and pelves of ureters are opened.]

lateral portion is situated slightly above the level of the eleventh rib.

The right suprarenal gland lies directly on the upper end of the right kidney. Two-thirds of the anterior surface of the right kidney is in relation with the right lobe of the liver, below this level it is related to the right flexure of the colon. The medial surface and the hilum adjoin the second part of the duodenum. The anterior surface of the right kidney is covered by the peritoneum only where it is in contact with the liver.

The left suprarenal gland is situated on the upper end of the left kidney. The upper third of the anterior surface of the left kidney is in relation with the posterior wall of the stomach, the middle third is related to the tail of the pancreas which crosses transversely the hilum of the kidney. The upper half of the lateral border of the left kidney is in contact with the spleen. The lower third of the anteromedial portion of the left kidney faces the left mesenteric sinus and comes in contact here with the loops of the jejunum. The anterolateral part of the kidney is related to the left flexure of the colon. The parts of the anterior surface of the left kidney which are in relation with the stomach, spleen, and jejunum are covered by the peritoneum.

A variety of developmental anomalies and malposition of the kidneys are encountered. The position of the right kidney varies particularly due to descent of the colon. A single kidney is sometimes encountered instead of two kidneys; it is situated in the pelvis. An arched, or horseshoe kidney *(ren arcuatus)* occurs sometimes as a result of fusion of the lower ends of both kidneys.

Innervation: the coeliac and renal plexus *(plexus celiacus* et *renalis)*.

Blood supply: the renal artery *(arteria renalis)*.

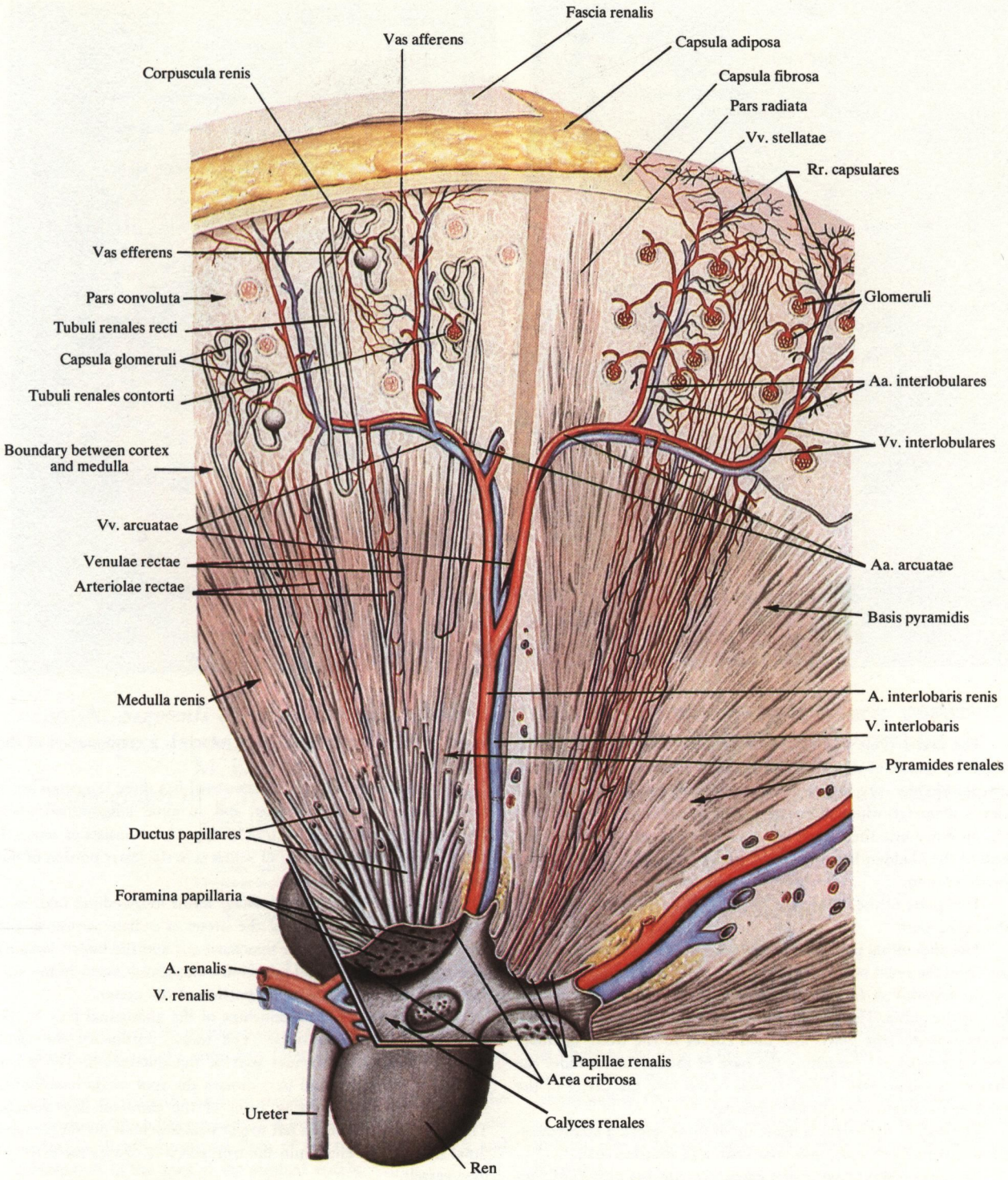

545. *Arrangement of renal tubules and vessels in kidney* (diagram).

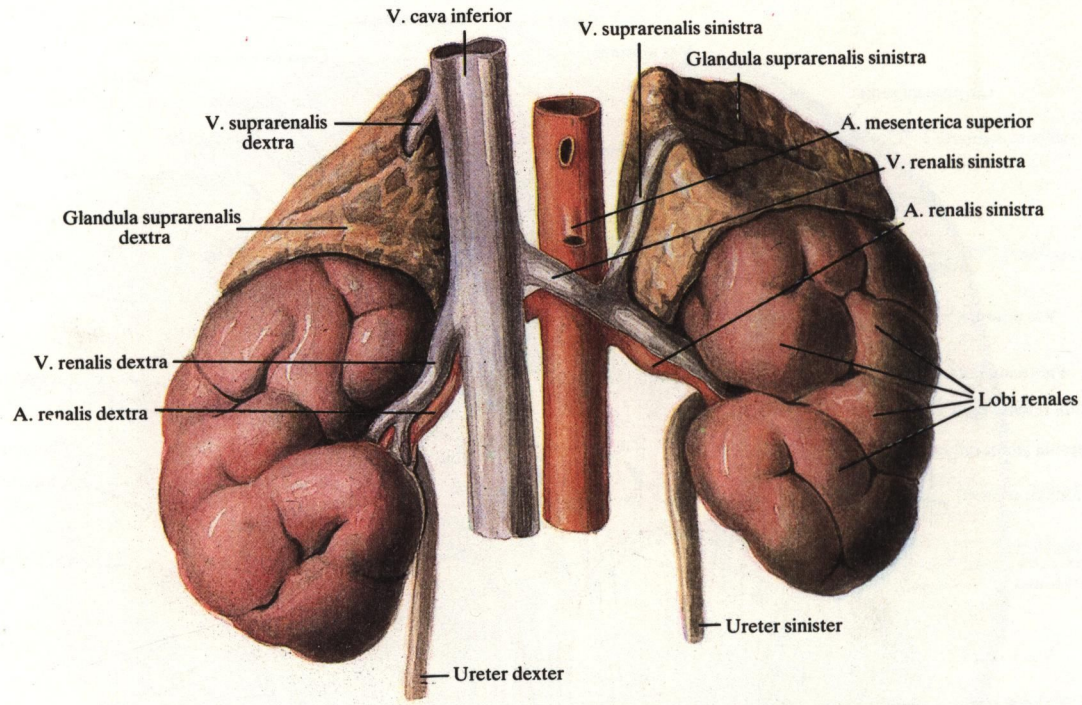

546. *Kidneys (renes) and suprarenal glands (glandulae suprarenales);* anterior aspect (3/2).

(Child's lobulated kidneys.)

THE URETERS

The **ureter** (Figs 534–539) is a paired retroperitoneal tubular organ by means of which the renal pelvis communicates with the urinary bladder. The ureter measures 30 to 35 cm in length but varies in diameter, which is 3–4 mm at its origin from the renal pelvis, on entry into the true pelvis, and where it passes through the wall of the bladder; between these narrowed portions the diameter reaches 9 mm.

Two parts of the ureter are distinguished: the abdominal and the pelvic part.

The **abdominal part** *(pars abdominalis)* forms a flexure at its origin from the renal pelvis. It turns downwards and medially to pass on the anterior surface of the psoas major muscle to the arcuate line of the pelvis. The **pelvic part** *(pars pelvina)* lies under the peritoneum of the true pelvis and then curves to the front, medially and downwards. On reaching the base of the urinary bladder the ureter pierces its wall obliquely and opens into the cavity of the bladder by means of a slit-like opening.

The wall of the ureter is made up of three layers: a connective-tissue adventitious coat, muscular coat, and mucous coat.

The **adventitious coat** *(tunica adventitia)* consists of fibrous connective tissue with an admixture of elastic fibres. Nerves and vessels of the ureter pass in the connective tissue. The ureter is invested in poorly developed fascia which is a continuation of the renal fascia.

The **muscular coat** *(tunica muscularis)* has three layers: an inner longitudinal, a middle circular, and an outer longitudinal layer. The last-named is not a continuous layer but consists of separate bundles, the greater number of which is in the lower portion of the ureter.

The **mucous coat** *(tunica mucosa)* forms longitudinal folds as a result of which the lumen of the ureter is stellate; nearer to the lower portions the folds are smoothed out and the lumen loses its stellate shape. A few small tubulo-alveolar glands occur in the mucous coat, mainly in the upper portion of the ureter.

The topographical relationships of the abdominal part of the right and left ureters differ. The initial portion of the right ureter is behind the second part of the duodenum. The lower portion of its abdominal part crosses the root of the mesentery. It enters the true pelvis in front of the common iliac vessels. The initial portion of the left ureter passes behind the duodenojejunal flexure. On entry into the true pelvis it crosses the external iliac vessels.

In the middle or upper third of their course the right and left ureters cross the testicular (or ovarian) vessels.

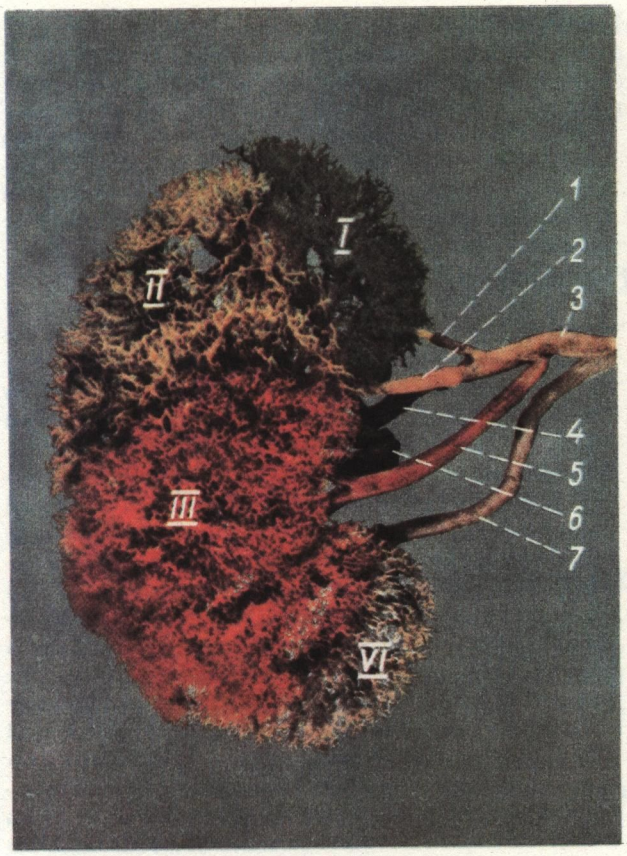

546A. *Segments of right kidney;* anterior aspect (specimen prepared by M. Burykh). (Photograph of polychromatic corrosion specimen.)

546B. *Segments of right kidney;* posterior aspect (specimen prepared by M. Burykh). (Photograph of polychromatic corrosion specimen.)

I—apical segment, territory of renal parenchyma supplied with blood by apical segmental artery
II—upper anterior segment, territory of renal parenchyma supplied with blood by upper anterior segmental artery
III—lower anterior segment, territory of renal parenchyma supplied with blood by lower anterior segmental artery
IV—lower segment, territory of renal parenchyma supplied with blood by lower segmental artery
V—posterior segment, territory of renal parenchyma supplied with blood by posterior segmental artery

1—apical segmental artery
2—upper anterior segmental artery
3—trunk of renal artery
4—posterior segmental artery
5—lower anterior segmental artery
6—renal vein
7—lower segmental artery (lower "accessory" renal artery to lower end of kidney)

The topographical relationships of the pelvic part of the right and left ureters are the same, but differ in males from those in females.

Before entering the bladder, the male ureter is crossed by the vas deferens which lies medially of it here; the site of entry into the bladder is slightly below the floor of the retrovesical pouch and corresponds to the apex of the seminal vesicle.

Descending on the wall of the true pelvis, the female ureter crosses the initial part of the uterine artery superficially and then stretches medially, downwards, and to the front in the para-uterine fat where at the level of the neck of the uterus it is crossed by the uterine artery. Still more to the front the ureter crosses the antero-lateral wall of the vagina and enters the urinary bladder.

Innervation: the renal, hypogastric, testicular (ovarian), and ureteric plexus [*plexus renalis, hypogastricus, testicularis (ovaricus)* et *uretericus*].

Blood supply: the renal and testicular (ovarian) arteries [*arteriae renalis* et *testicularis (ovarica)*].

THE URINARY BLADDER

The **urinary bladder** *(vesica urinaria)* (Figs 534–537, 547–549, 562, 563) is a hollow muscular organ of a flattened spherical shape situated in the cavity of the true pelvis directly behind the pubic symphysis. The size and shape of the bladder change depending on the amount of urine filling it. A bladder filled with urine is pear-shaped. Its wide part is directed upwards and to the back, the narrow part faces downwards and to the front. An empty bladder with relaxed walls has the shape of a saucer. The capacity of the bladder is 750 cm^3 on the average.

The urinary bladder has several parts continuous with one another. The main part is the **body of the bladder** *(corpus vesicae)*. The superoanterior part is the **apex of the bladder** *(apex vesicae)* which is easily distinguished in a filled bladder. It is continuous superiorly in the direction of the umbilicus with the **median umbilical ligament** *(ligamentum umbilicale medianum)* connecting the urinary bladder with the umbilicus. This ligament is the obliterated **urachus**. The posteroinferior part of the bladder which faces the rectum in a male (or the vagina in a female) is the **base of the bladder** *(fundus vesicae)* (Figs 548, 563), the least mobile part. The anteroinferior elongated part is the **neck of the bladder** *(cervix vesicae)* containing the **internal urethral orifice** *(ostium urethrae internum)*.

The anterior, posterior, and lateral walls are distinguished in the urinary bladder. The anterior wall corresponds to the area between the apex and neck; it faces the pubic symphysis, and when the bladder is filled it is situated behind the muscles of the anterior abdominal wall, namely the pyramidalis and rectus abdominis muscles. The posterior wall faces upwards into the cavity of the abdomen and is covered by the peritoneum.

The wall of the bladder consists of smooth muscular tissue and its cavity is lined with a mucous membrane. The bladder is covered partly by a connective-tissue coat and partly by a serous coat (peritoneum).

The **muscular coat** *(tunica muscularis)* is rather thick and made up of three layers (outer, middle, and inner) which merge with one another without distinct boundaries.

The outer longitudinal layer *(stratum externum)* begins on each side of the pubic symphysis from the inferior pubic ramus by the **pubovesical muscle** *(musculus pubovesicalis)*. This muscle runs back to the neck of the bladder and then on the inferior and posterior surfaces to the apex; when passing on the posterior surface of the bladder it gives off to the muscular coat of the rectum in males a paired **rectovesical muscle** *(musculus rectovesicalis)*. The analogous muscle in females passes to the neck of the uterus and from its posterior surface to the rectum and sacrum as the **rectouterine muscle** *(musculus rectouterinus)*.

The next, middle muscular layer of the bladder is situated deeper and is the strongest. It is the main component of the muscular wall. It is formed of circularly running (in the horizontal plane) bundles. In the region of the neck it forms the muscular sphincter of the urinary bladder.

The deepest, inner layer is the weakest. It consists of muscular fibres running longitudinally and partly obliquely and is developed only in the region of the base of the bladder.

The degree of development of the three muscular layers varies in the different areas of the bladder, while the muscular fibres running obliquely from one layer into another make the boundaries between them indistinct. Due to the irregular development of the layers some areas of the wall of a considerably stretched bladder may become thin and the overlying mucous coat is stretched out.

The **mucous coat** *(tunica mucosa)* consists of stratified transitional epithelium and has a **submucous coat** *(tela submucosa)*. The submucous coat is rich in fibrous connective tissue and pierced by fine and thick elastic fibres, as a result of which numerous folds form which repeat the contours of the muscular layer. In a filled bladder the folds are smoothed out.

In the anterior part of the base of the bladder are three openings: two **orifices of the ureters** *(ostia ureterum)* and one **internal urethral orifice** *(ostium urethrae internum)*. They are arranged in the angles of a triangular area called the **trigone of the bladder** *(trigonum vesicae)* which is the least changeable and most firmly fixed area of the bladder (Fig. 549). Within the boundaries of this triangle the mucous coat is devoid of the submucous coat and is fused intimately with the muscular coat forming no folds. The **orifices of the ureters** *(ostia ureterum)* form the right and left upper angles of the triangle. They are connected by the **ureteric fold** *(plica interureterica)* formed by the muscular fibres running from both ureters. At the apex of the triangle, which is situated anteriorly and inferiorly, is the crescent **internal urethral orifice** *(ostium urethrae internum)*. To the back of the orifice the mucous membrane forms an elevation called the **uvula of the bladder** *(uvula vesicae)* (Fig. 549) which is continuous with the **urethral crest** *(crista urethralis)*.

The superoposterior and partly the lateral surfaces of the urinary bladder are covered by the peritoneum. The **transverse vesical fold** *(plica vesicalis transversa)* forms where the peritoneum passes from the bladder to the posterior surface of the anterior abdominal wall. Posteriorly, on the level of the orifices of the ureters the peritoneum passes from the bladder to the rectum in males and to the uterus in females. The anterior, extraperitoneal, surface of the bladder is related to the pubic symphysis and superior pubic rami from which it is separated by a sheet of prevesical fascia. A filled bladder extends upwards from under the pubic symphysis behind the rectus abdominis muscles.

The base of the bladder in males is related to the seminal vesicles, the vasa deferentia, and partly the prostate; in the space between the seminal vesicles, the anterior wall of the ampulla of the rectum is separated from the base of the bladder by the peritoneum of the rectovesical pouch.

In females the base of the bladder is in relation with the neck of the uterus and the anterior wall of the vagina. The anteroinferior part of the bladder is in contact with the posterior portion of the superoanterior surface of the prostate in males and the urogenital diaphragm in females. The lower portions of the lateral walls

of the bladder, which are subperitoneal, partly come in contact with the floor of the pelvis; when the bladder is filled they come in contact with the obturator muscles; these portions are related to the vasa deferentia in males and the round ligaments of the uterus in females.

Innervation: the hypogastric and pelvic plexuses (*plexus hypogastrici superior* et *inferior*).

Blood supply: the vesical and middle rectal arteries (*arteriae vesicales* et *rectalis media*) in males; the uterine artery *(arteria uterina)* in females.

THE GENITAL ORGANS

The **male genital organs** *(organa genitalia masculina)* and the **female genital organs** *(organa genitalia feminina)* are differentiated due to the specific features of development, structure, and function. The reproductive gland, or gonad, is the organ which determines the sex of a person. In males this is the testis and in females the ovary *(ovarium)*. They are glands of mixed secretion. Like in the exocrine glands, germ, or sex cells (gametes) are produced in them (spermatozoa in the males and ova in the females), secreted, and are responsible for the reproduction process. Like the endocrine glands, the gonads produce sex hormones which enter the blood and influence the development of secondary sex characters and the function of the genital organs.

The genital organs, both male and female, are separated into internal and external.

THE MALE GENITAL ORGANS

Internal and external male genital, or reproductive, organs are distinguished. The **internal male genital organs** *(organa genitalia masculina interna)* are: the testis, the epididymis, the vas deferens *(ductus deferens)*, the seminal vesicle *(vesicula seminalis)*, the spermatic cord *(funiculus spermaticus)*, and the prostate *(prostata)*. The **external male genital organs** *(organa genitalia masculina externa)* are as follows: the penis, the male urethra *(urethra masculina)*, and the scrotum.

THE INTERNAL MALE GENITAL ORGANS

THE TESTIS

The testis (Figs 547, 550–554) is a paited gland situated in the lower part of the scrotum (see *The Reproductive Glands*, Vol. III).

It is an ellipsoid organ whose lateral and medial surfaces are slightly flattened. It measures 4.5 cm in length on the average, 3 cm in width, 2 cm in thickness, and weighs 25 to 30 g.

The testis has a **medial** and **lateral surfaces** (*facies medialis* et *lateralis*), which are continuous one with the other, a **front** and **posterior border** (*margo anterior* et *posterior*), and an **upper** and **lower extremity** (*extremitas superior* et *inferior*).

The testis is suspended on the spermatic cord (the left gland lower than the right) by its posterior border so that its upper extremity is tilted forwards and its lateral surface slightly to the back.

The posterior border bears the epididymis.

The testis is made up of parenchyma enclosed in a dense connective-tissue **tunica albuginea**; the **septa of the testis** *(septula testis)* (Fig. 553) stretch from it into the parenchyma and divide the gland into **lobes of the testis** *(lobuli testis)*. The septa run radially from the front border and medial and lateral surfaces to the posterior border of the testis and fuse in the upper part of the border to form the **mediastinum testis**. The mediastinum (Fig. 553) is a wedge-like thickening of the tunica albuginea and has a spongy structure. The lobes of the testis vary in number from 100 to 250 and are conical with the apex facing the mediastinum.

Each lobe contains three or four **convoluted seminiferous tubules** *(tubuli seminiferi contorti)* which measure 70 to 100 cm in length and 140 μm in diameter.

The convoluted tubules contain germ-forming cells (spermatogonia) from which spermatozoa develop. At the apex of the lobe three or four convoluted tubules unite to form the **straight seminiferous tubules** *(tubuli seminiferi recti)*. On entering the mediastinum testis, the straight tubules anastomose to form a network called the **rete testis**.

Up to 18 **efferent ductules** *(ductuli efferentes testis)* arise from the rete in the mediastinum, which pierce the tunica albuginea and enter the head of the epididymis.

The testis with the epididymis are invested in the **tunica vaginalis testis** which forms a closed serous cavity around them. Like all the intraperitoneal organs, the testis is directly covered by the **visceral layer** *(lamina visceralis)* which is continuous with the **parietal layer** *(lamina parietalis)* of the tunica vaginalis along the posterior border of the testis.

The visceral layer is intimately fused with the tunica albuginea for its entire length, except for an area on the posterior border which it leaves uncovered before passing over to the epididymis; nerves and vessels enter the testis through this area (Fig. 554).

The **epididymis** (Figs 547, 550–554) is an elongated paired structure situated along the posterior borders of the right and left

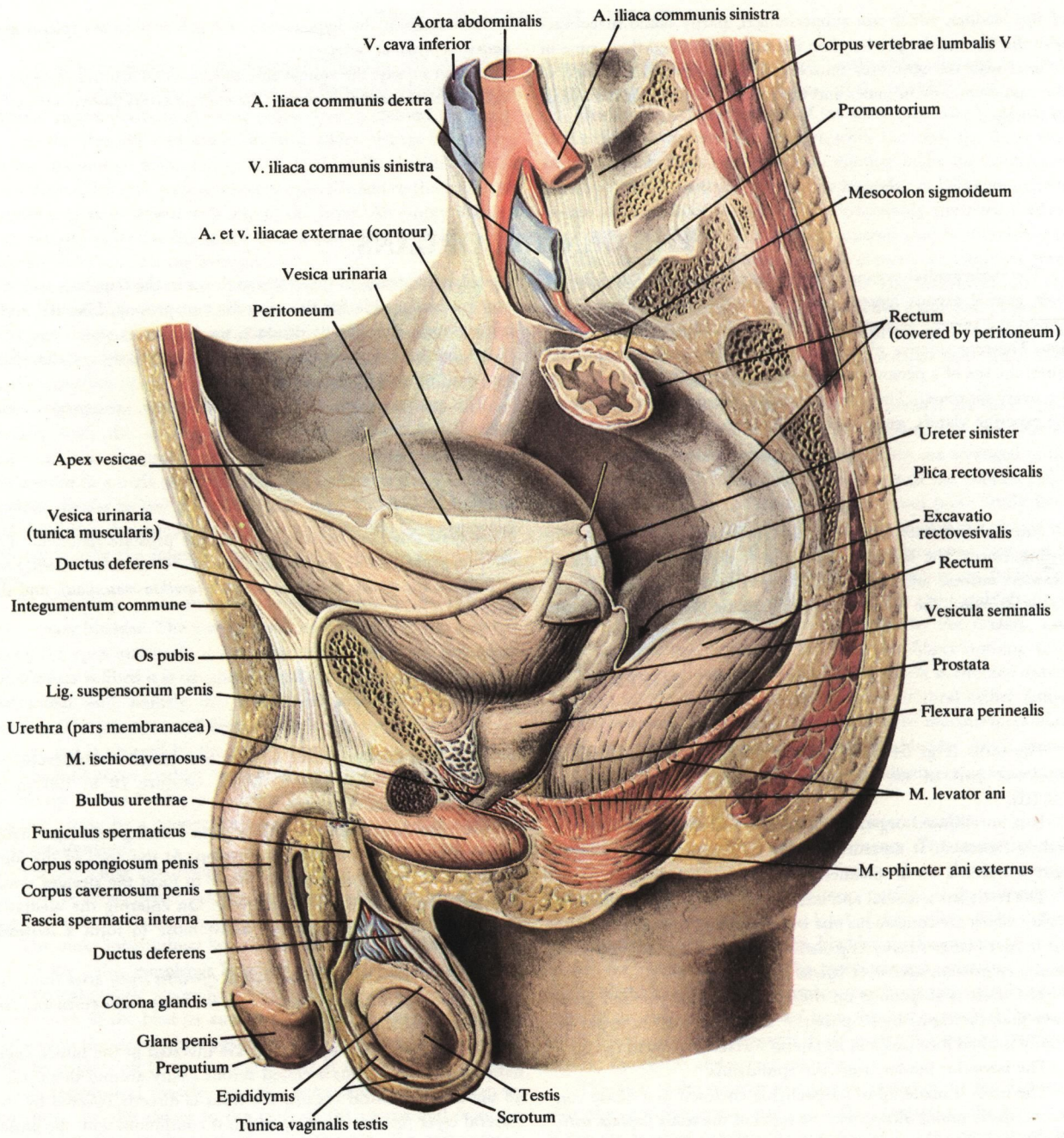

547. ***Male genital organs (organa genitalia masculina);*** left aspect (⅔).

(Left parts of the walls of the pelvis are removed.)

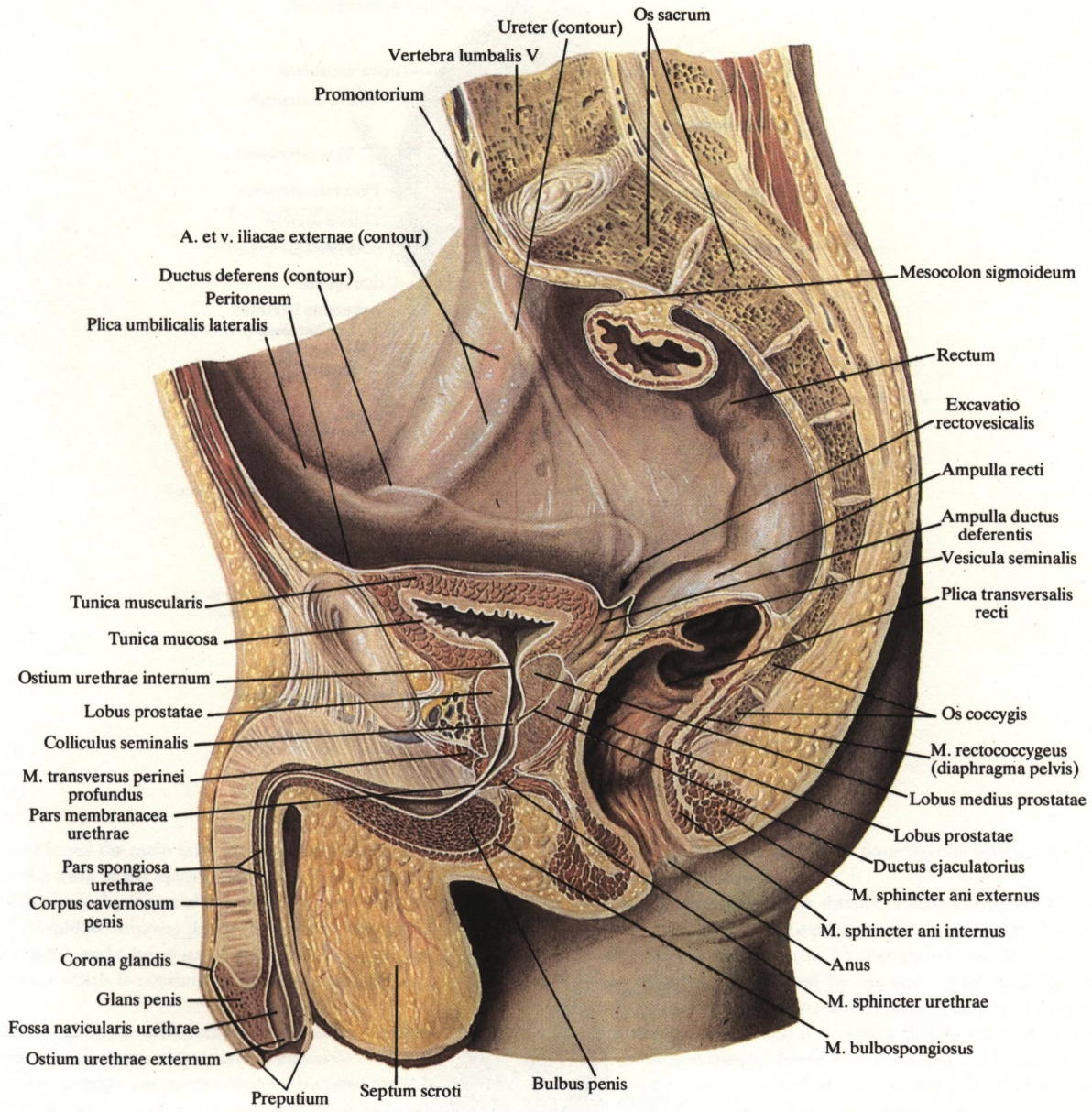

548. *Male genital organs (organa genitalia masculina);* from left side (⅔).

(Midsagittal section, right side.)

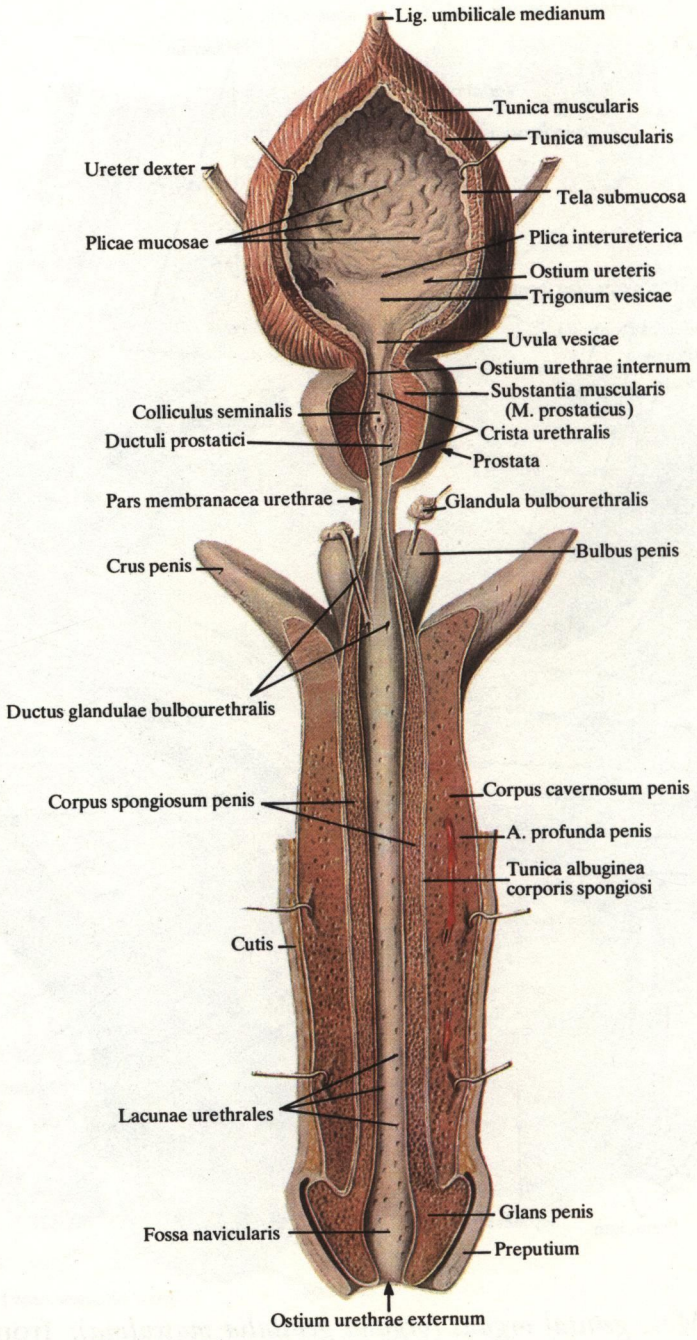

549. ***Male genital organs; urinary bladder, prostate, and corpora cavernosa*** (½).

(The bladder and urethra are opened.)

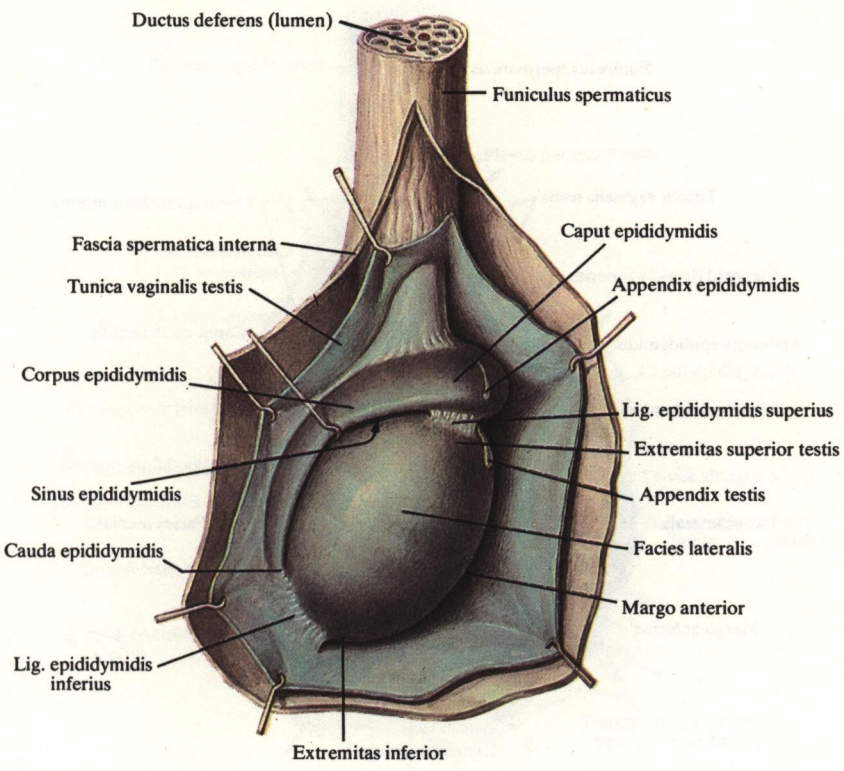

550. ***Right testis and epididymis;*** lateral aspect (1/1).

(The tunica vaginalis testis is coloured blue.)

testes. It forms the main bulk of the efferent ducts. It has an upper part—the **head of the epididymis** *(caput epididymidis)* which is wide, rather blunt and projects above the upper extremity of the testis, a trihedral middle thinnest part—the **body of the epididymis** *(corpus epididymidis)*, and a lower part—the **tail of the epididymis** *(cauda epididymidis)* which is continuous with the **vas deferens** *(ductus deferens)*.

The head of the epididymis is composed of **lobules of the epididymis** (*lobuli epididymidis* s. *coni epididymidis*).

A rudimentary connective-tissue structure is sometimes found attached to the head of the epididymis and is called the **appendix of the epididymis** *(appendix epididymidis)*, or on the upper end of the testis, in which case it is called the **appendix of the testis.** A remnant of the mesonephros sometimes occurs above the head; this is a small structure called the **paradidymis** which is made up of convoluted tubules.

Blind pouches called the **ductuli aberrantes** (*superior ductulus abberans* s. *ductulus abberans superior*) which have lost their connection with the vas deferens may be encountered in the epididymis.

The epididymis is covered by the visceral layer of the tunica vaginalis of the testis; since the serous layer penetrates between the body of the epididymis and the testis, a slit-like **sinus of the epididymis** *(sinus epididymidis)* forms here. The sinus is bounded above and below by serous folds called the **superior** and **inferior epididymal ligaments** (*ligamenta epididymidis superius* et *inferius*).

Innervation: the coeliac, renal, aortic, and hypogastric plexuses (*plexus celiacus, renalis, aorticus* et *hypogastricus*).

Blood supply: the testicular artery *(arteria testicularis)*.

THE VASA DEFERENTIA

The **vasa deferentia** *(ductus deferentes)* (Figs 547, 555, 556) are a pair of dense tubes measuring up to 50 cm in length, 3 mm in diameter and with a lumen of 0.5 mm, arising from the lower end of the tail of the epididymis and opening together with the seminal vesicles into the prostatic part of the urethra.

The vas deferens is made up of several parts. The first part,

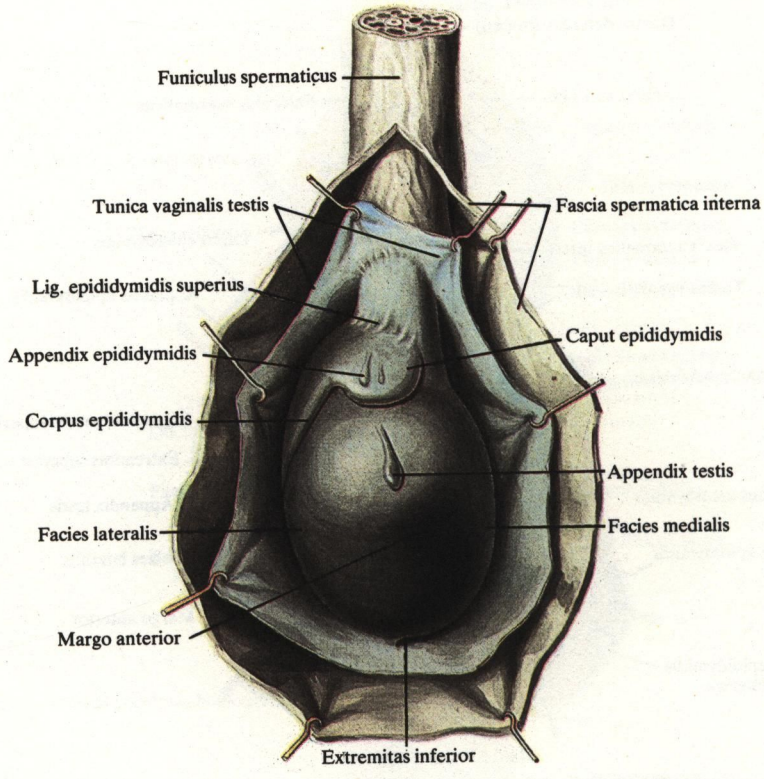

551. *Right testis and epididymis;* anterior aspect (1/1).

which is situated in the epididymis, is a greatly convoluted cylindrical tube.

The second part stretches as a component of the spermatic cord in the scrotum and then in the inguinal canal, subperitoneally, to the base of the bladder. It is an even white-coloured cylindrical tube.

The terminal part is dilated and called the **ampulla of the vas deferens** *(ampulla ductus deferentis)*. Its wall is marked by sac-like cavities which are called the **diverticula of the ampulla** *(diverticula ampullae)* and make the outer surface uneven.

The end part of the vas deferens narrows again and unites with the **excretory duct of the seminal vesicle** *(ductus excretorius vesiculae seminalis)* to form the **ejaculatory duct** *(ductus ejaculatorius)* (Fig. 556).

The vas deferens has an outer adventitious coat, a middle muscular coat, and an inner mucous coat. The **adventitious coat** *(tunica adventitia)* is formed of connective tissue with an admixture of elastic fibres and carries the vessels and nerve elements of the duct. The **muscular coat** *(tunica muscularis)* is the thickest part of the wall and consists of longitudinal outer and inner layers and a circular middle layer of smooth muscles. The **mucous coat** *(tunica mucosa)* is gathered in longitudinal folds and covered with double-layer prismatic epithelium overlying a connective-tissue lamina propria which is also rich in elastic fibres.

THE SPERMATIC CORDS

The **spermatic cord** *(funiculus spermaticus)* (Figs 550–553) is a paired rounded band measuring up to 18–20 cm in length.

The spermatic cord runs from the deep inguinal ring to the posterosuperior periphery of the testis. It suspends the testis and raises it to the inguinal canal by means of the cremaster muscle (see Vol. I, Fig. 304) enclosed in it.

The spermatic cord contains the vas deferens, the testicular artery, the venous pampiniform plexus, the lymph vessels of the testis, and the nerves, arteries, and veins of the vas deferens.

The components of the spermatic cord are enclosed into the common **coats of the spermatic cord and testis** (*tunicae funiculi spermatici* et *testis*). Their inner layer, which corresponds to the

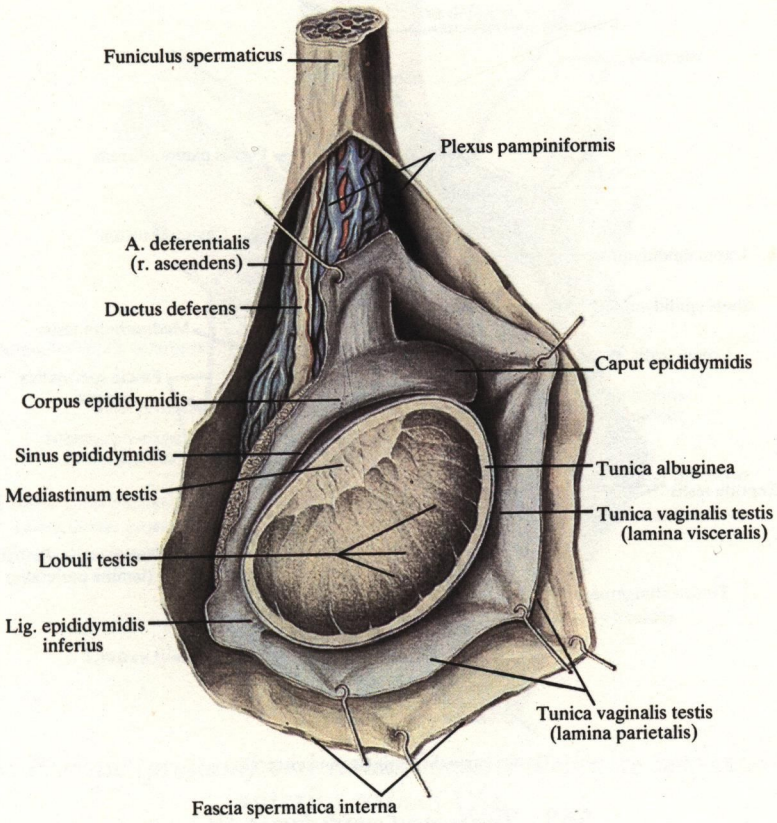

552. ***Right testis and epididymis;*** lateral aspect (1/1).

[The tunica albuginea and tunica vaginalis testis (its visceral layer) are partly removed.]

transversalis fascia of the abdomen, is called the **internal spermatic fascia** *(fascia spermatica interna)*.

The **cremaster muscle** *(musculus cremaster)* which raises the testis lies on this common coat. Its bundles are bound by connective-tissue fibres forming the **cremaster fascia** *(fascia cremasterica)*. The fascia together with the muscle and the adjoining tissues is enclosed in the **external spermatic fascia** *(fascia spermatica externa)* which is a continuation of the intercrural fibres *(fibrae intercrurales)* of the aponeurosis of the external oblique muscle of the abdomen.

On emerging from the superficial inguinal ring part of the spermatic cord lies in the scrotum, which structure is described below.

THE SEMINAL VESICLES

The **seminal vesicle** *(vesicula seminalis)* (Figs 547, 555, 556) is a paired organ situated behind and to both sides of the base of the bladder, in front of the rectum. It is a sacculated blind tube measuring up to 12 cm in length and 6–7 mm in thickness which forms several coils (genua) packed together and bound by connective tissue. When uncoiled (not separated) the seminal vesicle has the appearance of an elongated body rather flattened in the anteroposterior direction and measuring up to 5 cm in length, up to 2 cm in width, and 1 cm in thickness. A wide part facing upwards and laterally, and a narrow part facing downwards and medially and called the **duct of the seminal vesicle** *(ductus excretorius)* are distinguished. The medial wall of the vesicle facing the duct is thicker than the lateral wall.

The cavity of the seminal vesicle is a tortuous canal with lateral pockets which form a labyrinth on section. The wall is composed of elastic, smooth-muscle, and collagen fibres forming the **muscu-**

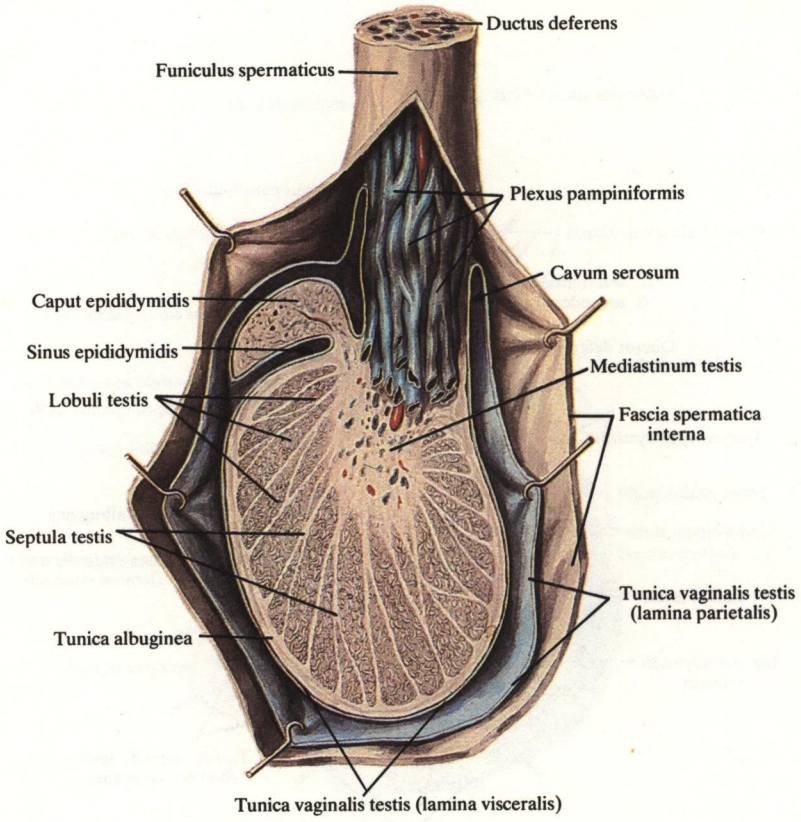

553. *Testis and epididymis* ($^1/_1$).

(Longitudinal section.)

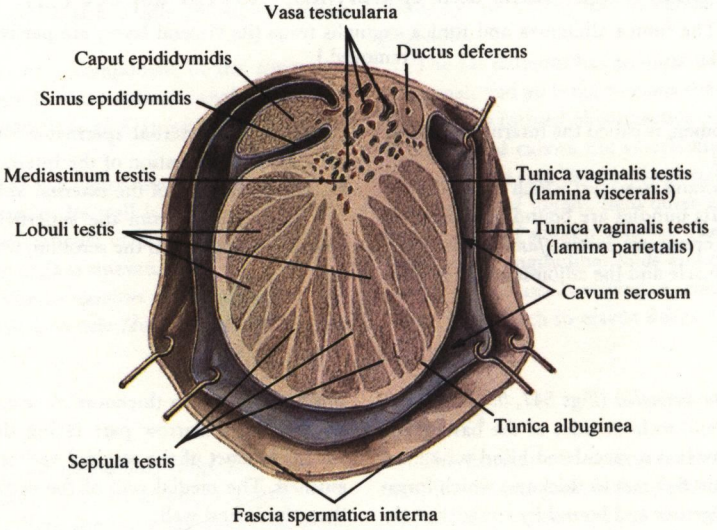

554. *Testis and epididymis* ($^3/_2$).

(Transverse section.)

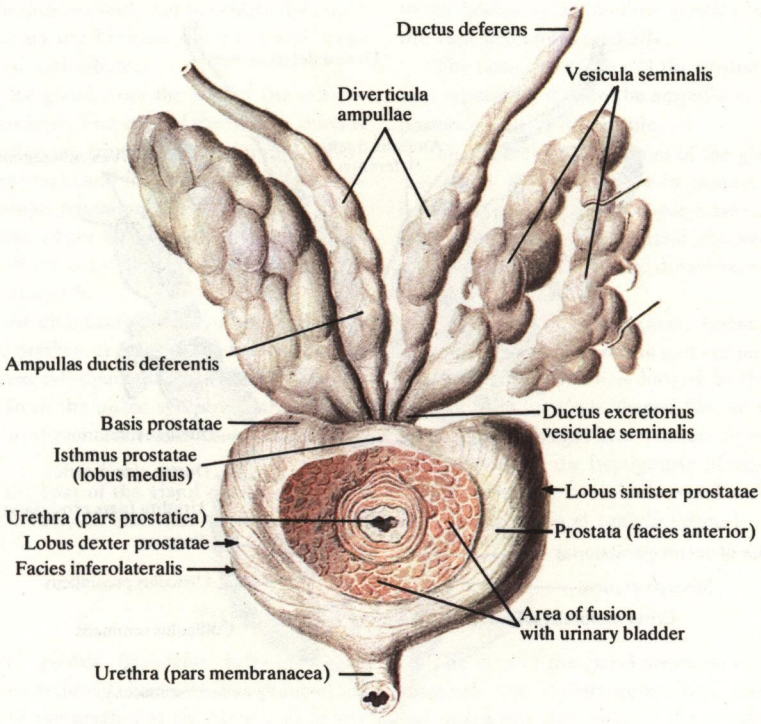

555. ***Prostate (prostata) and seminal vesicles (vesiculae seminales);*** anterior aspect (1/1).

(The left seminal vesicle is dissected.)

lar coat *(tunica muscularis)*. The cavity is lined by a **mucous coat** *(tunica mucosa)* forming elevations of various shape which sometimes fill the lumen of the vesicle. Each seminal vesicle is enclosed in an **adventitious coat** *(tunica adventitia)*.

The anterior surface of the seminal vesicle is related to the base of the bladder, the posterior surface—to the ampulla of the rectum from which it is separated by the rectovesical septum. Medial to the vesicle is the ampulla of the vas deferens *(ampulla ductus deferentis)*.

At the base of the prostate the duct of the vesicle merges with the distal end of the ampulla to form a common **ejaculatory duct** *(ductus ejaculatorius)* which passes through the body of the prostate and opens slit-like on the surface of the mucous coat of the prostatic part of the urethra, lateral to the seminal colliculus *(colliculus seminalis)*.

Innervation: the hypogastric and pelvic plexuses (*plexus hypogastrici superior* et *inferior*).

Blood supply: the superior and middle rectal, inferior vesical arteries, and the artery of the vas deferens (*arteriae rectales superior* et *media*, *vesicalis inferior*, *ductus deferentis*).

THE PROSTATE

The **prostate** *(prostata)* (Figs 547–549, 555, 556) is an unpaired organ of glandular and muscular (smooth) tissue. It is situated in the lower part of the cavity of the true pelvis under the urinary bladder, and between the bladder, the anterior wall of the rectum, and the anterior part of the urogenital diaphragm. The gland embraces the beginning of the urethra, its prostatic part *(pars prostatica)*, and the ejaculatory ducts. The prostate resembles a chestnut in shape and has a narrower part called the **apex** *(apex prostatae)* which is directed downwards at the urogenital diaphragm, and a wide concave part directed at the urinary bladder which is called the **base** *(basis prostatae)*. The **anterior surface of the prostate** *(facies anterior prostatae)* faces the pubic symphysis, the **posterior surface of the prostate** *(facies posterior prostatae)* faces the ampulla of the rectum. The rounded **inferolateral surfaces** *(facies inferolaterales)*

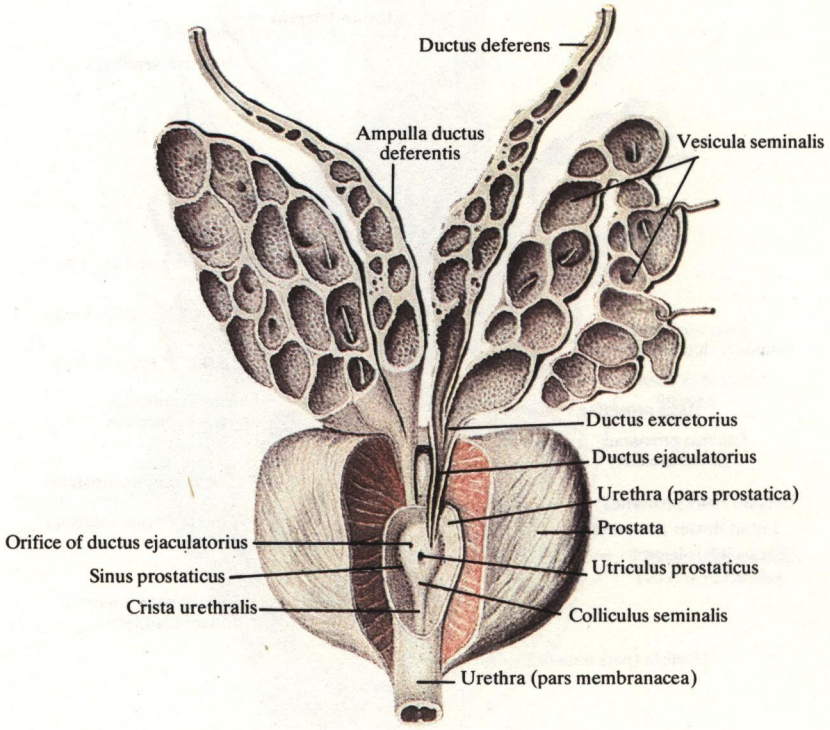

556. ***Prostate (prostata) and seminal vesicles (vesiculae seminales);*** anterior aspect (1/1).

[The seminal vesicles and the ampulla of vas deferens *(ampulla ductus deferentis)* are opened; the anterior parts of the prostate are partly removed; the prostatic part of the urethra is opened.]

are also distinguished in the prostate, which are directed to the right and left sides, to the levator ani muscles respectively.

The prostate is made up of the **right** and **left lobes** (*lobus dexter* et *lobus sinister*) which are separated along the posterior surface of the gland by an indistinct groove and the **isthmus of the prostate** *(isthmus prostatae)*, or the median lobe *(lobus medius)*.

The isthmus of the prostate is an area bounded anteriorly by the place of entry of the neck of the bladder into the base of the gland and posteriorly by the site of entry of the right and left ejaculatory ducts. At elderly age the isthmus grows considerably in size and in such instances is known as the **median lobe of the prostate** *(lobus medius prostatae)* (Fig. 555).

The urethra passes through the anteroinferior part of the gland, piercing its apex in such a manner that the greater part of the prostate is under the urethra and the lesser part is above it. The ejaculatory ducts run downwards and from back to front through the base of the gland.

The prostate has a transverse diameter of about 4 cm, a vertical diameter of 3 cm, and an anteroposterior diameter of 2 cm; it weighs 20 g on the average. The size and weight of the prostate change with age: it is small in children but may reach the size of an egg in the elderly. It develops completely by the age of 17.

The prostate is made up of **glandular substance** *(substantia glandularis)* and **muscular tissue** *(substantia muscularis)*.

The glandular substance, however, is irregularly arranged in the organ: it prevails over the connective tissue in the direction of the rectum but is developed less than the muscular tissue in the direction of the urethra.

The glandular substance surrounds the prostatic part of the urethra and consists of 30 to 50 branching tubuloacinar **prostatic ducts** *(ductuli prostatici)* which are lined with a double-layer cuboidal epithelium.

The bulk of prostatic ducts and the longest of them are found in the posterior and lateral parts of the gland, while only a few, and the shortest ducts are in the anterior part; the median, closest to the front area is devoid of the ducts and contains muscular tissue only.

The gland is invested in a capsule from which connective-tis-

sue elastic fibres and smooth muscles arise and penetrate the gland forming its stroma. The stroma lies between the ducts and separates the glandular substance into lobules.

Muscle fibres pass into the gland from the wall of the urinary bladder which is related to its base. The apex of the gland, which is lodged in the urogenital diaphragm, contains striated muscle fibres running into it from the diaphragm and forming part of the voluntary **sphincter urethrae muscle** *(musculus sphincter urethrae)*. The orifices of the prostatic ducts, about 30 in number, open on the surface of the mucous coat of the prostatic part of the urethra, on the seminal colliculus and around it.

The anterior surface of the gland is formed by its smallest portion situated in front of the urethra; it faces the pubic symphysis. The **puboprostatic** (or **pubovesical**) **ligaments** (*ligamenta puboprostatica* s. *pubovesicalia*) stretch from the pubic symphysis and related part of the tendinous arch to the anterior and lateral surfaces of the gland.

The anterior surface of the base of the gland comes in contact with the lower part of the bladder; the posterior surface is related to the bodies of the seminal vesicles laterally and the ampullae of the vasa deferentia medially.

The posterior surface of the prostate is in relation with the septum separating it from the ampulla of the rectum and forming the posterior wall of its capsule.

The inferolateral surfaces of the gland, which are separated by the wall of the capsule, are in contact with the medial borders of both levator ani muscles whose contraction may raise the prostate. Under the capsule of the gland pass veins belonging to the venous plexus into which the deep dorsal vein of the penis drains in front (Fig. 561).

The isthmus of the prostate *(isthmus prostatae)* is related to the posterior wall of the urethra and contains the prostatic utricle *(utriculus prostaticus)* which is lodged in the seminal colliculus of the urethra. The utricle is shaped like an elongated pouch measuring up to 1 cm in length and 1–2 mm in width.

Innervation: the hypogastric plexus *(plexus hypogastricus)*.

Blood supply: the middle rectal and inferior vesical arteries (*arteriae rectalis media* et *vesicalis inferior*).

THE BULBO-URETHRAL GLANDS

The two **bulbo-urethral glands** *(glandulae bulbo-urethrales)* (Figs 549, 557) are pea-shaped yellowish-brown bodies situated behind the membranous part of the urethra at the blind end of the bulb of the penis. They are embraced by the bundles of the deep transverse perinei muscle *(musculus transversus perinei profundus)*.

The separate lobules of the gland are joined by dense connective tissue. The ducts of each lobule fuse to form the common **duct of the bulbo-urethral gland** *(ductus glandulae bulbourethralis)* which is surrounded by the fibres of the sphincter urethrae muscle *(musculus sphincter urethrae)*.

The duct of the gland measures up to 6 cm in length. It passes anteriorly and slightly downwards, pierces the bulb of the penis, and opens into the cavity of the urethra. Sometimes the right and left glands are joined to one another by fine muscular bundles. Accessory glands are encountered in some cases.

Innervation: the hypogastric plexus *(plexus hypogastricus)*.

Blood supply: the artery of the bulb of the penis *(arteria bulbi penis)* which arises from the internal pudendal artery *(arteria pudenda interna)*.

THE EXTERNAL MALE GENITAL ORGANS

THE PENIS

The **penis** (Figs 547–549, 557–561) is for the most part formed of erectile tissue which is arranged in the form of three bodies: a paired **corpus cavernosum penis** and an unpaired **corpus spongiosum penis**. The posterior part of the penis has an immobile area which is covered by the skin of the scrotum and attached to the anterior surface of the pubis; this is the **root of the penis** *(radix penis)*. The **body of the penis** *(corpus penis)* and the **glans penis** are distinguished.

The body of the penis has an upper (anterior) surface which is called the **dorsum of the penis** *(dorsum penis)*, and a lower (posterior) surface known as the **urethral surface** *(facies urethralis)*.

The glans is the free end of the penis. It is shaped like a cone slightly flattened at the top and bottom. Its lower surface is also flattened. The posterior, rising margin of the glans is thickened to form the **corona glandis** which is separated from the body by a shallow groove called the **neck of the penis** *(collum glandis)*.

The **external orifice of the urethra** *(ostium urethrae externum)* opens on the tip of the glans (Fig. 549).

The skin of the penis, being a continuation of the skin of the pubic elevation and scrotum, is thin and stretchable; it is separated from the underlying fascia by loose areolar tissue and is consequently easily movable. The skin on the glans penis is also thin but intimately fused with the underlying tunica albuginea of the corpora cavernosa and is therefore immobile. In the region of the neck of the penis the skin forms a fold which overlaps the glans to a variable extent. This fold is called the **prepuce** *(preputium)*. A preputial sac open to the front thus forms between the glans and the prepuce. The prepuce, therefore, has two skin surfaces: an inner,

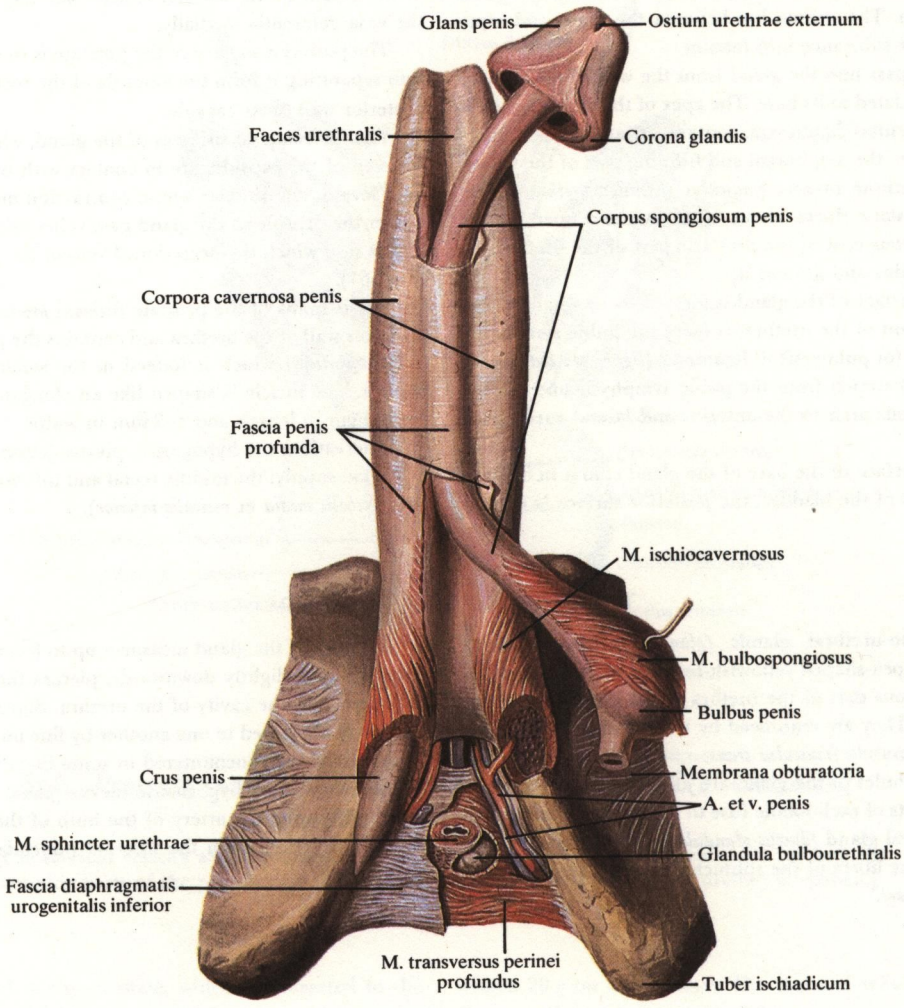

557. ***Corpora cavernosa and corpus spongiosum penis;*** anteroinferior aspect (¾).

(Corpus spongiosum with urethra is partly separated from corpora cavernosa penis.)

more delicate, facing the glans, and an outer, thicker skin. On the lower surface of the glans the prepuce forms a longitudinal fold called the **frenulum of the prepuse** *(frenulum preputii)* by means of which the skin is joined to the contralateral surface of the preputial sac.

The **corpora cavernosa penis** are almost cylindrical structures with pointed anterior and posterior ends. Each corpus cavernosum arises by its posterior end, called the **crus of the penis** *(crus penis)*, from the periosteum of the medial border of the inferior pubic ramus and the ramus of the ischium in the region of the subpubic angle *(angulus subpubicus)*. The medial surfaces of both corpora cavernosa fuse anteriorly. Their inferior surface bears the urethral groove in which the corpus spongiosum is lodged and attached to it by dense connective tissue. The superior surface of the corpora cavernosa carries a groove transmitting the dorsal vessels and nerves. The glans is fitted to the anterior ends of the corpora cavernosa like a cap.

Each corpus cavernosum is enclosed in a dense 2-mm thick connective-tissue capsule called the **tunica albuginea corporis cavernosi** which gives off into it **trabeculae of the corpora cavernosa**

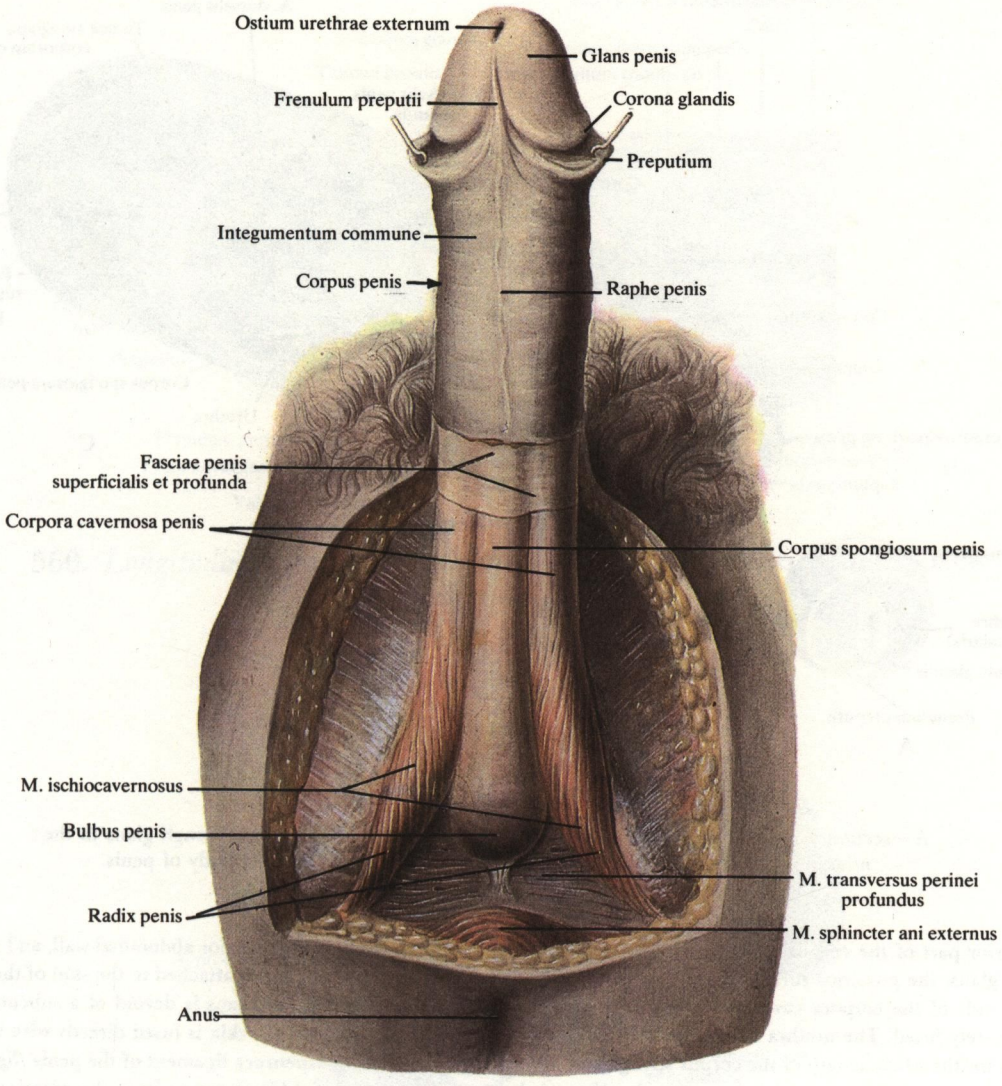

558. *Penis;* inferoanterior aspect (¾).
(The skin and fascia of the penis are partly removed.)

(trabeculae corporis cavernosi); the trabeculae isolate spaces filled with venous blood in the corpus cavernosum, which are known as **venous spaces of the corpora cavernosa** *(cavernae corporis cavernosi)*. Where the right and left corpora cavernosa meet, the tunica albuginea sends off the median **septum of the penis** *(septum penis)* which separates them. The septum has openings through which the vessels of the corpora cavernosa communicate.

The deep artery of the penis *(arteria profunda penis)* passes in the centre of each corpus cavernosum. The blood from the corpora cavernosa drains into the unpaired deep dorsal vein of the penis *(vena dorsalis penis profunda)* which lies on the dorsum of the penis between the two dorsal arteries of the penis *(arteriae dorsales penis)*.

The **corpus spongiosum penis** is much smaller in bulk than the corpora cavernosa and is flattened anteroposteriorly; its posterior end is thickened to form the **bulb of the penis** *(bulbus penis)*.

The bulb is related to the urogenital diaphragm. Its two halves are distinctly outlined because they are adjoined laterally by the ischiocavernosus muscles *(musculi ischiocavernosi)* and covered by the bulbospongiosus muscles *(musculi bulbospongiosi)*.

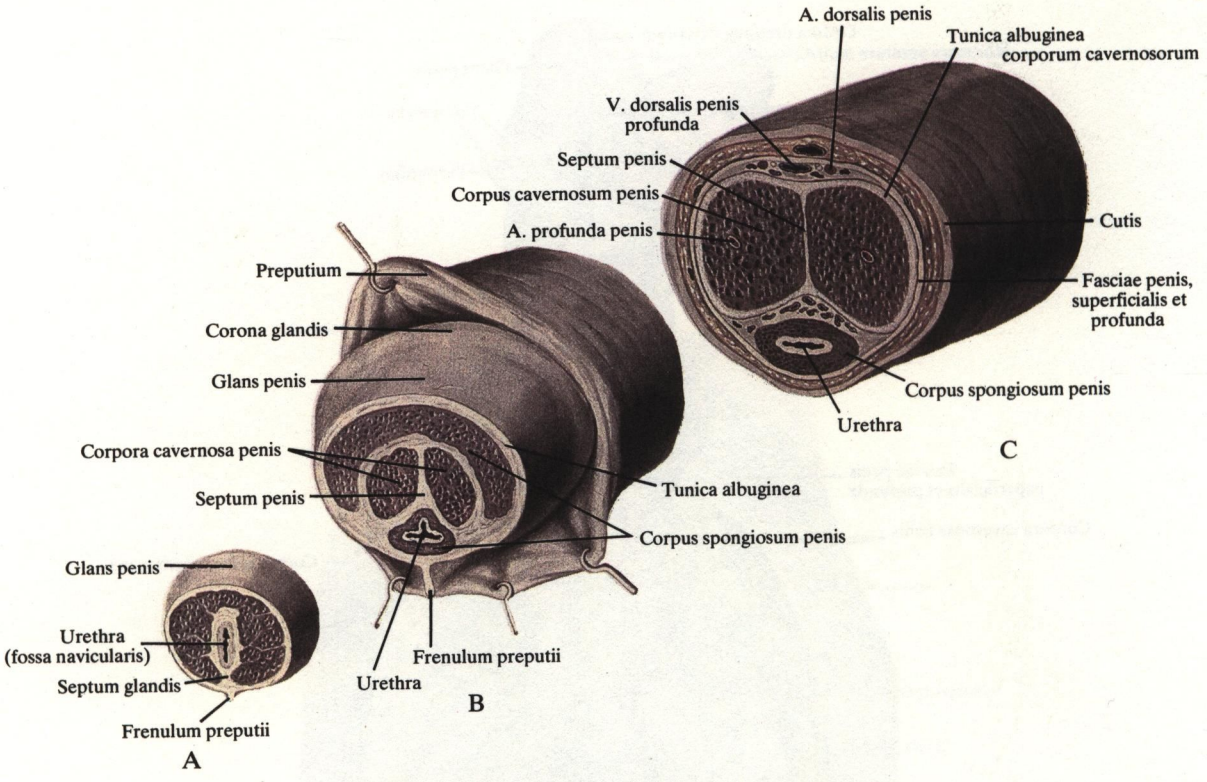

559. ***Transverse sections of penis*** **(3/2).**

A—section through glans near the external orifice of urethra; B—section through glans in the middle of the fossa terminalis; C—section through middle parts of body of penis.

The anterior part of the corpus spongiosum penis is continuous with the glans; the posterior surface has a depression lodging the anterior ends of the corpora cavernosa penis with which the glans is intimately fused. The urethra enters the bulb from above and stretches for the whole length of the corpus spongiosum to the tip of the glans on which it opens by the external orifice of the urethra *(ostium urethrae externum)*. The corpus spongiosum is invested in a thin tunica albuginea. The tunica albuginea of the glans gives rise to the **septum of the glans** *(septum glandis)* which stretches on the midline to the wall of the urethra.

The tunica albuginea of the corpus spongiosum is covered by the **superficial fascia of the penis** *(fascia penis superficialis)* which is a continuation of the fascia of the perineum *(fascia perinei)*, the superficial fascia of the anterior abdominal wall, and the dartos muscle of the scrotum, and is attached to the skin of the penis by loose connective tissue. The glans is devoid of a subcutaneous connective-tissue layer and the skin is fused directly with the tunica albuginea. A short **suspensory ligament of the penis** *(ligamentum suspensorium penis)* (Fig. 547) stretches from the anterior surface of the pubic symphysis to the dorsum of the penis. It is formed of thick elastic fibres arising from the superficial abdominal fascia, and is interlaced with the tunica albuginea. Another ligament, the **fundiform ligament of the penis** *(ligamentum fundiforme penis)*, runs downwards from the linea alba and embraces the penis on the sides. Its fibres enter the scrotum and interlace with the dartos muscle.

THE MALE URETHRA

The **male urethra** *(urethra masculina)* (Figs 548, 549, 560) is a canal measuring 20 to 23 cm in length on the average. It is divided into three parts: prostatic part *(pars prostatica)*, membranous part *(pars membranacea)*, and spongy part *(pars spongiosa)*. It begins from the urinary bladder by the **internal urethral orifice** *(ostium urethrae internum)* and stretches to the **external urethral orifice** *(ostium urethrae externum)* on the tip of the glans.

The part of the urethra between the internal orifice and the

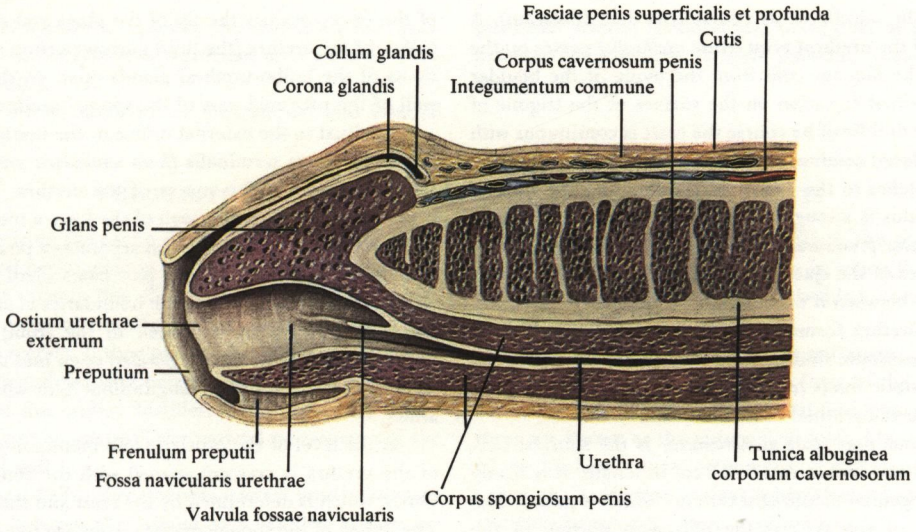

560. *Longitudinal section through anterior parts of penis, right side;* from left side (3/2).

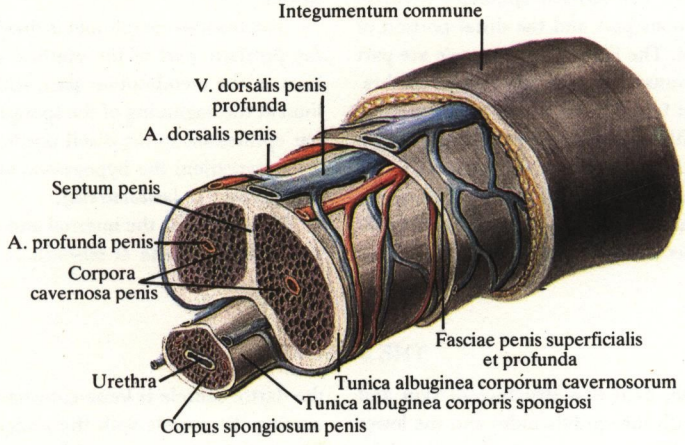

561. *Corpora cavernosa and corpus spongiosum penis* (4/3).

seminal colliculus *(colliculus seminalis)* is called the posterior urethra, the distal part is the anterior urethra.

The urethra describes an S-shaped course: the first, prostatic, part together with the membranous and the distal portion of the spongy part forms a posteriorly convex arch which bends round the pubic symphysis inferiorly to form the subpubic curvature. The proximal portion of the spongy part, passing through the part of the penis which is fastened by ligaments, forms with the flaccid part of the penis a second curvature which is convex anteriorly—this is the prepubic curvature.

The urethra is divided into the three parts because of the specific features of the structures surrounding it.

The **prostatic part** *(pars prostatica)* pierces the prostate from above, from the back downwards, and forwards. It is 3–4 cm in length and begins by its narrow part from the internal urethral orifice (the first narrow portion of the channel). A dilatation of the

urethra forms in the middle of its course (the first dilatation). A median fold called the **urethral crest** *(crista urethralis)* passes on the posterior wall of the mucous coat from the uvula of the bladder which is a longitudinal elevation on the surface of the trigone of the bladder. In the middle of its course the crest is continuous with a longitudinally placed **seminal colliculus** *(colliculus seminalis)*; distally the crest stretches to the membranous part. On the apex of the seminal colliculus is a longitudinal pouch known as the **prostatic utricle** *(utriculus prostaticus)*. On either side of the urethral crest are the orifices of the ejaculatory ducts. To both sides of the seminal colliculus, between it and the wall of the urethra, the mucous coat of the urethra forms folds. The groove between these folds is called the **prostatic sinus** *(sinus prostaticus)* and contains the orifices of the prostatic ducts *(ductuli prostatici)*; some of the ducts sometimes open on the seminal colliculus itself.

The **membranous part** *(pars membranacea)* is the shortest portion of the urethra and measures 1.5–2.0 cm in length. It is firmly attached to the urogenital diaphragm through which it passes. The proximal segment of this part is the narrowest portion of the urethra (the second narrow portion); the distal segment passing into the spongy part becomes wider.

The internal orifice of the urethra and the proximal segment of the prostatic part are encompassed by smooth muscle fibres forming the internal urethral sphincter; these fibres are a continuation of the muscles of the trigone of the bladder and interlace with the muscular tissue of the prostate. The striated sphincter urethrae muscle surrounds the membranous part and the distal portion of the prostatic part of the urethra. The fibres of this muscle are part of the deep transverse perinei muscle, due to which the membranous part is held fast at the exit from the pelvis, its mobility being still less because part of the fibres of the urogenital diaphragm pass to both the prostatic and spongy parts of the urethra.

The **spongy part** *(pars spongiosa)* is the longest portion of the urethra and measures 17–20 cm in length. It begins from the widest portion of the urethra (the second dilataion) lodged in the bulb of the penis, reaches the tip of the glans and ends at the external orifice of the urethra (the third narrow portion of the urethra). The ducts of the bulbo-urethral glands open on the posterior (lower) wall of the proximal part of the spongy urethra.

Proximal to the external orifice of the urethra is a sagittal dilatation, the **fossa terminalis** *(fossa navicularis urethrae)*, which is the third dilatation in the course of the urethra. The mucous membrane forms on the upper wall of the fossa a transverse **valvula fossae navicularis** (Fig. 560), which separates a pouch open anteriorly. The upper wall of the spongy part bears small transverse folds arranged in two rows forming the boundaries of small (0.5 mm) **lacunae urethrales** which are open to the front; the tubulo-acinar **urethral glands** *(glandulae urethrales)* open into them (Fig. 549). The walls of the channel form longitudinal folds which make it stretchable.

At the level of the prostatic and membranous parts the lumen of the urethra is crescent-shaped with the concavity directed upwards, which is determined by the crest and the seminal colliculus. The lumen of the spongy urethra is shaped like a vertical slit in the proximal portion, a transverse slit in the distal portion, and an S-like slit in the region of the glans.

The capsule of the urethra is composed of elastic fibres.

Only the prostatic and membranous parts have a pronounced muscular layer; in the spongy part the mucous membrane is fused with the erectile tissue to which its smooth muscular fibres belong.

The mucous membrane is lined with transitional epithelium in the prostatic part of the urethra, with stratified columnar epithelium in the membranous part, with single-layer columnar epithelium at the beginning of the spongy part, and with stratified columnar epithelium in the distal portion.

Innervation: the hypogastric and lumbosacral plexuses (*plexus hypogastricus* et *lumbosacralis*).

Blood supply: the internal and external pudendal arteries (*arteriae pudendae interna* et *externa*).

THE SCROTUM

The **scrotum** (Figs 547, 548, 575) is a structure of skin and muscles containing the testes with the epididymides and the lower portion of the spermatic cords. It occupies the anterior part of the perineal region behind the penis; it consists of a skin covering and several layers of capsules.

The skin of the scrotum is a direct continuation of the skin of the penis; it is thin, devoid of fat, wrinkled, darker than the skin of the abdomen and thighs, and covered sparsely with hairs. Many sweat and sebaceous glands are embedded in the skin. The **raphe of the scrotum** *(raphe scroti)* is a ridge of skin running in the anteroposterior direction on the midline from the root of the penis to the perineum. Under the skin is the **dartos muscle** *(tunica dartos)* composed of a network of smooth muscle fibres. It is fused with the skin by a very great number of trabeculae. Contraction of this muscle gathers the skin of the scrotum into numerous folds. Under the dartos muscle is loose connective tissue devoid of fat and connecting the muscle with the underlying **external spermatic fascia** *(fascia spermatica externa)* which is a continuation of the intercrural fibres of the aponeurosis of the external oblique muscle of the abdomen, and covering both the **cremaster muscle** *(musculus cremaster)* and the **cremaster fascia** *(fascia cremasterica)*.

The next layers, which are described above and related to the scrotum as the receptacle of the testes, are as follows: the **internal spermatic fascia** *(fascia spermatica interna)*, next comes the **tunica vaginalis testis** in which a **parietal layer** *(lamina parietalis)* and a **visceral layer** *(lamina visceralis)* are distinguished, and, finally, the **tunica albuginea of the testis** *(tunica albuginea testis)*.

The cavity of the scrotum is divided into a right and left halves by a sagittal **septum of the scrotum** *(septum scroti)* which corresponds to the raphe of the scrotum on the skin surface (Fig. 548).

Innervation: the hypogastric plexus, the pudendal, ilio-inguinal, genitofemoral nerves *(plexus hypogastricus, nervi pudendi, ilioinguinales, genitofemorales)*.

Blood supply: scrotal branches of the external and internal pudendal arteries (femoral and obturatory arteries) [*rami scrotales anteriores* et *posteriores (arteriae femoralis, pudenda interna, obturatoria)*].

THE PERITONEUM OF THE CAVITY OF THE MALE TRUE PELVIS

On descending from the cavity of the abdomen on the posterior wall, the parietal peritoneum in the cavity of the male true pelvis passes over the arcuate line *(linea terminalis)* (Figs 547, 570, 571) and covers mesoperitoneally the anterior surface of the middle third of the rectum. It then passes onto the upper border of the seminal vesicles and the vasa deferentia, ascends to cover the posterior surface of the urinary bladder, leaves the cavity of the true pelvis, and is continuous with the parietal peritoneum of the anterior abdominal wall.

A frontally situated slit called the **rectovesical pouch** *(excavatio rectovesicalis)* forms between the rectum and bladder; it may become deeper when the bladder is filled. The pouch is bordered by the rectovesical (sacrogenital) folds in which the **rectovesical muscles** *(musculi rectovesicales)* are embedded; these contain smooth muscle fibres.

When the bladder is empty, the peritoneum forms symmetrical folds along its margins slightly in front of the apex which are directed towards the **median umbilical fold** *(plica umbilicalis mediana)*; these are known as the pubovesical folds. On the posterior surface of the bladder, closer to the apex, is still another peritoneal fold called the **transverse vesical fold** *(plica vesicalis transversa)* which stretches between the deep inguinal rings.

THE FEMALE GENITAL ORGANS

Internal and external female genital organs are distinguished. The **internal female genital organs** *(organa genitalia feminina interna)* are: the ovary *(ovarium)*, the uterine tube (*tuba* s. *salpinx uterina*), the uterus (*uterus* s. *metra*), the vagina, and the epoöphoron. The **external female genital organs** *(organa genitalia feminina externa)* are as follows: the pudendum muliebre *(pudendum femininum)*, the clitoris, and the female urethra *(urethra feminina)*.

THE INTERNAL FEMALE GENITAL ORGANS

THE OVARIES

The **ovary** *(ovarium)* (Figs 562–565, 572) is a paired organ, the female gonad, in which the ova are formed and mature. Each ovary is situated transversely on the lateral wall of the true pelvis, to the side of the fundus of the uterus where it is attached by the mesentery to the posterior layer of the broad ligament of the uterus below the uterine tube (see Vol. III, *The Reproductive Glands*).

The ovary is bluish-white in colour, its surface is slightly uneven, and it has a flattened oval shape. It has two surfaces—**medial** *(facies medialis)* and **lateral** *(facies lateralis)*; two borders—a straight **mesovarian border** *(margo mesovaricus)* and a convex **free border** *(margo liber)*; two ends—the **tubal end** *(extremitas tubaria)* facing the fimbriae of the tube and the **uterine end** *(extremitas uterina)* which is sharper and faces the uterus. The ovary of a mature female measures 2.5–5.0 cm in length, 1.5–3.0 cm in breadth, and 0.5–1.5 cm in thickness. Its weight varies from 5 to 8 g. Both the size and the weight of the ovaries vary greatly and depend on the age, the individual features, and the general condition of the organism.

The mesovarian border of the ovary is attached to the posterior layer of the broad ligament of the uterus by a peritoneal duplicature called the **mesovarium** transmitting vessels and nerves from the broad ligament into the **hilum of the ovary** *(hilus ovarii)*, which is a narrow groove to which the mesovarium is attached. The free border of the ovary is convex and suspended freely into the cavity of the pelvis.

Microscopically the ovary has a heterogeneous structure; though it is an intraperitoneal organ it is not directly covered by peritoneum; its free surface is composed of cuboidal single-layer inactive germinal epithelium lying on a connective-tissue capsule. Within the capsule, the ovary is composed of superficial dense **cortical substance** *(cortex ovarii)*, glandular tissue, a centrally situated **medullary substance** *(medulla ovarii)* rich in vessels and loose connective tissue, which forms the **stroma of the ovary** *(stroma ovarii)*. In the region of the hilum the cortical substance comes to naught. The degree of the development of the cortical and medullary substance is determined by the age of the individual.

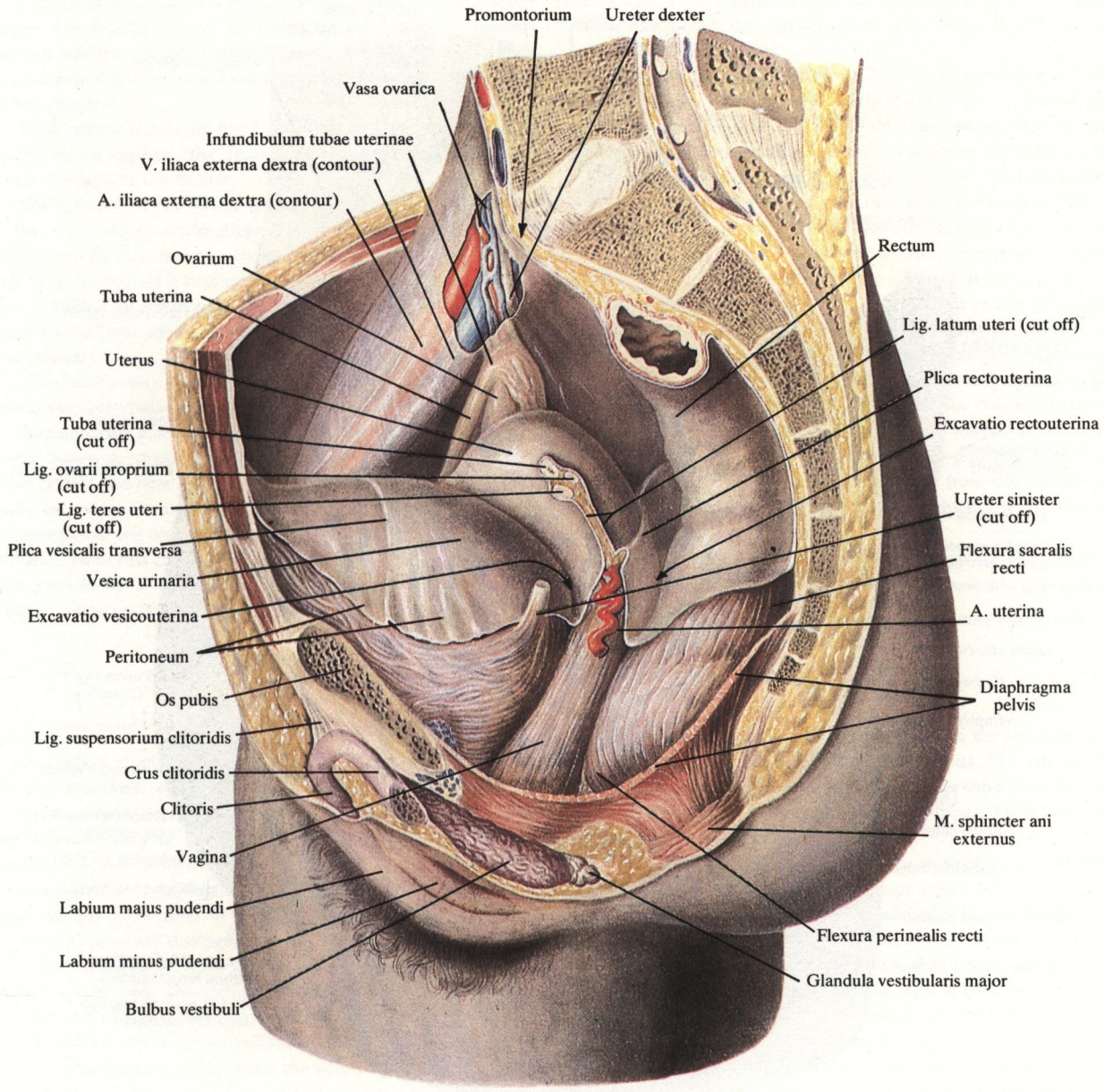

562. *Female genital organs (organa genitalia feminina)* (⅔).

(Left parts of the walls of the pelvis are removed.)

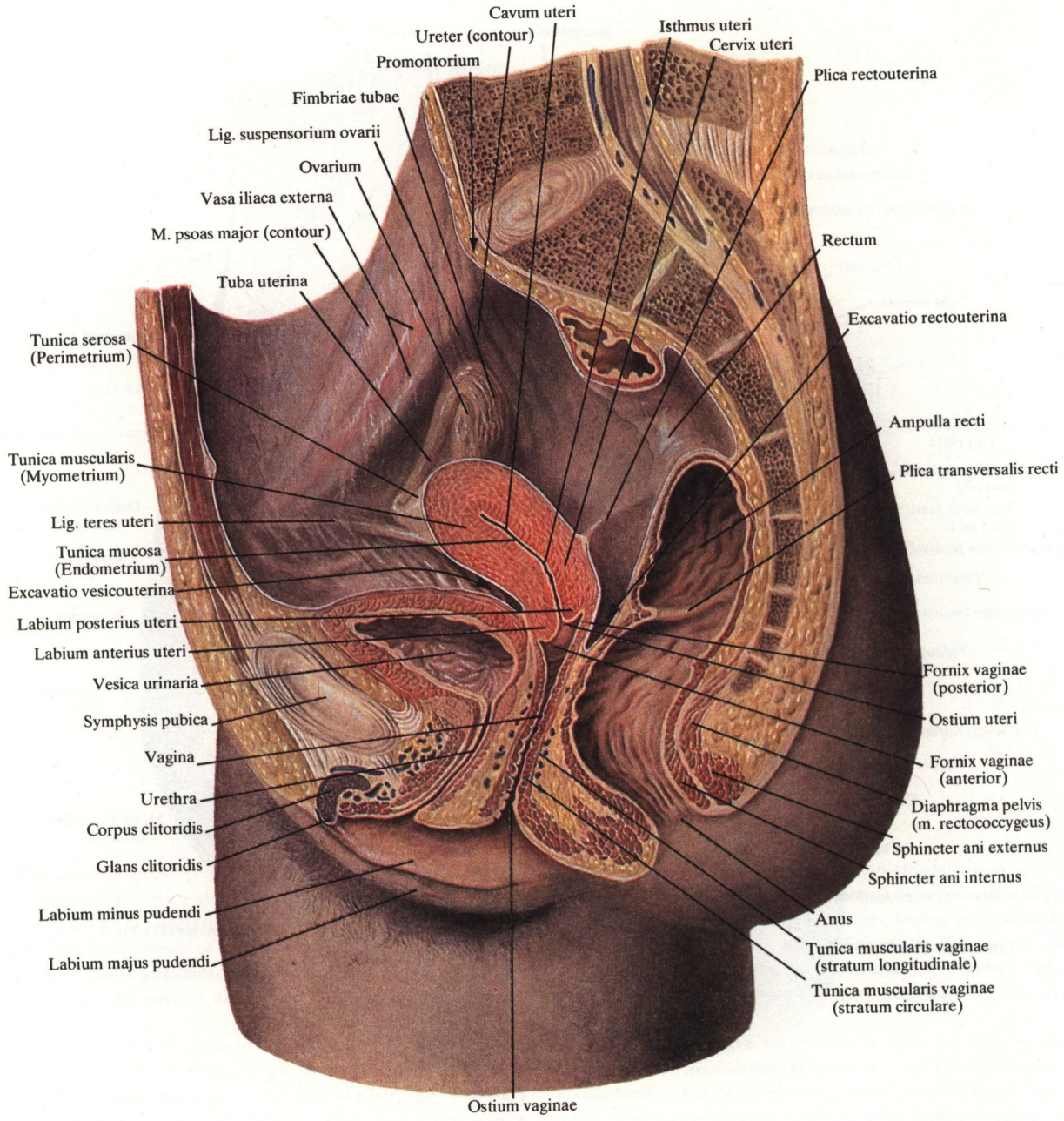

563. *Female genital organs (organa genitalia feminina)* (⅔).

(Midsagittal section; right side.)

The cortical substance contains many large (to the size of a pea) vesicular spherical sacs going through various developmental stages. The smaller vesicles are called the primordial, or **primary ovarian follicles** *(folliculi ovarici primarii)*, the larger ones contain follicular fluid and are called the **vesicular ovarian follicles** *(folliculi ovarici vesiculosi)*.

Each follicle is a cavity lined with cells and enclosed in a connective-tissue capsule; the female reproductive cell called the **ovum** develops in the follicle.

On maturation the follicle grows larger, moves to the surface of the ovary and protrudes from it slightly. The wall of a mature follicle is a thick connective-tissue capsule called the **theca folliculi**. In a ripe follicle it ruptures, and the ovum released by the follicle is guided by the ovarian fimbria *(fimbria ovarica)* through the uterine tube *(tuba uterina)* into the cavity of the uterus (the ovulation process).

The follicle may fail to complete its development, in which case it resolves gradually.

An endocrine gland, called the **corpus luteum of menstruation** *(corpus luteum menstruationis)* (Fig. 565) forms in place of the ruptured follicle and later atrophies and transforms into a connective-tissue **corpus albicans** which disappears subsequently. If the ovum is impregnated the corpus luteum persists to the end of pregnancy and is called in this case the corpus luteum of pregnancy *(corpus luteum graviditatis)* in distinction from the disappearing corpus luteum of menstruation.

The **stroma of the ovary** *(stroma ovarii)* consists of connective tissue with a large admixture of elastic fibres. It is rich in blood vessels which enter through the hilum of the ovary. It also contains lymph vessels and nerves.

The ovary lies on the lateral wall of the true pelvis and is encased superiorly, laterally, and partly medially by the lateral portion of the uterine tube. The tubal end of the ovary comes in contact with the parietal peritoneum and is lodged in the ovarian fossa which is bordered superiorly by the external iliac vessels *(vasa iliaca externa)*, posteriorly by the internal iliac vessels *(vasa iliaca interna)* and the ureter, anteriorly by the lateral umbilical ligament, and inferiorly by the obturator and uterine arteries (*arteriae obturatoria* et *uterina*). The medial surface of the ovary is directed at the abdominal cavity of the true pelvis. The tubal end of the ovary faces the ovarian fimbria *(fimbria ovarica)* of the uterine tube and is held fast by the **infundibulopelvic ligament** *(ligamentum suspensorium ovarii)* which stretches to the fascia psoatica and the psoas major muscle. As a result the ovary is fastened to the lateral surface of the pelvis. The ligament contains vessels and nerves of the ovary. The **ligament of the ovary** *(ligamentum ovarii proprium)* (Fig. 565) stretches in the broad ligament of the uterus from the uterine end of the ovary to the border of the uterus on which it terminates below the uterine tube.

Innervation and blood supply of the ovaries: see *The Uterus*.

THE UTERINE TUBES

The **uterine tube** *(tuba uterina)* (Figs 564, 565, 572) is a paired organ situated almost horizontally on either side of the fundus of the uterus in the free (upper) border of the broad ligament of the uterus. Each tube is a cylindrical canal with one (lateral) end opening into the cavity of the abdomen and the other (medial) end opening into the cavity of the uterus. The tube of an adult female measures 10–12 cm in length on average and 0.5 cm in width. The right and left tubes differ in length.

Several parts are distinguished in the uterine tube: the infundibulum *(infundibulum tubae uterinae)*, a dilatation called the ampulla *(ampulla tubae uterinae)*, the isthmus *(isthmus tubae uterinae)*, and the uterine (interstitial) part *(pars uterina)*.

The lateral end is the **infundibulum of the uterine tube** *(infundibulum tubae uterinae)* which bears the **pelvic opening of the uterine tube** *(ostium abdominale tubae uterinae)* bordered by a great number of pointed processes called the **fimbriae of the uterine tube** *(fimbriae tubae)*. Each fimbria has small notches on its ends. The longest is the **ovarian fimbria** *(fimbria ovarica)* which passes on the lateral margin of the mesosalpinx and has the appearance of a groove running to the tubal end of the ovary to which it is attached. The free abdominal (medial) end of the tube sometimes carries a small vesicular appendage suspended freely on a long peduncle.

The pelvic opening of the tube measures up to 2 mm in diameter; it connects the cavity of the abdomen with the external environment via the uterine tube, uterus, and vagina. The lateral, distended part is called the **ampulla of the uterine tube** *(ampulla tubae uterinae)* and is its longest portion; it is tortuous, has a wider lumen, and is up to 8 mm thick.

The medial part of the uterine tube is straighter and narrower. Its isthmus *(isthmus tubae uterinae)* approaches the angle of the uterus at the junction of its fundus and body. This is the thinnest segment of the tube (about 3 mm thick) and its lumen is very narrow. It is continuous with the segment of the tube embedded in the wall of the uterus, the **uterine part** *(pars uterina tubae uterinae)*, which opens into the cavity of the uterus by the **uterine opening** *(ostium uterinum tubae)* measuring up to 1 mm in diameter.

The **serous coat** *(tunica serosa)* invests the uterine tube on the sides and above and makes up the superolateral surfaces of the broad ligament of the uterus. The part of the uterine tube directed into the broad ligament is free of peritoneum. The anterior and posterior layers of the ligament fuse here to form the ligament between the tube and the ovary, which is called the **mesosalpinx**.

Under the serous coat is loose connective tissue of the type of adventitium, the **subserous coat of the uterine tube** *(tunica subserosa tubae uterinae)*. Still deeper is the **muscular coat** *(tunica muscularis)*. It consists of smooth muscle fibres arranged in three layers: a thin outer longitudinal (subperitoneal) layer, a thicker middle circular

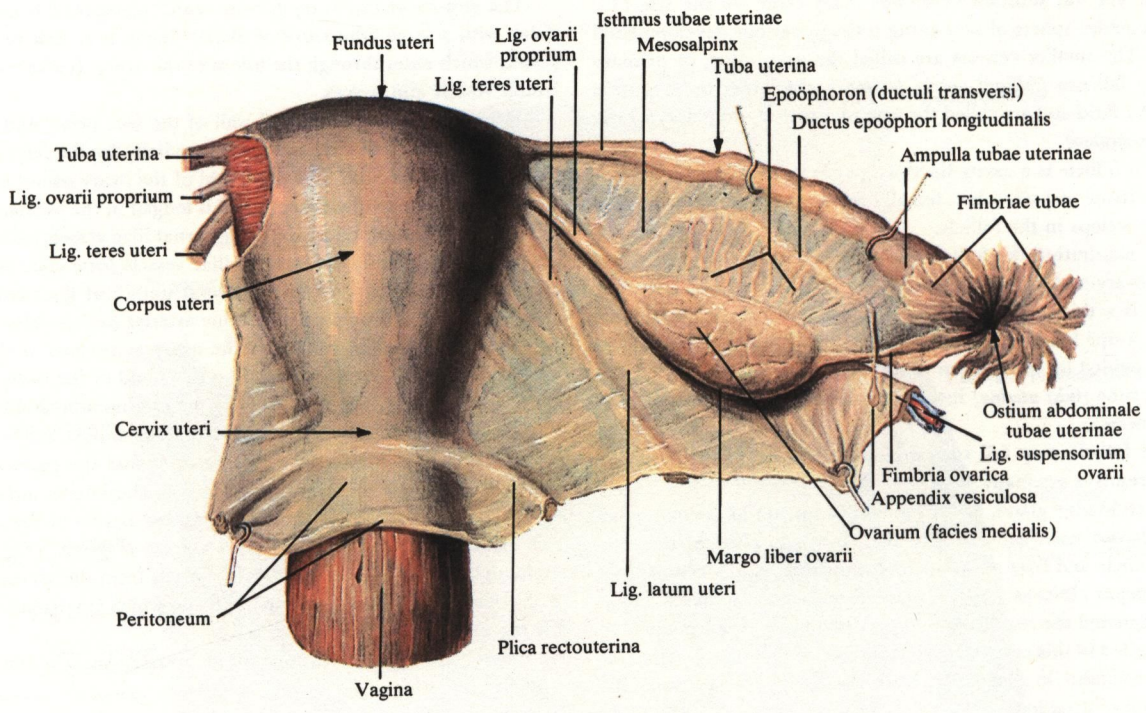

564. *Uterus, uterine tube (tuba uterina), ovary (ovarium), and part of vagina;* posterior aspect (4/5).

layer, and an inner longitudinal (submucous) layer whose fibres are developed best in the region of the isthmus and uterine part of the tube. The muscular coat of the uterine tube is developed more in the medial and uterine parts and reduces gradually towards the lateral (ovarian) end.

The muscular coat envelopes the innermost layer of the wall of the uterine tube—the **mucous coat** *(tunica mucosa)* which forms characteristic longitudinal **plicae tubariae.** In the ampulla the folds are distinctly outlined: they are high and form secondary and tertiary folds. In the isthmus the folds are developed less: they are lower and have no secondary folds. In the intra-uterine (interstitial) part the folds are very poorly developed.

Along the margins of the fimbriae the mucous coat of the uterine tube borders upon the peritoneum. The mucous membrane is formed by single-layer columnar ciliated epithelium whose cilia beat towards the uterine end of the tube. Some of the epithelial cells are devoid of cilia and contain secretory elements.

The isthmus of the uterine tube forms a right angle with the uterus and lies almost horizontally; the ampulla of the tube arches over the lateral surface of the ovary; the medial end of the tube passes on the medial surface of the ovary and reaches the level of the horizontally stretching part of the isthmus.

Innervation and blood supply of the uterine tube: see *The Uterus.*

THE EPOÖPHORON

The **epoöphoron** (Figs 564, 565) lies between the peritoneal layers of the broad ligament of the uterus in the lateral part of the mesosalpinx between the ovary and the uterine tube.

It consists of a fine network of tortuous **tubules of the epoöphoron** *(ductuli transversi)* and a longitudinal **duct of the epoöphoron** *(ductus epoöphori longitudinalis)*. The tubules are remnants of the caudal part of the mesonephros; they run from the hilum of the ovary to the uterine tube and open into the duct of the epoöphoron, which is a remnant of the mesonephric duct.

One or more inconstantly present vesicles called the **appendices vesiculosae** are suspended on a pedicle (sometimes very long) situated laterally of the epoöphoron and hanging from the meso-

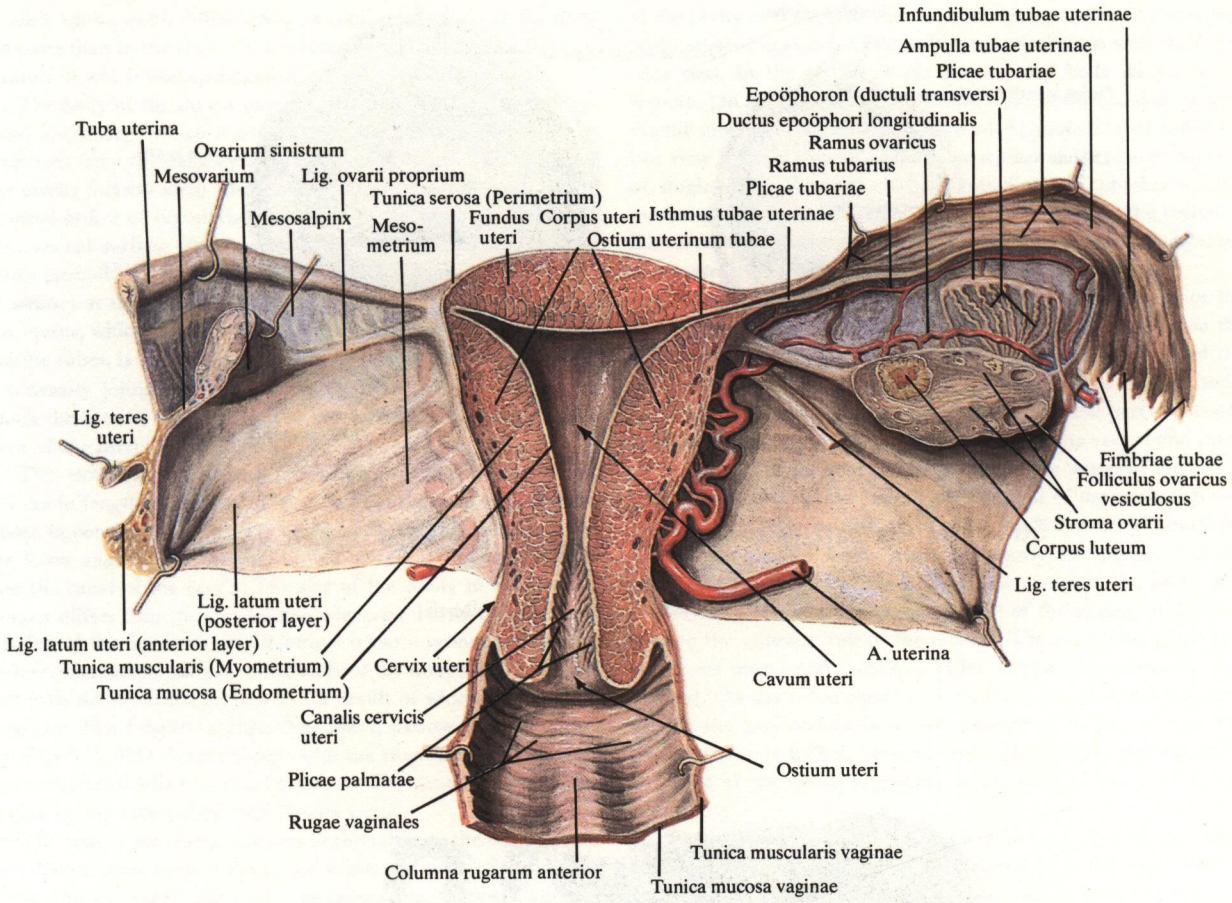

565. *Section through uterus, uterine tube (tuba uterina), ovary (ovarium), and part of vagina;* posterior aspect (4/5).

salpinx or a fimbria. They are the size of a small pea and filled with fluid.

The **paroöphoron** is a yellowish nodule of coiled tubules, a remnant of the tubules of the lower portion of the mesonephros. Macroscopically it has the appearance of a small tube closed on both ends, which lies medially of the epoöphoron between the layers of the peritoneum.

THE UTERUS

The **uterus** *(metra)* (Figs 562–566, 572) is an unpaired hollow organ composed of smooth muscles and situated in the cavity of the true pelvis, between the pubic symphysis and sacrum; its highest part, the fundus, does not protrude beyond the level of the inlet of the pelvis. The uterus is pear-shaped and flattened from front to back. Its wide part is directed upwards and to the front, the narrow part faces downwards and forwards. The shape and size of the uterus change considerably in the different periods of life, particularly in connection with pregnancy. The uterus measures 7–8 cm in length in a nulliparous woman, and 8–9.5 cm in a woman who has borne children; it is 4–5.5 cm wide at the level of the fundus and its weight varies from 30 to 100 g.

The neck, body, and fundus are distinguished in the uterus (Fig. 564).

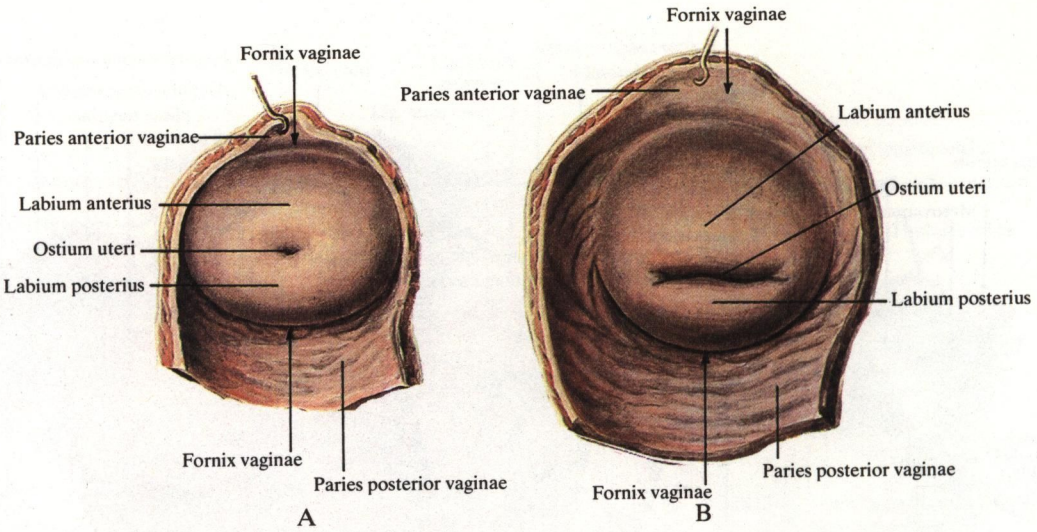

566. *Vaginal part of neck of uterus (portio vaginalis cervicis uteri);* inferior aspect (1/1).

A—before childbirth; B—after childbirth

567. *Uterine gland* (specimen prepared by N. Brovina). (Photomicrograph.)

(Isolated gland from a totally stained mucous coat of the uterus of a pregnant woman.)

The **neck of the uterus** *(cervix uteri)* is either gradually continuous with the body or sharply demarcated from it. It is about 3 cm in length and is divided into two parts: supravaginal and vaginal. The upper two-thirds of the neck are situated higher than the vagina and constitute the **supravaginal part** (*portio supravaginalis* s. *cervicis*). The lower third of the neck is as if pushed into the vagina and forms the **vaginal part** (*portio vaginalis* s. *cervicis*). On its lower end is a round or oval orifice called the **external os uteri** *(ostium uteri)* whose borders form the **anterior lip** *(labium anterius)* and **posterior lip** *(labium posterius)*. The os uteri is a transverse slit in women who have borne children and rounded in nulliparous women. The posterior lip is slightly longer but thinner than the anterior lip and is situated higher. The os uteri faces the posterior wall of the vagina.

In the neck of the uterus is the **canal of the cervix** *(canalis cervicis uteri)* whose width differs along its course: it is wider in the middle parts than in the region of the internal and external orifices, as a result of which it is spindle-shaped.

The **body of the uterus** *(corpus uteri)* is triangular with a truncated lower angle which is continuous with the neck. The body is separated from the neck by a narrowed part called the **isthmus of the uterus** *(isthmus uteri)* which corresponds to the position of the internal orifice of the uterus. The body of the uterus has an anterior, **vesical surface** *(facies vesicalis)*, a posterior, **intestinal surface** *(facies intestinalis)*, and a **right** and **left borders** (*margines uteri dexter* et *sinister*) at the junction of the two surfaces. The upper part of the uterus, which is raised like a dome above the openings of the uterine tubes, is called the **fundus of the uterus** *(fundus uteri)*. It is a convexity joining each border of the uterus at an angle into which the uterine tubes enter. The cite of tube entry is called the horn of the uterus.

The **cavity of the uterus** *(cavum uteri)* (Fig. 565) measures 6–7 cm in length. Its frontal section has the shape of a triangle in whose upper angles are the openings of the uterine tubes, and in the lower angle is the internal orifice of the uterus, which leads into the canal of the cervix. The size of the cavity in nulliparous women differs from that in women who have borne children: the bulging of the borders into the uterus is more pronounced in the former. The vesical surface of the body of the uterus comes in contact with the intestinal surface as the result of which the cavity is seen as a slit on sagittal section. The lower, narrow part of the cavity (Figs 565, 566) communicates with the **canal of the cervix** *(canalis cervicis uteri)* which is spindle-shaped. The canal opens into the vagina by the **external os uteri** *(ostium uteri)*.

The wall of the uterus consists of three layers: the outer serous coat *[tunica serosa (perimetrium)]*, the subserous coat *(tela subserosa)*, the middle muscular coat *[tunica muscularis (myometrium)]*, and the inner **mucous coat** *[tunica mucosa (endometrium)]*.

The **serous coat** of the uterus, or **perimetrium** *(tunica serosa)* is a direct continuation of the serous coat of the urinary bladder. It is intimately fused with the myometrium for a great distance on the anterior and posterior surfaces and on the fundus, but is attached loosely in the region of the isthmus.

The **muscular coat of the uterus**, or **myometrium** *(tunica muscularis)* is the thickest and strongest layer of the wall of the uterus. It is made up of three layers of smooth muscle fibres with an admixture of fibrous connective tissue and elastic fibres. The muscle fibres of the three layers interlace in various directions, as a result of which separation into the layers is indistinct. The thin outer (subserous) layer consisting of longitudinal fibres and a few circular fibres, is intimately fused with the serous coat. The middle, circular layer is developed best. It is composed of rings which are arranged perpendicularly to the axis of the tubes in the region of the angles, and circularly and obliquely in the region of the body of the uterus. This layer contains many vessels (mainly venous) and is therefore also called *stratum vasculosum*. The inner (submucous) layer is the thinnest and its fibres run longitudinally.

The **mucous coat of the uterus**, or **endometrium** *(tunica mucosa)* is fused with the muscular coat and, consequently, forms the lining of the cavity of the uterus without a submucous coat. In the region of the uterine openings of the tubes it is continuous with their mucous coat; in the region of the fundus and body its surface is smooth. On the anterior and posterior walls of the canal of the cervix the mucous coat *(endocervix)* forms longitudinal folds called **arbor vitae** *(plicae palmatae)*. The mucous coat of the uterus consists of single-layer columnar ciliated epithelium; it contains tubular **uterine glands** *(glandulae uterinae)* (Fig. 567), those in the region of the cervix are called the **cervical glands of the uterus** *(glandulae cervicales uteri)*.

The uterus occupies the central position in the cavity of the true pelvis. To the front of it, touching its vesical surface, is the urinary bladder, to the back are the rectum and the loops of the small intestine. An upper, intraperitoneal part (the fundus, body, and part of the neck) and a lower, extraperitoneal part are distinguished in the uterus. The peritoneum covers the vesical and intestinal surfaces of the uterus and passes to the adjacent organs: in front, at the level of the middle of the hight of the neck, it passes over to the bladder as a result of which the uterovesical pouch *(excavatio vesicouterina)* forms here; posteriorly the peritoneum descends on the surface of the body of the uterus to the neck, then passes downwards on the posterior wall of the vagina, and passes over to the anterior wall of the rectum. The peritoneal pouch between the uterus and rectum is called rectouterine *(excavatio rectouterina)*. On the sides, where it is continuous with the broad ligaments, the peritoneum is loosely connected to the uterus. The **parametrium** is lodged between the layers of the peritoneum in the base of the broad ligaments at the level of the neck of the uterus.

The lower half of the anterior surface of the neck of the uterus is devoid of a serous coat and is separated from the upper part of the posterior wall of the bladder by a connective-tissue septum fastening both organs to each other. The lower part of the uterus, the neck, is fastened to the vagina which begins from it.

The uterus does not take a vertical position in the cavity of the true pelvis but bends forwards *(anteversio)* as a result of which its body is tilted above the anterior surface of the bladder. The axis of the body of the uterus meets that of the neck at an angle of 70–100° open forwards *(anteflexio)*. Besides, the uterus may deviate to the right or left from the midline (*lateropositio dextra* or *lateropositio sinistra*). The tilting of the uterus changes when the urinary bladder or rectum is filled.

The uterus is held in place by several ligaments: the paired round ligament of the uterus, the right and left broad ligaments, and the paired rectouterine ligament (muscle) and uterosacral ligament.

The **round ligament of the uterus** *(ligamentum teres uteri)* (Figs 563–565, 572) is a band of connective tissue and smooth-muscle tissue measuring 10–15 cm in length. It arises from the border of the uterus directly below and to the front of the uterine tube.

The round ligament is embedded in the peritoneal fold at the beginning of the broad ligament and passes to the lateral wall of

the true pelvis, and then upwards and forwards to the deep inguinal ring. The broad ligament crosses along its course the obturator vessels and nerve (*vasa obturatoria* et *nervus obturatorius*), the lateral umbilical ligament, the external iliac vein *(vena iliaca externa)*, and the inferior epigastric vessels *(vasa epigastrica inferiora)*. After passing in the inguinal canal the ligament leaves it through the superficial inguinal ring and distributes in the subcutaneous areolar tissue in the region of the mons pubis and the labium majus.

In the inguinal canal the round ligament is attended by: the artery to the round ligament of the uterus *(arteria ligamenti teretis uteri)*, the genital branch of the genitofemoral nerve *(ramus genitalis)*, and bundles of muscle fibres from the internal oblique muscle *(musculus obliquus internus abdominis)* and the transversus abdominis muscle *(musculus transversus abdominis)*.

The **broad ligament of the uterus** *(ligamentum latum uteri)* (Figs 562, 565) is formed of two peritoneal layers, anterior and posterior, stretching from the uterus to both sides to the lateral wall of the true pelvis. On reaching the wall and the floor of the pelvis, the layers are continuous with the parietal peritoneum of the true pelvis. At the base of the broad ligament between its layers are connective-tissue bands containing smooth muscle fibres. They form the cardinal ligament on both sides of the uterus. This ligament contributes significantly to fixation of the uterus and vagina. Medially the tissue of this ligament is continuous with the parametrium surrounding the neck of the uterus and the upper part of the sides of the vagina (at the level of its fornix).

The ureter, uterine artery *(arteria uterina)*, and the uterovaginal plexus *(plexus uterovaginalis)* pass in the parametrium.

The uterine tube lies between the layers of the upper border of the broad ligament. The posterior layer of the lateral part of the broad ligament gives rise to the **mesovarium** below the ampulla of the uterine tube. Inferior to the medial part of the tube on the posterior surface of the broad ligament is the **ligament of the ovary** *(ligamentum ovarii proprium)* (Figs 564, 565).

The area of the broad ligament between the tube and the mesovarium is called the **mesosalpinx** which encloses, nearer to its lateral parts, the ovarian fimbria *(fimbria ovarica)*, the epoöphoron, and the paraoöphoron. The superolateral border of the broad ligament forms the **infundibulopelvic ligament** *(ligamentum suspensorium ovarii)*.

The round ligament of the uterus *(ligamentum teres uteri)* is seen on the anterior surface of the beginning of the broad ligament.

Ligaments which are lodged in the right and left recto-uterine folds should be related to the immobilizing apparatus of the uterus. These two ligaments contain connective-tissue bands and fibres of the recto-uterine muscle and stretch from the neck of the uterus to the lateral surfaces of the rectum and the pelvic surface of the sacrum.

Innervation: the hypogastric, uterine, and uterovaginal plexuses (*plexus hypogastricus, uterinus* et *uterovaginalis*).

Blood supply: the uterine and ovarian arteries *(arteriae uterina* et *ovarica)*.

THE VAGINA

The **vagina** (Figs 562–565) is a tubular organ flattened from front to back. It measures 8–10 cm in length. Its upper boundary is on the level of the neck of the uterus which it embraces. Inferiorly it opens into the vestibule by the **orifice of the vagina** *(ostium vaginae)*. The vagina is directed downwards and forwards in line with the axis of the lower part of the true pelvis and forms an angle open to the front in relation to the uterus. The **anterior wall** *(paries anterior)* and the **posterior wall** *(paries posterior)* of the vagina are in contact as the result of which its cavity is slit-like. The anterior wall is thicker than the posterior wall because the tissue of the urethra is fused with it.

At the very top the cavity of the vagina forms a blind recess around the neck of the uterus projecting into it; this is the **fornix of the vagina** *(fornix vaginae)*. The part of the fornix between the posterior lip of the os uteri and the posterior wall of the vagina is deeper than the part between the anterior lip of the os uteri and the anterior wall of the vagina (Fig. 563). Connective tissue containing a small number of smooth muscle fibres surrounds the wall of the vagina and is especially thick in the lower parts where it is connected to the rectum, bladder, and urethra.

The walls of the vagina consist of two layers: the muscular and mucous coats.

The **muscular coat** *(tunica muscularis)* is formed of two layers of muscles: an outer longitudinal and an inner circular layer. The fibres of both layers partly interlace. The longitudinal muscle bundles run upwards to be continuous with the muscular layer of the neck of the uterus.

The muscles of the floor of the pelvis send bundles of striated muscle fibres into the wall of the vagina in the region of the urogenital diaphragm; the upper part of the vagina contains only smooth muscle fibres.

The **mucous coat** *(tunica mucosa)* is intimately fused with the muscular coat by means of lamina propria. The mucous coat is much thicker than the muscular coat—up to 2 mm thick in some places. It bears transverse ridges called the **vaginal rugae** *(rugae vaginales)* (Fig. 565), particularly in the lower part. They project more in the middle areas of the anterior and posterior walls of the vagina than on the sides, as a result of which longitudinal elevations form which are called the **anterior** and **posterior columns of the rugae** (*columnae rugarum anterior* et *posterior*). They are developed better in the lower than in the upper parts of the vagina. The lower end of the anterior column is known as the **urethral ridge of the vagina** *(carina urethralis vaginae)* because of the underlying lower part of the urethra.

All these folds make the mucous coat, and with it all the layers of the wall of the vagina, very stretchable, which provides for better passage of the foetus along the birth canal.

The walls of the vagina are related to the organs of the true

pelvis. The anterior wall is fused loosely with the urinary bladder and connected by a dense connective-tissue septum to the urethra. The ureters are situated on the anterolateral areas of the vagina. The posterior wall, except for the upper part which constitutes about one-fourth of it, is covered by the peritoneum and fused with the anterior wall of the rectum in the region of the ampulla by means of the rectovaginal septum. In the above mentioned upper fourth the peritoneum is reflected from the rectum to the wall of the vagina approximately on the level of the external os uteri and forms the rectouterine pouch *(excavatio rectouterina)*. The middle parts of the posterior wall are embraced by the bundles of the levator ani muscle.

A thin fold of mucous membrane is situated along the posterior and partly the lateral edges of the orifice of the vagina *(ostium vaginae)* in virgins; this is the **hymen** which is usually crescent-shaped. Irregular papilla-like **carunculae hymenales** remain sometimes after its rupture. This site is considered to be the lower boundary of the vagina.

The lower part of the vagina passes through the urogenital diaphragm.

THE EXTERNAL FEMALE GENITAL ORGANS AND PARTS

The **external female genital organs** and **parts** (*organa* et *partes genitales femininae externae*) are situated in the anterior part of the perineum in the region of the urogenital diaphragm. They include the labia majora *(labia majora pudendi)* and labia minora *(labia minora pudendi)*, the clitoris, the greater vestibular glands *(glandulae vestibulares majores)*, and the bulbs of the vestibule *(bulbus vestibuli)*.

THE LABIA MAJORA

The **labia majora** *(labia majora pudendi)* (Figs 562, 563, 568) are two sagittal skin elevations running on both sides of the pudendal cleft from the pubic symphysis backwards, to the anterior boundary of the pelvic diaphragm. Laterally they are separated from the skin of the thigh by the femoroperineal fold; medially they form the boundaries of the **pudendal cleft** *(rima pudendi)*.

Each labium majus measures 8 cm in length and 2–3 cm in breadth. The amount of fatty tissue embedded in them determines their size.

The right and left labia are connected anteriorly by the **anterior commissure** *(commissura labiorum anterior)* and posteriorly by the **posterior commissure** *(commissura labiorum posterior)*.

The lateral surface of the labia majora and the mons pubis are covered with hair. The skin forming the labia majora contains many sweat and sebaceous glands. The subcutaneous layer consists of well developed fatty and areolar tissue which is pierced by connective-tissue bundles rich in elastic fibres; these fibres fasten the labium majus to the periosteum of the pubis.

The muscle bundles of the round ligaments of the uterus interlace into the anterior parts of the labia majora.

Venous plexuses *(corpora cavernosa)*, or the **bulb of the vestibule** *(bulbus vestibuli)*, and the **greater vestibular gland** *(glandula vestibularis major)* are embedded in the subcutaneous fat of each labium majus. The medial surface of the labium majus retains the skin structure but is pink because the arterial capillaries lie closer to the surface.

THE LABIA MINORA

The **labia minora** *(labia minora pudendi)* (Figs 563, 568) are a pair of thin longitudinal folds of skin stretching medially of the labia majora. They have the colour of the medial surface of the labia majora, and their free margins protrude through the pudendal cleft sometimes. The base of the labia minora is separated from the labia majora by the interlabial groove.

The anterior part of each labium minus separates to form two portions—a lateral and a medial. The medial, or inferior, portions of both labia unite and are attached from the back to the glans of the clitoris to form the **frenulum of the clitoris** *(frenulum clitoridis)*. The two lateral, or superior, portions unite over the glans of the clitoris to form the **prepuce of the clitoris** *(preputium clitoridis)*. Almost in the middle of the medial surface of the labia majora the labia minora unite gradually to the back with the labia majora or with one another to form the **frenulum labiorum** *(frenulum labiorum pudendi)*.

Venous sinuses resembling those of the corpora cavernosa, nerves, arteries, as well as elastic and smooth muscle fibres are embedded in the labia minora; the skin contains sebaceous glands.

Innervation: the pudendal nerve, the lumbar and hypogastric plexuses (*nervus pudendus, plexus lumbalis* et *hypogastricus*).

Blood supply: the pudendal arteries *(arteriae pudendae)*.

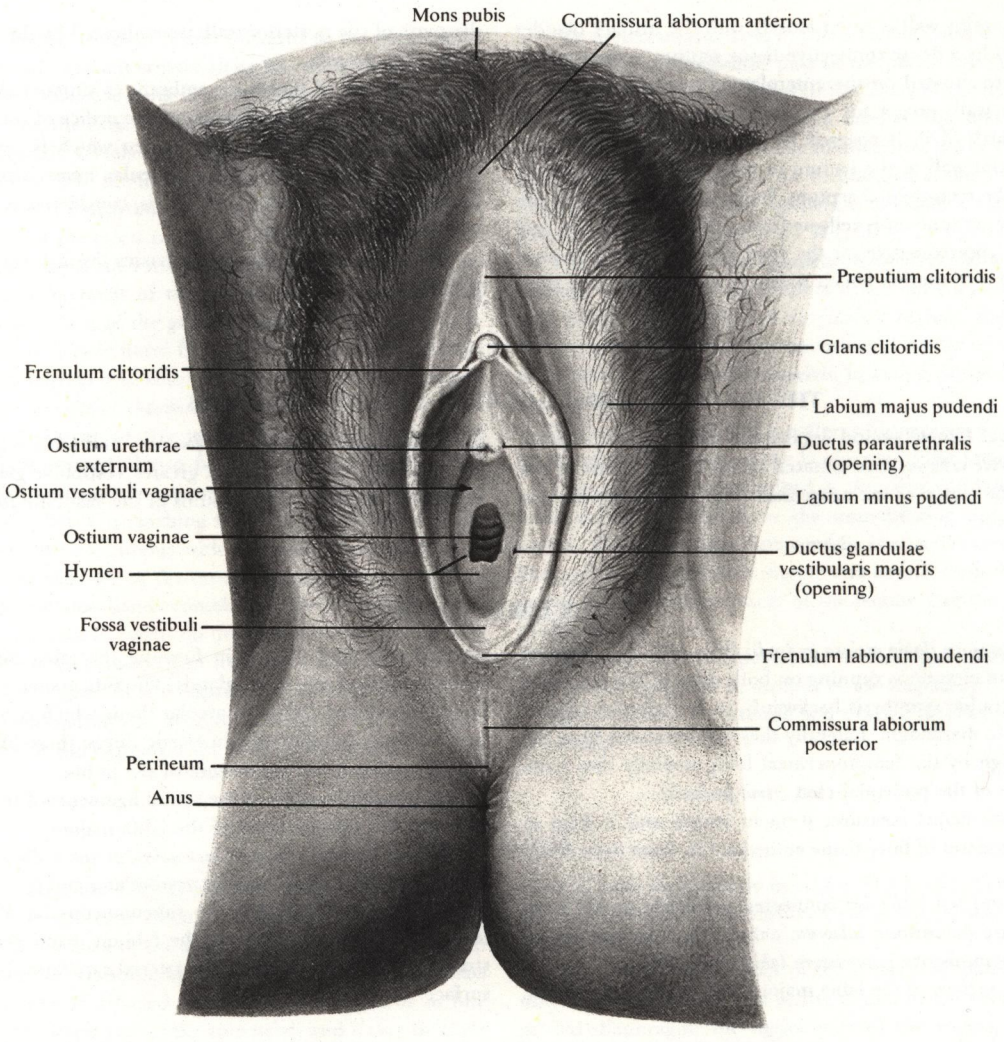

568. *External female genital organs and parts (organa et partes genitales feminina externa);* inferior aspect (⅔).

THE VESTIBULE OF THE VAGINA

The **vestibule of the vagina** *(vestibulum vaginae)* (Fig. 568) is the space between the two labia minora. It is a small depression bounded anteriorly by the clitoris, posteriorly by the frenulum labiorum, and on the sides by the medial surfaces of the labia minora.

The vestibule communicates with the cavity of the vagina superiorly on the level of the hymen (or its remnants) by means of the **orifice of the vagina** *(ostium vaginae)*.

Below the clitoris and above the vestibule, on the apex of the papilla, is the external orifice of the urethra *(ostium urethrae externum)*. The **urethral ridge of the vagina** *(carina urethralis vaginae)* is seen between the orifice of the urethra and that of the vagina. A small depression called the **vestibular fossa** *(fossa vestibuli vaginae)* is situated in front of the frenulum labiorum and behind the vestibule; it is distinctly pronounced in nulliparous women.

Next to the external orifice of the urethra are the openings of the **right** and **left paraurethral ducts** (*ductus paraurethrales dexter* et *sinister*). Numerous openings of various size—the openings of the ducts of the **greater vestibular glands** *(glandulae vestibulares majores)* and the **lesser vestibular glands** *(glandulae vestibulares minores)*—are seen on both sides of the vestibule of the vagina.

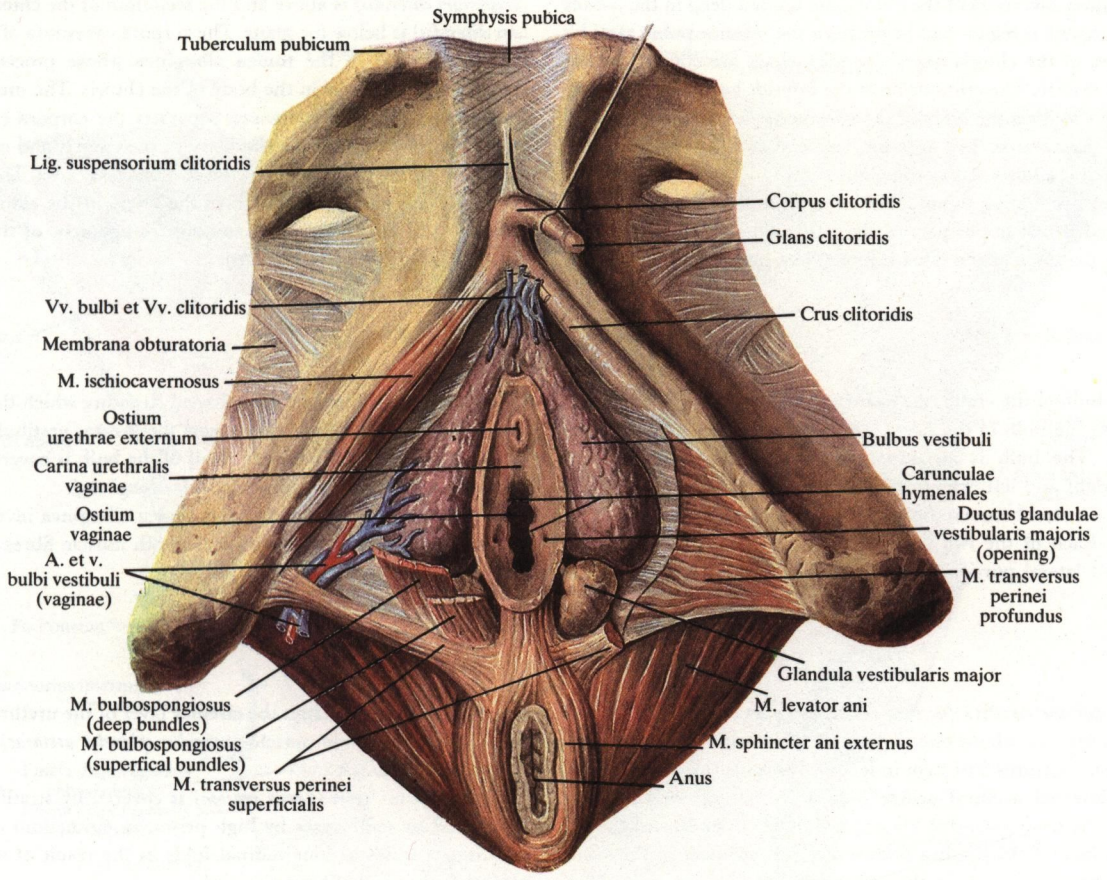

569. *Corpora cavernosa of clitoris and bulbs of vestibule of vagina;* inferior aspect (1/1).

THE GREATER VESTIBULAR GLANDS

The **greater vestibular gland** *(glandula vestibularis major)* is paired and situated in the base of each labium majus under the posterior end of the bulb of the vestibule and the bulbospongiosus muscle; it is sometimes encircled by muscle fibres. Each gland is rounded in shape, the size of a large pea, and yellowish-red in colour.

The single duct of each gland measures up to 2 cm in length; it runs forwards, and its small opening is in the vestibule of the vagina on the medial surface of the labium minus, at the junction of the posterior and middle third.

It is a compound-tubular gland and corresponds to the bulbourethral gland in males.

THE CLITORIS

The **clitoris** (Figs 562, 568, 569) is an unpaired structure situated behind and below the anterior commissure of the labia majora, between their anterior parts. It is small and flattened slightly on the sides. The clitoris consists of the **right** and **left corpus cavernosum** (*corpora cavernosa clitoridis dexter* et *sinister*) which correspond to the corpora cavernosa of the penis but are much smaller.

The corpora cavernosa of the clitoris are hidden deep in the tissues of the urogenital region and begin from the inferior pubic rami by two **crura of the clitoris** *(crura clitoridis)* which are covered by the perineal fasciae. The crura unite at the inferior border of the pubic symphysis to form the **body of the clitoris** *(corpus clitoridis)* which is directed downwards. The anterior, free end of the body forms the **glans of the clitoris** *(glans clitoridis)* which is covered with a fine skin layer resembling the mucous membrane in colour. The glans is situated in the upper part of the pudendal cleft and protrudes between the ends of the labia minora. The **prepuce of the clitoris** *(preputium clitoridis)* is above and the **frenulum of the clitoris** *(frenulum clitoridis)* is below the glans. The corpora cavernosa of the clitoris are enclosed in the **tunica albuginea** whose processes form septa of erectile tissue in the body of the clitoris. The **median septum** *(septum corporum cavernosum)* separates the corpora cavernosa, and its processes penetrate the body of the clitoris and contribute to the formation of the septa of the corpora cavernosa. The clitoris, except for the glans, is enclosed in the **fascia of the clitoris** *(fascia clitoridis)* and fastened by the **suspensory ligament of the clitoris** *(ligamentum suspensorium clitoridis)*.

THE BULB OF THE VESTIBULE

The **bulb of the vestibule** *(bulbus vestibuli)* (Figs 562, 569) corresponds to the bulb of the penis but possesses some distinguishing features. The bulb is an unpaired structure consisting of two halves, right and left, which unite by means of a small intermediate part situated between the clitoris and the external orifice of the urethra. Each of the two halves is a dense venous plexus whose elongated lateral portions are embedded in the base of the labia majora; it is a flattened spindle-shaped structure which thickens to the back and its posterior end covers the greater vestibular gland.

Laterally and inferiorly each half of the bulb is covered by the bulbospongiosus muscle *(musculus bulbospongiosus)*.

The bulb of the vestibule has a tunica albuginea investing the venous plexus which is pierced by smooth muscle fibres and connective-tissue bundles.

THE FEMALE URETHRA

The **female urethra** *(urethra feminina)* (Figs 563, 568, 569) is a canal shorter but about one and a half times wider than the male urethra; it measures 3 to 4 cm in length. It begins from the bladder by the **internal urethral orifice** *(ostium urethrae internum)*, passes through the urogenital diaphragm, and opens by means of the **external orifice of the urethra** *(ostium urethrae externum)* in the vestibule of the vagina, deep in the pudendal cleft. The external orifice is rounded and its elevated edges are hard to the touch. The urethra runs parallel to the vagina on the anterior wall, to which it is fused, and is directed downwards and forwards to pass under the pubic symphysis. The size of the lumen is irregular along the course of the canal: it is dilated like a funnel at the bladder and narrow at the external orifice. The urethra is enclosed in connective tissue which is thickest in the region of the lower parts of the vagina.

The wall of the urethra is formed by muscular and mucous coats.

The **muscular coat** *(tunica muscularis)* is composed of an outer, circular layer and an inner, longitudinal layer of smooth muscles with an admixture of elastic fibres. The muscles of the urogenital diaphragm send fibres into the circular layer of the urethra to form the sphincter urethrae muscle *(musculus sphincter urethrae)* (see *The Urogenital Diaphragm*).

The **mucous coat** *(tunica mucosa)* is covered by stratified squamous, and in some cases by high prismatic epithelium and gathered into a series of longitudinal folds as the result of which the urethra lumen is stellate on section.

The largest and highest fold on the posterior wall is called the **urethral crest** *(crista urethralis)*; it stretches from the anterior angle of the trigone of the bladder to the end of the canal. The ducts of the **urethral glands** *(glandulae urethrales)* open on the mucous membrane in the lower portions of the urethra.

The **lacunae urethrales** are situated on the surface of the mucous coat. Close to the external orifice of the urethra, on either side, is the opening of the common duct of small glands embedded here.

Innervation: the hypogastric, pudendal, and lumbar plexuses (*plexus hypogastricus*, *pudendus* et *lumbalis*).

Blood supply: the internal and external pudendal arteries (*arteriae pudenda interna* et *externa*).

THE PERITONEUM OF THE CAVITY OF THE FEMALE TRUE PELVIS

On descending from the cavity of the abdomen on the posterior wall, the parietal peritoneum passes over the arcuate line *(linea terminalis)* into the cavity of the true pelvis in the female (Figs 562, 572) and covers mesoperitoneally the anterior surface of the middle third of the rectum. After that the peritoneum passes to the posterior fornix of the vagina and, ascending, covers the posterior

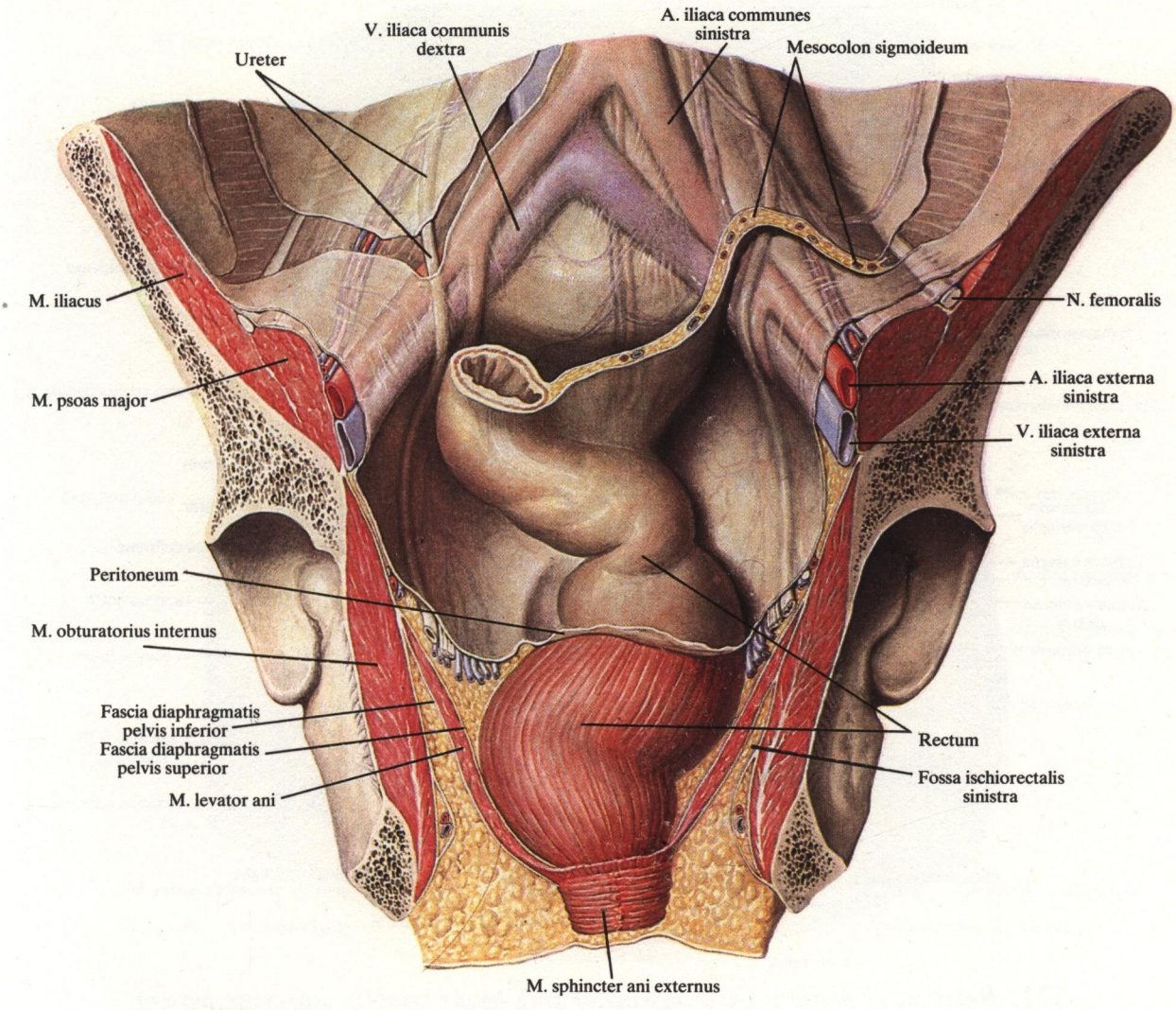

570. *Peritoneum and fasciae of floor of true pelvis;* anterior aspect (1/1).

(The front parts of the pelvis and the urogenital organs are removed.)

surface of the uterus to its fundus. Here it again descends and covers the anterior surface of the body of the uterus to its neck. The peritoneum is then reflected to the posterior surface of the urinary bladder, ascends on it, reaches the apex of the bladder, and is continuous with the parietal peritoneum lining the anterior abdominal wall. Thus, the peritoneum forms in relation to the uterus two pouches lying in the frontal plane: one is formed between the rectum and the uterus and is called the **recto-uterine, or recto-vaginal, pouch** *(excavatio rectouterina)*, and the other is between the uterus and the bladder and is known as the **uterovesical pouch** *(excavatio vesicouterina)* (Fig. 563). The first pouch is much deeper and bounded on the sides by the **recto-uterine folds** *(plicae rectouterinae)* in which poorly developed recto-uterine muscles containing smooth muscle fibres are embedded. The second, uterovesical, pouch is smaller than the first and its depth depends on the extent of the bladder filling.

Both pouches are separated from one another by the broad ligaments of the uterus which are folds of the peritoneum.

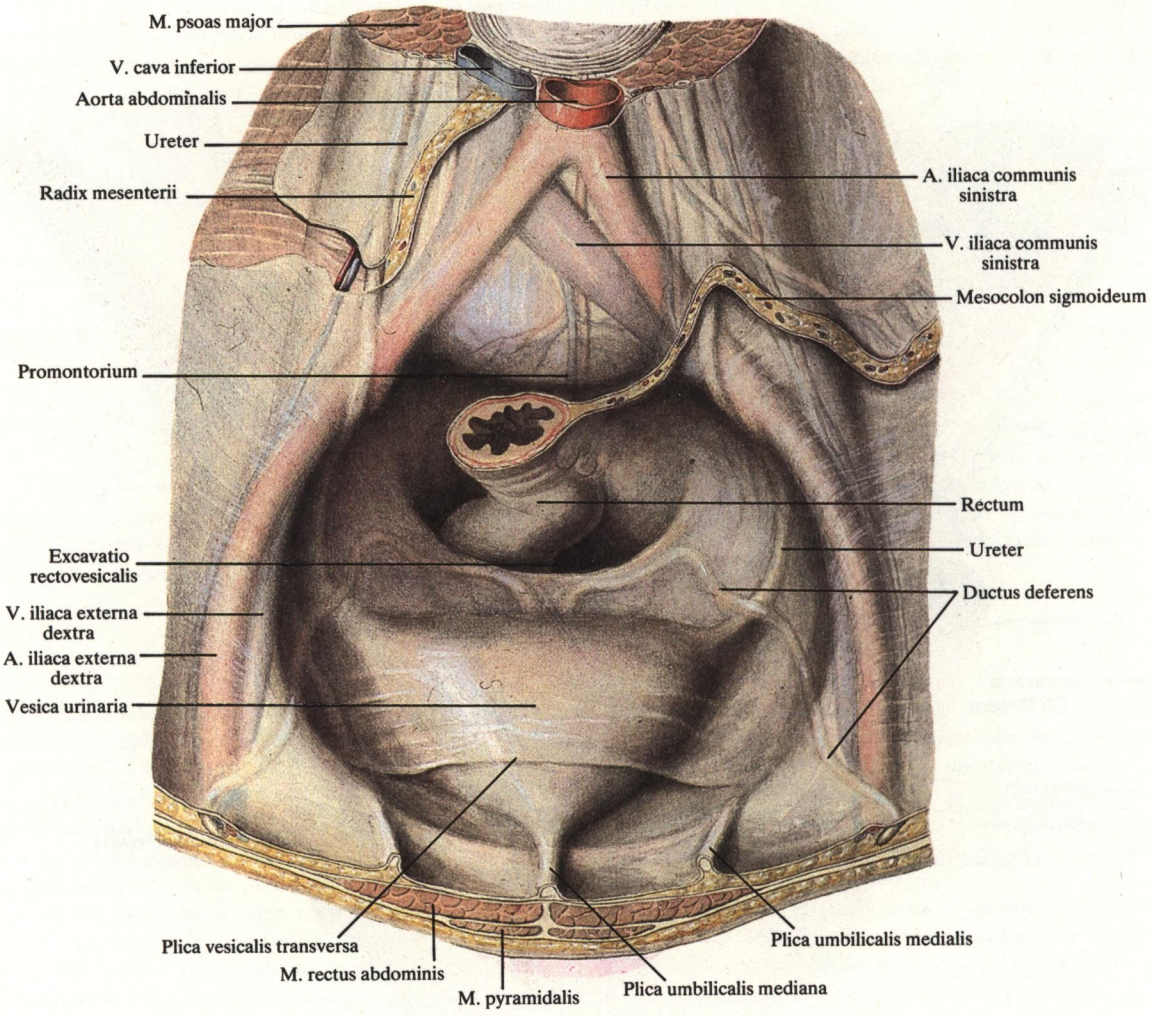

571. *Relation of peritoneum to organs of true pelvis (male);* superior aspect (½).

DEVELOPMENT AND AGE FEATURES OF THE ORGANS OF THE UROGENITAL SYSTEM

The urinary and genital organs are interrelated developmentally despite their different functional features. The mesoblast takes part in the formation of the organs of the urogenital system; it gives rise to the kidneys and reproductive glands. The ectoblast lining the cloaca and the entoblast of the dorsal part of hindgut take part in the formation of the efferent urinary and genital ducts and the reproductive organs. The organs of the urinary system—the kidneys—are laid down a little earlier than the reproductive organs and go through three developmental stages: pronephros, mesonephros, and metanephros.

The pronephros is laid down in the middle of the third week, the mesonephros—in the middle of the fourth week of intra-uterine life and reduces rapidly, taking part in the development of the male efferent genital ducts. Both these stages are superseded in the intra-uterine period by the stage of the permanent kidney which persists throughout life.

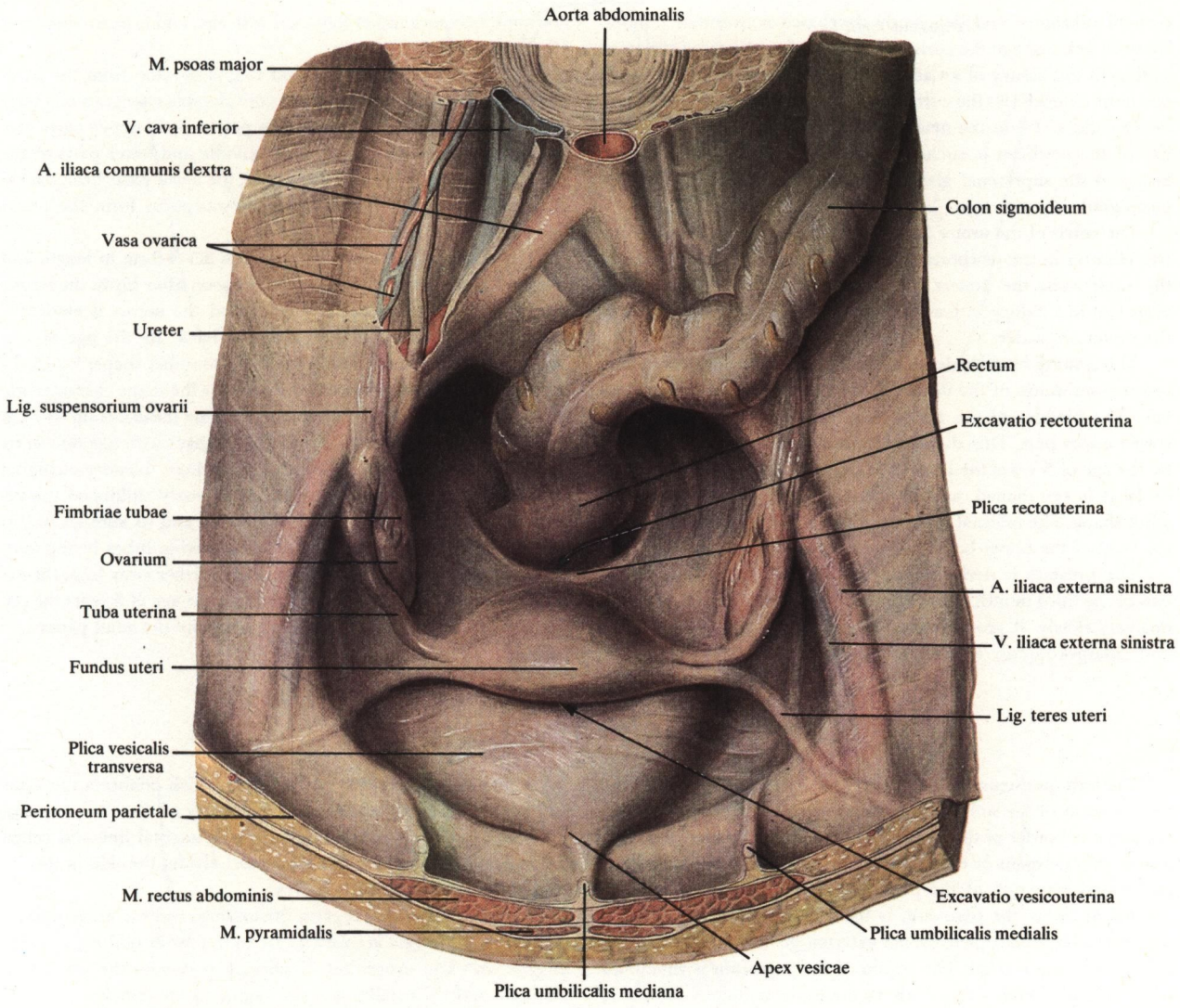

572. ***Relation of peritoneum to organs of true pelvis (female);*** superior aspect (½).

The lobate structure (14 lobes on the average) is seen distinctly in the kidneys of the newborn but disappears by the age of 2 to 4 years (Fig. 546).

The kidney of the newborn measures 3.5–3.7 cm in length, 1.7–2.1 cm in breadth, and 1.6 cm in thickness; it weighs 11–12 g. At the beginning of the second year of life the size almost doubles. The upper end of the kidney is at the level of the lower border of the body of the eleventh thoracic vertebra in the newborn, at the level of the middle of the twelfth thoracic vertebra at the age of 3–5 months of life, and reaches the level of the adult by the age of 2 years. The lower end of the right kidney is on the level of the lower border of the fourth lumbar vertebra, that of the left kidney is at the level of the middle of the body of this vertebra. In accordance with the described position of the kidneys, the renal arteries and veins run obliquely in relation to the origin from the aorta and emptying into the inferior vena cava.

The position of the hilum of the kidney is on the level of the second lumbar vertebra in the newborn and at the level of the first lumbar vertebra in the adult.

Section of the kidney of the newborn shows a poorly developed

cortical substance and deficiently developed convoluted tubules. By 9–10 years of age the cortical substance has the same structure as that in the kidney of an adult. The medullary substance develops more intensively: the cortical and the medullary substance are in the ratio of 1:4 in the newborn and 1:2 in the adult. Each kidney of the newborn is enclosed in its own capsule and attached firmly to the suprarenal gland by connective tissue which disappears gradually with age.

The pelvis of the ureter and the ureter itself have some distinctive features in the newborn. The pelvis is relatively wider than in the adult while the ureters are more tortuous. There are indications that in a kidney with a distinct lobate structure the pelvis and the ureter are wider.

The urinary bladder develops from a mesodermal germ which forms from union of the ventral part of the cloaca with the allantois. The bladder of the newborn is spindle-shaped with a narrowed upper part. This shape is retained to the age of 18 months, by the age of 5 years the bladder is shaped like a plum, by the age of 10 it is egg-shaped, and by the age of 15–17 it acquires the adult shape. The internal urethral orifice in the newborn is often at the level of the upper border of the symphysis.

The prostate is derived from the urethral epithelium by the end of the third month of the intrauterine period. The gland develops very slowly. It grows slightly in size by the age of 6–10 years and enlarges rapidly at puberty. The prostate is spherical in the newborn, becomes rather flattened with age, and is heart-shaped at 16 years of age.

The uterus, uterine tubes, and vagina develop from the paramesonephric ducts which undergo considerable changes along their course into the cavity of the future pelvis; their upper parts give rise to the uterine tubes, the fused middle and lower parts of the right and left ducts become the uterus, the lower parts form the vagina, while the mesenteries of the mesonephros form the broad ligaments of the uterus.

The uterus of the newborn measures 3.5–4.0 cm in length and weighs 2 g. A certain involution occurs soon after birth: the uterus becomes 2.5 cm long. In early childhood the uterus is elongated and slightly compressed from front to back. By the age of 8–9 years the body of the uterus acquires a rounded shape; by 12–14 years of age it is pear-shaped and then takes the shape characteristic of the uterus of an adult female. The vagina measures up to 3 cm in length in the newborn. Its position changes with age due to its gradual descent and the descent of the urinary bladder changing their topographo-anatomical relations. In early childhood the vagina forms an obtuse angle with the uterus and its anterior wall is slightly shorter than the posterior. The uterine tubes in the newborn are tortuous and their free ends are further away from the ovaries than those in an adult female. From the age of 5 years the position of the uterine tubes and ovaries acquire the adult pattern.

THE PERINEUM

The term **perineum** (Figs 573–577, 547, 562, 568, 570), in the narrow sense of the word, is applied to the area of tissues between the anterior border of the anus and the posterior border of the external genital organs or parts (the root of the scrotum in males and the posterior margin of the pudendal cleft in females). In topographic anatomy the perineum is the region of the outlet of the true pelvis. It is occupied by the external genital organs and the anal part of the rectum. The region of the perineum is rhomboid in shape and stretches anteriorly to the lower border of the pubic symphysis, posteriorly to the apex of the coccyx, and is bounded on both sides by the pubis, the ischium, and the sacrotuberous ligaments *(ligamenta sacrotuberalia)* and is separated from the thigh by the perineofemoral fold.

The **perineal region** *(regio perinealis)* forms the floor of the pelvis, thus closing its outlet. It is subdivided into an anterior, smaller **urogenital region** *(regio urogenitalis)* and a posterior, larger **anal region** *(regio analis)*. The outlet of the true pelvis is closed by muscles, fasciae, fat, and skin embedded differently in each region of the perineum.

A line slightly convex to the front, which connects the right and left ischial tuberosities, is the boundary of these two regions.

A ridge of skin situated on the medio-sagittal line and called the **raphe of the perineum** *(raphe perinei)* divides the skin in this region into the right and left halves.

The external genital organs, the urethra, and the urogenital diaphragm *(diaphragma urogenitale)* are in the urogenital region *(regio urogenitalis)*. The urogenital diaphragm transmits the urethra in the male and the urethra and the vagina in the female.

In the anal region *(regio analis)* are the anal canal *(canal analis)*, the rectum with the anus, the sphincter ani externus muscle, and the pelvic diaphragm *(diaphragma pelvis)*.

The two diaphragms, urogenital and pelvic, contribute to the formation of the floor of the pelvis.

All the muscles of the perineum are divided into muscles of the terminal part of the intestine, which are components of the anal region, and muscles of the external genital parts, which belong to the urogenital region.

THE PELVIC DIAPHRAGM

The **pelvic diaphragm** *(diaphragma pelvis)* (Fig. 577) is formed by the right and left levator ani muscles (*musculi levatores ani dexter* et *sinister*), the right and left coccygeus muscles (*musculi coccygei dexter* et *sinister*), the sphincter ani externus muscle, and fasciae.

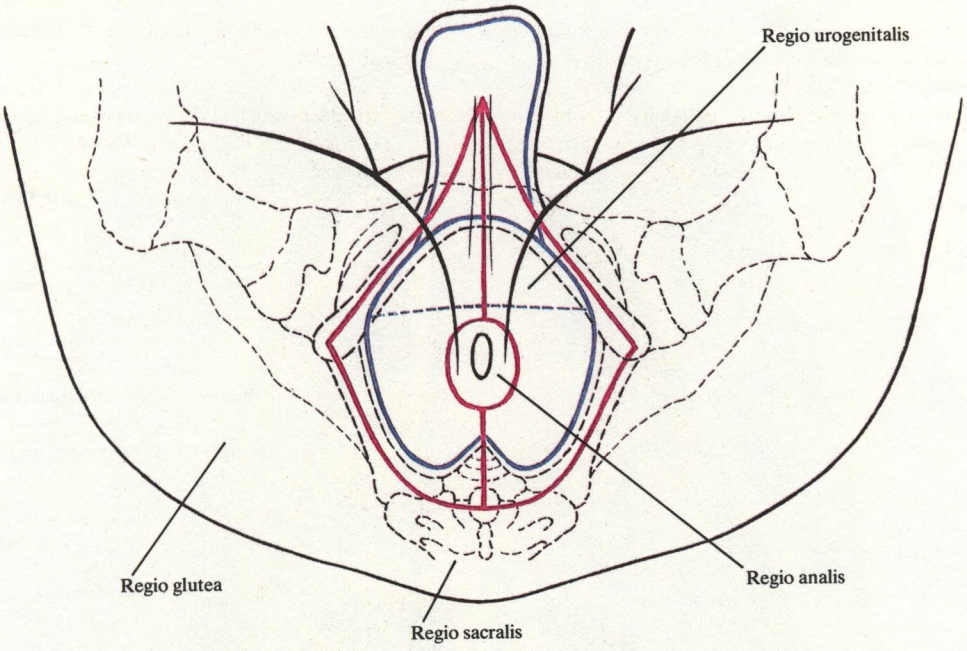

573. *Regions and lines of skin incisions of male perineum.*
[Blue line—boundaries (outlines) of regions; red line—skin incisions.]

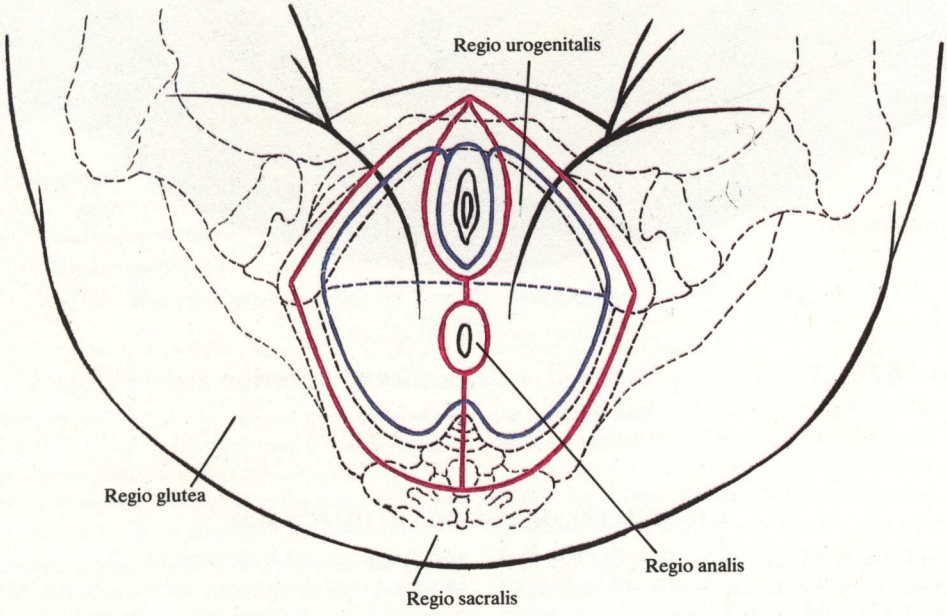

574. *Regions and lines of skin incisions of female perineum.*
[Blue line—boundaries (outlines) of regions; red line—skin incisions.]

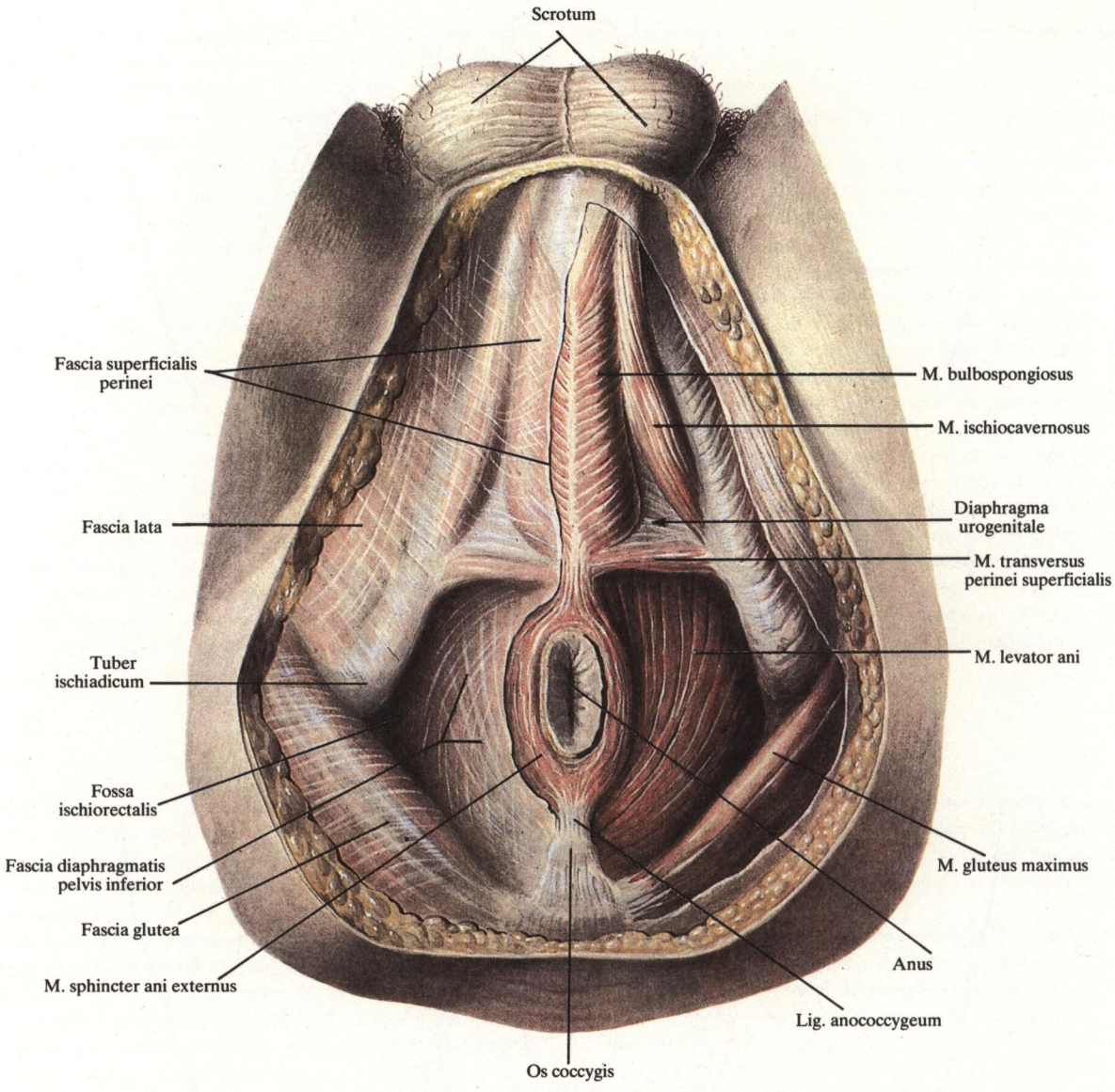

575. *Muscles and fasciae of male perineum;* inferior aspect (3/2).
(The fasciae are removed on the left.)

THE MUSCLES OF THE PELVIC DIAPHRAGM

1. The **levator ani muscle** *(musculus levator ani)* (Figs 575–577) is triangular and consists of the pubococcygeus and iliococcygeus muscles and together with the fasciae forms a funnel-shaped muscular sheet which descends to the anus.

(a) The **pubococcygeus muscle** *(musculus pubococcygeus)*; its lateral part arises from the anterior part of the **tendinous arch of the levator ani muscle** *(arcus tendineus musculi levatoris ani)* which is a thickened part of the obturator fascia at the site of origin of the levator ani muscle and the fascia covering it.

The medial parts of the pubococcygeus muscle arise from the internal surface of the pubic rami near the superomedial part of the obturator foramen.

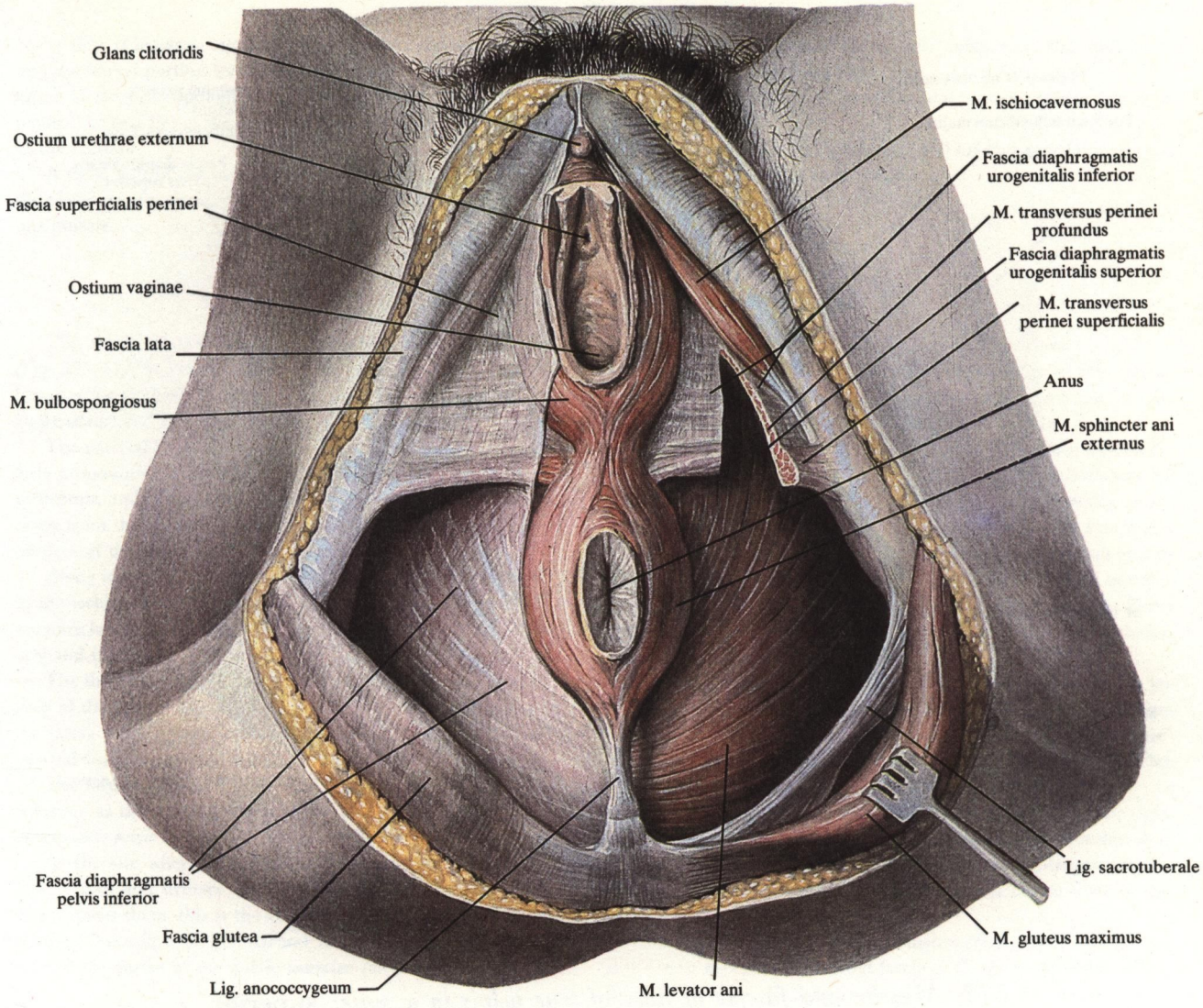

576. *Muscles and fasciae of female perineum;* inferior aspect (¾).

(The fasciae are removed on the left.)

From the place of its origin the muscle runs backwards, downwards, and medially and is inserted into the anococcygeal body *(ligamentum anococcygeum)*, the anterior sacrococcygeal ligament *(ligamentum sacrococcygeum ventrale)*, and the anterior wall of the rectum; along its course it gives off part of its bundles into the sphincter ani externus muscle. At the level of the perineal flexure *(flexura perinealis)* of the rectum the right and left pubococcygeus muscles are inserted behind the rectum under the rectococcygeal muscle *(musculus rectococcygeus)*. The pubococcygeus muscle is related anteriorly to the urethra, and to the prostate in males and the vagina in females; it is fused with these organs as well as with the rectum and urinary bladder and sends into them fibrous bundles with an admixture of elastic and muscle fibres.

Action: the muscle is a constrictor for the most part—concerted contraction of the right and left pubococcygeus muscles brings the posterior wall of the rectum closer to the anterior wall, thus narrowing the distal part of the rectum (the anus takes the shape of a transverse slit), and raises and pulls it forwards and upwards together with the floor of the true pelvis. In females the muscle also constricts the vagina.

(b) The **iliococcygeus muscle** *(musculus iliococcygeus)* arises from the tendinous arch, to the back of the origin of the pubococcygeus

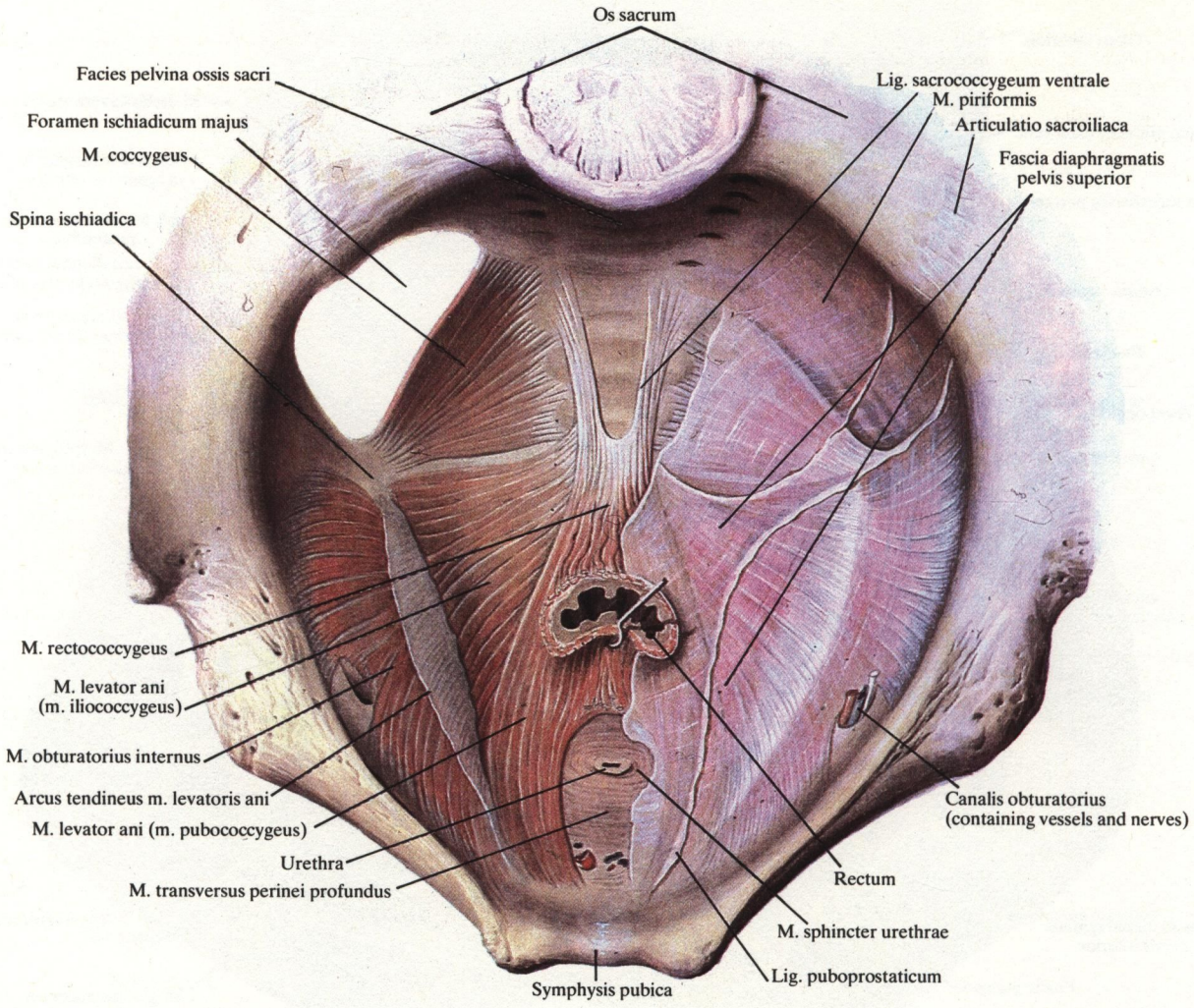

577. *Muscles and fasciae of floor of true pelvis in a male;* superior aspect (¾).

muscle. It runs backwards, downwards, and medially to be inserted into the coccyx below the pubococcygeus muscle. Its medial bundles form together with those of the contralateral muscle a common tendon stretching between the rectum and the apex of the coccyx. The lateral bundles pass to the lateral border of the coccyx. The iliococcygeus muscle is related posteriorly to the coccygeus muscle covering it superiorly.

Action: raises the floor of the pelvis and makes it more resilient and firmer.

2. The **coccygeus muscle** *(musculus coccygeus)* (Fig. 577) is a triangular sheet situated on the inner surface of the sacrospinous ligament; it originates by a narrow apex from the ischial spine, and its wide base is inserted into the lateral borders of the lower sacral and the coccygeal vertebrae. The anterior border of the muscle adjoins the posterior border of the levator ani muscle to form a continuous muscular sheet.

3. The **sphincter ani externus muscle** *(musculus sphincter ani externus)* (Figs 547, 562, 569, 575) is unpaired. It embraces the perineal (anal) part of the rectum distal to the pelvic diaphragm. Its upper bundles are in relation with the bundles of the levator ani muscle. Three parts are distinguished in the sphincter ani externus muscle: the **subcutaneous part** *(pars subcutanea)*, the **superficial part** *(pars superficialis)*, and the **deep part** *(pars profunda)*. Its medial portion is more powerfully developed and circular.

The lateral portion arises by a sharp posterior end from the posterior surface and apex of the coccyx, the anococcygeal body or

in the skin. It bypasses laterally the anal part of the rectum; anteriorly the lateral portion terminates by a sharp end in the tendinous raphe of the bulbospongiosus muscle and in the skin of the perineum. The bundles of the lateral part intersect behind and in front of the rectum.

A small part of the smooth muscles from the longitudinal bundle of the rectum join the striated fibres of the sphincter ani externus muscle.

Action: contraction of the muscle compresses the anus from the sides and makes it slit-like.

Innervation: the sacral and pudendal plexuses (*plexus sacralis* et *pudendus*).

Blood supply: internal pudendal and inferior rectal arteries *(arteriae pudenda interna* et *rectalis inferior)*.

THE FASCIA OF THE MUSCLES OF THE TRUE PELVIS

The **fascia of the muscles of the true pelvis** *(fascia pelvis)* (Figs 575–577) is a continuation of the intra-abdominal fascia and forms in the cavity of the pelvis the **parietal pelvic fascia** *(fascia pelvis parietalis)* and the **visceral pelvic fascia** *(fascia pelvis visceralis)*.

The parietal fascia lining the walls of the true pelvis is particularly pronounced in the region of the obturator (obturator fascia), piriformis, and coccygeus muscles. The parietal fascia arises superiorly from the arcuate line and is intimately fused with the lower borders of the pubis and ischia.

Along its extension from the lower part of the pubic symphysis to the ischial spine the parietal fascia is thickened by the levator ani muscle arising from this line and two fasciae covering it superiorly and inferiorly.

The thickened line of the parietal fascia is called the **tendinous arch of the levator ani muscle** *(arcus tendineus musculi levatoris ani)*; the fascia covering the levator ani muscle is also referred to the parietal fascia.

The fascia covering the superior (inner) surface of this muscle is known as the **superior fascia of the pelvic diaphragm** *(fascia diaphragmatis pelvis superior)*.

At the site where this fascia approaches the internal organs (the rectum and urinary bladder) it is thick and gives off layers which invest them, this is the **visceral pelvic fascia** *(fascia pelvis visceralis)*. The origin of the visceral fascia is called the **tendinous arch of the fascia of the pelvic muscles** *(arcus tendineus fasciae pelvis)*.

The visceral fascia envelops the bladder and rectum, in females also the vagina and in males the prostate, seminal vesicles, and the ampullae of vasa deferentia.

The part of the visceral fascia in front of the rectum and in males separating it from the prostate, seminal vesicles, and bladder is called the **rectovesical septum** *(septum rectovesicale)*; in females it separates the rectum from the vagina and is known as the **rectovaginal septum** *(septum rectovaginale)*. This fascia arises superiorly from the floor of the peritoneal pouch which separates these organs, and terminates inferiorly on the floor of the pelvis, due to which it is also called peritoneo-perineal aponeurosis.

The **inferior fascia of the pelvic diaphragm** *(fascia diaphragmatis pelvis inferior)* covers the lower surface of the levator ani muscle. It also arises from the tendinous arch of the muscle.

Thickenings of the fascia of the pelvic muscles form ligaments: the paired **puboprostatic ligaments** *(ligamenta puboprostatica)* in males and the **pubovesical ligaments** *(ligamenta pubovesicalia)* in females. They arise on the posterior surface of the pubic symphysis and stretch backwards to the prostate and bladder in males and to the urethra and bladder in females. Among the fibrous bundles forming these ligaments are bundles of smooth muscle fibres which are constituents of the pubovesical muscles *(musculi pubovesicales)*.

The levator ani muscle and the fascia covering it form the lateral and posterior parts of the floor of the pelvis; the lateral border of the floor passes on the tendinous arch of the muscle, the medial—on the tendinous arch of the fascia of the pelvic muscles lying on the median border of the levator ani muscle.

In front of the rectum, between the medial borders of the right and left pubococcygeus muscles, is an area free of muscles; it is closed inferiorly by the urogenital diaphragm *(diaphragma urogenitale)* which thus contributes to the formation of the floor of the pelvis.

The **superficial fascia of the perineum** *(fascia superficialis perinei)* is the most superficially located fascia of the perineal region which limits from below all the structures of the anal and urogenital regions described above (the fasciae of the urogenital diaphragm are described in the section *The Urogenital Diaphragm*).

The **ischiorectal fossa** *(fossa ischiorectalis)* (Figs 570, 575) is formed laterally by the ischial tuberosity and the fascia of the obturator internus muscle, and medially by the inferior fascia of the pelvic diaphragm; superiorly it extends to the place of origin of the levator ani muscle. This fossa is filled by the **ischiorectal pad of fat** *(corpus adiposum fossae ischiorectalis)* which transmits vessels and nerves invested in a fascial canal called the **pudendal canal** *(canalis pudendalis)*.

THE UROGENITAL DIAPHRAGM

The **urogenital diaphragm** *(diaphragma urogenitale)* like the pelvic diaphragm, is a musculofascial sheet which is situated in the anterior part of the true pelvis, between the inferior pubic rami and the rami of the ischia.

Its upper surface is formed by the **superior fascia of the urogenital diaphragm** *(fascia diaphragmatis urogenitalis superior)*, the lower surface—by the **inferior fascia of the urogenital diaphragm,** or the **perineal membrane** (*fascia diaphragmatis urogenitalis inferior*, s. *membrana perinei*) (Figs 576, 577); they are both fastened on each side to the inferior pubic ramus and the ramus of the ischium.

In front of the urethra the anterior border of the diaphragm does not reach the pubic symphysis but forms a dense and tightly stretched **transverse ligament of the pelvis** *(ligamentum transversum perinei)*.

The free space between the pubic symphysis, the inferior pubic ligament, and the transverse ligament transmits the deep dorsal vein of the penis *(vena dorsalis penis profunda)* or the deep vein of the clitoris *(vena dorsalis clitoridis profunda)*. The superior and inferior fasciae unite on the posterior border of the urogenital diaphragm to form its posterior boundary.

The superior fascia in males is fused with the sheath of the prostate *(fascia prostatae)*. Both fasciae are fused with the walls of the urethra, and in females also with the wall of the vagina.

Between the superior and inferior fasciae of the urogenital diaphragm is the **deep perineal space** *(spatium perinei profundum)* in which two muscles are lodged: the sphincter urethrae muscle *(musculus sphincter urethrae)* anteriorly and the deep transverse perinei muscle *(musculus transversus perinei profundus)* posteriorly.

Into the muscle in the deep perienal space are embedded the bulbo-urethral glands *(glandulae bulbourethrales)* in males and the greater vestibular glands *(glandulae vestibulares majores)* in females.

The muscles of the urogenital diaphragm and those of the external genital organs are the muscles of the urogenital region.

THE MUSCLES OF THE UROGENITAL DIAPHRAGM

1. The **deep transverse perinei muscle** *(musculus transversus perinei profundus)* (Figs 569, 576) is a paired, narrow, and small muscle. It arises on the ischial tuberosities to the back of the site of insertion of the ischiocavernosus muscle and runs to the midline to unite with the contralateral muscle.

2. The **sphincter urethrae muscle** *(musculus sphincter urethrae)* (Fig. 577) is paired and lies in front of the deep transverse perinei muscle. Peripheral bundles running to the pubic rami and the fascia of the urogenital diaphragm, and central circular bundles lying deeper, around the membranous part of the urethra, are distinguished in this muscle. Besides, it is fused with the prostate in males and with the vagina in females. A few smooth fibres join the striated muscle bundles.

Action: compresses the urethra as well as the bulbourethral glands in the male and the greater vestibular glands in the female.

Innervation and blood supply: see *The Muscles of the Pelvic Diaphragm*.

3. The **superficial transversus perinei muscle** *(musculus transversus perinei superficialis)* (Figs 569, 575, 576) is inconstant and may be absent on one or both sides. It is situated at the posterior border of the urogenital diaphragm and is a thin muscular band stretching across the perineum.

Its lateral end is inserted into the ischium, the medial end intersects with the contralateral muscle along the median line and is partly interlaced with the bulbospongiosus muscle and partly with the sphincter ani externus muscle.

THE MUSCLES OF THE EXTERNAL GENITAL ORGANS

1. The **ischiocavernosus muscle** *(musculus ischiocavernosus)* (Fig. 575) is a paired narrow muscular slip. It arises by a narrow tendon from the medial surface of the ischial tuberosity, passes forwards inferior to the crus of the corpus cavernosum penis (clitoridis), and is lost on its dorsal surface in the fibrous coat. In some cases it unites on the dorsal surface of the penis with the contralateral muscle to form a kind of loop at its root. The posterior end is at the site of origin of the superficial transversus perinei muscle.

Action: compresses the superficial veins of the penis as a result of which stasis of blood occurs in the corpora cavernosa, which contributes to making the penis erect; in females its action is negligible.

2. The **bulbospongiosus muscle** *(musculus bulbospongiosus)* (Figs 548, 575) is paired. It embraces the inferior and lateral bulging surfaces of the bulb of the penis up to the place of fusion of the corpora cavernosa. Posteriorly its bundles reach the sphincter ani externus muscle.

Three layers are distinguished in the muscle. The superficial layer arises from the fibrous raphe on the midline of the tunica albuginea of the bulb of the penis. The second layer begins from the transverse fibrous raphe formed by the posterior border of the fascia of the perineum. The third layer is the deepest and embraces the posterior part of the bulb of the penis.

The bulbospongiosus muscle terminates anteriorly in the fascia on the dorsum of the penis; posteriorly it is joined to the superficial transversus perinei muscle and to the anterior end of the sphincter ani externus muscle. The junction of the bulbospongiosus, superficial transversus perinei, and the sphincter ani externus muscles with the middle of the posterior border of the urogenital diaphragm is called the **perineal body** *(centrum tendineum perinei)*.

The bulbospongiosus muscle in females encircles the orifice of the vagina. After passing around it on both sides, the muscle runs forwards to be inserted into the tunica albuginea of the clitoris, on its superior and lateral surfaces; the posterior parts of the muscle are interlaced into the perineal body.

Action: compresses the bulb and corpora cavernosa of the penis and, with them, the bulbo-urethral glands and the deep dorsal

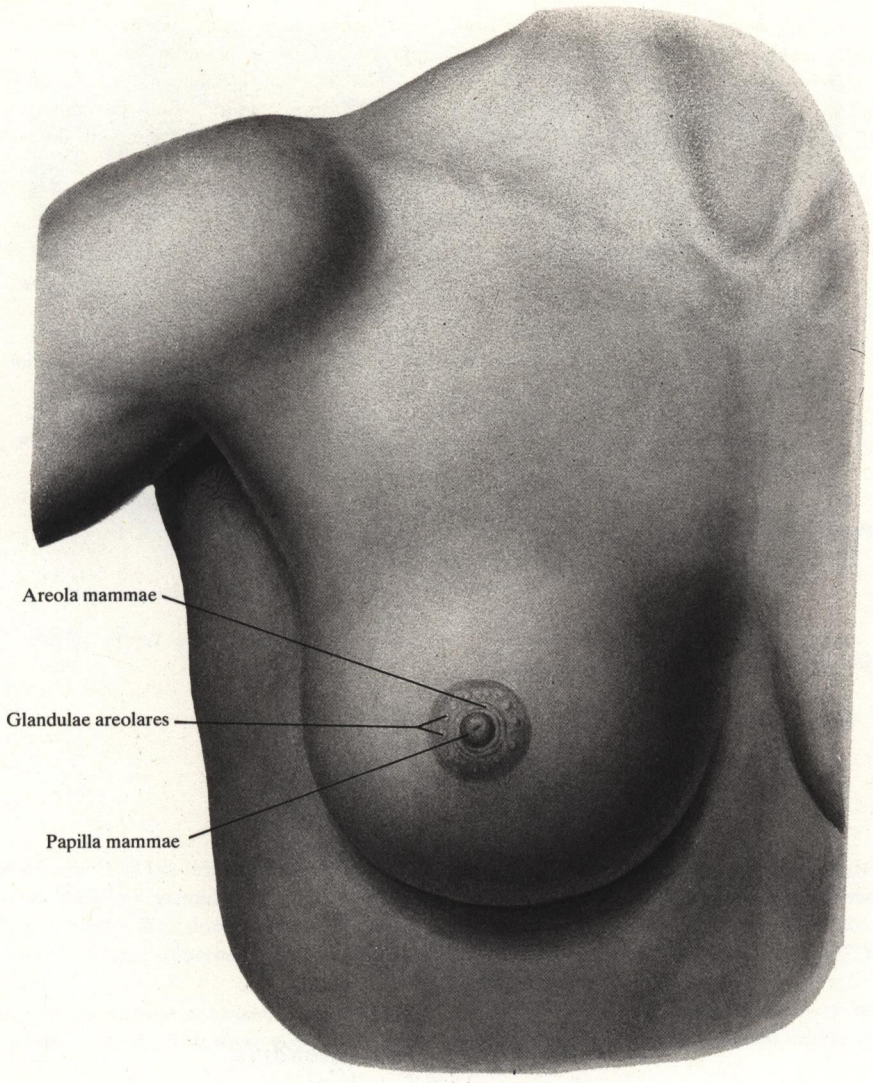

578. *Mammary gland (glandula mammaria) of female* (2/5).

vein of the penis. In females it constricts the orifice of the vagina, compresses the bulb of the vestibule, and the greater vestibular gland.

Innervation and blood supply: see *The Muscles of the Pelvic Diaphragm*.

THE MAMMARY GLAND

The **mammary gland** *(glandula mammaria)* (Figs 578–580) is situated on the anterior surface of the pectoralis major and partly the serratus anterior muscles in the space between the median and axillary lines and extends from the third to the sixth, sometimes the seventh, rib.

The mammary gland is surrounded by fatty tissue, which determines its shape. Its size and shape change considerably with age and in different functional conditions (pregnancy, lactation).

A depression is formed between the right and left breasts. The **areola of the breast** *(areola mammae)* is in the middle area of the

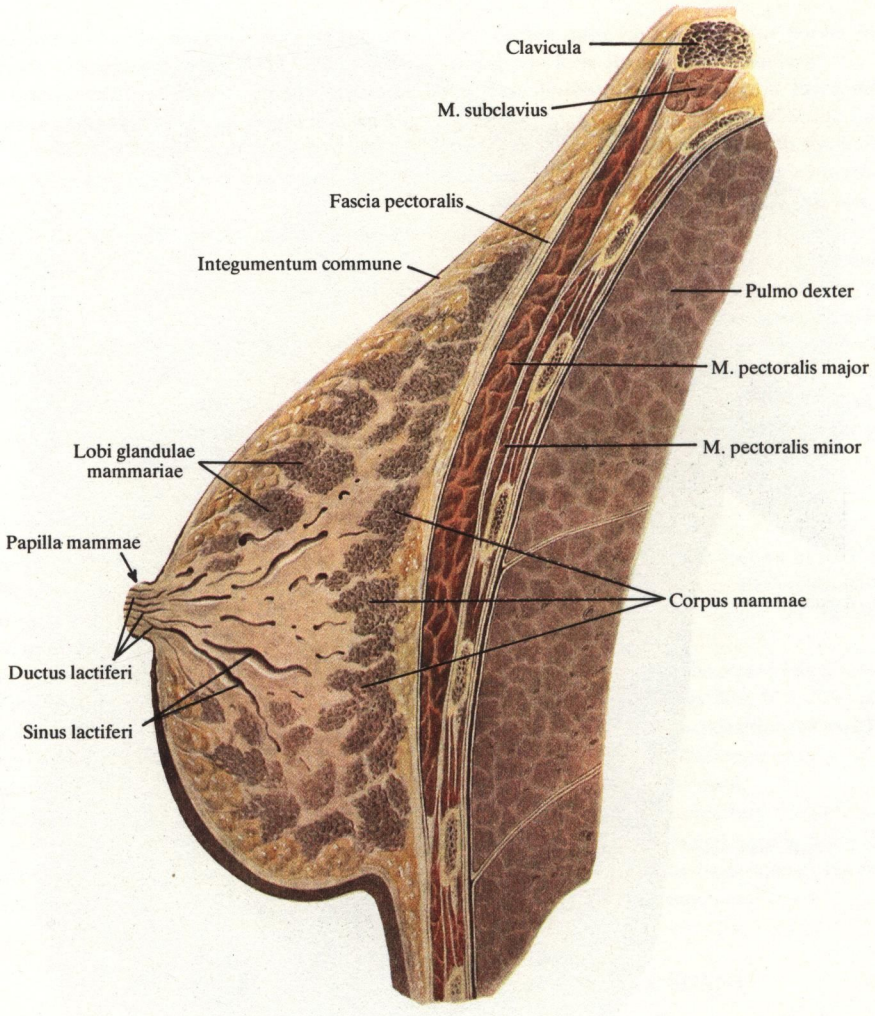

579. *Mammary gland (glandula mammaria) of female (⅔).*
(Sagittal section.)

gland, on the level of the fifth rib and slightly lateral to the mamillary line (*linea mamillaris* s. *medioclavicularis*) with the **nipple of the breast** *(papilla mammae)* in its centre. Both the areola and the nipple are pigmented.

The mammary gland is made up of the glandular, fatty and fibrous tissue.

The **body of the breast** *(corpus mammae)* is composed of 15 to 20 separate **lobes of the mammary gland** *(lobi glandulae mammariae)* which are surrounded by fatty tissue.

Each lobe has an efferent **lactiferous duct** *(ductus lactiferus)* which runs to the nipple and before entering it forms a spindle-shaped dilatation called the **lactiferous sinus** *(sinus lactiferus)*. The terminal narrowed part of the duct pierces the nipple and opens on its tip by funnel-shaped dilated lactiferous apertures. The number of the apertures varies from 8 to 15, and is less than the number of lobes because some of the ducts unite. Each lobe of the mammary gland and its body as a whole are covered by fatty tissue lending it a semispherical shape. Connective-tissue processes run from the anterior surface of the gland to the skin. The posterior surface of the gland is smooth and separated from the underlying fascia of the pectoralis major muscle by a layer of capsule. The connective-tissue capsule investing the gland fastens ("suspends") it on the clavicle and also sends septa between the lobes of the gland.

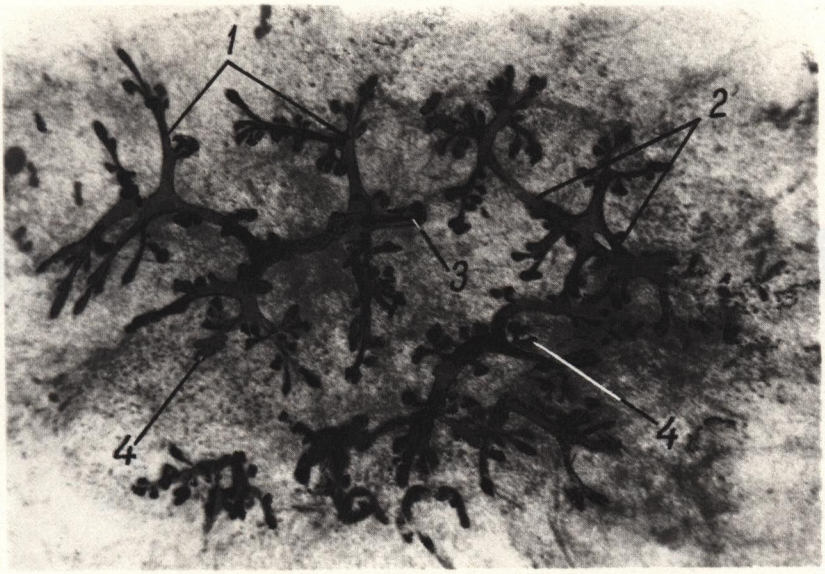

580. *Area of mammary gland of 19-year-old female* (specimen prepared by N. Kuznetsova). (Photomicrograph.)

(Area of a totally stained specimen.)

1—ducts of glandular lobules
2—ducts
3—common duct of lobule
4—clusters of projections

Under the skin of the areola of the breast are about 15 small projections which are rudimentary mammary glands called the **areolar glands** *(glandulae areolares)*; their ducts open on the surface of the areola. A few sweat and large sebaceous glands are present in the region of the areola.

The **male mammary gland** *(mamma masculina)* is rudimentary. It consists of a small amount of connective tissue and a few glands devoid of ducts.

The **accessory mammary glands** (female or male) (*mammae accessoriae, femininae* et *masculinae*) occur sometimes in females and males. They are located above or below the normal gland.

Innervation: the intercostal nerves (Th_2-Th_7) *(nervi intercostales)*; plexuses on the arterial walls.

Blood supply: the internal mammary, lateral thoracic, and intercostal arteries (*arteriae thoracicae interna* et *lateralis, intercostales*).

THE SCIENCE OF THE VESSELS ANGIOLOGY

Angiologia

Angiology *(angiologia)* is the sum of knowledge related to the vascular system.

Taking into consideration some morphological and functional features, the vascular system is classified into the **blood vascular system** *(systema sanguineum)*, or the circulatory system, directing the blood *(haema)* along closed circles of tubes, and the **lymphatic system** *(systema lymphatica)* in which the lymph *(lympha)* flows in only one direction—from the tissues to the veins of the neck and then to the heart. The blood vascular system also includes the system of haematopoietic organs (the bone marrow, lymph glands, spleen, the liver in the embryonal period, and the thymus in childhood) which is intimately linked with the blood, and which continuously replenishes the formed elements of the blood as they die.

The central organ of the circulatory system is the **heart** *(cor)* which consists of two atria and two ventricles (see Figs 626, 627).

In accordance with the direction of the flow of blood, the blood vessels are divided into **arteries** *(arteriae)* conveying blood from the heart to the organs; **capillaries** *(vasa capillaria)* in which metabolic processes take place, and **veins** *(venae)* along which the blood returns to the heart. The capillaries and the vessels closest to them form the microcirculatory bed the components of which, besides the capillaries, are the **arterioles** *(arteriolae)*, **precapillaries** *(precapillares)*, **postcapillaries** *(postcapillares)*, **venules** *(venulae)*, and **arteriovenous anastomoses** *(anastomoses arteriovenosae)*. The structure and topography of the first links of the lymphatic system are closely connected with the distribution of the blood capillaries in the tissues. The microcirculatory bed provides direct exchange of substances between the blood and the cells of the organs.

In the arcade type of arteriole branching, numerous anastomoses between their end branches as well as between the venule tributaries form. In the terminal type of branching the end branches of the arterioles do not anastomose; after giving off several generations of branches they become continuous with the precapillaries, and the last-named—with the capillaries. The structure of the microcirculatory bed is characterised by marked organ-specific features which are determined by the specific function of the blood capillaries.

The walls of the arteries and veins are made up of three layers: an inner coat called the **tunica intima**, a middle coat known as the **tunica media** and an outer coat—the **tunica adventitia** *(tunica externa)*.

The **tunica intima** is formed of endothelium represented by endotheliocytes fitting closely to one another on a subendothelial layer which is their cambial layer.

The **tunica media** is composed mainly of circularly arranged smooth muscle cells as well as of connective-tissue and elastic elements.

The **tunica adventitia** is formed of collagen fibres and a series of longitudinal bundles of elastic fibres.

The walls of the blood-carrying vessels and the lymphatic vessels are supplied by tiny arteries and veins called the **vasa vasorum**; lymph is drained by the **vasa lymphatica vasorum**.

The vessels are innervated by vascular nerve plexuses embedded in the tunica adventitia and tunica media and formed of nervi vasorum. They are composed both of vegetative and somatic (sensory) nerve fibres.

The walls of the arteries differ in structure from those of the veins: the muscular coat of the veins is less developed. **Venous valves** *(valvulae venosae)* are present in the veins, particularly in the small and medium-size veins (Fig. 583).

The following types of arteries are distinguished according to the degree of development of the muscular or elastic elements of the tunica media: an elastic type (the aorta and pulmonary trunk), a musculoelastic type (the carotid, femoral, and other arteries of a similar calibre), and a muscular type (all the other arteries).

The walls of the capillaries are formed of a single layer of endothelial cells on a basement membrane.

The calibre of the blood vessels and the thickness of their walls change with increasing distance from the heart and as a result of their gradual ramification in the organs and tissues of the body. The character of branching of the vessels (their architecture) in each organ has its specific features.

Extra- and intra-organic vessels communicate with one another to form anastomoses (extra-organic and intra-organic); the branches which connect the vessels are called **anastomotic vessels** *(vasa anastomotica)*. In some places the anastomoses between the vessels are so numerous that they form an **arterial** or **venous network** *(rete arteriosum, rete venosum)* or a **vascular plexus** *(plexus vasculosus)*.

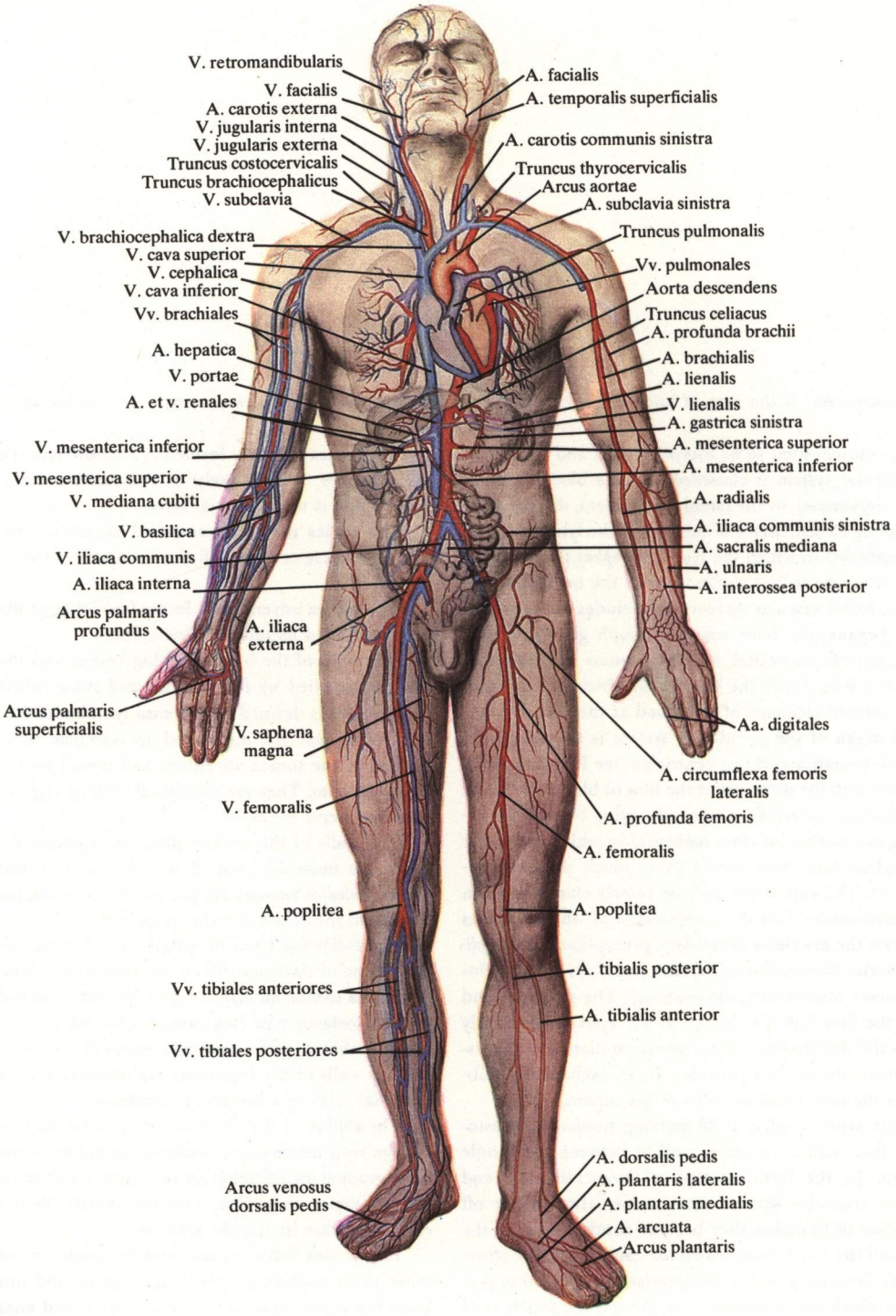

581. *Blood vascular system* (general scheme).

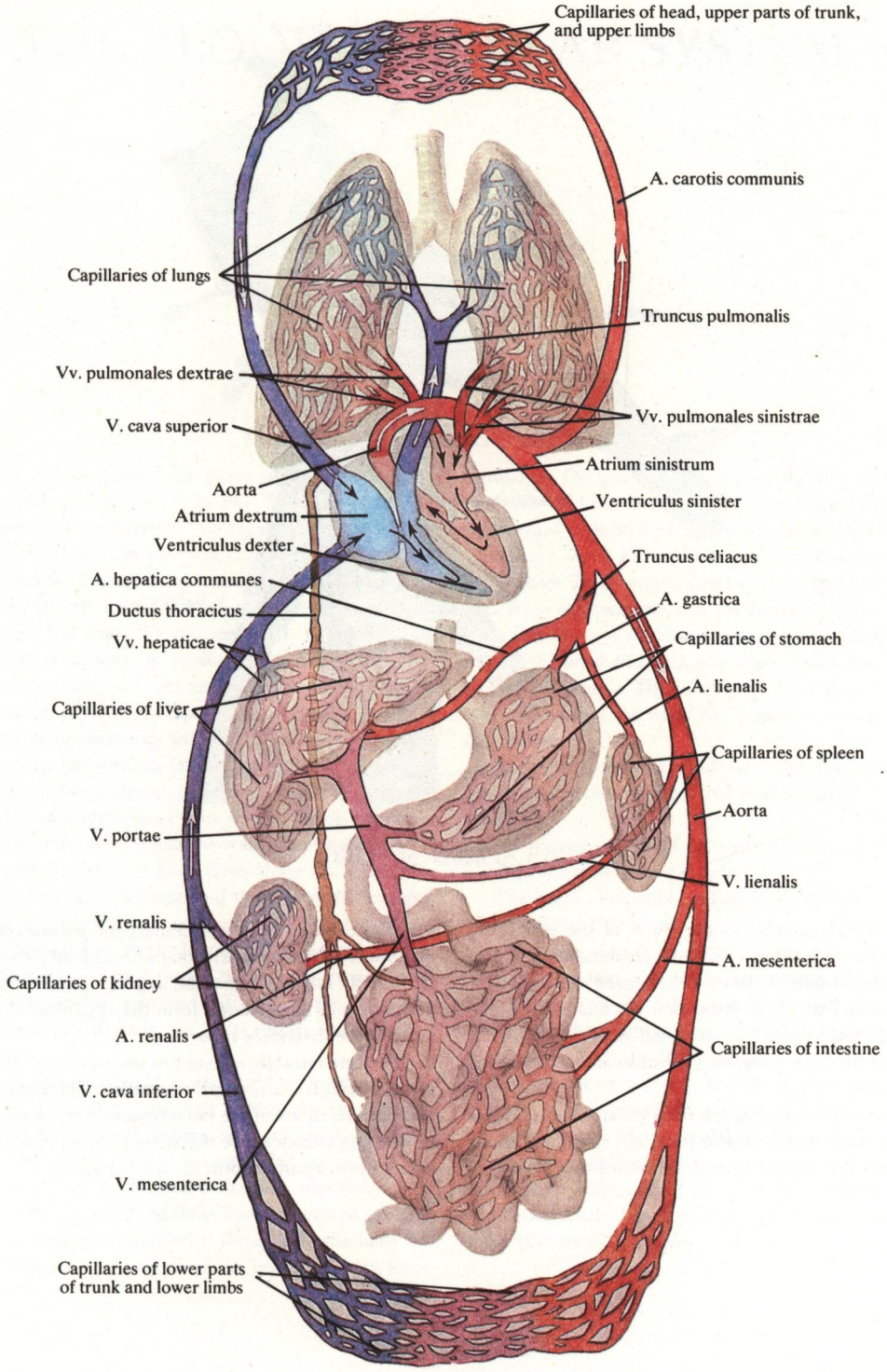

582. *Diagram of systemic (greater) and pulmonary (lesser) circulation.*

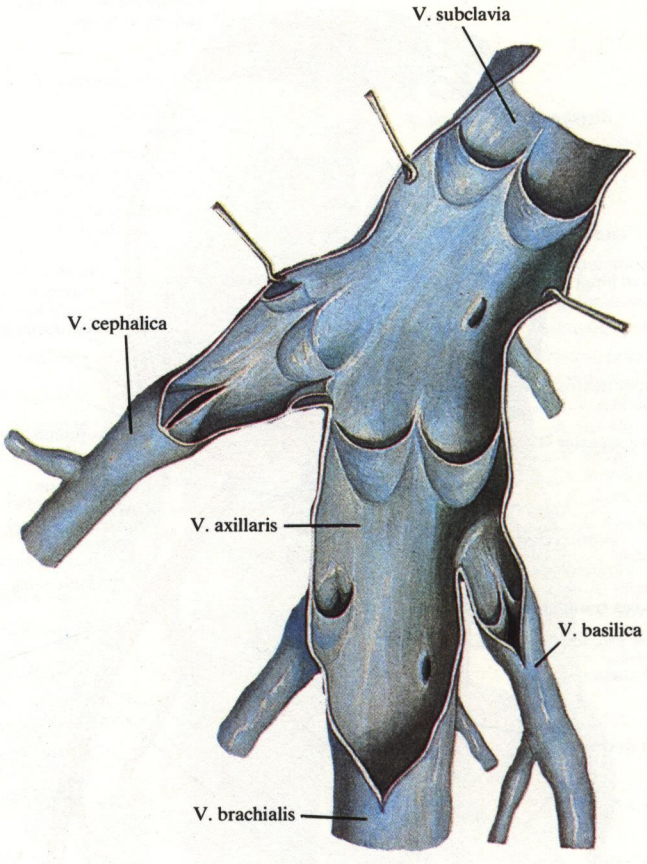

583. *Valves of veins.*

The anastomoses stretch parallel to the trunk of the vessel and connect its segments which are at a lesser or greater distance from one another, and also connect vessels in the organs and tissues.

Vessels which take part in the formation of collateral circulation are called **collateral vessels** *(vasa collateralia)*; they restore circulation in a part of the body when the flow of blood in the principal vessel is obstructed.

Besides anastomoses connecting arteries with arteries and veins with veins (intrasystemic anastomoses) there are communications between arteries and veins (intersystemic anastomoses). These are the arteriovenous (arteriolovenular) anastomoses (*anastomoses arteriovenosae* s. *arteriovenulares*) along which blood passes from the arteries directly into the veins (the fingers, capsule of the kidney). The arteriovenous anastomoses form the apparatus of derivative circulation—the derivative apparatus.

The **rete mirabile** is found in some parts of the arterial and venous system. It is a network of capillaries in which the afferent and efferent vessels are of the same type, as, for instance, in the glomerulus of the kidney where the afferent vessel divides into capillaries which unite again to form an arterial vessel.

THE BLOOD VASCULAR SYSTEM

GENERAL CIRCULATION

The circulatory system includes the blood vessels and the central organ of circulation—the heart (Figs 581, 582).

The heart consists of four cavities: the right and left atria and the right and left ventricles. Each atrium communicates with the corresponding ventricle. A septum separates the right atrium and right ventricle from the left atrium and left ventricle, as a result of which the right and left heart are distinguished. Each ventricle communicates with its atrium by means of an atrioventricular orifice *(ostium atrioventriculare)*. There are two such orifices in the heart: one between the right atrium and the right ventricle, which is called the right atrioventricular orifice *(ostium atrioventriculare dextrum)*, and the other between the left atrium and the left ventricle—this is the left atrioventricular orifice *(ostium atrioventriculare sinistrum)*. The right and left orifices have a valve which regulates the flow of blood from the atrium into the ventricle of the heart.

Venous blood from the whole body flows along the veins into the right atrium *(atrium cordis dextrum)* and then through the right atrioventricular orifice into the right ventricle of the heart *(ventriculus cordis dexter)*. From the ventricle blood enters the pulmonary trunk *(truncus pulmonalis)* and then via the pulmonary arteries *(arteriae pulmonales)* flows into the right and left lung. In the lungs the pulmonary arteries ramify to form the finest vessels—the capillaries *(vasa capillaria)*.

In the lungs the venous blood is saturated with oxygen, becomes arterial, and flows along the four pulmonary veins *(venae pulmonales)* into the left atrium *(atrium cordis sinistrum)*. It then leaves the atrium through the left atrioventricular orifice and enters the left ventricle of the heart *(ventriculus cordis sinister)*.

From the left ventricle the blood flows into the greatest arterial trunk—the aorta, and is then channelled throughout the body by the branches of the aorta which divide in the body tissues to form capillaries. On giving up oxygen to the tissues and receiving carbon dioxide from them the blood turns venous. The capillaries unite again to form larger vessels—veins *(venae)*.

All the veins of the body unite to form progressively larger veins which finally empty into two main trunks—the superior vena cava *(vena cava superior)* and the inferior vena cava *(vena cava inferior)*. The superior vena cava drains blood from the regions and organs of the head and neck, the upper limbs, and some areas of the walls of the trunk. The inferior vena cava drains blood from the lower limbs, and the walls and organs of the cavities of the pelvis and abdomen.

Both venae cavae bring blood to the right atrium which also receives venous blood from the heart itself (see *The Veins of the Heart*).

As a result the blood moves in a closed circle. The movement is called the general circulation.

The lesser circulation and greater circulation are distinguished in the general circulation.

The lesser circulation *(circulus sanguinis minor)*, or pulmonary circulation, is that part of the circulation which begins from the right ventricle of the heart, passes through the pulmonary trunk and its branches, the capillary network of the lungs, the pulmonary veins, and ends in the left atrium.

The greater circulation *(circulus sanguinis major)*, or systemic circulation, is that part of the general circulation which begins from the left ventricle of the heart, passes through the aorta and its branches, the capillary network and veins of the organs and tissues of the whole body, and ends in the right atrium.

Consequently, blood moves in two circles which communicate in the cavities of the heart.

THE HEART

The **heart** *(cor)* (Figs 584–587) is an almost conical hollow organ with well developed muscular walls. It is situated in the lower part of the anterior mediastinum on the central tendon of the diaphragm, between the right and left pleural sacs; it is enclosed in the pericardium and connected to the great blood vessels (see Fig. 603).

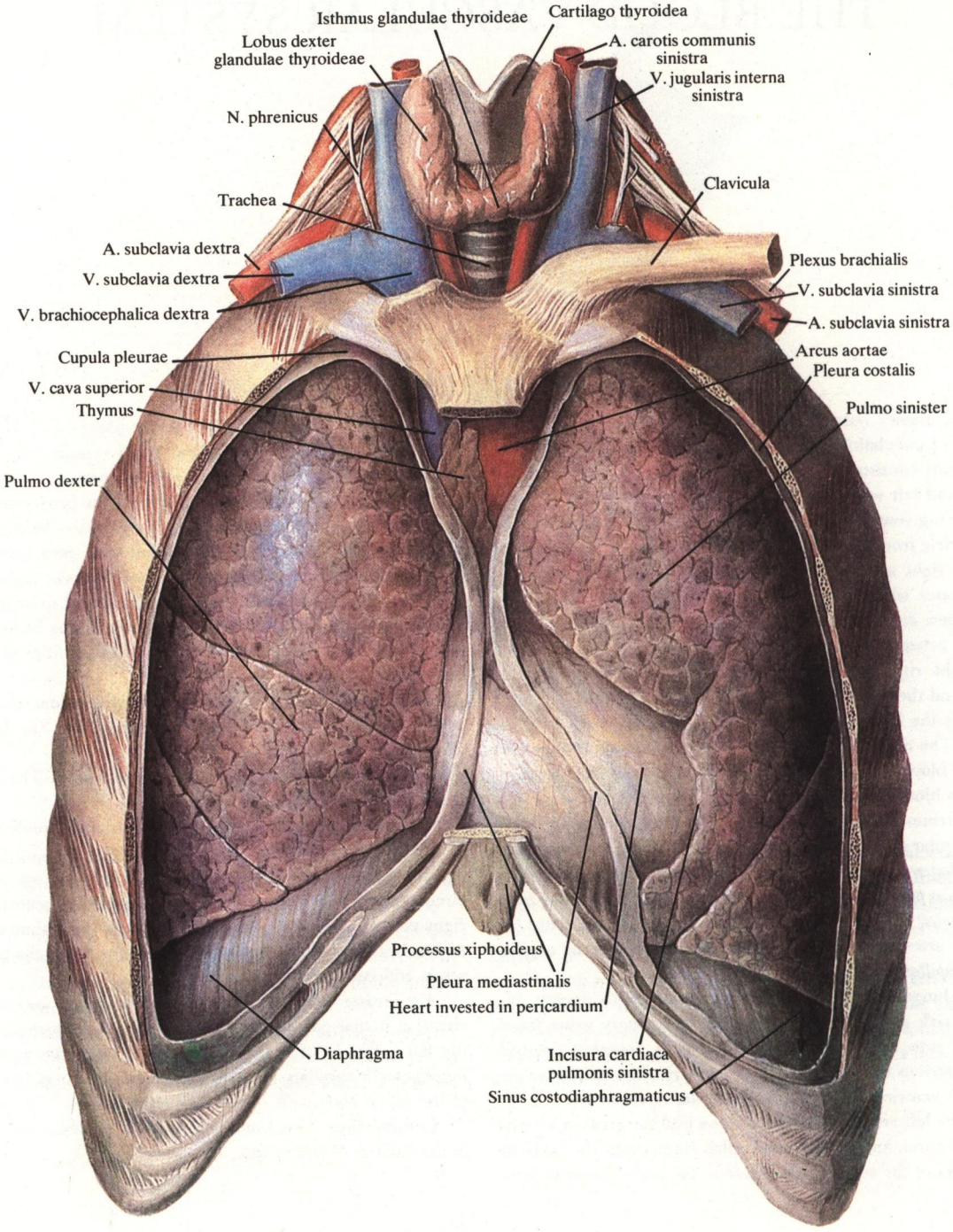

584. *Position of organs of cavity of thorax;* anterior aspect (⅖).

(The anterior wall of the cavity and the corresponding parts of the parietal pleura are removed.)

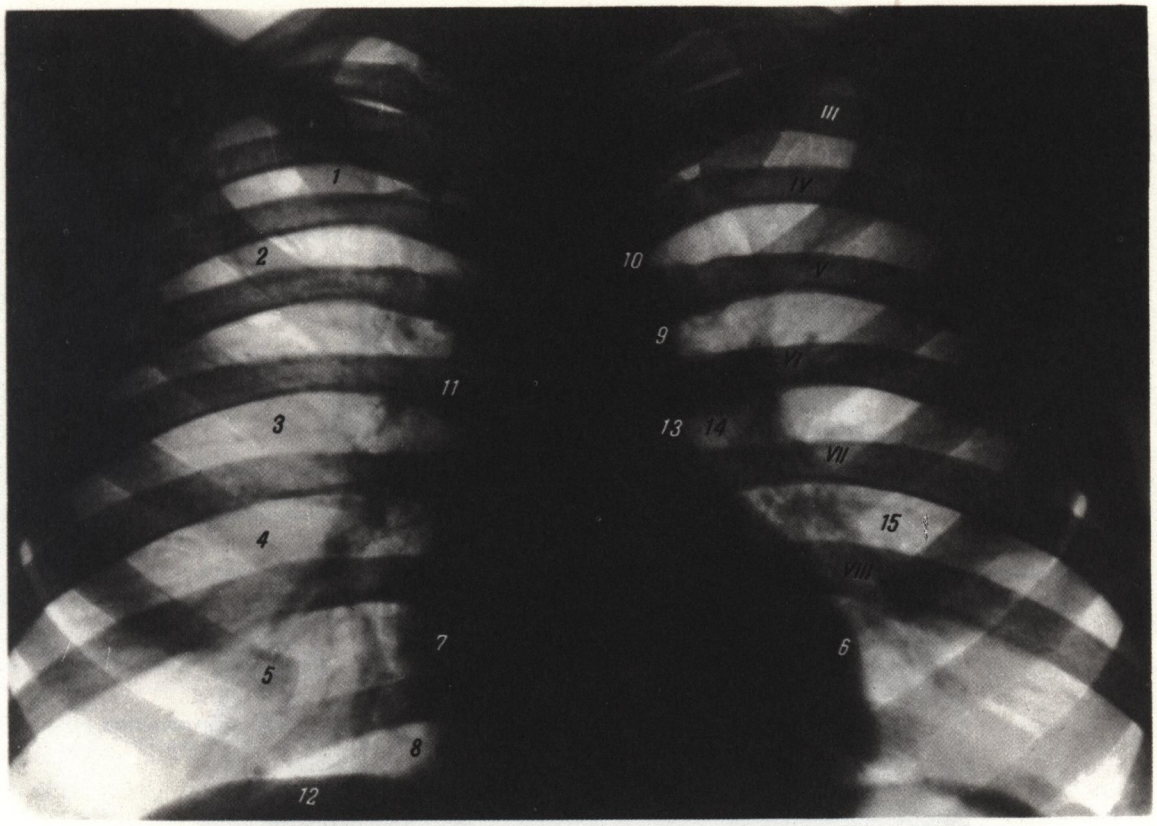

585A. *Thorax: heart and lungs of an adult.* (Radiograph.)

1-5—anterior segments of ribs
6—left ventricle
7—right atrium
8—costomediastinal sinus
9—descending aorta
10—arch of aorta
11—superior vena cava and ascending aorta
12—right dome of diaphragm
13—pulmonary trunk
14—shadow of root of lung
15—pulmonary pattern
III-VII—posterior segments of ribs

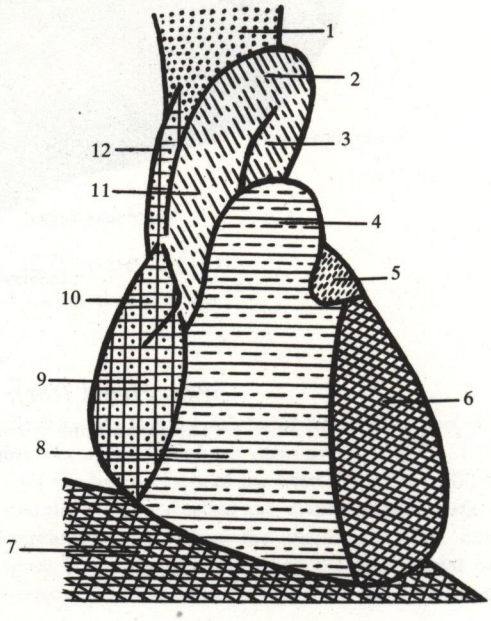

585B. *Anatomo-radiological diagram of heart shadow in anterior position.*

1—vascular bundle
2—arch of aorta
3—descending aorta
4—pulmonary trunk
5—auricle of left atrium
6—left ventricle
7—right dome of diaphragm
8—right ventricle
9—right atrium
10—auricle of right atrium
11—ascending aorta
12—superior vena cava

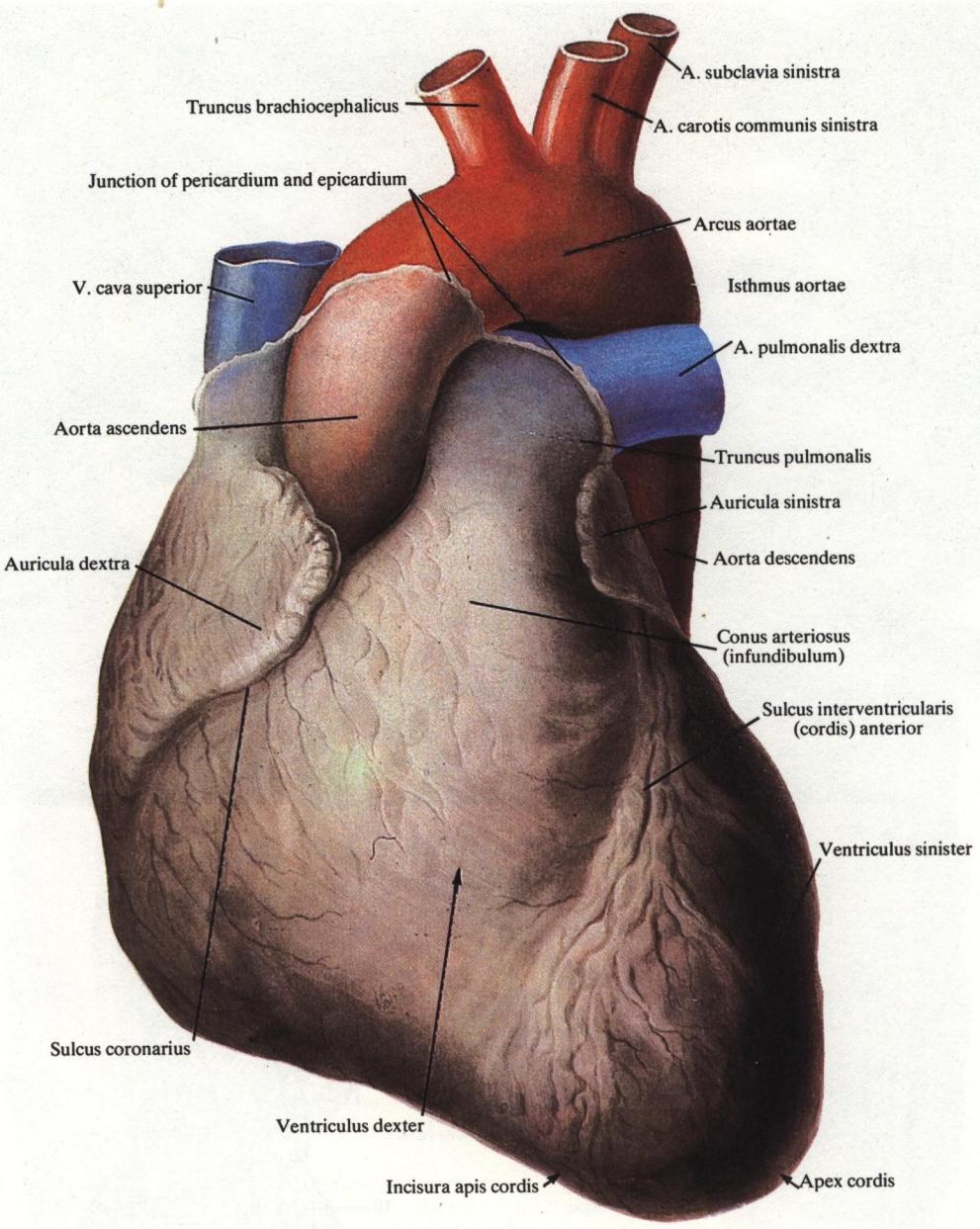

586. *Heart (cor);* anterior aspect (1/1).

(The pericardium is removed at its junction with the epicardium.)

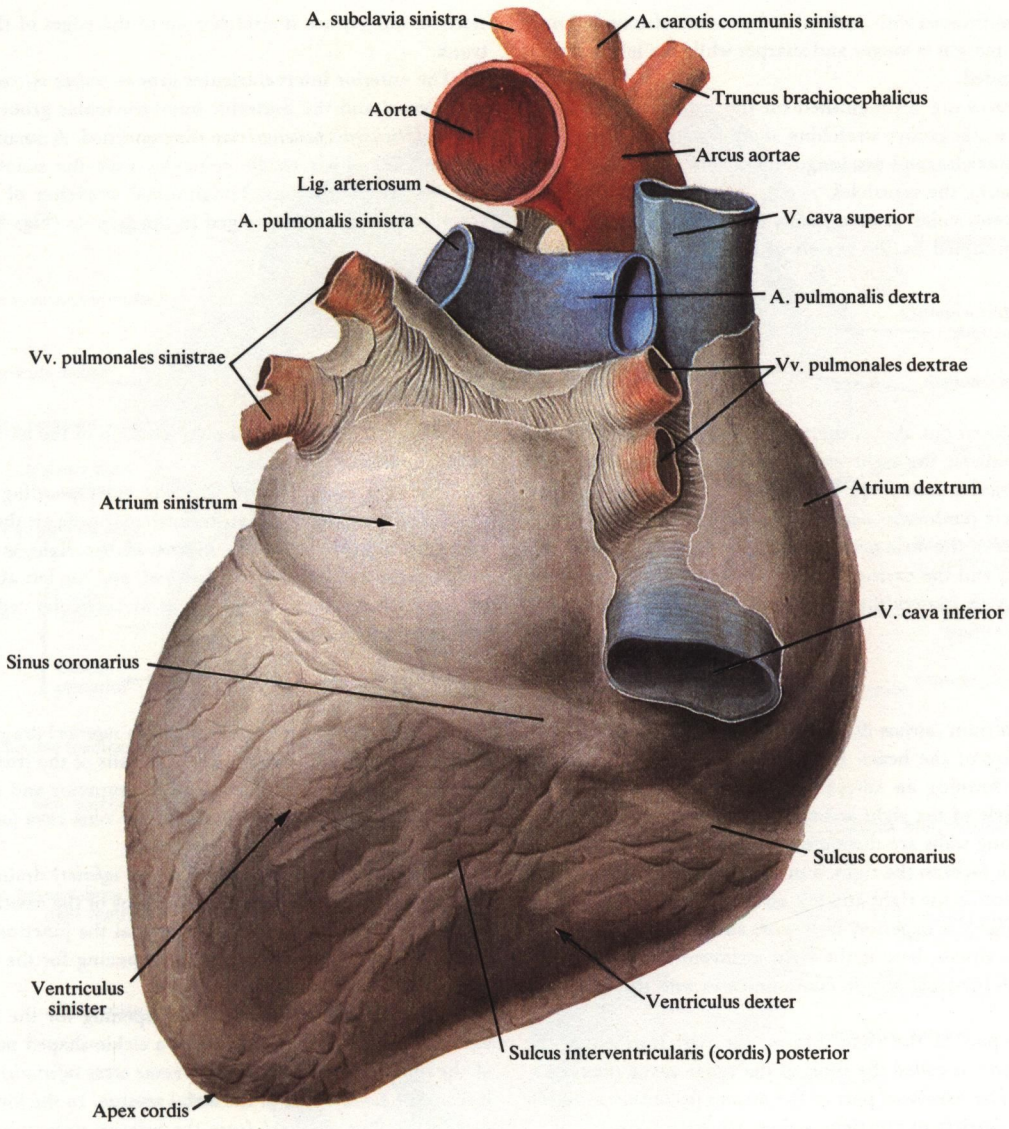

587. *Heart (cor);* posterior aspect (1/1).
(The pericardium is removed at its junction with the epicardium.)

The heart is shorter and rounded in shape in some cases, or elongated and pointed in others. When filled with blood it is almost the same size as the fist of the person examined. In general the heart of a male is greater in size and weight than the heart of a female and its walls are thicker.

The posterosuperior widened part of the heart is called the **base of the heart** *(basis cordis)*; the great veins enter it and great arteries leave it. The anteroinferior freely lying part of the heart is called the **apex of the heart** *(apex cordis)*.

Of the two surfaces of the heart (Figs 586, 587) the flattened posteroinferior one, called the **diaphragmatic surface** *(facies diaphragmatica)*, rests upon the diaphragm. The anterosuperior, slightly bulging surface, is called the **sternocostal surface** *(facies sternocostalis)* and faces the sternum and the costal cartilages. Both

surfaces are continuous with each other by means of rounded margins; the right margin is longer and sharper while the left margin is short and rounded.

Three grooves are distinguished on the surface of the heart: one atrioventricular groove stretching along the junction of the atria with the ventricles, and two longitudinal, anterior and posterior grooves separating the ventricles.

The **atrioventricular groove** *(sulcus coronarius)* (Figs 586, 587, 599, 600) is occupied by the vessels of the heart proper. On the sternocostal surface it stretches up to the edges of the pulmonary trunk.

The **anterior interventricular groove** *(sulcus interventricularis cordis anterior)* and the **posterior interventricular groove** *(sulcus interventricularis cordis posterior)* are distinguished. A small notch called the **incisura apicis cordis** coincides with the point where these grooves are continuous. Longitudinal branches of the coronary vessels of the heart are lodged in the grooves (Figs 586, 594, 599, 600).

THE CAVITY OF THE HEART

As it is pointed out above, the cavity of the heart is separated into four chambers: the right atrium *(atrium dextrum)*, the right ventricle *(ventriculus dexter)*, the left atrium *(atrium sinistrum)*, and the left ventricle *(ventriculus sinister)* (Fig. 588).

The cavities of the atria are separated by the atrial septum *(septum interatriale)* and the cavities of the ventricles—by the ventricular septum *(septum interventriculare)* whose direction is represented on the surface of the heart by the position of the anterior and posterior longitudinal grooves.

The atria communicate with the corresponding ventricles of the heart by means of the atrioventricular orifices: the right atrium with the right ventricle by means of the right atrioventricular orifice *(ostium atrioventriculare dextrum)*, and the left atrium with the left ventricle by means of the left atrioventricular orifice *(ostium atrioventriculare sinistrum)*.

THE RIGHT ATRIUM

The **right atrium** *(atrium dextrum)* (Figs 586–589) is in the right part of the base of the heart. It is irregularly cuboidal in shape with the apex forming an anteriorly directed ear-shaped portion called the **auricle of the right atrium** *(auricula dextra)*.

The following walls are distinguished in the right atrium: a lateral wall which faces to the right; a medial wall directed to the left which is common to the right and left atria and is the **atrial septum** *(septum interatriale)*; a superior, posterior, and anterior walls. The inferior wall is absent, here is the right atrioventricular orifice by means of which the right atrium communicates with the right ventricle.

The wider part of the right atrium, the part into which the great veins empty, is called the **sinus of the venae cavae** *(sinus venarum cavarum)*. The narrowed part of the atrium is continuous anteriorly with the **auricle of the right atrium** *(auricula dextra)*.

These parts of the atrium are separated on the external surface by the **sulcus terminalis** which is a shallow obliquely stretching arch-like groove; it begins under the inferior vena cava and ends in front of the superior vena cava. A small posterior auricular appendage is encountered medially of the sulcus terminalis between the orifice of the inferior vena cava and the atrioventricular groove.

The **auricle of the right atrium** *(auricula dextra)* is the projecting part of the atrium and is shaped like a flattened cone whose apex is directed to the left towards the pulmonary trunk. The inner curved surface of the auricle faces the root of the aorta. The superior and inferior margins of the auricle bear small protuberances.

The superior and inferior venae cavae, the coronary sinus, and small veins of the heart proper enter the right atrium (Fig. 600).

1. The **superior vena cava** *(vena cava superior)* drains blood from the head, neck, upper limbs, and the walls of the trunk and enters the right atrium at the junction of the superior and anterior walls by means of the **opening to the superior vena cava** *(ostium venae cavae superioris)* (Figs 581, 582, 589).

2. The **inferior vena cava** *(vena cava inferior)* drains blood from the lower limbs and the walls and organs of the cavities of the pelvis and abdomen. It enters the atrium at the junction of the superior and posterior walls through the **opening for the inferior vena cava** *(ostium venae cavae inferioris)*.

On the anterior margin of the opening for the inferior vena cava in the cavity of the atrium is a sickle-shaped muscular **valve of the inferior vena cava** *(valvula venae cavae inferioris)* stretching to it from the **fossa ovalis** of the **atrial septum**. In the foetus this valve directs the flow of blood from the inferior vena cava through the foramen ovale cordis into the cavity of the left atrium (see *Circulation in the Foetus*). The valve often contains one large external and a few small tendinous threads.

The venae cavae meet at an obtuse angle; the distance between their openings measures up to 1.5–2.0 cm. A small **intervenous tubercle** *(tuberculum intervenosum)* is found on the inner surface of the atrium between the openings for the venae cavae.

3. The **coronary sinus** *(sinus coronarius)* (Fig. 600) is the common collector for the veins of the heart proper. It opens at the junction of the medial and posterior walls of the right atrium under the valve of the inferior vena cava (Fig. 589).

At the right margin of the opening for the coronary sinus is a small **valve of the coronary sinus** *(valvula sinus coronarii)*. The free border of the valve is directed at the atrial septum. The valve bears

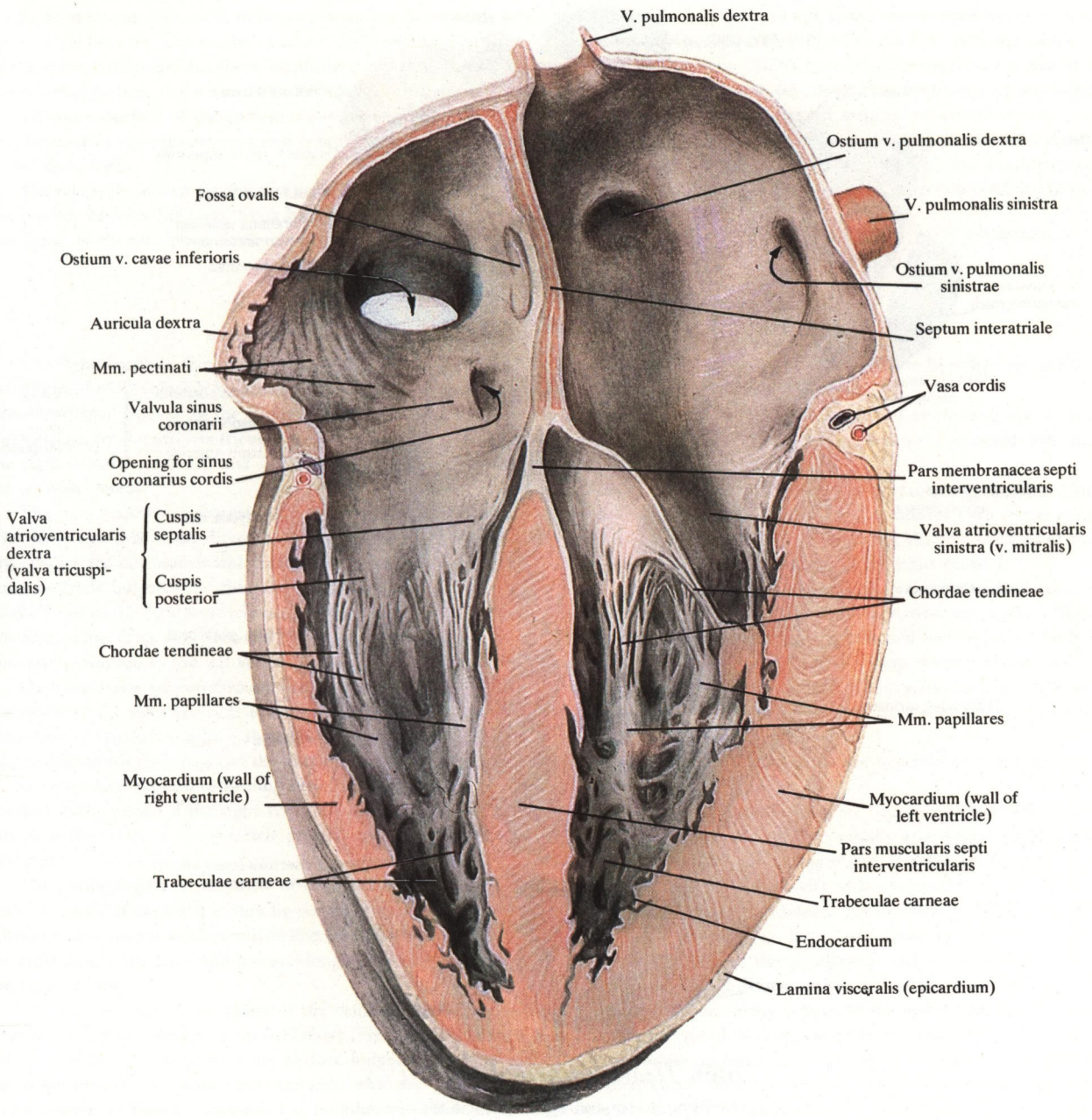

588. *Heart (cor);* anterior aspect (1/1).
(Longitudinal section.)

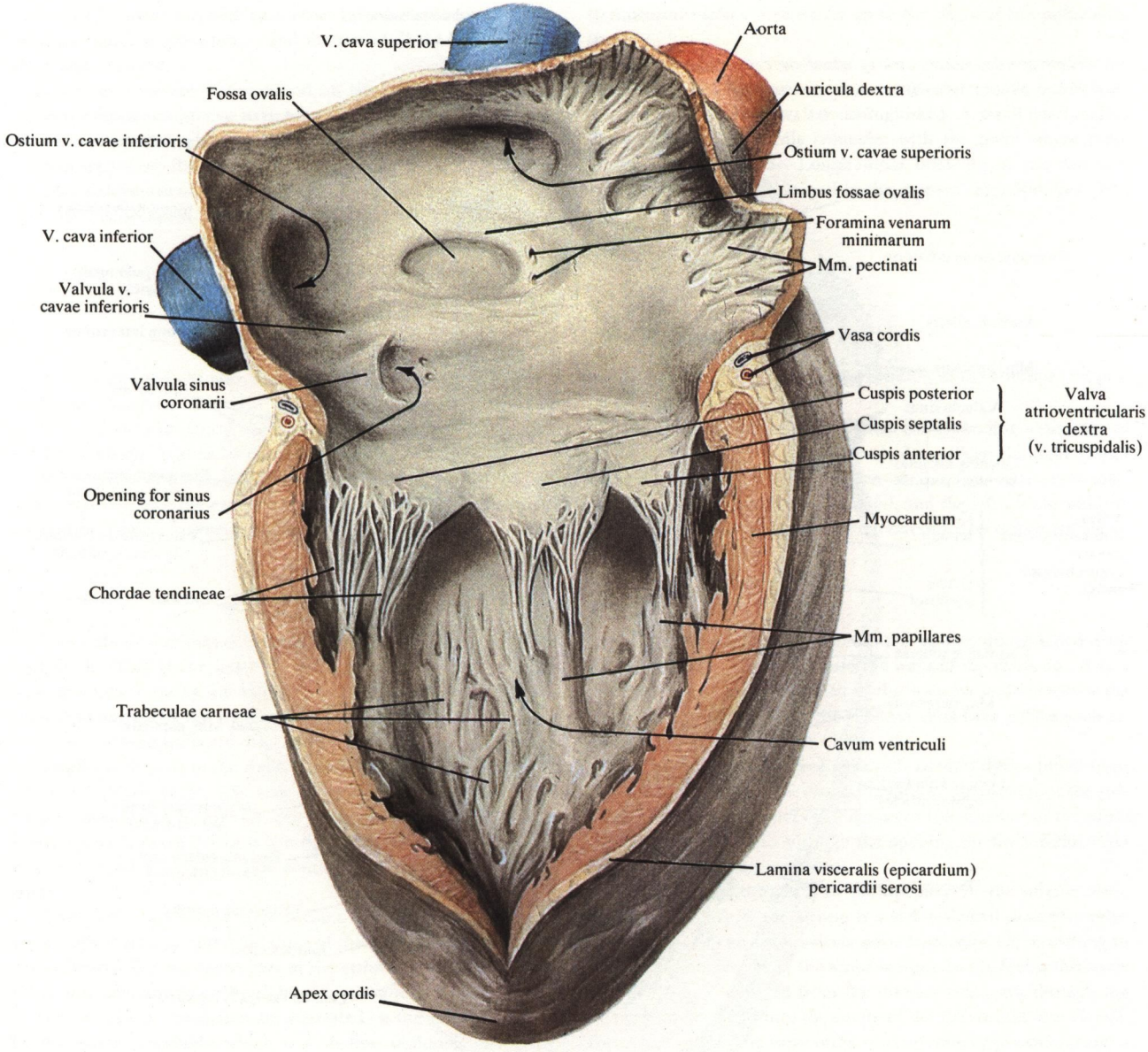

589. *Heart (cor);* right half (1/1).
(The right atrium and right ventricle are opened.)

some openings transmitting small veins of the heart.

4. The **venae cordis minimae** are the small veins of the heart proper which drain blood from its walls. They open through the **foramina venarum minimarum** mainly on the atrial septum and on the lower parts of the right (lateral) and anterior walls of the atrium (Fig. 589).

The outlines of the inner surface of the right atrium differ. The medial (left) and the posterior walls are smooth. The lateral (right) and anterior surfaces are uneven because the **musculi pectinati** form elevations in the cavity of the atrium in which superior and inferior muscular bundles are distinguished. The superior bundle stretches from the openings for the venae cavae to the superior wall of the atrium, the inferior bundle runs on the inferior margin of the right wall superiorly to the atrioventricular groove.

Small muscular elevations stretch upwards and downwards between these bundles. The musculi pectinati originate in the region of the crista terminalis; the above mentioned sulcus terminalis on the external surface of the atrium corresponds to this crista.

The inner surface of the auricle of the right atrium is uneven and covered by the musculi pectinati crossing one another in different directions.

The relatively smooth medial (left) wall of the right atrium, i.e. the septum between the atria, has a hollow oval depression called the **fossa ovalis**. It forms from closure of the foramen ovale through which the right and left atria communicate in the embryonal period (Figs 588, 589, 698). The floor of the fossa ovalis is very thin and in many adults has a slit-like opening the size of a pin point, which is a remnant of the foramen ovale of the foetal heart and is easily seen in the left atrium.

The **annulus ovalis** *(limbus fossae ovalis)* (Fig. 589) is formed by a small muscular elevation binding it anteriorly and inferiorly; the medial end of the valve of the inferior vena cava is attached to the annulus in front.

THE RIGHT VENTRICLE

The **right ventricle** *(ventriculus dexter)* (Figs 586–589) is separated from the left ventricle by the anterior and inferior (posterior) interventricular grooves on the surface of the heart, and from the right atrium by the atrioventricular groove. The lateral border of the right ventricle is sharp and is the **right border of the heart** *(margo dexter cordis)*.

The right ventricle is shaped like a three-sided pyramid whose base faces upwards in the direction of the right atrium, while the apex is directed downwards and to the left. The anterior wall of the right ventricle bulges while the posterior wall is flat. The left, or medial, wall of the right ventricle is the **ventricular septum** *(septum interventriculare)* (Figs 588, 589) and bulges into its interior, i.e. it is concave in relation to the left ventricle.

On a transverse section through the apex of the heart (Fig. 597) the cavity of the right ventricle is seen as a slit which is stretched from front to back; on section through the junction of the upper and middle thirds the cavity has the shape of a triangle whose base is the ventricular septum projecting into it. Two parts are distinguished in the cavity of the right ventricle: a wider posterior part (which is the cavity of the ventricle proper) and a narrower anterior part.

The posterior part of the cavity of the ventricle communicates with the cavity of the right atrium by means of the **right atrioventricular orifice** *(ostium atrioventriculare dextrum)*, which is situated on the right and to the back and has an elongated rounded shape in the right atrium.

The anterior part of the cavity of the ventricle, called the **infundibulum** (*conus arteriosus* s. *infundibulum*) (Fig. 586), is cylindrical and has smooth walls. Its outer surface bulges. The cavity of the infundibulum is continuous upwards with the **pulmonary trunk** *(truncus pulmonalis)* through the **pulmonary orifice** *(ostium trunci pulmonalis)*.

Between the posterior and anterior parts of the right ventricle is a clearly defined muscular ridge called the **infundibuloventricular crest** *(crista supraventricularis)*; it forms a curve between the atrioventricular orifice and the region of the infundibulum.

Along the circumference of the atrioventricular orifice is attached a fold of the inner membrane of the heart (endocardium)—the **right atrioventricular valve**, or **tricuspid valve** (*valva atrioventricularis dextra* s. *valva tricuspidalis*); it prevents the backflow of blood from the cavity of the right ventricle into the cavity of the right atrium (Figs 588, 589, 593).

The valve contains a small amount of connective and elastic tissue and muscle fibres; the last-named are connected with the musculature of the atrium.

The tricuspid valve is formed of three triangular cusps *(cuspides)*: a **medial cusp** *(cuspis septalis)*, an **inferior cusp** *(cuspis posterior)*, and an **anterior cusp** *(cuspis anterior)*; the free margins of the three cusps project into the cavity of the right ventricle.

The septal (medial) cusp is closest to the ventricular septum and attached to the medial part of the right atrioventricular orifice. The inferior cusp is smaller and is attached on the posterolateral periphery of the orifice. The anterior cusp is the smallest and is attached on the anterior periphery of the orifice and faces the infundibulum. A small accessory cusp is often encountered between the septal and inferior cusps.

The free margins of the cusps are notched and directed into the cavity of the ventricle.

Fine **chordae tendineae** of various length and thickness are attached to the cusps margins. They usually arise from the **papillary muscles** *(musculi papillares)*; some of the chordae are inserted into the cusp surface facing the cavity of the ventricle.

Some of the chorda tendineae, mainly those at the apex of the ventricle, arise directly from the myocardium (from the trabeculae carneae) and not from the papillary muscles. A number of the chordae tendineae which are not joined to the papillary muscles stretch from the ventricular septum to the septal cusp. Small areas on the free margin of the cusps between the chordae are very thin.

The chordae tendineae of three papillary muscles are attached to the three cusps of the tricuspid valve in such a manner that each muscle is joined by its chordae to the two adjacent cusps.

Three papillary muscles are distinguished in the right ventricle: one is a constantly present large muscle whose chordae tendineae are attached to the inferior and anterior cusps; it arises from the anterior wall of the ventricle and is called the **anterior papillary muscle** *(musculus papillaris anterior)*; the other two are very small muscles lying in the region of the septum—the **septal papillary muscle** *(musculus papillaris septalis)*, and on the posterior wall of the ventricle—the **inferior papillary muscle** *(musculus papillaris posterior)*.

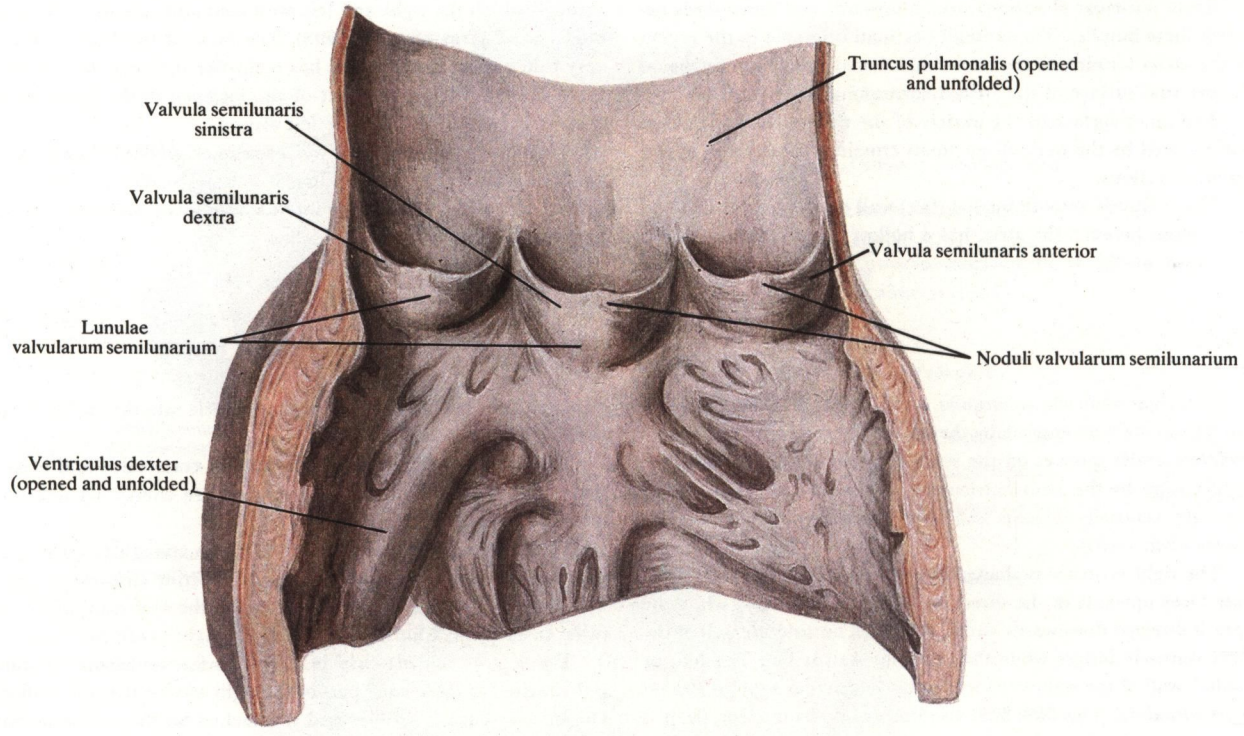

590. *Semilunar pulmonary valves (valva trunci pulmonalis)* (1/1).

The pulmonary orifice *(ostium trunci pulmonalis)* is situated in front and to the left and leads into the pulmonary trunk *(truncus pulmonalis)*. To the border of the orifice are attached three endocardial semilunar folds—the **right cusp of the pulmonary valve** *(valvula semilunaris anterior)*, the **posterior cusp of the pulmonary valve** *(valvula semilunaris dextra)*, and the **left cusp of the pulmonary valve** *(valvula semilunaris sinistra)* (Figs 590, 593); their free margins project into the pulmonary trunk.

The three cusps form together the **pulmonary valve** *(valva trunci pulmonalis)*.

Almost in the middle of the free margin of each cusp is a small hardly noticeable thickening called the **nodule of the pulmonary valve** *(nodulus valvulae semilunaris)* from which a thick cord stretches to both sides of the cusp margin; this is the **lunula of the pulmonary valve** *(lunula valvulae semilunaris)*. The semilunar cusps form pockets open into the pulmonary trunk, which prevent the backflow of blood from the pulmonary trunk into the right ventricle.

THE LEFT ATRIUM

The **left atrium** *(atrium sinistrum)* (Figs 586–588, 591), just like the right atrium, is irregularly cuboidal in shape but its walls are thinner.

It has a superior, anterior, posterior, and lateral (left) walls. The medial (right) wall is the **atrial septum** *(septum interatriale)*. The inferior wall is the base of the left ventricle.

The **auricle of the left atrium** *(auricula sinistra)* arises from the anterosuperior wall of the atrium and curves forwards, embracing the beginning of the pulmonary trunk.

In the posterior part of the superior wall of the atrium are four **openings for the pulmonary veins** *(ostia venarum pulmonalium)* through which arterial blood from the lungs flows into the left atrium. The openings of the two right, as well as those of the two left pulmonary veins, lie very close to each other, while between the openings of the right and left veins is a space which corresponds to the superoposterior area of the wall of the left atrium.

The inferior wall of the left atrium is pierced by the **left atrioventricular orifice** *(ostium atrioventriculare sinistrum)* by means of

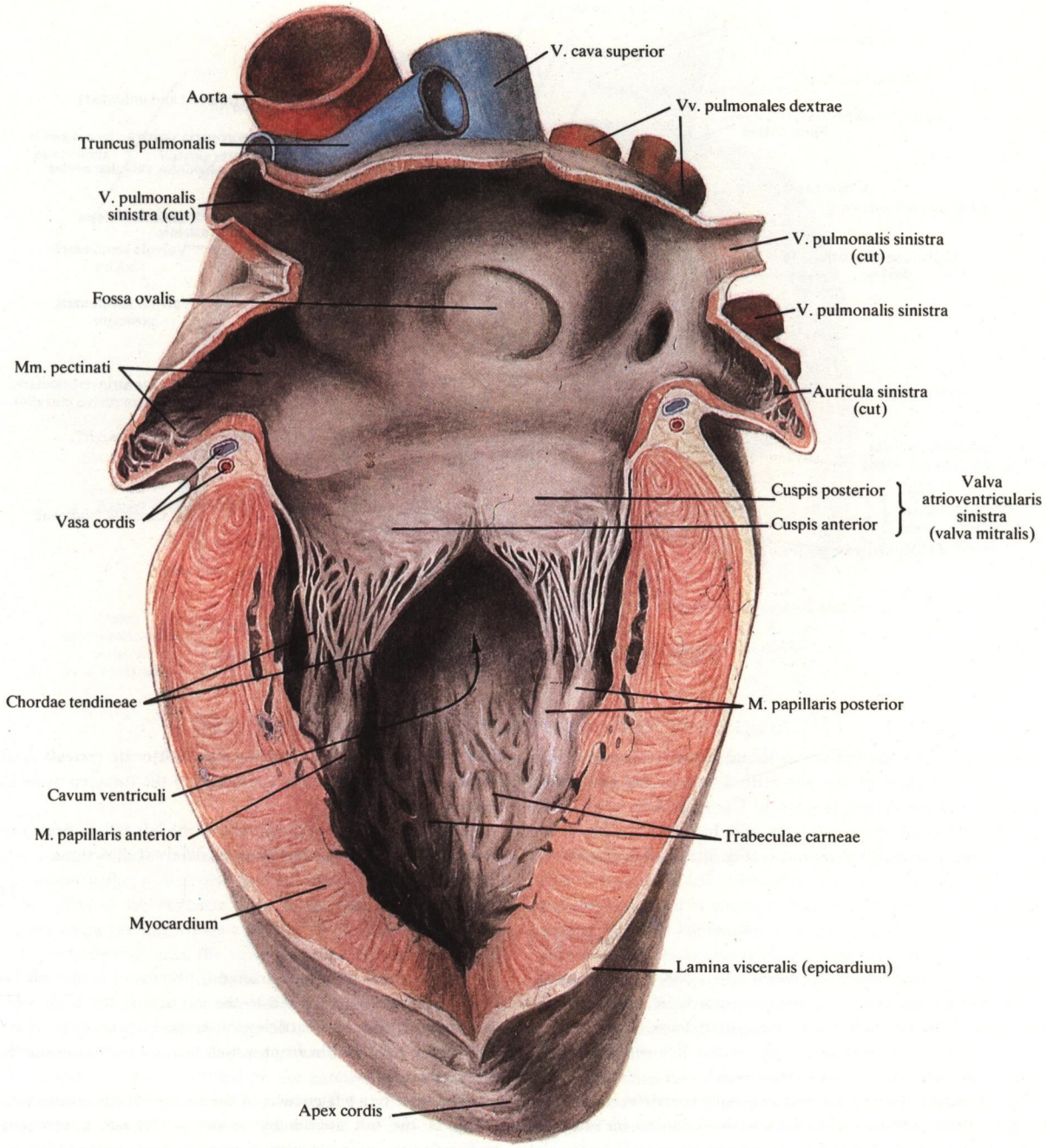

591. *Heart (cor);* left aspect (1/1).

(The left atrium and left ventricle are opened.)

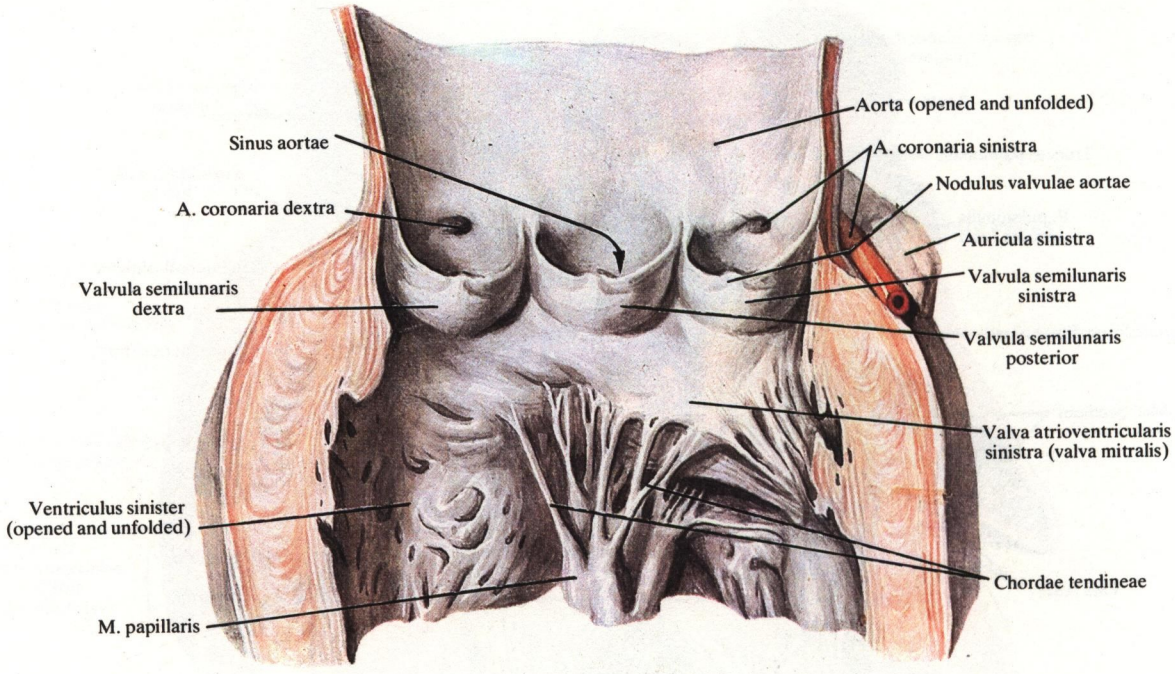

592. *Aortic valve (valva aortae)* (1/1).

which the cavities of the left ventricle and atrium communicate.

The inner surface of the left atrium, except for the medial (right) wall and the auricle, is smooth. The right wall, which is the atrial septum *(septum interatriale)* (Fig. 588) has a hollow depression which corresponds to the fossa ovalis (Fig. 591) and is surrounded by a fold called the **valve of the foramen ovale** (*valvula foraminis ovalis* s. *falx septi*), which is a remnant of the foramen ovale in the embryo.

The inner surface of the auricle of the left atrium bears numerous **musculi pectinati** interlacing in different directions.

THE LEFT VENTRICLE

The **left ventricle** *(ventriculus sinister)* (Figs 586–588, 591) is situated to the left, to the back, and downwards in relation to the other parts of the heart. It has an elongated shape.

The narrowed anteroinferior part of the left ventricle corresponds to the **apex of the heart** *(apex cordis)*.

The boundary between the left and right ventricles on the surface of the heart corresponds to the **anterior** and **inferior interventricular grooves of the heart** (*sulci interventriculares cordis anterior* et *posterior*). The lateral (left) border of the left ventricle is rounded and called the left surface of the heart *(facies pulmonalis cordis)*.

The cavity of the left ventricle is longer and narrower than that of the right ventricle. On transverse section the cavity of the ventricle is slit-like at the apex but gradually becomes oval nearer to the base (Fig. 597).

Two portions are distinguished in the cavity of the left ventricle: a wider portion situated to the left and to the back, which is the cavity of the left ventricle proper, and a narrow portion situated to the right and in front, which is an upward continuation of the cavity.

The posterior left portion of the cavity communicates with the cavity of the left atrium by means of the **left atrioventricular orifice** *(ostium atrioventriculare sinistrum)* situated on the left and to the back. It is smaller and more spherical in shape than the right atrioventricular orifice (Fig. 593).

The anterior right portion of the cavity of the left ventricle communicates with the aorta through the **aortic orifice** *(ostium aortae)*.

The **left atrioventricular (mitral) valve** (*valva atrioventricularis*

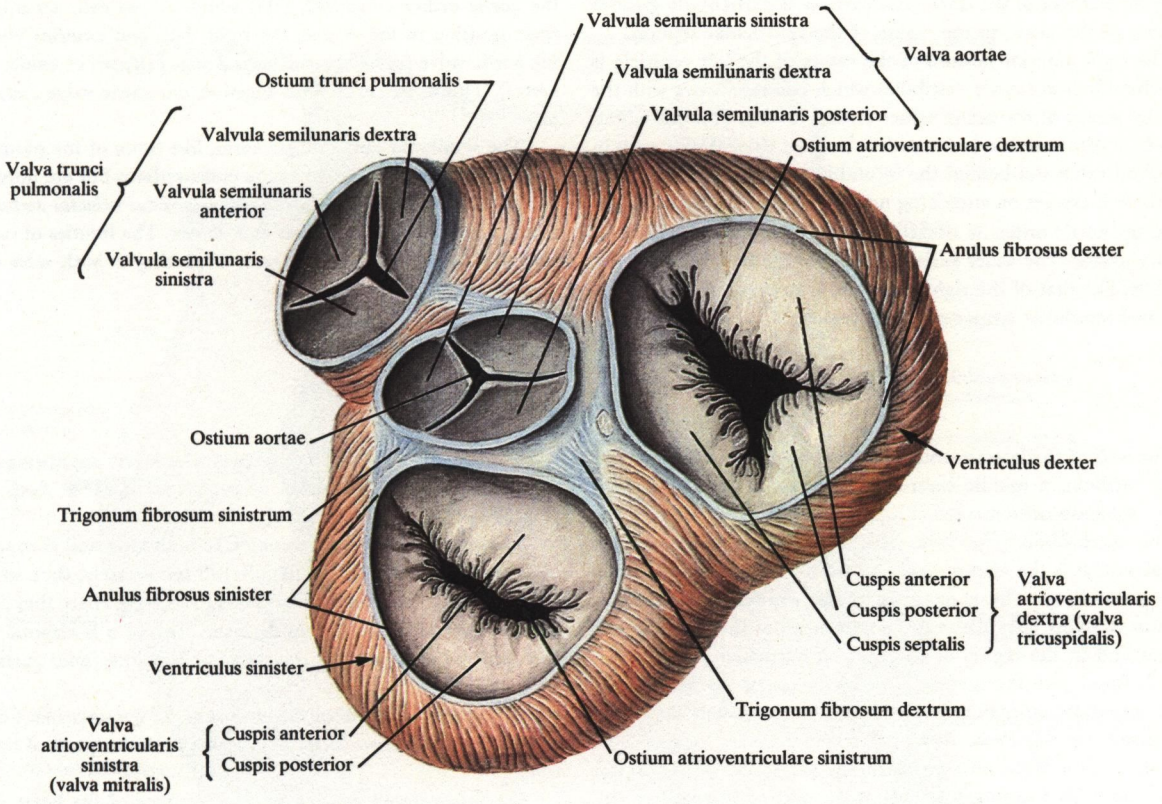

593. *Heart valves and fibrous rings;* superior aspect (1/1).

(Pulmonary trunk, aorta, and atria are removed by transverse dissection; the epicardium is removed; bundles of the myocardium can be seen.)

sinistra s. *valva mitralis*) is attached along the circumference of the left atrioventricular orifice; the free margins of its cusps project into the cavity of the ventricle. Like in the case of the tricuspid valve, the cusps are formed by a fold of the endocardium. When the left ventricle contracts, the valve prevents the regurgitation of blood into the left atrium from the left ventricle.

The valve consists of an **anterior cusp** *(cuspis anterior)* and a **posterior cusp** *(cuspis posterior)* (Figs 591, 593) between which two small accessory cusps are sometimes present.

The anterior cusp is attached on the anterior segments of the circumference of the left atrioventricular orifice and on the nearest to it connective-tissue foundation of the aortic orifice and is more to the right and to the front than the posterior cusp. Its free margins are fastened by the **chordae tendineae** to the **anterior papillary muscle** *(musculus papillaris anterior)* arising from the left portion of the anterior wall of the ventricle. The anterior cusp is slightly larger than the posterior cusp, and since it occupies the region between the left atrioventricular orifice and the aortic orifice, its free margins adjoin the last-named.

The posterior cusp is attached to the posterior part of the circumference of the left atrioventricular orifice. It is smaller than the anterior cusp and is situated slightly to the back and left of the orifice. The chordae tendineae fasten it mainly to the **inferior papillary muscle** *(musculus papillaris posterior)* which arises from the left portion of the posterior wall of the ventricle.

Small auxiliary cusps occurring in the spaces between the large cusps are fastened by chordae tendineae either to the papillary muscles or directly to the wall of the ventricle.

Connective-tissue elastic fibres and a small number of muscle fibres which are connected with the myocardium occur within the cusps of the mitral valve just as in the cusps of the tricuspid valve.

The anterior and inferior papillary muscles can each give off several papillary muscles. Like those in the right ventricle, they very seldom arise from the ventricular septum.

The inner surface of the left portion of the posterior wall of the left ventricle is covered with many ridges called the **trabeculae carneae.** Repeatedly splitting apart and then uniting again they interlace to form a network which is thicker than that in the right ven-

tricle; the number of the trabeculae carneae is particularly great at the apex of the heart, in the region of the ventricular septum.

The right anterior portion of the cavity of the left ventricle is the infundibulum (aortic vestibule) which communicates with the aorta by means of the **aortic orifice** *(ostium aortae)*. The infundibulum of the left ventricle is situated in front of the anterior cusp of the mitral valve and behind the infundibulum of the right ventricle, which it crosses on stretching upwards and to the right. As the result, the aortic orifice is situated slightly to the back of the pulmonary orifice. The inner surface of the infundibulum of the left ventricle, like that of the right ventricle, is smooth.

Three semilunar cusps are attached along the circumference of the aortic orifice (Figs 592, 593) which are named, according to their position in the orifice, the **right, left,** and **anterior cusps of the aortic valve** (*valvulae semilunares dextra, posterior*, et *sinister valvae aortae*). The three cusps form together the **aortic valve** *(valva aortae)*.

The semilunar cusps of the aorta, like those of the pulmonary trunk, are formed by a fold of the endocardium but are developed better. The **nodule of the aortic valve** *(nodulus valvulae aortae)* embedded in each cusp is thicker and denser. The **lunules of the aortic valve** *(lunulae valvularum aortae)* occurring to both sides of the nodule are firmer.

THE STRUCTURE OF THE HEART

The wall of the heart consists of three layers: an outer layer—the epicardium, a middle layer—the myocardium and an inner layer—the endocardium.

The **epicardium** (Figs 586, 587, 603) is smooth, thin, and transparent. It is the **visceral layer of the pericardium** *(lamina visceralis pericardium)*. The connective-tissue foundation of the epicardium contains fatty tissue in various areas of the heart, in the grooves and in the region of the apex in particular. The epicardium is fused with the myocardium by means of this connective tissue, especially intimately in areas poor or completely devoid of fatty tissue (see *The Pericardium*).

The middle layer, the **myocardium** (Figs 588–598), or the heart muscle, is a strong and very thick part of the wall of the heart.

Between the muscular layer of the atria and that of the ventricles lies dense fibrous tissue by which the **right** and **left fibrous rings** (*anuli fibrosi, dexter* et *sinister*) are formed (Fig. 593). The areas of the atrioventricular groove on the outer surface of the heart correspond to their position.

The right, oval fibrous ring *(anulus fibrosus dexter)* surrounds the right atrioventricular orifice. The left fibrous ring *(anulus fibrosus sinister)* surrounds the left atrioventricular orifice incompletely—on the right, left, and posteriorly, and has a horseshoe shape.

The anterior portions of the left fibrous ring are attached to the root of the aorta, forming around its posterior periphery triangular connective-tissue areas called the **right** and **left trigona fibrosa** (*trigonum fibrosum dextrum* et *trigonum fibrosum sinistrum*) (Fig. 593).

The right and left fibrous rings are united to form a common sheet separating completely, except for a small area, the musculature of the atria from the musculature of the ventricles. In the middle of the fibrous sheet is an opening through which the musculature of the atria is joined to the musculature of the ventricles by means of an impulse-conducting neuromuscular atrioventricular bundle.

Fibrous rings connected to one another surround also the aortic and pulmonary orifices (Fig. 593); the aortic ring is connected with the fibrous rings of the atrioventricular orifices.

The atrial myocardium. Two muscular layers are distinguished in the walls of the atria: a superficial and a deep layer (Fig. 594).

The superficial layer is common to both atria and is composed of muscular bundles which mainly run transversely; they are most pronounced on the anterior surface of the atria where they form a relatively broad muscular sheet in the form of a horizontal interauricular bundle, which is continuous onto the inner surface of both auricles.

In the posterior wall of the atria some of the muscular bundles of the superficial layer interlace into the posterior parts of the septum.

On the posterior (posteroinferior) surface of the heart, in the area formed due to convergence of the boundaries of the inferior vena cava, left atrium and venous sinus, a depression covered by the epicardium is seen between the bundles of the superficial layer of muscles (Figs 587, 916). It transmits small nerve trunks from the posterior cardiac plexus to the atrial septum, which innervate the atrial septum, the ventricular septum, and the muscular **atrioventricular bundle** *(fasciculus a trioventricularis)* connecting the musculature of the atria with that of the ventricles (Fig. 598).

The deep layer of atrial muscles is peculiar to each atria. Annular or circular, and looped or vertical fibres are distinguished in it.

A great number of the annular fibres are located in the right atrium in which they are arranged mainly around the orifices of the venae cavae and on their walls, around the coronary sinus, at the opening of the right auricle, and at the margin of the fossa ovalis; in the left atrium they are mainly found around the orifices of the four pulmonary veins and at the neck of its auricle.

The vertical muscle fibres are perpendicular in relation to the fibrous rings of the atrioventricular orifices into which their ends are inserted. Some of the vertical fibres enter deep into the cusps of the mitral and tricuspid valves.

The **musculi pectinati** are also formed by the fibres of the deep layer. They are developed best on the inner surface of the right portion of the anterior wall of the right atrium and both auricles; in the left atrium they are less pronounced. The walls of the atria

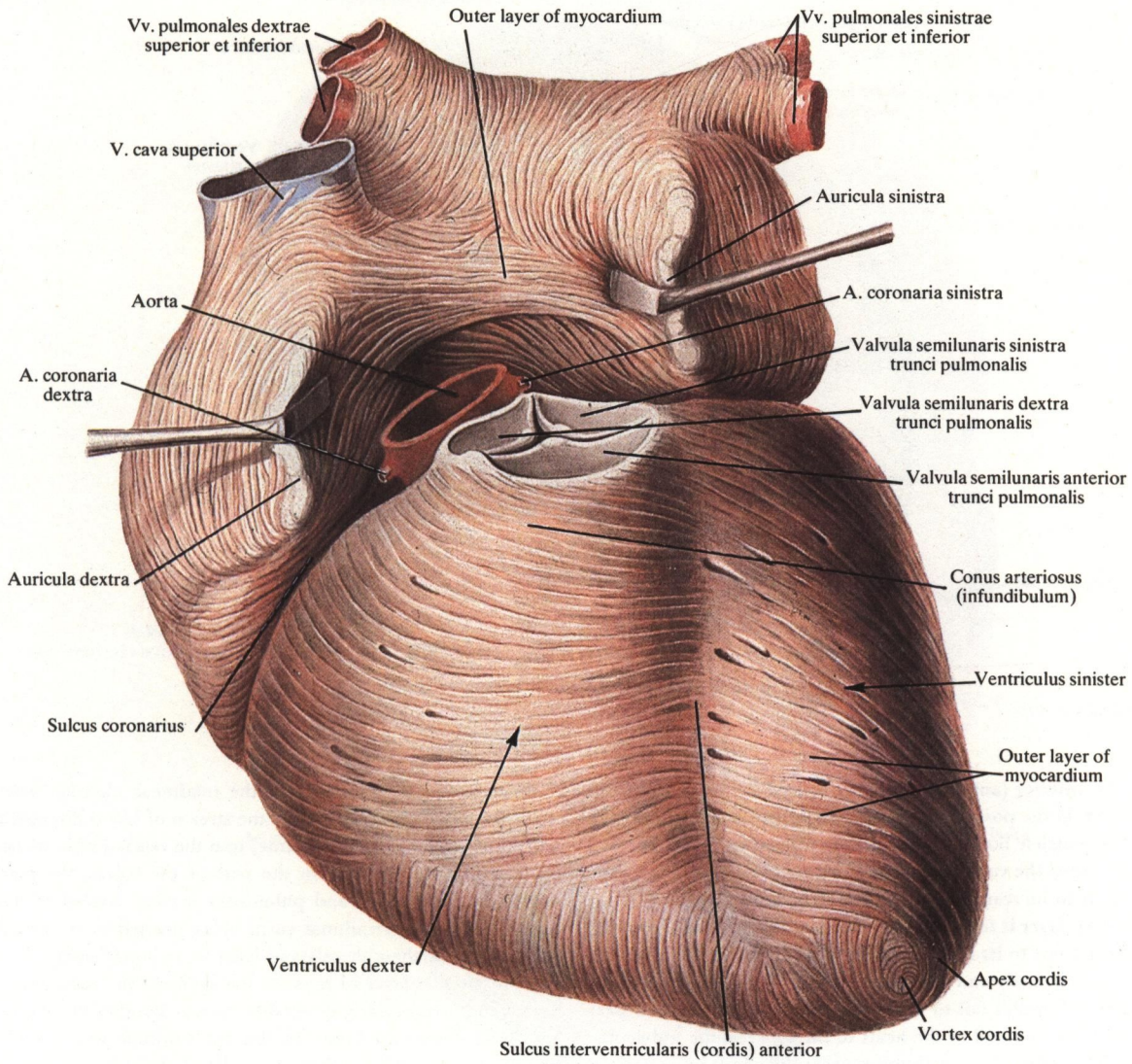

594. ***Myocardium of atria and ventricles;*** anterior aspect (1/1).

(The epicardium is removed; the aorta and pulmonary trunk are removed at their origin.)

and auricles are particularly thin in the spaces between the musculi pectinati.

Very short and thin bundles which are called the **trabeculae carneae** are located on the inner surface of both auricles. They intersect in different directions to form a very fine loop-like network.

The ventricular myocardium. Three muscular layers are distinguished in it: an outer layer, a middle layer, and a deep layer (Fig. 596). The outer and deep layers pass from one ventricle to the other and are common to both; the middle layer, though connected with the outer and deep layers, envelops each ventricle separately.

The outer, relatively thin layer consists of oblique, some rounded and others flattened, bundles. They arise at the base of the heart from the fibrous rings of both ventricles and partly from the roots of the pulmonary trunk and aorta. They run from right to

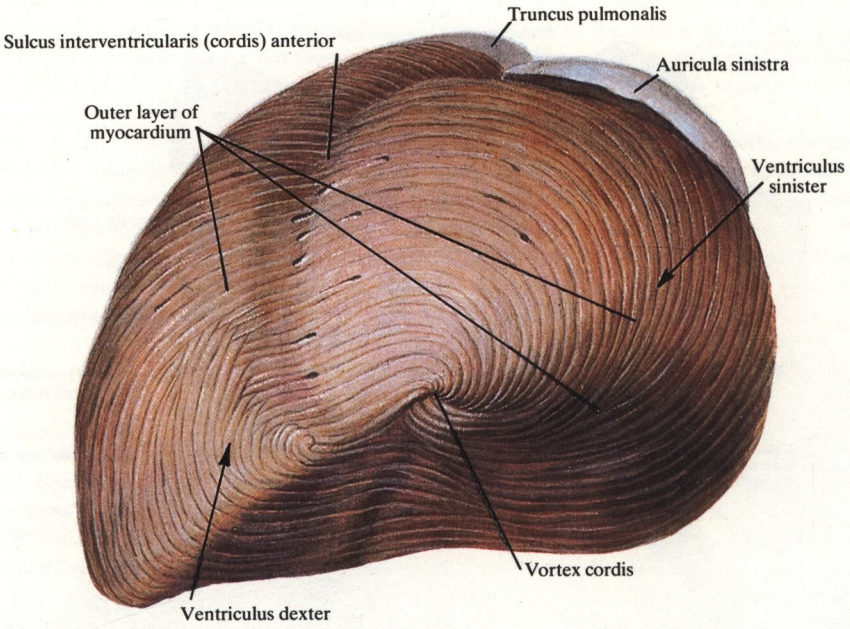

595. *Myocardium of ventricles;* inferior aspect (1/1).
(The epicardium is removed; the outer muscular layer can be seen.)

left on the anterior (anterosuperior) surface of the heart and from left to right on the posterior (posteroinferior) surface. On the apex of the left ventricle both bundles of the outer layer form a whorled structure called the **vortex cordis** and penetrate deep into the walls of the heart to be continuous with the deep muscular layer.

The deep layer is formed of bundles running upwards from the apex of the heart to its base. They are cylindrical, sometimes oval, split apart repeatedly and fuse again to form loops of various size. The shortest bundles fail to reach the base of the heart and pass obliquely from one wall of the heart to the other as the **trabeculae carneae**. The trabeculae are abundant over the whole inner surface of both ventricles and vary in size in the different areas. Only the medial wall (septum) of the ventricles is devoid of these trabeculae.

Some of the short but stronger muscular bundles, which are partly joined to the middle and outer layers, project freely into the cavity of the ventricles to form conical **papillary muscles** *(musculi papillares)* of various size (Figs 588, 589, 591).

The right ventricle has three and the left ventricle two papillary muscles. Chordae tendineae arise from the apex of each papillary muscle and connect it to the free margin and partly to the inferior surface of the cusps of the tricuspid or mitral valve.

However, some of the chordae tendineae are not connected with the papillary muscles but arise directly from the trabeculae carneae (which are formed by the deep muscular layer) and are usually inserted into the inferior, ventricular, surface of the cusps.

The papillary muscles with the tendineae chordae hold the valve cusps which are closed by the stream of blood directed from the constricted ventricles (systole) into the relaxed atria (diastole); on meeting the obstacle on the part of the valves, the blood is forced into the aortic and pulmonary orifices instead of flowing into the atria, the semilunar cusps being pressed by the bloodflow to the walls of these vessels and leave their lumen open.

The middle layer of muscles lies between the outer and deep layers and forms clearly detectable circular bundles in each ventricle. It is developed better in the left ventricle whose walls are therefore much thicker than the walls of the right ventricle. The muscle bundles of the middle layer in the right ventricle are flat and run almost transversely and slightly obliquely from the base to the apex of the heart. Bundles lying closer to the outer layer and those situated closer to the deep layer can be seen in the middle layer of the left ventricle.

The **ventricular septum** *(septum interventriculare)* (Fig. 588) is formed by the three muscular layers of both ventricles, but mostly by the layers of the left ventricle. It is almost as thick as the wall of the left ventricle and bulges into the cavity of the right ventricle. A well-developed larger (four-fifths) part of the septum is its **muscular part** *(pars muscularis)*.

The upper part (one-fifth) of the ventricular septum is thin and transparent and is called the **membranous part** *(pars membranacea)*. The septal cusp of the tricuspid valve is attached to it.

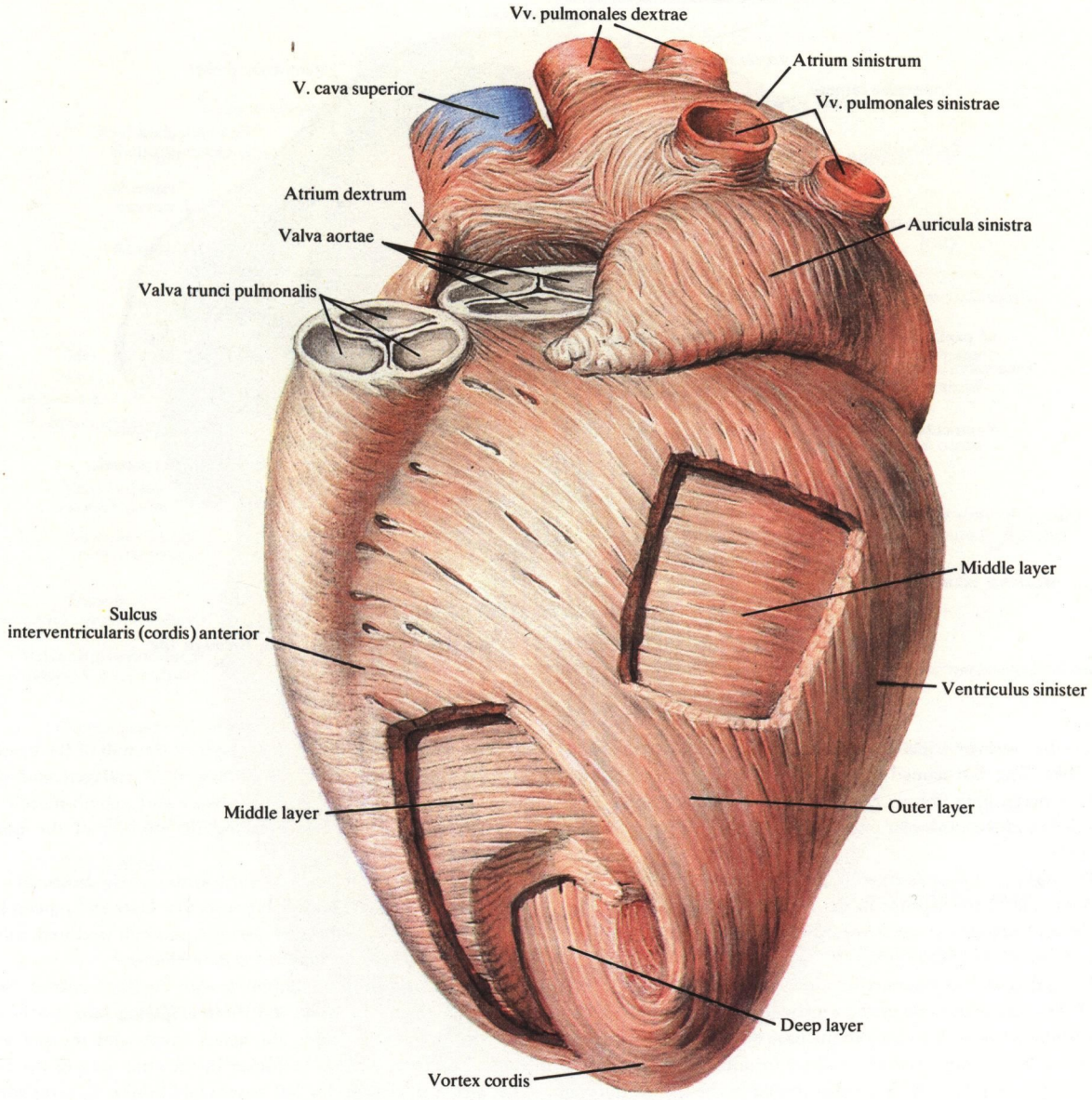

596. *Heart (cor);* left side (1/1).

(Parts of the myocardium are removed to show the arrangement of its layers; the pulmonary trunk and aorta are removed at their origin.)

As it is said above, the musculature of the atria is isolated from that of the ventricles. An exception is a bundle of fibres arising in the atrial septum in the region of the coronary sinus. The bundle is formed of fibres rich in sarcoplasm but poor in myofibrils and contains nerve fibres. It stretches to the ventricular septum and dips into it.

The bundle has an initial thick part called the **atrioventricular node** *(nodus atrioventricularis)* which is continuous with a thinner

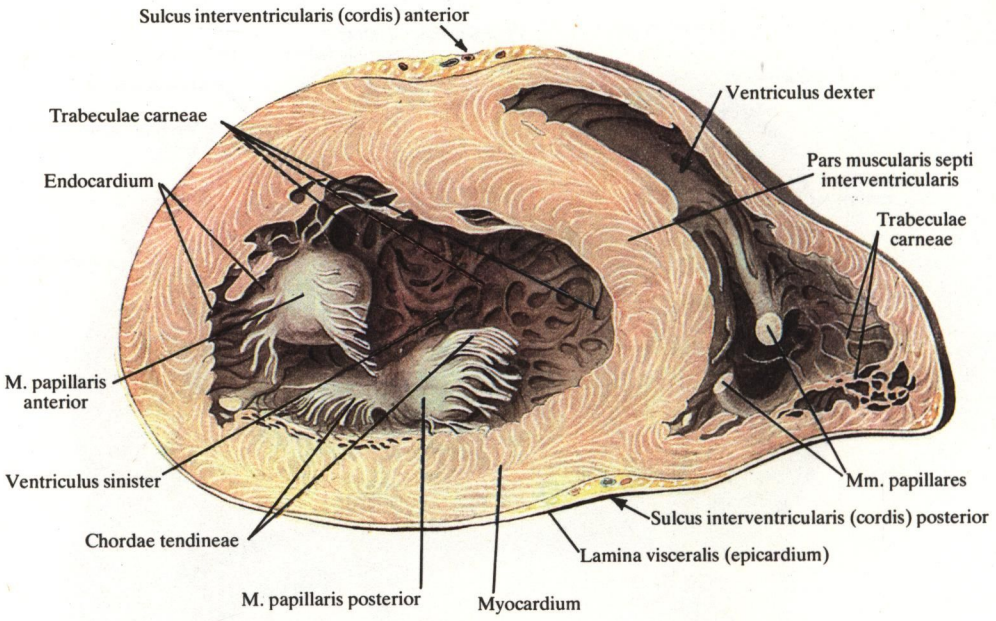

597. *Myocardium of ventricles* (1/1).

(Transverse section of ventricles, perpendicular to the longitudinal heart axis, through the junction of its upper and middle thirds.)

trunk—the **atrioventricular bundle** *(fasciculus atrioventricularis)* (Fig. 598). The last-named stretches to the ventricular septum, passes between both fibrous rings, and divides at the superoposterior portion of the muscular part of the septum into the right and left crura.

The **right crus** *(crus dextrum)* is short and thinner; it runs down the right side of the septum to the base of the anterior papillary muscle, and ramifies in the myocardium of the ventricle as a network of fine fibres (Purkinje's).

The **left crus** *(crus sinistrum)* is wider and longer than the right crus. It lies on the left side of the ventricular septum, at first closer to the endocardium; stretching to the base of the papillary muscles it ramifies into a thin network of fibres forming anterior, middle, and posterior bundles which are distributed in the myocardium of the left ventricle.

Where the superior vena cava enters the right atrium, between the vein and the auricle of the right atrium is the **sinu-atrial node** *(nodus sinu-atrialis)* (Fig. 598). Its fibres pass along the crista terminalis, i.e. on the boundary between the auricle of the right atrium *(auricula dextra)* and the sinus of the venae cavae *(sinus venarum cavarum)*, and surround a small arterial trunk running here.

These bundles and nodes, which are attended by nerves and their branchings, are the conducting system of the heart which transmits impulses from one to the other parts of the heart (see *The Nerves of the Heart*).

The endocardium. The inner layer of the wall of the heart, the **endocardium** (Figs 588–593) is formed of collagen and elastic fibres among which lie connective-tissue and smooth-muscle cells.

The endocardial surface facing the cavities of the heart is covered by endothelium.

The endocardium lines all the cavities of the heart, it is intimately fused with the underlying muscular layer and repeats its relief formed by the trabeculae carneae, musculi pectinati, and the papillary muscles and their chordae tendineae.

The endocardium is continuous with the inner coat of the vessels arising from the heart and those emptying into it—the aorta and the pulmonary trunk, the venae cavae, and the pulmonary veins. The endocardium is thicker in the atria than in the ventricles, and is thickest in the left atrium and thinner in areas where it covers the papillary muscles with the chordae tendineae and the trabeculae carneae.

In the thinnest areas of the atrial walls, where spaces occur in their myocardium, the endocardium comes in contact and even fuses with the epicardium. In the region of the fibrous rings and the atrioventricular, aortic, and pulmonary orifices, the endocardium forms folds—the cusps of the mitral and tricuspid valves and the semilunar valves of the pulmonary trunk and the aorta. The fibrous connective tissue lying between both layers of each cusp and semilunar valve is connected with the fibrous rings, attaching the valves to them in this manner.

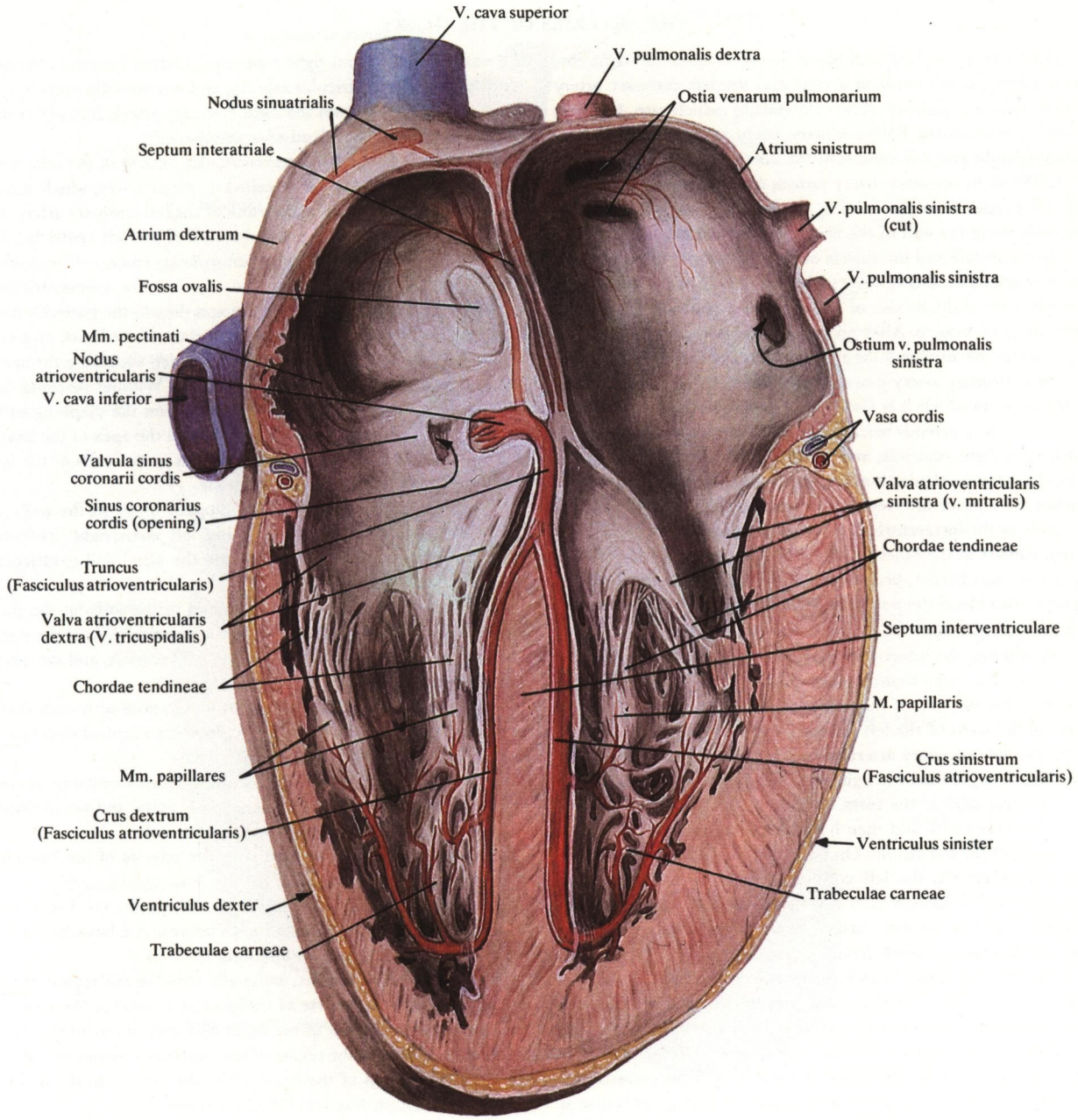

598. *Conducting system of heart* (semischematical representation).

THE VESSELS OF THE HEART

THE ARTERIES OF THE HEART

The heart is supplied with blood by two arteries: the right coronary artery *(arteria coronaria dextra)* and the left coronary artery *(arteria coronaria sinistra)* (Figs 599-601A) which are the first branches of the aorta. Each coronary artery arises from the corresponding right and left sinuses of the aorta.

1. The **right coronary artery** *(arteria coronaria dextra)* (Figs 592, 599-601) arises from the aorta at the level of the right sinus and descends along the wall of the aorta between the infundibulum of the right ventricle and the auricle of the right atrium into the atrioventricular groove. Being covered by the auricle at the beginning, it reaches the right border of the heart and gives off a so-called right marginal branch. After giving off some branches to the walls of the aorta, the auricle of the right atrium, and the infundibulum, the right coronary artery passes over to the diaphragmatic surface of the heart on which it is also lodged deeply in the atrioventricular groove. Here it sends branches to the posterior wall of the right atrium and right ventricle, and small fine branches which accompany the atrioventricular bundle. On the diaphragmatic surface it reaches the inferior interventricular groove of the heart in which it descends as the **interventricular branch** *(ramus interventricularis posterior)*. Almost at the junction of the middle and inferior thirds of the groove this branch penetrates deeply into the myocardium. It supplies with blood the posterior portion of the ventricular septum and the posterior walls of the right and left ventricles.

On entering the interventricular groove, the right coronary artery gives off a large branch which passes in the atrioventricular groove to the left half of the heart and sends branches supplying blood to the walls of the left atrium and left ventricle.

2. The **left coronary artery** *(arteria coronaria sinistra)* (Figs 592, 598-601) is larger than the right coronary artery; it arises at the level of the left sinus of the aorta, runs to the left behind the root of the pulmonary trunk and then between the pulmonary trunk and the auricle of the left atrium. On passing to the left half of the atrioventricular groove, the left coronary artery divides behind the pulmonary trunk usually into two branches: the **interventricular branch of the left coronary artery** *(ramus interventricularis anterior)* and the **circumflex branch** *(ramus circumflexus)*.

The **interventricular branch** *(ramus interventricularis anterior)* is a continuation of the principal trunk and descends in the anterior interventricular groove to the apex of the heart, arches over it, and enters the terminal part of the inferior interventricular groove; it does not reach the interventricular branch of the right coronary artery but penetrates deep into the myocardium. Along its course it sends small branches to the infundibulum and the nearest areas of the walls of the left and right ventricles, a larger branch to the anterior part of the ventricular septum, and anastomotic branches to small trunks arising from the right coronary artery; it supplies the apex of the heart with blood completely.

Close to its origin the interventricular branch of the left coronary artery gives rise to the so-called diagonal artery, which sometimes arises also from the main trunk of the left coronary artery. In both cases it ramifies in the anterior wall of the left ventricle.

The **circumflex branch** *(ramus circumflexus)* emerges from under the auricle of the left atrium and runs in the atrioventricular groove to the left border of the heart and then in the posterior part of the groove onto the diaphragmatic surface of the heart; on passing over to this surface it sends a large branch supplying the anterior and posterior walls of the left ventricle. Without reaching the inferior interventricular groove, it descends on the diaphragmatic surface of the left ventricle but fails to reach the apex of the heart. Along its course it gives off small branches to the walls of the left atrium, its auricle, and the left ventricle.

Thus, the right coronary artery supplies blood to the walls of the pulmonary trunk, aorta, right and left atria, right ventricle, posterior wall of the left ventricle, and the atrial and ventricular septa.

The left coronary artery brings blood to the walls of the pulmonary trunk, aorta, right and left atria, anterior walls of the right and left ventricles, posterior wall of the left ventricle, and the atrial and ventricular septa.

The coronary arteries of the heart anastomose with each other in all its parts except for its borders which are supplied with blood only by the corresponding arteries.

Besides, there are extracoronary anastomoses formed by vessels supplying the wall of the pulmonary trunk, aorta, and venae cavae, and by vessels of the posterior walls of the atria.

All these vessels anastomose with the arteries of the bronchi, diaphragm, and pericardium.

In addition to the intercoronary anastomoses, the heart contains very well developed anastomoses between the branches of the same artery (intracoronary anastomoses).

The arteries of the heart, especially those in the region of the ventricles, follow the course of the muscular bundles. As a result, the arteries in the region of the outer and deep layers of the myocardium and those in the region of the papillary muscles run along the longitudinal axis of the heart, while the arteries in the middle layer of the myocardium stretch transversely.

THE VEINS OF THE HEART

Most of the veins of the heart, with the exception of the small and anterior veins, bring blood to a special reservoir called the coronary sinus *(sinus coronarius)* (Figs 589, 600) which opens into the posterior part of the cavity of the right atrium, between the opening for the inferior vena cava and the right atrioventricular orifice.

1. The **coronary sinus** *(sinus coronarius)* is a continuation of the

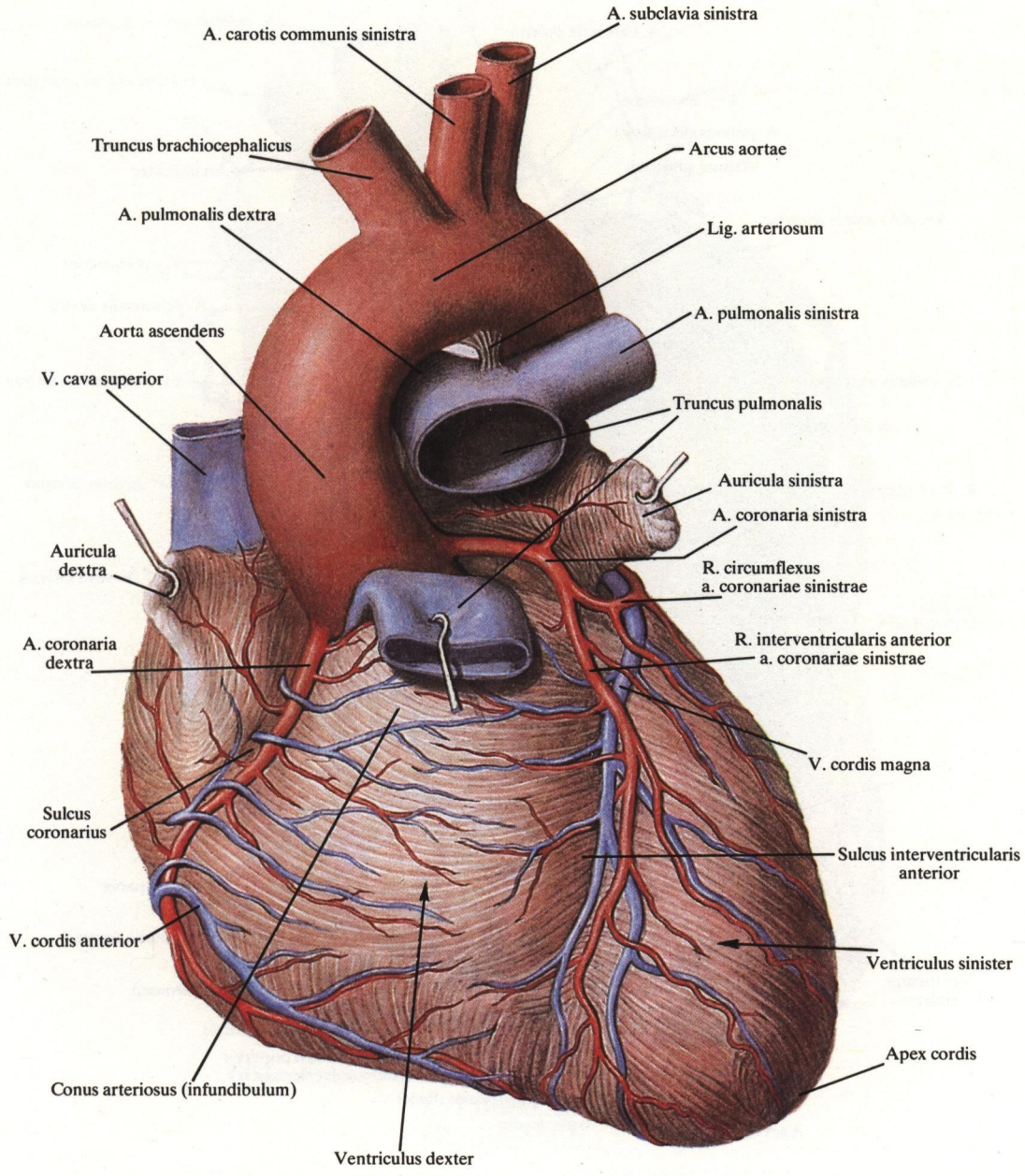

599. *Arteries and veins of heart (arteriae et venae cordis);* anterior aspect (1/1).

[The pulmonary trunk *(truncus pulmonalis)* is divided and pulled forwards.]

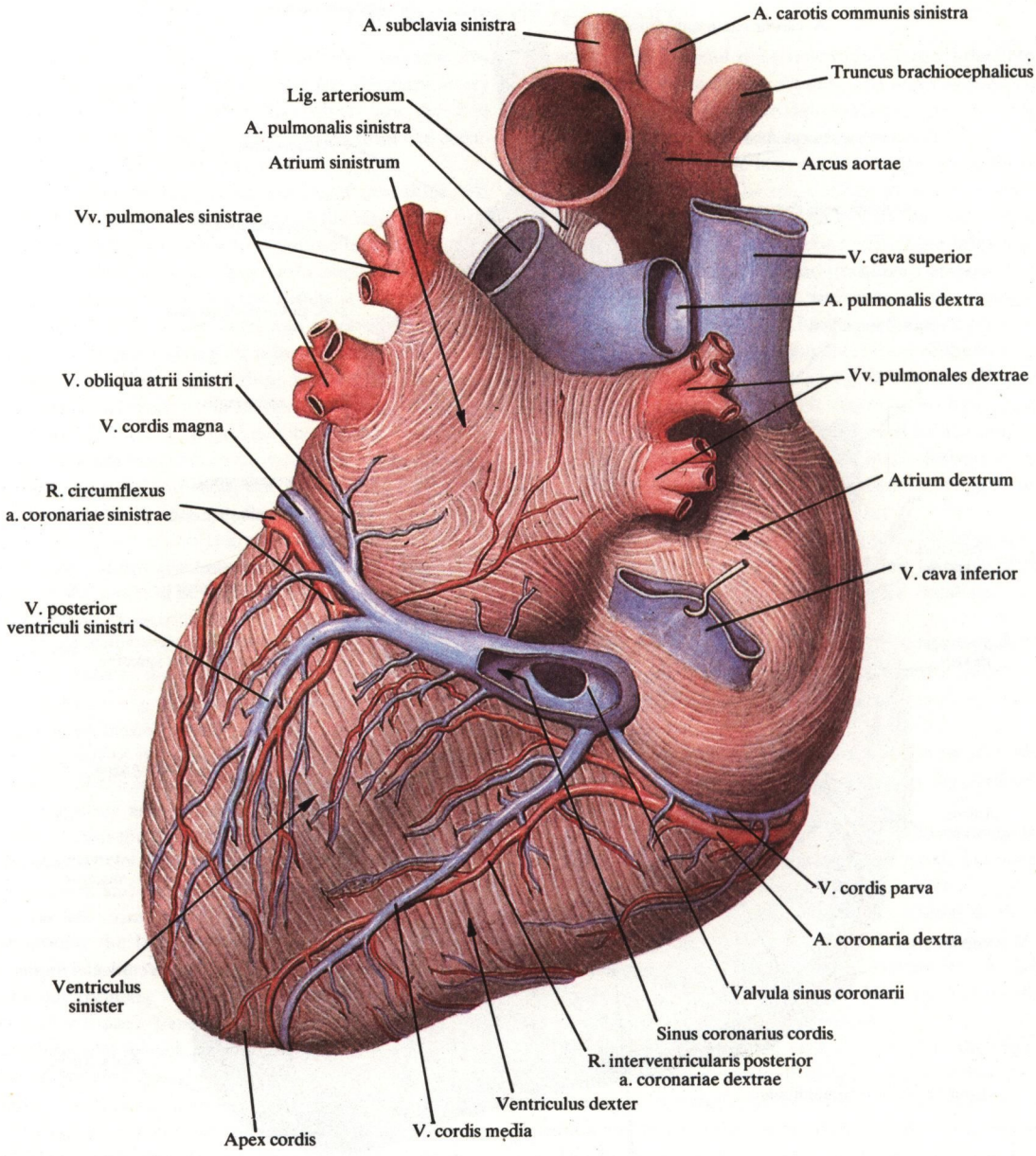

600. *Arteries and veins of heart (arteriae et venae cordis);* posterior aspect (1/1).

(The inferior vena cava is drawn out upwards, the coronary sinus is opened.)

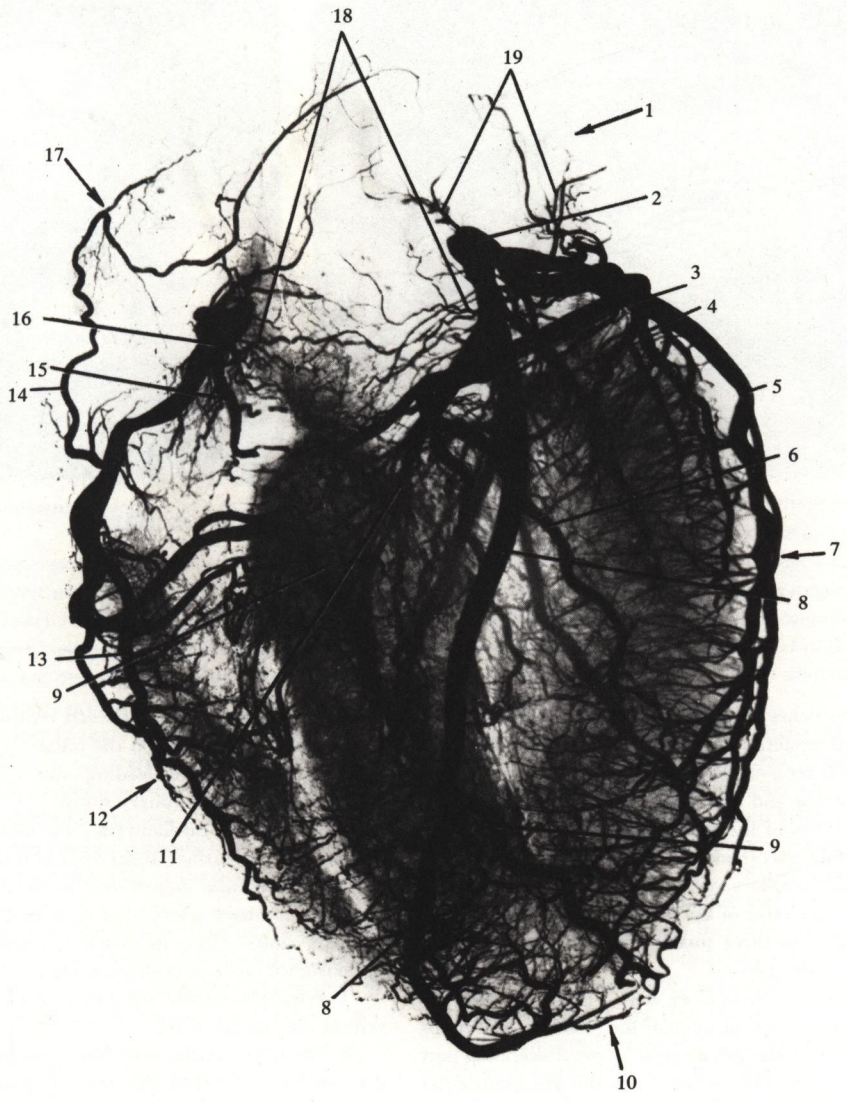

601. *Arteries of heart* (specimen prepared by L. Lomakina). (Radiograph.)

1—left atrium
2—left coronary artery
3—circumflex branch
4—anterior branch for left ventricle
5—branch to left border
6—posterior branch for left ventricle
7—left ventricle
8—interventricular branch of left coronary artery
9—interventricular branch of right coronary artery
10—apex of heart
11—vessels of ventricular septum
12—right ventricle
13—branch to right border
14—branch for right atrium
15—anterior branch for right ventricle
16—right coronary artery
17—right atrium
18—vessels of infundibulum
19—vessels of left atrium

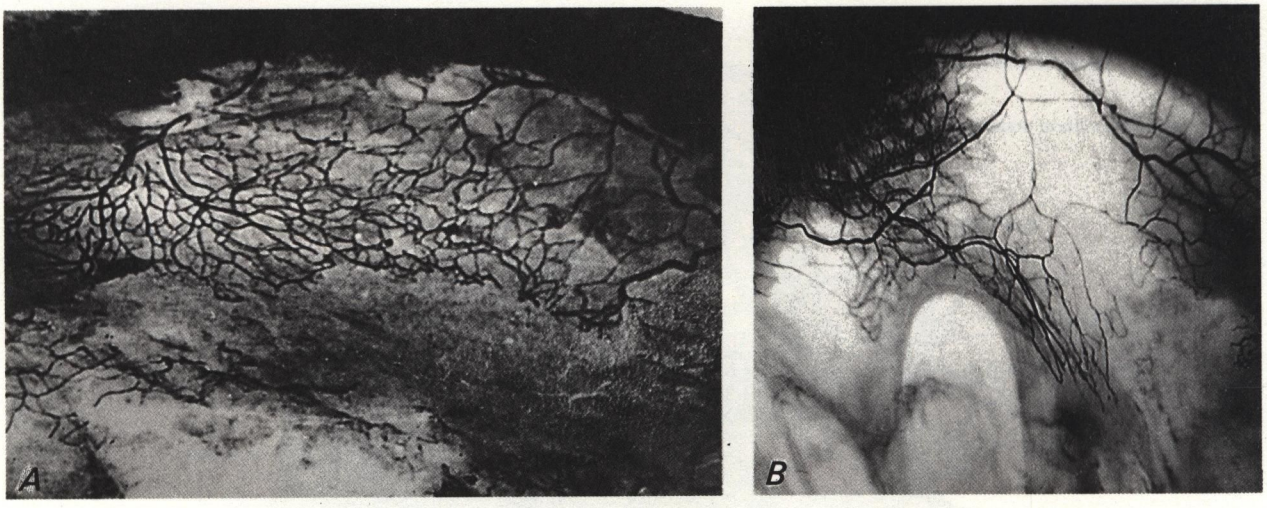

601A. *Vessels of valve cusps* (specimen prepared by V. Sokolov).

A—anterior cusp of mitral valve, a narrow-looped vascular network is seen close to the base of the cusp. (Indian ink aqueous suspension injected into vessels.)
B—anterior cusp of tricuspid valve. Blood vessels penetrate the cusp from the base. (Indian ink aqueous suspension injected into vessels.)

great cardiac vein (see below) on the diaphragmatic surface of the heart. It lies in the left posterior part of the atrioventricular groove from the place where it receives the oblique vein of the left atrium from above to its opening and measures 2–3 cm in length. A thin layer of muscular bundles of the myocardium cover the coronary sinus to form its middle coat *(tunica media)*.

The opening of the coronary sinus into the cavity of the right atrium is bordered by the **valve of the coronary sinus** *(valvula sinus coronarii)* (Fig. 598). Two or three small valves are also present in the sinus itself close to its opening.

2. The **great cardiac vein** *(vena cordis magna)* (Figs 599, 600) begins on the anterior surface of the apex of the heart. At first it lies in the anterior interventricular groove next to the descending part of the left coronary artery. On ascending to the atrioventricular groove it fits into it and passes along the lower margin of the left atrium to the left border of the heart.

On passing round the left border of the heart the great cardiac vein runs in the diaphragmatic part of the atrioventricular groove where it is continuous with the coronary sinus. A small valve is sometimes found at the site of its entrance into the sinus.

The great cardiac vein receives the veins of the anterior wall of both ventricles, ventricular septum, and, sometimes near the sinus, the posterior vein of the left ventricle.

3. The **oblique vein of the left atrium** *(vena obliqua atrii sinistri)* (Fig. 600) arises on the lateral wall of the left atrium and descends from left to right as a small branch in a fold of the pericardium. It then descends to the right on the posterior wall of the left atrium to be continuous with the coronary sinus. A small valve is sometimes found at the opening of this vein.

4. The **posterior vein of the left ventricle** *(vena posterior ventriculi sinistri)* (Fig. 600) begins on the posterolateral wall of the left ventricle, stretches upwards leading either into the great cardiac vein or directly into the coronary sinus.

5. The **middle cardiac vein** *(vena cordis media)* (Fig. 600) arises on the posterior surface at the apex of the heart, passes in the inferior interventricular groove next to the interventricular branch of the right coronary artery, and ends in the right extremity of the coronary sinus. Along its course it receives small branches from the posterior walls of both ventricles.

The middle cardiac vein anastomoses with the great cardiac vein at the cardiac notch.

6. The **small cardiac vein** *(vena cordis parva)* (Fig. 600) begins on the right border of the right atrium and right ventricle, fits into the posterior part of the atrioventricular groove, and either enters the right extremity of the coronary sinus or independently opens into the cavity of the right atrium, sometimes into the middle cardiac vein.

7. The **anterior cardiac veins** *(venae cordis anteriores)* (Fig. 599) vary in size. They arise in the region of the anterior and lateral walls of the right ventricle, stretch upwards and to the right towards the atrioventricular groove, and enter directly the right atrium. Very small valves are sometimes found in their orifices.

8. The **venae cordis minimae** (Fig. 589) are a group of small vessels collecting blood from various parts of the heart and opening through **foramina venarum minimarum** directly into the right and partly into the left atrium and into the ventricles.

THE PERICARDIUM

The **pericardium** (Figs 584, 602-607) is shaped like a bevelled cone whose lower base lies on the diaphragm and the apex almost reaches the level of the angle of the sternum. It extends in breadth more to the left than to the right side.

The pericardium has an anterior (sternocostal), posteroinferior (diaphragmatic), and two lateral (mediastinal), right and left, parts.

The sternocostal part of the pericardium faces the anterior wall of the thorax and is in relation with the body of the sternum, the fifth and sixth costal cartilages and intercostal spaces, and the left portion of the xiphoid process.

The lateral portions of the sternocostal part are covered by the right and left layers of the mediastinal pleura which separate it in front from the anterior wall of the thorax. The areas of the mediastinal pleura which cover the pericardium are designated as the pericardial part of the mediastinal pleura *(pars pericardiaca pleurae mediastinalis)*.

The middle portion of the sternocostal part of the pericardium, known as the free part, is left uncovered in the form of two triangular spaces: an upper, lesser triangle which corresponds to the thymus, and a lower, larger, space corresponding to the pericardium; their bases are directed upwards (at the manubrium sterni) and downwards (at the diaphragm).

In the region of the upper triangle the sternocostal part of the pericardium is separated from the sternum by loose connective and fatty tissue in which the thymus is embedded in children (see *The Endocrine Glands*). A thickened portion of the tissue forms the **superior sternopericardial ligament** *(ligamentum sternopericardiacum superius)* which attaches the anterior wall of the pericardium to the manubrium sterni here.

In the region of the lower triangle the pericardium is also separated from the sternum by areolar tissue in which a thickened part is distinguished; this is the **inferior sternopericardial ligament** *(ligamentum sternopericardiacum inferius)* which attaches the lower portion of the pericardium to the sternum.

The diaphragmatic part of the pericardium has an upper portion which contributes to the formation of the anterior boundary of the posterior mediastinum, and a lower portion covering the diaphragm.

The upper portion is related to the oesophagus, thoracic aorta, and vena azygos and is separated from them by a layer of loose connective tissue and a thin fascial sheet.

The lower portion of the diaphragmatic part, which is the base of the pericardium, is intimately fused with the central tendon of the diaphragm; it extends slightly over the front left areas of the muscular part of the diaphragm to which it is connected by areolar tissue.

The right and left mediastinal parts of the pericardium adjoin the mediastinal pleura which is connected to it by areolar tissue and can be removed by careful preparation. The phrenic nerve *(nervus phrenicus)* and the pericardiacophrenic vessels *(vasa pericardiacophrenica)* attendant to it stretch in this areolar tissue.

The pericardium consists of two parts: the inner, serous part is called the **serous pericardium** *(pericardium serosum)*, the outer, fibrous part is the **fibrous pericardium** *(pericardium fibrosum)*.

The serous pericardium is made up of two serous sacs as if fitted one into the other. The outer sac, in which the heart is freely invested, is the serous sac of the pericardium proper. The inner sac is the epicardium which is intimately fused with the myocardium. The serous covering of the pericardium is the **parietal layer** *(lamina parietalis)* of the serous pericardium, whereas the serous covering of the heart is the **visceral layer (epicardium)** (*lamina visceralis* s. *epicardium*) of the serous pericardium.

The fibrous pericardium, which is particularly developed on the anterior wall of the pericardium is attached to the diaphragm, the walls of the great vessels, and, by means of ligaments, to the posterior surface of the sternum.

The epicardium is continuous with the pericardium on the base of the heart, where the venae cavae and the pulmonary veins enter and the aorta and pulmonary trunk leave it (Figs 605, 606).

Between the epicardium and pericardium there is a slit-like **pericardial cavity** *(cavum pericardii)*. It contains a small amount of fluid which lubricates the serous surfaces of the pericardium as the result of which the serous layers slide over one another when the heart beats.

As it is pointed out above, the parietal layer of the serous pericardium is continuous with the visceral layer (epicardium) at the entry of the great vessels into the heart and exit from it.

When examining the pericardium interior after removal of the heart, it can be seen that the great vessels are arranged in relation to the pericardium on its posterior wall approximately along two lines—a right, almost vertical line and a left line, slightly inclined to it. On the right line are, in a descending order, the superior vena cava, the two right pulmonary veins, and the inferior vena cava; on the left line are the aorta, the pulmonary trunk, and the two left pulmonary veins (Fig. 606).

A few sinuses varying in shape and size form where the epicardium is continuous with the parietal layer of the serous pericardium. The largest are the transverse and the oblique sinuses of the pericardium.

The **transverse sinus of the pericardium** *(sinus transversus pericardii)* (Figs 604-606). The initial parts (roots) of the pulmonary trunk and aorta adjoin one another and are invested in a common layer of the epicardium; behind them are the atria, and next to the right is the superior vena cava. From the posterior wall of the roots of the aorta and pulmonary trunk the pericardium passes upwards and to the back to cover the atria, and from there it passes downwards and to the front to cover again the base of the ventricles and the roots of these vessels. In this manner a passage (sinus) forms between the roots of the aorta and pulmonary trunk in front and the atria behind, which is easily seen when the aorta and pulmonary trunk are pulled to the front and the superior vena cava to the back. This sinus is bounded superiorly by the pericardium, posteriorly—by the superior vena cava and the anterior surface of

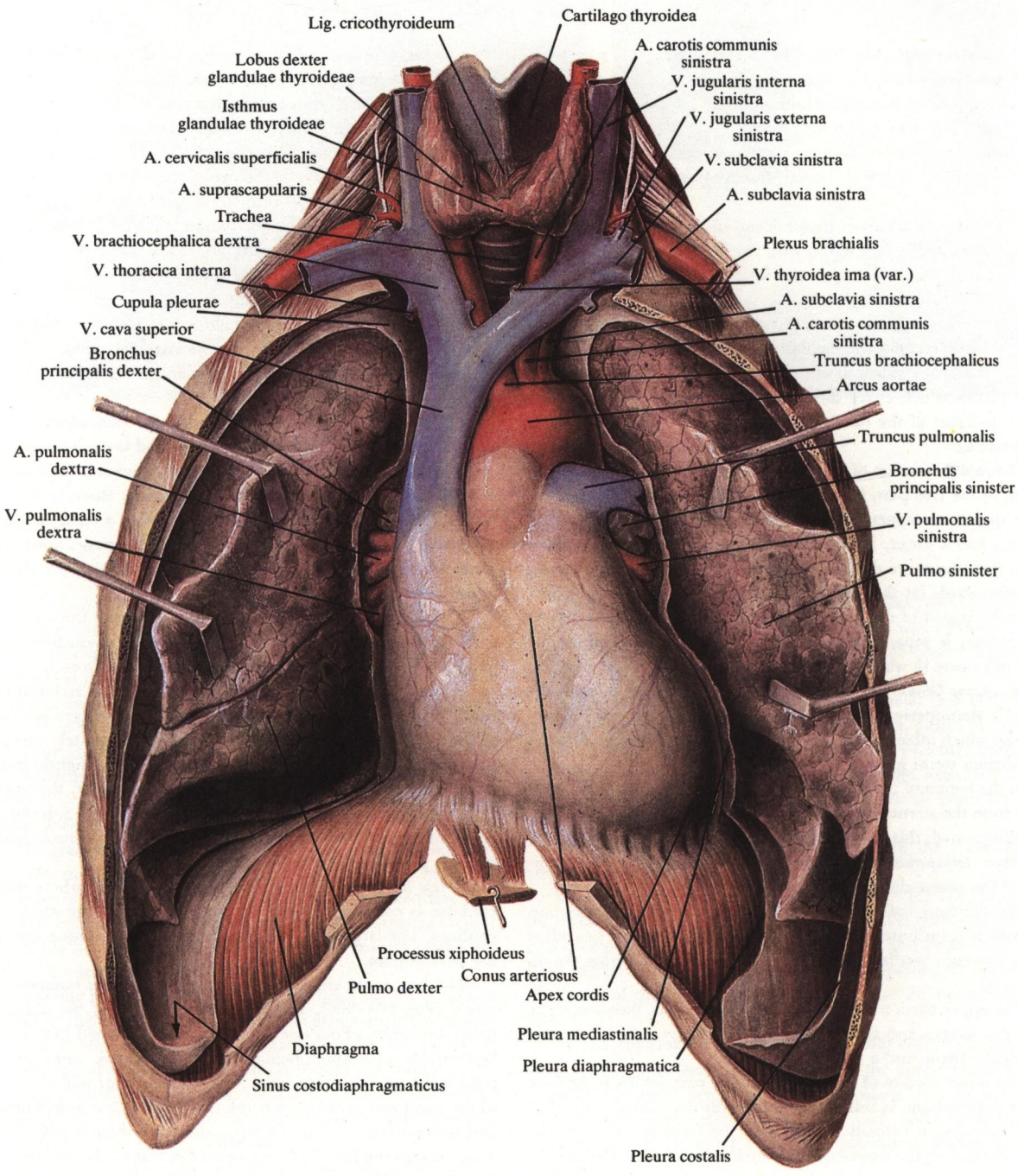

602. *Position of heart;* anterior aspect (2/5).

(The same as in Fig. 584; the lungs are drawn aside.)

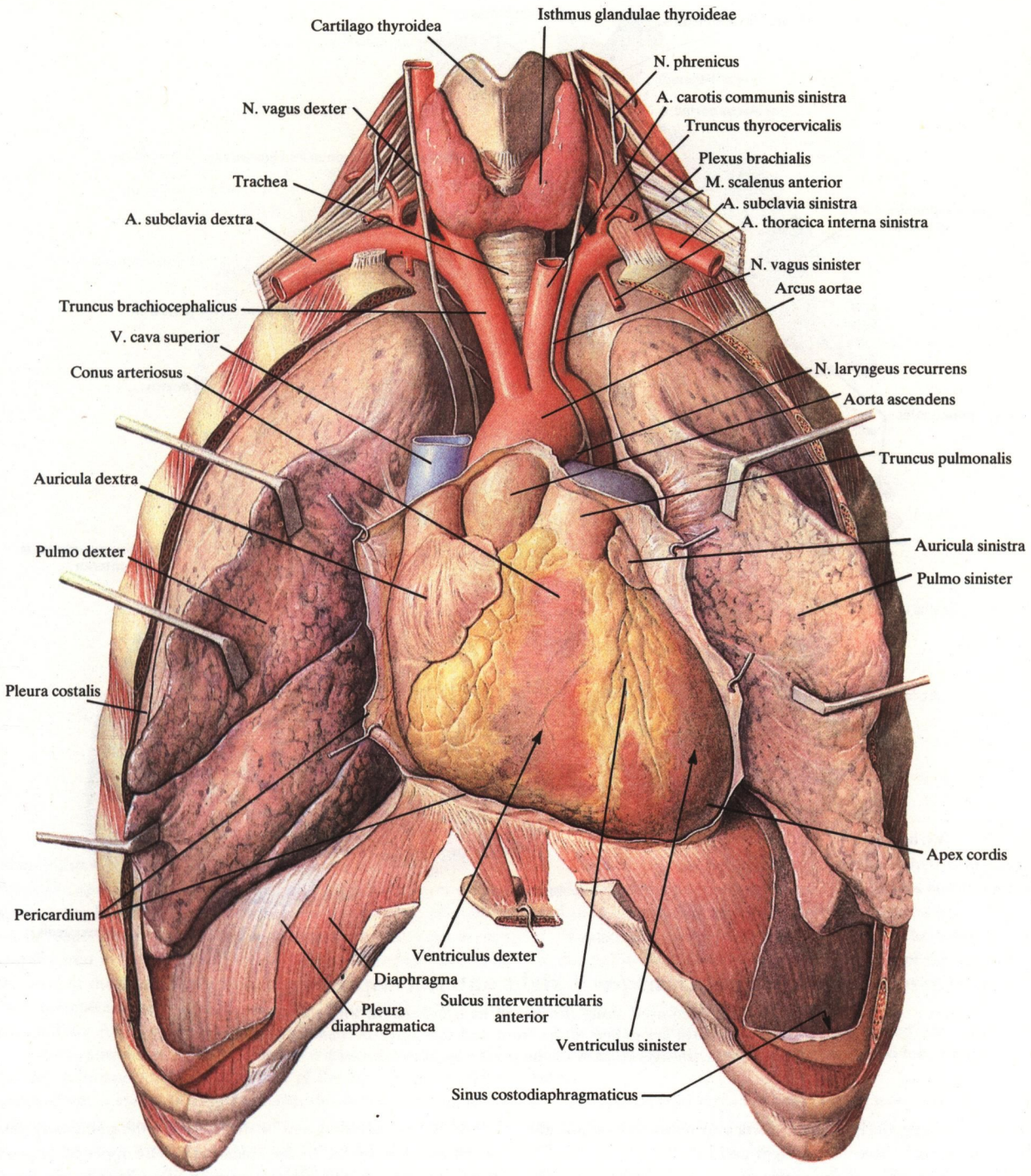

603. *Position of heart in pericardium;* anterior aspect (⅖).

(The same as in Fig. 602; the pericardium is opened.)

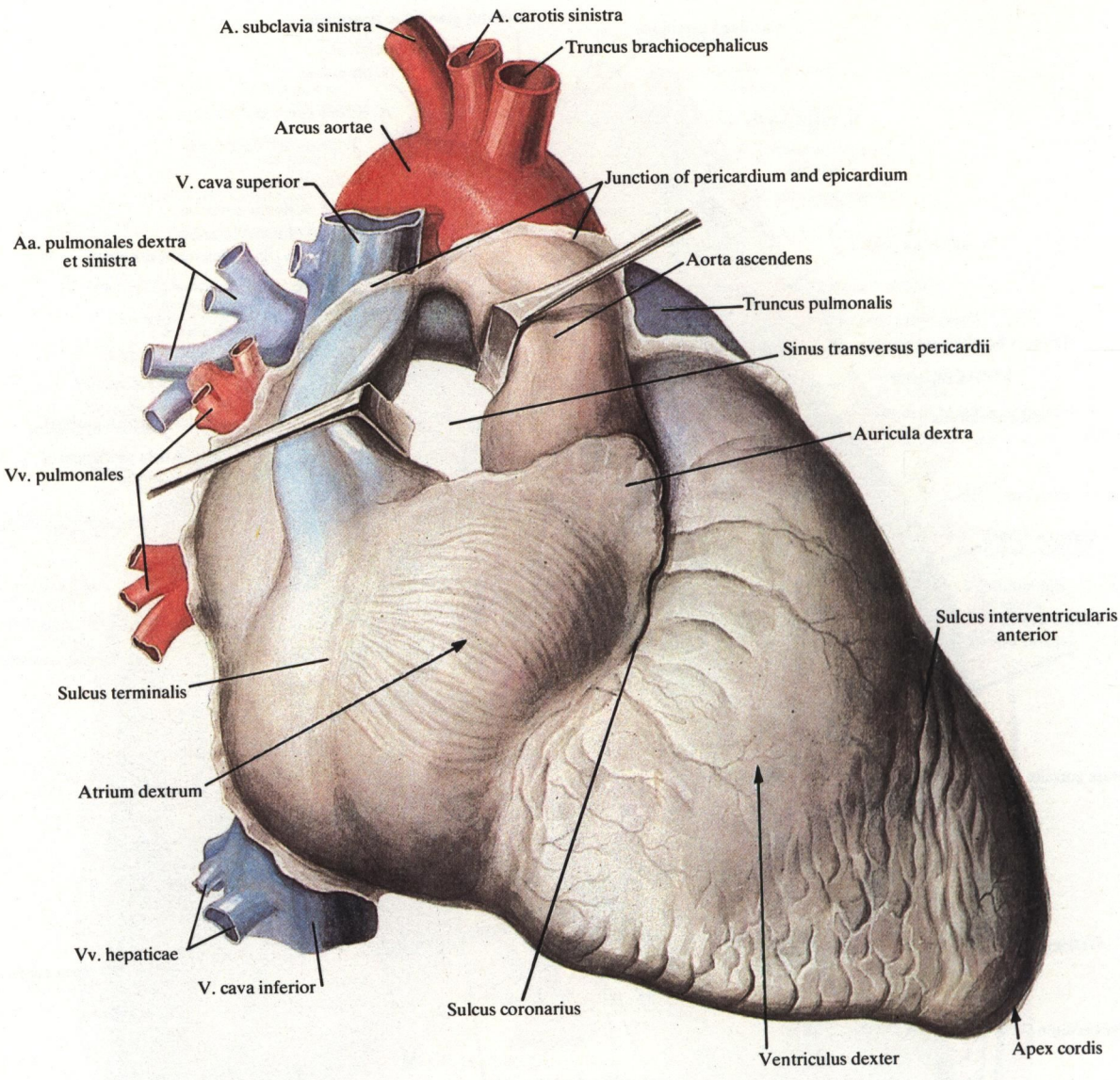

604. *Heart (cor);* right anterior aspect (1/1).

(The pericardium is removed along the line of its continuation with the epicardium; the pulmonary trunk and aorta are pulled to the front and the superior vena cava—to the back; the transverse sinus of the pericardium is exposed.)

the atria, and anteriorly—by the aorta and pulmonary trunk; the transverse sinus is open on the right and left.

The **oblique sinus of the pericardium** *(sinus obliquus pericardii)* (Figs 605, 606). This is a sac-like space which is located inferiorly and posteriorly of the heart, and bounded in front by the posterior surface of the left atrium covered by epicardium, behind—by the posterior, mediastinal part of the pericardium, on the right—by the vena cava inferior, and on the left—by the pulmonary veins which are also covered by the epicardium. The upper blind pouch of the sinus contains a great number of nerve ganglia and trunks of the cardiac plexus (see Vol. III, *The Nerves of the Heart*).

A small pouch forms between the epicardium covering the initial part of the aorta (to the level of the origin of the brachiocephalic trunk from it) and the parietal layer of the serous pericar-

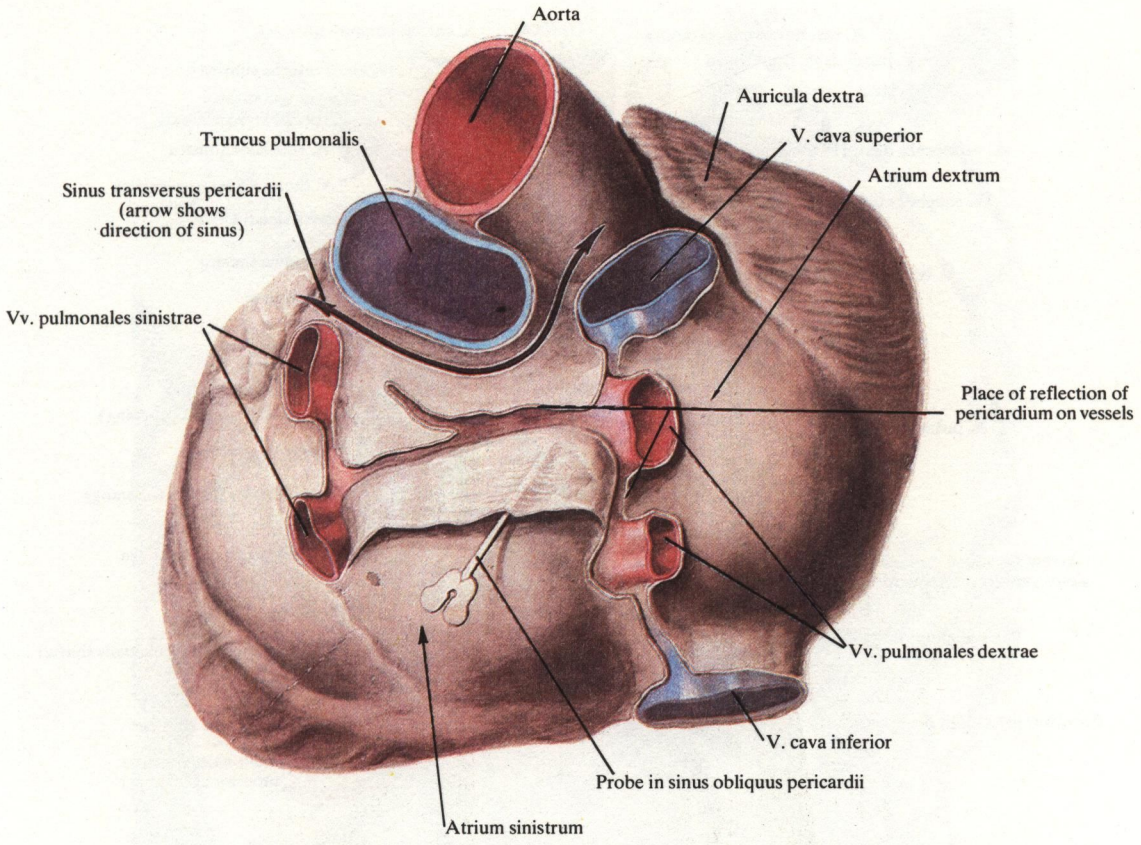

605. *Heart (cor);* superior aspect (1/1).
(The pericardium is removed along the line of its continuation with the epicardium.)

dium continuing from the epicardium here. On the pulmonary trunk the epicardium is continuous with the parietal layer on the level of the ligamentum arteriosum (sometimes lower) (Fig. 586); on the superior vena cava—below the site where the vena azygos empties into it (Fig. 587), and on the pulmonary veins—almost at the level of the hilum of the lungs (Fig. 587). On the inferior vena cava the epicardium is continuous with the parietal layer of the pericardium very close to its opening (Fig. 587).

On the posterolateral wall of the left atrium, between the superior left pulmonary vein and the base of the left atrium, a fold of pericardium stretches from left to right; this is the **ligament of the left vena cava** *(plica venae cavae sinistrae)* (a remnant of the embryonal left superior vena cava) enclosing the oblique vein of the left atrium *(vena obliqua atrii sinistri)* (Fig. 600) and a nerve plexus (see *The Nerves of the Heart*).

Innervation of the pericardium: the phrenic and vagus nerves (*nervi phrenici* et *vagi*), and branches of the sympathetic trunk *(truncus sympathicus)*.

Blood supply: the pericardiacophrenic branches *(rami pericardiacophrenici)* of the internal mammary artery *(arteria thoracica interna)* and the phrenic branches of the descending thoracic aorta.

Topography, shape, and size of the heart. The heart, invested in the pericardium, is situated in the lower part of the anterior mediastinum and moves freely in the pericardial cavity, except for its base which is connected to the great vessels.

As it is indicated above, the heart has two surfaces—sternocostal and diaphragmatic, two borders—right and left, a base, and an apex.

The sternocostal surface is convex and faces partly the sternum and costal cartilages and partly the mediastinal pleura. It is formed by the anterior surfaces of the right atrium and its auricle, superior vena cava, pulmonary trunk, right and left ventricles, by the apex of the heart and the apex of the auricle of the left atrium.

The diaphragmatic surface is flat, its upper parts face the oesophagus and the thoracic aorta, the lower parts rest on the diaphragm. The upper parts are formed mainly by the posterior sur-

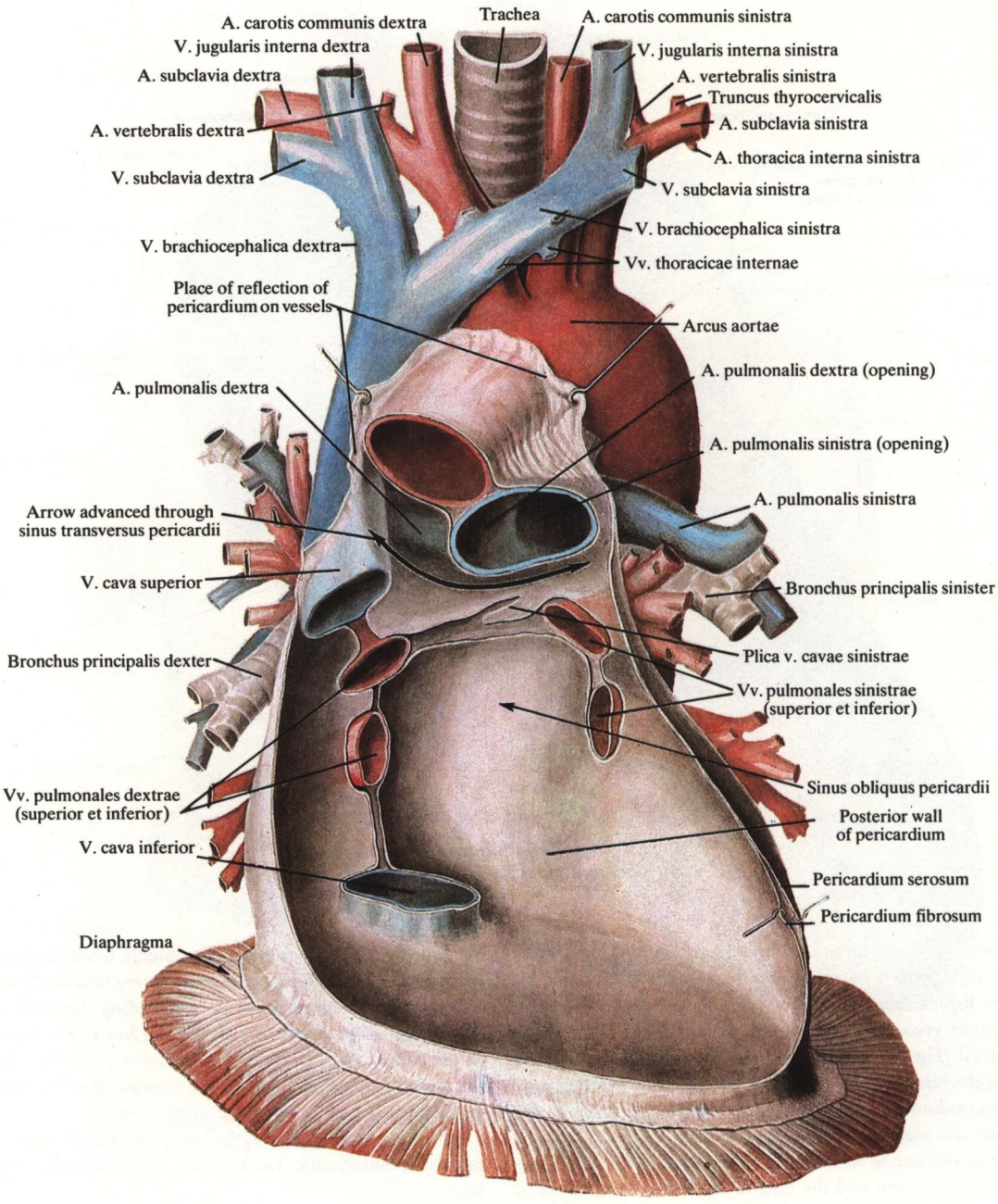

606. ***Pericardium; posterior wall;*** anterior aspect (4/5).

(The anterior wall of the pericardium is removed; the heart is removed at the sites where the great vessels enter and leave it.)

607. *Nerves and vessels of the left lateral wall of the pericardium* (specimen prepared by L. Torubarova).
(Photograph.)

(Area of a totally stained specimen of the pericardium of an 18-month-old child.)

1,1—nerve trunk
2,2—artery
3,3—vein
4,4—nerve ending

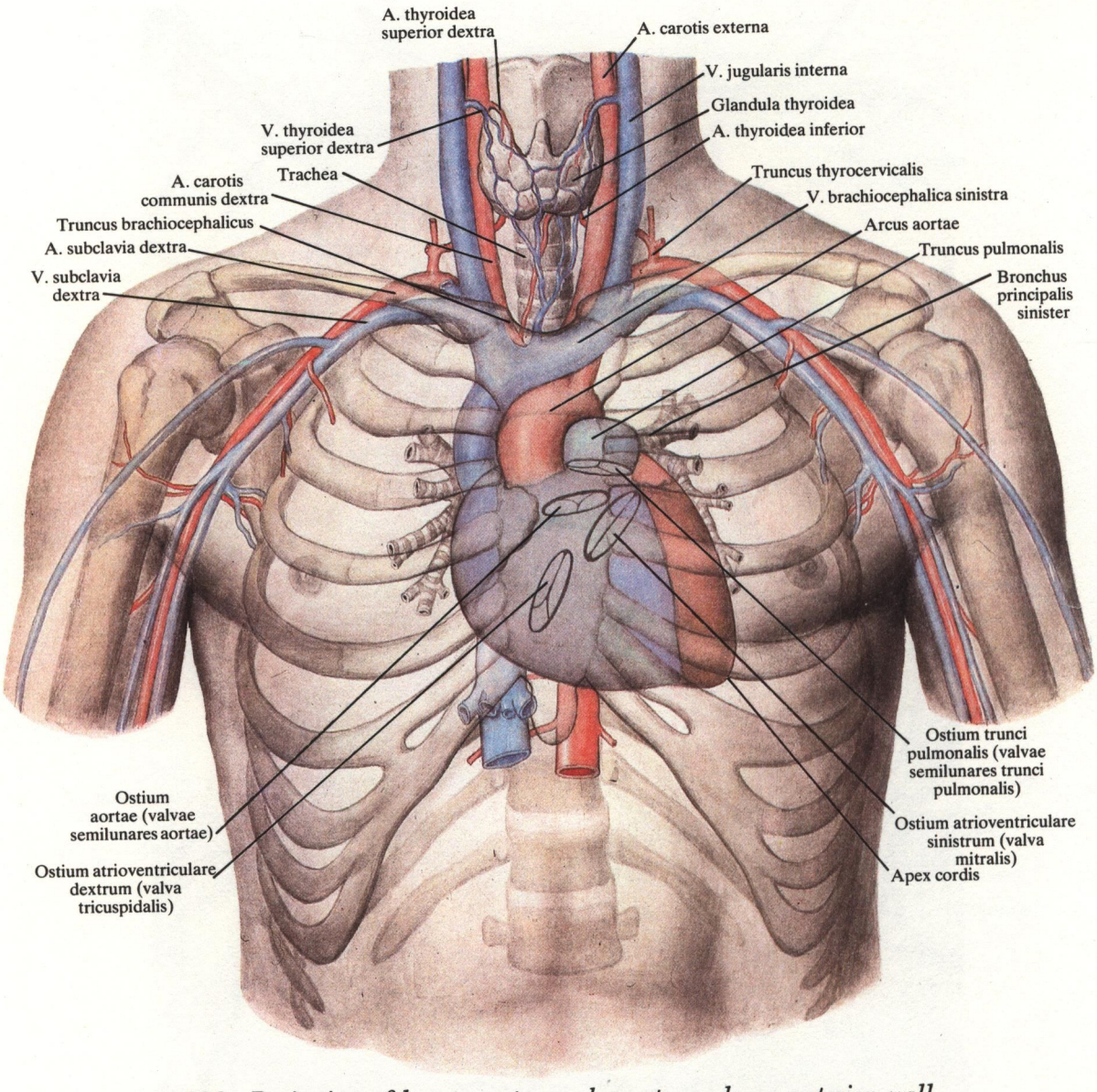

608. *Projection of heart, cusps, and great vessels on anterior wall of thorax* (semischematical representation).

face of the left atrium and partly by that of the right atrium; the lower parts are made up of the lower surfaces of both ventricles and partly of the left atrium.

The right border of the heart is formed by the right ventricle and faces the diaphragm; the left border is formed by the left ventricle and faces the left lung (Fig. 603).

The base of the heart is formed by the left and partly the right atrium and faces the vertebral column; the apex of the heart (Fig. 608) is formed by the left ventricle, and is directed forwards and projected on the anterior surface of the chest in the left fifth intercostal space 1.5 cm medial to a line drawn through the middle of the left clavicle—the left mamillary (midclavicular) line (*linea mamillaris* s. *medioclavicularis, sinistra*).

The right outline of the heart is formed by the lateral (right) margin of the right atrium and, above, by the superior vena cava.

The left border of the heart is formed (in an ascending order)

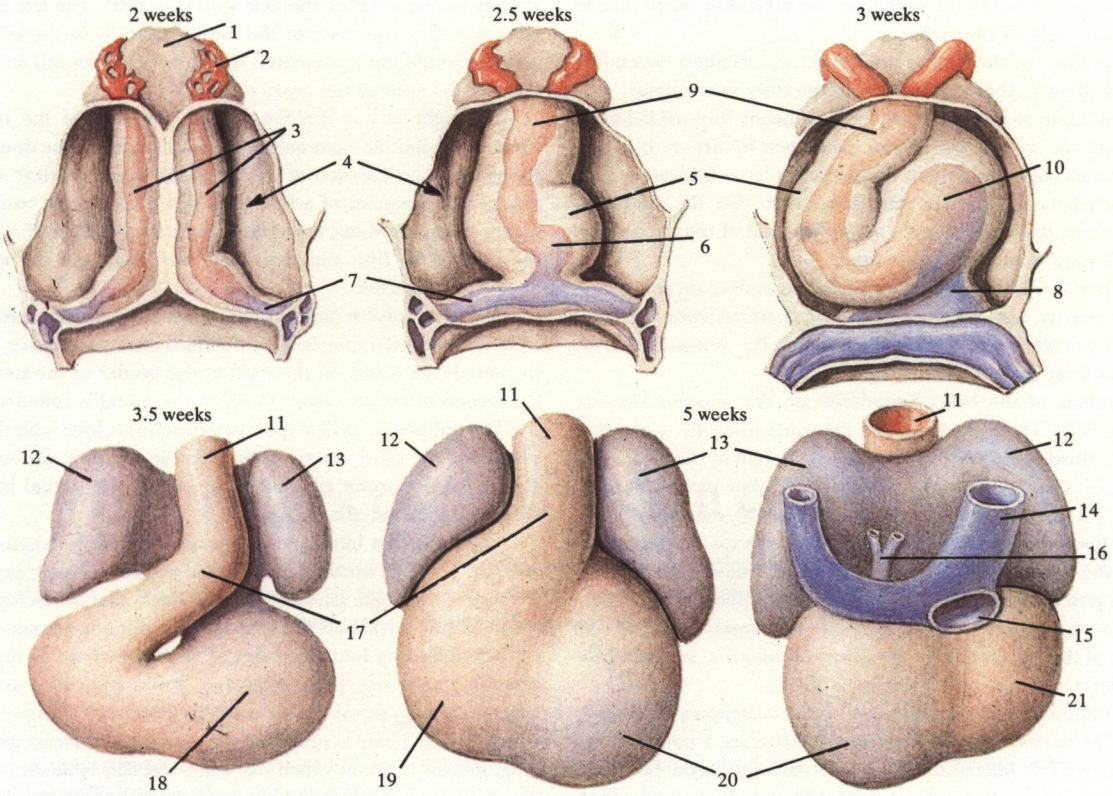

608A. *Stages of heart development; ventral aspect; the last drawing in the lower row—dorsal aspect.*
(Taken from different sources.)

1—pharynx
2—first aortic arch
3—endocardial tubes
4—pericardium and its cavity
5—myo-epicardial mantle (formation of myocardium and epicardium)
6—endocardium of ventricle
7—formation of atria
8—atrium
9—truncus arteriosus
10—ventricle
11—truncus arteriosus
12—right atrium
13—left atrium
14—superior vena cava
15—inferior vena cava
16—pulmonary veins
17—conus
18—ventricle
19—right ventricle
20—left ventricle
21—right ventricle

by the left ventricle whose margin faces the left lung, by the auricle of the left atrium, and by the pulmonary trunk.

The heart is located behind the lower half of the sternum; the great vessels (the aorta and pulmonary trunk) are behind the upper half of the sternum (Fig. 608).

The position of the heart in the anterior mediastinum is asymmetric in relation to the anterior median line *(linea mediana anterior)*: almost two-thirds of the heart are to the left and about one third—to the right of this line.

The longitudinal axis of the heart, which passes from the base to the apex, meets the median and frontal planes of the body at an angle of up to 40°. The longitudinal axis itself runs downwards from right to left and from back to front. Since the heart is, in addition, slightly turned round its axis from right to left, most of the right heart is situated more to the front, and most of the left heart, to the back; as a result the anterior surface of the right ventricle fits closer to the wall of the thorax than the other parts of the heart. The right border of the heart, which is its inferior margin, reaches the angle formed by the wall of the thoracic cage and the diaphragm of the right costodiaphragmatic recess *(recessus costodiaphragmatica dexter)*; the position of the left atrium is posterior in relation to all the other heart cavities.

The right atrium with both venae cavae and a small portion of the right ventricle and left atrium are to the right of the midplane of the body; the left ventricle, most of the right ventricle with the pulmonary trunk, and a greater portion of the left atrium and its

auricle are to the left of the midplane; the ascending aorta runs to the left and right of the midline.

The position of the human heart and its parts alters depending on the position of the body and the respiratory movements.

When a person lies on his left side or bends forward his heart is closer to the wall of the thorax than when he lies on his right side or bends backwards; when he stands the heart is located lower than when he is in a recumbent position so that the apex beat shifts slightly; the heart is further from the wall of the thorax during inspiration than during expiration.

The position of the heart also varies depending on the phases of heart activity, age, sex and individual characteristics (the level of the diaphragm), and the extent to which the stomach and the small and large intestine are filled.

Projection of the heart boundaries on the anterior thoracic wall (Fig. 608). The right boundary descends from the upper border of the third costal cartilage to the articulation of the fifth costal cartilage with the sternum as a slightly convex line passing at a distance of 1.5–2.0 cm from the right border of the sternum.

The lower boundary is level with the inferior border of the body of the sternum and forms a downwardly convex line, passing from the articulation of the fifth right costal cartilage with the sternum to a point located in the fifth left intercostal space, 1.5 cm medially of the left mamillary line (*linea mamillaris* s. *medioclavicularis, sinistra*).

The outline of the left boundary of the heart forms a laterally convex line descending obliquely to the left from a point located in the second left intercostal space 2 cm laterally of the border of the sternum to a point lying in the fifth left intercostal space, 1.5–2.0 cm medially of the left mamillary line.

The auricle of the left atrium is projected on the second left intercostal space at some distance from the border of the sternum; the pulmonary trunk is projected on the second left costal cartilage at its articulation with the sternum.

The projection of the heart on the vertebral column corresponds to the level of the spinous process of the fifth thoracic vertebra superiorly and to that of the spinous process of the ninth thoracic vertebra inferiorly.

Projection of the atrioventricular, aortic and pulmonary orifices on the anterior thoracic wall (Fig. 608). The left atrioventricular orifice (the base of the mitral valve) is to the left of the sternum in the third intercostal space; the valve sounds are auscultated at the apex of the heart.

The right atrioventricular orifice (the base of the tricuspid valve) is behind the right half of the sternum, on a line drawn from the point of articulation of the third left costal cartilage with the sternum to the point of articulation of the sixth right costal cartilage with the sternum; the valve sounds are heard on the right on the level of the fifth and sixth costal cartilages and the adjoining area of the sternum.

The aortic orifice (aortic valve) lies behind the sternum, nearer to its left border, on the level of the third intercostal space; the aortic sounds are heard on the right at the border of the sternum in the second intercostal space to which the sound is conducted best.

The pulmonary orifice (pulmonary valve) is level with the articulation of the third costal cartilage to the sternum; the sounds of the pulmonary trunk are conducted best to the sternal border in the second left intercostal space.

The heart of a human adult measures 13 cm in length, on the average, 10 cm in breadth, and 7 cm in thickness (anteroposterior); the wall of the right ventricle is 4 mm thick, that of the left ventricle is 13 mm thick, and the ventricular septum is 10 mm thick.

The following four main shapes of the heart are distinguished according to its size: (1) normal type, in which the long axis of the heart is almost equal to the transverse axis; (2) drop heart, in which the long axis is much longer than the transverse axis; (3) a long, narrow heart, in which the transverse axis is shorter than the long axis; (4) a short, broad heart, in which the long axis is shorter than the transverse axis.

The weight of the heart is 23–37 g on the average at birth, doubles by the age of 8 months, and triples by the second or third year of life. The average weight of the heart at the age of 20–40 years is 300 g in males, and 270 g in females. The ratio of the heart weight to the total body weight is 1:170 in males and 1:180 in females.

Innervation of the heart: see Vol. III, *The Nerves of the Heart, The Autonomic Nervous System*.

THE VESSELS OF THE LESSER CIRCULATION

The vessels of the lesser, or pulmonary, circulation are: (1) the pulmonary trunk *(truncus pulmonaris)* and (2) the pulmonary veins *(venae pulmonales)*, two pairs, right and left.

THE PULMONARY TRUNK

The **pulmonary trunk** *(truncus pulmonalis)* (Figs 602–605, 609) measures 5–6 cm in length and up to 3 cm in width. It is a continuation of the infundibulum of the right ventricle and begins from the pulmonary orifice *(ostium trunci pulmonalis)* at the level of the articulation of the third left costal cartilage with the sternum; its first portion ascends from right to left in front and to the left of the ascending aorta.

The pulmonary trunk then curves round the ascending aorta on the left, passes in front of the left atrium, and lies under the arch of the aorta; on the level of the body of the fourth thoracic vertebra or the upper border of the second left costal cartilage it divides into two branches: the **right pulmonary artery** *(arteria pulmonalis dextra)* and the **left pulmonary artery** *(arteria pulmonalis sinistra)*; each artery stretches into the hilum of the corresponding lung and brings to it venous blood from the right ventricle.

The right artery is a little longer and wider than the left and passes transversely from left to right behind the ascending aorta and superior vena cava, in front of the right bronchus. On entering the root of the right lung it divides into three main branches, each entering the hilum of the corresponding lobe of the right lung.

The left artery also stretches transversely, but from right to left, in front of the descending aorta and left bronchus. In the root of the left lung it divides into two main branches which enter the hilum of the corresponding lobe of the left lung.

A fibromuscular band called the **ligamentum arteriosum** (Fig. 599), measuring almost 1 cm in length and 3 mm in thickness, stretches from the angle of division of the pulmonary trunk to the anterior surface of the concavity of the arch of the aorta. It arises from the left pulmonary artery, less frequently from the pulmonary trunk nearer the origin of this artery, and terminates on the aorta, slightly lateral to the origin of the left subclavian artery from it.

In the intrauterine period the **ductus arteriosus** drains most of the blood from the pulmonary trunk into the aorta. After birth it obliterates to become the ligamentum arteriosum (see *Foetal Circulation*).

THE PULMONARY VEINS

The **pulmonary veins, right** and **left,** (*venae pulmonales dextrae* et *sinistrae*) (Fig. 612) drain arterial blood from the lungs; they emerge from the hila of the lungs, usually two veins from each lung (though the number of pulmonary veins may be 3–5 and even more). A **superior pulmonary vein** *(vena pulmonalis superior)* and an **inferior pulmonary vein** *(vena pulmonalis inferior)* are distinguished in each pair. On emerging from the hilum of the lung all the veins run transversely to the left atrium and enter its posterolateral

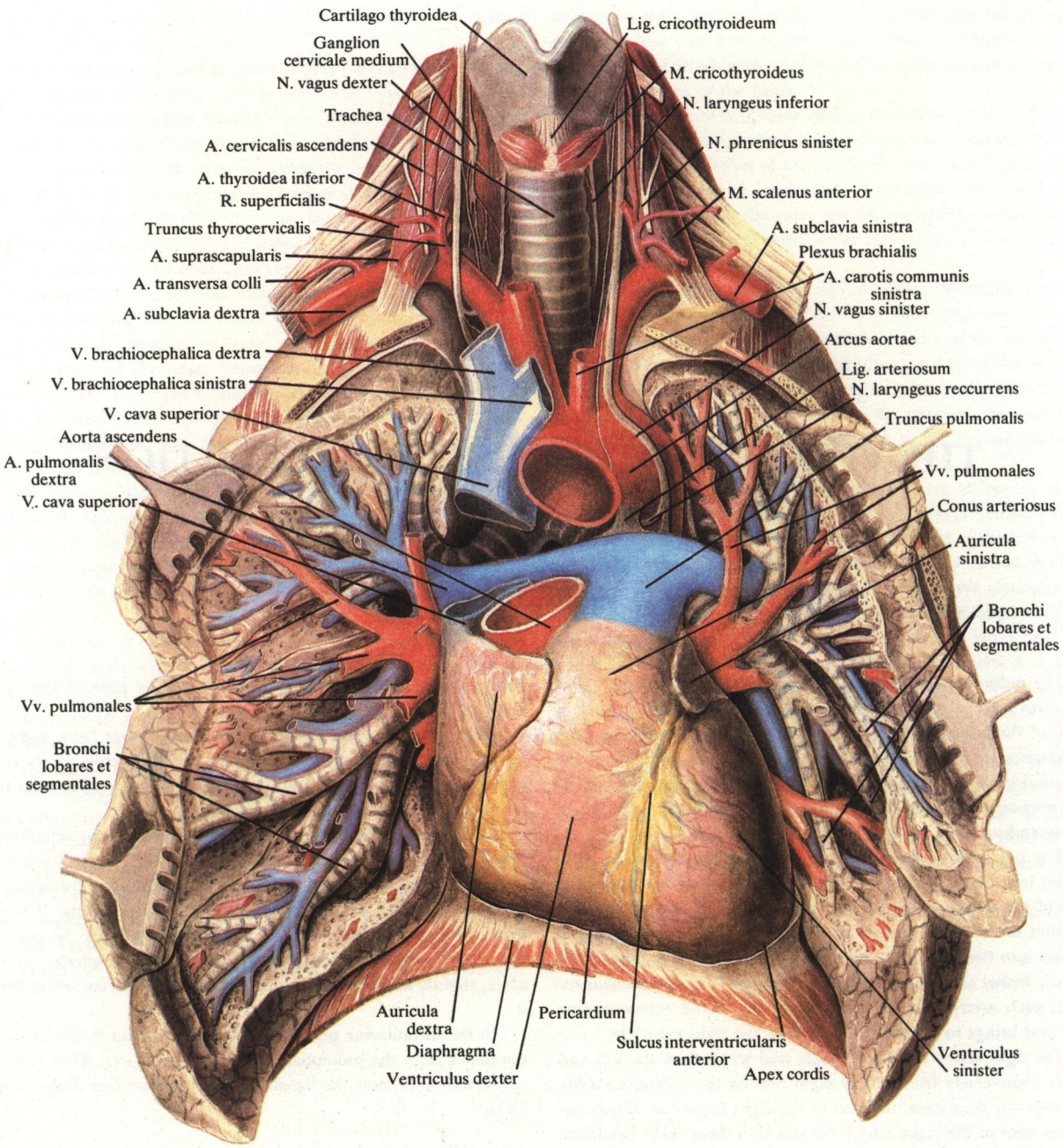

609. *Vessels of lesser circulation;* anterior aspect (⅖).

(The vessels and bronchi are dissected; the pulmonary artery, arch of the aorta, and superior vena cava are dissected.)

610. *Branches of right pulmonary artery* (specimen prepared by L. Torubarova).
(Photograph of a corrosion preparation.)

1—artery of upper lobe
2—posterior segmental artery of upper lobe
3—apical segmental artery of lower lobe
4—posterior basal segmental artery of lower lobe
5—anterior basal segmental artery of lower lobe
6—medial basal segmental artery of lower lobe
7—lateral segmental artery of middle lobe
8—medial segmental artery of middle lobe
9—descending anterior branch of upper lobe
10—anterior segmental artery of upper lobe
11—anterior trunk of artery of upper lobe
12—apical segmental artery of upper lobe.

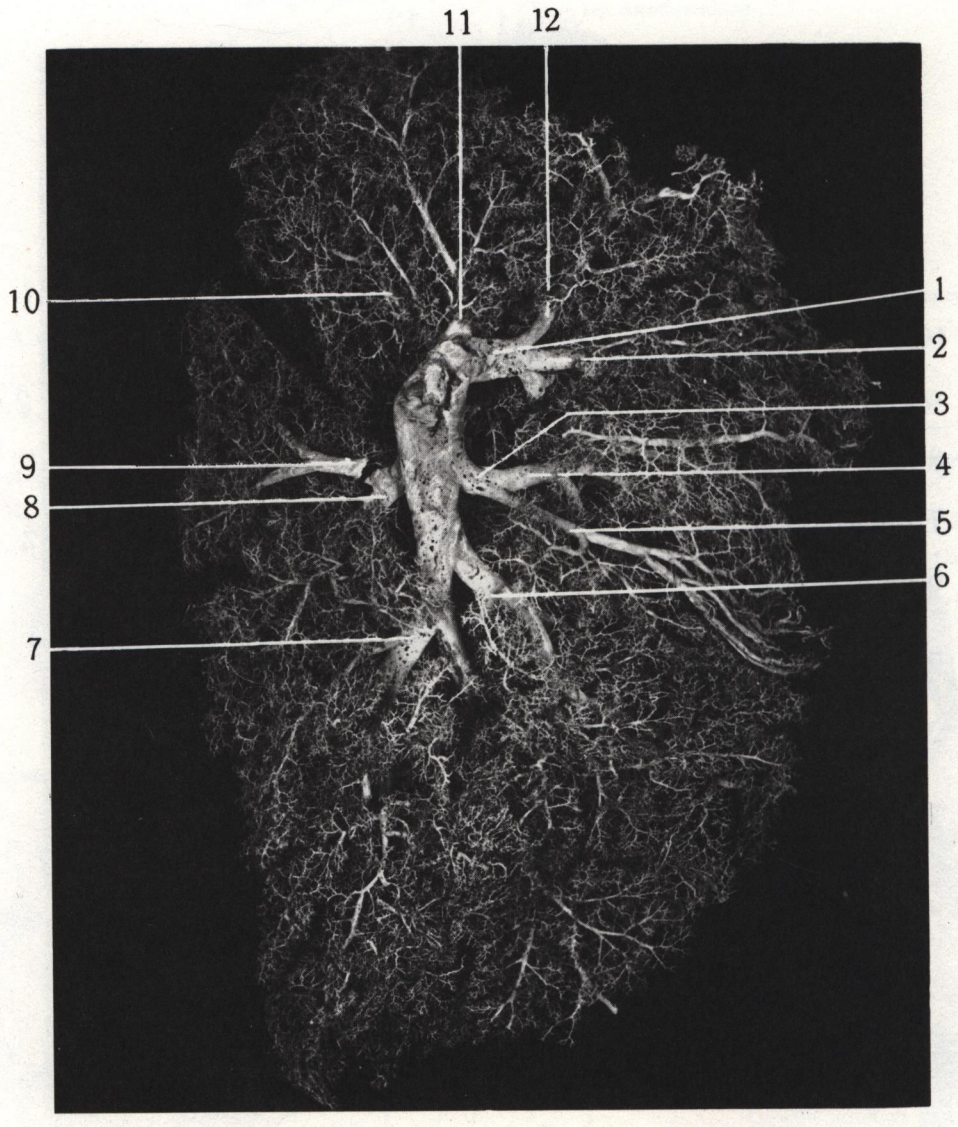

611. *Branches of left pulmonary artery* (specimen prepared by L. Torubarova). (Photograph of a corrosion preparation.)

1—anterior artery of upper lobe
2—anterior segmental artery of upper lobe
3—common lingular artery
4—superior lingular segmental artery
5—inferior lingular segmental artery
6—anterior basal segmental artery of lower lobe
7—posterior basal segmental artery of lower lobe
8—apical segmental artery of lower lobe
9—ascending branch of apical artery of lower lobe
10—posterior segmental artery of upper lobe
11—apical segmental artery of upper lobe
12—ascending anterior branch of upper lobe.

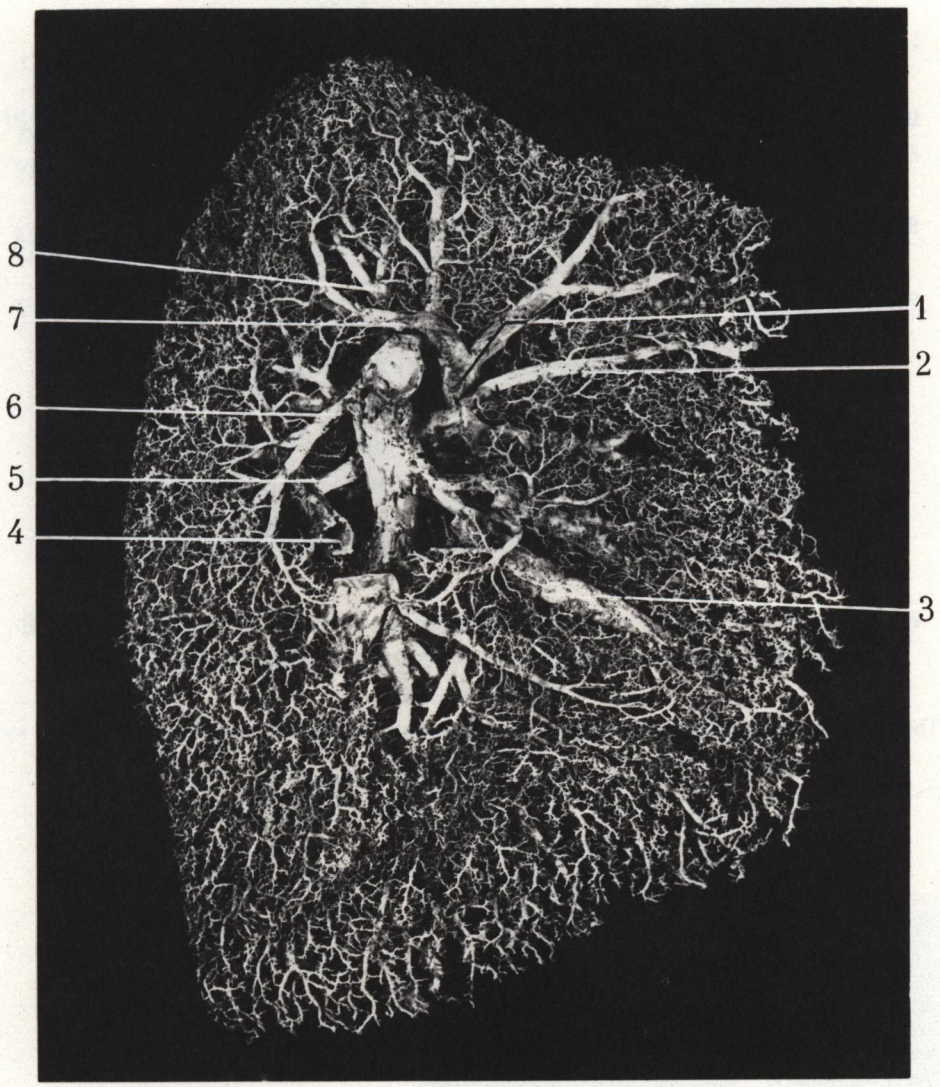

612. *Pulmonary arteries and veins of left lung* (specimen prepared by L. Torubarova). (Photograph of a corrosion preparation.)

1—superior pulmonary vein
2—anterior segmental vein of superior pulmonary vein
3—lingular vein of superior pulmonary vein
4—apical segmental vein of inferior pulmonary vein
5—apical accessory artery of lower lobe
6—apical artery of inferior lobe
7—posteroapical branch of inferior pulmonary vein
8—posterior segmental branch of pulmonary artery of upper lobe.

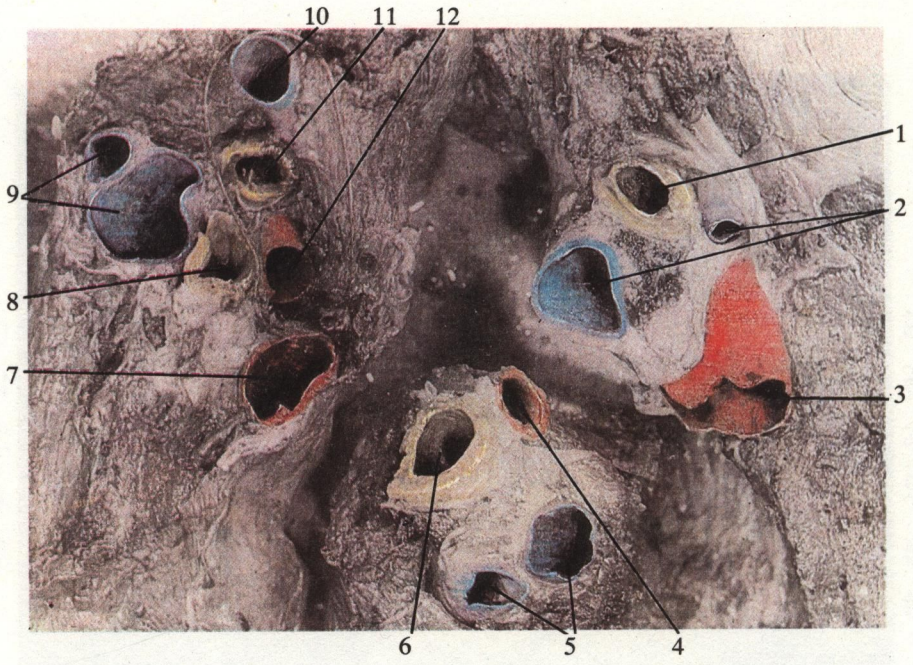

613A. *Arteries, veins, and bronchi of lobar hila of right lung;* viewed from fissure between lobes (specimen prepared by M. Levin). (Photograph.)

(The lung is cut through the interlobular fissures at the level of the lobar hila; the arteries, veins, and bronchi are stained.)

1, 2, 3—bronchus, arteries, and vein of root of upper lobe
4, 5, 6—vein, arteries, and bronchus of root of middle lobe
7, 12, 8, 11, 9, 10—veins, bronchi, and arteries of root of lower lobe.

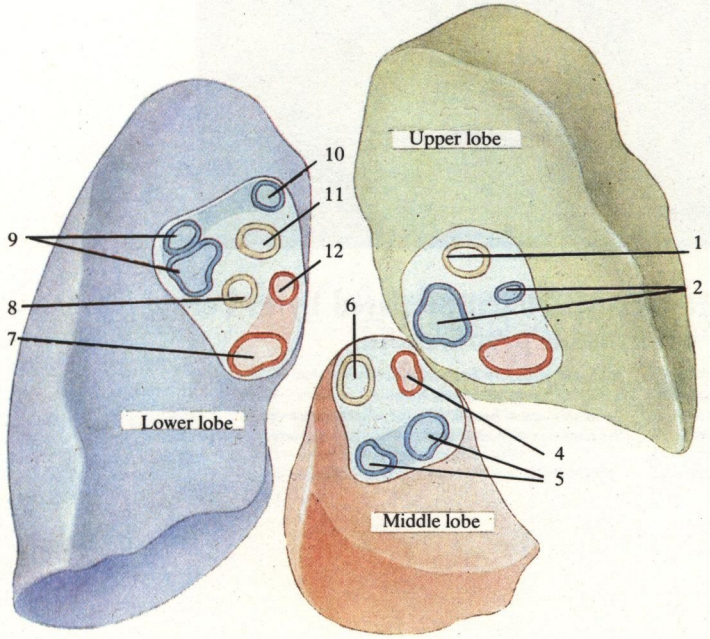

613B. *Arteries, veins, and bronchi of lobar hila of right lung;* viewed from fissure between lobes (represented schematically after M. Levin).

(The places of typical position of the vessels are tinted; designations see in Fig. 613A.)

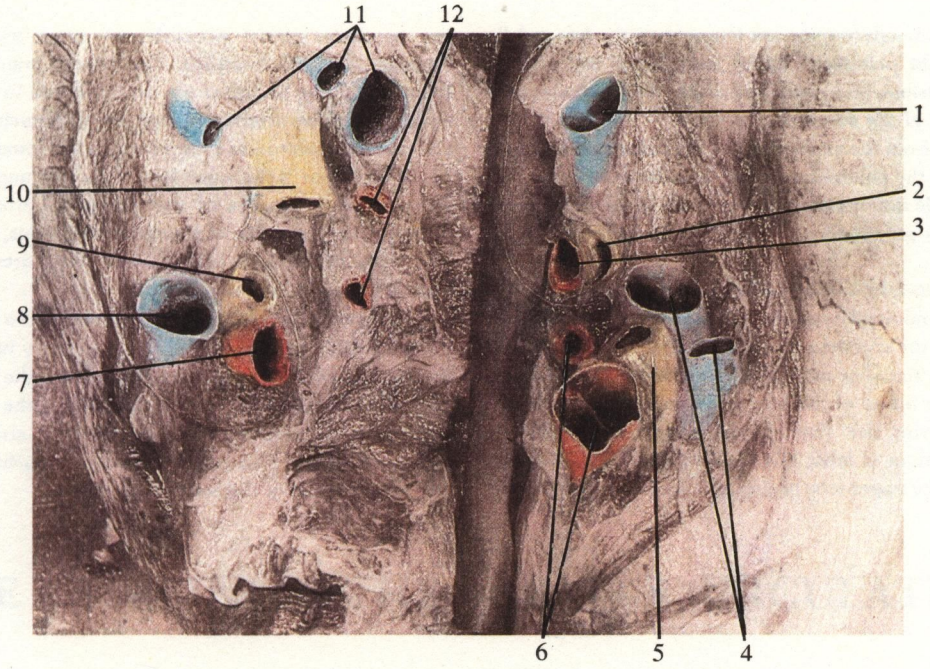

614A. *Arteries, veins, and bronchi of lobar hila of left lung;* viewed from fissure between lobes (specimen prepared by M. Levin). (Photograph.)

(The lung is cut through the fissure between the lobes at the level of the lobar hila; the arteries, veins, and bronchi are stained.)

1, 4, 2, 5, 3, 6—arteries, bronchi, and veins of root of lower lobe
9, 10, 8, 11, 7, 12—bronchi, arteries, and veins of root of upper lobe.

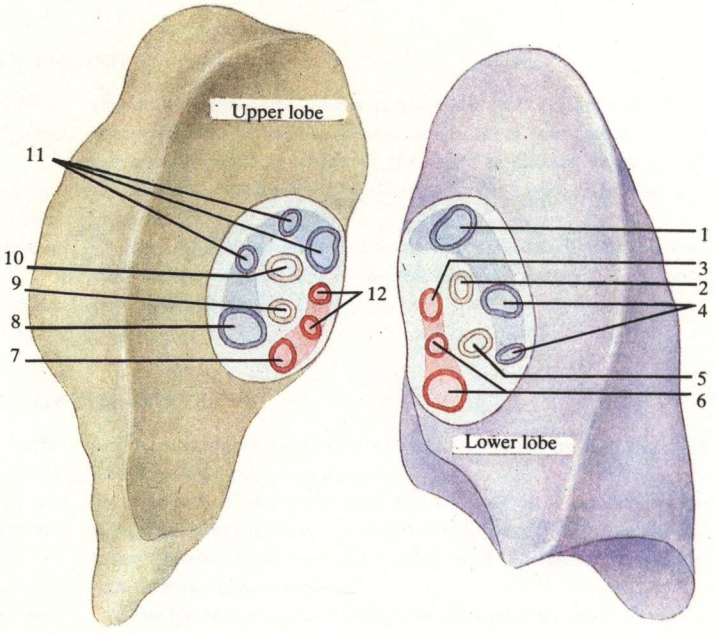

614B. *Arteries, veins, and bronchi of lobar hila of left lung;* viewed from fissure between lobes (represented schematically after M. Levin).

(The same as in Fig. 613B; designations see in Fig. 614A.)

parts. The right pulmonary veins are longer than the left and lie inferior to the right pulmonary artery and behind the superior vena cava, right atrium, and ascending aorta; the left pulmonary veins pass in front of the descending aorta.

When passing from the extrapulmonary (extraorganic) into intrapulmonary part the pulmonary artery, main bronchus, and pulmonary veins divide into branches in the hilum of the lung. These branches gather in groups to form the roots of each lobe of the lung.

The hilum of each lobe, like the hila of the lungs, is a depression whose shape and depth vary with the individual. The hilum of the lung may have the appearance of a hemispheric pit. The hila of the lobes are often round or oval. The hila of individual lobes are components of the hilum of the lung and constitute areas of the hemisphere of varying size. Photographs of specimens and schematical representations of lobar hila are shown in Figs 613–614B.

The hilum of the upper lobe of the right lung usually transmits two or three arterial branches, an equal number of venous branches, and one bronchus. Two arterial branches, one venous branch, and one bronchus are usually found in the hilum of the middle lobe. Two arterial and two venous branches, and two bronchi are encountered most frequently in the lower lobe.

In the hilum of the upper lobe of the left lung there are usually three or four branches of the pulmonary artery, two or three (mostly three) branches of the pulmonary veins, and two bronchi. The hilum of the lower lobe transmits three arterial, two or three venous branches, and two bronchi.

The branches of the pulmonary artery are on the lateral side of the lobar hila, the branches of the pulmonary veins are nearer to the medial side and the bronchi occupy the middle position (Figs 613A, B; 614A, B). This distribution of the vessels and bronchi reflects the characteristic layer-by-layer arrangement of the pulmonary artery, pulmonary veins, and bronchi as viewed in order from the side of the interlobular fissure

THE ARTERIES OF THE GREATER CIRCULATION

THE AORTA

The **aorta** (Fig. 615) is the largest arterial vessel in the human body. It emerges from the left ventricle; the aortic orifice *(ostium aortae)* is its beginning.

All arteries constituting the greater (systemic) circulation arise from the aorta.

The aorta is divided into the ascending aorta *(aorta ascendens)*, the arch of the aorta *(arcus aortae)* and the descending aorta *(aorta descendens)*.

The descending aorta is divided in turn into the descending thoracic aorta *(aorta thoracica)* and the abdominal aorta *(aorta abdominalis)*.

THE ASCENDING AORTA

The **ascending aorta** *(aorta ascendens)* (Figs 586, 592, 593, 608) is a continuation of the infundibulum of the left ventricle (aortic vestibule) and begins from its aortic orifice.

It ascends, passing slightly to the right and front, behind the left half of the sternum from the level of the third intercostal space to the level of the second right costal cartilage to be continuous with the arch of the aorta.

At its origin the ascending aorta is dilated; this part is called the **bulb of the aorta** *(bulbus aortae)*. The wall of the bulb forms three bulgings called the **sinuses of the aorta** *(sinus aortae)* which correspond to the position of the three semilunar cusps of the aorta. These sinuses are designated, like the cusps, right, left, and posterior.

The right sinus gives rise to the **right coronary artery** *(arteria coronaria dextra)*, the left, to the **left coronary artery** *(arteria coronaria sinistra)* (see *The Heart*).

THE ARCH OF THE AORTA

The **arch of the aorta** *(arcus aortae)* (Figs 586, 603, 615) forms an upward convexity and runs from front to back to be continuous with the descending aorta. A small constriction is detectable at the junction of the arch with the descending aorta, which is called the **aortic isthmus** *(isthmus aortae)*. It is located between the origin of the left subclavian artery from the arch and the junction with the descending aorta. The arch of the aorta is directed from the second right costal cartilage to the left surface of the body of the third and fourth thoracic vertebrae.

The arch of the aorta gives rise to three large vessels: the innominate artery *(truncus brachiocephalicus)*, the left common carotid artery *(arteria carotis communis sinistra)*, and the left subclavian artery *(arteria subclavia sinistra)*.

The **innominate artery** *(truncus brachiocephalicus)* arises from the

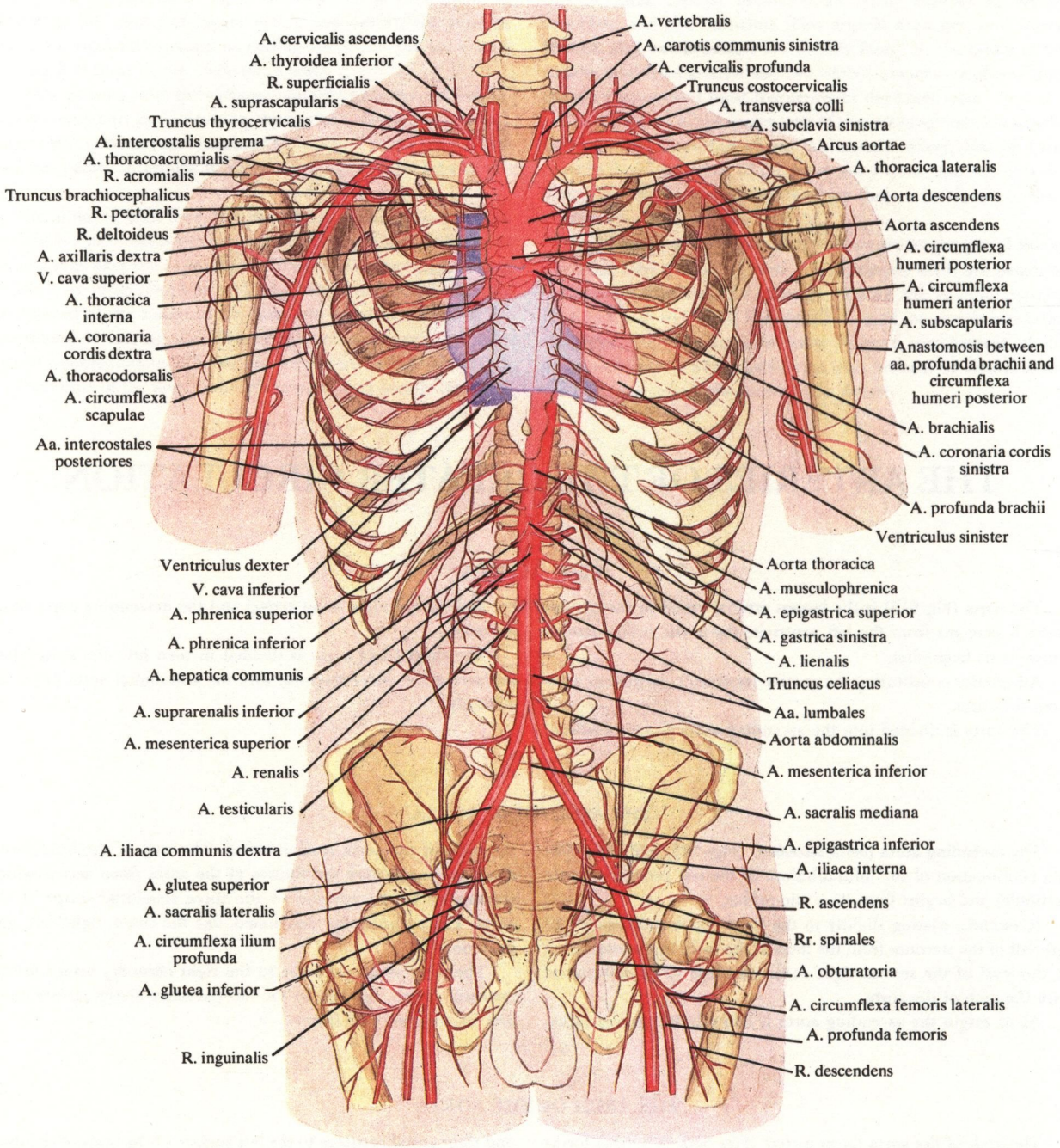

615. *Heart, aorta and branches arising from it;* anterior aspect (semischematical representation).

beginning of the arch of the aorta. It is a large vessel about 4 cm in length which runs upwards and to the right and divides at the level of the right sternoclavicular joint into two branches: the right common carotid artery *(arteria carotis communis dextra)* and the right subclavian artery *(arteria subclavia dextra)*. Sometimes the thyroidea ima artery originates from the innominate artery.

The following developmental variants are rarely encountered: (1) the innominate artery is absent, in which case the right common carotid and right subclavian arteries arise directly from the arch of the aorta; (2) the innominate artery originates on the left instead of the right side; (3) a least frequent occurrence are two, right and left, innominate arteries.

THE DESCENDING AORTA

The **descending aorta** *(aorta descendens)* (Figs 615, 636, 637) is a continuation of the arch of the aorta. It stretches from the level of the bodies of the third or fourth thoracic vertebra to that of the fourth lumbar vertebra where it gives off the right and left common iliac arteries (*arteriae iliacae communes dextra* et *sinistra*) and continues further into the cavity of the pelvis as a very thin, small trunk called the median sacral artery *(arteria sacralis mediana)* which lies on the anterior surface of the sacrum (Figs 615, 637).

At the level of the twelfth thoracic vertebra the descending aorta passes through the aortic opening of the diaphragm *(hiatus aorticus diaphragmatis)* into the cavity of the abdomen. The part of the descending aorta from its beginning to the diaphragm is the thoracic aorta *(aorta thoracica)*, and the part below the diaphragm is the abdominal aorta *(aorta abdominalis)*.

THE ARTERIES OF THE HEAD AND NECK

Arteriae colli et capitis

THE COMMON CAROTID ARTERY

The **common carotid artery** *(arteria carotis communis)* (Figs 615–618, 636) is a paired vessel originating in the cavity of the thorax, from the innominate artery *(truncus brachiocephalicus)* on the right, and directly from the arch of the aorta *(arcus aortae)* on the left; that is why the left common carotid artery is longer than the right by a few centimeters. The common carotid artery ascends almost vertically and emerges from the cavity of the thorax through its inlet onto the neck.

It lies here on the anterior surface of the transverse processes of the cervical vertebrae and the muscles covering them, lateral to the trachea and the oesophagus, behind the sternocleidomastoid muscle *(musculus sternocleidomastoideus)* and the pretracheal fascia with the omohyoid muscle *(musculus omohyoideus)* embedded in it. Lateral to the common carotid artery is the internal jugular vein *(vena jugularis interna)*, and to the back, in the groove between the artery and the vein is the vagus nerve *(nervus vagus)*.

The common carotid artery gives off no branches along its course and at the level of the upper border of the thyroid cartilage it divides into: (1) the external carotid artery *(arteria carotis externa)* and (2) the internal carotid artery *(arteria carotis interna)*.

At the division is a dilated part of the common carotid artery which is called the carotid sinus *(sinus caroticus)*; a small carotid body *(glomus caroticum)* is in contact with it.

The **carotid body** *(glomus caroticum)*, measuring 5×3 mm in size, is connected with the adventitia of the carotid artery, and is composed of connective tissue in which specific glomus cells are embedded. The carotid body contains many vessels and nerves (see *Vol. III, The Paraganglia*).

The wall of the **carotid sinus** *(sinus caroticus)* is characterised by a poorly developed tunica media and a thick adventitious coat with a great number of elastic fibres and sensory nerve endings.

THE EXTERNAL CAROTID ARTERY

The **external carotid artery** *(arteria carotis externa)* (Figs 616–621) runs upwards, at first slightly anterior and medial to the internal carotid artery, and then lateral to it.

Initially the external carotid artery lies superficially and is covered by the platysma and the superficial layer of the cervical fascia. Then, ascending, it passes behind the posterior belly of the digastric muscle and the stylohyoid muscle. A little higher it fits into the retromandibular fossa in which it enters the parotid gland, and at the level of the neck of the condyloid process of the mandible divides into two branches: (1) the maxillary artery *(arteria maxillaris)* and (2) the superficial temporal artery *(arteria temporalis superficialis)*; these two arteries form the group of terminal branches of the external carotid artery.

The external carotid artery gives off branches which are classified into four groups according to the topographic features: the anterior, posterior, medial and the group of terminal branches.

The group of anterior branches. 1. The **superior thyroid artery** *(arteria thyroidea superior)* (Figs 617, 618) begins where the external carotid artery arises from the common carotid artery, at the level of the greater horns of the hyoid bone. It ascends a little, then

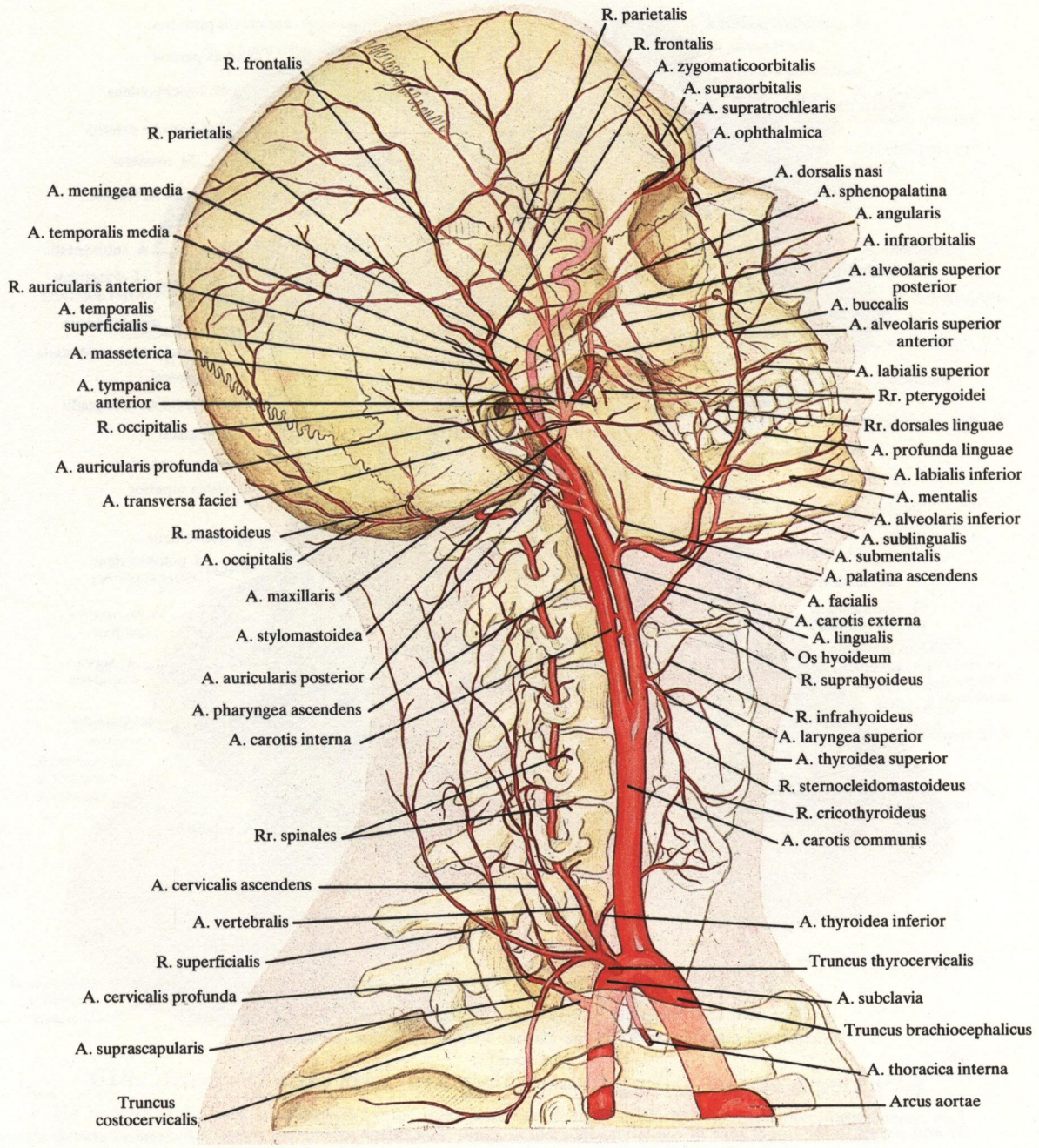

616. *Arteries of head and neck;* from right side (semischematical representation).

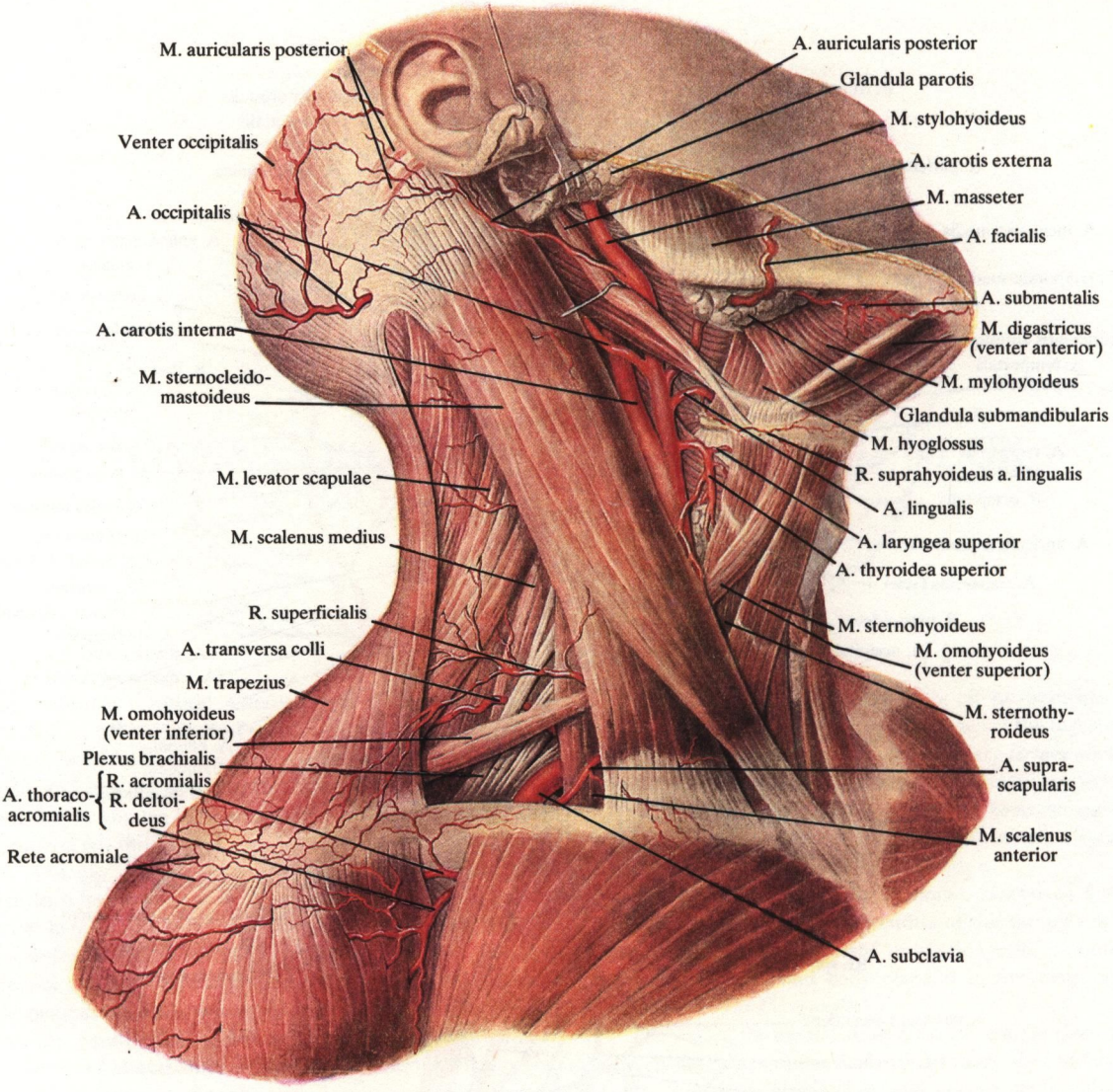

617. *Arteries of neck;* from right side ($^1/_2$).

[The skin and platysma are removed; the position of the external and internal carotid arteries in the carotid triangle *(trigonum caroticum)* can be seen.]

curves medially and passes to the upper pole of the lateral lobe of the thyroid gland, where it terminates by dividing into the **anterior** and **posterior branches** (*rami anteriores* et *posteriores*). In the gland the superior thyroid artery anastomoses with branches of the inferior thyroid artery *(arteria thyroidea inferior)* (a branch of the thyrocervical trunk which arises from the subclavian artery).

Along its course the superior thyroid artery gives off several branches.

(a) The **infrahyoid artery** *(ramus infrahyoideus arteriae thyroideae superioris)* supplies blood to the hyoid bone and the muscles inserted into it; it anastomoses with the contralateral artery.

(b) The **sternomastoid branch of the superior thyroid artery** *(ramus sternocleidomastoideus arteriae thyroideae superioris)* is inconstant; it supplies blood to the sternocleidomastoid muscle which it approaches in the upper third of the medial surface.

(c) The **superior laryngeal artery** *(arteria laryngea superior)* runs

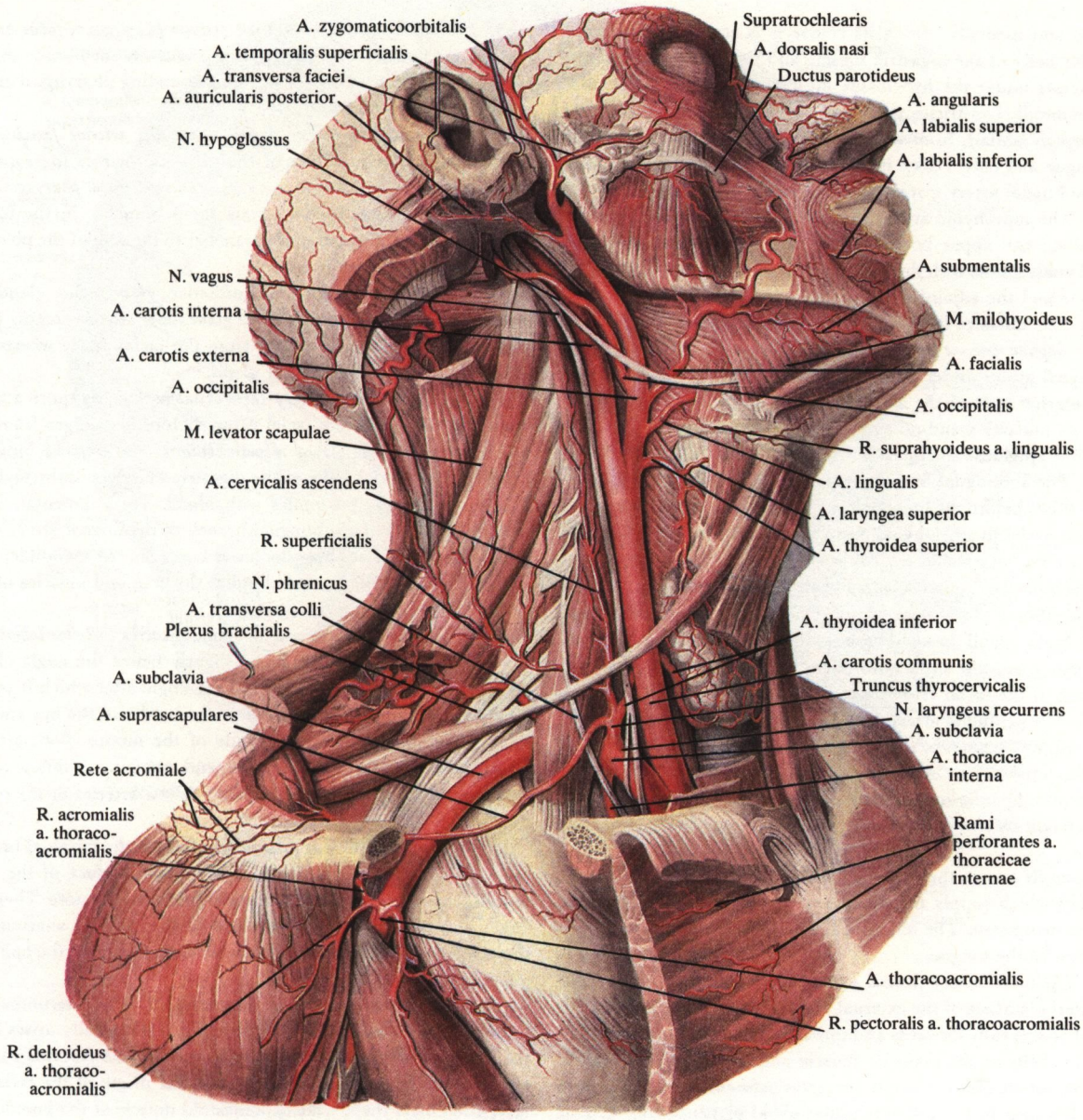

618. ***Arteries of neck, head, and right shoulder girdle;*** lateral aspect ($^1/_2$).

The muscles of the neck are removed for the most part; the relations of the hypoglossal nerve, vagus nerve, and phrenic nerve to the arteries can be seen.)

medially and stretches above the upper border of the thyroid cartilage, under the thyrohyoid muscle, pierces the thyrohyoid membrane and brings blood to the muscles, the mucous membrane of the larynx, and to parts of the hyoid bone and epiglottis.

(d) The **cricothyroid branch of the superior thyroid artery** *(ramus cricothyroideus arteriae thyroideae superioris)* supplies the cricothyroid muscle with blood and forms an arched anastomosis with the contralateral branch.

2. The **lingual artery** *(arteria lingualis)* (Figs 621, 622) is thicker than the superior thyroid artery and arises slightly above it from the anterior wall of the external carotid artery. It ascends a little, passes above the greater horns of the hyoid bone and then

forward and medially. Along its course it is covered first by the posterior belly of the digastric muscle and the stylohyoid muscle, then passes under the hyoglossus muscle, lies deeply between it and the middle constrictor muscle of the pharynx *(musculus constrictor pharyngis medius)*, from where it reaches the inferior surface of the tongue and enters deep its muscles.

The lingual artery gives off the following branches.

(a) The **suprahyoid artery** *(ramus suprahyoideus arteriae lingualis)* runs along the upper border of the hyoid bone and forms an arched anastomosis with the contralateral artery; it supplies the hyoid bone and the adjoining soft tissues.

(b) The **dorsales linguae branches of the lingual artery** *(rami dorsales linguae arteriae lingualis)* are thin vessels which arise from the lingual artery under the hyoglossus muscle, ascend steeply to the posterior part of the dorsum of the tongue, supplying with blood its mucous membrane and tonsil. Their terminal branches run to the epiglottis and anastomose with the contralateral arteries.

(c) The **sublingual branch of the lingual artery** *(arteria sublingualis)* arises before the lingual artery enters the tongue, and passes forwards under the mylohyoid muscle lateral to the submandibular duct; it then approaches the sublingual gland, supplies the gland and the adjoining muscles with blood, and terminates in the mucous membrane of the floor of the cavity of the mouth and in the gums. Some small branches pierce the mylohyoid muscle and anastomose with the submental artery *(arteria submentalis)* which is a branch of the facial artery *(arteria facialis)*.

(d) The **profunda artery of the tongue** *(arteria profunda linguae)* is the thickest branch of the lingual artery and its continuation. It stretches upwards to enter the tongue between the genioglossus muscle and the inferior longitudinal muscle of the tongue *(musculus longitudinalis inferior)* and runs a tortuous course to the apex of the tongue.

Along its course the profunda artery gives off numerous small branches which supply the muscles of the tongue proper and its mucous membrane. The terminal branches of the artery reach the frenulum of the tongue.

3. The **facial artery** *(arteria facialis)* (Figs 618, 619) arises from the anterior surface of the external carotid artery slightly above the lingual artery, runs forwards and upwards and passes medial to the posterior belly of the digastric muscle and the stylohyoid muscle into the submaxillary triangle *(trigonum submandibulare)*. There it either lies next to the submandibular gland or penetrates it, then runs laterally curving round the lower border of the body of the mandible in front of the insertion of the masseter muscle. It turns upwards onto the side of the face and stretches towards the medial angle of the eye between the superficial and deep muscles of facial expression.

Along its course the facial artery gives off the following branches.

(a) The **ascending palatine artery** *(arteria palatina ascendens)* arises from the beginning of the facial artery and ascends on the lateral wall of the pharynx between the styloglossus and stylopharyngeus muscles which it supplies with blood. The small terminal branches of the artery ramify in the region of the pharyngeal opening of the pharyngotympanic tube *(ostium pharyngeum tubae auditivae)*, in the tonsils, and partly in the mucous membrane of the fauces, where it anastomoses with the ascending pharyngeal artery *(arteria pharyngea ascendens)*.

(b) The **tonsillar artery** *(ramus tonsillaris arteriae facialis)* ascends on the lateral surface of the pharynx, pierces the superior constrictor muscle of the pharynx *(musculus constrictor pharyngis superior)*, and terminates by numerous small branches in the tonsil. The artery gives off some small branches to the wall of the pharynx and the root of the tongue.

(c) Branches to the submandibular gland—the **glandular branches of the facial artery** *(rami glandulares arteriae facialis)* form a group of small vessels arising from the facial artery where it is adjacent to the submandibular gland.

(d) The **submental artery** *(arteria submentalis)* is quite a thick branch arising from the facial artery before it emerges from the submandibular fossa *(fovea submandibularis)* and passing forwards between the anterior belly of the digastric muscle and the mylohyoid muscle, which it supplies with blood. The submental artery anastomoses with the sublingual branch of the lingual artery *(arteria sublingualis)*, passes over the lower border of the mandible, runs to the front of the face, and supplies the skin and muscles of the chin and the lower lip.

(e) The **inferior** and **superior labial arteries** (*arteriae labiales inferior* et *superior*) arise: the first—slightly below the angle of the mouth, the second—at the level of the angle after which it passes into the orbicularis oris muscle near the border of the lips and the mucous membrane of the vestibule of the mouth. Both arteries supply with blood the skin, muscles, and mucous membrane of the oral fissure; they anastomose with the fellow arteries of the opposite side.

(f) The **angular artery** *(arteria angularis)* is the terminal branch of the facial artery. It ascends on the lateral surface of the nose sending small branches to the ala and bridge of the nose. Then the angular artery approaches the angle of the eye and anastomoses there with the dorsalis nasi artery which is a branch of the ophthalmic artery *(arteria ophthalmica)*.

The group of posterior branches. 1. The **sternomastoid branch** *(ramus sternocleidomastoideus)* (Fig. 616) usually arises from the occipital artery *(arteria occipitalis)* or from the external carotid artery at the level of, or slightly above, the origin of the facial artery, and enters the sternocleidomastoid muscle at the junction of the middle and upper thirds.

2. The **occipital artery** *(arteria occipitalis)* (Fig. 618) runs to the back and upwards. It is at first covered by the posterior belly of the digastric muscle and crosses the lateral wall of the internal carotid artery. Then it deviates to the back under the posterior belly of the digastric muscle and fits into the occipital groove *(sulcus arteriae occipitalis)* of the mastoid process. There the occipital artery again ascends between the posterior deep muscles of the head and emerges medial to the insertion of the sternocleidomastoid muscle; after that it pierces the insertion of the trapezius muscle to the superior nuchal line and passes under the epicranial aponeurosis *(galea aponeurotica)*, where it ramifies into the terminal branches.

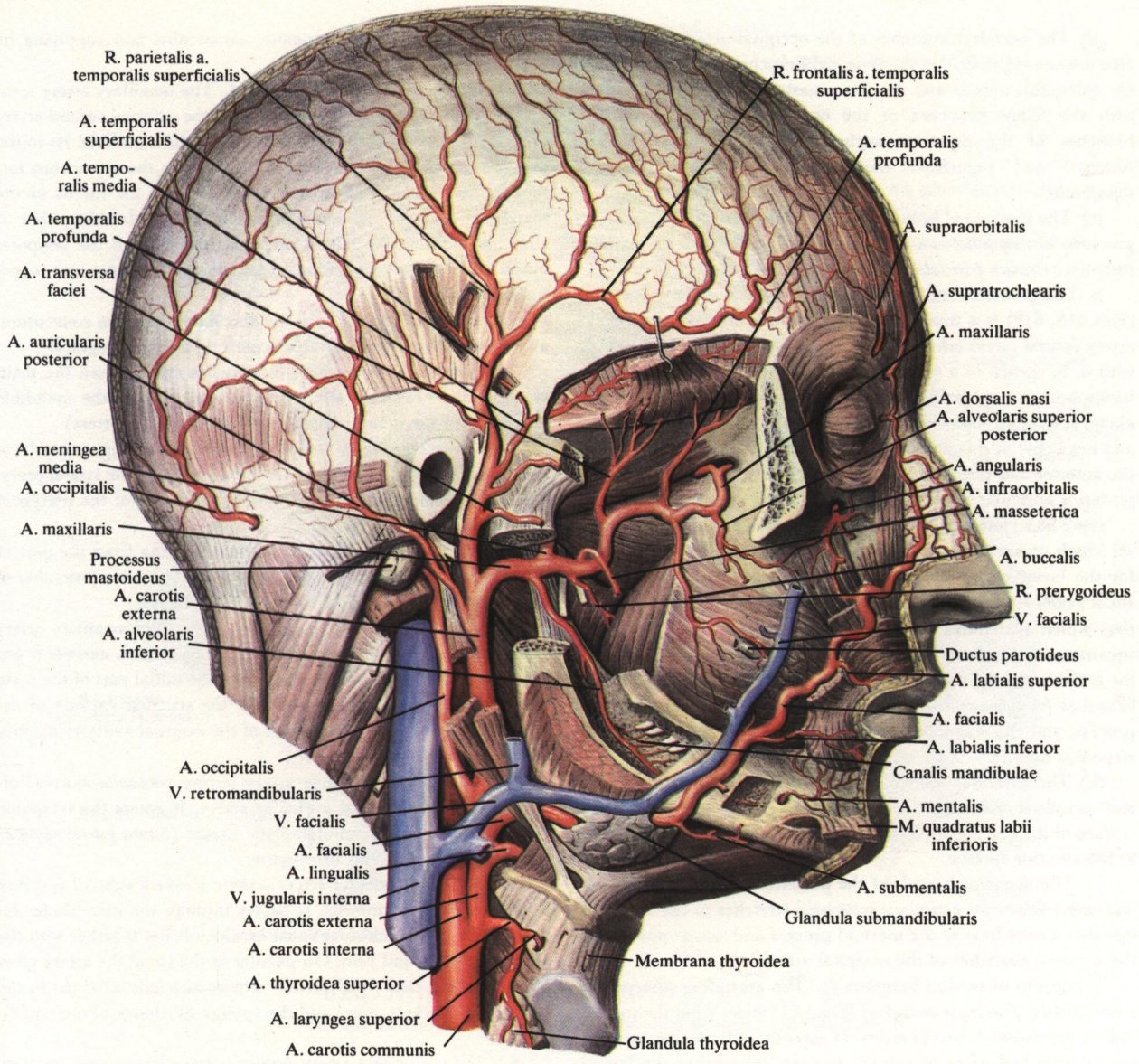

619. *Arteries of head;* from right side ($^1/_2$).

(The zygomatic bone, part of the mandible, and the auricle of the ear are removed.)

The following branches arise from the occipital artery.

(a) The muscular branches are the **sternomastoid branches of the occipital artery** *(rami sternocleidomastoidei arteriae occipitalis)* supplying the sternocleidomastoid muscle and the neighbouring muscles of the back of the head, sometimes as a common trunk called the **descending branch** *(ramus descendens)*.

(b) The **mastoid branch of the occipital artery** *(ramus mastoideus arteriae occipitalis)* is a small thin vessel running through the mastoid foramen to reach the dura mater.

(c) The **auricular branch of the occipital artery** *(ramus auricularis arteriae occipitalis)* stretches forwards and upwards and supplies the posterior surface of the concha of the auricle.

(d) The **occipital branches of the occipital artery** *(rami occipitales arteriae occipitalis)* are the terminal branches. They lie between the epicranius muscle and the skin, anastomose with one another, with the fellow branches of the opposite side, and with the branches of the posterior auricular artery *(arteria auricularis posterior)* and superficial temporal artery *(arteria temporalis superficialis)*.

(e) The **meningeal branch of the occipital artery** *(ramus meningeus arteriae occipitalis)* is a tiny vessel passing through the parietal foramen *(foramen parietale)* to the dura mater.

3. The **posterior auricular artery** *(arteria auricularis posterior)* (Figs 618, 619) is a small vessel arising from the external carotid artery *(arteria carotis externa)* above the occipital artery, or together with it, by means of a common trunk. The artery ascends slightly backwards and medially, and is at first covered by the parotid gland. It then ascends on the styloid process to the mastoid process and lies between this process and the auricle, where it divides into the anterior and posterior terminal branches. Along its course the posterior auricular artery gives off the following branches.

(a) The **stylomastoid artery** *(arteria stylomastoidea)* is a thin vessel which passes through the stylomastoid foramen into the canal for the facial nerve. Before entering the canal it gives rise to a small vessel—the **posterior tympanic artery** *(arteria tympanica posterior)* which penetrates into the tympanic cavity by way of the squamotympanic fissure *(fissura petrotympanica)*. In the canal for the facial nerve the stylomastoid artery gives rise to small **mastoid branches** *(rami mastoidei)*, running to the air cells of the mastoid process, and the **stapedial branch** *(ramus stapedius)* supplying the stapedius muscle.

(b) The **auricular branch of the posterior auricular artery** *(ramus auricularis arteriae auricularis posterioris)* passes on the posterior surface of the concha of the auricle and pierces it to send branches to the anterior surface.

(c) The **occipital branch of the posterior auricular artery** *(ramus occipitalis arteriae auricularis posterioris)* stretches to the back and upwards on the base of the mastoid process and anastomoses with the terminal branches of the occipital artery.

The group of medial branches. 1. The ascending pharyngeal artery *(arteria pharyngea ascendens)* (Fig. 621) arises from the medial wall of the external carotid artery. It ascends and, passing between the internal and external carotid arteries, approaches the lateral wall of the pharynx and gives off the following branches.

(a) The **pharyngeal branches of ascending pharyngeal artery** *(rami pharyngei arteriae pharyngeae ascendentis)*, two or three in number, stretch on the posterior wall of the pharynx and supply its posterior part and the tonsil to the base of the skull as well as part of the soft palate and partly the pharyngotympanic tube.

(b) The **meningeal branch of the ascending pharyngeal artery** *(arteria meningea posterior)* ascends along the course of the internal carotid artery *(arteria carotis interna)* or through the jugular foramen; it then enters the cavity of the skull and ramifies in the dura mater.

(c) The **inferior tympanic artery** *(arteria tympanica inferior)* is a very thin vessel penetrating into the tympanic cavity through the inferior aperture of the tympanic canaliculus and supplying its mucous membrane.

The group of terminal branches. I. The **maxillary artery** *(arteria maxillaris)* (Figs 619–621) arises from the external carotid artery at a right angle at the level of the neck of the mandible. Its initial part is covered by the parotid gland, and then the artery runs tortuously and horizontally to the front between the ramus of the mandible and the sphenomandibular ligament. After that it stretches between the lateral pterygoid muscle and the temporal muscle to the pterygopalatine fossa, and divides there into terminal branches.

The branches arising from the maxillary artery are conventionally classified into three groups according to the topography.

The first group is formed of branches arising from the main trunk of the maxillary artery near to the neck of the mandible (branches of the mandibular part of the maxillary artery).

The second group is composed of branches originating from the segment of the maxillary artery lying between the lateral pterygoid muscle and the temporal muscle (branches of the pterygoid part of the maxillary artery).

The third group consists of branches arising from the part of the maxillary artery lying in the pterygopalatine fossa (branches of the pterygopalatine part of the maxillary artery).

The branches of the mandibular part of the maxillary artery are as follows. 1. The **deep auricular artery** *(arteria auricularis profunda)* is a small vessel originating from the initial part of the main trunk; it runs upwards and supplies the articular capsule of the mandibular joint, the inferior wall of the external auditory meatus, and the tympanic membrane.

2. The **anterior tympanic artery** *(arteria tympanica anterior)* often arises from the deep auricular artery. It enters the tympanic cavity through the squamotympanic fissure *(fissura petrotympanica)* and supplies its mucous membrane.

3. The **inferior dental artery** *(arteria alveolaris inferior)* is rather large and runs downwards. It passes through the mandibular foramen into the mandibular canal in which it lies together with the attending nerve and vein. On passing in the canal the artery gives off **dental branches** *(rami dentales arteriae alveolaris inferioris)* to the teeth, tooth sockets, gum, and the spongy substance of the mandible.

(a) The **mylohyoid artery** *(ramus mylohyoideus arteriae alveolaris inferioris)* arises from the inferior dental artery before it enters the mandibular canal. It lies in the mylohyoid groove *(sulcus mylohyoideus)* and supplies the mylohyoid muscle and the anterior belly of the digastric muscle.

(b) The **mental artery** *(arteria mentalis)* is a continuation of the inferior dental artery; it emerges from the mental foramen on the face, ramifies, and supplies the region of the chin and lower lip; it anastomoses with the branches of the inferior labial artery *(arteria labialis inferior)* and submental artery *(arteria submentalis)*.

The following vessels are the branches of the pterygoid part of the maxillary artery. 1. The **middle meningeal artery** *(arteria meningea media)* (Fig. 616) is the largest branch of the maxillary artery. It ascends to pass through the foramen spinosum into the cavity of

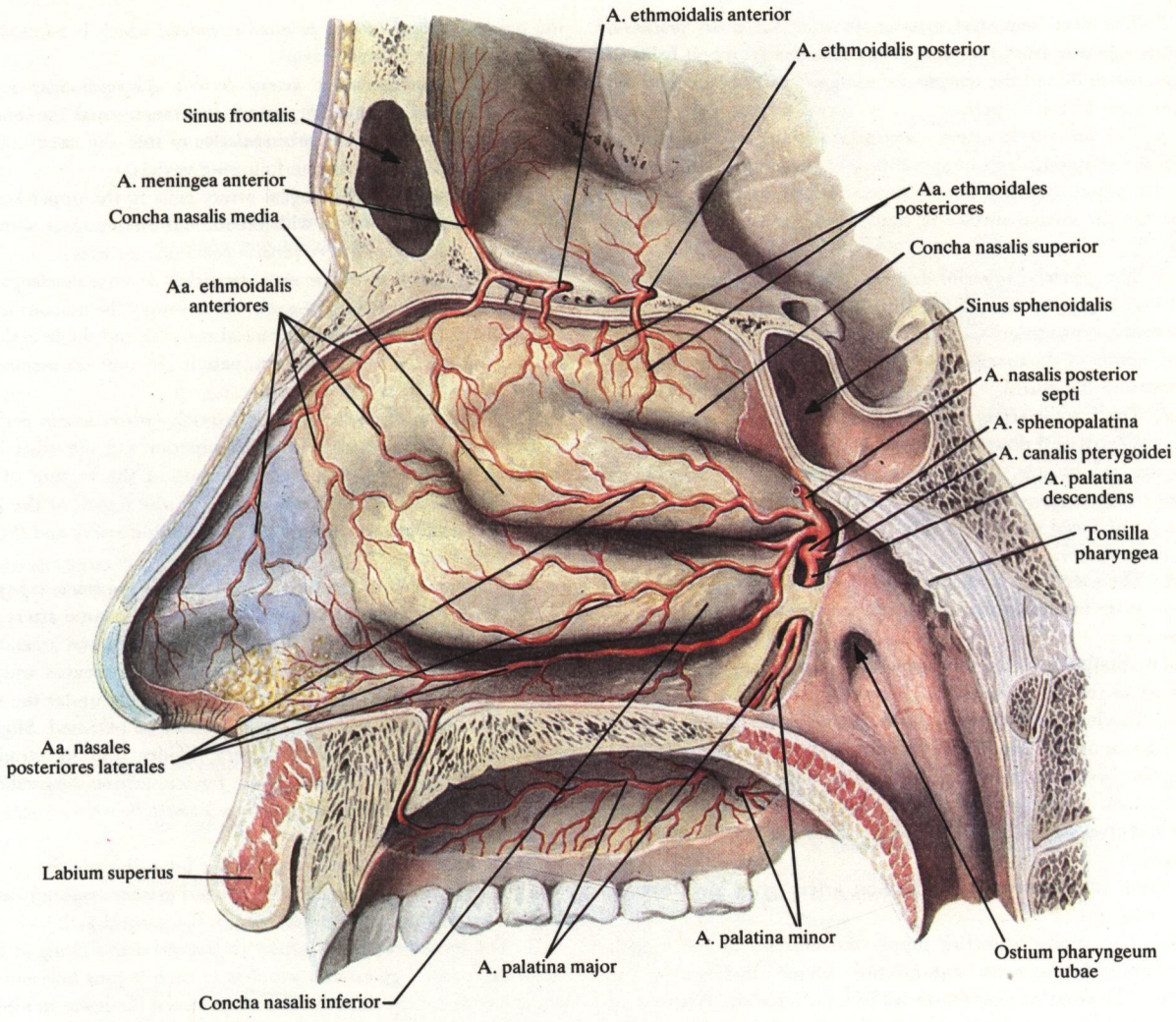

620. *Arteries of walls of cavity of nose* ($^{10}/_{9}$).

(The right lateral wall of the cavity of the nose as seen from the inner surface.)

the skull. There it divides into the **frontal branch** *(ramus frontalis arteriae meningeae mediae)* and the **parietal branch** *(ramus parietalis arteriae meningeae mediae)* which stretch on the external surface of the dura mater in the arterial sulci of the cranial bones. They supply the sulci as well as the temporal, frontal, and parietal areas of the dura mater.

The middle meningeal artery gives off the following branches along its course.

(a) The **accessory meningeal artery** *(ramus meningeus accessorius arteriae maxillaris)* arises from the extracranial part of the main trunk and supplies the pterygoid muscles, the pharyngotympanic tube, and the muscles of the palate. On entering the cavity of the skull through the foramen ovale it supplies the trigeminal ganglion *(ganglion trigeminale)*.

(b) The **superior tympanic artery** *(arteria tympanica superior)* is a thin vessel. It passes through the hiatus for the lesser superficial petrosal nerve *(hiatus canalis nervi petrosi minoris)* into the tympanic cavity whose mucous membrane it supplies.

(c) The **superficial petrosal branch** *(ramus petrosus arteriae meningeae mediae)* arises above the foramen spinosum, stretches laterally and to the back, and enters the hiatus for the greater superficial petrosal nerve *(hiatus canalis nervi petrosi majoris)* in which it anastomoses with the stylomastoid artery *(arteria stylomastoidea)* (a branch of the posterior auricular artery).

2. The **deep temporal arteries** *(arteriae temporales profundae)* stretch upwards from the main trunk into the temporal fossa between the skull and the temporal muscle and supply the deep and lower parts of this muscle.

3. The **masseteric artery** *(arteria masseterica)* arises sometimes from the posterior deep temporal artery, passes through the mandibular notch onto the lateral surface of the mandible, and approaches the medial surface of the masseter muscle which it supplies.

4. The **posterior superior dental artery** *(arteria alveolaris superior posterior)* begins by one or two-three branches near the maxillary tuberosity, runs upwards, enters the dental canals through the dental foramina of the maxilla, and reaches the roots of the maxillary molars and the gums.

5. The **buccal artery** *(arteria buccalis)* is a small vessel which runs forwards and downwards, lies on the buccinator muscle, and supplies the muscle, the mucous membrane of the mouth and gums in the region of the upper teeth, and some of the adjacent muscles of facial expression. The buccal artery anastomoses with the facial artery.

6. The **pterygoid branches** *(rami pterygoidei arteriae maxillaris)*, two or three in number, stretch to the lateral and medial pterygoid muscles.

The branches of the pterygopalatine part of the maxillary artery are as follows.

1. The **infra-orbital artery** *(arteria infraorbitalis)* passes through the inferior orbital fissure into the orbit and fits into the infra-orbital groove *(sulcus infraorbitalis)*. It then lies in the infra-orbital canal from which it emerges through the infra-orbital foramen on the face and gives off terminal branches to the tissues of the infra-orbital region.

Along its course the infra-orbital artery gives rise to some branches.

(a) The **ocular branches** supply the muscles of the eyeball, namely the inferior rectus and inferior oblique muscles.

(b) The **anterior dental arteries** *(arteriae alveolares superiores anteriores)* stretch in canals in the lateral wall of the maxillary sinus, join the branches of the superior dental artery *(arteria alveolaris superior posterior)*, and supply the maxillary teeth, the gum, and the mucous membrane of the maxillary sinus.

2. The **descending palatine artery** *(arteria palatina descendens)* first gives off the **artery of the pterygoid canal** *(arteria canalis pterygoidei)* passing in the canal to the pharyngotympanic tube, after which it descends, passes in the greater palatine canal, and divides into the **lesser palatine arteries** *(arteriae palatinae minores)* and the **greater palatine artery** *(arteria palatina major)*. The lesser palatine arteries pass through the lesser palatine foramina and supply the tissues of the soft palate and the tonsil. The greater palatine artery emerges from the greater palatine foramen, stretches in the palatine groove *(sulcus palatinus)* of the hard palate, runs forward to supply its mucous membrane, glands, and gum; then it stretches to the front, ascends in the incisive canal and anastomoses with the septal posterior nasal branch of the sphenopalatine artery *(arteria nasalis posterior septi)*. Some branches anastomose with the ascending palatine artery *(arteria palatina ascendens)* which is a branch of the facial artery *(arteria facialis)*.

3. The **sphenopalatine artery** *(arteria sphenopalatina)* is the terminal vessel of the maxillary artery. It passes through the sphenopalatine foramen *(foramen sphenopalatinum)* into the cavity of the nose and ramifies to form the following vessels.

(a) The **supreme pharyngeal artery** runs to the upper border of the pharynx, supplies it with blood, and anastomoses with the ascending pharyngeal artery *(arteria pharyngea ascendens)*.

(b) The **lateral posterior nasal branches** *(arteriae nasales posteriores laterales)* are quite large vessels which supply the mucous membrane of the middle and inferior nasal conchae and the lateral wall of the cavity of the nose, and terminate in the mucous membrane of the frontal and maxillary sinuses.

(c) The **septal posterior nasal branch** *(arteria nasalis posterior septi)* divides into two branches, one superior and the other inferior, and supplies the mucous membrane of the septum of the nose. The artery stretches forwards and in the region of the incisive canal anastomoses with the greater palatine artery and the superior labial artery.

II. The **superficial temporal artery** *(arteria temporalis superficialis)* is the second terminal branch of the external carotid artery and is its continuation. It arises at the neck of the mandible, ascends in the parotid gland between the external auditory meatus and the head of the mandible, and then runs superficially under the skin and under the zygomatic arch, where it can be palpated. Slightly above the zygomatic arch the artery divides into its terminal branches: the **anterior branch** *(ramus frontalis arteriae temporalis superficialis)* and the **parietal branch** *(ramus parietalis arteriae temporalis superficialis)*.

Along its course the artery sends the following vessels.

1. The **parotid branches** *(rami parotidei arteriae temporalis superficialis)*, two or three in number, supply the parotid gland.

2. The **transverse facial artery** *(arteria transversa faciei)* at first lies in the parotid gland and supplies it, then it runs horizontally on the surface of the masseter muscle between the lower border of the zygomatic arch and the parotid duct, where it gives off branches to the muscles of facial expression and anastomoses with the branches of the facial artery.

3. The **auricular branches** *(rami auriculares anteriores arteriae temporalis superficialis)*, two or three in number, run to the anterior surface of the concha of the auricle and supply its skin, cartilage, and muscles.

4. The **middle temporal artery** *(arteria temporalis media)* stretches upwards, pierces (from the surface to the depth) the temporal fascia above the zygomatic arch, and enters the temporal muscle to supply it.

5. The **zygomatic branch of the superficial temporal artery** *(arteria zygomaticoorbitalis)* stretches above the zygomatic arch forwards and upwards to the orbicularis oculi muscle. Along its course it supplies some of the muscles of facial expression and anastomoses with the transverse facial artery, the anterior branch and the lacrimal artery (a branch of the ophthalmic artery).

6. The **anterior branch** *(ramus frontalis arteriae temporalis super-*

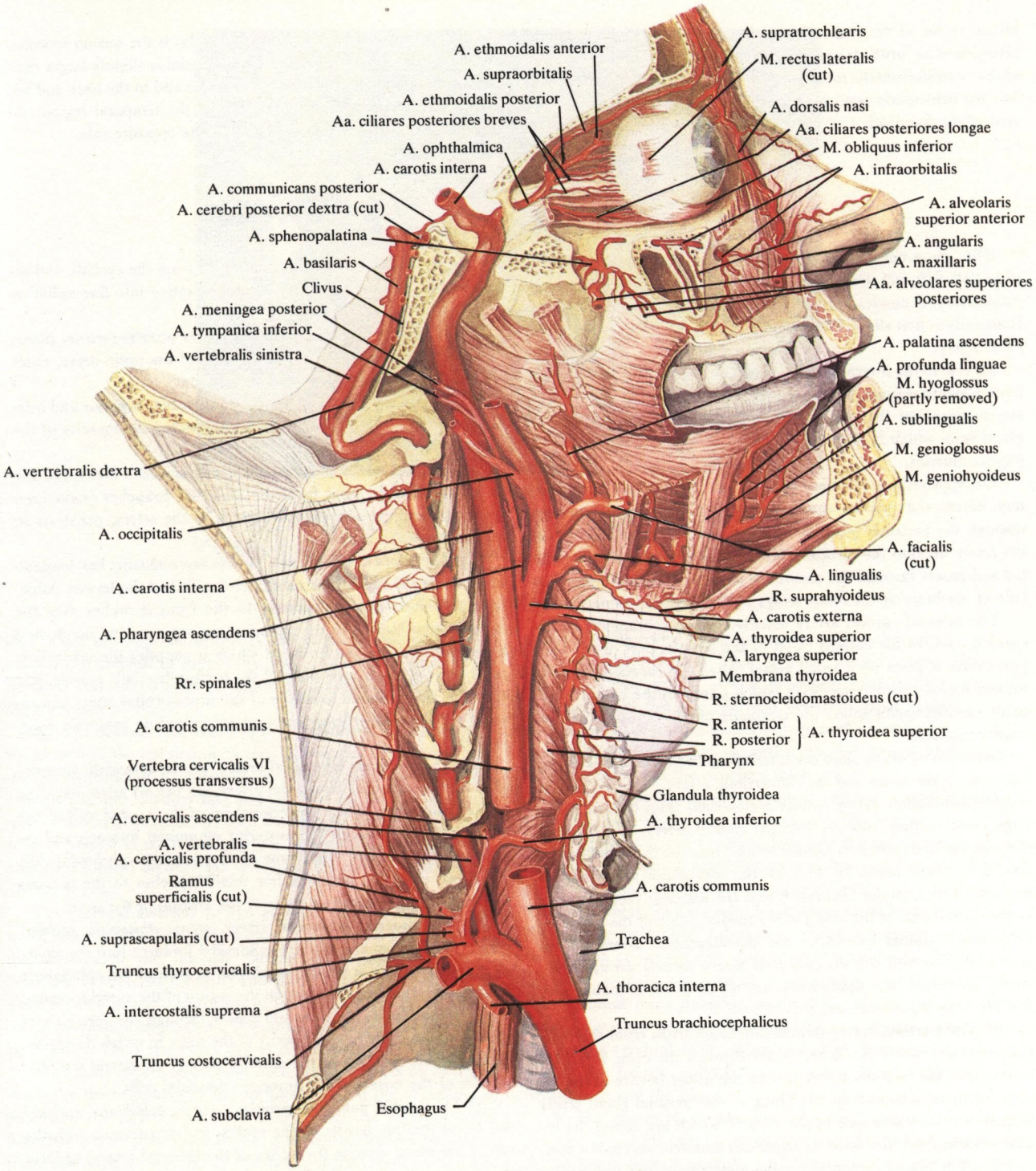

621. *Arteries of head and neck;* from right side ($^1/_2$).

(Most of the muscles are removed; the mandible, maxilla, and base of the skull are removed by sagittal section.)

ficialis) is one of the terminal branches of the superficial temporal artery. It runs forwards and upwards and supplies the frontal belly of the occipitofrontalis muscle *(venter frontalis musculus occipitofrontalis)*, the orbicularis oculi muscle, the galea aponeurotica, and the skin of the forehead.

7. The **parietal branch** *(ramus parietalis)* is the second terminal branch of the superficial temporal artery and is slightly larger than the anterior branch. It is directed upwards and to the back and lies under the fascia. It supplies the skin of the temporal region and anastomoses with the fellow branch of the opposite side.

THE INTERNAL CAROTID ARTERY

The **internal carotid artery** *(arteria carotis interna)* (Figs 616–619, 621, 623, 624) is a continuation of the common carotid artery. A cervical and an intracranial part are distinguished. It ascends at first slightly lateral and to the back of the external carotid artery.

Lateral to the internal carotid artery is the internal jugular vein *(vena jugularis interna)*. Along its course to the base of the skull the artery passes on the wall of the pharynx medial to the parotid gland from which it is separated by the stylohyoid and stylopharyngeus muscles.

On approaching the base of the skull the internal carotid artery enters the carotid canal, follows its bends, and emerges through the foramen lacerum into the cavity of the skull. There the artery fits into the carotid groove *(sulcus caroticus ossis sphenoidalis)* and passes through the cavernous sinus to reach the lower surface of the brain at the lesser wings of the sphenoid bone.

The internal carotid artery usually forms no branches in the cervical part. In the carotid canal of the petrous part of the temporal bone it gives off a small vessel called the **caroticotympanic branch** *(ramus caroticotympanicus)*, which passes in the caroticotympanic canaliculi and enters the tympanic cavity to supply its mucous membrane.

In the cavity of the skull the internal carotid artery gives rise to branches to the brain and the ophthalmic artery.

The **ophthalmic artery** *(arteria ophthalmica)* (Figs 621, 623) is a large vessel arising from the internal carotid artery. It is directed through the optic foramen *(canalis opticus)* into the orbit and lies lateral to the optic nerve. In the orbit the ophthalmic artery crosses the optic nerve, passes between it and the superior rectus muscle to the medial wall of the orbit; at the medial angle of the eye it divides into terminal branches—the **supratrochlear artery** *(arteria supratrochlearis)* and the **dorsalis nasi artery** *(arteria dorsalis nasi)*. Along its course the ophthalmic artery gives off branches (see *Vol. III, The Organ of Vision*).

(a) The **lacrimal artery** *(arteria lacrimalis)* arises from the ophthalmic artery where the latter passes through the optic foramen. In the orbit the lacrimal artery lies on the upper border of the lateral rectus muscle, and on stretching to the lacrimal gland sends branches to the lower and upper eyelids, which are called the **lateral palpebral arteries** *(arteriae palpebrales laterales)*, and to the conjunctiva. The lateral palpebral arteries anastomose with the **medial palpebral arteries** *(arteriae palpebrales mediales)* to form the **superior** and **inferior palpebral arches** (*arcus palpebrales superior* et *inferior*).

(b) The **central artery of the retina** *(arteria centralis retinae)* enters the optic nerve at a distance of 1 cm from the eyeball, and after reaching the eyeball breaks up in the retina into fine radiating branches.

(c) The **short** and **long posterior ciliary arteries** (*arteriae ciliares posteriores breves* et *longi*) run at the side of the optic nerve, enter the eyeball, and stretch to the vascular coat.

(d) The **muscular branches,** two in number, superior and inferior, break up into smaller branches supplying the muscles of the eyeball.

(e) The **anterior ciliary arteries** *(arteriae ciliares anteriores)*, five or six in number, arise from the muscular branches (sometimes from the lacrimal artery); they stretch to the sclera, penetrate it, and terminate in the iris.

(f) The **supra-orbital artery** *(arteria supraorbitalis)* lies immediately under the roof of the orbit, between it and the levator palpebrae superioris muscle; running to the front it arches over the supra-orbital margin in the region of the supra-orbital notch, and passes upwards on the forehead where it supplies the orbicularis oculi muscle, the frontal belly of the occipitofrontalis muscle, and the skin. The terminal branches of the supra-orbital artery anastomose with the superficial temporal artery *(arteria temporalis superficialis)*.

(g) The **posterior ethmoidal artery** *(arteria ethmoidalis posterior)* (just like the anterior ethmoidal artery, see below) arises from the ophthalmic artery in the posterior third of the medial wall of the orbit. It passes through the posterior ethmoidal foramen and ramifies in the mucous membrane of the posterior ethmoidal cells giving off along its course a few small branches to the mucous membrane of the posterior parts of the septum of the nose.

(h) The **anterior ethmoidal artery** *(arteria ethmoidalis anterior)* penetrates through the anterior ethmoidal foramen into the cavity of the skull and gives off the **meningeal branch of the ophthalmic artery** *(arteria meningea anterior)* in the region of the anterior cranial fossa. After that it descends and passes through the foramina of the cribriform plate into the cavity of the nose, in which it supplies the mucous membrane of the anterior part of the lateral wall and septum of the nose and the anterior ethmoidal cells.

(i) The **medial palpebral arteries** *(arteriae palpebrales mediales)* run along the free border of the eyelids and anastomose with the lateral palpebral arteries (branches of the lacrimal artery) to form the vascular superior and inferior palpebral arches (*arcus palpebrales superior* et *inferior*).

(j) The **supratrochlear artery** *(arteria supratrochlearis)* is one of the terminal branches of the ophthalmic artery and stretches me-

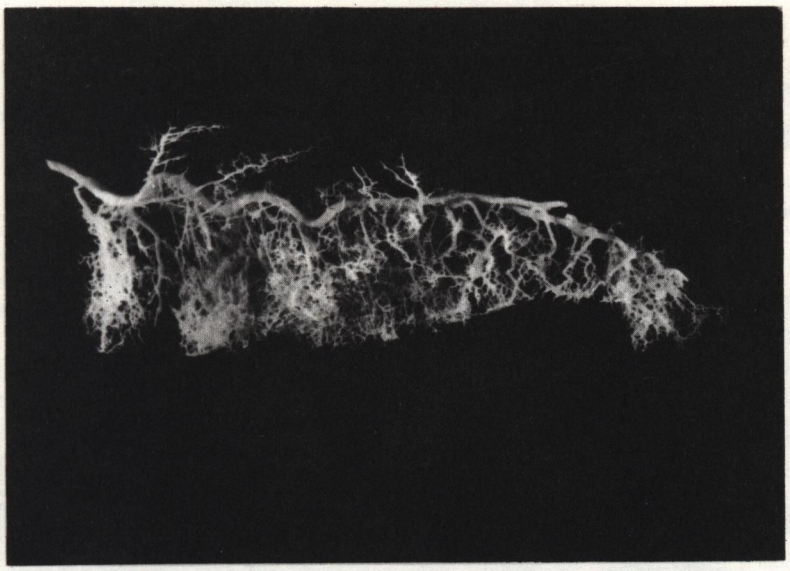

622. *Right lingual artery* (specimen prepared by Ya. Sinelnikov). (Photograph of a corrosion preparation.)

dial to the supra-orbital artery. It curves round the infra-orbital margin and ascends to supply the skin of the medial parts of the forehead and the muscles. Its branches anastomose with those of the contralateral artery.

(k) The **dorsalis nasi artery** *(arteria dorsalis nasi)* is also a terminal branch of the ophthalmic artery. It stretches to the front over the medial palpebral ligament *(ligamentum palpebrale mediale)*, sends a branch to the lacrimal sac, and emerges on the bridge of the nose. There it communicates with the angular artery *(arteria angularis)* (a branch of the facial artery) as the result of which an anastomosis is formed between the systems of the internal and external carotid arteries.

The cerebral arteries. 1. The **anterior cerebral artery** *(arteria cerebri anterior)* (Figs 624, 801) is quite a large vessel which arises at the division of the internal carotid artery into its terminal branches. It stretches forwards and medially over the optic nerve. Then it turns upwards and runs in the longitudinal fissure of the cerebrum *(fissura longitudinalis cerebri)* on the medial surface of the hemisphere. There the artery curves round the genu of the corpus callosum *(genu corporis callosi)* and stretches to the back on its upper surface to the beginning of the occipital lobe. At the beginning of its course the anterior cerebral artery gives rise to some small branches which pass through the anterior perforated substance *(substantia perforata anterior)* to the nuclei of the inferior surface of the cerebral hemisphere. On the level of the optic chiasma *(chiasma opticum)* the anterior cerebral artery is connected with the contralateral artery by means of the **anterior communicating artery** *(arteria communicans anterior)*. Along its course the anterior cerebral artery sends **cortical branches** *(rami corticales arteriae cerebri anterioris)* which give rise to the **orbital branches** *(rami orbitales)*, **frontal branches** *(rami frontales)*, **parietal branches** *(rami parietales)*, and **central branches** *(rami centrales)* supplying the cortex of the medial surface of the frontal and parietal lobes, the corpus callosum, the olfactory bulb, and the olfactory tract.

2. The **middle cerebral artery** *(arteria cerebralis media)* (Figs 624, 677) is the largest branch and the continuation of the internal carotid artery. It enters deep into the lateral sulcus of the cerebrum, stretches at first laterally and then upwards and slightly to the back, and emerges on the superolateral surface of the cerebral hemisphere. In the beginning it sends small branches through the anterior perforated substance *(substantia perforata anterior)* to the ganglia of the inferior surface of the cerebrum. Through its branches, namely, the **cortical** *(rami corticales)*, **orbital** *(rami orbitales)*, **frontal** *(rami frontales)*, **parietal** *(rami parietales)*, **temporal** *(rami temporales)*, **central** *(rami centrales)*, and **striate** *(rami striati)*, the middle cerebral artery supplies part of the superolateral surface of the frontal, parietal, and temporal lobes of the cerebral hemisphere and the insula.

3. The **posterior communicating artery** *(arteria communicans posterior)* (Fig. 624) arises from the internal carotid artery, passes to the back and slightly medially, and approaches the posterior cerebral artery *(arteria cerebri posterior)* which is a branch of the basilar artery *(arteria basilaris)*.

The posterior communicating arteries of both sides contribute

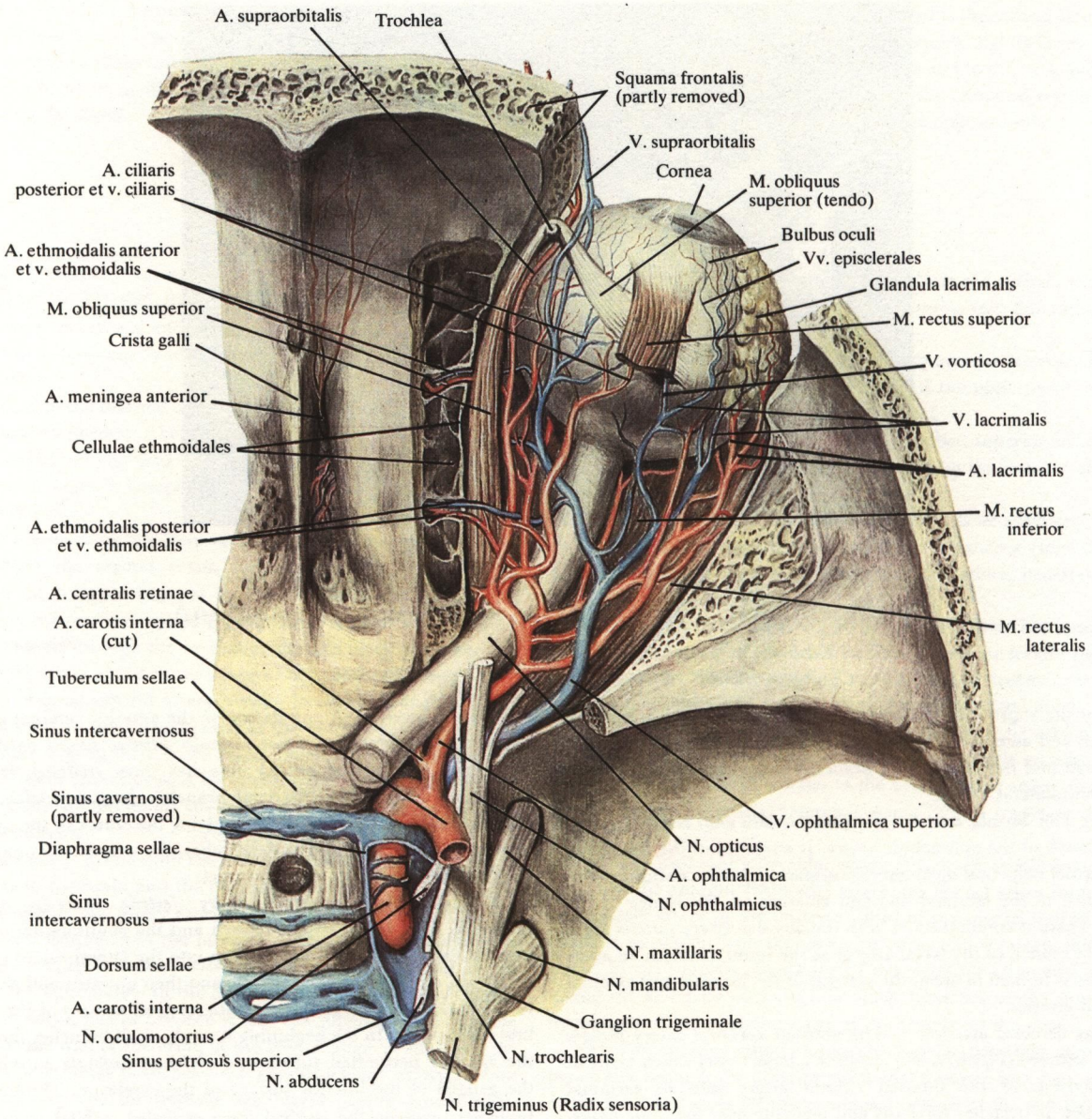

623. *Arteries and veins of right orbit;* superior aspect ($^4/_3$).

(The superolateral wall and fatty areolar tissue of the cavity of the orbit are removed.)

to the formation of the **circulus arteriosus cerebri**.

4. The **choroid artery** *(arteria chorioidea anterior)* (Figs 624, 750, 757) arises from the posterior surface of the internal carotid artery, runs laterally and backwards along the cerebral peduncle, and approaches the anteroinferior parts of the temporal lobe. There it enters the brain matter, and gives rise to branches in the wall of the inferior horn of the lateral ventricle; these are components of the choroid plexus of the lateral ventricle *(plexus choroideus ventriculi lateralis)* (see *Vol. III, The Lateral Ventricles*).

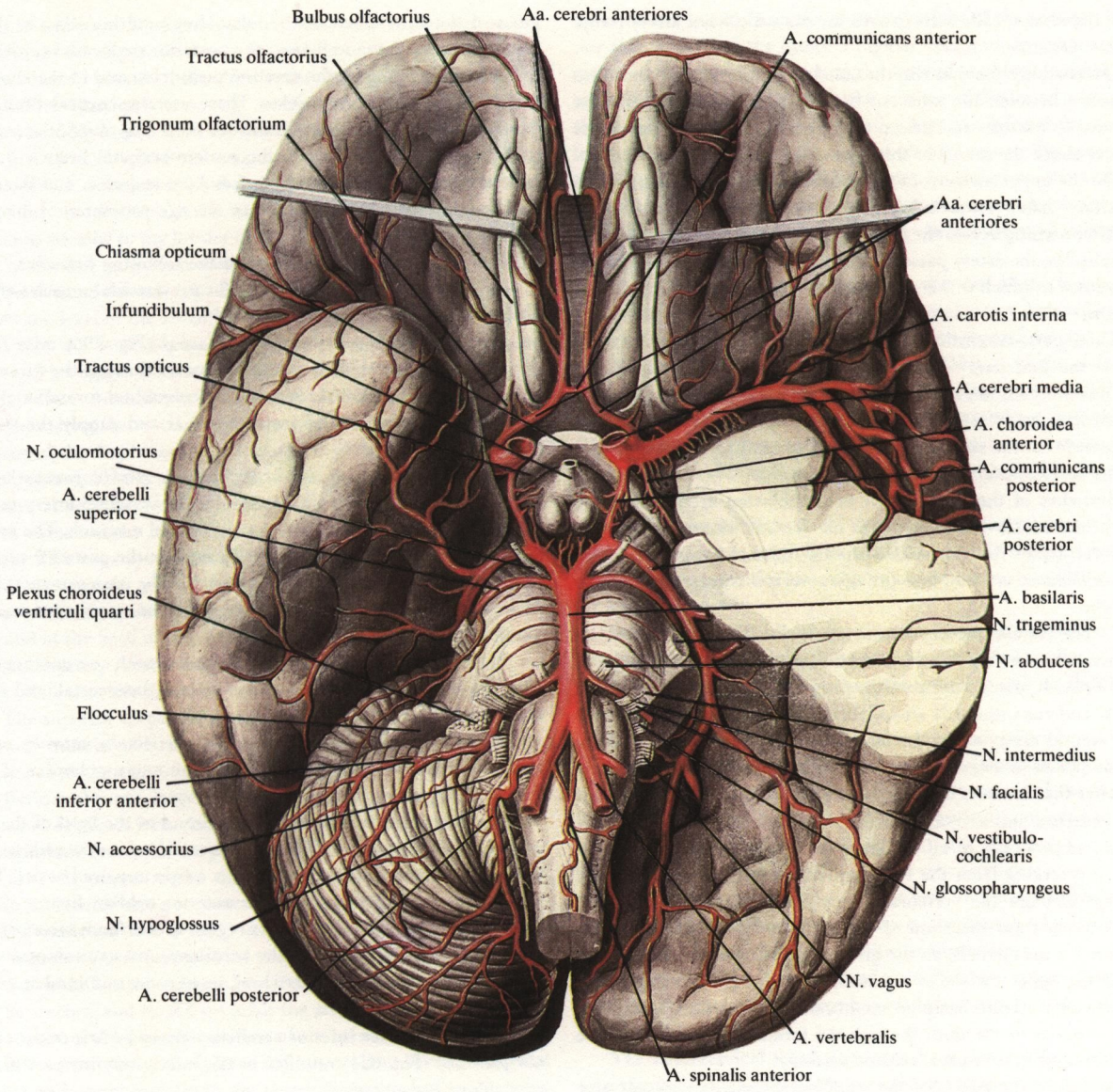

624. *Cerebral arteries (arteriae cerebri);* inferior aspect ($^5/_6$).

(The left cerebellar hemisphere and part of the left temporal lobe are removed.)

THE SUBCLAVIAN ARTERY

The **subclavian artery** *(arteria subclavia)* (Figs 615-618, 625-627) is a paired vessel originating in the anterior mediastinum. The right artery arises from the innominate artery *(truncus brachiocephalicus)*, the left, directly from the arch of the aorta. As a result the left subclavian artery is longer than the right; its intrathoracic part lies behind the left innominate vein *(vena brachiocephalica sinistra)*.

The subclavian artery stretches upwards and laterally to the inlet of the thorax *(apertura thoracis superior)* and arches across the dome of the pleura and the apex of the lung, on which it leaves a

small depression called the groove for the subclavian artery *(sulcus arteriae subclaviae)*.

On reaching the first rib, the subclavian artery penetrates into the space between the adjacent borders of the scalenus anterior and medius muscles and lies on the first rib. The brachial plexus is located above the artery in this space.

On the upper surface of the first rib is a groove for the subclavian artery *(sulcus arteriae subclaviae)*.

After arching across the first rib in the space between the scalenus muscles, the artery passes under the clavicle and enters the axillary fossa in which it is continuous with the axillary artery *(arteria axillaris)*.

Three parts are distinguished topographically in the subclavian artery: the first part—from its origin to the space between the scalenus muscles, the second part—in the space between the scalenus muscles, and the third part—from the space between the scalenus muscles to the superior aperture of the axillary cavity *(apertura superior cavi axillaris)*.

Branches of the first part of the subclavian artery. The first part of the subclavian artery gives off the following branches: the vertebral artery *(arteria vertebralis)*, the internal mammary artery *(arteria thoracica interna)*, and the thyrocervical trunk *(truncus thyrocervicalis)*.

1. The **vertebral artery** *(arteria vertebralis)* (Figs 616, 621) arises immediately after the subclavian artery emerges from the cavity of the thorax. It arises from the superomedial wall of the subclavian artery, and runs upwards and slightly backwards behind the common carotid artery along the lateral border of the longus cervicis muscle *(musculus longus colli)* in the scalenovertebral triangle.

After that it enters the foramen transversarium of the sixth cervical vertebra and ascends vertically through the openings in the transverse processes of all the other cervical vertebrae.

On emerging from the foramen transversarium of the second cervical vertebra the vertebral artery turns laterally, approaches the foramen transversarium of the atlas, and ascends through it. Further it runs medially in the groove for it *(sulcus arteriae vertebralis)* on the upper surface of the atlas, turns upwards, and, piercing the posterior atlanto-occipital membrane and the dura mater, enters the cavity of the skull through the foramen magnum into the subarachnoid space *(cavum subarachnoideale)*.

Passing in the cavity of the skull on the clivus upwards and slightly forwards, the left and right vertebral arteries converge on the surface of the medulla oblongata, and unite at the posterior border of the pons to form an unpaired vessel—the **basilar artery** *(arteria basilaris)*. The last-named, continuing its course on the clivus, lies in the basilar sulcus *(sulcus basilaris)* on the inferior surface of the pons and divides at its anterior border into two (right and left) posterior cerebral arteries.

The **posterior cerebral arteries** *(arteriae cerebri posteriores)* (Fig. 624) first pass laterally above the tentorium cerebelli which separates them from the superior cerebellar arteries lying below. Then they turn back and upwards, arch across the lateral periphery of the cerebral peduncles, and ramify on the basal and partly on the superolateral surface of the occipital and temporal lobes of the hemispheres. After that they send branches to these parts of the brain, as well as to the posterior perforated substance to the cerebral ganglia, the cerebral peduncles, and to the choroid plexus of the lateral ventricles. These are the **cortical branches** *(rami corticales)*, the **temporal branches** *(rami temporales)*, the **occipital branches** *(rami occipitales)*, the **parieto-occipital branch** *(ramus parietooccipitalis)*, the **central branches** *(rami centrales)*, and the **choroid branch** (*ramus choroideus* s. *rami choroidei posteriores*) of the posterior cerebral artery.

The vertebral artery gives rise to the following branches.

(a) The **muscular branches** to the prevertebral muscles of the neck.

(b) The **spinal branches** *(rami spinales)* (Fig. 795) arise from the part of the vertebral artery which passes through the foramina transversaria. They run through the intervertebral foramina of the cervical vertebrae into the vertebral canal and supply the spinal cord and its meninges.

(c) The **posterior spinal artery** *(arteria spinalis posterior)* is a paired vessel arising from both sides of the vertebral artery in the cavity of the skull, slightly above the foramen magnum. The artery descends into the vertebral canal and runs on the posterior surface of the spinal cord along the line of entry of the posterior roots into it, reaches the cauda equina, and supplies the spinal cord and its meninges.

The posterior spinal arteries anastomose with one another and with the spinal branches from the vertebral, intercostal, and lumbar arteries.

(d) The **anterior spinal artery** *(arteria spinalis anterior)* originates from the vertebral artery above the anterior border of the foramen magnum.

The anterior spinal artery descends and at the level of the decussation of the pyramids *(decussatio pyramidum)* unites with its fellow of the contralateral side to form a single unpaired vessel. This vessel stretches downwards in the anterior median fissure of the spinal cord and terminates in the region of the filum terminale; it supplies the spinal cord and the meninges and anastomoses with the spinal branches of the vertebral, intercostal, and lumbar arteries.

(e) The **posterior inferior cerebellar artery** *(arteria cerebelli inferior posterior)* (Fig. 624) ramifies in the inferoposterior part of the cerebellar hemispheres.

(f) The **anterior inferior cerebellar artery** *(arteria cerebelli inferior anterior)* is the last branch of the vertebral artery; it may also arise from the basilar artery. It supplies the anteroinferior part of the cerebellum.

The basilar artery gives rise to the following branches.

(a) The **internal auditory artery** *(arteria labyrinthi)* extends through the porus acusticus internus and the internal auditory meatus *(meatus acusticus internus)* together with the auditory nerve *(nervus vestibulocochlearis)* to the internal ear.

(b) The **pontine branches** *(rami ad pontem arteriae basilaris)* enter the brain matter.

(c) The **superior cerebellar artery** *(arteria cerebelli superior)* arises from the basilar artery at the anterior border of the pons, ex-

tends laterally and backwards around the cerebral peduncles, and ramifies in the region of the upper surface of the cerebellum and in the choroid plexus of the third ventricle.

2. The **internal mammary artery** *(arteria thoracica interna)* (Figs 615, 648) begins from the lower surface of the subclavian artery just at the level of the origin of the vertebral artery *(arteria vertebralis)*; it descends behind the subclavian vein, enters the cavity of the thorax through the inlet *(apertura thoracis superior)*, and descends parallel to the border of the sternum on the posterior surface of the first to seventh costal cartilages, being covered there by the transversus thoracis muscle and the parietal pleura.

At the level of the seventh rib the internal mammary artery divides into the musculophrenic artery *(arteria musculophrenica)* and the superior epigastric artery *(arteria epigastrica superior)*.

(a) The **musculophrenic artery** *(arteria musculophrenica)* stretches along the costal arch on the line of attachment of the costal part of the diaphragm to the thorax. It gives off branches to the diaphragm and the muscles of the abdomen, as well as the anterior intercostal arteries *(rami intercostales anteriores)*, five in number, which stretch to the lower intercostal spaces.

(b) The **superior epigastric artery** *(arteria epigastrica superior)* passes downwards, pierces the posterior wall of the sheath of the rectus abdominis muscle, lies on the posterior surface of the muscle, and at the level of the umbilicus anastomoses with the inferior epigastric artery *(arteria epigastrica inferior)* which is a branch of the external iliac artery *(arteria iliaca externa)*.

The superior epigastric artery sends branches to the rectus abdominis muscle and its sheath, to the falciform ligament of the liver, and to the skin of the umbilical region.

Besides the two large arteries described above the following branches originate from the internal mammary artery: the **pericardiacophrenic artery** *(arteria pericardiacophrenica)* arises at the level of the first rib, passes to the diaphragm together with the phrenic nerve, and sends along its course branches to the pericardium; the **thymic branches** *(rami thymici)* extend to the thymus; the **mediastinal branches** *(rami mediastinales)* run to the anterior mediastinum; the **bronchial branches** *(rami bronchiales)* stretch to the caudal end of the trachea and to the bronchi; the **sternal branches** *(rami sternales)* pass to the posterior surface of the sternum; the **perforating branches** *(rami perforantes)* pierce the upper six or seven intercostal spaces and send branches to the pectoralis major and minor muscles and to the mammary gland; the **anterior intercostal arteries** *(rami intercostales anteriores arteriae thoracicae internae)* run in pairs to the upper six intercostal spaces, pass there on the upper and lower borders of the ribs, and anastomose with the posterior intercostal arteries *(arteriae intercostales posteriores)* originating from the thoracic aorta. The intercostal arteries running on the lower borders of the ribs are better developed.

3. The **thyrocervical trunk** *(truncus thyrocervicalis)* (Figs 616, 621) arises from the anterosuperior surface of the subclavian artery before it enters the space between the scalenus muscles. The thyrocervical trunk measures almost 1.5 cm in length. Near its origin it divides into branches.

(a) The **inferior thyroid artery** *(arteria thyroidea inferior)* runs upwards and medially on the anterior surface of the scalenus anterior muscle behind the internal jugular vein and the common carotid artery. It forms an arch at the level of the sixth cervical vertebra and approaches the posterior surface of the lower portion of the lateral lobe of the thyroid gland. There the inferior thyroid artery sends **glandular branches** *(rami glandulares)* to the substance of the gland, **tracheal branches** *(rami tracheales)* to the trachea, **oesophageal branches** *(rami esophagei)* to the oesophagus and pharynx, and the **inferior laryngeal artery** *(arteria laryngea inferior)* to the larynx.

The inferior laryngeal artery enters the wall of the larynx and anastomoses in it with the superior laryngeal artery *(arteria laryngea superior)* which originates from the superior thyroid artery.

(b) The **ascending cervical artery** *(arteria cervicalis ascendens)* runs upwards on the anterior surface of the scalenus anterior and levator scapulae muscles medial to the phrenic nerve. It gives off: (1) muscular branches to the prevertebral muscles and to the deep muscles of the occipital region, and (2) **spinal branches** *(rami spinales)*.

(c) The **superficial branch**, or **superficial cervical artery** (*ramus superficialis* s. *arteria cervicalis superficialis*) extends laterally in front of the scalenus anterior muscle, the brachial plexus, and the levator scapulae muscle.

In the lateral portion of the lateral triangle of the neck the artery passes under the trapezius muscle which it supplies; it also sends branches to the skin and to the lymph glands of the supraclavicular region.

(d) The **suprascapular artery** *(arteria suprascapularis)* runs laterally and slightly downwards behind the clavicle and in front of the scalenus anterior muscle. Then it follows the course of the inferior belly of the omohyoid muscle to the suprascapular notch and runs above the suprascapular ligament into the supraspinous fossa. There the artery sends branches to the supraspinatus muscle, then curves round the neck of the scapula and enters the infraspinous fossa, in which it gives off branches to the muscles located there and anastomoses with the circumflex scapular artery.

Branches of the second part of the subclavian artery. Only one branch—the costocervical trunk—originates from the second part of the subclavian artery.

The **costocervical trunk** *(truncus costocervicalis)* (Figs 615, 618) arises in the space between the scalenus muscles from the posterior surface of the subclavian artery and passes backwards to divide immediately into the following two branches.

1. The **deep cervical artery** *(arteria cervicalis profunda)* runs backwards and slightly upwards, passes under the neck of the first rib, emerges on the neck, and ascends to the second cervical vertebra supplying along its course the deep muscles of the posterior region of the neck and sending branches to the spinal cord in the vertebral column. Its branches anastomose with those of the vertebral, ascending cervical, and occipital arteries.

2. The **superior intercostal artery** *(arteria intercostalis suprema)* (Fig. 636) descends in front of the neck of the first and then the second rib and sends into the first and second intercostal spaces the **posterior intercostal arteries (I and II)** (*arteriae intercostales pos-*

teriores, I et *II*). The last-named run in the intercostal spaces and unite with the anterior intercostal arteries which are branches of the internal mammary artery *(arteria thoracica interna)*.

The superior intercostal artery sends off (a) the **spinal branches** *(rami spinales)* and (b) the **posterior branches** *(rami dorsales)* running to the muscles of the back.

The branches of the third part of the subclavian artery. Only one branch—the transverse cervical artery—arises from the third part of the subclavian artery.

The **transverse cervical artery** *(arteria transversa colli)* (Figs 618, 629) arises after the subclavian artery emerges from the space between the scalenus muscles; it then runs backwards and laterally, passes between the branches of the brachial plexus, and, bypassing the scalenus medius and posterior muscles, lies under the levator scapulae muscle. There it divides at the superior angle of the scapula into a superficial and deep branches.

(a) The **superficial cervical artery** *(arteria cervicalis superficialis)* ascends between the levator scapulae and the splenius cervicis muscles and supplies them as well as some other muscles.

(b) The **descending scapular artery** *(arteria scapularis descendens)* descends to lie under the rhomboid muscles and, running along the medial border of the scapula between the insertion of the rhomboid and the serratus anterior muscles, reaches the latissimus dorsi muscle. The artery supplies these muscles and the skin of this region and anastomoses with the terminal part of the thoracodorsal artery *(arteria thoracodorsalis)*.

THE ARTERIES OF THE UPPER LIMB

Arteriae membri superioris

THE AXILLARY ARTERY

The **axillary artery** *(arteria axillaris)* (Figs 615, 625, 627) lies in the axillary fossa. It is the direct continuation of the subclavian artery and extends for the distance from the lower border of the clavicle and the underlying subclavius muscle to the lower border of the pectoralis major muscle, where it is continuous with the brachial artery *(arteria brachialis)*.

The axillary artery is conditionally divided along the anterior wall of the axillary fossa into three parts: the first part corresponds to the level of the trigonum clavipectorale (from the clavicle to the upper border of the pectoralis minor muscle), the second part corresponds to the level of the pectoralis minor muscle (its outlines), and the third part corresponds to the level of the trigonum subpectorale (from the lower border of the pectoralis minor muscle to the lower border of the pectoralis major muscle).

The first part of the axillary artery lies on the upper slips of the serratus anterior muscle and is covered in front by the clavipectoral fascia. In front of and medial to the artery is the subclavian vein *(vena subclavia)*, and in front of and lateral to the artery are the trunks of the brachial plexus *(plexus brachialis)*.

The following branches arise from this part of the axillary artery.

1. The **superior thoracic artery** *(arteria thoracica suprema)* originates at the lower border of the clavicle and runs downwards and medially sending branches to the superior two intercostal muscles, the serratus anterior muscle, the pectoralis major and minor muscles, and the mammary gland.

2. The **acromiothoracic artery** *(arteria thoracoacromialis)* arises at the superomedial border of the pectoralis minor muscle, pierces the clavipectoral fascia from the depth to the surface, and immediately divides into the following branches.

(a) The **acromial branch** *(ramus acromialis arteriae thoracoacromialis)* runs upwards and laterally and passes under the pectoralis major and the deltoid muscles which it supples with blood. On reaching the acromion, the acromial branch sends vessels to the shoulder joint, and together with the branches of the suprascapular artery *(arteria suprascapularis)* and other arteries contributes to the formation of the **acromial network** *(rete acromiale)*.

(b) The **clavicular branch** *(ramus clavicularis arteriae thoracoacromialis)* stretches to the region of the clavicle and supplies the subclavius muscle.

(c) The **deltoid branch** *(ramus deltoideus arteriae thoracoacromialis)* passes downwards and laterally, fits into the groove between the deltoid and pectoralis major muscles and supplies them.

(d) The **pectoral branches** *(rami pectorales arteriae thoracoacromialis)* run mostly to the pectoralis major and minor muscles and partly to the serratus anterior muscle.

The second part of the axillary muscle is located directly behind the pectoralis minor muscle and is surrounded posteriorly, medially, and laterally by the trunks of the brachial plexus. Only one branch—the lateral thoracic artery—arises from this part.

The **lateral thoracic artery** *(arteria thoracica lateralis)* arises from the lower periphery of the axillary artery and descends on the lateral surface of the serratus anterior muscle first behind the pectoralis minor muscle and then along the lateral border. It supplies the lymph glands and the fatty tissue of the axillary fossa, the serratus anterior and pectoralis minor muscles, and the mammary gland by the external mammary branches *(rami mammarii arteriae thoracicae lateralis)* and anastomoses with the intercostal arteries and the pectoral branches of the acromiothoracic artery.

The third part of the axillary artery lies behind the pectoralis

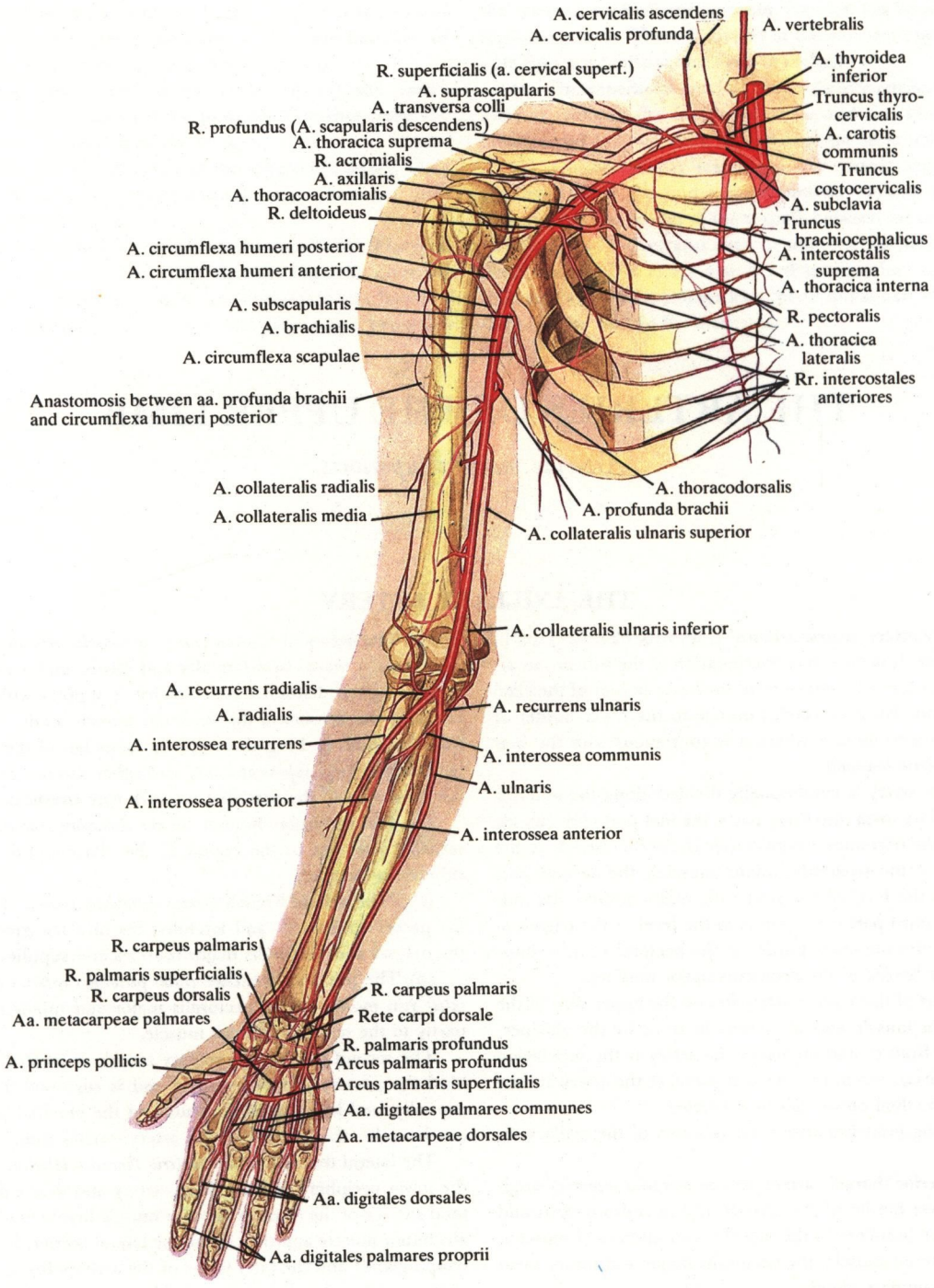

625. *Arteries of right shoulder girdle and free upper limb;* palmar aspect (semischematical representation).

major muscle on the subscapularis muscle and the tendons of the latissimus dorsi and teres major muscles; lateral to the artery is the coracobrachialis muscle. The branches of the brachial plexus stretch on either side and in front of this part of the axillary artery.

The following branches arise from the third part of the axillary artery.

1. The **subscapular artery** *(arteria subscapularis)* begins at the level of the lower border of the subscapularis muscle, descends, and divides into two branches.

(a) The **circumflex scapular artery** *(arteria circumflexa scapulae)* runs backwards, passes through the foramen trilaterum, curves round the lateral border of the scapula, and stretches upwards into the infraspinous fossa. It supplies the subscapularis, teres major, teres minor, latissimus dorsi, deltoid, and infraspinatus muscles and anastomoses with branches of the transverse cervical and suprascapular arteries (*arteriae transversa colli* et *suprascapularis*).

(b) The **thoracodorsal artery** *(arteria thoracodorsalis)* is a direct continuation of the subscapular artery. It descends along the posterior wall of the axillary fossa on the lateral border of the scapula in the fissure between the subscapularis muscle and the latissimus dorsi and the teres major muscles and reaches the inferior angle of the scapula. It terminates in the latissimus dorsi muscle. As it is said above, the thoracodorsal artery anastomoses with the deep branch of the transverse cervical artery.

2. The **anterior circumflex humeral artery** *(arteria circumflexa humeri anterior)* arises from the lateral aspect of the axillary artery and runs laterally under the coracobrachialis muscle and then under the short head of the biceps brachii muscle on the anterior surface of the humerus. The artery reaches the region of the bicipital groove and divides into two branches; one branch ascends in attendance to the tendon of the long head of the biceps brachii muscle, enters the shoulder joint, and passes to the head of the hum-

626. *Arteries of right upper limb* (of newborn). (Photograph of radiograph.)

(The limb is in pronation.)

1—brachial artery
2—posterior circumflex humeral artery
3—humerus
4—radial recurrent artery
5—radius
6—radial artery
7—palmar carpal network
8—princeps pollicis artery
9—common palmar digital arteries
10, 11—proper palmar digital arteries
12—superficial palmar arch
13—deep palmar arch
14—anterior interosseous artery
15—ulnar artery
16—ulna
17—ulnar recurrent artery
18—posterior branch of ulnar recurrent artery
19—network of elbow joint
20—supratrochlear artery
21—profunda brachii artery

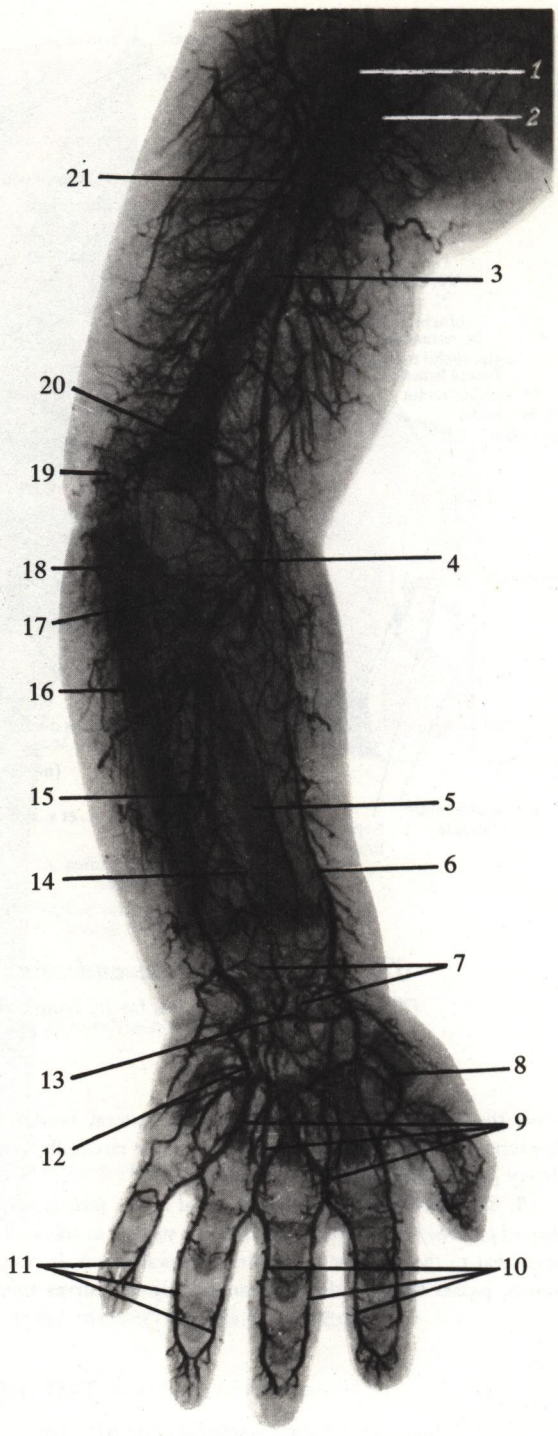

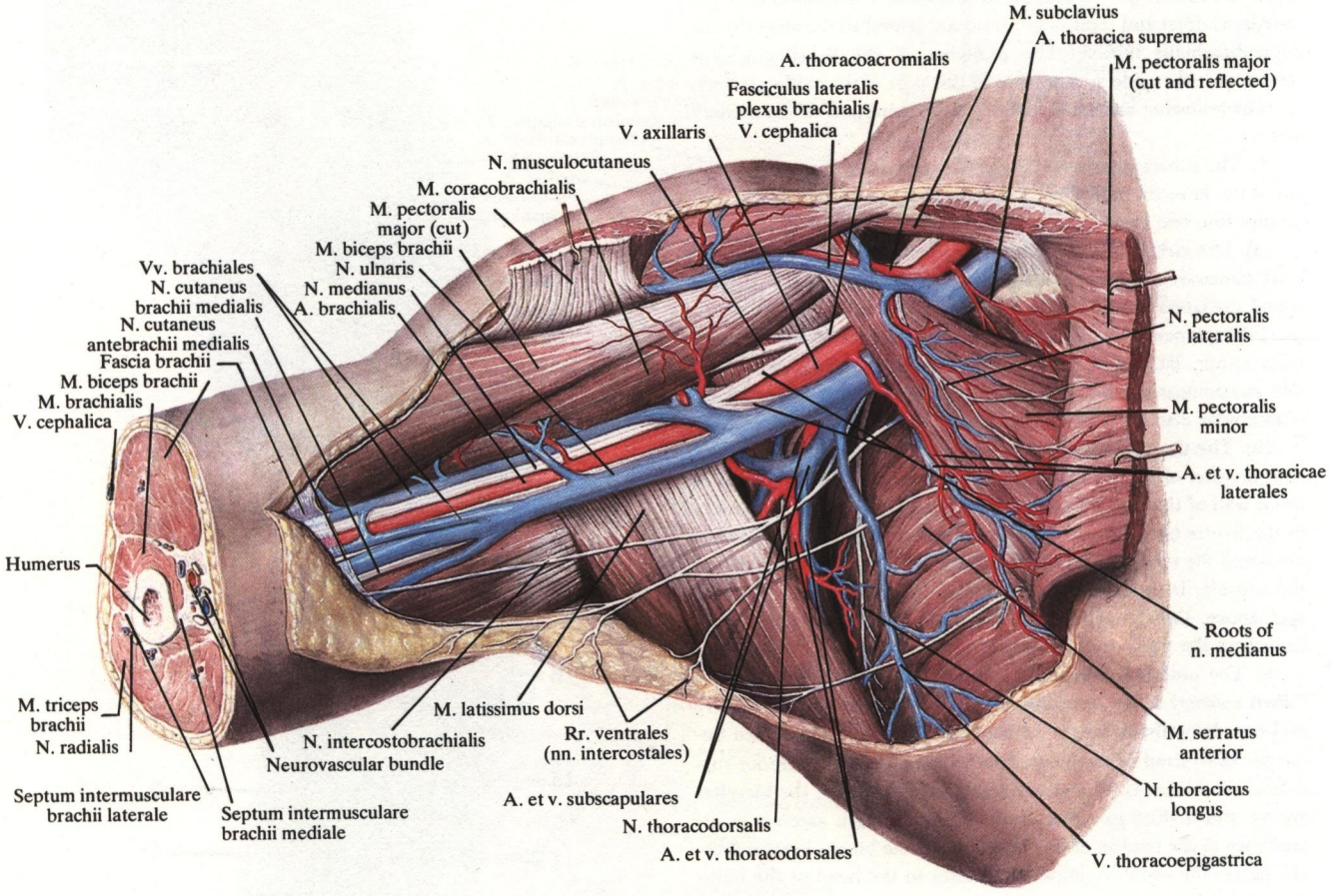

627. *Nerves, arteries, and veins of right axillary fossa;* inner aspect ($^1/_2$).

(The skin, subcutaneous fat, fascia, lymph glands, and vessels are removed; the pectoralis major muscle is cut and partly removed.)

erus; the other branch curves round the lateral border of the humerus and anastomoses with the posterior circumflex humeral artery *(arteria circumflexa humeri posterior)*.

3. The **posterior circumflex humeral artery** *(arteria circumflexa humeri posterior)* arises from the posterior surface of the axillary artery next to the anterior circumflex humeral artery. It runs backwards, passes through the quadrangular space, curves round the posterior and lateral surfaces of the surgical neck of the humerus and lies together with the circumflex nerve *(nervus axillaris)* on the deep surface of the deltoid muscle. The posterior circumflex humeral artery anastomoses with the anterior circumflex humeral artery, the circumflex scapular artery, the thoracodorsal artery, and the suprascapular artery. It supplies the articular capsule of the shoulder joint, the deltoid muscle, and the skin in this region.

THE BRACHIAL ARTERY

The **brachial artery** *(arteria brachialis)* (Figs 625–628) is a continuation of the axillary artery. It begins at the level of the lower border of the pectoralis major muscle and runs in front of the coracobrachialis muscle and then in the medial biciptal groove *(sulcus bicipitalis medialis)* on the surface of the brachialis muscle. Descending in the groove, the brachial artery reaches the cubital fossa in which it lies in a groove between the pronator teres and brachioradialis muscles under the aponeurosis of the biceps brachii mus-

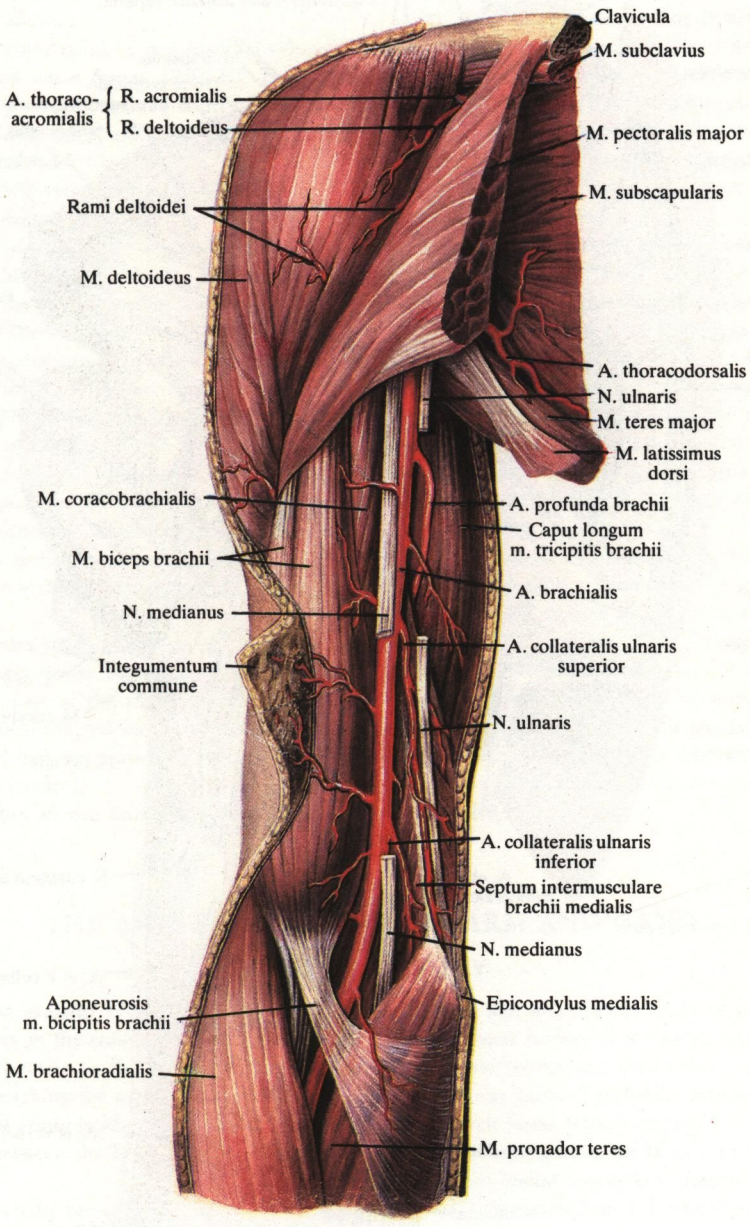

628. *Arteries and nerves of right upper arm;* anteromedial aspect ($^2/_5$).

[Segments of the median nerve *(nervus medianus)* and ulnar nerve *(nervus ulnaris)* are removed.]

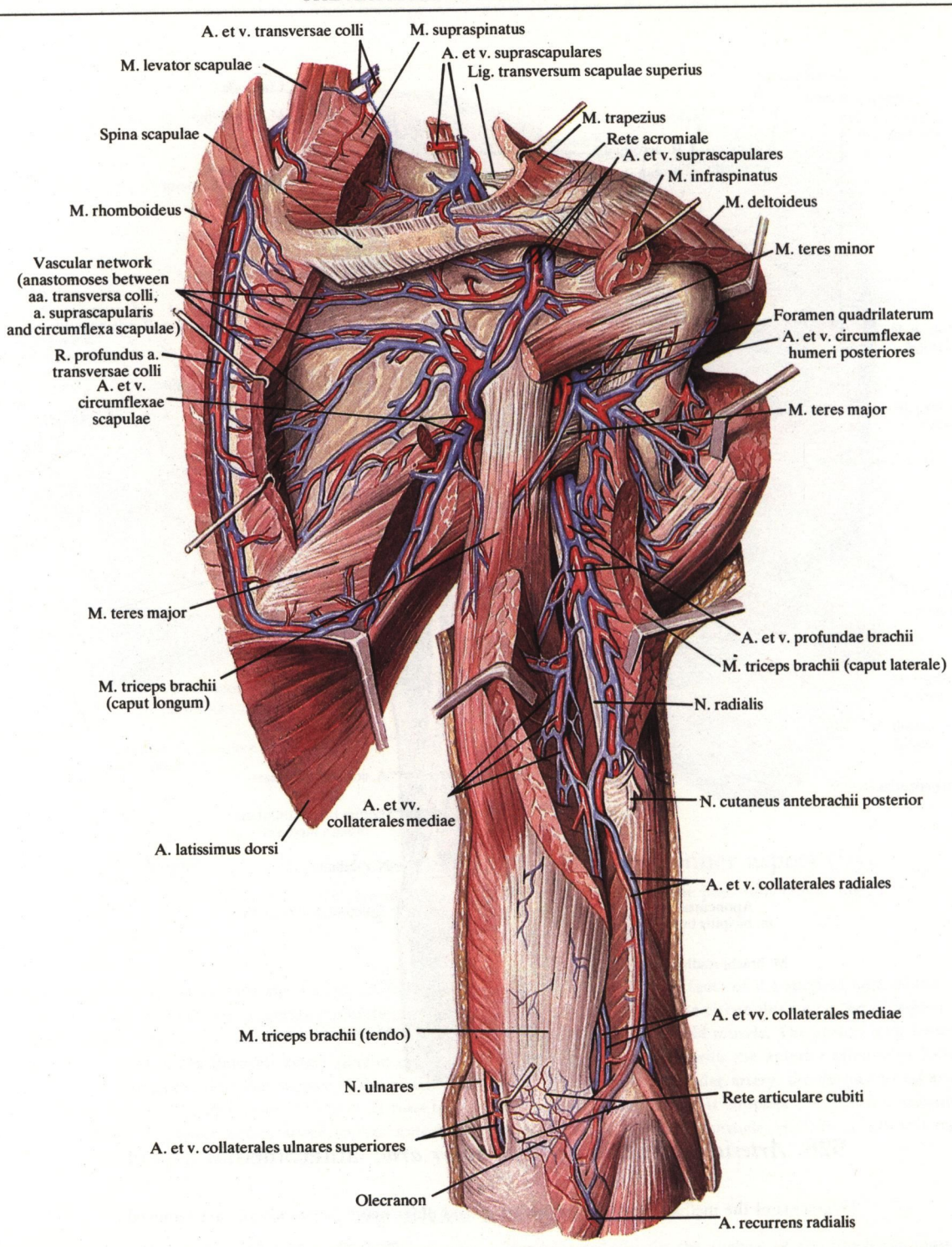

629. *Arteries and veins of right shoulder girdle and upper arm;* posterior aspect ($^2/_5$).

(The infraspinatus, supraspinatus, and teres major muscles and the lateral head of the triceps brachii muscle are partly removed.)

cle, and divides into two branches: the radial artery *(arteria radialis)* and the ulnar artery *(arteria ulnaris)*.

The brachial artery is accompanied by two brachial veins *(venae brachiales)* and the median nerve *(nervus medianus)*. The nerve stretches lateral to the artery in the proximal third of the upper arm, in front of it in the middle third, and along the medial surface of the artery in the distal third.

The brachial artery, brachial veins, and median nerve form the neurovascular bundle of the upper arm.

The following branches arise from the brachial artery.

1. The **profunda brachii artery** *(arteria profunda brachii)* (Figs 628, 629) arises from the posteromedial surface of the brachial artery in the proximal third of the upper arm. It runs backwards and together with the radial nerve *(nervus radialis)* curves spirally over the posterior surface of the humerus. After leaving the humeromuscular canal the profunda brachii artery is continuous with the **anterior descending branch** *(arteria collateralis radialis)* which at first passes behind the lateral intermuscular septum of the upper arm *(septum intermusculare brachii laterale)* and then, having given off a branch for the formation of the **network of the elbow joint** *(rete articulare cubiti)*, fits into the sulcus cubitalis anterior lateralis and anastomoses there with the radial recurrent artery *(arteria recurrens radialis)*.

The profunda brachii artery sends the following branches.

(a) The **ascending branch** *(ramus deltoideus arteriae profundae brachii)* arises from the first part of the profunda brachii artery, stretches under the coracobrachialis and biceps brachii muscles to which it sends branches, and then extends on the anterior surface of the humerus to the deltoid muscle.

(b) The **nutrient branches to the humerus** *(arteriae nutriciae humeri)* are directed into the nutrient foramina of the humerus.

(c) The **posterior descending branch** *(arteria collateralis media)* runs downwards between the lateral and medial heads of the triceps brachii muscle. Then it enters the tissue of the lateral head, stretches to the elbow joint, and fits into the sulcus cubitalis posterior lateralis, where it contributes to the formation of the network of the elbow joint *(rete articulare cubiti)*.

(d) The **muscular branches** stretch to the coracobrachialis and triceps brachii muscles.

2. The **ulnar collateral artery** *(arteria collateralis ulnaris superior)* (Figs 629, 632) arises from the medial surface of the brachial artery slightly below the profunda brachii artery, or sometimes by a common trunk. It descends, approaches the ulnar nerve which it accompanies to the medial condyle, and in the sulcus cubitalis posterior medialis takes part in the formation of the network of the elbow joint *(rete articulare cubiti)*. The ulnar collateral artery supplies the brachialis muscle, the medial head of the triceps brachii muscle, and the skin in this region. It anastomoses with the posterior branch of the ulnar recurrent artery *(ramus posterior arteriae recurrentis ulnaris)*.

3. The **supratrochlear artery** *(arteria collateralis ulnaris inferior)* (Figs 628, 631, 632) originates in the distal third of the upper arm from the medial surface of the brachial artery immediately above the medial condyle. Descending on the anterior surface of the brachialis muscle it anastomoses with the anterior branch of the ulnar recurrent artery *(ramus anterior arteriae recurrentis ulnaris)*. Its branches reach the region of the medial condyle, pierce the medial intermuscular septum *(septum intermusculare brachii mediale)*, and take part in the formation of the network of the elbow joint *(rete articulare cubiti)*.

THE ARTERIES OF THE FOREARM AND HAND

THE RADIAL ARTERY

The **radial artery** *(arteria radialis)* (Figs 625, 626, 630–635) arises from the brachial artery in the cubital fossa. Descending, it slightly deviates laterally and passes on the anterior surface of the pronator teres muscle. On reaching the medial border of the brachioradialis muscle the radial artery lies between it and the pronator teres muscle and then between the brachioradialis and flexor carpi radialis muscles.

Two radial veins *(venae radiale)* run on both sides of the artery.

In the distal third of the forearm the radial artery lies closer to the surface and is covered only by the fascia and skin. It is easily felt there and can be pressed to the radius.

While still descending, the radial artery deviates posteriorly at the level of the styloid process of the radius and passes under the tendons of the abductor pollicis longus and the extensor pollicis brevis muscles into the anatomical snuff box. It descends obliquely across the last-named from front to back and runs under the tendon of the extensor pollicis longus muscle to the back of the hand. There the radial artery changes its direction, penetrates the muscles of the first interosseous space of the metacarpus, and emerges on the palmar surface of the hand; then it arches in the direction of the ulnar border and unites with the deep branch of the ulnar artery *(ramus palmaris profundus arteriae ulnaris)* to form the deep palmar arch *(arcus palmaris profundus)*.

The following branches arise from the radial artery.

1. The **radial recurrent artery** *(arteria recurrens radialis)* (Fig. 631) originates from the lateral surface of the radial artery in the cubital fossa and stretches laterally between the brachialis and brachioradialis muscles.

The branches of the radial recurrent artery extend to the adjacent muscles. Besides, the artery anastomoses with the anterior descending branch of the profunda brachii artery *(arteria collateralis radialis)* and takes part in the formation of the network of the elbow joint *(rete articulare cubiti)*.

2. The **muscular branches** arise from the radial artery along its entire course and run to the muscles of the forearm.

3. The **anterior carpal branch** *(ramus carpeus palmaris arteriae*

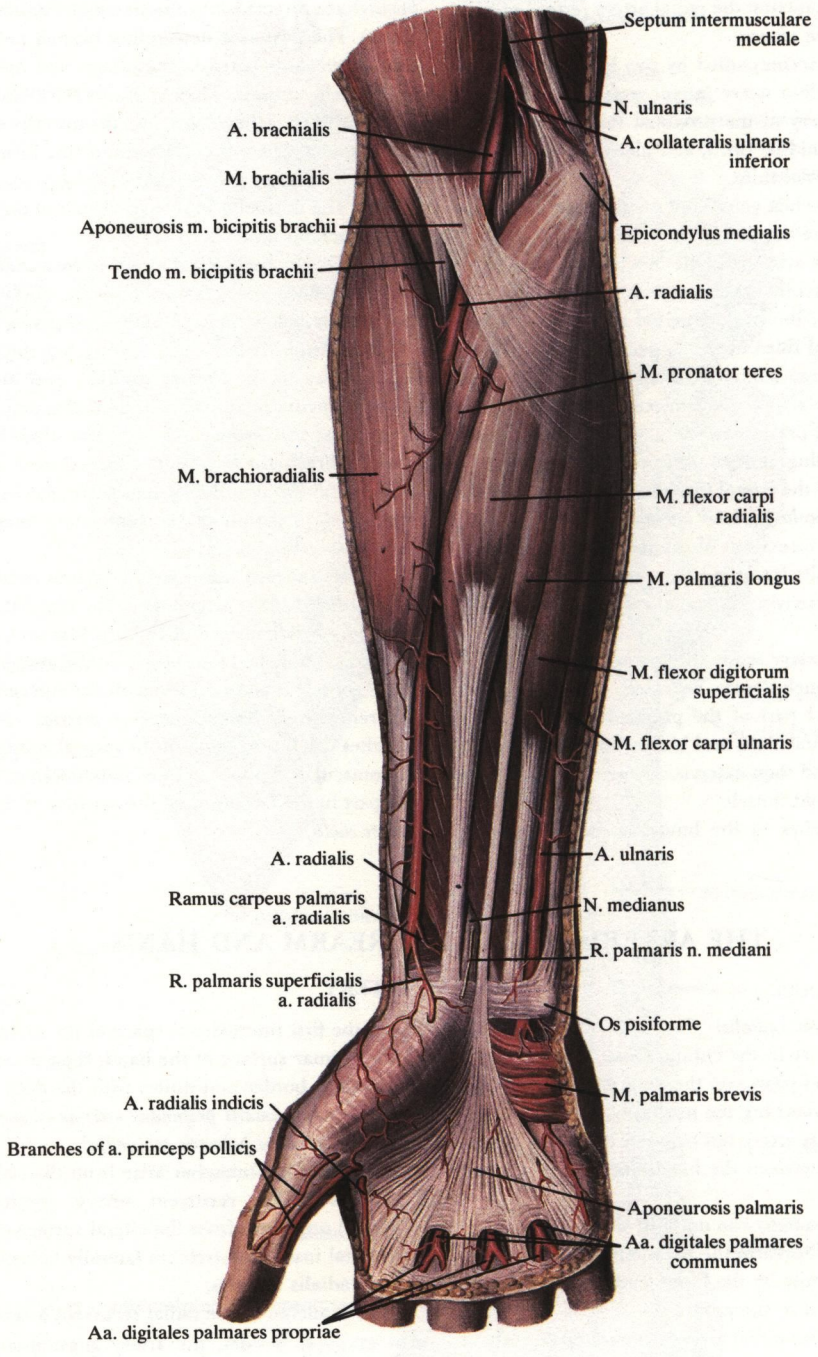

630. *Arteries of right forearm and hand;* palmar aspect ($^2/_5$).

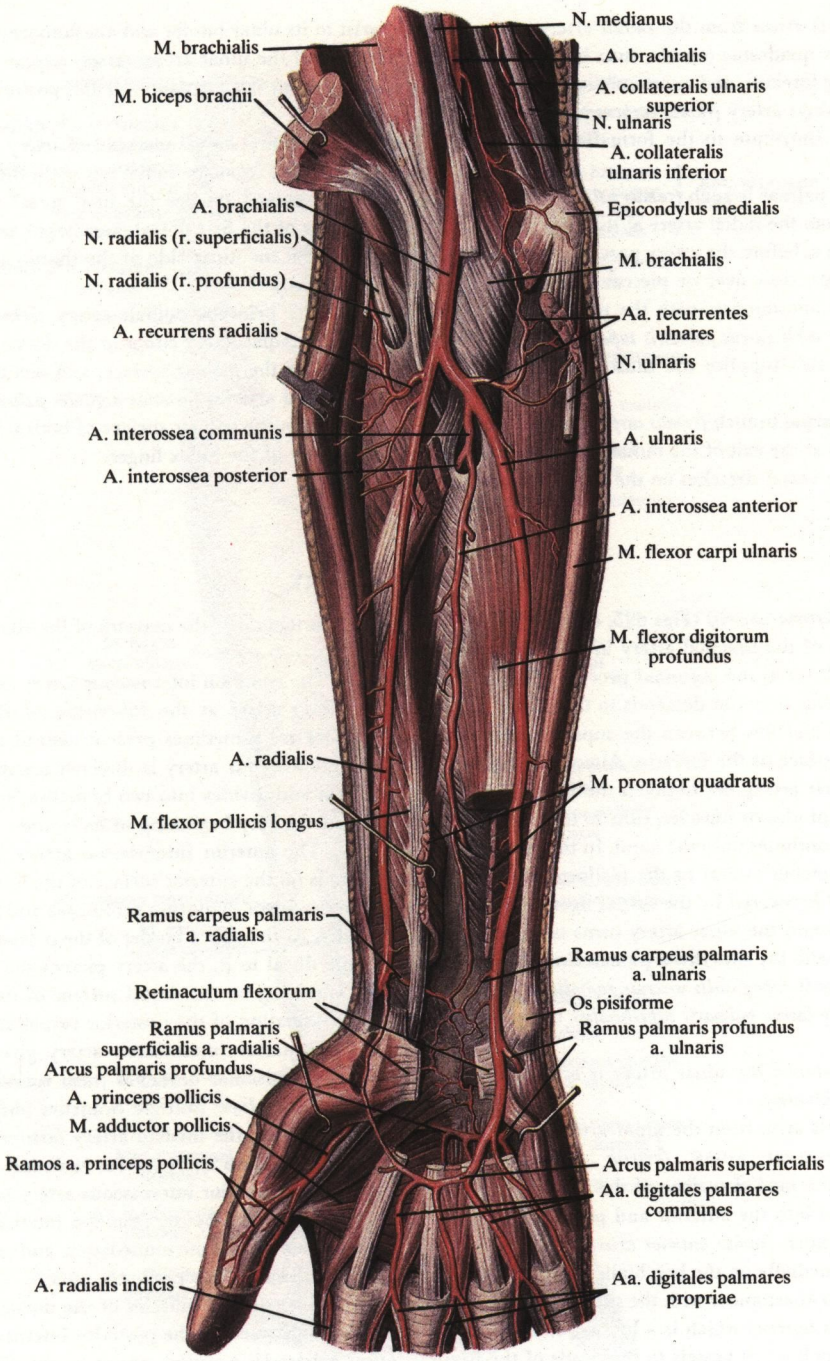

631. *Arteries of right forearm and hand;* palmar aspect ($^2/_5$).

(The superficial and part of the deep muscles of the forearm are removed.)

radialis) (Figs 632, 634) arises from the radial artery at the lower border of the pronator quadratus muscle, runs in the direction of the ulnar border of the forearm, and anastomoses with the anterior carpal branch of the ulnar artery *(ramus carpeus palmaris arteriae ulnaris)*. These vessels contribute to the formation of the arterial network of the wrist.

4. The **superficial palmar branch** *(ramus palmaris superficialis arteriae radialis)* arises from the radial artery at the base of the styloid process of the radius, i.e. before the artery passes into the anatomical snuff box, descends, runs over or pierces the muscles of the thenar eminence, and anastomoses with the ulnar artery to form the superficial palmar arch *(arcus palmaris superficialis)*. The superficial palmar branch also supplies the muscles and skin of the thenar eminence.

5. The **posterior carpal branch** *(ramus carpeus dorsalis arteriae radialis)* (Fig. 635) arises at the exit of the radial artery from the anatomical snuff box. The vessel stretches on the dorsal surface of the wrist to its ulnar border and anastomoses with the posterior carpal branch of the ulnar artery *(ramus carpeus dorsalis arteriae ulnaris)* to take part in the formation of the posterior carpal arch *(rete carpi dorsale)*.

6. The **first dorsal metacarpal artery** *(arteria metacarpea dorsalis prima)* arises from the radial artery on the back of the hand where the last-named pierces the first dorsal interosseus muscle. The branches of the first dorsal metacarpal artery stretch to the dorsal surfaces of the ulnar side of the thumb and the radial side of the index finger.

7. The **princeps pollicis artery** *(arteria princeps pollicis)* arises from the radial artery either in the dorsal interosseus muscle or at the exit on the palmar surface, and divides into three **proper palmar digital arteries** *(arteriae digitales palmares propriae)*. These arteries pass on the palmar surface of both sides of the thumb and the radial side of the index finger.

THE ULNAR ARTERY

The **ulnar artery** *(arteria ulnaris)* (Figs 625, 626, 630, 631, 633, 634) is a continuation of the brachial artery in calibre and arises from it in the cubital fossa at the coronoid process of the ulna. It describes a gently sloping arch and descends to the medial (ulnar) border of the forearm and lies between the superficial and deep layers of the palmar surface of the forearm. Almost in the middle of the forearm the ulnar artery lies between the flexor digitorum sublimis and flexor carpi ulnaris muscles, runs to the distal part of the forearm and then continues onto the hand. In the region of the radiocarpal joint it stretches lateral to the pisiform bone on the flexor retinaculum and is covered by the carpal ligaments. On the palmar surface of the hand the ulnar artery turns towards the radial border and unites with the superficial palmar branch of the radial artery *(ramus palmaris superficialis arteriae radialis)* to form the superficial palmar arch *(arcus palmaris superficialis)* under the palmar aponeurosis.

Along its whole distance the ulnar artery is accompanied by two ulnar veins *(venae ulnares)*.

The following vessels arise from the ulnar artery.

1. The **ulnar recurrent artery** *(arteria recurrens ulnaris)* (Fig. 631) arises from the medial surface of the initial part of the ulnar artery and divides into the anterior and posterior branches.

(a) The **anterior branch** *(ramus anterior arteriae recurrentis ulnaris)* runs upwards and medially on the brachialis muscle under the pronator teres muscle to anastomose with the supratrochlear artery *(arteria collateralis ulnaris inferior)* which is a branch of the brachial artery; the anterior branch sends vessels to the heads of the flexor muscles originating from the medial epicondyle.

(b) The **posterior branch** *(ramus posterior arteriae recurrentis ulnaris)* is directed backwards and upwards, lies under the flexor digitorum sublimis muscle, and approaches the ulnar nerve. Ascending next to the nerve, the posterior branch anastomoses with the ulnar collateral artery *(arteria collateralis ulnaris superior)* and contributes to the formation of the network of the elbow joint *(rete articulare cubiti)*.

2. The **common interosseous artery** *(arteria interossea communis)* (Fig. 631) arises at the tuberosity of the radius. A few small branches are sometimes present instead of one artery. The common interosseous artery is directed towards the distal end of the forearm and divides into two branches, anterior and posterior, almost at the very beginning of its course.

(a) The **anterior interosseous artery** *(arteria interossea anterior)* descends on the anterior surface of the interosseous membrane between the flexor digitorum profundus and the flexor pollicis longus muscles. At the upper border of the pronator quadratus muscle, or slightly distal to it, the artery pierces the interosseous membrane and, emerging on the dorsal surface of the membrane, takes part in the formation of the posterior carpal arch *(rete carpi dorsale)*.

The anterior interosseous artery gives rise to the following branches: **muscular branches** *(rami musculares)* to the muscles of the palmar surface; **nutrient branches** *(arteriae nutriciae)* to the radius and ulnar; the **median artery** *(arteria mediana)* which accompanies the median nerve *(nervus medianus)*.

(b) The **posterior interosseous artery** *(arteria interossea posterior)* on being given off by the common interosseous artery pierces the interosseous membrane immediately and emerges on its dorsal surface just distal to the supinator muscle. There it fits between the deep and superficial muscles of the dorsal surface of the forearm and, accompanied by the posterior interosseous nerve *(nervus interosseus antebrachii posterior)*, passes to the distal end of the forearm where it contributes to the formation of the posterior carpal arch *(rete carpi dorsale)*.

The following branches arise from the posterior interosseous artery: **muscular branches** *(rami musculares)* running to the muscles of the dorsal surface of the forearm; the **interosseous recurrent artery** *(arteria interossea recurrens)* arising where the posterior inter-

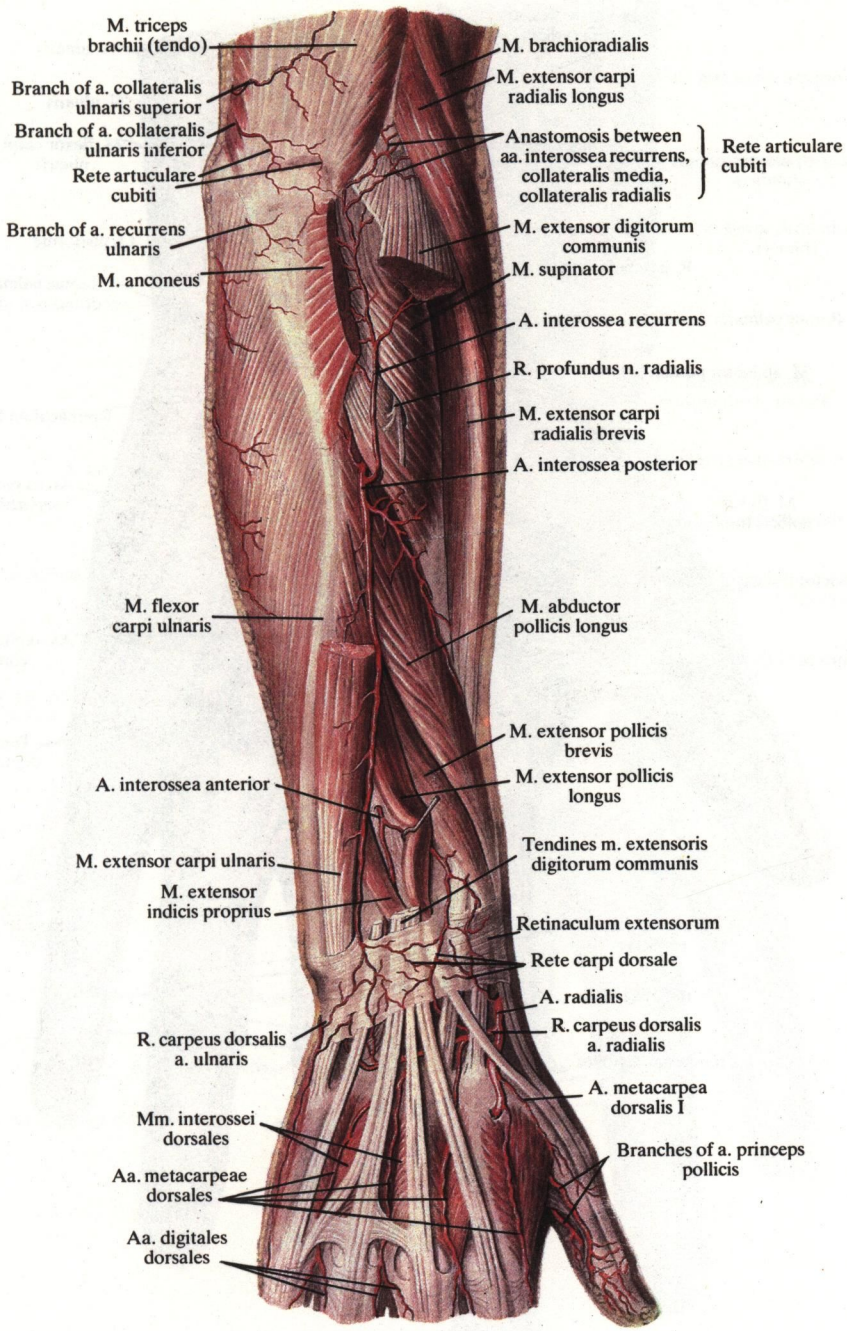

632. *Arteries of right forearm and hand;* dorsal aspect ($^2/_5$).

(The extensor digitorum and extensor carpi ulnaris muscles are partly removed.)

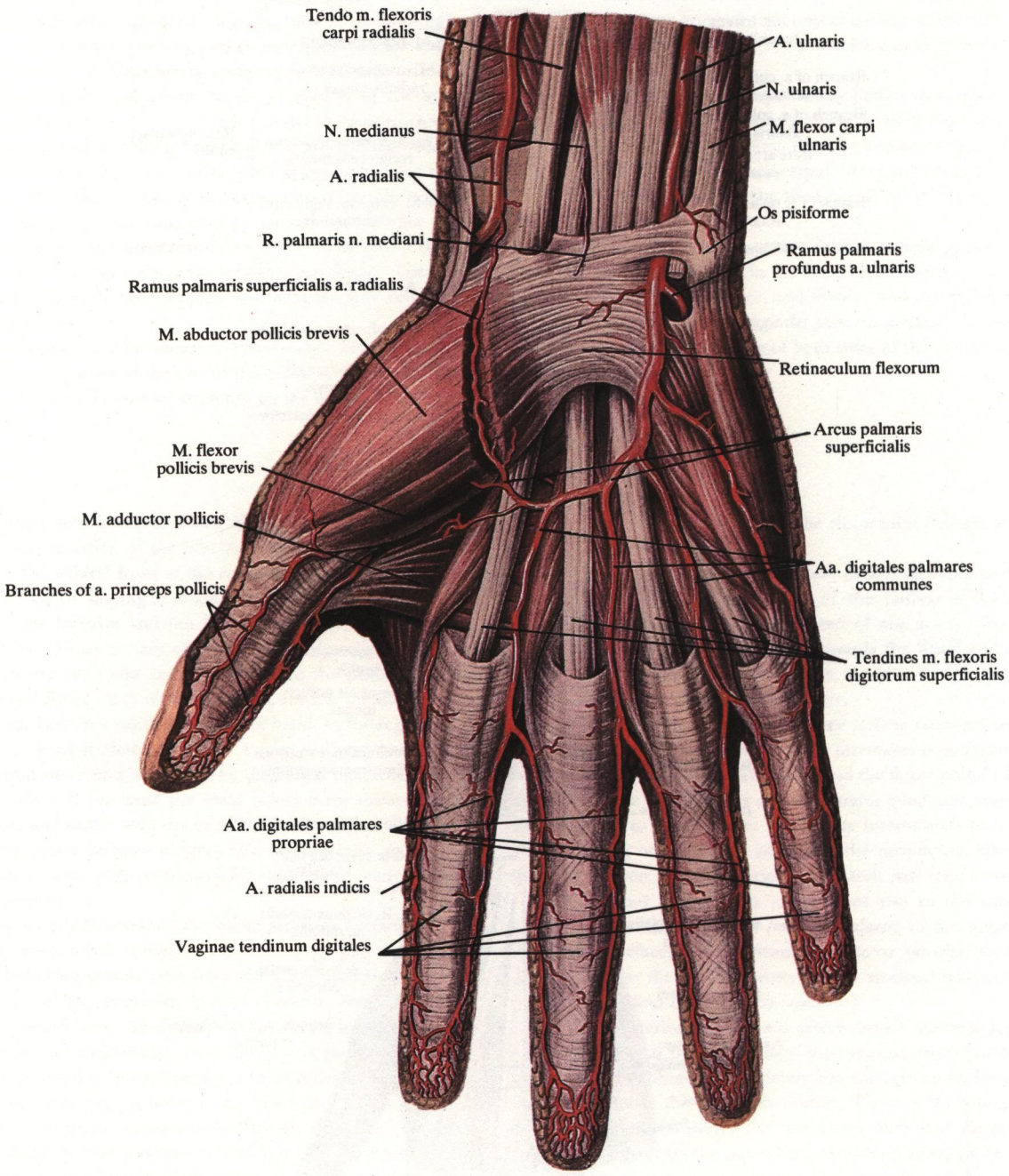

633. *Arteries of right hand;* palmar aspect ($^3/_4$).

[The palmar aponeurosis is removed; the superficial palmar arch *(arcus palmaris superficialis)* can be seen.]

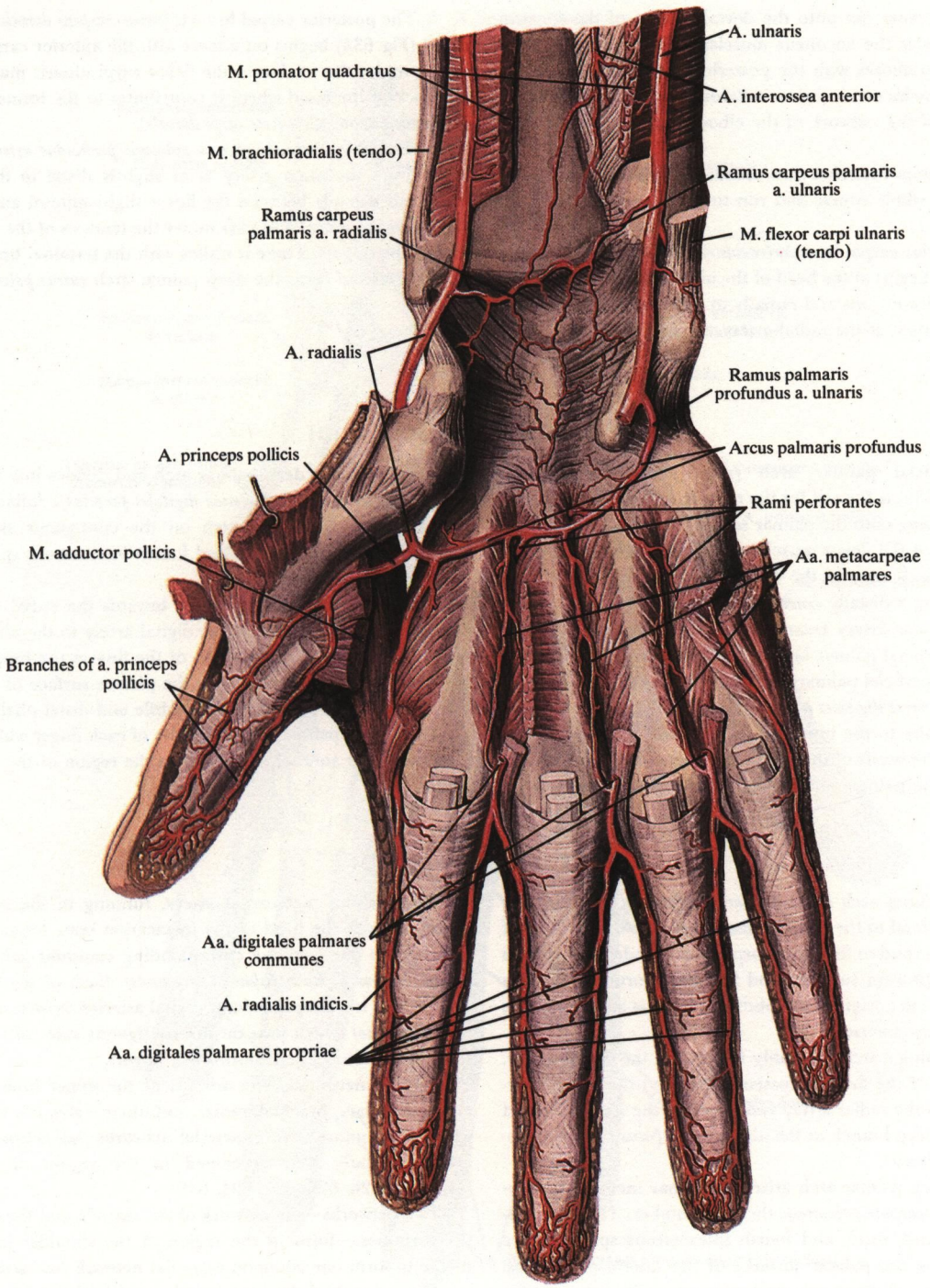

634. *Arteries of right hand;* palmar aspect ($^3/_4$).

[The muscles of the hand, except for the interosseous muscles, are removed; the deep palmar arch *(arcus palmaris profundus)* can be seen.]

osseous artery comes out onto the dorsal surface of the forearm and ascends under the anconeus muscle; the interosseous recurrent artery anastomoses with the posterior descending branch of the profunda brachii artery *(arteria collateralis media)* to take part in the formation of the network of the elbow joint *(rete articulare cubiti)*.

3. The **muscular branches** *(rami musculares)* arise from the ulnar artery along its whole course and run to the muscles of the forearm.

4. The **anterior carpal branch** *(ramus carpeus palmaris arteriae ulnaris)* (Fig. 634) begins at the head of the ulna or slightly above this level and runs downwards and radially to anastomose with the anterior carpal branch of the radial artery.

5. The **posterior carpal branch** *(ramus carpeus dorsalis arteriae ulnaris)* (Fig. 635) begins on a level with the anterior carpal branch, passes under the tendon of the flexor carpi ulnaris muscle and to the back of the hand where it contributes to the formation of the posterior carpal arch *(rete carpi dorsale)*.

6. The **deep branch** *(ramus palmaris profundus arteriae ulnaris)* arises from the ulnar artery at or slightly distal to the pisiform bone and extends between the flexor digiti minimi and abductor digiti minimi muscles to pass under the tendons of the flexor muscles of the fingers. There it unites with the terminal branch of the radial artery to form the deep palmar arch *(arcus palmaris profundus)*.

THE SUPERFICIAL PALMAR ARCH

The **superficial palmar arch** *(arcus palmaris superficialis)* (Figs 626, 631, 633) is formed for the most part by the ulnar artery which, on emerging onto the palmar surface of the hand, stretches on the tendons of the flexor muscles of the fingers under the palmar aponeurosis. It runs in the direction of the radial border of the hand forming a distally convex arch. On reaching the thenar eminence the ulnar artery becomes thinner and unites with the end of the superficial palmar branch of the radial artery.

From the superficial palmar arch arise the **common palmar digital arteries** *(arteriae digitales palmares communes)*, three in number, which pass distally to the interosseous spaces of the metacarpus. At the level of the heads of the metacarpal bones each of these arteries receives the **palmar metacarpal arteries** *(arteriae metacarpeae palmares)* from the deep palmar arch and divides into two **proper palmar digital arteries** *(arteriae digitales propriae)*. Adjacent proper palmar digital arteries stretch on the contiguous sides of the fingers in the second, third, and fourth interosseous spaces of the metacarpus.

Where the ulnar artery curves towards the radial side of the hand, it sends the ulnar palmar digital artery to the ulnar surface of the little finger. In the region of the fingers the proper palmar digital arteries send branches to the palmar surface of the fingers and to the dorsal surface of the middle and distal phalanges.

The proper palmar digital arteries of each finger widely anastomose with one another, especially in the region of the distal phalanges.

THE DEEP PALMAR ARCH

The **deep palmar arch** *(arcus palmaris profundus)* (Fig. 634) lies deeper and proximal to the superficial arch. It runs on the level of the base of the second to fifth metacarpal bones under the tendons of the flexor digitorum sublimis and flexor digitorum profundus muscles, between the origin of the abductor pollicis and that of the flexor pollicis brevis muscles.

The deep palmar arch is mainly formed by the radial artery. On coming out of the first interosseous space on the palmar surface of the hand the radial artery runs towards the ulnar side and unites with the deep branch of the ulnar artery *(ramus palmaris profundus arteriae ulnaris)*.

From the deep palmar arch arise the **palmar metacarpal arteries** *(arteriae metacarpeae palmares)*, three in number. They run distally in the second, third, and fourth interosseous spaces of the metacarpus along the palmar surfaces of the interossei muscles. Each artery gives off there one perforating branch *(ramus perforans)*; all these branches penetrate the corresponding interosseous spaces and emerge onto the back of the hand where they anastomose with the dorsal metacarpal arteries *(arteriae metacarpeae dorsales)*.

Each palmar metacarpal artery, running in the interosseous space, turns at the head of the metacarpal bone towards the palmar surface and join the corresponding **common palmar digital artery** *(arteria digitalis palmaris communis)*. Each of the last-named divides into two **proper palmar digital arteries** *(arteriae digitales palmares propriae)* which pass on the contiguous sides of the second-third, third-fourth, and fourth-fifth fingers.

Arterial networks. The arteries of the upper limb—the subclavian, axillary, brachial, radial, and ulnar—give rise to branches which anastomose to form **arterial networks** *(rete arteriosum)*; these are particularly well developed in the region of the joints (Figs 625, 626, 629, 632, 634, 635).

Two networks—the **network of the scapula** and the **network of the acromion**—form in the region of the shoulder joint, which merge to form one common **acromial network** *(rete acromiale)*.

The network of the scapula is located in the supra- and infraspinous fossae and is formed by anastomoses between the suprascapular artery (a branch of the subclavian artery) and the circumflex scapular artery (a branch of the axillary artery). Besides, communications occur between the internal mammary artery and

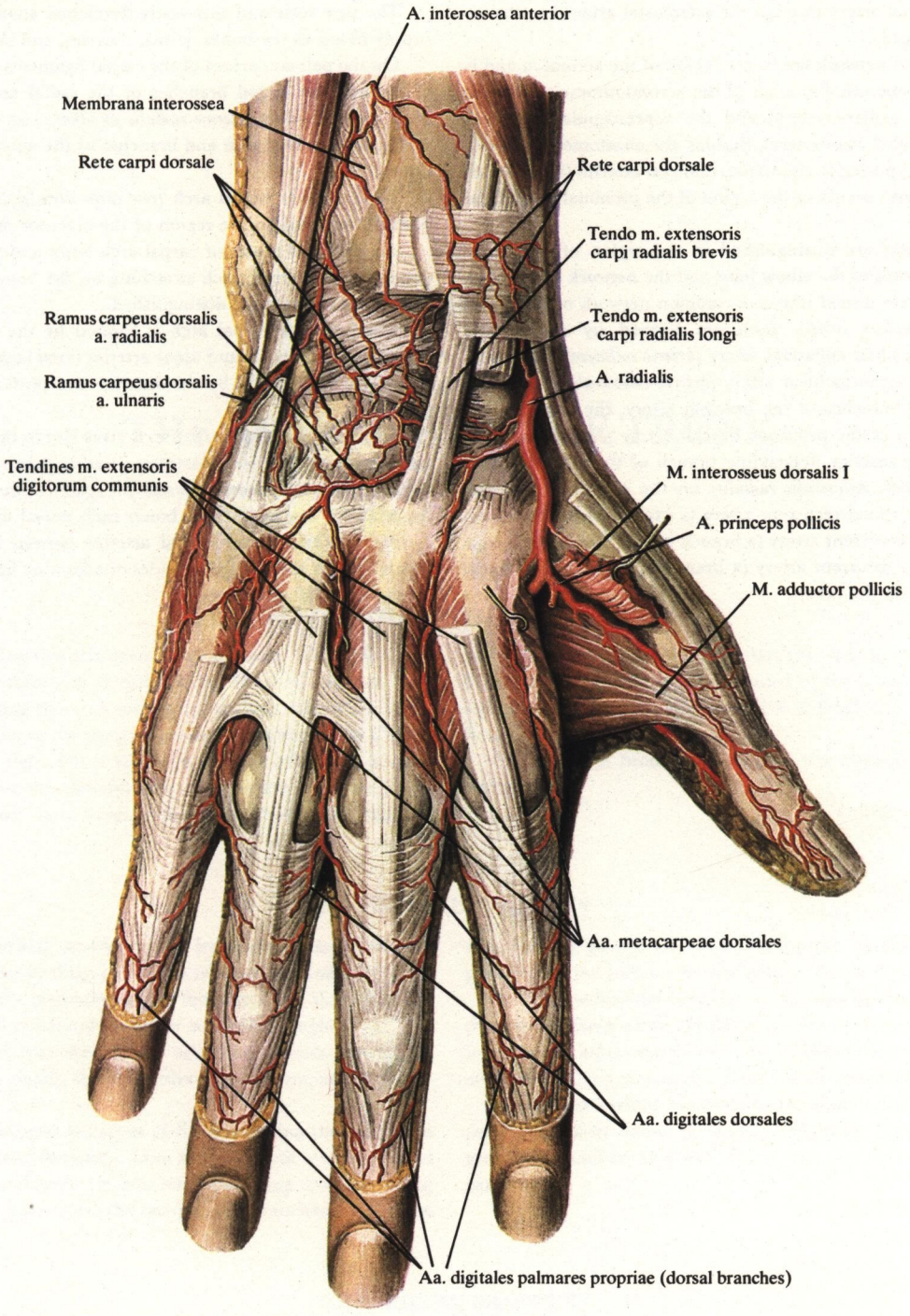

635. *Arteries of right hand;* dorsal aspect ($^3/_4$).
(The tendons of the extensor degitorum muscles are partly removed.)

the thoracodorsal artery through the intercostal arteries in the region of the scapula.

The acromial network lies in the region of the acromion and is formed by anastomotic branches of the acromiothoracic artery (a branch of the axillary artery) and the suprascapular artery (a branch of the subclavian artery). Besides, the anastomosis between the anterior and posterior circumflex humeral arteries (branches of the axillary artery) occurs in the region of the proximal part of the humerus.

Two networks are distinguished in the region of the elbow joint—the **network of the elbow joint** and the **network of the olecranon**—which are united into one common network of the elbow joint *(rete articulare cubiti)*. Both are formed by anastomotic branches of the ulnar collateral artery *(arteria collateralis ulnaris superior)* and the supratrochlear artery *(arteria collateralis ulnaris inferior)* which are branches of the brachial artery, the posterior descending branch of the profunda brachii artery *(arteria collateralis media)*, and the anterior descending branch of the profunda brachii artery *(arteria collateralis radialis)* on the one hand and the branches of the radial recurrent artery (a branch of the radial artery), the ulnar recurrent artery (a branch of the ulnar artery), and the interosseous recurrent artery (a branch of the posterior interosseous artery) on the other.

The tiny vessels of this vastly developed anastomotic network supply blood to the bones, joints, muscles, and skin of the elbow.

On the palmar surface of the carpal ligaments are anastomoses of the anterior carpal branches of the radial and ulnar arteries (*rami carpei palmares arteriae radialis* et *ulnaris*) as well as branches of the deep palmar arch and branches of the anterior interosseous artery.

The **posterior carpal arch** *(rete carpi dorsale)* is located on the back of the hand, in the region of the extensor retinaculum.

A superficial posterior carpal arch lying under the skin and a deep posterior carpal arch stretching on the bones and ligaments of the carpal joints are distinguished.

The posterior carpal arch is formed by the posterior carpal branches of the radial and ulnar arteries (*rami carpei dorsales arteriae radialis* et *ulnaris*) and by the anterior and posterior interosseous arteries.

The deep posterior carpal arch gives rise to three **dorsal metacarpal arteries** *(arteriae metacarpeae dorsales)* running distally in the second, third, and fourth interosseous spaces of the metacarpus. At the heads of the metacarpal bones each dorsal metacarpal artery divides into two **dorsal digital arteries** *(arteriae digitales dorsales)* which pass on the contiguous sides of adjoining fingers and ramify on the proximal phalanges.

THE ARTERIES OF THE TRUNK

Arteriae trunci

THE DESCENDING THORACIC AORTA

The **descending thoracic aorta** *(aorta thoracica)* (Fig. 636) lies in the posterior mediastinum directly on the vertebral column.

The descending thoracic aorta is on the left side of the vertebral column in the upper part, on passing downwards it is slightly displaced to the right, but is still a little to the left of the midline when it passes into the abdominal cavity. The thoracic duct *(ductus thoracicus)* and the vena azygos adjoin the descending thoracic aorta on the right, the vena hemiazygos—on the left, and the left bronchus—in front. The upper third of the oesophagus is to the right of the aorta, the middle third is in front, and the lower third is to the left.

Two types of branches arise from the thoracic aorta: visceral and parietal.

THE VISCERAL BRANCHES

1. The **bronchial arteries** *(rami bronchiales aortae thoracicae)* (Fig. 636), two, rarely three or four in number, originate from the anterior wall at the beginning of the thoracic aorta; they enter the hila of the lungs and ramify together with the bronchi.

The terminal branches of the bronchial arteries run to the bronchial lymph glands, the pericardium, the pleura, and the oesophagus.

2. The **oesophageal branches of the descending thoracic aorta** *(rami esophagei aortae thoracicae)*, from three to six in number, run to the oesophagus and ramify in it to form ascending and descending branches. In the lower parts the oesophageal branches anastomose with the left gastric artery *(arteria gastrica sinistra)*, in the lower parts—with the inferior thyroid artery *(arteria thyroidea inferior)*.

3. The **mediastinal branches of the descending thoracic aorta** *(rami mediastinales aortae thoracicae)* are numerous small vessels arising from the anterior wall and sides of the aorta and supplying the connective tissue and lymph glands of the mediastinum.

4. The **pericardial branches of the descending thoracic aorta** *(rami pericardiaci aortae thoracicae)* are small vessels which vary greatly in number; they run to the posterior surface of the pericardium.

THE PARIETAL BRANCHES

1. The **phrenic branches of the descending thoracic aorta** *(arteriae phrenicae superiores)*, two in number, arise from the anterior wall of the lower part of the descending thoracic aorta and stretch to the upper surface of the vertebral part of the diaphragm.

2. The **posterior intercostal arteries (III–XI)** *(arteriae intercostales posteriores, III–XI)* (Figs 636, 868) are ten pairs of quite strong vessels arising from the posterior wall of the thoracic aorta for its whole length. Nine of them lie in the third to eleventh intercostal

spaces; the lowermost branches run under the twelfth ribs and are called the **subcostal arteries** *(arteriae subcostales)*.

The right intercostal arteries are slightly longer than the left because of the asymmetric position of the aorta, which lies on the left side of the vertebral column.

On reaching the heads of the ribs each intercostal artery divides into two branches: a smaller posterior branch *(ramus dorsalis)* and a stronger anterior branch, or the proper intercostal artery.

(a) The **posterior branch** *(ramus dorsalis arteriae intercostalis posterioris)* runs under the neck of the rib between its ligaments *(ligamentum costotransversarium)* to the posterior (dorsal) surface of the trunk; through the intervertebral foramen it sends the **spinal branch** *(ramus spinalis)* to the spinal cord. In the vertebral canal the spinal branch anastomoses with the spinal branches lying next above and next below, and with the spinal branch of the contralateral side to form an arterial ring around the spinal cord (Fig. 795). It also supplies the meninges of the spinal cord and the vertebrae.

The terminal trunks of the posterior branches run further to the back, sending muscular branches. After that each terminal trunk divides into two branches: a **medial cutaneous branch** *(ramus cutaneus medialis arteriae intercostalis posterioris)* which supplies the skin in the region of the spinous processes and sends along its course some small muscular branches to the longissimus and semispinalis muscles; a **lateral cutaneous branch** *(ramus cutaneus lateralis arteriae intercostalis posterioris)* which supplies the skin on the sides of the back and also sends a muscular branch to the iliocostocervicalis muscle *(musculus iliocostalis)*.

(b) The anterior branch of the intercostal artery, which, as it is pointed out above, is the proper intercostal artery, ascends for a short distance and then lies on the inner surface of the external intercostal muscle being covered there by only the thoracolumbar fascia and the parietal pleura.

In the region of the angles of the ribs the proper intercostal artery divides into an inferocostal branch which is actually its continuation (called the intercostal branch) and a supracostal branch. The inferocostal branch is larger and lies in the costal groove *(sulcus costae)*; the superocostal branch is thinner and stretches on the upper border of the rib next below.

Beginning from the angles of the ribs both branches run in the intercostal space between the external and internal intercostal muscles and anastomose with the anterior intercostal arteries *(rami intercostales anteriores arteriae thoracicae internae)* (see the subclavian artery); the intercostal artery I anastomoses with the superior intercostal artery *(arteria intercostalis suprema)*. The terminal branches of the intercostal arteries VII–XII run across the border of the costal arch and come out between the layers of the broad muscles of the abdomen, supply these muscles and the rectus abdominis muscle, and anastomose with the branches of the superior and inferior epigastric arteries (*arteriae epigastricae superior* et *inferior*). Along its course the intercostal artery gives rise to three types of branches: **lateral cutaneous branches** *(rami cutanei laterales)* which pierce the intercostal muscles or broad muscles of the abdomen and come out into the subcutaneous layer; **medial cutaneous branches** *(rami cutanei mediales)*; and **mammary branches** *(rami mammarii)* which arise from the intercostal arteries IV, V and VI.

THE ABDOMINAL AORTA

The **abdominal aorta** *(aorta abdominalis)* (Figs 581, 636, 637) is a continuation of the descending thoracic aorta. It begins at the level of the twelfth thoracic vertebra and stretches to the fourth or fifth lumbar vertebra where it divides into two **common iliac arteries** *(arteriae iliacae communes)*. The **median sacral artery** *(arteria sacralis mediana)*, a thin small branch, descends on the pelvic surface of the sacrum from the bifurcation and is a continuation of the aorta.

Two types of branches, parietal and visceral, arise from the abdominal aorta.

The abdominal aorta lies retroperitoneally. Its upper part is crossed by the body of the pancreas and two veins: the splenic vein *(vena lienalis)* running along the upper border of the pancreas, and the left renal vein *(vena renalis sinistra)* stretching behind the gland. Below the body of the pancreas the aorta is related in front to the third part of the duodenum, and still lower—to the beginning of the root of the mesentery. To the right of the aorta is the inferior vena cava; behind the first part of the abdominal aorta lies the cisterna chyli, which is the initial part of the thoracic duct.

THE PARIETAL BRANCHES

1. The **phrenic artery** *(arteria phrenica inferior)* (Fig. 637) is a strong paired vessel arising from the anterior wall of the initial part of the abdominal aorta at the level of the twelfth thoracic vertebra and running to the inferior (abdominal) surface of the tendinous part of the diaphragm. The right artery passes behind the inferior vena cava, the left artery—behind the oesophagus. Along its course the phrenic artery divides into three branches.

(a) The **anterior branch** supplies the anterior parts of the diaphragm and anastomoses with the musculophrenic artery.

(b) The **posterior branch** supplies the posterior parts of the diaphragm and anastomoses with the intercostal arteries.

(c) The **superior suprarenal artery** *(arteria suprarenalis superior)* is a tiny vessel arising from the initial part of the phrenic artery and supplying the suprarenal gland. Along its course it sends small

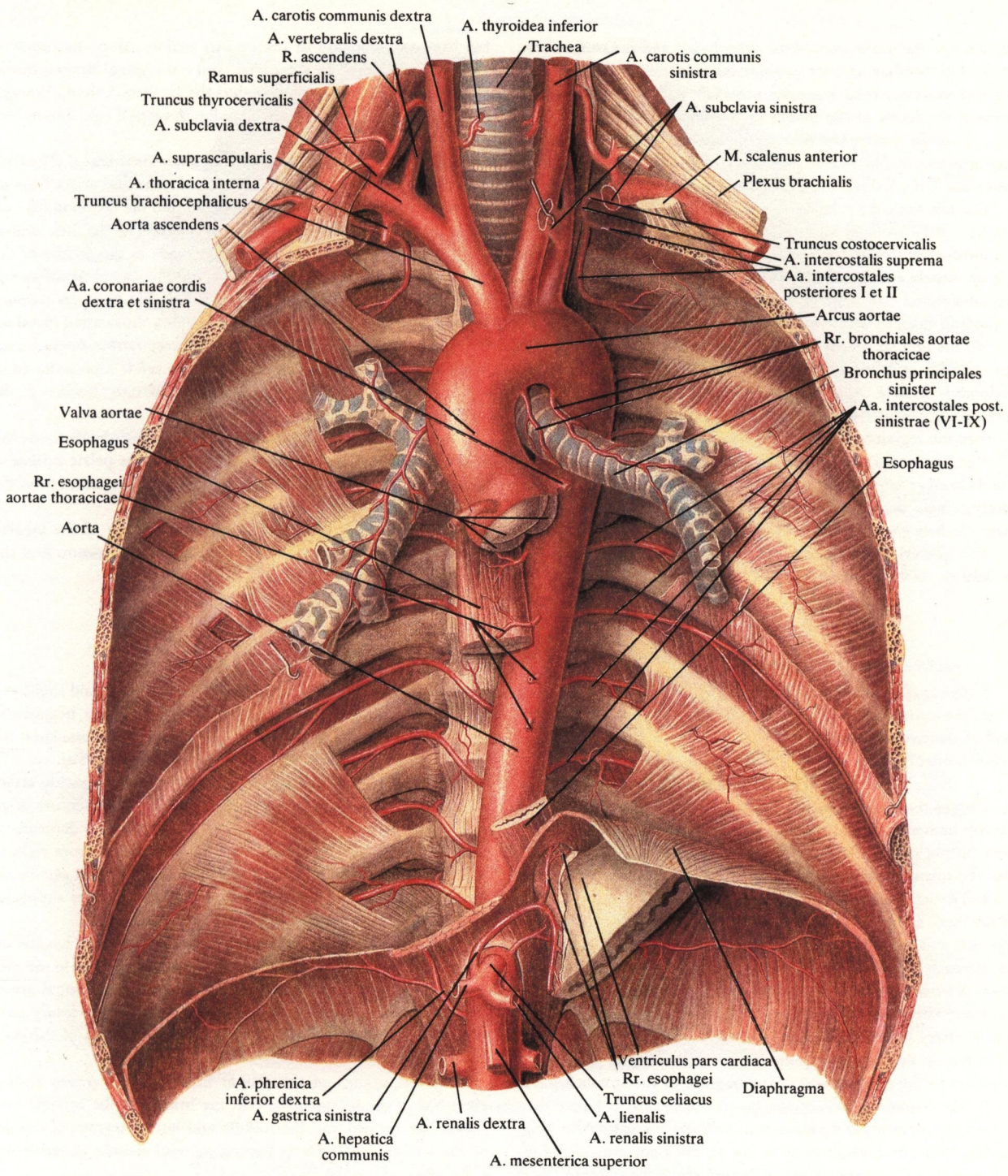

636. *Descending thoracic aorta (aorta thoracica);* anterior aspect (½).

(The heart, lungs, and lower part of the oesophagus are removed; the parietal pleura and the endothoracic fascia are removed.)

branches to the lower parts of the oesophagus and the peritoneum.

2. The **lumbar arteries** *(arteriae lumbales)* (Fig. 637) are four pairs of vessels arising from the posterior wall of the abdominal aorta at the levels of the bodies of the upper four lumbar vertebrae. They stretch transversely in the lateral direction, the upper two arteries passing behind the crura of the diaphragm and the lower two lying behind the psoas major muscle.

On reaching the transverse processes of the vertebrae each lumbar artery gives off a posterior branch *(ramus dorsalis)*.

Further on the lumbar arteries pass behind the quadratus lumborum muscle and supply it with blood; then they run to the anterior abdominal wall between the external oblique and transversus abdominis muscles and reach the rectus abdominis muscle.

All the lumbar arteries anastomose with one another and with the superior and inferior epigastric arteries supplying the rectus abdominis muscle. Along their course the lumbar arteries send small branches to the subcutaneous fat and skin, which anastomose in the region of the linea alba with the contralateral arteries. The lumbar arteries also anastomose with the intercostal arteries, the iliolumbar artery *(arteria iliolumbalis)*, the deep circumflex iliac artery *(arteria circumflexa ilium profunda)*, and the superior gluteal artery *(arteria glutea superior)*.

The **posterior branch** *(ramus dorsalis arteriae lumbalis)* passes backwards to the posterior surface of the trunk to the muscles of the back and the skin in the lumbar region. Along its course it sends a small vessel to the spinal cord—the **spinal branch** *(ramus spinalis arteriae lumbalis)* which enters the vertebral column through the intervertebral foramen and supplies the spinal cord and its meninges.

3. The **median sacral artery** *(arteria sacralis mediana)* (Fig. 637) is a direct continuation of the abdominal aorta and arises from its posterior wall slightly above the division into the common iliac arteries *(arteriae iliacae communes)*, i.e. on the level of the fifth lumbar vertebra. It is a small vessel which descends in the middle of the pelvic surface of the sacrum and ends on the coccyx in the **coccygeal glomus** *(glomus coccygeum)* (see *Vol. III, The Endocrine Glands*).

In the region of the fifth lumbar vertebra the median sacral artery gives rise to a paired **fifth lumbar artery** *(arteria lumbalis ima)* supplying the iliopsoas muscle. The artery sends a posterior (dorsal) branch which takes part in supplying the deep muscles of the back and the spinal cord.

The median sacral artery gives off similar but smaller branches at the level of each vertebra, which ramify on the pelvic surface of the sacrum and anastomose with the analogous branches from the lateral sacral arteries *(arteriae sacrales laterales)*.

A few branches arise from the lower segment of the median sacral artery; they supply the lower parts of the rectum and the loose areolar tissue surrounding it.

THE VISCERAL BRANCHES

I. The **coeliac artery** *(truncus celiacus)* (Figs 636–639) is a short vessel measuring 1–2 cm in length which arises from the anterior wall of the aorta at the level of the twelfth thoracic vertebra, the upper border of the body of the first lumbar or lower border of the twelfth thoracic vertebra, at the exit of the aorta from the aortic opening of the diaphragm. The artery is directed to the front and divides immediately into three branches: the left gastric artery *(arteria gastrica sinistra)*, the hepatic artery *(arteria hepatica communis)*, and the splenic artery *(arteria lienalis)*.

1. The **left gastric artery** *(arteria gastrica sinistra)* is the smallest of the three arteries arising from the coeliac artery. It runs slightly upwards and to the left, and on approaching the cardiac portion of the stomach it gives off a few small **oesophageal branches** *(rami esophagei arteriae gastricae sinistrae)*; it then descends to the right along the lesser curvatures of the stomach to anastomose with the right gastric artery *(arteria gastrica dextra)* from the hepatic artery. Along its course on the lesser curvature the left gastric artery sends small branches to the anterior and posterior walls of the stomach.

2. The **hepatic artery** *(arteria hepatica communis)* is larger than the left gastric artery and measures up to 4 cm in length. After originating from the coeliac artery it lies on the right crus of the diaphragm and then runs on the upper border of the pancreas from left to right to enter the lesser omentum; there it divides into two branches: the proper hepatic artery and the gastroduodenal artery.

(a) The **proper hepatic artery** *(arteria hepatica propria)*, after arising from the hepatic artery, extends to the porta hepatis in the hepatoduodenal ligament to the left of the bile duct and slightly to the front of the portal vein. On reaching the porta hepatis the proper hepatic artery divides into the left and right branches; the right branch gives rise to the cystic artery *(arteria cystica)*.

The proper hepatic artery gives rise to the **right gastric artery** *(arteria gastrica dextra)*—a small vessel which can sometimes originate from the hepatic artery. The right gastric artery descends to the lesser curvature of the stomach, passes along it from right to left, and anastomoses with the left gastric artery *(arteria gastrica sinistra)*. The right gastric artery gives off some branches supplying the anterior and posterior walls of the stomach.

In the porta hepatis the **right branch of the proper hepatic artery** *(ramus dexter)* sends the following vessels: **branches to the caudate lobe** *(arteriae lobi caudati)*, and the **anterior segmental artery** *(arteria segmenti anterioris)* and the **posterior segmental artery** *(arteria segmenti posterioris)* to the corresponding segments of the right lobe of the liver.

The **left branch of the proper hepatic artery** *(ramus sinister)* gives rise to the following vessels: the **branch to the caudate lobe** *(ramus lobi caudati)* and the **middle** and **lateral segmental arteries** of the left lobe of the liver (*arteria segmenti medialis* et *arteria segmenti lateralis*).

(b) The **gastroduodenal artery** *(arteria gastroduodenalis)* is quite a strong vessel descending from the hepatic artery behind the pyloric portion of the stomach which it crosses. It divides into two vessels: the superior pancreaticoduodenal artery *(arteria pancreati-*

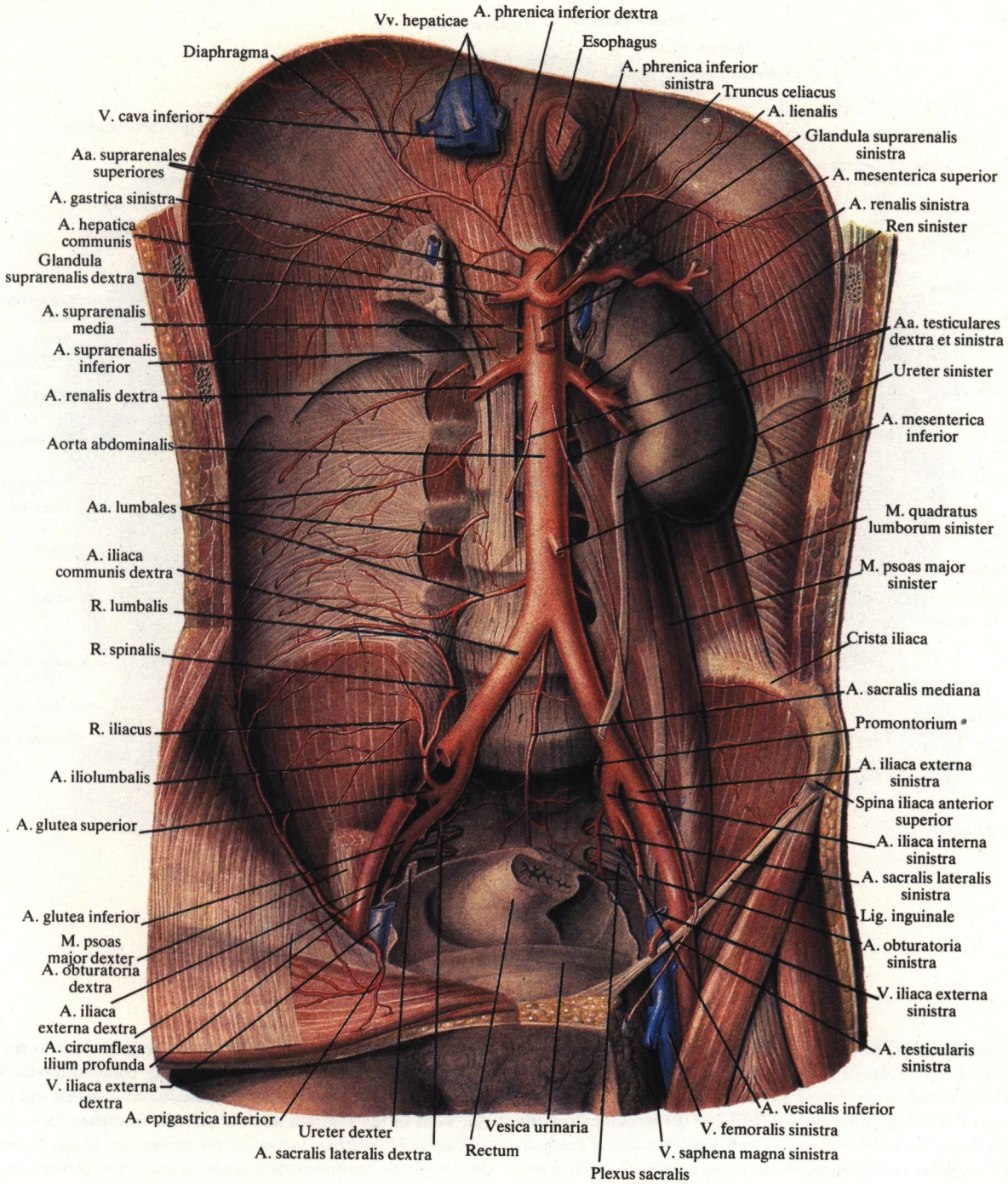

637. ***Abdominal aorta (aorta abdominalis);*** anterior aspect ($^2/_5$).

(The stomach, small and large intestine, liver, pancreas, and right kidney with the ureter are removed; the parietal peritoneum, endo-abdominal fascia, and inferior vena cava and its branches are removed.)

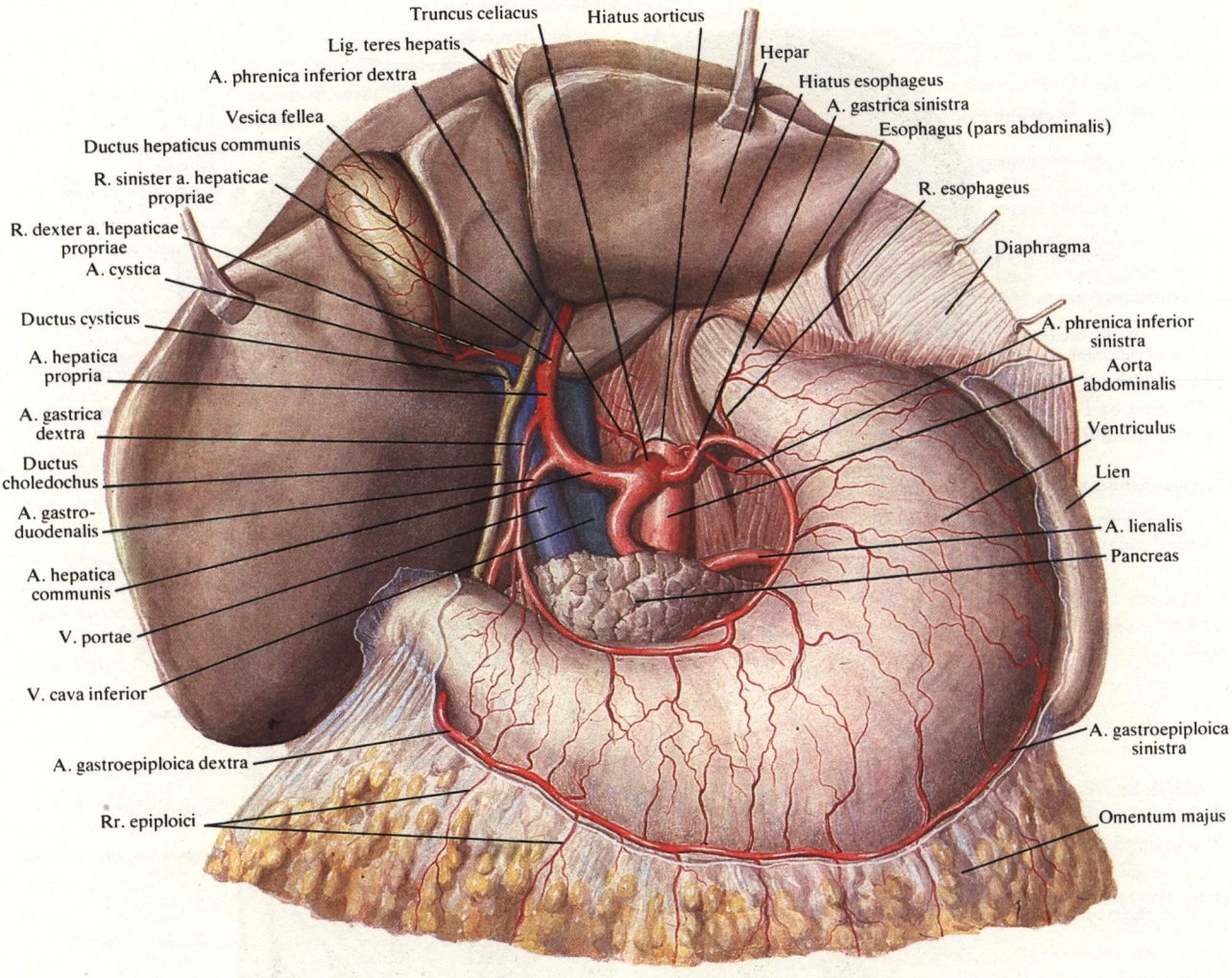

638. ***Arteries of abdominal organs;*** anterior aspect ($^3/_5$).

(The liver is pulled upwards; the lesser omentum is removed.)

coduodenalis superior) (sometimes more than one) and the right gastro-epiploic artery *(arteria gastro-epiploica dextra)*. The superior pancreaticoduodenal artery forms an arch between the head of the pancreas and the adjoining medial border of the second part of the duodenum. It then descends, giving off along its course the **pancreatic branches** *(rami pancreatici arteriae pancreaticoduodenalis superioris)* and the **duodenal branches** *(rami duodenales arteriae pancreaticoduodenalis superioris)*, anastomoses at the lower border of the third part of the duodenum with the inferior pancreaticoduodenal artery *(arteria pancreaticoduodenalis inferior)* which is a branch of the superior mesenteric artery *(arteria mesenterica superior)*.

The **right gastro-epiploic artery** *(arteria gastroepiploica dextra)* is a continuation of the gastroduodenal artery. It runs to the left along the greater curvature of the stomach between the layers of the greater omentum, sending branches to the anterior and posterior walls of the stomach and the **omental branches** *(rami epiploici arteriae gastroepiploicae dextrae)* to the greater omentum. In the region of the greater curvature it anastomoses with the left gastro-epiploic artery *(arteria gastroepiploica sinistra)* which is a branch of the splenic artery *(arteria lienalis)*.

3. The **splenic artery** *(arteria lienalis)* (Fig. 639) is the largest branch of the coeliac artery. It runs to the left and lies behind the upper border of the pancreas together with the splenic vein. On reaching the tail of the pancreas it enters the gastrosplenic liga-

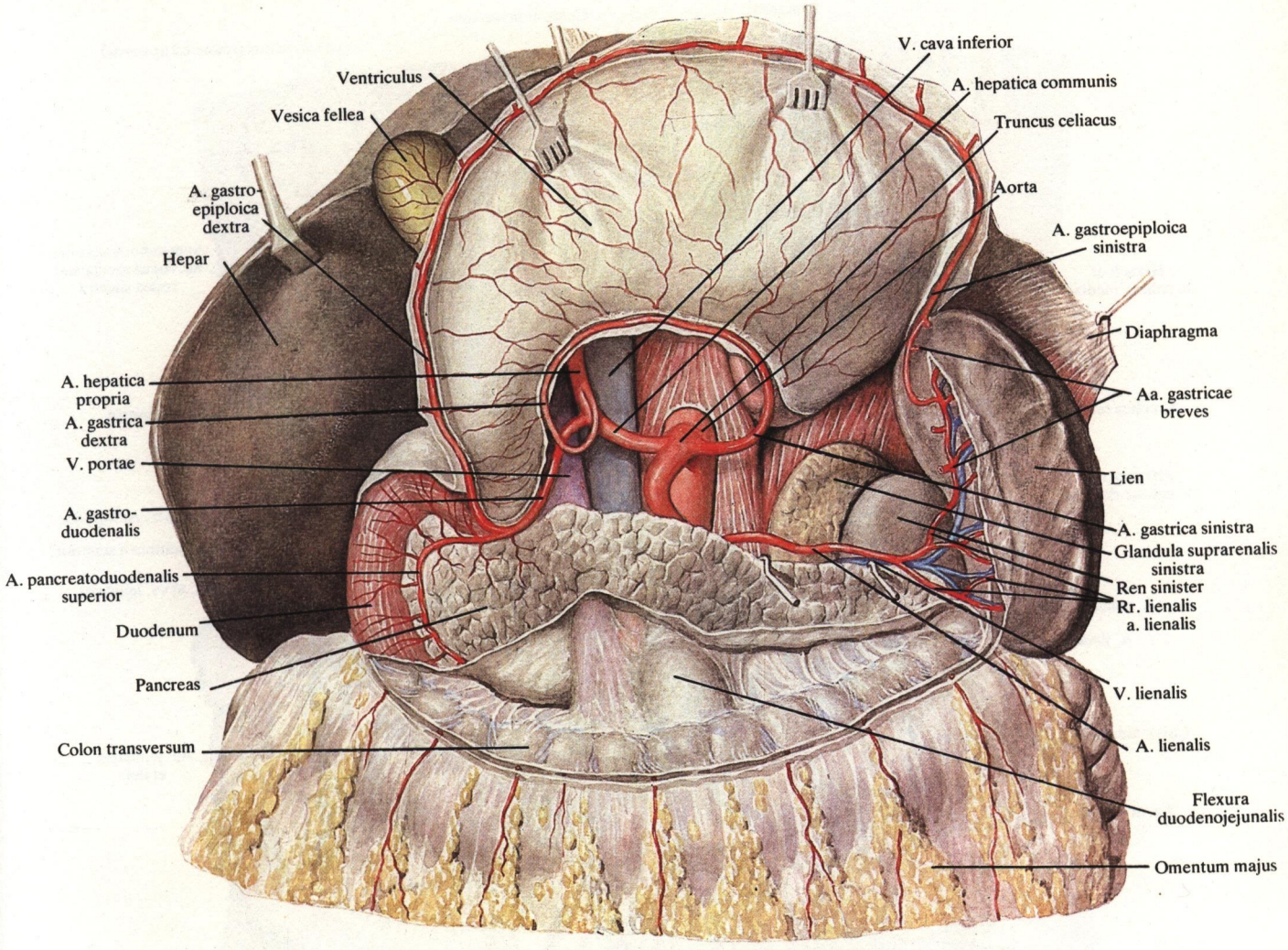

639. ***Arteries of abdominal organs;*** anterior aspect ($^3/_5$).

(The stomach is reflected upwards; the peritoneum is partly removed.)

ment and divides into terminal branches which pass to the spleen.

The splenic artery gives off the following branches which supply the pancreas, stomach, and greater omentum.

(a) The **pancreatic branches** *(rami pancreatici arteriae lienalis)* arise from the splenic artery along its length and enter the parenchyma of the gland. They are designated the **dorsal pancreatic artery** *(arteria pancreatica dorsalis)*, the **great pancreatic artery** *(arteria pancreatica magna)*, and the **artery of the tail of the pancreas** *(arteria caudae pancreatis)*.

(b) The **splenic branches** *(rami lienales arteriae lienalis)*, 4 to 6 in number, are the terminal branches of the splenic artery and enter the parenchyma of the spleen through the hilum.

(c) The **short gastric arteries** *(arteriae gastricae breves)* are 3 to 7 small vessels which arise from the terminal part of the splenic artery, pass in the gastrosplenic ligament to the fundus of the stomach, and anastomose with the other gastric arteries.

(d) The **left gastro-epiploic artery** *(arteria gastroepiploica sinistra)* arises from the splenic artery next to the origin of the terminal branches to the spleen and descends in front of the pancreas. On reaching the greater curvature of the stomach the left gastro-epiploic artery runs along it from left to right between the layers of the greater omentum. At the junction of the left and middle thirds of the greater curvature it anastomoses with the right gastro-epiploic artery (a branch of the gastroduodenal artery). Along its

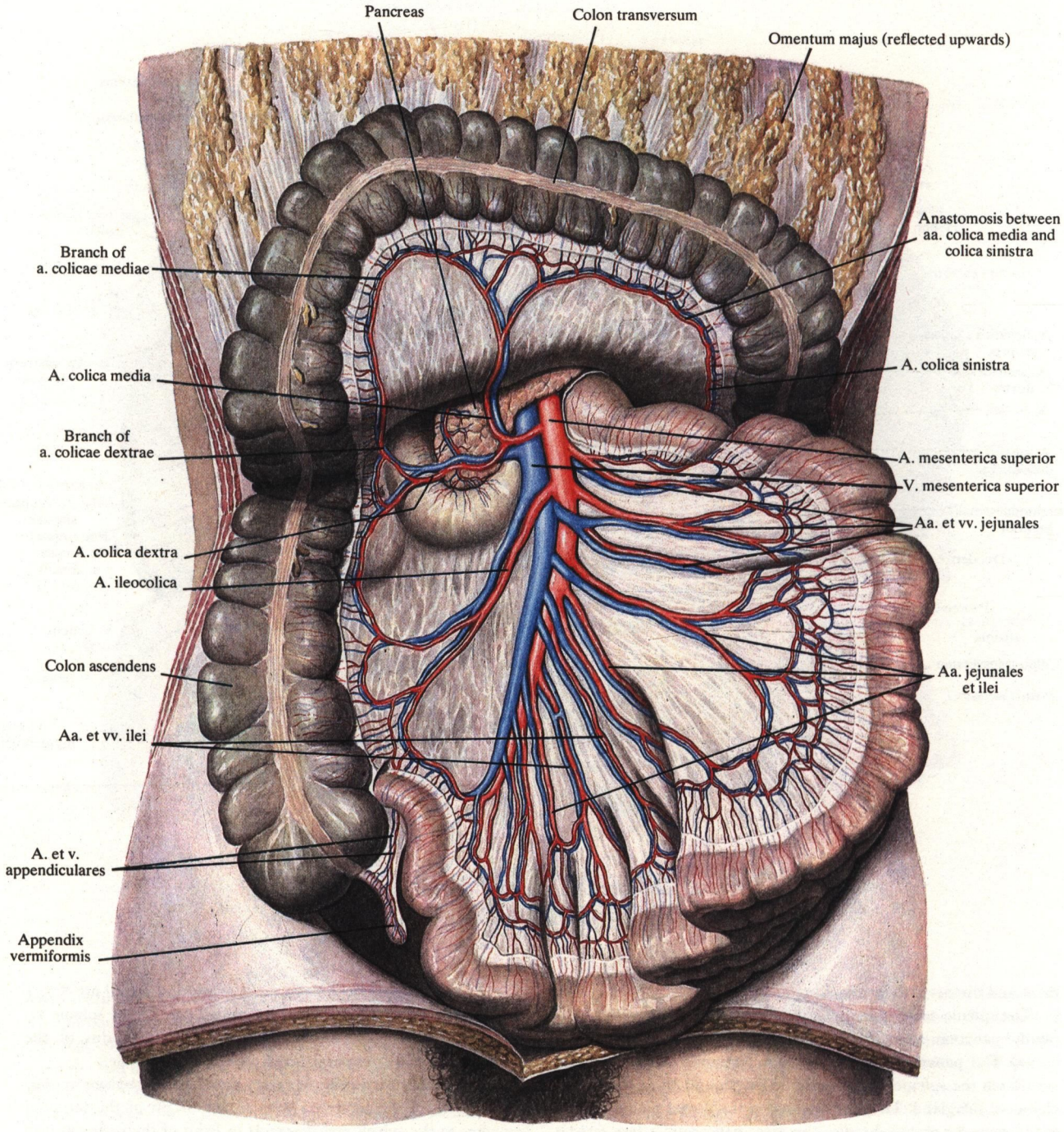

640. *Arteries and veins of small and large intestine;* anterior aspect ($^1/_3$).

(The loops of the small intestine are drawn aside to the left; the transverse colon is pulled upwards; the visceral peritoneum is partly removed.)

641. *Vessels of mesentery* (specimen prepared by R. Sinelnikov). (Photograph.)

(Area of totally stained specimen of arteries, veins, lymph glands and vessels of a newborn's mesentery.)

1—mesenteric lymph glands
2—wall of small intestine
3—gastric arteries
4—intestinal veins

course the left gastro-epiploic artery sends small branches to the anterior and posterior surfaces of the stomach and to the greater omentum (Figs 638, 639).

II. The **superior mesenteric artery** *(arteria mesenterica superior)* (Figs 637, 640-642) is a large vessel arising from the anterior wall of the aorta slightly (1-3 cm) below the coeliac artery behind the pancreas.

On coming out from under the lower border of the gland the superior mesenteric artery runs downwards and to the right. Together with the superior mesenteric vein which stretches to the right of it, the artery lies on the anterior surface of the fourth (horizontal) part of the duodenum to cross it transversely immediately to the right of the duodenojejunal flexure. At the root of the mesentery the superior mesenteric artery passes between the mesenteric layers forming an arch convex to the left, and reaches the right iliac fossa.

Along its course the superior mesenteric artery sends branches to the small intestine (except for the first part of the duodenum), to the caecum with the vermiform appendix, to the ascending and partly to the transverse colon.

The following vessels arise from the superior mesenteric artery.

1. The **inferior pancreaticoduodenal artery** *(arteria pancreaticodu-*

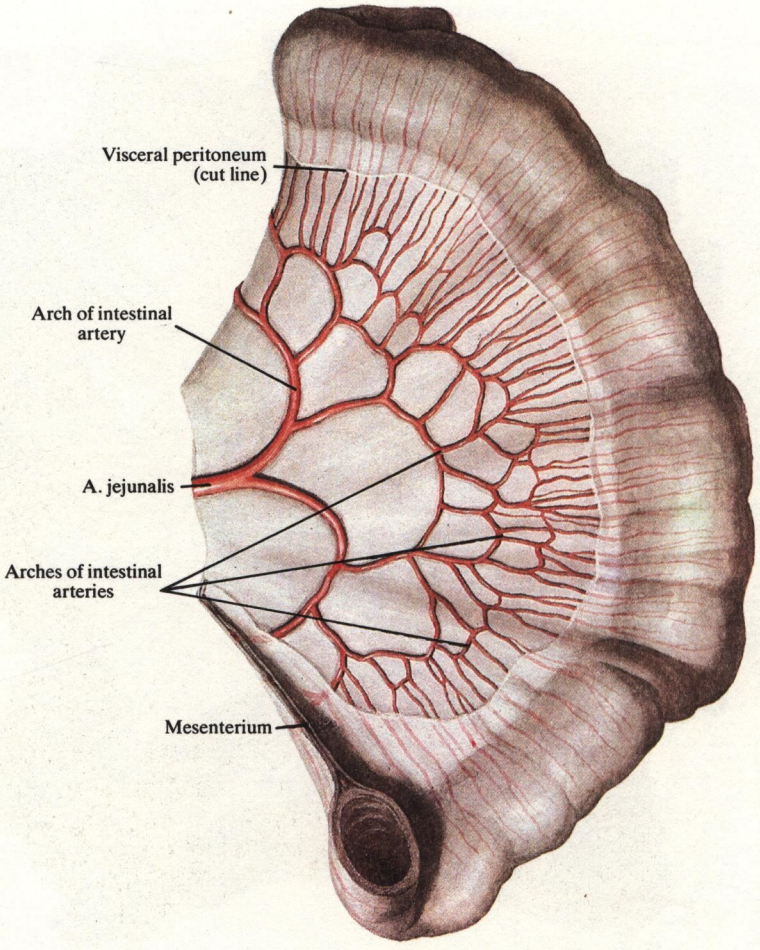

642. *Arteries of loop of small intestine* ($^1/_2$).

odenalis inferior) (sometimes more than one) arises from the right border of the beginning of the superior mesenteric artery, runs downwards and to the right on the anterior surface of the pancreas and arches over its head at the junction with the duodenum. The inferior pancreaticoduodenal artery sends small branches to the pancreas and duodenum and anastomoses with the superior pancreaticoduodenal artery, which is a branch of the gastroduodenal artery.

2. The branches to the small intestine, up to 15 in number, arise one by one from the convexity of the superior mesenteric artery. They stretch between the layers of the mesentery to the loops of the jejunum and ileum and are designated the **jejunal arteries** *(arteriae jejunales arteriae mesentericae superioris)* and the **ileal arteries** *(arteriae ilei arteriae mesentericae superioris)*. Along its course each branch divides into two vessels which anastomose with similar vessels formed from division of the adjacent branches. These anastomoses form arches, or arcades. The arches give rise to new vessels which also divide to form smaller secondary arches (arcades). Secondary arches, in turn, give rise to arteries which also divide to form arches of the third order, and so on. From the last, the extreme distal, tier of arches small straight branches arise which run directly to the walls of the loops of the small intestine and branches supplying the mesenteric lymph glands.

3. The **ileocolic artery** *(arteria ileocolica)* arises from the cranial half of the superior mesenteric artery, to the right of the root of the mesentery. It runs to the right and downwards under the parietal peritoneum of the posterior abdominal wall to the end of the ileum and to the caecum and divides into two branches supplying the caecum, the beginning of the colon, and the terminal part of the ileum.

The following branches originate from the ileocolic artery.

(a) The **anterior** and **posterior caecal branches** (*arteriae cecales*

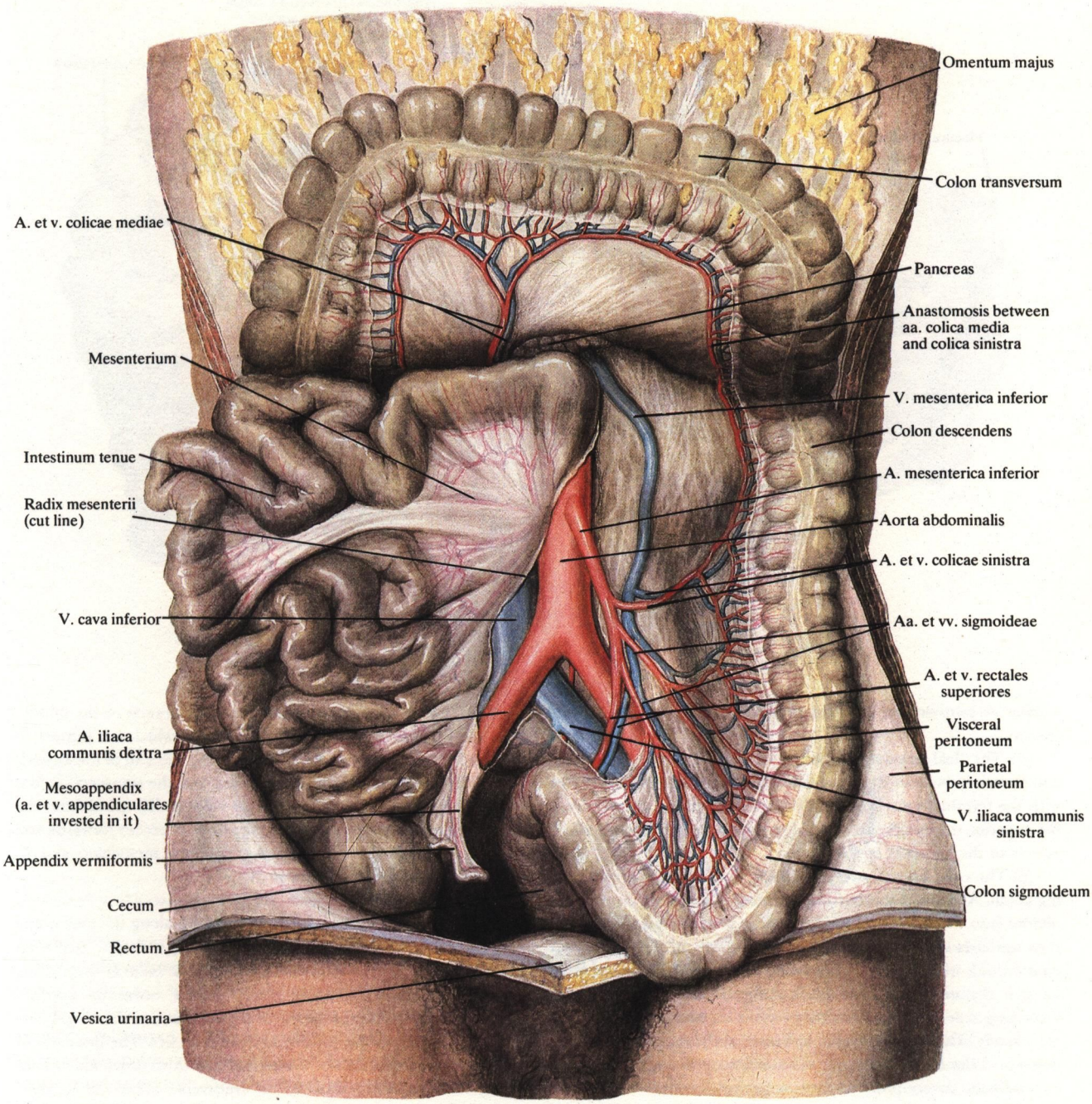

643. *Arteries and veins of large intestine;* anterior aspect ($^1/_3$).

(The loops of the small intestine are drawn aside to the right; the transverse colon is reflected upwards, the pelvic colon is reflected downwards.)

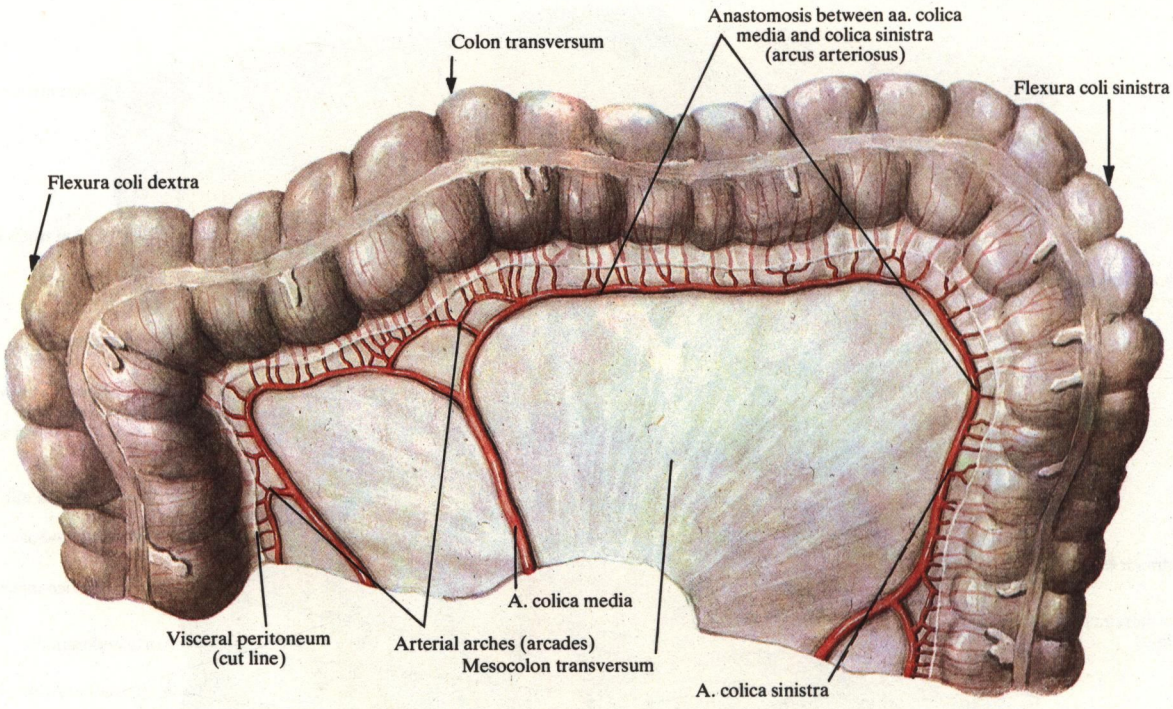

644. *Arteries of transverse colon* ($^1/_3$).

anterior et *posterior*) are directed to the respective surfaces of the caecum.

(b) The **ileal branch** is a continuation of the ileocolic artery and stretches downwards to the ileocaecal junction, where it unites with the terminal vessels of the ileal arteries, arising directly from the superior mesenteric artery, to form an arch which sends small vessels to the end part of the ileum.

(c) The **colic branch** stretches to the right towards the ascending colon. At some distance from the medial border of the colon it divides into two branches: the **ascending branch** *(ramus ascendens)* runs upwards along the medial border of the ascending colon and anastomoses with the right colic artery *(arteria colica dextra)* to form an arch; the other branch descends along the medial border of the ascending colon and anastomoses (forms an arch) with the ileocolic artery. The arches give rise to vessels supplying the ascending colon and the caecum; the vermiform process is supplied by the **appendicular artery** *(arteria appendicularis)*.

4. The **right colic artery** *(arteria colica dextra)* arises from the right side of the upper third of the superior mesenteric artery, at the level of the root of the transverse mesocolon, and stretches almost transversely to the right towards the medial border of the ascending colon. At some distance from the colon it gives off an ascending and a descending branch. The descending branch anastomoses with the branch of the ileocolic artery, while the ascending branch anastomoses with the right branch of the middle colic artery *(arteria colica media)*. The arches which are formed as the result of the anastomoses send vessels to the wall of the ascending colon, the right flexure of the colon, and the transverse colon.

5. The **middle colic artery** *(arteria colica media)* arises from the beginning of the superior mesenteric artery, stretches forwards and to the right between the layers of the transverse mesocolon, and divides into a right and a left branch.

The right branch anastomoses with the ascending branch of the right colic artery; the left branch, passing along the mesenteric border of the transverse colon, anastomoses with the ascending branch of the left colic artery *(arteria colica sinistra)* originating from the inferior mesenteric artery *(arteria mesenterica inferior)*. Anastomosing in this manner with the branches of the neighbouring arteries, the middle colic artery forms arches. The branches of these arches form arches of the second and third order which send straight vessels to the walls of the transverse colon and its right and left flexures.

III. The **inferior mesenteric artery** *(arteria mesenterica inferior)* (Figs 637, 643, 644) takes origin from the anterior wall of the abdominal aorta at the level of the lower border of the third lumbar vertebra. It stretches behind the peritoneum to the left and downwards and divides into three branches.

1. The **superior left colic artery** *(arteria colica sinistra)* lies be-

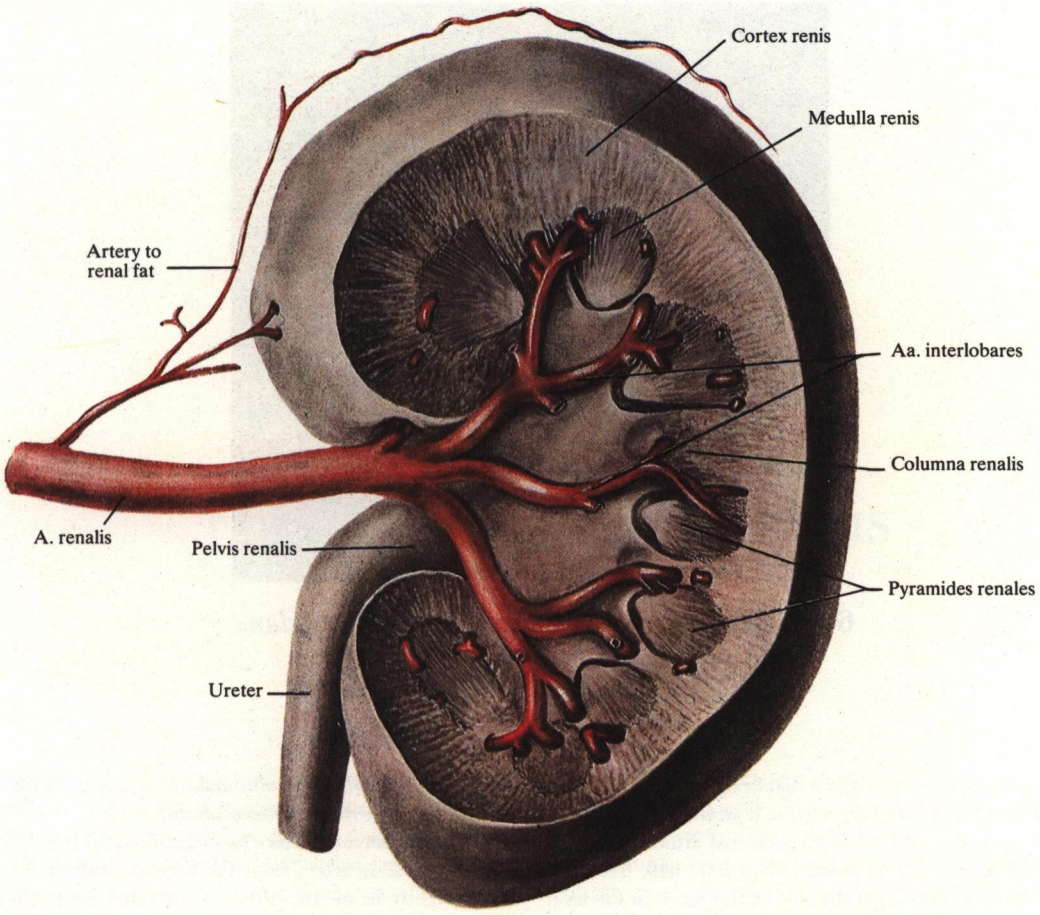

645. *Left renal artery (arteria renalis) and its branches* ($^1/_1$).

(Part of the kidney parenchyma is removed; a coloured medium is injected into the vessels which are dissected.)

hind the peritoneum in the left mesenteric sinus in front of the left ureter and the left testicular (ovarian) artery (*arteria testicularis* s. *ovarica, sinistra*) and divides into an ascending and a descending branch. The ascending branch anastomoses with the left branch of the middle colic artery to form an arch; it supplies the left part of the transverse colon and the left colic flexure. The descending branch anastomoses with the inferior left colic artery and supplies the descending colon.

2. The **inferior left colic artery** *(arteria sigmoidea)* (sometimes more than one) descends first behind the peritoneum and then between the layers of the pelvic mesocolon; it anastomoses with the branches of the superior left colic artery and the superior rectal artery to form arches which give off branches supplying the pelvic colon.

3. The **superior rectal artery** *(arteria rectalis superior)* is the terminal branch of the inferior mesenteric artery; it runs downwards and divides into two branches, one of which anastomoses with a branch of the inferior left colic artery and supplies the lower parts of the pelvic colon, while the other branch extends into the cavity of the true pelvis, crosses the front of the left common iliac artery *(arteria iliaca communis sinistra)*, runs between the layers of the pelvic mesocolon, and divides into a right and left branches which supply the ampulla of the rectum. In the wall of the rectum they anastomose with the middle rectal artery *(arteria rectalis media)* which is a branch of the internal iliac artery *(arteria iliaca interna)*.

IV. The **middle suprarenal artery** *(arteria suprarenalis media)* is a small paired vessel which arises from the side of the aorta a little below the origin of the superior mesenteric artery. It runs straight

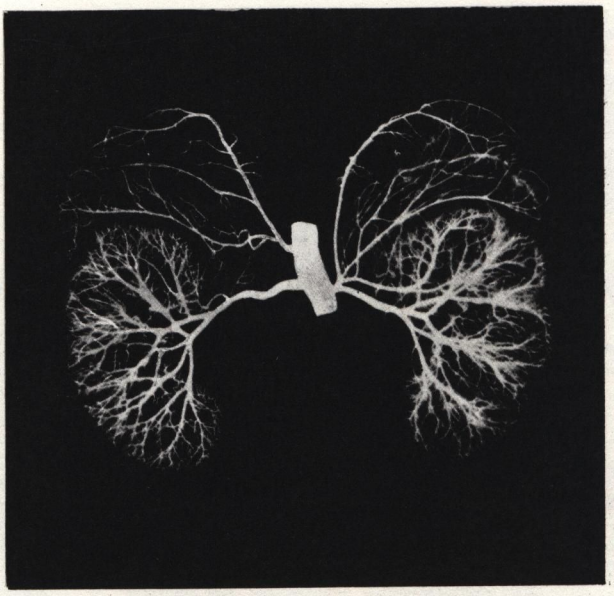

646. *Vessels of the kidneys and suprarenal glands;* anterior aspect.

(A coloured medium is injected into the vessels.)

across laterally, crosses the crus of the diaphragm, and approaches the suprarenal gland in whose parenchyma it anastomoses with the branches of the superior and inferior suprarenal arteries.

V. The **renal artery** *(arteria renalis)* (Figs 637, 645, 646) is a large paired vessel. It arises from the side of the aorta on the level of the second lumbar vertebra, almost at a right angle, 1-2 cm below the origin of the superior mesenteric artery. The right renal artery is slightly longer than the left because the aorta is to the left of the midline of the spine; the right renal artery runs to the kidney behind the inferior vena cava.

Before reaching the hilum of the kidney each renal artery gives off a small **inferior suprarenal artery** *(arteria suprarenalis inferior)* which penetrates the parenchyma of the suprarenal gland and anastomoses in it with the branches of the middle and superior suprarenal arteries.

In the hilum of the kidney the renal artery divides into an anterior and a posterior branch (*rami anterior* et *posterior arteriae renalis*). The anterior branch sends arteries to the four segments of the kidneys: the apical segmental artery *(arteria segmenti superioris arteriae renalis)*—to the apical segment, the upper (anterior) segmental artery *(arteria segmenti anterioris superioris arteriae renalis)*—to the upper (anterior) segment, the lower (anterior) segmental artery *(arteria segmenti anterioris inferioris arteriae renalis)*—to the lower (anterior) segment, and the lower segmental artery *(arteria segmenti inferioris arteriae renalis)*—to the lower segment of the kidney. The posterior branch of the renal artery stretches to the posterior segment of the kidney as the posterior segmental artery *(arteria segmenti posterioris arteriae renalis)* and on its way gives off the ureteric branch *(ramus uretericus arteriae renalis)*.

VI. The **testicular artery** *(arteria testicularis)* (Fig. 637) is a small paired vessel. It arises from the anterior wall of the abdominal aorta slightly below the origin of the renal artery (in some cases both testicular arteries arise by a common trunk). The testicular artery stretches downwards and laterally, lies on the psoas major muscle, crosses on its way the ureter and, above the arcuate line, the external iliac artery. Along its course the testicular artery sends small branches to the renal fat and to the ureter, the **ureteric branches** *(rami ureterici arteriae testicularis)*, and then runs to the deep inguinal ring. Together with the vas deferens it passes along the inguinal canal into the scrotum in which it breaks out into several small branches passing into the parenchyma of the testis and the epididymis.

Along its course the testicular artery anastomoses with the artery to the cremaster *(arteria cremasterica)* which is a branch of the inferior epigastric artery *(arteria epigastrica inferior)* and with the **artery of the vas deferens** *(arteria ductus deferentis)* which is a branch of the interior iliac artery *(arteria iliaca interna)*.

The **ovarian artery** *(arteria ovarica)* in females corresponds to the male testicular artery; it passes between the layers of the broad ligament of the uterus, along its free border, and sends small branches to the uterine tube and the hilum of the ovary. The terminal branch of the ovarian artery anastomoses with the ovarian branch of the uterine artery *(ramus ovaricus arteriae uterinae)*.

THE ARTERIES OF THE PELVIS

Arteriae pelvis

THE COMMON ILIAC ARTERY

The **common iliac artery** *(arteria iliaca communis)* (Figs 581, 637, 647–650) is a paired vessel originating from bifurcation of the abdominal aorta. The common iliac arteries diverge at an angle and run inferolaterally. The angle is somewhat larger in females than in males. The common iliac artery measures 5 to 7 cm in length. At the level of the sacro-iliac joint it divides into two branches: the external iliac artery *(arteria iliaca externa)* and the internal iliac artery *(arteria iliaca interna)*.

Along its course the common iliac artery sends small branches to the lymph glands, ureter, and psoas major muscle.

THE EXTERNAL ILIAC ARTERY

The **external iliac artery** *(arteria iliaca externa)* (Figs 581, 637, 647, 650) is a paired vessel. After originating from the common iliac artery as a large trunk it stretches behind the peritoneum on the medial border of the psoas major muscle forwards and downwards, and then passes under the inguinal ligament into the lacuna vasorum in which it lies lateral to the external iliac vein. On emerging from the lacuna onto the thigh it continues as the femoral artery *(arteria femoralis)*.

The external iliac artery gives off the following branches.

1. **Muscular branches** to the psoas major muscle.

2. The **inferior epigastric artery** *(arteria epigastrica inferior)* arises by a small trunk from the anterior wall of the external iliac artery, before the latter enters the lacuna vasorum, and then runs upwards and medially on the posterior surface of the abdominal wall between the peritoneum and the transversalis fascia. At first the inferior epigastric artery runs on the posterior wall of the inguinal canal; ascending, it penetrates the sheath of the rectus abdominis muscle and stretches between the muscle and the posterior wall of the sheath, sends branches to them, and at the level of the umbilicus divides into several vessels which anastomose with the superior epigastric artery *(arteria epigastrica superior)* which is a branch of the internal mammary artery *(arteria thoracica interna)*.

Along its course the inferior epigastric artery anastomoses with the terminal branches of the four or five lower posterior intercostal arteries *(arteriae intercostales posteriores)* and the lumbar arteries *(arteriae lumbales)* which also penetrate the sheath of the rectus abdominis muscle.

(a) The **pubic branch** *(ramus pubicus arteriae epigastricae inferioris)* is a small vessel arising at the very beginning of the inferior epigastric artery and running on the posterior surface of the pubis to the pubic symphysis. Along its course it anastomoses with the contralateral pubic branch and with the pubic branch of the obturator artery *(ramus pubicus arteriae obturatoriae)* and supplies the lower portions of the rectus and pyramidalis muscles.

(b) The **artery to the cremaster** *(arteria cremasterica)* in males or the **artery to the round ligament of the uterus** *(arteria ligamenti tere-*

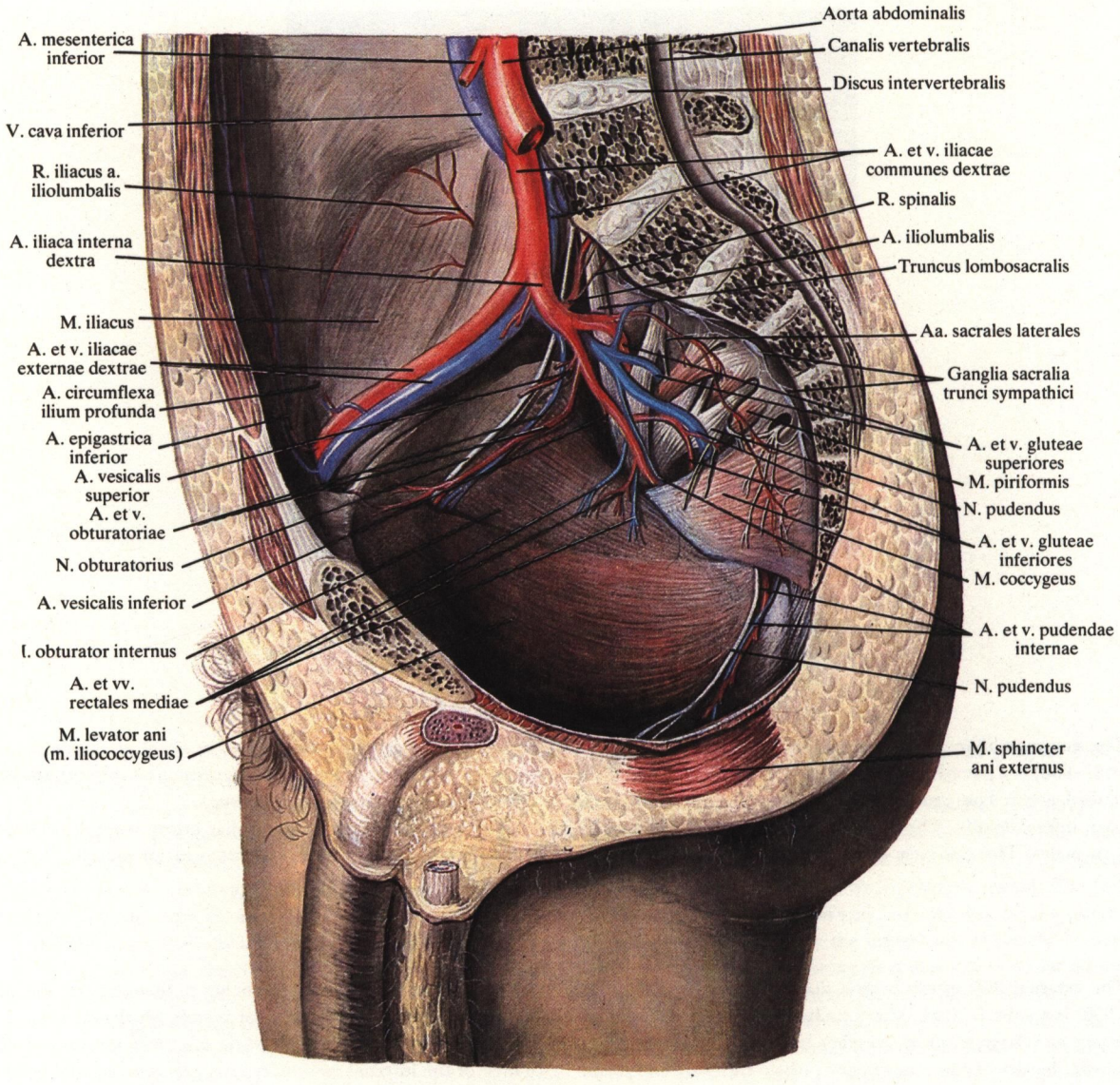

647. ***Arteries, veins, and nerves of cavity of pelvis;*** from right side ($^2/_3$).

(Sagittal section made slightly to the left of the midplane; the viscera are removed.)

tis uteri) in females, is thinner than the pubic branch, above which it arises from the inferior epigastric artery. It passes through the deep inguinal ring into the inguinal canal, becomes a component of the spermatic cord, and descends with it into the scrotum. It supplies the cremaster muscle and all the tunicae of the testis and anastomoses with the testicular artery *(arteria testicularis)* which is a branch of the abdominal aorta, with the external pudendal arteries *(arteriae pudendae externae)* which are branches of the femoral artery *(arteria femoralis)*, and with the artery of the vas deferens *(arteria ductus deferentis)* which is a branch of the internal iliac artery *(arteria iliaca interna)*. In females the artery runs together with the round ligament of the uterus to the labia majora.

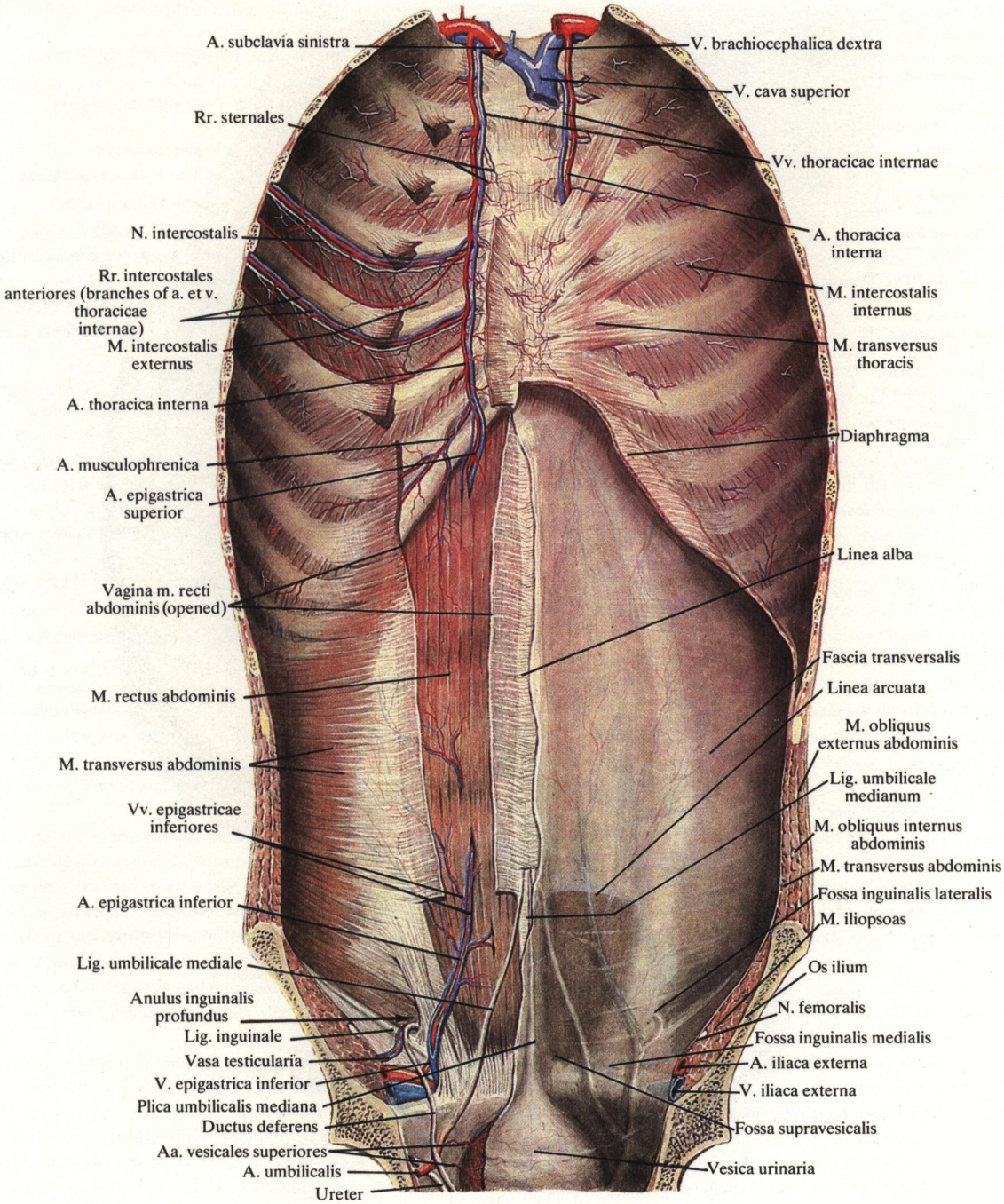

648. *Arteries and veins of anterior wall of trunk;* posterior aspect ($^1/_4$).

(The peritoneum and the posterior wall of the sheath of the rectus abdominis muscle are removed on the left.)

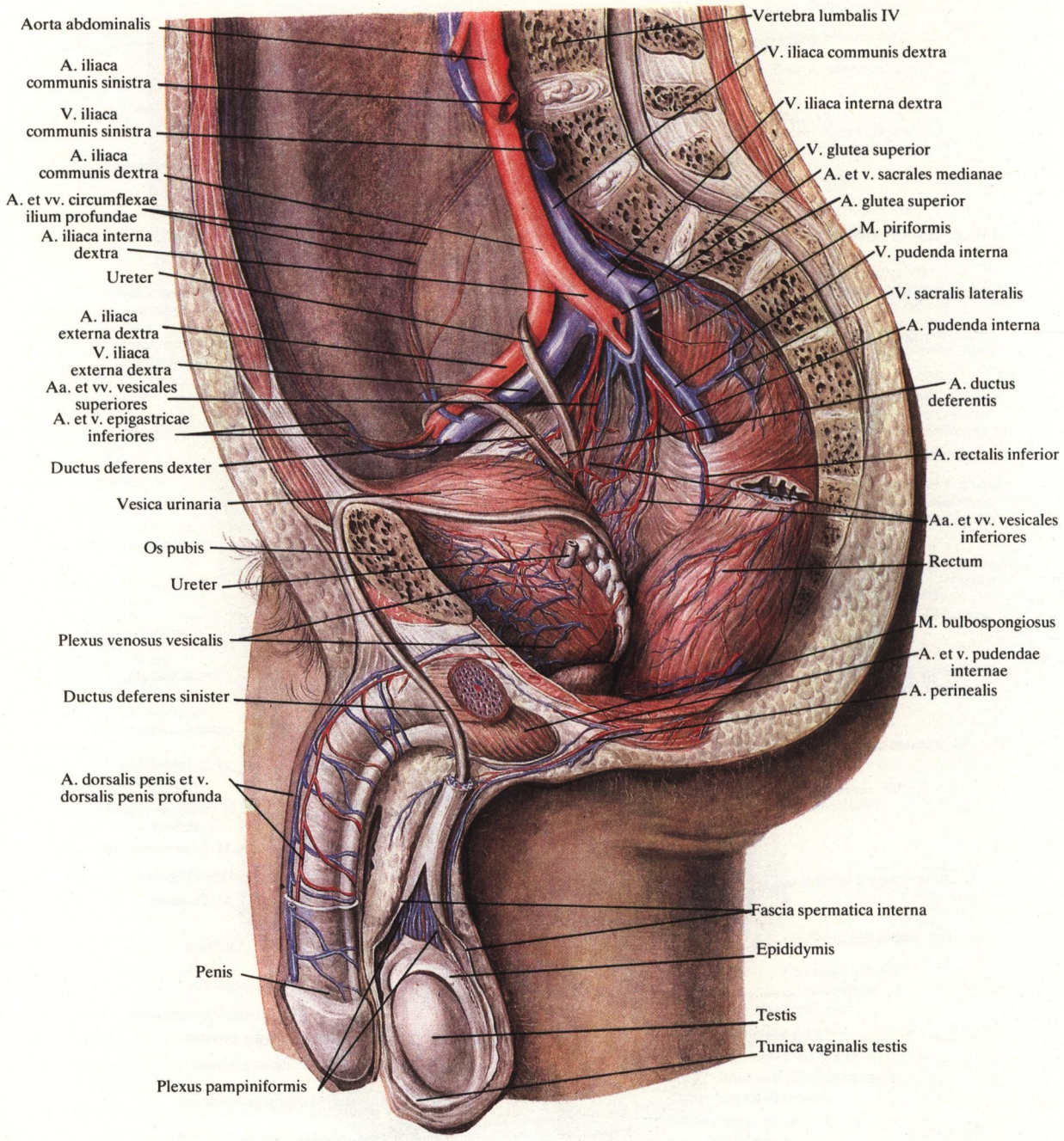

649. *Arteries and veins of organs of pelvis;* from left side ($^2/_3$).

(Sagittal section made to the left of the midplane; the peritoneum is removed; the rectum is pulled slightly to the left.)

3. The **deep circumflex iliac artery** *(arteria circumflexa ilium profunda)* arises from the lateral wall of the external iliac artery and ascends laterally along the inguinal ligament to the anterior superior iliac spine; then it runs on the iliac crest sending branches to the muscles of the anterolateral wall of the abdomen. On its way the deep circumflex iliac artery lies between the fascia iliaca and the transversalis fascia. The terminal branches of the artery anastomose with the iliac branch of the iliolumbar artery *(ramus iliacus arteriae iliolumbalis)*.

THE INTERNAL ILIAC ARTERY

The **internal iliac artery** *(arteria iliaca interna)* (Figs 581, 637, 647, 650) arises from the common iliac artery and descends into the cavity of the true pelvis along the line of the sacro-iliac joint. At the upper border of the greater sciatic foramen the artery divides into an anterior and a posterior trunk. The branches originating from these trunks run to the walls and organs of the true pelvis, in view of which parietal and visceral branches are distinguished.

THE VISCERAL BRANCHES

1. The **umbilical artery** *(arteria umbilicalis)* (Figs 648, 698) is one of the largest branches of the internal iliac artery in the embryonic period. It arises from the anterior trunk of this artery, runs forwards on the lateral wall of the pelvis, then on the lateral wall of the urinary bladder, and then ascends under the peritoneum (forming an overlying peritoneal fold) on the posterior surface of the anterior wall of the abdominal cavity to the umbilical region. There, together with the contralateral vessel, the umbilical artery becomes a component of the umbilical cord. After birth the umbilical artery obliterates for most of its length and transforms into the medial umbilical ligament *(ligamentum umbilicale mediale)*. The first portion of the vessel remains unobliterated and functions throughout life. It gives origin to the **superior vesical arteries** *(arteriae vesicales superiores)*, two to four in number, which run to the upper parts of the urinary bladder and the distal part of the ureter.

2. The **artery of the vas deferens** *(arteria ductus deferentis)* arises from the anterior trunk of the internal iliac artery, passes forwards to the vas deferens and there divides into two branches which run along it. One branch in company with the vas deferens becomes a component of the spermatic cord and anastomoses with the testicular artery *(arteria testicularis)*. Together with the spermatic cord it passes through the inguinal canal and reaches the epididymis. The other branch runs together with the vas deferens to the seminal vesicles.

The artery of the vas deferens corresponds to the **uterine artery** *(arteria uterina)* in the female which also arises from the anterior trunk of the internal iliac artery. The uterine artery stretches under the peritoneum forwards and medially in the root of the broad ligament to the lateral wall of the uterus at the level of the neck; on its way it crosses the ureter which is situated deeper. On approaching the wall of the uterus the artery divides into the descending **vaginal branch** *(arteria vaginalis)* and the ascending **uterine artery** *(arteria uterina)*. The vaginal branch passes on the anterolateral wall of the vagina and sends branches to it which anastomose with the contralateral branches. The uterine artery ascends on the lateral wall of the uterus to its angle; there it anastomoses with the ovarian artery *(arteria ovarica)* and gives off the **tubal branches** *(rami tubarii arteriae uterinae)* to the uterine tube and the **ovarian branches** *(rami ovarici arteriae uterinae)* to the ovary.

3. The **middle rectal artery** *(arteria rectalis media)*, a small vessel which is sometimes absent. It originates from the anterior trunk of the internal iliac artery in most cases independently, but sometimes from the **inferior vesical artery** *(arteria vesicalis inferior)* or the **internal pudendal artery** *(arteria pudenda interna)* and supplies the middle part of the rectum. It sends a few small branches to the prostate and the seminal vesicles. In the wall of the rectum the middle rectal artery anastomoses with superior and inferior rectal arteries (*arteriae rectales superior* et *inferior*).

4. The **internal pudendal artery** *(arteria pudenda interna)* arises from the anterior trunk of the internal iliac artery, stretches downwards and laterally, and leaves the true pelvis through the greater sacrosciatic foramen. After that it arches over the ischial spine, runs medially and forwards and again enters the true pelvis but through the lesser sciatic foramen, below the pelvic diaphragm, and enters the ischiorectal fossa. Running on the lateral wall of the fossa, the internal pudendal artery reaches the region of the posterior border of the urogenital diaphragm. It then passes forwards on the inferior pubic ramus and at the border of the superficial transversus perinei muscle pierces the urogenital diaphragm from the depth to the surface and divides into terminal branches.

(a) The **dorsal artery of the penis** *(arteria dorsalis penis)* is actually a direct continuation of the internal pudendal artery. Together with the contralateral artery it stretches on the fundiform ligament of the penis to both sides of the deep dorsal vein of the penis *(vena dorsalis penis profunda)* occupying the midline of the dorsum of the penis and reaches the glans penis, sending branches to the scrotum and the corpora cavernosa.

(b) The **artery of the bulb of the penis** *(arteria bulbi penis)* in males, or the **artery of the vestibule** *(arteria bulbi vestibuli vaginae)* in females, supplies the bulb of the penis and the bulbospongiosus muscle (in males) and other muscles of the perineum.

(c) The **urethral artery** *(arteria urethralis)* enters the corpus

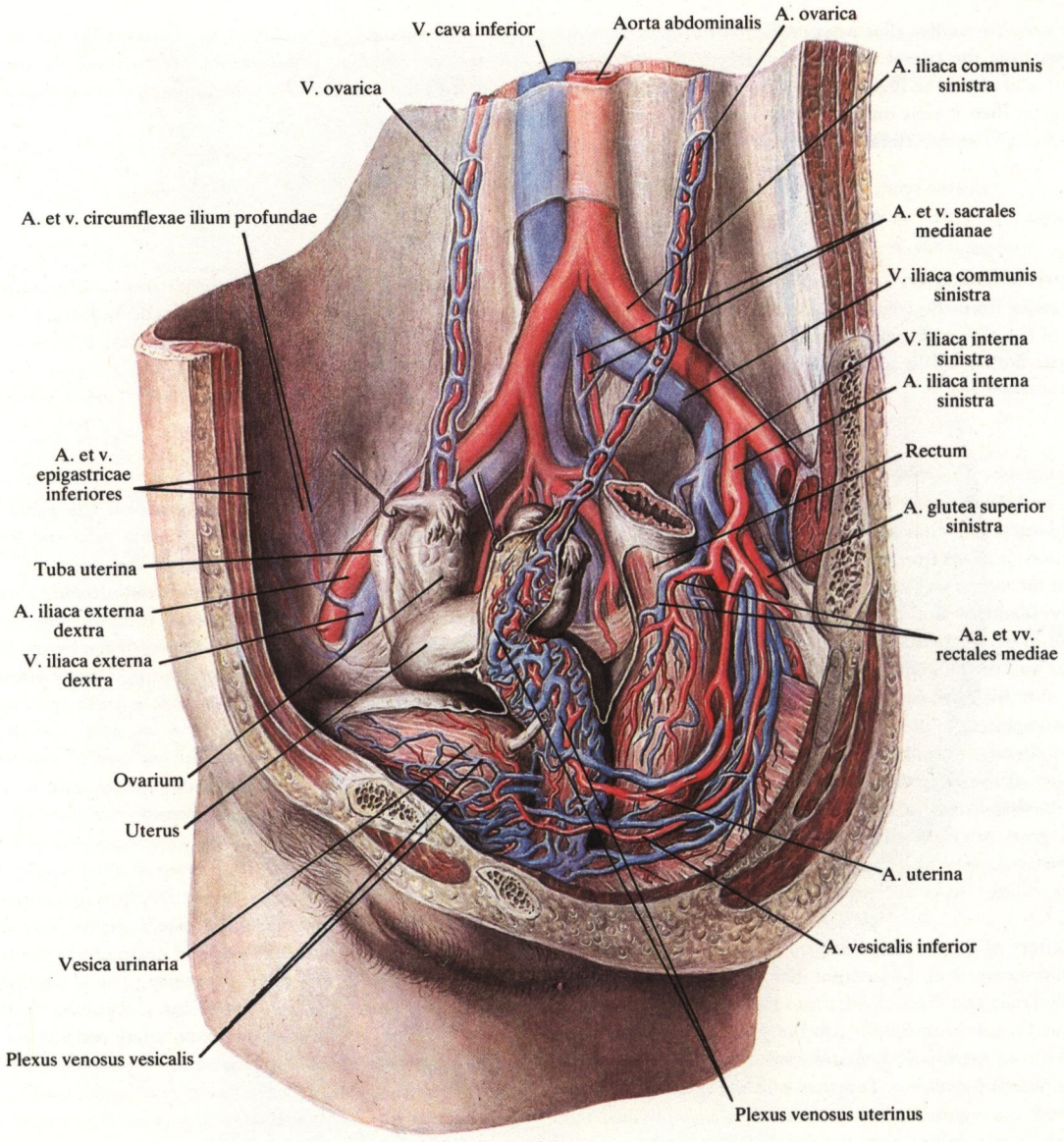

650. *Arteries and veins of organs of female pelvis;* from left side with pelvis turned slightly to the front ($^2/_3$).

(Sagittal section made at a considerable distance to the left of the midplane; the parietal peritoneum is removed.)

spongiosum urethrae, runs in it to the glans penis, and anastomoses there with the deep artery of the penis *(arteria profunda penis)*.

(d) The **deep artery of the penis (clitoris)** [*arteria profunda penis (arteria profunda clitoridis)*] pierces the tunica albuginea at the base of the corpus cavernosum of the penis, runs to the apex and supplies the corpus. The branches of the deep artery of the penis (clitoris) anastomose with those of the contralateral arteries.

(e) The **inferior rectal artery** *(arteria rectalis inferior)* is given off in the ischiorectal fossa at the level of the ischial tuberosity and runs medially to the lower part of the rectum and anus and supplies the skin and the fatty tissue in this region as well as the levator ani and the sphincter ani muscles.

(f) The **transverse perineal artery** *(arteria perinealis)* arises from

the internal pudendal artery slightly distal to the inferior rectal artery, and usually stretches behind the superficial transversus perinei muscle sending several **scrotal branches** *(rami scrotales posteriores)* to the scrotum, muscles of the perineum, and the posterior wall of the septum of the scrotum. In females the branches are designated the **labial branches** *(rami labiales posteriores)*.

THE PARIETAL BRANCHES

1. The **iliolumbar artery** *(arteria iliolumbalis)* (Figs 637, 647) resembles the lumbar arteries in its course. It arises from the posterior branch of the internal iliac artery *(arteria iliaca interna)*, runs upwards and backwards, stretches under the psoas major muscle and divides into the lumbar and iliac branches at the medial border of the muscle.

(a) The **lumbar branch** *(ramus lumbalis arteriae iliolumbalis)* corresponds to the posterior branch of the lumbar artery *(ramus dorsalis arteriae lumbalis)*; it passes backwards, sends a **spinal branch** *(ramus spinalis arteriae iliolumbalis)* to the spinal cord, and supplies the psoas major, psoas minor, and the quadratus lumborum muscles and the posterior parts of the transversus abdominis muscle.

(b) The **iliac branch** *(ramus iliacus arteriae iliolumbalis)* in turn divides into a superficial and deep branches.

The **superficial branch** passes along the iliac crest and anastomoses with the deep circumflex iliac artery *(arteria circumflexa ilium profunda)* to form an arch, which gives off vessels supplying the iliacus muscle and the lower parts of the muscles of the anterior abdominal wall.

The **deep branch** sends vessels to the ilium and anastomoses with the obturator artery *(arteria obturatoria)*.

2. The **lateral sacral arteries** *(arteriae sacrales laterales)* are directed medially, then descend on the anterior surface of the sacrum medial to the anterior sacral foramina and give off medial and lateral branches.

The medial branches, 5 or 6 in number, anastomose with the branches of the median sacral artery *(arteria sacralis mediana)* to form a network.

The lateral branches penetrate through the anterior sacral foramina into the sacral canal and there give off **spinal branches** *(rami spinales arteriarum sacralium lateralium)*. After coming out through the posterior sacral foramina the lateral branches supply the sacrum, the skin of the sacral region, the lower parts of the deep muscles of the back, the sacro-iliac joint, and the piriformis, coccygeus, and levator ani muscles.

3. The **superior gluteal artery** *(arteria glutea superior)* (Figs 647, 648, 656–658) is the largest branch of the internal iliac artery. It is a continuation of the posterior trunk and leaves the cavity of the pelvis through the greater sacrosciatic foramen and stretches backwards in the gluteal region; along its course it sends branches to the piriformis, obturator internus, and levator ani muscles. On leaving the pelvis the artery divides into two branches, a superficial and a deep branch.

The **superficial branch** *(ramus superficialis arteriae gluteae superioris)* lies between the gluteus maximus and gluteus medius muscles and supplies them with blood.

The **deep branch** *(ramus profundus arteriae gluteae superioris)* lies between the gluteus medius and gluteus minimus muscles and supplies them as well as the tensor fasciae latae muscle; it sends some branches to the hip joint and anastomoses with the inferior gluteal artery *(arteria glutea inferior)* and the lateral circumflex artery *(arteria circumflexa femoris lateralis)*.

4. The **inferior gluteal artery** *(arteria glutea inferior)* (Figs 647, 656–658) arises as a rather large branch from the anterior trunk of the internal iliac artery, descends on the anterior surface of the piriformis muscle and sacral plexus, and leaves the true pelvis through the greater sacrosciatic foramen together with the internal pudendal artery *(arteria pudenda interna)*.

The inferior gluteal artery supplies the gluteus maximus muscle, gives rise to the **companion artery of the sciatic nerve** *(arteria comitans nervi ischiadici)* (Fig. 656), sends branches to the hip joint and the skin of the gluteal region, and anastomoses with the medial circumflex artery *(arteria circumflexa femoris medialis)*, the posterior branch of the obturator artery, and the superior gluteal artery.

5. The **obturator artery** *(arteria obturatoria)* arises from the anterior trunk of the internal iliac artery, runs on the side-wall of the true pelvis parallel to the arcuate line of the ilium forwards to the obturator foramen, and leaves the cavity of the true pelvis through the obturator canal.

Variants have been described with the obturator artery arising from the inferior epigastric artery *(arteria epigastrica inferior)* or the external iliac artery *(arteria iliaca externa)*.

Before entering the obturator canal the obturator artery gives off the pubic branch and divides inside the canal into terminal branches: the anterior branch and the posterior branch.

(a) The **pubic branch** *(ramus pubicus arteriae obturatoriae)* ascends on the posterior surface of the superior pubic ramus and, on reaching the pubic symphysis, anastomoses with the pubic branch of the inferior epigastric artery.

(b) The **anterior branch** *(ramus anterior arteriae obturatoriae)* descends on the obturator externus muscle supplying it and upper parts of the adductor muscles of the thigh.

(c) The **posterior branch** *(ramus posterior arteriae obturatoriae)* runs backwards and downwards on the outer surface of the obturator membrane, supplies the obturator externus and internus muscles and the ischium, and sends the **acetabular branch** *(ramus acetabularis arteriae obturatoriae)* to the hip joint. The acetabular branch enters the cavity of the hip joint through the acetabular notch *(incisura acetabuli)* and, running on the ligament of the head of the femur, reaches the head of the femur.

THE ARTERIES OF THE LOWER LIMB

Arteriae membri inferioris

THE FEMORAL ARTERY

The **femoral artery** *(arteria femoralis)* (Figs 581, 651–654) is a continuation of the external iliac artery and begins behind the inguinal ligament in the lacuna vasorum.

On coming out on the anterior surface of the thigh the femoral artery descends, nearer to the medial border, between the flexor and adductor muscles. In its upper third it lies in the femoral triangle on the deep layer of the fascia lata being covered by its superficial layer; medial to it is the femoral vein. After passing the femoral triangle the femoral artery (together with the femoral vein) is covered by the sartorius muscle, and at the junction of the middle and lower third of the thigh it enters the upper opening of the subsartorial canal *(canalis adductorius)*.

In the subsartorial canal the femoral artery lies together with the saphenous nerve and the femoral vein. The artery and vein deviate to the back and come out on the posterior surface of the lower limb, into the popliteal fossa, through the lower opening of the canal from where the artery continues as the popliteal artery *(arteria poplitea)*.

Along its course the femoral artery gives off branches supplying the thigh and anterior abdominal wall.

I. The **superficial epigastric artery** *(arteria epigastrica superficialis)* arises from the anterior wall of the femoral artery below the inguinal ligament, pierces the superficial layer of the fascia lata in the region of the saphenous opening *(hiatus saphenus)*, runs upwards and medially to pass on the anterior abdominal wall and stretches on it under the skin to reach the region of the umbilicus. There its branches anastomose with the subcutaneous branches of the superior epigastric artery *(arteria epigastrica superior)* which is a branch of the internal mammary artery *(arteria thoracica interna)*. The branches of the superficial epigastric artery supply the skin on the anterior abdominal wall and the external oblique muscle *(musculus obliquus externus abdominis)*.

II. The **superficial circumflex iliac artery** *(arteria circumflexa ilium superficialis)* arises from the lateral wall of the femoral artery or from the superficial epigastric artery and runs along the inguinal ligament laterally and upwards to the anterior superior iliac spine and supplies the skin, muscles, and the inguinal lymph glands.

III. The **external pudendal arteries** *(arteriae pudendae externae)* are two, sometimes three, tiny vessels which run medially and curve round the anterior and posterior periphery of the femoral vein. One of the vessels ascends to the suprapubic region and ramifies in the skin; others pass over the pectineus muscle, pierce the fascia of the thigh, and approach the scrotum (the labia majora in females) as the **scrotal branches** *(rami scrotales anteriores arteriae pudendae externae)* or the **labial branches** *(rami labiales anteriores arteriae pudendae externae)*.

IV. The **inguinal branches** *(rami inguinales arteriae pudendae externae)* arise from the beginning of the femoral artery by three or four small vessels, pierce the fascia lata femoris in the region of the cribriform fascia, and supply the skin and the superficial and deep lymph nodes of the inguinal region.

V. The **profunda femoris artery** *(arteria profunda femoris)* (Figs 653, 654) is the largest branch of the femoral artery from whose posterior wall it arises 3–4 cm below the inguinal ligament. It stretches on the iliopsoas and pectineus muscles, at first laterally and then downwards behind the femoral artery. Deviating to the

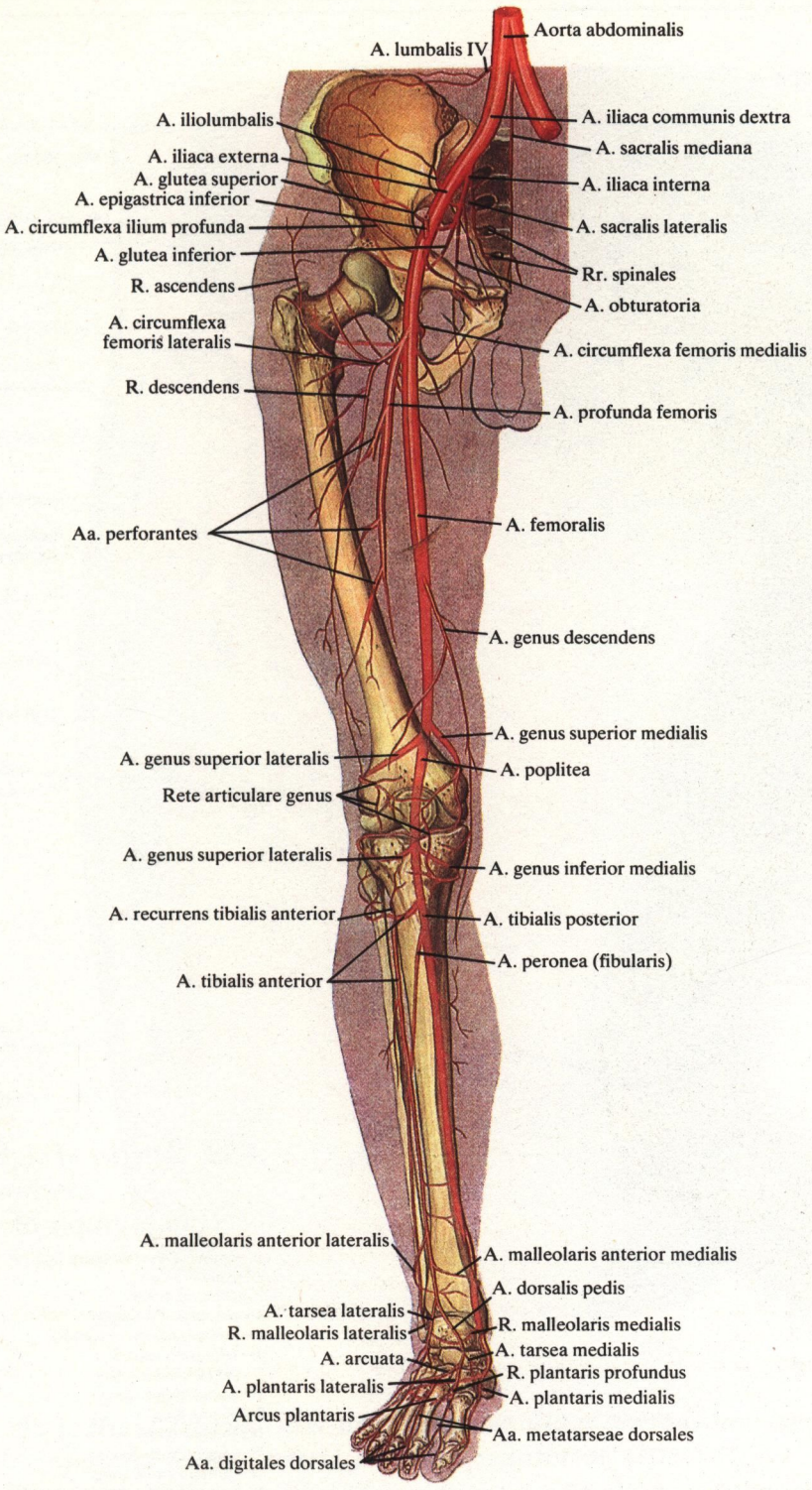

651. *Arteries of pelvic girdle and right free lower limb;* anterior aspect (semischematical representation).

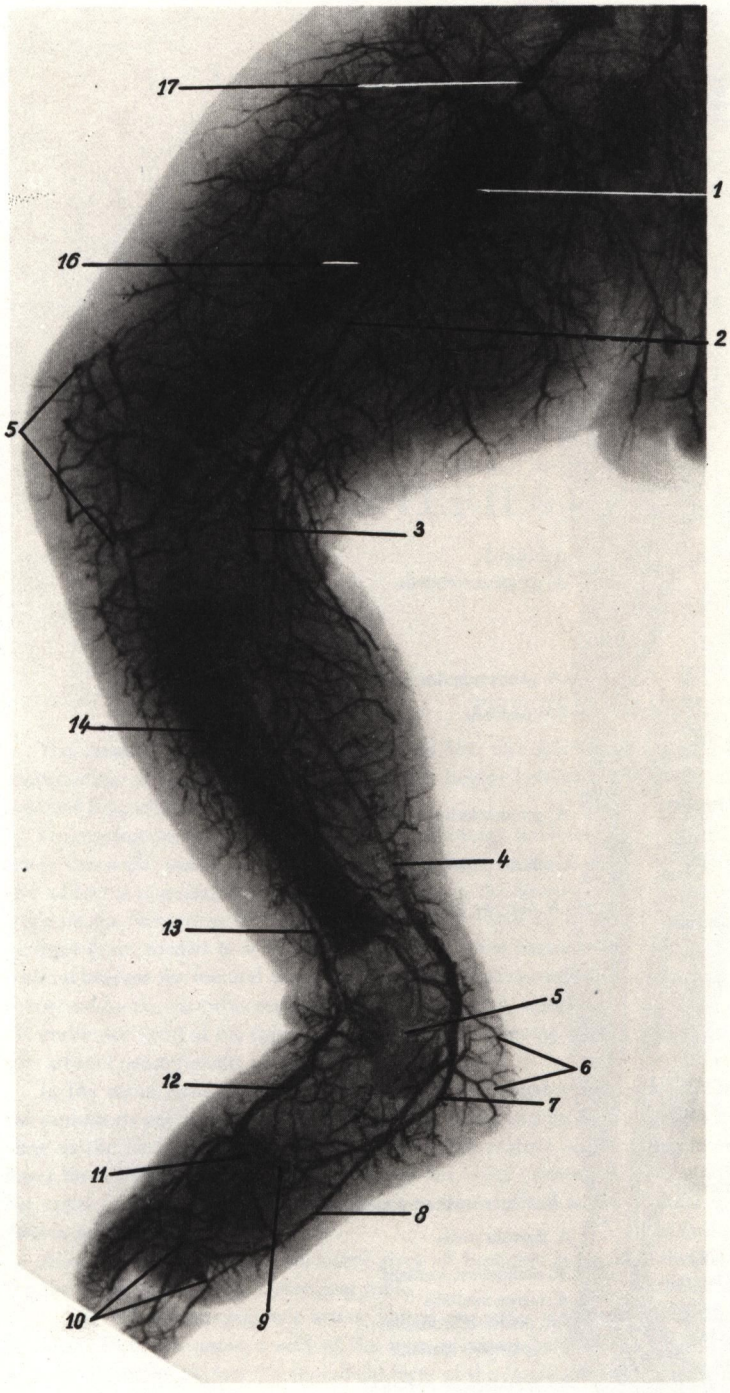

652. *Arteries of right lower limb* (of newborn).
(Photograph of radiograph.)

1—profunda femoris artery
2—femoral artery
3—popliteal artery
4—posterior tibial artery
5—medial malleolar network
6—calcaneal branches
7—lateral plantar artery
8—medial plantar artery
9—plantar arch
10—arcuate artery
11—deep plantar branch
12—dorsalis pedis artery
13—anterior tibial artery
14—tibia
15—network of knee
16—femur
17—external iliac artery into which a metal cannula is introduced

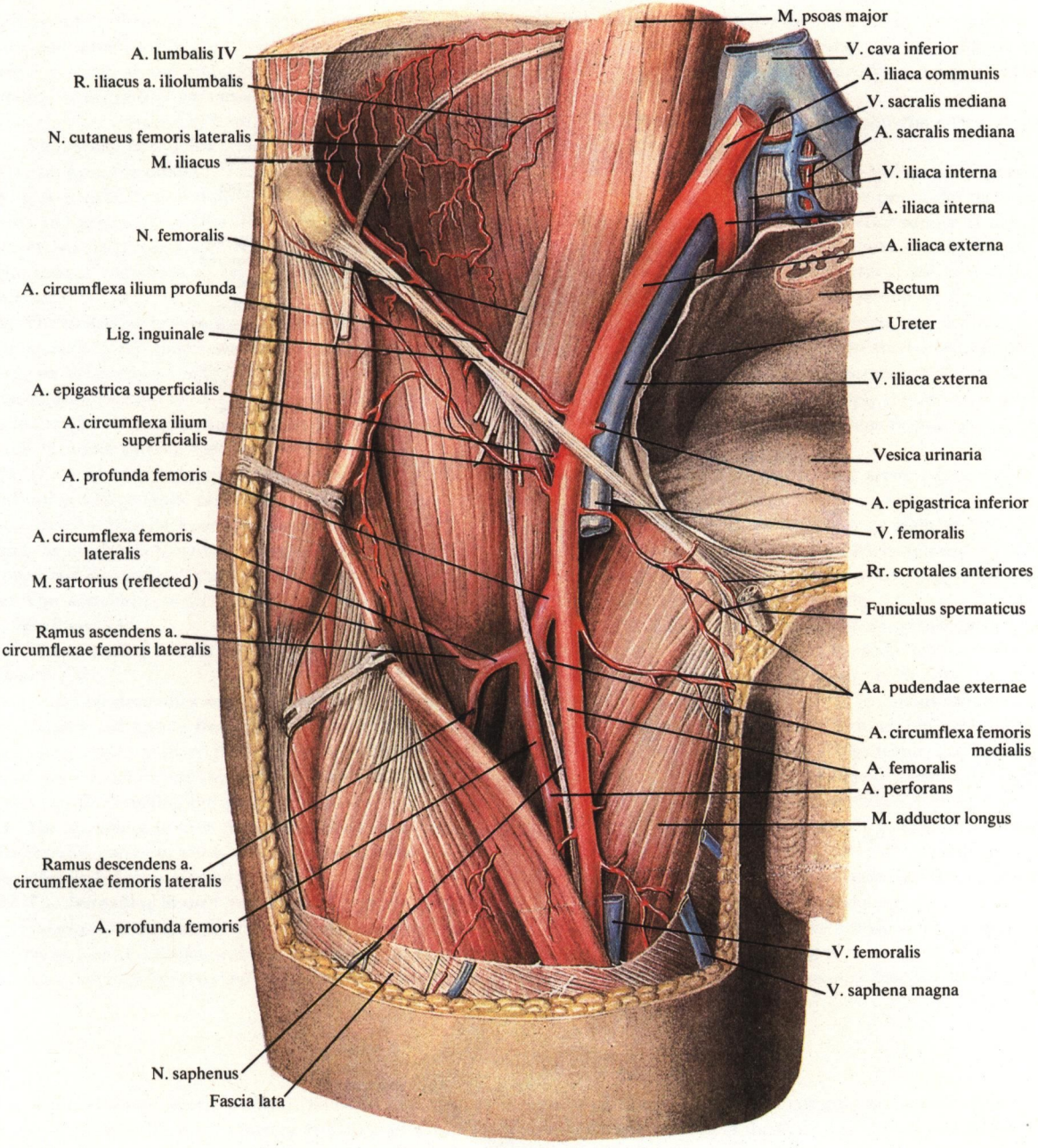

653. *Right external iliac artery (arteria iliaca externa) and right femoral artery (arteria femoralis);* anterior aspect ($^{3}/_{5}$).

[The femoral vein *(vena femoralis)* and femoral nerve *(nervus femoralis)* are partly removed.]

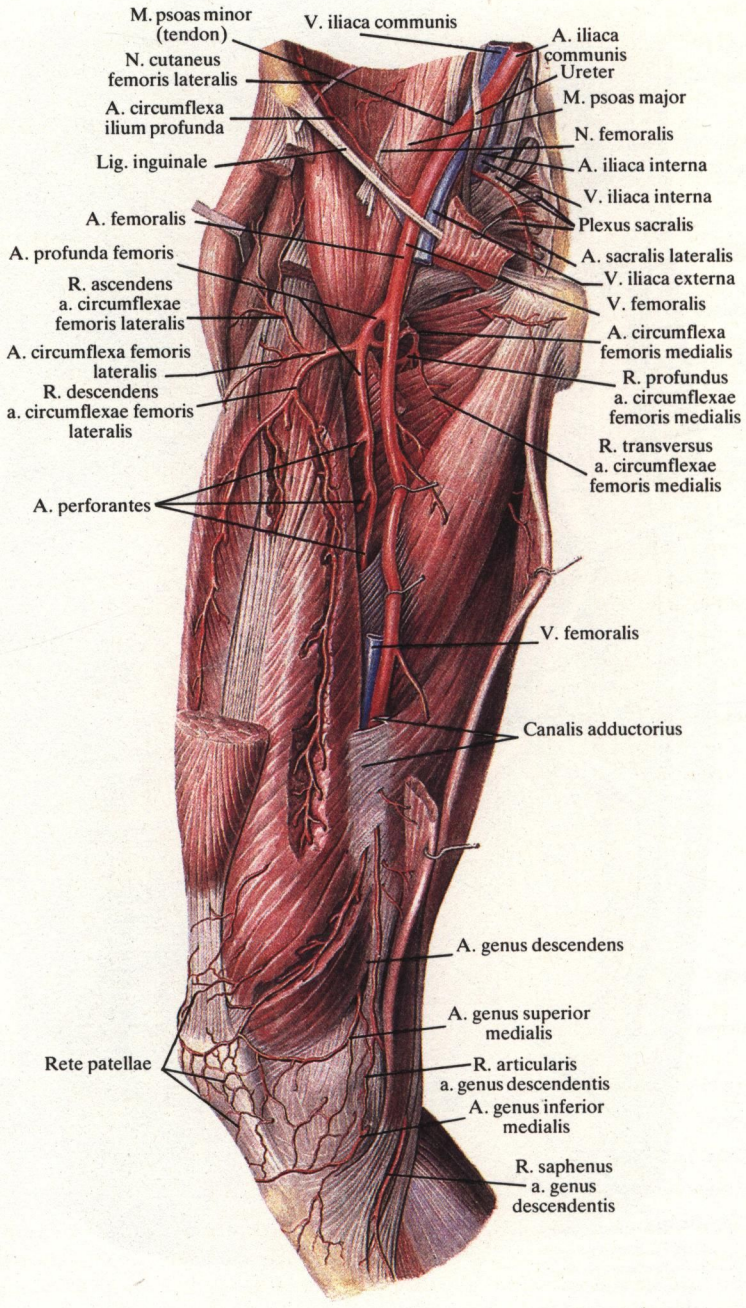

654. *Right femoral artery (arteria femoralis);* medial aspect ($^1/_5$).

(The sartorius, pectineus, and rectus femoris muscles are partly removed.)

back, it penetrates between the vastus medialis and the adductor muscles, and terminates in the lower third of the thigh, between the adductor magnus and adductor longus muscles, as the **third perforating artery** *(arteria perforans tertia)*.

The following vessels arise from the profunda femoris artery.

1. The **medial circumflex artery** *(arteria circumflexa femoris medialis)* arises from the profunda femoris artery behind the femoral artery, passes medially and transversely to penetrate between the iliopsoas and pectineus muscles deep into the adductor muscles, and curves medially round the neck of the femur.

The medial circumflex artery gives origin to the following branches.

(a) The **transverse branch** *(ramus transversus arteriae circumflexae femoris medialis)* is the tiniest vessel. It stretches downwards and medially on the pectineus muscle, penetrates between this muscle and the adductor longus muscle, fits between the adductor longus and adductor brevis muscles, and supplies them as well as the gracilis and obturator externus muscles.

(b) The **deep branch** *(ramus profundus arteriae circumflexae femoris medialis)* is a large vessel and a continuation of the medial circumflex artery. It runs backwards, fits between the obturator externus and the quadratus femoris muscles, and divides there into an ascending and descending branches.

(c) The **acetabular branch** *(ramus acetabularis arteriae circumflexae femoris medialis)*.

(d) The **ascending branch** *(ramus ascendens arteriae circumflexae femoris medialis)*.

2. The **lateral circumflex artery** *(arteria circumflexa femoris lateralis)* is a large vessel arising from the lateral wall of the profunda femoris artery almost at its origin. It passes laterally in front of the iliopsoas muscle and behind the sartorius and rectus femoris muscles, and ramifies reaching the greater trochanter.

(a) The **ascending branch** *(ramus ascendens arteriae circumflexae femoris lateralis)* passes upwards and laterally between the tensor fasciae latae and gluteus medius muscles.

(b) The **descending branch** *(ramus descendens arteriae circumflexae femoris lateralis)* is larger than the ascending branch and arises from the lateral surface of the main trunk. It runs under the rectus femoris muscle, descends between the vastus intermedius and vastus lateralis muscles, and reaches the region of the knee joint as the lateral musculo-articular branch. Along its course the descending branch supplies the heads of the quadriceps femoris muscle and sends vessels to the skin of the thigh.

(c) The **transverse branch** *(ramus transversus arteriae circumflexae femoris lateralis)*.

3. The **perforating arteries** *(arteriae perforantes)* (Figs 654, 656) usually three in number, arise from the profundus femoris artery at different levels and pass to the posterior surface of the thigh at the line of insertion of the adductor muscles to the femur.

The first perforating artery originates at the level of the lower border of the pectineus muscle; the second artery arives at the lower border of the adductor brevis muscle, and the third artery—below the adductor longus muscle. The three branches pierce the adductor muscles at the site of their insertion to the femur, and on passing onto the posterior surface supply the adductor, semimembranosus, semitendinosus, and biceps femoris muscles and the skin in this region.

The second and third perforating arteries give rise to small branches supplying the femur.

VI. The muscular branches, seven or eight in number, arise along the whole length of the femoral artery and run to the nearest areas of the anterior group of muscles of the thigh—the extensors, the adductors, and the sartorius muscle.

VII. The **descending genicular artery** *(arteria genu descendens)* (Fig. 654) is rather long and arises from the femoral artery in the subsartorial canal *(canalis adductorius)*. It descends piercing together with the saphenous nerve the tendinous lamina from the depth to the surface, then passes behind the sartorius muscle, curves round the medial condyle of the femur, and terminates in the muscles of this region and the capsule of the knee joint. The artery gives rise to the following branches.

1. The muscular branches which run to the surrounding muscles.

2. The **saphenous branch** *(ramus saphenus arteriae genus descendentis)* runs deep into the vastus medialis muscle.

3. The **articular branches** *(rami articulares arteriae genus descendentis)* contribute to the formation of the network of the knee *(rete articulare genus)* and the patellar network *(rete patellae)* (Fig. 655).

THE POPLITEAL ARTERY

The **popliteal artery** *(arteria poplitea)* (Figs 654, 656, 659) is a direct continuation of the femoral artery. It begins on a level with the lower opening of the subsartorial canal *(canalis adductorius)*, lies under the semimembranosus muscle and passes on the floor of the popliteal fossa, being adjacent first to the popliteal surface, then to the capsule of the knee joint, and in the distal part, to the popliteus muscle. The popliteal artery is directed downwards and slightly laterally at the beginning, but from the middle of the popliteal fossa its direction is almost vertical.

The distal part of the artery passes into the slit between the heads of the gastrocnemius muscle which cover it; at the level of the lower border of the popliteus muscle it stretches between this muscle and the heads of the gastrocnemius muscle, and under the border of the soleus muscle divides into the anterior tibial artery *(arteria tibialis anterior)* and the posterior tibial artery *(arteria tibialis posterior)*.

Along its entire course the popliteal artery is attended by the popliteal vein and the medial popliteal nerve *(nervus tibialis)*. As viewed from the popliteal fossa (posteriorly), the vein lies closer to the surface, whereas the nerve lies still more posteriorly, or closer to the surface than the artery and vein.

Along its course the popliteal artery sends several branches to

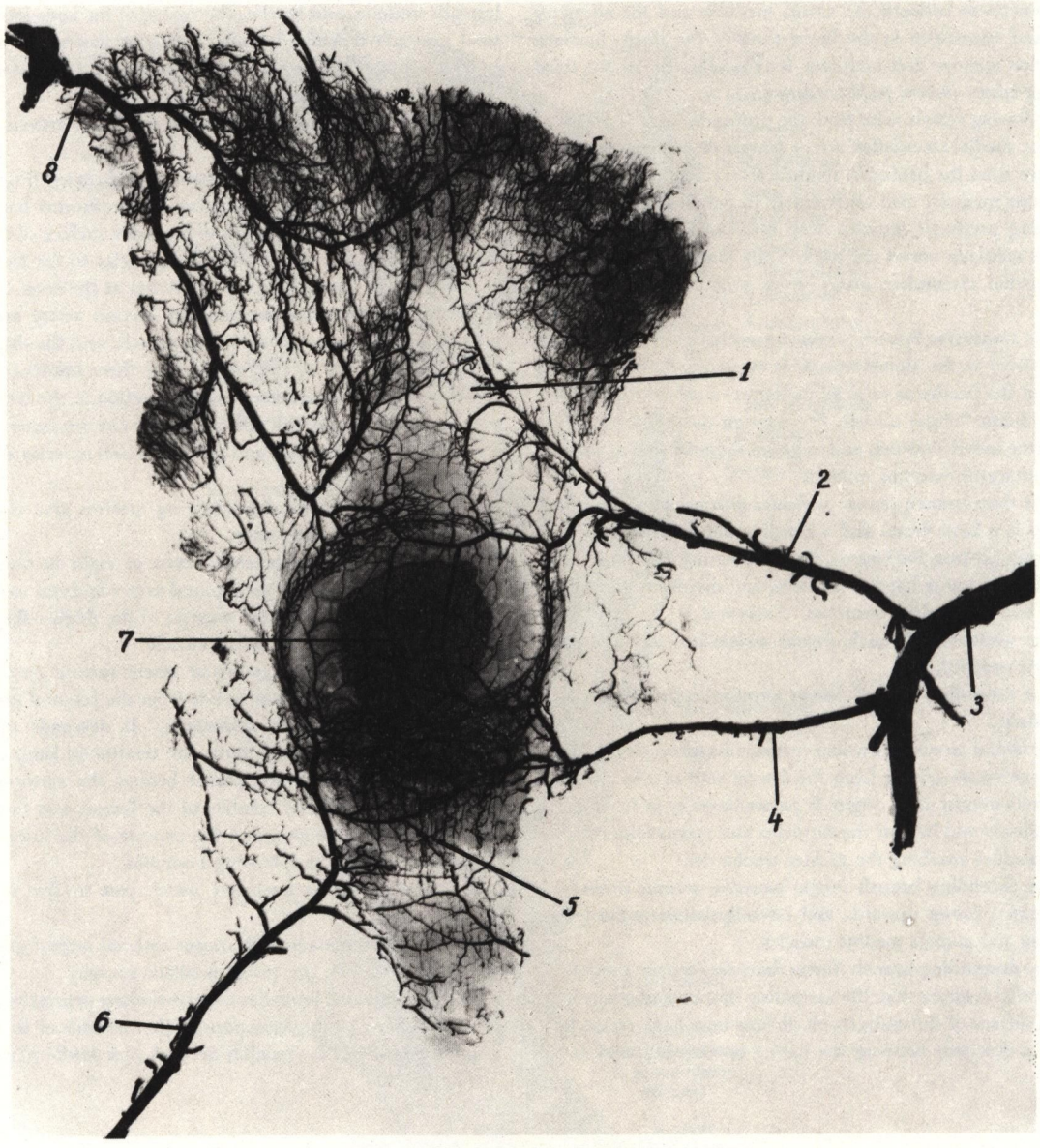

655. *Arteries running to the patella (8-year-old child)* (specimen prepared by G. Tomilova). (Photograph of radiograph.)

(Great bony nucleus and cartilaginous ring of the patella can be seen.)

1—tendon of quadriceps femoris muscle
2—medial superior genicular artery
3—popliteal artery
4—medial inferior genicular artery
5—ligamentum patellae
6—anterior recurrent branch of anterior tibial artery
7—patella
8—external musculo-articular artery

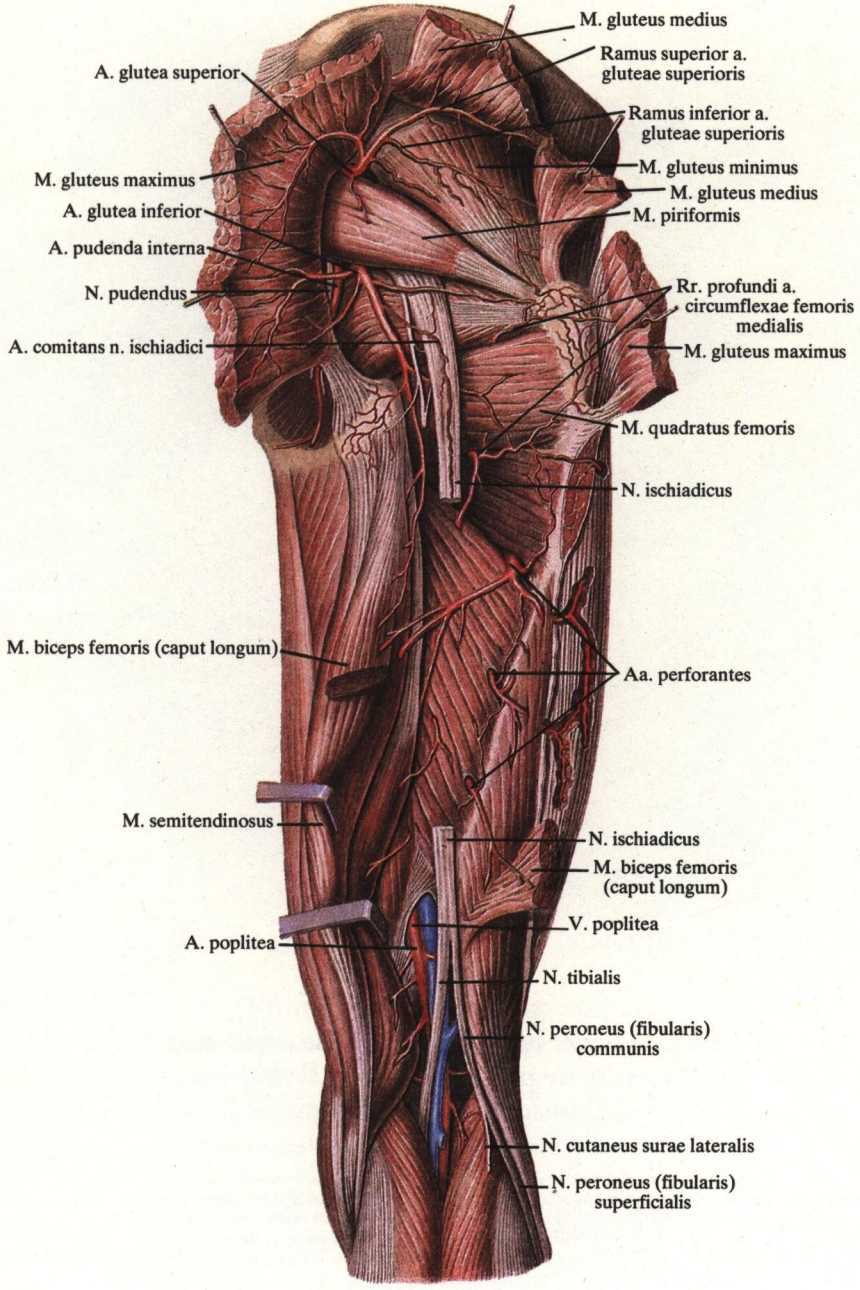

656. *Arteries of right thigh;* posterior aspect ($^1/_5$).

[The gluteus maximus and medius and the biceps femoris muscles are cut and drawn aside; the sciatic nerve *(nervus ischiadicus)* is partly removed.]

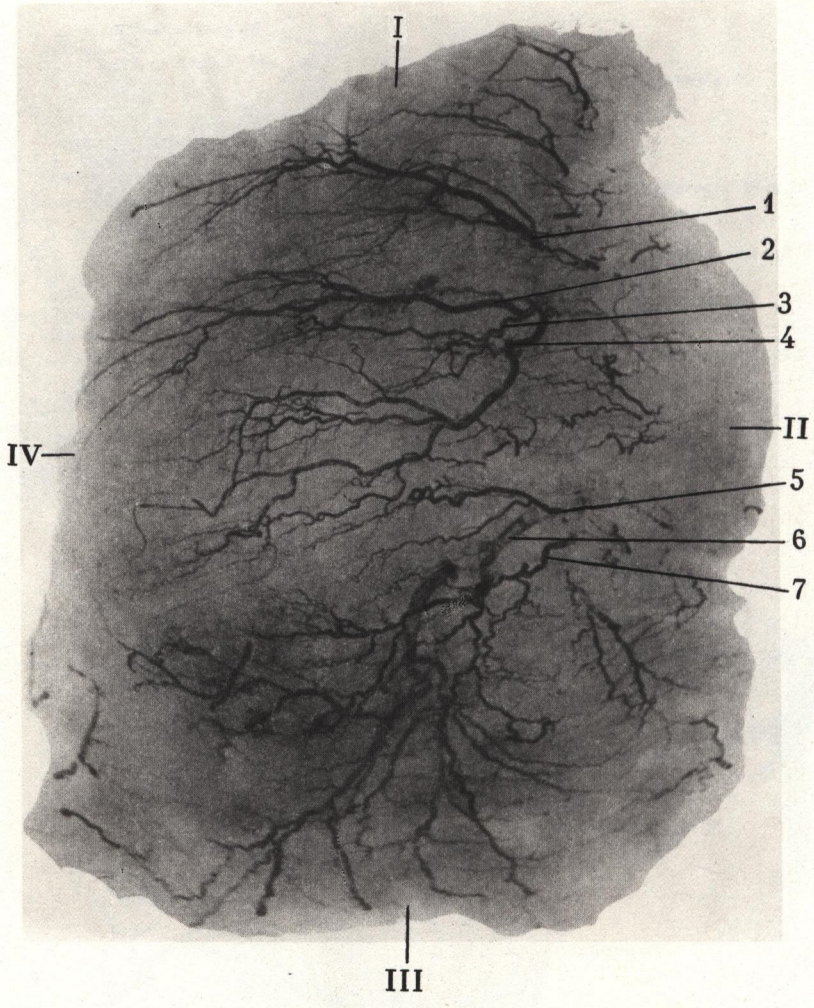

657. *Arteries of right gluteus maximus muscle* (specimen prepared by N. Rybakina). (Photograph of radiograph.)

(The largest vessels in the muscle are demonstrated.)

I—upper border of muscle
II—medial border of muscle
III—lower border of muscle
IV—lateral border of muscle

1, 2, 3, 4—small vessels of superficial branch of superior gluteal artery
5, 6, 7—small vessels of inferior gluteal artery in the muscle

supply the muscles and the knee joint. These branches anastomose extensively with one another to form a thick network of the knee *(rete articulare genus)*.

The branches of the popliteal artery are as follows.

1. The superior muscular branches, three to five in number, supply the distal parts of the biceps femoris, semimembranosus, and semitendinosus muscles.

2. The **lateral superior genicular artery** *(arteria genus superior lateralis)* runs laterally, passes under the biceps femoris muscle, and above the lateral condyle ramifies into smaller branches which take part in the formation of the network of the knee.

3. The **medial superior genicular artery** *(arteria genus superior medialis)* runs forwards under the tendons of the semimembranosus and adductor magnus muscles above the medial condyle,

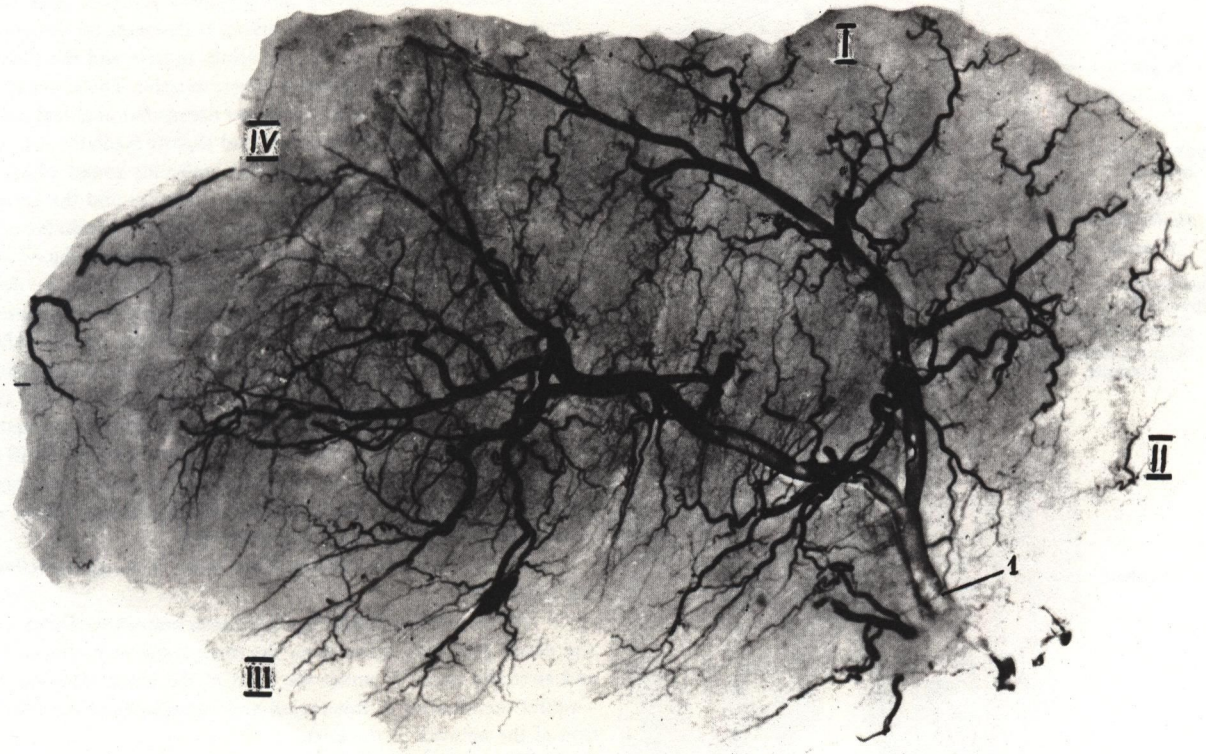

658. *Arteries of right gluteus medius muscle* (specimen prepared by N. Rybakina).
(Photograph of radiograph.)

(The largest vessels in the muscle are demonstrated.)

I—upper border of muscle
II—posterior border of muscle
III—distal tendon of muscle
IV—anterior border of muscle
1—deep branch of superior gluteal artery and its ramification in the muscle

curves round the medial surface of the femur, and contributes to the formation of the network of the knee.

4. The **middle genicular artery** *(arteria genus media)* stretches forwards piercing the capsule of the knee joint above the oblique posterior ligament of the knee *(ligamentum popliteum obliquum)* and sends small branches to the synovial membrane of the joint and the cruciate ligaments.

5. The **lateral inferior genicular artery** *(arteria genus inferior lateralis)* arises from the most distal part of the popliteal artery, passes under the lateral head of the gastrocnemius muscle and the biceps femoris muscle, curves round the knee joint above the head of the fibula to pass on the anterior surface of the knee joint, and contributes to the formation of the network of the knee joint.

6. The **medial inferior genicular artery** *(arteria genus inferior medialis)* lies under the medial head of the gastrocnemius muscle and curves round the medial periphery of the knee joint under the medial ligament of the knee *(ligamentum collaterale tibiale)*. The branches of the artery form part of the network of the knee.

7. The **sural arteries** *(arteriae surales)*, two or more in number, arise from the posterior surface of the popliteal artery and divide into smaller branches, which supply the proximal parts of the triceps surae (gastrocnemius and soleus) muscle and the skin of the leg.

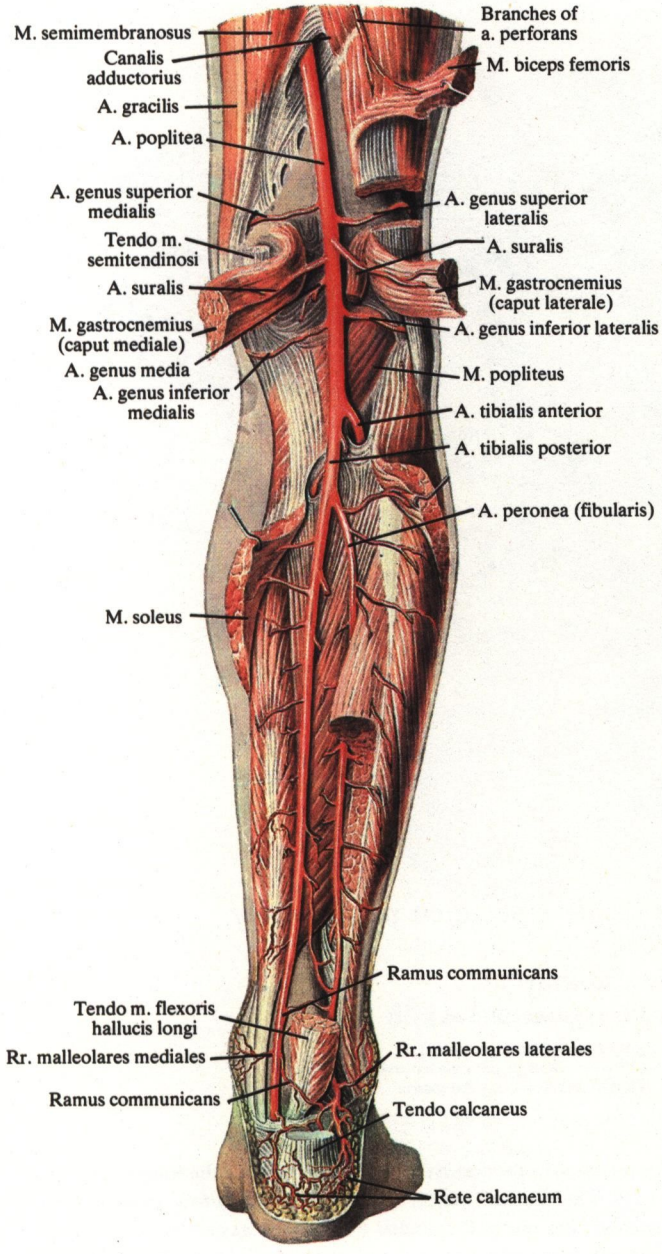

659. *Arteries of right leg;* posterior aspect ($^1/_4$).

(The triceps surae and the flexor hallucis longus muscles are partly removed.)

THE POSTERIOR TIBIAL ARTERY

The **posterior tibial artery** *(arteria tibialis posterior)* (Figs 659, 660) is a branch of the popliteal artery. It descends on the posterior surface of the leg between the soleus muscle and the tibialis posterior and the flexor digitorum longus muscles. The artery is attended by two posterior tibial veins and the medial popliteal nerve *(nervus tibialis)*. Running downwards and slightly medially, the posterior tibial artery reaches the medial malleolus round which it curves posteriorly, midway between the malleolus and the border of the tendo calcaneus. There the artery is separated from the posterior border of the medial malleolus by the tendons of the tibialis posterior and flexor digitorum longus muscles and lies on the deep layer of the flexor retinaculum *(retinaculum musculorum flexorum)* which separates it from the flexor hallucis longus muscle. After running under the flexor retinaculum and then under the proximal part of the abductor hallucis muscle, the artery passes onto the sole of the foot and divides into two branches immediately under the upper border of the abductor hallucis muscle, or while still in the flexor retinaculum. These branches are designated the lateral plantar artery *(arteria plantaris lateralis)* and the medial plantar artery *(arteria plantaris medialis)* (Figs 662, 663).

Along its course the posterior tibial artery gives off the following branches.

1. The **circumflex fibular branch** *(ramus circumflexus fibulae arteriae tibialis posterioris)* arises from the main trunk at its beginning and stretches forwards under the head of the fibula. The branch supplies the muscles of this region and contributes to the formation of the network of the knee.

2. The **peroneal artery** (*arteria peronea* s. *fibularis*) is the largest branch of the posterior tibial artery and arises from its beginning. Slightly below the level of the head of the fibula it stretches downwards lateral to the posterior tibial artery, close to the fibula, on the posterior surface of the tibialis posterior muscle, and is covered posteriorly (from the surface) by the flexor hallucis longus muscle. At the level of the lateral malleolus the artery ramifies to form the **calcanean branches** *(rami calcanei arteriae peroneae)* running to the ankle joint and the calcanean network *(rete calcaneum)*.

Along its course the peroneal artery gives rise to the following vessels.

(a) The nutrient artery to the fibula enters the nutrient canal of the bone.

(b) The **perforating branch** *(ramus perforans arteriae peroneae)* arises 4–5 cm above the lateral malleolus, pierces the interosseous membrane, and descends on the anterior surface of the leg; it anastomoses there with the lateral anterior malleolar artery *(arteria malleolaris anterior lateralis)* which is a branch of the anterior tibial artery *(arteria tibialis anterior)*, and takes part in the formation of the lateral malleolar network *(rete malleolare laterale)* and the calcanean network *(rete calcaneum)*.

(c) The **malleolar branches** (lateral) *(rami malleolares laterales arteriae peroneae)* are small vessels which are components of the lateral malleolar network.

(d) The **communicating branch** *(ramus communicans arteriae per-*

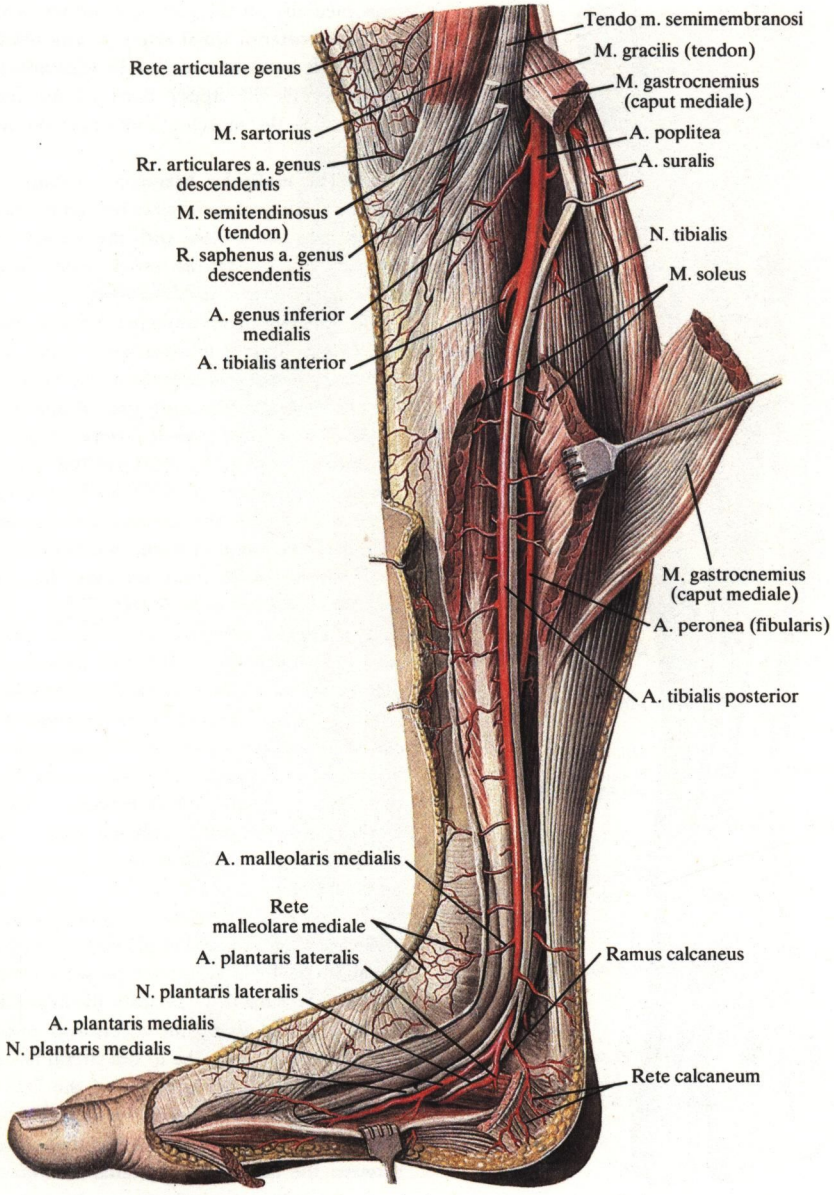

660. *Right posterior tibial artery (arteria tibialis posterior) and medial popliteal nerve (nervus tibialis);* medial aspect ($^1/_4$).

(The medial head of the gastrocnemius muscle and the soleus muscle are cut and drawn aside.)

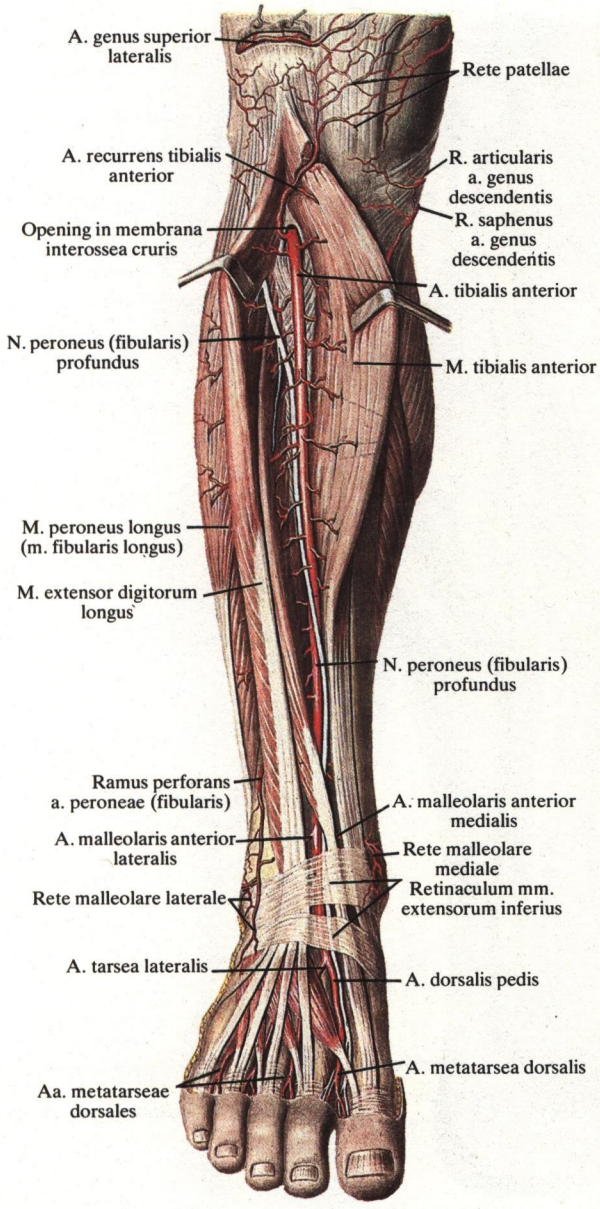

661. *Right anterior tibial artery (arteria tibialis anterior) and anterior tibial nerve (nervus peroneus profundus);* anterior aspect ($^1/_4$).

oneae) is a small vessel which arises at the level of the malleoli and runs medially on the posterior surface of the tibia to anastomose with the posterior tibial artery *(arteria tibialis posterior)*.

3. The nutrient artery to the tibia arises from the posterior tibial artery in the upper third of the leg, sends several small branches to the muscles, and enters the nutrient foramen of the tibia.

4. The **malleolar branches** (medial) *(rami malleolares mediales arteriae tibialis posterioris)* arise behind the medial malleolus and run forwards to anastomose with the medial anterior malleolar artery *(arteria malleolaris anterior medialis)* which is a branch of the anterior tibial artery *(arteria tibialis anterior)*.

5. The **calcanean branches** *(rami calcanei arteriae tibialis posterioris)*, two to four in number, stretch to the medial surface of the heel and anastomose there with the lateral calcanean branches of the peroneal artery to form the calcanean network.

6. The **medial plantar artery** *(arteria plantaris medialis)*, on coming out from under the flexor retinaculum *(retinaculum musculorum flexorum)*, stretches on the medial border of the plantar surface of the sole between the abductor hallucis and flexor digitorum brevis muscles to the first metatarsal bone.

Lying between these muscles the artery divides into two branches—superficial and deep.

(a) The **superficial branch** *(ramus superficialis arteriae plantaris medialis)* penetrates the abductor hallucis muscle, supplies it with blood, and runs to the big toe along the medial border of the foot.

(b) The **deep branch** *(ramus profundus arteriae plantaris medialis)* continues its course between the abductor hallucis and flexor digitorum brevis muscles to reach the head of the first metatarsal bone. It supplies the above mentioned muscles and the skin and anastomoses with the first plantar metatarsal artery *(arteria metatarsea plantaris prima)* or, sometimes, directly with the plantar arch *(arcus plantaris)*.

7. The **lateral plantar artery** *(arteria plantaris lateralis)* is larger in calibre than the medial plantar artery. It comes out from under the abductor hallucis muscle, passes over to the plantar surface of the foot and runs there between the flexor digitorum brevis muscle and the flexor digitorum accessorius muscle *(musculus quadratus plantae)* slightly arch-like to the lateral border of the foot. There it runs forwards and at the base of the fifth metatarsal bone sends the **proper plantar digital artery** *(arteria digitalis plantaris propria)* to the lateral border of the little toe; then it turns medially to stretch between the deeply lying plantar interossei muscles, the oblique head of the adductor hallucis muscle, and the tendons of the flexor digitorum longus muscle lying closer to the surface. Passing medially in this manner the artery forms the **plantar arch** *(arcus plantaris)*. On reaching the first interosseous space of the metatarsus the arch unites with the deep plantar branch of the dorsalis pedis artery *(ramus plantaris profundus arteriae dorsalis pedis)*.

The following branches arise from the plantar arch.

(a) The **plantar metatarsal arteries** *(arteriae metatarseae plantares)*, four in number, run forwards in the interosseous spaces of the metatarsus. The distal ends of these arteries are called the **plantar digital arteries** *(arteriae digitales plantares communes)*, each di-

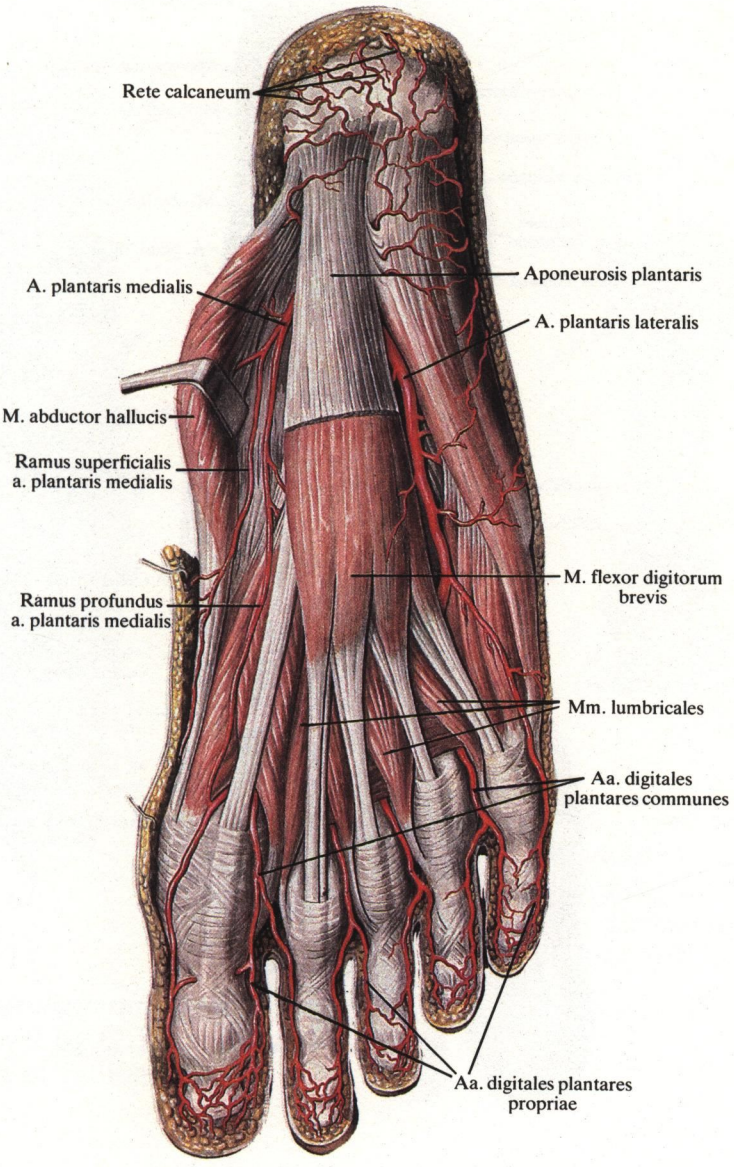

662. *Arteries of right foot;* plantar aspect ($^1/_2$).

(The plantar aponeurosis is partly removed.)

viding at the base of the proximal phalanx into two **proper plantar digital arteries** *(arteriae digitales plantares propriae)* which stretch on the contiguous sides of the toes.

The first plantar digital artery gives rise to three proper plantar digital arteries: one to the medial border of the second toe and two to the sides of the big toe.

(b) A series of small branches to the muscles and bones of the plantar surface of the foot (Figs 664-666).

(c) The **perforating branches** *(rami perforantes)* (see below, *The dorsalis pedis artery*).

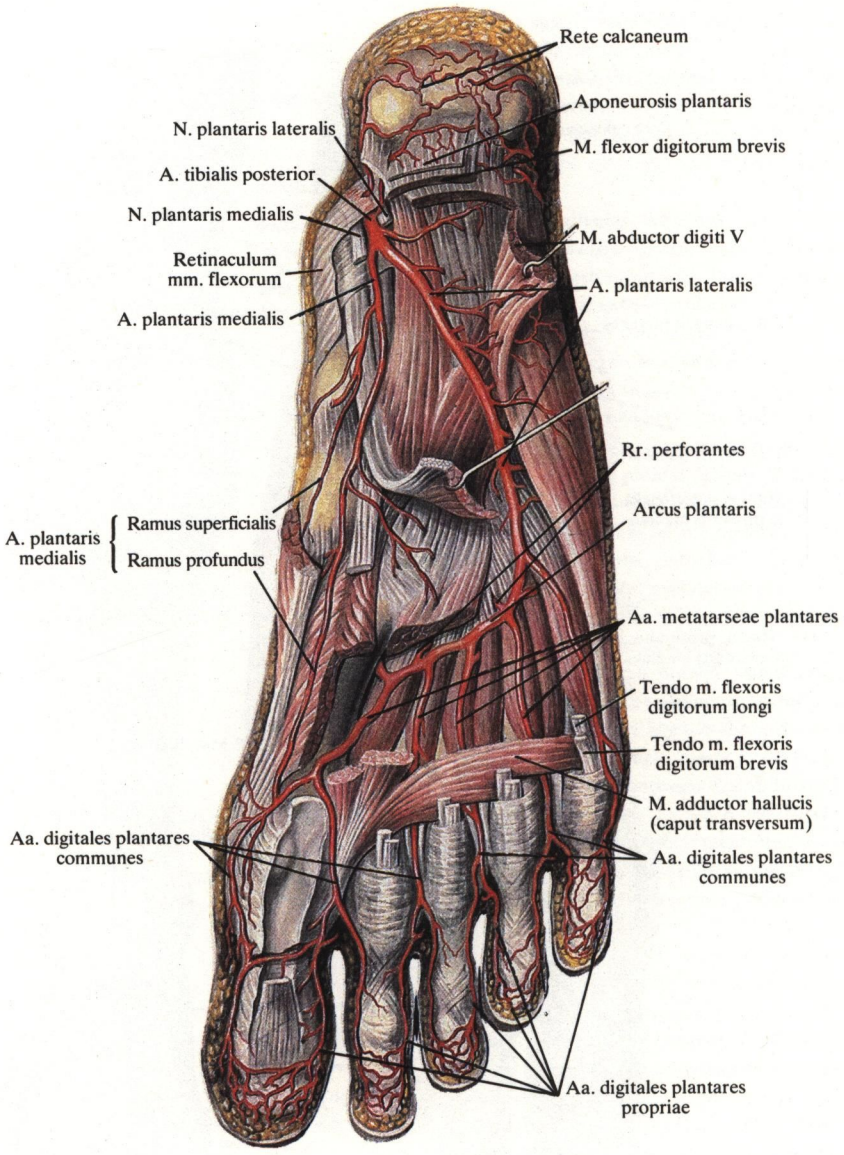

663. *Arteries of right foot;* plantar aspect ($^1/_2$).
(The muscles are removed for the most part.)

THE ANTERIOR TIBIAL ARTERY

The **anterior tibial artery** *(arteria tibialis anterior)* (Figs 659, 661) runs forwards from the popliteal artery, pierces the interosseous membrane in the proximal part, and emerges onto the anterior surface of the leg. There it stretches on the anterior surface of the interosseous membrane accompanied by two veins and the anterior tibial nerve *(nervus peroneus profundus)*, which is at first lateral to the artery but then crosses it and descends medial to it. In the upper third of the leg the anterior tibial artery is lodged deeply between the tibialis anterior and the extensor digitorum longus muscles, and beginning from the middle of the leg—between the tibia-

664. *Arteries of flexor digitorum brevis muscle* (specimen prepared by G. Potapenko). (Photograph of radiograph.)

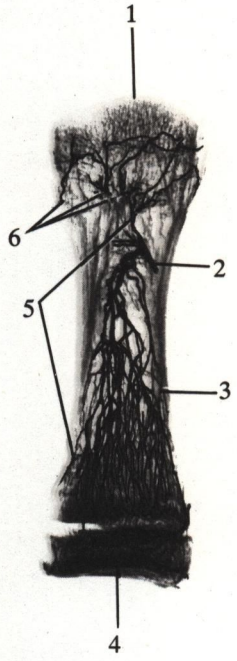

665. *Artery of right metatarsal bone* (specimen prepared by L. Kardashova). (Photograph of radiograph.)

1—head
2—nutrient artery
3—body
4—base
5—branches of nutrient artery
6—artery of the head

lis anterior and the extensor hallucis longus muscles. In the distal part of the leg the artery is closer to the surface and passes on the anterior surface of the tibia. At the level of the malleoli it lies on the capsule of the ankle joint and there, running under the inferior extensor retinaculum *(retinaculum musculorum extensorum inferius)*, passes to the dorsal surface of the foot and receives the name dorsalis pedis artery *(arteria dorsalis pedis)*.

Along its way the anterior tibial artery gives rise to the following vessels.

1. The muscular branches run to the anterior group of leg muscles.

2. The **posterior recurrent branch of the anterior tibial artery** *(arteria recurrens tibialis posterior)* is an inconstant vessel which arises from the anterior tibial artery when it is still on the posterior surface of the leg, and ascends under the popliteus muscle to the knee joint to contribute to the formation of the network of the knee.

3. The **anterior recurrent branch of the anterior tibial artery** *(arteria recurrens tibialis anterior)* arises immediately after the anterior tibial artery passes through the interosseous membrane to the anterior surface of the leg; it ascends penetrating the tibialis anterior muscle, lies on the anterior surface of the lateral malleolus to take part in the formation of the network of the knee.

4. The **lateral anterior malleolar artery** *(arteria malleolaris anterior lateralis)* arises immediately proximal to the ankle joint and

666. *Artery of right metatarsal bone* (specimen prepared by L. Kardashova).
(Photograph of radiograph.)

(Perforating branches connecting the systems of the epiphyseal and metaphyseal vessels with the diaphyseal vessels are demonstrated; a single arterial system is established in the bone.)

1—body
2—branches of nutrient artery
3—branches connecting vessels of base with those of shaft of bone
4—vessels of base
5—base

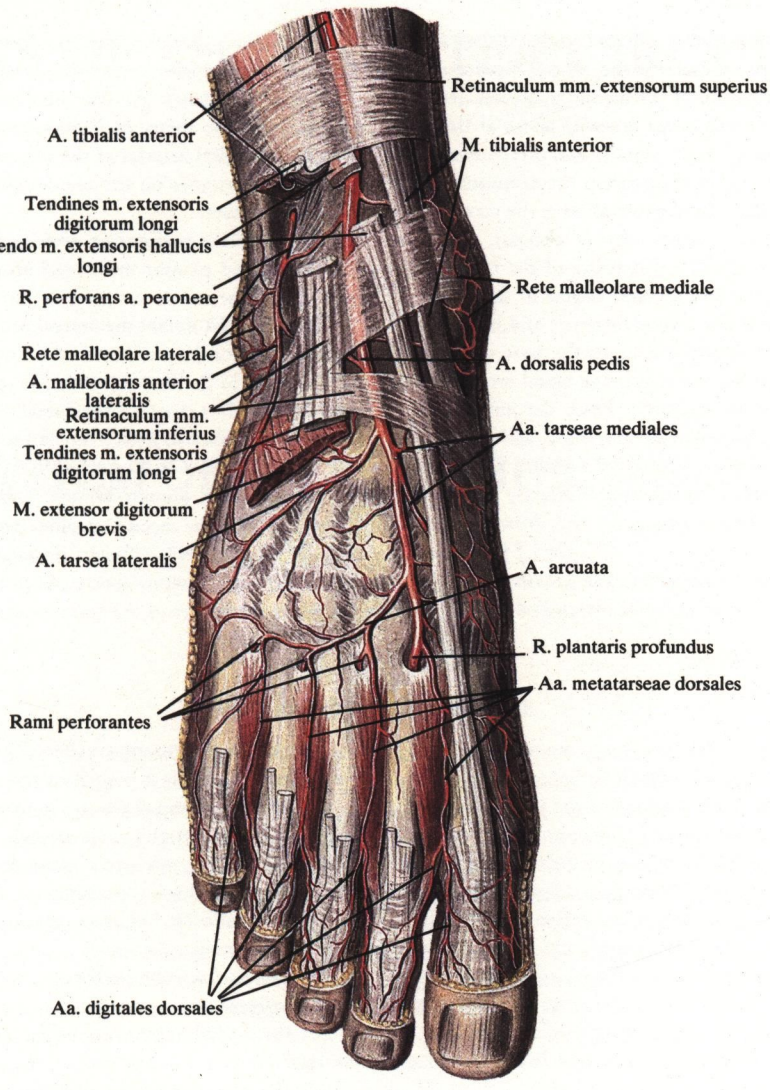

667. *Arteries of right foot;* dorsal aspect ($^1/_2$).

(The tendons of the extensor digitorum muscles are partly removed.)

then stretches laterally under the tendon on the extensor digitorum longus muscle to the anterior surface of the lateral malleolus, where it takes part in the formation of the lateral malleolar network. Along its course the artery anastomoses with the perforating branch of the peroneal artery *(ramus perforans arteriae peroneae)* and sends several small vessels to the ankle joint.

5. The **medial anterior malleolar artery** *(arteria malleolaris anterior medialis)* takes origin from the anterior tibial artery on the same level with the lateral anterior malleolar artery. It stretches medially, runs under the tendon of the anterior tibialis muscle to the anterior surface of the medial malleolus, and contributes to the formation of the medial malleolar network.

6. The **dorsalis pedis artery** *(arteria dorsalis pedis)* (Fig. 667) is a continuation of the anterior tibial artery. It comes out from under the inferior extensor retinaculum and runs forwards on the dorsum of the foot between the extensor hallucis longus and the extensor hallucis brevis muscles. On reaching the interosseous space between the first and second metatarsal bones the artery divides into the deep plantar branch *(ramus plantaris profundus arteriae dorsalis pedis)* and the first dorsal metatarsal artery *(arteria metatarsea dorsalis prima)*.

Along its course the dorsalis pedis artery gives rise to several small vessels.

(a) The **medial tarsal arteries** *(arteriae tarseae mediales)*, two or

three small branches, on being given off pass under the tendon of the extensor hallucis longus muscle to the medial border of the foot to take part in the formation of the medial malleolar network.

(b) The **tarsal artery** *(arteria tarsea lateralis)* arises at the level of the anterior end of the talus, runs laterally and then forwards on the tarsal bones under the extensor digitorum brevis muscle which it supplies. At the base of the fifth metatarsal bone the tarsal artery anastomoses with the arcuate artery *(arteria arcuata)*; along its course it sends branches to the dorsal network of the foot.

(c) The **arcuate artery** *(arteria arcuata)* begins at the proximal end of the second metatarsal bone, runs forwards and laterally under the extensor digitorum brevis muscle to the base of the fifth metatarsal bone to anastomose there with the tarsal artery *(arteria tarsea lateralis)* forming an arterial arch. From the anterior periphery of the arcuate artery arise the second, third, and fourth dorsal metatarsal arteries (*arteriae metatarseae dorsales*, II, III, IV). These are relatively thin vessels which stretch directly to the front in the three lateral interosseous spaces on the dorsal interossei muscles.

The initial parts of the second, third, and fourth dorsal metatarsal arteries anastomose with the plantar metatarsal arteries *(arteriae metatarseae plantares)* at the bases of the metatarsal bones through the posterior perforating branches *(rami perforantes arteriae metatarseae plantaris)*. At the heads of the metatarsal bones, or slightly distal to them, each dorsal metatarsal artery divides into two **dorsal digital arteries of the foot** *(arteriae digitales dorsales pedis)* which run forwards on the contiguous borders of the dorsal surfaces of the toes.

The anterior perforating arteries *(arteriae perforantes)* between the dorsal and plantar metatarsal arteries (*arteriae metatarseae dorsales* et *arteriae metatarseae plantares*) are poorly developed.

(d) The **first dorsal metatarsal artery** *(arteria metatarsea dorsalis prima)* is one of the two terminal branches of the dorsalis pedis artery. It runs in the first interosseous space on the dorsal interossei muscle and gives rise to three **dorsal digital arteries of the foot** *(arteriae digitales dorsales pedis)*; two run to the big toe and one runs to the medial surface of the second toe.

(e) The **deep plantar branch** *(ramus plantaris profundus arteriae dorsalis pedis)* is the second terminal branch of the dorsalis pedis artery. It pierces the interosseus dorsalis primus muscle at the base of the first interosseous space, passes to the plantar surface of the foot, and takes part in the formation of the plantar arch.

THE ARTERIAL NETWORKS

A series of anastomoses between large arteries and their branches exists on the lower limb, which form **arterial networks** *(rete arteriosum)*, particularly in the regions of the joints.

1. The **network of the knee** *(rete articulare genus)* is a dense arterial network to whose formation contribute branches arising from:

(a) the descending genicular artery *(arteria genus descendens)* which arises from the femoral artery *(arteria femoralis)*;

(b) the medial superior genicular artery *(arteria genus superior medialis)*; the lateral superior genicular artery *(arteria genus superior lateralis)*; the middle genicular artery *(arteria genus media)*; the medial inferior genicular artery *(arteria genus inferior medialis)*; the lateral inferior genicular artery *(arteria genus inferior lateralis)*—all are branches of the popliteal artery;

(c) the circumflex fibular branch of the posterior tibial artery *(ramus circumflexus fibulae arteriae tibialis posterioris)*;

(d) the posterior recurrent branch of the anterior tibial artery *(arteria recurrens tibialis posterior)*;

(e) the anterior recurrent branch of the anterior tibial artery *(arteria recurrens tibialis anterior)*.

2. The **medial malleolar network** *(rete malleolare mediale)* is formed by the following branches:

(a) the malleolar branches of the posterior tibial artery *(rami malleolares mediales arteriae tibialis posterioris)*;

(b) the medial anterior malleolar artery *(arteria malleolaris anterior medialis)* which is a branch of the anterior tibial artery;

(c) the medial tarsal arteries *(arteriae tarseae mediales)* which are branches of the dorsalis pedis artery.

3. The **lateral malleolar network** *(rete malleolare laterale)* is formed by the following branches:

(a) the malleolar branches of the peroneal artery *(rami malleolares laterales arteriae peroneae)*;

(b) vessels from the perforating branch of the peroneal artery *(ramus perforans arteriae peroneae)*;

(c) the medial anterior malleolar artery *(arteria malleolaris anterior medialis)* which is a branch of the anterior tibial artery;

(d) the posterior branches of the tarsal artery *(arteria tarsea lateralis)* which is a branch of the dorsalis pedis artery.

4. The **calcanean network** *(rete calcaneum)* is located on the posterior surface of the calcaneum. It is formed by the following vessels:

(a) the calcanean branches of the posterior tibial artery *(rami calcanei arteriae tibialis posterioris)*;

(b) the calcanean branches of the peroneal artery *(rami calcanei arteriae peroneae)*.

5. The anastomoses between the arteries of the plantar and dorsal surfaces of the foot are described above.

THE VEINS OF THE GREATER CIRCULATION

THE SYSTEM OF THE SUPERIOR VENA CAVA

THE VEINS OF THE TRUNK

Venae trunci

THE SUPERIOR VENA CAVA

The **superior vena cava** *(vena cava superior)* (Figs 668, 669) forms from union of the right and left innominate veins (*venae brachiocephalicae dextra* et *sinistra*) in the anterior mediastinum, behind the first right costal cartilage at the sternum. It descends to enter the pericardial cavity at the level of the second rib; a little lower, at the level of the articulation of the third right costal cartilage with the sternum, it empties into the right atrium.

The superior vena cava is related in front to the thymus and the right lung, from which it is separated by the layers of the pleura. On the right side it is in close relationship with the mediastinal pleura of the right lung and the right phrenic nerve *(nervus phrenicus dexter)*; on the left it is in contact with the ascending aorta *(aorta ascendens)*. The posterior surface of the distal part of the vein is in relation with the anterior surface of the root of the right lung.

The superior vena cava is devoid of valves.

The following vessels drain blood into the superior vena cava: the mediastinal veins *(venae mediastinales)*; the pericardial veins *(venae pericardiacae)*; posteriorly, at the level of the upper border of the right bronchus, immediately before entering the pericardium, it receives the vena azygos.

THE VENA AZYGOS AND THE INFERIOR VENA HEMIAZYGOS

The vena azygos and the inferior vena hemiazygos (Fig. 669) drain blood mainly from the walls of the cavities of the abdomen and the thorax. Both veins arise in the lower part of the lumbar region, the vena azygos to the right and the inferior vena hemiazygos to the left of the ascending lumbar veins.

The **right** and **left ascending lumbar veins** (*venae lumbales ascendentes dextra* et *sinistra*) communicate inferiorly with the common iliac veins *(venae iliacae communes)*, or with the lateral sacral veins *(venae sacrales laterales)*, and ascend behind the psoas major muscle and in front of the transverse processes of the lumbar vertebrae. There they anastomose freely with the lumbar veins *(venae lumbales)* forming a system of anastomoses between them.

Running upwards, the right and left ascending lumbar veins gradually come closer to the midplane and, on reaching the body of the first lumbar vertebra, lie on its anterolateral surface. After that each vein enters the cavity of the thorax through spaces between the muscles of the diaphragmatic crura. The vein is attended on either side by the greater splanchnic nerve *(nervus splanchnicus major)*.

After entering the posterior mediastinum the right ascending lumbar vein receives the name vena azygos, and the left ascending vein is called the inferior vena hemiazygos.

The **vena azygos** runs upwards on the right anterolateral surface of the thoracic part of the vertebral column, and runs across the anterior surface of the right posterior intercostal arteries *(arteriae intercostales posteriores dextrae)* behind the right border of the oesophagus to the right of the descending aorta and the thoracic duct *(ductus thoracicus)*.

At the level of the fourth-fifth thoracic vertebrae the vena azygos slightly deviates to the right and back, curves round the poste-

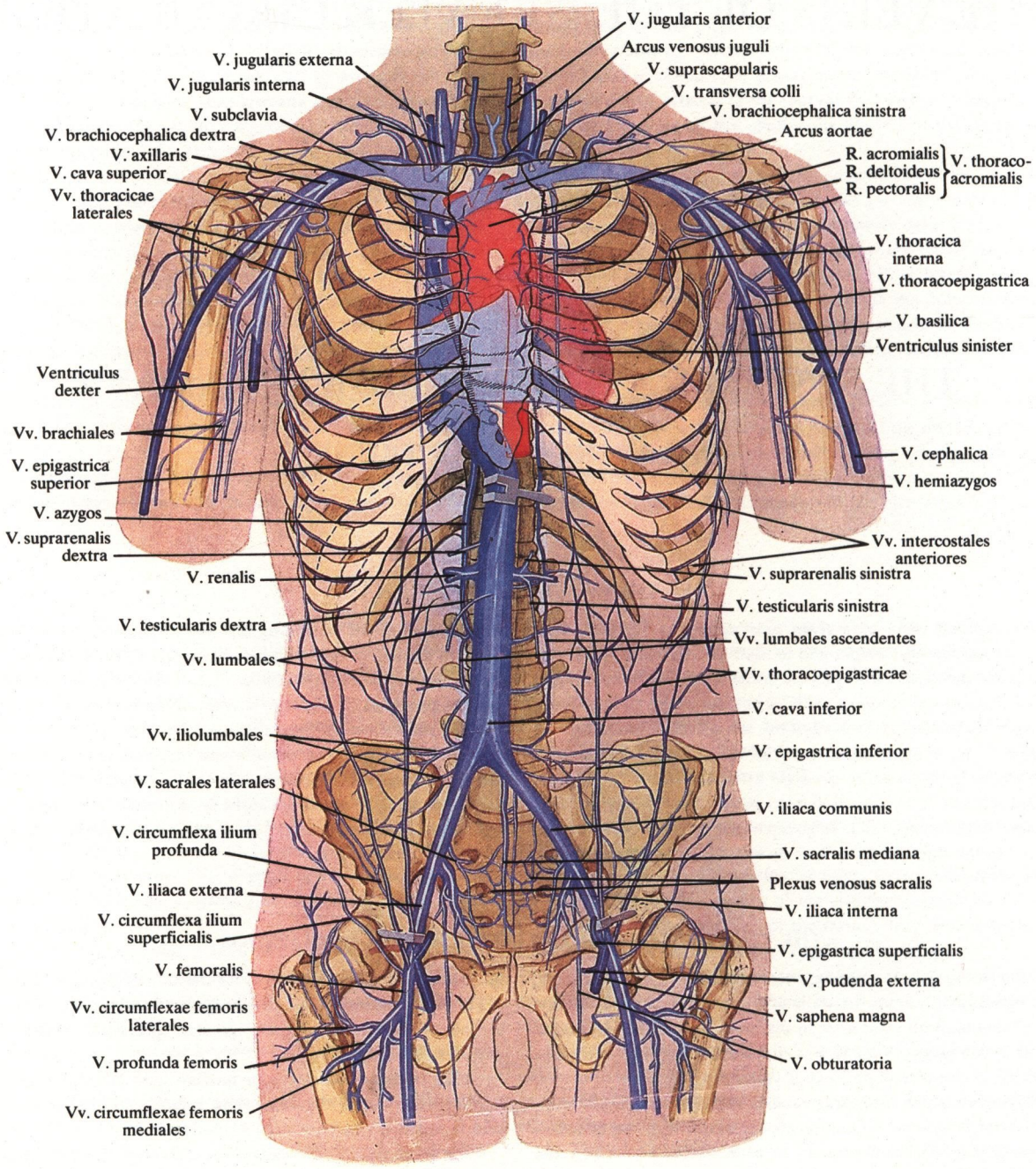

668. *Heart and system of superior and inferior venae cavae;* anterior aspect (semischematical representation).

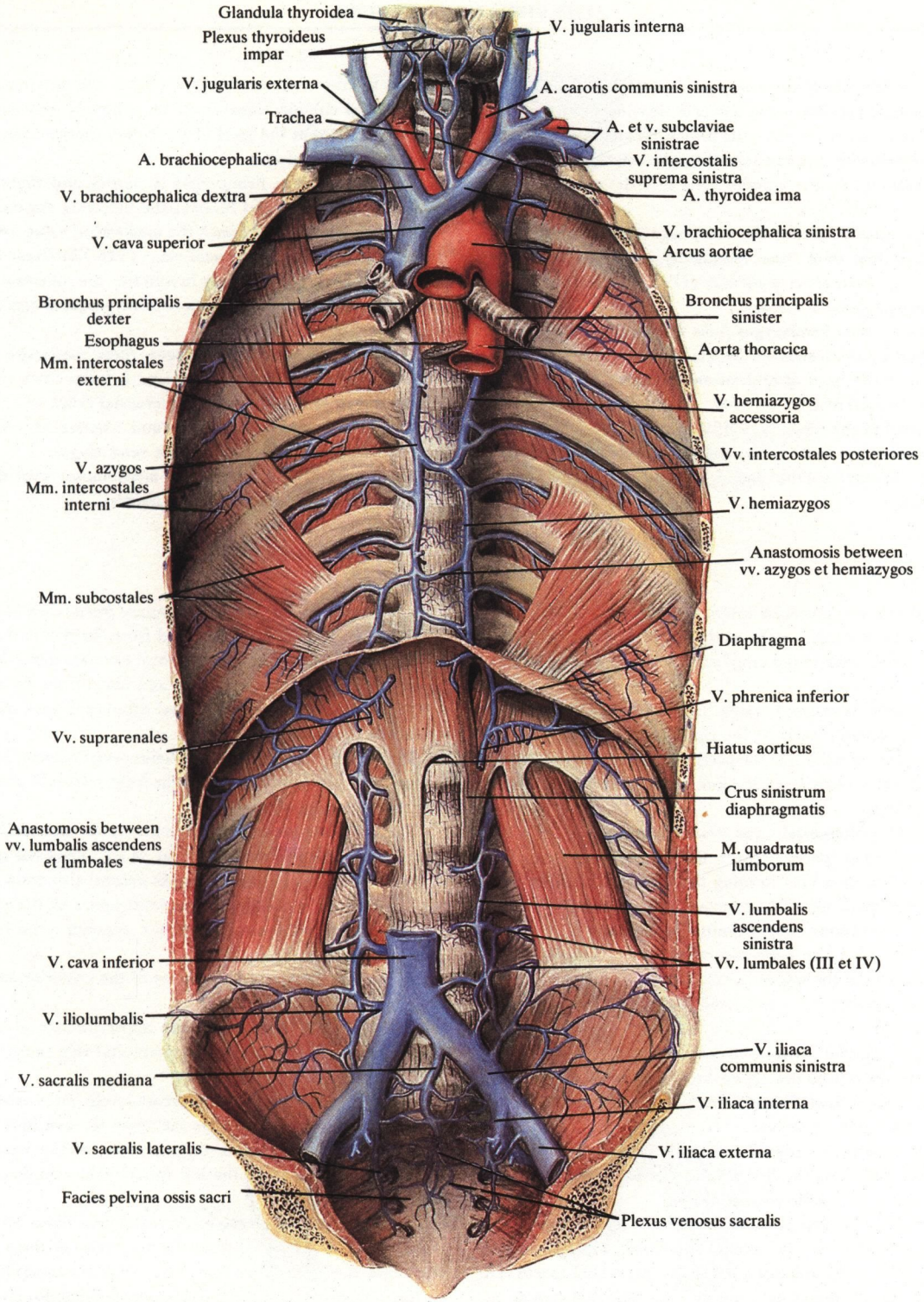

669. *Vena azygos, inferior vena hemiazygos, and superior vena hemiazygos;* anterior aspect ($^1/_4$).

(The parietal pleura, the parietal peritoneum, the endothoracic fascia, and the internal abdominal, or transverse, fascia are removed.)

rior surface of the root of the lung, and at the level of the body of the third thoracic vertebra turns forwards. Having formed an arch with an upward convexity, the vena azygos crosses the right bronchus and immediately empties into the superior vena cava. At the site of its opening into the superior vena cava the vena azygos has two valves.

The vena azygos receives the **oesophageal veins** *(venae esophageae)*, the **bronchial veins** *(venae bronchiales)*, the **posterior intercostal veins** [*venae intercostales posteriores* (*IV–XI*)], and the **inferior vena hemiazygos** *(vena hemiazygos)*.

The **inferior vena hemiazygos** *(vena hemiazygos)* enters the cavity of the thorax and ascends on the left lateral surface of the vertebral column to the back of and lateral to the aorta, crossing the posterior intercostal arteries in front.

At the level of the tenth to twelfth thoracic vertebrae the inferior vena hemiazygos turns to the right to run on the anterior surface of the vertebral column behind the aorta, oesophagus, and thoracic duct.

The inferior vena hemiazygos crosses the anterior surface of the vertebral column transversely or obliquely (descending from left to right) and at the level of the eighth thoracic vertebra empties into the vena azygos.

The inferior vena hemiazygos is shorter and slightly thinner than the vena azygos and receives the following vessels: the **oesophageal veins** *(venae esophageae)*, the **mediastinal veins** *(venae mediastinales)*, the **posterior intercostal veins (VII–XI)** *[venae intercostales posteriores (VII–XI)]*, four to six in number, the **subcostal vein** *(vena subcostalis)*, and the **superior vena hemiazygos** *(vena hemiazygos accessoria)*.

The **superior vena hemiazygos** *(vena hemiazygos accessoria)* stretches in the posterior mediastinum. It forms from union of the upper three or four left posterior intercostal veins, descends on the left side of the vertebral column, and empties into the inferior vena hemiazygos or directly into the vena azygos.

The superior vena hemiazygos anastomoses with the left innominate vein *(vena brachiocephalica sinistra)*.

THE INTERCOSTAL VEINS

The **anterior** and **posterior intercostal veins** (*venae intercostales anteriores* et posteriores), right and left (Figs 669, 670) send branches in attendance to the ramifications of the intercostal arteries.

The **anterior intercostal veins** *(venae intercostales anteriores)* stretch in the anterior parts of the upper nine or ten intercostal spaces and open on each side, respectively, into the right and left internal mammary veins (*vena thoracica interna dextra* et *vena thoracica interna sinistra*).

The **posterior intercostal veins** *(venae intercostales posteriores)* run in all the intercostal spaces between the internal and external intercostal muscles, each vein forming together with the intercostal artery and intercostal nerve the neurovascular bundle of the intercostal space. The venous vessel running on the lower border of the twelfth rib is called the **subcostal vein** *(vena subcostalis)*. Veins draining blood from the upper intercostal spaces fuse to form the right and left superior intercostal veins (*venae intercostales superiores dextra* et *sinistra*).

The **right superior intercostal vein** *(vena intercostalis superior dextra)* drains blood from the upper three (first to third) intercostal spaces into the vena azygos close to the place where the last-named arches over the right bronchus.

The **left superior intercostal vein** *(vena intercostalis superior sinistra)* drains blood from the first intercostal space into the left innominate vein *(vena brachiocephalica sinistra)*.

The upper nine or ten posterior intercostal veins *(venae intercostales posteriores)* unite with the anterior intercostal veins *(venae intercostales anteriores)* in the anterior parts of the intercostal spaces. The rest of the posterior intercostal veins and the subcostal vein do not join the internal mammary vein *(vena thoracica interna)*.

Each posterior intercostal vein receives in the posterior part of the intercostal space a posterior tributary *(ramus dorsalis venae intercostalis posterioris)* which drains blood from the skin and muscles of the back and from the venous vertebral plexuses through the intervertebral vein *(vena intervertebralis)*, and blood from the spinal cord and its meninges through the spinal tributaries *(rami spinales venae intercostalis posterioris)*.

The right posterior intercostal veins *(venae intercostales posteriores dextrae)* and the right subcostal vein *(vena subcostalis dextra)* empty into the vena azygos.

The left posterior intercostal veins *(venae intercostales posteriores sinistrae)* stretching in the lower four or six intercostal spaces, and the left subcostal vein *(vena subcostalis sinistra)* also drain blood into the inferior vena hemiazygos *(vena hemiazygos)*. All the other posterior intercostal veins empty into the superior vena hemiazygos *(vena hemiazygos accessoria)*.

Valves are present in the orifices of the posterior and anterior intercostal veins.

Besides, blood drains from the upper intercostal spaces into the left and right first (posterior) intercostal vein (*venae intercostales supremae dextra* et *sinistra*).

The **left first (posterior) intercostal vein** *(vena intercostalis suprema sinistra)* drains blood from the upper three or four intercostal veins to empty into the vena azygos, or the inferior vena hemiazygos. It anastomoses with the left innominate vein *(vena brachiocephalica sinistra)*.

The **right first (posterior) intercostal vein** *(vena intercostalis suprema dextra)* drains blood from the upper two or three intercostal veins into the right innominate vein *(vena brachiocephalica dextra)*, or, less frequently, into the inferior vena hemiazygos *(vena hemiazygos)*.

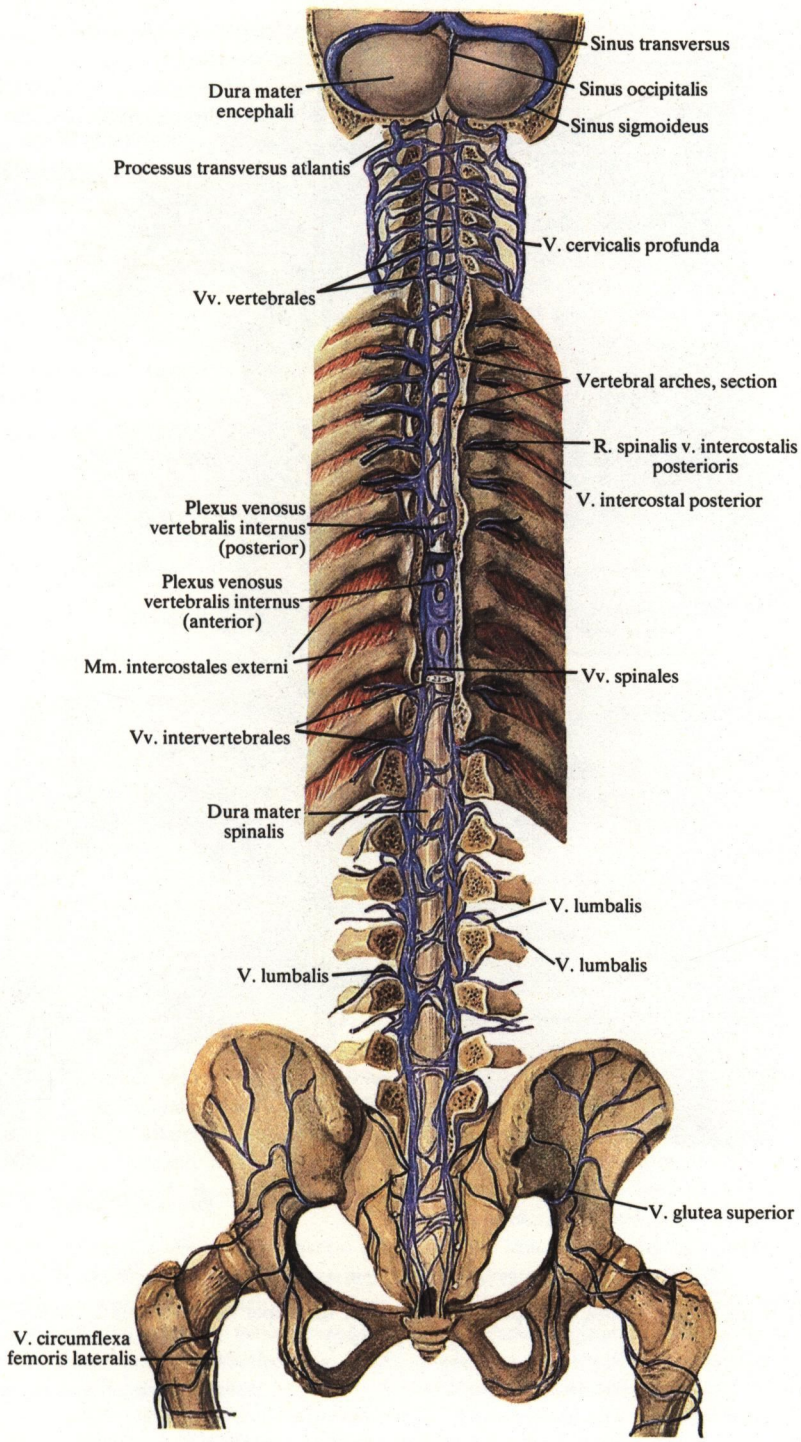

670. *Veins of vertebral column;* posterior aspect ($^1/_4$).

(The vertebral arches are removed; the posterior parts of the skull are removed by frontal section.)

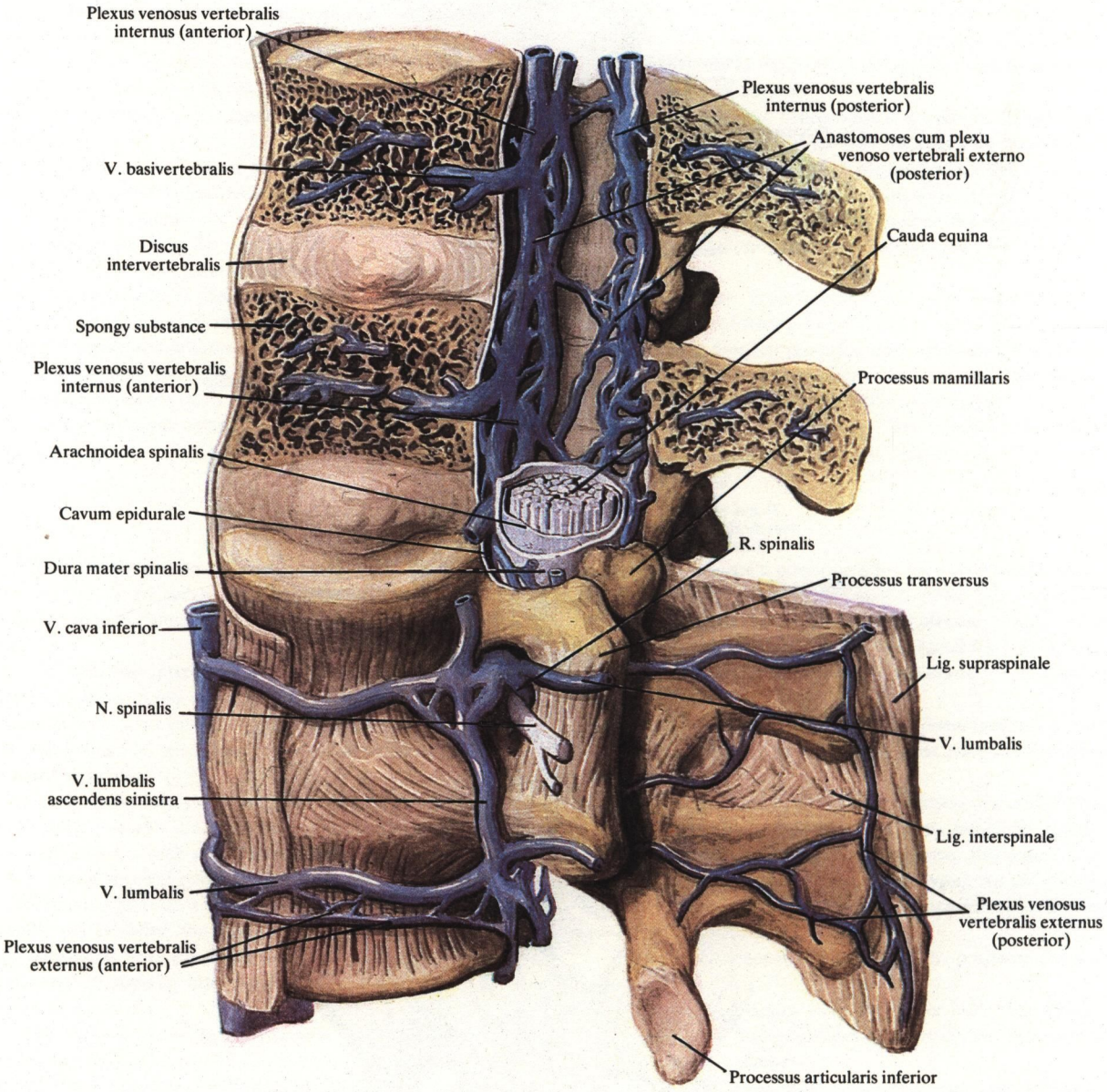

671. *Veins of vertebral column;* left aspect ($^4/_5$).

(Parts of the bodies, arches, and spinous processes of the upper two vertebrae are removed by sagittal section.)

THE VEINS OF THE VERTEBRAL COLUMN

The veins of the vertebral column (Figs 670, 671) form plexuses on its external and internal surfaces.

1. The **external vertebral plexuses** *(plexus venosi vertebrales externi)* are situated on the anterior and posterior surfaces of the vertebral column, in view of which the following plexuses are distinguished:

(a) the **anterior external vertebral plexuses** *(plexus venosi vertebrales externi anteriores)* drain blood from the anterior parts of the bodies of the vertebrae, the anterior longitudinal ligament, and the adjoining muscles (the deep muscles of the neck);

(b) the **posterior external vertebral plexuses** *(plexus venosi vertebrales externi posteriores)* lie on the posterior surface of the arches, spines, and transverse processes of the vertebrae; these plexuses receive blood from the deep muscles and the skin and from the vertebrae.

2. The **internal vertebral plexuses** *(plexus venosi vertebrales interni)* lie inside the vertebral canal, on the inner surface of its bony walls outside the dura mater; they form longitudinal (a) **anterior** and (b) **posterior internal vertebral plexuses** (*plexus venosi vertebrales interni anteriores* et *posteriores*), the anterior plexuses being formed by larger and the posterior, by smaller veins. The plexuses occur along the whole distance from the foramen magnum to the lower end of the sacral canal.

The anterior and posterior plexuses are connected by means of transverse anastomoses forming venous rings at the level of each vertebra. Besides, the posterior internal vertebral plexuses are connected with the posterior external vertebral plexuses, while the anterior internal—with the anterior external plexuses.

These plexuses drain blood from the vertebrae and internal ligaments and are joined to the occipital sinus and the network of the basilar sinuses.

3. The **basivertebral veins** *(venae basivertebrales)* run in the canals of the spongy substance towards the posterior surface of the bodies of the vertebrae and open into the anterior internal vertebral plexus.

The internal vertebral plexuses are joined to the anterior external vertebral plexus through the intervertebral foramina: to the vertebral veins in the cervical part, to the intercostal veins—in the thoracic part, and to the lumbar veins—in the lumbar part.

The vertebral plexuses are connected with the spinal veins *(venae spinales)* which stretch in the spinal pia mater.

Blood flows from the spinal cord and the vertebral plexuses partly into the intervertebral veins *(venae intervertebrales)*, or directly into the segmental veins—vertebral veins *(venae vertebrales)*, intercostal veins *(venae intercostales)*, lumbar veins *(venae lumbales)* and the lateral sacral veins *(venae sacrales laterales)*.

THE INNOMINATE VEINS

The **innominate veins, right** and **left** (*venae brachiocephalicae, dextra* et *sinistra*) (Fig. 669) drain blood from the head, neck, and upper limbs.

Each innominate vein forms in the region of the inlet of the thorax *(apertura thoracis superior)*, behind the sternoclavicular joint, from the union of two veins: the internal jugular vein *(vena jugularis interna)* and the subclavian vein *(vena subclavia)*.

After originating behind the right sternoclavicular joint, the right innominate vein descends almost vertically to the medial end of the first rib and unites there with its fellow of the opposite side. The right surface of the vein is related to the parietal pleura which forms there the cervical pleura *(cupula pleurae)*. The left innominate vein is twice as long as the right. From the site of its origin it descends obliquely from left to right, behind the manubrium sterni, and unites with the right innominate vein. The posterior surface of the left innominate vein is related to the arch of the aorta and its branches, the vagus and phrenic nerves.

The innominate veins drain blood from the following vessels.

1. A series of small veins from the mediastinal organs: (a) the **thymic veins** *(venae thymicae)*; (b) the **mediastinal veins** *(venae mediastinales)*; (c) the **pericardial veins** *(venae pericardiacae)*; (d) the **oesophageal veins** *(venae esophageae)*; (e) the **bronchial veins** *(venae bronchiales)*; (f) the **tracheal veins** *(venae tracheales)*; (g) the **pericardiacophrenic veins** *(venae pericardiacophrenicae)*.

2. The **first (posterior) intercostal veins** *(venae intercostales supremae)*, left and right, drain blood from the upper two or three intercostal spaces on the right side and from the upper three or four intercostal spaces on the left.

The right first (posterior) intercostal vein usually opens directly into the right innominate vein; the left first (posterior) intercostal vein drains blood into the left innominate vein or the superior vena hemiazygos, in which case it is always connected with the innominate vein.

3. The **inferior thyroid veins** *(venae thyroideae inferiores)* (Fig. 674), one to three in number, arise from the veins of the thyroid plexus *(plexus thyroideus impar)* which is situated on the anterior surface of the upper part of the trachea and the lower part of the thyroid gland.

This plexus is connected with the superior thyroid veins and the veins of the trachea, larynx, and oesophagus.

An occasionally present vena thyroidea ima opens into the left innominate vein.

4. The **deep cervical vein** *(vena cervicalis profunda)* is paired and issues from the external vertebral venous plexus in the region of the posterior arch of the atlas, above the semispinalis muscle. On anastomosing with the occipital vein *(vena occipitalis)*, the deep cervical vein stretches downwards behind the cervical transverse processes, draining blood from the occipital muscles sometimes into the innominate vein, but most frequently into the vertebral vein.

5. The **vertebral vein** *(vena vertebralis)* (Figs 670, 671) is a paired vessel originating at the occipital bone in the region of the posterior periphery of the foramen magnum; it anastomoses there with the occipital vein.

The vertebral vein attendant to the vertebral artery forms plexuses around it and for the whole length receives veins from the vertebral plexuses and the deep veins of the neck.

The distal end of the vertebral vein issues through the foramen transversarium of the sixth (sometimes the seventh) cervical ver-

tebra, and runs forwards in front of the subclavian artery to open into the beginning of the innominate vein. The orifice of the vertebral vein possesses valves.

6. The **internal mammary veins** *(venae thoracicae internae)* (Fig. 648), two on each side, run in attendance to the internal mammary arteries. The internal mammary veins originate in the abdominal wall as the **superior epigastric veins** *(venae epigastricae superiores)* and accompany the superior epigastric arteries. They have valves and drain blood from the upper part of the anterior abdominal wall anastomosing with the **inferior epigastric vein** *(vena epigastrica inferior)* which is attributed to the system of the inferior vena cava *(vena cava inferior)*.

The superior epigastric veins ascend, curve round the posterior surface of the costal arch, and enter the cavity of the thorax in which they stretch along the sides of the internal mammary artery *(arteria thoracica interna)* and are called the internal mammary veins *(venae thoracicae internae)*.

Running in company with the internal mammary artery the internal mammary veins receive the paired **musculophrenic veins** *(venae musculophrenicae)*, the anterior ends of the anterior intercostal veins *(venae intercostales anteriores)* from the upper nine or ten intercostal spaces, and the perforating veins *(venae perforantes)* (including veins from the mammary gland).

Along their course the internal mammary veins anastomose with the contralateral veins. On each side their endings unite to form a single vessel.

The left internal mammary vein opens into the left innominate vein *(vena brachiocephalica sinistra)*. The right internal mammary vein drains into the right innominate vein or directly into the superior vena cava.

THE VEINS OF THE HEAD AND NECK

Venae capitis et colli

The internal jugular vein *(vena jugularis interna)* is the largest vein draining blood from the head and neck. It stretches from the base of the skull to the supraclavicular fossa and unites there with the subclavian vein *(vena subclavia)* to form the innominate vein *(vena brachiocephalica)*.

The internal jugular vein drains most of the venous blood from the cavity of the skull and from the soft tissues of the head and the organs of the neck.

Besides the internal jugular vein, the external jugular vein *(vena jugularis externa)* also drains the soft tissue of the head and neck.

THE EXTERNAL JUGULAR VEIN

The **external jugular vein** *(vena jugularis externa)* (Figs 672, 673) forms at the angle of the mandible under the concha of the auricle from the union of two venous vessels: the large anastomosis between the external jugular vein and the posterior facial vein *(vena retromandibularis)*, and the posterior auricular vein *(vena auricularis posterior)* (see below).

From the place of its origin the external jugular vein descends vertically along the outer surface of the sternocleidomastoid muscle directly under the platysma. Almost in the middle of the length of the sternocleidomastoid muscle the vein reaches its posterior border and runs on it. Without reaching the clavicle, the external jugular vein pierces the fascia coli proper and ends either in the subclavian vein, or in the internal jugular vein, or, sometimes, in the venous angle formed by union of the internal jugular and subclavian veins. The external jugular vein has valves.

The following vessels drain blood into the external jugular vein.

1. The **posterior auricular vein** *(vena auricularis posterior)* drains blood from the superficial plexus situated behind the concha of the auricle. It is connected with the mastoid emissary vein *(vena emissaria mastoidea)*.

2. The **occipital vein** *(vena occipitalis)* drains the venous plexus of the occipital region which is supplied with blood by the occipital artery. The occipital vein ends in the external jugular vein below the posterior auricular vein. Sometimes, running in attendance to the occipital artery, the occipital vein opens into the internal jugular vein.

3. The **suprascapular vein** *(vena suprascapularis)* accompanies the suprascapular artery first as two vessels which then unite to form a single trunk opening into the terminal part of the external jugular vein or into the subclavian vein.

4. The **anterior jugular vein** *(vena jugularis anterior)* forms from the union of the cutaneous veins of the mental region and descends near the midline first on the lateral surface of the mylohyoid muscle and then on the anterior surface of the sternohyoid muscle.

Above the jugular notch of the sternum the right and left anterior jugular veins enter the interfascial suprasternal space and unite there by means of a well developed anastomosis called the **jugular arch** *(arcus venosus juguli)*. After that the anterior jugular vein deviates laterally, passes behind the sternocleidomastoid muscle, and ends in the external jugular vein before the last-named opens into the subclavian vein; less frequently the anterior jugular vein opens into the subclavian vein.

A variant worthy of notice is that the anterior jugular veins of both sides unite to form a single median vein of the neck.

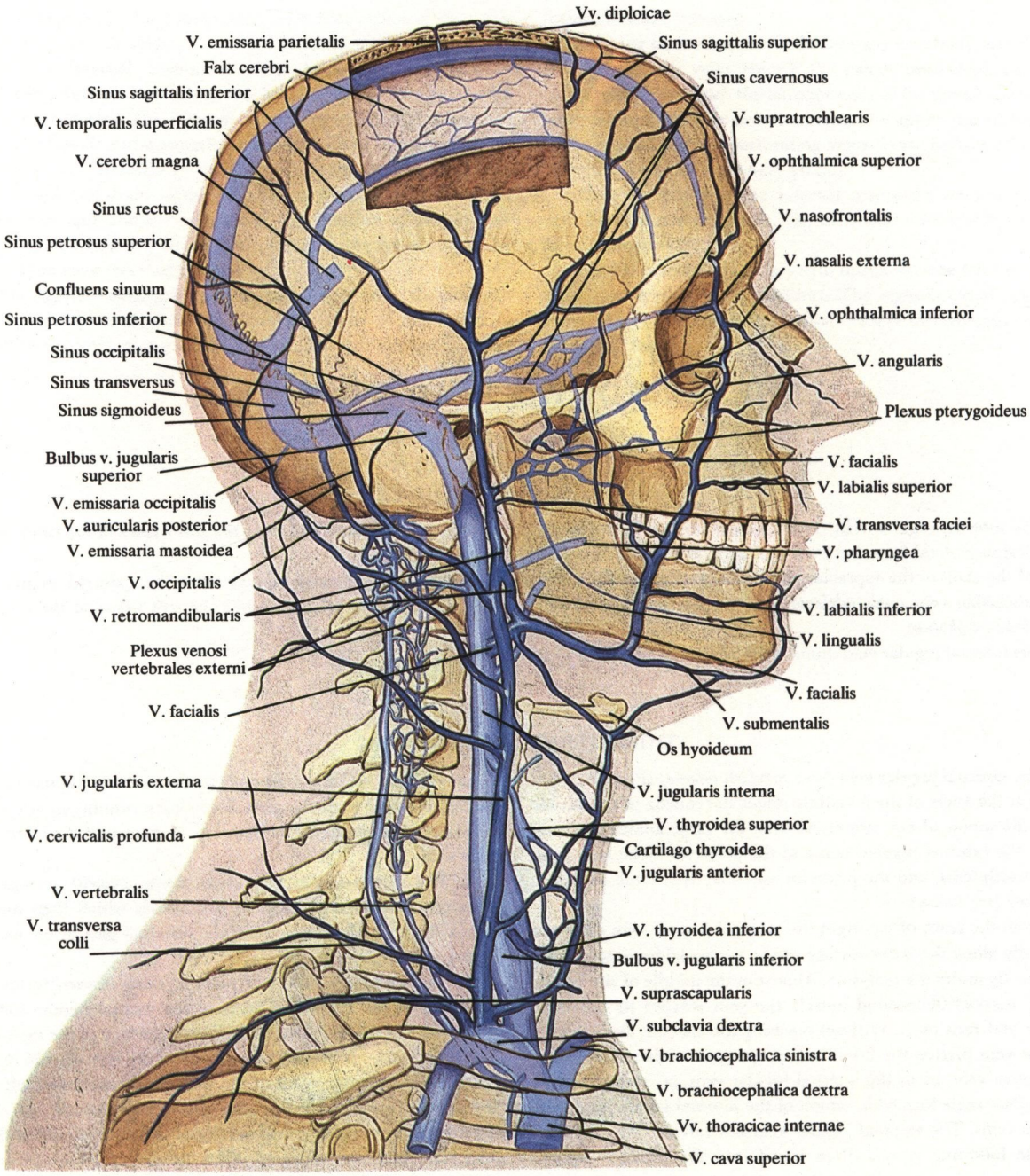

672. *Veins of head and neck;* right aspect (semischematical representation).

(Part of the parietal bone is removed; the diploic and emissary veins are visible.)

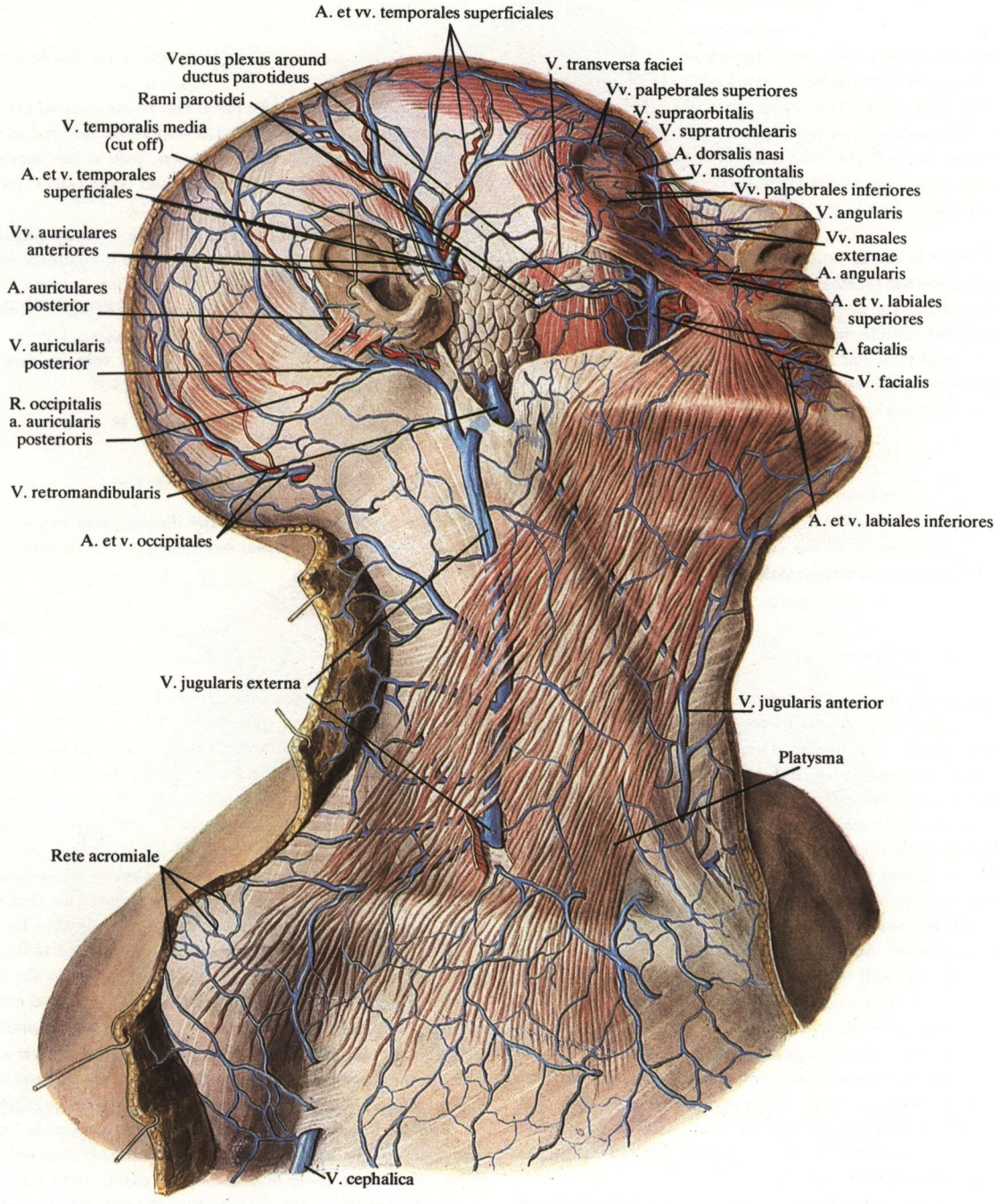

673. ***Superficial veins of head and neck;*** right aspect ($^1/_2$).

(The skin and subcutaneous fat are removed; the vessels are dissected.)

THE INTERNAL JUGULAR VEIN

The **internal jugular vein** *(vena jugularis interna)* (Figs 669, 672, 674–677) begins in the jugular foramen of the skull and occupies its posterior, larger, part. The beginning of the vein is dilated and known as the **upper bulb of the jugular vein** *(bulbus venae jugularis superior)*. From the bulb the main trunk of the internal jugular vein descends and is at first related to the posterior wall of the internal carotid artery and then to the anterior wall of the external carotid artery.

From the level of the upper border of the larynx the internal jugular vein stretches together with the common carotid artery and the vagus nerve on the deep muscles of the neck, behind the sternocleidomastoid muscle, in the common connective-tissue sheath forming the neurovascular bundle of the neck. The internal jugular vein occupies a lateral position in the bundle, the common carotid artery lies medially, while the vagus nerve lies between them and to the back.

A dilatation forms at the distal end of the internal jugular vein before it opens into the subclavian vein above the level of the sternoclavicular joint. It is called the **lower bulb of the internal jugular vein** *(bulbus venae jugularis inferior)* and bears valves in its upper part at the union with the subclavian vein.

Behind the sternoclavicular joint the internal jugular vein unites with the subclavian vein to form the innominate vein *(vena brachiocephalica)*.

The right internal jugular vein is usually developed better than the left.

All the branches of the internal jugular vein are divided into intracranial and extracranial.

THE INTRACRANIAL BRANCHES

The group of intracranial branches of the internal jugular vein includes: (1) the sinuses of the dura mater *(sinus durae matris)*; (2) the ophthalmic veins *(venae ophthalmicae)*; (3) the internal auditory veins *(venae labyrinthi)*; (4) the diploic veins *(venae diploicae)*; (5) the meningeal veins *(venae meningeae)*; (6) the cerebral veins *(venae cerebri)*.

THE SINUSES OF THE DURA MATER

The **sinuses of the dura mater** *(sinus durae matris)* (Figs 677, 796, 797, 802) are peculiar venous vessels whose walls are formed by the layers of the dura mater. The sinuses have a property in common with the venous vessels: the inner surface of both is lined with endothelium. They differ in that: (1) the wall of the vein is elastic and formed of three layers, and when cut the lumen of the vein collapses, while the walls of the sinuses are tightly stretched and formed of strong fibrous tissue with an admixture of elastic fibres; when cut the lumen of the sinus gapes; (2) the veins have valves but the sinuses do not. The cavity of the sinuses contains endothelium-covered fibrous trabeculae and incomplete septa stretching from one wall to the other; they are developed strongly in some sinuses. In distinction from veins, the sinuses do not have muscular elements in their walls.

The following are the sinuses of the dura mater.

1. The **superior sagittal sinus** *(sinus sagittalis superior)* has a triangular lumen and stretches on the upper border of the falx cerebri (a fold of the dura mater) from the crista galli to the internal occipital protuberance and usually opens there into the right transverse sinus *(sinus transversus dexter)*.

2. The **inferior sagittal sinus** *(sinus sagittalis inferior)* passes along the whole lower (free) border of the falx cerebri and unites with the straight sinus *(sinus rectus)*.

3. The **straight sinus** *(sinus rectus)* runs along the line of junction of the falx cerebri and the tentorium cerebelli. It is quadrangular and formed of the layers of the dura mater of the tentorium cerebelli. The sinus stretches from the posterior end of the inferior sagittal sinus to the internal occipital protuberance and opens there into the transverse sinus.

4. The **transverse sinus** *(sinus transversus)* is paired and located in the transverse sulcus of the skull bones along the posterior (attached) border of the tentorium cerebelli. Both sinuses communicate freely in the region of the internal occipital protuberance and then stretch laterally to the mastoid angle of the parietal bone. Each sinus is continuous there with the **sigmoid sinus** *(sinus sigmoideus)* which is lodged in the sulcus of the sigmoid sinus of the temporal bone and is continuous with the upper bulb of the jugular vein *(bulbus venae jugularis superior)* through the jugular foramen.

5. The **occipital sinus** *(sinus occipitalis)* passes in the attached border of the falx cerebelli, along the internal occipital crest, from the internal occipital protuberance to the foramen magnum. There it splits into marginal sinuses which curve round the left and right sides of the foramen magnum, and open into the sigmoid sinus, or, less frequently, directly into the upper bulb of the jugular vein.

The **confluence of the sinuses** *(confluens sinuum)* is located in the region of the internal occipital protuberance; the following sinuses meet there (only in one-third of cases): both transverse sinuses, the superior sagittal sinus, and the straight sinus.

6. The **cavernous sinus** *(sinus cavernosus)* is paired and situated on the lateral surfaces of the body of the sphenoid bone. Its lumen is irregularly triangular in shape.

The cavernous sinus is so named because of the great number of connective-tissue septa piercing its cavity and lending it a cavernous character.

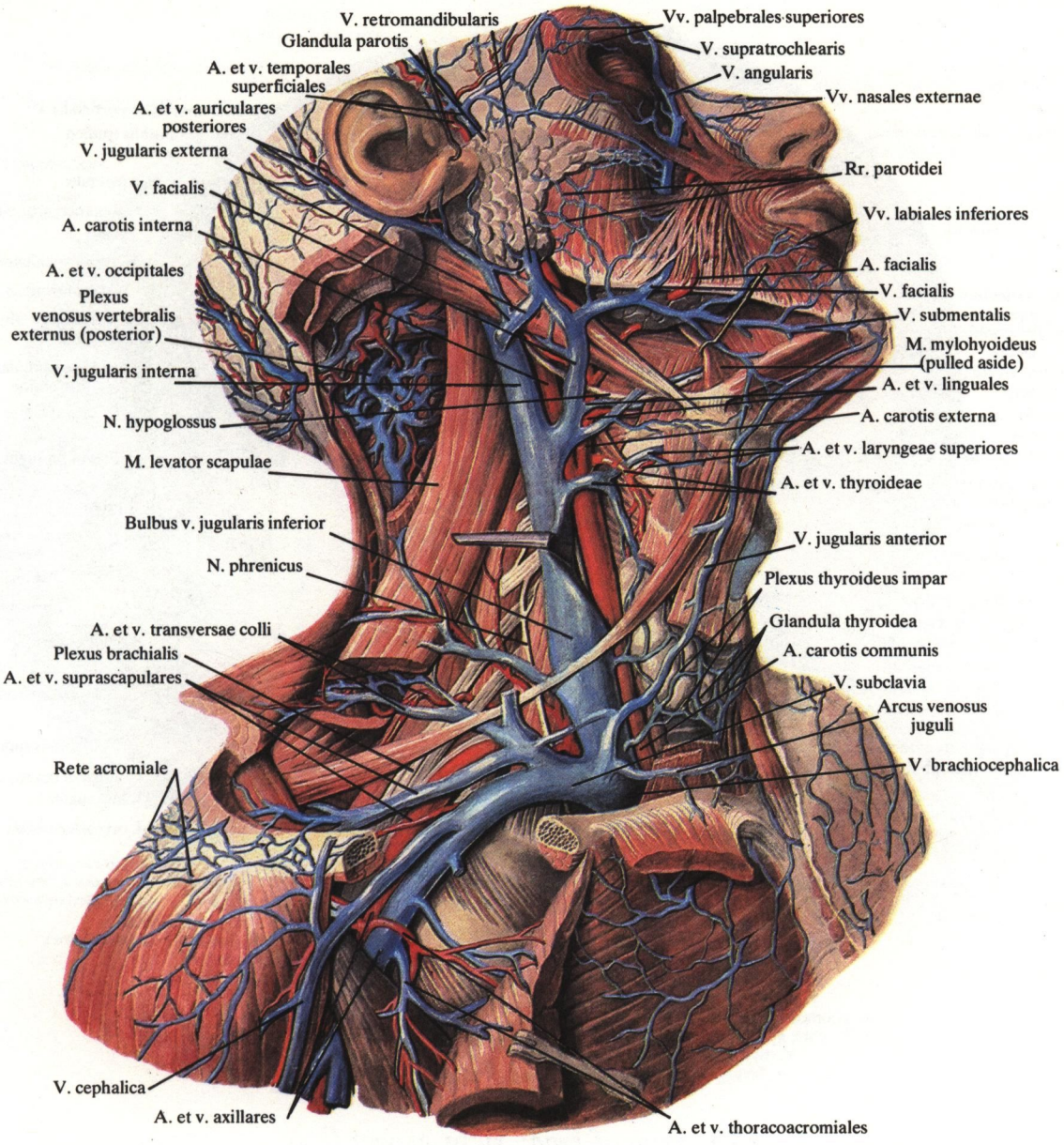

674. ***Veins and arteries of head, neck, and right shoulder girdle;*** lateral aspect ($^1/_2$).

(The anterolateral and lateral groups of muscles and the pectoralis major muscle are partly removed.)

The cavity of the cavernous sinus lodges the internal carotid artery *(arteria carotis interna)*, with the sympathetic plexus surrounding it, and the abducent nerve *(nervus abducens)*. The oculomotor nerve *(nervus oculomotorius)* and the trochlear nerve *(nervus trochlearis)* are embedded in the superolateral wall of the sinus; the ophthalmic nerve *(nervus ophthalmicus)* which is the first division of the trigeminal nerve, runs on the lateral wall.

7. The **intercavernous sinuses** *(sinus intercavernosi)* are situated around the sella turcica and the hypophysis cerebri. They connect the cavernous sinuses with each other thus forming together with them a closed venous ring.

8. The **sphenoparietal sinus** *(sinus sphenoparietalis)* is paired and lies along the lesser wings of the sphenoid bone; it opens into the cavernous sinus.

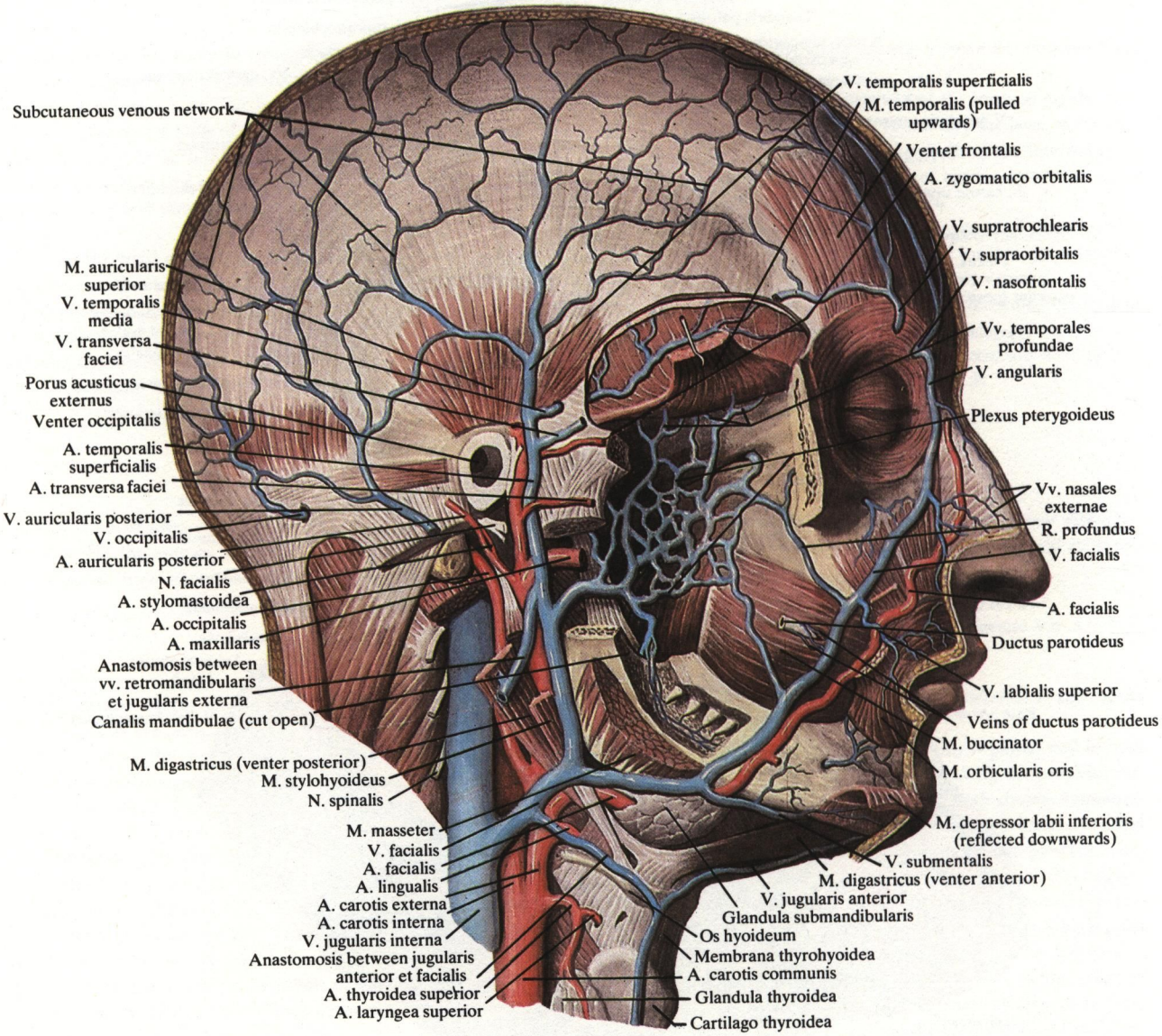

675. *Veins of head;* right aspect ($^1/_2$).

(The zygomatic bone, part of the mandible, and the auricle are removed.)

9. The **superior petrosal sinus** *(sinus petrosus superior)* is paired and lodged in the groove for it on the temporal bone. It runs from the cavernous sinus and its posterior end reaches the sigmoid sinus.

10. The **inferior petrosal sinus** *(sinus petrosus inferior)* is paired and lies in the groove for it on the occipital and temporal bones. The sinus stretches from the posterior end of the cavernous sinus to the upper bulb of the jugular vein.

11. The **network of the basilar sinuses** *(plexus basilaris)* is located in the region of the clivus of the sphenoid and occipital bones. It connects both cavernous and both petrosal sinuses, and joins the internal vertebral plexus *(plexus venosus vertebralis internus)* inferiorly.

The sinuses of the dura mater receive the following veins.

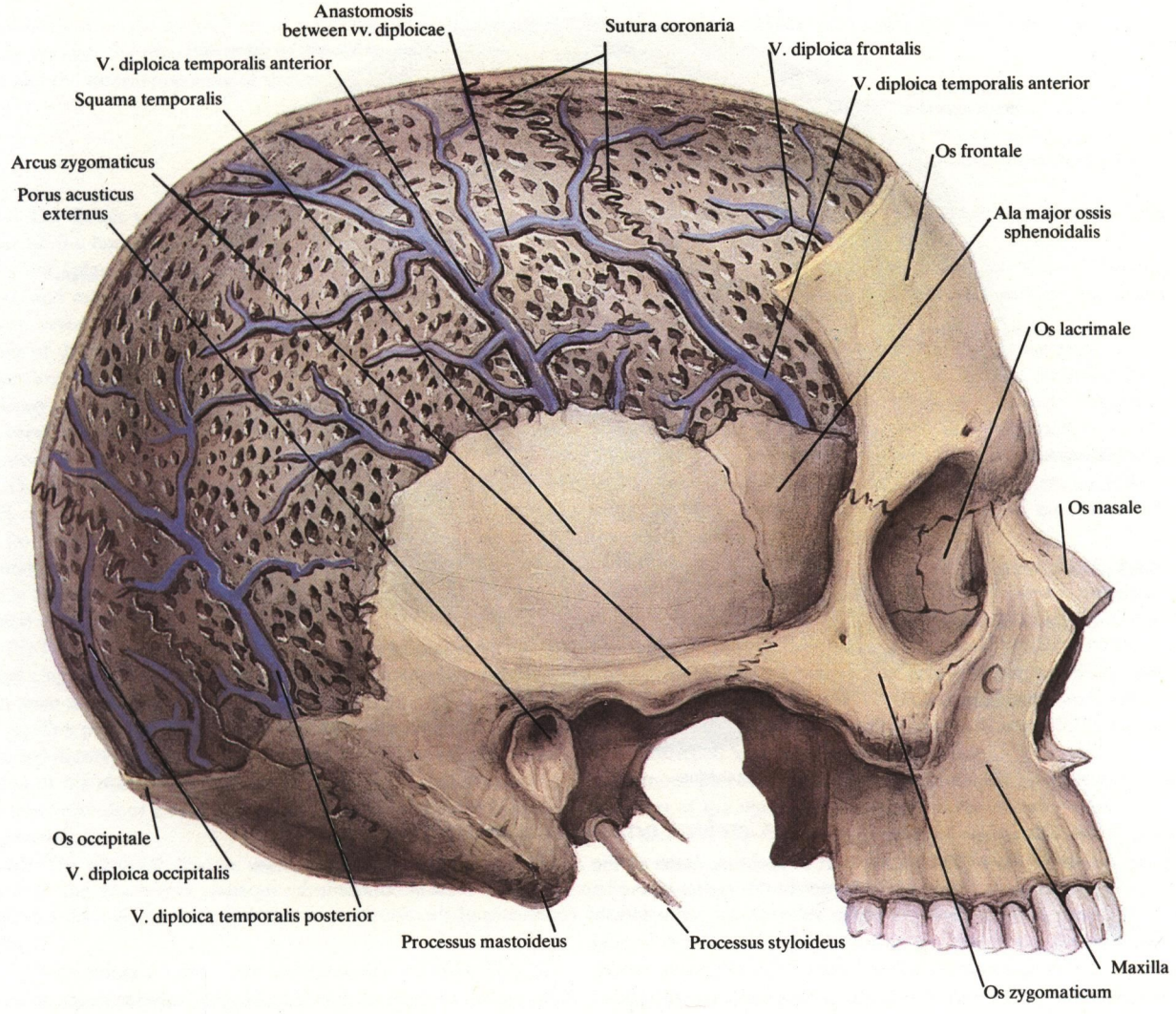

676. *Diploic veins of cranial bones,* right aspect of skull ($^2/_3$).

(Most of the outer table of the skull is removed.)

THE VEINS OF THE ORBIT AND EYEBALL

1. The **superior ophthalmic vein** *(vena ophthalmica superior)* (Fig. 672) stretches backwards from the medial angle of the eye on the medial wall of the orbit at the junction with the roof; it is accompanied by the supra-orbital artery.

Almost in the middle of the length of the medial wall of the orbit the vein deviates laterally, runs above the superior rectus muscle *(musculus rectus superior oculi)*, then curves backwards and enters the cavity of the skull through the superior orbital fissure to open immediately into the cavernous sinus.

The following vessels unite with the superior ophthalmic vein:

(a) the veins of the eyeball—the **central vein of the retina** *(vena centralis retinae)*, the **ciliary veins** *(venae ciliares)*, the **venae vorticosae** (*venae vorticosae* s. *venae choroideae oculi*), and the **episcleral veins** *(venae episclerales)* (see Vol. III, *The Organ of Vision*);

(b) the veins of the region of the forehead and nose—the **supra-orbital vein** *(vena supraorbitalis)*, the **nasofrontal vein** *(vena nasofrontalis)*;

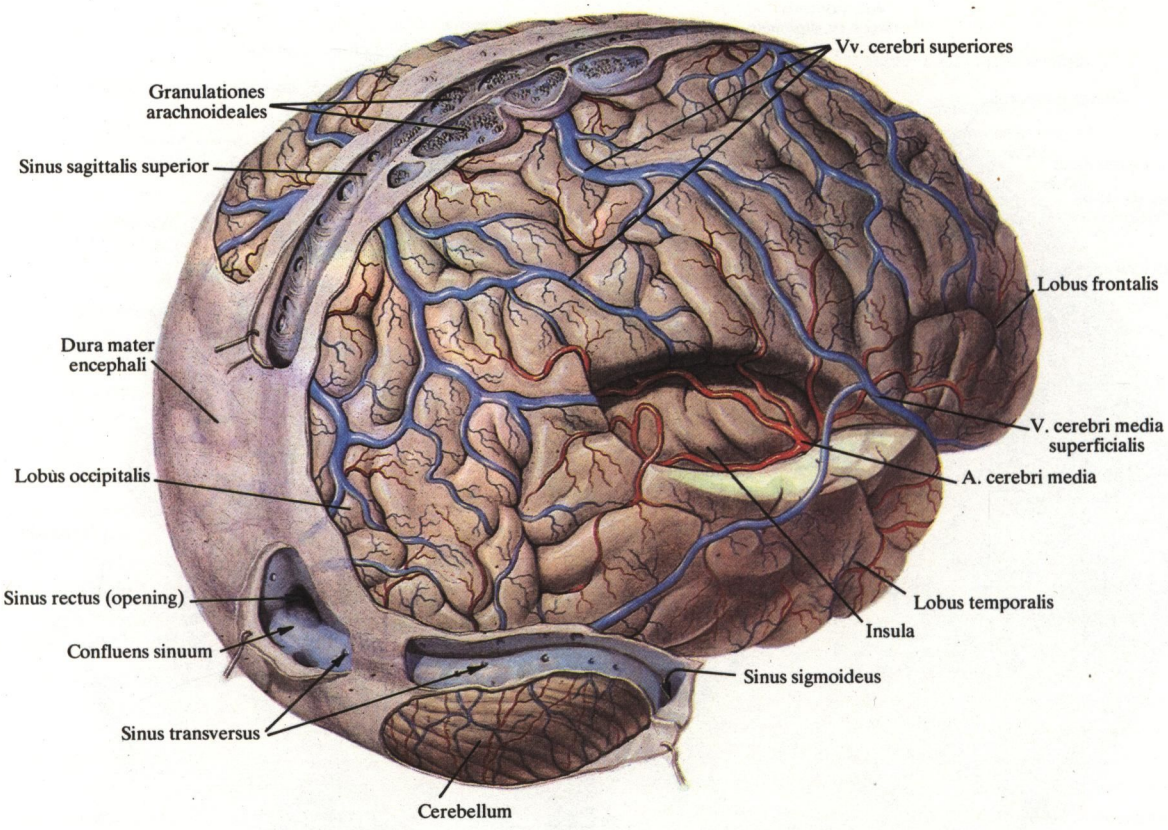

677. *Cerebral veins (venae cerebri)* ($^5/_6$).

(The greater part of the dura mater of the right cerebral hemisphere is removed; an area of brain matter in the region of the lateral cerebral fossa is removed; the superior sagittal and the transverse sinuses, and the confluence of the sinuses are cut open.)

(c) the veins of the eyelids—the **palpebral veins** *(venae palpebrales)*;

(d) the **conjunctival veins** *(venae conjunctivales)*;

(e) the **muscular veins** from the superior and medial rectus muscles;

(f) the vein collecting blood from the lacrimal gland and the lateral rectus muscle—the **lacrimal vein** *(vena lacrimalis)*;

(g) the **ethmoidal veins** *(venae ethmoidales)*.

2. The **inferior ophthalmic vein** *(vena ophthalmica inferior)* forms at the inferomedial angle of the anterior part of the orbit from union of the veins of the lacrimal sac and the muscular veins. It then runs on the floor of the orbit along the inferior rectus muscle *(musculus rectus inferior oculi)* and anastomoses there with the superior ophthalmic vein *(vena ophthalmica superior)*.

In the posterior part of the orbit the inferior ophthalmic vein divides into two branches: one branch passes into the cavity of the skull through the superior orbital fissure and opens into the cavernous sinus, the other deviates laterally, issues through the inferior orbital fissure to empty into the deep facial vein *(vena faciei profunda)*.

The superior and inferior ophthalmic veins are valveless.

THE VEINS OF THE INTERNAL EAR

The group of veins of the internal ear *(venae auditivae)* (see Vol. III, *The Organ of Hearing*) includes: (a) the veins from the vestibule of the internal ear and the semicircular canals. The former comes out through the aqueduct of the vestibule, the latter issues through the subarcuate fossa and opens into the superior petrosal sinus; (b) the **internal auditory veins** *(venae labyrinthi)* (Fig. 978)

drain blood from the cochlea, come out of the pyramid of the vestibule through the internal auditory meatus *(meatus acusticus internus)* and the external opening of the cochlear canaliculus *(apertura externa canaliculi cochleae)* and open into the inferior petrosal sinus.

THE DIPLOIC AND MENINGEAL VEINS

1. The **diploic veins** *(venae diploicae)* are the veins of the spongy tissue of the bones of the vault of the skull and have no valves. They are lodged in the canals of the diploë, unite with one another, and run mostly towards the base of the skull. Some of the diploic vessels pass through the foramina in the inner table of the bones of the skull and empty into the sinuses of the dura mater, others are connected with the veins of the scalp by means of the emissary veins *(venae emissariae)*. As a result the diploic veins and the veins of the scalp, as well as the sinuses of the dura mater communicate with each other.

The following large diploic veins are distinguished (Figs 672, 676).

(a) The **frontal diploic vein** *(vena diploica frontalis)* lies in the frontal squama close to the midline and carries venous blood partly into the superior sagittal sinus and partly into the supra-orbital vein *(vena supra-orbitalis)*;

(b) The **anterior parietal diploic vein** *(vena diploica temporalis anterior)* empties into the sphenoparietal sinus and the deep temporal vein *(vena temporalis profunda)*;

(c) The **posterior parietal diploic vein** *(vena diploica temporalis posterior)* drains the parietal and temporal bones and empties in the region of the mastoid emissary vein *(vena emissaria mastoidea)* into the transverse sinus and the posterior auricular vein *(vena auricularis posterior)*;

(d) The **occipital diploic vein** *(vena diploica occipitalis)* empties into the transverse sinus or into the occipital vein *(vena occipitalis)* through the occipital emissary vein *(vena emissaria occipitalis)*.

2. The **meningeal veins** *(venae meningeae)* are valveless. They accompany the meningeal arteries in pairs, anastomose with each other, and empty into the adjacent sinuses.

The **middle meningeal vein** *(vena meningea media)* is the largest vein of the dura mater. It runs in attendance to the middle meningeal artery, unites along its course with the sphenoparietal sinus, and, on leaving the cavity of the skull through the foramen spinosum, empties into the pterygoid plexus.

3. The **emissary veins** *(venae emissariae)* pass through openings in the skull and connect the veins of the scalp with the veins of the cavity of the skull.

The emissary veins are as follows:

(a) the **parietal emissary vein** *(vena emissaria parietalis)* passes through the parietal foramen and connects the superior sagittal sinus with the superficial temporal vein *(vena superficialis temporalis)*;

(b) the **occipital emissary vein** *(vena emissaria occipitalis)* is located in the region of the external occipital protuberance and connects the transverse sinus and the confluence of the sinuses with the occipital veins *(venae occipitales)*;

(c) the **posterior condylar emissary vein** *(vena emissaria condylaris)* is lodged in the posterior condylar canal (*canalis condylaris* s. *condyloideus*). It connects the sigmoid sinus with the deep cervical vein *(vena cervicalis profunda)* and the external vertebral plexus;

(d) the **mastoid emissary vein** *(vena emissaria mastoidea)* passes through the mastoid foramen of the temporal bone and connects the sigmoid sinus with the occipital vein *(vena occipitalis)* or the posterior auricular vein *(vena auricularis posterior)*.

Venous plexuses accompanying the vessels and nerves in the openings of the skull are also related to the emissary veins.

These are: (1) the **emissary veins of the carotid canal** *(plexus venosus canalis carotici)* connect the cavernous sinus with the pterygoid sinus along the course of the internal carotid artery *(arteria carotis interna)*; (2) the **veins of the foramen lacerum** run in the region of this foramen; (3) the **emissary veins of the foramen ovale** *(plexus venosus foraminis ovalis)* passes through the foramen ovale; (4) the **anterior condylar emissary vein** *(plexus venosus canalis hypoglossi)* encircles the hypoglossal nerve *(nervus hypoglossus)* in the anterior condylar canal *(canalis hypoglossi)* and connects the upper bulb of the internal jugular vein *(bulbus venae jugularis superior)* with the anterior vertebral plexus *(plexus venosus vertebralis anterior)*.

THE CEREBRAL VEINS

The **cerebral veins** *(venae cerebri)* (Figs 677, 796, 798, 799) are divided into superficial and deep.

The superficial veins of the cerebrum and cerebellum. The superficial cerebral veins drain blood from the superolateral, medial, and inferior surfaces of the cerebrum. They are as follows.

1. The **superior** and **inferior cerebral veins** (*venae cerebri superiores* et *inferiores*) form on the superolateral surface of the hemispheres from the venous network of the pia mater of the brain. They pierce the arachnoid mater of the brain *(arachnoidea encephali)* and carry blood to the neighbouring sinuses—the superior sagittal sinus, the transverse sinus, and others.

2. The **superficial middle cerebral vein** *(vena cerebri media superficialis)* originates in the upper part of the central sulcus *(sulcus centralis)* where it unites with the superior sagittal sinus. It runs in this sulcus and then in the lateral cerebral fossa *(fossa lateralis cerebri)* passes onto the inferior surface of the hemispheres, and opens into the cavernous or the sphenoparietal sinus.

Along its course the superficial middle cerebral vein has a su-

perior and **inferior anastomotic veins** (*venae anastomoticae superior* et *inferior*).

3. The **anterior cerebral vein** *(vena cerebri anterior)* stretches on the medial surface of the cerebral hemisphere in attendance to the anterior cerebral artery *(arteria cerebri anterior)*.

On the inferior surface of the cerebrum the anterior cerebral vein communicates by means of the anterior anastomotic vein with its fellow of the opposite side, and then both empty into the basal vein *(vena basalis)*.

4. The **basal vein** *(vena basalis)* is a paired vessel originating in the region of the anterior perforated substance *(substantia perforata anterior)* from the veins of the lentiform nucleus *(nucleus lentiformis)* and the tuber cinereum. It runs backwards, receives the anterior cerebral vein *(vena cerebri anterior)*, and together with the optic tract *(tractus opticus)* curves round the lateral surface of the cerebral peduncle.

After coming out on the upper surface of the tectal lamina, the basal vein empties into the internal cerebral vein *(vena cerebri interna)*. In front of the cerebral peduncles the left and right basal veins anastomose by means of the posterior anastomotic vein.

5. The **superior** and **inferior cerebellar veins** (*venae cerebelli superiores* et *inferiores*) are distinguished in the cerebellum. The superior veins empty into the straight sinus and the great cerebral vein; the inferior veins drain into the transverse and inferior petrosal sinuses.

The deep veins of the cerebrum. The deep veins of the cerebrum drain blood from the white matter of the hemispheres, the nuclei of the base of the cerebrum, the walls of the ventricles, and the vascular plexus of the cerebrum.

The following are the deep veins of the cerebrum.

1. The **vein of the septum lucidum** *(vena septi pellucidi)* collects blood from the walls of the anterior horn of the lateral ventricles and runs from front to back in the septum lucidum. It opens into the thalamostriate vein *(vena thalamostriata)* near the interventricular foramen.

2. The **thalamostriate vein** *(vena thalamostriata)* lies in the intermediate sulcus between the caudate nucleus and the thalamus. It receives blood from these structures and then runs in the stria semicircularis *(stria terminalis)* from back to front, curves round the anterior periphery of the thalamus, and receives the vein of the septum lucidum. After that, the thalamostriate vein turns back and unites with the choroid vein *(vena choroidea)* in the region of the interventricular foramen, and is then continuous with the internal cerebral vein *(vena cerebri interna)*.

3. The **internal cerebral vein** *(vena cerebri interna)* is a paired vessel. It is formed in the region of the interventricular foramen and passes backwards between the two layers of the tela choroidea of the third ventricle. At the level of the posterior wall of the third ventricle the internal cerebral vein receives the vein of the hippocampus, and then the left and right internal cerebral veins converge and unite above the tectal lamina to form the great cerebral vein *(vena cerebri magna)*.

Almost at their union the internal cerebral veins receive the left and right basal veins *(venae basales)*, respectively.

Each basal vein, as it is pointed out above, originates on the inferior surface of the cerebrum from veins of the lentiform nucleus and the tuber cinereum.

4. The **great cerebral vein** *(vena cerebri magna)* is lodged deep in the transverse fissure of the cerebrum *(fissura transversa cerebri)*. It measures about 1 cm in length, runs from front to back, between the inferior surface of the splenium of the corpus callosum *(splenium corporis callosi)* and the tectal lamina, and empties into the straight sinus.

After draining venous blood from the bones of the skull, the meninges, and the cerebrum, the sinuses of the dura mater carry most of it into the internal jugular vein. For instance, blood from the confluence of the sinuses *(confluens sinuum)* drains into the transverse sinus, then into the sigmoid sinus, and reaches the upper bulb of the jugular vein.

Blood from the intercavernous sinus in the region of the sella turcica is drained along the inferior petrosal sinus directly into the upper bulb of the jugular vein, and along the superior petrosal sinus it flows into the sigmoid sinus.

Besides, some of the blood from the sinuses of the dura mater drains into the extracranial branches of the internal jugular vein through the emissary veins and the venous plexuses in the region of some of the openings in the skull.

THE EXTRACRANIAL BRANCHES

The extracranial branches of the internal jugular vein drain the visceral cranium, the soft tissues of the head, and the organs and muscles of the neck.

1. The **common facial vein** *(vena facialis)* (Figs 672, 675) begins at the medial angle of the eye as the **angular vein** *(vena angularis)*, descends obliquely from front to back behind the facial artery *(arteria facialis)*, and passes under the zygomaticus muscle; on reaching the lower border of the mandible the vein curves round it in front of the anterior border of the masseter muscle, and then runs slightly backwards on the lateral surface of the submandibular gland. There it pierces the superficial layer of the cervical fascia forming the capsule of the submandibular gland, and unites with the posterior facial vein *(vena retromandibularis)* at the angle of the mandible.

From the angle of the mandible the common facial vein runs through the carotid triangle *(trigonum caroticum)* backwards and downwards. At the level of the hyoid bone it crosses obliquely the lateral and anterior surfaces of the external carotid artery and empties into the internal jugular vein.

The following veins communicate with the common facial vein.

(a) The **supratrochlear vein** *(vena supratrochlearis)* drains blood

from the region of the forehead, the eyebrows, the bridge of the nose, and the eyelids. It descends obliquely from the forehead to the root of the nose and opens there into the angular vein *(vena angularis)*. By means of its branches the supratrochlear vein anastomoses with the temporal veins and its fellow of the opposite side.

(b) The **supra-orbital vein** *(vena supra-orbitalis)* originates at the lateral angle of the eye and then runs under the orbicularis oculi muscle above the supra-orbital margin towards the medial angle of the eye and empties there into the angular vein *(vena angularis)*.

(c) The **nasofrontal vein** *(vena nasofrontalis)* is a tributary of the superior ophthalmic vein *(vena ophthalmica superior)*. It emerges from the orbit above the medial palpebral ligament and contributes to the formation of the angular vein *(vena angularis)*.

(d) The veins of the upper eyelid are called the **upper palpebral veins** *(venae palpebrales superiores)*; they empty into the angular vein at its origin.

(e) The **lower palpebral veins** *(venae palpebrales inferiores)* carry venous blood from the lower eyelid and the network around the nasolacrimal duct, and run downwards and medially to open into the common facial vein *(vena facialis)*.

(f) The **external nasal veins** *(venae nasales externae)* stretch from the bridge and alae of the nose and open into the medial surface of the common facial vein.

(g) The **superior labial veins** *(venae labiales superiores)* form from the veins of the upper lip and run backwards and laterally to empty into the common facial vein slightly above the angle of the mouth.

(h) The **inferior labial veins** *(venae labiales inferiores)* drain blood from the veins of the lower lip, run backwards and slightly downwards, and empty into the common facial vein a little above the border of the mandible.

(i) The **veins from the masseter muscle** drain the muscle and empty into the posterior periphery of the common facial vein below the angle of the mouth.

(j) The **parotid veins** *(rami parotidei)*.

(k) The **submental vein** *(vena submentalis)* forms from the veins of the floor of the cavity of the mouth and the sublingual salivary gland, as well as from the veins of the lymph glands located in this region. The submental vein passes backwards along the border of the mandible and empties into the common facial vein where the last-named runs on the lateral surface of the submandibular gland.

(l) The **palatine veins** *(venae palatinae)* commence from the tonsillar venous plexus *(plexus venosus tonsillaris)*, the veins of the lateral wall of the pharynx, and the veins of the soft palate. Each vein accompanies the ascending palatine artery *(arteria palatina ascendens)* and opens into the common facial vein *(vena facialis)* at the level of the hyoid bone.

All branches of the common facial vein possess valves. The common facial vein is connected with the cavernous sinus through the nasofrontal vein *(vena nasofrontalis)* and then through the superior ophthalmic vein *(vena ophthalmica superior)*, with the veins of the pharynx by means of the palatine veins *(venae palatinae)*, and with the posterior facial vein *(vena retromandibularis)* through the deep facial vein *(vena faciei profunda)*.

(m) The **deep facial vein** *(vena faciei profunda)* begins in the infratemporal fossa and unites there with the sphenopalatine vein *(vena sphenopalatina)*, the inferior ophthalmic vein *(vena ophthalmica inferior)*, the pterygoid plexus *(plexus pterygoideus)*, and the alveolar venous plexus *(plexus venosus alveolaris)* draining the mucous membrane of the maxillary sinus, the gums, and the upper posterior teeth. The deep facial vein runs forwards and slightly laterally, arches over the lower border of the zygomatic process, and lies on the lateral surface of the buccinator muscle to reach the posterior periphery of the common facial vein, a little above the opening of the superior labial vein *(vena labialis superior)*.

2. The **posterior facial vein** *(vena retromandibularis)* is a direct continuation of the superficial temporal vein *(vena temporalis superficialis)*. It is located in front of the concha of the auricle and descends first through the tissue of the parotid gland and then on the lateral surface of the external carotid artery behind the ramus of the mandible. At the angle of the mandible the posterior facial vein turns forwards and empties into the internal jugular or the common facial vein. The posterior facial vein receives the following vessels.

(a) The **superficial temporal vein** *(vena temporalis superficialis)* drains blood from the subcutaneous venous network of the lateral surface of the calvaria, from the area supplied with blood by the superficial temporal artery *(arteria temporalis superficialis)*. The superficial temporal vein descends behind the superficial temporal artery and in front of the concha of the auricle, and is continuous with the posterior facial vein *(vena retromandibularis)*. Valves occur in the superficial temporal vein close to the junction.

The superficial temporal vein anastomoses with its fellow of the opposite side, and with the supratrochlear and posterior auricular veins, and receives also the parietal emissary vein *(vena emissaria parietalis)*.

(b) The **middle temporal vein** *(vena temporalis media)* forms in the tissue of the temporal muscle, runs in it from front to back under the temporal fascia, and forms a small posteriorly convex arch. This vein has valves.

In the temporal muscle the middle temporal vein anastomoses with the deep temporal veins *(venae temporales profundae)*, and at the lateral angle of the eye—with the superficial venous network of the face.

Above the root of the zygomatic arch the middle temporal vein pierces the temporal fascia and unites with the superficial temporal vein.

(c) The **parotid veins** *(venae parotideae)* issue from the tissue of the parotid gland as several small vessels.

(d) The **anterior auricular veins** *(venae auriculares anteriores)* drain the anterior surface of the concha of the auricle and the external auditory meatus.

(e) The **articular veins of the mandible** *(venae articulares temporomandibulares)* drain the venous network surrounding the mandibular joint. The network receives the veins of the external auditory

meatus, the veins of the tympanic membrane, and the tympanic veins *(venae tympanicae)*.

(f) The **transverse facial vein** *(vena transversa faciei)* carries blood from the lateral surface of the face. It stretches backwards between the parotid duct and the zygomatic arch in attendance to the transverse facial artery (there are often two accompanying veins).

(g) The **stylomastoid vein** *(vena stylomastoidea)* accompanies the stylomastoid artery.

(h) The **maxillary vein** *(vena maxillaris)* is located behind (deeper than) the neck of the mandible and attends the first part of the maxillary artery; this vein has valves. The maxillary vein carries blood from the pterygoid plexus.

The **pterygoid plexus** *(plexus pterygoideus)* is situated in the region of the infratemporal fossa *(fossa infratemporalis)* on the surface of the lateral and medial pterygoid muscles and receives the following vessels: (1) the **deep temporal veins** *(venae temporales profundae)*, three or four in number, running from the temporal muscle; (2) the **middle meningeal veins** *(venae meningeae mediae)* accompanying the middle meningeal artery; most of them have valves; (3) the **pterygoid, masseter,** and **buccal veins,** as well as veins collecting blood from the cavity of the nose and the lower teeth.

The pterygoid plexus is connected with the cavernous sinus by means of the veins of the foramen lacerum and the **venous plexus of the carotid canal** *(plexus venosus canalis carotici)*, as well as by the **emissary veins of the foramen ovale** *(plexus venosus foraminis ovalis)*.

The pterygoid plexus is connected also with the common facial vein via the posterior facial vein *(vena retromandibularis)*.

The internal jugular vein receives the following vessels in the neck.

1. The **pharyngeal veins** *(venae pharyngeae)* originate from the **pharyngeal venous plexus** *(plexus venosus pharyngeus)* and run from the lateral and posterior walls of the pharynx. The pharyngeal plexus is connected with the veins of the pharyngotympanic tube *(venae tubae auditivae)*, those of the soft palate and the dura mater, and with the veins of the pterygoid canal *(venae canalis pterygoidei)*. The pharyngeal plexus is connected also with the pterygoid and vertebral plexuses. The pharyngeal veins are valveless. They begin at different levels of the pharynx, ascend on its side wall alongside the ascending pharyngeal artery, and empty into the internal jugular vein and into its roots.

2. The **lingual vein** *(vena lingualis)* forms at the root of the tongue and accompanies the lingual artery *(arteria lingualis)* to the anterior border of the hyoglossus muscle. There it deviates from the artery, stretches on the outer surface of the hyoglossus muscle, bypasses the greater horn of the hyoid bone, and empties into the internal jugular vein or the common facial vein.

The following are the tributaries of the lingual vein.

(a) The **dorsales linguae veins** *(venae dorsales linguae)* drain the submucosal venous network of the dorsum of the tongue; the network is strongly developed in the posterior part of the dorsum.

(b) The **profunda vein of the tongue** *(vena profunda linguae)*; its two trunks accompany the profunda artery of the tongue for its entire length.

(c) The **sublingual vein** *(vena sublingualis)* drains the submucosal venous network of the tip of the tongue and its sides as well as the sublingual and submandibular salivary glands.

(d) The **vena comitans of the hypoglossal nerve** *(vena comitans nervi hypoglossi)* unites in the anterior part with the sublingual vein and accompanies the hypoglossal nerve; it empties into the lingual vein near the greater horn of the hyoid bone.

All these veins have valves and either unite at the root of the tongue to form a single trunk of the lingual vein, or each opens separately into the internal jugular vein or into the common facial vein.

3. The **superior thyroid veins** *(venae thyroideae superiores)*, usually two in number, issue from the venous network of the upper part of the thyroid gland, run in attendance to the superior thyroid arteries, and then unite to form a single small vessel which empties into the internal jugular vein, or into the common facial vein, or into the lingual vein. The superior thyroid veins have valves and receive at their origin the **superior laryngeal vein** *(vena laryngea superior)* and the **sternocleidomastoid vein** *(vena sternocleidomastoidea)*.

THE VEINS OF THE UPPER LIMBS

Venae membri superioris

Superficial and deep veins of the upper limb are distinguished (Fig. 678).

The superficial veins stretch in the subcutaneous fat on the fascia proper of the muscles of the upper limb. They drain blood from the skin, the subcutaneous fat, and the venous networks lodged in these tissues.

The deep veins of the upper limb drain the muscles, the bones, and the joints. Their main trunks (called the *venae comitantes*) attend each artery of the upper limb.

The superficial and deep veins of the upper limb contain many valves. They anastomose with each other but the veins forming these anastomoses are valveless.

THE SUPERFICIAL VEINS

The group of superficial veins of the upper limb (Figs 679-681) includes the cephalic vein *(vena cephalica)* and the basilic vein *(vena basilica)*. Both begin from the venous networks of the hand. The superficial veins on the back of the hand are developed better.

On the palmar surface of the fingers is a network of venous vessels formed by the **palmar digital veins** *(venae digitales palmares)*. It anastomoses freely with the venous network of the dorsal surface of the fingers. At the base of the proximal phalanges the veins of the palmar network of the fingers form the **intercapitular veins** *(venae intercapitales)* which pass between the heads of the metacarpal bones to the back of the hand. On the palm at the base of the index, middle, ring, and little fingers the intercapitular veins unite to form an arch and empty into the **palmar metacarpal veins** *(venae metacarpeae palmares)*. The last-named are continuous with the superficial and deep palmar arches (*arcus venosi palmares superficiales* et *profundus*) from which the ulnar and radial veins (*venae ulnares* et *venae radiales*) arise.

The **dorsal venous network of the hand** *(rete venosum dorsale manus)* begins at the root of the nail and unites there with the veins of the palm.

Larger dorsal digital veins proper are distinguished among the branches of the dorsal venous network. Two veins run longitudinally on each finger and anastomose with each other to form the dorsal venous arches of the fingers on the dorsal surface of the middle and proximal phalanges.

Vessels draining blood from the veins of two adjacent fingers receive the intercapitular veins *(venae intercapitales)*, unite, and form four **dorsal metacarpal veins** *(venae metacarpeae dorsales)*. The dorsal veins of the thumb and little finger are continuous with vessels running on the radial and ulnar sides of the hand. The dorsal veins of the other fingers empty into the first and fourth dorsal metacarpal veins.

The first dorsal metacarpal vein continues on the forearm as the cephalic vein *(vena cephalica)*, the fourth dorsal metacarpal vein—as the basilic vein *(vena basilica)*.

The **cephalic vein** *(vena cephalica)* is a direct continuation of the first dorsal metacarpal vein. It ascends from the back of the hand, curves round the radio-ulnar joint, and runs first on the radial border of the forearm, and then, at the junction of the lower and middle thirds, passes to the palmar surface and reaches the elbow. From there it stretches on the upper arm, first in the lateral bicipi-

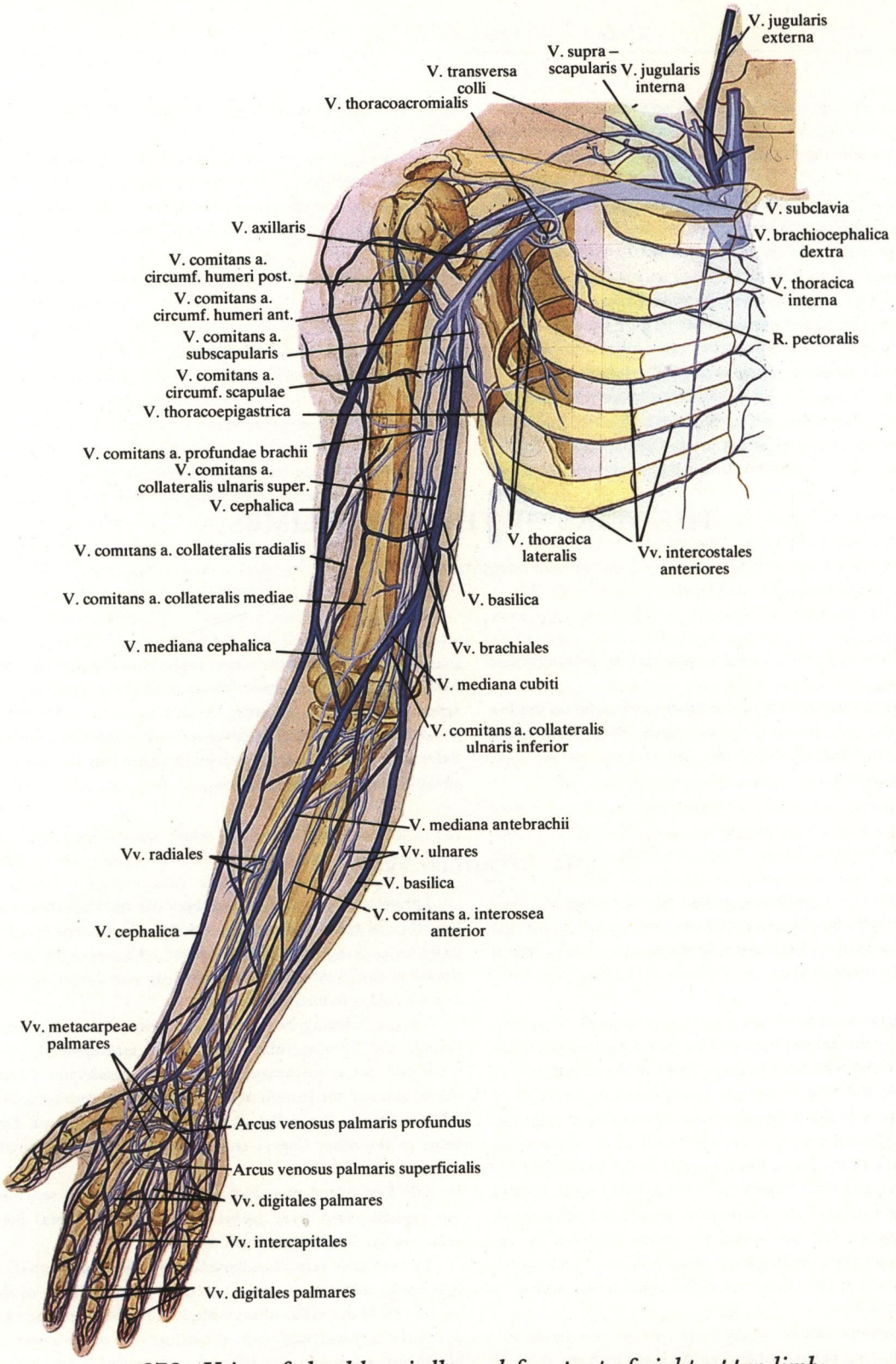

678. *Veins of shoulder girdle and free part of right upper limb;* palmar aspect (semischematical representation).

tal groove *(sulcus bicipitalis lateralis)* and then in the groove between the deltoid and the pectoralis major muscles; after that it pierces the fascia and penetrates deeply; on reaching the infraclavicular region the cephalic vein pierces the medial area of the clavipectoral fascia and empties into the axillary vein *(vena axillaris)*.

The **basilic vein** *(vena basilica)* is a continuation of the fourth dorsal metacarpal vein. It ascends first on the dorsal surface of the forearm and then gradually passes to the palmar surface and runs on its medial border to the elbow joint. There it receives the median cubital vein *(vena mediana cubiti)*, grows markedly in calibre, and passes to the upper arm to stretch in the medial bicipital groove *(sulcus bicipitalis medialis)*.

Approximately at the junction of the lower and middle thirds of the upper arm the basilic vein pierces the fascia, continues along its course, and drains into the brachial vein *(vena brachialis)*.

In some cases the basilic vein just anastomoses with the brachial veins and then passes together with the neurovascular bundle of the upper arm to the axillary fossa to empty there into the axillary vein.

The **median cubital vein** *(vena mediana cubiti)* begins from the cephalic vein on the upper third of the forearm, runs upwards and medially, crosses the cubital fossa obliquely, and empties into the basilic vein *(vena basilica)*. The median cubital vein is not always found as a single trunk.

The **median vein of the forearm** *(vena mediana antebrachii)*, when present, runs on the palmar surface of the forearm between the basilic vein *(vena basilica)* and the cephalic vein *(vena cephalica)*. In the proximal third of the upper arm it either stretches alongside the median cubital vein *(vena mediana cubiti)* or divides into two branches, one of which is called the **median cephalic vein** *(vena mediana cephalica)* and runs to the cephalic vein, while the other takes the name of the **median basilic vein** *(vena mediana basilica)* and ends in the basilic vein. The median cubital vein (or the median basilic vein) always anastomoses with the deep veins in the cubital fossa.

In the distal part of the forearm both the cephalic vein and the basilic vein are connected with the **deep palmar venous arch** *(arcus venosus palmaris profundus)*.

In addition, the basilic vein and the cephalic vein anastomose freely with each other along their course both on the palmar and on the dorsal surface of the forearm.

THE DEEP VEINS

The deep veins of the upper limb accompany the arteries in pairs (Figs 682-684).

Two venous arches occur on the hand.

The **superficial palmar venous arch** *(arcus venosus palmaris superficialis)* is poorly developed and stretches in attendance to the superficial palmar (arterial) arch.

The **deep palmar venous arch** *(arcus venosus palmaris profundus)* attends the deep palmar (arterial) arch.

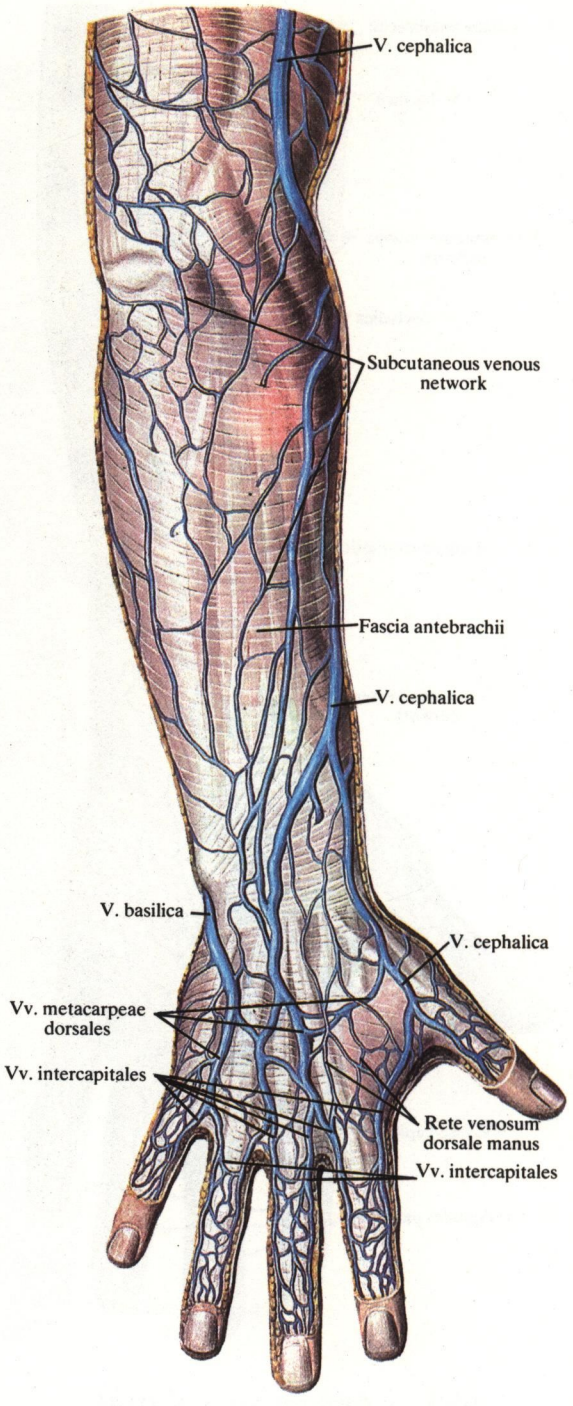

679. *Superficial veins of right forearm and hand;* dorsal aspect ($^2/_5$).

(The skin and subcutaneous fat are removed; the vessels are dissected.)

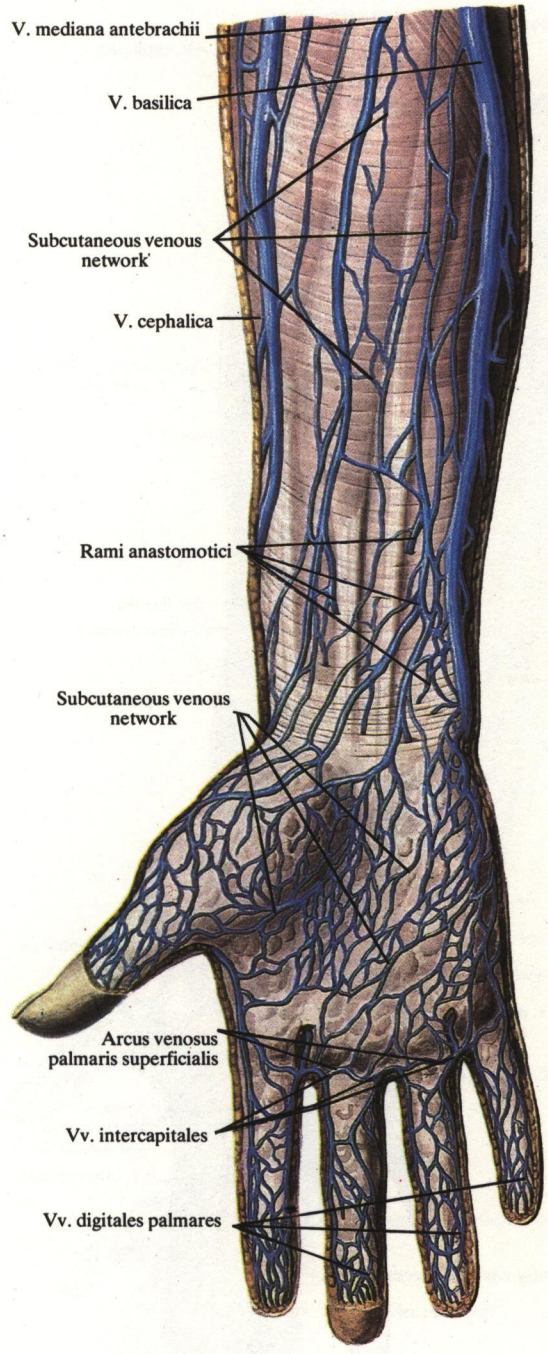

680. *Superficial veins of right forearm and hand;* palmar aspect ($^2/_5$).

(The skin and subcutaneous fat are removed; the vessels are dissected.)

The deep palmar venous arch is formed of two veins which anastomose with each other and receive paired **palmar metacarpal veins** *(venae metacarpeae palmares)*, which drain the interossei muscles, and some small branches from the deep palmar venous network lying on the bones and ligaments of the carpus. The palmar metacarpal veins anastomose with the veins on the back of the hand through the interosseous spaces of the metacarpus.

The deep palmar venous arch anastomoses with the first dorsal metacarpal vein in the first interosseous space of the metacarpus.

After passing to the forearm, the veins of the superficial and deep palmar arches form along the course of the vessels two communicating ulnar veins *(venae ulnares)* and two radial veins *(venae radiales)*.

The **ulnar** and **radial veins** (*venae ulnares* et *venae radiales*) run on both sides of the ulnar (or radial) artery to the cubital fossa; on the way they receive veins from the muscles and bones; the names of these tributaries correspond to the names of the branches of the ulnar and radial arteries.

In the cubital fossa the ulnar and radial veins unite to form two **brachial veins** *(venae brachiales)* which stretch in attendance to the brachial artery. Along their course the brachial veins receive some large and small vessels and enter the axillary fossa, in which they unite to form the axillary vein.

The **axillary vein** *(vena axillaris)* (Figs 627, 684) lies in the axillary fossa in front of the axillary artery. It stretches from the lower border of the pectoralis major muscle to the first rib and is the major vessel draining blood from the deep and superficial veins of the upper limb.

The axillary vein receives vessels which correspond with the branches of the axillary artery; these are the humeral circumflex veins *(venae circumflexae humeri)*, the subscapular veins *(venae subscapulares)*, and the lateral thoracic vein *(vena thoracica lateralis)*.

The following veins empty into the lateral thoracic vein:

(a) the **thoraco-epigastric veins** *(venae thoraco-epigastricae)* originating in the lateral thoracic and abdominal walls. They anastomose distally with the superficial epigastric vein *(vena epigastrica superficialis)* and run on the lateral surface of the thorax to the axillary fossa;

(b) veins carrying blood from the **areolar venous plexus** *(plexus venosus areolaris)* in the tissues surrounding the nipple of the mammary gland;

(c) veins originating from the upper six or seven posterior intercostal veins. They pierce the serratus anterior muscle and empty either into the lateral thoracic vein *(vena thoracica lateralis)*, or the thoraco-epigastric vein *(vena thoraco-epigastrica)*.

The cephalic vein also drains into the axillary vein.

At the lateral border of the first rib the axillary vein is continuous with the subclavian vein.

The **subclavian vein** *(vena subclavia)* is a direct continuation of the axillary vein. It lies on the superior border of the first rib in front of the scalenus muscles (anterior to the insertion of the scalenus anterior muscle), and then runs to the posterior surface of the sternoclavicular joint.

There the subclavian vein has a double valve and unites with

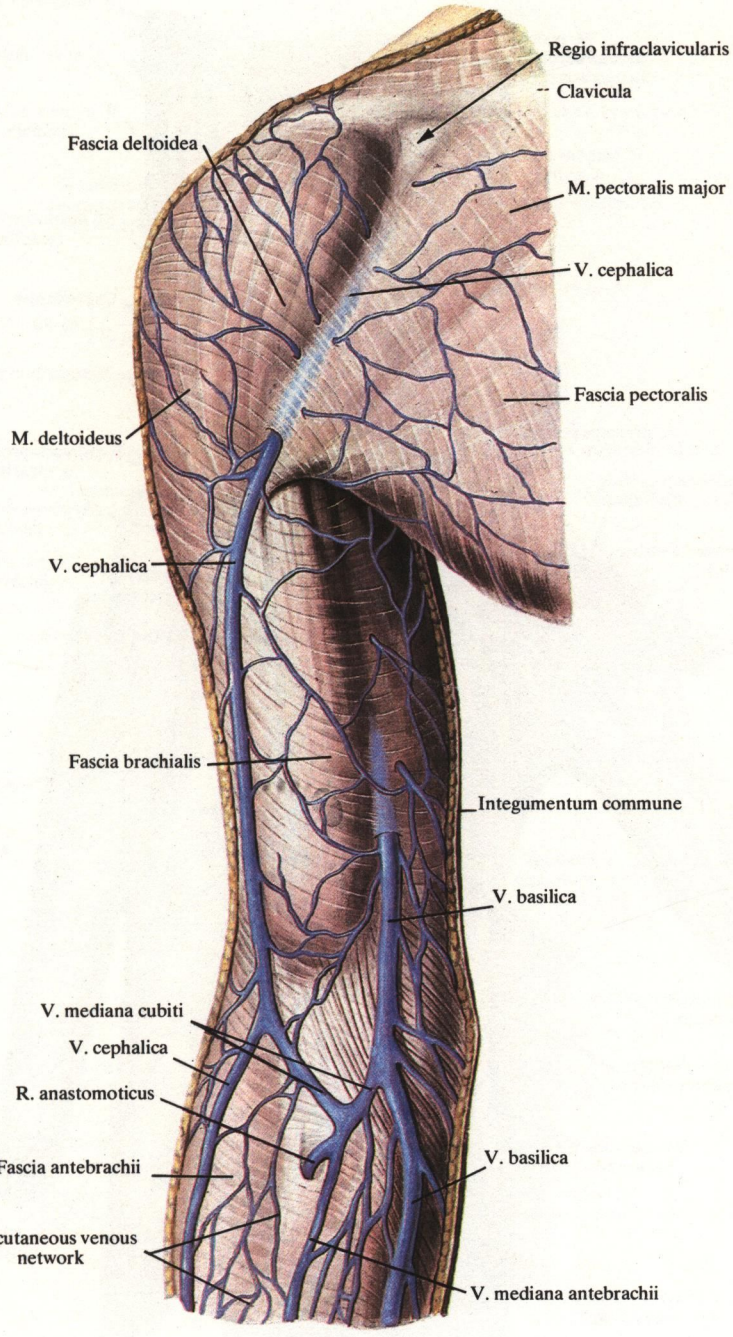

681. ***Superficial veins of right upper arm;*** medial aspect ($^2/_5$).
(The skin and subcutaneous fat are removed; the vessels are dissected.)

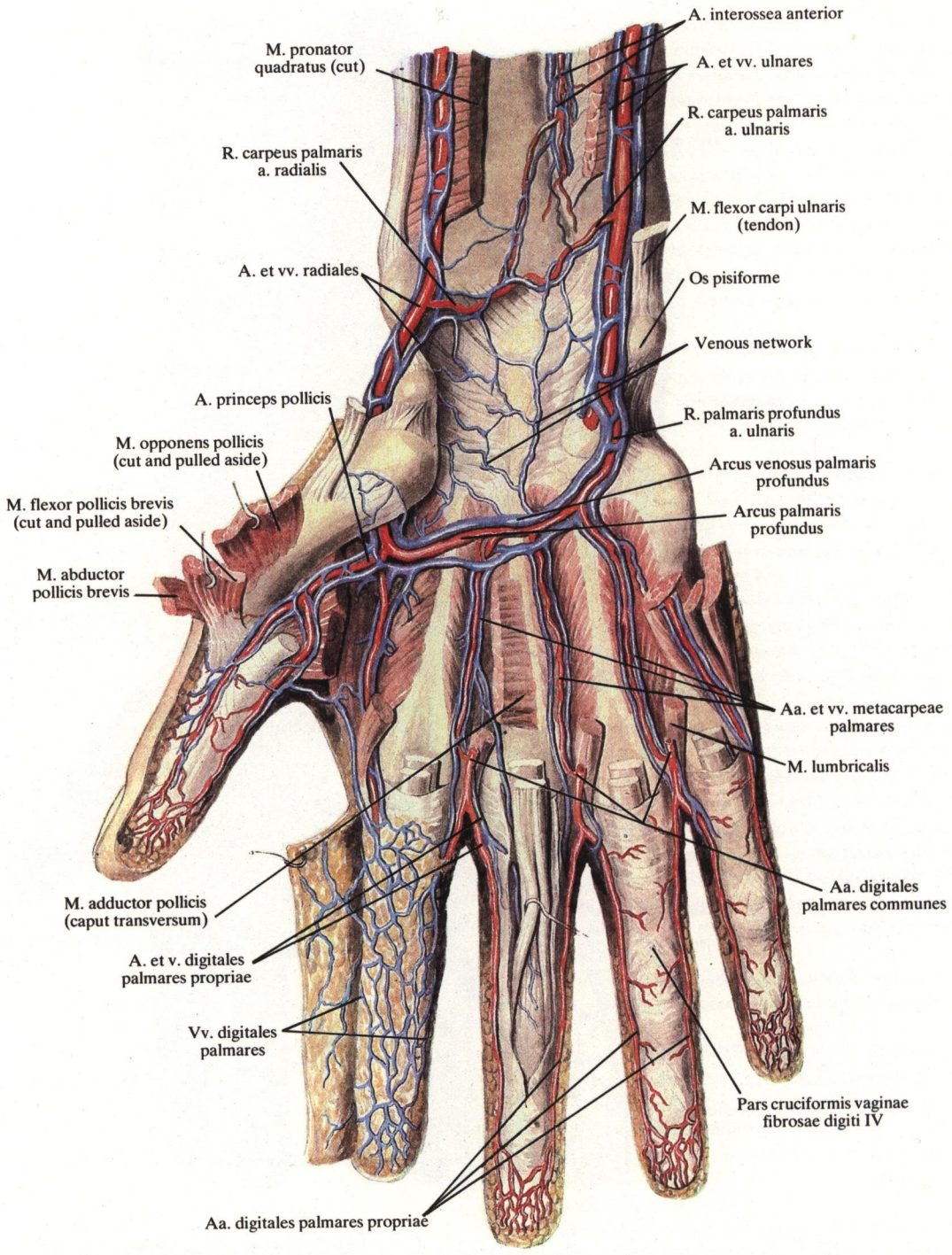

682. *Veins and arteries of right hand;* palmar aspect ($^3/_4$).

(Most of the muscles of the hand are removed.)

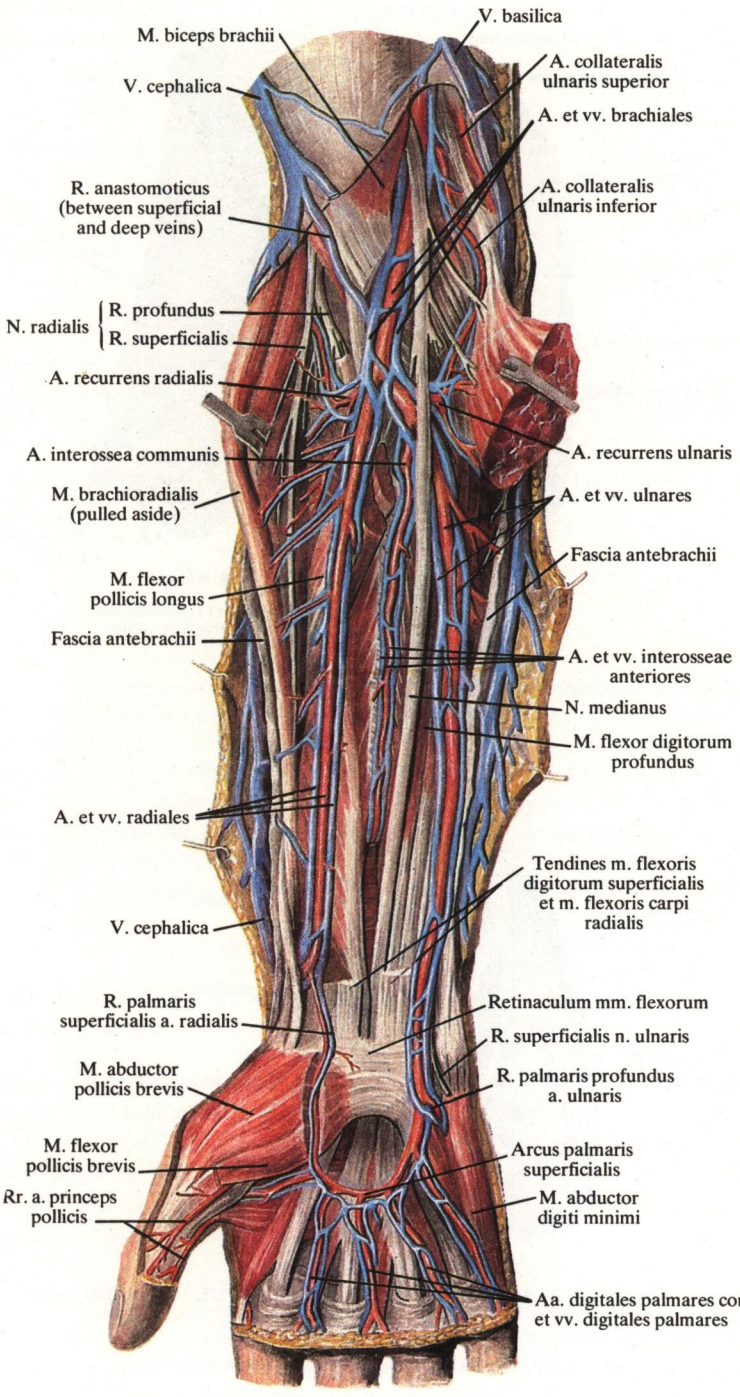

683. *Veins and arteries of right forearm and hand;* palmar aspect ($^3/_5$).

(The superficial muscles of the forearm are partly removed.)

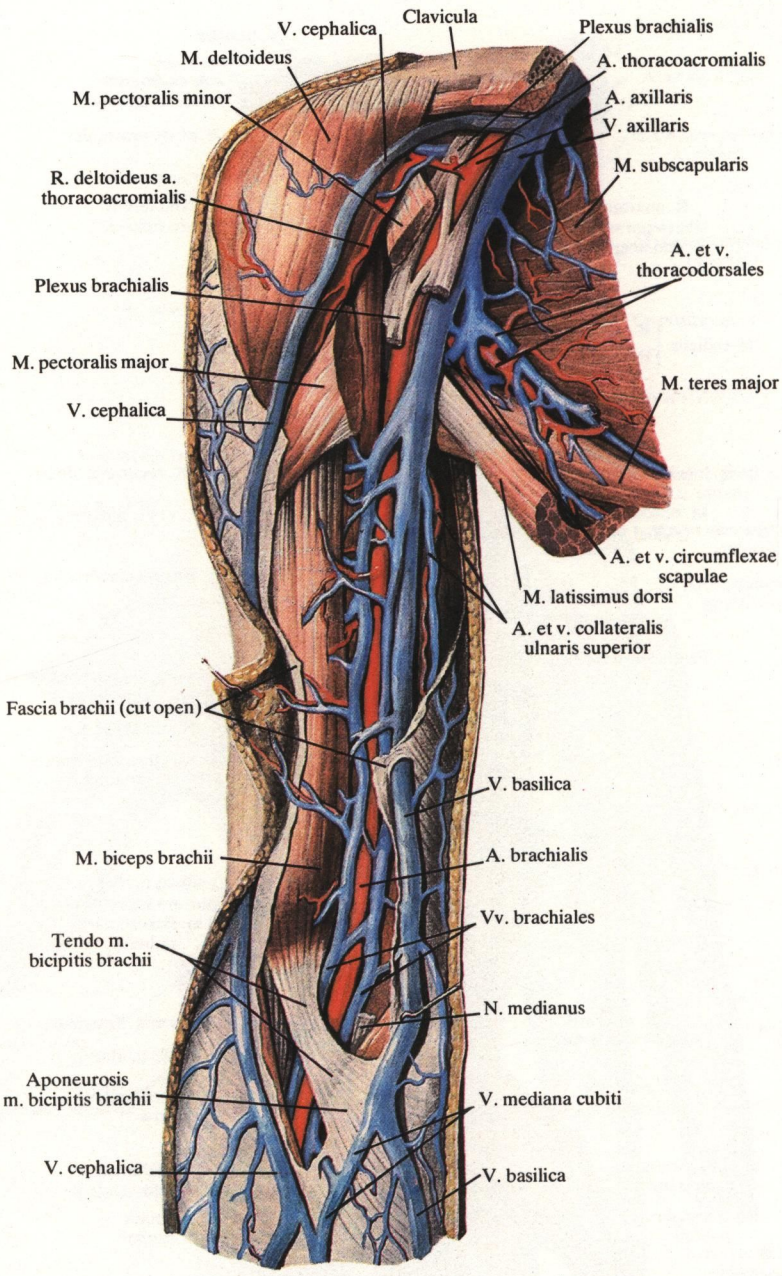

684. *Veins and arteries of right upper arm;* medial aspect ($^{2}/_{5}$).

(The brachial fascia is partly removed.)

the internal jugular vein to form the innominate vein *(vena brachiocephalica)*. The place of their junction is called on either side the **left** and **right venous angle** *(angulus venosus)*.

The following vessels open into the subclavian vein: the **transverse cervical veins** *(venae transversae colli)*, the **dorsal scapular vein** *(vena scapularis dorsalis)*, the **pectoral veins** *(venae pectorales)*, and an inconstant **acromiothoracic vein** *(vena thoracoacromialis)*. They run in attendance to the arteries of the same name.

THE SYSTEM OF THE INFERIOR VENA CAVA

THE VEINS OF THE TRUNK

Venae trunci

THE INFERIOR VENA CAVA

The **inferior vena cava** *(vena cava inferior)* (Fig. 685) drains blood from the lower limbs and the walls and organs of the pelvis and the cavity of the abdomen. It is formed on the right anterolateral surface of the fourth and fifth lumbar vertebrae by the union of the right and left common iliac veins (*venae iliacae communes dextra* et *sinistra*). From the site of its origin the inferior vena cava runs upwards and slightly to the right on the lateral surfaces of the bodies of the vertebrae to the vena-caval opening of the diaphragm *(foramen venae cavae)*.

The left border of the vein is in contact with the aorta for a long distance.

The posterior surface of the vein is in relation first with the lateral border of the right psoas major muscle and then with the right crus of the diaphragm.

Behind the inferior vena cava pass the right lumbar arteries *(arteriae lumbales dextrae)* and the right renal artery *(arteria renalis dextra)*.

At the level of the right renal artery the inferior vena cava is dilated, it deviates slightly to the right, passes in front of the medial border of the right suprarenal gland onto the posterior surface of the liver to lie in the groove for the vena cava. Then it passes through the vena-caval opening of the diaphragm into the pericardial cavity and empties immediately into the right atrium.

On the anterior surface of the inferior vena cava lie, from below upwards, first the root of the mesentery and the right testicular artery *(arteria testicularis)*, then the third part of the duodenum, above which is the head of the pancreas and partly the second part of the duodenum. Still higher is the root of the transverse mesocolon. The uppermost end of the vena cava is slightly dilated and surrounded on three sides by the tissue of the liver.

The areas of the anterior surface of the vena cava from its beginning to the level of the root of the mesentery inferiorly, and from the level of the root of the transverse mesocolon to the lower border of the liver superiorly, are covered by the peritoneum.

The inferior vena cava drains two groups of veins—parietal and visceral.

THE PARIETAL VEINS

The following vessels form the group of parietal branches of the inferior vena cava.

1. The **lumbar veins III** and **IV** (*venae lumbales III* et *IV*) (Fig. 685), two on the left and two on the right, pass between the muscles of the abdominal wall; like the intercostal veins, along the upper border of the lumbar arteries whose course they follow.

The lumbar veins receive a posterior branch running between the transverse processes from the skin and muscles of the back, and in the intervertebral foramina drain the vertebral plexuses. The small trunks of the lumbar veins issue from under the medial border of the psoas major muscle, run on the anterior surface of the vertebral column (the left veins behind the aorta) to the inferior vena cava, and empty into it on the posterior wall.

The lumbar veins possess a few valves; on either side of the vertebral column they are connected by vertically running anastomoses, which form the left ascending lumbar vein *(vena lumbalis as-*

cendens sinistra) and the right ascending lumbar vein *(vena lumbalis ascendens dextra)*. The left lumbar veins are longer than the right because the inferior vena cava is to the right of the midline of the body.

2. The **phrenic vein** *(vena phrenica inferior)* is a paired vessel accompanying the branches of the phrenic artery and emptying under the diaphragm into the inferior vena cava.

THE VISCERAL VEINS

The following are the visceral tributaries of the inferior vena cava:

1. The **testicular vein** *(vena testicularis)* originates in the scrotum as the veins of the testicle proper which issue from the posterior surface of the testicle, unite with the veins of the epididymis, and form a few small trunks which anastomose to form the **pampiniform plexus** *(plexus pampiniformis)* (Figs 649, 1001).

The pampiniform plexus accompanies the testicular artery *(arteria testicularis)* in the inguinal canal. On running to the deep inguinal canal the number of vessels in the plexus reduces so that only two trunks enter the cavity of the abdomen. They stretch behind the peritoneum upwards and slightly medially on the anterior surface of the psoas major muscle, and at the level of the sacro-iliac joint unite to form a single trunk which is the testicular vein.

The **right testicular vein** *(vena testicularis .dextra)* ascends and empties directly into the inferior vena cava; the **left testicular vein** *(vena testicularis sinistra)* opens into the left renal vein *(vena renalis)*.

The **ovarian vein** *(vena ovarica)* in females corresponds to the testicular vein in males. It begins in the hilum of the ovary as a great number of veins issuing from the tissue of the gland and anastomosing to form a thick ovarian plexus in the root of the mesovarium which, on passing into the broad ligament of the uterus becomes the **pampiniform plexus** *(plexus pampiniformis)*.

The pampiniform plexus lies between the layers of the broad ligament of the uterus and anastomoses with the **uterine venous plexus** *(plexus venosus uterinus)* and with the veins of the uterine tube.

The pampiniform plexus is continuous with the ovarian vein *(vena ovarica)*, which runs in attendance to the ovarian artery, first in the infundibulopelvic ligament *(ligamentum suspensorium ovarii)* and then ascends behind the peritoneum; it possesses only a few valves.

2. The **renal veins** *(venae renales)* (Figs 685, 686) are formed in the hila of the kidney by the union of three or four, sometimes more, tributaries which issue from the hilum. The renal veins stretch from the hilum medially and empty into the inferior vena cava at a right angle, at the level of the intervertebral cartilage, between the first and second lumbar vertebrae (the left vein a little higher than the right).

The renal veins receive vessels from the renal fat and the ureter.

The left renal vein is longer than the right; it receives the left suprarenal vein *(vena suprarenalis sinistra)* and the testicular vein *(vena testicularis)* and crosses the aorta in front.

The renal veins anastomose with the lumbar veins *(venae lumbales)*, the vena azygos and the inferior vena hemiazygos.

3. The **suprarenal veins** *(venae suprarenales)* are formed by union of small veins issuing from the suprarenal gland.

The left suprarenal veins open into the left renal vein; the right suprarenal veins open usually into the inferior vena cava and sometimes into the right renal vein; besides, some of the suprarenal veins empty, respectively, into the phrenic veins *(venae phrenicae inferiores)*.

4. The **hepatic veins** *(venae hepaticae)* (Fig. 687) are the last vessels received by the inferior vena cava in the cavity of the abdomen before it empties into the right atrium.

The hepatic veins drain the system of the capillaries of the hepatic artery and portal vein in the tissue of the liver. They issue from the liver in the region of the groove for the vena cava to empty immediately into the inferior vena cava. The hepatic veins receive small and large hepatic veins.

The large hepatic veins are three in number: the right hepatic vein carries blood from the right lobe of the liver, the middle hepatic vein drains the quadrate and caudate lobes, and the left hepatic vein carries blood from the left lobe of the liver. Before entering the inferior vena cava the left hepatic vein unites with the ligamentum venosum.

THE SYSTEM OF THE PORTAL VEIN

The **portal vein** *(vena portae)* (Figs 687, 688) drains blood from the unpaired organs of the cavity of the abdomen.

It is formed behind the head of the pancreas by the union of three veins: the inferior mesenteric vein *(vena mesenterica inferior)*, the superior mesenteric vein *(vena mesenterica superior)*, and the splenic vein *(vena lienalis)*.

From its origin the portal vein runs upwards and to the right, passes behind the first part of the duodenum, and enters the hepatoduodenal ligament to stretch between its layers to the porta hepatis. In the ligament the portal vein lies between, but deeper than, the common bile duct and the hepatic artery *(arteria hepatica communis)* so that the common bile duct is to the right and the hepatic artery is to the left.

At the porta hepatis the portal vein divides into two branches:

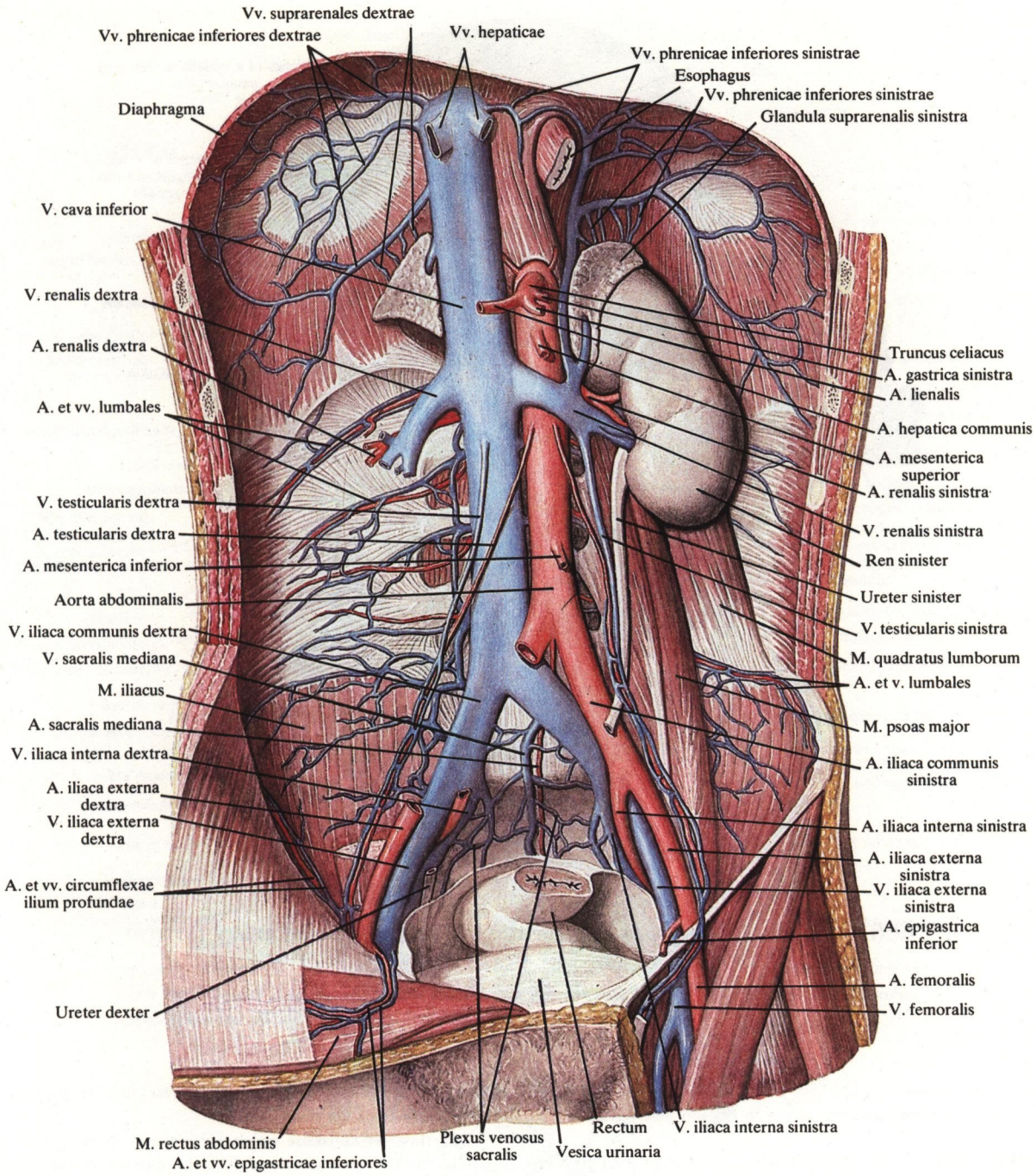

685. *Inferior vena cava (vena cava inferior) and abdominal aorta (aorta abdominalis);* anterior aspect ($^2/_5$).

(The stomach, small and large intestine, liver, pancreas, and kidney with the ureter, as well as the parietal peritoneum and the transversalis fascia are removed; a segment of the right common iliac artery is excised.)

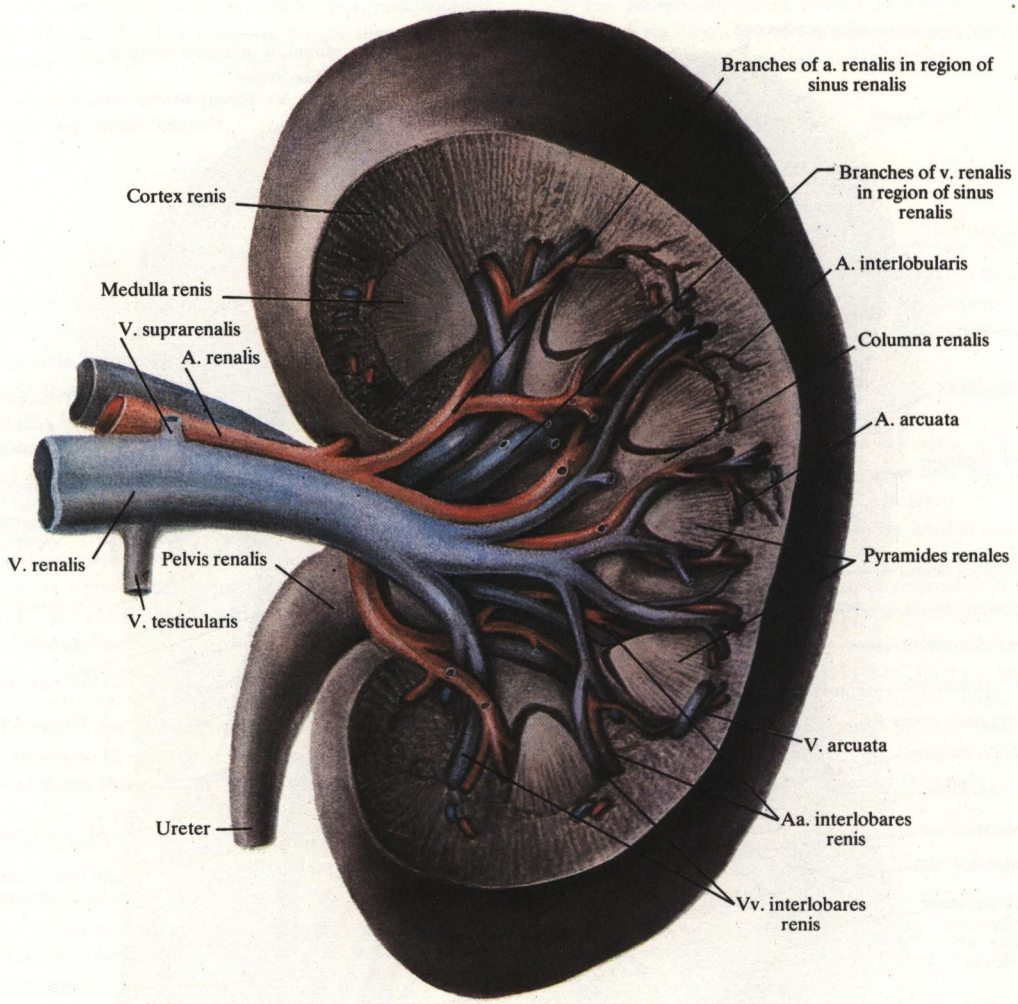

686. *Left renal vein (vena renalis sinistra) and left renal artery (arteria renalis sinistra) and their branches* ($^1/_1$).

(Anterior aspect. Part of the renal parenchyma is removed; staining material is injected into the vessels and they are dissected.)

the **left branch** *(ramus sinister vena portae)* and the **right branch** *(ramus dexter vena portae)* corresponding to the left and right lobes of the liver.

The right branch of the portal vein is wider than the left; it enters the porta hepatis and runs deep into the right lobe of the liver to divide there into the **anterior** and **posterior segmental branches** (*rami anterior* et *posterior vena portae*). The left branch is longer than the right; running to the left part of the porta hepatis it gives off a **transverse branch** *(ramus transversus)*, the **caudal branches** *(rami caudati vena portae)* to the caudate lobe, and **lateral** and **medial branches** (*rami lateralis* et *medialis vena portae*) into the parenchyma of the left lobe of the liver.

The three veins whose union gives origin to the portal vein, namely, the inferior mesenteric vein, the superior mesenteric vein and the splenic vein, are called the roots of the portal vein. The portal vein receives the **left** and **right gastric veins** (*venae gastricae sinistra* et *dextra*), the **prepyloric vein** *(vena prepylorica)*, and the **pancreatic veins** *(venae pancreaticae)*.

1. The **inferior mesenteric vein** *(vena mesenterica inferior)* (Fig. 643) drains the walls of the upper part of the rectum, the pel-

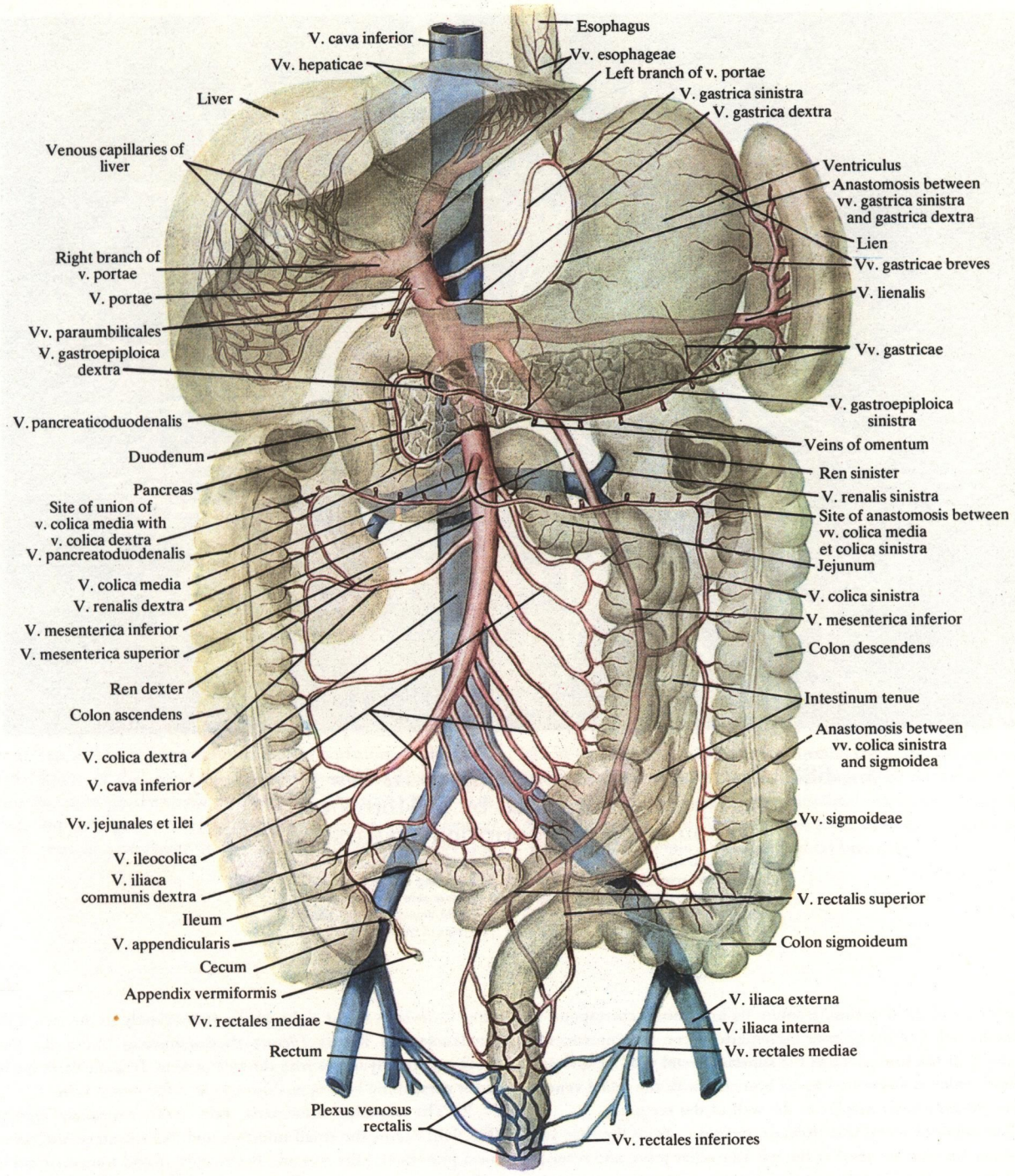

687. *System of portal vein;* anterior aspect (diagram).

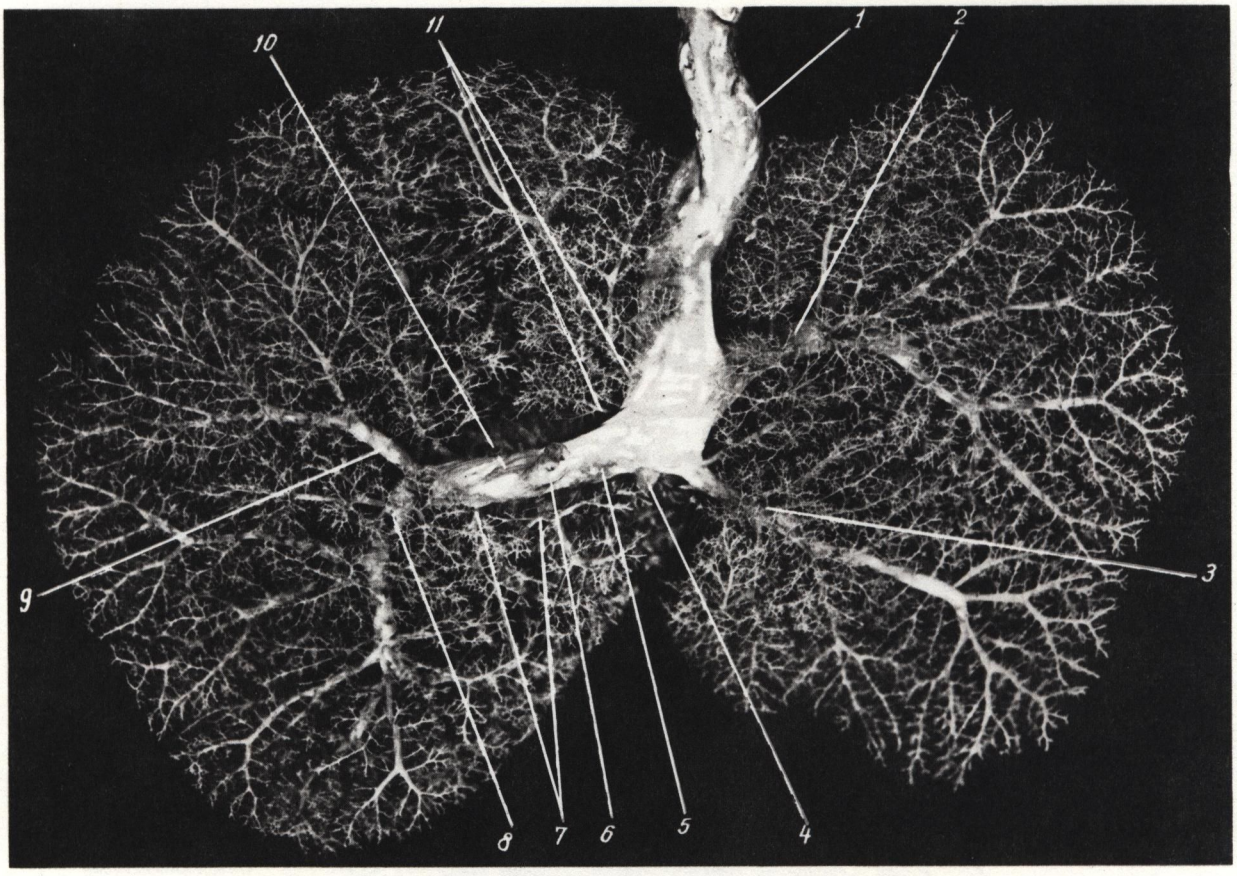

688. *Portal vein and its branchings in the liver (of newborn)* (specimen prepared by T. Morozova). (Photograph of a corrosion preparation.)

1—umbilical vein
2—anterior arcuate branch of left lobe
3—posterior arcuate branch of left lobe
4—ductus venosus
5—left branch of portal vein
6—portal vein (cut off)
7—veins of caudate lobe
8—ascending vein of right lobe
9—arcuate vein of right lobe
10—right branch of portal vein
11—veins of quadrate lobe

vic colon, and the descending colon; its branchings correspond to all the branches of the inferior mesenteric artery. It commences in the cavity of the true pelvis as the **superior rectal vein** *(vena rectalis superior)* which is connected by its branches with the **rectal venous plexus** *(plexus venosus rectalis)* in the wall of the rectum.

The superior rectal vein ascends, crosses in front the iliac vessels *(vasa iliaca)* at the level of the left sacro-iliac joint, and receives the inferior left colic veins *(venae sigmoideae)* stretching from the wall of the pelvic colon.

The inferior mesenteric vein is located behind the peritoneum and, ascending, forms a small arch whose convexity is directed to the left. After receiving the **superior left colic vein** *(vena colica sinistra)* it deviates to the right, passes immediately to the left of the duodenojejunal flexure *(flexura duodenojejunalis)* under the pancreas and usually unites with the splenic vein. In some cases the inferior mesenteric vein opens directly into the portal vein.

2. The **superior mesenteric vein** *(vena mesenterica superior)* (Fig. 640) drains the small intestine and its mesentery, the vermiform process and the caecum, the ascending and transverse colon, and the mesenteric lymph glands of this region. The trunk of the superior mesenteric vein stretches to the right of the superior mesenteric artery and its branches accompany all the branchings of the artery.

The superior mesenteric vein begins at the ileocaecal junction

and is called there the ileocolic vein *(vena ileocolica)*, draining the terminal segment of the ileum, the vermiform process, and the caecum, and running upwards and to the left to be directly continuous with the superior mesenteric vein.

The superior mesenteric vein is situated in the root of the mesentery, forms an arch whose convexity is directed to the left and downwards, and receives the following veins.

(a) The **jejunal** and **ileal veins** (*venae jejunales* et *ilei*), 16 to 20 in number, run from the mesentery in which their branchings accompany the branches of the intestinal arteries *(arteriae intestinales)*.

The intestinal veins open into the superior mesenteric vein on the left.

(b) The **right colic veins** *(venae colicae dextrae)* pass behind the peritoneum from the ascending colon and anastomose with the ileocolic and middle colic veins.

(c) The **middle colic vein** *(vena colica media)* stretches between the layers of the transverse mesocolon; it drains the right flexure of the colon and the transverse colon. In the region of the left flexure of the colon the middle colic vein anastomoses with the left colic vein *(vena colica sinistra)* and forms together with it a large arcade.

(d) The **right gastro-epiploic vein** *(vena gastroepiploica dextra)* accompanies the right gastro-epiploic artery along the greater curvature of the stomach; it drains the stomach through the gastric veins *(venae gastricae)* and the greater omentum through the epiploic veins *(venae epiploicae)*. The right gastro-epiploic vein empties into the superior mesenteric vein at the level of the pylorus. Before that it receives the **pancreatic veins** *(venae pancreaticae)* and the **pancreaticoduodenal veins** *(venae pancreaticoduodenales)* which drain the duodenum and pancreas.

3. The **splenic vein** *(vena lienalis)* (Fig. 687) drains blood from the spleen, stomach, pancreas, and greater omentum. It is formed in the hilum of the spleen by fusion of numerous small splenic veins issuing from the tissue of the spleen (Fig. 639). There it receives the **left gastro-epiploic vein** *(vena gastroepiploica sinistra)* which runs in attendance to the left gastro-epiploic artery and drains the stomach and greater omentum, and the **short gastric veins** *(venae gastricae breves)* which stretch from the fundus of the stomach.

From the hilum of the spleen the splenic vein runs to the right along the upper border of the pancreas below the splenic artery. It crosses the anterior surface of the aorta immediately above the superior mesenteric artery and unites with the superior mesenteric vein to form the portal vein.

The splenic vein receives the pancreatic veins *(venae pancreaticae)* and, in the region of the head of the pancreas, the veins of the duodenum.

Besides the above-described veins which form the portal vein, the following vessels open directly into its trunk.

(a) The **pancreaticoduodenal veins** stretch from the head of the pancreas and the duodenum.

(b) The **pancreatic veins**.

(c) The **prepyloric vein** *(vena prepylorica)* begins in the region of the pylorus and accompanies the right gastric artery.

(d) The **left** and **right gastric veins** (*vena gastrica sinistra* et *vena gastrica dextra*) pass on the lesser curvature of the stomach in attendance to the gastric arteries. They receive the veins of the pylorus in the region of the last-named and the veins of the oesophagus in the region of the cardiac portion of the stomach.

In the tissues of the liver the portal vein receives one large and some small veins: the **cystic vein** *(vena cystica)*, veins from the walls of the portal vein itself, from the walls of the hepatic arteries and ducts, as well as veins from the diaphragm which reach the liver along the triangular ligament.

The portal vein is connected with the veins of the anterior abdominal wall by means of the para-umbilical veins.

The **para-umbilical veins** *(venae para-umbilicales)* (Fig. 687) begin in the anterior abdominal wall around the umbilicus and anastomose there with the branches of the superficial, superior and inferior epigastric veins. The para-umbilical veins run to the liver along the round ligament and either unite to form a single trunk, or empty into the portal vein as several branches.

THE VEINS OF THE PELVIS

Venae pelvis

Venous blood from the walls and organs of the pelvis flows into two large venous trunks—the common iliac veins, right and left, which are formed by the union of the internal iliac vein *(vena iliaca interna)* and the external iliac vein *(vena iliaca externa)*.

I. The **common iliac vein** *(vena iliaca communis)* (Fig. 685) is a paired vessel beginning at the level of the sacro-iliac joint from the union of the external and internal iliac veins.

Both common iliac veins stretch superomedially to the level of the cartilage between the fourth and fifth lumbar vertebrae, where they unite to form the inferior vena cava *(vena cava inferior)* to the right of the midline of the bodies of the vertebrae.

The right common iliac vein is slightly shorter than the left. The left common iliac vein receives the **median sacral vein** *(vena sacralis mediana)* which stretches on the pelvic surface of the sacrum and follows the course of the median sacral artery. It unites with branches of the lateral sacral veins and forms the **anterior sacral venous plexus** *(plexus venosus sacralis)* which anastomoses with the rectal venous plexus *(plexus venosus rectalis)* and the vesical venous plexus *(plexus venosus vesicalis)*.

The iliolumbar vein *(vena iliolumbalis)* (see below) often empties into the common iliac vein.

II. The **external iliac vein** *(vena iliaca externa)* (Fig. 685) is a continuation of the femoral vein *(vena femoralis)* and possesses one, sometimes two valves at the beginning. It stretches along the length of the inguinal ligament to the sacro-iliac joint, medial to the external iliac artery whose course it follows. At the sacro-iliac joint the external iliac vein joins the internal iliac vein to form, as it is pointed out above, the common iliac vein.

The following vessels open into the external iliac vein.

1. The **inferior epigastric veins** *(venae epigastricae inferiores)* (Figs 648, 649) are paired and accompany the inferior epigastric artery. They drain the lower part of the abdominal wall and anastomose with the superior epigastric veins *(venae epigastricae superiores)*, the para-umbilical veins *(venae para-umbilicales)*, and the obturator veins *(venae obturatoriae)*.

2. The **deep circumflex iliac vein** *(vena circumflexa ilium profunda)* stretches next to the deep circumflex iliac artery draining blood from the sides of the lower part of the abdominal wall.

III. The **internal iliac vein** *(vena iliaca interna)* (Figs 647, 649, 650) is a large vessel situated behind the internal iliac artery. It is formed at the level of the upper border of the greater sciatic foramen by the union of veins draining the walls and organs of the pelvis. The internal iliac vein ascends on the lateral wall of the pelvis, and at the level of the arcuate line unites with the external iliac vein on the anterior surface of the sacro-iliac joint.

Veins forming the internal iliac vein are divided into two groups: parietal and visceral.

THE PARIETAL VEINS

The parietal veins emptying into the internal iliac vein accompany the arteries of the same name, usually in pairs.

1. The **iliolumbar vein** *(vena iliolumbalis)* (Figs 668, 669) is sometimes paired. It accompanies the iliolumbar artery, draining the intervertebral veins, and (inconstantly) the last lumbar vein and the iliac fossa. The iliolumbar vein often opens into the common iliac vein.

It anastomoses with the deep circumflex iliac vein *(vena circumflexa ilium profunda)*, the lateral sacral veins *(venae sacrales laterales)*, and the ascending lumbar vein *(vena lumbalis ascendens)*.

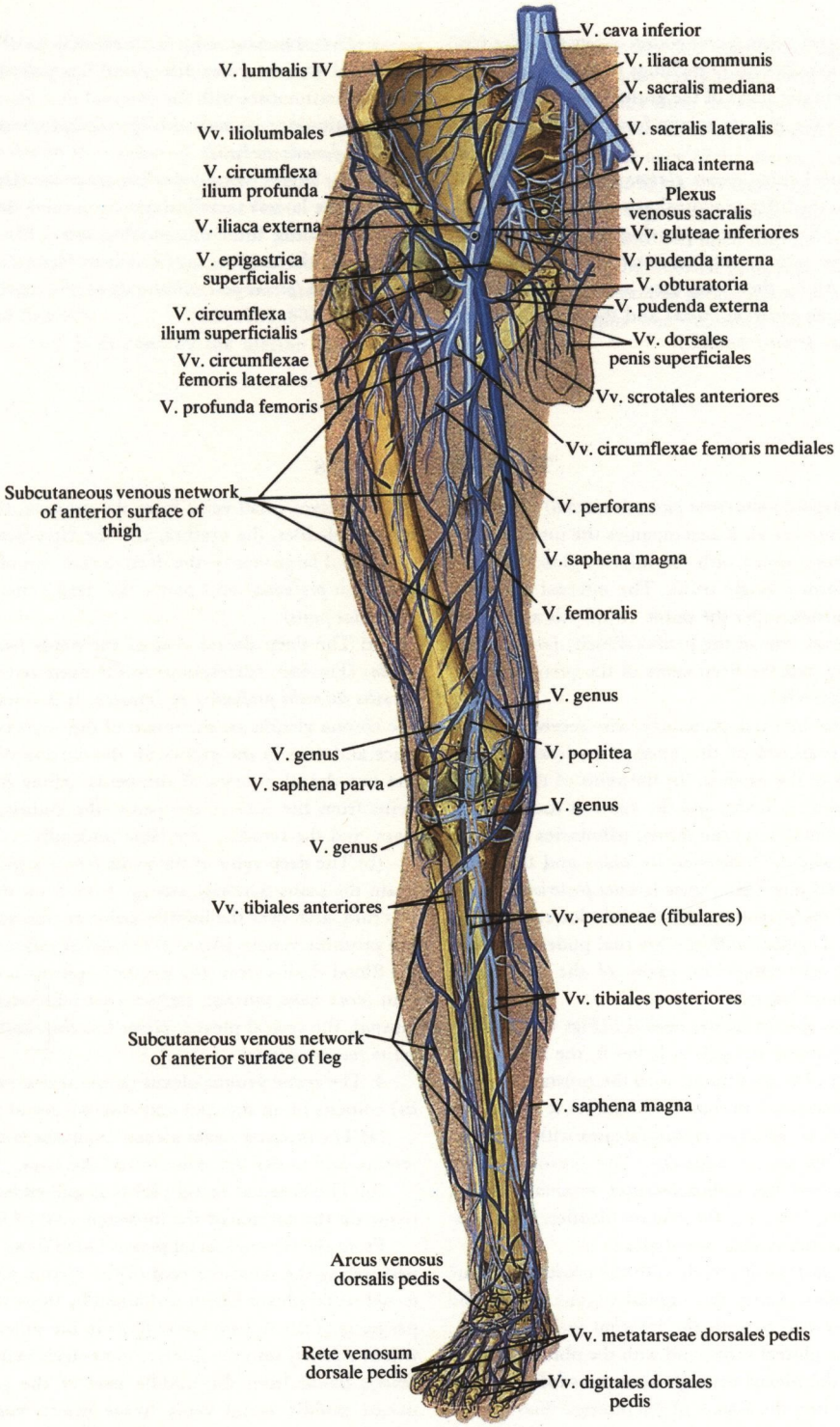

689. *Veins of pelvic girdle and free part of right lower limb;* anterior aspect; (semischematical representation).

2. The **superior gluteal veins** *(venae gluteae superiores)* (Fig. 696) accompany in paired branches all branchings of the superior gluteal artery draining the upper parts of the gluteal region. The veins form a network around the greater sciatic foramen when passing through it.

3. The **inferior gluteal veins** *(venae gluteae inferiores)* (Fig. 696) stretch in attendance to the inferior gluteal artery draining the gluteus maximus muscle and veins accompanying the companion artery of the sciatic nerve *(arteria comitans nervi ischiadici)*, and the muscles of the thigh. Along their way they anastomose with the first perforating vein *(vena perforans prima)* and the medial circumflex vein *(vena circumflexa femoris medialis)*.

4. The **obturator vein** *(vena obturatoria)* (Fig. 668) repeats the course of the obturator artery and has paired peripheral tributaries. It anastomoses with the external iliac vein (or sometimes simply empties into it) and with the medial circumflex vein *(vena circumflexa femoris medialis)*.

5. The **lateral sacral veins** *(venae sacrales laterales)* run in attendance to the lateral sacral artery and receive the spinal veins *(venae spinales)* issuing from the anterior sacral foramina. They anastomose with the median sacral vein to form the **anterior sacral venous plexus** *(plexus venosus sacralis)* on the pelvic surface of the sacrum (Figs 668, 669, 685).

THE VISCERAL VEINS

1. The **internal pudendal vein** *(vena pudenda interna)* (Figs 647, 649, 689) is often a paired vessel; it accompanies the internal pudendal artery. It sometimes unites with the inferior gluteal vein in the terminal parts to form a single trunk. The internal pudendal vein begins in the perineum under the pubic symphysis and unites there with the deep dorsal vein of the penis (clitoris) *[vena dorsalis penis (clitoridis) profunda]* and the deep veins of the penis (clitoris) *[venae profundae penis (clitoridis)]*.

Along its course the internal pudendal vein receives vessels corresponding to the branches of the internal pudendal artery. These are: (a) the **veins of the urethra**; (b) the **veins of the bulb of the penis** *(venae bulbi penis)* in males and the **veins of the vestibule** *(venae bulbi vestibuli)* in females; (c) the **scrotal tributaries of the internal iliac vein** *(venae scrotales posteriores)* in males and the **labial tributaries of the internal iliac vein** *(venae labiales posteriores)* in females; (d) the **veins of the perineum**; (e) the **inferior rectal veins** *(venae rectales inferiores)*. Together with the internal pudendal artery the internal pudendal vein enters the cavity of the true pelvis through the greater sciatic foramen.

2. The **vesical plexus** *(plexus venosus vesicalis)* (Figs 649, 650) is the strongest venous plexus in the pelvis. It lies in the lower parts of the urinary bladder and is continuous with the prostatic venous plexus *(plexus venosus prostaticus)* in males; in females it drains the beginning of the urethra in which it communicates with the vaginal venous plexus *(plexus venosus vaginalis)*. The plexus receives blood from the urinary bladder, vasa deferentia, seminal vesicles, and the prostate in males, and from the urinary bladder, the beginning of the urethra, and the vagina in females.

The vesical plexus anastomoses freely with the prostatic venous plexus, the uterine venous plexus, the vaginal venous plexus, the rectal venous plexus, as well as with the internal pudendal vein, the inferior and superior gluteal veins, and with the obturator vein.

Blood drains from the plexus through numerous **inferior vesical veins** *(venae vesicales)* into the system of the internal iliac vein.

3. The **prostatic venous plexus** *(plexus venosus prostaticus)* (Fig. 649) is unpaired and lies behind the pubic symphysis, in front of the prostate.

It receives small veins from the prostate, the lower part of the urinary bladder, the urethra, and the fatty tissue of the prevesical space, and large veins—the deep dorsal vein of the penis *(vena dorsalis penis profunda)* and partly the deep veins of the penis *(venae profundae penis)*.

(a) The **deep dorsal vein of the penis** *(vena dorsalis penis profunda)* (Fig. 649) corresponds to the **deep vein of the clitoris** *(vena dorsalis clitoridis profunda)* in females. It is formed in the region of the corona glandis by the union of the veins of the glans and prepuce and runs in the groove on the dorsum of the penis, between the two dorsal arteries of the penis. Along its course it receives veins from the skin of the penis (the clitoris), its corpora cavernosa, and the scrotum (the labia pudendi).

(b) The **deep veins of the penis** *[venae profundae penis (clitoridis)]* drain the penis (clitoris), emerge from it on the medial surface of its crura, arch over the inferior pubic ramus, and empty partly into the prostatic venous plexus (the vaginal venous plexus in females).

Blood drains from the prostatic plexus into the internal iliac vein *(vena iliaca interna)*, the internal pudendal vein *(vena pudenda interna)*, the vesical plexus *(plexus vesicalis)*, and the inferior vesical veins *(venae vesicales)*.

4. The **rectal venous plexus** (*plexus venosus rectalis* s. *hemorrhoidalis*) consists of an internal and external rectal plexuses.

(a) The **internal rectal plexus** lies in the submucous coat of the rectum and under the skin around the anus.

(b) The **external rectal plexus** is embedded in the connective tissue on the surface of the muscular coat of the rectum.

From the internal rectal plexus blood flows through small veins perforating the muscular coat of the rectum and then into the external rectal plexus which is drained by three routes. From the upper parts of the rectum blood flows in the superior rectal vein *(vena rectalis superior)* into the inferior mesenteric vein *(vena mesenterica inferior)*; blood from the middle part of the rectum flows in the paired **middle rectal veins** *(venae rectales mediae)* which receive along their course the inferior vesical veins, veins of the prostate and seminal vesicles (the uterus and vagina in females) and empty into the internal iliac vein; blood from the lower part of the rectum

in the region of the anus is drained along the paired **inferior rectal veins** *(venae rectales inferiores)* into the internal pudendal vein *(vena pudenda interna)*.

5. The **uterine venous plexus** *(plexus venosus uterinus)* (Fig. 650) is quite strong and lies in the region of the posterior and lateral walls of the vagina, the lateral periphery of the neck of the uterus, and the parametrium. It is connected with the veins of the external genital organs, with the rectal and vesical venous plexuses and the pampiniform plexus of the ovaries *(plexus pampiniformis ovarii)*.

The uterine venous plexus drains the vagina, uterus, uterine tubes, and the broad ligament.

Blood from the uterus is drained by the **uterine veins** *(venae uterinae)*. The veins from the fundus and upper part of the body of the uterus empty into the pampiniform plexus of the ovaries together with the veins from the round and broad ligaments of the uterus; the veins from the lower part of the body of the uterus and the upper part of the neck of the uterus open into the internal iliac vein *(vena iliaca interna)*; veins from the lower part of the neck of the uterus and the vagina communicate with those from the lower part of the uterus and also open into the system of the internal iliac vein (through the internal pudendal vein).

6. The **vaginal venous plexus** *(plexus venosus vaginalis)* drains the walls of the vagina and communicates with the uterine venous plexus.

THE VEINS OF THE LOWER LIMBS

Venae membri inferioris

Superficial veins, which are embedded in the subcutaneous fat, and deep veins, which accompany the arteries, are distinguished in the lower limb.

THE SUPERFICIAL VEINS

The superficial veins of the free part of the lower limb anastomose with the deep veins; the largest of them possess valves.

In the region of the foot the superficial veins (Figs 690, 691) form a thick network which is divided into the **venous plantar network** *(rete venosum plantare)* and the **dorsal venous network of the foot** *(rete venosum dorsale pedis)*.

The **plantar venous arch** *(arcus venosus plantaris)* is marked out among the veins forming the venous plantar network. It lies at the roots of the toes, receives veins draining blood from the network of the superficial veins on the plantar surface of the toes, and sends intercapitular veins into each interosseous space of the metatarsus; these veins pass to the dorsum of the foot and unite there with the dorsal digital veins of the foot *(venae digitales dorsales pedis)*.

The subcutaneous plantar venous arch and other superficial veins on the sole of the foot anastomose freely on the periphery of the foot with the veins forming the cutaneous dorsal venous network of the foot, and are also continuous in the region of the heel with the veins of the foot and then with the veins of the leg. The superficial veins of the sole anastomose with the deep veins.

A well developed venous network of the nail bed is located on the dorsum of the foot in the region of each toe. Veins draining these networks run on the borders of the dorsal surface of the toes and are called the **dorsal digital veins of the foot** *(venae digitales dorsales pedis)*. They anastomose with each other and with the veins of the plantar surface of the toes, receive the intercapitular veins, after which the veins of the contiguous surfaces of the toes unite to form the **dorsal venous arch of the foot** *(arcus venosus dorsalis pedis)* at the level of the distal ends of the metatarsal bones. This venous arch is a part of the dorsal venous network of the foot *(rete venosum dorsale pedis)*. The following vessels belonging to this network extend to the other parts of the dorsum of the foot and are designated the **dorsal metatarsal veins** *(venae metatarseae dorsales pedis)*. Among them are quite large veins running on the lateral and medial borders of the foot, which are called the lateral and medial dorsal metatarsal veins. They drain the dorsal and plantar venous networks of the foot, stretch proximally, and are directly continuous with two large veins of the lower limb: the medial dorsal metatarsal vein is continuous with the long saphenous vein *(vena saphena magna)*, the lateral dorsal metatarsal vein—with the short saphenous vein *(vena saphena parva)*.

1. The **long saphenous vein** *(vena saphena magna)* (Figs 689, 690, 692) is formed by the dorsal venous network of the foot and is a continuation of the medial dorsal metatarsal vein.

It runs upwards on the anterior border of the medial malleolus to the leg and stretches in the subcutaneous fat along the medial border of the tibia. On its way it receives some superficial veins of the leg. On reaching the knee joint the long saphenous vein ascends on the posterior surface of the medial condyle and on the anteromedial surface of the thigh. Running proximally, it pierces the superficial layer of the fascia lata in the region of the saphe-

nous opening *(hiatus saphenus femoralis)* and empties into the femoral vein *(vena femoralis)*. The long saphenous vein possesses several valves.

On the thigh the long saphenous vein receives the anterior femoral vein, which drains the anterior surface of the thigh, as well as the accessory saphenous vein *(vena saphena accessoria)* which forms from the cutaneous veins of the medial surface of the thigh.

2. The **short saphenous vein** *(vena saphena parva)* (Fig. 691) begins from the lateral part of the subcutaneous dorsal venous network of the foot and is a continuation of the lateral dorsal metatarsal vein. It ascends behind the lateral malleolus onto the posterior surface of the leg, first along the lateral border of the tendo calcaneus and then on the midline of the leg. Along its course the short saphenous vein receives numerous subcutaneous veins from the lateral and posterior surfaces of the leg; it anastomoses freely with the deep veins. In the middle of the posterior surface of the leg (above the calf) the short saphenous vein stretches between the layers of the fascia, next to the medial cutaneous nerve of the calf of the leg *(nervus cutaneus surae medialis)*, between the heads of the gastrocnemius muscle. On reaching the popliteal fossa it passes deep into it, under the fascia, and divides there into two branches: one branch is its continuation and opens into the popliteal vein, the other ascends to unite with the beginning of the profunda femoris vein and the femoropopliteal vein. The short saphenous vein is supplied with several valves.

3. The **femoropopliteal vein** *(vena femoropoplitea)* is formed by veins collecting blood from the gluteus muscles. Coming out from under the lower border of the gluteus maximus muscle it descends receiving on its way a series of subcutaneous veins of the posterior surface of the thigh. On reaching the popliteal fossa, it pierces the fascia and empties into the short saphenous vein.

The long and short saphenous veins anastomose freely with each other.

THE DEEP VEINS

The deep veins of the lower limb are named similarly to the arteries which they accompany (Fig. 693).

The deep veins begin on the sole of the foot on the sides of each toe as the **plantar digital veins** *(venae digitales plantares)* which then unite to form the **plantar metatarsal veins** *(venae metatarseae plantares)*. These give rise to perforating veins which pass to the dorsum of the foot and anastomose there with the deep and superficial veins.

The plantar metatarsal veins then run proximally and open into the **plantar venous arch** *(arcus venosus plantaris)*.

Blood from this arch is drained through the lateral plantar veins, accompanying the lateral plantar artery. The lateral plantar veins unite with the medial plantar veins to form the posterior tibial veins *(venae tibiales posteriores)*. The plantar venous arch communicates through the deep plantar veins (in the first interosseous space of the metatarsus) with the veins on the dorsum of the foot.

The deep veins of the foot begin as the **dorsal metatarsal veins**

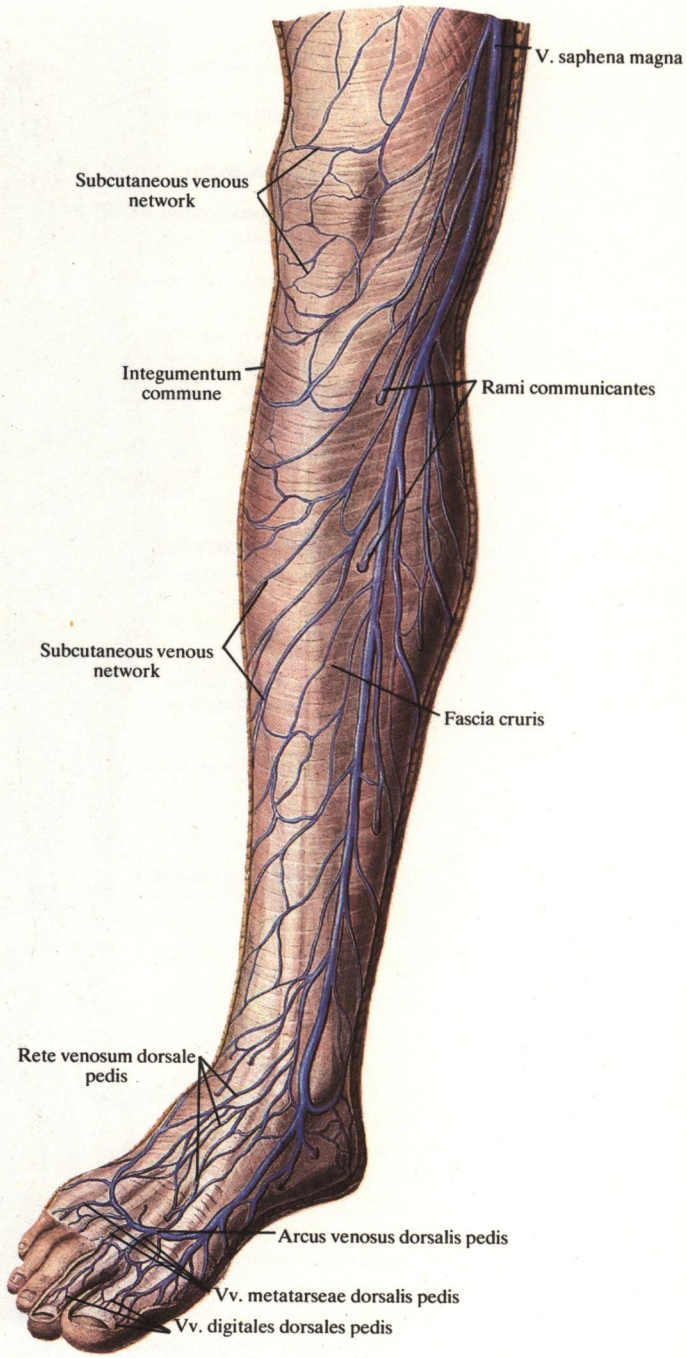

690. *Superficial veins of right leg;* anteromedial aspect ($^1/_4$).

(The skin and subcutaneous fat are removed; the vessels are dissected.)

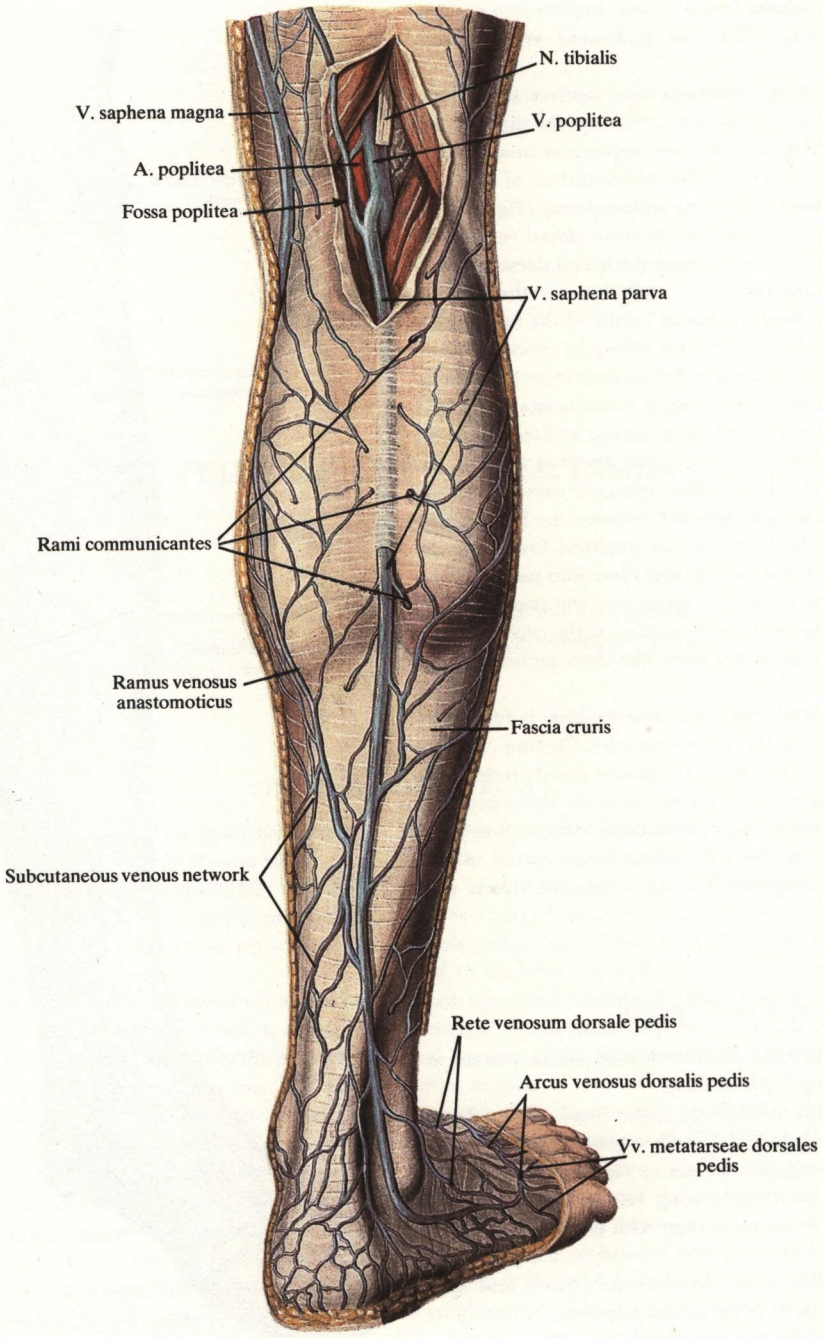

691. *Superficial veins of right leg;* posterior aspect ($^1/_4$).

(The skin and subcutaneous fat are removed; the fascia in the region of the popliteal fossa is cut and drawn aside; the vessels are dissected.)

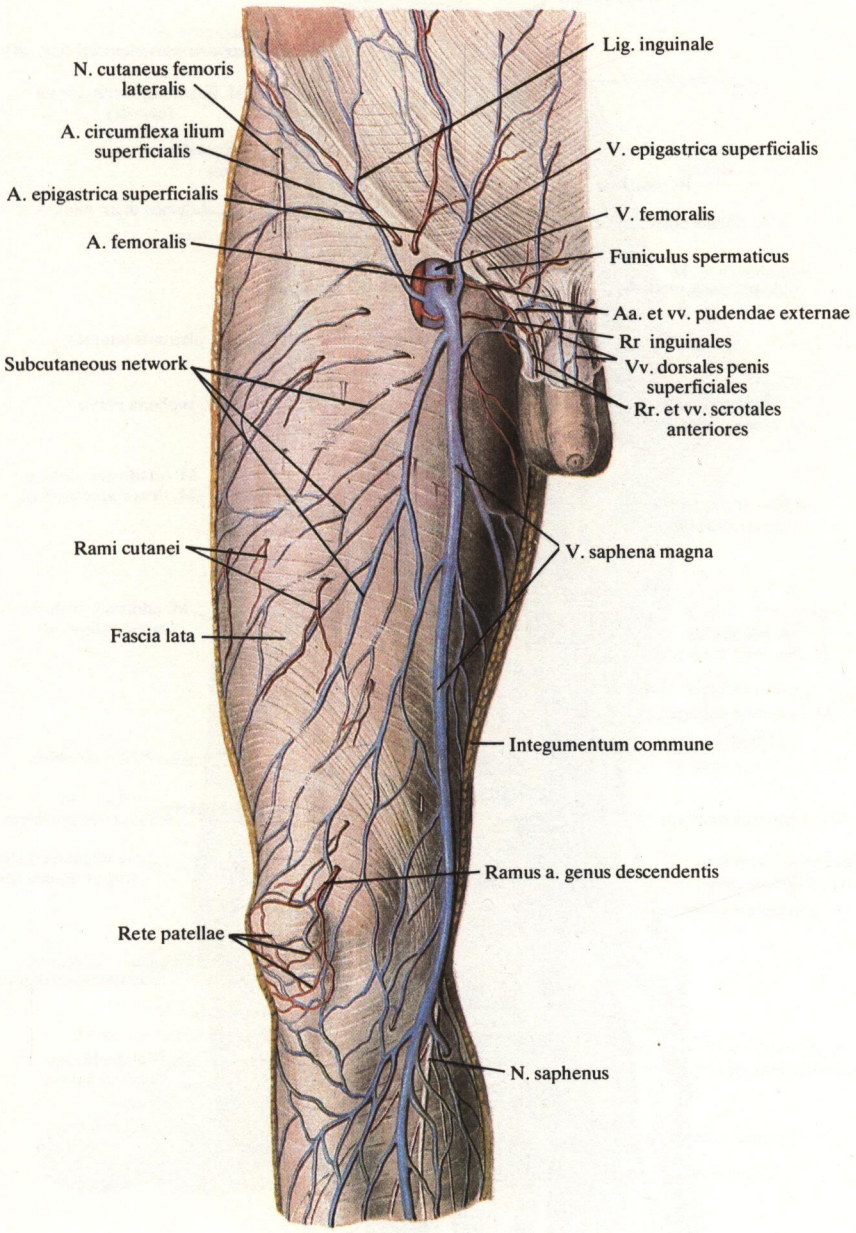

692. *Superficial veins of right thigh;* anteromedial aspect ($^1/_5$).
(The skin and subcutaneous fat are removed; the vessels are dissected.)

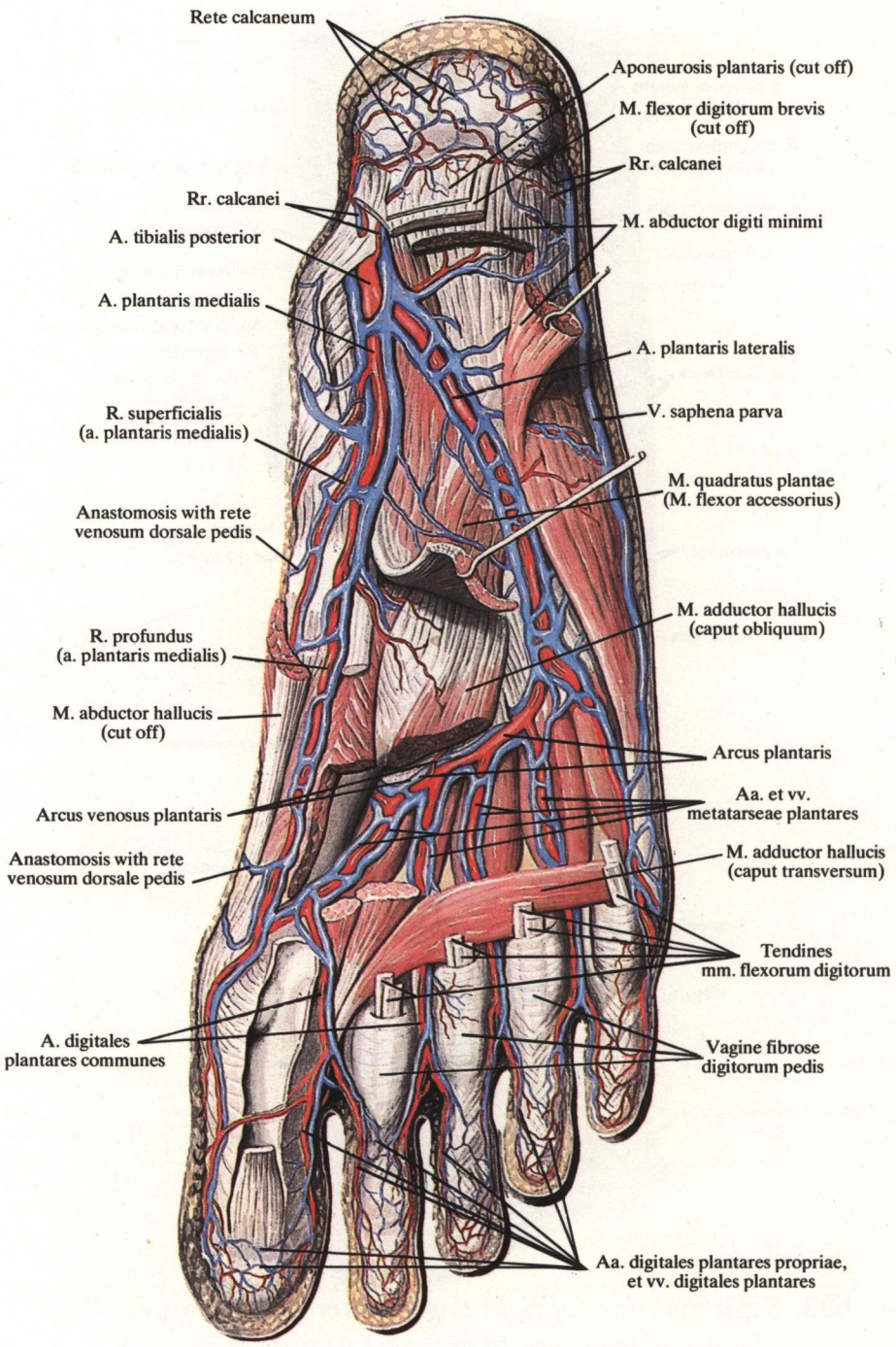

693. *Veins and arteries of right foot;* plantar aspect ($^1/_2$).

(The superficial muscles are partly removed.)

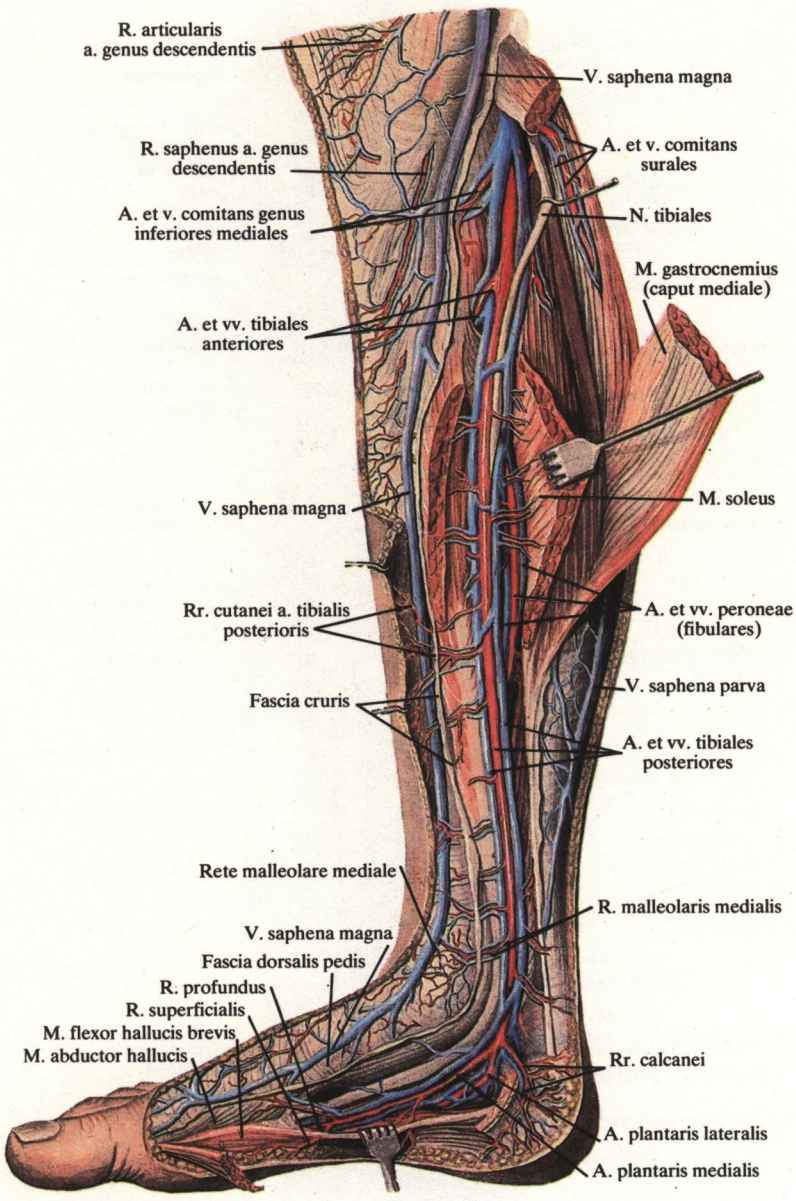

694. *Veins and arteries of right leg and foot;* medial aspect ($^1/_4$).

(The triceps surae and abductor hallucis muscles are partly removed.)

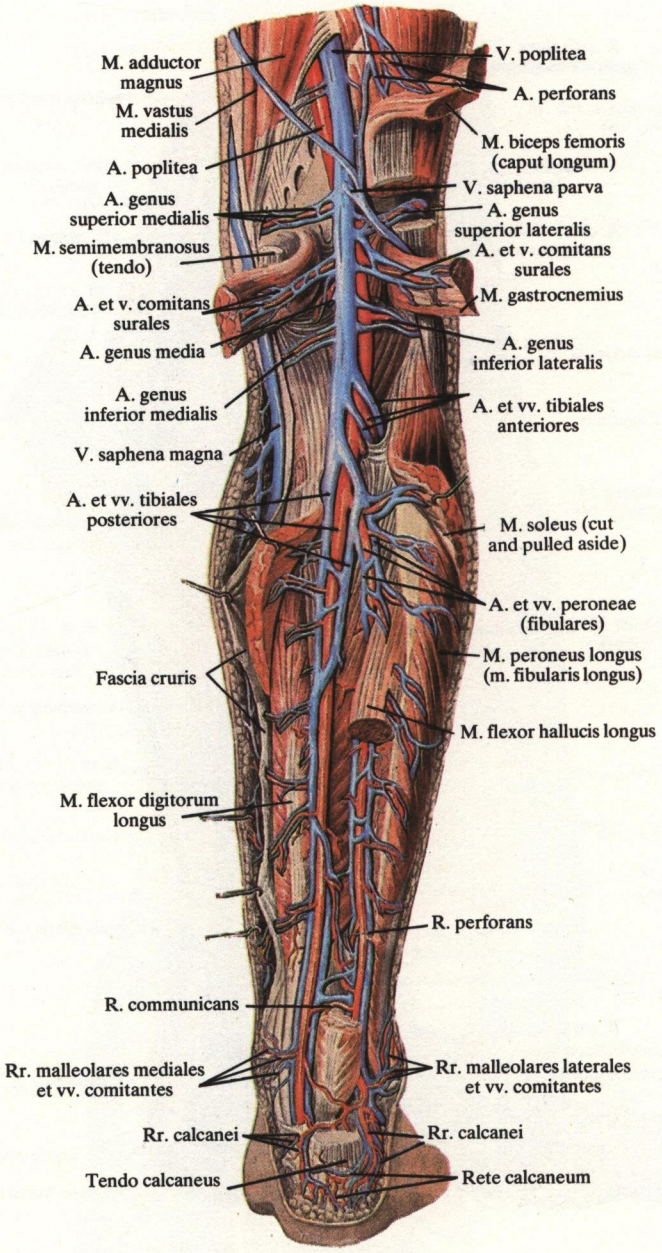

695. *Veins and arteries of right leg;* posterior aspect ($^1/_4$).

(The triceps surae muscle is partly removed.)

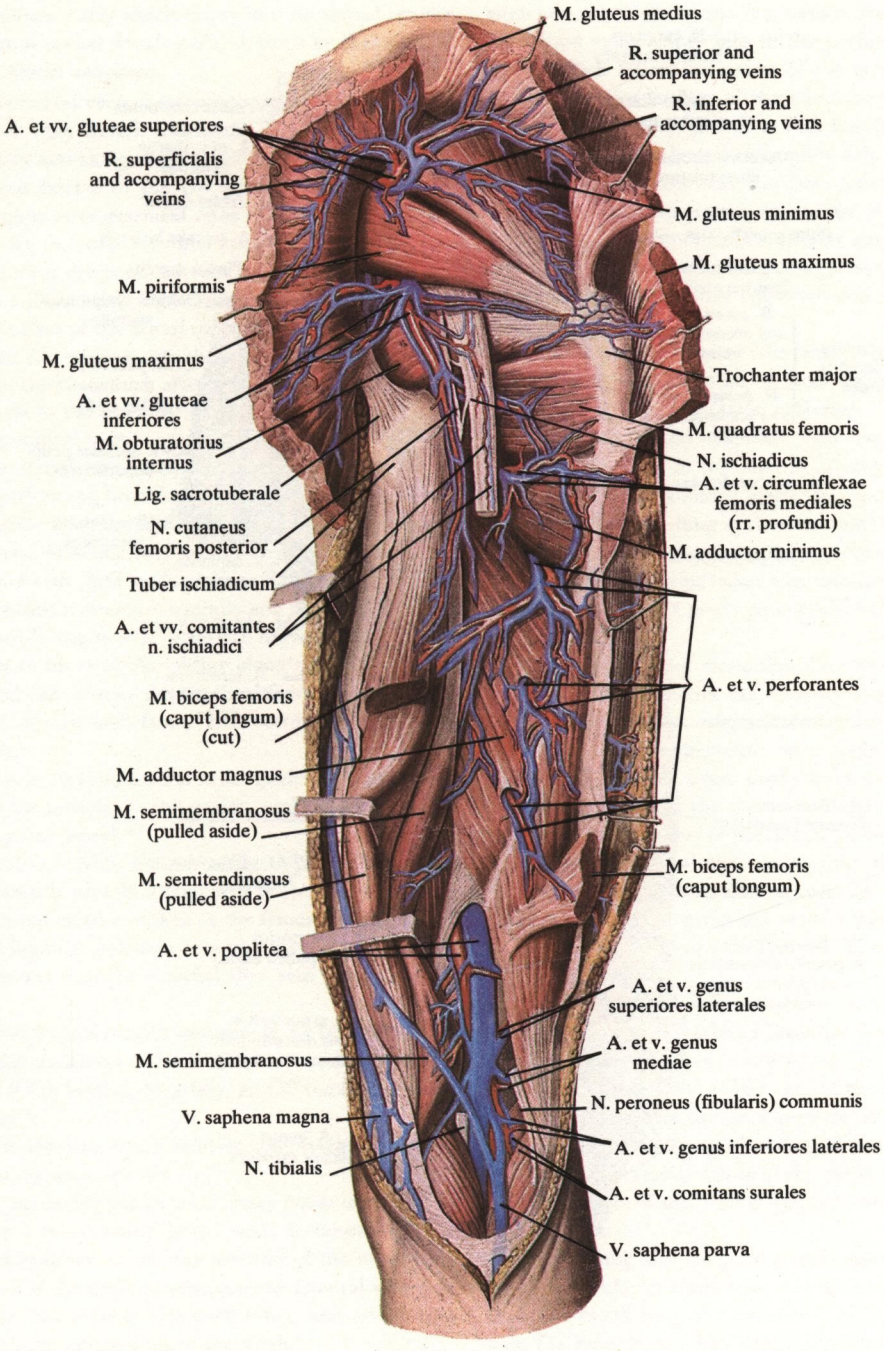

696. *Veins and arteries of right thigh;* posterior aspect ($^1/_5$).

(The gluteus maximus and medius muscles and the long head of the biceps femoris muscle are divided and drawn aside; the sciatic nerve is divided in the upper third of the thigh.)

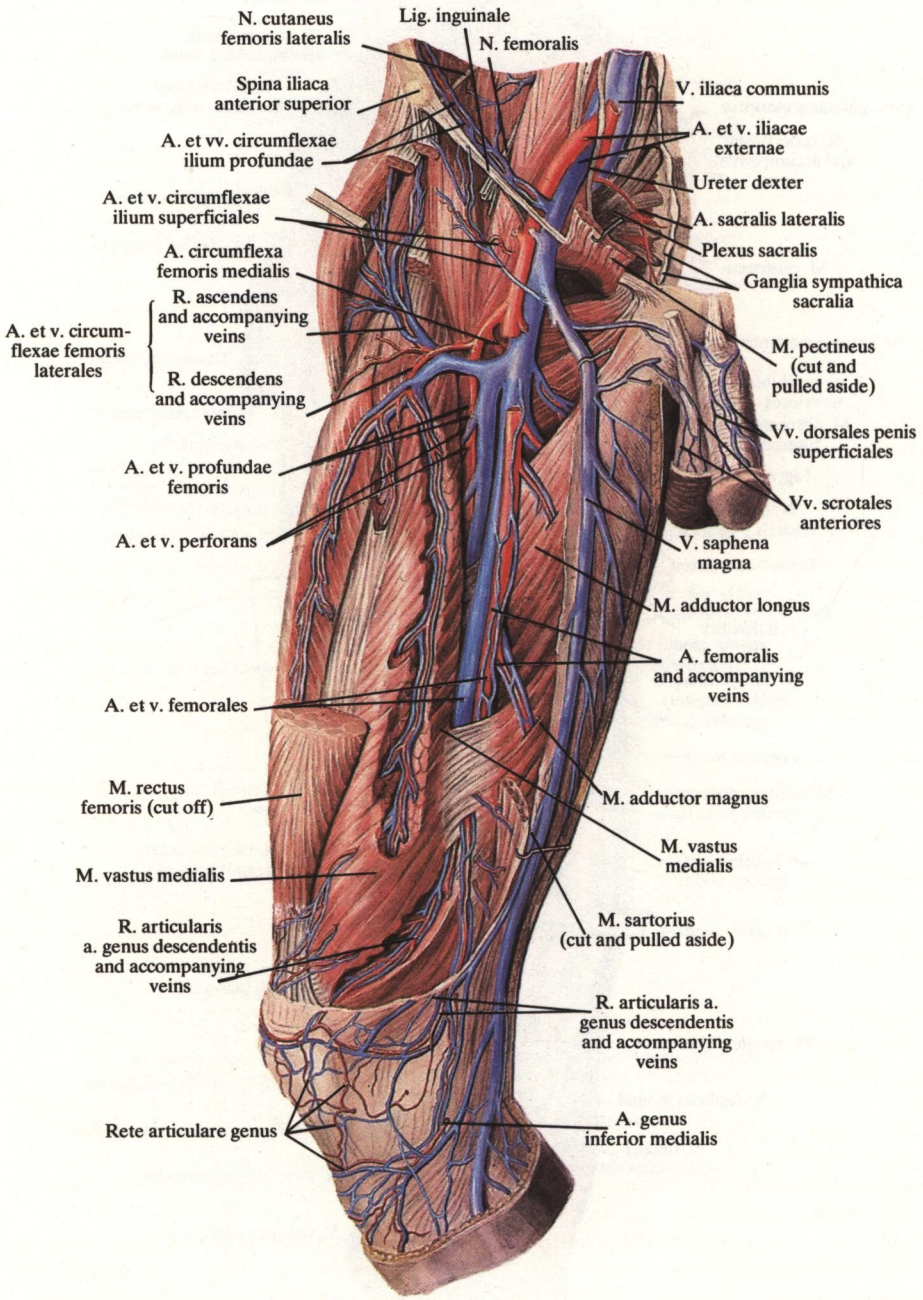

697. *Veins and arteries of right thigh;* anteromedial aspect ($^1/_5$).

(The sartorius and rectus femoris muscles are partly removed.)

(venae metatarseae dorsales pedis) which empty into the dorsal venous arch of the foot *(arcus venosus dorsalis pedis)* drained by the anterior tibial veins *(venae tibiales anteriores)*.

1. The **posterior tibial veins** *(venae tibiales posteriores)* (Figs 694, 695) occur in pairs. They stretch proximally in attendance to the posterior tibial artery and along their course receive veins from the bones, muscles, and fasciae of the posterior surface of the leg, among which are quite large **peroneal veins** *(venae peroneae)*. In the upper third of the leg the posterior tibial veins unite with the anterior tibial veins to form the popliteal vein *(vena poplitea)*.

2. The **anterior tibial veins** *(venae tibiales anteriores)* (Fig. 689) are formed by the union of the dorsal metatarsal veins *(venae metatarseae dorsales pedis)*. On passing onto the leg they ascend following the course of the anterior tibial artery, pierce the interosseous membrane, and pass to the posterior surface of the leg to aid the formation of the popliteal vein.

The dorsal metatarsal veins anastomose with the veins of the sole by means of perforating branches and thus receive blood from these veins but mostly from the small venous vessels of the tips of the toes by the union of which they are formed.

3. The **popliteal vein** *(vena poplitea)* (Figs 695, 696) enters the popliteal fossa in which it stretches laterally and to the back of the popliteal artery, while the medial popliteal nerve *(nervus tibialis)* lies superolaterally to the vein. Ascending along the course of the artery, the popliteal vein crosses the popliteal fossa and enters the subsartorial canal *(canalis adductorius)* and becomes the femoral vein *(vena femoralis)*.

The popliteal vein receives several small **genicular veins** *(venae genus)*, veins from the muscles of this region, and the short saphenous vein *(vena saphena parva)*.

4. The **femoral vein** *(vena femoralis)* (Figs 689, 697) is sometimes a paired vessel; it runs in attendance to the femoral artery first in the subsartorial canal and then in the femoral triangle, and passes under the inguinal ligament into the lacuna vasorum, in which it is continuous with the external iliac vein *(vena iliaca externa)*.

In the subsartorial canal *(canalis adductorius)* the femoral vein is to the back and slightly lateral to the femoral artery, in the middle third of the thigh it lies behind the artery, and in the lacuna vasorum it is medial to it.

On its way the femoral artery receives some veins which accompany the homonymous arteries.

(a) **Veins accompanying the femoral artery** *(venae comitantes arteriae femoralis)* are a continuation of the veins accompanying the popliteal artery; they drain the venous plexuses of the muscles of the anterior surface of the thigh, accompany the femoral artery on the respective side, anastomose with each other, and empty into the femoral vein in the upper third of the thigh.

(b) The **profunda femoris vein** *(vena profunda femoris)* usually stretches as a single trunk. It possesses several valves. The following paired veins empty into it: the **perforating veins** *(venae perforantes)* which follow the course of the homonymous arteries, and on the posterior surface of the adductor magnus muscle anastomose with each other as well as with the inferior gluteal vein *(vena glutea inferior)*, the lateral circumflex vein *(vena circumflexa femoris medialis)*, and the popliteal vein *(vena poplitea)*; the **lateral** and **medial circumflex veins** (*venae circumflexae mediales* et *laterales*) each accompany two homonymous arteries and anastomose with each other and with the perforating veins *(venae perforantes)*, the inferior gluteal veins *(venae gluteae inferiores)*, and the obturator vein *(vena obturatoria)*.

In addition, the femoral vein *(vena femoralis)* receives some subcutaneous veins. Almost all of them approach it in the region of the saphenous opening *(hiatus saphenus)*.

1. The **superficial epigastric vein** *(vena epigastrica superficialis)* runs in attendance to the superficial epigastric artery, drains the lower parts of the anterior abdominal wall, and empties into the femoral vein or the long saphenous vein. It anastomoses with the thoraco-epigastric vein *(vena thoraco-epigastrica)*, the superior and inferior epigastric veins (*venae epigastricae superiores* et *inferiores*), the para-umbilical veins *(venae paraumbilicales)*, and with its fellow of the opposite side.

2. The **superficial circumflex iliac vein** *(vena circumflexa ilium superficialis)* accompanies the homonymous artery, running along the inguinal ligament to open into the femoral vein.

3. The **thoraco-epigastric veins** *(venae thoracoepigastricae)* (see *The Deep Veins of the Upper Limb*) drain the subcutaneous veins of the lateral surface of the thorax and abdominal wall; their proximal ends empty by way of the lateral thoracic vein into the axillary vein, while their distal ends empty into the femoral vein through the superficial epigastric vein.

4. The **external pudendal veins** *(venae pudendae externae)* accompany the homonymous arteries. They receive the following branches.

(a) The **scrotal tributaries** *(venae scrotales anteriores)* in males, corresponding to the **labial tributaries** *(venae labiales anteriores)* in females, collect blood from the skin of the scrotum (labia majora).

(b) The **superficial dorsal vein of the penis** *(vena dorsalis penis superficialis)* in males, or the **superficial dorsal vein of the clitoris** *(vena dorsalis clitoridis superficialis)* in females, is sometimes paired and drains the areolar tissue of the penis (clitoris).

(c) A series of small veins draining the subcutaneous fat in the pubic region.

5. The long saphenous vein *(vena saphena magna)* is the largest among the subcutaneous veins which empty into the femoral vein. It drains blood from the anteromedial surface of the lower limb (see *The Veins of the Lower Limb. The Superficial Veins*).

ANASTOMOSES BETWEEN LARGE VENOUS VESSELS

COMMUNICATIONS BETWEEN THE SUPERIOR AND INFERIOR VENAE CAVAE

1. The superior vena cava communicates with the inferior vena cava through the veins of the anterolateral wall of the trunk. In the venous plexus in the region of the umbilicus are anastomoses between the superior and inferior epigastric veins.

The inferior epigastric veins, running to the external iliac veins and issuing through them into the common iliac veins and the inferior vena cava, anastomose with the superior epigastric veins which are drained via the internal mammary and innominate veins by the superior vena cava.

The superficial epigastric veins, which empty into the femoral veins and through them into the iliac veins and the inferior vena cava, anastomose in the region of the umbilicus with cutaneous veins draining into the internal mammary vein which is a component of the system of the superior vena cava.

The thoraco-epigastric vein, running on the outer surface of the lateral wall of the cavities of the thorax and abdomen, connects the femoral vein (the system of the inferior vena cava) distally with the axillary vein (the system of the superior vena cava) proximally.

2. The system of the vena azygos and the inferior vena hemiazygos provides extensive communication between the superior and inferior venae cavae.

The vena azygos receives the inferior vena hemiazygos and the right intercostal veins and opens directly into the superior vena cava.

The ascending lumbar veins, which are continuous with the vena azygos and the inferior vena hemiazygos, anastomose freely with the lumbar veins which empty directly into the inferior vena cava and are also connected with the common iliac veins.

3. The external and internal vertebral plexuses form a continuous chain extending from the foramen magnum to the distal end of the sacral canal.

In the thorax, blood is drained from the vertebral plexuses into the posterior intercostal veins; the last-named empty into the vena azygos and inferior vena hemiazygos which, in turn, open into the superior vena cava.

In the lumbar region, the vertebral plexuses join the lumbar veins which empty into the inferior vena cava.

In the sacral region the vertebral plexuses communicate with the lateral and median sacral veins (through the sacral foramina) carrying blood to the system of the inferior vena cava.

Thus, as a result of numerous anastomoses via the vertebral plexuses, the veins (venous sinuses) of the cavity of the skull communicate freely with the veins of the true pelvis.

COMMUNICATIONS OF THE SYSTEM OF THE PORTAL VEIN WITH THE INFERIOR AND SUPERIOR VENAE CAVAE

1. The portal vein communicates with the superior and inferior venae cavae through the para-umbilical veins.

The para-umbilical veins are located around the obliterated umbilical vein *(vena umbilicalis)*. Their central end is connected with the portal vein or its left branch; the peripheral end anastomoses the region of the umbilical ring with the tributaries of the superior and inferior epigastric veins. The last-named carry blood to the superior vena cava and inferior vena cava, respectively.

2. The portal vein communicates with the system of the superior vena cava through the oesophageal veins.

The oesophageal veins form the venous oesophageal plexus. In the cavity of the abdomen this plexus communicates with the portal vein through the left gastric vein to which it is connected at the entry into the stomach. In the cavity of the thorax the oesophageal plexus is freely connected with the vena azygos and inferior vena hemiazygos which carry blood to the superior vena cava.

3. The portal vein anastomoses with the inferior vena cava via the rectal venous plexus.

The inferior and middle rectal veins drain blood into the internal iliac veins from the system of the inferior vena cava. The superior rectal veins are the roots of the inferior mesenteric vein which is a component of the system of the portal vein.

Besides, at its root the portal vein anastomoses with a series of venous vessels of the retroperitoneal space, in particular with the testicular (ovarian) and renal veins which are tributaries of the system of the inferior vena cava.

The other anastomoses between the vessels belonging to the systems of the superior vena cava, the inferior vena cava, and the portal vein, as well as the veins of the heart are indicated in the sections describing the veins of each region of the body. If movement of blood in any venous vessel is disturbed, it can be directed along the system of anastomoses, even in the reverse direction.

THE FOETAL CIRCULATION

Circulation in the foetus, which is called placental circulation, differs from the postnatal circulation in that: (1) the pulmonary (lesser) circulation in the foetus propells blood but takes no part in gaseous exchange, as is the case after birth; (2) a communication exists between the left and right atria; (3) a communication exists between the pulmonary trunk and the aorta. As a result the foetus receives nutrients from mixed (arterial and venous) blood which reaches the different organs with a greater or smaller content of arterial blood.

The **placenta** (Fig. 698) gives origin to the roots of the **umbilical vein** *(vena umbilicalis)* which carries arterial blood oxidized in the placenta to the foetus. Running as a component of the **umbilical cord** *(funiculus umbilicalis)* to the foetus, the umbilical vein enters the cavity of the abdomen through the **umbilical ring** *(anulus umbilicalis)*, extends to the liver, to the groove for the umbilical vein *(sulcus venae umbilicalis)* (fissure for ligamentum teres), and enters the parenchyma of the liver in which it unites with the vessels of the liver and continues as the **ductus venosus**. Together with the hepatic veins it brings blood to the inferior vena cava.

The inferior vena cava drains blood into the right atrium from which most of it is directed by the valve of the inferior vena cava *(valvula venae cavae inferioris)* (mainly in the first half of pregnancy) through the foramen ovale in the atrial septum into the left atrium. From the left atrium blood flows into the left ventricle and then into the aorta, through the branches of which it is directed, first of all, to the heart (in the coronary arteries), the neck, head, and the lower limbs (in the innominate artery, left common carotid and left subclavian arteries).

Venous blood is brought to the right atrium also by the superior vena cava and the coronary sinus and flows, together with a small amount of mixed blood from the inferior vena cava, into the right ventricle and then into the pulmonary trunk. The arch of the aorta receives, below the origin of the left subclavian artery, the **ductus arteriosus** which connects the aorta with the pulmonary trunk and carries blood from the pulmonary trunk to the aorta.

Blood from the pulmonary trunk is brought to the lungs by the pulmonary arteries, while its excess amount is carried in the ductus arteriosus to the descending aorta.

As a result the aorta, below the level at which the ductus arteriosus empties into it, contains a mixed stream flowing from the left ventricle and rich in arterial blood, and a stream brought by the ductus arteriosus, which is rich in venous blood. This mixed stream is carried by the branches of the thoracic and abdominal aorta to the walls and organs of the cavities of the thorax, abdomen, and pelvis and to the lower limbs. Some of this blood flows along the **right** and **left umbilical arteries** (*arteriae umbilicales dextra* et *sinistra*) which run on either side of the urinary bladder, issue from cavity of the abdomen through the umbilical ring, and as components of the umbilical cord *(funiculus umbilicalis)* reach the placenta.

In the placenta the foetal blood receives nutrients, gives away carbon dioxide, and after being oxygenated returns in the umbilical vein to the foetus.

After birth, when pulmonary circulation begins functioning and the umbilical cord is ligated, the umbilical vein, the ductus venosus, the ductus arteriosus, and the distal segments of the umbilical arteries empty gradually and obliterate to transform into ligaments. The umbilical vein forms the round ligament of the liver *(ligamentum teres hepatis)*, the ductus venosus—the ligamentum venosum (Fig. 461), the ductus arteriosus—the ligamentum arteriosum (Figs 599, 600), and both umbilical arteries *(arteriae umbilicales)* form bands called the medial umbilical ligaments *(ligamenta umbilicalia medialia)* (Figs 307, 648) which stretch on the inner surface of the anterior abdominal wall. The foramen ovale also closes and transforms into the fossa ovalis (Figs 589, 591), while the valve of the inferior vena cava, which loses its functional significance after birth, forms a small fold stretching from the opening for the inferior vena cava towards the fossa ovalis.

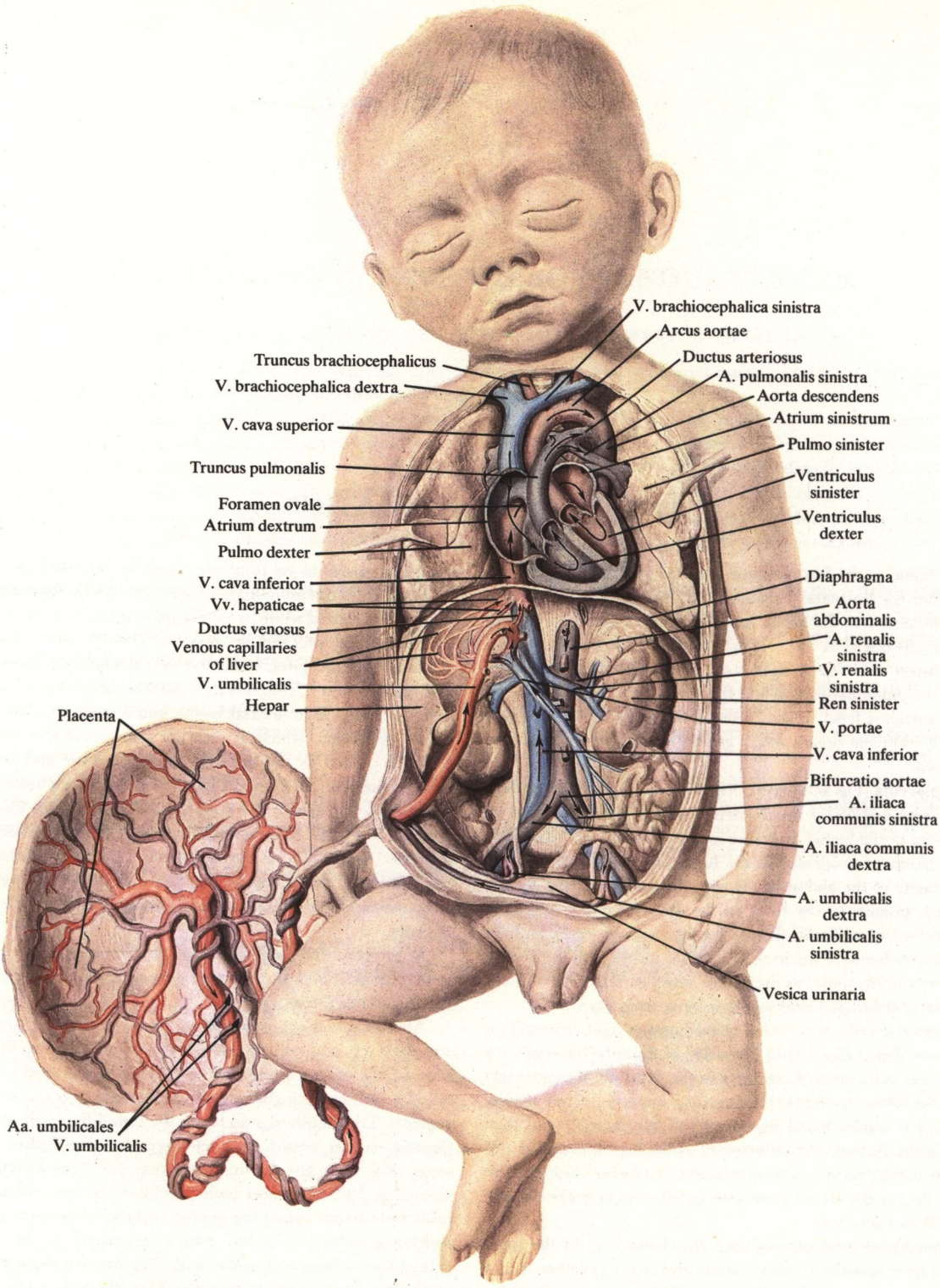

698. *Arteries and veins of full term foetus;* anterior aspect.

(The cavities of the thorax and abdomen are opened widely; the stomach, most of the intestine and liver, and the pancreas are removed.)

THE LYMPHATIC SYSTEM

Systema lymphaticum

The **lymphatic system** *(systema lymphaticum)* (Figs 699, 582) is part of the vascular system and functions in assistance to the venous system.

The lymphatic system takes part in metabolic exchange and in elimination from cells and tissues of metabolic products as well as foreign bodies (bacteria) which enter the blood vascular system.

The components of the lymphatic system are as follows.

1. The **lymph capillaries** are the minutest lymph vessels whose walls consist essentially of a layer of endothelial cells. The lymph capillaries unite with each other repeatedly to form a variety of capillary lymphatic networks in all organs and tissues.

2. The **lymph vessels** *(vasa lymphatica)* are formed by the union of lymph capillaries. Their walls are thinner than those of the blood vessels and consist of three coats: an inner endothelial coat called the **tunica intima**; a middle coat, **tunica media,** which is formed for the most part of circular smooth muscle fibres with an admixture of elastic fibres; an outer **adventitious coat** (*tunica externa* s. *adventitia*) which consists of connective-tissue bundles, elastic fibres, and longitudinal muscle fibres.

The lymph vessels are supplied with numerous paired semilunar valves which restrict the flow of lymph to the central direction only, and possess vasa vasorum and nerves.

The lymph vessels collect lymph from the lymph capillaries of different regions and carry it towards large lymphatic ducts. **Superficial lymph vessels** *(vasa lymphatica superficialia)* embedded in the subcutaneous fat, and **deep lymph vessels** *(vasa lymphatica profunda)* stretching mostly along the distribution of large arteries are distinguished.

The lymph vessels unite with each other to form networks in the subcutaneous fat, in the organs, and along the course of the blood vessels. The superficial and deep lymph vessels and their networks anastomose with each other.

3. The **lymph glands** (*nodi lymphatici* s. *lymphonodi*) (Fig. 700) lie along the course of the superficial and deep lymph vessels and through them drain lymph from the tissues, organs, and body areas in which the vessels originate. In view of this, they are called the regional lymph glands.

Lymph vessels entering the gland and lymph-vessels leaving it are distinguished in the lymph gland. The former are called **afferent vessels** *(vasa afferentia)* and bring lymph to the gland. The latter are called **efferent vessels** *(vasa efferentia)*, they drain lymph from the gland.

Consequently, the lymph vessels are interrupted in the lymph glands, which is one of the characteristic features of the lymphatic system.

The lymph glands vary in shape (spherical, elongated, etc.) and size.

Each lymph gland has a **capsule** *(capsula)* formed of dense connective tissue with an admixture of smooth muscle fibres, which allows the gland to contract and actively propel the lymph. Processes called **trabeculae** stretch from the capsule deep into the gland, which on uniting form the framework of the gland. The place where the efferent lymph vessel leaves the gland and the vessels and nerves enter it is called the **hilum** *(hilus)*.

Lymphoid tissue filling the spaces between the trabeculae forms the main bulk of the gland. It makes up the reddish-yellow **cortex** and the reddish **medulla**.

Between the capsule, trabeculae, and lymphoid tissue are free spaces with dilatations, or sinuses, lined with endothelium.

Lymph entering the gland through the afferent vessels flows over its lymphoid tissue and is freed there of foreign bodies (bacteria, tumour cells, etc.), and after being enriched with lymphocytes leaves the gland in the efferent vessels.

Lymph vessels carrying lymph from the regional lymph glands unite to form large lymph trunks which finally form two large lymphatic ducts: the thoracic duct *(ductus thoracicus)* and the right lymphatic duct *[ductus lymphaticus (thoracus) dexter]*.

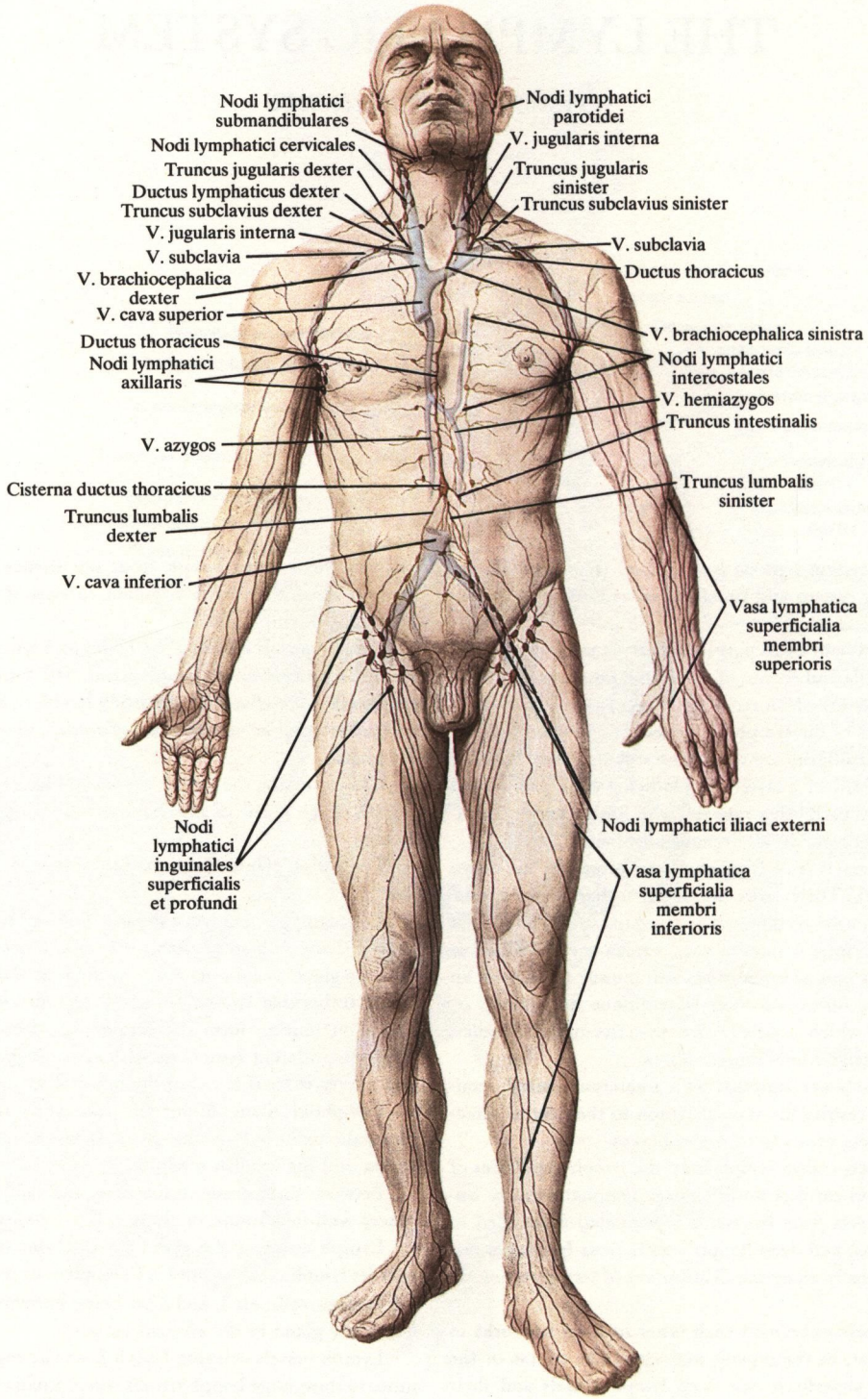

699. *Lymphatic system* (general diagram).

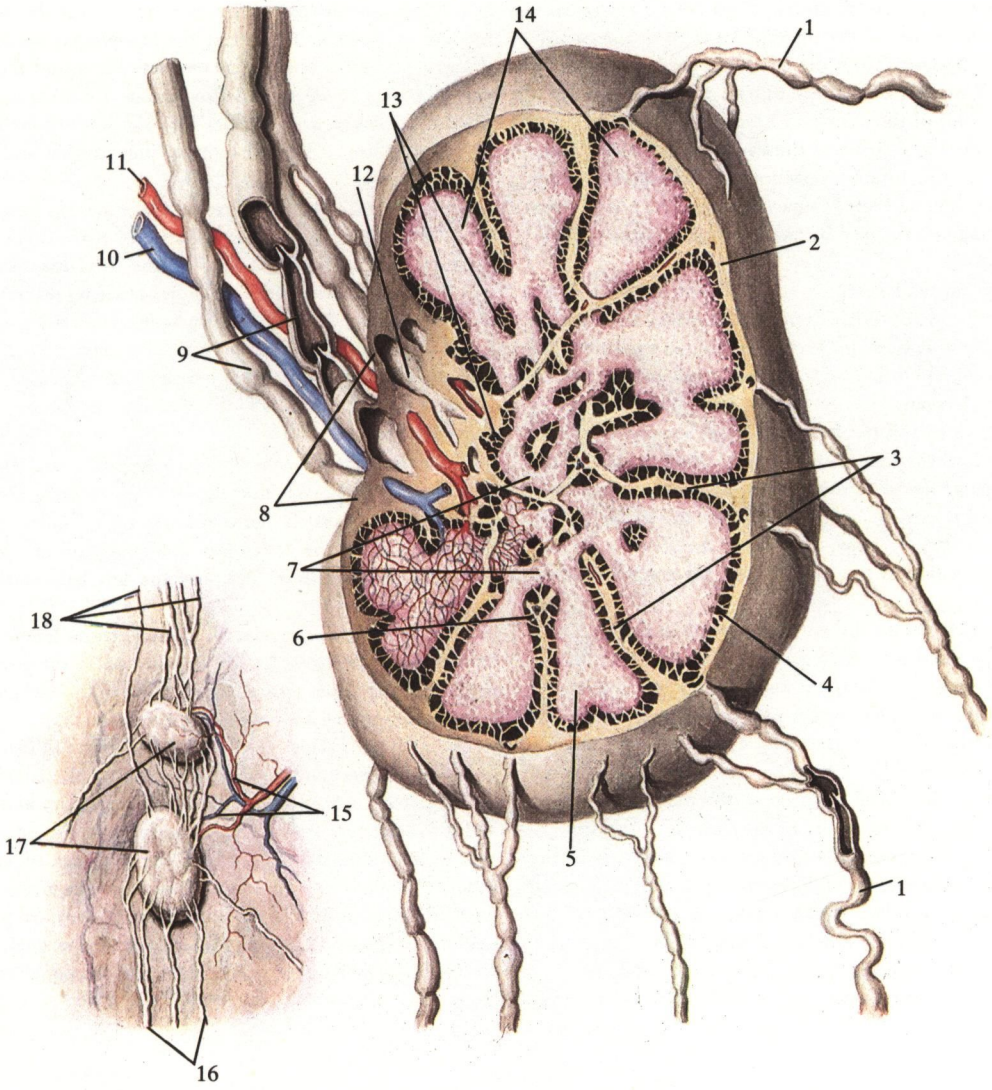

700. *Structure of lymph gland* (represented schematically).

1—afferent lymph vessels
2—capsule
3—trabeculae
4—marginal sinus
5—secondary glandules
6—intermediate sinus
7—medullary cords
8—hilum of lymph gland
9—efferent lymph vessels (one is opened, valves can be seen)
10—vein
11—artery
12—terminal sinus
13—medulla
14—cortex
15—artery and vein of lymph glands
16—afferent vessels
17—lymph glands
18—efferent vessels

THE THORACIC DUCT

The **thoracic duct** *(ductus thoracicus)* (Figs 699, 701) receives lymph from both lower limbs, the organs and walls of the cavities of the pelvis and abdomen, from the left lung, the left half of the heart, the walls of the left half of the thorax, the left upper limb, and from the left half of the neck and head.

The thoracic duct is formed in the cavity of the abdomen at the level of the second lumbar vertebra by the union of three lymph vessels: the **right** and **left lumbar trunks** (*trunci lumbales dexter* et *sinister*), and one unpaired **intestinal trunk** *(truncus intestinalis)*.

The right and left lumbar trunks collect lymph from the lower limbs, the walls and organs of the cavity of the pelvis, the abdominal wall, the lumbar and sacral parts of the vertebral canal, and the meninges of the spinal cord. The intestinal trunk collects lymph from all abdominal organs.

Both lumbar trunks and the intestinal trunk sometimes form a dilatation of the thoracic duct at their union, which is named the **cisterna chyli** *(cisterna ductus thoracici)*. It is often absent, however, in which case the three trunks open directly into the thoracic duct.

The level of formation, shape, and size of the cisterna chyli as well as the form of union of the three trunks are marked by individual variations.

The cisterna chyli lies on the anterior surface of the bodies of the vertebrae, from the second lumbar to the eleventh thoracic vertebra, between the crura of the diaphragm. The lower part of the cisterna is behind the aorta, the upper part lies along its right border. The cisterna chyli narrows gradually upwards and is directly continuous with the thoracic duct. Together with the aorta the duct passes through the aortic opening of the diaphragm *(hiatus aorticus diaphragmatis)* into the cavity of the thorax.

In the cavity of the thorax the thoracic duct stretches in the posterior mediastinum along the right border of the aorta, between it and the vena azygos, on the anterior surface of the bodies of the vertebrae. There it crosses the anterior surface of the right intercostal arteries and is covered in front by the parietal pleura.

Ascending, the thoracic duct deviates to the left, and first lies behind the oesophagus, but at the level of the third thoracic vertebra it stretches to the left of the oesophagus up to the seventh thoracic vertebra. Then it curves forward, round the left cervical pleura, passes between the left common carotid artery and the left subclavian artery, and empties into the left venous angle formed by the junction of the left internal jugular vein and the left subclavian vein.

In the cavity of the thorax, at the seventh or eighth vertebra, the thoracic duct may divide into two or more trunks which unite proximally. The terminal part of the duct may also divide, in which case it empties into the venous angle by several branches. In the cavity of the thorax the thoracic duct receives small intercostal lymph vessels as well as a large **mediastinal trunk** *(truncus bronchomediastinalis)* draining organs located in the left half of the thorax (the left lung, the left half of the heart, oesophagus, and trachea) and the thyroid gland.

In the supraclavicular region, before opening into the left venous angle, the thoracic duct receives another two large lymph vessels: (1) the **left subclavian trunk** *(truncus subclavius sinistra)* draining lymph from the left upper limb; (2) the **left jugular trunk** *(truncus jugularis sinister)* draining the left half of the head and neck.

The thoracic duct measures 35 to 45 cm in length, while its diameter varies along its length: in addition to the cisterna chyli at the beginning it has a smaller dilatation in the terminal part close to the place where it opens into the venous angle.

Many lymph glands occur along the course of the duct. Lymph is propelled through the duct as a result of the sucking action of the negative pressure in the cavity of the thorax and in the large venous vessels, on the one hand, and due to the pressor action of the crura of the diaphragm and the presence of valves on the other. The valves occur along the whole length of the duct and are particularly abundant in its upper part. Valves are present at the opening of the thoracic duct into the left venous angle and prevent the backflow of lymph into the duct and the penetration of blood from the veins into it.

THE RIGHT LYMPHATIC DUCT

The **right lymphatic duct** *(ductus lymphaticus dexter)* (Figs 699, 710, 714) is a short lymph vessel measuring 1–1.5 cm in length and about 2 mm in diameter. It lies in the right supraclavicular fossa and opens into the right venous angle formed at the junction of the right internal jugular vein *(vena jugularis interna dextra)* and the right subclavian vein *(vena subclavia dextra)*.

The right lymphatic duct drains lymph from the right upper limb, the right half of the head and neck, and the right half of the thorax. It is formed by the following lymph trunks.

1. The **right subclavian trunk** *(truncus subclavius dexter)* carries lymph from the upper limb.

2. The **right jugular trunk** *(truncus jugularis dexter)* drains the right half of the head and neck.

3. The **right mediastinal trunk** *(truncus bronchomediastinalis dexter)* drains lymph from the right half of the heart, the right lung, the right part of the oesophagus and the lower part of the trachea, as well as from the walls of the right half of the cavity of the thorax.

The right lymphatic duct possesses valves at its opening.

The above mentioned lymph trunks may unite with each other before forming the right lymphatic duct or may open into the veins separately.

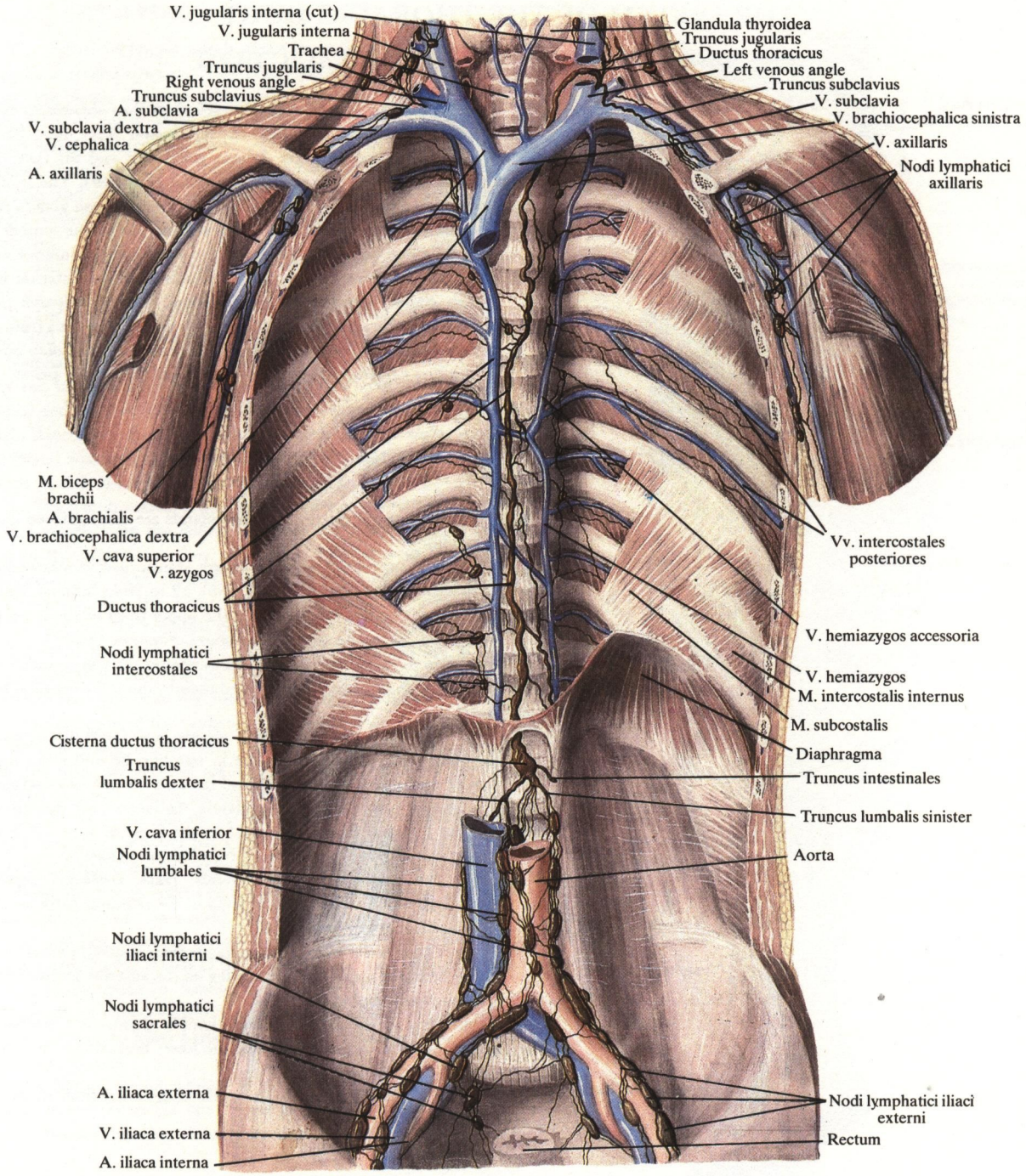

701. *Thoracic duct, lymph vessels and glands — axillary, lumbar, and iliac* (⅓).

THE SYSTEM OF THE THORACIC DUCT

THE ABDOMINAL PART OF THE THORACIC DUCT

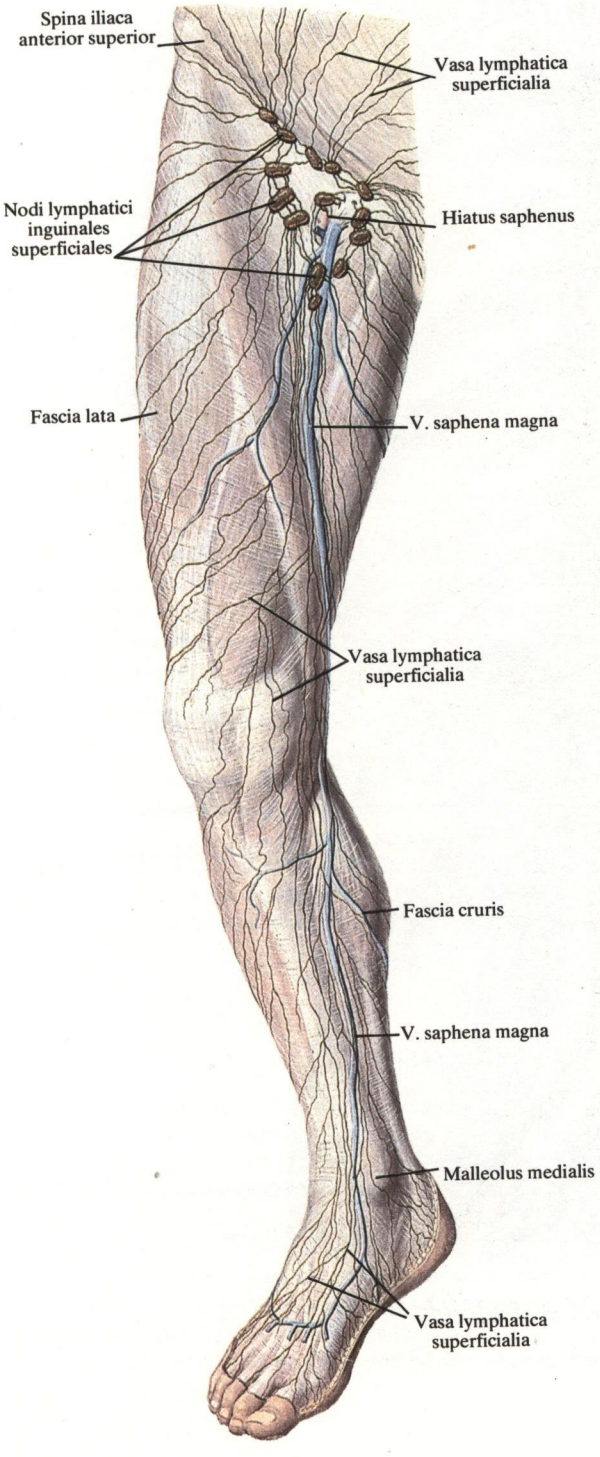

702. *Superficial lymph vessels of lower limb;* anteromedial aspect ($^1/_3$).

The **abdominal part of the thoracic duct** *(pars abdominalis ductus thoracici)* (Figs 699, 701, 705) collects lymph from three lymph trunks: the intestinal trunk *(truncus intestinalis)* and the right and left lumbar trunks (*trunci lumbales dexter* et *sinister*). The lumbar trunks are mainly efferent vessels of the **aortic lymph glands** *(nodi lymphatici lumbales)* which, 20–30 in number, lie in the lumbar region on either side and in front of the aorta and the inferior vena cava. They receive in turn lymph vessels from the **external iliac lymph glands** *(nodi lymphatici iliaci externi)* conveying lymph from the lower limbs and the abdominal wall, as well as vessels from the **internal iliac** and **sacral lymph glands** (*nodi lymphatici iliaci interni* et *sacrales*) carrying lymph from the organs of the true pelvis.

THE LYMPH VESSELS AND GLANDS OF THE LOWER LIMB

The following groups of lymph glands are distinguished in the lower limb.

1. The **superficial inguinal lymph glands** *(nodi lymphatici inguinales superficiales)* (Figs 699, 702, 705), 12 to 16 in number, lie under the skin on the fascia lata, in the upper third of the thigh immediately below the inguinal ligament. Some of them (7–12) are lodged in the region of the saphenous opening *(hiatus saphenus)*, the remaining (3–5) glands are situated mainly along the inguinal ligament.

2. The **deep inguinal lymph glands** *(nodi lymphatici inguinales profundi)* (Fig. 705), three to five in number, lie under the fascia lata of the thigh in the iliopectineal fossa on the anterior surface of the femoral vein. One of these glands, the largest, lies directly under the inguinal ligament medial to the femoral vein, i.e. it occupies the extreme medial part of the lacuna vasorum.

3. The **popliteal lymph glands** *(nodi lymphatici poplitei)* (Fig. 704), 4 to 6 in number, lie deep in the popliteal fossa around the popliteal artery and veins.

4. The **anterior tibial lymph glands** *(nodi lymphatici tibiales anteriores)* lie in the upper third of the leg on the anterior surface of the interosseous membrane.

Besides these glands, solitary lymph glands and groups of glands occur in different parts of the lower limb along the course of the lymph vessels.

Superficial and deep lymph vessels of the lower limb are distinguished.

THE SUPERFICIAL LYMPH VESSELS

The **superficial lymph vessels of the lower limb** *(vasa lymphatica superficialia membri inferioris)* (Figs 702, 703) originate from the capillary lymphatic networks (plexuses) of the skin, fascia, and the periosteum of bones which are covered only by skin. The small lymph vessels issuing from these networks unite to form large superficial lymph vessels of the lower limb which, lying between the skin and the fascia, pass next to the saphenous vein. The lymph vessels of the lower limbs begin from the following structures.

1. The dorsal and plantar lymphatic networks (plexuses) of the foot.

2. The lymph vessels of the medial border of the foot (Fig. 702) which, after receiving branches from the medial malleolar lymphatic network, pass to the medial surface of the leg. There they run in attendance to the long saphenous vein *(vena saphena magna)* and together with it pass to the anteromedial surface of the thigh. Ascending, these lymph vessels reach the saphenous opening *(hiatus saphenus)* and open into the superficial inguinal lymph glands *(nodi lymphatici inguinales superficiales)*.

3. The lymph vessels of the lateral border of the foot (Fig. 703) receive vessels from the lateral malleolar lymphatic network and pass to the posterior surface of the leg together with the short saphenous vein *(vena saphena parva)*. On reaching the popliteal fossa together with the vein, a few of these lymph vessels (one or two) empty into the popliteal glands; most of the vessels, however, run upwards and medially and pass to the medial surface of the thigh; there they unite with the superficial lymph vessels conveying lymph to the superficial inguinal lymph glands, lodged under the skin in the region of the saphenous opening.

4. The lymph vessels from the lower half of the abdominal wall and from the perineal region open into the group of the superficial inguinal lymph glands *(nodi lymphatici inguinales superficiales)*. These are as follows: (a) the superficial abdominal lymph vessels draining the lower parts of the abdominal wall; (b) vessels from the external genital organs: the superficial lymph vessels of the penis, the lymph vessels of the scrotum, and the vessels of the anus and perineum (in males); the lymph vessels from the labia majora and labia minora, vessels from the clitoris and perineum, as well as the lymph vessels of the lower parts of the vagina and the fundus of the uterus (in females).

Superficial lymph vessels from the lateral surface of the thigh, gluteal region, and lower parts of the back also stretch to the inguinal lymph glands.

The efferent lymph vessels of the superficial inguinal lymph glands pierce the fascia lata of the thigh and in the region of the saphenous opening enter the **deep inguinal lymph glands**

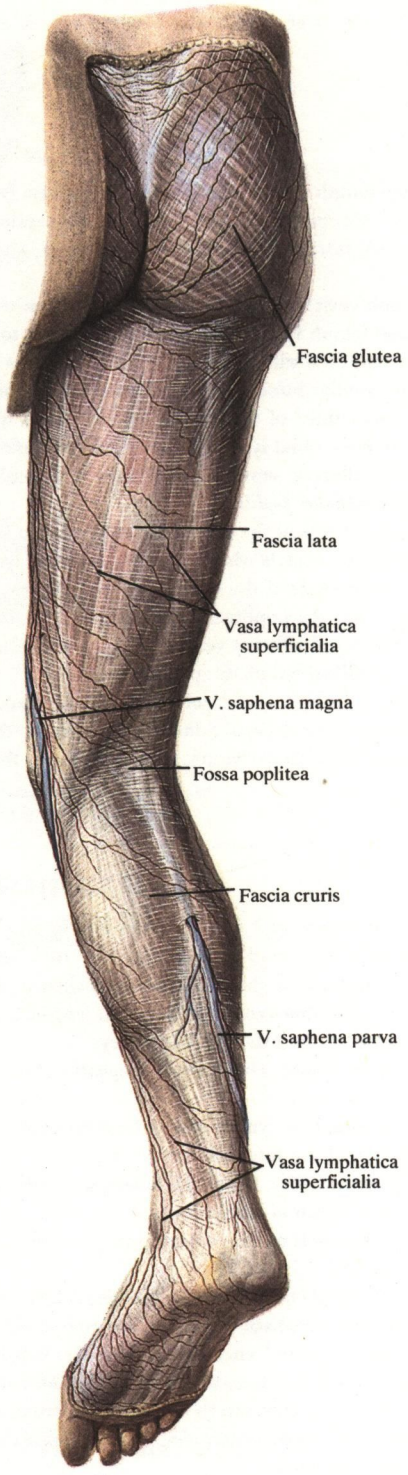

703. *Superficial lymph vessels of lower limb;* posterior aspect ($^1/_6$).

(nodi lymphatici inguinales profundi) (Fig. 705). Some of the vessels reach the large lymph gland in the region of the lacuna vasorum.

The superficial and deep inguinal lymph glands together with the vessels which connect them form the inguinal lymphatic plexus.

THE DEEP LYMPH VESSELS

The **deep lymph vessels of the lower limbs** *(vasa lymphatica profunda membri inferioris)* (Fig. 704) arise from the capillary networks of the muscles, fasciae, joints, periosteum, bones, and bone marrow.

The lymph vessels of the dorsum of the foot unite to form the anterior tibial lymph vessels which run at first next to the dorsalis pedis artery and then with the anterior tibial artery as components of the neurovascular bundle of the anterior surface of the leg.

In the upper third of the leg the anterior tibial lymph vessels end in the **anterior tibial lymph glands** *(nodi lymphatici tibiales anteriores)*, whose efferent vessels empty into the **popliteal lymph glands** *(nodi lymphatici poplitei)*.

The lymph vessels of the sole of the foot unite to form the posterior tibial lymph vessels which, like the peroneal lymph vessels, accompany the arteries of the same name and, on reaching the popliteal fossa, enter the popliteal lymph glands (Fig. 704).

The efferent and afferent vessels of the popliteal glands unite to form the popliteal lymphatic plexus (network).

The efferent lymph vessels of the popliteal glands penetrate through the subsartorial canal *(canalis adductorius)* to the thigh and unite there with its deep lymph vessels to form the lymphatic plexus around the femoral artery. Some of the lymph vessels penetrate into the true pelvis alongside the sciatic nerve. In the upper third of the thigh some of the lymph vessels empty into the **deep inguinal lymph glands** *(nodi lymphatici inguinales profundi)*, others by-pass these glands and open into the large lymph gland in the region of the lacuna vasorum.

The deep lymph vessels of the medial surface of the thigh and the gluteal region empty into lymph vessels which run together with the vasa obturatoria and vasa ischiadica into the cavity of the true pelvis and empty into the iliac lymph glands.

The efferent lymph vessels of the deep inguinal glands enter the cavity of the pelvis together with the external iliac artery and vein and open there into the **external iliac lymph glands** *(nodi lymphatici iliaci externi)* (Fig. 705).

The external iliac lymph glands, four to ten in number, lie along the sides and in front of the iliac vessels, and together with the vessels connecting them form the external iliac lymphatic plexus. To this plexus stretch lymph vessels from the walls of the pelvis and the lower part of the wall of the abdomen.

The efferent vessels of the external iliac lymph glands pass to the **aortic lymph glands** *(nodi lymphatici lumbales)*.

THE LYMPH VESSELS AND GLANDS OF THE PELVIS

The lymph vessels and glands of the organs and walls of the pelvis lie close to the blood vessels (Figs 701, 705, 706).

The following lymph glands are distinguished in the pelvis:

(1) **the external iliac lymph glands** *(nodi lymphatici iliaci externi)* along the course of the external iliac artery;

(2) the **sacral lymph glands** *(nodi lymphatici sacrales)* alongside the median sacral artery;

(3) the **internal iliac lymph glands** *(nodi lymphatici iliaci interni)* along the course of the internal iliac artery;

(4) the **common iliac lymph glands** *(nodi lymphatici iliaci commune)* along the common iliac artery.

Most lymph vessels of the pelvic organs run into the sacral and lateral iliac glands.

The **lymph vessels of the urinary bladder,** which collect lymph from the capillary lymphatic networks, are embedded in the muscular coat and fascia and encircle the bladder. Uniting with the lymph vessels of the prostate, seminal vesicles, and with those of the urethra (in males) they run to the sacral, external, and internal lymph glands (*nodi lymphatici sacrales, nodi lymphatici iliaci externi* et *nodi lymphatici iliaci interni*).

The **deep lymph vessels of the penis** stretch together with the deep dorsal vein of the penis to the sacral and internal iliac lymph glands.

The **lymph vessels of the testis** begin from the capillary lymphatic network lodged in the tunica albuginea and from the lymphatic network in the parenchyma of the testis. They unite with the lymph vessels of the tunica vaginalis of the epididymis to form the internal testicular lymphatic plexus which passes as a component of the spermatic cord into the cavity of the abdomen through the inguinal canal. There the lymph vessels run alongside the blood vessels of the testis and drain into the aortic and renal lymph glands.

The **lymph vessels of the uterus** begin in the capillary lymphatic networks embedded in the serous, muscular, and mucous coats. Most of the efferent lymph vessels of the body and fundus of the uterus lie between the layers of the broad ligament and unite with the lymph vessels of the uterine tubes and ovaries to form one common internal ovarian lymphatic plexus (Fig. 706). This plexus follows the course of the ovarian vessels and ends in the aortic and renal lymph glands.

Besides, some lymph vessels of the fundus and body of the uterus pass to the iliac lymph glands and alongside the round liga-

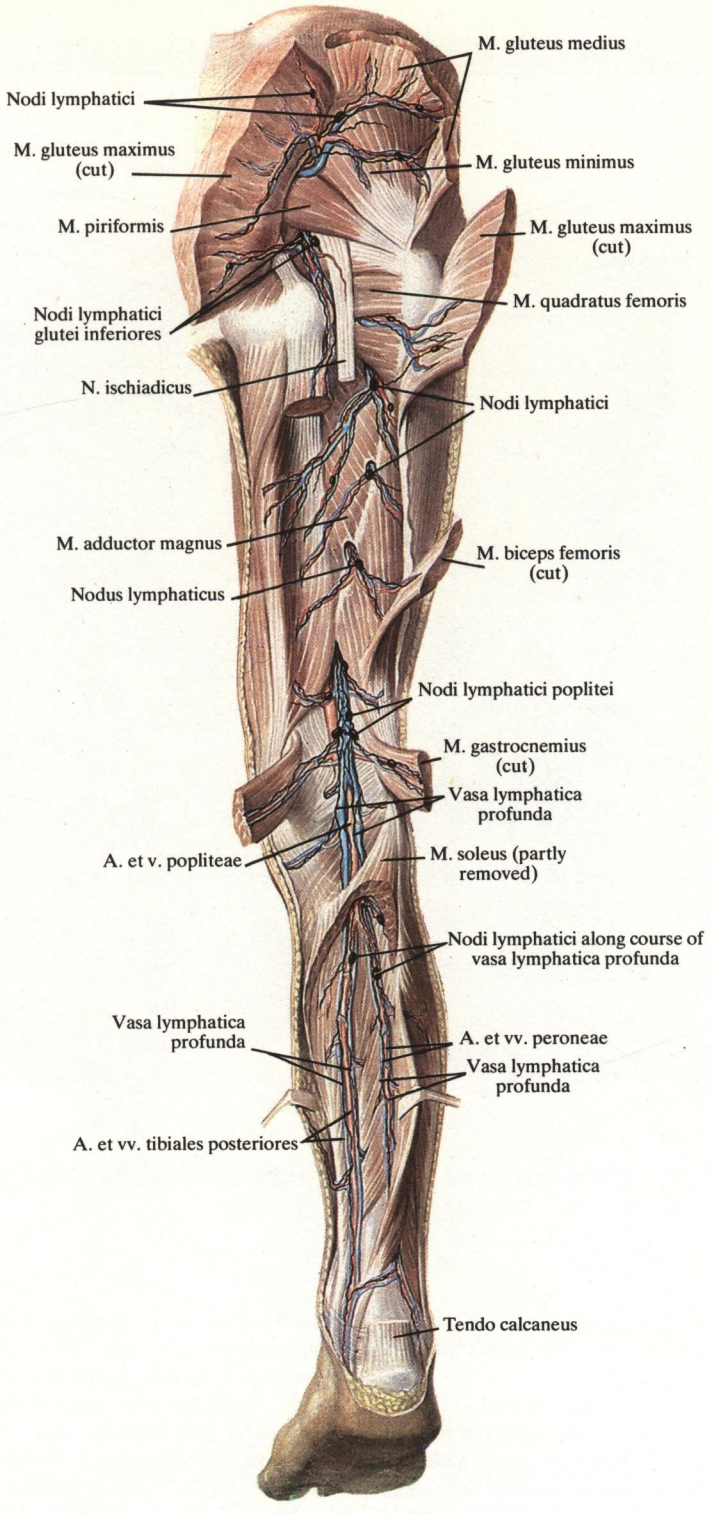

704. *Deep lymph vessels of lower limb;* posterior aspect ($^1/_6$) (after V.V. Ginzburg).

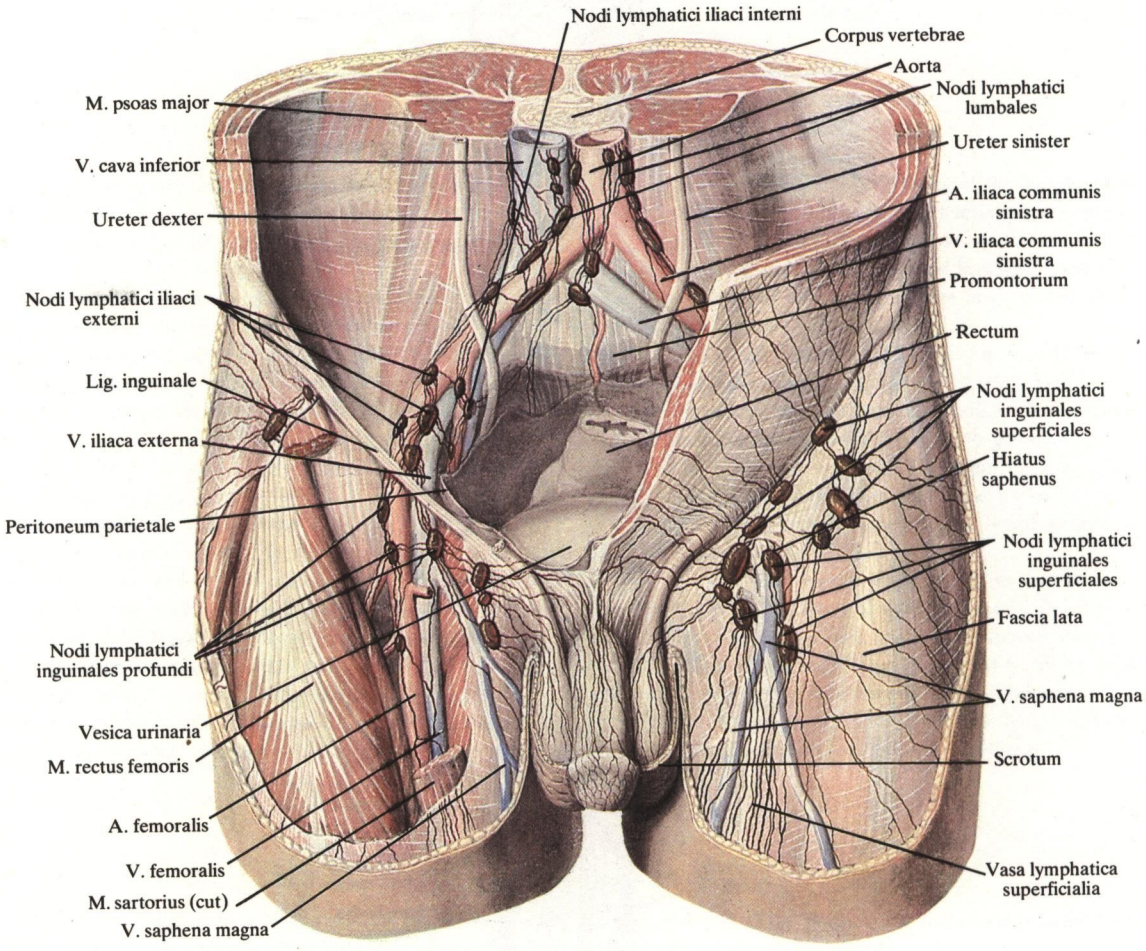

705. *Lymph vessels and glands of inguinal and iliac regions;* anterior aspect ($^1/_3$).

ment of the uterus—to the inguinal lymph glands. A series of lymph vessels of the muscular coat extend to the lymph glands of the urinary bladder.

The lymph vessels of the neck of the uterus as well as those of the upper two-thirds of the vagina, which are connected to them, run to the sacral and internal and external iliac lymph nodes.

The **lymph vessels of the rectum** form plexuses in the submucous coat. The efferent lymph vessels of the mucous coat of the rectum enter the internal iliac lymph glands whose efferent vessels, in turn, follow the course of the blood vessels and reach the sacral lymph glands.

The lymph vessels of the skin of the anus follow the course of the vessels of the perineum and reach the superficial inguinal lymph glands. The upper parts of the rectum, the subserous plexus, are drained by lymph vessels which enter the rectal lymph glands. These glands are situated along the course of the superior rectal artery and form the superior rectal lymphatic plexus together with the afferent and efferent vessels.

On the anterior surface of the sacrum the sacral lymph glands and the vessels connecting them form the middle sacral lymphatic plexus. It lies along the course of the median sacral artery and receives lymph vessels from the posterior parts of the pelvic wall and the lower parts of the vertebral column.

Lymph vessels accompanying the vasa obturatoria and vasa is-

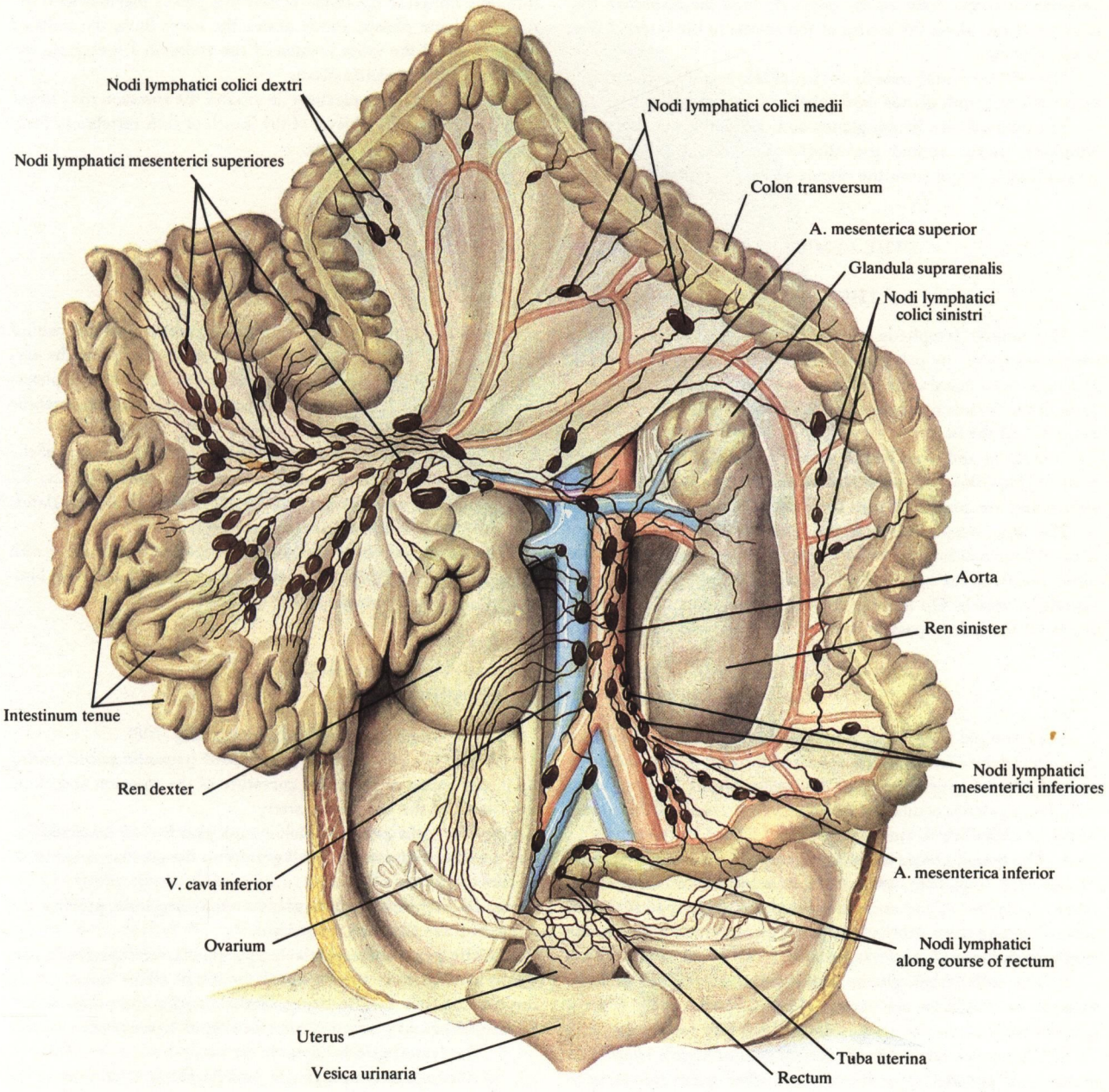

706. *Lymph vessels of small and large intestine, kidneys, suprarenal glands, uterus, uterine tube, and ovary;* anterior aspect (after G. M. Iosifov); 7-8-month-old infant.

chiadica enter the cavity of the pelvis through the respective foramina and run along the course of the vessels to the internal iliac lymph glands.

The efferent lymph vessels of the middle sacral plexus stretch to the **aortic lymph glands** *(nodi lymphatici lumbales)* (Fig. 705).

The internal iliac lymph glands and the lymph vessels form a lymphatic plexus around the internal iliac blood vessels. This plexus drains lymph from the organs and walls of the true pelvis. Running alongside the blood vessels this plexus together with the iliac lymphatic plexus, which drains the lower limb, the walls of the pelvis, and the lower portion of the abdominal wall, form the common iliac lymphatic plexus.

The common iliac plexuses lie around the common iliac blood vessels and unite at the level of the fourth or fifth vertebra to form the lumbar lymphatic plexus.

THE LYMPH VESSELS AND GLANDS OF THE CAVITY OF THE ABDOMEN

THE LYMPH VESSELS OF THE KIDNEYS AND SUPRARENAL GLANDS

The lumbar lymphatic plexus receives, in addition to the lymph vessels of the pelvis and lower limb, those of the kidneys and suprarenal glands, the lymph vessels of the lumbar and sacral parts of the vertebral column, and the lateral parts of the abdominal wall and the back.

Superficial and deep **lymph vessels of the kidneys** are distinguished (Fig. 706). The superficial vessels lie in the capsule of the kidney and are connected with the deep vessels.

The deep lymph vessels begin from the capillary lymphatic networks surrounding the renal tubules, run in company with the blood vessels to the hilum of the kidney, and unite there with the superficial vessels. On the way from the hilum, part of the lymph vessels of the kidney pass in front of the renal vein, another part are between the vein and the artery, still another part are behind the artery. These three groups of lymph vessels empty into the aortic lymph glands and into the glands of the aortic lymphatic plexus lying on the anterior surface of the bodies of the lumbar vertebrae behind the aorta.

The efferents of the suprarenal glands, of the upper part of the ureter, and the internal testicular lymphatic plexus empty, together with the renal lymph vessels, into the aortic lymph glands and the glands of the aortic lymphatic plexus.

The lymph vessels of the lumbar lymphatic plexus unite with those of the aortic lymphatic plexus to form the **left** and **right lumbar trunks** (*trunci lumbales sinister* et *dexter*).

THE INTESTINAL TRUNK

The **intestinal trunk** *(truncus intestinalis)* (Fig. 699) is formed by the union of the efferent lymph vessels of the root of the mesentery and the efferent lymph vessels of the coeliac plexus. The following main lymph glands connected with the lymph vessels of the system of the intestinal trunk are distinguished.

1. The **lymph glands of the mesentery** *(nodi lymphatici mesenterici superiores)* (Fig. 706), 180 to 200 in number, are situated between the layers of the mesentery; several subgroups are distinguished among them. Particularly many glands are clustered in the region of the root of the mesentery.

2. The **colic lymph glands** *(nodi lymphatici colici)*, 20 to 30 in number, lie behind the peritoneum along the course of the efferent lymph vessels of the colon; they are divided into subgroups.

3. The **coeliac lymph glands** *(nodi lymphatici celiaci)*, 10 to 15 in number, are situated at the root of the coeliac artery *(truncus celiacus)*. They are central glands for the efferent lymph vessels of the glands of the stomach, spleen, pancreas, first part of the duodenum, and part of the liver.

4. The lymph glands of the stomach (Fig. 708).

(a) The **left gastric lymph glands** *(nodi lymphatici gastrici sinistri)* lie in the region of the lesser curvature of the stomach and along the course of the left gastric artery.

(b) The **right gastro-epiploic lymph glands** *(nodi lymphatici gastrici dextri)* are situated in small groups on the greater curvature of the stomach.

(c) The **pyloric lymph glands** *(nodi lymphatici pylorici)* are lodged in the region of the pylorus.

5. The **pancreaticosplenic lymph glands** *(nodi lymphatici pancreaticolienales)* lie in the region of the hilum of the spleen, along the course of the splenic artery, on the anterior and posterior surfaces of the head of the pancreas and on its lower border.

6. The lymph glands of the liver.

(a) The **hepatic lymph glands** *(nodi lymphatici hepatici)* lie in the region of the porta hepatis.

(b) The lymph gland of the gall bladder is inconstant and when present lies in the region of the neck of the gall bladder.

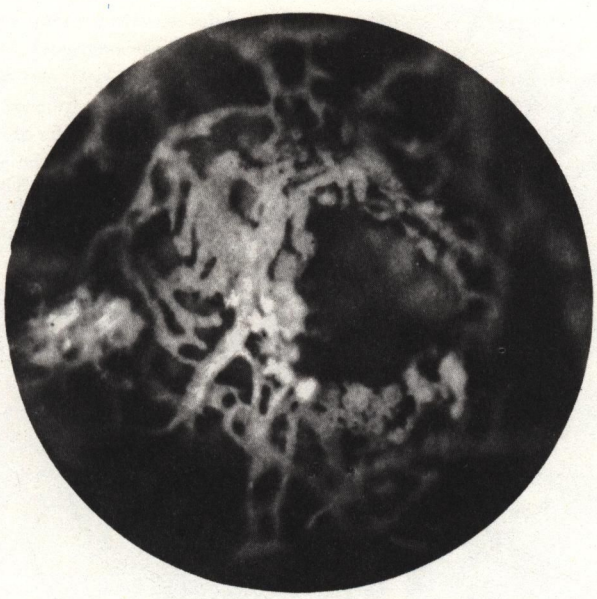

707. ***Vermiform appendix of newborn*** (specimen prepared by A. Sushko). (Photograph, × 30.)

(Network of lymph vessels in the capsule of a solitary nodule. Lymph vessels of the submucous coat are seen lodged deeper.)

THE LYMPH VESSELS OF THE SMALL AND LARGE INTESTINE

These lymph vessels form capillary lymphatic networks in the mucous, muscular, and serous coats of the intestinal wall.

The lymph vessels of the mucous coat of the small intestine begin in the villi as central lacteal sinuses, which are blind canals arising on the apex of the villi. The vessels pass in the centre of the villi along their long axis and enter the capillary lymphatic network situated under the base of the intestinal glands, from where lymph is directed into the capillary network of the mucous and submucous coats and further into the lymphatic plexus formed by the efferents of the submucous coat of the intestine.

Large lymph capillaries are situated around the solitary and aggregated nodules (*folliculi lymphatici solitarii* et *aggregati*) of the small intestine (Fig. 707).

The efferent vessels of the submucous plexus pierce the muscular coat and enter the subserous coat to run to the mesenteric border of the intestine. Along their course the lymph capillaries of the submucous coat anastomose with those of the muscular coat.

The muscular coat contains lymph capillaries of the circular and longitudinal musculature and a capillary network embedded between the layers of these muscles.

A network of lymph capillaries and a plexus of efferent vessels are distinguished in the serous coat. Lymph from the muscular coat flows for the most part into the lymph capillaries of the serous coat and then into its efferent lymph vessels. The last-named unite with the efferent vessels of the small intestine running to the mesentery. These are called **chyliferous,** or **lacteal, vessels** *(vasa chylifera)* (Fig. 706) because they contain the milky fluid **chyle** *(chylus)*.

The efferent lymph vessels of the duodenum gather at the head of the pancreas, run along the course of the blood vessels, and empty into the pancreaticosplenic lymph glands. Some of the efferent vessels of these glands pass to the coeliac lymph glands *(nodi lymphatici celiaci)*, others to the glands situated at the root of the superior mesenteric artery.

The intra- and extra-organic lymph vessels of the duodenum anastomose with the lymph vessels of the stomach.

The efferent lymph vessels of the jejunum and ileum (Fig. 706) run into the mesentery in two rows and pass successively through three groups of the **lymph glands of the mesentery** *(nodi lymphatici mesenterici superiores)*. These stretch in three rows along the whole length of the mesentery: one row is directly at the border of the in-

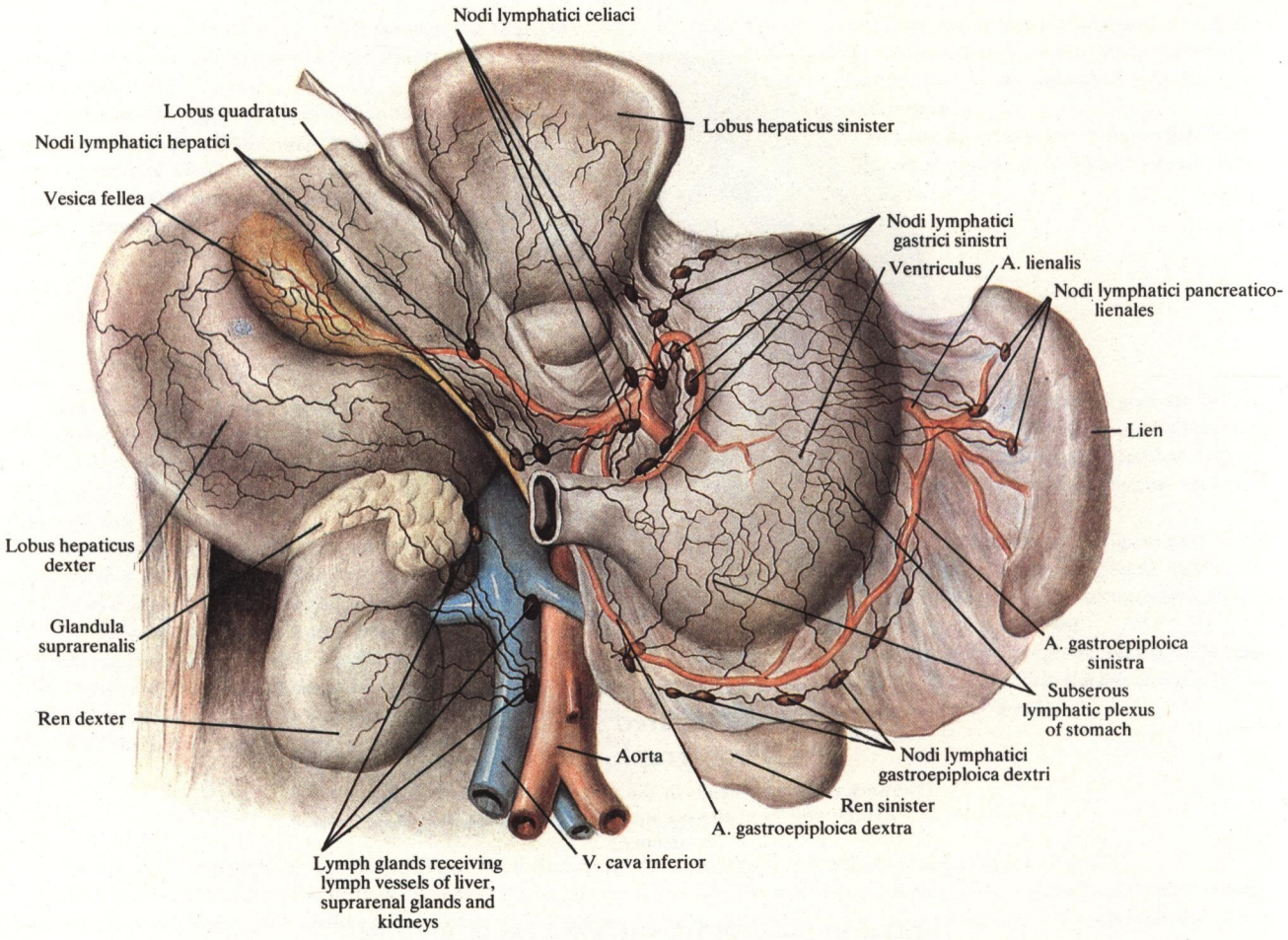

708. *Lymph vessels of visceral (lower) surface of liver, anterior surface of stomach, right suprarenal gland, and kidneys;* anterior aspect (after G.M.Iosifov).

testine (at its wall), the second row is in the middle of the breadth of the mesentery, and the third row is in the region of the root of the mesentery where the glands are clustered close to one another.

The efferent vessels of the third row of glands are directed into the lymph glands of the mesentery which are situated alongside the part of the superior mesenteric artery and vein lying behind the pancreas.

Most of the efferent vessels of these glands take part in the formation of the intestinal trunk; the rest of them run to the pre-aortic lymph glands.

The large intestine is devoid of the central lacteal sinuses and the villi themselves. In other respects its lymphatic system has the same structure as the lymphatic system of the small intestine (Fig. 707). The efferent lymph vessels of the large intestine, like those of the small intestine, run alongside the blood vessels, and lymph glands are situated along their course also in several rows. In the aggregate they are called the **colic lymph glands** *(nodi lymphatici colici)*. The first row (the epicolic lymph glands) is embedded in the subserous layer of the intestine. The efferents of these glands carry lymph into the second row, which is formed of paracolic lymph glands situated in the region of the arterial arches (arcades) of the first order. After that the lymph flows into the intermediate lymph glands lying along the course of the branches of the colic artery, nearly in the middle of their length.

Besides these lymph glands, in the region of the ileocaecal junction the anterior caecal lymph glands lie along the course of the anterior caecal branch of the ileocolic artery, and the posterior caecal lymph glands—along the course of the posterior branch of the ileocolic artery. All these glands form a common group called the ileocolic lymph glands *(nodi lymphatici ileocolici)*; the appendicu-

lar lymph gland may also be found here sometimes.

All the lymph glands of the large intestine may be subdivided topographically into the following five subgroups: the **inferior mesenteric lymph glands** *(nodi lymphatici mesenterici inferiores)*, the **ileocolic lymph glands** *(nodi lymphatici ileocolici)*, the **right colic lymph glands** *(nodi lymphatici colici dextri)*, the **middle colic lymph glands** *(nodi lymphatici colici medii)*, and the **left colic lymph glands** *(nodi lymphatici colici sinistri)*.

The lymph vessels of the right half of the large intestine run in company with the blood vessels and carry lymph into the lymph glands of the mesentery. The lymph glands of the left half of the large intestine (except for the lower part of the rectum) carry lymph to the glands lodged at the root of the inferior mesenteric artery and called the inferior mesenteric lymph glands *(nodi lymphatici mesenterici inferiores)* from where lymph flows into the system of the intestinal trunk through the para-aortic lymph glands.

The intra-organic vessels of the large intestine unite with those of the small intestine through capillaries of the mucous and submucous coats of the ileocolic valve *(valva ileocaecalis)*, i.e. at the junction of the ileum and caecum.

THE LYMPH VESSELS OF THE STOMACH

These form capillary lymphatic networks in the mucous, submucous, muscular, and serous coats (Fig. 708).

The lymph capillaries of the mucous coat begin by sinuses which are blind protrusions situated between the glands. They join each other to form the intermucosal network sending efferents to the submucous lymphatic network lying on the lamina muscularis mucosae.

The efferent vessels of the submucous coat (Fig. 709) unite to form the submucous plexus of efferent vessels. Some of the efferents of the submucous coat penetrate the muscular coat and empty into the subserous plexus of lymph vessels; others pierce the muscular coat in the region of the lesser and greater curvatures, join the efferent vessels of the subserous plexus, and form the efferent lymph vessels of the stomach. The lymph vessels of the intermuscular capillary network empty into the efferents of the submucous plexus in places where they penetrate the muscular coat.

The efferent lymph vessels of the stomach stretch along the course of the blood vessels to the nearest lymph glands whose efferents run: (1) from the region of the lesser curvature, the upper third of the pylorus, and the entry into the stomach through the **left gastric lymph glands** *(nodi lymphatici gastrici sinistri)*, alongside the left gastric artery, to the **coeliac lymph glands** *(nodi lymphatici celiaci)*; (2) from the fundus of the stomach to the **pancreaticosplenic lymph glands** *(nodi lymphatici pancreaticolienales)*, and then to the coeliac lymph glands; (3) from the **right gastric lymph glands** *(nodi lymphatici gastrici dextri)* and the **right gastro-epiploic lymph glands** *(nodi lymphatici gastrici dextri)* in the region of the greater curvature, and from the **pyloric lymph glands** *(nodi lymphatici pylorici)*, along the course of the right gastro-epiploic artery and vein (*arteria* et *vena gastroepiploicae dextrae*) also to the coeliac lymph glands.

Anastomoses form between the intra-organic lymph plexuses of the stomach and those of the oesophagus.

THE LYMPH VESSELS OF THE SPLEEN

These are divided into superficial and deep. They gather at the hilum of the spleen (Fig. 708) and enter the **pancreaticosplenic lymph glands** *(nodi lymphatici pancreaticolienales)*. The efferent vessels of the glands run alongside the splenic artery to the coeliac lymph glands.

THE LYMPH VESSELS OF THE PANCREAS

The lymph vessels leave the pancreas along its whole length.

Efferent lymph vessels from the head of the pancreas enter mainly the anterior and posterior groups of the pancreaticosplenic lymph glands situated on the anterior and posterior surfaces of the head; efferents from the body of the gland enter the group of superior and inferior pancreaticosplenic lymph glands lying along the splenic artery and the lower border of the pancreas; efferents from the tail of the pancreas drain into the pancreaticosplenic lymph glands situated at the hilum of the spleen.

Besides, some lymph vessels of the pancreas run along the course of the blood vessels to the lymph glands of the adjacent organs (the left gastric, hepatic, and colic lymph glands and the glands of the mesentery). The efferent vessels of the regional glands of the pancreas stretch to the coeliac lymph glands *(nodi lymphatici celiaci)*.

A

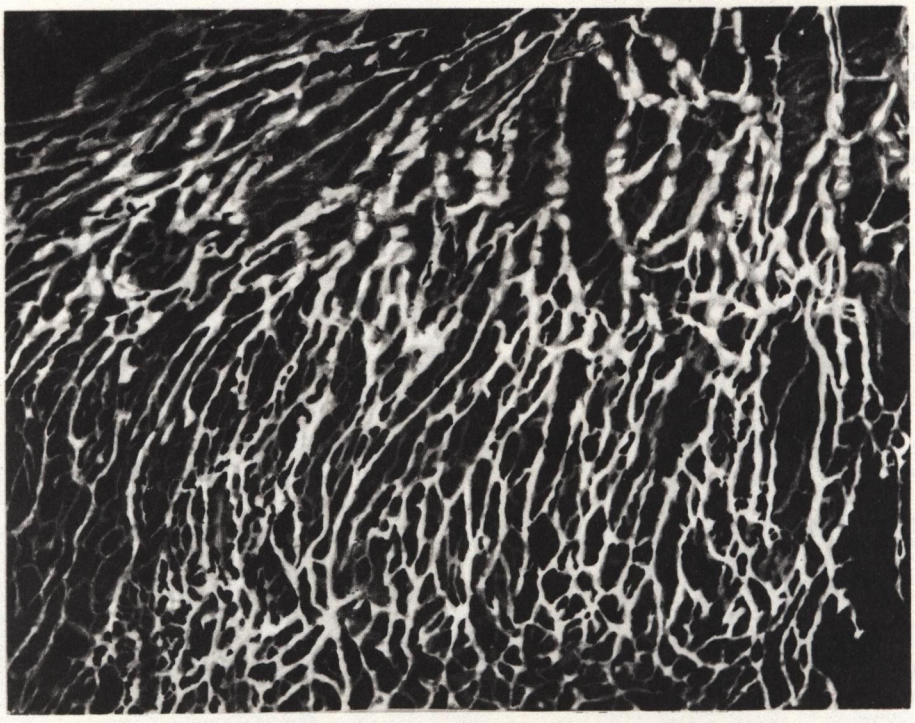

B

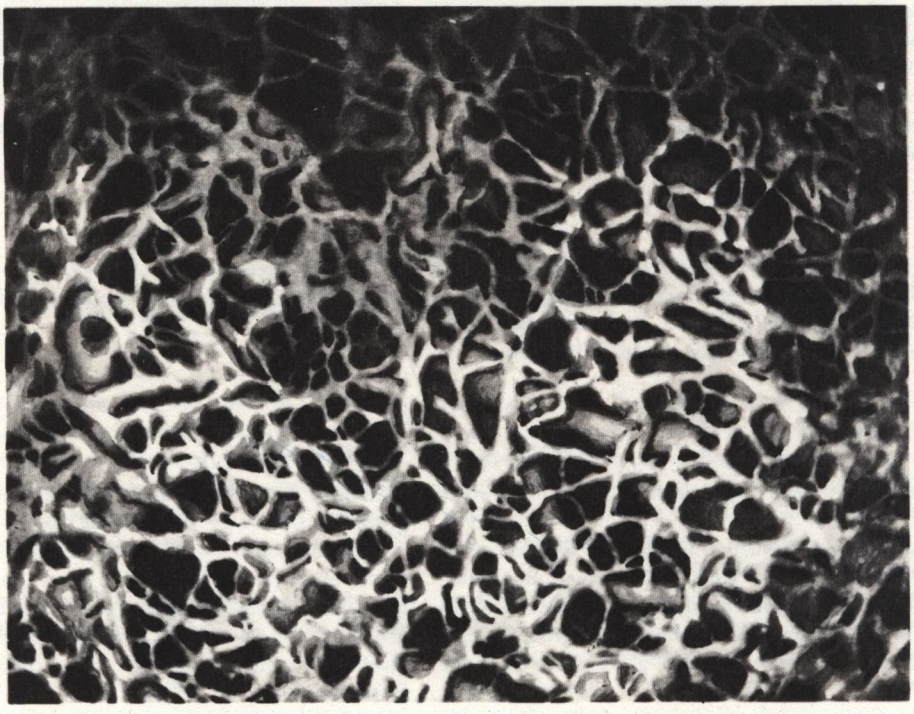

709. ***Lymphatic networks*** (specimen prepared by A. Sushko).

A—serous-subserous network and collectors near lesser curvature of the stomach (× 6); B—subglandular and submucous network in the region of the pylorus (× 30).

THE LYMPH VESSELS OF THE LIVER

The lymph vessels of the liver are divided into superficial and deep (Fig. 708).

The superficial lymph vessels are represented by a network of capillaries lying on the surface of the liver between the bundles of fibres forming its capsule. The efferent vessels of this network unite to form a plexus.

The efferents of the plexus run in pairs alongside the vessels of the capsule of the liver. Those from the lower surface of the liver stretch to the porta hepatis (to the place of union with the deep lymph vessels) and then to the posterior part of the upper surface of the liver to empty into the left gastric lymph glands and the lymph glands situated around the aorta and small branches of the portal vein which arise in the capsule and run deep into the liver.

Some of the efferent lymph vessels from the upper surface of the liver arch over its anterior border to drain into the vessels of the lower surface, whereas a greater number stretch to the base of the coronary and falciform ligaments and form plexuses, from which vessels extend along the ligaments, pierce the diaphragm, and empty into the glands situated on its upper surface in the cavity of the thorax.

The deep lymph vessels of the liver begin from a network of lymph capillaries lying around the lobules, in the interlobular connective tissue.

The efferents of the deep capillary network accompany the blood vessels and biliary ducts, form plexuses around them, and issue from the liver in the region of the porta and on the posterior part of the upper surface of the liver.

The vessels issuing from the porta hepatis unite with the superficial lymph vessels approaching them there and empty into the **hepatic lymph glands** *(nodi lymphatici hepatici)*. The efferent vessels of the hepatic glands run to the coeliac lymph glands *(nodi lymphatici celiaci)*. The lymph vessels running from the posterior part of the upper surface of the liver drain into the diaphragmatic lymph glands, from where lymph flows to the glands of the cavity of the thorax. The deep and superficial lymph vessels anastomose.

Thus, the **coeliac lymph glands** *(nodi lymphatici celiaci)* (Fig. 708) collect lymph from the stomach, the liver (part of it), spleen, the first part of the duodenum, and the pancreas. These glands and the vessels connecting them form the coeliac lymph plexus.

The efferent vessels of the coeliac plexus unite with the efferents of the lymph glands of the mesentery *(nodi lymphatici mesenterici)* to form the intestinal trunk *(truncus intestinalis)*.

THE LYMPH VESSELS AND GLANDS OF THE CAVITY OF THE THORAX

The lymph vessels and glands of the cavity of the thorax (Figs 699, 710, 712) are divided into two groups: the lymph vessels and glands of the anterior mediastinum and those of the posterior mediastinum.

The following lymph glands are located in the anterior mediastinum.

1. The **diaphragmatic lymph glands** *(nodi lymphatici phrenici)* lie at the attachment of the diaphragm to the seventh rib and the xiphoid process and in front of the inferior vena cava.

2. The **internal mammary lymph glands** *(nodi lymphatici parasternales)* are situated along the course of the internal mammary artery *(arteria thoracica interna)*.

3. The **innominate lymph nodes** *(nodi lymphatici mediastinales anteriores)* lie on the anterior surface of the arch of the aorta and the innominate veins.

The following lymph glands lie in the posterior mediastinum.

1. The **intercostal lymph glands** *(nodi lymphatici intercostales)* lie on the heads of the ribs.

2. The **posterior mediastinal lymph glands** *(nodi lymphatici mediastinales posteriores)* follow the course of the thoracic descending aorta and the thoracic duct (the prevertebral group).

3. The **diaphragmatic lymph glands** *(nodi lymphatici phrenici)* lie on the diaphragm close to its crura and the aortic opening.

4. The **tracheal lymph glands** *(nodi lymphatici tracheales)* lie on the sides of the trachea and in front of it.

5. The **superior** and **inferior tracheobronchial lymph glands** (*nodi lymphatici tracheobronchiales superiores* et *inferiores*) are situated for the distance from the hilum of the lungs to the bifurcation of the trachea (the superior glands), and under the bifurcation between the right and left bronchi (the inferior glands).

6. The **bronchopulmonary lymph glands** *(nodi lymphatici bronchopulmonales)* lie in the region of the roots of the lungs, from the bronchi to the mediastinal surface of the lungs.

7. The **pulmonary lymph glands** *(nodi lymphatici pulmonales)* lie in the region of the hilum of the lungs and in the angles formed by the branching of the intrapulmonary bronchi and vessels.

THE LYMPH VESSELS OF THE DIAPHRAGM

The lymph vessels of the diaphragm comprise a network of lymph capillaries of the serous membranes (the peritoneum and pleura) and a network of lymph vessels of the subserous coat.

The efferent vessels of the abdominal surface of the diaphragm run mainly to the para-aortic lymph glands of the abdomen.

The efferent vessels of the thoracic surface pass from the ante-

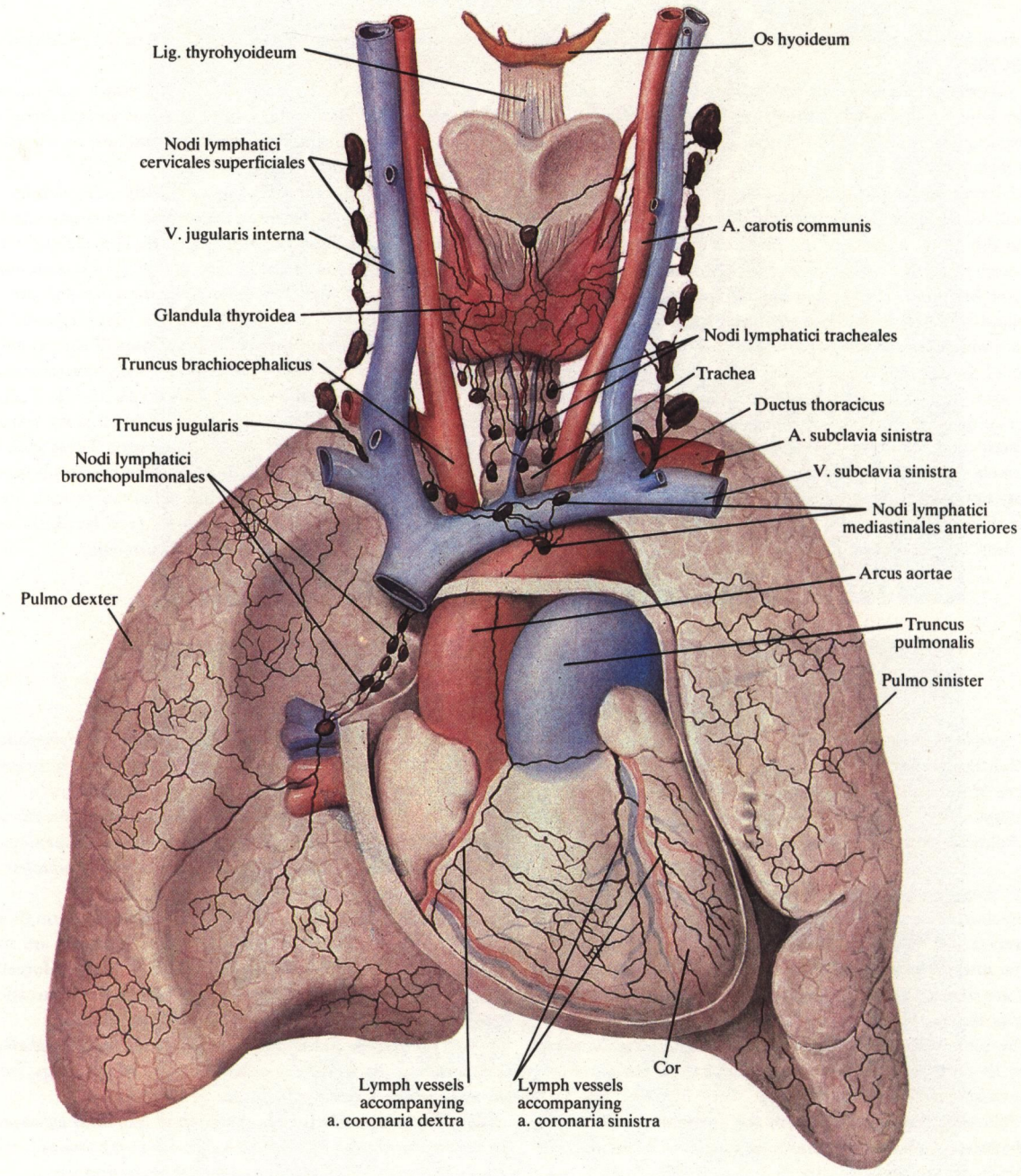

710. *Lymph vessels of heart, lungs, and thyroid gland;* anterior aspect (after G. M. Iosifov); 6-7-month-old infant.

711. *Lung of 8-month-old foetus* (specimen prepared by A. Sushko).
(Photograph, × 40.)

(Superficial lymph vessels of the costal surface of the lung.)

rior and middle parts of the diaphragm to the diaphragmatic lymph glands *(nodi lymphatici phrenici)* in the anterior mediastinum; vessels from the posterior part of the diaphragm drain by two routes—some penetrate into the cavity of the abdomen and pass to the para-aortic lymph glands, others run to the diaphragmatic lymph glands in the posterior mediastinum.

The diaphragmatic lymph glands also receive lymph from the upper surface of the liver.

The efferent lymph vessels of the anterior diaphragmatic glands pass to the parasternal lymph glands *(nodi lymphatici parasternales)*, those from the posterior diaphragmatic glands empty into the mediastinal trunk *(truncus bronchomediastinalis)*.

THE LYMPH VESSELS OF THE THORACIC WALLS

Anterior and posterior intercostal lymph vessels are distinguished in the thorax. They collect lymph from the muscles and bones of the thorax and from the superficial and deep lymphatic plexuses of the costal pleura.

The anterior intercostal lymph vessels pass to the parasternal lymph glands *(nodi lymphatici parasternales)* located alongside the internal thoracic blood vessels and receive the efferents of the anterior diaphragmatic, thoracic, and mediastinal lymph glands.

The efferent lymph vessels empty into the thoracic duct on the left side and into the right lymphatic duct on the right side.

The posterior intercostal lymph vessels pass backwards in the intercostal spaces, receive the efferent lymph vessels of the back, and empty into the intercostal lymph glands *(nodi lymphatici intercostales)*.

The efferent vessels of these glands empty by means of several branches into the beginning of the thoracic duct within the boundaries of the cisterna chyli. Some of the vessels enter the posterior mediastinal lymph glands *(nodi lymphatici mediastinales posteriores)* whose efferents also empty into the thoracic duct.

THE LYMPH VESSELS OF THE LUNGS

The lymph vessels of the lungs are grouped into superficial and deep (Figs 710–712).

The superficial lymph vessels are represented by a lymphatic capillary network (narrow- and wide-looped) and efferent vessels. The capillary network is embedded in the pulmonary pleura. Some of the efferent vessels pass deep into the lungs to unite with the deep vessels, others run to the lymph glands situated at the hilum of the lungs.

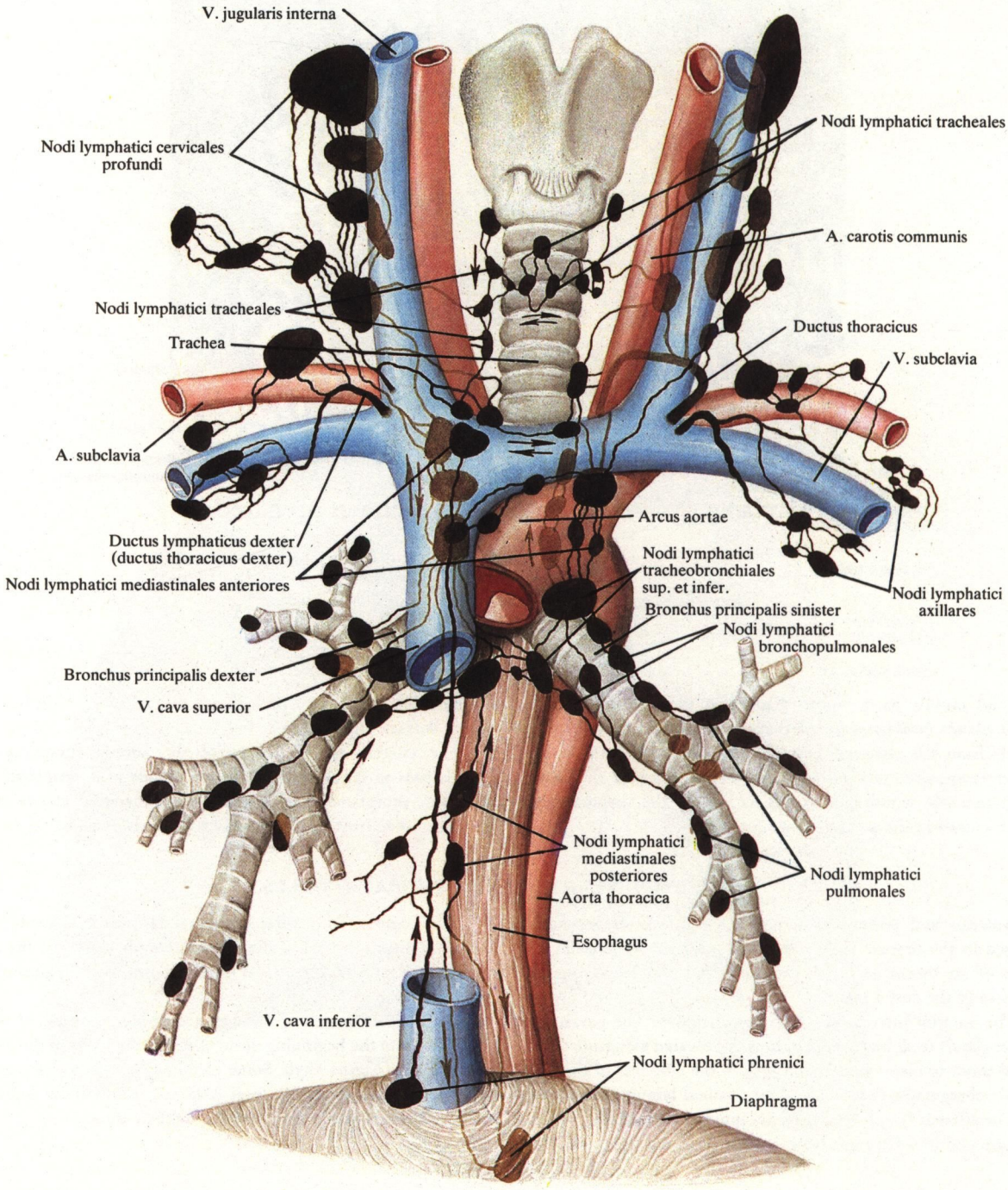

712. ***Lymph glands of neck and mediastinum*** (represented schematically) (after D. A. Zhdanov).

(Connections of glands and efferent lymph vessels.)

The deep lymph vessels form networks of lymph capillaries in the connective-tissue septa of the lungs and in the submucous coat of the bronchi.

The efferent lymph vessels of these networks pass along the connective-tissue septa and the outer coats (adventitia) of the blood vessels and bronchi. Peri-adventitial lymphatic plexuses form around the blood vessels, and peribronchial around the bronchi. Their efferent vessels come out through the hilum of the lungs and enter the pulmonary lymph glands. The efferent vessels of these glands carry lymph to the **bronchopulmonary lymph glands** *(nodi lymphatici bronchopulmonales)* situated along the course of the large bronchi, and into the **superior** and **inferior tracheobronchial glands** (*nodi lymphatici tracheobronchiales superiores* et *inferiores*), and then into the **tracheal lymph glands** *(nodi lymphatici tracheales)*.

The tracheal lymph glands receive lymph also from the posterior mediastinal lymph glands *(nodi lymphatici mediastinales posteriores)* and from a series of lymph vessels of the oesophagus.

The efferent vessels of the tracheal lymph glands form the **mediastinal trunk** *(truncus bronchomediastinalis)* which empties into the thoracic duct on the left and into the right lymphatic duct on the right.

THE LYMPH VESSELS OF THE OESOPHAGUS

The lymph vessels of the oesophagus (Fig. 712) are formed by the network of lymph capillaries in the mucous and muscular coats and from the submucous lymphatic plexus. The efferent lymph vessels from the upper third of the oesophagus run to the lymph glands of the trachea, the glands situated on the internal jugular vein, and the glands of the posterior mediastinum; from the middle third of the oesophagus efferents pass to the glands of the posterior mediastinum; the lower third of the oesophagus is drained by the left gastric lymph glands.

THE LYMPH VESSELS OF THE HEART

The lymph vessels of the heart are grouped into superficial and deep (Fig. 710).

The deep vessels form a lymphatic capillary network deep in the myocardium. They receive the lymph vessels of the endocardium.

The superficial lymph vessels lie under the epicardium and form there a superficial and a deep network in the ventricles and only one network of lymph capillaries in the atria.

The lymph from these lymphatic networks flows into the plexus of efferent vessels of the ventricles and atria.

The efferent vessels of these plexuses unite corresponding to the branching of the coronary vessels. The large efferent vessels pass in the anterior and inferior interventricular and the atrioventricular grooves of the heart, along the course of the left and right coronary arteries and their branches. The lymph vessels accompanying the left coronary artery unite on the posterior surface of the pulmonary trunk to form a single vessel which empties either into the glands lying at the bifurcation of the trachea or into those situated along the course of the bronchi.

The lymph vessels running in attendance to the right coronary artery unite to form a single vessel, stretch upwards on the anterior wall of the ascending aorta, and discharge into glands situated close to the ligamentum arteriosum. Lymph from these glands flows into the innominate lymph glands *(nodi lymphatici mediastinales anteriores)*.

The **lymph vessels of the thymus** form two efferent lymph vessels which pass to the innominate lymph glands.

THE LYMPH VESSELS AND GLANDS OF THE HEAD AND NECK

The lymph vessels of the head and neck unite to form the **right** and **left jugular trunks** (*trunci jugulares dexter* et *sinister*). The right jugular trunk empties into the right lymphatic duct, the left jugular trunk into the thoracic duct.

The following main groups of lymph glands are distinguished in the head and neck.

1. The **occipital lymph glands** *(nodi lymphatici occipitales)* are embedded in the subcutaneous fat at the level of the superior nuchal line.

2. The **mastoid lymph glands** *(nodi lymphatici retroauriculares)* are situated behind the auricle of the ear.

3. The **submandibular lymph glands** *(nodi lymphatici submandibulares)* lie in the submaxillary triangle *(trigonum submandibulare)* (some are situated in the salivary submandibular gland).

4. The **submental lymph glands** *(nodi lymphatici submentales)* are situated on the anterior surface of the mylohyoid muscles above the body of the hyoid bone.

5. The **mandibular lymph glands** *(nodi lymphatici mandibulares)*.

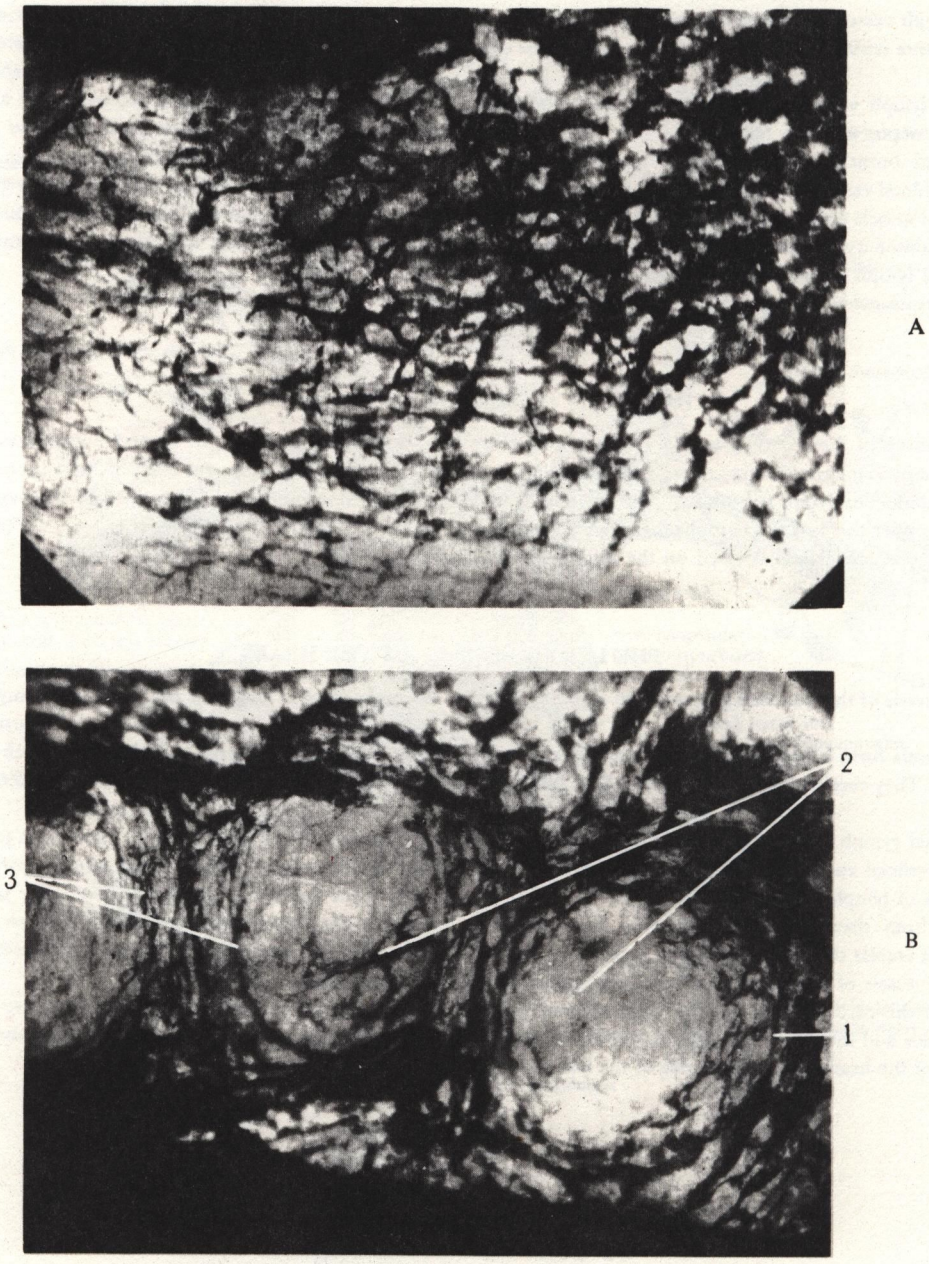

713. *Lymph vessels of tongue* (specimen prepared by Ya. Sinelnikov).
(Photomicrograph.)

A—lymph vessels forming networks in the intrinsic muscles of the tongue, anterior third;
B—lymph vessels of vallate papillae of the tongue
1, 3—vessels of ridges; 2—vessels of papillae.

6. The **parotid lymph glands, superficial** and **deep** (*nodi lymphatici parotidei superficiales* et *profundi*).

7. The **buccal lymph glands** *(nodi lymphatici buccales)*.

8. The **lingual lymph glands** *(nodi lymphatici linguales)* are situated to both sides of the root of the tongue.

9. The **superficial cervical lymph glands** *(nodi lymphatici cervicales superficiales)* stretch along the course of the external jugular vein and behind the sternocleidomastoid muscle.

10. The **deep cervical lymph glands** *(nodi lymphatici cervicales profundi)* are divided into the **jugulodigastric lymph glands** *(nodi lymphatici jugulodigastrici)* situated along the course of the large blood vessels from the base of the skull to the bifurcation of the common carotid artery, and the **jugulo-omohyoid lymph glands** *(nodi lymphatici juguloomohyoidei)* lying below and behind the clavicle.

11. The **retropharyngeal lymph glands** *(nodi lymphatici retropharyngei)* lie on the lateral walls and slightly behind the pharynx.

THE LYMPH VESSELS OF THE HEAD

The superficial lymph vessels of the head (Fig. 714) begin from the lymphatic networks of the skin and are classified into two groups: anterior and posterior.

The large lymph vessels follow the course of the blood vessels.

The posterior group of superficial lymph vessels of the head collects lymph from the occipital region, the posterior half of the parietal and temporal region, the auricle of the ear, the external auditory meatus, and from the tympanic membrane.

The lymph vessels of the occipital region enter the occipital lymph glands *(nodi lymphatici occipitales)* (two or three in number).

The lymph vessels of the parietal and temporal regions and those of the ear auricle run to the mastoid lymph glands *(nodi lymphatici retroauriculares)* (three or four in number).

The lymph vessels from the tympanic membrane, the external auditory meatus, and from part of the auricle pass to the superficial and deep parotid lymph glands (*nodi lymphatici parotidei superficiales* et *profundi*).

Most of the efferent vessels of the occipital, mastoid, and parotid glands empty into the superficial cervical lymph glands *(nodi lymphatici cervicales superficiales)*; some vessels pass to the deep cervical lymph glands *(nodi lymphatici cervicales profundi)*.

The anterior group of the superficial lymph vessels of the head begins in the lymphatic networks of the skin of the forehead, lateral parts of the upper and lower eyelids, anterior parts of the parietal and temporal regions, and the anterior surface of the auricle.

The lymph vessels of these regions run to the parotid lymph glands *(nodi lymphatici parotidei superficiales)* situated in front of the auricle, at the upper border of the parotid gland.

The efferent vessels of these lymph glands pass into the parotid gland and enter its deep lymph glands *(nodi lymphatici parotidei profundi)* whose efferents drain into the deep cervical lymph glands *(nodi lymphatici cervicales profundi)* at the angle of the mandible.

The lymph vessels running from the cutaneous networks of the lateral parts of the upper and lower eyelids, glabella, nose, cheeks, and upper and lower lips, as well as the deep vessels from the muscles, bones, mucous membrane of the vestibules of the mouth and nose, and the conjunctiva run along the course of the blood vessels of the face to the submaxillary triangle and enter there the **submandibular lymph glands** *(nodi lymphatici submandibulares)*, the number of which ranges from six to ten. Some of these vessels are interrupted in the **buccal lymph glands** *(nodi lymphatici buccales)* situated on the lateral surface of the buccinator muscle.

Lymph vessels from the lower lip and chin run to the **submental lymph glands** *(nodi lymphatici submentales)* which are situated above the body of the hyoid bone; they also drain the lymph vessels of the tip of the tongue.

The deep lymph vessels from the hard and soft palate, nasopharynx, cavity of the nose, and the pterygopalatine and infratemporal fossae stretch to the deep lymph glands of the face and the parotid lymph glands.

The **lymph vessels of the tongue** (Fig. 713) are grouped into the superficial vessels beginning from the network of the mucous membrane, and the deep vessels accompanying the blood vessels.

Both groups enter the **lingual lymph glands** *(nodi lymphatici linguales)*.

The efferent vessels of the tongue run to the deep cervical, the submandibular, and the submental lymph glands.

THE LYMPH VESSELS OF THE ORGAN OF SIGHT

The lymph vessels from the upper and lower eyelids, conjunctiva, and orbit run to the corresponding regional glands (see above).

The eyeball is devoid of lymph vessels but contains lymph spaces. These are the zonular spaces *(spatia zonularia)* between the radial fibres of the suspensory ligament of the lens, the anterior and posterior chambers of the eye, and the slit-like spaces between the coats. The lymph from the anterior and posterior chambers and the zonular spaces flows through the spaces of the iridocorneal angle *(spatia anguli iridocornealis)* (which are microscopic lymph spaces between the fibres of the pectinate ligament) into the sinus venosus sclerae and then into the venous system (see Vol. III, *The Organ of Sight*).

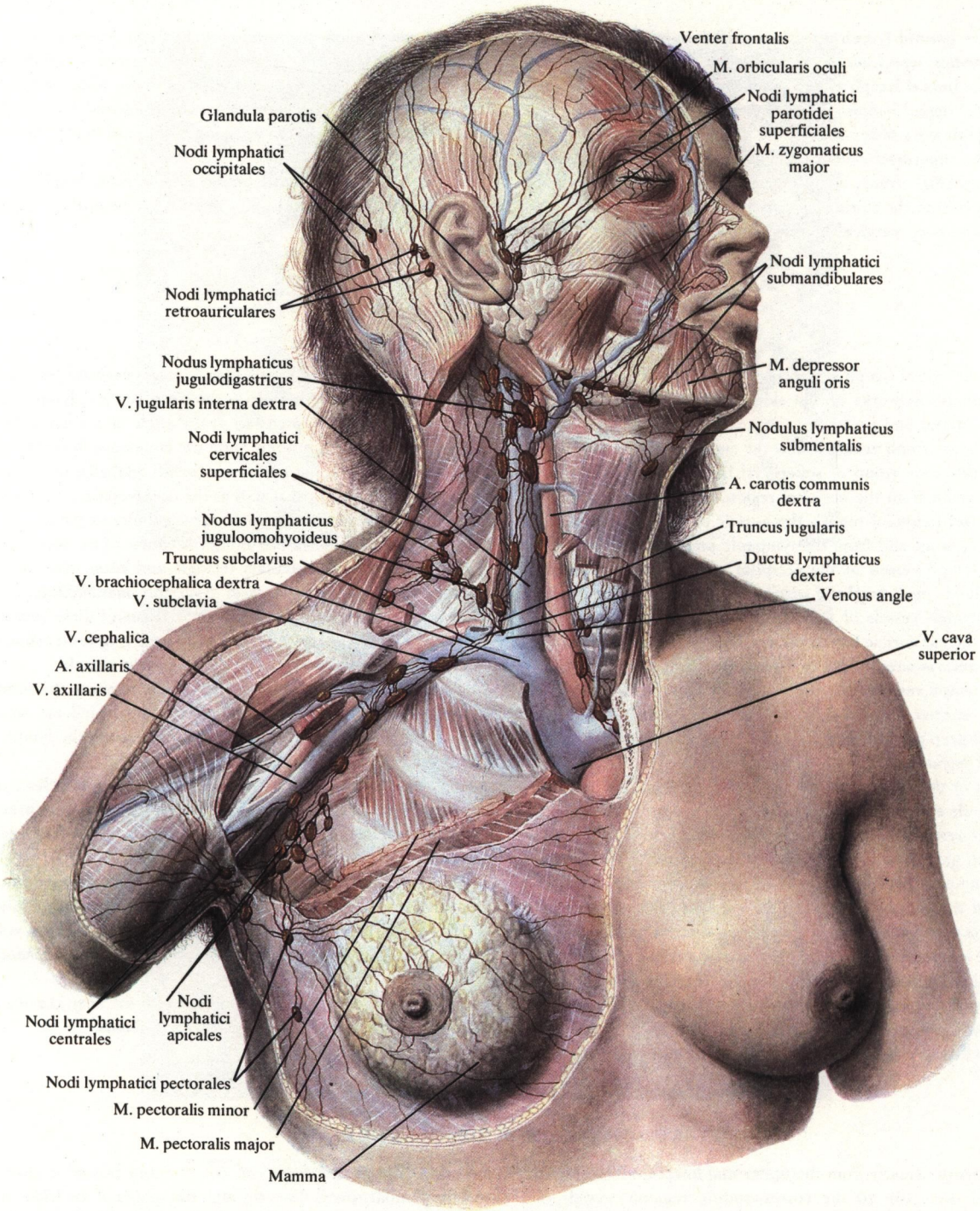

714. ***Lymph vessels and glands of head, neck, axilla, and mammary gland;*** anterior aspect.

(Part of the sternocleidomastoid muscle is removed, the deep lymph vessels and glands of the neck are seen.)

THE LYMPH VESSELS OF THE NECK

The superficial lymph vessels of the neck (Fig. 714) run to the external jugular vein, unite there, and enter the superficial cervical glands *(nodi lymphatici cervicales superficiales)*, up to four or five in number.

The deep cervical lymph vessels collect lymph from the organs situated in the neck (the pharynx, larynx, trachea and cervical oesophagus, thyroid gland, and the muscles of the neck), run to the neurovascular bundle of the neck, and enter the jugulodigastric and the deep cervical lymph glands (*nodi lymphatici jugulodigastrici* et *nodi lymphatici cervicales profundi*).

The lymph vessels of the right and left lobes of the thyroid empty into the jugulodigastric glands; the lymph vessels of the isthmus of the thyroid are interrupted in the prelaryngeal lymph glands (two or three glands situated above the upper border of the isthmus) and in the tracheal lymph glands situated below the isthmus on either side of the trachea.

These glands receive also some lymph vessels from the larynx.

The **retropharyngeal lymph glands** *(nodi lymphatici retropharyngei)* stretch on the posterolateral surface of the pharynx along the course of its lymph vessels.

The efferent vessels of the listed glands empty into the deep cervical lymph glands *(nodi lymphatici cervicales profundi)*. The last-named, together with the approaching lymph vessels, form the jugular plexus; their vessels run to the jugulo-omohyoid and deep cervical lymph glands (*nodi lymphatici juguloomohyoidei* et *cervicales profundi*) which collect all the lymph from the head and neck and stretch, 10 to 15 in number, on the anterior surface of the scalenus muscles from the bifurcation of the carotid artery to the clavicle. From them lymph flows into the right lymphatic duct on the right, and into the thoracic duct on the left.

All the mentioned glands also drain the lymph vessels of the lower part of the pharynx, the cervical oesophagus, and the trachea, respectively.

THE LYMPH VESSELS AND GLANDS OF THE UPPER LIMB

The following lymph glands are distinguished in the upper limb (Figs 715–717).

1. The **axillary lymph glands** *(nodi lymphatici axillares)*, 15 to 20 in number, lie in the axillary fossa. They are the regional glands of the upper limb and the shoulder girdle.

Some of the axillary glands lie superficially in the subcutaneous fat, the others are lodged deep in the axillary fossa, in the circumference of the blood vessels. According to the position, the following groups are distinguished: apical lymph glands *(nodi lymphatici apicales)*, central lymph glands *(nodi lymphatici centrales)*, lateral lymph glands *(nodi lymphatici laterales)*, and pectoral lymph glands *(nodi lymphatici pectorales)*.

According to the topography and connections with the lymph vessels of definite regions, the lymph glands of the upper limb are

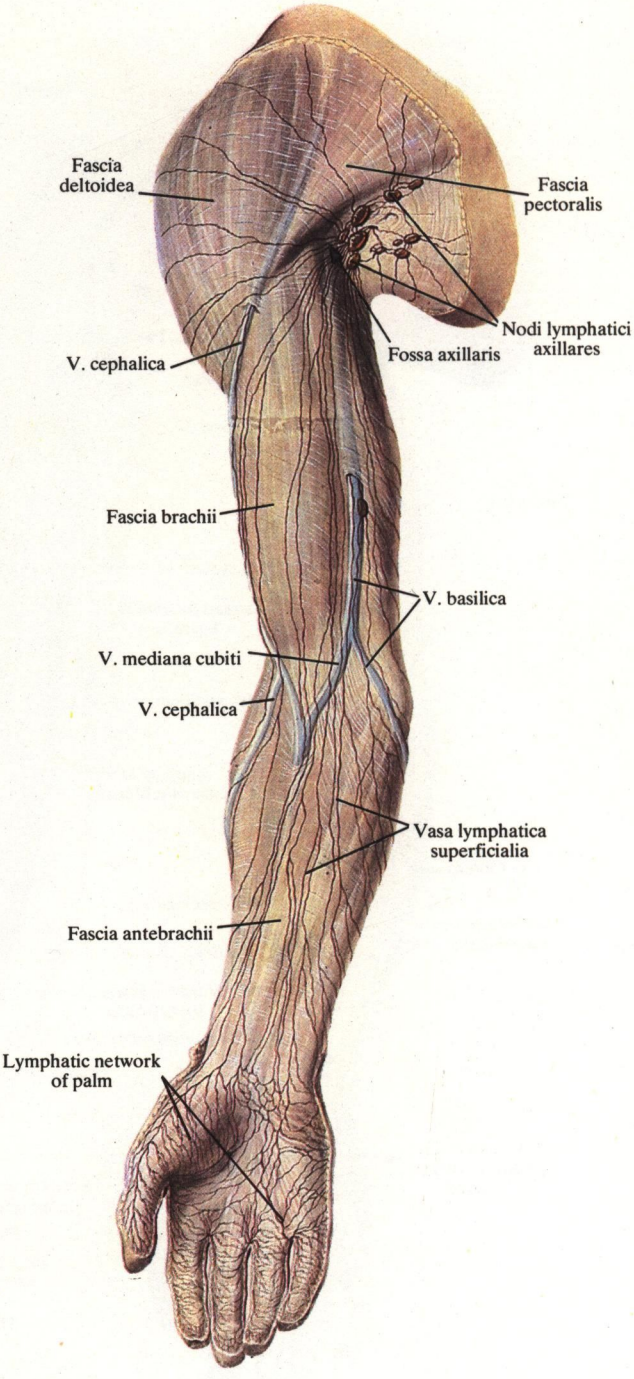

715. *Superficial lymph vessels of upper limb;* medial aspect (1/4).

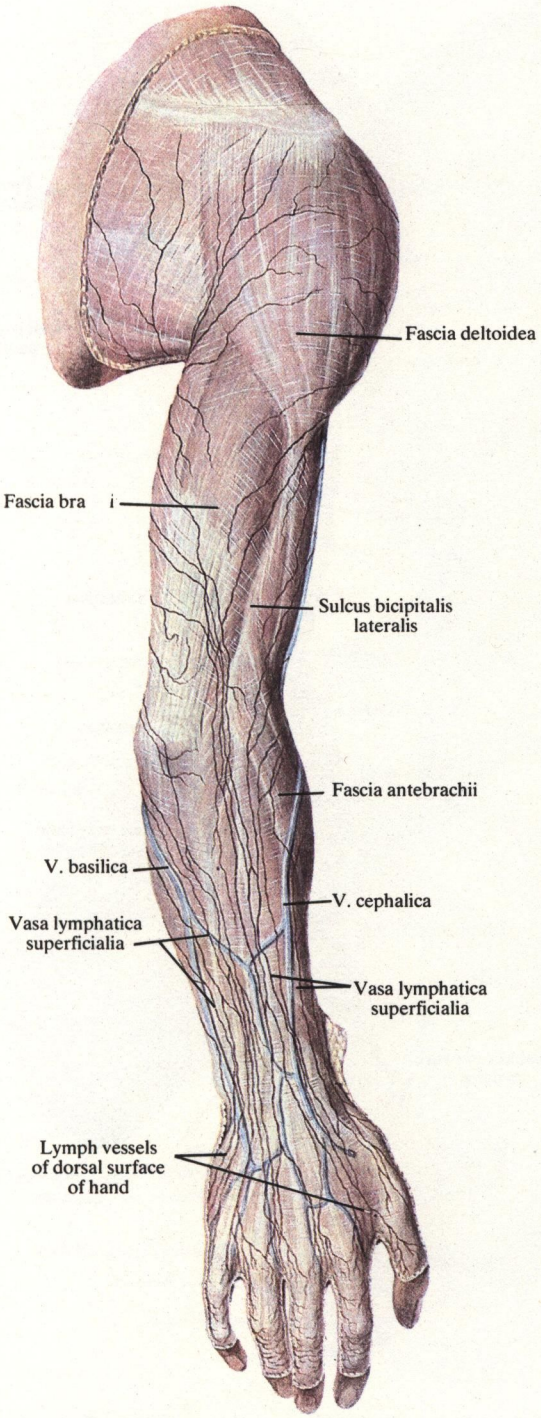

716. *Superficial lymph vessels of upper limb;* posterior aspect ($^1/_4$).

also divided into the anterior, inferior, and lateral groups.

The anterior group *(nodi lymphatici pectorales)* are situated on the outer surface of the serratus anterior muscle along the course of the lateral thoracic artery and receive lymph from the superficial vessels of the upper part of the anterior abdominal wall, the anterolateral parts of the thorax, and the mammary gland.

The inferior group (*nodi lymphatici centrales* et *scapulares*) lie in the posterior part of the axillary fossa. This group receives lymph from the upper arm and the posterior surface of the thorax.

The lateral group *(nodi lymphatici laterales)* is on the lateral wall of the axillary fossa and drains the lymph vessels of the upper limb.

2. The lymph glands of the upper arm stretch along the course of the brachial artery.

3. The **supratrochlear lymph glands** *(nodi lymphatici cubitales)* are mainly situated in the deep parts of the cubital fossa. Some (one or three) lie superficially above the medial epicondyle of the humerus.

4. The lymph glands of the forearm, one or two in number, lie in the upper third of the forearm along the course of the ulnar artery.

The lymph vessels of the upper limb are divided into superficial and deep vessels.

THE SUPERFICIAL LYMPH VESSELS

The superficial lymph vessels of the upper limb (Figs 715, 716) run in the superficial layers of the subcutaneous fat. They begin from the lymphatic networks on the back and palm of the hand and form two groups of large lymph vessels: a medial group stretching along the course of the basilic vein *(vena basilica)* and a lateral group running along the course of the cephalic vein *(vena cephalica)*. The large vessels, eight to ten in number, receive small lymph vessels from the adjacent regions along their course.

The medial group of the superficial lymph vessels of the upper limb (Fig. 715) run alongside the basilic vein to the cubital fossa. One or two of the vessels enter the **cubital lymph glands** *(nodi lymphatici cubitales)* whose efferents pass together with the vein under the brachial fascia to the deep lymph vessels of the upper arm. The rest of the vessels of this group stretch in the subcutaneous fat on the medial surface of the upper arm to the axillary lymph glands *(nodi lymphatici axillares)*.

The lateral group of the superficial lymph vessels of the upper limb run alongside the cephalic vein to the distal third of the upper arm, penetrates deep into the axillary fossa together with the vein and also enters the axillary lymph glands.

THE DEEP LYMPH VESSELS

The deep lymph vessels of the upper arm (Fig. 717) collect lymph from the muscles, bones, and joints.

The lymph vessels of the fingers pass on the sides along the course of the arteries. On the hand they anastomose to form the

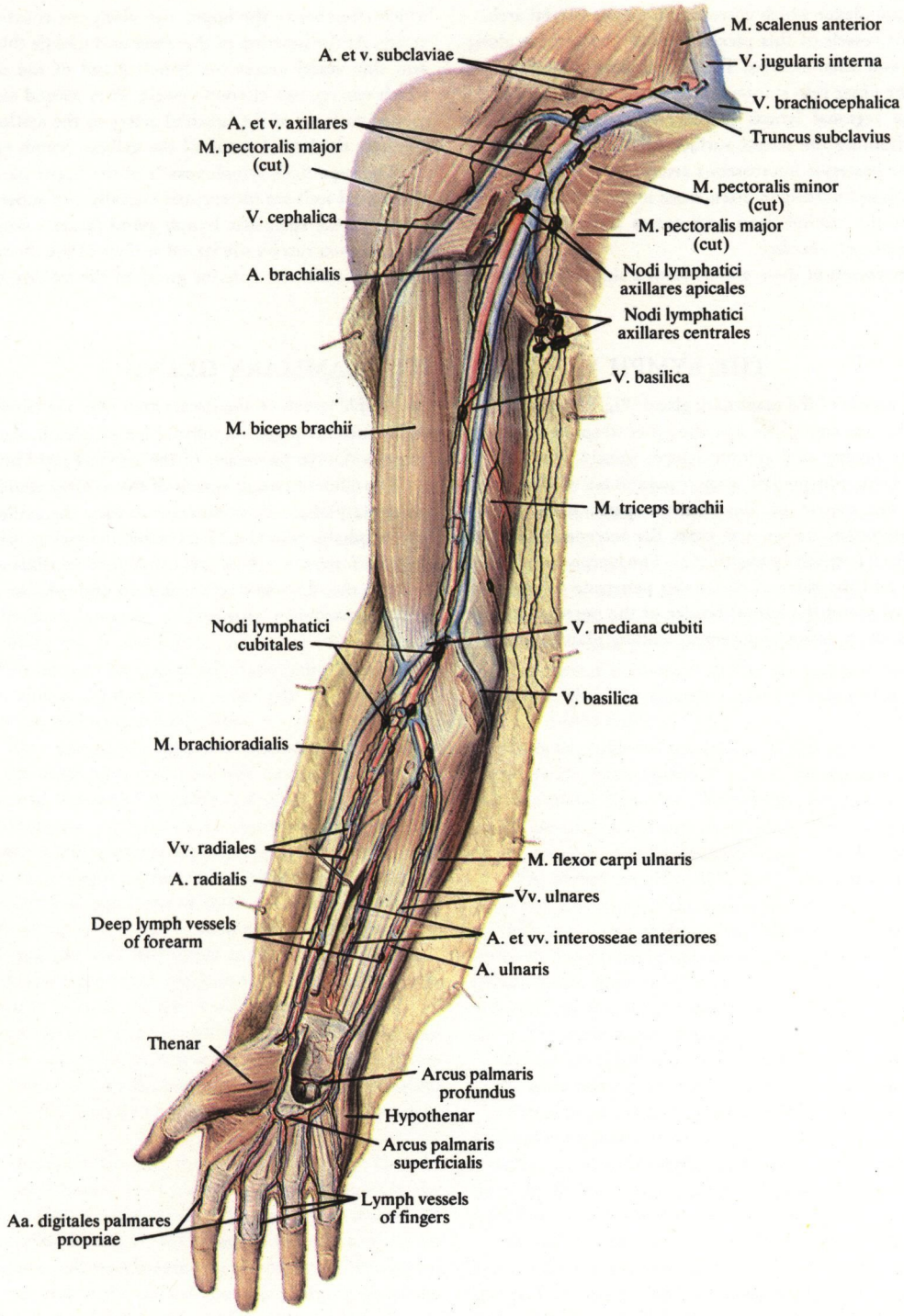

717. ***Deep lymph vessels of upper limb;*** medial aspect ($^1/_4$).

palmar lymphatic plexus which corresponds to the arterial arch.

The efferent vessels of this plexus pass to the forearm alongside the radial and ulnar arteries. The lymph vessel running along the course of the ulnar vein is interrupted in the upper third of the forearm in the regional lymph glands, which also receive the lymph vessel draining the dorsal surface of the forearm and accompanying the posterior interosseous artery.

The lymph vessel passing in attendance to the radial and ulnar arteries reaches the cubital fossa and enters the cubital lymph glands *(nodi lymphatici cubitales)*.

The efferent vessels of these glands form a single lymph vessel which stretches to the upper arm along the course of the brachial artery. At the junction of the lower and middle thirds of the upper arm this vessel enters the lymph gland of the upper arm from which emerge two efferent vessels. They ascend on the lateral and medial surfaces of the brachial artery to the axillary fossa and enter there the lateral group of the axillary lymph glands.

The superficial lymph vessels of the upper part of the anterior abdominal wall are interrupted laterally and superiorly of the umbilicus in the **epigastric lymph gland** *(nodulus lymphaticus epigastricus)* and then run on the lateral surface of the thorax to the axillary fossa and enter the anterior group of the axillary lymph glands.

THE LYMPH VESSELS OF THE MAMMARY GLAND

The lymph vessels of the mammary gland (Fig. 714) are formed by two networks, one superficial and the other deep, and are connected with the nearest and remote lymph glands. The efferent lymph vessels from the medial areas (quadrants) of the breast stretch along the course of the anterior perforating arteries through the intercostal spaces and enter the **internal mammary lymph glands** *(nodi lymphatici parasternales)*. The lymph vessels from the upper area and the sides of the breast penetrate the pectoral muscles or curve round the lateral border of the pectoralis major muscle to enter the anterior and central axillary glands. Some of the lymph vessels of the breast arch over the clavicle in front and empty into the jugulo-omohyoid lymph glands. Anastomoses form between the lymph vessels of the left and right breasts.

The efferent lymph vessels of the axillary glands run alongside the axillary and subclavian veins to form the axillary and subclavian lymphatic plexuses. The vessels emerging from the plexuses unite to form the **subclavian trunk** *(truncus subclavius)* which empties into the thoracic duct on the left and into the right lymphatic duct on the right.

THE SPLEEN

The spleen *(lien)* (Figs 718–720) is an organ of the blood vascular and lymphatic systems. It is situated in the left epigastrium between the diaphragm and the stomach. It is shaped like a coffee bean; one of its surfaces is convex and the other concave. The spleen measures 12 cm in length, 7–8 cm in breadth, 3–4 cm in thickness, and weighs 150 to 200 g. The size and weight of the spleen are individual, however, and greatly variable physiologically. It is purple in colour and soft in consistency. On section it consists of a white and red substance called the pulp. It lies so that its long axis is almost parallel to the lower ribs and is directed from top to bottom and from back to front.

The spleen has a convex **diaphragmatic surface** *(facies diaphragmatica)* facing the diaphragm and a slightly concave **visceral surface** *(facies visceralis)* facing the stomach and other organs.

The two surfaces are separated by an upper and lower borders. The blunt **lower border** *(margo inferior)* faces backwards and downwards, the sharp **upper border** *(margo superior)* is directed forwards and upwards and bears two or three notches. Both borders meet at the ends of the spleen; one is the **medial end** *(extremitas posterior)* directed upwards and backwards to the vertebral column, and the other is the **lateral end** *(extremitas anterior)* facing downwards and forwards towards the left costal arch.

The surface projection of the breadth of the spleen on the thorax is between the left ninth and eleventh ribs on the midaxillary line; the projection of the medial end does not reach the vertebral column by 4–5 cm; the lateral end is projected on the anterior axillary line.

The diaphragmatic surface of the spleen is smooth. The visceral surface bears impressions of several adjacent organs. On the midline of this surface, for two-thirds of its length, are several depressions forming the fissure for the **hilum of the spleen** *(hilus lienis)* where the nerve and vessels enter the parenchyma. The hilum leaves a small area free at the medial end and a larger area at the lateral end dividing the visceral surface of the spleen into a lateral and medial halves. The half situated laterally (superiorly) to the hilum is in relation with the stomach and is called the **gastric impression** *(facies gastrica)* (Fig. 719); it corresponds to an area on the posterior surface of the body of the stomach, adjoining the greater curvature at the fundus. The medial half of the visceral surface of the spleen is related to the left suprarenal gland and the left kidney and is called the **renal impression** *(facies renalis)*.

The lateral end of the medial half of the spleen, at the hilum, is related to the end of the tail of the pancreas; a still lower area of the lateral end is in relation with the left (splenic) flexure of the colon and is called the **colic impression** *(facies colica)*.

The spleen is invested in the visceral peritoneum, except for the hilum where the splenic artery and vein (*arteria* et *vena lienales*) and the nerves enter.

From the hilum of the spleen stretch two peritoneal ligaments; these are the gastrosplenic ligament *(ligamentum gastrolienale)* and the lienorenal ligament (*ligamentum phrenicolienale* s. *lienorenale*) which are continuous with each other. They comprise the left part of the dorsal mesogastrium into whose side the spleen is 'inserted' (see *The Peritoneum*, Figs 476, 479). The tail of the pancreas approaches the hilum of the spleen in the gastrosplenic ligament.

The lateral end of the spleen, which is directed downwards and forwards, lies on the left phrenicocolic ligament connecting the left flexure of the colon with the parietal peritoneum of the diaphragm and binding the **lienal recess** *(recessus lienalis)* of the lesser sac of the peritoneum *(bursa omentalis)*.

Small **accessory spleens** *(lien accessorius)* are often encountered in the gastrosplenic ligament (Fig. 719, on the colic impression).

The structure of the spleen (Fig. 720). The spleen is enclosed in a **serous coat** *(tunica serosa)* and a connective-tissue **fibrous coat** *(tunica fibrosa)*. The **trabeculae of the spleen** *(trabeculae lienis)* extend from the fibrous coat deep into the organ and either become connected with each other or terminate freely.

The fibrous capsule and the trabeculae contain smooth muscle fibres. The trabeculae form the connective-tissue framework of the spleen. The spaces between them are filled by the **splenic pulp** *(pulpa lienis)* composed of fine reticular tissue, whose lobules are filled with various types of blood cells, and of a thick network of blood vessels.

The **lymphatic nodules of the spleen** *(folliculi lymphatici lienales)*

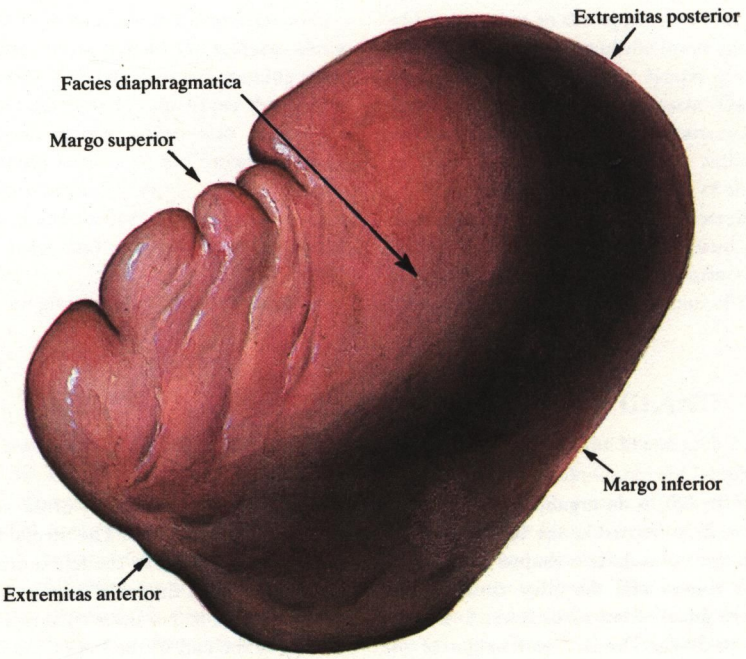

718. *Spleen (lien);* superior aspect ($^3/_4$).

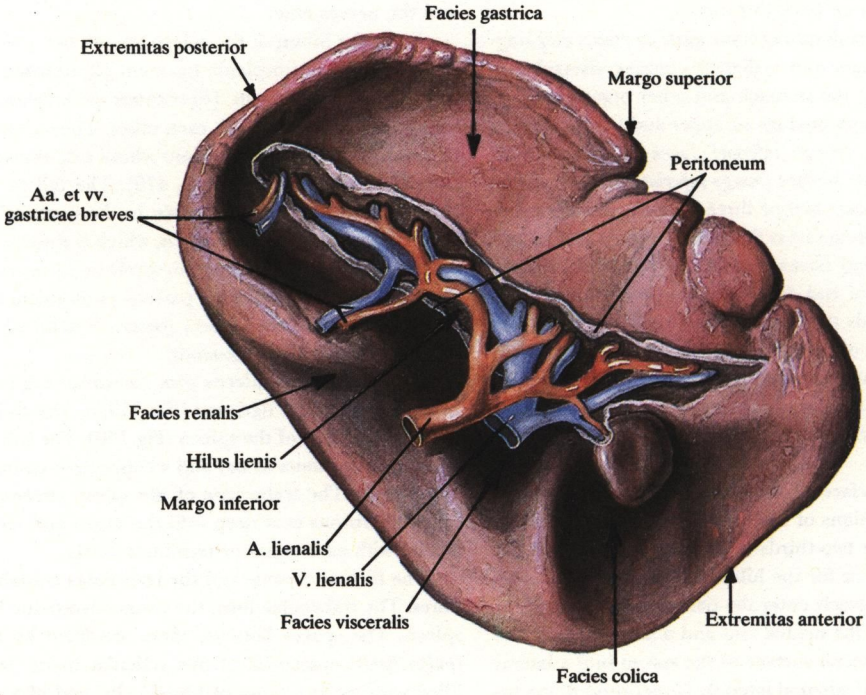

719. *Spleen (lien);* anterior aspect ($^4/_5$).

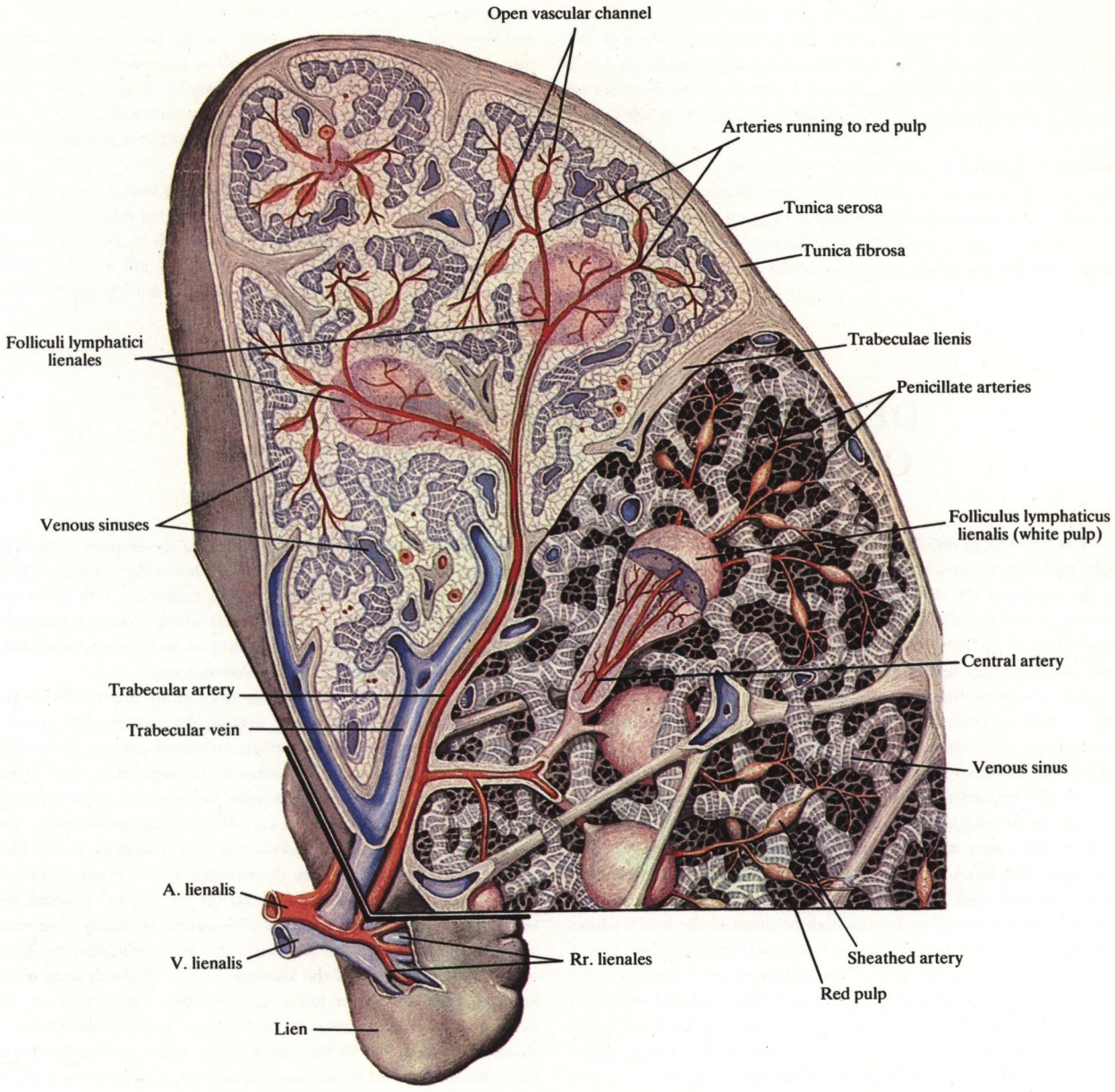

720. ***Structure of spleen*** (schematical representation).
(Top—section; bottom—reconstruction.)

(Fig. 720) are formed along the course of the artery in the organ.

The arteries of the spleen are continuous with dilated veins from which the red blood cells enter the **splenic sinuses** *(sinus lienis)*.

The lymphatic nodules make up the white pulp of the spleen; the spaces in the reticular tissue which are filled with red blood cells make up the red pulp.

Innervation: the splenic plexus *(plexus lienalis)* which is a periarterial plexus stretching along the course of the splenic artery.

Blood supply: the splenic artery *(arteria lienalis)*.

DEVELOPMENT AND AGE FEATURES OF THE BLOOD VASCULAR SYSTEM

The heart (Figs 483A, 483B; 608A) is laid down at first as two, right and left, tubes which develop from the mesenchyme and lie in the region of the foregut. In the process of development these two tubes fuse to form a single tube with a double-layer wall. The inner layer of the tube is gradually reorganized into the endocardium, and the outer layer into the myocardium and epicardium. As it grows, the tube changes from elongated to S-shaped. Later this curved tube undergoes very complicated changes in position, size, outer shape, and structure of the cavity. Septa appear in its cavity and divide the heart into four chambers. In the chambers thickenings of the endocardium form atrioventricular valves and cusps. During its development, the heart descends gradually from the neck to the cavity of the thorax in which it changes its position with age. The heart of a newborn occupies a transverse position and is pressed back by the enlarged thymus. In addition, the enlarged liver is responsible for the high position of the heart, whose apex is projected in the left fourth intercostal space; by the age of 5 years the apex is at the level of the fifth intercostal space, and by the age of 10 it is almost at the adult level. The atria and ventricles develop unevenly. In the newborn and in early infancy the atria grow more intensively than the ventricles, but in the second year of life they grow in equal measure. From the age of 10 the ventricles, in contrast, grow quicker than the atria, the left ventricle developing more intensively. From the end of the first year of life the heart begins to acquire an oblique position. The heart of a newborn weighs 24 g on the average; by the age of 8 months the weight of the heart doubles, by the age of 2–3 years it triples, and by the age of 5 years it increases fourfold. The growth of the heart is intensified during puberty.

The blood vessels and the formed elements (the entire blood vascular system) develop from the mesoblast, the mesenchymal cells. The vessels are laid down in two places: in the blood islands outside the body of the embryo and inside the embryo; both systems of vessels unite on the third week of development but later the former undergo reduction. The vessels develop simultaneously with the heart. The mesenchymal cells transform into the endothelium (the inner layer of each vessel) which later is surrounded by another two layers—a muscular and an outer connective-tissue layer; both also develop from the mesenchyme.

A newborn has the same vessels as an adult. Some differ in position, relation to the adjacent organs, the calibre, the peculiar structure of their wall, and the degree of development. The calibre of the pulmonary trunk, for instance, is larger than that of the aorta. The arch of the aorta lies more horizontally in the newborn than in an adult. The common carotid artery in the newborn does not run straight, like in an adult, but curves slightly to the back and laterally. Its division into the external and internal carotid arteries occurs at a much higher level (at the second cervical vertebra) than in an adult; with age it descends gradually. The renal arteries and veins of the newborn also run obliquely, as determined by the position of the kidneys; later, with the descent of the kidneys, they acquire a horizontal position. On comparing the veins and arteries as regards the features pointed out above, it should be noted that in the newborn the veins are less developed than the arteries but grow more intensively; they follow a straighter course and their valves are insufficiently developed.

The lymph vessels and glands evidently develop from the mesenchyme along the course of the large veins as lymph sacs; this occurs on the 6th-7th week of the intrauterine period and, apparently, later than the formation of the blood vessels. The lymph vessels, like the blood vessels, are lined with endothelium. At the end of the 3rd month lymph glands form from these sacs, first in the jugular and the ilioinguinal regions. The lymphatic system of the newborn has some features distinguishing it from that of the adult. This applies mainly to the number of the lymph glands. The number of regional lymph glands is greater in the newborn than in

the adult. This concerns the occipital, parotid, and prelaryngeal glands. The structure of the lymph gland itself in the newborn differs slightly from that in the adult: the germinal centres in the glands are poorly developed, and the sinuses are extremely variable in shape. The cisterna chyli is very poorly developed and the thoracic duct is straight. The walls of the lymph vessels are very thin.

The spleen is laid down at the end of the first month of the embryonic period, on the dorsal wall of the lesser peritoneal sac at the greater curvature of the stomach, as a small aggregation of mesenchymal cells. In the beginning of the 3rd month the aggregation starts separating from the wall of the sac and remains connected to only those vessels which will enter the future hilum of the organ. The spleen of the newborn lies so that its medial end is at the level of the eighth rib on the left, while the lateral end is at the level of the eleventh rib; in infants 6 months old the medial end is at the level of the ninth, and the lateral end at the level of the eleventh or twelfth rib.

The spleen of the newborn weighs 8 g on average, measures 5 cm in length, 3 cm in breadth, and 1 cm in thickness. By the age of 8 years it is 8 cm long, 5 cm broad, and 2 cm thick. The shape of the spleen is extremely variable: it can be long and thin or short and thick. The amount of blood contained in the spleen determines the variability of its shape.

SUBJECT INDEX

Index terminorum

A

Abdomen, cavity of 97
Agger nasi 117
Alveoli, of lungs 144
Ampulla, of vas deferens, 184
  diverticula of, 184
Angiology, 225
Anastomosis, 225
  arteriovenous 225
  intersystemic 228
  intrasystemic 228
Angle(s), of mouth 12
  venous, left and right 374
Annulus ovalis 237
Antrum, pyloric 51
Aorta 271
  abdominal 308
  ascending 271
  descending thoracic 307
Aperture(s), of nose 118
Appendices epiploicae 68
Appendices vesiculosae 200
Appendix, of epididymis 183
  of testis 183
  vermiform 68
    mesentery of 101
Arbor vitae 203
Arch, of aorta 271
  carpal, posterior 306
  dental, inferior 38
    superior 38
  jugular 355
  palatoglossal 17
  palatopharyngeal 17
  palmar, deep 304
    superfical 304
  palpebral, inferior 284
    superior 284
  plantar 340
  venous, palmar, deep 369
    superficial 369
    plantar 386
Area, bare 83, 95
  cribriform 171
  gastric 55
Areola, of breast 219
Arteriole(s) 225
Artery(ies) 225
  acromiothoracic 291
    branches of 291
  angular 278
  arciform 172
  arcuate 346
  auditory, internal 288
  auricular, deep 280
    posterior 280
  axillary 291
  basilar 288
  brachial 294
    branches of 297
  bronchial 307
  buccal 282
  of bulb of penis 325
  carotid, common 274
    external 274
    internal 284
  cerebellar, anterior inferior 288
    posterior inferior 288
    superior 288
  cerebral, anterior 285
    middle 285
    posterior 288
  cervical, ascending 289
    deep 289
    superficial 289, 290
    transverse 290
  choroid 286
  ciliary, anterior 284
    posterior, long and short 284
  circumflex humeral, anterior 293
    posterior 294
  circumflex iliac, superficial 328
  circumflex, medial 333
    lateral 333
  coeliac 310
  colic, left, superior 318
    left inferior 319
    right 318
    middle 318
  communicating, anterior 285
    posterior 285
  companion of sciatic nerve 327
  coronary, left 248
    right 248
  to cremaster 321
  dental, anterior 282
    inferior 280
    posterior superior 282
  digital, dorsal 306
    of foot 346
    palmar, common 304
      proper 300, 304
    plantar, proper 340, 341
  dorsalis nasi 185
  dorsalis pedis 345
  epigastric, inferior 321
    superficial 328
    superior 289
  ethmoidal, anterior 284
    posterior 282
  facial 278
    transverse 282
  femoral 328
  gastric, left 310
    right 310
    short 313
  gastroduodenal 310
  gastro-epiploic, left 313
    right 312
  genicular, descending 333
    inferior, lateral 337
      medial 337
    middle 337
    superior, lateral 336
      medial 336
  gluteal, inferior 327
    superior 327
  hepatic 310
    proper 310
  ileocolic 316
  iliac, common 308, 321
    deep circumflex 325
    external 325
    internal 325
  iliolumbar 327
  infrahyoid 276
  infra-orbital 282
  innominate 271
  intercostal, anterior 289
    posterior 289, 307
    superior 289
  interlobar, of kidney 172

interlobular 86
interosseous, anterior 300
common 300
posterior 300
recurrent 300
labial, inferior 278
superior 278
lacrimal 284
laryngeal, inferior 289
superior 276
lingual 277
lumbar 310
branches of 310
malleolar, anterior lateral 343–345
medial 345
mammary, internal 289
maxillary 280
meningeal, accessory 280
middle 280
mental 280
mesenteric, inferior 318
superior 315
metacarpal, dorsal 306
palmar 304
metatarsal, dorsal 345
plantar 340
musculophrenic 289
mylohyoid 280
obturator 327
occipital 278
ophthalmic 284
ovarian 320
palatine, ascending 278
descending 282
greater 282
lesser 282
palpebral, inferior 284
lateral 284
medial 284
pancretaic, dorsal 313
great 313
pancreaticoduodenal, inferior 315–316
of penis, deep 326
dorsal 325
perforating 333
pericardiacophrenic 289
perineal, transverse 326–327
peroneal 338
pharyngeal, ascending 280
phrenic 308
plantar, lateral 340
medial 340
popliteal 333
princeps pollicis 300
profunda, brachii 297
femoris 328
of tongue 278
of pterygoid canal 282
pudendal, external 328
internal 325
pulmonary 229
left 263
right 263
radial 297
recurrent 297
rectal, inferior 326
middle 325
superior 319
of retina, central 284
renal 320
to round ligament of uterus 321–322
sacral, lateral 327
median 308, 310
scapular, circumflex 293
descending 290
segmental, anterior 310
posterior 310
sphenopalatine 282
spinal, anterior 288
posterior 288
splenic 312
stylomastoid 280
subclavian 287
subcostal 308
submental 278
subscapular 293
suprahyoid 278
supra-orbital 284
supprarenal, inferior 320
middle 319
suprascapular 289
supratrochlear 284, 297
sural 337
of tail of pancreas 313
tarsal, medial 345–346
temporal, deep 282
middle 282
superficial 282
testicular 320
thoracic, lateral 291
superior 291
thoracodorsal 293
thyroid, inferior 289
superior 274
tibial, anterior 342
posterior 338
tonsillar 278
tympanic, anterior 280
inferior 280
posterior 280
superior 281
ulnar 300
collateral 297
recurrent 300
umbilical 325
right and left 398
urethral 325–326
uterine 325
of vas deferens 325
vesical, inferior 325
superior 325
vertebral 288
Atrium, left 229, 238
right 229, 234
of middle meatus 117
Auricle, of left atrium 238
of right atrium 22

B

Bite 38
Body, carotid 274
perineal 218
Branch(es), auricular 278–280, 282–284
caroticotympanic 284
circumflex 248
crycothyroid 277
dorsales linguae 278
glandular 278
inguinal 328
interventricular 248
mastoid 279
mediastinal 307
meningeal 284
occipital 280
oesophageal 307
parotid 282
pericardial 307
phrenic 307
plantar, deep 345
pterygoid 282
sternomastoid 276, 279
sublingual 278
zygomatic 282
Bronchioles, respiratory 144
Bronchus, left 144
right 144
Bulb, of aorta 271
of jugular vein 358
of penis 191
of vestibule 205, 208
Bundle, atrioventricular 246, 249
left crus 246
right crus 246
Bursa, hepatic 103
pregastric 103

C

Caecum 68
coats of 72
structure of 72
Calyx, renal 171
greater 171
lesser 171
Canal, anal 73
of cervix 203
incisive 16
lateral (of peritoneum), left 102
right 99
pudendal 217
pyloric 51
Canaliculi, biliary 86
Capillaries 225
interlobular 86
Capsule, fibrous (of kidney) 171
of glomerulus 172
hepatobiliary 85
of lymph gland 399
Cardia 51
Cartilage(s), arytenoid 130
corniculate 130
cricoid 128
cuneiform 130
epiglottic 128
joining of 130
of larynx 126
nasal 116
septal 114
sesamoid 130

subvomerine 118
thyroid 126
Cavity, infraglottic 144
of mouth 12
pericardial 257
Cement 28
Cheeks 14
Chiasma, optic 285
Chordae tendineae 237
Chyle 411
Circulation, foetal 398
general 229
greater 229
lesser 229, 263
Circulus arteriosus cerebri 286
Cisterna chyli 402
Cleft, anal (gluteal) 75
intratonsillar 18
pudendal 205
Clitoris 207
body of 208
crura of 208
fascia of 208
septum of 208
Colliculus, seminal 193
Colon 68
ascending 68
descending 71
flexure(s) of 68, 71
pelvic 72
recess of 72
structure of 72
transverse 69
Columns, anal 75
renal 171
of rugae, posterior 204
Commissure, anterior 205
labial 12
posterior 205
Confluence, of sinuses 358
Cord, spermatic 184
umbilical 398
Corona glandis 189
Corpus, albicans 199
cavernosum, clitoris 207
penis 189–192
spongiosum penis 189, 191
luteum of menstruation 199
Corpuscle, of kindey 172
Crest, infundibuloventricular 237
urethral 194, 208
Crus, of penis 190
Cusp, of pulmonary valve, left 238
posterior 238
right 238

D

Dens serotinus 35
Dentine 28
Diaphragm, pelvic 212
muscles of 212
urogenital 217
muscles of 218
Duct(s), alveolar 144
bile 89, 91
ampulla of 91
interlobar 86
biliary 91
ejaculatory 187
cystic 89, 91
excretory, of seminal vesicle 184
hepatic, common 88, 91
left 87, 91
right 87, 91
lymphatic, right 402
pancreatic 95
accessory 95
paraurethral, left 206
right 206
parotid 15, 27
prostatic 188
of seminal vesicle 185
sublingual 27
submandibular 27
thoracic 402
abdominal part of 404
Ductules, bile 86
efferent 179
Ductuli aberrantes 183
Ductus arteriosus 263
venosus 398
Duodenum 59
parts of 60
flexure of 60
topography 64

E

Elevation, tubal 46
Enamel 28
Endocardium 246
Endometrium 203
Epicardium 242
Epididymis 179
body of 183
head of 183
lobules of 183
sinus of 183
tail of 183
Epiglottis, stalk of 130
Epoöphoron 200

F

Fascia(e), cremaster 185, 194
endothoracic 146
of pelvic diaphragm, inferior 217
superior 217
pelvic, parietal 217
visceral 217
of penis, superficial 192
of perineum, superficial 218
pharyngobasilar 41
phrenicopleural 146
renal 170
spermatic, external 185, 194
internal 185, 194
of urogenital diaphragm, inferior 218
Fibres, oblique 55
Fimbria(e), ovarian 199
of uterine tube 199
Fissure, horizontal, of right lung 152
for ligamentum teres 81
venosum 81
oblique 152
oral 12
Flexure, duodenojejunal 60
of duodenum, inferior 60
superior 60
perineal 73
sacral 73
Fluid, pleural 160
Fold(s), aryepiglottic 46, 135
caecal 101
circular 63
of colon 68. 72
of duodenum, circular 64
longitudinal 63
gastric 59
gastropancreatic 108
glosso-epiglottic 25, 131
ileocaecal 101
palatine, transverse 16
pharyngo-epiglottic 25, 131
recto-uterine 209
of rectum, horizontal 75
salpingopalatine 48
salpingopharyngeal 46
semilunar 68, 72
sublingual 20
superior duodenal (duodenojejunal) 64, 101
triangular 18
umbilical, lateral 97
medial 97
median 97, 195
ureteric 178
vesical, transverse 178, 195
vestibular 140
villous 59
vocal 142
Folia linguae 25
Follicle(s), lingual 25
ovarian, primary 199
vesicular 199
Foramen, caecum, of tongue 19
thyroid 128
Foramina, papillary 171
venarum minimarum 252
Fornix, pharyngeal 38
of vagina 204
Fossa(e), ductus venosi 81
for gall bladder 81
inguinal, lateral 97
middle 97
ischiorectal 217
ovalis 234, 237
piriform 144
supravesical 97
tonsillar 18
Fovea, oblongata 130
triangularis 130
Foveolae, gastric 59
Frenulum, of clitoris 205, 208
labiorum 205
of lower lip 12
of upper lip 12

of prepuce 190
of tongue 20
Fundus, of uterus 203

G

Gall bladder 12, 89
body of 89
coats of 90
folds of 90
fundus of 89
neck of 89
Gland(s), areolar 221
bronchial 144
buccal 15
bulbo-urethral 189
cervical 203
duodenal 64
endocrine (ductless) 11
gastric, proper 59
intestinal 64, 65
labial 12
laryngeal 142
lingual 25
mammary 219
accessory 221
body of 220
lobes of 220
male 221
mucous, bile 91
nasal 118
oesophageal 49
palatine 16
parotid 15
accessory 27
pharyngeal 46
pyloric 59
rectal 75
salivary 12
sublingual 27
submandibular 27
tracheal 144
urethral 194, 208
uterine 203
vestibular, greater 205, 207
lesser 205, 206
Glans, of clitoris 208
penis 189
Glomus, coccygeal 310
Groove, atrioventricular, anterior 234
posterior 234
interventricular, anterior 240
inferior 240
mentolabial 12
nasolabial 12
paracolic 108
for umbilical vein 81
for vena cava 83
Gum(s) 14, 28

H

Heart 225–234
apex of 233
base of 233
chambers of 234
projection of 262
surfaces of 233
topography of 257
Hepatocytes 86
Hilum, of kidney 169, 170
of lung 158
of spleen 427
Hymen 205

I

Impression, cardiac 80
colic 82, 427
duodenal 82
gastric 83, 427
oesophageal 83
renal 82
suprarenal 82
Incisura apicis cordis 234
Infundibulum 237
of uterine tube 199
Inlet, of larynx 41
Intestine, large 12, 66
parts of 51
topography of 75
mesenterial 64
coats of 65
topography of 65
small 12, 59, 65
coats of 65
loops of 65
Isthmus, aortic 271
oropharyngeal 12–17, 41
of uterus 203

J

Joint, crico-arytenoid 132
cricothyroid 132

K

Kidney 164
cortex of 171
ends of 169
segments of 169
surfaces of 164

L

Labia, majora 205
minora 205
Lacunae urethrales 194
Lamina, muscularis mucosae 11, 59
propria mucosae 11
Larynx 121
cavity of 114
coats of 140
muscles of 134
Ligament(s) 95
broad 204
coronary 80, 84, 97
cricopharyngeal 133
cricotracheal 133
epididymal, inferior 183
superior 183
falciform 79, 83, 97
fundiform 192
gastrocolic 99
gastrophrenic 97
gastrosplenic 99
hepatoduodenal 85, 97
hepatogastric 85, 97
hepatorenal 97
hyo-epiglottic 131
infundibulopelvic 199, 204
lienorenal 99, 108
of ovary 199
phrenicocolic 99, 102
puboprostatic 189, 217
pubovesical 189, 217
pulmonary 161
round 81, 97, 203
sternopericardial, inferior 253
superior 253
suspensory, of clitoris 208
of penis 192
thyro-epiglottic 131
thyrohyoid, lateral 131
median 131
transverse, of pelvis 218
triangular, left 85, 97
right 85, 97
umbilical, median 178
of vena cava, left 257
vestibular 133, 140
vocal 132, 140
Ligamentum arteriosum 263
Limen nasi 117
Line, oblique 128
Lip(s) 12
lower 12
of os uteri, anterior 202
posterior 202
upper 12
Liver 12, 79
structure of 85
surfaces of 79, 82
syntopy of 88
topography of 88
Lobe(s), of liver 82, 86, 87
of lung 152
renal 171
Lobule(s), cortical 171
Lung(s) 146
apex of 152
base of 152
borders of 158
root of 158
surfaces of 158
Lymph, capillaries 399
Lymph gland(s) 399
aortic 404
axillary 423
bronchopulmonary 415, 419

cervical 421
coeliac 410, 415
colic 410, 413
cubital 424
diaphragmatic 415
epigastric 426
gastric 413
gastro-epiploic 410
hepatic 410, 415
iliac 406
innominate 415
inguinal 404, 405
intercostal 415
jugulodigastric 421
lingual 421
mammary 426
mandibular 419
mastoid 419
mediastinal 415
of mesentery 411
occipital 419
pancreaticosplenic 410, 413
parotid 421
popliteal 404, 406
pulmonary 415
pyloric 410
retropharyngeal 421, 423
sacral 404, 406
submandibular 419
submental 419
supratrochlear 424
tibial 404, 406
tracheal 415
tracheobronchial 415
Lymph vessels 399
afferent 399
deep 399
efferent 399
superficial 399

M

Mediastinum 150
anterior 151
inferior 150
middle 151
posterior 151
superior 150
testis 179
Medulla, of kidney 171
Membrane, cricovocal 132, 140
elastic, of larynx 132, 140
mucous 11
perineal 218
quadrangular 140
thyrohyoid 131
Mesentery 95
root of 95, 99
Mesocolon, pelvic 102
transverse 70, 99
Mesosalpinx 199
Muscle(s), aryepiglottic 134
arytenoid, oblique 135
transverse 137
broncho-oesophageal 49
buccinator 14
chondroglossus 22
constrictor, of pharynx, inferior 43
middle 44
superior 41
cremaster 185, 194
cryco-arytenoid, lateral 137
posterior 137
crico-thyroid 138
genioglossus 22
hyoglossus 22
levator palati 18
palatoglossus 18
palatopharyngeus 18, 44
papillary, anterior 237
inferior 237, 241
septal 237
rectouterine 178
rectovesical 178, 195
salpingopharyngeus 18
sphincter ani, externus 75
internus 75
sphincter urethrae 189
styloglossus 21
stylopharyngeus 44
suspensory, of duodenum 64
tensor palati 18
thyro-arytenoid 138
thyro-epiglottic 135
of tongue, longitudinal, inferior 23
superior 23
transverse 23
vertical 25
vocalis 139
Musculi pectinati 236, 240, 242
Musculus uvulae 18
Myocardium 242
Myometrium 203

N

Neck, of uterus 202
Network, acromial 304
arterial 228, 346
of basilar sinuses 360
calcanean 346
of elbow joint 297, 306
of foot, dorsal 386
of knee 346
malleolar, lateral 346
medial 346
of olecranon 306
venous 228
of hand, dorsal 367
plantar 386
Node, atrioventricular 245
sinu-atrial 246
Nodule(s), lymphatic, gastric 59
solitary 72
of spleen 428
of vermiform appendix 72
Nose 114
apex of 116
cavity of 114
cartilages of 114
dorsum of 114
external 116
root of 116
septum of 114
vestibule of 117
Nostril(s) 116
Notch, angular 51
cardiac, of left lung 152
for ligamentum teres 81
pancreatic 93
thyroid 126
inferior 126

O

Oesophagus 12, 48
boundaries of 48
parts of 48
Omentum, greater 71
lesser 51, 97
Opening(s), of diaphragm 48
for inferior vena cava 234
of pharyngotympanic tube, pharyngeal 41, 46
for pulmonary veins 238
of uterine tube, pelvic 199
of vermiform appendix 72
Organ(s), genital, female 179, 196
external 196
internal 196
male 179
external 179
internal 179
urinary 164
vomeronasal 118
Orifice, aortic 242
atrioventricular, left 229, 238
right 229, 237
ileocolic 65, 72
pulmonary 238
pyloric 51
of urethra, external 189, 208
urethral, internal 178, 208
of ureters 178
of vagina 204, 206
Os uteri, external 202
Ovary 196
borders of 196
ends of 196
substance of, cortical 196
medullary 196
surfaces of 196

P

Pad of fat, buccal 15
ischiorectal 17
Palate, hard 15
soft 16
Pancreas 12, 92
body of 94
borders of 94
head of 93
surfaces of 94
tail of 95
Papilla(e), duodenal, greater 64
lesser 64
filiform 25

fungiform 25
incisive 16
parotid 15
renal 171
sublingual 20
vallate 25
Paradidymis 183
Parametrium 203
Parenchyma 11
Paroöphroron 201
Pelvis, of ureter 169, 172
Penis, body of 189
dorsum of 189
neck of 189
root of 189
septum of 189
surface of, urethral 189
Pericardium 253
fibrous 253
serous 253
Perineum 212
Periosteum, alveolar 28
Peritoneum 95
cavity of 97
parietal 95
visceral 95
Pharynx 12, 38
coats of 45
parts of 41
Philtrum 12
Pit(s), tonsillar 18
Placenta 398
Plate(s), hepatic 86
Pleura, cavity of 160
cervical 161
diaphragmatic 160
mediastinal 160, 161
parietal 160
recesses of 161
visceral 160
Plexus, pampiniform 376
pterygoid 366
vascular 228
venous, areolar 370
of carotid canal 366
cavernous, of conchae 118
pharyngeal 366
prostatic 384
rectal, external and internal 384
sacral, anterior 382
uterine 376, 385
vaginal 385
vertebral, internal and external 353
vesical 384
Plica(e) tubaria(e) 200
Porta hepatis 82
Postcapillaries 225
Pouch, recto-uterine 209
rectovesical 195
recto-vaginal 209
uterovesical 209
Precapillaries 225
Prepuce, of clitoris 205, 208
frenulum of 190
Process(es), medullary 171
sphenoidal, of nasal septum 114
uncinate 93
Prominence, laryngeal 126
Prostate 187
apex of 187
isthmus of 188
lobes of 188
substance of, glandular 188
surfaces of 187
tissue of, muscular 188
Pulp, splenic 428
Pyramid(s), renal 171
base of 171

R

Raphe, palatine 16
of perineum 212
of pharynx 41
of scrotum 194
Recess, costodiaphragmatic 161
costomediastinal 161
duodenal, inferior 108
superior 108
ileocaecal, inferior 108
superior 108
lienal 108
of pelvic mesocolon 108
of pharynx 48
retrocaecal 108
Rectum 72
ampulla of 73
coats of 75
folds of, horizontal 75
structure of 75
Region(s), anal 212
olfactory 121
perineal 212
pleuropulmonary 146
respiratory 121
urogenital 212
Rete, mirabile 228
testis 179
Ridge, urethral, of vagina 204, 206
Rima, glottidis 133, 142, 144
vestibuli 144
Ring(s), fibrous, left 242
right 242
umbilical 398
Rugae, vaginal 204

S

Sac, lesser 105
opening into 105
recess of, lower 108
upper 108
Sacculations, of colon 68
Saccule, of larynx 142
Scrotum 194
Segment(s), bronchopulmonary 158
of liver 86, 87
of kidney 164, 169
Septum, atrial 234, 238
of glans 192
nasal 114
rectovaginal 217
rectovesical 217
ventricular 234, 237, 244
Sinus(es), anal 75
of aorta 271
carotid 274
cavernous 358
coronary 234, 248, 252
intercavernous 359
of kidney 169
of larynx 142
mesenteric, left 99
right 99
occipital 358
of pericardium, oblique 256
transverse 253
petrosal, inferior 360
superior 360
prostatic 194
sagittal, inferior 358
superior 358
sigmoid 358
sphenoparietal 359
splenic 429
straight 358
transverse 358
of venae cavae 234
Sinusoid(s) 86
Space(s), peripharyngeal 39
lateral 40
perineal, deep 218
retroperitoneal 97
retropharyngeal 40
venous, of corpora cavernosa 191
Sphincter, of ampulla of bile duct 91
Splanchnology 11
Spleen 427
accessory 427
borders of 427
ends of 427
structure of 427
surfaces of 427
Stomach 12, 51
coats of 51, 54
curvature of, greater 51
lesser 51
fundus of 51
portion, cardiac 51
pyloric 51
topography of 59
walls of 51
Stroma 11
of ovary 196, 199
Sulcus, of tongue, median 20
Suture, peg-and-socket 27
System, blood vascular 225
digestive 11
lymphatic 225, 399
respiratory 114
urogenital 11, 164

T

Taenia(e), coli 68
libera 68
mesocolica 68
omentalis 68
Testis 179
borders of 179

extremity of 179
lobes of 179
septa of 179
surfaces of 179
Tongue 19
aponeurosis of 25
body of 19
dorsum of 20
margin of 20
mucous membrane of 25
muscles of 21
septum of 20
surfaces of 23
Tonsil(s) 18
lingual 25
nasopharyngeal 45
tube 45
Tooth (teeth) 27
canine 28, 34
deciduous 29
incisor 28, 32
molar 29, 35
permanent 32
premolar 28, 35
structure of 28
Trabecula(e) 399
carneae 241, 244
of corpora cavernosa 190
Trachea 144
Trigona fibrosa, left 242
right 242
Trunk, costocervical 289
intestinal 402, 410
jugular, left 419
right 419
lumbar, left and right 402
mediastinal 402, 419
right 402
pulmonary 229, 237, 263
subclavian 426
left 402
right 402
thyrocervical 289
Tubal elevation 46
Tube, uterine 199
coats of 199, 200
Tuber omentale 83, 95
Tubercle, cuneiform 130
of tooth 34
of upper lip 12
Tubule(s), of epoöphoron 200
renal, collecting 172
convoluted 172
straight 172
seminiferous, convoluted 179
straight 179
Tunica, adventitia 225
albuginea, corporis cavernosi 190
of testis 194
intima 225
media 225
vaginalis testis 179, 194

U

Ureter(s) 164, 176
coats of 176
part of, abdominal 176
pelvic 176
Urethra 164
female 208
coats of 208
male 192
orifice of, external and internal 192
parts of 193, 194
Urinary bladder, 164, 178
apex of 178
base of 178
body of 178
coats of 178
neck of 178
trigone of 178
Uterus 201
body of 203
borders of 202
cavity of 203
coats of 203
parts of 202
surfaces of 203
Utricle, prostatic 194

V

Vagina 204
coats of 204
walls of 204
Vallecula(e) epiglottica(e) 25, 131
Valve, aortic 240
cusps of 241
lunule(s) of 242
nodule of 242
atrioventricular, left 240
cusps of 241
of coronary sinus 234, 252
of foramen ovale 240
ileocolic 72
frenulum of 72
of inferior vena cava 234
pulmonary 238
lunula of 238
nodule of 238
spiral 91
tricuspid 237
cusps of 237
venous 225
Vasa, afferentia 172
lymphatica 225
vasorum 225
Vas, deferens 183, 184
coats of 184
efferens 172
Vein(s) 225
accompanying femoral artery 395
acromiothoracic 374
angular 364
articular, of mandible 365
auditory, internal 362–363
auricular, anterior 365
posterior 355
arcuate 173
axillary 370
basal 364
basilic 369
median 369
basivertebral 353
brachial 370
bronchial 350, 353
buccal 366
cardiac, anterior 252
great 252
middle 252
small 252
central 86
cephalic 367
median 369
cerebellar, inferior 364
superior 364
cerebral, anterior 364
great 364
inferior 363
internal 364
superficial, middle 363
superior 363
cervical, deep 353
transverse 374
ciliary 361
circumflex, lateral and medial 395
colic, left, superior 380
right 381
conjunctival 362
cubital, median 369
cystic 381
digital, of foot, dorsal 386
palmar 367
plantar 387
diploic 363
frontal 363
occipital 363
parietal, anterior and posterior 363
dorsales linguae 366
emissary, of carotid canal 363
condylar, anterior and posterior 363
of foramen ovale 366
mastoid 363
occipital 363
parietal 363
epigastric, inferior 354, 382
superior 354
superficial 395
episcleral 361
ethmoidal 362
facial, common 364
deep 365
posterior 365
transverse 366
femoral 395
femoropopliteal 387
of foramen lacerum 363
of forearm, median 369
gastic, left and right 381
short 381
gastro-epiploic, left 381
right 381
genicular 395
gluteal, inferior 384
superior 384
hepatic, left 86, 376
middle 86, 376
right 86, 376
ileal 381
iliac, circumflex, deep 382

superficial 395
common 382
external 382
internal 382
iliolumbar 382
innominate, left and right 350
intercapitular 367
intercostal 350–353
interlobar 172
interlobular 173
jejunal 381
jugular, anterior 355
external 355
internal 358
labial, inferior 365
superior 365
lacrimal 362
laryngeal, superior 366
of left ventricle, posterior 252
lingual 366
lumbar, ascending, left 347
right 347
mammary, internal 354
maxillary 366
mediastinal 353
meningeal, middle 363, 366
mesenteric, inferior 378–380
superior 280
metacarpal, dorsal 367
palmar 370
metatarsal, dorsal 387
plantar 387
musculophrenic 354
nasal, external 365
nasofrontal 365
oblique, of left atrium 252
obturator 384
occipital 355
oesophageal 350, 353
ophthalmic, inferior 362
superior 361
ovarian 376
palatine 365
palpebral 362
lower 365
upper 365
pancreatic 381
pancreaticoduodenal 381
para-umbilical 381
parotid 365
pectoral 374
of penis (clitoris), deep 384
dorsal, deep 384
dorsal, superficial 395
perforating 395
pericardiacophrenic 353
pericardial 353
peroneal 395
pharyngeal 366
phrenic 376
popliteal 395
portal 82, 376
profunda, femoris 395
of tongue 366
pterygoid 366
pudendal, external 395
internal 384
pulmonary 229
inferior 263
left 263
right 263
superior 263
radial 370
rectal, inferior 385
middle 384
superior 384
renal 173, 376
of retina, central 361
sacral, lateral 384
median 382
saphenous, long 386
short 387
scapular, dorsal 374
of septum lucidum 364
splenic 381
stellate 173
sternocleidomastoid 366
stylomastoid 366
subclavian 370
subcostal 350
sublingual 366
sublobular 86
submental 365
supra-orbital 361, 365
suprarenal 376
suprascapular 355
supratrochlear 364
temporal, deep 366
middle 365
superficial 365
testicular 376
left 376
right 376
thalamostriate 364
thoraco-epigastric 370, 395
thymic 353
thyroid, inferior 353
superior 366
tibial, anterior 395
posterior 395
tracheal 353
ulnar 370
uterine 385
vertebral 353
vesical, inferior 384
Velum palatinum 17
Vena(e), azygos 347
cava, inferior 229, 234, 375
superior 229, 234, 347
comitans, of hypoglossal nerve 366
cordis minimae 236, 252
hemiazygos, inferior 350
superior 350
vorticosae 361
Ventricle(s), of heart, left 229, 240
right 237
Venulae rectae 173
Vesicle(s), seminal 185
Vessel(s), anastomotic 228
collateral 228
chyliferous (lacteal) 411
Vestibule, of mouth 12
of omental bursa 108
of vagina 206
Villi, intestinal 64, 65
Viscera 11
Vortex, cordis 24

Z

Zone, transitional 75

TO THE READER

Mir Publishers would be grateful for your comments on the content, translation and design of this book. We would also be pleased to receive any other suggestions you may wish to make.

Our address is:
Mir Publishers
2 Pervy Rizhsky Pereulok
I-110, GSP, Moscow, 129820
USSR

OTHER BOOKS ON MEDICINE

FROM MIR PUBLISHERS

INTERNAL DISEASES

An Introductory Course

Edited by V. Vasilenko and A. Grebenev

Internal diseases constitute the largest part of human pathology and are the primary cause of death. Hence, special importance is given to the study of internal medicine at medical schools.
The book is intended to acquaint medical students with the major principles of internal medicine, while providing general descriptions of the internal diseases that afflict mankind and their proper treatment. This approach prepares students for a detailed study of internal diseases during subsequent years. The book may be helpful as well to practitioners and those engaged in medical research.

ATLAS OF HUMAN ANATOMY
UNU14434
200.00 RON

ISBN 5-03-000324-X

5-03-000322-3